

## Salivary $\alpha$ -Synuclein RT-QuIC Correlates with Disease Severity in *de novo* Parkinson's Disease

The molecular pathology underlying Parkinson's disease (PD) is characterized by  $\alpha$ -synuclein (a-syn) misfolding and aggregation,<sup>1</sup> beginning with the formation of a-syn oligomers. A-syn oligomers are responsible for exerting neurotoxicity<sup>2</sup> and for driving the propagation of pathology through intercellular transmission and seeded aggregation.<sup>3</sup> In recent years, the mechanism of a-syn aggregation has been compared with that of prion proteins and recent studies have used real-time quaking induced conversion (RT-QuIC) or protein misfolding cyclic amplification (PMCA) to detect a-syn oligomers in cerebrospinal fluid,<sup>4</sup> submandibular glands,<sup>5</sup> skin biopsies,<sup>6</sup> or nasal mucosa.<sup>7</sup>

Here, we exploited the prion-like properties of a-syn aggregates to detect the presence of seeding-competent a-syn oligomers in saliva, an easily accessible biofluid in which increased concentration of a-syn aggregates have been detected in PD patients.<sup>8,9</sup> We have applied RT-QuIC to a cohort of 37 *de novo* PD patients and 23 sex- and age-matched healthy subjects (HS), and we have analyzed and compared different kinetic parameters including: lag-phase; rate of change; area under the curve (AUC); Thioflavin-T maximum value (Vmax); and percent increase of Thioflavin-T fluorescence from baseline. Detailed methods are provided in Supplementary Appendix S1.

Salivary samples derived from PD patients exhibit a greater seeding-capacity in the a-syn RT-QuIC assay compared to

salivary samples from HS (Fig. 1A,B, and Bi). Of 37 PD salivary samples, 31 (86%) reached the fluorescence threshold and were, therefore, deemed RT-QuIC positive, with the remaining 6 (14%) being RT-QuIC negative. Among the 23 HS samples, 5 (22%) were deemed RT-QuIC positive and the remaining 18 (78%) RT-QuIC negative. The average lag-phase was significantly shorter in PD samples than in HS samples, whereas the other kinetic parameters were all significantly higher in PD samples relative to HS (Supplementary Fig. S1 and Supplementary eTable S1). To evaluate the capability of the RT-QuIC kinetic parameters to distinguish between PD and HS subjects, we used principal components analysis (PCA) and we found a segregation of PD patient and HS across the PC1 axis (Supplementary Fig. S2). Therefore, to evaluate the diagnostic potential of our RT-QuIC assay we extracted the PC1 Eigenvalue—that represents a composite value of all RT-QuIC parameters submitted to PCA—for each subject and performed receiver operating characteristic (ROC) analysis. We found that salivary RT-QuIC possessed good diagnostic accuracy, with sensitivity of 83.78% (95% confidence interval [CI], 68.86–92.35), specificity of 82.61% (95% CI, 62.86–93.02), and a likelihood ratio of 4.818 (Fig. 1C). When we immunodepleted saliva of both PD patients and HS from a-syn, we detected an increased lag-phase and a significantly decreased Thioflavin-T-Vmax in PD patients, whereas we did not detect any difference in HS (Supplementary Fig. S3), therefore, supporting the specificity of the assay for the a-syn aggregates.

We finally aimed to correlate RT-QuIC kinetic parameters with the different clinical scores of PD patients. Z-scores for all clinical and RT-QuIC kinetic parameters were calculated and plotted on a heatmap. Performing agglomerative hierarchical clustering we identified that the clusters with the three principal clinical scores: The Movement Disorder Society-Sponsored Revision of the Unified Parkinson's Disease Rating Scale (MDS-UPDRS), The Non Motor Symptoms Score (NMSS), and the sum MDS-UPDRS/NMSS were more closely associated to the cluster enriched by RT-QuIC kinetic parameters (Fig. 1D). Interestingly, performing least squares regression we detected a significant positive correlation between summed MDS-UPDRS part III and NMSS and some individual RT-QuIC kinetic parameters (Fig. 1E), indicating that increased disease severity is significantly associated with a greater response in the salivary RT-QuIC assay. A detailed discussion of the data is reported in Supplementary Appendix S1. ■

© 2022 The Authors. *Movement Disorders* published by Wiley Periodicals LLC on behalf of International Parkinson and Movement Disorder Society.

This is an open access article under the terms of the Creative Commons Attribution-NonCommercial License, which permits use, distribution and reproduction in any medium, provided the original work is properly cited and is not used for commercial purposes.

**Key Words:** alpha-synuclein; RT-QuIC; Saliva; Biomarkers

\***Correspondence to:** Prof. Maria Grazia Spillantini, Department of Clinical Neurosciences, The University of Cambridge, Clifford Allbutt Building, Hills Road, CB2 0AH, Cambridge, UK; E-mail: mgs11@cam.ac.uk  
Dr. Giorgio Vivacqua, Department of Experimental Morphology and Microscopy, Integrated Research Center (PRAAB), Campus Biomedico University of Roma, Via A. del Portillo 21, 00125, Roma, Italy; E-mail: g.vivacqua@unicampus.it

**Relevant conflicts of interest/financial disclosures:** Nothing to report.

**Funding agencies:** The work has been supported by a research training fellowship of the European Academy of Neurology (EAN); a research fellowship for young neurologist of the International Movement Disorders Society, a short-term research fellowship of the European Molecular Biology Organization (EMBO) and a research grant from the Addenbrooke's Charitable Trust.

**Received:** 28 March 2022; **Revised:** 9 September 2022; **Accepted:** 12 September 2022

Published online 19 October 2022 in Wiley Online Library (wileyonlinelibrary.com). DOI: 10.1002/mds.29246

**Acknowledgments:** We thank Dr. Aviva Tolkovsky for continuous helpful and constructive comments about the manuscript and the methodological approach.

Giorgio Vivacqua, MD, PhD,<sup>1,2\*</sup>  Matthew Mason, MSc,<sup>1</sup> Maria Ilenia De Bartolo, MD,<sup>3</sup> Michal Węgrzynowicz, PhD,<sup>1,4</sup> Laura Calò, PhD,<sup>1</sup> Daniele Belvisi, MD, PhD,<sup>3,5</sup> Antonio Suppa, MD, PhD,<sup>3,5</sup>  Giovanni Fabbri, MD,<sup>3,5</sup> Alfredo Berardelli, MD,<sup>3,5</sup>  and MariaGrazia Spillantini, PhD<sup>1\*</sup>



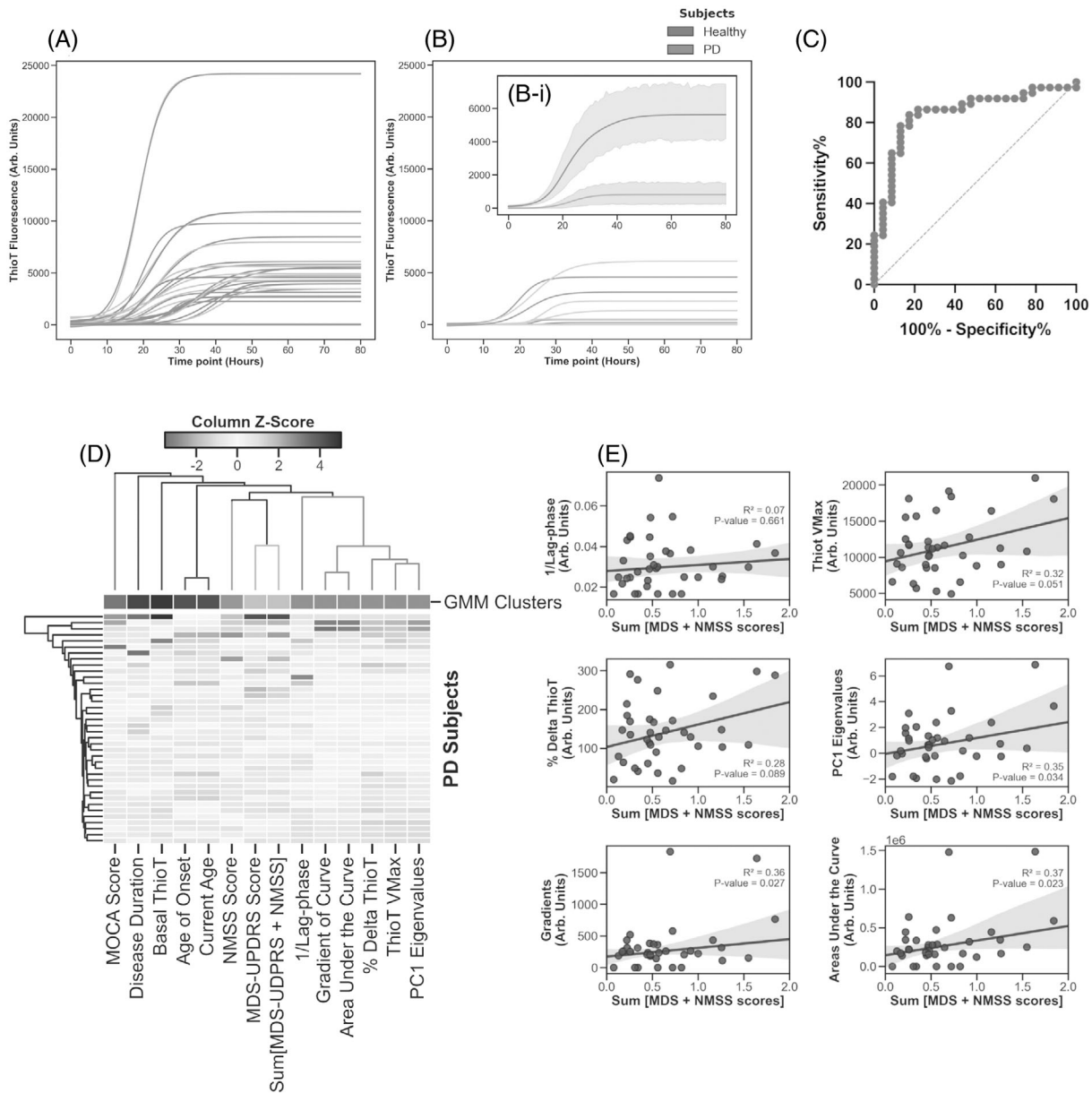

**FIG. 1.** Logistic growth curves fitted to the raw kinetic curve data obtained from RT-QuIC reactions seeded with the saliva of 37 PD patients (A) (orange lines) and 23 healthy subjects (B) (green lines). The average kinetic curves for the PD and HS subject groups are shown in (B); error bands represent standard deviation from the mean. Row data used to generate growth curves have been corrected for individual baseline values to eliminate the background. ThT fluorescence threshold normalized for baseline has been fixed at 2990.5 relative fluorescence units (RFU). (C) ROC analysis of PC1 Eigenvalues for all subjects: sensitivity of 83.78% (95% CI, 68.86–92.35), specificity of 82.61% (95% CI, 62.86–93.02), and a likelihood ratio of 4.818 and AUC = 0.8437. (D) A heatmap of PD subject data, which identified 7 nominal clusters, with the RT-QuIC parameters forming one cluster (light purple) and the clinical parameters (yellow and turquoise) forming two closely associated clusters. Agglomerative hierarchical clustering demonstrates that the RT-QuIC parameters cluster (light purple) is hierarchically closer to the clinical scores clusters (yellow and turquoise), and more distant to other clusters: age/age of onset (red), disease duration (purple) and MoCA score (green), as well as basal Thio-T (dark-grey). (E) Linear regression performed between RT-QuIC kinetic parameters and the summed MDS-UPDRS and NMSS scores. Pearson’s correlation test found statistically significant correlations with three RT-QuIC parameters: PC1 Eigenvalues ( $P = 0.034$ ,  $r^2 = 0.35$ ); gradients of fitted curves ( $P = 0.027$ ,  $r^2 = 0.36$ ); and areas under fitted curves ( $P = 0.023$ ,  $r^2 = 0.37$ ). RT-QuIC, real-time quaking induced conversion; PD, Parkinson’s disease; ThT, Thioflavin-T; ROC, receiver operating characteristic; CI, confidence interval; AUC, area under the curve; MoCA, Montreal Cognitive Assessment; MDS-UPDRS, The Movement Disorder Society-Sponsored Revision of the Unified Parkinson’s Disease Rating Scale; NMSS, The Non Motor Symptoms Score. [Color figure can be viewed at [wileyonlinelibrary.com](http://wileyonlinelibrary.com)]

<sup>1</sup>Department of Clinical Neurosciences-Clifford Allbutt Building, University of Cambridge, Cambridge, United Kingdom,  
<sup>2</sup>Department of Experimental Morphology and Microscopy-Integrated Research Center (PRAAB), Campus Biomedico University of Rome, Rome, Italy, <sup>3</sup>IRCCS Neuromed, Pozzilli, Italy,

<sup>4</sup>Laboratory of Molecular Basis of Neurodegeneration, Mossakowski Medical Research Institute, Polish Academy of Sciences, Warsaw, Poland, and <sup>5</sup>Department of Human Neurosciences, Sapienza University of Rome, Rome, Italy

## Conflict of Interest

All authors have no financial disclosures to report.

## Data Availability Statement

The data that support the findings of this study are available from the corresponding author on reasonable request.

## References

- Spillantini MG, Schmidt ML, Lee VMY, Trojanowski JQ, Jakes R, Goedert M.  $\alpha$ -Synuclein in Lewy bodies. *Nature* 1997;388(6645): 839–840. <https://doi.org/10.1038/42166>
- Rockenstein E, Nuber S, Overk CR, et al. Accumulation of oligomer-prone  $\alpha$ -synuclein exacerbates synaptic and neuronal degeneration in vivo. *Brain* 2014;137(5):1496–1513. <https://doi.org/10.1093/brain/awu057>
- Luk KC, Kehm V, Carroll J, et al. Pathological  $\alpha$ -synuclein transmission initiates Parkinson-like neurodegeneration in nontransgenic mice. *Science* 2012;338(6109):949–953. <https://doi.org/10.1126/science.1227157>
- Shahnawaz M, Tokuda T, Waragai M, et al. Development of a biochemical diagnosis of Parkinson's disease by detection of  $\alpha$ -Synuclein misfolded aggregates in cerebrospinal fluid. *JAMA Neurol* 2017; 74(2):163–172. <https://doi.org/10.1001/jamaneurol.2016.4547>
- Wang Z, Becker K, Donadio V, et al. Skin  $\alpha$ -Synuclein aggregation seeding activity as a novel biomarker for Parkinson's disease. *JAMA Neurol* Published online September 2020;78(1):30–40. <https://doi.org/10.1001/jamaneurol.2020.3311>
- Manne S, Kondru N, Jin H, et al.  $\alpha$ -Synuclein real-time quaking-induced conversion in the submandibular glands of Parkinson's disease patients. *Mov Disord* 2020;35(2):268–278. <https://doi.org/10.1002/mds.27907>
- Stefani A, Iranzo A, Holzkecht E, et al. Alpha-synuclein seeds in olfactory mucosa of patients with isolated REM sleep behaviour disorder. *Brain* 2021;144(4):1118–1126. <https://doi.org/10.1093/brain/awab005>
- Vivacqua G, Latorre A, Suppa A, et al. Abnormal salivary total and oligomeric alpha-synuclein in parkinson's disease. *PLoS One* 2016; 11(3):e0151156. <https://doi.org/10.1371/journal.pone.0151156>
- Vivacqua G, Suppa A, Mancinelli R, et al. Salivary alpha-synuclein in the diagnosis of Parkinson's disease and progressive Supranuclear palsy. *Parkinsonism Relat Disord* 2019;63:143–148. <https://doi.org/10.1016/j.parkreldis.2019.02.014>

## Supporting Data

Additional Supporting Information may be found in the online version of this article at the publisher's web-site.

## Both Heterozygous and Homozygous Loss-of-Function *JPH3* Variants Are Associated with a Paroxysmal Movement Disorder

Recently, a single patient with a homozygous truncating variant in *JPH3* and a neurodevelopmental disorder involving paroxysmal dystonia was described.<sup>1</sup> We report both a second individual with recessive disease and a family with a milder phenotype and autosomal dominant inheritance (Fig. 1A).

Patient one, now 15 years old, was born to first-cousin parents with no relevant family or perinatal history. Her mother was asymptomatic, but the medical history of her father was unavailable. Early infant milestones were normal, but she did not walk until 3 years old. At school, she was identified as having moderate intellectual disability and behavioral difficulties. From 6 months old, her mother noticed episodes of abnormal body stiffening. Over time, these evolved into two clear episode types. "Minor" episodes consisted of brief right or occasionally left hemidystonia, which occurred several times each week. "Major" episodes happened two or three times per month and lasted up to 30 minutes. After a similar onset, they progressed to involuntary flailing movements of all limbs, impaired responsiveness, dysarthria, aphasia, and drooling, sometimes associated with upward eye deviation. Although "major" episodes tended to be triggered by fatigue, there was no obvious trigger for "minor" episodes. A clinical diagnosis of alternating hemiplegia of childhood (AHC) was made. Neurological examination between episodes was unremarkable. There was no disease progression over time. There was no clinical response to levodopa, oxcabazepine, flunarizine, trihexyphenidyl, topiramate, or gabapentin, although prolonged episodes could be terminated with buccal midazolam. Extensive investigation including brain magnetic resonance imaging, electroencephalogram (EEG) (with capture of a typical episode), and cerebrospinal fluid neurotransmitters was normal. Whole genome sequencing (WGS) identified a novel homozygous frameshift in *JPH3* (NM020655.3:c.1310delG; p.Arg437Leufs\*34). Parental DNA was not available for testing. The only other variant of interest was a homozygous *NDUFA5* variant (NM\_024120.5:c.524A>G; p.His175Arg), which was considered unlikely to be relevant because the phenotypic fit for mitochondrial complex I deficiency was poor and in silico tools predicted that it was probably benign.

Patient two, now 10 years old, experienced episodes of limb, facial, and orolingual dyskinesia at least weekly from the age of 6 months (Video S1). These usually started in the right upper limb before becoming generalized and lasted for several hours. No abnormal eye movements were evident during the episodes, and there was no obvious trigger. Between

© 2022 The Authors. *Movement Disorders* published by Wiley Periodicals LLC on behalf of International Parkinson and Movement Disorder Society.

This is an open access article under the terms of the Creative Commons Attribution License, which permits use, distribution and reproduction in any medium, provided the original work is properly cited.

**Key Words:** alternating hemiplegia of childhood; dyskinesia; dystonia; *JPH3*; paroxysmal movement disorder

**\*Correspondence to:** Professor Manju Kurian, NIHR Research Professor and UCL Professor of Neurogenetics, Honorary Consultant Paediatric Neurologist, Zayed Centre for Research into Rare Disease in Children, UCL Great Ormond Street Institute of Child Health, 20 Guilford Street, WC1N 1DZ, London, UK; E-mail: manju.kurian@ucl.ac.uk

**Received:** 21 June 2022; **Revised:** 9 August 2022; **Accepted:** 29 August 2022

Published online 23 October 2022 in Wiley Online Library ([wileyonlinelibrary.com](http://wileyonlinelibrary.com)). DOI: 10.1002/mds.29250