## Rheumatoid pneumoconiosis in association with asbestosis

W. K. C. MORGAN

From the University of Maryland School of Medicine. Baltimore 1, Maryland

In 1953 a new syndrome was described in which the association of rheumatoid arthritis with nodular fibrosis of the lung parenchyma was noted (Caplan, 1953). Though this condition resembles progressive massive fibrosis in some ways, there are certain distinctive features. opacities that are found in Caplan's syndrome are usually more peripherally situated, tend to be multiple, and more commonly affect both lungs. The unusual radiological features that lead to the recognition of the syndrome were originally observed in a group of coal-miners with rheumatoid arthritis, though since then the syndrome has been described in other pneumoconioses, including asbestosis (Rickards and Barrett, 1958; Tellesson, 1961; Campbell, 1958). Furthermore, it is now realized that occasionally the parenchymal nodules may precede the development of arthritis by several years.

This case report has several unusual and interesting features: first, detailed pulmonary function studies and a lung biopsy were performed; secondly, the subject had no overt evidence of rheumatoid arthritis; and lastly, the biopsy revealed the presence of asbestosis, an occupational hazard not to be expected in a man who had been an arc-welder all his life.

## CASE REPORT

A 49-year-old man was admitted to Maryland General Hospital with complaints of cough and mild shortness of breath on exertion. He had been well until two months before admission when these symptoms had developed insidiously, and consequently he had been referred as an outpatient for a chest radiograph. This had shown some reticulo-nodulation in the mid and lower zones and several discrete rounded nodules in both lung fields (Fig. 1). Because of these findings he was admitted for investigation. The only other pertinent fact in his history was that he had been an electric arc-welder for 20 years and had worked in both confined and open spaces.

Physical examination was unrevealing apart from mild clubbing. His respiratory rate was 26 per minute, but there was no evidence of dyspnoea and his chest was remarkable for the absence of other physical signs. There was no evidence of rheumatoid arthritis. Laboratory investigations were likewise unrevealing. A complete blood count, urinalysis, sputum, and electrocardiogram were normal. The E.S.R. (Wintrobe) was significantly raised on two occasions. An intermediate purified protein derivative skin test was positive, but the histoplasmin skin test was negative. Tomography added no additional information.

It was therefore decided to obtain a lung biopsy for diagnostic purposes. Accordingly, a left thoracotomy was performed by Dr. John Miller. The lung was found to contain multiple small millet-seed nodules, but in addition several larger nodules were palpable, the largest being about the size of a table-tennis ball. A wedge of the lung parenchyma and a nodule were resected. The histological appearances were the cause of considerable consternation. There was a fair amount of iron present in the lung parenchyma, such as is seen in welders' siderosis, but surprisingly, the lung parenchyma also showed evidence of interstitial fibrosis, and furthermore numerous asbestos bodies could be seen. The histological appearance of the nodule was perplexing but was thought probably to be due to an unusual response to the inhalation of asbestos. A retrospective occupational history explained the presence of the asbestos fibres. The patient had welded pipes in the interior of ships for many years, and the pipes were lagged with asbestos. Welding and lagging proceeded simultaneously, and the latter inevitably produced a 'snow storm' of asbestos

Three months after thoracotomy the patient was referred to the Pulmonary Function Laboratory at University Hospital to determine whether he had respiratory insufficiency. At this time the diagnosis of Caplan's syndrome was considered, and a latex fixation test was performed and found

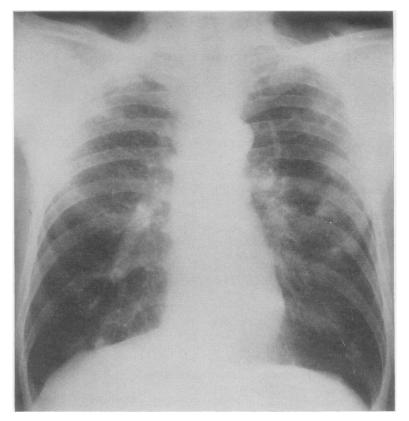

FIG. 1. Chest radiograph showing reticulation and also the presence of larger nodules.

to be positive to a dilution of 1:1,250. The pulmonary function studies obtained at this time are shown in Tables I and II. They demonstrate an increased residual volume, functional residual capacity, and total lung capacity with no significant airway obstruction. The arterial blood studies show a normal saturation with a marked reduction of the PCo<sub>2</sub> level. This indicates marked

TABLE I
PULMONARY FUNCTION STUDIES

	Predicted	Observed	%
Inspiratory capacity	3,450 ml. 1,150 ml. 4,600 ml.	2,800 ml. 1,700 ml. 4,500 ml.	81 149 98
Functional residual capacity (plethysmograph) Residual volume Total lung capacity Maximal expiratory flow rate	2,550 ml. 1,400 ml. 6,000 ml. 300–500	4,300 ml. 2,600 ml. 7,100 ml. 690 l. min.	167 186 118
One-second vital capacity Airway resistance (cm. of water litre sec.) (plethysmograph)	1. min. 81% <2.0	82% 0.95	

TABLE II
PULMONARY FUNCTION STUDIES

		Predicted	Observed
Tidal volume	 	 500 ml.	1,200 ml.
Minute volume	 	 7.01.	27.61.
Physiological dead space	 	 150 ml.	720 ml.
Alveolar ventilation	 	 4.81.	11 1.
% Saturation at rest	 	 96	96.4
% Saturation on exercise	 	 >96	97.9
% Saturation on 100% O <sub>2</sub>	 	 100	100
Pco <sub>2</sub> at rest	 	 38–42 mm.	29 mm.
Pco <sub>2</sub> on exercise	 	 38–42 mm.	29·8 mm.
pH at rest	 	 7.38-7.42	7.47

hyperventilation and implies either that the subject was anxious and hence hyperventilating or, much more probably in view of the histological findings of interstitial fibrosis, that he could only maintain his oxygen saturation at normal levels by hyperventilating; in short, he had alveolar-capillary block. By now it was strongly suspected that the patient had anarthritic rheumatoid pneumoconiosis, and accordingly the sections of the nodule and lung were forwarded to Professor

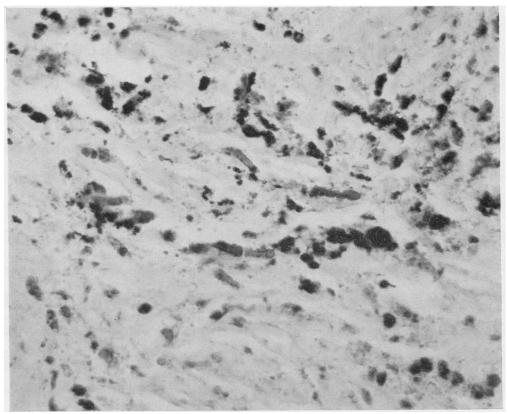

FIG. 2. Photomicrograph showing asbestos bodies. H. and E.,  $\times$  600.

Jethro Gough for his opinion (Fig. 2). He considered that this was a further instance of Caplan's syndrome associated with asbestosis, and thought that the resected nodule demonstrated the usual findings of this condition.

## COMMENT

So far as is known, this is only the third time rheumatoid pneumoconiosis has reported in association with asbestosis. Adequate descriptions of the microscopic findings in rheumatoid pneumoconiosis complicating asbestosis are available elsewhere (Rickards and Barrett, 1958; Tellesson, 1961), and in addition a complete and lucid account of the general pathology of Caplan's syndrome has been published (Gough, Rivers, and Seal, 1955). It seems unnecessary to describe in detail the microscopic findings in this case, as in this instance there seems little doubt of the diagnosis in view of the positive serological findings and the characteristic histological appearances.

This patient was one of several other subjects with welders' siderosis who had detailed pulmonary function studies performed and who have been reported in a different context elsewhere (Morgan and Kerr, 1963). Consideration of the difficulties encountered here in making a diagnosis shows how hazardous it is to suggest clinical or radiological diagnoses without adequate physiological and pathological studies.

I am indebted to the Editor of the Annals of Internal Medicine for kindly allowing me to reproduce Fig. 2 and to Professor Jethro Gough for his opinion on the slides.

## REFERENCES

Campbell, J. A. (1958). A case of Caplan's syndrome in a boiler-scaler.

Thorax, 13, 177.

Caplan, A. (1953). Certain unusual radiological appearances in the chest of coal-miners suffering from rheumatoid arthritis. *Ibid.*, 8,

chest of coal-miners suffering from rneumatoru artumus. 1014., 9, 29.

Gough, J., Rivers, D., and Seal, R. M. E. (1955). Pathological studies of modified pneumoconiosis in coal-miners with rheumatoid arthritis (Caplan's syndrome). 1bid., 10, 9.

Morgan, W. K. C., and Kerr, H. D. (1963). Pathologic and physiologic studies of welders' siderosis. Ann. intern. Med., 58, 293.

Rickards, A. G., and Barrett, G. M. (1958). Rheumatoid lung changes associated with asbestosis. Thorax, 13, 185.

Tellesson, W. G. (1961). Rheumatoid pneumoconiosis (Caplan's syndrome) in an asbestos worker. Ibid., 16, 372.