530

Radiation Retinopathy

RONALD W. ZAMBER, MD, and JAMES L. KINYOUN, MD, Seattle, Washington

Radiation therapy is effective against many cancerous and noncancerous disease processes. As with other therapeutics, side effects must be anticipated, recognized, and managed appropriately. Radiation retinopathy is a vision-threatening complication of ocular, orbital, periorbital, facial, nasopharyngeal, and cranial irradiation. Factors that appear important in the pathogenesis of radiation retinopathy include total radiation dosage, fraction size, concomitant chemotherapy, and preexisting vascular disorders. Clinical manifestations of the disorder include macular edema and nonproliferative and proliferative retinopathy, similar to changes seen in diabetic retinopathy. Argon laser photocoagulation has proved efficacious for managing macular edema and fibrovascular proliferation in some of these patients.

Ongoing basic laboratory and clinical research efforts have led to a better understanding of the pathogenesis, natural history, and treatment response of radiation retinopathy. The ultimate goal of this knowledge is to improve the prevention, recognition, and management of this vision-threatening complication.

(Zamber RW, Kinyoun JL: Radiation retinopathy. West J Med 1992 Nov; 157:530-533)

O n November 8, 1895, Wilhelm Röntgen availed to the world new and powerful diagnostic and therapeutic potential with his discovery of x-rays. Remarkably, within two months of Röntgen's discovery, a patient with cancer of the breast began receiving daily radiation treatment administered by Chicago medical student Emil Grubbé.¹ As greater understanding of the nature, power, and possible pathogenicity of x-rays emerged, refinements in delivery techniques evolved. In 1922 Claudius Regaud and Henri Contard developed fractionation techniques that greatly reduced the side effects of radiotherapy.¹ In the 1930s and 1940s, "super voltage" and "megavoltage" units were produced in the United States,¹ and the evolution and development of radiotherapy accelerated to become a fundamental cornerstone of cancer treatment.

The retinopathic effects of radiation exposure have been recognized for more than 50 years, dating back to Stallard's initial description in 1933.^{2.3} He reported the occurrence of radiation retinopathy following radon seed treatment of retinoblastoma. Three to six weeks after irradiation, Stallard noted retinal hemorrhages and exudates in a circinate pattern followed by the development of disc edema, vascular sheathing, and ultimately optic atrophy. Because ionizing radiation is being used more frequently for many ocular, orbital, periorbital, and intracranial disease processes, radiation retinopathy continues to be a sight-threatening complication of radiation treatment despite technologic advances in radiation delivery and dosage calculations.

Studies of the retinal vaso-occlusive complications following ionizing radiation are especially enlightening because of this disorder's similarity to the retinal vascular abnormalities seen in other ocular and systemic diseases, particularly diabetes mellitus.⁴⁻¹⁴ In addition, the vascular abnormalities consequent to radiation treatment ultimately may lead to severe visual impairment or blindness as in diabetic retinopathy. Thus, insightful analysis of clinical and laboratory studies of radiation retinopathy and its treatment may yield important information relevant to other ischemic and vasoproliferative retinal vascular disorders.

Pathogenesis

Radiation retinopathy has been reported following local irradiation with cobalt 60 plaques and external beam irradiation with megavoltage linear accelerators for the treatment of retinoblastoma,^{4,15} choroidal melanoma,^{4,5,7} choroidal metastases from breast carcinoma,¹⁶ nasopharyngeal carcinoma and paranasal sinus tumors,^{4,6,11,17-19} periorbital basal cell carcinoma,¹¹ Graves' ophthalmopathy,^{9,20-22} and intracranial lesions^{4,6,12,23,24} and following prophylactic cranial irradiation in patients with leukemia.²⁵ Typical radiation retinopathic changes also have been reported in 50% of survivors of the atomic bombing of Hiroshima and Nagasaki.²⁶

Although 3,500 cGy had previously been accepted as the upper limit of safe total dosage,²⁷ cases of radiation retinopathy have been reported after much lower levels of irradiation. Doses as low as 1,100 cGy,²⁴ 1,200 cGy,²⁵ 1,700 cGy,²⁸ 2,000 cGy,9,21 and 2,080 cGy22 have resulted in radiation retinopathy. Patients seem to vary considerably with respect to susceptibility for retinal complications of radiation exposure; however, there is no question that increased radiation dosage increases the likelihood of retinal iniury.^{8,18,19,21,23,27,29} De Schryver and co-workers reported that patients receiving 2,500 cGy or more had a much higher incidence of retinal complications than patients receiving less than 2,500 cGy.²⁹ Shukovsky and Fletcher reported that nine of ten eyes in patients receiving more than 6,800 cGy suffered complete loss of vision¹⁹; the loss of vision was attributed to proliferative retinopathy in six eyes and to profound optic nerve atrophy in the other three eyes. In addition, Howard noted that patients receiving a second course of radiotherapy to their eyes for retinoblastoma suffered a more severe radiation retinopathy.³⁰ Reports also suggest that higher doses of local radiation therapy, as compared with external beam, must be given to produce radiation retinopa-

From the Department of Ophthalmology, University of Washington School of Medicine, Seattle.

Supported by National Institutes of Health research grant EY01730, by the Chatlos Foundation, and by a departmental award from Research to Prevent Blindness, Inc. Reprint requests to James L. Kinyoun, MD, Dept of Ophthalmology, RJ-10, University of Washington School of Medicine, Seattle, WA 98195-0001.

thy.^{4,31} Increased dosage, however, whether given locally or with external beam, does not necessarily cause the radiation retinopathy to develop sooner.^{4,8,12,19}

Several studies have shown that increased fraction size correlates with an increased incidence of retinal complications.^{4.6,21,22,27} The concomitant administration of chemotherapy also increases the risk of visual complications,^{4.6,12,18,25,27} potentiates the development of radiation retinopathy at lower radiation doses,²⁵ and may shorten the latent period between exposure and retinal changes.^{4,12,18,25} The total elapsed time in the course of irradiation also may be a risk factor for the development of radiation retinopathy.²⁷ Patients with a concomitant systemic disease—such as hypertension, diabetes mellitus, and autoimmune disorders—probably also are more susceptible to the retinal complications of radiation treatment.^{4,6,27,32}

Histopathology

The retinopathic effects of irradiation may be classified as acute or chronic. Histologic studies of monkey eyes by Cibis and Brown suggest that acute changes (within six hours) include nuclear pyknosis, predominantly among rods, and edema restricted to outer retinal layers.³³ The chronic changes of radiation retinopathy in humans have been described extensively. The fundamental abnormality of chronic radiation damage is endothelial cell injury,^{8,34-36} primarily in capillaries, followed by capillary closure (demonstrable with fluorescein angiography),^{5,37,38} subsequent retinal ischemia, necrosis of nerve tissue, and fibrovascular proliferation.^{4,6,8,9,36}

Histologic studies of human eyes by Egbert and associates have shown pronounced thickening of retinal arteriolar and capillary walls due to an accumulation of a fine, fibrillary "material."34 Irvine and Archer and colleagues have described an apparent preferential loss of endothelial cells early in the pathologic process.^{8,35,36} This differs from diabetic retinopathy in which pericytes reportedly disappear first.^{8,35,39} Also, in contrast to diabetic retinopathy, microaneurysms and capillary hypercellularity were relatively less common among specimens showing radiation retinopathy,^{8,36} and neovascularization has experimentally remained confined to the retina and choroid, without intravitreal extension.³⁶ In severely affected capillaries, both pericytes and capillary endothelial cells showed pyknosis, striking vacuolization, and loss of organelles as demonstrated with electron microscopy.^{8,36} In advanced retinopathy, degeneration of the choriocapillaris lamina becomes evident,8 and choroidal neovascular growth may ensue.³⁶

Clinical Manifestations

The ophthalmoscopic manifestations of radiation retinopathy are frequently likened to the retinal vascular abnormalities of diabetic retinopathy.^{4,8,11} Microaneurysms appear first, followed by retinal hemorrhages, capillary nonperfusion, and infarcts of the nerve fiber layer (Figure 1).^{2-4,6,8,9} Retinal edema, hard exudates, telangiectasia, and vascular sheathing may follow in variable sequence and latency.^{2-6,9-12} Neovascularization may develop later (Figure 2),^{4-7,9,10} with subsequent vitreous hemorrhage and traction retinal detachment,^{5,9,10,15} clinically similar to the fibrovascular proliferation seen in diabetic retinopathy. A feature of radiation retinopathy that distinguishes it from diabetic retinopathy is the atrophy of the retinal pigment epithelium seen sometimes after radiation treatment (Figure 3).* Vascular obliteration also gives rise to radiation optic neuropathy, which may manifest as papillitis and optic atrophy (Figure 4).^{2.5,12,19,40,41} The latency period between radiation exposure and the clinical manifestation of vascular changes varies, ranging from three weeks to seven years,⁶ but most typically is six months to three years.^{4,6,9,11,12,31}

The retinopathic changes following radiation exposure are more severe in the posterior than in the anterior retina, and this difference is purportedly due to the increased number of capillaries and higher blood flow of the macular region.^{4,12,19} Macular changes may include hard exudates,^{11,14} cystoid and noncystoid macular edema (Figure 5),^{4,5,9,14} and serous detachment.¹¹ As would be expected, macular abnormalities frequently lead to a significant loss of vision.

Treatment

Although considerable attention has been focused on the pathogenesis, clinical presentation, and prevention of radiation retinopathy, few articles address treatment. Chaudhuri and co-workers detail therapeutic success using argon laser panretinal photocoagulation in patients with proliferative retinopathy and vitreous hemorrhage.¹⁰ Fluorescein angiography two weeks after treatment showed complete regression of peripheral and optic disc neovascularization. In 1984 Kinvoun and colleagues reported the use of argon laser panretinal photocoagulation in both eyes of a man with neovascularization and vitreous hemorrhage⁹; active fibrovascular proliferation became inactive following treatment. Subsequently, Kinyoun and associates reported the successful treatment of radiation-induced macular edema³⁸; leaking microaneurysms were treated with focal photocoagulation and areas of capillary nonperfusion with limited-scatter argon laser photocoagulation. Three of six patients treated with panretinal photocoagulation for proliferative radiation retinopathy showed the regression of new vessels. Similarly, Amoaku and Archer reported a favorable treatment response after focal argon laser photocoagulation in two patients with radiation-induced macular edema.37 These initial uncontrolled studies indicate that some cases of proliferative radiation retinopathy and macular edema respond favorably to photocoagulation treatment, the goal of which is to decrease vision loss. With respect to the treatment of radiation optic neuropathy, the use of hyperbaric oxygen within two weeks of the loss of vision has proved efficacious in some patients.⁴²

Research Issues

Experimentally induced radiation retinopathy is an interesting model for the study of retinal ischemia and proliferative retinopathy. Further research of the biochemical and histologic changes of radiation retinopathy may provide useful information regarding pathophysiology and the rationale for the treatment of ischemic and proliferative retinopathies, regardless of the cause. Irvine and co-workers, using a 4 Mev linear accelerator to irradiate the eyes of capuchin monkeys (*Cebus capucinus*), have proposed that vaso-occlusive retinopathy occurs after a latency period of 12 to 24 months.^{8,36} The early retinal vascular abnormalities may progress to intraretinal proliferative retinopathy, ³⁶ with apparent release of a vasoproliferative factor leading to rubeosis iridis. Consequently, vitreous assays may be feasible to monitor biochemical changes after lensectomy and vitrectomy and the

^{*}References 4, 8, 11, 12, 15, 18, 19, 27, 28, 30, 31.

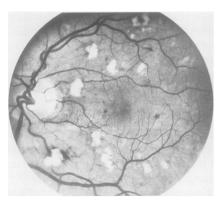

Figure 1.—Fundus photographs of left eye show extensive infarcts of the nerve fiber layer, retinal hemorrhages, and microaneurysms.

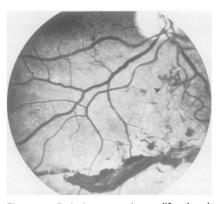

Figure 2.—Retinal neovascular proliferation is shown (arrowhead), with associated hemorrhage.

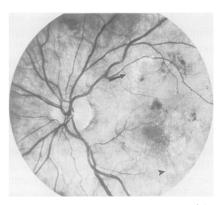

Figure 3.—In radiation retinopathy, atrophy of the macular retinal pigment epithelium occurs (arrow-head) in addition to retinal hemorrhages and hard exudates (arrow).

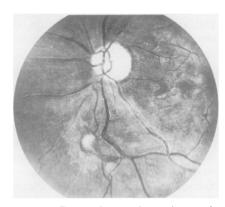

Figure 4.—The eye shows optic atrophy, vascular sheathing, and fibrovascular proliferation.

relationship of those changes to the development of rubeosis iridis. An important goal of such research is the development and use of vasoproliferative inhibitors in human disease, such as diabetes mellitus. This model also allows repeated, longterm ophthalmoscopic observations of retinal ischemia as well as easily retrievable pathologic specimens for correlating fluorescein angiography with light and electron microscopy.

Conclusion

Because radiation is being used with increasing frequency for the treatment of ocular and periorbital diseases, it is reasonable to expect that radiation retinopathy may become a more frequently encountered treatment complication despite refinements of dosage calculation and the delivery of the radiation. Consequently, vision loss from radiation retinopathy also may become more common, highlighting the need for new treatments to retard or prevent sight-threatening radiation retinopathy. Photocoagulation is only an initial step in this effort. Although it may be impossible to eliminate the risk of radiation retinopathy, the vision-threatening sequelae can be reduced by good management of these patients. Health care professionals should know the factors that may potentiate the retinopathic effects of radiation, including increased radiation dosage, increased fraction size, concomitant systemic vascular disease, and the concurrent administration of chemotherapeutic agents. These potentiating factors should be minimized. Furthermore, physicians should inform patients about risks and assure ophthalmologic follow-up as indicated.

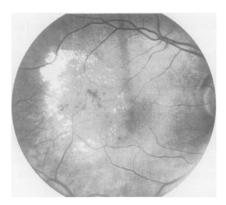

Figure 5.—The macula retinae shows edema with an incomplete ring of hard exudates.

REFERENCES

1. del Regato JA: Milestones in the rapeutic radiology. Front Radiat Ther Oncol 1991; 25:4-9

2. Stallard HB: Radiant energy as (a) a pathogenic and (b) a therapeutic agent in ophthalmic disorders. Br J Ophthalmol 1933; 1:70

Stallard HB: Glioma retina treated by radon seeds. Br Med J 1936; 2:962-964
 Brown GC, Shields JA, Sanborn G, Augsburger JJ, Savino PJ, Schatz NJ:

Radiation retinopathy. Ophthalmology 1982; 89:1494-1501
5. Hayreh SS: Post-radiation retinopathy: A fluorescence fundus angiographic study. Br J Ophthalmol 1970; 54:705-714

6. Wara WM, Irvine AR, Neger RE, Howes EL, Phillips TL: Radiation retinopathy. Int J Radiat Oncol Biol Phys 1979; 5:81-83

7. Bedford MA, Bedotto C, Macfaul PA: Radiation retinopathy after the application of a cobalt plaque. Br J Ophthalmol 1970; 54:505-509

8. Irvine AR, Alvarado JA, Wara WM, Morris BW, Wood IS: Radiation retinopathy: An experimental model for the ischemic-proliferative retinopathies. Trans Am Ophthalmol Soc 1981; 79:103-122

 Kinyoun JL, Kalina RE, Brower SA, Mills RP, Johnson RH: Radiation retinopathy after irradiation for Graves' ophthalmopathy. Arch Ophthalmol 1984; 102:1473-1476

10. Chaudhuri PR, Austin DJ, Rosenthal AR: Treatment of radiation retinopathy. Br J Ophthalmol 1981; 65:623-625

11. Chee PHY: Radiation retinopathy. Am J Ophthalmol 1968; 66:860-865

12. Bagan SM, Hollenhorst RW: Radiation retinopathy after irradiation of intracranial lesions. Am J Ophthalmol 1979; 88:694-697

13. Noble KG, Kupersmith MJ: Retinal vascular remodeling in radiation retinopathy. Br J Ophthalmol 1984; 68:475-478

14. Gass JDM: A fluorescein angiographic study of macular dysfunction secondary to retinal vascular disease. Arch Ophthalmol 1968; 80:606-617

15. Egbert PR, Donaldson SS, Moazed K, Rosenthal AR: Visual results and ocular complications following radiotherapy for retinoblastoma. Arch Ophthalmol 1978; 96:1826-1830

16. Mewis L, Tang RA, Salmonse PC: Radiation retinopathy after 'safe' levels of irradiation (Abstr). Invest Ophthalmol Vis Sci 1982; 22:222

17. Midena E, Segato T, Piermarocchi S, Corti L, Zorat PL, Moro F: Retinopathy following radiation therapy of paranasal sinus and nasopharyngeal carcinoma. Retina 1987; 7:142-147

18. Chan RC, Shukovsky LJ: Effects of irradiation on the eye. Radiology 1976; 120:673-675

19. Shukovsky LJ, Fletcher GH: Retinal and optic nerve complications in a high dose irradiation technique of ethmoid sinus and nasal cavity. Radiology 1972; 104:629-634

20. Jampol LM: Radiation retinopathy [Questions & Answers] JAMA 1980; 256: 2591

21. Nikoskelainen E, Joensuu H: Retinopathy after irradiation for Graves' ophthalmopathy (Letter). Lancet 1989; 2:690-691

22. Miller M, Goldberg S, Bullock J: Radiation retinopathy after standard radiotherapy for thyroid-related ophthalmopathy. Am J Ophthalmol 1991; 112:600-601

23. Harris JR, Levene MB: Visual complications following irradiation for pituitary adenomas and craniopharyngiomas. Radiology 1976; 120:167-171

24. Elsås T, Thorud E, Jetne V, Conradi IS: Retinopathy after low-dose irradiation for an intracranial tumor of the frontal lobe. Acta Ophthalmol (Copenh) 1988; 66:65-68

25. Lopez PF, Sternberg P, Dabbs CK, Vogler WR, Crocker I, Kalin NS: Bone marrow transplant retinopathy. Am J Ophthalmol 1991; 112:635-646

26. Flick JL: Ocular lesions following the atomic bombing of Hiroshima and Nagasaki. Am J Ophthalmol 1948; 31:137-146

27. Chacko DC: Considerations in the diagnosis of radiation injury. JAMA 1981; 245:1255-1258

28. Perres-Taylor M, Brinkley D, Reynolds T: Choroido-retinal damage as a complication of radiotherapy. Acta Radiol (Ther) 1965; 3:431-440

29. De Schryver A, Wachmeister L, Baryd I: Ophthalmologic observations on long-term survivors after radiotherapy for nasopharyngeal tumours. Acta Radiol (Ther) 1971; 10:193-198

30. Howard GM: Ocular effects of radiation and photocoagulation. Arch Ophthalmol 1966; 76:7-11

31. Macfaul PA, Bedford MA: Ocular complications after therapeutic irradiation. Br-J Ophthalmol 1970; 54:237-247

32. Viebohn M, Barricks M, Osterloh M: Synergism between diabetic and radiation retinopathy: Case report and review. Br J Ophthalmol 1991; 75:629-632

33. Cibis PA, Brown DVL: Retinal changes following ionizing radiation. Am J Ophthalmol 1955; 49:84-88

34. Egbert PR, Fajarado LF, Donaldson SS, Moazed K: Posterior ocular abnormalities after irradiation for retinoblastoma: A histopathological study. Br J Ophthalmol 1980; 64:660-665

35. Archer DB, Amoaku WMK, Gardinar TA: Radiation retinopathy-Clinical, histopathological, ultrastructural and experimental correlations. Eye 1991; 5:239-251

36. Irvine RA, Wood IS: Radiation retinopathy as an experimental model for ischemic proliferative retinopathy and rubeosis iridis. Am J Ophthalmol 1987; 103:790-797

 Amoaku WMK, Archer DB: Fluorescein angiographic features, natural course and treatment of radiation retinopathy. Eye 1990; 4(pt 5):657-667

38. Kinyoun JL, Chittum ME, Wells CG: Photocoagulation treatment of radiation retinopathy. Am J Ophthalmol 1988; 105:470-478

39. Engerman RL: Animal models of diabetic retinopathy. Trans Am Acad Ophthalmol Otolaryngol 1976; 81(pt 1):OP710-715

40. Brown GC, Shields JA, Sanborn G, Augsburger JJ, Savino PJ, Schatz NJ: Radiation optic neuropathy. Ophthalmology 1982; 89:1489-1493

41. Kline LB, Kim JY, Ceballos R: Radiation optic neuropathy. Ophthalmology 1985; 92:1118-1126

42. Guy J, Schatz N: Hyperbaric oxygen in the treatment of radiation-induced optic neuropathy. Ophthalmology 1986; 93:1083-1088

* * *

THE OLD ONE AND THE FISH

Laced to her wheelchair, she watches a fish in a tank drift through bands of light. A nurse with tea and cakes points to a cracker she can have. With hooded eyes, the old one glares at the nurse, lifts an elbow stiff as a shield, and takes a brownie rich in butter, chocolate chips and nuts. The eye of the fish, black as death, tilts to her, diamonds on veined hands, silk knotted at her throat. In a froth of gauzy fins the fish rips up a blade of grass, spits a burst of salt and pepper sand, and rams the glass. "Do it!" the old one says. "Do it again!"

> HELEN M. COPELAND© Charlotte, North Carolina