MRI findings in a patient with partial monosomy 10p

Fay Sunada, Francis C Rash, David A Tam

Abstract

Partial monosomy 10p is a rare chromosomal disorder charaterised by frontal bossing, micrognathia, congenital heart defects, vesicoureteral abnormalities, and developmental delay. This is the first report to describe seizures not associated with hypocalcaemia, as well as cortical atrophy and decreased white matter volume on magnetic resonance imaging, in a patient with documented partial monosomy 10p. The neuroradiographic abnormalities found in this patient provide a first step towards understanding the aetiology of the developmental delay and venassociated with this triculomegaly chromosomal abnormality. (7 Med Genet 1998;35:159-161)

Keywords: partial monosomy 10p; MRI findings

Since the initial description of an infant with partial monosomy 10p by Elliott et al in 1970, at least 25 other cases have been published.¹ Frontal bossing, micrognathia, congenital heart defects, vesicoureteral abnormalities, and developmental delay are found in a significant number of patients with this chromosomal abnormality.⁵ Seizures have been reported in a few patients who also exhibited a concomitant hypocalcaemia.⁴ We present a patient with a partial monosomy 10p, who developed seizures without hypocalcaemia, as well as her findings on magnetic resonance imaging (MRI).

Department of **Pediatrics and Clinical** Investigation, Naval Medical Center, San Diego, California, USA F Sunada F C Rash D A Tam

The Uniformed Services University of the Health Sciences Bethesda, Maryland, USA F C Rash D A Tam

Division of Child Neurology, University of California, San Diego, California, USA D A Tam

Correspondence to: Dr Tam, Clinical Investigation Department, Naval Medical Center, 34800 Bob Wilson Drive San Diego, CA 92134-5000, USA.

Received 18 September 1996 Revised version accepted for publication 14 August 1997

Case report

A first born female child was delivered at 33 weeks' gestation to non-consanguineous parents by caesarean section after a pregnancy complicated by prolonged premature rupture of the membranes, oligohydramnios, and breech position. At the time of delivery, she was noted to have mildly dysmorphic features, including micrognathia, downward slanting palpebral fissures, low set, posteriorly rotated ears, two posterior hair whorls, and bilateral syndactyly of her second and third toes. The patient was admitted to the neonatal intensive care unit for one week as a result of her prematurity, and received a three day course of antibiotic therapy and phototherapy for exaggerated physiological hyperbilirubinaemia. Head ultrasound identified a grade I intraventricular haemorrhage on the right. Screening brain stem auditory evoked potentials showed severe, bilateral, sensorineural hearing loss. Chromosomal analysis was performed because of the constellation of dysmorphic features and showed a deletion of the short arm of chromosome 10 (del(10)(pter \rightarrow p13)). The parents' chromosomes were normal.

At 4 months of age, the patient was admitted to the paediatric intensive care unit with Klebsiella pneumoniae urosepsis, acute tubular necrosis, and respiratory failure. During the latter part of her stay in hospital, she exhibited possible seizure activity and an electroencephalogram (EEG) was performed, showing spike discharges in the right central areas. Serum calcium levels were 9.0 mg/dl (normal 8.2-11.7 mg/dl). Since no further clinical seizure activity was observed, no treatment was prescribed at that time. A head CT scan showed benign extra-axial fluid collection. Urinary tract evaluation showed bilateral grade II vesicoureteral reflux, multiple diverticula in the left midureter, and bilateral pyelotubular reflux. Quantitative serum immunoglobulins showed IgA 84.8 mg/dl (normal 78-312), IgM 230 mg/dl (40-345), IgG 1140 mg/dl (639-1349), and IgE 1 IU/ml (1-18). T cell function was not evaluated.

Following discharge, the patient was noted to have poor muscle tone and exhibited delays in gross and fine motor development. She also had delayed speech development. Echocardiogram showed moderate tricuspid regurgitation, mild pulmonary insufficiency, and a patent foramen ovale. At 20 months of age, she was admitted to hospital for Escherichia coli urosepsis. Her height, weight, and head circumference were all at the 10th centile for her chronological age. During her stay in hospital, the patient exhibited activity clinically consistent with seizures. The serum calcium was again normal at 8.2 mg/dl. Although the EEG showed no abnormalities, the patient continued to have recurrent seizure events and valproic acid was empirically started, resulting in the resolution of seizure activity.

The patient underwent magnetic resonance imaging (MRI) of the brain for further evaluation of her seizures, which showed frontal lobe atrophy as a result of decreased white matter volume (fig 1). This was associated with enlargement of the ventricles bilaterally. Furthermore, the left hippocampal gyrus was small and effaced, with resulting dilatation of the left frontal horn. There was no evidence of neuronal migrational abnormalities or other cortical dysplasia.

The patient remained on anticonvulsant therapy and exhibited global developmental delay. She underwent corrective vesicoureteral surgery in order to prevent further episodes of urosepsis.

160

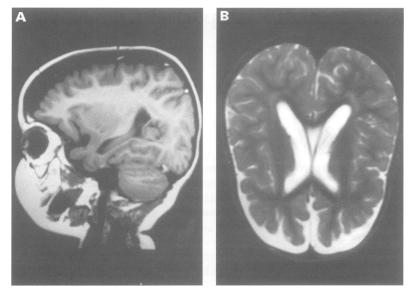

Figure 1 Sagittal T1 weighted (A) and axial T2 weighted (B) MRI shows frontal lobe atrophy as a result of decreased white matter volume.

Discussion

Approximately 25 patients have been reported with a partial deletion of the short arm of chromosome 10.1 3-10 Although the clinical presentation of this chromosomal abnormality is heterogeneous, a pattern of various findings is becoming apparent. Patients with partial monosomy 10p manifest a constellation of findings, including psychomotor and growth retardation, craniofacial anomalies, malformations of the trunk,² and features associated with the DiGeorge anomaly.11 Patients with velocardiofacial syndromes have also been reported to have partial deletions of 10p.12

Greenberg *et al*¹¹ reported a patient with partial deletion of the short arm of chromosome 10 with low serum calcium resulting in seizures.11 This patient was shown to have hypoparathyroidism, as well as abnormalities of T cell subsets. They suggested that some cases of DiGeorge syndrome may be the result of partial monosomy of 10p. Other authors have subsequently reported the DiGeorge syndrome in patients with this chromosomal anomaly.^{12 13}

The patient presented in this report exhibited many of the findings previously described, including micrognathia, downward slanting palpebral fissures, vesicoureteral anomalies, and psychomotor retardation. Her birth weight was appropriate for her gestational age, but she was born seven weeks prematurely. Previous reports have not clearly described abnormalities of gestational age as a finding in patients with partial monosomy 10p.

The patient underwent evaluation as a result of seizure activity. Seizures have been reported in two other patients with deletion of the short arm of chromosome 10.11 However, these patients manifested seizure activity with hypocalcaemia, which has been described in partial monosomy 10p in previous reports.13 Our patient had normal serum calcium when she had seizures and also had abnormalities on EEG. Seizures have been reported with increased frequency in children with other chromosomal abnormalities, including mosaic 5p

tetrasomy, trisomy 17 mosaicism, and 8p23.1 deletion.¹⁴⁻¹⁶ Sgro *et al*¹⁷ studied four patients with 4p- syndrome and observed a stereotypic EEG pattern characterised by centroparietal or parietotemporal sharp waves, high voltage wave with a superimposed spike, and bursts of diffuse spike and waves.¹⁷ The patient presented in this report also had right central spike discharges. As more children with partial monosomy 10p are identified, seizures not resulting from hypocalcaemia may become more recognised as an associated finding.

This is the first reported patient with partial monosomy 10p to have undergone MRI evaluation. Neuropathological studies of three patients with partial monosomy 10p have shown olfactory bulb, cerebellar, or midbrain hypoplasia, as well as ventricular dilatation.^{1 5 6 18} No neuroradiographic studies of patients with chromosome 10p deletions have previously been described. Cortical atrophy, as a result of decreased white matter volume, resulted in ventriculomegaly. Ventriculomegaly has been previously described in several patients following neuropathological studies, but a decrease in white matter volume as a proposed aetiology for this finding is new. This decrease in white matter volume may also play an important role in the neurodevelopmental delay seen in the majority of patients. As more patients with partial monosomy 10p are identified, MRI evaluation may play an increasingly important role in determining the presence of white matter abnormality and resultant cortical atrophy. Furthermore, as MRI is increasingly used as an investigatory tool in cases of developmental delay, the identification of such neuroradiographic findings in patients who manifest other features consistent with 10p- deletion should prompt chromosomal evaluation.

The Chief, Navy Bureau of Medicine and Surgery, Washington, DC, Clinical Investigation Program sponsored this report No 84-16-1968-605, as required by HSETCINST 6000.41A. The views expressed in this article are those of the authors and do not reflect the official policy or position of the Department of the Navy, Department of Defense, nor the United States Government.

- 1 Elliott D, Thomas GH, Condron CJ, et al. C-group chromosome abnormality (?10p-). Occurrence in a child with multiple malformations. Am J Dis Child 1970;119:72-
- 2 Hon E, Chapman C, Gunn TR. Family with partial monosomy 10p and trisomy 10p. Am J Med Genet 1995;56:136-40
- Park JP, McDermet MK, Moeschler JB, Wurster-Hill DH. A case of de novo translocation 7;10 and the duplication 7p, deletion 10p phenotype. Ann Genet 1993;36:217-20.
 Obregon MG, Mingarelli R, Giannotti A, et al. Partial dele-
- Obregon MG, Mingarein K, Onamotri A, et al. 1 artist detection 10p syndrome. Ann Genet 1992;35:101-4.
 Elstner CL, Carey JC, Livingston G, et al. Further delineation of the 10p sydrome. Pediatrics 1984;73:670-5.
 Berger R, Larroche JC, Toubas PL. Deletion of the short arm of chromosome 10. Acta Paediatr Scand 1977;66:659-
- 7 Bourrouillou G, Colombies P, Gallegos D, et al. Monosomie d'une observation avec etude tomodensitometrique. Ann Genet 1981;24:61-4.
- 8 Francke U, Kernahan C, Bradshaw C. Del(10p) autosomal deletion syndrome: clinical, cytologenetic, and gene marker studies. Hum Genet 1975;26:343-51.
- studies. Hum Genet 1975;26:343-51.
 9 Gencik A, Bronniman U, Tobler R. Partial monosomy of chromosome 10 short arms. J Med Genet 1983;20:107-11.
 10 Klep-de-Pater JM, Bijlsma JB, Alekma FMJ. Partial monosomy 10p syndrome. Eur J Pediatr 1981;137:243-6.
 11 Greenberg F, Valdes C, Rosenblatt HM, et al. Hypoparathyroidism and T cell immune defect in a patient with 10p deletion syndrome. J Pediatr 1986;109:489-92.

- Daw S, Taylor C, Kraman M, et al. A common region of 10p deleted in DiGeorge and velocardiofacial syndromes. Nat Genet 1996;13:458-60.
 Schuffenhauer S, Seidel H, Oechsler H, et al. DiGeorge syn-drome and partial monosomy 10p: case report and review. Ann Genet 1995;38:162-7.
 Stanley W, Powell C, Devine G, et al. Mosaic 5p tetrasomy. Am J Med Genet 1993;45:774-6.
 Shaffer L, McCaskill C, Hersh J, et al. A clinical and molecular study of mosaicism for trisomy 17. Hum Genet 1996;97:69-72.

- Pettenati M, Rao N, Johnson C, et al. Molecular cytogenetic analysis of a familial 8p23.1 deletion associated with mini-mal dysmorphic features, seizures, and mild mental retardation. Hum Genet 1992;89:602-6.
 Sgro V, Riva E, Canevini M, et al. 4p(-) syndrome: a chromosomal disorder associated with a particular EEG pattern. Epilepsia 1995;36:1206-14.
 Shokeir MHK, Ray M, Hamerton JL, et al. Deletion of the short arm of chromosome no 10. J Med Genet 1975;12:99-113.
- 113.