

Case Report

Duodenogastric Intussusception in a 14-Week-Old Infant with Donohue Syndrome: Case Study

Corina Ramona Nicolescu , Clara Cremillieux, and Jean-Louis Stephan

Department of Pediatrics, Centre Hospitalier Universitaire, Saint-Etienne, France

Correspondence should be addressed to Corina Ramona Nicolescu; rcnicolescu@yahoo.com

Received 1 August 2023; Revised 24 September 2023; Accepted 6 October 2023; Published 18 October 2023

Academic Editor: Junji Takaya

Copyright © 2023 Corina Ramona Nicolescu et al. This is an open access article distributed under the Creative Commons Attribution License, which permits unrestricted use, distribution, and reproduction in any medium, provided the original work is properly cited.

Donohue syndrome (DS) is a rare recessively inherited disorder characterized by severe insulin resistance caused by genetic defects affecting the insulin receptor. The classical clinical characteristics include severe intrauterine growth restriction, craniofacial dysmorphic features, body and skin features, and soft tissue overgrowth. Postnatal growth retardation, cardiac, gastrointestinal, and renal complications, and infection susceptibility develop within the first few months of life, leading to a short life expectancy (<2 years). The classical metabolic abnormalities vary from fasting hypoglycemia to postprandial hyperglycemia with severe hyperinsulinemia. We present the case of a 14-week-old infant with DS who developed cardiac, renal, hepatic, pancreatic, and gastrointestinal features, all of them previously reported in infants with DS. The gastrointestinal features started during the first week of life and included abdominal distension, feeding difficulties, intermittent vomiting, and two episodes of intestinal obstruction. The diagnosis of duodenogastric intussusception was made, and this previously unreported complication tragically resulted in mortality. We discuss how basic mechanisms of cross-talk between insulin and insulin-growth factor 1 receptors could be linked to hyperinsulinemia and its associated comorbidities.

1. Introduction

Donohue syndrome (DS) is the most severe manifestation of insulin resistance (IR) and is caused by homozygous or compound heterozygous mutations in the insulin receptor (INSR) gene.

The neonatal clinical phenotype includes intrauterine growth restriction (IUGR), morphological aberrations, fasting hypoglycemia, postprandial hyperglycemia, hyperinsulinemia, and initial resistance to ketosis [1]. Postnatal growth retardation, cardiac, gastrointestinal, and renal complications, and infection susceptibility develop within the first few months of life.

Ovarian enlargement and juvenile granulosa cell tumors may be associated.

The prognosis is poor, with cardiac, gastrointestinal, and infectious morbidity and high mortality during the first years of life.

The main biochemical features are defined by abnormal glucose homeostasis, with hypoglycemia, postprandial hyperglycemia, and severe hyperinsulinemia, and are present soon after birth.

The most common pharmacological approach for overcoming tissue insulin resistance is the use of recombinant human insulin-like growth factor 1 (IGF₁), although the complexity of its various tissue effects remains only partially understood.

We report the case of a 14-week-old infant with DS and rapid development of classical cardiac, renal, hepatic, and pancreatic complications. The gastrointestinal involvement presented initially as feeding difficulties, intermittent vomiting, and abdominal distension without organomegaly and worsened rapidly, culminating in a fatal duodenogastric intussusception, confirmed by radiological and histopathology studies.

With this report, we would like to raise awareness of the possibility of early severe gastrointestinal dysmotility in infants with DS.

2. Case Report

We describe the case of a male newborn, fifth child of a consanguineous Caucasian couple (first cousins), born at 31 weeks of gestation, weighing 950 g ($\ll -3$ SD), and measuring 43 cm (-1 SD).

Severe intrauterine growth retardation was evident throughout pregnancy, and at birth, the newborn appeared markedly emaciated, with no subcutaneous fat, muscular hypotrophy, and dysmorphic features: elfin face, low-set ears, broad nasal tip, thick lips with broad mouth, macroglossia, generalized hypertrichosis, small thorax, distended abdomen without hepatosplenomegaly, and macrogenitosomia. Acanthosis nigricans was absent.

On the first day of life, the infant had hyperglycemia (12 mmol/L) with very high random insulin (932 mU/L) and C peptide (3.46 nmol/L) levels. Complementary endocrine findings included low levels of insulin growth factor 1 (IGF₁) (12 μ g/L) and insulin growth factor-binding protein 3 (IGFBP₃) (0.35 mg/L) with a normal growth hormone level (26 mU/L) and an undetectable leptin level (<1 ng/mL). Echocardiography indicated a 3 mm ductus arteriosus with no other morphological abnormalities.

The constellation of intrauterine growth restriction, distinctive clinical features, and disrupted glucose homeostasis strongly suggested the diagnosis of Donohue syndrome (DS).

The patient's parents provided informed consent for molecular genetic analysis, which confirmed the diagnosis of DS through the detection of the homozygous variant c.1106T > A in exon 4 of the insulin receptor gene. This variant results in an amino acid substitution of Ile369 with Asn (I369N) within the insulin-binding domain. Both parents were heterozygous carriers of this missense variant, which was not previously reported.

To manage the disrupted glucose homeostasis, continuous subcutaneous administration of recombinant human IGF₁ (rhIGF₁) was initiated at 15 days of life with a progressively adjusted dosage from 60 to 500 μ g/kg/day, resulting in improved glycemic control (glucose level between 4 and 10 mmol/L) without hypoglycemia, normalized IGF₁ and IFGBP₃, and unchanged insulin levels.

The echocardiography follow-up revealed severe left ventricular hypertrophy at the age of 14 days and global myocardial hypertrophy at 11 weeks of age, with interventricular septal thickness at diastole of 8 mm, left ventricular outflow tract obstruction, and ventricular ejection fraction at 37%. Treatment with a β -blocker (propranolol) was proposed, but not immediately initiated.

Renal dysfunction developed at 2 weeks, with progressive array of electrolyte disturbances including hyponatremia, hypokalemia, hypophosphatemia, hypomagnesemia, hypercalciuria, and proteinuria. At 11 weeks, ultrasonography revealed nephrocalcinosis without renal hypertrophy.

Since birth, the neonate presented feeding difficulties, nonbilious vomiting, and unexplained abdominal distension.

At the age of 10 days, the neonate developed blood emesis with exacerbation of the abdominal distension, without hepatomegaly. The hepatic profile revealed elevated transaminase levels, prolonged prothrombin time, low serum albumin concentrations, and elevated total and conjugated bilirubin levels. Pancreatic exocrine dysfunction was suspected based on lipase levels and fecal elastase levels, although a confirmatory examination was not conducted (Table 1).

The baby was initially fed by parenteral and then enteral nutrition (by nasogastric tube), with an adequate caloric intake (130 kcal/kg/d) and low weight progression.

At 11 weeks of age, the infant had a new episode of acute abdominal distension with vomiting. Radiological evaluation revealed significant gastric distension on plain film radiography and duodenogastric intussusception on ultrasonography (Figure 1). Upper endoscopy confirmed the duodenogastric intussusception (Figure 2) and revealed a hypertrophic, pale, and edematous gastric mucosa with enlarged folds. Attempt to reduce intussusception by endoscopy was unsuccessful. Histological examination revealed an unremarkable duodenal mucosa with diffuse thickening of the antral gastric mucosa, crypt hypertrophy, and lymphoplasmacytic infiltration. Immunohistochemical analysis was negative for *Helicobacter pylori* and *Cytomegalovirus* infections.

To overcome the partial gastric outlet obstruction and optimize the enteral feeding, gastrostomy and gastrojejunal tubes were placed, but there was little or no clinical improvement. Surgery was discussed, but due to fragile cardiac condition of the infant, temporizing surgical management was considered.

The infant's clinical evolution did not improve, and he required increasing supplemental oxygen and developed more frequent episodes of tachyarrhythmia and hypertension. Continuous positive airway pressure support was provided.

At the age of 14 weeks, the infant's clinical status deteriorated, with severe abdominal distension and incoercible vomiting, suggestive of new episode of intestinal intussusception with associated cardiopulmonary distress, ultimately leading to death. Autopsy was not performed (parental decision).

3. Discussion

Our patient presented with common clinical and biological features of DS. Facial, skin, and bodily features, overgrowth of soft tissues, and organ dysfunction (renal, hepatic, pancreatic, and gastrointestinal) were present at birth or developed early during the neonatal period. His initial biological picture was also classic, with severe hyperinsulinemia, postprandial hyperglycemia, and low growth hormone level.

We hypothesized that the variant c.1106T > A in exon 4 of the insulin receptor gene, found in our patient and his

TABLE 1: Patient's clinical and biochemical evolution.

Age	Clinical features	Laboratory data	Normal values
At birth	Intrauterine growth retardation	Glycemia 12	3.9–7 mmol/L
1 week	<i>Morphological characteristics</i> Elfin face, low-set ears, broad nasal tip, and thick lips with broad mouth Hypertelorism Emaciation with adipose tissue and muscular hypotrophy Organomegaly (tongue and external genitalia) Distended abdomen Small chest No acanthosis nigricans	Insulin 972 C peptide 3.46 IGF ₁ 12 IGFBP ₃ 0.35 GH 26 Leptin <1	2–13 mU/L 0.37–1.47 nmol/L 18–156 µg/L 0.7–1.4 mg/L <17 mU/L 2.45–8 ng/mL
	<i>Gastrointestinal and nutritional findings</i> Poor weight gain Hepatic dysfunction Pancreatic deficiency Feeding difficulties Hematemesis Progressive abdominal distension <i>Renal findings</i> Electrolyte abnormalities Nephrocalcinosis <i>Cardiac findings</i> Severe left ventricular Hypertrophy	ALT 172 AST 232 Total bilirubin 105 Conjugated bilirubin 34 Prothrombin time 17 (51%) Albumin 24 Lipase 14 Fecal elastase 132 Na 132 K 2.7 Mg 0.55 Proteinuria 67 Urinary Ca/Cr ratio 0.5	<50 IU/L 10–50 IU/L <17.8 µmol/L <3.4 µmol/L 12–13 s 29–44 g/L 151–238 U/L >200 µg/g 135–145 mmol/L 3–5.4 mmol/L 0.66–1.07 mmol/L 0 mg/dL 0.33
11 weeks	<i>Gastrointestinal findings</i> First episode of intestinal obstruction Duodenogastric intussusception <i>Cardiac findings</i> Obstructive hypertrophy <i>Neurological findings</i> Moderate axial hypotonia	Glycemia between 4 and 10 No hypoglycemia	
14 weeks	Second episode of intestinal obstruction with cardio-respiratory distress and death	Glycemia 5	

IGF₁ = insulin-like growth factor 1, IGFBP₃ = insulin-like growth factor-binding protein 3, GH = growth hormone, ALT = alanine transaminase, AST = aspartate transaminase, Ca = calcium, and Cr = creatinine.

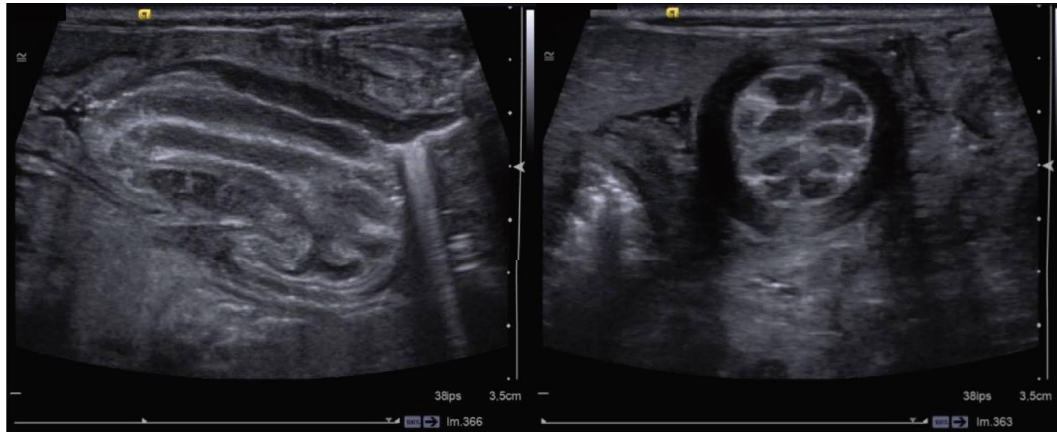

FIGURE 1: Longitudinal and transverse ultrasound views of the pylorus displaying intussusception.



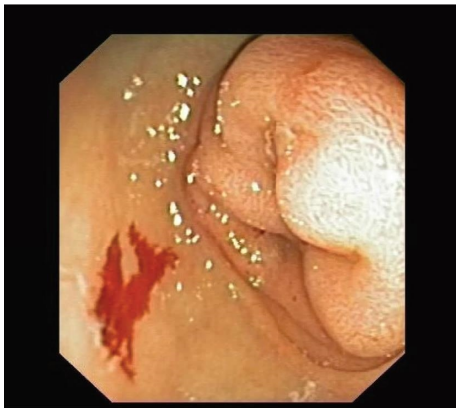

FIGURE 2: Duodenogastric intussusception on endoscopy.

parents, likely alters insulin-binding kinetics, although this has not yet been demonstrated. Several analytical criteria support the pathogenic nature of this variant, including its absence in the general population (gnomAD) and bioinformatics prediction indicating potential pathogenicity.

Hypertrophic cardiomyopathy [2], renal enlargement and dysfunction (electrolyte abnormalities) [3, 4], genital enlargement with biochemical abnormalities [5, 6], and gastrointestinal functional features [7, 8] were previously reported in children with DS.

Gastrointestinal picture of DS includes intrauterine growth restriction, poor postnatal weight gain, and abdominal distension. Recently, additional digestive manifestations, such as intrinsic gastrointestinal dysmotility, hepatic dysfunction, and pancreatic exocrine insufficiency, were reported [8].

Our patient's gastrointestinal features and evolution, including early feeding difficulties, repeated vomiting of unclear cause, and progressive to permanent abdominal distension with 2 episodes of exacerbation (acutely distended abdomen with massive vomiting), culminated in the diagnosis of duodenogastric intussusception (ultrasound and endoscopic diagnosis). This entity was not previously reported in patients with DS, and its clinical, radiological,

and histological characteristics, as found in our patient, could add important insights into the complex gastrointestinal picture of DS. Ultrasonography remains a valuable imaging study option for gastrointestinal emergency diagnosis in infants [9, 10].

The severity of this gastrointestinal complication in the context of rapid progressive hypertrophic cardiomyopathy with associated compromised hemodynamic stability contributed to fatal evolution of our patient.

DS is an extremely rare form of insulin resistance in the pediatric population, and the main pathophysiological mechanism of this glucose homeostasis abnormality is a result of genetic defects in the INSR.

Insulin and IGF₁ act via structurally and functionally similar tyrosine kinase receptors and have similar physiological effects on vital metabolic activities and developmental processes (cellular growth, proliferation, differentiation, apoptosis, and survival) [11, 12]. Receptors' structural and functional homology may become significant only at supraphysiological concentrations of insulin and IGF₁.

The molecular anomalies of the INSR, the insulin mimetic on the IGF₁ receptors (IGF₁R) leading to their pathological hyperactivation, and IGF₁R tissue expression contribute to the phenotypic and biological aberrations in DS.

IGF₁R is lowly expressed in insulin-responsive tissues, such as adipocytes [13], which contributes to reduced subcutaneous fat in DS.

IGF₁R is expressed in the cardiac tissue, and hyperinsulinemia-mediated IGF₁R signaling is implicated in cardiomyocyte hypertrophy [14].

IGF₁ is involved in the tubular handling of sodium, water, calcium, and phosphate and regulates tubular gluconeogenesis [3]. Insulin signaling through the IGF₁R may contribute to renal enlargement and electrolyte imbalance observed in patients with DS.

The insulin/IGF₁ system is vital for mammalian sexual development and reproduction [15]. In DS, the overactivation of this system results in genital enlargement and biochemical abnormalities (elevated estradiol and testosterone levels).

Activation of the IGF₁R by insulin, along with low circulating growth hormone levels, may serve as a protective mechanism against ketoacidosis in patients with DS [1].

The gastrointestinal tract is the primary target of IGF₁ action, which stimulates the proliferation of intestinal epithelial and muscle cells [16]. In mice, IGF₁ overexpression has been shown to lead to a normal gastrointestinal epithelium, but an expanded submucosa with hyperplastic and hypertrophic muscularis propria [17].

Did our patient's tragic evolution (duodenogastric mucosal intussusception in the context of severe myocardial hypertrophy) reflect the natural progression of DS or was related to rhIGF₁ treatment?

rhIGF₁ therapy appears to improve glycemic control in most patients with DS, although there are theoretical concerns that rhIGF₁ may worsen DS complications. Clinical data on the pharmacological effects of rhIGF₁ (beneficial or deleterious) on hypertrophic cardiomyopathy development and progression in DS patients are limited. Additionally, abdominal distension was present in almost all reported DS cases, and the infants not treated with rhIGF₁ died [18, 19]. Possible mechanisms involve IGF₁ and insulin signal transduction inhibiting apoptosis and stimulating cellular proliferation and carcinogenesis [20].

4. Conclusion

Our observation sheds light on the complex phenotypic features of DS patients, with particular attention to the gastrointestinal manifestations. Although less prevalent and less diagnosed, they display significant variability in clinical presentation and severity and influence the patient survival. Accumulating clinical evidence may eventually lead to earlier diagnosis of DS gastrointestinal dysfunction and timely and appropriate intervention.

Data Availability

The data used to support the findings of this case report are included within the article.

Conflicts of Interest

The authors declare that they have no conflicts of interest.

Acknowledgments

We would like to express our sincere gratitude to our patient's parents. We would also like to thank the Neonatal Intensive Care Unit for their professional devotion in treating this child. Open-access funding was enabled and organized by COUPERIN CY23.

References

- [1] A. L. Ogilvy-Stuart, M. A. Soos, S. J. Hands, M. Y. Anthony, D. B. Dunger, and S. O'Rahilly, "Hypoglycemia and resistance to ketoacidosis in a subject without functional insulin receptors," *Journal of Clinical Endocrinology and Metabolism*, vol. 86, no. 7, pp. 3319–3326, 2001.
- [2] J. U. M. Termote, J. M. Breur, and M. A. de Vroede, "Hypertrophic cardiomyopathy in Donohue syndrome," *Cardiology in the Young*, vol. 26, no. 4, pp. 815–818, 2016.
- [3] A. Simpkin, E. Cochran, F. Cameron et al., "Insulin receptor and the kidney: nephrocalcinosis in patients with recessive *INSR* mutations," *Nephron Physiology*, vol. 128, no. 4, pp. 55–61, 2014.
- [4] C. Musso, E. Cochran, S. A. Moran et al., "Clinical course of genetic diseases of the insulin receptor (type A and Rabson-Mendenhall syndromes): a 30-year prospective," *Medicine*, vol. 83, no. 4, pp. 209–222, 2004.
- [5] D. R. Weber, D. E. Stanescu, R. Semple, C. Holland, and S. N. Magge, "Continuous subcutaneous IGF-1 therapy via insulin pump in a patient with Donohue syndrome," *Journal of Pediatric Endocrinology & Metabolism: Journal of Pediatric Endocrinology & Metabolism*, vol. 27, no. 12, pp. 1237–1241, 2014.
- [6] M. Brisigotti, G. Fabbretti, F. Pesce et al., "Congenital bilateral juvenile granulosa cell tumor of the ovary in leprechaunism: a case report," *Fetal and Pediatric Pathology*, vol. 13, no. 5, pp. 549–558, 1993.
- [7] Y. Kawashima, R. Nishimura, A. Utsunomiya et al., "Leprechaunism (Donohue syndrome): a case bearing novel compound heterozygous mutations in the insulin receptor gene," *Endocrine Journal*, vol. 60, no. 1, pp. 107–112, 2013.
- [8] E. Kostopoulou, P. Shah, N. Ahmad, R. Semple, and K. Hussain, "Gastrointestinal dysmotility and pancreatic insufficiency in 2 siblings with Donohue syndrome," *Pediatric Diabetes*, vol. 18, no. 8, pp. 839–843, 2017.
- [9] G. Choi, B. Je, and Y. J. Kim, "Gastrointestinal emergency in neonates and infants: a pictorial essay," *Korean Journal of Radiology*, vol. 23, no. 1, pp. 124–138, 2022.
- [10] E. A. Edwards, N. Pigg, J. Courtier, M. A. Zapala, J. D. MacKenzie, and A. S. Phelps, "Intussusception: past, present and future," *Pediatric Radiology*, vol. 47, no. 9, pp. 1101–1108, 2017.
- [11] C. Alarcon, A. V. Morales, B. Pimentel, J. Serna, and F. de Pablo, "(Pro) insulin and insulin-like growth factor I complementary expression and roles in early development," *Comparative Biochemistry and Physiology Part B: Biochemistry and Molecular Biology*, vol. 121, no. 1, pp. 13–17, 1998.
- [12] E. Rinderknecht and R. E. Humbel, "The amino acid sequence of human insulin-like growth factor I and its structural homology with proinsulin," *Journal of Biological Chemistry*, vol. 253, no. 8, pp. 2769–2776, 1978.
- [13] J. Boucher, S. Softic, A. El Ouaamari et al., "Differential roles of insulin and IGF-1 receptors in adipose tissue development and function," *Diabetes*, vol. 65, no. 8, pp. 2201–2213, 2016.
- [14] K. M. Pires, M. Buffolo, C. Schaaf et al., "Activation of IGF-1 Receptors and Akt signaling by systemic hyperinsulinemia contributes to cardiac hypertrophy but does not regulate cardiac autophagy in obese diabetic mice," *Journal of Molecular and Cellular Cardiology*, vol. 113, pp. 39–50, 2017.
- [15] N. Shiomi-Sugaya, K. Komatsu, J. W. Wang, M. Yamashita, F. Kikkawa, and A. Iwase, "Regulation of secondary follicle growth by theca cells and insulin-like growth factor 1," *Journal of Reproduction and Development*, vol. 61, no. 3, pp. 161–168, 2015.
- [16] S. Freier, M. Eran, C. Reinus et al., "Relative expression and localization of the insulin-like growth factor system components in the fetal, child and adult intestine," *Journal of Pediatric Gastroenterology and Nutrition*, vol. 40, no. 2, pp. 202–209, 2005.

- [17] J. Wang, W. Niu, Y. Nikiforov et al., "Targeted overexpression of IGF-I evokes distinct patterns of organ remodeling in smooth muscle cell tissue beds of transgenic mice," *Journal of Clinical Investigation*, vol. 100, no. 6, pp. 1425–1439, 1997.
- [18] Y. Nijim, Y. Awni, A. Adawi, and A. Bowirrat, "Classic case report of Donohue syndrome (leprechaunism; OMIM *246200): the impact of consanguineous mating," *Medicine*, vol. 95, no. 6, Article ID e2710, 2016.
- [19] O. Azzabi, H. Jilani, I. Rejeb et al., "Arg924X homozygous mutation in insulin receptor gene in a Tunisian patient with Donohue syndrome," *Journal of Pediatric Endocrinology & Metabolism: Journal of Pediatric Endocrinology & Metabolism*, vol. 29, pp. 753–756, 2016.
- [20] H. J. Kwon, M. I. Park, S. J. Park et al., "Insulin resistance is associated with early gastric cancer: a prospective multicenter case control study," *Gut and Liver*, vol. 13, no. 2, pp. 154–160, 2019.