

TO THE EDITOR:

Inflammatory reactions mimic residual or recurrent lymphoma on [¹⁸F]FDG-PET/CT after CD19-directed CAR T-cell therapy

Janneke W. de Boer,^{1,*} Elise R. A. Pennings,^{2-5,*} Ankie Kleinjan,⁶ Jaap A. van Doesum,¹ Anne M. Spanjaart,²⁻⁴ Pim G. N. J. Mutsaers,⁷ Margot Jak,⁸ Marjolein W. M. van der Poel,⁹ Maria T. Kuipers,^{3,10} Judit A. Adam,^{3,11} Arjan Diepstra,¹² Lianne Koens,¹³ Suzanne van Dorp,¹⁴ Joost S. P. Vermaat,¹⁵ Anne G. H. Niezink,¹⁶ Marie José Kersten,^{2-4,†} and Tom van Meerten^{1,†}

¹Department of Hematology, University Medical Center Groningen, Groningen, The Netherlands; ²Department of Hematology, Amsterdam UMC location University of Amsterdam, Amsterdam, The Netherlands; ³Cancer Center Amsterdam, Amsterdam, The Netherlands; ⁴LYMMCARE (Lymphoma and Myeloma Center Amsterdam), Amsterdam, The Netherlands; ⁵Erasmus School of Health Policy and Management, Erasmus University Rotterdam, Rotterdam, The Netherlands; ⁶Department of Internal Medicine, Rivierenland Hospital, Tiel, The Netherlands; ⁷Department of Hematology, Erasmus MC Cancer Institute, University Medical Center Rotterdam, Rotterdam, The Netherlands; ⁸Department of Hematology, University Medical Center Utrecht, Utrecht, The Netherlands; ⁹Department of Internal Medicine, Division of Hematology, GROW school for Oncology and Developmental Biology, Maastricht University Medical Center, Maastricht, The Netherlands; ¹⁰Department of Hematology, Amsterdam UMC location Vrije Universiteit Amsterdam, Amsterdam, The Netherlands; ¹¹Department of Radiology and Nuclear Medicine, Amsterdam UMC location University of Amsterdam, Amsterdam, The Netherlands; ¹²Department of Pathology and Medical Biology, University of Groningen, University Medical Center Groningen, Groningen, The Netherlands; ¹³Department of Pathology, Cancer Center Amsterdam, Amsterdam UMC location University of Amsterdam, Amsterdam, The Netherlands; ¹⁴Department of Hematology, Radboud University Medical Center, Nijmegen, The Netherlands; ¹⁵Department of Hematology, Leiden University Medical Center, Leiden, The Netherlands; and ¹⁶Department of Radiation Oncology, University Medical Center Groningen, Groningen, The Netherlands.

Chimeric antigen receptor T-cell (CAR-T) therapy, an immunotherapy in which T cells are genetically modified to target tumor surface antigen(s), transformed the treatment landscape in hemato-oncology, with durable responses in ~50% of the patients with relapsed or refractory large B-cell lymphoma (LBCL) and mantle cell lymphoma (MCL).¹⁻⁴

2-Deoxy-2-[¹⁸F]fluoro-D-glucose–positron emission tomography and computed tomography ([¹⁸F]FDG-PET/CT) imaging is routinely used for staging and response evaluation in patients with aggressive lymphoma. The Lugano classification, including the Deauville score (a 5-point scale to grade the intensity of [¹⁸F]FDG uptake), is used for imaging assessment in these patients.⁵⁻⁷

It is known that within the field of immunotherapy, adequate determination of treatment outcome can be challenging because of abnormalities on [¹⁸F]FDG-PET/CT caused by active inflammation, resulting in phenomena such as pseudoprogression and sarcoid-like reactions (SLRs).⁸⁻¹⁰ This study reports on 2 types of inflammatory reactions (IRs) mimicking residual/recurrent lymphoma on [¹⁸F]FDG-PET/CT after CD19-directed CAR-T therapy.

Based on clinical, radiological, and pathological findings among patients treated with CD19-directed CAR-Ts, 2 IRs, an SLR and a histiocytic reaction (HR), were identified by experts of the Dutch CAR-T tumorboard, a platform for nationwide referral, eligibility assessment, and data collection for CAR-T therapy for adult patients with LBCL. Based on the literature, SLR was defined as mostly symmetric bilateral hilar and mediastinal lymphadenopathy and/or lymphadenopathy in other regions with increased [¹⁸F]FDG uptake and, in a biopsy specimen, noncaseating epithelioid cell granulomatous inflammation without evidence of lymphoma.¹¹⁻¹³ HR was defined as increased [¹⁸F]FDG uptake at the original tumor localization early (ie, ±1 month) after CAR-T infusion, with sheets of (foamy) histiocytes and necrotic lymphoma cells in the biopsy specimen.

We included adult patients with LBCL and MCL treated with CD19-directed CAR-Ts (axicabtagene ciloleucel [axi-cel], tisagenlecleucel, lisocabtagene maraleucel, and brexucabtagene autoleucel [brexu-cel]) from November 2016 to June 2022 in The Netherlands, either in a clinical trial

Submitted 8 May 2023; accepted 18 August 2023; prepublished online on *Blood Advances* First Edition 28 August 2023. <https://doi.org/10.1182/bloodadvances.2023010665>.

*J.W.d.B. and E.R.A.P. are joint first authors.

†M.J.K. and T.v.M. are joint last authors.

Data are available on request from the corresponding author, Tom van Meerten (t.van.meerten@umcg.nl).

© 2023 by The American Society of Hematology. Licensed under [Creative Commons Attribution-NonCommercial-NoDerivatives 4.0 International \(CC BY-NC-ND 4.0\)](https://creativecommons.org/licenses/by-nc-nd/4.0/), permitting only noncommercial, nonderivative use with attribution. All other rights reserved.

Table 1. Clinical characteristics of patients with 2 distinct IRs after CD19-directed CAR-T therapy, split based on biopsy confirmation

	SLR			HR		
	Total (n = 11*)	Confirmed by biopsy (n = 5*)	Not confirmed by biopsy (n = 6*)	Total (n = 9*)	Confirmed by biopsy (n = 3)	Not confirmed by biopsy (n = 6*)
Median age†, y (range)	61 (35-73)	61 (35-73)	61 (46-72)	58 (47-66)	52 (47-66)	59 (54-66)
Male sex†, n (%)	7 (64)	2 (40)	5 (83)	7 (78)	2 (67)	5 (83)
Histological subtype†, n (%)						
DLBCL	8 (73)	4 (80)	4 (67)	6 (67)	1 (33)	5 (83)
tFL	2 (18)	1 (20)	1 (17)	3 (33)	2 (67)	1 (17)
MCL	1 (9)	–	1 (17)	–	–	–
Ann Arbor stage†, n (%)						
I-II	1 (10)	–	1 (17)	2 (22)	1 (33)	1 (17)
III-IV	10 (90)	5 (100)	5 (83)	7 (78)	2 (67)	5 (83)
Prior lines of systemic therapy†, n (%)						
1	2 (18)	2 (40)	–	1 (11)	–	1 (17)
2	7 (64)	3 (60)	4 (67)	6 (67)	2 (67)	4 (67)
≥3	2 (18)	–	2 (33)	2 (18)	1 (33)	1 (17)
Prior stem cell transplantation†, n (%)						
No	8 (73)	4 (80)	4 (67)	9 (100)	3 (100)	6 (100)
Auto-SCT	3 (27)	1 (20)	2 (33)	–	–	–
Allo-SCT	–	–	–	–	–	–
Bridging strategy, n (%)						
No bridging	6 (55)	5 (100)	1 (17)	4 (44)	1 (3)	3 (50)
Systemic therapy	2 (18)	–	2 (33)	–	–	–
RT	1 (9)	–	1 (17)	5 (56)	2 (67)	3 (50)
Best response to CAR-T therapy, n (%)						
CMR	10 (90)	5 (100)	5 (83)	7 (78)	3 (100)	4 (67)
PMR	1 (10)	–	1 (17)	2 (22)	–	2 (33)
Response to CAR-T therapy at last assessment, n (%)						
CMR	9 (82)	5 (100)	4 (67)	6 (67)	2 (67)	4 (67)
PMR	1 (9)	–	1 (17)	2 (22)	–	2 (33)
PD	1 (9)	–	1 (17)	1 (11)	1 (33)	–
Median follow-up from the onset of IR (d), median (range)	755 (133-1558)	1140 (949-1558)	530 (133-755)	550 (180-1397)	584 (383-1126)	396.5 (180-1397)
Time between CAR-T infusion and onset of IR (d), median (range)	116 (–259 to 548)	184 (–259 to 268)	70.5 (–105 to 548)	28 (21-31)	28 (28-29)	28 (21-31)

allo-SCT, allogeneic stem cell transplantation; auto-SCT, autologous stem cell transplantation; CMR, complete metabolic response; CRP, C-reactive protein; DLBCL, diffuse large B-cell lymphoma; LDH, lactate dehydrogenase; PD, progressive disease; PMR, partial metabolic response; RT, radiotherapy; tFL, transformed follicular lymphoma.

*Two patients experienced both an HR and an SLR simultaneously; thus, a total 20 IRs were observed in 18 patients.

†At screening for CAR-T therapy.

Table 1 (continued)

	SLR			HR		
	Total (n = 11*)	Confirmed by biopsy (n = 5*)	Not confirmed by biopsy (n = 6*)	Total (n = 9*)	Confirmed by biopsy (n = 3)	Not confirmed by biopsy (n = 6*)
Time between IR onset and resolution (d), median (range)	190 (13-585)	459 (187-494)	181 (13-585)	141 (102-427)	284 (141-427)	102 (–)
Ongoing, n (%)	3 (27)	2 (40)	1 (17)	6 (67)	1 (33)	5 (83)
Duration if ongoing (d), median (range)	989 (402-1321)	1155 (989-1321)	402 (–)	285.5 (85-1035)	329 (–)	242 (85-1035)
Any B symptoms reported at the time of onset of IR						
Yes, n (%)	0 (0)	0 (0)	0 (0)	0 (0)	0 (0)	0 (0)
Missing, n (%)	1 (9)	1 (20)	–	0 (0)	–	–
LDH levels at the time of onset of IR, n (%)						
≤ULN	5 (45)	3 (60)	2 (33)	6 (67)	1 (33)	5 (83)
>ULN	3 (27)	–	3 (50)	3 (33)	2 (67)	1 (17)
>2 × ULN	–	–	–	–	–	–
Missing, n (%)	3 (27)	2 (40)	1 (17)	–	–	–
CRP at time of onset of IR, median (range)	3.3 (1.1-7)	2.5 (1.7-3.3)	4.5 (1.1-7)	1.5 (0.3-53)	0.9 (0.7-43)	2 (0.3-53)
Missing, n (%)	6 (55)	3 (60)	3 (50)	1 (11)	–	1 (17)
IR in irradiated field if patient received RT, yes, n (%)	–	–	–	5 (100)	2 (100)	3 (100)

allo-SCT, allogeneic stem cell transplantation; auto-SCT, autologous stem cell transplantation; CMR, complete metabolic response; CRP, C-reactive protein; DLBCL, diffuse large B-cell lymphoma; LDH, lactate dehydrogenase; PD, progressive disease; PMR, partial metabolic response; RT, radiotherapy; tFL, transformed follicular lymphoma.

*Two patients experienced both an HR and an SLR simultaneously; thus, a total 20 IRs were observed in 18 patients.

†At screening for CAR-T therapy.

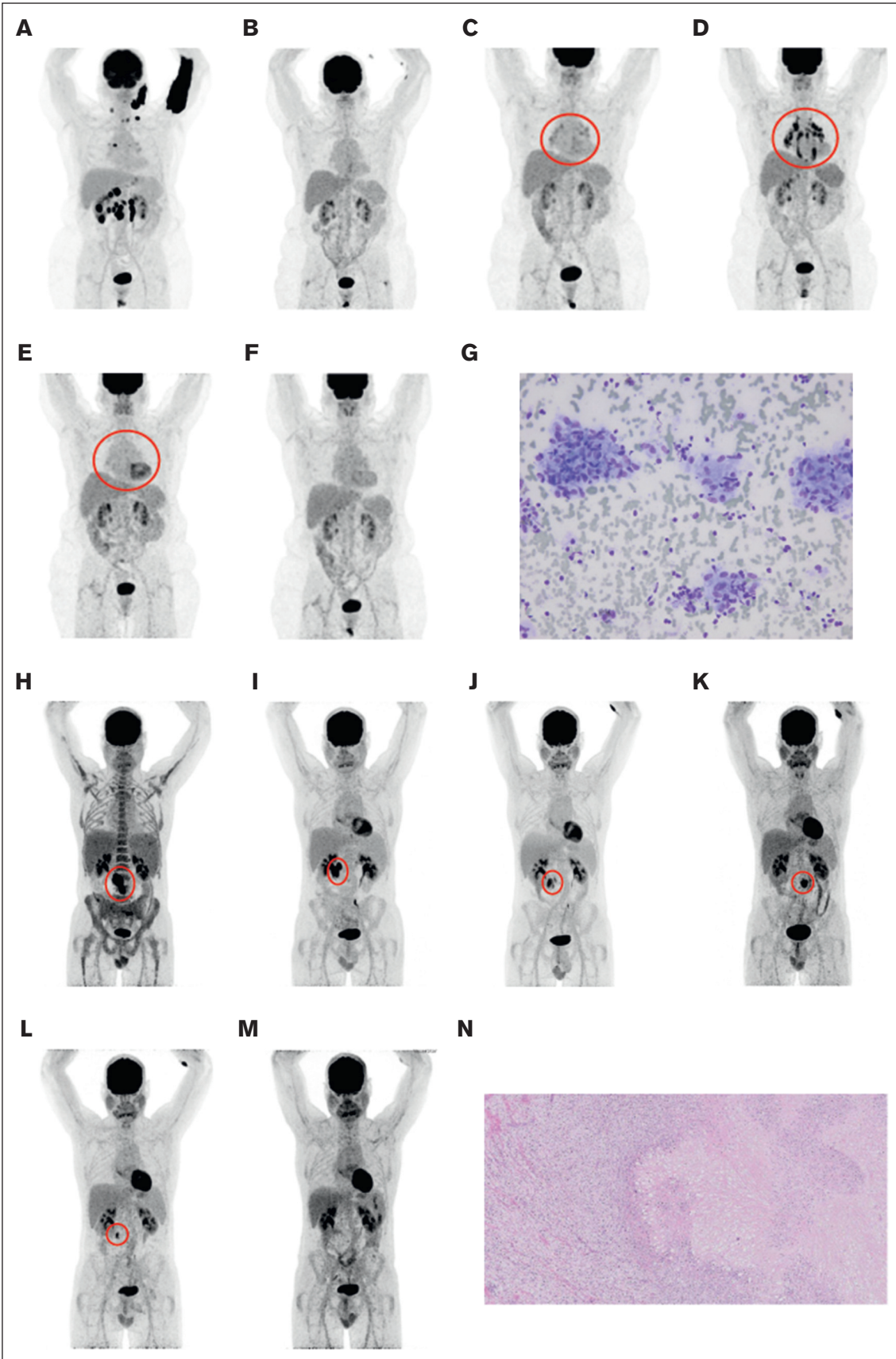

Figure 1.

(NCT02348216, NCT03391466, NCT02601313, NCT02445248, NCT0357089, NCT03484702, and NCT03575351) or as a standard of care, with [¹⁸F]FDG-PET/CT abnormalities suspected for an SLR or HR at routine response evaluation(s) after CAR-T therapy. [¹⁸F]FDG-PET/CT abnormalities were defined as increased [¹⁸F]FDG uptake without evidence of residual/recurrent lymphoma, either biopsy proven or after a “wait-and-see” strategy, when biopsy was unfeasible. Only patients with ≥3 months of follow-up, including ≥1 [¹⁸F]FDG-PET/CT scan(s), after the onset of [¹⁸F]FDG-PET/CT abnormalities suspected of a SLR or HR were included. An incidence could be estimated using the nationwide registry of patients treated with commercially available CAR-Ts and the total number of patients treated in the aforementioned clinical trials in The Netherlands. Ethical approval was obtained. Data were retrospectively collected by reviewing medical records with a cutoff date of 31 January 2023. Care was provided according to study protocols or institutional guidelines. More specifically, [¹⁸F]FDG-PET/CTs were performed at ~1, 3, 6, and 12 months after CAR-T infusion, and additional scans were performed according to study protocol or institutional guidelines. The study was performed in accordance with the Declaration of Helsinki.

Of the 236 patients treated with CD19-directed CAR-Ts (axi-cel: n = 200, brexu-cel: n = 12, lisocabtagene maraleucel: n = 11, and tisagenlecleucel: n = 13), 18 (7.6%) were identified with abnormalities suspected for an SLR or HR on routine [¹⁸F]FDG-PET/CT (median age, 60.5 years; range, 35-73 years). Most patients were diagnosed with diffuse LBCL, followed by transformed follicular lymphoma and MCL; 50% of these patients (n = 9) received bridging therapy before CAR-T therapy (radiotherapy: n = 5, and systemic therapy: n = 4). The best overall response rate was 100% (complete response rate: 89% [n = 16]). All patients were asymptomatic at onset of the IR. No clinical signs of disease progression, such as B symptoms, clinical lymphadenopathy, or >2× upper limit of normal lactate dehydrogenase levels, were present. Median follow-up from the onset of the IR was 657.5 days (range, 133-1558 days). Two patients experienced both an SLR and HR, resulting in a total of 20 IRs observed. Eleven patients were suspected to have an SLR (axi-cel: n = 10, and brexu-cel: n = 1), and 9 patients were suspected to have an HR (axi-cel: n = 9; Table 1). No additional treatment was given for the IRs. Estimated incidences of

SLRs and HRs in patients treated with CAR-Ts were 4.7% and 3.8%, respectively, whereas a total of 116 patients (49.2%; 116 of 236) had progressive disease after CAR-T therapy.

In 11 of 18 patients, an SLR was suspected using the aforementioned definition. A representative case is shown in Figure 1A-F. Of these 11 patients, biopsy was performed in 5 and showed non-caseating epithelioid cell granulomatous inflammation without evidence of lymphoma or pathogens such as *Mycobacterium tuberculosis*, fungus, or yeast (Figure 1G). The median time to onset was 116 days (range, -259 to 548 days) from CAR-T infusion. In retrospect, SLR was already existent before CAR-T infusion in 2 patients but became more evident after CAR-T therapy. The SLR resolved in 8 of 11 patients, with a median time to resolution of 190 days (range, 13-585 days). In 3 patients, the SLR was still ongoing, with a median duration of 989 days (range, 402-1321 days).

Using the aforementioned definition of HR, 9 of 18 patients were suspected of having this IR. A representative case is shown in Figure 1H-M. Histopathological examination, performed in 3 of 9 patients, showed sheets of (foamy) histiocytic cells with necrotic lymphoma cells and without granulomatous processes (Figure 1N). HRs occurred early after CAR-T infusion (median time to onset: 28 days; range, 21-31 days). In 3 of 9 patients, the HR resolved with a median time to resolution of 141 days (range, 102-427 days). In the other 6 patients, the HR was still ongoing, with a median duration of 285.5 days (range, 85-1035 days). All HRs were located in the irradiated field if patients received radiotherapy as bridging strategy (n = 5).

We describe cases of SLR and HR occurring at different time points after CAR-T therapy, illustrating that after CAR-T therapy also, similar to other immunotherapies, IRs can mimic residual/recurrent disease on [¹⁸F]FDG-PET/CT.¹¹

Cases of SLRs are extensively described in literature in non-Hodgkin lymphoma at diagnosis, after systemic treatment or stem cell transplantation, and in solid cancers after treatment with immune checkpoint inhibitors.^{12,14-16} However, the exact pathophysiological mechanism is still unknown. The association of an interferon-γ-producing T helper 17 (Th17) T-cell subset with the occurrence of sarcoidosis after immune checkpoint inhibitors led to

Figure 1. Representative case of an SLR and an HR. A 66-year-old patient diagnosed with transformed follicular lymphoma, with an SLR after CAR-T therapy. No therapy was given during the bridging phase. (A) [¹⁸F]FDG-PET/CT maximum intensity projection (MIP) overview before CAR-T infusion shows widespread localizations of lymphoma and extravasation of contrast. The [¹⁸F]FDG-PET/CT at 1 (B), 3, and 6 months after infusion showed disappearance or normalization in size and metabolic activity of the previously described lymphoma localizations, consistent with a metabolic complete response. (C) The routine [¹⁸F]FDG-PET/CT 9 months after infusion revealed new symmetric bilateral hilar and mediastinal lymphadenopathy with increased [¹⁸F]FDG uptake, without suspicion of recurrent disease at the other original localizations. Biopsy of 1 of the [¹⁸F]FDG-avid lymph nodes revealed nonnecrotic granulomatous changes, so follow-up was chosen. (D) On the [¹⁸F]FDG-PET/CT 12 months after infusion, the hilar and mediastinal lymphadenopathy persisted and the intensity increased. Again, biopsy of [¹⁸F]FDG-avid lymph nodes was performed, which again showed tissue with reactive changes consisting of nonnecrotic granulomas. Tuberculosis was ruled out via polymerase chain reaction and culture. Because our patient was doing fine and the radiological pattern and pathology findings were consistent with an SLR, we considered this the working diagnosis, and no treatment was administered. Fifteen (E), 18, and 24 (F) months after infusion of CAR-Ts, lymphadenopathy spontaneously disappeared. To date, this patient is in remission of lymphoma. (G) Histopathological results from [¹⁸F]FDG-avid lymph nodes after CAR-T infusion showed reactive changes consisting of nonnecrotic granulomas, without evidence of lymphoma (Giemsa stain, scale 200x). (H) A 47-year-old patient diagnosed with DLBCL stage IV with a HR after CAR-T therapy. [¹⁸F]FDG-PET/CT MIP overview at screening for CAR-T therapy shows a movable mesenteric lymphoma lesion. (I) Partial regression of the lesion after radiotherapy during the bridging phase. (J) At response evaluation, 28 days after infusion, a region with high [¹⁸F]FDG uptake is visible at original tumor localization. (K) Compared with [¹⁸F]FDG-PET/CT at 28 days after infusion, the residual high [¹⁸F]FDG uptake region increased. A biopsy was performed, and histopathological examination showed an HR with no lymphoma. (L) Partial regression of [¹⁸F]FDG uptake at the 9-month evaluation. (M) Complete regression of the HR 12 months after CAR-T infusion. (N) Histopathological results from the biopsy at 3 months showed a necrotic center of lymphoma cells surrounded by sheets of foamy histiocytes (Hematoxylin and eosin staining, scale 50x).

the hypothesis that (re)activation of CD4 Th1 cells could lead to macrophage activation, aggregation, and, thereby, induction of granuloma formation.^{11,17} Recently, this hypothesis was supported by the presence of interferon- γ -producing Th17 T-cell subset cells in a case of SLR after anti-B-cell maturation antigen CAR-T therapy for multiple myeloma.¹⁸ However, the reaction of the host to released tumor antigens after treatment is also proposed as an underlying mechanism.¹¹

Concerning HR, it has been described that histiocytic infiltration can cause increased [¹⁸F]FDG uptake.¹⁰ The accumulation of necrotic lymphoma cells probably triggers this infiltration. Furthermore, Kuhn et al have shown that a subgroup of patients who received radiotherapy as bridging strategy with high [¹⁸F]FDG uptake (Deauville score of 4) in the irradiated field on [¹⁸F]FDG-PET/CT early after CAR-T therapy only had a 10% risk of progressive disease at 6 months compared with 46% in the other patients with Deauville score-4 [¹⁸F]FDG uptake.¹⁹ Similarly, we also found a low relapse rate in patients with increased [¹⁸F]FDG uptake in the irradiated field, after receiving radiotherapy as bridging strategy (n = 5).

Moreover, pseudoprogression, a well-known IR after immunotherapy, has been described early after CAR-T infusion (4-21 days) and is associated with a favorable outcome. In contrast to HR, pseudoprogression is characterized by initial tumor enlargement due to immune cell infiltration before decreasing tumor burden.²⁰⁻²⁴

In 2016, an adjusted version of the Lugano classification to account for pseudoprogression and tumor flare in the context of immunotherapies was published: the Lymphoma Response to Immunomodulatory Therapy Criteria.²⁵ Further adjustment of the Lugano criteria, taking into account SLRs and HRs as well, could enhance the identification of IRs after CAR-T.

A limitation of our study is that cases were identified using expert opinion instead of extensive medical record/imaging review of all patients treated with CAR-T therapy in The Netherlands; therefore, the number of IRs could have been underestimated.

In conclusion, our findings highlight that SLRs and HRs can occur after CAR-T therapy and should be considered as potential causes of [¹⁸F]FDG uptake. This emphasizes the importance of histological proof of suspected residual/recurrent lymphoma, when feasible, to prevent potential misclassification of response and unnecessary treatment. This is particularly important, given the growing indications for CAR-T therapy use, probably resulting in a higher incidence of [¹⁸F]FDG uptake because of IRs.

Acknowledgments: The authors thank all patients and their informal caregivers, the CAR-T treatment teams with special attention to the clinical trial offices, the Dutch CAR-T tumorboard, and all the referring centers.

E.R.A.P. is supported by the Innovative Medicines Initiative 2 Joint Undertaking (grant agreement no. 116026), T2EVOLVE. This joint undertaking receives support from the European Union's Horizon 2020 Research and Innovation program and the European Federation of Pharmaceutical Industries and Associations. J.W.d.B. is supported by a partnership of UMCG-Siemens for building future of health (PUSH 2020).

Contribution: E.R.A.P. and J.W.d.B. designed and performed research, analyzed data, and wrote the manuscript; A.K., A.M.S., J.A.v.D., P.G.N.J.M., M.J., M.W.M.v.d.P., M.T.K., J.A.A., A.D., L.K.,

S.v.D., and J.S.P.V. contributed to data collection and edited and approved the final manuscript; A.G.H.N. contributed to data collection and interpretation and edited and approved the final manuscript; and M.J.K. and T.v.M. designed the research, contributed to data collection and interpretation, and edited and approved the final manuscript.

Conflict-of-interest disclosure: P.G.N.J.M. received research funding from AstraZeneca and served on the advisory board of GlaxoSmithKline. M.J. received honoraria from Kite/Gilead and Bristol Myers Squibb/Celgene; serves in an advisory role for Janssen; and received research funding from Novartis. M.W.M.v.d.P. received honoraria from Kite/Gilead and Takeda. A.D. received research funding from Takeda. A.G.H.N. discloses conflicts of interest all outside the submitted work with IBA, Philips, Mirada, RaySearch, Siemens, Elekta, Leonie, and Genentech. M.J.K. received honoraria from Bristol Myers Squibb, Celgene, Kite/Gilead, Miltenyi Biotech, Adicet Bio, Novartis, and Roche; received research funding from Kite/Gilead, Roche, Takeda, and Celgene; has an advisory role in Bristol Myers Squibb, Celgene, Kite/Gilead, Miltenyi Biotech, Adicet Bio, Novartis, and Roche; and received travel support from Kite/Gilead, Miltenyi Biotech, Novartis, and Roche. T.v.M. received research funding from Kite/Gilead, Celgene/Bristol Myers Squibb, Genentech, and Siemens, and has served on advisory boards of Kite/Gilead, Celgene/Bristol Myers Squibb, Jansen, and Lilly. The remaining authors declare no competing financial interests.

ORCID profiles: J.W.d.B., 0000-0002-0221-1835; E.R.A.P., 0000-0001-7674-2148; J.A.v.D., 0000-0003-0214-3219; P.G.N.J.M., 0000-0002-3924-8578; M.J., 0000-0001-8092-3566; M.T.K., 0000-0003-4327-2316; J.A.A., 0000-0001-8899-8087; A.D., 0000-0001-9239-1050; J.S.P.V., 0000-0002-1628-6256; M.J.K., 0000-0002-8904-3802; T.v.M., 0000-0002-5581-6950.

Correspondence: Tom van Meerten, Department of Hematology, University Medical Center Groningen, PO Box 30.001, Hanzeplein 1, 9700 RB Groningen, The Netherlands; email: t.van.meerten@umcg.nl.

References

1. Locke FL, Ghobadi A, Jacobson CA, et al. Long-term safety and activity of axicabtagene ciloleucel in refractory large B-cell lymphoma (ZUMA-1): a single-arm, multicentre, phase 1-2 trial. *Lancet Oncol*. 2019;20(1):31-42.
2. Abramson JS, Palomba ML, Gordon LI, et al. Lisocabtagene maraleucel for patients with relapsed or refractory large B-cell lymphomas (TRANSCEND NHL 001): a multicentre seamless design study. *Lancet*. 2020;396(10254):839-852.
3. Schuster SJ, Bishop MR, Tam CS, et al; JULIET Investigators. Tisagenlecleucel in adult relapsed or refractory diffuse large B-cell lymphoma. *N Engl J Med*. 2019;380(1):45-56.
4. Wang M, Munoz J, Goy A, et al. KTE-X19 CAR T-cell therapy in relapsed or refractory mantle-cell lymphoma. *N Engl J Med*. 2020; 382(14):1331-1342.
5. Ruff A, Ballard HJ, Pantel AR, et al. ¹⁸F-fluorodeoxyglucose positron emission tomography/computed tomography following chimeric antigen receptor T-cell therapy in large B-cell lymphoma. *Mol Imaging Biol*. 2021;23(6):818-826.
6. Barrington SF, Mikhael NG, Kostakoglu L, et al. Role of imaging in the staging and response assessment of lymphoma: consensus of the

International Conference on Malignant Lymphomas Imaging Working Group. *J Clin Oncol*. 2014;32(27):3048-3058.

7. Cheson BD, Fisher RI, Barrington SF, et al. Recommendations for initial evaluation, staging, and response assessment of Hodgkin and non-Hodgkin lymphoma: the Lugano classification. *J Clin Oncol*. 2014;32(27):3059-3068.
8. Wolchok JD, Hoos A, O'Day S, et al. Guidelines for the evaluation of immune therapy activity in solid tumors: immune-related response criteria. *Clin Cancer Res*. 2009;15(23):7412-7420.
9. Lee AJ, Kim KW, Cho YC, et al. Incidence of immune-mediated pseudoprogression of lymphoma treated with immune checkpoint inhibitors: systematic review and meta-analysis. *J Clin Med*. 2021; 10(11):2257.
10. Pilkington P, Lopci E, Adam JA, Kobe C, Goffin K, Herrmann K. FDG-PET/CT variants and pitfalls in haematological malignancies. *Semin Nucl Med*. 2021;51(6):554-571.
11. Paydas S. Sarcoid-like reaction in cases treated by checkpoint inhibitors. *Med Oncol*. 2021;38(3):29.
12. Winkelmann M, Rejeski K, Subklewe M, et al. Sarcoid-like reaction in non-Hodgkin's lymphoma—a diagnostic challenge for Deauville scoring on ¹⁸F-FDG PET/CT imaging. *Diagnostics*. 2021;11(6):1009.
13. Ravaglia C, Gurioli C, Casoni GL, et al. Sarcoid-like lesion is a frequent benign cause of lymphadenopathy in neoplastic patients. *Eur Respir J*. 2013;41(3):754-755.
14. Dal Lago L, Sarrand J, Woff E, Awada A, Vouche M, Pepersack T. Sarcoidosis versus lymphoma? *Eur J Case Rep Intern Med*. 2021; 8(3):002250.
15. Boltezar L, Zagar I, Novakovic BJ. Granulomatosis after autologous stem cell transplantation in non Hodgkin lymphoma - experience of single institution and a review of literature. *Radiol Oncol*. 2016;50(4):355-359.
16. El Jammal T, Pavic M, Gerfaud-Valentin M, Jamilloux Y, Sève P. Sarcoidosis and cancer: a complex relationship. *Front Med*. 2020;7:594118.
17. Ramstein J, Broos CE, Simpson LJ, et al. IFN- γ -producing T-helper 17.1 cells are increased in sarcoidosis and are more prevalent than T-helper type 1 cells. *Am J Respir Crit Care Med*. 2016;193(11): 1281-1291.
18. Leipold AM, Werner RA, Düll J, et al. Th17.1 cell driven sarcoidosis-like inflammation after anti-BCMA CAR T cells in multiple myeloma. *Leukemia*. 2023;37(3):650-658.
19. Kuhn A, Roddie C, Kirkwood AA, et al. Early FDG-PET response predicts CAR-T failure in large B-cell lymphoma. *Blood Adv*. 2022; 6(1):321-326.
20. Huang J, Rong L, Wang E, Fang Y. Pseudoprogression of extramedullary disease in relapsed acute lymphoblastic leukemia after CAR T-cell therapy. *Immunotherapy*. 2021;13(1):5-10.
21. Danylesko I, Shouval R, Shem-Tov N, et al. Immune imitation of tumor progression after anti-CD19 chimeric antigen receptor T cells treatment in aggressive B-cell lymphoma. *Bone Marrow Transplant*. 2021;56(5):1134-1143.
22. Cohen D, Beyar-Katz O, Even-Sapir E, Perry C. Lymphoma pseudoprogression observed on [¹⁸F]FDG PET-CT scan 15 days after CAR-T infusion. *Eur J Nucl Med Mol Imaging*. 2022;49(7): 2447-2449.
23. Wang J, Hu Y, Yang S, et al. Role of fluorodeoxyglucose positron emission tomography/computed tomography in predicting the adverse effects of chimeric antigen receptor T cell therapy in patients with non-Hodgkin lymphoma. *Biol Blood Marrow Transplant*. 2019;25(6): 1092-1098.
24. Sortais C, Cordeil S, Bourbon E, et al. Flare-up phenomenon or pseudoprogression after CAR T-cell infusion in non-Hodgkin aggressive lymphomas. *Leuk Lymphoma*. 2023;64(3):707-711.
25. Cheson BD, Ansell S, Schwartz L, et al. Refinement of the Lugano classification lymphoma response criteria in the era of immunomodulatory therapy. *Blood*. 2016;128(21): 2489-2496.