1548 Letters to the Editor

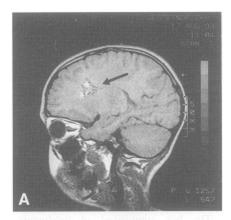

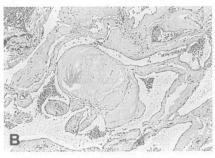

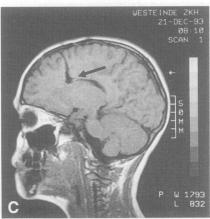

(A) Typical aspect of cavernous angioma in the head of the caudate nucleus (MRI image, SE TR 520/TE 25, after intravenous contrast). (B) Cavernous angioma with anastomosing vascular channels, with fibrotic walls and organised thrombus (centre). There is no preexisting brain tissue between the vessels (haematoxylin-eosin, originally × 100). (C) Control MRI after removal of the cavernous angioma, showing a postoperative defect.

become symptomatic between the ages of 20 and 40 years.

The natural history of sporadic cavernous angiomas is not well known. Two retrospective review studies of presumed cavernous angiomas, detected by MRI, showed that the most frequent presenting symptoms were seizure with 1.5% per person/year exposure, and haemorrhage, with estimated annual bleeding risks of 0.8%, and 0.25% per person/year respectively.5 6 The risk of recurrent appreciable bleeding in CVMs that presented with haemorrhage is generally suggested to be larger, perhaps comparable with that in classic arteriovenous malformations, and may prove fatal. In children Scott et al recommend surgery if the lesion is safely accessible, is currently symptomatic, or shows evidence of having bled in the past.4

Results of operation in previously reported cases of CVMs in the basal ganglia presenting with (progressive) hemiparesis, however, have generally been poor.2 Stereotactic localisation with CT guidance and microsurgical techniques have facilitated surgery in deep paraventricular or basal ganglia lesions, offering now a better perspective in these cases. This is the second case report describing effective surgical management in resolving a movement disorder due to a cavernous angioma of the basal ganglia, without complications. This indication for removal of a CVM should be considered in subsequent cases.

W F M ARTS Westeinde Hospital, The Hague, The Netherlands, Department of Neurology A KLOET Department of Neurosurgery P H HOOGLAND PH HOUGHAND

Department of Radiology
S G VAN DUINEN

University Hospital, Leiden, The Netherlands,

Department of Pathology

Correspondence to: Dr H A Carpay, Westeinde Hospital, Department of Neurology, PO Box 432, 2501 CK The Hague, The Netherlands.

- 1 Wilson CB. Cryptic vascular malformations. In: Selman W, Alexander E, Barrow D, et al, eds. Clinical neurosurgery. Vol 38. Baltimore: Williams and Wilkins, 1992:
- 2 Lorenzana L, Cabezudo JM, Porras LF, et al. Focal dystonia secondary to cavernous angioma of the basal ganglia: case report and review of the literature. Neurosurgery 1992;31:1108-12.
- 1992;31:1108-12.
  3 Pozzati E, Padovani R, Morrone B, et al.
  Cerebral cavernous angiomas in children.
  J Neurosurg 1980;53:826-32.
  4 Scott RM, Barnes P, Kupsky W, Adelman LS.
  Cavernous angiomas of the central nervous system in children. J Neurosurg 1992;76: 38-46.
- 5 Robinson JR, Awad IA, Little JR. Natural history of the cavernous angioma. J Neurosurg 1991;75:709-14.
- Curling OD, Kelly DL, Elster AD, et al. An analysis of the natural history of cavernous angiomas. J Neurosurg 1991;75:702-8.

# **MATTERS ARISING**

#### The nature of apraxia in corticobasal degeneration

We read with interest the report by Leiguarda et al1 about the nature of apraxia in corticobasal degeneration. The authors concluded that ideomotor apraxia is the most frequent type of apraxia in corticobasal degeneration. We disagree with them about the conclusion, and would like to comment on apraxia in corticobasal degeneration.

We have experienced four patients with

corticobasal degeneration, two of whom were reported elsewhere.2 These four patients presented consistently with asymmetric limb-kinetic apraxia, but with neither ideomotor apraxia nor ideational apraxia. Unlike ideomotor apraxia and ideational apraxia limb-kinetic apraxia is defined as a breakdown of previously skillful movements, manifested by difficulty in making fine finger movements.34 These four patients also had difficulty in making gestures and using objects on the side of the greater clumsiness. Such apraxic disorders could not be considered ideomotor apraxia or ideational apraxia, because limb-kinetic apraxia can cause clumsiness in all praxic acts on the side contralateral to the lesion.4

The discrepancy between the report of Leiguarda et al and ours may partly be due to the heterogeneity of corticobasal degeneration or varieties of duration of the illness. On the other hand, the following possibilities may account for the differences. Firstly, as mentioned, limb-kinetic apraxia might induce a disorder of symbolic action, which mimicked ideomotor apraxia, leading to the authors' conclusion. Secondly, limb-kinetic apraxia and ideomotor apraxia might coexist. Limb-kinetic apraxia usually occurs on the side contralateral to the lesion, whereas ideomotor apraxia occurs bilaterally. Thus it is possible, as reported by Leiguarda et al, that only ideomotor apraxia is detectable on the side of least clumsiness.

Regarding the underlying mechanism of corticobasal degeneration, apraxia in Leiguarda et al attributed ideomotor apraxia to dysfunction of the supplementary motor area. However, the role of the supplementary motor area in motor acts still remains controversial. The supplementary motor area may play an important part, as well as the motor cortex, in execution of complex finger movements and may not work as a supramotor centre.5 It seems likely that the apraxic disorders arise from another cortical lesion. Neuropathological studies have shown that the sensorimotor cortex is predominantly involved in corticobasal degeneration.67 With SPECT, we showed that cerebral blood flow was mainly decreased in the unilateral perirolandic cortices in all four patients. The perirolandic cortical hypoperfusion could account for contralateral limb-kinetic apraxia, as a lesion in the sensorimotor cortex induces limb-kinetic apraxia on the contralateral side.4 We therefore consider that limb-kinetic apraxia is the most frequent type of apraxia in corticobasal degeneration, even if ideomotor apraxia or ideational apraxia may exist.

B OKUDA

B OKUDA H TACHIBANA Fifth Department of Internal Medicine, Hyogo College of Medicine, Nishinomiya 663, Japan

Correspondence to: Dr B Okuda.

- Leiguarda R, Lees AJ, Merello M, Starkstein S, Marsden CD. The nature of apraxia in corticobasal degeneration. J Neurol Neurosurg Psychiatry 1994;57:455-9.
   Okuda B, Tachibana H, Kawabata K, Takeda M, Sugita M. Slowly progressive limb-kinetic apraxia with a decrease in unilateral cerebral blood flow. Acta Neurol Scand 1992; 86:76-81 86:76-81.
- 3 Yamadori A. Palpatory apraxia. Eur Neurol 1982;21:277-83.
   4 Heilman KM, Gonzales Rothi LJ. Apraxia. In: Heilman KM, Valenstein E, eds. Clinical Neuropsychology. New York: Oxford University Press, 1985:131-50.

Matters arising 1549

- 5 Shibasaki H, Sadato N, Lyshkow H, et al. Both primary motor cortex and supplementary motor area play an important role in complex finger movement. Brain 1993;116:1387-98.
- 6 Gibb WRG, Luthert PJ, Marsden CD. Corticobasal degeneration. *Brain* 1989;112:
- 1171-92.
  Riley DE, Lang AE, Lewis A, et al. Cortical-basal ganglionic degeneration. Neurology 1990;40:1203-12.

Leiguarda et al reply:

We appreciate Okuda and Tachibana's comments about our paper on apraxia in corticobasal degeneration1 because they enable us to clarify the status of limb-kinetic apraxia, a point which is particularly relevant for the clinical interpretation of the apractic disorders in patients with corticobasal degeneration.

Limb or melokinetic apraxia (originally called "innervatory apraxia" by Kleist2) was considered by Liepmann to be a form of limb apraxia due to the loss of "kinaesthetic-innervatory engrams" secondary to "sensorimotor" damage.<sup>3</sup> The disorder is characterised by clumsiness in the performance of fine motor acts by the hand contralateral to the hemispheric damage. All types of movements including gestures, regardless of whether the patient creates or imitates them, become "uncouth, clumsy, inexpert, and preceded by fruitless attempts which only bring the wrong muscles into play."4

The status of limb-kinetic apraxia has been debated5 for over three decades. Most authors have refused to consider symptoms connected with limb-kinetic apraxia as apractic.6 Geschwind disregarded it completely7 and Rothi et al failed to include limb-kinetic apraxia in their neuropsychological model of limb praxis.8 Brain concluded that it is simply a partial symptom of pyramidal tract lesion,9 a view also shared by Ajuriaguerra and Tissot,10 Hecaen and Rondot,6 and Mesulam.11 De Renzi in particular contends that "limb-kinetic apraxia has never been described with sufficient accuracy to be distinguishable from a mild form of paresis and to gain acceptance by neurologists."12 In support, monkeys with lesions restricted to the corticospinal tract show similar errors.13

This may be an extreme view of limbkinetic apraxia. Lipmann's definition of apraxia may be summarised as a deficit in the performance of purposeful skilled movements, in the absence of elementary motor (weakness, akinesia, abnormal posture, or tone) or sensory deficits, or of impaired comprehension or memory.3 The disruption of movement seen in lesions of the corticospinal pathway, or as seen in Parkinson's disease, can seldom be fully explained by weakness, akinaesia, abnormal posture, or tone. There is additional breakdown of the movement pattern or formula-Liepmann's innervatory engram-that suggests a higher motor disorder or apraxia. This is exactly what is seen to a pronounced degree in corticobasal degeneration, particularly in the initially affected limb. To this extent we agree with Okuda and Tachibana.

We deliberately employed standardised tests for ideomotor and ideational apraxia, however, and concentrated on the less affected limb. We did not explore the contentious topic of limb-kinetic apraxia, because it is such an uncertain area.

Nevertheless, we agree that patients with corticobasal degeneration characteristically exhibit a higher order motor deficit in their more affected limb, which we would be happy to call limb-kinetic apraxia if others would allow the term! Our study also shows that many patients with corticobasal degeneration likewise fail tests for ideomotor apraxia, a failure that we do not think can be explained by limb-kinetic apraxia alone. R LEIGUARDA

M MERELLO S STARKSTEIN Raúl Carrea Institute of Neurological Research, FLENI, Buenos Aires, Argentina A I LEES C D MARSDEN Institute of Neurology, National Hospital for Neurology, and Neurosurgery, Queen Square London, UK

- 1 Leiguarda R, Lees AJ, Merello M, Starkstein S, Marsden CD. The nature of apraxia in corticobasal degeneration. J Neurol
- corticobasal degeneration. J Neurol Neurosurg Psychiatry 1994;57:455-9. 2 Kleist K. Korticale (innervatorische). Apraxie. Jarbuch für Psychiatrie und Neurologie 1907; 28:46-112.
- 3 Liepmann H. Apraxie. Ergebnis gesamte Medizin 1920;1:516-43.
- 4 Faglioli P, Basso A. Historical perspectives on neuroanatomical correlates of limb apraxia. In Roy EA, Ed. Neuropsychological studies of apraxia and related disorders. Amsterdam: North-Holland, 1985;3-44.
- 5 Okuda B, Tachibana H, Kawabata K, Takeda M, Sugita M. Slowly progressive limb-kinetic apraxia with a decrease in unilateral cerebral blood flow. Acta Neurol Scand 1992;
- 86:76-81.
  Hecaen H, Rondot P. Apraxia as a disorder of a system of signs. In Roy EA, Ed. Neuropsychological studies of apraxia and related disorders. Amsterdam: North-Holland, 1985:75-98.
- 1985:75-98.
  7 Geschwind N. The apraxias: neural mechanism of disorders of learned movement.

  American Scientist 1976;63:188-195.
  8 Rothi LJG, Ochipa C, Heilman KM. A cognitive neuropsychological model of limb praxis.

  Cognitive neuropsychology 1991;8: 443-58.
  9 Brain R Spaceh disorder in the company of th
- 9 Brain R. Speech disorders. London:

- Brain R. Speech disorders. London: Butterworths, 1965.
   Ajuriaguerra J, Tissot R. The apraxias. In: Vinken PJ, Bruyn GW, eds. Handbook of clinical neurology. Vol 4. Amsterdam: North Holland, 1969:48-66.
   Mesulam MM. Principles of behavioral neurology. Philadelphia: FA Davis Co, 1985.
   De Renzi E. Apraxia. In: Boller F, Grafman J, eds. Handbook of neuropsychology. Vol 2. Amsterdam: Elsevier Science Publishers, 1989:245-63.
   Laurence DG. Kuypers HGIM. The function-
- 13 Laurence DG, Kuypers HGJM. The functional organization of the motor system in the monkey. I the effects of bilateral pyramidal lesions. Brain 1968;91:1-14.

#### Transient epileptic amnesia-a clinical update and a reformulation

In relation to the interesting article by Kapur<sup>1</sup> on transient epileptic amnesia, I would like to remind your readers of some of the published work related to such find-Thus experimental studies, using either intracarotid sodium amylobarbitone or electrical stimulation for diagnostic purposes on epileptic patients, have shown associations between the temporal lobe of the hemisphere dominant for speech and both memory and consciousness.23 It is important to keep this in mind when discussing the anatomical and pathophysiological basis of amnesic phenomena, transient or otherwise.

EA SERAFETINIDES

1 Kapur N. Transient epileptic amnesia: a clini-

Kapur N. Transient epileptic amnesia: a clinical update and a reformulation. J Neurol Neurosurg Psychiatry 1993;56:1184-90.
 Serafetinides EA, Hoare RD, Driver MV. Intracarotid sodium amytobarbitone and cerebral dominance for speech and consciousness. Brain 1965;88:107-30.
 Serafetinides EA, Walter RD, Cherlow DG. Amnestic confusional phenomena, hippocampal stimulation and laterality factors, In: Isaacson RL, Pribram KH, eds. The Hippocampus Vol 2. New York: Plenum Press, 1975:363-75.

### **NOTICE**

The winter meeting of the British Neuropsychiatric Association will take place in the Conference Theatre London Zoo, on 20 January 1995. The subject will be the neuropsychiatry of vascular disease. For further information please contact Sue Garrett, Administrative Assistant BNPA, 17 Clocktower Mews, London N1 7VV, UK. Telephone/fax 071-226 5949.

## **BOOK REVIEWS**

All titles reviewed here are available from the BMJ Bookshop, PO Box 295, London WC1H 9TE. Prices include postage in the United Kingdom and for members of the British Forces Overseas, but overseas customers should add £2 per item for postage and packing. Payment can be made by cheque in sterling drawn on a United Kingdom bank, or by credit card (Mastercard, Visa or American Express) stating card number, expiratory date, and your full name.

Manual of Psychiatric Emergencies (third edition). Edited by STEVEN E HYMAN and GEORGE E TESAR. Publisher: Churchill Livingstone, Edinburgh 1993. (Pp 354; £21.95.) ISBN 316387282.

When the Editor sent this little book to me for review my first response was "Oh dear, another psychiatric vade-mecum". Other texts about psychiatric emergencies suggest that authors often have difficulty finding enough to say about psychiatric emergencies, with the result that what emerges is a short textbook of psychiatry rather than a text more precisely focused upon emergencies. That can only be done from the perspective of a casualty officer. That is exactly what these authors have achieved by compiling the views of some thirty contributors most of whom, one suspects, have had significant experience of being on-call in a busy modern general hospital.

The initial section is a series of contributions providing practical and explicit guidance about the assessment of different problems; presenting The Emergency Psychiatric Evaluation, with special emphasis upon neuropsychiatric evaluation, Crisis, The Suicidal Patient, the Violent Patient, Acute Grief and Disaster Victims, Families