

COVID-19 Vaccine-Induced Expansion of Pituitary Adenoma: A Case Report

Worapot Srimanan¹, Somboon Panyakorn¹

1. Ophthalmology, Phramongkutklo Hospital, Bangkok, THA

Corresponding author: Worapot Srimanan, drworapotsmn@gmail.com

Review began 10/29/2023

Review ended 12/14/2023

Published 12/17/2023

© Copyright 2023

Srimanan et al. This is an open access article distributed under the terms of the Creative Commons Attribution License CC-BY 4.0., which permits unrestricted use, distribution, and reproduction in any medium, provided the original author and source are credited.

Abstract

A pituitary adenoma is an insidious and slow-growing neoplasm of the pituitary gland. No definitive aggravating factors have currently been reported for pituitary adenoma enlargement. Our case demonstrates that the coronavirus disease 2019 (COVID-19) vaccine may be one of the risk factors aggravating tumor expansion.

A 60-year-old woman experienced visual loss in her left eye for three days. Eight days before presentation or five days before visual loss, she received the fourth dose of the COVID-19 vaccine. The visual field showed bitemporal superior quadrantanopic scotoma, prominent on the left side. Neuroimaging revealed pituitary macroadenoma with a compressive effect on the optic chiasm. After diagnosis, endocrine work-up and tumor removal were successfully performed. Her vision and perimetry significantly improved.

The COVID-19 vaccine is a candidate factor that might exacerbate pituitary gland enlargement. Additional data are essential to validate and establish the connection between the vaccine and this potential effect.

Categories: Ophthalmology

Keywords: visual field, visual loss, pituitary adenoma, vaccine, covid-19

Introduction

A pituitary adenoma is an anterior pituitary tumor, usually benign and slow-growing [1]. It could be a functioning tumor if it secretes one or more hormones from the anterior pituitary. In contrast, non-functioning tumors could compress surrounding organs, leading to effects such as headache, visual loss, visual field defect, or hormonal deficiency. Epidemiological studies have revealed an incidence of pituitary adenoma ranging from 3.9 to 7.4 cases per 100,000 per year and a prevalence of 76-116 cases per 100,000 in the general population [2].

Both the coronavirus disease 2019 (COVID-19) virus and its vaccine impact the endocrine system. A COVID-19 infection is associated with various endocrine issues such as disruptions in glucose regulation, thyroid dysfunction, adrenal insufficiency, and changes in the hypothalamic-pituitary axis [3]. Conversely, the vaccine has rarely been linked to transient endocrine-related complications like thyroiditis, pancreatitis, and occasional pituitary gland enlargement [4]. These vaccine-induced effects, notably on the pituitary gland, include reports of pituitary apoplexy [5-9] or, less frequently, pituitary hypophysitis [10,11] in the literature.

Currently, no evidence supports the risk factors for expanding the size of pituitary tumors [1]. Herein, we report an interesting case that supports the COVID-19 vaccine as one of the possible risk factors aggravating this condition. The case involves a 60-year-old female with acute visual loss from expanding pituitary adenoma after COVID-19 vaccination.

Case Presentation

A 60-year-old woman experienced sudden vision loss in her left eye three days after receiving her fourth dose of the Pfizer-BioNTech COVID-19 vaccine. After vaccination, she had minimal constitutional symptoms, including myalgia, shoulder pain, and low-grade fever for only two days. She had allergic asthma and seasonal allergic rhinitis in her past medical history. She visited an outpatient department every six months for primary angle closure suspect with peripheral iridotomy in both eyes, best corrected visual acuity (BCVA) 20/32 in her right eye, and 20/30 in her left eye two months before vaccination.

She denied pain in eye movement, double vision, or any accompanying symptoms at the outpatient department. Her BCVA was 20/25 in her right eye and 20/125 in her left eye, respectively. The Ishihara test revealed normal color vision in her right eye with a color deficit in her left eye. The ocular examination was regular, except for a relative afferent pupillary defect in her left eye (grade 2). The optic discs were sharp and pink, with mild temporal pallor, and a cup-to-disc ratio of 0.6 in both eyes, as shown in Figure 1.

How to cite this article

Srimanan W, Panyakorn S (December 17, 2023) COVID-19 Vaccine-Induced Expansion of Pituitary Adenoma: A Case Report. Cureus 15(12): e50685. DOI 10.7759/cureus.50685

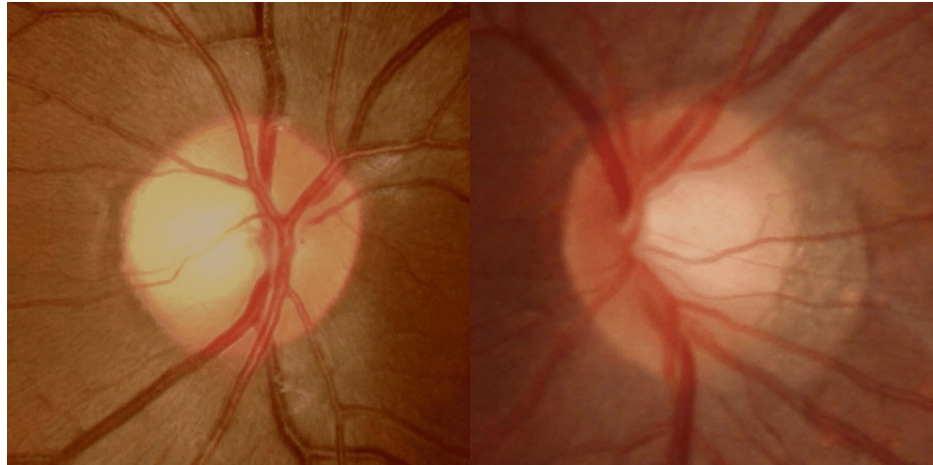

FIGURE 1: Optic disc photography of the patient, right eye (left figure) and left eye (right figure)

The picture was taken on the first visit to the outpatient department.

The visual field test in Figure 2 revealed bitemporal superior quadrantanopia, more prominent in the left eye.

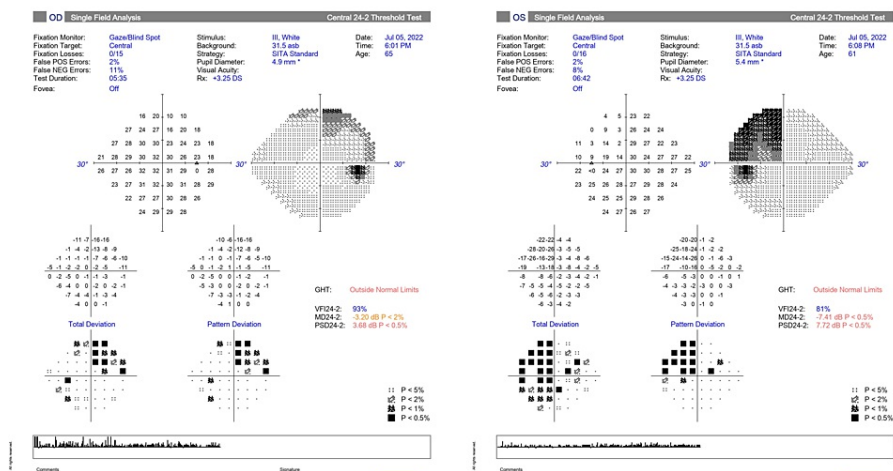

FIGURE 2: Visual field 24-2 automated perimetry demonstrated bitemporal superior quadrantanopic scotoma, more prominent in the left eye (right figure)

The visual field was taken in the outpatient department on the date of the patient's first visit.

The etiologies of acute optic neuropathy could be inflammation, infection, or ischemic-related. The laboratory workup included magnetic resonance imaging of the brain and orbit.

The following laboratory test results indicated a normal complete blood count: white blood cells, 8600/ μ L (4,500-10,500); polymorphonuclear leukocytes, 72.6% (25-75); lymphocytes, 22.5% (20-40); and platelets, 346,000/ μ L (162,000-402,000). These results also revealed an unremarkable erythrocyte sedimentation rate of 4 mm/hr (0-20) and a C-reactive protein level of 3.5 mg/L (0-5).

Magnetic resonance imaging of the brain and orbit, shown in Figure 3, revealed a well-defined homogeneous enhancement of the T2 hypo/hyperintense signal of an intrasellar mass with suprasellar extension, 1.8x1.3x2.6 cm in size, abutting the bilateral supraclinoid part of the internal carotid artery. The normal pituitary gland and posterior pituitary bright spot were not demonstrated. The mass caused a pressure effect on the optic chiasm. No recent intratumoral hemorrhage was observed. Such findings suggested pituitary macroadenoma.



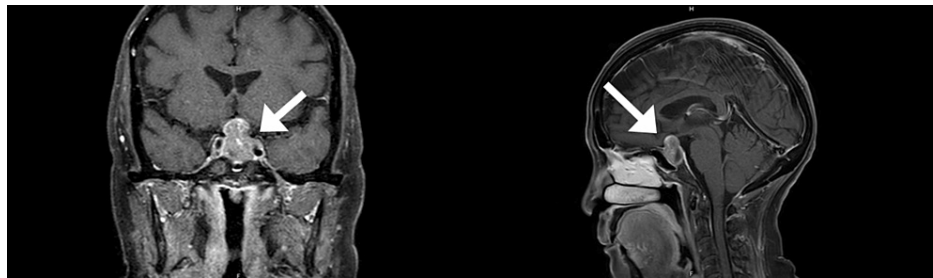

FIGURE 3: Coronal T1 (left figure) and sagittal T1 view (right figure) of magnetic resonance imaging confirming macroadenoma, compressing the optic chiasm and extending to suprasellar cisterns and the left cavernous sinus (arrow).

Endocrinologists performed a workup for hormonal function. The high prolactin level was confirmed to have a stalk effect after a 1:1 dilutional test. A non-functioning pituitary tumor was diagnosed in this case (Table 1).

Investigations	Results	Normal ranges
Follicle-stimulating hormone (IU/L)	13.3	0.11-198
Luteinizing hormone (IU/L)	4.25	0.11-198
Random cortisol (mmol/L)	9.34	6.02-18.4
Morning cortisol (mmol/L)	6.95	6.02-18.4
Prolactin (mIU/L)	91.57	3.4-24.1
Thyroid-stimulating hormone (mIU/L)	1.34	0.27-4.2
Free thyroxine (pmol/L)	0.93	0.93-1.71
Insulin-like growth factor 1 (ng/mL)	136.3	40-222

TABLE 1: A pituitary hormone workup

Isolated hyperprolactinemia was confirmed to be a stalk effect after a dilutional test.

The neurosurgeon performed an endoscopic endonasal procedure for tumor removal. The surgical pathology report showed low-grade neuroendocrine neoplasm, favoring a pituitary adenoma. There was no area of hemorrhage or necrosis. There was no intraoperative complication.

After the operation, the patient’s vision gradually improved. One month after the procedure, her BCVA was 20/25 in her right eye and 20/40 in her left eye. Her visual field improved considerably, as shown in Figure 4. The pupillary reaction and color vision recovered. At three months, the patient’s BCVA was 20/25 in her right eye and 20/25 in her left eye. Color vision finally became normal. Six months after the surgery, her clinical condition was stable, with no residual tumor detected in the MRI.

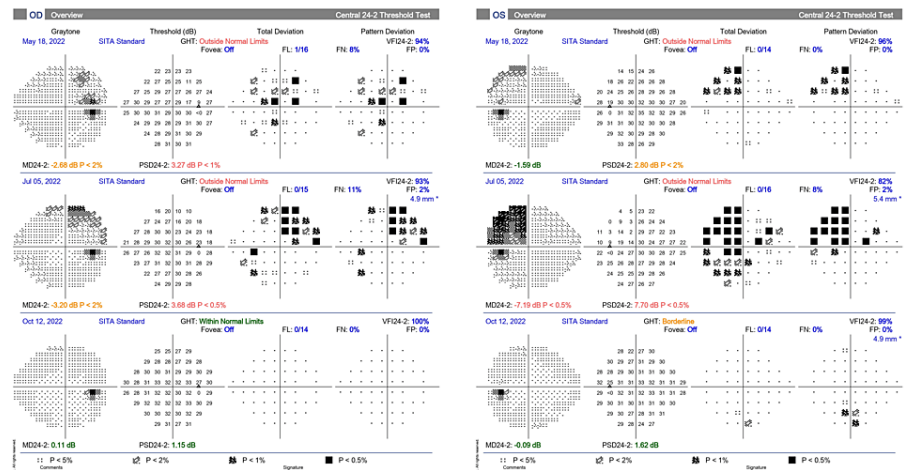

FIGURE 4: Serial 3 visual field automated perimetries: (above) before vaccination, (middle) after vaccination, and (bottom) after surgery, resolution of the visual field defect

Discussion

The emergence of subacute visual impairment, color perception deficiencies, abnormal pupillary responses, and a pronounced visual field impairment, in comparison to the patient's status one month post-vaccination, suggests a plausible association between the COVID-19 vaccine and the development of pituitary gland enlargement. Neuroimaging confirmed the presence of an enlarged pituitary gland exerting pressure on the optic chiasm without any signs of hemorrhage, ultimately leading to the diagnosis of pituitary macroadenoma in this case. Our case presents a distinctive manifestation of pituitary gland enlargement, resulting in vision loss.

Pituitary adenomas, typically insidious and asymptomatic, are often incidentally identified during neuroimaging examinations for various medical indications [1,2]. These sporadic tumors pose a challenge in pinpointing specific factors contributing to their growth [1,2]. While instances of rapid tumor enlargement leading to compressive symptoms are infrequent, their subtle nature often results in delayed detection and clinical manifestation [1,2]. Detecting these tumors poses a challenge in routine clinical practice due to their inconspicuous nature, frequently requiring incidental discovery during unrelated medical evaluations.

The impact of the COVID-19 pandemic extends beyond respiratory complications, affecting various vital organs [3]. Although successful preventive vaccines have been developed, concerns persist regarding potential adverse effects [4]. Reports have highlighted diverse complications following COVID-19 vaccination, with a particular focus on the endocrine system [4]. Among these complications, disturbances in endocrine organs, notably involving the thyroid, pancreas, adrenal glands, and pituitary gland, have garnered attention [4]. Pituitary apoplexy, characterized by severe symptoms, such as intense headaches, diplopia, and other endocrinological abnormalities, has been observed in a significant proportion of patients experiencing endocrine disturbances post-vaccination [5-9]. Some documented cases in the literature have highlighted pre-existing pituitary adenomas preceding the onset of pituitary apoplexy events [5,7]. Additionally, a relatively rare vaccination-linked side effect is pituitary hypophysitis, marked by secondary adrenal insufficiency leading to hyponatremia, central hypothyroidism, and central hypogonadism [10-12].

The precise pathophysiological mechanisms underlying these phenomena remain incompletely understood. However, a plausible explanation is that the pituitary gland may serve as a target for severe acute respiratory syndrome coronavirus 2 (SARS-CoV-2) due to angiotensin-converting enzyme-2 (ACE-2) receptors on the surface of pituitary cells [13]. Notably, various studies conducted in both humans and animals have revealed significant ACE2 mRNA expression in the hypothalamus and pituitary cells, further supporting this hypothesis [14]. It is postulated that COVID-19 vaccination may trigger inflammatory or immune responses that lead to endothelial dysfunction, resulting in hyperpermeability. Given the extensive and delicate vascular network within the pituitary gland, it becomes particularly susceptible to this type of reaction [15]. Subsequent edema increases pituitary size [16]. Moreover, an immune response may also be initiated by the mRNA component of the vaccine itself, potentially causing inflammation and impairing vascular function [17,18]. These combined processes culminate in a compressive effect on adjacent organs.

Upon retrospective review, identifying the mild temporal pallor of the optic disc might serve as a potential indicator for a scotoma in the previous visual field. This underscores the importance of clinical suspicion,

even in cases where the visual field appears stable over time. It highlights the subtle clues that may be overlooked, necessitating a heightened awareness among clinicians. Such findings suggest the need for neuroimaging evaluation to further investigate and delineate any underlying pathology, particularly in cases where clinical suspicion arises despite seemingly stable visual fields.

The COVID-19 vaccine holds significant promise for preventing severe COVID-19 outcomes, particularly in immunocompromised individuals. Reports of endocrine complications, particularly impacting the pancreas and thyroid, have emerged. Notably, the pituitary gland, a relatively rare target, has also been implicated. Additional research is required to elucidate the precise pathophysiological relationship between the COVID-19 vaccine and pituitary gland disorder [19]. Individuals receiving the vaccine should be aware of potential side effects and promptly seek medical attention in case of serious adverse events.

Conclusions

Pituitary gland tumors are slowly growing, primarily asymptomatic, with incidental findings. Early detection, reduced aggravating factors, and specific treatment are essential. The COVID-19 vaccine represents a novel potential contributor to the enlargement of the pituitary gland. Individuals with preexisting pituitary adenomas should be particularly vigilant regarding the possible side effects associated with this vaccine.

Additional Information

Author Contributions

All authors have reviewed the final version to be published and agreed to be accountable for all aspects of the work.

Concept and design: Worapot Srimanan, Somboon Panyakorn

Acquisition, analysis, or interpretation of data: Worapot Srimanan, Somboon Panyakorn

Drafting of the manuscript: Worapot Srimanan, Somboon Panyakorn

Critical review of the manuscript for important intellectual content: Worapot Srimanan, Somboon Panyakorn

Supervision: Worapot Srimanan

Disclosures

Human subjects: Consent was obtained or waived by all participants in this study. Institutional Review Board Royal Thai Army issued approval S037h/66_Exp. **Conflicts of interest:** In compliance with the ICMJE uniform disclosure form, all authors declare the following: **Payment/services info:** All authors have declared that no financial support was received from any organization for the submitted work. **Financial relationships:** All authors have declared that they have no financial relationships at present or within the previous three years with any organizations that might have an interest in the submitted work. **Other relationships:** All authors have declared that there are no other relationships or activities that could appear to have influenced the submitted work.

Acknowledgements

We thank our patient and all individuals who contributed to the management of this case. We thank Mint Punnichet, MD, neuro-radiologist, for being willing to review the neuro-imaging of our subject.

References

1. Tritos NA, Miller KK: Diagnosis and management of pituitary adenomas: a review . *JAMA*. 2023, 329:1386-98. [10.1001/jama.2023.5444](https://doi.org/10.1001/jama.2023.5444)
2. Daly AF, Beckers A: The Epidemiology of Pituitary Adenomas . *Endocrinol Metab Clin North Am*. 2020, 49:347-55. [10.1016/j.ecl.2020.04.002](https://doi.org/10.1016/j.ecl.2020.04.002)
3. Desai AD, Lavelle M, Boursiquot BC, Wan EY: Long-term complications of COVID-19. *Am J Physiol Cell Physiol*. 2022, 322:C1-C11. [10.1152/ajpcell.00375.2021](https://doi.org/10.1152/ajpcell.00375.2021)
4. Zhao Y, Wu X: Influence of COVID-19 vaccines on endocrine system . *Endocrine*. 2022, 78:241-6. [10.1007/s12020-022-05119-3](https://doi.org/10.1007/s12020-022-05119-3)
5. Aliberti L, Gagliardi I, Rizzo R, et al.: Pituitary apoplexy and COVID-19 vaccination: a case report and literature review. *Front Endocrinol (Lausanne)*. 2022, 13:1035482. [10.3389/fendo.2022.1035482](https://doi.org/10.3389/fendo.2022.1035482)
6. Zainordin NA, Hatta SF, Ab Mumin N, Shah FZ, Ghani RA: Pituitary apoplexy after COVID-19 vaccination: a case report. *J Clin Transl Endocrinol Case Rep*. 2022, 25:100123. [10.1016/j.jecr.2022.100123](https://doi.org/10.1016/j.jecr.2022.100123)
7. Piñar-Gutiérrez A, Remón-Ruiz P, Soto-Moreno A: Case report: pituitary apoplexy after COVID-19 vaccination. *Med Clin (Barc)*. 2022, 158:498-9. [10.1016/j.medcli.2021.09.028](https://doi.org/10.1016/j.medcli.2021.09.028)

8. Roncati L, Manenti A: Pituitary apoplexy following adenoviral vector-based COVID-19 vaccination . *Brain Hemorrhages*. 2023, 4:27-9. [10.1016/j.heest.2022.04.002](https://doi.org/10.1016/j.heest.2022.04.002)
9. Taieb A, Asma BA, Mounira EE: Evidences that SARS-CoV-2 vaccine-induced apoplexy may not be solely due to ASIA or VITT syndrome', commentary on pituitary apoplexy and COVID-19 vaccination: a case report and literature review. *Front Endocrinol (Lausanne)*. 2023, 14:1111581. [10.3389/fendo.2023.1111581](https://doi.org/10.3389/fendo.2023.1111581)
10. Murvelashvili N, Tessnow A: A case of hypophysitis following immunization with the mRNA-1273 SARS-CoV-2 vaccine. *J Investig Med High Impact Case Rep*. 2021, 9:23247096211043386. [10.1177/23247096211043386](https://doi.org/10.1177/23247096211043386)
11. Ankireddypalli AR, Chow LS, Radulescu A, Kawakami Y, Araki T: A case of hypophysitis associated with SARS-CoV-2 vaccination. *AACE Clin Case Rep*. 2022, 8:204-9. [10.1016/j.aace.2022.06.001](https://doi.org/10.1016/j.aace.2022.06.001)
12. Ach T, Kammoun F, Fekih HE, et al.: Central diabetes insipidus revealing a hypophysitis induced by SARS-CoV-2 vaccine. *Therapie*. 2023, 78:453-5. [10.1016/j.therap.2022.09.007](https://doi.org/10.1016/j.therap.2022.09.007)
13. Han T, Kang J, Li G, Ge J, Gu J: Analysis of 2019-nCoV receptor ACE2 expression in different tissues and its significance study. *Ann Transl Med*. 2020, 8:1077. [10.21037/atm-20-4281](https://doi.org/10.21037/atm-20-4281)
14. Frara S, Allora A, Castellino L, di Filippo L, Loli P, Giustina A: COVID-19 and the pituitary. *Pituitary*. 2021, 24:465-81. [10.1007/s11102-021-01148-1](https://doi.org/10.1007/s11102-021-01148-1)
15. Taieb A, Mounira EE: Pilot findings on SARS-CoV-2 vaccine-induced pituitary diseases: a mini review from diagnosis to pathophysiology. *Vaccines (Basel)*. 2022, 10:2004. [10.3390/vaccines10122004](https://doi.org/10.3390/vaccines10122004)
16. Glezer A, Bronstein MD: Pituitary apoplexy: pathophysiology, diagnosis and management . *Arch Endocrinol Metab*. 2015, 59:259-64. [10.1590/2359-3997000000047](https://doi.org/10.1590/2359-3997000000047)
17. Ndeupen S, Qin Z, Jacobsen S, Bouteau A, Estanbouli H, Igyártó BZ: The mRNA-LNP platform's lipid nanoparticle component used in preclinical vaccine studies is highly inflammatory. *iScience*. 2021, 24:103479. [10.1016/j.isci.2021.103479](https://doi.org/10.1016/j.isci.2021.103479)
18. Tejjaro JR, Farber DL: COVID-19 vaccines: modes of immune activation and future challenges . *Nat Rev Immunol*. 2021, 21:195-7. [10.1038/s41577-021-00526-x](https://doi.org/10.1038/s41577-021-00526-x)
19. Ach T, El Euch M: The need to shed light on potential insidious SARS-CoV-2 post-vaccination pituitary lesions. *Therapie*. 2023, 78:456-7. [10.1016/j.therap.2022.11.012](https://doi.org/10.1016/j.therap.2022.11.012)