







OPEN ACCESS

Original research

# Recessive *MECR* pathogenic variants cause an LHON-like optic neuropathy

Claudio Fiorini <sup>1</sup>, Andrea Degiorgi,<sup>2</sup> Maria Lucia Cascavilla,<sup>3</sup> Concetta Valentina Tropeano,<sup>1</sup> Chiara La Morgia,<sup>1,4</sup> Marco Battista,<sup>3</sup> Danara Ormanbekova,<sup>1</sup> Flavia Palombo <sup>1</sup>, Michele Carbonelli,<sup>4</sup> Francesco Bandello,<sup>3</sup> Valerio Carelli,<sup>1,4</sup> Alessandra Maresca,<sup>1</sup> Piero Barboni,<sup>3</sup> Enrico Baruffini <sup>2</sup>, Leonardo Caporali <sup>1,4</sup>

► Additional supplemental material is published online only. To view, please visit the journal online (<http://dx.doi.org/10.1136/jmg-2023-109340>).

<sup>1</sup>Programma di Neurogenetica, IRCCS Istituto Delle Scienze Neurologiche di Bologna, Bologna, Italy

<sup>2</sup>Department of Chemistry, Life Sciences and Environmental Sustainability, University of Parma, Parma, Italy

<sup>3</sup>Department of Ophthalmology, University Vita-Salute, IRCCS Ospedale San Raffaele, Milano, Italy

<sup>4</sup>Department of Biomedical and NeuroMotor Sciences (DIBINEM), University of Bologna, Bologna, Italy

## Correspondence to

Dr Leonardo Caporali, IRCCS Istituto Delle Scienze Neurologiche di Bologna, Bologna 40139, Italy; [leonardo.caporali@unibo.it](mailto:leonardo.caporali@unibo.it)

CF, AD, MLC and CVT contributed equally. AM, PB, EB and LC contributed equally.

Received 17 April 2023  
Accepted 11 August 2023  
Published Online First 21 September 2023



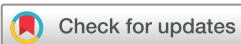

© Author(s) (or their employer(s)) 2024. Re-use permitted under CC BY-NC. No commercial re-use. See rights and permissions. Published by BMJ.

**To cite:** Fiorini C, Degiorgi A, Cascavilla ML, et al. *J Med Genet* 2024;**61**:93–101.

## ABSTRACT

**Background** Leber's hereditary optic neuropathy (LHON) is a mitochondrial disorder characterised by complex I defect leading to sudden degeneration of retinal ganglion cells. Although typically associated with pathogenic variants in mitochondrial DNA, LHON was recently described in patients carrying biallelic variants in nuclear genes *DNAJC30*, *NDUFS2* and *MCAT*. *MCAT* is part of mitochondrial fatty acid synthesis (mtFAS), as also *MECR*, the mitochondrial trans-2-enoyl-CoA reductase. *MECR* mutations lead to a recessive childhood-onset syndromic disorder with dystonia, optic atrophy and basal ganglia abnormalities.

**Methods** We studied through whole exome sequencing two sisters affected by sudden and painless visual loss at young age, with partial recovery and persistent central scotoma. We modelled the candidate variant in yeast and studied mitochondrial dysfunction in yeast and fibroblasts. We tested protein lipoylation and cell response to oxidative stress in yeast.

**Results** Both sisters carried a homozygous pathogenic variant in *MECR* (p.Arg258Trp). In yeast, the *MECR*-R258W mutant showed an impaired oxidative growth, 30% reduction in oxygen consumption rate and 80% decrease in protein levels, pointing to structure destabilisation. Fibroblasts confirmed the reduced amount of *MECR* protein, but failed to reproduce the OXPHOS defect. Respiratory complexes assembly was normal. Finally, the yeast mutant lacked lipoylation of key metabolic enzymes and was more sensitive to H<sub>2</sub>O<sub>2</sub> treatment. Lipoic Acid supplementation partially rescued the growth defect.

**Conclusion** We report the first family with homozygous *MECR* variant causing an LHON-like optic neuropathy, which pairs the recent *MCAT* findings, reinforcing the impairment of mtFAS as novel pathogenic mechanism in LHON.

## BACKGROUND

Leber hereditary optic neuropathy (LHON (MIM: 535 000)) is a mitochondrial optic neuropathy characterised by sudden degeneration of retinal ganglion cells leading to subacute bilateral loss of central vision, with limited occurrence of spontaneous recovery.<sup>1</sup> The disease typically shows incomplete penetrance, male prevalence and may be triggered by tobacco smoking.<sup>1</sup>

## WHAT IS ALREADY KNOWN ON THIS TOPIC

⇒ Leber's hereditary optic neuropathy (LHON) is a rare disease due to genetic defects affecting mitochondrial complex I function, most typically involving the mitochondrial genome but rarely also autosomal recessive. Recently, a single case was reported with *MCAT* variants and LHON-like phenotype, linking the mitochondrial fatty acid synthesis (mtFAS) pathways to LHON pathogenesis.

## WHAT THIS STUDY ADDS

⇒ This study provides evidence that *MECR* is a new gene for autosomal recessive LHON, further supporting mtFAS as a novel pathway relevant for LHON and lipoic acid may be beneficial.

## HOW THIS STUDY MIGHT AFFECT RESEARCH, PRACTICE OR POLICY

⇒ Further investigations are necessary to well characterise the novel link between mtFAS and LHON. However, *MECR* should be added to the molecular diagnostic pathway for LHON.

LHON is the most common disease caused by mtDNA pathogenic variants, with a minimum prevalence reaching 3.22 per 100 000.<sup>2</sup> Three variants in respiratory complex I subunits are found in about 90% of pedigrees, m.3460G>A/*MT-ND1*, m.11778G>A/*MT-ND4* and m.14484T>C/*MT-ND6*,<sup>1</sup> while several rare mtDNA point mutations or combinations of rare polymorphisms account for some of the remaining 10%.<sup>3</sup>

Recently, an LHON-like phenotype with autosomal recessive inheritance has been associated with pathogenic variants in nuclear genes.<sup>4</sup> The most relevant is *DNAJC30*, encoding a newly characterised mitochondrial chaperone that promotes complex I turnover.<sup>5</sup> Several *DNAJC30* pedigrees with a few pathogenic variants are described, all presenting with a mostly mild LHON phenotype (LHONA, MIM #619382), except for a few cases with Leigh syndrome.<sup>6</sup> A single case of isolated recessive LHON was also reported with compound heterozygous variants in *NDUFS2* gene,<sup>7</sup> while

biallelic variants in this core subunit of complex I are usually associated with syndromic CI deficiency (MC1DN, MIM #618228).<sup>8</sup> Biallelic variants in another subunit of complex I, *NDUFA12*, were also recently associated with a phenotypic spectrum ranging from movement disorders (dystonia and/or spasticity) to isolated optic atrophy, besides a more typical presentation of Leigh syndrome.<sup>9</sup> An evocative acute/subacute vision loss was reported, however, the ophthalmological description of these *NDUFA12* optic atrophy cases was not detailed enough to draw firm conclusions about similarities with LHON. Finally, an LHON-like phenotype has been reported in one pedigree with pathogenic variants in *MCAT*, encoding the mitochondrial malonyl-CoA-acyl carrier protein transacylase.<sup>10</sup> This is a key enzyme in mitochondrial fatty acid synthesis (mtFAS), which transfers malonyl-CoA to the mitochondrial acyl carrier protein NDUFB1. Interestingly, the previous cases with homozygous variants in *MCAT* also presented with recessive optic atrophy, but with a progressive course, not obeying the LHON hallmark of subacute onset of visual loss.<sup>11</sup>

The *MECR* gene encodes the mitochondrial trans-2-enoyl-CoA reductase enzyme, also involved in mtFAS. Among the fatty acids synthesised by mtFAS, there is octanoic acid, the precursor of lipoic acid (LA), a cofactor involved in the activity of several mitochondrial enzymes, among which the pyruvate dehydrogenase, the  $\alpha$ -ketoglutarate dehydrogenase, the branched-chain keto acid dehydrogenase, the 2-oxoadipate dehydrogenase and the glycine cleavage system.<sup>12</sup>

Pathogenic variants in *MECR* are associated with a recessive childhood-onset disorder characterised by dystonia, optic atrophy and basal ganglia abnormalities (DYTOAB, MIM: #617282), also described with the acronym MEPAN (mitochondrial enoyl coA reductase protein-associated neurodegeneration). A total of eight families have been described with *MECR*-associated disease, all with a fairly uniform clinical presentation.<sup>13</sup>

We here describe the first family in which two siblings with homozygous *MECR* variants show an isolated optic neuropathy phenotype, with subacute onset. Thus, we propose *MECR* as another gene related to rare forms of LHON-like autosomal recessive optic neuropathy.

## METHODS

### Clinical evaluation

The study adhered to the tenets of the Declaration of Helsinki. Informed consent was obtained from patients. Clinical assessments included best-corrected visual acuity by Snellen's chart, colour vision tests (Ishihara test), slit-lamp biomicroscopy, Goldmann applanation tonometry, colour fundus photography, optical coherence tomography (OCT; Cirrus, Carl Zeiss Meditec, Dublin, California, USA; DRI Triton, Topcon, Tokyo, Japan), automated visual field test (Humphrey Field Analyzer, protocol Sita Standard 30-2; Zeiss, San Leandro, California). OCT protocols included the evaluation of peripapillary retinal nerve fibre layer (RNFL) thickness (3.4 acquisition protocol) and segmentation analysis of the macula (ganglion cell layer (GCL) between RNFL and the inner nuclear layer boundaries).

### Genetic study

Whole exome sequencing (WES) was performed on DNA from patient 1 extracted from peripheral blood. The sample library was prepared and enriched using Truseq Rapid Exome Kit (Illumina), then sequenced with 150bp paired-end reads on a NextSeq 500 instrument (Illumina). Bioinformatic analysis followed the

GATK Best Practices workflow for germline variant discovery, aligning to reference genome GRCh37/hg19. We prioritised rare variants compatible with autosomal recessive inheritance in genes encoding mitochondrial proteins. Variants of interest were classified according to the America College of Human Genetics (ACMG) guidelines.<sup>14</sup> Next Generation Sequencing (NGS) findings were confirmed by Sanger sequencing on a 3500 Dx Genetic Analyzer (Applied Biosystems). H3M2 tool was used for the identification of runs of homozygosity (ROHs) from WES alignments.<sup>15</sup> We also checked the proband's WES for pathogenic CNVs by combining four tools: ExomeDepth, CoNIFER, XHMM, cn.MOPS.<sup>16-19</sup>

### Fibroblast model

Fibroblast cell lines derived from both patients were generated. The full description of cell lines and culture conditions, mitochondrial respiration evaluation, Western blot, antibodies and respiratory supercomplexes assembly by BN-Page and CI-in gel activity (CI-IGA) is available in online supplemental material.

### Yeast model

The variant found in patients was studied in a yeast model disrupted in *ETR1*, the orthologous gene of *MECR*, and expressing human *MECR*. A detailed description of yeast model methods used for phenotypic analysis is available in the online supplemental material.

### Statistical analysis

Statistical analysis was performed by one-way analysis of variance followed by a post hoc Bonferroni test for multiple comparisons or by t-test.

## RESULTS

### Patient 1: case report

The proband is an early 50s woman who was first noticed for low vision at 6 years, detected during routine eye examinations at school. The past clinical charts showed at 22 years a reduction of visual acuity, 0.4 in her right eye (RE) and 0.5 in her left eye (LE), associated with a small central scotoma at visual fields.

Moreover, the patient reported two episodes of sudden and painless visual loss in RE at 28 and 44 years followed by recovery of visual function after 1 month. Visual fields at 29 years demonstrated a bilateral central scotoma (MD  $-4.29$  in RE and MD  $-4.36$  in LE) (online supplemental figure 1A).

Her medical history was remarkable for headache since the age of 12 years and mild sensorineural hearing impairment since she was 45 years. At 40 years of age, she reported cardiac arrhythmic problems (paroxysmal tachycardia) for which she is taking beta-blockers.

### Patient 1: ophthalmological findings

We observed the patient 1 month after visual loss at 44 years and subsequent recovery of visual acuity. At ophthalmological evaluation, she had visual acuity of 0.32 in RE and 0.4 in LE. Defective colour vision was evident in both eyes (Ishihara test RE 6/12 and LE 8/12). Visual fields showed bilateral central scotoma (MD  $-6.09$  in RE and MD  $-5.84$  in LE) (online supplemental figure 1B). At fundus examination, a small optic disc with central small excavation and temporal pallor was observed. OCT showed a diffuse reduction of the RNFL (average thickness RE 79  $\mu$ m and LE 73  $\mu$ m) and GCL (average thickness OU 60  $\mu$ m), associated with a small optic disc area (OD 1.57 mm<sup>2</sup> and LE 1.50 mm<sup>2</sup>) (online supplemental figure 1C).

At the last examination, after a 9-year follow-up, the patient was stable, without significant changes in visual acuity and colour vision. Similarly, a stable central scotoma was noticed at visual fields (MD  $-3.18$  in RE and MD  $-3.45$  in LE) (figure 1A) and unchanged RNFL and GCL thinning at OCT were evident (figure 1A).

### Patient 2: case report

This patient is the proband's sister, now in the early 40s. She referred a sudden and painless visual loss in both eyes at 18 years during physical activity followed by slowly progressive recovery of vision. The past clinical charts demonstrated visual loss up to 0.05 in both eyes, associated with small central scotoma at visual fields. At 19 years, she had a bilateral central scotoma (MD  $-4.35$  in RE and MD  $-3.39$  in LE) (online supplemental figure 2A).

Her medical history was remarkable for headache since the age of 14 years and mild sensorineural hearing impairment since 38 years.

### Patient 2: ophthalmological findings

The ophthalmological evaluation at 34 years of age disclosed visual acuity of 1.0 in RE and 0.8 in LE. Colour vision defect was evident in both eyes (Ishihara test RE 3/12 and LE 5/12). Visual fields showed a central scotoma (MD  $-3.39$  in RE and MD  $-3.38$  in LE) (online supplemental figure 2B). Ophthalmoscopy revealed a small optic disc with central small excavation and temporal pallor (online supplemental figure 2C). OCT showed a diffuse reduction of the RNFL associated with a small optic disc area (online supplemental figure 2C).

At the last examination, after a 7-year follow-up, the patient reported no further deterioration of visual function, the visual acuity and colour Ishihara test were unchanged. Visual fields revealed a stable central scotoma (MD  $-5.16$  in RE and MD  $-3.51$  in LE) (figure 1B). OCT did not show any change of RNFL and GCL thickness (figure 1B).

### Genetic analysis

We performed WES on the proband (II-1, figure 1C) with a mean coverage of 79X, and 96% of target bases were above 20X. We detected a homozygous variant in the *MECR* gene (NM\_016011.5), segregating also in the affected sister (II-1, figure 1C), while no likely pathogenic CNV was detected. The identified c.772C>T variant leads to the missense change p.Arg258Trp and is ultra-rare in GnomAD population database V2.1.1,<sup>20</sup> with max MAF 6.368E-5. This variant has been previously reported in two families with *MECR* dysfunction and typical DYTOABG/MEPAN phenotype, but in compound heterozygosity with loss-of-function variants,<sup>13 21</sup> and accordingly to all reported evidence is classified as pathogenic according to ACMG guidelines.

In this family, the p.Arg258Trp was found inside a large ROH of 3.16Mb, pointing to a possible parental relatedness. The main clinical and genetic findings of published cases with the additional family presented here are summarised in table 1.

### Yeast model

The Arg258 residue is conserved in fungi and animals (figure 2A), and we confirmed that human *MECR* wild-type allele (*MECR*<sup>wt</sup>) can partially complement the oxidative growth of the *etr1Δ S. cerevisiae* strain, as already reported (figure 2B).<sup>13</sup> When the strain was transformed with *MECR* harbouring the Arg258Trp variant (*MECR*<sup>R258W</sup>), the mutant showed a reduced oxidative



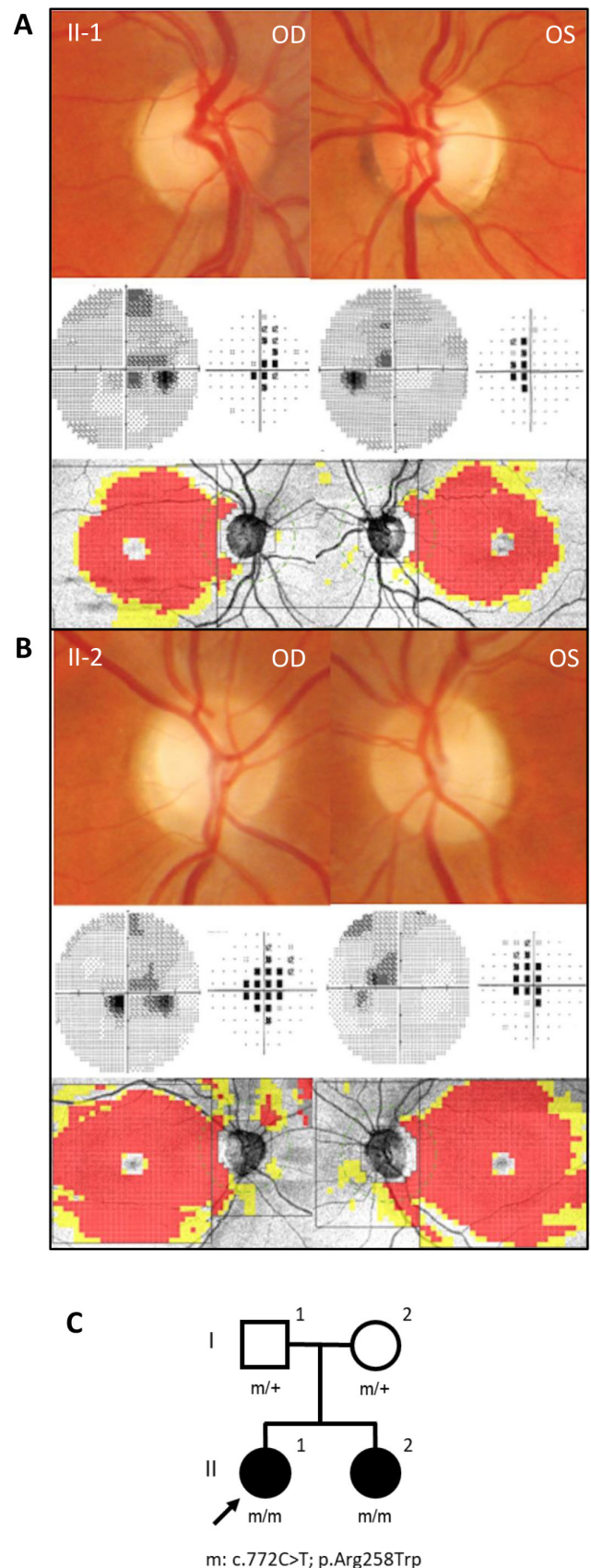

**Figure 1** Clinical and pedigree data. Fundus pictures showing temporal optic disc pallor, visual field showing central scotoma, and optical coherence tomography revealing temporal retinal nerve fibre layer thinning and diffuse macular ganglion cell layer thinning for (A) patient II-1 and (B) patient II-2. (C) Family pedigree.

**Table 1** MECR patients cohort

Affected individual (ref)	Origin	Nucleotide and protein variants	Age at onset of dystonia	Age at onset of optic atrophy	Intellect	MRI involvement	Age at last visit	Phenotype
1 (Family A, II:1) <sup>13</sup>	Ashkenazi Jewish	c.(695G>A);(855T>G) p.((Gly232Glu));(Tyr285Ter)	Early childhood	Mid-childhood	Preserved	Bilateral hyperintense T2 signal in the putamen	Late 40s	–
2 (Family B, II:2) <sup>13</sup>	Mixed Jewish	c.(695G>A);(830+2dup) p.((Gly232Glu));(?)	1–5 y	NA	Preserved	Bilateral hyperintense pallidal T2 signal	<5 y	–
3 (Family C, II:2) <sup>13</sup>	Ashkenazi Jewish	c.(695G>A);(830+2dup) p.((Gly232Glu));(?)	1–5 y	5–10 y	Preserved	Bilateral hyperintense T2 signal in the dorsal striatum	40s	–
4 (Family C, II:8) <sup>13</sup>	Ashkenazi Jewish	c.(695G>A);(830+2dup) p.((Gly232Glu));(?)	1–5 y	10–15 y	Preserved	NA	Late 20s	–
5 (Family D, II:1) <sup>13</sup>	Tunisian	c.(854A>G);(854A>G) p.((Tyr285Cys));(Tyr285Cys)	5–10 y	5–10 y	Relatively preserved (mild concentration difficulties)	Bilateral hyperintense T2 signal in the dorsal putamen	<10 y	–
6 (Family E, II:1) <sup>13,30</sup>	Anglo-Saxon	c.(772C>T);(247_250del) p.((Arg258Trp)); ((Asn83HisTer4))	1–5 y	5–10 y	Deterioration of linguistic skills and executive functions to extremely low range at 9 y	Bilateral hyperintense pallidal T2 signal with cavitation and lactate peak on MRS	Late 10s	Choreoathetosis, retinopathy, cognitive decline (trans-2-enoyl-CoA reductase deficiency)
7 (Family E, II:3) <sup>13,30</sup>	Anglo-Saxon	c.(772C>T);(247_250del) p.((Arg258Trp)); ((Asn83HisTer4))	1–5 y	1–5 y	Low average verbal comprehension with extremely low function on the other WISC IV indices	Bilateral hyperintense pallidal T2 signal with lactate peak on MRS	10s	Choreoathetosis, retinopathy, cognitive decline (trans-2-enoyl-CoA reductase deficiency)
8 (Family F, II:2) <sup>21</sup>	Turkish	c.(772C>T);(1009C>T) p.((Arg258Trp));(Arg337Ter)	1–5 y	1–5 y	NA	Hyperintense signal and cystic changes in the putamen, caudate nucleus and globus pallidus in addition to generalised mild cerebral atrophy	<5 y	–
9 (Family G, II:1) <sup>31</sup>	–	c.(830+2dup);(–39G>C) p.?	<1 y	NA	–	–	NA	Delayed motor milestones and hypotonia, which evolved to include spasticity, an ataxic gait and progressive loss of motor skills
10 (Family G, II:2) <sup>31</sup>	–	c.(830+2dup);(–39G>C) p.?	<1 y	NA	–	–	NA	Delayed motor milestones and hypotonia, which evolved to include spasticity, an ataxic gait and progressive loss of motor skills
11 (Family H, II:1) <sup>32</sup>	Chinese	c.(910G>T);(910G>T) p.((Asp304Tyr));(Asp304Tyr)	5–10 y	NA	Preserved	Bilateral hyperintense globus pallidus and cerebral peduncle T2 signals, with globus pallidus liquefaction and necrosis	10s	–
12 (Family I, II:1) (This study)	Italian	c.(772C>T);(772C>T) p.((Arg258Trp));(Arg258Trp)	–	5–10 y	Preserved	–	50s	Optic atrophy and mild sensorineural impairment
13 (Family I, II:2) (this study)	Italian	c.(772C>T);(772C>T) p.((Arg258Trp));(Arg258Trp)	–	15–20 y	Preserved	–	30s	Optic atrophy and mild sensorineural impairment

MECR coding DNA reference sequence NM\_016011.5, MECR protein reference sequence NP\_057095.4.

MRS, magnetic resonance spectroscopy; NA, not available; y, years.



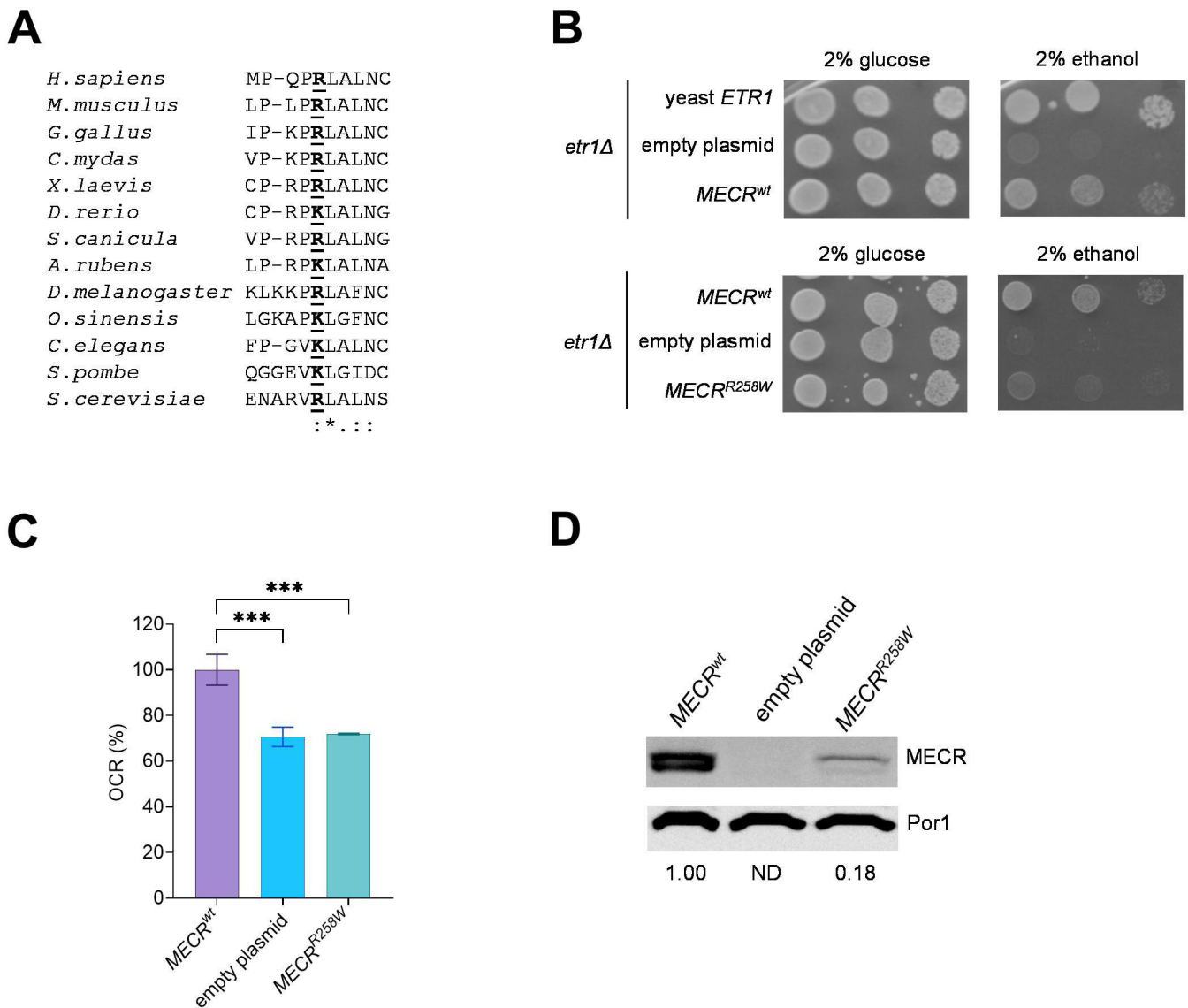

**Figure 2** Yeast modelling of *MECR*<sup>R258W</sup> variant. (A) Alignment of MECR proteins from different organisms, including *Mus musculus* (mammals), *Gallus gallus* (birds), *Chelonia mydas* (reptiles), *Xenopus laevis* (amphibians), *Danio rerio* (bony fish), *Scyliorhinus canicula* (cartilaginous fish), *Asterias rubens* (echinoderms), *Drosophila melanogaster* (arthropods), *Ophiocordyceps sinensis* (mollusks), *Caenorhabditis elegans* (roundworms), *Schizosaccharomyces pombe* and *Saccaromyces cerevisiae* (fungi). (B) Spot assay of W303-1B *etr1Δ* strain transformed with pFL38ETR1, empty YEplac112TEToff and YEplac112TEToffMECR, either wild-type or harbouring R258W mutation, on YP medium supplemented with either 2% glucose or 2% ethanol. Pictures were taken after 3 days. (C) Oxygen consumption rate (OCR) on strains transformed with *MECR*<sup>wt</sup> or *MECR*<sup>R258W</sup>. OCR was measured on four independent clones for each strain and normalised to the OCR of the strain transformed with *MECR*<sup>wt</sup> and reported as mean±SD. Statistical analysis was performed by one-way analysis of variance followed by a post hoc Bonferroni test. \*\*\*p<0.001. (D) Representative image of a Western blot on the same strains reported in panel C for MECR and Por1 as loading control, with MECR/Por1 levels normalised to the strain harbouring *MECR*<sup>wt</sup>.

growth compared with the strain harbouring *MECR*<sup>wt</sup> on a medium supplemented with 2% ethanol, indicating the variant is associated with an oxidative phenotype (figure 2B). This result was confirmed by the oxygen consumption rate (OCR), which was similar to that of the *etr1Δ* strain transformed with the empty plasmid and decreased by 30% compared with the strain transformed with *MECR*<sup>wt</sup> (figure 2C). By measuring the steady-state levels of MECR protein, we observed two bands, whose size is compatible with the unprocessed MECR protein and with the functional MECR protein in which the mitochondrial localisation signal was removed: in the *MECR*<sup>R258W</sup> strain, the MECR levels were decreased by 80%, suggesting that reduced levels of mutant MECR contributed to the phenotypic defects (figure 2D).

### Fibroblasts analysis

To gain further insights into the consequences of the *MECR*<sup>R258W</sup> mutation, we investigated fibroblasts derived from the two patients carrying homozygous *MECR* variant here reported.

Western blot analysis on total cellular lysates indicated that MECR protein levels were significantly decreased in mutants compared with controls. As observed in the yeast model, these results confirm that *MECR*<sup>R258W</sup> mutation causes protein reduction (figure 3A,B).

Since the *MECR*<sup>R258W</sup> mutation in yeast showed an oxidative phosphorylation (OXPHOS) defect, we investigated the OCR after having incubated fibroblasts in a galactose-containing medium for 48 hours, thus forcing



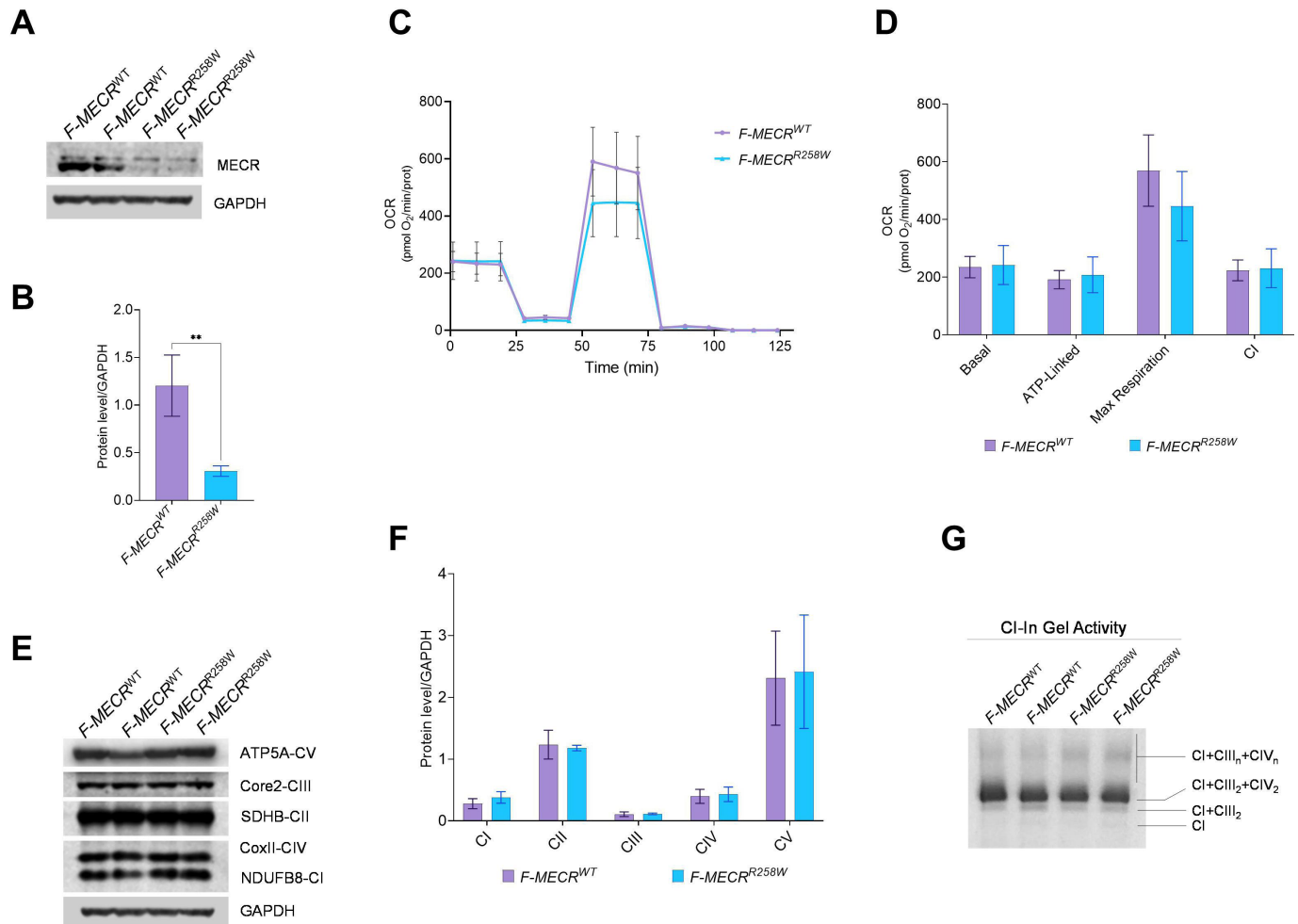

**Figure 3** Characterisation of patient-derived fibroblasts carrying *MECR*<sup>R258W</sup> variant. (A) Western blot of MECR; GAPDH was used as loading control. A representative blot of three independent experiments (biological replicates) is shown. (B) Densitometry of MECR content. All data are means and SD. Statistical analysis was performed by t-test. \*\*:  $p < 0.01$ . (C) OCR expressed as picomoles O<sub>2</sub>/min, normalised for protein content, under basal conditions and after injection of oligomycin (O), carbonyl cyanide 4-(trifluoromethoxy) phenylhydrazone (FCCP; F), rotenone (R) and antimycin A (A). Data are expressed as means  $\pm$  SD of three independent experiments (biological replicates). (D) Basal, ATP-linked, maximal and CI respiration. All values are means and SD of three independent experiments (biological replicates). (E) Western blot of OXPHOS subunits; GAPDH was used as loading control. A representative blot of three independent experiments is shown for each protein. (F) Densitometry of OXPHOS subunits of three independent experiments (biological replicates). All data are means and SD. (G) CI-IGA of SCs from mitoplasts obtained from control and mutant cells. One representative experiment of three is shown. IGA, in gel activity.

cells to rely on OXPHOS to produce ATP. Contrary to the yeast model, the *MECR*<sup>R258W</sup> mutant cell lines showed no differences in basal, ATP-linked and maximal OCR compared with controls. Moreover, the analysis showed a comparable CI-driven OCR between mutants and controls (figure 3C,D).

The steady-state expression of representative complexes subunits of respiratory chain complexes explored by Western blotting showed a similar abundance of NDUFB8 (CI), SDHB (CII), UQCRC2 (CIII), COII (CIV) and ATP5A (CV) in the *MECR*<sup>R258W</sup> mutant and control cell lines (figure 3E,F). Moreover, we examined the supramolecular organisation of the respiratory chain complexes (SCs) by BN-PAGE. According to previous results, the SCs containing active CI were detected in all cell lines, as shown in the CI-in gel activity (CI-IGA) panel (figure 3G), suggesting that the mutant form of MECR protein does not interfere with the formation of SCs in fibroblasts.

### Rescue of the phenotype by LA in yeast

It was previously reported that deletion of *ETR1* is associated with undetectable levels of lipoylated Lat1 and Kgd2, the dihydrolipoamide acetyltransferase subunit and the dihydrolipoamide trans-succinylase subunit, respectively, of the pyruvate dehydrogenase and of the  $\alpha$ -ketoglutarate dehydrogenase, due to the lack of LA biosynthesis.<sup>13,22</sup> We observed lipoylated Lat1 and Kgd2 in the *MECR*<sup>wt</sup> strain, whereas the two proteins are undetectable in the *MECR*<sup>R258W</sup> strain (figure 4A), suggesting that the variant deeply affected the ability of the protein to synthesise the LA precursor. LA is also a potent ROS scavenger, and it was previously demonstrated that a decrease in its level due to variants in genes involved in its synthesis is associated with increased sensitivity to oxidant agents such as H<sub>2</sub>O<sub>2</sub>.<sup>23</sup> By measuring the sensitivity of the *MECR*<sup>wt</sup> and *MECR*<sup>R258W</sup> strain to H<sub>2</sub>O<sub>2</sub>, we observed that the presence of the variant is associated with a decreased growth (figure 4B) and a decreased viability (figure 4C).



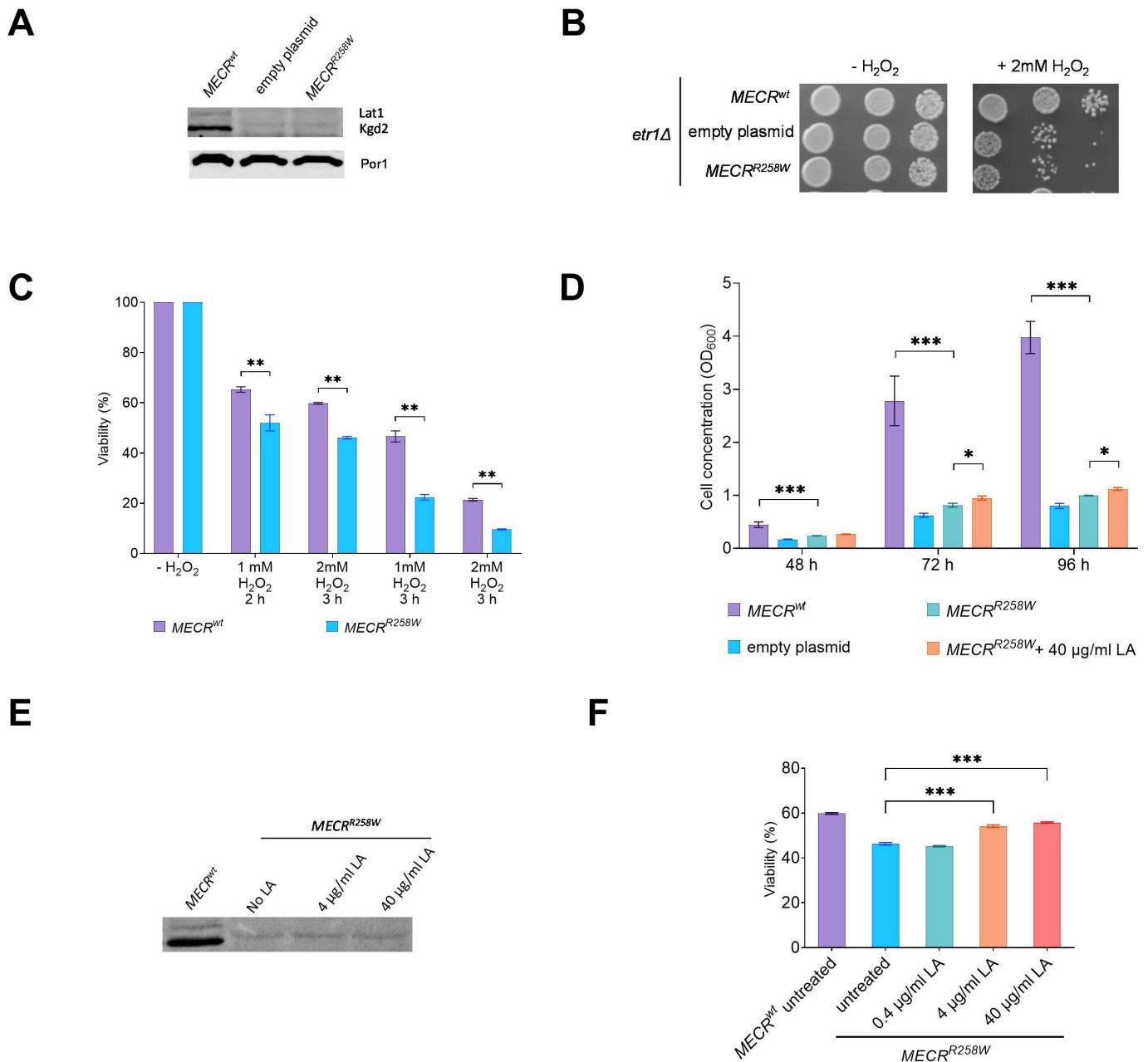

**Figure 4** Oxidative stress and LA supplementation on yeast model. (A) Representative image of a Western blot of lipoylated Lat1, Kgd2 and Por1 as loading control on the same proteins extract as in figure 2, panel D. (B) Growth phenotype of the same strains as in panel A on YPD medium without or with 2 mM H<sub>2</sub>O<sub>2</sub>. Pictures were taken after 3 days. (C) Viability test assay after treatment with different concentrations of H<sub>2</sub>O<sub>2</sub> for different times on MECR<sup>wt</sup> and MECR<sup>R258W</sup> strains. Viability was measured on three independent clones for each strain, at least 5000 cells plated for each clone, and reported as mean±SD. \*\*p<0.01; \*\*\*p<0.001. (D) Cell concentration of the same strains as in panel C, after 48-hour, 72-hour and 96-hour growth in liquid YP medium supplemented with 2% ethanol and, for the MECR<sup>R258W</sup> strain, without or with 40 μg/ml LA. Cell concentration was measured on three independent replicates for each strain/condition and reported as mean±SD. \*p<0.05; \*\*\*p<0.001. (E) Representative image of a Western blot of lipoylated Lat1 and Kgd2 proteins extracted from untreated MECR<sup>wt</sup> strain and untreated or LA-supplemented MECR<sup>R258W</sup> strain. (F) Viability test assay after treatment with 1 mM H<sub>2</sub>O<sub>2</sub> for 2 hours and rescue with different concentrations of LA on MECR<sup>R258W</sup> strain. Viability was measured on three independent replicates for each condition, at least 5000 cells plated for each replicate, and reported as mean±SD. \*\*\*p<0.001. LA, lipoic acid.

The yeast model allowed evaluation of whether the supplementation with LA could ameliorate the detrimental phenotype induced by the variant. The growth rate of the MECR<sup>R258W</sup> strain in liquid YP medium supplemented with ethanol was lower compared with the MECR<sup>wt</sup> strain. When the MECR<sup>R258W</sup> strain was supplemented with LA at a high concentration (40 μg/mL), a slight but significant increase in the growth rate was observed after 72 and 96 hours (figure 4D). By measuring the levels of

lipoylated Lat1 or Kgd2 in the mutant strain, no proteins were detectable even at a high concentration of LA (figure 4E), indicating that the rescue of the growth was not due to lipoylation of such proteins.

To evaluate whether the improved oxidative growth was due to the intrinsic antioxidant characteristics of LA, we measured the effect of pretreatment with LA at different concentrations after exposure of the mutant strain to 1 mM

H<sub>2</sub>O<sub>2</sub> for 2 hours. Pretreatment with at least 4 µg/mL LA increased the viability by approximately 20% (figure 4F): this value was slightly lower compared with that of *MECR*<sup>wt</sup> strain exposed to H<sub>2</sub>O<sub>2</sub> without LA pretreatment. Thus, we confirm the beneficial effects of LA supplementation to reduce oxidative stress.

## DISCUSSION

We described two sisters presenting with optic atrophy: the proband apparently had a childhood onset, with subsequent subacute episodes, whereas the younger sister showed a subacute onset resembling LHON. The co-existence of childhood onset and subacute loss of central vision at 18 years of age in the same family summarises the known spectrum of LHON.<sup>1</sup> Nonetheless, the multiple subacute episodes reported in the proband with childhood onset are a remarkable feature, not typically seen in LHON. The only extraocular feature was a mild sensorineural hearing impairment, not standard in LHON, even though the involvement of the acoustic nerve has been reported also in LHON.<sup>24</sup>

The genetic investigations identified a known recessive pathogenic *MECR* variant, previously found in compound heterozygosity with null alleles and associated with the phenotype of DYTOABG/MEPAN. This same variant in homozygous state was here associated with the novel phenotype of LHON-like isolated optic neuropathy and mild sensorineural hearing impairment. The p.Arg258Trp variant strongly decreased the *MECR* protein levels, both in patients' fibroblasts and in yeast, suggesting that instability of the mutant protein, rather than a decrease in its activity, is the main cause of the pathological phenotype. Despite a childhood onset of the disease in one case, like the syndromic published cases, the two affected siblings in our family did not show any sign of dystonia or MRI abnormalities, even after 40 years of age. It is possible that the residual quantity of *MECR* protein observed in mutant fibroblasts is sufficient for sustaining some biochemical activity, thus explaining a less severe phenotype compared with the described paediatric cases.

The damaging effect of p.Arg258Trp variant was confirmed through yeast modelling, where the reduction of *MECR* protein levels is paired with no detectable lipoylation in mitochondrial metabolic enzymes such as Lat1 or Kgd2. This defect translates into impaired oxidative growth and OCR, as well as reduced protection from oxidative stress induced by H<sub>2</sub>O<sub>2</sub>. We then supplemented LA to growth medium and observed a partial rescue of growth phenotype, especially when administered after exposure to H<sub>2</sub>O<sub>2</sub>, confirming that the beneficial effect of LA may be primarily driven by its antioxidant function, as previously observed.<sup>25</sup> Thus, LA could be a viable therapeutic option for *MECR* patients, even if it does not compensate directly for the lack of protein lipoylation typical of mtFAS dysfunction. Appropriate clinical trials titrating LA in patients are needed.

Remarkably, this report on *MECR* pairs the recent observation of an LHON-like phenotype associated with biallelic variants in *MCAT*, also involved in the mtFAS pathway. The knockdown in human cells of either *MCAT* or *MECR* leads to mitochondrial dysfunction characterised by impaired assembly of respiratory complexes, mainly due to the loss of acyl-NDUFAB1 and its interaction with LYRM proteins.<sup>26</sup> Moreover, pathogenic variants in both genes have been associated with a severe childhood-onset oxidative phosphorylation defect, also characterised by reduced levels of intact complexes/supercomplexes in the *MCAT* described case.<sup>27</sup> Conversely, we failed to observe such a drastic downstream consequence of mutant *MECR* on OXPHOS complexes

and respiratory function in our patient-derived primary cultures of fibroblasts. As mentioned, the residual activity of *MECR* in these two patients may be sufficient to maintain a basal mitochondrial respiration, which might well be defective in neurons like the retinal ganglion cells. Consistently, the phenotype of our patients is mild, limited to optic atrophy, whereas the full-blown encephalopathy described in the other reported patients broadly belongs to the spectrum of Leigh syndrome.<sup>13 27</sup> Indeed, the dual clinical presentation of Leigh syndrome and subacute optic neuropathy is now described for the complex I-related genes *DNAJC30* and *NDUFS2* and possibly *NDUFA12*, as well as the mtFAS-related *MCAT* and *MECR*, suggesting that this phenotypic spectrum could be common to different defects in mitochondrial enzymes. On the contrary, even the common mtDNA mutations associated with LHON may occasionally lead to Leigh syndrome, remarking the mechanistic link between these two clinical phenotypes of mitochondrial disease.<sup>28 29</sup>

Overall, the dysfunctional mtFAS pathway emerges as a previously overlooked pathogenic mechanism reflecting on mitochondrial function, in addition to the already proposed protein lipoylation defect, which possibly contributes to the mitochondrial respiratory impairment typical of mtFAS-linked disease.<sup>13</sup> In conclusion, mtFAS impairment is a new pathogenic mechanism leading to LHON-like recessive optic neuropathy, in addition to the previously described cases with more severe Leigh-like encephalopathic involvement. Further studies on patient-derived neuronal cells are needed to clarify the consequences of *MECR* mutations associated with the LHON-like phenotype in the cells targeted by this disease. However, the beneficial effect of LA on oxidative stress suggests that this condition is possibly amenable to treatment.

**Acknowledgements** The authors are deeply grateful to the patients who participated to this work.

**Contributors** Conceptualisation: LC, EB, PB, VC, CF, AD, MLC, CVT. Formal analysis: CF, AD, MLC, CVT, CLM, MB, DO, FP, MC, FB. Funding acquisition: EB, LC. Investigation and methodology: all authors. Software: AT, SEH, LA, JL, DK, FC, JME. Writing—original draft: CF, AD, MLC, CVT, CLM, VC, AM, PB, EB, LC. Guarantor: LC. Writing—review and editing: all authors.

**Funding** The research activity was supported by the Italian Ministry of Health grant GR-2016-02361449 to LC and 'Ricerca Corrente' funding to VC and AM.

**Competing interests** None declared.

**Patient consent for publication** Not applicable.

**Ethics approval** This study involves human participants and was approved by Comitato Etico di Area Vasta Emilia Centro della Regione Emilia-Romagna (CE-AVEC), #211/2018/SPER/AUSLBO. Participants gave informed consent to participate in the study before taking part.

**Provenance and peer review** Not commissioned; externally peer reviewed.

**Data availability statement** Data are available upon reasonable request.

**Supplemental material** This content has been supplied by the author(s). It has not been vetted by BMJ Publishing Group Limited (BMJ) and may not have been peer-reviewed. Any opinions or recommendations discussed are solely those of the author(s) and are not endorsed by BMJ. BMJ disclaims all liability and responsibility arising from any reliance placed on the content. Where the content includes any translated material, BMJ does not warrant the accuracy and reliability of the translations (including but not limited to local regulations, clinical guidelines, terminology, drug names and drug dosages), and is not responsible for any error and/or omissions arising from translation and adaptation or otherwise.

**Open access** This is an open access article distributed in accordance with the Creative Commons Attribution Non Commercial (CC BY-NC 4.0) license, which permits others to distribute, remix, adapt, build upon this work non-commercially, and license their derivative works on different terms, provided the original work is properly cited, appropriate credit is given, any changes made indicated, and the use is non-commercial. See: <http://creativecommons.org/licenses/by-nc/4.0/>.

## ORCID iDs

Claudio Fiorini <http://orcid.org/0000-0003-2099-0745>  
Flavia Palombo <http://orcid.org/0000-0002-1639-3764>



Enrico Baruffini <http://orcid.org/0000-0002-8280-7849>  
 Leonardo Caporali <http://orcid.org/0000-0002-0666-4380>

## REFERENCES

- 1 Carelli V, Ross-Cisneros FN, Sadun AA. Mitochondrial dysfunction as a cause of optic neuropathies. *Prog Retin Eye Res* 2004;23:53–89.
- 2 Yu-Wai-Man P, Griffiths PG, Brown DT, et al. The epidemiology of Leber hereditary optic neuropathy in the North east of England. *Am J Hum Genet* 2003;72:333–9.
- 3 Caporali L, Iommarini L, La Morgia C, et al. Peculiar combinations of individually non-pathogenic missense mitochondrial DNA variants cause low penetrance Leber's hereditary optic neuropathy. *PLoS Genet* 2018;14:e1007210.
- 4 Newman NJ, Yu-Wai-Man P, Biouesse V, et al. Understanding the molecular basis and pathogenesis of hereditary optic neuropathies: towards improved diagnosis and management. *Lancet Neurol* 2023;22:172–88.
- 5 Stenton SL, Sheremet NL, Catarino CB, et al. Impaired complex I repair causes recessive Leber's hereditary optic neuropathy. *J Clin Invest* 2021;131:e138267.
- 6 Stenton SL, Tesarova M, Sheremet NL, et al. DNAJC30 defect: a frequent cause of recessive Leber hereditary optic neuropathy and Leigh syndrome. *Brain* 2022;145:1624–31.
- 7 Gerber S, Ding MG, Gérard X, et al. Compound heterozygosity for severe and hypomorphic NDUFS2 mutations cause non-syndromic LHON-like optic neuropathy. *J Med Genet* 2017;54:346–56.
- 8 Pagniez-Mammeri H, Loubliey S, Legrand A, et al. Mitochondrial complex I deficiency of nuclear origin. *Mol Genet Metab* 2012;105:163–72.
- 9 Magrinelli F, Cali E, Braga VL, et al. Biallelic loss-of-function NDUFA12 variants cause a wide phenotypic spectrum from Leigh/Leigh-like syndrome to isolated optic atrophy. *Mov Disord Clin Pract* 2022;9:218–28.
- 10 Gerber S, Orssaud C, Kaplan J, et al. MCAT mutations cause nuclear LHON-like optic neuropathy. *Genes (Basel)* 2021;12:521.
- 11 Li H, Yuan S, Minegishi Y, et al. Novel mutations in malonyl-Coa-Acyl carrier protein transacylase provoke autosomal recessive optic neuropathy. *Hum Mol Genet* 2020;29:444–58.
- 12 Hiltunen JK, Autio KJ, Schonauer MS, et al. Mitochondrial fatty acid synthesis and respiration. *Biochim Biophys Acta* 2010;1797:1195–202.
- 13 Heimer G, Kerätär JM, Riley LG, et al. MECR mutations cause childhood-onset dystonia and optic atrophy, a mitochondrial fatty acid synthesis disorder. *Am J Hum Genet* 2016;99:1229–44.
- 14 Richards S, Aziz N, Bale S, et al. Standards and guidelines for the interpretation of sequence variants: a joint consensus recommendation of the American college of medical genetics and genomics and the Association for molecular pathology. *Genet Med* 2015;17:405–24.
- 15 Magi A, Tattini L, Palombo F, et al. H3M2: detection of runs of Homozygosity from whole-exome sequencing data. *Bioinformatics* 2014;30:2852–9.
- 16 Plagnol V, Curtis J, Epstein M, et al. A robust model for read count data in exome sequencing experiments and implications for copy number variant calling. *Bioinformatics* 2012;28:2747–54.
- 17 Krumm N, Sudmant PH, Ko A, et al. Copy number variation detection and genotyping from exome sequence data. *Genome Res* 2012;22:1525–32.
- 18 Fromer M, Purcell SM. Using XHMM software to detect copy number variation in whole-exome sequencing data. *Curr Protoc Hum Genet* 2014;81:7.
- 19 Klambauer G, Schwarzbauer K, Mayr A, et al. Cn.MOPS: mixture of Poissons for discovering copy number variations in next-generation sequencing data with a low false discovery rate. *Nucleic Acids Res* 2012;40:e69.
- 20 Karczewski KJ, Francioli LC, Tiao G, et al. The mutational constraint spectrum quantified from variation in 141,456 humans. *Nature* 2020;581:434–43.
- 21 Gorukmez O, Gorukmez O, Havalı C. Novel MECR Mutation in childhood-onset dystonia, optic atrophy, and basal ganglia signal abnormalities. *Neuropediatrics* 2019;50:336–7.
- 22 Kursu VAS, Pietikäinen LP, Fontanesi F, et al. Defects in mitochondrial fatty acid synthesis result in failure of multiple aspects of mitochondrial biogenesis in *Saccharomyces cerevisiae*. *Mol Microbiol* 2013;90:824–40.
- 23 Brown JA, Sherlock G, Myers CL, et al. Global analysis of gene function in yeast by quantitative phenotypic profiling. *Mol Syst Biol* 2006;2:2006.0001.
- 24 Rance G, Kearns LS, Tan J, et al. Auditory function in individuals within Leber's hereditary optic neuropathy pedigrees. *J Neurol* 2012;259:542–50.
- 25 Feng D, Witkowski A, Smith S. Down-regulation of mitochondrial acyl carrier protein in mammalian cells compromises protein lipoylation and respiratory complex I and results in cell death. *J Biol Chem* 2009;284:11436–45.
- 26 Nowinski SM, Solmonson A, Rusin SF, et al. Mitochondrial fatty acid synthesis coordinates oxidative metabolism in mammalian mitochondria. *Elife* 2020;9:e58041.
- 27 Webb BD, Nowinski SM, Solmonson A, et al. Recessive pathogenic variants in MCAT cause combined oxidative phosphorylation deficiency. *Elife* 2023;12:e68047.
- 28 Funalot B, Reynier P, Vighetto A, et al. Leigh-like encephalopathy complicating Leber's hereditary optic neuropathy. *Ann Neurol* 2002;52:374–7.
- 29 Fruhman G, Landsverk ML, Lotze TE, et al. Atypical presentation of Leigh syndrome associated with a Leber hereditary optic neuropathy primary mitochondrial DNA mutation. *Mol Genet Metab* 2011;103:153–60.
- 30 Riley LG, Cowley MJ, Gayevskiy V, et al. The diagnostic utility of genome sequencing in a pediatric cohort with suspected mitochondrial disease. *Genet Med* 2020;22:1254–61.
- 31 Frésard L, Smail C, Ferraro NM, et al. Identification of rare-disease genes using blood transcriptome sequencing and large control cohorts. *Nat Med* 2019;25:911–9.
- 32 Liu Z, Shimura M, Zhang L, et al. Whole exome sequencing identifies a novel homozygous MECR mutation in a Chinese patient with childhood-onset dystonia and basal ganglia abnormalities, without optic atrophy. *Mitochondrion* 2021;57:222–9.