



Corrigendum

Corrigendum to “Toxicopathological, proinflammatory and stress response evaluation of *Terminalia catappa* extract in male Wistar rats” [Toxicol. Rep. 8 (2021) 1769–1776]

Franklyn Nonso Iheagwam^{a,b,*}, Chiamaka Obiageli Okeke^a,
Opeyemi Christianah De Campos^{a,b}, Bose Esther Adegboye^a, Olubanke Olujoke Ogunlana^{a,b},
Shalom Nwodo Chinedu^{a,b}

^a Department of Biochemistry, Covenant University, P.M.B. 1023 Ota, Ogun State, Nigeria

^b Covenant University Public Health and Wellbeing Research Cluster (CUPHWERC), Covenant University, P.M.B. 1023 Ota, Ogun State, Nigeria



The authors regret to mention the error in Plate 2 where incorrect images were inadvertently included for 200, 400 and 800 mg/kg renal and spleen histological photomicrograph on page 1775.

The correct photomicrographs in Plate 2 are placed below with the following statement “However, mild inflammatory cells surrounded the

renal corpuscle and were present in the lymphoid follicles of 200 mg/kg TCA-treated animals’ kidney and spleen, respectively” included at the end of Section 3.2.5 to be the last sentence.

DOI of original article: <https://doi.org/10.1016/j.toxrep.2021.10.005>.

* Corresponding author at: Department of Biochemistry, Covenant University, P.M.B. 1023 Ota, Ogun State, Nigeria.

E-mail address: franklyn.iheagwam@covenantuniversity.edu.ng (F.N. Iheagwam).

<https://doi.org/10.1016/j.toxrep.2024.01.003>



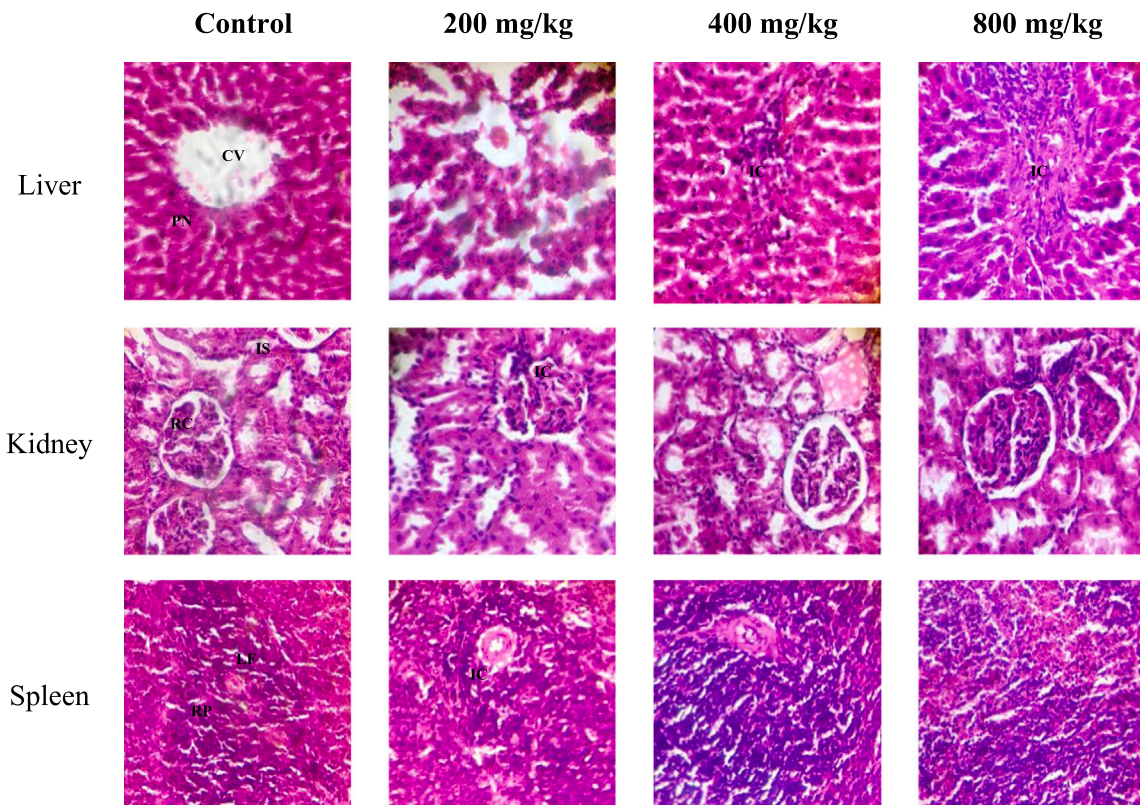

Further, I would like to state that the findings, conclusion and

outcomes drawn in the study are not affected by this correction.
The authors would like to apologise for any inconvenience caused.