### GLAUCOMA



# XEN®-45 implantation for refractory uveitic glaucoma

Charlotte Evers<sup>1</sup> · Alexandra Anton<sup>2</sup> · Daniel Böhringer<sup>1</sup> · Sara Kallee<sup>1</sup> · Philip Keye<sup>1</sup> · Thomas Neß<sup>1</sup> · Heiko Philippin<sup>1</sup> · Thomas Reinhard<sup>1</sup> · Jan Lübke<sup>1</sup>

Received: 3 February 2023 / Revised: 22 August 2023 / Accepted: 8 September 2023 / Published online: 19 October 2023 © The Author(s) 2023

### Abstract

**Purpose** To evaluate the efficacy of XEN<sup>®</sup>-45 gel stent ab interno implantation for medically uncontrolled uveitic glaucoma. **Methods** Retrospective analysis of 25 eyes receiving XEN<sup>®</sup> gel stent for medically uncontrolled uveitic glaucoma from February 2019 to February 2023 with recording of intraocular pressure (IOP) values, ocular hypotensive medication, requirement for revision or secondary surgery and complications. Prerequisites for XEN<sup>®</sup> implantation were a clear cornea, an open iridocorneal angle and an unscarred, mobile conjunctiva at the implantation site. Minimum follow-up required for inclusion was 3 months. The primary outcome measure was IOP compared to baseline. Complete and qualified success were defined as final IOP of  $\leq$  18 mmHg without or with topical antiglaucomatous treatment, respectively. Failure was defined as IOP > 18 mmHg on two consecutive visits, IOP reduction < 20%, persisting complications from hypotony and open conjunctival bleb revision. Further glaucoma surgical intervention was defined as complete failure.

**Results** Mean preoperative IOP was  $35.3 \pm 10.9$  mmHg on  $2.9 \pm 0.9$  topical antiglaucomatous agents. 19 of 25 patients (76%) received additional oral acetazolamide. 19 eyes were pseudophakic, 5 eyes phakic and 1 aphakic.

Early postoperatively, mean IOP reduced to  $7.7 \pm 3.0$  mmHg (75.8% reduction). At final follow-up (mean 17.7 months) mean IOP was  $12.0 \pm 3.8$  mmHg (62.5% reduction) on  $0.2 \pm 0.6$  medications.

Six eyes (24%) required bleb revision at mean 28 weeks and therefore were categorized as failure. One eye failed despite bleb revision and restart of topical ocular hypotensive medication. Three other eyes (12%) had IOP spikes with uveitis flareups. Transient hypotony complications occurred in 32%. At final follow-up, 18 eyes (72%) achieved complete success and one eye (4%) qualified success.

**Conclusion** The XEN<sup>®</sup> gel stent effectively reduced IOP in uncontrolled uveitic glaucoma, with 72% complete success. Bleb revision was required in 24%. IOP spikes occurred in 12% despite functioning blebs. Further follow-up is needed to determine long-term outcomes.

Keywords  $XEN^{\textcircled{B}}$  implant  $\cdot$  Glaucoma  $\cdot$  Uveitis  $\cdot$  Bleb revision

Charlotte Evers charlotte.evers@uniklinik-freiburg.de

<sup>2</sup> ADMEDICO Eye Center, Olten, Switzerland

Eye Center, Medical Center – University of Freiburg, Faculty of Medicine, University of Freiburg, Killianstraße 5, 79106 Freiburg, Germany

### Key messages

#### What is known:

• The XEN<sup>®</sup> stent is effective in lowering intraocular pressure in primary open angle glaucoma, which is its labeled indication

### What is new:

- The XEN<sup>®</sup> stent also effectively and safely reduces intraocular pressure in eyes with refractory uveitic glaucoma, an off-label use
- Bleb revision surgery may be required within months after XEN® implantation
- XEN®-45 stent did not fully prevent IOP spikes during uveitis flares

# Introduction

Glaucoma surgery in patients with uveitic glaucoma is particularly challenging. Pre-damaged tissue due to chronic/recurrent inflammation and possible perioperative uveitis flare-ups as well as high risk of scarring limit the chances of success.

To reduce the risk of intra- and postoperative complications, surgery should be minimally invasive, but still aim for a clear reduction of the mostly very high preoperative IOP. Compared to classical filtration surgery, the implantation of a XEN<sup>®</sup>-45 gel stent (Allergan, an Abbvie company, Irvine, CA, USA) is less invasive regarding iatrogenic trauma to iris, sclera and conjunctiva and may have a better safety profile.

The hollow cylindrical implant made of cross-linked collagen from porcine gelatin is injected ab interno via a clear corneal incision. The stent then drains fluid from the anterior chamber to the subconjunctival space. It has a length of 6 mm and a lumen of 45  $\mu$ m. According to the Hagen-Poiseuille equation it has a pressure resistance of 6–8 mmHg [1].

XEN<sup>®</sup>-45 gel stent has been used successfully in primary open angle glaucoma [2–7], which it is labelled for. But there is limited data on its use in uveitic glaucoma (off-label use). Effectiveness for this indication has been shown in an exploratory prospective case series [8], as well as in urgent management [9].

We herein present our data of XEN<sup>®</sup>-45 gel stent implantation for uveitic glaucoma in a tertiary center in Germany.

# Methods

### **Study patients**

XEN<sup>®</sup>-45 gel stent (Allergan, an Abbvie company, Irvine, CA, USA) was implanted in 25 eyes of 24 patients with medically uncontrolled uveitic glaucoma by two surgeons (JL and CE). Patients were 17 to 79 years old (mean age: 55.4 years) at

the time of XEN<sup>®</sup> implantation. The prerequisites for XEN<sup>®</sup> implantation were a clear cornea, an open iridocorneal angle and an unscarred, mobile conjunctiva at the implantation site. Although surgery was preferably performed in eyes with controlled inflammation for at least one month, some urgent cases were done without meeting this timeline. Minimum follow-up required for inclusion was 3 months.

### Surgical technique

The XEN<sup>®</sup>-45 gel stent was implanted ab interno via a clear corneal incision. Prior to implantation, a small amount of balanced salt solution, but no viscoelastic, was injected to widen the sub-Tenon's space in the target quadrant. No blunt dissection of the conjunctiva was performed at the time of XEN<sup>®</sup> implantation. After implantation and removal of intracameral viscoelastic, the anterior chamber was washed out with 1 ml of 4 mg/ml dexamethasone. We also injected 0.1 ml of 0.2 mg/ml mitomycin C subconjunctivally. If the subconjunctival portion of the XEN<sup>®</sup> stent demonstrated restricted mobility, primary needling with a 27 gauge needle was performed. Postoperative treatment consisted of topical glucocorticoid drops (usually 1 mg/ml dexamethasone) 4–5×daily and tapered based on the degree of postoperative conjunctival injection and intraocular inflammation.

Postoperative needling was undertaken if the XEN<sup>®</sup> stent was encapsulated subconjunctivally but at the discretion of the surgeon could likely be released by needling alone. The criteria for bleb revision were signs of a dysfunctional bleb due to fibrotic tissue inhibiting the outflow through the subconjunctival portion of the XEN<sup>®</sup> stent.

For open conjunctival bleb revision, a conjunctival peritomy was made at the limbus, followed by careful dissection of fibrotic tissue around the XEN<sup>®</sup> stent. After verifying good flow through the XEN<sup>®</sup> stent, it was placed underneath the Tenon's fascia. Finally, the conjunctiva was closed with 7–0 Vicryl sutures, and 0.1 ml of dexamethasone 4 mg/ml was injected subconjunctivally.

After postoperative needling and bleb revision, patients received subconjunctival 5-fluorouracil injections (1 ml of 1% solution) for three consecutive days following surgery and again a course of glucocorticoid eye drops.

# Outcome measures, definition of successs and failure

The primary outcome measure was the final IOP and IOP reduction compared to baseline. Secondary outcome measures were the long-term requirement for IOP lowering medication, bleb revision surgery or secondary glaucoma surgery and complications.

Success was defined as a final IOP  $\leq$  18 mmHg and an IOP reduction  $\geq$  20% without (complete success) or with (qualified success) ocular hypotensive medications. Failure was defined as persistently elevated IOP > 18 mmHg, an IOP reduction < 20% compared to baseline, or the need for open conjunctival bleb revision. Needling was not considered evidence of failure in this analysis. Complete failure was defined as the need for further glaucoma surgical intervention.

### **Statistical analysis**

The success of XEN<sup>®</sup> gel stent implantation was determined using descriptive statistics, including Kaplan–Meier estimations of event rates over time. The criteria for failure in the Kaplan–Meier analysis were revision surgery with conjunctival dissection or restart of topical ocular hypotensive treatment. Both eyes were included in the analysis for patients undergoing bilateral XEN<sup>®</sup> implantation.

### Results

### **Preoperative IOP and glaucoma treatment**

Eighteen eyes (72%) had previous glaucoma surgery, 7 of these multiple surgeries, including Trabectome<sup>®</sup> (n = 18), cyclophotocoagulation (n = 4), Baerveldt implantation (n = 2) and selective laser trabeculoplasty (n = 1) (Table 1). Nineteen eyes were pseudophakic, 5 eyes phakic and 1 eye aphakic. In the two eyes with previous Baerveldt implants, the drainage devices had been placed in the inferior nasal quadrant. We were careful to implant the XEN® stents in the superior nasal quadrant away from the area of tuberelated scarring.

Mean preoperative IOP was  $35.3 \pm 10.9$  mmHg (range 20–60 mmHg) despite maximum tolerable medication

(Tables 1, 2, and 3). Preoperative medication consisted of  $2.9 \pm 0.9$  topical ocular hypotensive agents and in 19 of 25 cases (76%) patients received adjunctive oral acetazolamide of variable dosage. The patient with a preoperative IOP of 20 mmHg had prior documented IOP of 30 mmHg on maximum tolerable topical treatment before additional acetazolamide lowered it to 20 mmHg. The patient with a preoperative IOP of 21 mmHg had advanced and progressive glaucoma and was on maximum tolerable IOP-lowering treatment. All other eyes had uncontrolled IOPs over 21 mmHg.

### **Uveitis types and treatment**

The uveitis types included Fuchs uveitis syndrome (n=7), herpetic anterior uveitis (n=7), Posner-Schlossmann syndrome (n=4), and others (n=7) such as ocular sarcoidosis, juvenile idiopathic arthritis associated uveitis, intermediate uveitis, tuberculosis-associated uveitis and idiopathic chronic/recurrent anterior uveitis (Table 1).

At the time of surgery, 19 eyes (76%) were on one or more topical medications for their uveitis including glucocorticoids (n = 12, 48%), non-steroidal anti-inflammatory drugs (n = 4, 16%) and antiherpetic gels/ointments (n = 6,24%). Additionally, 7 of the 25 cases (28%) were on systemic anti-inflammatory or antiherpetic treatment for their uveitis. This included valganciclovir (n = 3, with 1 also on prednisolone), valaciclovir (n = 2), tocilizumab and methotrexate (n = 1) and mycophenolate sodium (n = 1).

### **Postoperative data**

Early postoperatively (mean  $2.8 \pm 1.2$  days), mean IOP reduced to  $7.7 \pm 3.0$  mmHg (range 1.8 to 13 mmHg), representing a  $77.7\% \pm 12.3\%$  reduction (range 48.5 to 93%). IOP-lowering medications were discontinued in all eyes.

The mean postoperative follow-up amounted to  $17.7 \pm 11.3$  months (range 3–44 months).

Fourteen of 25 eyes (56%) had an early postoperative IOP < 6 mmHg, but only 3 eyes (12%) for more than 2 weeks. Contact lenses were used for up to 3 weeks in three cases of hypotony with hyperfiltration. Transient (less than two weeks) hypotony-related maculopathy occurred in 5 eyes (20%) and choroidal effusions in 3 eyes (12%).

No cases of persisting hypotony complications were seen, including in eyes with prior cyclodestruction or aqueous shunts, nor in the eye with final IOP of 5 mmHg.

Six eyes (24%) underwent open conjunctival bleb revision at a mean of 6.5 months (range 0.6 to 16.1 months) for impaired drainage due to occlusion of the stent lumen with Tenon's fascia or subconjunctival scarring in 5 eyes and iris contact of the XEN<sup>®</sup> stent in 1 eye (Figs. 1, and 2, Table 2). These eyes were considered failures.

Case	Type of uveitis	Previous glaucoma surgeries (number of previous glaucoma surgeries)	coma nber of coma	IOP at baseline (mmHg)	IOP after 6 months (mmHg)	IOP reduction after 6 months (%)	IOP after one year (mmHg)	IOP reduction IOP at final after one year follow-up (%) (mmHg)		IOP reduction at final follow-up (%)	Follow-up period (months)	decimal visual acuity at baseline	decimal visual acuity at final follow-up
8	Herpetic ante- rior uveitis	Trabectome	(1)	28			13	53.6	14	50.0	28	1.0	1.0
0	Posner Schloss- mann Syndrome		0	55	Π	80.0			11	80.0	Ŋ	0.5	1.0
ŝ	Fuchs Uveitis Syndrome	Trabectome	(1)	48	12	75.0	13	72.9	14	70.8	18	1.0	0.63
4	Idiopathic anterior uveitis		0	38	20	47.4	23	39.5	10	73.7	35	0.63	0.32
5	Fuchs Uveitis Syndrome	Trabectome, Baerveldt- implant	(7)	31	14	54.8	12	61.3	11	64.5	44	0.7	0.63
Q	Posner Schloss- mann Syndrome	I	0	38	30	21.1	15	60.5	17	55.3	34	1.0	1.0
٢	Ocular Sar- coidosis	Trabectome	(1)	28			18	35.7	18	35.7	12	0.8	0.8
×	Idiopathic anterior uveitis	1	0	21	×	61.9	11	47.6	6	57.1	15	0.4	0.5
6	Juvenile idiopathic arthritis associated uveitis	Trabectome, 1 × Cyclo- photoco- agulation	(3)	26	×		×	69.2	10	61.5	32	0.1	0.1
10	Fuchs Uveitis Syndrome	Trabectome	(1)	60		69.2			16	73.3	4	0.4	0.4
11	Fuchs Uveitis Syndrome	Trabectome	(1)	38			40	-5.3	٢	81.6	14	1.0	0.8
12	Fuchs Uveitis Syndrome	Trabectome, Selec- tive Laser Trabeculo- plasty	3	32					6	71.9	4	0.8	0.6

year (mmHg) after one year follow-up at final (%) (mmHg) follow-up (%) 24 -20.0 21 -5.0	; <u>`</u>	after 6 months (%)	6 months after 6 months (mmHg) (%)	onths after 6 months
21				previous glaucoma (mmHg) (%) surgeries)
	24	20.0	16	
8 83.7			6	(1) 49
5 79.2			4	(11) 24
22 33.3 10 69.7	22		13	(1) 33
11 76.1 13 71.7	11	78.3	10	
9 78.6 10 76.2	6	73.8	11	
9 72.7 11 66.7	6	63.6	12	
9 62.5 11 54.2	6	75.0	Q	
12 50.0 11 54.2	12	50.0	12	
17 43.3		40.0	18	
16 54.3		57.1	15	
10 80.0			0	(0) 50

941

Table	Table 1 (continued					
Case	Case Type of	Previous glaucoma	IOP at baseline IOP after IOP reduction IOP	IOP after	IOP reduction	IOP
	mveitis	curranies (number of (mmHa)	$(mmH_{\alpha})$	6 monthe	6 months after 6 months wear	VPOL

 Springer

Case	Case Type of uveitis	Previous glaucoma IOP at ba surgeries (number of (mmHg) previous glaucoma surgeries)	oma lber of oma	Previous glaucoma IOP at baseline IOP after IOP after IOP after IOP reduction IOP reduction Follow-up   surgeries (number of (mmHg) 6 months after 6 months year (mmHg) after one year follow-up at final period (months)   previous glaucoma (mmHg) (%) (%) (mmHg) follow-up (%)	IOP after 6 months (mmHg)	IOP after IOP reduction IOP after one IOP reduction IOP at final   6 months after 6 months year (mmHg) after one year follow-up   (mmHg) (%) (mHg)	IOP after one year (mmHg)	IOP reduction after one year (%)	IOP at final follow-up (mmHg)	IOP at final IOP reduction follow-up at final (mmHg) follow-up (%)			decimal visual acuity at final follow-up
25	Herpetic ante- rior uveitis	Herpetic ante- Trabectome (1) 30 rior uveitis	(]	30					12	60.0	e	0.2	0.4
mean			(1.4) 35.3	35.3	13.5	57.8	15.6	49.3	12.0	62.5	17.7	0.6	0.6
	a: Right and left eye of the same patient	ft eye of the											

In the patient who had iris contact with the XEN<sup>®</sup> stent, we performed YAG iridotomy on postoperative day 29 after noting iris touch of the stent. However, the XEN® implant function remained reduced afterwards. Therefore, on postoperative day 39, the patient ultimately underwent open conjunctival bleb revision surgery to reposition the stent.

Primary needling was performed in one patient, who thereafter had good bleb function and did not need open conjunctival bleb revision. Another patient underwent secondary needling one week after XEN<sup>®</sup> implantation, but still needed open conjunctival bleb revision two and a half weeks after XEN<sup>®</sup> implantation.

No eyes required further glaucoma surgery during the study period (complete failure).

Three eyes (12%) restarted topical antiglaucomatous medications at mean 8.9 months (range 5.5 to 11.4 months) (Fig. 2). Two had prior bleb revision; one remained a failure despite revision and medications. At final follow-up, the mean number of topical antiglaucomatous agents per eye was  $0.2 \pm 0.6$  (93.1% reduction).

One of the post-Baerveldt eyes did require bleb revision and later restarted medications, indicating a more guarded prognosis after multiple surgeries. However, the other eye with a Baerveldt implant maintained an IOP of 11 mmHg at 44 months post-XEN<sup>®</sup> implantation without further intervention.

At final follow-up (mean 17.7 months, 25 eyes), mean IOP was  $12.0 \pm 3.8$  mmHg (range 5 to 21 mmHg), representing a  $62.5 \pm 18.9\%$  reduction (range -5 to 84%). Follow-up data at approximately 6 and 12 months were available for 15 and 16 eyes, respectively (Table 1). At around 6 months, mean IOP was  $13.5 \pm 5.9$  mmHg (range 6–30 mmHg) with a  $57.8 \pm 19.3\%$ mean reduction. At approximately 12 months, mean IOP was  $15.6 \pm 8.3$  mmHg (range 8–40 mmHg), with a  $49.3 \pm 28.1\%$ mean reduction.

The IOP values at 6 and 12 months include eyes that subsequently underwent bleb revision or had IOP spikes from uveitis flare-ups.

At final follow-up, eyes that underwent bleb revision surgery had a mean IOP of  $13.3 \pm 5.1$  mmHg (range 7–21 mmHg), representing a  $54.4 \pm 30.9\%$  reduction (range -5 to 82%).

The course of postoperative IOP for each eye is presented in Fig. 2, IOP outcomes are summerized in Table 3.

Postoperatively, 9 of 25 eyes (36%) received intensified topical steroid treatment with up to hourly application for conjunctival injection or high uveitis flare-up risk. Three eyes (12%) received adjunctive atropine eye drops once or twice daily for transient hypotony with flattened anterior chamber.

One eye (4%) with recurrent herpetic uveitis and a history of multiple surgeries including Baerveldt implant developed an early postoperative uveitis flare-up with IOP increase to 34 mmHg and macular edema, requiring intensified topical, oral and intravitreal steroids as well as oral valaciclovir. This eye also showed early bleb dysfunction and underwent surgical revision

Table 2	Outcome 1	measures and cun	Table 2     Outcome measures and cumulative success rates at final follow-up	at final follow-u	dı							
Case	IOP at baseline (mmHg)	IOP at final follow-up (mmHg)	IOP reduction at final follow-up (%)	bleb revision	secondary glaucoma surgery	final IOP ≤ 18 mmHg	final IOP≤14 mmHg	final IOP≥6 mmHg	IOP reduc- tion≥20%	complete success	qualitative success	failure
1	28	14	50.0	ı	1	x	x	x	X	x	. 1	
2	55	11	80.0	ı		х	х	х	х	х	ı	
б	48	14	70.8	x		x	x	x	x		ı	x
4	38	10	73.7		ı	x	x	x	x	x	ı	
5	31	11	51.6	ı		х	х	х	х	х	ı	
9	38	17	60.5	x	I	x		x	x	ı	I	×
7	28	18	35.7		ı	x		x	x		x	
8	21	6	57.1		I	x	x	х	x	x	I	
6	26	10	65.4	ı		х	х	х	х	х	ı	
10	60	16	73.3	ı	I	x	1	x	x	x	I	1
11	38	7	81.6	x	ı	x	x	x	x		ı	x
12	32	6	71.9		I	x	x	х	x	x	I	
13	20	21	-5.0	x	I			x	I	ı	I	×
14	49	8	83.7	ı		х	x	x	x	х		
15	24	5	54.2	ı		х	х	,	х	х	ı	
16	33	10	69.7	х		x	x	x	x			x
17	46	13	71.7	ı		x	x	x	x	x		
18	33	10	73.8	ı		х	x	x	x	х		
19	24	1x	63.6	ı		X	х	х	x	Х	ı	
20	50	11	75.0	x	ı	x	x	x	x	,	ı	x
21	24	10	88.0	ı	ı	x	х	х	x	X	ı	
22	30	11	54.2	ı		X	х	х	x	Х	ı	
23	30	12	60.0	ı		x	x	x	x	x		
24	35	17	43.3	ı		x	1	x	x	x		
25	38	16	54.3	ı		x	ı	х	х	х		
mean	35.3	12.0	62.5									
				6/25	0/25	24/25	19/25	24/25	24/25	18/25	1/25	6/25
				24%	%0	<b>66%</b>	19%	<b>36</b> %	<i>2</i> 6%	72%	4%	24%

Table 3     IOP values, percentual       IOP reduction and number of		mean±SD	range
IOP lowering agents	preoperative IOP	35.3 ± 10.9 mmHg	20–60 mmHg
	early postoperative IOP	$7.7 \pm 3.0 \text{ mmHg}$	1.8-13 mmHg
	early postoperative IOP reduction	$77.7 \pm 12.3\%$	48.5-93.0%
	IOP at around 12 months	$15.6 \pm 8.3 \text{ mmHg}$	8–40 mmHg
	IOP reduction at around 12 months	$49.3 \pm 28.1\%$	-20.0-78.6%
	IOP at final follow-up	$12.0 \pm 3.8 \text{ mmHg}$	5–21 mmHg
	IOP reduction at final follow-up	$62.5 \pm 18.9\%$	-5.0-84%
	number of topical IOP lowering agents		
	- preoperative	$2.9 \pm 0.9$	1-4
	- at final follow-up	$0.2 \pm 0.6$	0–2

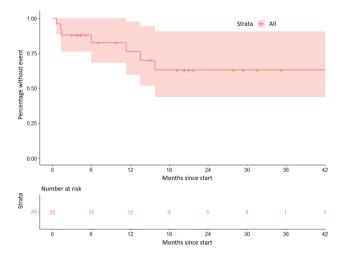

Fig. 1 Kaplan–Meier curve showing the percentage of either open conjunctival bleb revision or restart of topical IOP lowering medication over time. Steps indicate events, ticks indicate eyes lost to follow-up. The shaded area represents the 95% confidence interval

at 1.4 months. The cause of bleb dysfunction in this case was unclear, but was unlikely due to luminal occlusion by inflammatory cells and debris, since there was free flow through the stent during revision surgery. The same patient restarted long-term topical antiglaucomatous treatment 5.6 months after XEN<sup>®</sup> implantation but failed a final IOP  $\leq$  18 mmHg.

Three other eyes had temporary IOP spikes > 18 mmHg (less than 2 consecutive visits) during uveitis flare-ups despite functioning blebs but settled with anti-inflammatory/ antiherpetic treatment.

One eye developed cystoid macular edema responsive to topical steroids.

Mean decimal visual acuity was  $0.6 \pm 0.4$  preoperatively,  $0.6 \pm 0.3$  at the 1-year follow-up and  $0.6 \pm 0.3$  at the last follow-up, respectively (Table 1).

At final follow-up, 18 eyes (72%, 95% confidence interval (CI): 50–88%) achieved complete success (IOP  $\leq$  18 mmHg without medications), one eye (4%, 95% CI: 0–20%) qualified success and six eyes (24%, 95% CI: 9–45%) failed (Table 4).

Follow-up data for about 6 months and 12 months after XEN<sup>®</sup> implantation are available for 15 and 16 eyes, respectively. At

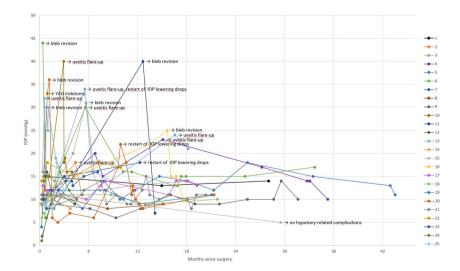

**Fig. 2** Course of postoperative IOP for every eye

	around 6 mc after XEN®		on	around 12 m after XEN®		on	at final follo (after 17.7 <u>+</u>	-	nths)
Complete success	11/15 eyes	73.3%	95% CI: 45–92%	10/16 eyes	62.5%	95% CI: 35–85%	18/25 eyes	72.0%	95% CI: 50–88%
Qualified success	0/15 eyes	0.0%	95% CI: 0–22%	1/16 eyes	6.25%	95% CI: 0–30%	1/25 eyes	4.0%	95% CI: 0–20%
Failure	4/15 eyes	26.7%	95% CI: 8–55%	5/16 eyes	31.25%	95% CI: 11–59%	6/25 eyes	24.0%	95% CI: 9–45%
Complete failure	0/15 eyes	0.0%	95% CI: 0–22%	0/16 eyes	0.0%	95% CI: 0–21%	0/25 eyes	0.0%	95% CI: 0–14%

Table 4 Cumulative success rates at different times after surgery

approximately 6 months, 11 of 15 eyes (73.3%, CI 95% 45–92%) had complete success and 4 eyes (26.7%, 95% CI 8–55%) failed. At around 12 months, 10 of 16 eyes (62.5%, 95% CI 35–85%) showed complete success, one eye (6.25%, 95% CI 0–30%) qualified success and five eyes (31.25%, 95% CI 0–21%) failed.

## Discussion

In this retrospective case series, XEN<sup>®</sup>-45 gel stent implantation effectively reduced IOP in eyes with medically uncontrolled uveitic glaucoma, including many with previous other glaucoma surgery. Preoperative IOP-lowering medications were reduced in all eyes and no secondary glaucoma surgery was required in the study period. However, XEN<sup>®</sup>-45 stent did not fully prevent IOP spikes during uveitis flares. The new XEN<sup>®</sup>-63 with a larger lumen may better control IOP during inflammation in future.

In this study, 24% of eyes required bleb revision surgery after XEN<sup>®</sup> implantation. This highlights the need for close monitoring and management postoperatively.

Outcomes of bleb revision were generally favorable, with eyes achieving a mean IOP reduction of 54.4% after revision. This indicates bleb dysfunction can often be effectively treated with surgical revision.

However, one eye did fail to achieve IOP control even after bleb revision and restarting medications. This demonstrates revision may not always rescue a failing bleb or stent.

The efficacy of bleb revision surgery underscores the importance of early identification and prompt intervention when signs of dysfunction occur. Timely revision appears to offer a second chance at success.

There is one prospective case series of XEN<sup>®</sup>-45 implant for medically uncontrolled uveitic glaucoma (n = 24) with a 12 month follow-up by Sng et al. [8]. Compared to our study, needling was performed more often in this study. We sometimes perform needling in case of a subconjunctivally encapsulated XEN<sup>®</sup> stent, but generally prefer open conjunctival bleb revision over needling, which explains the lower rate of needling in our study. Furthermore, postoperative needling in the Sng et al. study was performed as a slit-lamp procedure whereas we perform postoperative needling in the operating room. The rate of open conjunctival bleb revision was similar in both studies (5 of 24 compared to 6 of 25 eyes). However, it may be underestimatid in our study due to missing follow-up data. Sng et al. reported a low incidence of potencially sight-threatening complications, including bleb-related ocular infection and persistent hypotony.

Another retrospective case series (n=37) showed effectiveness of the XEN<sup>®</sup>-45 stent also in urgent management of uveitic glaucoma without significant uveitis flare-up [9]. During a mean follow-up time of 16.7 months (range: 12–32 months) 13.5% of the patients underwent secondary glaucoma-related surgery, wich was not performed in any of our cases during a mean follow-up time of 17.7 months.

In patients with uveitic glaucoma, minimally-invasive iridocorneal angle based glaucoma surgery with the Trabectome<sup>®</sup> was effective and feasible in a previous retrospective case series from our department (n=24)[10], as well as case series from other departments [11, 12]. However, some of these patients over time need additional surgery. In this case series of XEN<sup>®</sup>-45 implantation, a majority of 72% (18/25) previously underwent Trabectome<sup>®</sup> surgery. Kiessling et al. have shown that trabeculectomy ab interno with the Trabectome<sup>®</sup> does not interfere with following XEN<sup>®</sup>-45 implantation in non-uveitic pseudophakic eyes [13]. Our case series is too small to prove a difference between eyes with or without previous Trabectome<sup>®</sup> surgery. However, also in eyes with uveitic glaucoma, Trabectome<sup>®</sup> does not seem to interfere with XEN<sup>®</sup>-45 implantation.

XEN<sup>®</sup>-45 implantation provides an additional outflow pathway to the subconjunctival space via the stent, whereas Trabectome<sup>®</sup> surgery only reduces outflow resistance by removing trabecular meshwork in front of Schlemm's canal. Therefore, XEN®-45 implantation can achieve a more pronounced reduction of IOP on the one hand, but has an increased risk of postoperative hypotony compared to Trabectome<sup>®</sup> surgery on the other hand. Consequently, XEN<sup>®</sup> implantation should be compared to classical trabeculectomy rather than Trabectome<sup>®</sup> surgery.

Results of classical trabeculectomy ab externo in uveitic glaucoma show some variability: Some studies found good long-term outcomes comparable to nonuveitic glaucoma [14, 15], even without antimetabolite use [16]. However, in another study, trabeculectomy with mitomycin C in uveitic glaucoma patients was not as successful as in nonuveitic glaucoma patients [17]. Eyes of uveitis patients probably are more prone to tissue fibrosis and scarring, increasing their risk for outflow obstruction after trabeculectomy ab externo.

Compared to classical filtration surgery, XEN<sup>®</sup> implantation is less invasive with reduced trauma to the iris, sclera and conjunctiva, potentially resulting in less postoperative inflammation [18–21]. Sutures are not necessary except for bleb revision with conjunctival dissection. The duration of surgery is usually shorter with the XEN<sup>®</sup> implant. Both procedures show comparable efficacy [22, 23], leading to significant reduction of IOP and IOP-lowering medication burden. Although short-term IOP reduction is generally more pronounced after XEN® implantation, long-term IOP reduction is more pronounced after trabeculectomy [18, 19]. Marcos Parra et al. showed that complications are more frequent after trabeculectomy for primary open-angle glaucoma compared to XEN<sup>®</sup> implantation [24]. However, other studies showed that reintervention rate, including both needling and revision surgery with conjunctival dissection, is higher after XEN® implantation compared to other glaucoma filtering surgery [25, 26]. Basílio et al. showed non-inferiority of medium-term quality of life after XEN® implantation compared to trabeculectomy after median 12 months [27].

The introduction of foreign material into the eye may be seen as a disadvantage, but the organic material of the XEN<sup>®</sup> gel stent appears to be well tolerated even in uveitic eyes. The small 45  $\mu$ m inner diameter of the implant suggests a potential risk of occlusion by inflammatory material like fibrin or clogging by inflammatory cells and debris. However, this study could not demonstrate evidence of luminal occlusion or clogging by inflammation.

The Preserflo<sup>®</sup> is another stent for drainage of intraocular fluid to the subconjunctival space. It differs from XEN<sup>®</sup> in terms of material (biocompatible, synthetic polymer), lumen diameter (70  $\mu$ m) and route of implantation (ab externo). A retrospective case series by Triolo et al. showed favorable efficacy and safety of Preserflo<sup>®</sup> in the treatment of refractory uveitic glaucoma after three years [28].

Glaucoma drainage device implantation is more invasive compared to XEN<sup>®</sup> implantation, but has been shown to be effective and safe for uveitic glaucoma [29–31]. In a retrospective analysis, our study group analyzed the success of Baerveldt 250 implantation in uveitic glaucoma when other interventions had already failed [32]. No further glaucoma-related surgery was required in 75% of eyes within a follow-up period of almost 2 years and at final followup 58.3% maintained or improved their visual acuity. In a retrospective study comparing Ahmed versus Baerveldt glaucoma drainage devices for uveitic glaucoma, a higher complete success rate and significantly greater reduction in mean IOP and number of medications were observed with the Baerveldt, but with a higher rate of complications including hypotony [33]. These drainage devices remain as an option after XEN<sup>®</sup> failure or if XEN®<sup>®</sup> implantation is not deemed to succeed, for example in cases of pre-existing subconjunctival scarring.

Another option of glaucoma surgery in cases of subconjunctival scarring are supraciliary implants. However, there is insufficient data on the use of supraciliary shunts in uveitic glaucoma patients. Additionally, there are several reports of granulomatous inflammation or foreign body reaction after CyPass<sup>®</sup> implantation, documented histologically after stent explantation, often due to endothelial cell loss [34, 35].

Our study is limited by the small number of cases and short follow-up period. Some patients were followed outside the study center during the follow-up period, leading to incomplete data capture, which may under- or overestimate failure rates and IOP values at later follow-ups. However, it is reassuring that IOP values remained between 5-21 mmHg among patients with available data after 18 months. No additional revision surgeries were reported beyond 16 months, suggesting stable long-term IOP control was achieved for some patients. Furthermore, the evaluation of surgical success is limited to IOP values and does not provide data on stabilization or progression of glaucomatous damage. There was broad variation in baseline parameters including glaucoma severity, uveitis type, prior interventions, and lens status. Multiple prior glaucoma surgeries, as was the case in most of our cohort, is a prognostically unfavorable factor [36].

It should be noted that the XEN<sup>®</sup> implant is not yet approved for uveitis patients (off-label use). However, our study provides further evidence for the efficacy of this approach.

# Conclusion

In conclusion, this retrospective case series provides realworld data on outcomes of the XEN<sup>®</sup>-45 gel stent for medically uncontrolled uveitic glaucoma. The study found XEN<sup>®</sup> implantation effectively reduced IOP from a mean of 35.3 mmHg preoperatively to 12.0 mmHg at final follow-up of 17.7 months on average. This represented a mean IOP reduction of 62.5% in the full cohort. Complete success with IOP  $\leq$  18 mmHg without medications was achieved in 72% of eyes. Bleb revision surgery was required in 24% of eyes. It generally had good outcomes, with eyes that underwent revision achieving a mean 54.4% IOP reduction and mean IOP of 13.3 mmHg at final follow-up.

The XEN<sup>®</sup>-45 stent may not sufficiently control IOP to completely avoid spikes during uveitis flare-ups, as 12% of eyes experienced transient IOP elevations despite patent blebs. The newer XEN<sup>®</sup>-63 stent, with a larger lumen diameter, may help better control IOP during inflammation.

In eyes with uveitic glaucoma, the XEN<sup>®</sup> stent shows promise as a minimally invasive option for IOP reduction but requires meticulous postoperative management. Further research with extended follow-up is warranted to elucidate long-term surgical success, necessity of postoperative interventions and complications for this complex patient population.

**Funding** Open Access funding enabled and organized by Projekt DEAL. No funding was received for this research.

### Declarations

Ethical approval All procedures performed in studies involving human participants were in accordance with the ethical standards of the University of Freiburg and with the 1964 Helsinki declaration and its later amendments or comparable ethical standards. Approval was granted by the Ethics Committee of the University of Freiburg (No 21-1202\_02).

**Informed consent** Patient consent was waived, because it was not required by law for this study.

**Conflict of interest** CE has received a travel grant and JL has received honorary from Allergan/Abbvie.

All other authors certify that they have no affiliations with or involvement in any organization or entity with any financial interest or nonfinancial interest in the subject matter or materials discussed in this manuscript.

**Open Access** This article is licensed under a Creative Commons Attribution 4.0 International License, which permits use, sharing, adaptation, distribution and reproduction in any medium or format, as long as you give appropriate credit to the original author(s) and the source, provide a link to the Creative Commons licence, and indicate if changes were made. The images or other third party material in this article are included in the article's Creative Commons licence, unless indicated otherwise in a credit line to the material. If material is not included in the article's Creative Commons licence and your intended use is not permitted by statutory regulation or exceeds the permitted use, you will need to obtain permission directly from the copyright holder. To view a copy of this licence, visit http://creativecommons.org/licenses/by/4.0/.

## References

- Lewis RA (2014) Ab interno approach to the subconjunctival space using a collagen glaucoma stent. J Cataract Refract Surg 40:1301–1306. https://doi.org/10.1016/j.jcrs.2014.01.032
- 2. Galal A, Bilgic A, Eltanamly R, Osman A (2017) XEN Glaucoma implant with Mitomycin C 1-Year Follow-Up: Result and

complications. J Ophthalmol 2017:5457246. https://doi.org/10. 1155/2017/5457246

- Tan SZ, Walkden A, Au L (2018) One-year result of XEN45 implant for glaucoma: efficacy, safety, and postoperative management. Eye (Lond) 32:324–332. https://doi.org/10.1038/eye.2017.162
- Reitsamer H, Sng C, Vera V et al (2019) Two-year results of a multicenter study of the ab interno gelatin implant in medically uncontrolled primary open-angle glaucoma. Graefes Arch Clin Exp Ophthalmol 257:983–996. https://doi.org/10.1007/ s00417-019-04251-z
- Reitsamer H, Vera V, Ruben S et al (2022) Three-year effectiveness and safety of the XEN gel stent as a solo procedure or in combination with phacoemulsification in open-angle glaucoma: a multicentre study. Acta Ophthalmol 100:e233–e245. https://doi. org/10.1111/aos.14886
- Lenzhofer M, Kersten-Gomez I, Sheybani A et al (2019) Four-year results of a minimally invasive transscleral glaucoma gel stent implantation in a prospective multi-centre study. Clin Exp Ophthalmol 47:581–587. https://doi.org/10.1111/ceo.13463
- Schargus M, Theilig T, Rehak M et al (2020) Outcome of a single XEN microstent implant for glaucoma patients with different types of glaucoma. BMC Ophthalmol 20:490. https://doi.org/10. 1186/s12886-020-01764-8
- Sng CC, Wang J, Hau S et al (2018) XEN-45 collagen implant for the treatment of uveitic glaucoma. Clin Exp Ophthalmol 46:339– 345. https://doi.org/10.1111/ceo.13087
- Qureshi A, Jones NP, Au L (2019) Urgent management of secondary Glaucoma in Uveitis Using the Xen-45 Gel Stent. J Glaucoma 28:1061–1066. https://doi.org/10.1097/IJG.000000000001389
- Anton A, Heinzelmann S, Neß T et al (2015) Trabeculectomy ab interno with the Trabectome® as a therapeutic option for uveitic secondary glaucoma. Graefes Arch Clin Exp Ophthalmol 253:1973–1978. https://doi.org/10.1007/s00417-015-3102-3
- Pahlitzsch M, Torun N, Gonnermann J et al (2015) Trabeculectomy ab interno (trabectome): yet another possibility in the treatment of uncontrolled glaucomatocyclitic crisis under systemic valganciclovir therapy? Eye (Lond) 29:1335–1339. https://doi. org/10.1038/eye.2015.112
- Swamy R, Francis BA, Akil H et al (2020) Clinical results of ab interno trabeculotomy using the trabectome in patients with uveitic glaucoma. Clin Exp Ophthalmol 48:31–36. https://doi.org/ 10.1111/ceo.13639
- Kiessling D, Rennings C, Hild M et al (2021) Impact of failed ab-interno trabeculectomy (trabectome) on subsequent XEN45 gel stent implantation in pseudophakic eyes. Int Ophthalmol 41:4047–4053. https://doi.org/10.1007/s10792-021-01977-w
- Ceballos EM, Beck AD, Lynn MJ (2002) Trabeculectomy with antiproliferative agents in uveitic glaucoma. J Glaucoma 11:189– 196. https://doi.org/10.1097/00061198-200206000-00005
- Towler HM, McCluskey P, Shaer B, Lightman S (2000) Longterm follow-up of trabeculectomy with intraoperative 5-fluorouracil for uveitis-related glaucoma. Ophthalmology 107:1822–1828. https://doi.org/10.1016/s0161-6420(00)00351-1
- Stavrou P, Murray PI (1999) Long-term follow-up of trabeculectomy without antimetabolites in patients with uveitis. Am J Ophthalmol 128:434–439. https://doi.org/10.1016/s0002-9394(99)00185-3
- Noble J, Derzko-Dzulynsky L, Rabinovitch T, Birt C (2007) Outcome of trabeculectomy with intraoperative mitomycin C for uveitic glaucoma. Can J Ophthalmol 42:89–94. https://doi.org/10. 3129/canjophthalmol.06-124
- Wagner FM, Schuster AK, Munder A et al (2022) Comparison of subconjunctival microinvasive glaucoma surgery and trabeculectomy. Acta Ophthalmol 100:e1120–e1126. https://doi.org/10. 1111/aos.15042
- 19. Theilig T, Rehak M, Busch C et al (2020) Comparing the efficacy of trabeculectomy and XEN gel microstent implantation for the

treatment of primary open-angle glaucoma: a retrospective monocentric comparative cohort study. Sci Rep 10:19337. https://doi. org/10.1038/s41598-020-76551-y

- Teus MA, Paz Moreno-Arrones J, Castaño B et al (2019) Optical coherence tomography analysis of filtering blebs after long-term, functioning trabeculectomy and XEN® stent implant. Graefes Arch Clin Exp Ophthalmol 257:1005–1011. https://doi.org/10. 1007/s00417-019-04272-8
- Bui TT, Rosdahl JA (2022) Systematic review of MIGS and Nonpenetrating glaucoma procedures for uveitic glaucoma. Seminophthalmol 1–9. https://doi.org/10.1080/08820538.2022.2102927
- 22. Schargus M, Busch C, Rehak M et al (2021) Functional monitoring after Trabeculectomy or XEN Microstent implantation using spectral domain optical coherence tomography and visual field indices—A retrospective comparative cohort study. Biology 10:273. https://doi.org/10.3390/biology10040273
- Schlenker MB, Gulamhusein H, Conrad-Hengerer I et al (2017) Efficacy, safety, and risk factors for failure of standalone ab Interno gelatin Microstent implantation versus standalone Trabeculectomy. Ophthalmology 124:1579–1588. https://doi.org/10. 1016/j.ophtha.2017.05.004
- 24. Marcos Parra MT, Salinas López JA, López Grau NS et al (2019) XEN implant device versus trabeculectomy, either alone or in combination with phacoemulsification, in open-angle glaucoma patients. Graefes Arch Clin Exp Ophthalmol 257:1741–1750. https://doi.org/10.1007/s00417-019-04341-y
- Marolo P, Reibaldi M, Fallico M et al (2022) Reintervention rate in glaucoma filtering surgery: A systematic review and meta-analysis. Eur J Ophthalmol 32:2515–2531. https://doi.org/10.1177/ 11206721221093828
- 26. Widder RA, Dietlein TS, Dinslage S et al (2018) The XEN45 Gel Stent as a minimally invasive procedure in glaucoma surgery: success rates, risk profile, and rates of re-surgery after 261 surgeries. Graefes Arch Clin Exp Ophthalmol 256:765–771. https://doi.org/ 10.1007/s00417-018-3899-7
- Basílio AL, Moura-Coelho N, Passos I et al (2018) XEN® implant and trabeculectomy medium-term quality of life assessment and comparison of results. Int J Ophthalmol 11:1941–1944. https:// doi.org/10.18240/ijo.2018.12.11
- 28. Triolo G, Wang J, Aguilar-Munoa S et al (2022) Preserflo microshunt implant for the treatment of refractory uveitic

glaucoma: 36-month outcomes. Eye. https://doi.org/10.1038/ s41433-022-02368-w

- Chhabra R, Tan SZ, Au L et al (2019) Long-term outcomes and complications of Baerveldt glaucoma drainage implants in adults with glaucoma secondary to uveitis. Ocul Immunol Inflamm 27:1322–1329. https://doi.org/10.1080/09273948.2018.1517892
- Ramdas WD, Pals J, Rothova A, Wolfs RCW (2019) Efficacy of glaucoma drainage devices in uveitic glaucoma and a metaanalysis of the literature. Graefes Arch Clin Exp Ophthalmol 257:143–151. https://doi.org/10.1007/s00417-018-4156-9
- Ventura-Abreu N, Mendes-Pereira J, Pazos M et al (2021) Surgical approach and outcomes of uveitic glaucoma in a tertiary hospital. J Curr Glaucoma Pract 15:52–57. https://doi.org/10.5005/jp-journ als-10078-1306
- 32. Cazana IM, Böhringer D, Reinhard T, et al (2022) A comparison of long-term results after Baerveldt 250 implantation in advanced uveitic vs. other forms of glaucoma. Graefes Arch Clin Exp Ophthalmol. https://doi.org/10.1007/s00417-022-05612-x
- Sinha S, Ganjei AY, McWatters Z et al (2020) Ahmed versus baerveldt glaucoma drainage device in uveitic glaucoma: A retrospective comparative study. J Glaucoma 29:750–755. https://doi. org/10.1097/IJG.000000000001583
- Schoelles KJ, Anton A, Auw-Haedrich C (2020) Chronic granulomatous inflammation after CyPass® implantation. Ocul Oncol Pathol 6:259–264. https://doi.org/10.1159/000505491
- Habbe KJ, Kohlhaas M, Langwieder C, Fili S (2022) Foreign body reaction after CyPass® Micro-Stent implantation: a case series. Graefes Arch Clin Exp Ophthalmol. https://doi.org/10. 1007/s00417-022-05767-7
- Matsushita K, Kawashima R, Kawasaki R, Nishida K (2021) Prognostic factors for successful Baerveldt glaucoma implant surgery for refractory glaucoma after multiple surgeries. Jpn J Ophthalmol 65:820–826. https://doi.org/10.1007/s10384-021-00864-2

**Publisher's Note** Springer Nature remains neutral with regard to jurisdictional claims in published maps and institutional affiliations.