



Clinicopathological association of CD93 expression in gastric adenocarcinoma

Yun Shen^{1,2} · Yahui Wu² · Mengfei Hao^{2,3} · Minghan Fu⁵ · Kai Zhu^{2,3} · Panru Luo^{2,3} · Jinsheng Wang^{2,3,4}

Received: 14 May 2024 / Accepted: 28 June 2024 / Published online: 27 August 2024
© The Author(s) 2024

Abstract

Aims CD93 was recently identified as a promising therapeutic target for angiogenesis blockade in various tumors. Herein, we aimed to investigate the expression and clinicopathological significance of CD93 in gastric adenocarcinoma.

Methods The gene expression of CD93 gastric adenocarcinoma was assessed using The Cancer Genome Atlas (TCGA) dataset. We then analyzed CD93 expression in 404 cases of gastric adenocarcinoma using immunohistochemistry. Clinicopathological associations and prognostic implications of CD93 expression were further investigated.

Results Using the TCGA dataset, we observed a significantly elevated CD93 gene expression in gastric adenocarcinoma compared to normal gastric tissues. The immunohistochemistry assay revealed a highly variable CD93 expression among patients with gastric adenocarcinoma, consistently demonstrating higher intratumor expression than in adjacent normal tissues. Notably, CD93 was predominantly expressed on the membrane of CD31⁺ vascular endothelial cells. Furthermore, patients with higher CD93 expression demonstrated significantly poorer overall survival. Accordingly, higher CD93 expression was associated with deeper invasion and a higher possibility of lymph node metastasis and developing tumor thrombus. Cox proportional hazards regression suggested CD93 expression was an independent predictor for the prognosis of patients with gastric adenocarcinoma.

Conclusions Our study revealed a significantly higher CD93 expression in gastric adenocarcinoma when compared with adjacent normal gastric tissues, and demonstrated its predominant expression on vascular endothelial cells. Our findings also highlighted the clinicopathological significance of CD93 in gastric adenocarcinoma, shedding light on a potential therapeutic target.

Keywords Gastric adenocarcinoma · CD93 · Immunohistochemistry · Prognosis · Angiogenesis

Yun Shen and Yahui Wu contributed equally to this work.

✉ Jinsheng Wang
wjsczmc@163.com

¹ Department of Pathology, People's Hospital of Tongling City, Tongling, Anhui, China

² Department of Pathology, Heping Hospital Affiliated to Changzhi Medical College, Changzhi, Shanxi, China

³ Department of Pathology, the First Clinical College of Changzhi Medical College, No.161 Jiefang East Street, Changzhi, Shanxi, China

⁴ Key Laboratory of Esophageal Cancer Basic Research and Clinical Transformation, Shanxi Provincial Health Commission, Changzhi, Shanxi, China

⁵ Department of Pathology, Yueyang Central Hospital, Yueyang, Hunan, China

Introduction

Gastric cancer (GC) is the global leading cause of cancer-related mortality, resulting in an estimated 769,000 deaths per year, with gastric adenocarcinoma representing the main pathological entity (Sung et al. 2021). Although chemotherapy has shown remarkable success in eliminating progression and preventing recurrence, the clinical benefit of chemotherapy for advanced GC remains compromised. Furthermore, chemotherapy commonly leads to some adverse events, such as serious neutropenia and liver dysfunction, leading to the intolerance of chemotherapy. Recently, there has been an increasing recognition that angiogenesis significantly influences tumor progression and the response to anti-tumor therapies since pathological angiogenesis contributes persistent nutrients and oxygen for tumor (Ramjiawan et al. 2017). In this regard, angiogenesis blockade can inhibit the

growth of capillary network and restrict tumor invasion. Although the combination of angiogenesis blockade and conventional chemotherapy has demonstrated significant improvement in overall response rate and progression-free survival, angiogenesis blockade appears to lead to some adverse effects for patients with GC, including hypertension, gastrointestinal hemorrhage, epistaxis, and proteinuria (Shan et al. 2016). More importantly, the benefits of angiogenesis blockade based on current targets, especially vascular endothelial growth factor (VEGF), are limited in patients with advanced GC. Therefore, there is an urgent need to identify novel targets for inhibiting neovascularization of GC.

CD93 is a member of the C-type lectin transmembrane protein family and is expressed on the membrane of multiple cell lineages, especially endothelial cells of tumor vessels. Prior studies have revealed that CD93 was mainly expressed on the surfaces of endothelial cells and several immune cell populations, including monocytes, neutrophils, and microglia. In addition, a recent study indicated that CD93 was also expressed on the cytotrophoblast and guided its migration in an integrin-dependent manner (Fantone et al. 2022). More importantly, the overexpression of CD93 on tumor-associated blood vessels has been proven to be associated with advanced tumor stage and poor prognosis in multiple cancer types, including lung squamous cell carcinoma (Tossetta et al. , 2023; Qu et al. 2024). Furthermore, elevated expression of CD93 has been observed in multiple non-cancerous diseases, including cardiovascular disease and stroke (Piani et al. 2023). A very recent study has identified the recruitment of a cluster of smoking-associated CD93 positive monocytes in lung upon tobacco exposure (Corleis et al. 2023). Interestingly, since membrane CD93 could be cleaved into a soluble form (sCD93), it has been used as a biomarker for both cancerous and non-cancerous diseases. For instance, serum level of sCD93 was elevated in patients with systemic sclerosis and correlated with disease severity (Yanaba et al. 2012), and it was also associated with the disease status of diabetic nephropathy and asthma (Sigari et al. 2016; Lee et al. 2020; Piani et al. 2023). Additionally, sCD93 could ameliorate inflammatory diseases by sequestering high-mobility group box 1 protein (HMGB1) (Huang et al. 2023). Although a recent study indicated that CD93 is important for maintaining endothelial barrier function and limiting metastatic dissemination (Vemuri et al. , 2024), a series of experimental research focusing on non-metastatic tumor found either knockout or blockade using a monoclonal antibody significantly reducing neovascular formation and tumor growth. Mechanistically, CD93 interacts with extracellular ligands, Insulin Like Growth Factor Binding Protein 7 (IGFBP7) and Multimerin-2 (MMRN2), and activates downstream signaling pathways to promote β 1 integrin activation, actin reorganization, and further

vascular maturation (Lugano et al. 2018; Li et al. 2023a). More importantly, CD93 blockade not only alleviates tumor growth and invasion but also shifts the tumor microenvironment toward immune infiltration and enhanced anti-tumor responses (Sun et al. 2021).

Accordingly, two bioinformatic studies have suggested the overexpression of CD93 in gastric adenocarcinoma, demonstrating strong associations between CD93 expression and tumor microenvironment (Li et al. 2023b; Wu et al. 2023). However, these findings were limited at the RNA level, and the clinical significance of CD93 in gastric adenocarcinoma has not been validated. To address this, we first assessed the expression and clinical correlation of CD93 in gastric adenocarcinoma using data from The Cancer Genome Atlas Program (TCGA). Next, we involved 404 patients with gastric adenocarcinoma to investigate the expression of CD93 at the protein level and evaluated its clinical pathological role.

Materials and methods

Analysis of the association between CD93 and clinicopathologic features in gastric adenocarcinoma

The gene expression and related clinicopathologic associations of CD93 in stomach adenocarcinoma (STAD) were analyzed using online tools from the University of Alabama at Birmingham (UALCAN, <https://ualcan.path.uab.edu/analysis.html>). This platform has integrated data from TCGA, encompassing gene expression converted to transcripts per million (TPM) and clinicopathologic variables, including disease stage, status of TP53 mutation, Helicobacter pylori infection, and overall survival (Chandrashekar et al. 2022, 2017).

Patients and tissue samples

A total of 404 formalin-fixed paraffin-embedded gastric tissues were collected from patients undergoing radical gastrectomy for primary GC between January 2016 and December 2017 at the Department of General Surgery, Heping Hospital Affiliated to Changzhi Medical College. The inclusion criteria were (1) histological diagnosis of gastric adenocarcinoma, (2) harvesting of at least 15 lymph nodes, (3) absence of history of other tumors, and (4) availability of complete clinicopathological data and follow-up for a minimum of five years. Patients who received neoadjuvant radiotherapy, chemotherapy, or chemoradiotherapy were excluded because these treatments might lead to morphological changes and affect the overall prognosis. Tissues from tumor and tumor-adjacent regions (< 2 cm distance from tumor tissue) were

collected and possessed at the same time. The baseline information for recruited patients was collected from hospital discharge records, clinical charts, and through face-to-face contact. The follow-up information was collected through outpatient visiting and remote contact. TNM-staging was performed according to the Union for International Cancer Control system 8th edition. Pathological information has been checked by two senior pathologists (YW and JW). This study has been approved by the Ethics Committee in Heping Hospital. All patients gave written informed consent before participation.

Immunohistochemistry

The gastric adenocarcinoma tissue samples were fixed in 10% formalin and embedded in paraffin. The formalin-fixed paraffin-embedded tissues were continually cut into 3- μ m sections for immunohistochemical staining. The slides were baked for 2 h at 65 °C, dewaxed, and rehydrated using xylene and graded alcohols. After antigen retrieval (pH = 6.0) and incubation with 3% H₂O₂, the tissues were blocked with 10% non-immune rabbit or goat serum for one hour at room temperature. Subsequently, the tissues were incubated with goat anti-human CD93 (1:100; AF2379, R&D Systems, Minneapolis, MN) or rabbit anti-human CD31 (1:500, 28,083–1-AP, Proteintech) at 4 °C overnight. Next, after washing with 1 \times PBS three times, the tissues were incubated with horse radish peroxidase (HRP)-conjugated rabbit anti-goat antibody (GB23204, Servicebio, Wuhan, China) or HRP-conjugated goat anti-rabbit antibody (GB23303, Servicebio, Wuhan, China) at room temperature for one hour before staining with diaminobenzidine (DAB; G1211, Servicebio, Wuhan, China) and counterstaining with hematoxylin. After cleaning with tap water, the slides were dehydrated and placed in a gradient of alcohol and an environmentally friendly translucent liquid. The cover slides were mounted and examined under a microscope (E100; Olympus, Tokyo, Japan).

Scoring of immunohistochemistry

Two experienced pathologists independently assessed the staining intensity and relative percentage of immunostained cells. To ensure a comprehensive evaluation, 10 consecutive representative high-magnification fields of view (\times 400) were observed for each tissue section. These areas included regions with varying staining intensities and percentages of positive cells. By employing this rigorous evaluation process, we ensured the accuracy and reliability of CD93 expression assessment in gastric adenocarcinoma tissues (Bao et al. 2016). For extent scoring, the evaluation was standardized using the following percentage-based approach: 0, no CD93 staining; 1, 1–25% of cells were positive for

CD93; 2, 26–50% of cells were positive; 3, 51–75% of cells were positive; and 4, 76–100% of cells were positive. The staining intensity was determined using a semi-quantitative approach, where the pathologists assigned a score of 2 for strong staining, 1 for weak staining, or 0 for negative staining (Fig. 1). The final expression score for each sample was derived by calculating the product of the intensity and the extent scores. This combined score considers both the staining intensity and the proportion of cells showing positive staining and provides a comprehensive representation of CD93 expression levels in gastric adenocarcinoma tissues. Using this scoring method, we aimed to obtain a quantitative and reliable assessment of CD93 expression that could contribute to a more accurate analysis of its potential role in gastric adenocarcinoma (You et al. 2015). Samples with a final score < 4 were categorized as CD93-low expression, whereas samples with a final score of 4–8 were categorized as high expression.

Statistical methods

This study conducted all statistical analyses using GraphPad Prism 8.3 (GraphPad Software, San Diego, CA), EmpowerStats (X&Y solutions, Inc., Boston MA), and R 4.1.0 (R Foundation, Vienna, Austria). Depending on the specific comparison being made, between-group and within-group gene differences were assessed using either the Mann–Whitney test or the Kruskal–Wallis test. A Cox proportional hazards regression model was used to examine the association of CD93 with overall survival. Variables with $P < 0.05$ in the univariate analyses remained in the multivariate Cox proportional hazards regression model. Patient survival was analyzed using Kaplan–Meier curves, and the difference between survival was determined using the log-rank method. Each test with $P < 0.05$ was considered as statistically significant.

Results

CD93 expression and clinicopathologic significance in gastric adenocarcinoma

We first estimated the gene expression of CD93 in gastric adenocarcinoma using data from TCGA. As a result, we found that the gene expression of CD93 in gastric adenocarcinoma was significantly higher than that in normal tissues (Fig. 2A). Furthermore, after grouping STAD patients based on their tumor stage, we found that the gene expression of CD93 was comparable between normal tissues and stage one STAD tissues, which were significantly lower than that in STAD tissues with higher stages (range from stage two to four). However, CD93 gene expression within the tumor did

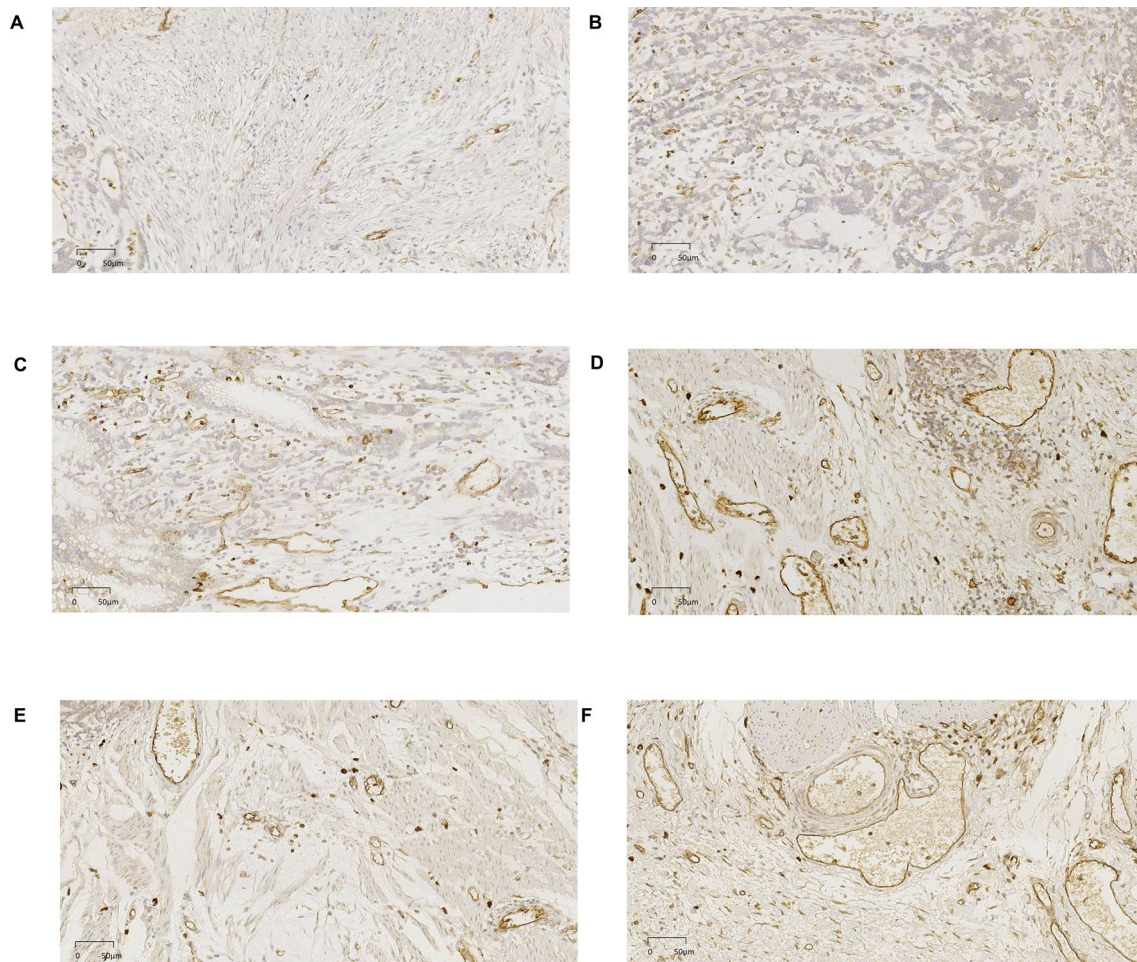

Fig. 1 Representative images of immunohistochemistry score (A–D: staining intensity score 1–4, E–F: extent scoring 0–1)

not differ when the stage of STAD was over two (Fig. 2B). Next, we determined the potential clinical significance of CD93 by incorporating relevant clinicopathological data. Consequently, STAD patients with tumor grade three (T3) exhibited significantly higher expression of CD93 than did normal tissue and other groups. Interestingly, CD93 expression from STAD without TP53 mutation was higher than that with TP53 mutation (Fig. 2D). In contrast, the gene expression of CD93 was independent of the condition of lymph node metastasis or *Helicobacter pylori* infection (Fig. 2C). We further evaluated the prognostic role of CD93 for STAD (Fig. 2E). As a result, we observed a strong trend toward a poorer prognosis among patients with higher gene expression of CD93 ($P=0.006$).

CD93 expression was increased in gastric adenocarcinoma tissues

To validate the findings from the public database, we further performed an immunohistochemistry assay to

investigate the expression of CD93 in gastric adenocarcinoma. Notably, although CD93 expression was highly variable among these patients with gastric adenocarcinoma, we observed that the expression of CD93 in tumors was significantly higher than that in adjacent normal tissues (Fig. 3, Fig. 4). Furthermore, CD93 was mainly expressed on the membranes of vessel endothelial cells, which was consistent with the findings of previous studies. By contrast, only mild and rare expression of CD93 was found on some lymphocytes and tumor cells, respectively. To further confirm the dominant vascular expression of CD93, we performed immunohistochemistry assay of CD31 on the sequential-cut slides. As expected, we found that CD93 was mainly expressed on the membrane of CD31⁺ vascular endothelial cells (Fig. 5).

Taken together, our data showed that CD93 was overexpressed in patients with gastric adenocarcinoma and was mainly expressed on CD31⁺ vascular endothelial cells.

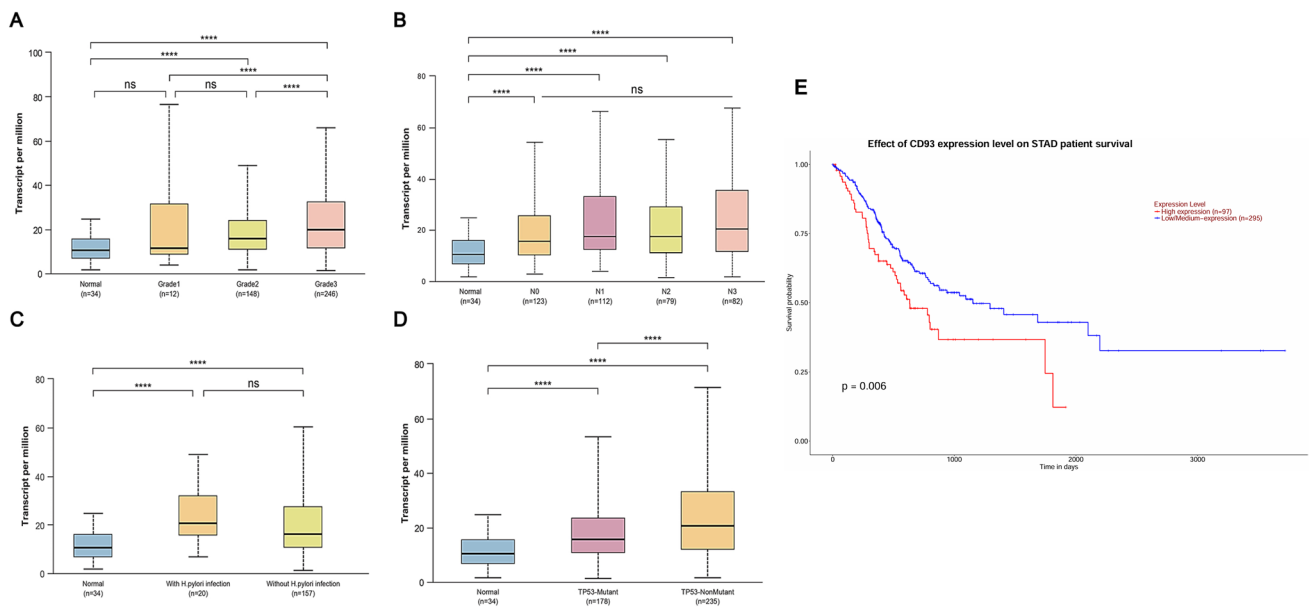

Fig. 2 Gene expression and clinicopathological association of CD93 in stomach adenocarcinoma based on the Cancer Genome Atlas dataset. **A** The gene expression of CD93 in stomach adenocarcinoma across various tumor stages. **B** The gene expression of CD93 in stomach adenocarcinoma at different stages of lymph node metastasis. **C** Comparison of the gene expression of CD93 in stomach adenocarcinoma with and without *Helicobacter pylori* infection; **D** Comparison of the gene expression of CD93 in stomach adenocarcinoma with and

without TP53 mutations; **E** Comparison of overall survival in patients with higher and lower gene expression of CD93 in stomach adenocarcinoma. P values for comparing gene expression of CD93 in different groups were calculated using Mann–Whitney *U* test. P value for comparing overall survival in different groups was calculated using log-rank test. **P* < 0.05, ***P* < 0.01, ****P* < 0.001, *****P* < 0.0001, *ns* not statistically significant difference. *P* < 0.05 was considered significant

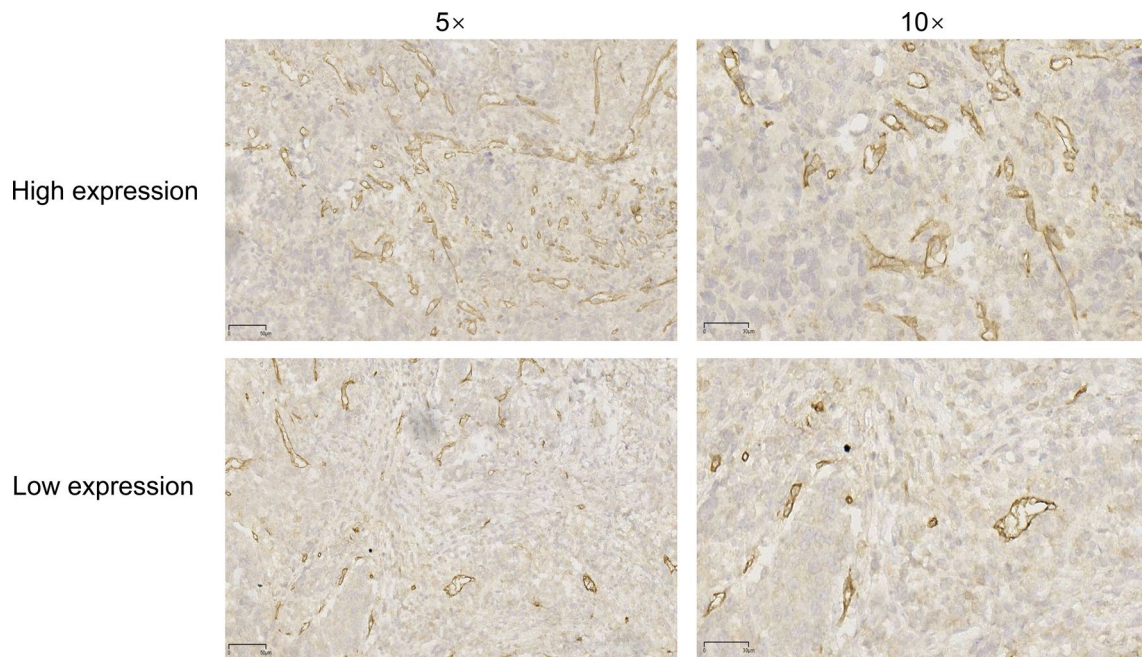

Fig. 3 Representative immunohistochemical staining of different levels of CD93 expression in gastric adenocarcinoma

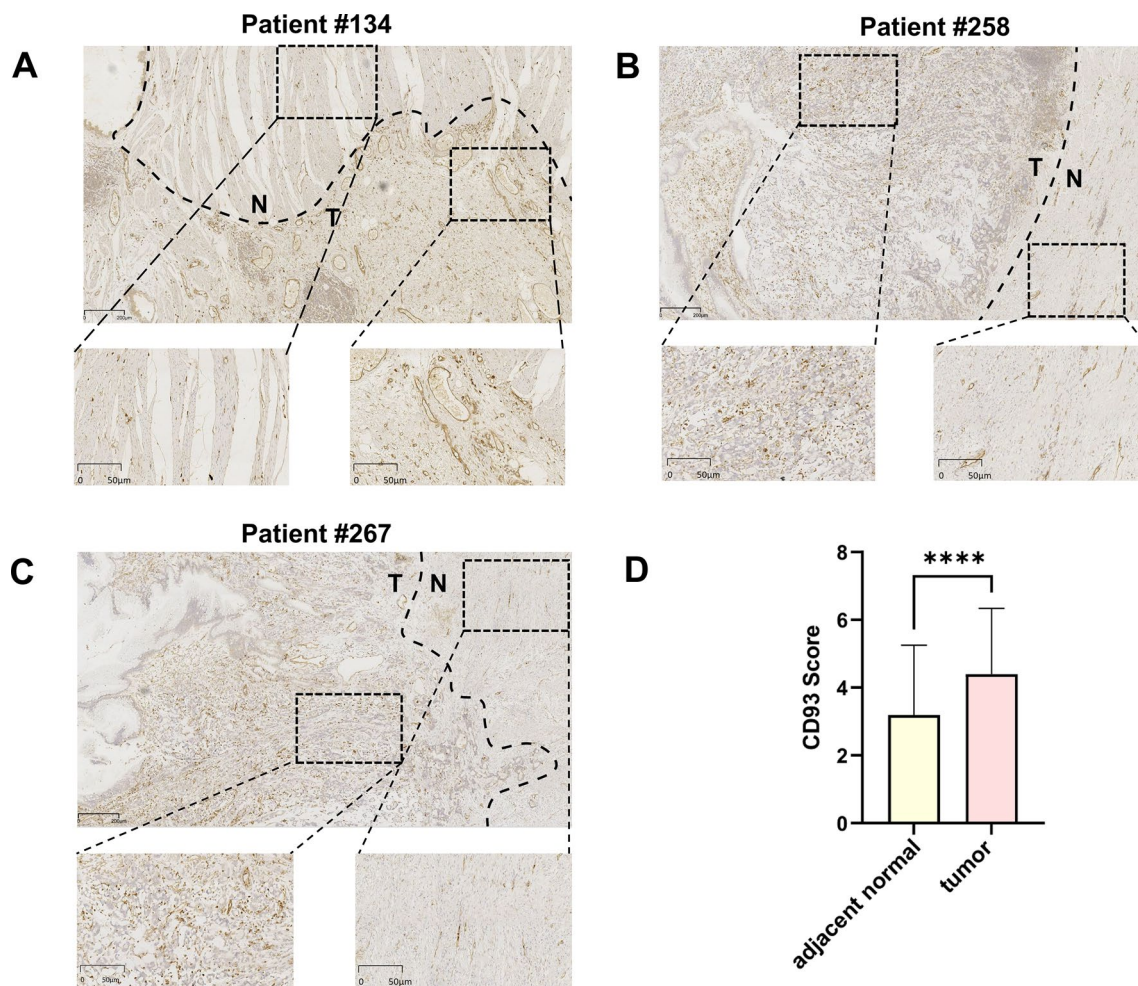

Fig. 4 A–C Representative immunohistochemical staining of CD93 in gastric adenocarcinoma and adjacent normal gastric tissues. **D** Quantification and comparison of CD93 expression in gastric adenocarcinoma and adjacent normal gastric tissues. **** $P < 0.0001$, T tumor, N normal

Correlation between CD93 expression level and clinicopathologic features of gastric adenocarcinoma

Furthermore, we investigated the potential clinical significance of CD93 by incorporating relevant clinicopathological information. High expression of CD93 was observed in 43.1% ($n = 174$) of the whole population (Table 1). Notably, we found that patients with higher expression of CD93 demonstrated significantly lower overall survival than did those with lower expression (33.37 ± 24.80 months vs. 63.24 ± 17.06 months, $P < 0.001$) (Fig. 6). Additionally, gastric adenocarcinoma patients with higher expression of CD93 demonstrated deeper invasion, higher proportion of lymph node metastasis, higher possibility of developing tumor thrombus, resulting in advanced tumor stage.

CD93 expression is an independent predictor of the prognosis in stomach adenocarcinoma

We finally performed Cox regression to determine whether CD93 expression was a predictor of the prognosis of patients with gastric adenocarcinoma. Among all clinicopathological variables evaluated, univariate Cox regression showed that presence of lymph node metastasis (HR = 1.72, $P < 0.001$), higher depth of tumor invasion (HR = 1.52, $P = 0.022$), presence of distant metastasis (HR = 14.12, $P = 0.009$), higher tumor grade (HR = 2.01, $P < 0.001$), presence of intravascular tumor thrombus (HR = 1.80, $P = 0.011$), neuron invasion (HR = 1.45, $P = 0.033$), as well as higher CD93 expression (HR = 3.53, $P < 0.001$), were significantly associated with poorer overall survival. Further

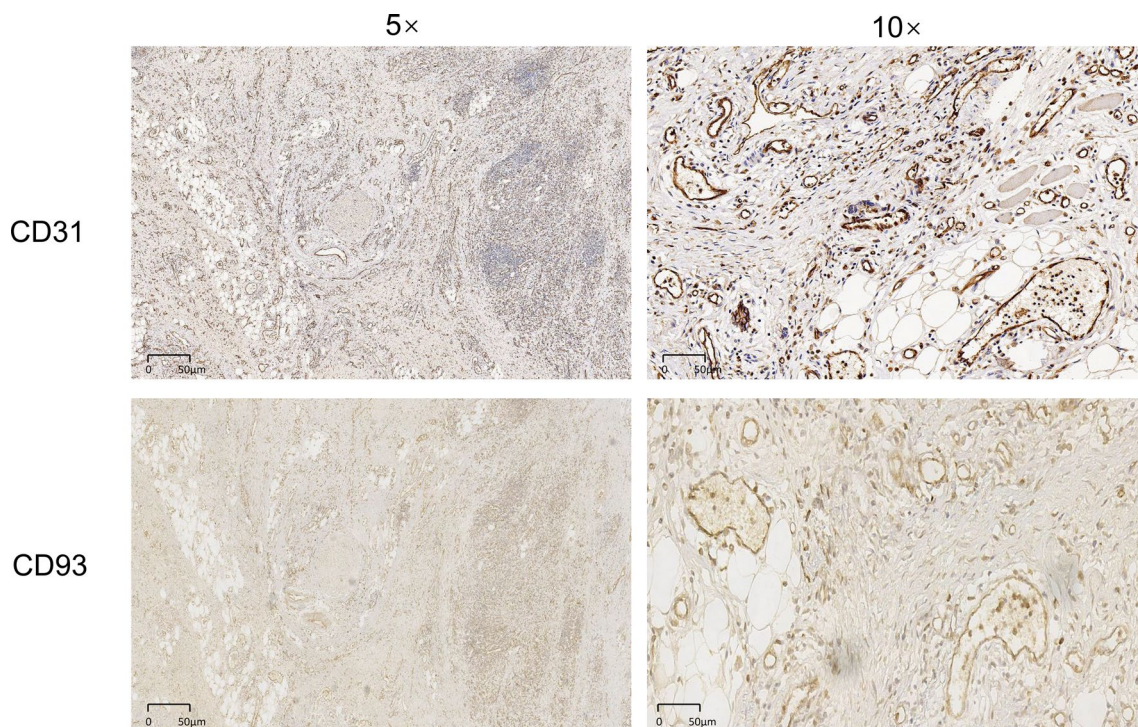

Fig. 5 Representative immunohistochemical staining of CD31 **A, B** and CD93 **C, D** in gastric adenocarcinoma

multivariate Cox regression revealed that only higher tumor grades ($HR = 1.77$, $P < 0.001$) and higher CD93 expression ($HR = 3.26$, $P < 0.001$) were independent variables that significantly associated with overall survival (Table 2).

Discussion

In this study, we observed significantly higher expression of CD93 in gastric adenocarcinoma when compared to that of adjacent normal tissues, with CD93 primarily expressed on the membrane of vascular endothelial cells. Furthermore, elevated CD93 expression was correlated with more severe manifestations of tumor progression and strongly associated with poorer overall survival. More importantly, multivariate analysis underscored CD93 expression as an independent prognostic predictor for gastric adenocarcinoma patients.

The carcinogenesis of GC was typically characterized by dysregulated transcriptional and epigenetic programs, as well as a shift in the metabolic process towards aerobic glycolysis, by which tumor cells could fuel the rapid metabolic demands for malignant cell proliferation. This process was commonly coupled with disorganized vasculature, which hindered the delivery of oxygen and nutrients. To address this, malignant cells orchestrated neovascular formation to uptake required nutrients (Yuan et al. 2022). However, due to dysregulated levels of proangiogenic and antiangiogenic

factors, the intratumor neovascular architecture exhibited both structural and functional abnormalities. Specifically, tumor blood vessels displayed morphologically tortuous and unevenly distributed, leading to impaired perfusion capacity. Moreover, they expressed lower levels of cell adhesion molecules, which limited immune cell infiltration and further restricted the efficiency of immunotherapy. Consequently, tumor vasculature further helped malignant cells to create a hostile tumor microenvironment that promotes impaired anti-tumor immunity.

Although the impact of angiogenesis in the development of gastric adenocarcinoma has been widely acknowledged, the critical driving factors of angiogenesis remain to be elucidated. Notably, the VEGF family, mainly derived from tumor cells, was thought to be the most important driver of neovascularization in GC. Moreover, it has been found that HP infection directly induced the production of VEGF in tumor cells (Liu et al. 2016). Furthermore, early studies suggested that advanced GCs with positive staining of VEGF were larger, more invasive, and had lower survival rates than did VEGF-negative ones (Kakeji et al. 2002; Lian et al. 2019; Kosaka et al. 2007). In addition to tumor cells, nonparenchymal cells within the tumor also demonstrated profound effects on the angiogenesis of GC. For instance, tumor-infiltrating neutrophils and macrophages were found to promote neovascular formation by releasing a series of cytokines, including interleukin-17 and transforming growth

Table 1 Comparison of clinicopathological characteristics in gastric adenocarcinoma patients stratified by CD93 expression

Clinicopathological feature	Number (Percentage of total)	CD93 low expression N = 230	CD93 high expression N = 174	P-value
Gender, %				0.360
Male	313 (77.48%)	185 (81.86%)	128 (71.91%)	
Female	91 (22.52%)	41 (18.14%)	50 (28.09%)	
Age(years), %				0.713
< 60	131 (32.43%)	75 (33.19%)	56 (31.46%)	
≥ 60	273 (67.57%)	151 (66.81%)	122 (68.54%)	
Tumor location, %				0.106
Esophagogastric junction	245 (60.64%)	145 (64.16%)	100 (56.18%)	
Corpuscles	79 (19.55%)	36 (15.93%)	43 (24.16%)	
Gastric sinus	80 (19.8%)	45 (19.91%)	35 (19.66%)	
Stereotyping, %				0.924
Ulcerated	322 (79.70%)	182 (80.53%)	142 (79.78%)	
Mycosis fungoides	24 (5.94%)	12 (5.31%)	12 (6.74%)	
Infiltration	29 (7.18%)	16 (7.08%)	13 (7.30%)	
Vesicular	100 (24.75%)	16 (7.08%)	11 (6.18%)	
Histological differentiation, %				0.752
Low	3 (0.74%)	2 (0.88%)	1 (0.56%)	
Moderate	159 (39.36%)	92 (40.71%)	67 (37.64%)	
High	242 (59.90%)	132 (58.41%)	110 (61.80%)	
Tumor diameter (cm), %				0.678
< 5	74 (18.32%)	43 (19.03%)	31 (17.42%)	
≥ 5	330 (81.68%)	183 (80.97%)	147 (82.58%)	
Infiltration depth, %				0.714
T1 + T2	92 (22.77%)	53 (23.45%)	39 (21.91%)	
T3 + T4	312 (77.23%)	173 (76.55%)	139 (78.09%)	
Lymphatic metastasis, %				0.018
No	167 (41.34%)	105 (46.46%)	62 (34.83%)	
Yes	237 (58.66%)	121 (53.54%)	116 (65.17%)	
Distant metastasis, %				0.431
No	403 (99.75%)	226 (100.00%)	177 (99.44%)	
Yes	1 (0.25%)	0 (0.00%)	1 (0.56%)	
TNM stages, %				0.002
I + II	185 (45.79%)	119 (52.65%)	66 (37.08%)	
III + IV	219 (54.21%)	107 (47.35%)	112 (62.92%)	
Intravascular tumor thrombus, %				0.030
No	370 (91.58%)	213 (94.25%)	157 (88.20%)	
Yes	34 (8.42%)	13 (5.75%)	21 (11.80%)	
Neurological violation, %				0.041
No	331 (81.93%)	193 (85.40%)	138 (77.53%)	
Yes	73 (18.07%)	33 (14.60%)	40 (22.47%)	
Harmful eating habit, %				0.012
No	143 (35.4%)	68 (30.09%)	75 (42.13%)	
Yes	261 (64.6%)	158 (69.91%)	103 (57.87%)	
HP/History of gastric ulcers, %				0.011
No	205 (50.74%)	102 (45.13%)	103 (57.87%)	
Yes	199 (49.26%)	124 (54.87%)	75 (42.13%)	
Survival time (months), %	50.38 ± 25.47	60.48 ± 20.63	37.55 ± 25.31	< 0.001
CEA (ug/L), %	10.62 ± 41.71	11.73 ± 45.55	9.21 ± 36.32	0.547
CA-199 (ug/L), %	35.34 ± 106.39	35.00 ± 109.76	35.76 ± 102.27	0.943

Table 1 (continued)

Clinicopathological feature	Number (Percentage of total)	CD93 low expression N = 230	CD93 high expression N = 174	P-value
CA-724 (ug/L), %	4.99 ± 25.01	4.68 ± 21.43	5.38 ± 28.99	0.781

P < 0.05 was shown in bold

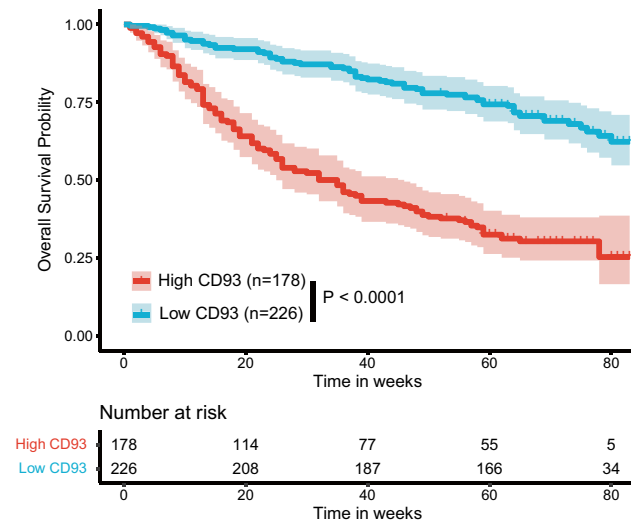

Fig. 6 Comparison of overall survival in patients with higher and lower expression of CD93 in gastric adenocarcinoma

factor $\beta 1$ (Li et al. 2017; Qiu et al. 2022). Recent studies also highlighted the critical role of cancer-associated fibroblasts in driving tumor angiogenesis by secreting chemokines and VEGFA (Ma et al. 2023; Chen et al. 2021).

Therefore, VEGF blockade, encompassing monoclonal antibody-based agents and VEGF receptor tyrosine kinase inhibitors, is currently the primary strategy for vascular normalization in GC (Yu et al. 2016). To some extent, these treatments have alleviated the progression of GC progression, but their effect on long-term prognosis did not show satisfactory outcomes. Specifically, adding bevacizumab to chemotherapy demonstrated benefit for improving progression-free survival, and monotherapy with Ramucirumab could prolong both overall and progression-free survival for patients with advanced GC, implying (Ohtsu et al. 2011; Fuchs et al. 2014). Furthermore, the combination of Ramucirumab with paclitaxel significantly increased overall survival and has been recommended as second-line therapy for GC (Wilke et al. 2014; Xu et al. 2021). However, neither cisplatin plus fluoropyrimidine chemotherapy nor front-line mFOLFOX6 improved survival when combined with Ramucirumab (Fuchs et al. 2019; Yoon et al. 2016). More importantly, all of the abovementioned treatments failed to improve the median survival over six months. Therefore, novel targets for vascular normalization were required for GC

treatment. Recent experimental studies have revealed that several peptides demonstrated promising performance in suppressing GC progression and metastasis by inhibiting angiogenesis, including Activin A, TCP-1, and JP3, but their application might be limited by challenges related to precise delivery and loss-of-target (Kaneda et al. 2011; Lu et al. 2017; Chen et al. 2020). In this regard, we focused on potential molecules that were highly expressed on the membrane of intratumor vascular endothelial cells but not in vital tissues.

CD93, one of the top genes representing a common angiogenic signature in human tumors, was found to promote angiogenesis in both inflammatory and malignant diseases (Masiero et al. 2013). CD93 exhibited relatively low expression on vascular endothelial cells under physiological conditions, providing a basis for distinguishing pathogenic vessels from normal ones (Khan et al. 2019). Mechanistically, upon activation by extracellular ligands IGFBP7 and MMRN2, CD93 enhanced integrin signaling and phosphorylation of focal adhesion kinase in endothelial cells, further promoting fibronectin fibrillogenesis. Additionally, CD93 bound to downstream adaptor proteins Cbl/Crk, regulating cell polarity and migration (Lugano et al. 2018; Barbera et al. 2021; Xu et al. 2023). More importantly, the blockade of CD93 significantly normalized intratumoral vascular structure and promoted the efficiency of drug delivery and immunotherapy (Sun et al. 2021). Accordingly, using both the public RNA-seq dataset and our observations from immunohistochemistry, we determined that the expression of CD93 was significantly upregulated in gastric adenocarcinoma tissues and was mainly expressed on the membrane of CD31⁺ vascular endothelial cells. Furthermore, we not only characterized a more severe clinical phenotype in patients with higher CD93 expression but also identified CD93 as an independent predictor of the prognosis in patients with gastric adenocarcinoma.

Nevertheless, this study has several limitations that should be acknowledged. First, given the retrospective design, the clinical significance of CD93 should be further tested in prospective cohorts incorporating diverse populations. Second, since all samples were collected after surgery, the expression of CD93 has not been determined in gastric biopsy tissues of premalignant lesions, such as gastritis and intestinal metaplasia. Third, further enrollment of participants who have received immunotherapy is necessary to

Table 2 Univariate and multivariate Cox analysis for overall survival in all patients with gastric adenocarcinoma

Factor	Univariate analysis		Multivariate analysis	
	HR	<i>P</i> value	HR	<i>P</i> value
Gender				
Male	1 [Reference]	0.77		
Female	1.05 (0.75–1.46)			
Age(years)				
< 60	1 [Reference]	0.66		
≥ 60	1.07 (0.79–1.45)			
Tumor location				
Esophagogastric junction	1 [Reference]			
Corpuscles	1.49 (1.05–2.11)	0.024	1.27 (0.89–1.83)	0.19
Gastric sinus	1.19 (0.83–1.70)	0.34	1.20 (0.83–1.73)	0.33
Stereotyping				
Ulcerated	1 [Reference]		1 [Reference]	
Mycosis fungoides	1.39 (0.82–2.36)	0.22	1.31 (0.77–2.23)	0.32
Infiltration	1.14 (0.67–1.94)	0.62	1.22 (0.70–2.14)	0.48
Vesicular	0.38 (0.17–0.86)	0.02	0.46 (0.20–1.08)	0.09
Histological differentiation				
Low	1 [Reference]			
Moderate	1.20 (1.7–8.66)	0.85		
High	1.62 (0.23–11.59)	0.63		
Tumor diameter (cm)				
< 5	1 [Reference]	0.07		
≥ 5	1.44 (0.97–2.14)			
Infiltration depth				
T1+T2	1 [Reference]	0.022	1 [Reference]	0.28
T3+T4	1.52 (1.06–2.16)		0.77 (0.47–1.24)	
Lymphatic metastasis				
No	1 [Reference]	< 0.001	1 [Reference]	
Yes	1.72 (1.28–2.33)		0.54 (0.04–6.85)	0.63
Distant metastasis				
No	1 [Reference]	0.009	1 [Reference]	0.25
Yes	14.12 (1.92–103.66)		3.93 (0.42–29.14)	
TNM stages				
I+II	1 [Reference]	< 0.001	1 [Reference]	< 0.001
III+IV	2.01 (1.49–2.70)		1.77 (1.30–2.40)	
Intravascular tumor thrombus				
No	1 [Reference]	0.011	1 [Reference]	0.49
Yes	1.80 (1.14–2.83)		1.24 (0.68–2.27)	
Neuron invasion				
No	1 [Reference]	0.033	1 [Reference]	0.80
Yes	1.45 (1.03–2.05)		0.94 (0.59–1.49)	
Harmful eating habit				
No	1 [Reference]	0.018	1 [Reference]	0.57
Yes	0.71 (0.53–0.94)		0.92 (0.67–1.24)	
HP/History of gastric ulcers				
No	1 [Reference]	0.08		
Yes	0.78 (0.59–1.03)			
CD93 expression				
Low	1 [Reference]	< 0.001	1 [Reference]	< 0.001
High	3.53 (2.63–4.73)		3.26 (2.32–4.39)	

P < 0.05 was shown in bold

investigate the potential impact of CD93 on immunotherapy response.

In conclusion, our study indicated a significantly higher expression of CD93 in gastric adenocarcinoma and found that the level of CD93 expression was strongly associated with clinical severity and prognosis.

Acknowledgements This work was supported by Key Research and Development projects in Shanxi Province (201903D321032), the Four “Batches” Innovation Project of Invigorating Medical through Science and Technology of Shanxi Province (2020SYS22) and Graduate Practice and Innovation Project of Shanxi Province (2023SJ296).

Author contributions YS and YW contributed equally to the research’s conception and design. YS performed the study and wrote the draft. YW contributed to the acquisition and analysis of the data. MH, MF, PL and KZ conducted the statistical analysis. YS wrote the initial drafts of the manuscript. JW reviewed and revised the later drafts of the manuscript. All authors critically reviewed the manuscript, agreed to be fully accountable for ensuring the integrity and accuracy of the work, and read and approved the final manuscript. All authors contributed to the article and approved the submitted version.

Funding This work was supported by Key Research and Development projects in Shanxi Province (201903D321032), the Four “Batches” Innovation Project of Invigorating Medical through Science and Technology of Shanxi Province (2020SYS22) and Graduate Practice and Innovation Project of Shanxi Province (2023SJ296).

Data availability Data are available on reasonable request.

Declarations

Conflict of interest The authors have not disclosed any conflict of interest.

Ethical approval and consent to participate The study was approved by the Ethics Committee of Heping Hospital of Changzhi Medical College (RT2021079). All subjects provided written, informed consent.

Open Access This article is licensed under a Creative Commons Attribution 4.0 International License, which permits use, sharing, adaptation, distribution and reproduction in any medium or format, as long as you give appropriate credit to the original author(s) and the source, provide a link to the Creative Commons licence, and indicate if changes were made. The images or other third party material in this article are included in the article’s Creative Commons licence, unless indicated otherwise in a credit line to the material. If material is not included in the article’s Creative Commons licence and your intended use is not permitted by statutory regulation or exceeds the permitted use, you will need to obtain permission directly from the copyright holder. To view a copy of this licence, visit <http://creativecommons.org/licenses/by/4.0/>.

References

- Bao L, Tang M, Zhang Q, You B, Shan Y, Shi S et al (2016) Elevated expression of CD93 promotes angiogenesis and tumor growth in nasopharyngeal carcinoma. *Biochem Biophys Res Commun* 476(4):467–474
- Barbera S, Lugano R, Pedalina A, Mongiat M, Santucci A, Tosi GM et al (2021) The C-type lectin CD93 controls endothelial cell migration via activation of the Rho family of small GTPases. *Matrix Biol* 99:1–17
- Chandrashekar DS, Bashel B, Balasubramanya SAH, Creighton CJ, Ponce-Rodriguez I, Chakravarthi B et al (2017) UALCAN: a portal for facilitating tumor subgroup gene expression and survival analyses. *Neoplasia* 19(8):649–658
- Chandrashekar DS, Karthikeyan SK, Korla PK, Patel H, Shovon AR, Athar M et al (2022) UALCAN: An update to the integrated cancer data analysis platform. *Neoplasia* 25:18–27
- Chen JJ, Ren YL, Shu CJ, Zhang Y, Chen MJ, Xu J et al (2020) JP3, an antiangiogenic peptide, inhibits growth and metastasis of gastric cancer through TRIM25/SP1/MMP2 axis. *J Exp Clin Cancer Res* 39(1):118
- Chen Y, McAndrews KM, Kalluri R (2021) Clinical and therapeutic relevance of cancer-associated fibroblasts. *Nat Rev Clin Oncol* 18(12):792–804
- Corleis B, Tzouanas CN, Wadsworth MH, Cho JL, Linder AH, Schiff AE et al (2023) Tobacco smoke exposure recruits inflammatory airspace monocytes that establish permissive lung niches for *Mycobacterium tuberculosis*. *Sci Transl Med* 15(725):eadg3451
- Fantone S, Tossetta G, Di Simone N, Tersigni C, Scambia G, Marcheggiani F et al (2022) CD93 a potential player in cytotrophoblast and endothelial cell migration. *Cell Tissue Res* 387(1):123–130
- Fuchs CS, Tomasek J, Yong CJ, Dumitru F, Passalacqua R, Goswami C et al (2014) Ramucirumab monotherapy for previously treated advanced gastric or gastro-oesophageal junction adenocarcinoma (REGARD): an international, randomised, multicentre, placebo-controlled, phase 3 trial. *Lancet* 383(9911):31–39
- Fuchs CS, Shitara K, Di Bartolomeo M, Lonardi S, Al-Batran SE, Van Cutsem E et al (2019) Ramucirumab with cisplatin and fluoropyrimidine as first-line therapy in patients with metastatic gastric or junctional adenocarcinoma (RAINFALL): a double-blind, randomised, placebo-controlled, phase 3 trial. *Lancet Oncol* 20(3):420–435
- Huang SE, Kuo CH, Shiao SY, Shen CR, Lee FT, Chang BI et al (2023) Soluble CD93 lectin-like domain sequesters HMGB1 to ameliorate inflammatory diseases. *Theranostics* 13(12):4059–4078
- Takeji Y, Koga T, Sumiyoshi Y, Shibahara K, Oda S, Maehara Y et al (2002) Clinical significance of vascular endothelial growth factor expression in gastric cancer. *J Exp Clin Cancer Res* 21(1):125–129
- Kaneda H, Arao T, Matsumoto K, De Velasco MA, Tamura D, Aomatsu K et al (2011) Activin A inhibits vascular endothelial cell growth and suppresses tumour angiogenesis in gastric cancer. *Br J Cancer* 105(8):1210–1217
- Khan KA, McMurray JL, Mohammed F, Bicknell R (2019) C-type lectin domain group 14 proteins in vascular biology, cancer and inflammation. *Febs j* 286(17):3299–3332
- Kosaka Y, Mimori K, Fukagawa T, Ishikawa K, Etoh T, Katai H et al (2007) Identification of the high-risk group for metastasis of gastric cancer cases by vascular endothelial growth factor receptor-1 overexpression in peripheral blood. *Br J Cancer* 96(11):1723–1728
- Lee M, Park HS, Choi MY, Kim HZ, Moon SJ, Ha JY et al (2020) Significance of soluble CD93 in type 2 diabetes as a biomarker for diabetic nephropathy: integrated results from human and rodent studies. *J Clin Med* 9(5):1394
- Li TJ, Jiang YM, Hu YF, Huang L, Yu J, Zhao LY et al (2017) Interleukin-17-producing neutrophils link inflammatory stimuli to disease progression by promoting angiogenesis in gastric cancer. *Clin Cancer Res* 23(6):1575–1585
- Li Y, Fu L, Wu B, Guo X, Shi Y, Lv C et al (2023a) Angiogenesis modulated by CD93 and its natural ligands IGFBP7 and MMRN2: a new target to facilitate solid tumor therapy by vasculature normalization. *Cancer Cell Int* 23(1):189

- Li Z, Zhang XJ, Sun CY, Fei H, Li ZF, Zhao DB (2023b) CD93 serves as a potential biomarker of gastric cancer and correlates with the tumor microenvironment. *World J Clin Cases* 11(4):738–755
- Lian L, Li XL, Xu MD, Li XM, Wu MY, Zhang Y et al (2019) VEGFR2 promotes tumorigenesis and metastasis in a pro-angiogenic-independent way in gastric cancer. *BMC Cancer* 19(1):183
- Liu N, Zhou N, Chai N, Liu X, Jiang H, Wu Q et al (2016) Helicobacter pylori promotes angiogenesis depending on Wnt/beta-catenin-mediated vascular endothelial growth factor via the cyclooxygenase-2 pathway in gastric cancer. *BMC Cancer* 16:321
- Lu L, Li ZJ, Li LF, Shen J, Zhang L, Li MX et al (2017) A novel vascular-targeting peptide for gastric cancer delivers low-dose TNF α to normalize the blood vessels and improve the anti-cancer efficiency of 5-fluorouracil. *Peptides* 97:54–63
- Lugano R, Vemuri K, Yu D, Bergqvist M, Smits A, Essand M et al (2018) CD93 promotes β 1 integrin activation and fibronectin fibrillogenesis during tumor angiogenesis. *J Clin Invest* 128(8):3280–3297
- Ma C, Yang C, Peng A, Sun T, Ji X, Mi J et al (2023) Pan-cancer spatially resolved single-cell analysis reveals the crosstalk between cancer-associated fibroblasts and tumor microenvironment. *Mol Cancer* 22(1):170
- Masiero M, Simões FC, Han HD, Snell C, Peterkin T, Bridges E et al (2013) A core human primary tumor angiogenesis signature identifies the endothelial orphan receptor ELTD1 as a key regulator of angiogenesis. *Cancer Cell* 24(2):229–241
- Ohtsu A, Shah MA, Van Cutsem E, Rha SY, Sawaki A, Park SR et al (2011) Bevacizumab in combination with chemotherapy as first-line therapy in advanced gastric cancer: a randomized, double-blind, placebo-controlled phase III study. *J Clin Oncol* 29(30):3968–3976
- Piani F, Tossetta G, Cara-Fuentes G, Agnoletti D, Marzioni D, Borghi C (2023) Diagnostic and prognostic role of CD93 in cardiovascular disease: a systematic review. *Biomolecules* 13(6):910
- Piani F, Tossetta G, Fantone S, Agostinis C, Di Simone N, Mandalà M et al (2023) First trimester CD93 as a novel marker of preeclampsia and its complications: a pilot study. *High Blood Press Cardiovasc Prev* 30(6):591–594
- Qiu S, Xie L, Lu C, Gu C, Xia Y, Lv J et al (2022) Gastric cancer-derived exosomal miR-519a-3p promotes liver metastasis by inducing intrahepatic M2-like macrophage-mediated angiogenesis. *J Exp Clin Cancer Res* 41(1):296
- Qu J, Lin L, Fu G, Zheng M, Geng J, Sun X et al (2024) The analysis of multiple omics and examination of pathological images revealed the prognostic and therapeutic significances of CD93 in lung squamous cell carcinoma. *Life Sci* 339:122422
- Ramjiawan RR, Griffioen AW, Duda DG (2017) Anti-angiogenesis for cancer revisited: Is there a role for combinations with immunotherapy? *Angiogenesis* 20(2):185–204
- Shan F, Miao R, Xue K, Li Z, Li Z, Bu Z et al (2016) Controlling angiogenesis in gastric cancer: a systematic review of anti-angiogenic trials. *Cancer Lett* 380(2):598–607
- Sigari N, Jalili A, Mahdawi L, Ghaderi E, Shilan M (2016) Soluble CD93 as a Novel Biomarker in Asthma Exacerbation. *Allergy Asthma Immunol Res* 8(5):461–465
- Sun Y, Chen W, Torphy RJ, Yao S, Zhu G, Lin R et al (2021) Blockade of the CD93 pathway normalizes tumor vasculature to facilitate drug delivery and immunotherapy. *Sci Transl Med*. <https://doi.org/10.1126/scitranslmed.abc8922>
- Sung H, Ferlay J, Siegel RL, Laversanne M, Soerjomataram I, Jemal A et al (2021) Global Cancer Statistics 2020: GLOBOCAN Estimates of Incidence and Mortality Worldwide for 36 Cancers in 185 Countries. *CA Cancer J Clin* 71(3):209–249
- Tossetta G, Piani F, Borghi C, Marzioni D (2023) Role of CD93 in health and disease. *Cells* 12(13):1778
- Vemuri K, de Pereira Alves B, Fuenzalida P, Subashi Y, Barbera S, van Hooren L et al (2024) CD93 maintains endothelial barrier function and limits metastatic dissemination. *JCI Insight*. <https://doi.org/10.1172/jci.insight.169830>
- Wilke H, Muro K, Van Cutsem E, Oh SC, Bodoky G, Shimada Y et al (2014) Ramucirumab plus paclitaxel versus placebo plus paclitaxel in patients with previously treated advanced gastric or gastro-oesophageal junction adenocarcinoma (RAINBOW): a double-blind, randomised phase 3 trial. *Lancet Oncol* 15(11):1224–1235
- Wu B, Fu L, Guo X, Hu H, Li Y, Shi Y et al (2023) Multi-omics profiling and digital image analysis reveal the potential prognostic and immunotherapeutic properties of CD93 in stomach adenocarcinoma. *Front Immunol* 14:984816
- Xu RH, Zhang Y, Pan H, Feng J, Zhang T, Liu T et al (2021) Efficacy and safety of weekly paclitaxel with or without ramucirumab as second-line therapy for the treatment of advanced gastric or gastroesophageal junction adenocarcinoma (RAINBOW-Asia): a randomised, multicentre, double-blind, phase 3 trial. *Lancet Gastroenterol Hepatol* 6(12):1015–1024
- Xu Y, Jia Y, Wu N, Wang J, He L, Yang D (2023) CD93 Ameliorates diabetic wounds by promoting angiogenesis via the p38MAPK/MK2/HSP27 axis. *Eur J Vasc Endovasc Surg* 66:707–721
- Yanaba K, Asano Y, Noda S, Akamata K, Aozasa N, Taniguchi T et al (2012) Augmented production of soluble CD93 in patients with systemic sclerosis and clinical association with severity of skin sclerosis. *Br J Dermatol* 167(3):542–547
- Yoon HH, Bendell JC, Braiteh FS, Firdaus I, Philip PA, Cohn AL et al (2016) Ramucirumab combined with FOLFOX as front-line therapy for advanced esophageal, gastroesophageal junction, or gastric adenocarcinoma: a randomized, double-blind, multicenter Phase II trial. *Ann Oncol* 27(12):2196–2203
- You Y, Yao H, You B, Li X, Ni H, Shi S et al (2015) Clinical significance of HAX-1 expression in laryngeal carcinoma. *Auris Nasus Larynx* 42(4):299–304
- Yu J, Zhang Y, Leung LH, Liu L, Yang F, Yao X (2016) Efficacy and safety of angiogenesis inhibitors in advanced gastric cancer: a systematic review and meta-analysis. *J Hematol Oncol* 9(1):111
- Yuan Y, Li H, Pu W, Chen L, Guo D, Jiang H et al (2022) Cancer metabolism and tumor microenvironment: fostering each other? *Sci China Life Sci* 65(2):236–279

Publisher's Note Springer Nature remains neutral with regard to jurisdictional claims in published maps and institutional affiliations.