# LETTER TO THE EDITOR

# Chikungunya-related Guillain-Barre syndrome is most commonly demyelinating and affects multiple cranial nerves

Josef Finsterer<sup>1\*</sup>

Keywords AMSAN, Chikungunya, Nerve conduction studies, Cranial nerves, Guillain Barre syndrome

Letter to the editor,

We read with interest Sreelakshmi et al's article about a 21-year-old female with Guillain-Barre syndrome (GBS), following infection with Chikungunya four weeks earlier [1]. Due to respiratory failure, the patient required intubation and mechanical ventilation for two weeks [1]. Despite immediate administration of immunoglobulins, the patient's condition initially deteriorated and multiple cranial nerve involvement occurred: However, after a second immunoglobulin cycle, a steady and rapid improvement in most deficits was achieved [1]. The study is impressive, but several points require discussion.

The first point is that the patient was diagnosed with acute motor and sensory axonal neuropathy (AMSAN) although the results of nerve conduction studies (NCSs) were described as axonal and demyelinating [1]. AMSAN is characterised by axonal lesions in the NCSs but not by demyelinating lesions. This discrepancy should be resolved. Since patients with Chikungunya-related GBS most commonly manifest with acute inflammatory demyelinating polyneuropathy (AIDP), the demyelinating subtype of GBS [2], it is more likely that the index patient had AIDP with secondary axonal lesions than AMSAN.

\*Correspondence:

Josef Finsterer

fifigs1@vahoo.de

© The Author(s) 2024. Open Access This article is licensed under a Creative Commons Attribution 4.0 International License, which permits use, sharing, adaptation, distribution and reproduction in any medium or format, as long as you give appropriate credit to the original author(s) and the source, provide a link to the Creative Commons licence, and indicate if changes were made. The images or other third party material in this article are included in the article's Creative Commons licence, unless indicated otherwise in a credit line to the material. If material is not included in the article's Creative Commons licence and your intended use is not permitted by statutory regulation or exceeds the permitted use, you will need to obtain permission directly from the copyright holder. To view a copy of this licence, visit http://creativecommons.org/licenses/by/4.0/.

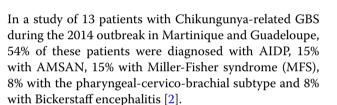

The second point is that the patient was intubated and mechanically ventilated due to muscular respiratory insufficiency, and subsequently underwent a clinical neurological examination, which revealed quadriparesis and paresthesias [1]. We should know how it was possible to diagnose muscle weakness in an intubated and relaxed patient under mechanical ventilation. This discrepancy should be resolved. It is also not understandable why paresthesia was found during the clinical neurological examination. Paresthesia is usually a symptom and is therefore reported by the patient. How could an intubated and ventilated patient report paresthesia? This discrepancy should be resolved.

The third point is that the cerebral MRI was reported as normal, but Bickerstaff encephalitis was still considered. What was the reason for this consideration? Was the MRI performed with contrast medium and was it possible to detect an enhancing lesion in the brainstem? Ophthalmoparesis, facial palsy, and dysphagia may not only be explained by Bickerstaff encephalitis, but could also be due to multiple cranial nerve involvement, another subtype of GBS. Involvement of the cranial nerves could

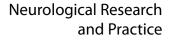



**Open Access** 

<sup>&</sup>lt;sup>1</sup>Neurology Department, Neurology & Neurophysiology Center, Vienna, Austria

be documented by MRI of the skull base with contrast showing enhancement of the cranial nerve roots [3].

The fourth point is that skeletal muscle impairment was not taken into account and therefore not excluded. Since Chikungunya can cause myositis [4], it would have been mandatory to measure creatine-kinase, lactate dehydrogenase, aldolase, and myoglobin, record needle electromyography of weak muscles, and determine myositis specific and myositis-associated antibodies.

The fifth point is that a SARS-CoV-2 infection could not be definitively ruled out as a trigger for GBS. Since the case obviously falls during the pandemic, it would have been mandatory to perform RT-PCR for SARS-CoV-2.

In summary, the excellent study has limitations that should be addressed before drawing final conclusions. Clarifying the weaknesses would strengthen the conclusions and could improve the study. Chikungunya-related Guillain-Barre syndrome is most commonly demyelinating and can affect multiple cranial nerves.

Acknowledgements

None.

## Author contributions

JF was responsible for the design and conception, discussed available data with coauthors, wrote the first draft, and gave final approval. SM: contributed to literature search, discussion, correction, and final approval.

#### Funding

None received

#### Data availability

All data are available from the corresponding author.

#### Declarations

**Ethical approval** Not applicable.

# **Consent to participation**

Not applicable.

# Consent for publication

Not applicable.

# **Completing interests**

The authors declare that the research was conducted in the absence of any commercial or financial relationships that could be construed as a potential conflict of interest.

Received: 18 June 2024 / Accepted: 2 July 2024 Published online: 18 November 2024

## References

- Sreelakshmi, V., Pattanaik, A., Marate, S., Mani, R. S., Pai, A. R., & Mukhopadhyay, C. (2024). Guillain-barré syndrome (GBS) with antecedent chikungunya infection: A case report and literature review. *Neurol Res Pract*, 6(1), 21. https://doi.o rg/10.1186/s42466-024-00315-6.
- Balavoine, S., Pircher, M., Hoen, B., Herrmann-Storck, C., Najioullah, F., Madeux, B., Signate, A., Valentino, R., Lannuzel, A., Saint Louis, M., Cassadou, S., Cabié, A., & Schepers, K. (2017). Guillain-Barré Syndrome and Chikungunya: Description of all cases diagnosed during the 2014 outbreak in the French West Indies. *American Journal of Tropical Medicine and Hygeine*, *97*(2), 356–360. https://doi. org/10.4269/ajtmh.15-0753.
- Kesav, P., John, S., Dogar, M. A., Al-Sharif, K., & Hussain, Z. (2022). Multiple cranial nerve enhancement in Guillain-Barre Syndrome with Clinicoradiological Dissociation. *Journal of Clinical Neuromuscular Disease*, 23(3), 133–135. http s://doi.org/10.1097/CND.00000000000366.
- Dev, N., Kumar, R., Gogna, A., & Sharma, S. (2019). Chikungunya-induced inflammatory myositis: A case report in India. *Tropical Doctor*, 49(3), 241–243. https://doi.org/10.1177/0049475519843781.

# **Publisher's Note**

Springer Nature remains neutral with regard to jurisdictional claims in published maps and institutional affiliations.