

Conflicts of interest

None declared.

References

- Milam EC, Nassau S, Banta E, Fonacier L, Cohen DE. Occupational contact dermatitis: an update. *J Allergy Clin Immunol Pract*. 2020;8:3283–93.
- Paulsen E, Andersen KE. Lettuce contact allergy. *Contact Dermatitis*. 2016;74:67–75.
- Silva LP, Borges BA, Veloso MP, Chagas-Paula DA, Gonçalves RV, Novaes RD. Impact of sesquiterpene lactones on the skin and skin-related cells? A systematic review of in vitro and in vivo evidence. *Life Sci*. 2021;265:118815.
- Silva Belluco PE, Giavina-Bianchi P, Belluco RZF, Novaes MRCG, Reis CMS. Prospective study of consecutive patch testing in patients with contact dermatitis using an adapted Latin American baseline series. *Eur Ann Allergy Clin Immunol*. 2023;55:235–42. <http://dx.doi.org/10.23822/EurAnnACI.1764-1489.250>.
- Paulsen E. The sesquiterpene lactone mix: a review of past, present and future aspects. *Contact Dermatitis*. 2023;89:434–41. <http://dx.doi.org/10.1111/cod.14419>.
- Ducombs G, Benezra C, Talaga P, Andersen KE, Burrows D, Camarasa JG, et al. Patch testing with the ‘sesquiterpene lactone mix’: a marker for contact allergy to Compositae and other sesquiterpene-lactone-containing plants. A multicentre study of the EECDRG. *Contact Dermatitis*. 1990;22:249–52.
- Jacob M, Brinkmann J, Schmidt TJ. Sesquiterpene lactone mix as a diagnostic tool for Asteraceae allergic contact dermatitis: chemical explanation for its poor performance and Sesquiterpene lactone mix II as a proposed improvement. *Contact Dermatitis*. 2012;66:233–40.
- Barbaud A. Mechanism and diagnosis of protein contact dermatitis. *Curr Opin Allergy Clin Immunol*. 2020;20:117–21.

Mariany Lima Rezende ^{a,*},
Ana Luiza Castro Fernandes Villarinho ^b,
Maria das Graças Mota Melo ^b, Clarissa Vita Campos ^a

^a Hospital Federal de Bonsucesso, Rio de Janeiro, RJ, Brazil

^b Centro de Estudos da Saúde do Trabalhador e Ecologia Humana, Escola Nacional de Saúde Pública, Fundação Oswaldo Cruz, Rio de Janeiro, RJ, Brazil

* Corresponding author.

E-mail: marianylrezende@gmail.com (M.L. Rezende).

Received 15 February 2024; accepted 3 April 2024

Available online 31 October 2024

<https://doi.org/10.1016/j.abd.2024.04.006>

0365-0596/ Published by Elsevier España, S.L.U. on behalf of Sociedade Brasileira de Dermatologia. This is an open access article under the CC BY license (<http://creativecommons.org/licenses/by/4.0/>).

Amyloidosis cutis dyschromica caused by compound heterozygous *GNMB* mutations in a Chinese pedigree[☆]



Dear Editor,

Amyloidosis Cutis Dyschromica (ACD, OMIM #617920) is a rare autosomal recessive or dominant disorder caused by Glycoprotein Non-Metastatic b (*GNMB*) gene mutation, and characterized by clinically diffuse speckled hyper-/hypopigmentation and pathologically dermal amyloid deposition. To date, 16 different *GNMB* mutations of 28 ACD pedigrees have been documented in English literature.^{1–5} We describe an autosomal-recessive Chinese ACD family with compound heterozygous *GNMB* mutations.

A 26-year-old Chinese female presented with a 21-year history of asymptomatic generalized mottled pigmentation. The dyspigmentation began on the limbs and spread progressively to the whole body. Several pruritic blisters occurred recurrently on the arms during summertime and healed

spontaneously without scarring, but photosensitivity was absent. Cutaneous examination showed numerous reticulate hyper-/hypopigmented macules involving almost the entire body, with mild involvement of the face and neck and sparing of the dorsal of hands and feet (Fig. 1A). Hair, nails, teeth, and mucosae were normal. Two siblings had similar lesions (Fig. 1B–C), but other members including non-consanguineous parents were not affected. Dermoscopy displayed ill-defined, irregular, white macules surrounded by brownish pigmentation, and indistinct linear vessels (Fig. 1D). Laboratory examinations including full blood count, urinalysis, biochemical and antinuclear antibody profile, chest X-Ray, and abdominal ultrasonography were unremarkable. Light microscopy from an arm lesion revealed: a hyperkeratotic and partially atrophic epidermis with basal layer hypopigmentation in hypopigmented area; and hyperkeratotic epidermis with mild hyperpigmentation and focal basal liquefaction degeneration, amorphous eosinophilic deposits and sparse melanophages in the papillary dermis in hyperpigmented area (Fig. 2A). Masson-Fontana stain showed hypermelanosis in hyperpigmented area. The deposits stained positive with Congo red stain and high-molecular-weight cytokeratin CK34βE12 immunostaining (Fig. 2B). Additional skin biopsies were obtained from other members (II2, II4 and II5). Congo red stain and CK5/6 immunostaining displayed abundant amyloid deposits in

[☆] Study conducted at the Guangdong Medical University, Dongguan, Guangdong, China.

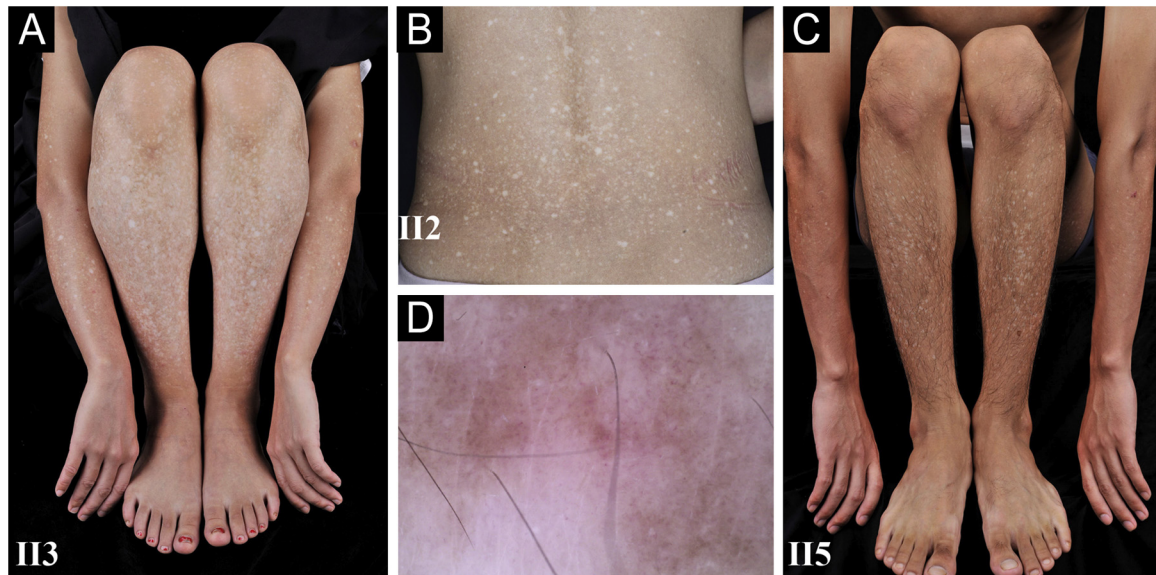

Figure 1 Clinical and dermoscopic observation. (A–C) Diffuse hyperpigmentation intermingled with numerous hypopigmented macules on the limbs and back in 3 ACD patients, without the involvement of the dorsa of hands and feet. (D) Dermoscopy displayed ill-defined, irregular, white macules surrounded by brownish pigmentation, and indistinct linear vessels (original magnification $\times 60$).

hyperpigmented lesions and little in hypopigmented lesions in three affected subjects, and absent in an II4 carrier with c.565C > T. Immunohistochemically, cytoplasmic GPNMB expression in the basal and suprabasal layers was weak in hyperpigmented lesions or absent in hypopigmented lesion of ACD patients, and moderate in forearm skin of II4 carrier with c.565C > T and normal control (Fig. 2C–F). Electron microscopy disclosed intracytoplasmic fibrillar aggregates in degenerated basal keratinocytes and partial destruction of basal lamina and cytomembrane between the uppermost amyloid deposits and the basal cells in some areas. Homogeneous fibrillar bodies were surrounded by collagen bundles and fibroblastic and histiocytic processes in the papillary dermis (Fig. 3).

Whole exome and Sanger sequencing of peripheral blood DNA identified compound heterozygous mutations of c.565C > T (p.R189*) in exon 5 and c.1092delT (p.P365Lfs*21) in exon 7 of *GPNMB* in 3 affected siblings (Fig. 4A–B), which were respectively derived from her mother and father. Three affected siblings were diagnosed as ACD, and skin lesions of the proband remained stable at a 4.5-year follow-up.

Compound heterozygous *GPNMB* mutations of a known c.565C > T and a novel c.1092delT were found in this family. Hence, 17 ACD-associated *GPNMB* mutations of 29 ACD pedigrees (including our case) have been identified, namely, 7 (41.2%) frameshift, 5 (29.4%) nonsense, 4 (23.5%) missense, and 1 (5.9%) splice site mutations (Fig. 4C).^{1–5} Mutant c.565C > T is a common nonsense mutation in the East Asian population and a founder mutation in Chinese ACD patients, resulting in premature termination (p.R189*) in the N-terminal domain of GPNMB.^{1,2}

Furthermore, similar to mutant c.1056delT (p.P353Lfs*20),¹ c.1092delT (p.P365Lfs*21) may be a novel frameshift mutation causing premature termination between polycystic kidney disease-like and Kringle-like domains of GPNMB.

GPNMB is highly expressed in melanocytes and pivotal for melanosome formation.¹ GPNMB expression was decreased in hypopigmented lesions of ACD and vitiligo patients.² The heterozygous *GPNMB* carriers with c.700 + 5G > T presented with mild hyperpigmentation and GPNMB downexpression and no amyloid deposition in a semi-dominant pedigree.³ However, a carrier with c.565C > T manifested as normal phenotype and GPNMB expression in our pedigree with recessive ACD. These results suggest *GPNMB* haploinsufficiency cannot contribute to ACD phenotype.²

The amyloid deposits were abundant in hyperpigmented lesions and little in hypopigmented lesions, and positive for CK5/6 and CK34 β E12.^{1,4} Electron microscopy revealed homogeneous fibrillar bodies in the papillary dermis and intracytoplasmic fibrillar aggregates in degenerated keratinocytes.^{1,3} Conditioned media from GPNMB-silenced melanocytes increased keratinocyte apoptosis.³ These results indicate that degenerative and necrotic keratinocytes could contribute to amyloid formation.¹ Although ACD-associated mutations could cause aberrant GPNMB localization,² its role in ACD pathomechanism remains to be further elucidated.

Financial support

This study was supported by the Discipline Construction Project of Guangdong Medical University (4SG21277P).

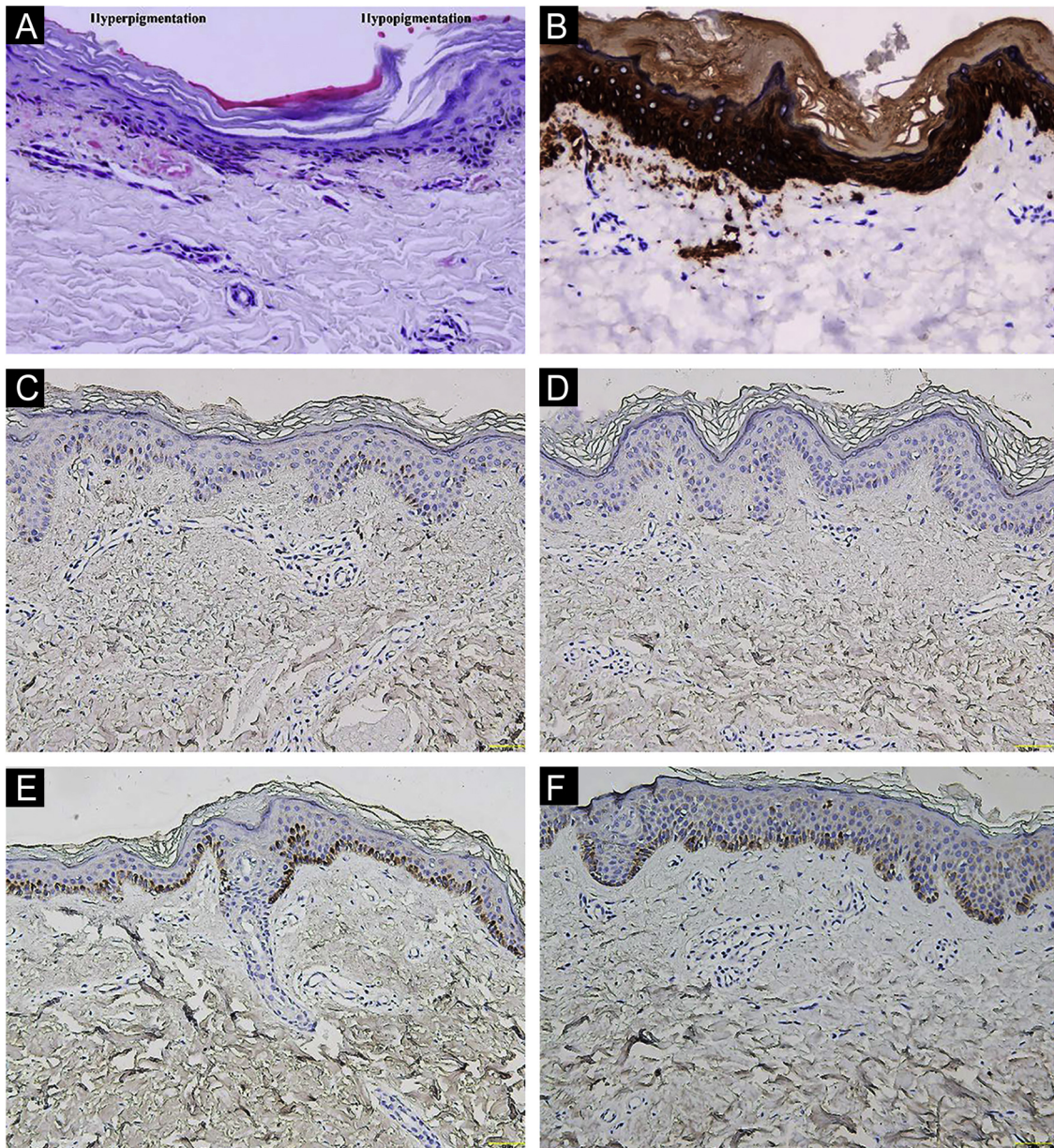

Figure 2 Histopathological and immunohistochemical observation. (A) Hematoxylin-eosin stain showed hyperkeratotic epidermis with mild hyperpigmentation and focal basal liquefaction degeneration, amorphous eosinophilic deposits and sparse melanophages in the papillary dermis (left side); and hyperkeratotic and partially atrophic epidermis with basal layer hypopigmentation (right side) (original magnification $\times 200$). (B) Cytokeratin 34 β E12 immunostaining revealed amyloid deposits in the upper dermis (original magnification $\times 200$). (C–F) GPNMB immunoreactivity was weak in hyperpigmented lesion (C) and absent in hypopigmented lesion (D) of II5 patient, and moderate in forearm skin of II4 carrier with c.565C>T (E) and normal control (F) (original magnification $\times 200$).

Authors' contributions

Ci-Juan Zhong: Study conception and planning; data collection, analysis and interpretation; manuscript preparation and writing.

Fang-Gu Li: Study conception and planning; data collection, analysis and interpretation; manuscript preparation and writing.

Wen Li: Data collection, analysis and interpretation.

Yi-Ming Fan: Study conception and planning; data collection, analysis and interpretation; manuscript critical review and final version approval.

Conflicts of interest

None declared.

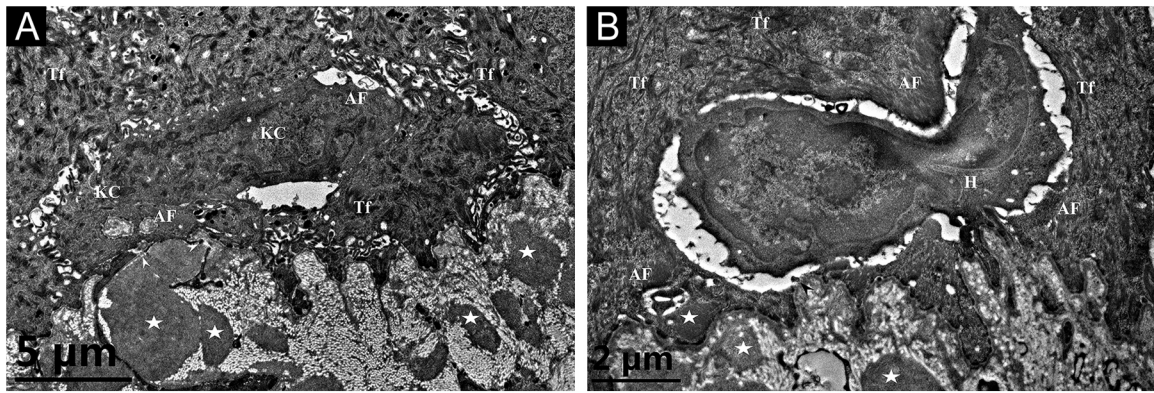

Figure 3 Transmission electron microscopy. (A) Cytoplasmic Amyloid-like Filaments (AF) in 2 degenerated basal Keratinocytes (KC), Tonofilaments (Tf) in adjacent normal keratinocytes, partial disruption (arrowheads) of basal lamina and cytomembrane between the uppermost amyloid deposit and the degenerated basal cell, and fibrillar bodies (asterisks) in the papillary dermis (original magnification x8,000). (B) A Histiocyte (H) lay between 2 partly degenerated basal keratinocytes containing AF and Tf, partial disruption (arrowhead) of basal lamina and cytomembrane, and fibrillar bodies (asterisks) in the papillary dermis (original magnification x15,000).

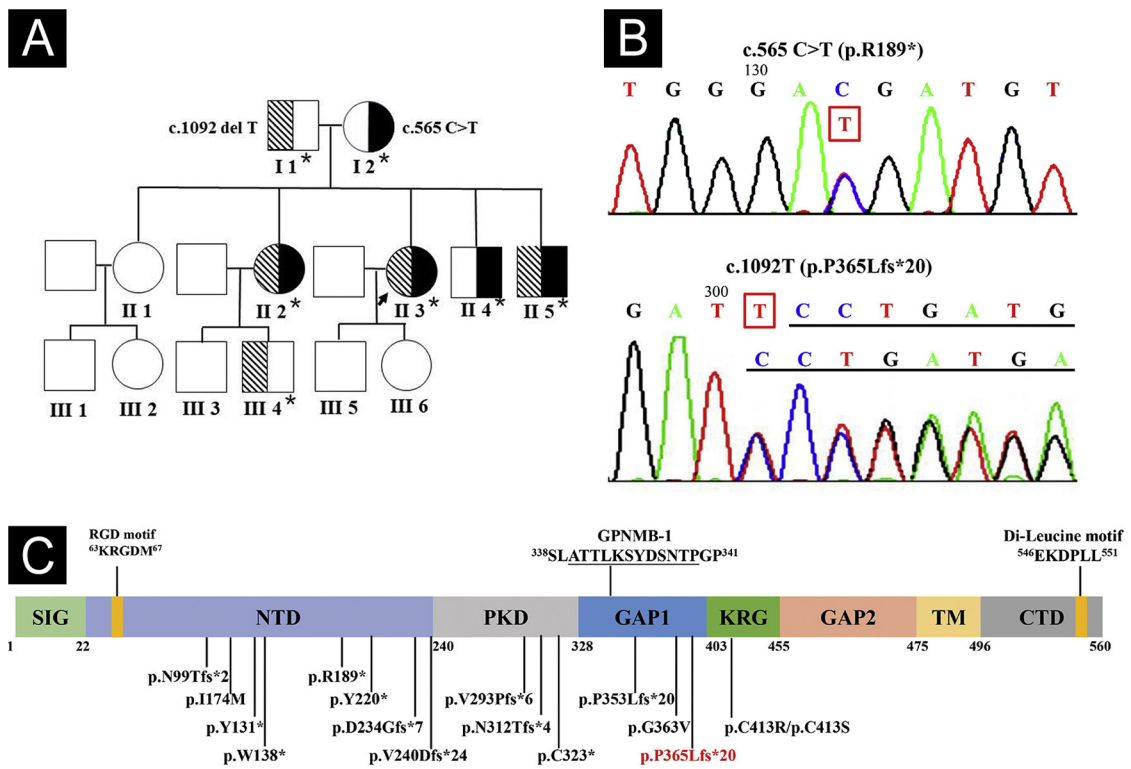

Figure 4 Pedigree and GPNMB sequencing and protein structure. (A) Pedigree of the family. Asterisks represent the participants with genetic testing. (B) Sanger sequencing of the proband showed compound heterozygous mutations of c.565C>T in exon 5 and c.1092delT in exon 7 of *GPNMB*. (C) Structure and 16 mutations of human *GPNMB* protein originating from 17 *GPNMB* mutants (p.V240Dfs*24 deriving from mutants c.717_718delTG and c.719_720delTG). A novel c.1092delT mutation in this pedigree is marked in red. Mutants GPNMB-1 (a splice isoform of *GPNMB*) with an in-frame 12-amino acid insertion (underlined), and RGD and Di-Leucine motifs are also shown. SIG, Signal Sequence Domain; NTD, N-Terminal Domain; PKD, Polycystic Kidney Disease-like domain; KRG, Kringle-like domain; TM, Transmembrane Domain; CTD, C-Terminal Cytoplasmic Domain.

References

1. Yang CF, Lin SP, Chiang CP, Wu YH, H'ng WS, Chang CP, et al. Loss of GPNMB causes autosomal recessive amyloidosis cutis dyschromica in humans. *Am J Hum Genet.* 2018;102:219–32.

2. Qin W, Wang H, Zhong W, et al. Amyloidosis cutis dyschromica cases caused by GPNMB mutations with different inheritance patterns. *J Dermatol Sci.* 2021;104:48–54.

3. Onoufriadis A, Hsu CK, Eide CR, Nanda A, Orhcard GE, Tomita K, et al. Semidominant GPNMB mutations in amyloidosis cutis dyschromica. *J Invest Dermatol.* 2019;139:2550–4.e9.
4. Wang H, Zhong Z, Wang X, Zheng L, Wang Y, Wang S, et al. Case report: amyloidosis cutis dyschromica: dermoscopy and reflectance confocal microscopy and gene mutation analysis of a Chinese pedigree. *Front Med (Lausanne).* 2021;8:774266.
5. Wang X, Sun J. A homozygous Y131X GPNMB mutation in a Chinese family with amyloidosis cutis dyschromica. *Int J Dermatol.* 2022;61:e118–20.

Ci-Juan Zhong ^{a,b}, Fang-Gu Li ^b, Wen Li ^b,
Yi-Ming Fan ^{a,b,*}

^a *Dermatology, Plastic and Cosmetic Surgery Center, The First Dongguan Affiliated Hospital of Guangdong Medical University, Dongguan, China*

^b *Department of Dermatology, Affiliated Hospital of Guangdong Medical University, Zhanjiang, China*

* Corresponding author.

E-mail: [ymfan1963@163.com](mailto:yxfan1963@163.com) (Y. Fan).

Received 5 December 2023; accepted 6 January 2024
Available online 31 October 2024

<https://doi.org/10.1016/j.abd.2024.01.009>

0365-0596/ © 2024 Sociedade Brasileira de Dermatologia.

Published by Elsevier España, S.L.U. This is an open access article under the CC BY license

(<http://creativecommons.org/licenses/by/4.0/>).

Bullous pemphigoid mimicking toxic epidermal necrolysis[☆]



Dear Editor,

Bullous pemphigoid (BP) is a well-known condition triggered by autoantibodies directed against hemidesmosomal proteins involved in the adhesion of basal keratinocytes to the basement membrane. Diagnosis is established by detection of subepidermal bullae with an eosinophil-rich infiltrate on histopathology and the identification of antibodies against the basement membrane zone (BMZ) using direct and or indirect immunofluorescence.¹

In addition to the classic presentation with disseminated tense bullae, numerous variants of BP are recognized, such as pruriginous, erythrodermic, urticarial, and also those mimicking toxic epidermal necrolysis (TEN)¹; the urticarial form is the most frequent among the non-bullous forms.²

A 52-year-old black female patient with no comorbidities one week after using prednisone, ceftriaxone and pantoprazole for pharyngitis, had presented diffuse erythema with desquamation all over the skin (Fig. 1A). The clinical hypothesis of a drug-related eruption was raised. Given the dissemination and intensity of the condition, methyl-



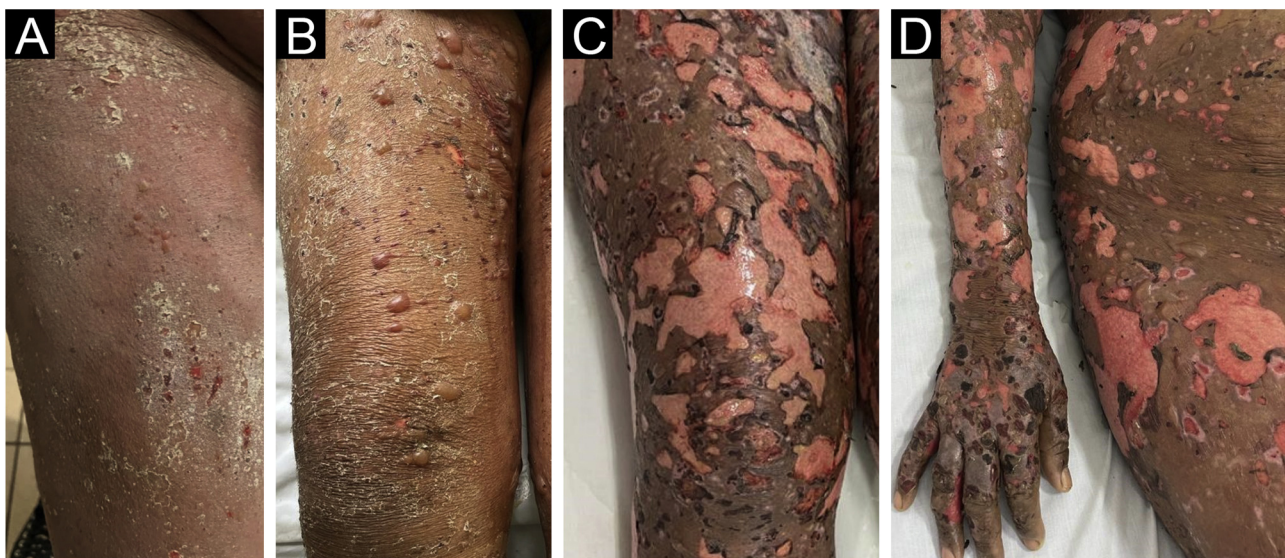

Figure 1 (A) Diffuse erythema and desquamation at disease onset. (B) Reduction in erythema with some bullae. (C and D) Exfoliation of large areas resembling TEN.

[☆] Study conducted at the Universidade Católica de Pelotas, Pelotas, RS, Brazil and Universidade Federal de Pelotas, Pelotas, RS, Brazil.