

## Nemaline Myopathy Caused by Mutations in the Muscle $\alpha$ -Skeletal-Actin Gene

Biljana Ilkovski,<sup>1</sup> Sandra T. Cooper,<sup>1</sup> Kristen Nowak,<sup>5,6</sup> Monique M. Ryan,<sup>1</sup> Nan Yang,<sup>1</sup> Christina Schnell,<sup>1</sup> Hayley J. Durling,<sup>5</sup> Laurence G. Roddick,<sup>7</sup> Ian Wilkinson,<sup>7</sup> Andrew J. Kornberg,<sup>8</sup> Kevin J. Collins,<sup>9</sup> Geoff Wallace,<sup>10</sup> Peter Gunning,<sup>2</sup> Edna C. Hardeman,<sup>4</sup> Nigel G. Laing,<sup>5</sup> and Kathryn N. North<sup>1,3</sup>

<sup>1</sup>The Institute for Neuromuscular Research and <sup>2</sup>Oncology Research Unit, The Children's Hospital at Westmead, <sup>3</sup>Department of Paediatrics and Child Health, University of Sydney, and <sup>4</sup>Muscle Development Unit, Children's Medical Research Institute, Sydney; <sup>5</sup>Centre for Neuromuscular and Neurological Disorders, University of Western Australia, Australian Neuromuscular Research Institute, Queen Elizabeth II Medical Centre, Nedlands, Western Australia; <sup>6</sup>Division of Veterinary and Biomedical Sciences, Murdoch University, Murdoch, Western Australia; <sup>7</sup>John Hunter Children's Hospital, Newcastle, Australia; <sup>8</sup>Department of Neurology, Children's Neuroscience Centre, Royal Children's Hospital, and <sup>9</sup>Department of Neurology and Department of Child Development and Rehabilitation, Royal Children's Hospital, Melbourne; and <sup>10</sup>Mater Children's Hospital, Raymond Terrace, South Brisbane, Australia

Nemaline myopathy (NM) is a clinically and genetically heterogeneous disorder characterized by muscle weakness and the presence of nemaline bodies (rods) in skeletal muscle. Disease-causing mutations have been reported in five genes, each encoding a protein component of the sarcomeric thin filament. Recently, we identified mutations in the muscle  $\alpha$ -skeletal-actin gene (*ACTA1*) in a subset of patients with NM. In the present study, we evaluated a new series of 35 patients with NM. We identified five novel missense mutations in *ACTA1*, which suggested that mutations in muscle  $\alpha$ -skeletal actin account for the disease in ~15% of patients with NM. The mutations appeared *de novo* and represent new dominant mutations. One proband subsequently had two affected children, a result consistent with autosomal dominant transmission. The seven patients exhibited marked clinical variability, ranging from severe congenital-onset weakness, with death from respiratory failure during the 1st year of life, to a mild childhood-onset myopathy, with survival into adulthood. There was marked variation in both age at onset and clinical severity in the three affected members of one family. Common pathological features included abnormal fiber type differentiation, glycogen accumulation, myofibrillar disruption, and “whorling” of actin thin filaments. The percentage of fibers with rods did not correlate with clinical severity; however, the severe, lethal phenotype was associated with both severe, generalized disorganization of sarcomeric structure and abnormal localization of sarcomeric actin. The marked variability, in clinical phenotype, among patients with different mutations in *ACTA1* suggests that both the site of the mutation and the nature of the amino acid change have differential effects on thin-filament formation and protein-protein interactions. The intrafamilial variability suggests that  $\alpha$ -actin genotype is not the sole determinant of phenotype.

### Introduction

Nemaline myopathy (NM) is a genetic muscle disorder characterized clinically by muscle weakness and hypotonia and pathologically by the presence of rod-shaped structures (nemaline bodies) in muscle fibers of affected patients. Clinically, the disorder is heterogeneous, ranging from death, in utero, associated with fetal akinesia (Lammens et al. 1997), to a mild skeletal myopathy presenting during childhood or adulthood (North et al. 1997). The

weakness typically affects proximal musculature, with variable involvement of the facial, bulbar, and respiratory muscles. Cardiac muscle is usually spared. Nemaline bodies (rods) are clearly detectable at the light-microscopy (LM) level, and, ultrastructurally, they originate from the Z-disks of the sarcomeres. One of the main components of rods is  $\alpha$ -actinin 2, an actin-binding protein that localizes to the Z-disk (Blanchard et al. 1989). Other pathological features of NM include abnormal fiber type differentiation and fiber atrophy and/or hypertrophy (Volpe et al. 1982; Miike et al. 1986; North et al. 1997). In a subset of patients with NM, mutations have been identified in five different genes—those for  $\alpha$ -tropomyosin slow (*TPM3*) (Laing et al. 1995), nebulin (*NEB*) (Pelin et al. 1999),  $\beta$ -tropomyosin (*TPM2*) (Donner et al. 2000), troponin T1 (*TNNT1*) (Johnston et al. 2000), and muscle  $\alpha$ -skeletal actin (*ACTA1* [MIM 102610]) (Nowak et al.

Received February 13, 2001; accepted for publication March 28, 2001; electronically published April 27, 2001.

Address for correspondence and reprints: Dr. Kathryn N. North, Institute for Neuromuscular Research, The Children's Hospital at Westmead, Locked Bag 4001, Westmead NSW 2145, Sydney, Australia. E-mail: KathrynN@nch.edu.au

© 2001 by The American Society of Human Genetics. All rights reserved. 0002-9297/2001/6806-0005\$02.00

1999). There are additional cases of NM that do not link to any of the five identified loci, suggesting further genetic heterogeneity.

In 1999, we published the first identified cases of NM due to mutations in muscle  $\alpha$ -skeletal actin (Nowak et al. 1999). In skeletal muscle, actin function depends on the balance between monomeric G-actin (globular) and filamentous F-actin, a polymer of G-actin subunits. F-actin, together with tropomyosin, troponin, and nebulin, forms the thin filaments of the skeletal-muscle contractile apparatus. F-actin directly interacts with myosin to generate contractile force (Adelstein and Eisenberg 1980).

The frequency of actin NM and the mechanism by which mutations in *ACTA1* result in the clinical and pathological features of NM are unknown. Here we report a new series of patients with *ACTA1* mutations who are derived from a large Australian cohort. We define the frequency and range of clinical and pathological phenotypes associated with mutations in muscle  $\alpha$ -skeletal actin, and we provide insights into the pathogenetic mechanisms underlying the disease process.

## Subjects and Methods

### Ascertainment of Subjects

The Australian cohort of 72 patients with NM was ascertained through records of the neurology and pathology services in each state. The diagnosis of NM was based on European Neuromuscular Centre (ENMC) criteria (Wallgren-Pettersson and Laing 2000).

### Mutation Analysis

DNA for *ACTA1* mutation analysis was available from 35 patients. All patients were screened for mutations in *ACTA1*, by sequencing of PCR products amplified from exons 2–7 of genomic DNA. DNA samples isolated from  $\geq 100$  normal individuals served as controls. When available, parental DNA samples also were screened. The methodology was per Nowak et al. (1999), except for the use of a different reverse primer (5RB-5'-tgcccgcgactccatacctgg-3') for exon 5 and a different forward primer (6FB-5'-ccagccctctcatcggtgag-3') for exon 6, to avoid a newly identified polymorphism present in intron 5 on  $\sim 15\%$  of chromosomes.

### Histochemistry and Immunohistochemistry for LM

Cryostat sections (8.0  $\mu\text{m}$ ) were stained by means of the modified Gomori trichrome method described by Engel and Cunningham (1963). We performed indirect immunofluorescence, using mouse monoclonal (mAb) anti-skeletal slow myosin (identifies type 1 fibers) (1:250; Chemicon International), mouse mAb anti-skeletal fast myosin (identifies type 2 fibers) (1:200; Sigma),

mouse mAb anti-neonatal skeletal myosin (1:100; Novocastra), affinity-purified rabbit polyclonal anti- $\alpha$ -actinin 2 (1:500) and anti- $\alpha$ -actinin 3 (1:50; North and Beggs 1996), mouse mAb anti-sarcomeric tropomyosin (1:400; Sigma), and mouse mAb anti-nebulin (1:400; Sigma). To determine the expression of  $\alpha$ -skeletal actin and other actin isoforms, we used mouse mAb anti-sarcomeric actin (1:250; Sigma), mouse mAb anti- $\alpha$ -cardiac actin (1:10; American Research Products), mouse mAb anti- $\alpha$ -smooth-muscle actin (1:100; Sigma), mouse mAb anti- $\beta$ -cytoplasmic actin (1:200; Sigma), and sheep anti- $\gamma$ -cytoplasmic actin (1:200; Dr. J. C. Bulinski). Rhodamine-phalloidin was used to identify filamentous actin (1:400; Sigma). We used either affiniPure goat anti-mouse and anti-rabbit CY3- or fluorescein-conjugated secondary antibodies (1:250 and 1:200, respectively; Jackson ImmunoResearch Laboratories) and Alexa488-conjugated goat anti-mouse (1:100; Molecular Probes) for confocal images. All studies were repeated on at least two occasions, to confirm initial findings. All results were compared with results for muscle tissue with normal histology, from age-matched controls.

Stained serial sections were examined under an Olympus BX50 microscope, and images were recorded by either a SPOT Colour Digital Imaging Camera or Scanning Laser Confocal Microscopy (Leica SP2). Analysis of fiber typing and fiber diameters was performed on photographs of serial sections stained with anti-skeletal slow and anti-skeletal fast muscle myosin heavy-chain antibodies.

### RNA Slot-Blot Analysis

RNA was isolated from 40 frozen muscle sections (5  $\mu\text{m}$ ), from patient 2 and from an age- and sex-matched control. RNA was resuspended in 20  $\mu\text{l}$  of DEPC-MilliQ water, and equal volumes were loaded, in duplicate, onto a nylon Hybond-N+ transfer membrane (Amersham) (Kingston 1997). The blots were probed with [ $\gamma$ - $^{32}\text{P}$ ] end-labeled oligonucleotides complementary to the 3' UTR of the  $\alpha$ -skeletal-actin (gaagattcgtcgtcctgagaagtcgctgctggagggtggagtgtg) and  $\alpha$ -cardiac-actin (aataccgtcattcctgactggaaggtagatggagagagaaggcatc) transcripts. The blots were stripped and rehybridized with a human  $\beta$ -spectrin-specific oligonucleotide probe (ggtctctgcgctccgactccgcccgcgcccagcccactg). Levels of transcripts were quantified by densitometric analysis (ImageQuant, version 4.0; Molecular Dynamics).

## Results

### Mutation Analysis

Five different missense *ACTA1* mutations were identified in the five probands (patients 1–5) (fig. 1); these



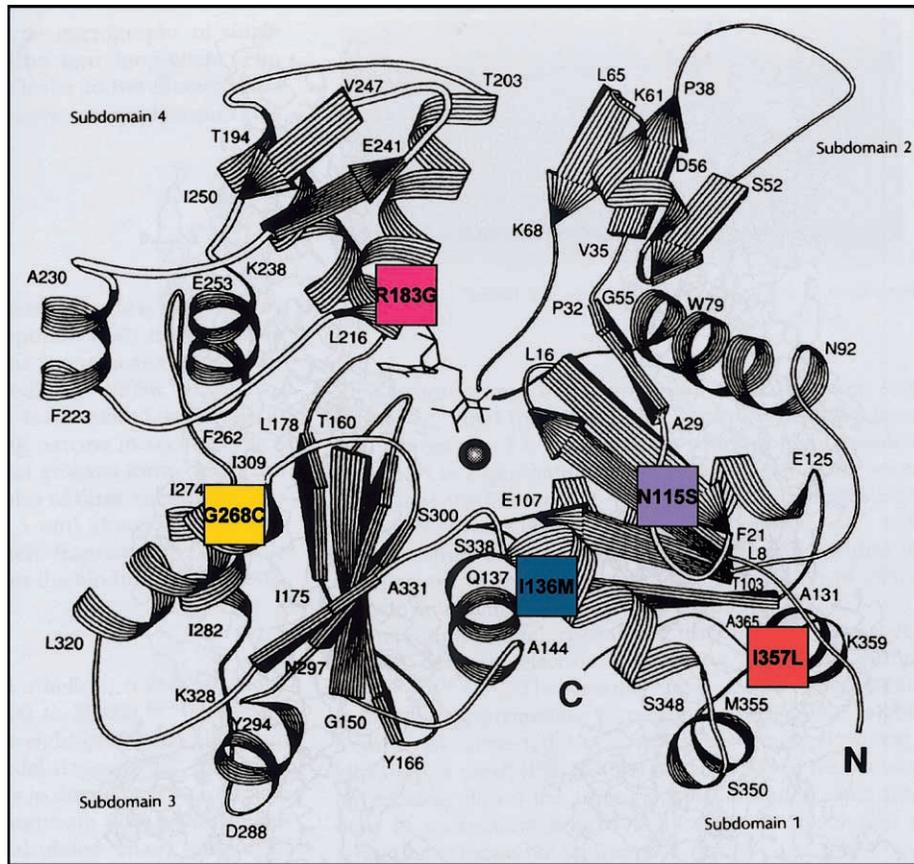

**Figure 1** Position of mutated residues in  $\alpha$ -skeletal actin. Five different missense mutations were identified in seven patients with NM. These mutations' respective locations within the actin molecule are represented by a schematic model of the three-dimensional structure of actin (Kabsch et al. 1990, p. 37 [reprinted by permission from *Nature*]). Patient 1 (I357L) (orange) shows lethal severe congenital; patient 2 (R183G) (pink), lethal severe congenital; patient 3 (G268C) (yellow), childhood onset; patient 4 (I136M) (blue), typical congenital. Also represented is the autosomal dominant family (N115S) (purple).

represent new dominant mutations, on the basis of the absence of family history and of sequencing of genomic DNA from both parents of patients 1–3 and from the mother and two unaffected children of patient 5. Patients 6 and 7 inherited the missense mutation (Asn115Ser) in *ACTA1* from their mother (patient 5). All the mutations gave rise to SSCP variants that were not found in DNA from  $\geq 100$  controls, and all mutated amino acid residues were highly conserved in known actins (fig. 2) (Sheterline et al. 1999). Prenatal diagnosis for *ACTA1* mutation was performed for the family of patient 1 during a subsequent pregnancy; neither the parents nor the fetus carried the *ACTA1* mutation identified in the proband.

*Clinical Features*

*Patient 1.*—This female infant was born, at term, with severe hypotonia, minimal spontaneous movements of the arms and legs, sparse facial movements, and fractures

of both femurs. Both the parents and a 3-year-old sibling were clinically normal. The patient failed to achieve any motor milestones and required a gastrostomy tube for feeding. Results of both cranial magnetic-resonance imaging (MRI) and echocardiography were normal. The patient died of respiratory failure at age 6 mo.

*Patient 2.*—This male infant was born, at term, with severe hypotonia, reduced muscle bulk, lack of anti-gravity movements, and facial diplegia. Decreased fetal movements were noted during the last few weeks of pregnancy. Both the parents and two siblings were clinically normal. The patient failed to achieve any motor milestones and had both difficulty in swallowing and poor respiratory effort. Results of electrocardiography, echocardiography, and cranial MRI were normal. The patient died of respiratory failure at age 13 mo.

*Patient 3.*—This male patient, the first child of healthy parents, had no problems during the neonatal period. At age 5 years, he presented with both inability to run





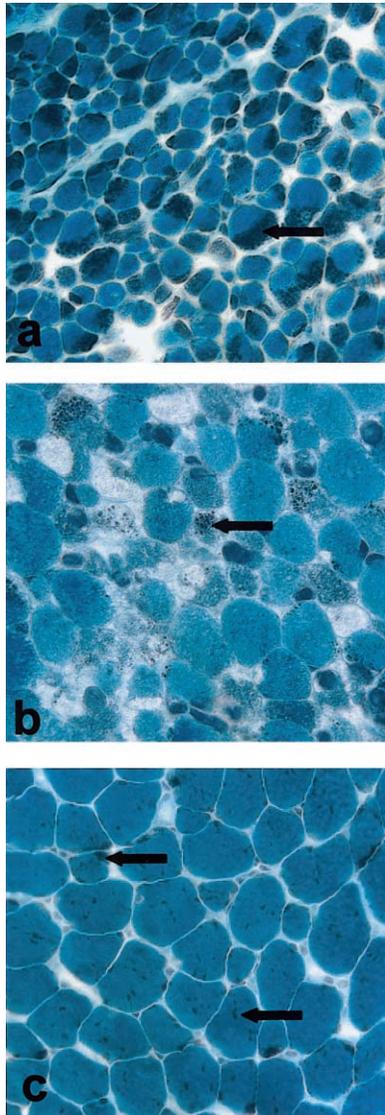

**Figure 3** Gomori trichrome staining of muscle-biopsy sections. Gomori trichrome treatment results in deep-purple staining of nemaline bodies (indicated by arrows), which were observed in muscle-biopsy sections from all patients. Stained sections are shown for patients 1 (severe congenital [a]), 2 (severe congenital [b]), and 6 (childhood onset [c]).

mutations at the EM level, with abundant glycogen granules free in both the sarcoplasm and intermyofibrillar spaces of most fibers (fig. 4). By EM, we observed ultrastructural changes that correlated with clinical severity. In the two patients with severe congenital NM (i.e., patients 1 and 2), areas containing sarcomeres were disordered in appearance, and nemaline bodies occupied a large proportion of fibers, often in areas completely devoid of sarcomeric structural units. Patient 1 also had occasional central nuclei and intranuclear rods. We have observed intranuclear rods in a total of five infants with severe congenital NM, but only patient 1 was found to

have a mutation in  $\alpha$ -skeletal actin (authors' unpublished data). In contrast, the mildly affected patients had fibers containing large areas of normal sarcomeric register. Patient 6 also had many fibers with both a “moth-eaten” appearance and “whorling” of thin filaments (fig. 4), features that we have not observed in an age-matched disease control without an actin mutation.

#### Immunohistochemistry

**Fiber typing.**—Staining with slow myosin demonstrated a marked type I fiber predominance (90%–100%) in five of the six patients, with coexpression of both slow- and fast-myosin isoforms in a subset of fibers in patients 1, 3, and 5 (table 1).  $\alpha$ -Actinin 3 is a Z-line protein expressed only in type II (i.e., fast) fibers (North and Beggs 1996). Patients 1, 3, and 4 (in whom there was 90%–100% type I fiber predominance) showed abnormal expression of  $\alpha$ -actinin 3 in type I (i.e., slow-myosin positive) fibers and/or in a subset of fibers expressing both slow- and fast-myosin isoforms. Patients 5 and 6 did not express detectable levels of  $\alpha$ -actinin 3, because of homozygosity for a stop codon in exon 16 of *ACTN3*, present in ~18% of the normal population (North et al. 1999). Patient 2 had normal type II fiber-restricted  $\alpha$ -actinin 3 expression.

**Actin.**—Immunocytochemical staining of muscle-biopsy sections from controls, by use of an anti- $\alpha$ -skeletal-actin antibody ( $\alpha$ -sr-1, which also recognizes  $\alpha$ -cardiac actin) demonstrated a homogenous “honeycomb” pattern of staining in a meshlike network surrounding individual myofibrils. Unexpectedly, this antibody did not give the striated staining pattern that would be expected if it stained the sarcomeric thin filaments. To unmask the actin epitope in thin filaments, we performed a variety of staining protocols, including acetone fixation and glutaraldehyde fixation, detergent treatment, antigen unmasking by heating, and the use of high-salt buffers. None of these protocols revealed a striated staining pattern when  $\alpha$ -sr-1 was used (data not shown). Other laboratories doing research on muscle tissue have obtained similar results with  $\alpha$ -sr-1 (C. Sewry and H. Jungbluth, personal communication). Therefore,  $\alpha$ -sr-1 appears to recognize  $\alpha$ -skeletal actin at the periphery of myofibrils, rather than an epitope within sarcomeric thin filaments.

$\alpha$ -Sarcomeric-actin staining of muscle sections from patients 3–6 revealed a uniform honeycomb staining pattern when  $\alpha$ -sr-1 was used, similar to that observed in age-matched controls (fig. 5). However, in patients 1 and 2 (who has lethal severe congenital NM), large areas of many fibers showed a complete absence of  $\alpha$ -skeletal-actin immunoreactivity, with abnormal aggregations of actin in a disordered distribution across the fiber (fig. 5f). This staining pattern was not observed in an age-matched patient with severe congenital NM who does not have an

**Table 1****Clinical, Pathological, and Mutational Data on Patients with Actin NM**

PATIENT (FAMILY)	CLINICAL CLASSIFICATION <sup>a</sup>	MODE OF INHERITANCE <sup>b</sup>	AGE AT		FIBER TYPE (%)		FIBERS WITH RODS (%)	FIBER STATUS (%)		ACTIN MUTATION	AMINO ACID SUBSTITUTION	BINDING SITES/ OTHER FUNCTIONS
			Time of Study	Biopsy	Slow Myosin	Fast Myosin		Atrophied	Hypertrophied			
1	Severe congenital	Sporadic	(Died at 6 mo)	6 wk	~99	40–50	99	5–10	0	ATC→CTC	Ile357Leu	$\alpha$ -Actinin, <sup>c</sup> tropomyosin <sup>d</sup>
2	Severe congenital	Sporadic	(Died at 13 mo)	5 wk	50	50	50	5	0	CGC→GGC	Arg183Gly	DNase I <sup>e</sup>
3	Childhood onset	Sporadic	10 years	5 years	100	10–15	14	5	5	GGT→TGT	Gly268Cys	Filament stabilization <sup>f</sup>
4	Typical congenital	Sporadic	45 years	27 years	90	10	98	0	90	ATC→ATG	Ile136Met	?
5 (A)	Typical congenital	AD	35 years	34 years	100	20	35	30	0	AAC→AGC	Asn115Ser	$\alpha$ -Actinin, <sup>g</sup> filamin <sup>h</sup>
6 (A)	Childhood onset	AD	19 years	17 years	100	~1	100	~10	0	AAC→AGC	Asn115Ser	$\alpha$ -Actinin, <sup>g</sup> filamin <sup>h</sup>
7 (A) <sup>i</sup>	Typical congenital	AD	4 years	...	...	...	...	...	...	AAC→AGC	Asn115Ser	$\alpha$ -Actinin, <sup>g</sup> filamin <sup>h</sup>

<sup>a</sup> From Wallgren-Pettersson and Laing (2000).

<sup>b</sup> AD = autosomal dominant.

<sup>c</sup> From Mimura and Asano (1987).

<sup>d</sup> From Moir and Levine (1986).

<sup>e</sup> From Kabsch et al. (1990).

<sup>f</sup> From Holmes et al. (1990).

<sup>g</sup> From Lebart et al. (1993).

<sup>h</sup> From Mejean et al. (1992).

<sup>i</sup> No biopsy was performed on this patient.

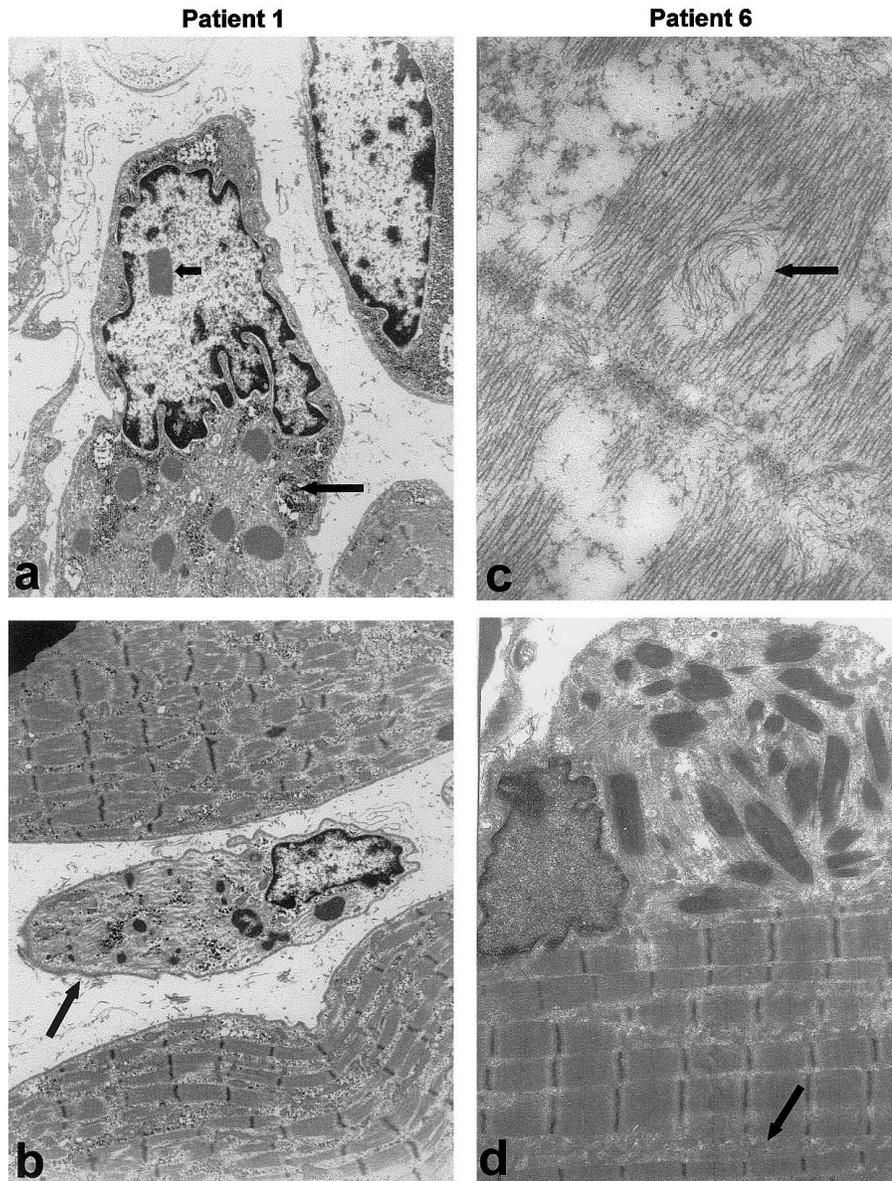

**Figure 4** EM of muscle samples from patients 1 (severe congenital NM [*a* and *b*]) and 6 (childhood onset NM [*c* and *d*]). Nemaline bodies are present in all patients and are associated with disruption of the sarcomeric register. Rods appear either as extensions of sarcomeric Z-lines, in random array without obvious attachment to Z-lines (often in areas devoid of sarcomeres) or in large clusters localized at the sarcolemma or intermyofibrillar spaces (*d*). Glycogen accumulation (*long arrow* in panel *a*) and an increase in intermyofibrillar spaces (*arrow* in panel *d*) are common. Additional features include intranuclear rods (*short arrow* in panel *a*) and dramatically atrophied fibers (*arrow* in panel *b*) in patient 1, as well as whorling of thin filaments in patient 6 (*arrow* in panel *c*).

actin mutation (data not shown).  $\alpha$ -sr-1 did not stain the rods. However, staining with phalloidin demonstrated a striated staining pattern and also intensely stained the rod bodies (fig. 5), suggesting that filamentous actin is a constituent of rods in these patients.

*Sarcomeric proteins.*—In all patients, immunohistochemistry using an antibody that recognizes  $\alpha$ -actinin 2 resulted in intense striated labeling of muscle sections and also positively stained the rod bodies (fig. 5). Double

labeling with  $\alpha$ -actinin 2 and  $\alpha$ -skeletal actin (fig. 5g) demonstrated that areas devoid of sarcomeric actin in patients 1 and 2 contained  $\alpha$ -actinin 2-reactive striations. Immunostaining with antibodies that recognize tropomyosin and nebulin produced intense striated labeling of thin filaments but did not stain rods. In patients 1 and 2, there was striking interfiber variability in the intensity of staining, both for tropomyosin and for nebulin, a feature not observed in mildly affected patients.



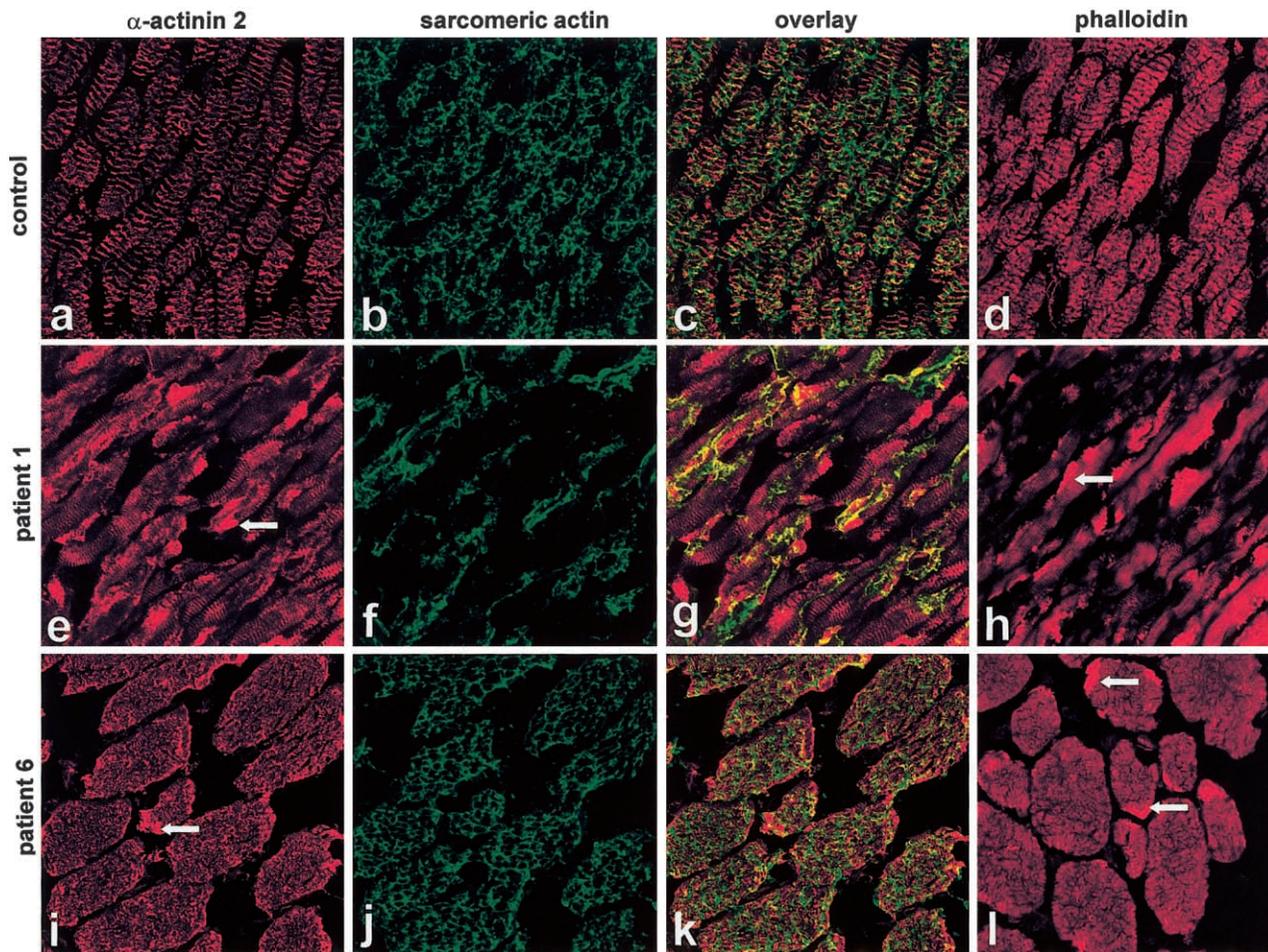

**Figure 5**  $\alpha$ -Actinin 2, sarcomeric-actin, and phalloidin staining of muscle-biopsy sections from patients 1 and 6. Immunolabeling with  $\alpha$ -actinin 2 both demonstrated intense positive staining of Z-lines in all the patients and intensely stained the rods (arrowheads in panels *e* and *i*). Muscle sections labeled with a sarcomeric-actin antibody reveal a meshlike honeycomb staining pattern in the control (*b*) and in mildly affected patients (as shown for patient 6, in panel *j*). The two severely affected patients showed abnormal localization of actin, with large areas devoid of staining (as shown for patient 1, in panel *f*). Double labeling with  $\alpha$ -actinin 2 and  $\alpha$ -skeletal actin (*g*) demonstrated that areas devoid of sarcomeric actin in patients 1 and 2 contained  $\alpha$ -actinin 2-reactive striations. Unlike the sarcomeric-actin antibody, phalloidin demonstrated a striated staining pattern and intensely stained the rods (arrowheads in panels *h* and *l*).

#### Possible Compensation by Other Actin Isoforms

$\alpha$ -Cardiac actin is the major actin isoform expressed in developing and regenerating skeletal muscle. We hypothesized that  $\alpha$ -cardiac actin may compensate for mutant  $\alpha$ -skeletal actin, and we sought to determine expression levels in patients with NM and in controls. Immunostaining of muscle sections by an antibody that specifically recognizes  $\alpha$ -cardiac actin produced intense striated labeling of 10%–20% of fibers in patients 1 and 2, 1%–5% of fibers in patient 3, and occasional or absent staining in patients 4–6. For patients 3–6, these results did not differ significantly from those observed in age-matched controls. The age-matched control for patients 1 and 2 showed only 1%–5% of fibers staining for  $\alpha$ -cardiac actin. However,  $\alpha$ -cardiac-actin staining

was positive in 10%–20% of fibers in an age-matched patient with severe congenital NM but without an actin mutation, suggesting that there is an increased proportion of regenerative fibers as part of the severe disease phenotype, rather than specific compensatory up-regulation of  $\alpha$ -cardiac actin (data not shown). To confirm these results, we performed slot-blot analysis of mRNA encoding  $\alpha$ -skeletal actin and  $\alpha$ -cardiac actin, in muscle-biopsy sections from patient 2 and from an age-matched control (fig. 6). In both samples, the  $\alpha$ -skeletal actin: $\alpha$ -cardiac actin ratio was 4–5:1 and was not suggestive of transcriptional up-regulation of  $\alpha$ -cardiac actin in patient 2.

To determine whether there was altered expression of other actin isoforms in these patients, we stained muscle



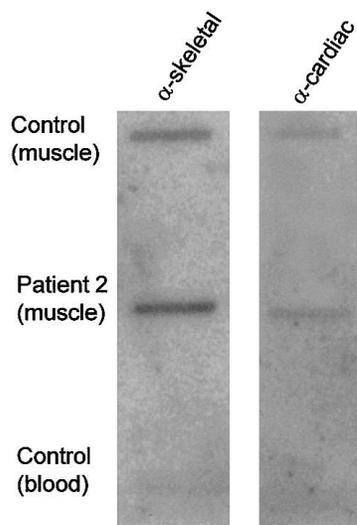

**Figure 6** RNA slot-blot analysis of  $\alpha$ -skeletal-actin and  $\alpha$ -cardiac-actin transcripts. RNA from patient 2 and from an age-matched control was blotted, in duplicate, onto membranes. Membranes were hybridized with oligonucleotide probes complementary to the 3' UTR of the  $\alpha$ -skeletal-actin or  $\alpha$ -cardiac-actin transcripts, were washed, and then were exposed to film. The  $\alpha$ -skeletal actin: $\alpha$ -cardiac actin ratio was  $\sim 4$ – $5$ :1 in both the patient and the control, on the basis of densitometric analysis. Specificity of oligonucleotide labeling was confirmed by an absence of hybridization to RNA isolated from blood, and equal loading between duplicate samples was verified by reprobing with an oligonucleotide complementary to  $\beta$ -spectrin.

sections with antibodies specific to  $\alpha$ -smooth-muscle actin,  $\beta$ -cytoplasmic actin, and  $\gamma$ -cytoplasmic actin. We did not detect any significant difference between samples from the patients and those from controls (data not shown).

## Discussion

In this study, we have identified five novel  $\alpha$ -skeletal-actin mutations in a series of 35 patients with NM, suggesting that *ACTA1* mutations may account for  $\sim 15\%$  of NM cases. The actin mutations in the five sporadic cases represent new dominant mutations. One proband subsequently had two affected children, indicating a dominant inheritance pattern. The marked variability, in clinical phenotype, among patients with different mutations in muscle  $\alpha$ -skeletal actin suggests that the site of the mutation and the nature of the amino acid change have differential effects on thin-filament formation or on protein-protein interactions. For example, patient 1 (who has severe congenital NM) has a mutation at residue 357 (Ile357Leu), which is an active site for competitive interactions with  $\alpha$ -actinin (Mimura and Asano 1987) and tropomyosin (Moir and Levine 1986). Patient 2 (who has severe congenital NM) has a mutation at residue 183

(Arg183Gly), which is involved in interactions with DNase I and in ionic interactions with other parts of actin (Kabsch et al. 1990). This residue, Arg183Cys, also was mutated in a patient with a similar clinical phenotype who was reported by Nowak et al. (1999). The family with autosomal dominant inheritance has a mutation at position 115 (Asn115Ser), a region also implicated in  $\alpha$ -actinin 2 binding (Lebart et al. 1993). The variation in both age at onset and clinical severity in this family suggests that *ACTA1* genotype is not the sole determinant of phenotype and that modifying genetic loci or stochastic factors may influence the clinical presentation.

The pathogenesis of muscle weakness and hypotonia in patients with actin NM is unknown, although disruption of actin structure and interactions is likely to impair myofiber contractility. The percentage of fibers containing rods did not correlate with disease severity. However, the proportion of fibers occupied by rods, the size of the rod clusters, the organization of sarcomeric actin, and the degree of myofibrillar disruption appear to correlate with clinical severity. For example, the two patients with the lethal severe congenital form of NM had both markedly abnormal localization of sarcomeric actin and generalized disorganization of sarcomeric structure, with many of the fibers' regions being completely devoid of ordered sarcomeric register. Numerous fibers in the severely affected patients were almost completely occupied by rods, and there were many atrophied, necrotic rod-filled fibers not visible at the LM level. In contrast, there was both minimal sarcomeric disruption by rods and comparatively normal ultrastructural appearance in patients with a milder phenotype. Accumulation of glycogen was evident in all patients and may reflect a decrease in efficiency of energy utilization. Other features—such as abnormalities of sarcomeric-actin staining, whorling of thin filaments (seen in patient 6), and an excess of thin filaments (Goebel et al. 1997)—may be specific to actin myopathy and assist in guiding a mutational analysis.

Type I fiber predominance and altered expression of fiber type-specific genes was a common histopathological feature. Coexpression of myosin isoforms and expression of fast fiber-specific proteins, such as  $\alpha$ -actinin 3, in fibers expressing only slow myosin suggests, as part of the disease process, either fiber type conversion or an abnormality in the maturation of fiber typing. Compensatory fiber hypertrophy was a striking feature in patient 4, who remains physically active and cycles regularly. Although anecdotal, this observation suggests that patients with actin NM may benefit from regular low-impact exercise.

There was abnormal expression of tropomyosin and nebulin in the patients with severe congenital NM. Both proteins are closely associated with actin in the thin filament, and it is likely that the *ACTA1* mutations af-

fect nebulin and tropomyosin distribution. Transfection of normal and mutant cytoplasmic actin genes into myoblasts results in isoform-specific changes in both the expression and organization of tropomyosin (Schevzov et al. 1993).

In striated muscle, there is coexpression of two sarcomeric actins— $\alpha$ -skeletal actin and  $\alpha$ -cardiac actin—that are highly conserved and that, in their amino acid sequences, differ by only four residues. Cardiac actin is thought to be the major actin isoform present in embryonic skeletal muscle, but it is rapidly replaced, during the postnatal period, by  $\alpha$ -skeletal actin (Collins et al. 1997). The expression of cardiac actin in human fetal skeletal muscle may explain why the two patients with severe congenital NM survived to term but exhibited both severe hypotonia and absence of antigravity movements from birth. In human fetal heart,  $\alpha$ -cardiac actin is the prevalent isoform, whereas  $\alpha$ -skeletal actin is predominant (~60%) in the adult (Boheler et al. 1991). Although mutations in cardiac actin result in dilated cardiomyopathy (Olson et al. 1998), none of the patients with NM with identified mutations in  $\alpha$ -skeletal actin have clinically detectable abnormalities of cardiac-muscle contractility (by echocardiography). Although we cannot exclude subclinical or histological abnormalities of cardiac muscle, the high level of cardiovascular fitness achieved by patient 4 (the competitive long-distance cyclist) suggests that expression of wild-type cardiac actin and the presence of one normal *ACTA1* allele) may be sufficient for normal cardiac-muscle function.

A disease phenotype resulting from a new dominant mutation could be the result either of a functional dominant-negative effect exerted by the mutant gene or of haploinsufficiency. Mice heterozygous for a cardiac-actin knockout are indistinguishable from their wild-type littermates, suggesting that haploinsufficiency does not result in a disease phenotype (Kumar et al. 1997). Our two patients with lethal severe congenital NM had abnormal localization of muscle  $\alpha$ -skeletal actin, and filamentous actin was present in the rods. Taken together, these results suggest that the mutant actin isoform exerts a dominant-negative effect, rather than causing a deficiency in steady-state levels of wild-type actin.

## Acknowledgments

We wish to thank the European Neuromuscular Centre Nematine Myopathy Consortium, particularly Drs. Carina Wallgren-Petersson and Alan Beggs, for their valued discussions of this work, and we thank Dr. Ted Wills for his assistance with the EM. We are indebted to all the families who participated in this study. This study was supported by grants from the National Health and Medical Research Council and

from the Children's Hospital Fund and by a Murdoch University Research Scholarship.

## Electronic-Database Information

The accession number and URL for data in this article are as follows:

Online Mendelian Inheritance in Man (OMIM), <http://www.ncbi.nlm.nih.gov/Omim> (for *ACTA1* [MIM 102610])

## References

- Adelstein RS, Eisenberg E (1980) Regulation and kinetics of the actin-myosin-ATP interaction. *Annu Rev Biochem* 49: 921–956
- Blanchard A, Ohanian V, Critchley D (1989) The structure and function of  $\alpha$ -actinin. *J Muscle Res Cell Motil* 10: 280–289
- Boheler KR, Carrier L, de la Bastie D, Allen PD, Komajda M, Mercadier J-J, Schwartz K (1991) Skeletal actin mRNA increases in the human heart during ontogenic development and is the major isoform of control and failing adult hearts. *J Clin Invest* 88:323–330
- Collins T, Joya JE, Arkell RM, Ferguson V, Hardeman EC (1997) Reappearance of the minor  $\alpha$ -sarcomeric actins in postnatal muscle. *Am J Physiol* 273:C1801–C1810
- Donner K, Ollikainen M, Pelin K, Gronholm M, Carpen O, Wallgren-Petersson C, Ridanpaa M (2000) Mutations in the  $\beta$ -tropomyosin (TPM2) gene in rare cases of autosomal dominant nemaline myopathy. *World Muscle Society abstract. Neuromuscul Disord* 10:342–343
- Engel WK, Cunningham GG (1963) Rapid examination of muscle tissue: an improved trichrome method for fresh frozen biopsy sections. *Neurology* 13:919–923
- Goebel HH, Anderson JR, Hubner C, Oexle K, Warlo I (1997) Congenital myopathy with excess of thin myofilaments. *Neuromuscul Disord* 7:160–168
- Holmes KC, Popp D, Gebhard W, Kabsch W (1990) Atomic model of the actin filament. *Nature* 347:44–49
- Johnston JJ, Kelley RI, Crawford TO, Morton DH, Agarwala R, Koch T, Schäffer AA, Francomano CA, Biesecker LG (2000) A novel nemaline myopathy in the Amish caused by a mutation in troponin T1. *Am J Hum Genet* 67:814–821
- Kabsch W, Mannherz HG, Suck D, Pai EF, Holmes KC (1990) Atomic structure of the actin:DNase I complex. *Nature* 347: 37–44
- Kingston RE (1997) Preparation and analysis of RNA. In: Ausubel FM, Brent R, Kingston RE, Moore DD, Seidman JG, Smith JA, Struhl K (eds) *Current protocols in molecular biology*. John Wiley & Sons, New York, pp 4.0.1–4.10.11
- Kumar A, Crawford K, Close L, Madison M, Lorenz J, Doetschman T, Pawlowski S, Duffy J, Neumann J, Robbins J, Boivin GP, O'Toole BA, Lessard JL (1997) Rescue of cardiac  $\alpha$ -actin-deficient mice by enteric smooth muscle  $\gamma$ -actin. *Proc Natl Acad Sci USA* 94:4406–4411
- Laing NG, Wilton SD, Akkari PA, Dorosz S, Boundy K, Kneebone C, Blumbergs P, White S, Watkins H, Love DR, Haan E (1995) A mutation in the  $\alpha$  tropomyosin gene TPM3 as-

- sociated with autosomal dominant nemaline myopathy. *Nat Genet* 9:75–79
- Lammens M, Moerman P, Fryns JP, Lemmens F, van de Kamp GM, Goemans N, Dom R (1997) Fetal akinesia sequence caused by nemaline myopathy. *Neuropediatrics* 28:116–119
- Lebart MC, Mejean C, Roustan C, Benyamin Y (1993) Further characterization of the  $\alpha$ -actinin-actin interface and comparison with filamin-binding sites on actin. *J Biol Chem* 268:5642–5648
- Mejean C, Lebart MC, Boyer M, Roustan C, Benyamin Y (1992) Localization and identification of actin structures involved in the filamin-actin interaction. *Eur J Biochem* 209:555–562
- Miike T, Ohtani Y, Tamari H, Ishitsu T, Une Y (1986) Muscle fiber type transformation in nemaline myopathy and congenital fiber type disproportion. *Brain Dev* 8:526–532
- Mimura N, Asano A (1987) Further characterization of a conserved actin-binding 27-kDa fragment of actinogelin and  $\alpha$ -actinins and mapping of their binding sites on the actin molecule by chemical cross-linking. *J Biol Chem* 262:4717–4723
- Moir AJ, Levine BA (1986) Protein cognitive sites on the surface of actin: a proton NMR study. *J Inorg Biochem* 28:271–278
- North KN, Beggs AH (1996) Deficiency of a skeletal muscle isoform of  $\alpha$ -actinin (alpha-actinin-3) in merosin-positive congenital muscular dystrophy. *Neuromuscul Disord* 6:229–235
- North KN, Laing NG, Wallgren-Pettersson C (1997) Nemaline myopathy: current concepts. The ENMC International Consortium and Nemaline Myopathy. *J Med Genet* 34:705–713
- North KN, Yang N, Wattanasirichaigoon D, Mills M, Eastal S, Beggs AH (1999) A common nonsense mutation results in  $\alpha$ -actinin-3 deficiency in the general population. *Nat Genet* 21:353–354
- Nowak KJ, Wattanasirichaigoon D, Goebel HH, Wilce M, Pelin K, Donner K, Jacob RL, Hubner C, Oexle K, Anderson JR, Verity CM, North KN, Iannaccone ST, Muller CR, Nurnberg P, Muntoni F, Sewry C, Hughes I, Sutphen R, Lacson AG, Swoboda KJ, Vigneron J, Wallgren-Pettersson C, Beggs AH, Laing NG (1999) Mutations in the skeletal muscle  $\alpha$ -actin gene in patients with actin myopathy and nemaline myopathy. *Nat Genet* 23:208–212
- Olson TM, Michels VV, Thibodeau SN, Tai YS, Keating MT (1998) Actin mutations in dilated cardiomyopathy, a heritable form of heart failure. *Science* 280:750–752
- Pelin K, Hilpela P, Donner K, Sewry C, Akkari PA, Wilton SD, Wattanasirichaigoon D, Bang M-L, Centner T, Hanefeld F, Odent S, Fardeau M, Urtizberea AJ, Muntoni F, Dubowitz V, Beggs AH, Laing NG, Labeit S, de la Chapelle A, Wallgren-Pettersson C (1999) Mutations in the nebulin gene associated with autosomal recessive nemaline myopathy. *Proc Natl Acad Sci USA* 96:2305–2310
- Polgar J, Johnson MA, Weightman D, Appleton D (1973) Data on fiber size in thirty-six human muscles: an autopsy study. *J Neurol Sci* 19:307–318
- Schevzov G, Lloyd C, Hailstones D, Gunning P (1993) Differential regulation of tropomyosin isoform organization and gene expression in response to altered actin gene expression. *J Cell Biol* 121:811–821
- Sheterline P, Clayton J, Sparrow JC (1999) *Actin 1-272*. Oxford University Press, Oxford
- Volpe P, Damiani E, Margreth A, Pellegrini G, Scarlato G (1982) Fast to slow change of myosin in nemaline myopathy: electrophoretic and immunologic evidence. *Neurology* 32:37–41
- Wallgren-Pettersson C, Laing NG (2000) Report of the 70th ENMC International Workshop: nemaline myopathy, 11–13 June 1999, Naarden, The Netherlands. *Neuromuscul Disord* 10:299–306