

Double Inactivation of *NF1* in Tibial Pseudarthrosis

David A. Stevenson, Holly Zhou, Shadi Ashrafi, Ludwine M. Messiaen, John C. Carey, Jacques L. D'Astous, Stephen D. Santora, and David H. Viskochil

Osseous abnormalities, including long-bone dysplasia with pseudarthrosis (PA), are associated with neurofibromatosis type 1 (NF1). Prospectively acquired tissue from the PA site of two individuals with NF1 was used for immunohistochemical characterization and genotype analysis of the *NF1* locus. Typical immunohistochemical features of neurofibroma were not observed. Genotype analysis of PA tissue with use of four genetic markers (*D17S1863*, *GXALU*, *IN38*, and *3NF1-1*) spanning the *NF1* locus demonstrated loss of heterozygosity. These results are the first to document double inactivation of *NF1* in PA tissue and suggest that the neurofibromin-Ras signal transduction pathway is involved in this bone dysplasia in NF1.

Neurofibromatosis type 1 (NF1 [MIM +162200]) is a common autosomal dominant genetic disorder that affects 1 in 3,500 individuals worldwide. It is a genetic condition with a high degree of variability of clinical expression, although it is fully penetrant in adults. The primary skeletal abnormalities associated with NF1, reported in 38% of patients,¹ include long-bone dysplasia, sphenoid-wing dysplasia, and scoliosis. Long-bone dysplasia, seen in 5% of patients with NF1,^{2,3} typically involves the tibia and frequently presents with anterolateral bowing that may progress to fracture and nonunion. Tibial dysplasia is most often unilateral, evident in the first year of life, and usually not associated with a neurofibroma.⁴

The biologic basis, pathogenesis, and molecular causes of pseudarthrosis (PA) and tibial dysplasia are not known. The unilateral nature of tibial dysplasia implicates a random molecular event, which then predisposes the abnormal bone to a progressive sequence of bowing, followed by fracture and subsequent poor healing that may be inherent in the bone itself. In neurofibromas, there is biallelic inactivation of *NF1*; however, studies that examine alterations in the neurofibromin-Ras signal transduction pathway in the osseous dysplasias of NF1 have not been conducted elsewhere.

We evaluated two unrelated individuals with NF1 who had long-bone dysplasia and PA. Patient 1 is a 42-year-old man with a significant family history: a father with NF1 and a brother with NF1 and lower-extremity PA (status postamputation). Clinical findings included >10 café-au-lait macules, axillary freckling, multiple cutaneous and subcutaneous neurofibromas, tibial PA, and mild lumbar scoliosis. Anterolateral bowing of the right lower extremity presented at birth. He fractured his right tibia at age 1 year and underwent a tibia-fibula syndesmosis, and union was achieved. At age 41 years, he fractured his right tibia while

attempting to sit down. Radiographs taken 8 mo later showed PA between the middle and distal third of the tibia, with prominent anterior bowing in the setting of severe osteopenia. Surgical intervention was attempted with a resection of the right tibial PA, tibial osteotomy with realignment and internal fixation with plating, and iliac-crest bone grafting. There was a great deal of scarring and neovascularity, with several centimeters of very poor bone. The synostosis of the tibia and fibula was osteotomized together, with removal of a couple of centimeters of bone. Because of the procurvatum deformity, a realignment osteotomy was done secondarily, which revealed healthy bone on either end of the PA tissue. The specimens consisted of multiple coarse, irregular portions of cortical and cancellous bone, in aggregate, measuring 6.0 × 5.0 × 1.8 cm. At 2 mo and 4 mo after surgery, the PA site was not completely healed, but partial healing was noted at 6 mo postsurgery (fig. 1).

Patient 2 is a 2-year-old boy whose tibial and fibular bowing presented at birth, with subsequent fibular fracture at age 2 wk. Clinical findings consistent with NF1 include more than five café-au-lait macules and tibial PA (fig. 2). Family history was significant: a mother with NF1. Radiographs taken at age 4 mo confirmed tibial and fibular PA, and a brace was applied. Just before surgical intervention, radiographs showed tibial and fibular PA, without callus formation, with 64° of anterior angulation (fig. 3). At age 2 years and 3 mo, the boy underwent left tibial and fibular PA take-down, with open reduction and internal fixation and autogenous as well as demineralized bone matrix grafting. The tibial PA was resected *en bloc* to bleeding bone ends proximally and distally (fig. 4). The fibular PA was also resected in a similar fashion. Williams rodding of the left tibia and fibula was performed, with left iliac crest bone grafting supplemented with demineralized bone

From the Departments of Pediatrics (D.A.S.; J.C.C.; D.H.V.), Pathology (H.Z.; S.A.), and Orthopedics (J.L.D.; S.D.S.), University of Utah, and Shriners Hospital for Children Intermountain (D.A.S.; J.C.C.; J.L.D.; S.D.S.; D.H.V.), Salt Lake City; and Department of Genetics, University of Alabama at Birmingham, Birmingham (L.M.M.)

Received February 17, 2006; accepted for publication March 20, 2006; electronically published May 10, 2006.

Address for correspondence and reprints: Dr. David A. Stevenson, University of Utah Health Sciences Center, Department of Pediatrics, Division of Medical Genetics, 2C412 SOM, Salt Lake City, UT 84132. E-mail: David.Stevenson@hsc.utah.edu

Am. J. Hum. Genet. 2006;79:143–148. © 2006 by The American Society of Human Genetics. All rights reserved. 0002-9297/2006/7901-0016\$15.00



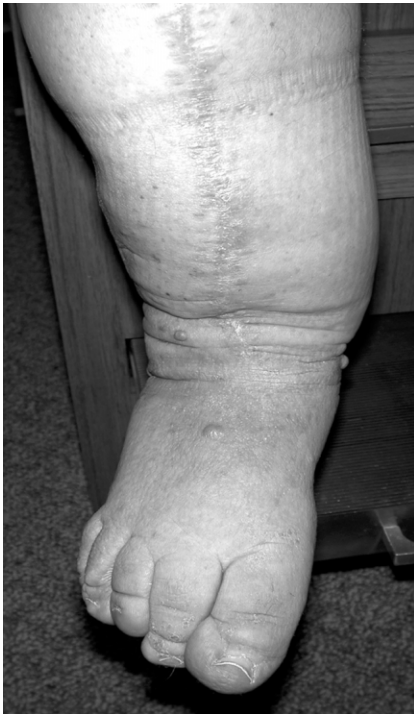

Figure 1. Lower extremity of patient 1

matrix. Radiographs 3 mo after surgery showed callus formation around the PA site, with overall diminished bone density.

Informed consent was obtained from the study subjects, and the study was approved by the Institutional Review Board at the University of Utah. Tissue from the PA site was obtained prospectively from patient 2 during surgery and was obtained retrospectively from paraffin blocks for patient 1. Both tissues were evaluated for immunohistochemical characterization (fig. 5) and genotype analysis of the *NF1* locus.

Well-defined antibody stains were used for routine immunohistochemistry. Samples from both patients demonstrated lack of S100 staining, a marker of Schwann cells typically seen in neurofibromas. In both patients, the PA tissues were composed of cellular soft tissue between bone ends of the fracture gaps and lacked a bony callus seen in normal fracture healing. In patient 1, the cellular tissue was associated with granulation tissue, fibrocartilage, and hyaline cartilage with minimal endochondral ossification. Samples from patient 2 showed lamellar and woven bone with “fibrosis” and osteoclastic giant cells and focal fibrocartilage. The periosteum was markedly thickened with rare foci of reactive bone. No endochondral ossification was observed. Cellular tissue adjacent to bone did not have a distinctive appearance, and typical features of neurofibroma were not observed.

The histologically distinct, hypercellular portions of surgically resected PA tissue from patient 1 were identified using formalin-fixed, paraffin-embedded serial sec-

tions stained with hematoxylin and eosin. Additional serial, unstained sections were microdissected, and DNA was isolated for genome amplification⁵ before specific amplification of the *NF1* locus by PCR. For patient 2, DNA was extracted from fresh-frozen PA tissue by use of standard protocols. Constitutional DNA from white blood cells was used for comparison with tissue DNA, to assess allelic imbalance of the *NF1* locus.

Amplified products were subjected to genotype analysis with use of four genetic markers (*D17S1863*, *GXALU*, *IN38*, and *3NF1-1*) spanning the *NF1* locus, to detect allelic imbalance and loss of heterozygosity (LOH). *D17S1863* and

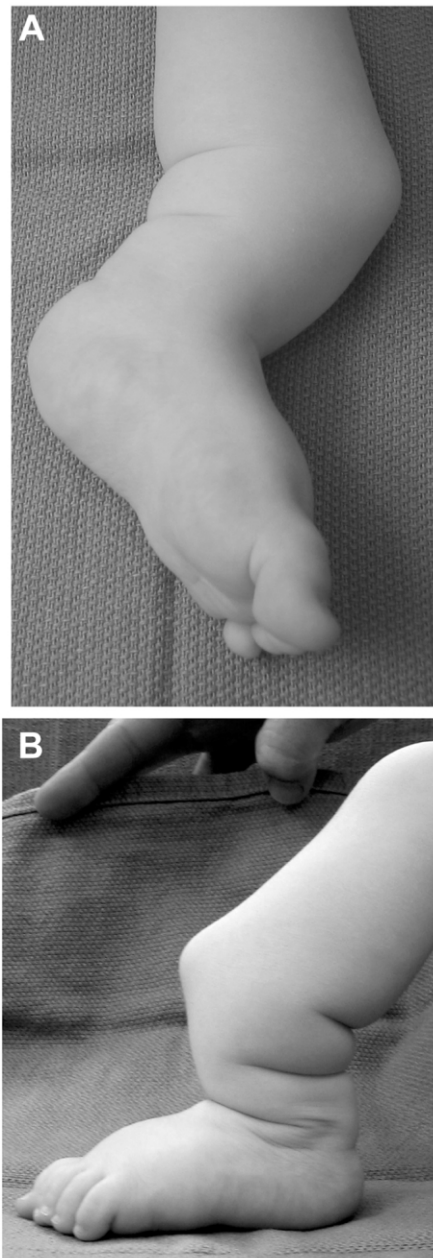

Figure 2. Lower extremity of patient 2



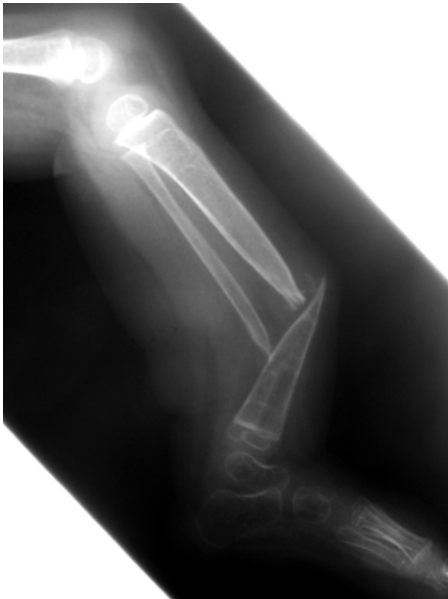

Figure 3. Radiographs of patient 2 showing tibial and fibular bowing, with nonunion of fracture.

3NF1-1 are extragenic markers flanking the *NF1* locus (UCSC Genome Browser; May 2004 assembly). Marker *3NF1-1* is a dinucleotide-repeat polymorphic marker (~218 kb 3' of *NF1*) with a product size of 245 bp (forward primer: CTTCCATGGCTGCTAACATC; reverse primer: CCCTGTGGTGTAGTTCAACA).⁶ *GXALU* is an intragenic STR polymorphism (AAAT)_n in intron 27b.⁷ *IN38* is an intragenic STR polymorphism (CA)_n in intron 38.⁸ This methodology has been used extensively to identify LOH at the *NF1* locus in NF1-related tumor tissue.^{9,10} After PCR, the PCR product was run on the Applied Biosystems 3130xl Genetic Analyzer with Applied Biosystems POP-7 Polymer, 36-cm capillary, and GeneScan500 LIZ size standard. The data were analyzed and scored using Applied Biosystems GeneMapper software (Applied Biosystems). Genotype analysis of the amplified DNA products from the histologically distinct, hypercellular portions of surgically resected PA tissue showed clear LOH at *D17S1863*, *GXALU*, and *3NF1-1* in patient 1 and showed *D17S1863*, *IN38*, and *3NF1-1* in patient 2 (*IN38* was noninformative in patient 1, and *GXALU* was noninformative in patient 2). This was confirmed on separate analysis. Comparison of allele ratios of PCR products of the informative genetic loci from both blood and tissue is shown in figures 6 and 7.

Peripheral blood was collected from both patients for constitutional mutation analysis with use of protocols published elsewhere.¹¹ The constitutional *NF1* gene mutation from peripheral lymphocytes was identified as a nonsense mutation in exon 16 (c.2446C→T; p.R816X) in patient 1 and as a nonsense mutation in exon 45 (c.7846C→T; p.R2616X) in patient 2 (fig. 8). The mutant allele was retained in the PA tissue in patient 2, which documents

double inactivation of *NF1*. We were unable to identify which allele was retained in patient 1 because of limited and poor-quality DNA extracted from the paraffin-embedded sample of the PA tissue.

To our knowledge, this is the first documentation of double inactivation of *NF1* in PA tissue. These results suggest that rare double inactivation of *NF1* by somatic mutation of the *NF1* gene, in a population of cells that depend on appropriate neurofibromin-regulated Ras signaling to maintain normal bone, contributes to the development or progression of PA in NF1. Still, the role neurofibromin plays in the growth and development of bone is poorly understood. Neurofibromin, the *NF1* gene product, has "tumor suppressor" activities through its interactions with Ras and may converge with other biochemical pathways that involve bone, such as bone morphogenetic protein-signal transduction.

Previous histological evaluations of bone and the surrounding tissue have failed to determine the pathogenesis of PA.¹²⁻¹⁶ The primary histologic finding was the presence of abnormal, highly cellular, fibromatosis-like tissue, commonly associated with a thickened periosteum surrounding the PA site. Most investigators concluded that there was no evidence of an intraosseous or periosteal neurofibroma, and comparison between those with and without NF1 did not identify histological differences.

In our immunohistochemical study, the cellular tissues were negative for S100, a marker for Schwann cells that is invariably seen in benign neurofibroma tissue, which supports the general consensus that neurofibromas rarely occur at the site of PA. The lack of association of neurofibromas with long-bone dysplasia and PA in this and previous reports suggests that intrinsic bone pathology, caused by loss of a functional *NF1* gene and aberrant Ras signaling, may play a primary role in the skeletal abnormalities in NF1.

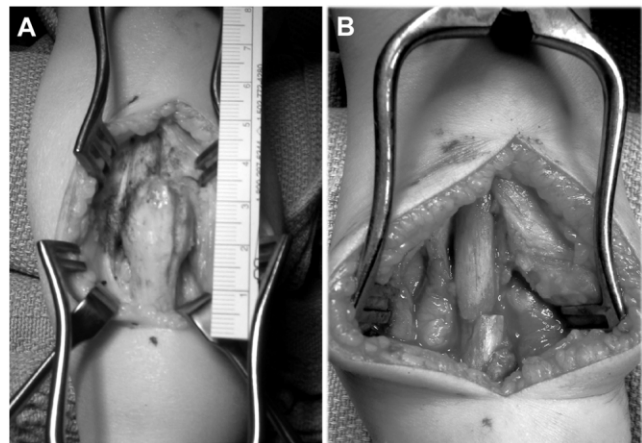

Figure 4. Intraoperative images of PA site of patient 2. A, PA site prior to resection. B, Operative site after resection of tibial PA.

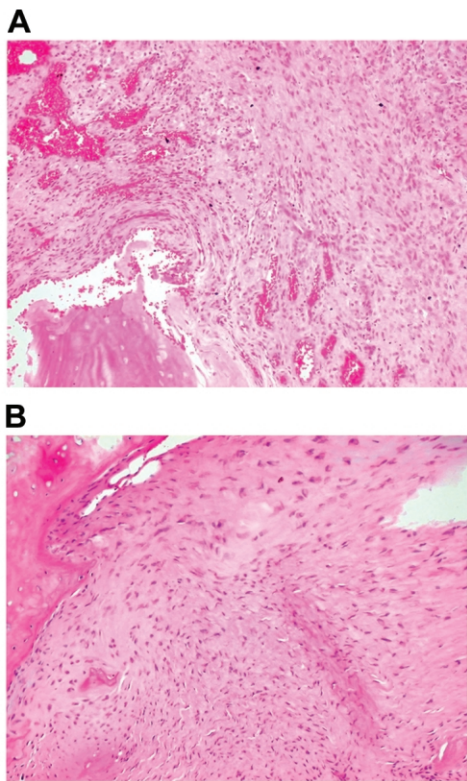

Figure 5. Area where DNA was extracted for genotyping. *A*, In patient 1, hematoxylin and eosin stain of a paraffin-embedded section from a tibial PA specimen. *B*, In patient 2, hematoxylin and eosin stain of a paraffin-embedded section from a tibial PA specimen.

Several recent studies of animal models have provided evidence that *NF1* plays an important role in regulating osteoprogenitors and the composition of the bone matrix during ossification. In heterozygous *Nf1*^{+/-} mice, *Nf1* haploinsufficiency deregulated Ras signaling in bone marrow-inducible osteoprogenitors, induced premature osteoblast apoptosis, and altered osteoprogenitor cell proliferation and differentiation.¹⁷ Phosphorylated p42/p44 MAP kinases (MAPKs) were found to be elevated in hypertrophic chondrocytes of *Nf1*^{+/-} rodent embryos.¹⁸ In a study of fracture healing of mouse tibia and experimental PA in rat,¹⁹ *NF1* gene expression was present in maturing and hypertrophic cartilage in both models. In the same study, phosphorylated p44/42 MAPK was detected in a subpopulation of the hypertrophic chondrocytes. Kuorilehto et al.¹⁹ concluded that *NF1* gene expression and neurofibromin activity are needed for normal fracture healing, possibly by restraining excessive Ras-MAPK pathway activation.

In normal fracture healing, bony callus develops with new bone formation through membranous (periosteal) and endochondral ossification. The participating osteoblasts originate from proliferation and differentiation of osteoprogenitors in multipotential mesenchymal cells of the

periosteum and marrow stroma cells. Loss of *NF1* function with subsequent Ras deregulation in NF1 may lead to altered osteoblastic/osteoprogenitor differentiation and proliferation, impaired bony callus formation, and overgrowth of cellular tissue due to preferred fibroblast/myofibroblast differentiation of multipotential mesenchymal cells in stroma and periosteal cells. Further studies on prospectively obtained PA tissue will help confirm these findings and support future treatment protocols that could be focused on local diminution of aberrant Ras signaling.

Acknowledgments

We thank the study participants, research coordinators, and laboratory assistants (Heather Wintch, Jeanne Siebert, Susan Geyer,

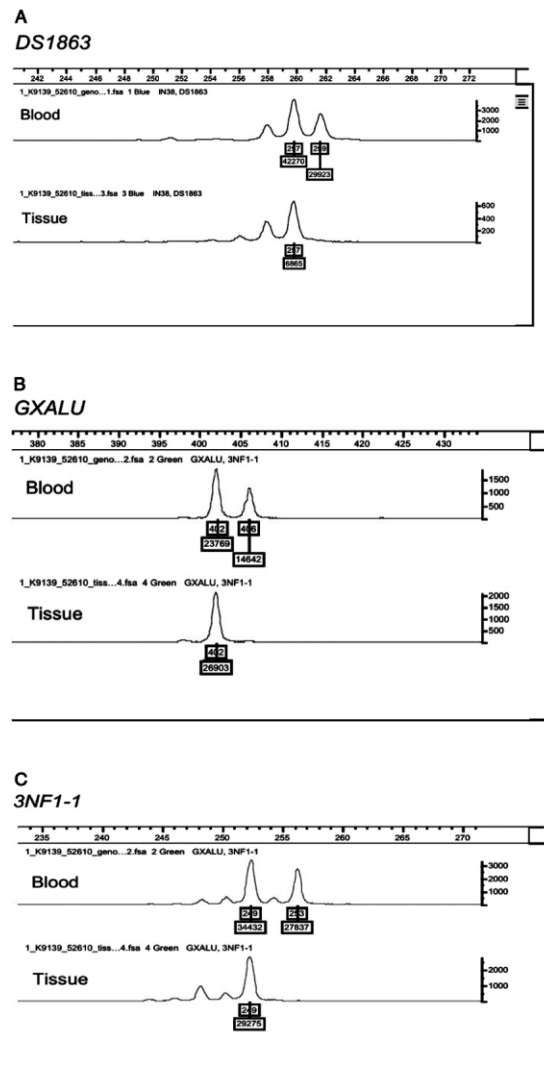

Figure 6. Allele imbalance genotype analysis of blood DNA and tissue DNA for patient 1, with use of three genetic markers. *A*, *D17S1863*, which lies centromeric of the *NF1* locus. *B*, *GXALU*, intragenic marker (STR in intron 27b). *C*, *3NF1-1*, which lies just telomeric of the *NF1* locus.

Meredith Winn, Diane Hartford, Bronte Clifford, and Terri S. Nielsen-Rogers), for their help in this study. We thank the members of the Genomics Core Facility at the University of Utah for their assistance, Dr. Lor Randall for his assistance and referral of study subject, and Dr. Cheryl Coffin for valuable insight in clinical pathology. We thank Tom Callens, from the Medical Genomics Lab at the University of Alabama at Birmingham, for help with the *NF1* mutational analysis. This research was performed with support in part from the Shriners Research Foundation, National Center for Research Resources Public Health Services research grant M01-RR00064, National Institute of Neurological Disorders and Stroke research grant 1 K23 NS052500-01, the Children's Health Research Center at the University of Utah, and the Clinical

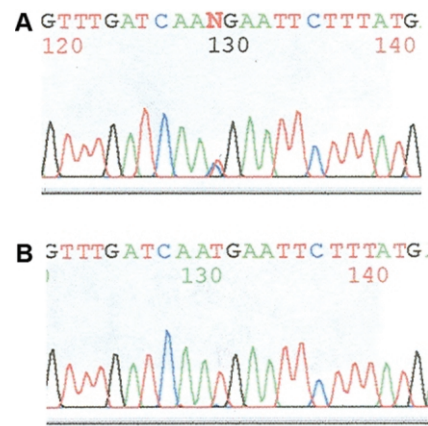

Figure 8. Sequencing profile of blood (A) and tissue (B) of patient 2.

Genetics Research Program supported by the Primary Children's Research Foundation. The ideas for this research originated in part from discussion at a symposium for bone-related issues in NF1 that was supported by Shriners Hospital for Children Intermountain and the National Neurofibromatosis Foundation, now known as the "Children's Tumor Foundation."

Web Resources

The URLs for data presented herein are as follows:

Genomics Core Facility, <http://www.cores.utah.edu/genomics/> (for the Utah Index Set at the University of Utah)
 Online Mendelian Inheritance in Man (OMIM), <http://www.ncbi.nlm.gov/Omim/> (for NF1)
 UCSC Genome Browser, <http://genome.ucsc.edu/cgi-bin/hgGateway> (for the May 2004 Assembly)

References

1. Crawford AH, Schorry EK (1999) Neurofibromatosis in children: the role of the orthopaedist. *J Am Acad Orthop Surg* 7: 217–230
2. McElhannon FM Jr (1975) Congenital pseudoarthrosis of the tibia. *South Med J* 68:824–827
3. Riccardi VM (1981) Von Reckingham neurofibromatosis. *N Engl J Med* 305:1617–1626
4. Stevenson DA, Birch PH, Friedman JM, Viskochil DH, Balestrazzi P, Boni S, Buske A, Korf BR, Niimura M, Pivnick EK, Schorry EK, Short MP, Tenconi R, Tonggard JH, Carey JC (1999) Descriptive analysis of tibial pseudarthrosis in patients with neurofibromatosis 1. *Am J Med Genet* 84:413–419
5. Paulson TG, Galipeau PC, Reid BJ (1999) Loss of heterozygosity analysis using whole genome amplification, cell sorting, and fluorescence-based PCR. *Genome Res* 9:482–491
6. López Correa C, Brems H, Lázaro C, Estivill X, Clementi M, Mason S, Rutkowski JL, Marynen P, Legius E (1999) Molecular studies in 20 submicroscopic neurofibromatosis type 1 gene deletions. *Hum Mutat* 14:387–393
7. Xu G, Nelson, L, O'Connell P, White R (1991) An Alu polymorphism intragenic to the neurofibromatosis type 1 gene. *Nucleic Acids Research* 19:3764
8. Lazaro C, Gaona A, Xu G, Weiss R, Estivill X (1993) A highly

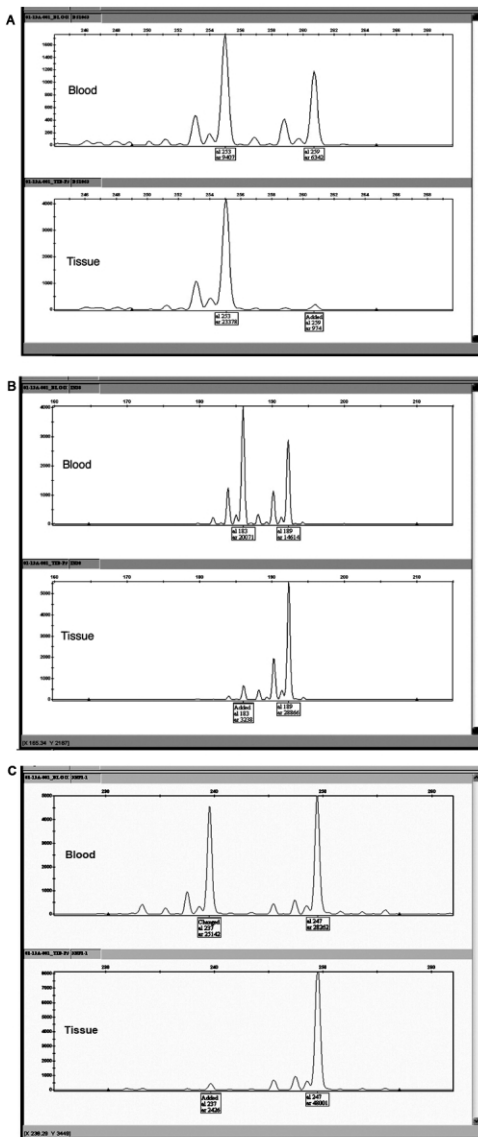

Figure 7. Allele imbalance genotype analysis of blood DNA and tissue DNA for patient 2, with use of three genetic markers. A, *D17S1863*, which lies centromeric of the *NF1* locus. B, *IN38*, intragenic marker (STR in intron 38). C, *3NF1-1*, which lies just telomeric of the *NF1* locus.

- informative CA/GT repeat polymorphism in intron 38 of the human neurofibromatosis type 1 (NF1) gene. *Hum Genet* 92:429–430
9. Sawada S, Florell S, Purandare S, Ota M, Stephens K, Viskochil D (1996) Identification of *NF1* mutations in both alleles of a dermal neurofibroma. *Nat Genet* 14:110–112
 10. Rasmussen SA, Overman J, Thomson SA, Colman SD, Abernathy CR, Trimpert RE, Moose R, Viridi G, Roux K, Bauer M, Rojiani AM, Maria BL, Muir D, Wallace MR (2000) Chromosome 17 loss-of-heterozygosity studies in benign and malignant tumors in neurofibromatosis type 1. *Genes Chromosomes Cancer* 28:425–431
 11. Messiaen LM, Callens T, Mortier G, Beysen D, Vandenbroucke I, Van Roy N, Speleman F, De Paepe A (2000) Exhaustive mutation analysis of the *NF1* gene allows identification of 95% of mutations and reveals a high frequency of unusual splicing defects. *Hum Mutat* 15:541–555
 12. Briner J, Yunis E (1973) Ultrastructure of congenital pseudarthrosis of the tibia. *Arch Pathol* 95:97–99
 13. Boyd HB (1982) Pathology and natural history of congenital pseudarthrosis of the tibia. *Clin Orthop* 166:5–13
 14. Blauth M, Marms D, Schmidt D, Blauth W (1984) Light- and electron-microscopic studies in congenital pseudarthrosis. *Arch Orthop Trauma Surg* 103:269–277
 15. Hefti F, Bollini G, Dungal P, Fixsen J, Grill F, Ippolito E, Romanus B, Tudisco C, Wientroub S (2000) Congenital pseudarthrosis of the tibia: history, etiology, classification, and epidemiologic data. *J Pediatr Orthop* 9:11–15
 16. Ippolito E, Corsi A, Grill F, Wientroub S, Bianco P (2000) Pathology of bone lesions associated with congenital pseudarthrosis of the leg. *J Ped Ortho Part B* 9:3–10
 17. Yu X, Chen S, Potter OL, Murthy SM, Li J, Pulcini JM, Ohashi N, Winata T, Everett ET, Ingram D, Clapp WD, Hock JM (2005) Neurofibromin and its inactivation of Ras are prerequisites for osteoblast functioning. *Bone* 36:793–802
 18. Kuorilehto T, Nissinen M, Koivunen J, Benson MD, Peltonen J (2004) NF1 tumor suppressor protein and mRNA in skeletal tissues of developing and adult normal mouse and NF1-deficient embryos. *J Bone Miner Res* 19:983–989
 19. Kuorilehto T, Ekholm E, Nissinen M, Hietaniemi K, Hiltunen A, Paavolainen P, Penttinen R, Peltonene J (2006) NF1 gene expression in mouse fracture healing and in experimental rat pseudarthrosis. *J Histochem Cytochem* 54:363–370