Subcutaneous seeding of hepatocellular carcinoma after percutaneous needle biopsy



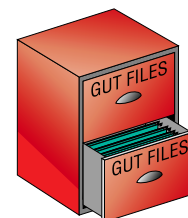

Background—In patients with a hepatic mass, malignancy can be diagnosed or excluded by a needle biopsy. However, this procedure can cause the formation of subcutaneous metastatic nodules in the needle tract. We present a case of recurrent subcutaneous seeding four years after a biopsy of a small hepatocellular carcinoma (HCC).

Case report—A 30 year old woman with hepatitis B liver cirrhosis presented with a raised serum α -fetoprotein (AFP) (271 μ g/l; normal: <20 μ g/l); ultrasound detected a liver mass. Additional spiral computed tomography showed a 2 cm diameter subcapsular mass in segment V. There were also two satellite lesions, measuring less than

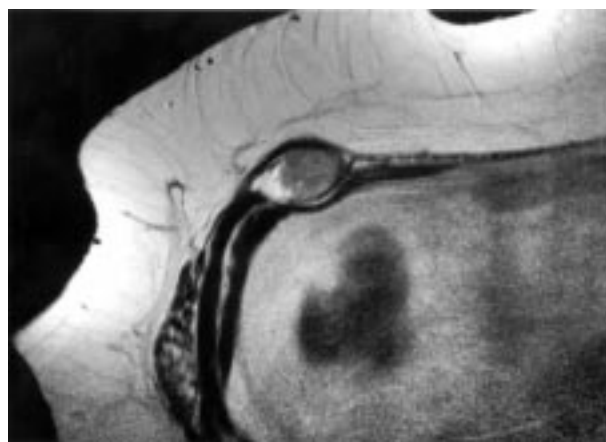

Figure 1 Magnetic resonance imaging of the abdomen four years after hemihepatectomy. A subcutaneous nodule 1 cm in diameter is visible in the subcutaneous fat of the abdominal wall. This is the puncture site of the needle biopsy.

1 cm in the same segment. To confirm the diagnosis of HCC, an ultrasound guided needle biopsy was performed using an 18 gauge Tru-cut needle and Biopsy-gun. Two passes were needed to obtain adequate specimens. Subsequent histological examination showed HCC. A right hemihepatectomy was performed, resulting in a radically resected multifocal HCC without vascular ingrowth; the main nodule was located subcapsularly. Follow up consisted of ultrasonography and measurement of serum AFP concentrations twice yearly.

After four years, the patient presented with raised serum AFP and a nodule measuring 1 cm diameter in the subcutaneous fat; this was shown by magnetic resonance imaging (fig 1). No hepatic lesions were detected on the liver. An aspiration biopsy showed characteristics of HCC, and the nodule was excised; histological examination revealed a moderately differentiated HCC.

Discussion—Needle biopsies, especially fine needle biopsies, are considered to be relatively safe and accurate in obtaining a diagnosis of malignancy.¹⁻⁴ However, depending on the retrieval rate, the number of passes needed to obtain sufficient material for histological examination varies. In a porcine model, larger (<20 gauge) needles were more efficient as fewer passes were needed to obtain enough material for histological examination.⁵ Sangalli and colleagues³ found a 86.6% retrieval rate suitable for histological examination, but d'Aquino and coworkers⁶ found only 10 of 27 samples from cirrhotic livers appropriate.

The incidence of needle track seeding may rise as a result of the puncture of tumours detected at an early stage in patients with a longer life expectancy. A multicentre questionnaire detected a needle track dissemination risk of

Table 1 Cases of needle track seeding in patients with hepatocellular carcinoma

Reference	Sex/age	Treatment	Death after diagnosis	Recurrence site	Diameter of primary tumour	Needle size	Time between FNAB and recurrence	Puncture purpose	Puncture frequency
Nakamuta and colleagues ¹²	F/63	PEIT	—	Subcutis	2 cm	21 G	5 months	Diagnostic	—
Cedrone and colleagues ¹³	M/64	PEIT	19 months	Abdominal wall	3.2 cm	20–22 G	6 months	Diagnostic/therapeutic	10
Evans and colleagues ¹⁴	M/70	Resection	—	Whole needle track	—	—	12 months	Diagnostic	—
Quaghebeur and colleagues ¹⁵	M/40	Hemihpatectomy	—	Subcutis	—	—	4 years	Diagnostic	—
		Inoperable because of recurrence	3 months	Chest wall	9 cm	Tru-cut?	3 weeks	Diagnostic	—
John and colleagues ¹⁶	M/71	Inoperable because of recurrence	3 months	Abdominal muscle	10 cm	18 G	2 months	Diagnostic	2
Park and colleagues ¹⁷	M/67	TCE	—	Subcutis abdominal wall	9 cm	20 G	4 months	Diagnostic	—
Onodera and colleagues ¹⁸	F/38	TAE	—	Subcutis abdominal wall	4 cm	22 G	3 months	Diagnostic	1
Sakurai and colleagues ¹⁹	M/62	TCE/TAE/lobectomy	—	Subcutis abdominal wall	4.3 cm	Tru-cut?	8 months	Diagnostic	—
Yamada and colleagues ²⁰	F/74	Segmentectomy	—	Subcutis	1.5 cm	21 G	13 months	Diagnostic	2
Isobe and colleagues ²¹	F/47	Left hemihpatectomy	9 months	Subcutis	—	22 G	9 months	Diagnostic	2
Herszenyi and colleagues ²²	—	—	—	Subcutis	—	20 G	—	Diagnostic	1
Jourdan and colleagues ²³	M/34	Left hemihpatectomy	3 years	Intrahepatic	5 cm	>20 G	6 months	Diagnostic	2
Andersson and colleagues ⁹	M/62	Inoperable	11 months	Subcutis, needle track	—	—	1 month	Diagnostic	—
Current study	F/36	Hemihpatectomy	—	Abdominal wall	2 cm	18 G	4 years	Diagnostic	—

PEIT, percutaneous ethanol injection therapy; TCE, transcatheter embolisation; TAE, transarterial embolisation; G, gauge.

0.006%, consistent with the risk found in other studies.⁷ In an animal model, 10^2 to 10^4 tumour cells could be seeded from a solid tumour by a fine needle biopsy⁸; tumour growth resulted in 85% of these seedings. Andersson *et al* concluded that the incidence of implantation metastases after fine needle procedures is probably underestimated because the number of reported cases is not consistent with estimated recurrence risks and, in some cases, recurrence was not reported although known to exist.⁹⁻¹⁰ To our knowledge, 15 needle track seedings after biopsy of HCC have been reported during the past 15 years (table 1).¹¹ In most of these cases, diagnosis of HCC was followed by curative treatment (n=7). Two patients had irresectable cancer because of needle track recurrence, and the primary tumour could not be resected in a further two patients.

Conclusion—A critical evaluation of the role of needle biopsies in resectable HCC is needed. A needle biopsy may be indicated only if it is not possible to diagnose HCC by other means—such as increased AFP concentrations, spiral computed tomography, or magnetic resonance imaging. The needle track should be marked on the skin and pass through liver tissue. Finally, the entire track should be resected at surgery for the primary tumour. A single pass with a larger needle (18 gauge) may be preferable to multiple passes with smaller calibre needles. Needle biopsies are not indicated to confirm HCC in patients suitable for liver transplantation.

S N SCHOTMAN

Departments of General Surgery

R A DE MAN

Department of Hepatogastroenterology

J STOKER

Department of Radiology

P E ZONDERVAN

Department of Pathology

J N M IJZERMANS

*Department of General Surgery,
Erasmus University Hospital Dijkzigt,
P.O. Box 2040, 3000 CA Rotterdam,
The Netherlands*

Correspondence to: Dr IJzermans (email: IJzermans@hklkz.azr.nl).

- 1 Livraghi T, Damascelli B, Lombardi C, *et al*. Risk in fine-needle abdominal biopsy. *J Clin Ultrasound* 1983;11:77–81.
- 2 Bru C, Marto A, Bruix J, *et al*. Diagnostic accuracy of fine-needle aspiration biopsy in patients with hepatocellular carcinoma. *Dig Dis Sci* 1989;34:1765–9.
- 3 Sangalli G, Livraghi T, Giordano F. Fine needle biopsy of hepatocellular carcinoma: improvement in diagnosis by microhistology. *Gastroenterology* 1989;96:524–6.
- 4 Sbolli G, Fornari F, Civardi G, *et al*. Role of ultrasound guided fine needle aspiration biopsy in the diagnosis of hepatocellular carcinoma. *Gut* 1990;31:1303–5.
- 5 Plecha DM, Goodwin DW, Rowland DY, *et al*. Liver biopsy: effects of biopsy needle caliber on bleeding and tissue recovery. *Radiology* 1997;204:101–4.
- 6 D'Aquino M, Michieletto L, Caprioglio L, *et al*. Fine needle liver biopsy of hepatocellular carcinoma: is sampling simple? *Gastroenterology* 1989;97:247–8.
- 7 Smith EH. Complications of percutaneous abdominal fine-needle biopsy. *Radiology* 1991;178:253–8.
- 8 Ryd W, Hagmar B, Eriksson O. Local tumour cell seeding by fine-needle aspiration biopsy. A semiquantitative study. *Acta Pathol Microbiol Immunol Scand* 1983;91:17–21.
- 9 Andersson R, Andrén-Sandberg A, Lundstedt C, *et al*. Implantation metastases from gastrointestinal cancer after percutaneous puncture or biliary drainage. *Eur J Surg* 1996;162:551–4.
- 10 Roussel F, Nouvet G. Evaluation of large-needle biopsy for the diagnosis of cancer. *Acta Cytol* 1995;39:449–52.
- 11 Navarro F, Taourel P, Michel J, *et al*. Diaphragmatic and subcutaneous seeding of hepatocellular carcinoma following fine-needle aspiration biopsy. *Liver* 1998;18:251.
- 12 Nakamuta M, Tanabe Y, Ohashi M, *et al*. Transabdominal seeding of hepatocellular carcinoma after fine-needle aspiration biopsy. *J Clin Ultrasound* 1993;21:551–6.
- 13 Cedrone A, Rapaccini GL, Pompili M, *et al*. Neoplastic seeding complicating percutaneous ethanol injection for treatment of hepatocellular carcinoma. *Radiology* 1992;183:787–8.
- 14 Evans GH, Harries SA, Hobbs KE. Safety of and necessity for needle biopsy of liver tumours. *Lancet* 1987;14:620.
- 15 Quaghebeur G, Thompson JN, Blumgart LH, *et al*. Implantation of hepatocellular carcinoma after percutaneous needle biopsy. *J R Coll Surg Edinb* 1991;36:127.
- 16 John TG, Garden OJ. Needle track seeding of primary and secondary liver carcinoma after percutaneous liver biopsy. *HPB Surg* 1993;6:199–204.
- 17 Park YM, Lee CD, Yoon KH, *et al*. A case of subcutaneous seeding of hepatocellular carcinoma after fine needle aspiration biopsy. *Korean J Intern Med* 1989;4:96–100.
- 18 Onodera H, Oikawa M, Abe M, *et al*. Cutaneous seeding of hepatocellular carcinoma after fine-needle aspiration biopsy. *J Ultrasound Med* 1987;6:273–5.
- 19 Sakurai M, Seki K, Okamura J, *et al*. Needle tract implantation of hepatocellular carcinoma after percutaneous liver biopsy. *Am J Surg Pathol* 1983;7:191–5.
- 20 Yamada N, Shinzawa H, Ukai K, *et al*. Subcutaneous seeding of small hepatocellular carcinoma after fine needle aspiration biopsy. *J Gastroenterol Hepatol* 1993;8:195–8.
- 21 Isobe H, Imari Y, Sakai H, *et al*. Subcutaneous seeding of hepatocellular carcinoma following fine-needle aspiration biopsy. *J Clin Gastroenterol* 1993;17:350–2.
- 22 Herszenyi L, Farinati F, Cecchetto A, *et al*. Fine-needle biopsy in focal liver lesions: the usefulness of a screening programme and the role of cytology and microhistology. *Ital J Gastroenterol* 1995;27:473–8.
- 23 Jourdan JL, Stubbs RS. Percutaneous biopsy of operable liver lesions: is it necessary or advisable? *N Z Med J* 1996;109:469–70.