Do patients with maternal uniparental disomy for chromosome 7 have a distinct mild Silver-Russell phenotype?

EDITOR-Silver-Russell syndrome (SRS) is characterised by severe intrauterine growth retardation (IUGR), postnatal short stature, asymmetry of the face, body, and limbs, short and incurved fifth fingers, and a characteristic triangular face with a prominent and bossed forehead, a small lower jaw, and downturned corners of the mouth.12 Many other slightly dysmorphic features are seen in SRS patients (table 1) and these have been regarded mostly as confirmatory, not obligatory, for the diagnosis.<sup>3-5</sup> Any one feature is not consistently observed in all SRS patients and the expression of features tends to vary greatly among subjects leading to considerable heterogeneity.3 4 Straightforward criteria for the evaluation of the severity of SRS characteristics have not been set and it has been proposed that SRS might in fact comprise different subgroups.4 6 Most SRS cases are sporadic, but different monogenic modes of inheritance have been proposed.<sup>7-9</sup> Abnormalities of chromosomes 8, 15, 17, and 18 have also been associated with SRS.10-15

Maternal uniparental disomy of chromosome 7 (mat-UPD(7)), the inheritance of both copies of chromosome 7 exclusively from the mother, occurs in approximately 10% of Silver-Russell syndrome (SRS) patients.<sup>16-19</sup> Altogether, 21 cases of matUPD(7) have been reported<sup>6 16-24</sup> and at least 14 of these have been diagnosed with SRS.<sup>6 16-19</sup> All matUPD(7) patients have pre- and postnatal growth retardation, except one case who had short stature only postnatally.23 Paternal uniparental disomy of chromosome 7 has no effect on growth and development.<sup>25</sup> It has been suggested that there is at least one imprinted gene influencing growth and development on chromosome 7. MatUPD(7) patients presumably end up with two copies of the maternally imprinted gene and thus lack the effects of a growth promoting gene. To date, three imprinted genes, PEG1/MEST, y2-COP, and GRB10, are known on chromosome 7, but their role in SRS remains undecided.<sup>26-29</sup>

In a systematic screening for cases of matUPD(7) among patients with SRS, we have identified four matUPD(7) cases

273

out of 32 SRS patients studied, consistent with a frequency of approximately 10%. These four matUPD(7) patients present with many common characteristics and seem to form a phenotypically homogeneous group. They consistently lack some classical features of SRS, such as a significantly triangular face, micrognathia, and downturned mouth corners. However, all present with additional specific features such as speech delay, severe feeding difficulties, and excessive sweating. We sought to evaluate which typical SRS features are most predominant in matUPD(7) patients and if these features differentiate a matUPD(7) phenotype from non-matUPD(7) SRS patients.

Patients were recruited from the outpatient clinic for growth disorders at the Hospital for Children and Adolescents, University of Helsinki, Finland. The diagnosis of SRS was confirmed in all patients either by a paediatric endocrinologist or by a medical geneticist. Patients were included in this study using the following criteria: (1) intrauterine growth retardation and/or born small for gestational age, (2) postnatal growth retardation exceeding -2.5 SD, and (3) at least three of the following facial characteristics: triangular face, micrognathia, frontal bossing, craniofacial disproportion in early infancy, and relative macrocephaly, and (4) at least one of the following relative criteria: asymmetry, hemihypertrophy, clinodactyly/brachydactyly of the fifth digits, low set ears, and hypospadias/ cryptorchidism. All patients were also required to have normal karyotype, growth hormone excretion, and thyroid function. Patients and their parents provided written informed consent and blood samples were obtained from the patients and parents. The study was approved by the ethical review board of the Hospital for Children and Adolescents, University of Helsinki, Finland.

We genotyped all SRS patients on blood DNA with 14 chromosome 7 specific fluorescent tetra- and dinucleotide repeat microsatellite markers by PCR and an automated sequencer (ABI). Maternal only inheritance of chromosome 7 was detected in four SRS patients out of 32 studied (12.5%). Complete isodisomy was observed in case I and mixed hetero- and isodisomy in the other three cases (fig 1). Correct paternity was verified for all matUPD(7) patients by genotyping 12 chromosome 18 microsatellite markers in a similar way.

We evaluated the patients by reviewing medical data and growth charts. Nine patients were further evaluated by

Table 1 Occurrence of SRS features. Categorisation is based on multiple published reports of SRS features, on the general emphasis stated in these reports for inclusion criteria in SRS studies, and on our own observations

	Diagnostic characteristics (generally observed)	Confirmatory characteristics (frequently observed)	Miscellaneous characteristics (rarely observed in single cases) Delayed fontanelle closure		
Growth	Small for gestational age Short stature postnatally >-2 SD	Delayed bone age			
Craniofacial appearance	Triangular face Frontal bossing Micrognathia Downturned mouth Craniofacial disproportion Relative macrocephaly	Low set ears/ear anomalies Irregular teeth High arched/cleft palate	Anteverted nares Blue sclerae Epicanthic folds Congenital ptosis Eyebrows meeting in midline		
Limbs & body	Clinodactyly of fifth digits Brachydactyly of fifth digits Asymmetry of limbs Hemihypertrophy trunk/limbs	Syndactyly of toes II/III Muscular hypotrophy/tonia Hypospadias Cryptorchidism Scoliosis-lordosis Absent sacrum Absent coccyx Vertebral abnormalities	Café au lait spots Short neck Simian crease Calcaneovalgus deformities Ambigious genitalia Second metacarpal pseudoepiphysis Hepatomegaly Splenomegaly		
Development & behaviour		Delayed psychomotor development High pitched/squeaky voice Excessive sweating Feeding difficulties	Raised urinary gonadotrophins Precocious puberty		

structured interviews and physical examinations. At the last evaluation, the matUPD(7) patients I, II, III, and IV were 19.0, 3.0, 2.8, and 4.4 years old, respectively (average 7.3 years), and the average age of non-matUPD(7) SRS patients was 9.9 years (range 0.8-19.0 years). The clinical parameters evaluated are listed in table 2. Dental age and craniofacial structures of matUPD(7) patients I-III were examined clinically and from photographs, lateral cephalograms, and orthopantomograms by an experienced orthodontist (SP) in comparison to a cohort of 19 SRS patients.<sup>30</sup> All the SRS patients were sporadic cases and their sibs had normal growth and development. No significantly short relatives were known in any of the families. Maternal and paternal ages at the time of birth were exceptionally high in

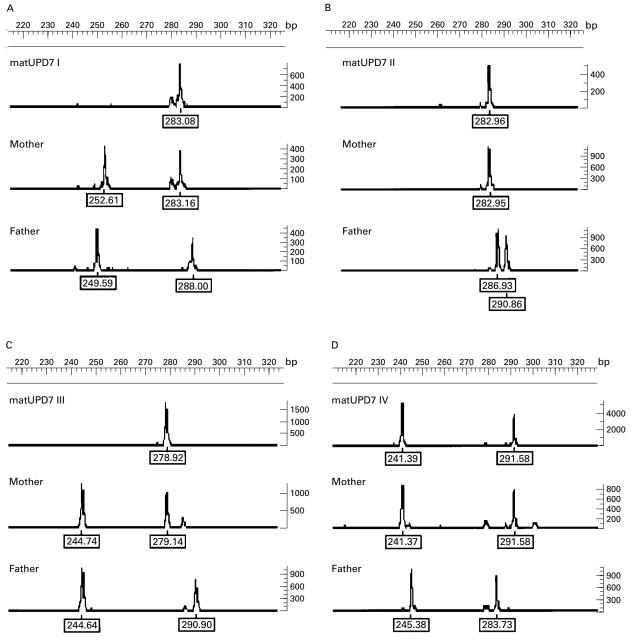

Figure 1 Microsatellite marker D7S2195 (7q35) indicating matUPD(7). Microsatellite markers spanning chromosome 7 showed complete maternal isodisomy in matUPD(7) II, III, and IV. (A, C) the probands are homozygous for the larger maternal alleles and have inherited two copies of one maternal chromosome 7 (isodisomy). (B) The proband and the mother are both homozygous for the same allele. Isodisomy and heterodisomy are both possible and it is impossible to discern if the proband has inherited two copies of one maternal chromosome 7 (isodisomy) or both maternal chromosomes (heterodisomy). (D) The proband has inherited two copies of heterodisomy). (D) The proband is heterozygous does not heterodisomy) or both maternal chromosomes 7 (heterodisomy). (D) The proband is heterozygous and shares both alleles with her mother and therefore has inherited both maternal chromosomes 7 (heterodisomy). (All thereodisomy) are both possible and it is impossible to discern if the proband has inherited two copies of one maternal chromosome 7 (isodisomy) or both maternal chromosomes 7 (heterodisomy). (D) The proband is heterozygous and shares both alleles with her mother and therefore has inherited both maternal chromosomes 7 (heterodisomy). (D) The proband is heterozygous and analysed by automated detection systems (ABI and Genotyper).

matUPD(7) cases (average maternal age 41 years and aver-

age paternal age 44 years) compared to non-matUPD(7)

SRS patients (average maternal age 29 years and average

significant postnatal growth retardation (average -4.3 SD

at 2 years of age) (table 3). The matUPD(7) patients were

diagnosed with SRS in early childhood based on typical

SRS features: a broad and high forehead, low set and pos-

teriorly rotated ears, relative macrocephaly, craniofacial

disproportion (observed both visually as a small face in

relation to the head and also radiologically by a

discrepancy of skull size to facial bone structure) in early

infancy, and the left leg is shorter (0.5-1 cm) than the right.

All matUPD(7) patients were born SGA and had

paternal age 31 years).

www.jmedgenet.com

Table 2 Percentage of typical SRS features observed in our matUPD(7) patients and non-matUPD(7) SRS cases, previously reported matUPD(7) cases,<sup>16-24</sup> and generally in SRS (three reports). Only findings that were clearly mentioned in each report have been included in these figures. Features not clearly mentioned in patient records or in reports of SRS patients were regarded as not present. However, it is uncertain whether these characteristics were truly missing or if they had not been evaluated. For one SRS patient with matUPD(7) no clinical findings were reported,<sup>17</sup> so the numbers of previously reported matUPD(7) patients in this table is 20

	Present study			General SRS reports			
Characteristic	matUPD(7) cases	Non-matUPD(7) cases	Previously reported matUPD(7) cases	Price et al <sup>6</sup> (n=50)	Wollman et $al^{5}$ (n=143)	Escobar et al <sup>3</sup> (n=90)	
Speech delay/difficulties	100% (4/4)	21% (6/28)	10% (2/20)	20%			
Excessive sweating	100% (4/4)	36% (10/28)	10% (2/20)				
Feeding difficulties	100% (4/4)	36% (10/28)	20% (4/20)	56%			
Low set ears/ear anomalies	100% (4/4)	71% (20/28)	5% (1/20)		53%	20%	
Asymmetry/disproportion of limbs	100% (4/4)	75% (21/28)	25% (5/20)	34%	51%	74%	
Craniofacial disproportion	100% (4/4)	86% (24/28)					
Relative macrocephaly	100% (4/4)	89% (25/28)	65% (13/20)		64%		
Frontal bossing	100% (4/4)	89% (25/28)	30% (6/20)			65%	
Intrauterine growth retaradation	100% (4/4)	100% (28/28)	50% (10/20)	58%			
Small for gestational age	100% (4/4)	100% (28/28)	85% (17/20)		94%		
Growth retardation $>-2.5$ SD	100% (4/4)	100% (28/28)	100% (20/20)		99%	100%	
Short arms	75% (3/4)	21% (6/28)				22%	
Hemihypertrophy	75% (3/4)	54% (15/28)					
Delayed bone age	75% (3/4)	61% (17/28)	15% (3/20)			51%	
Neuropsychological delay	50% (2/4)	11% (3/28)	5% (1/20)	38%	37%*	18%	
Short neck	50% (2/4)	14% (4/28)	5,0 (1,20)	3070	3170	1070	
Motor developmental delay	50% (2/4)	29% (8/28)	15% (3/20)		37%*		
Cryptorchidism	50% (1/2)	67% (10/15)	1970 (9/20)	32%	5170	32%*	
Brachydactyly V	50% (2/4)	71% (20/28)	20% (4/20)	5270	48%	80%†	
Clinodactyly of V digits	50% (2/4)	82% (23/28)	35% (7/20)	56%	68%	80%†	
Sacral abnormalities	25%(1/4)	7% (2/28)	5570 (1/20)	5070	0070	00701	
Vertebral abnormalities	25% (1/4)	7% (2/28)					
Muscular hypoplasia	25% (1/4)	54% (15/28)	10% (2/20)		45%		
Friangular face	0% (0/4)	96% (27/28)	35% (7/20)		79%	83%	
Vicrognathia	0% (0/4)	86% (24/28)	JJ70 (1/20)		19/0	33%	
rregular/crowded teeth	0% (0/4)	64% (18/28)	50/ (1/20)		28%	1.3%	
Downturned mouth	0% (0/4)		5% (1/20)		28% 46%	74%	
Syndactyly of toes II/III		61% (17/28)			40%	19%	
	0% (0/4)	36% (10/28)	50/ (1/00)	2%	19%	19%	
Cleft/high arched palate Scoliosis	0% (0/4)	32% (9/28)	5% (1/20)	270		17%	
	0% (0/4)	32% (9/28)	50/ (1/00)		220/	17%	
High pitched voice	0% (0/4)	25% (7/28)	5% (1/20)	40/	22%	200/+	
Hypospadias	0% (0/2)	13% (2/15)		4%	00/	32%*	
Early puberty	0% (0/1)	7% (2/2)			8%	1 20/	
Hip/elbow dislocations	0% (0/4)	7% (2/28)				1.3%	
Congenital ptosis	0% (0/4)	7% (2/28)			050/		
Simian crease	0% (0/4)	7% (2/28)	59/ (1/20)	40/	25%	2004	
Café au lait spots	0% (0/4)	4% (1/28)	5% (1/20)	4%	19%	28%	
Blue sclerae	0% (0/4)	4% (1/28)	5% (1/20)				
Pes cavus	0% (0/4)	4% (1/28)				7%	
Hepatomegaly	0% (0/4)	4% (1/28)				100/	
Delayed closure of anterior fontanelle	0% (0/0)	0% (0/27)				18%	
Metacarpal pseudoepiphysis	0% (0/4)	0% (0/27)				1.3%	
Maternal age at birth (average)	41 (n=4)	29 (n=28)	32 (n=16)			28	
Paternal age at birth (average)	44 (n=4)	31 (n=23)	31 (n=13)			31	
Maternal height (average)	+0.1 SD (n=4)	-0.6 SD (n=25)		-0.4 SDS			
Paternal height (average)	0.0 SD (n=4)	0.0 SD (n=22)		-0.3 SDS			

\*, † = % includes both characteristics.

They all suffered from severe feeding difficulties and excessive sweating. All had speech delay particularly with problems in articulation.

Patient I (fig 2A, B, M) was born at 36 weeks' gestation. He had slight motor and neuropsychological developmental delay and speech delay with marked problems in articulation. At the age of 13.5, WISC-R showed an IQ of 94 with a discrepancy between verbal (IQ 88) and non-verbal skills (IQ 102). Additional neuropsychological evaluation showed dysphasia-like problems caused by difficulties in articulation, mostly because of dyspraxia in the vocal muscles, and significant problems in finding the appropriate words. Dyspraxia in hand movements and clumsiness in motor skills was also noted. At the age of 19 he has trouble finding the correct words and his speech is slightly incoherent. He has concluded a primary education and is currently enrolled in an adjusted school in health care. He had bilateral undescended testes, which were successfully treated. X rays showed slender long bones, a hypoplastic sacrum, an absent coccyx, and only four lumbar vertebrae. He has clino- and brachydactyly of the fifth digits, a short neck, short upper arms, slight facial asymmetry with left side hypertrophy, and slight right sided trunk and limb hemihypertrophy. At 10.9 years he had a delayed dental age

Table 3 Auxological data of matUPD(7) and non-matUPD(7) SRS patients

matUPD(7) patient	Birth		2 years	2 years		Last evaluation/before GH treatment					
	Length (SD)	Weight (SD)	OFC (SD)	Height (SD)	Weight (%)	Height (SD)	Weight (%)	OFC (SD)	Age	Expected height	Years bone age delayed (chronological age)
I	-4.0	-3.6	-1.5	-4.3	-20	-3.1	+46	+2	8.5 v	+0.6	2.3 y (4.8 y)
II	-3.4	-2.2	-2.0	-3.0	-28	-3.1	-22	-1.5	3.2 y	+0.9	1.3 y (3.2 y)
III	-3.5	-2.6	0	-3.8	-20	-3.6	-20	+1	2.8 v	-0.4	0 y (2.0 y)
IV	-4.6	-3.4	-2.0	-6.0	-28	-4.8	-28	-0.5	4.4 v	-0.4	2.6 y (3.8 y)
Non-matUPD(7) SRS patients average (n=28)	-4.5	-3.6	-0.7	-4.0	-23	-3.7	-20	NE	5.6 y	0.0	1.6 y (6.9 y)

GH = growth hormone, OFC = occipitofrontal circumference, SD = standard deviation from the mean, % = relative weight for height, NE = not evaluated.



Figure 2 MatUPD(7) patients (A-H) share a similar facial appearance and lack the classical SRS features of micrognathia, downturned mouth corners, and a triangular face seen in non-matUPD(7) SRS patients (1-L). All matUPD(7) patients have low set and posteriorly rotated ears (B, D, F, H). MatUPD(7) patients (M, N) have a sturdy appearance and lack the leanness typical of SRS which is observed in non-matUPD(7) patients (O, P). (A, B) MatUPD(7) I aged 5.5 years, (C, D) matUPD(7) II aged 2.3 years, (E, F) matUPD(7) III aged 1.7 years, (G, H) matUPD(7) IV aged 4.4 years, (I, J) SRS case 1 aged 1.4 years, (K, L) SRS case 2 aged 6.2 years. (M) matUPD(7) I aged 5.5 years, (N) matUPD(7) III aged 1.7 years, (O) SRS case 1 aged 1.4 years, (P) SRS case 2 aged 6.2 years. Written consent for publishing the photographs was received from all families.

of 9.1 years (-2.2 SD). He received growth hormone (GH) therapy from the ages of 8.6 to 12.8.

Patient II (fig 2C, D) was born at 35+3 weeks' gestation. His psychomotor development is normal but he has speech delay, with mainly multiple articulation problems. He has brachy- and clinodactyly of the fifth digits, a short neck, short upper arms, and slight right side facial and limb hemihypertrophy. His first tooth erupted at the age of one year (-1.5 SD) and at 4.2 years his dental age was 3.6 (-0.8 SD). Slender long bones, round and short hand bones, and exceptionally short fifth metacarpals and phalanges were seen on x ray.

Patient III (fig 2E, F, N) was born at 39+3 weeks' gestation and her neonatal period was marked by excessive vomiting and regurgitation. She had gross feeding difficulties up to the age of 4.5 months, mainly because of deficient sucking, and feeding times reached up to 1.5 hours. Her psychomotor development is otherwise normal but she has marked speech delay, mainly in producing speech. She understands speech well, but produces only rare one or two word sentences, and communicates mostly by gestures and sign language. She has short upper arms and narrow shoulders and hips. A conspicuous delay in the eruption of the first deciduous teeth was seen. Her first teeth erupted at the age of 1.7 years (-6.2 SD) and at the age of 3.0 years her dental delay was -5.5 SD. She had slightly short ulnae and dysmorphic facial structures on *x* ray.

Patient IV (fig 2G, H) was born at 38+1 weeks' gestation and neonatally she had hypoglycaemia. She has suffered from gross feeding difficulties since birth and did not learn to suck properly until the age of 6 months. To this day she eats extremely small portions and her meals may take up to two hours. Her oral motor functions are normal. Her psychomotor development is somewhat delayed and she has a speech delay with articulation problems. At 2.6 years she spoke only in two to three word sentences with a soft voice. She has slight facial asymmetry with left side hypertrophy, small muscles including hypoplasia of the buttocks, a narrow pelvis, and her nails are weak and tend to chip on both hands and feet. She also has bilateral pes planovalgus, more severe on the right, and the long bones are slender on x ray. She has received growth hormone therapy from the age of 2.4 years onwards.

Comparison of the four matUPD(7) phenotypes with 28 non-matUPD(7) SRS patients suggests that matUPD(7) patients have a mild SRS phenotype and they may form a distinct clinical entity among SRS patients (fig 2, table 2). Facial triangularity was slight in the matUPD(7) patients in infancy and early childhood, whereas non-matUPD(7) patients showed distinctly triangular faces. MatUPD(7) patients had a broad and high forehead, low set and posteriorly rotated ears, relative macrocephaly, and craniofacial disproportion, which were equally seen in non-matUPD(7) patients. Micrognathia, a high arched or cleft palate, and downturned mouth corners are other classical SRS features that were seen in the vast majority of non-matUPD(7) patients, but those with matUPD(7) consistently lacked these features. Slight asymmetry of the lower limbs with concordant slight lower limb hemihypertrophy and facial asymmetry was seen in matUPD(7) patients I, II, and IV. Asymmetry and hemihypertrophy were also common, but both were more conspicuous in non-matUPD(7) SRS patients. Only two matUPD(7) patients had clinodactyly and brachydactyly of the fifth fingers but both were commonly seen in non-matUPD(7) SRS patients. Syndactyly of the second and third toes was also quite frequently observed in non-matUPD(7) SRS patients but was not present in the matUPD(7) patients. The matUPD(7) patients had a more sturdy appearance than the marked leanness typical of SRS patients (fig 2) and muscular hypoplasia was more frequently observed in non-matUPD(7) SRS patients (table 2). The growth patterns of matUPD(7) patients did not differ from non-matUPD(7) SRS patients (table 3). Both matUPD(7) and non-matUPD(7) SRS patients had an average delay in bone age of 1.6 years from their chronological ages. Growth hormone therapy has been administered to half of the matUPD(7) and SRS patients, and similar effects on growth were seen in both groups.

A varying degree of delayed development of the dentition was noted in matUPD(7) patients I-III (range -6.2 to -0.8 SD; dental examination was insufficient in patient IV) compared to SRS patients in general.<sup>30</sup> Delayed emergence of the deciduous teeth was seen in all three and delayed development of the permanent teeth in patient I. Dental occlusion was of the class II type in all three, while in SRS patients class II was observed in only 14% (2/14) and class I type in the remaining 12/14.30 Cephalometric craniofacial measurements showed overall small dimensions, especially in patients II and III, with a very short posterior cranial base (<-3 SD) and total mandibular length (<-2 SD), as with SRS patients in general.<sup>30</sup> The lower mandible of matUPD(7) patients was broader than generally observed in SRS patients and crowding of the lower incisors was only mild, distinguishing matUPD(7) from other SRS cases. In all three matUPD(7) patients the "hanging" posterior cranial fossa and the short cranial base were present with an abnormally anteriorly tilted foramen magnum and abnormal position of the first cervical vertebra. A short posterior cranial base, small mandible, and an abnormally tilted foramen magnum are commonly also seen in children with SRS, born SGA, and with growth hormone deficiency.<sup>31</sup>

All matUPD(7) patients suffered from excessive sweating and gross feeding difficulties, resulting from difficulties in sucking and swallowing and a lack of sense of hunger from birth onwards. Almost half of non-matUPD(7) SRS patients suffered from poor feeding in the first weeks of life, but matUPD(7) SRS patients still had extremely poor feeding at an average age of 3.4 years. Feeding difficulties have also been noted in four other matUPD(7) cases.<sup>6 19 23</sup> Excessive sweating occurs in matUPD(7) patients shortly after falling asleep and after eating, but it was less frequently recorded in non-matUPD(7) SRS patients. Hypoglycaemic symptoms, such as fatigue and irritability, were not observed in any of our matUPD(7) patients. A history of feeding difficulties and excessive sweating is easily missed if the parents are not specifically asked about them. Therefore, the actual number of SRS patients with these symptoms might be much higher than reported.

MatUPD(7) patients tend to have more problems in development than non-matUPD(7) SRS patients. Neuropsychological developmental delay, predominantly in speech development, was recorded in all the matUPD(7) patients. All had problems in articulation and production of speech. The oldest patient I has difficulties in verbal skills and has received special education. Speech difficulties were only seldom observed in non-matUPD(7) SRS patients. Early motor developmental delay was also somewhat more prominent in matUPD(7) patients than in nonmatUPD(7) SRS patients.

We thoroughly studied the phenotypes of four SRS matUPD(7) patients and found that they have a distinctly milder phenotype and share many common characteristics that distinguish them from the 28 non-matUPD(7) SRS patients. These matUPD(7) patients consistently lack the typical facial features of SRS and the dysmorphic facial features noted in matUPD(7) patients are in fact so minor, and progressively decrease with age, that their appearance might as well be regarded as normal. Previously reported matUPD(7) patients have also been noted to have a mild or incomplete SRS phenotype6 16 17 and even when SRS features were noted, they were described as only slight (triangular face, asymmetry of the limbs, and clinodactyly of the fifth digits) and typical features like micrognathia and downward slanting mouth corners were not noted in any matUPD(7) cases (table 2). The absence of a typical SRS facies in many of these previous matUPD(7) patients supports our finding that matUPD(7) patients do not present with a typical SRS face. Only 14/21 (67%)

reported matUPD(7) cases have been diagnosed with SRS and it is possible that the dysmorphic findings in the very first reports of matUPD(7) cases were so mild that they were not observed or that they might be absent altogether.<sup>20-24</sup> However, Spence *et al*<sup>20</sup> suspected that their patient might have SRS because of the observed body asymmetry. SRS features fade as children grow older and thus the diagnosis of SRS is easily missed in older children. In a recent study of 50 SRS patients attempting to set clinical criteria for SRS, a subgroup was observed presenting with homogeneous characteristics, including (1) classical dysmorphic facial features, (2) a higher frequency of asymmetry, (3) hand anomalies, (4) birth length below or equal to -2 SD from the mean, (5) poor postnatal growth below or equal to -2 SD from the mean, and (6) preservation of OFC.<sup>6</sup> Patients included in this group generally had four of these criteria. No matUPD(7) cases fulfilled these criteria but they were noted to have a generally milder phenotype. Screening of matUPD(7) should therefore be focused on SRS patients with a mild phenotype and also on patients with severe intrauterine and postnatal growth retardation who do not clearly fulfil SRS criteria.

Interestingly, mild phenotypes have also been observed in UPD(15) patients compared to deletion patients. Angelman syndrome (AS) patients with patUPD(15) have consistently been observed to have a milder phenotype than AS cases with a deletion.<sup>32 33</sup> Prader-Willi syndrome (PWS) patients with matUPD(15) were found to have a face atypical of PWS more frequently than patients with a paternal deletion of chromosome 15q11-q13.34

We conclude that the uniformity of characteristics noted in four SRS patients with matUPD(7) raises the possibility that matUPD(7) patients might comprise a distinct phenotypic entity among SRS patients with a mild SRS phenotype. The characteristics distinctive of this subgroup include (1) pre- and postnatal growth retardation, (2) mild or absent SRS craniofacial dysmorphology consisting of slight or absent facial triangularity, no micrognathia, and no downturned mouth corners, (3) speech delay, (4) strikingly poor feeding throughout childhood, (5) excessive sweating without evidence of hypoglycaemic episodes, and (6) increased parental age at birth. The recent clinical findings of two matUPD(7) patients<sup>19</sup> are consistent with the phenotypes of the four matUPD(7) cases described here, but thorough characterisation of other matUPD(7) cases is needed to verify these criteria. The delineation of possible subgroups among SRS cases would help in the clinical evaluation of SRS patients and also greatly facilitate the studies of the molecular aetiology of SRS, since genetic heterogeneity is widely postulated in SRS.

We would like to thank all of the families who participated in this study. Drs Ilkka Kaitila, Kalle Simola, and Hanna-Liisa Lenko are thanked for referring SRS patients. This study was supported by the P and S Sohlberg Foundation, Finnish Medical Foundation, Sigrid Juselius Foundation, Foundation for Paediatric Research, Ulla Hjelt Fund, Research and Science Foundation of Far-mos, and the Academy of Finland.

> KATARIINA HANNULA\* JUHA KERE\* SINIKKA PIRINEN‡ CHRISTER HOLMBERG®

MARITA LIPSANEN-NYMAN§

\*Department of Medical Genetics, Haartman Institute, PO Box 21 (Haartmaninkatu 3), FIN-00014 University of Helsinki, Helsinki, Finland Finnish Genome Centre, PO Box 21 (Tukholmankatu 2), FIN-00014

University of Helsinki, Helsinki, Finland

Department of Oral and Maxillofacial Surgery, FIN-00014 University of Helsinki, Helsinki, Finland

SHospital for Children and Adolescents, Stenbäckinkatu 11, FIN-00029 University of Helsinki, Helsinki, Finland

Correspondence to: Dr Hannula, katariina.hannula@helsinki.fi

 Silver HK, Kiyasu W, George J, Dreamer WC. Syndrome of congenital hemihypertrophy, shortness of stature, and elevated urinary gonadotropins. Pediatrics 1953;12:368-75.

- 2 Russell A. A syndrome of "intra-uterine" dwarfism recognizable at birth with cranio-facial dysostosis, disproportionately short arms, and other anomalies (5 examples). Proc R Soc Med 1954;47:1040-4.
  5 Escobar V, Gleiser S, Weaver DD. Phenotypic and genetic analysis of the Silver-Russell syndrome. Clin Genet 1978;13:278-88.
- 4 Saal HM, Pagon RA, Pepin MG. Reevaluation of Russell-Silver syndrome. J Pediatr 1985;107:733-7
- 5 Wollmann HA, Kirchner T, Enders H, Preece MA, Ranke MB. Growth and symptoms in Silver-Russell syndrome: review on the basis of 386 patients. Eur J Pediatr 1995;154:958-68.
- 6 Price SM, Stanhope R, Garrett C, Preece MA, Trembath RC. The spectrum of Silver-Russell syndrome: a clinical and molecular genetic study and new diagnostic criteria. J Med Genet 1999;36:837-42.
- 7 Teebi AS. Autosomal recessive Silver-Russell syndrome. Clin Dysmorphol 1992;1:151-6.
- 8 Duncan PA, Hall JG, Shapiro LR, Vibert BK. Three generation dominant transmission of the Silver-Russell syndrome. Am J Med Genet 1990;35:245-50
- 9 Partington MW. X-linked short stature with skin pigmentation: evidence for heterogeneity of the Russell-Silver syndrome. *Clin Genet* 1986;29:151-6. 10 Schinzel AA, Robinson WP, Binkert F, Fanconi A. An interstitial deletion of
- proximal 8q (q11-q13) in a girl with Silver-Russell syndrome-like features. *Clin Dysmorphol* 1994;3:63-9.
- 11 Tamura T, Tohma T, Ohta T, Soejima H, Harada N, Abe K, Niikawa N. Ring chromosome 15 involving deletion of the insulin-like growth factor 1 receptor gene in a patient with features of Silver-Russell syndrome. *Clin* Dysmorphol 1993;2:106-13.
- 12 Ramirez-Duenas ML, Medina C, Ocampo-Campos R, Rivera H. Severe Silver-Russell syndrome and translocation (17;20) (q25;q31). Clin Genet 1992:41:51-3.
- 13 Midro AT, Debek K, Sawicka A, Marcinkiewicz D, Rogowska M. Second observation of Silver-Russell syndrome in a carrier of a reciprocal translo-cation with one breakpoint at site 17q25. *Clin Genet* 1993;44:53-5. Eggermann T, Eggermann K, Mergenthaler S, Kuner R, Kaiser P, Ranke MB, Wollmann HA. Paternally inherited deletion of CSH1 in a patient with
- Silver-Russell syndrome. J Med Genet 1998;35:784-6. 15 Chauvel PJ, Moore CM, Haslam RHA. Trisomy-18 mosaicism with features
- Chauver PJ, Moore CM, Hastam RFA. THSON-16 HOSalCSIN With leatures of Russell-Silver syndrome. *Dev Med Child Neurol* 1975;17:220-4.
   Kotzot D, Schmitt S, Bernasconi F, Robinson WP, Lurie IW, Ilyina H, Mehes K, Hamel BCJ, Otten BJ, Hegersberg M, Werder E, Schoenle E, Schinzel A. Uniparental disomy 7 in Silver-Russell syndrome and primor-dial growth retardation. *Hum Mol Genet* 1995;4:583-7.
   Tarnet MD, Deire SM, Deriv W, Chevel L, Springer D, Tarnetach PC, Marce
- 17 Preece MA, Price SM, Davies V, Clough L, Stanier P, Trembath RC, Moore GE. Maternal uniparental disomy in Silver-Russell syndrome. *J Med Genet* 1997;34:6-9
- Eggermann T, Wollmann HA, Kuner R, Eggermann K, Enders H, Kaiser P, Ranke MB. Molecular studies in 37 Silver-Russell syndrome patients: fre-quency and etiology of uniparental disomy. *Hum Genet* 1997;100:415-19. 18
- Bernard LE, Penaherrera MS, Van Ellen MJ, Wang MS, Tong SL, Gareis F, Langlois S, Robinson WP. Clinical and molecular findings in two patients with Russell-Silver syndrome and UPD7: comparison with non-UPD7 cases. Am 7 Med Genet 1999:87:230-6
- 20 Spence JE, Perciaccante RG, Greig GM, Willard HF, Ledbetter DH, Hejtmancik JF, Pollack MS, O'Brien WE, Beaudet AL. Uniparental disomy as a mechanism for human genetic disease. Am J Hum Genet 1988;42:217-26.
- Voss R, Ben-Simon E, Avital A, Godfrey S, Zlotogora J, Dagan J, Tikochinski Y. Hillel J. Isodisomy of chromosome 7 in a patient with cystic fibrosis could uniparental disomy be common in humans? Am J Hum Genet 1989; 45:373-80.
- 22 Spotila LD, Sereda L, Prockop DJ. Partial isodisomy for maternal chromo some 7 and short stature in an individual with a mutation at the COLIA2 locus. Am J Hum Genet 1992;51:1396-405
- 23 Eggerding FA, Schonberg SA, Chehab FF, Norton ME, Cox VA, Epstein CJ. Uniparental disomy for paternal 7p and maternal 7q in a child with growth retardation. Am J Hum Genet 1994;55:253-65.
   24 Langlois S, Yong SL, Wilson RD, Kwong LC, Kalousek DK. Prenatal and pogtnatal growth fully according to with write retard.
- postnatal growth failure associated with maternal heterodisomy for chromosome 7. *J Med Genet* 1995;**32**:871-5.
- 25 Höglund P, Holmberg C, de la Chapelle A, Kere J. Paternal isodisomy for chromosome 7 is compatible with normal growth and development in a patient with congenital chloride diarrhea. *Am J Hum Genet* 1994;55:747-52.
- 26 Riesewijk AM, Blagitko N, Schinzel AA, Hu L, Schulz U, Hamel BCJ, Ropers H, Kalscheuer V. Evidence against a major role of PEG1/MEST in Silver-Russell syndrome. *Eur J Hum Genet* 1998;6:114-20.
- Blagitko N, Schultz U, Schinzel AA, Ropers HH, Kalscheuer VM. γ2-COP, a novel imprinted gene on chromosome 7q32, defines a new imprinting cluster in the human genome. *Hum Mol Genet* 1999;8:2387-96.
- 28 Blagitko N, Mergenthaler S, Schultz U, Wollmann HA, Craigen W, Eggermann T, Ropers HH, Kalscheuer VM. Human GRB10 is imprinted and expressed from the paternal and maternal allele in a highly tissue- and isoform-specific fashion. *Hum Mol Genet* 2000;**9**:1587-95.
- Yoshihashi H, Maeyama K, Kosaki R, Ogata T, Tsukahara M, Goto Y, Hata J, Matsuo N, Smith R, Kosaki K. Imprinting of human GRB10 and its mutations in two patients with Russell-Silver syndrome. Am J Hum Genet 2000:67:476-83
- 30 Kotilainen J, Hölttä P, Mikkonen T, Arte S, Sipilä I, Pirinen S. Craniofacial and dental characteristics of Silver-Russell syndrome. Am J Med Genet 1995;56:229-36
- Van Ehrum R, Mulier M, Carels C, Verbeke G, De Zegher F. Craniofacial growth in short children born small for gestational age: effect of growth hormone treatment. *J Dent Res* 1997;**76**:1579-86. 32 Bottani A, Robinson WP, DeLozier-Blanchet CD, Engel E, Morris MA,
- Bottani A, Robinson WP, DeLozier-Blanchet CD, Engel E, Morris MA, Schmitt B, Thun-Hohenstein L, Schinzel A. Angelman syndrome due to paternal uniparental disomy of chromosome 15: a milder phenotype? *Am J Med Genet* 1994;51:35-40.
   Moncla A, Malzac P, Voelckel MA, Auquier P, Girardot L, Mattei MG, Philip N, Mattei JF, Lalande M, Livet MO. Phenotype-genotype correlation in 20 deletion and 20 non-deletion Angelman syndrome patients. *Eur J Hum Genet* 1999;7:131-9.
   Allorenze TF. Clearing TP, Bradez Willi undergen absorbing
- 34 Allanson JE, Clericuzio C, Cassidy SB. Prader-Willi syndrome: phenotypic differences observed in an objective study of deletion and disomy. Am  $\mathcal{J}$ Hum Genet Suppl 1999;65:180.