CARDIOVASCULAR MEDICINE

Clinical utility and cost effectiveness of a personal ultrasound imager for cardiac evaluation during consultation rounds in patients with suspected cardiac disease

E C Vourvouri, L Y Koroleva, F J Ten Cate, D Poldermans, A F L Schinkel, R T van Domburg, W B Vletter, J R T C Roelandt

Heart 2003;89:727-730

.

Objective: To assess the clinical utility and cost effectiveness of a personal ultrasound imager (PUI) during consultation rounds for cardiac evaluation of patients with suspected cardiac disease.

Methods: 107 unselected patients from non-cardiac departments (55% men) were enrolled in the study. After the physical examination the consultant cardiologist performed an echocardiographic study with a PUI. The final report was given instantly to the referring physician. All patients subsequently underwent a study with a standard echocardiographic device (SED). For each patient the consultant cardiologist noted whether the findings of the PUI were adequate for final diagnosis. The total cost when full echocardiography was used was compared with the cost when the PUI was used. The time interval from request to diagnosis was also compared.

Results: In 84 (78.5%) patients no further examination with an SED was regarded as necessary. Twenty three patients (21.5%) required a further detailed examination with the SED because of the need for haemodynamic information. There was an excellent agreement for the detection of abnormalities between the two devices (96%). The total cost was \in 132 per patient with the SED and \in 75 per patient with the PUI. According to this study, the use of the PUI can lead to a 33.4% reduction of total cost. The mean time from request to diagnosis at the authors' institution was four days for the SED and instantly for the PUI, for additional potential cost savings.

Conclusions: Immediate echocardiographic assessment during consultation rounds can lead to significant cost savings and can shorten the time to diagnosis.

During consultation rounds in non-cardiology departments the consulting cardiologist is confronted with specific clinical questions (such as presence of pericardial effusion, left ventricular function, source of embolism, or inferior vena cava collapse). It has been proved that echocardiography is superior to physical examination in diagnosis of cardiac disorders, especially in the early stages of disease.¹⁻³ However, transporting a standard echocardiographic device (SED) during ward rounds is unpractical and therefore of limited usefulness. Recently, small hand held ultrasound imagers have been developed. Being ultraportable and having a high accuracy and low cost, they can have a big impact on daily clinical practice.

The aim of the present study was to evaluate the clinical utility and cost effectiveness of a small personal ultrasound imager (PUI) (SonoHeart System, SonoSite, Inc, Bothell, Washington, USA) during consultation rounds for evaluation of unselected patients with suspected cardiac disease. The results from a high end SED were used for performance comparison and verification.

PATIENTS AND METHODS

Study population

We studied 107 consecutive unselected patients with suspected cardiac disease (55% men) with a mean (SD) age of 53 (17) years, for whom a consultation by the cardiologist was requested.

Study design

The main inclusion criterion for this study was the request from a physician in a non-cardiac department for cardiac evaluation of a patient. In addition to the physical examination, an echocardiographic study was performed with the PUI by the consulting cardiologist at the patient's bedside. The final cardiac report was given instantly to the referring physician for a management decision. The need for an echocardiographic study with the SED was noted by the consultant cardiologist after the clinical examination of the patient and the PUI study. As part of the study, all of the patients also underwent echocardiography by means of an SED (Sonos 5500, Hewlett Packard, Andover, Massachusetts, US or System V, Vingmed, Horten, Norway). These results were reported by a second investigator blinded to the results of the PUI examination.

Routine logistical procedures for echocardiographic examinations in the echolaboratory were not changed in this study. Echocardiographic data were obtained in standard cardiac views and basic linear measurements of structures and cavities were taken.^{4 5}

The average cost of the normal procedure when a patient is referred to full echocardiography was calculated and compared with the cost when the PUI was used.

Furthermore, the time intervals between the request for an echocardiographic examination and the final cardiac report for both the PUI and the SED were compared.

The study was approved by our institutional medical ethical committee and written informed consent for the study was obtained from all patients.

Abbreviations: PUI, personal ultrasound imager; SED, standard echocardiographic device

authors' affiliations Correspondence to:

See end of article for

Prof Dr J R T C Roelandt, Department of Cardiology, Thoraxcentre, Erasmus Medical Centre, Dr Molewaterplein 40, 3015 GD Rotterdam, Netherlands; j.r.t.c.roelandt@erasmusmc.nl

Accepted

17 December 2002

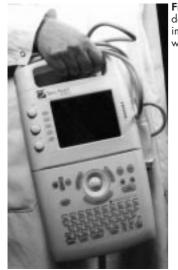

Figure 1 The SonoHeart device, a hand held ultrasound imager (weight 2.4 kg) which was used in this study.

The PUI

The SonoHeart system (fig 1) is a small hand held ultrasound device equipped with a 2–4 MHz phased array broadband transducer and operating on a rechargeable lithium ion battery or alternating current power. Two dimensional control settings similar to those on an SED and colour power Doppler flow mapping are integrated in the unit. Distance measurements are possible with inclusive callipers. SonoHeart has a storage memory of 50 images and can be connected to a videorecorder, a printer, or an external monitor.

Statistical analysis

Descriptive statistics are reported as mean (SD) or frequency percentages. The agreement for detection of abnormalities was assessed from 2 × 2 tables using weighted κ statistics. Values of κ of 0.4, between 0.4–0.75, and > 0.75 were considered to indicate poor, fair to good, and excellent agreement, respectively, based on Fleiss's classification.⁶

In addition, specificity, sensitivity, and positive and negative predictive values of the PUI in detecting abnormalities were calculated.

RESULTS

Cardiac visualisation by PUI

In all of the patients, visualisation adequate to answer the request was achieved.

Agreement

Table 1 lists the most common referral questions for which a cardiac evaluation was requested. The yardstick SED examination detected 71 clinically significant findings (table 2). The agreement in identifying abnormalities between the PUI and the SED was 96% ($\kappa = 0.93$; table 3).

Table 1Reasons for a cardiacconsultation request for the 107patients from non-cardiac departments				
Left ventricular function	67.3%			
Left ventricular dimensions	22.4%			
Murmur evaluation	18.0%			
Pericardial effusion	14.0%			
Rhythm abnormalities	9.3%			
Left ventricular hypertrophy	8.4%			
Suspected endocarditis	4.6%			
Cardiac source of embolism	2.0%			
Pulmonary hypertension	1.8%			
85% of the patients were preoperative patients. For some patients there was more than one referral question.				

Table 2Abnormal findings detectedwith the standard echocardiographicdevice in 107 patients referred forcardiac evaluation during consultationrounds

Left ventricular dysfunction	33.8%
Left ventricular hypertrophy	28.0%
Left ventricular dilatation	11.2%
Mitral valve regurgitation	7.0%
Dilated ascending aorta	7.0%
Pericardial effusion	4.2%
Aortic valve regurgitation	4.0%
Tricuspid valve regurgitation	3.0%
Mitral valve stenosis	1.4%

Total number of findings was 71. Some patients had more than one finding. The regurgitation jets noted are of moderate or severe degree. Trivial or mild regurgitation jets were characterised as normal.

The PUI provided to the cardiologist sufficient information on 84 (78.5%) patients seen during consultation rounds. In 23 or 107 patients (21.5%) a further detailed examination with the SED was considered necessary despite the echocardiographic examination with the PUI. In 18 of these 23 patients the Doppler study was required to evaluate the severity of regurgitant or stenotic lesions (16 patients) and for diagnosis of pulmonary hypertension (two patients). In two of the 23 patients an SED examination was requested to verify severe wall motion abnormalities, and in one patient for further investigation of a dilated ascending aorta. In two of the 23 patients there was a false positive diagnosis of endocarditis. In both cases the referral physician had a clinical suspicion of endocarditis. Because with the PUI the aortic valve had an echodense appearance, the clinical suspicion was enhanced and the cardiologist requested further analysis with an SED. The SED did not add any further information and the diagnosis of endocarditis was finally rejected on the basis of the transoesophageal echocardiographic study that followed.

Two major abnormalities were missed with the PUI: a moderate mitral regurgitation in a patient with a referral question of left ventricular function, and pulmonary hypertension in a patient with a referral question of cor pulmonale. However, the second patient was referred to SED examination by the cardiologist.

Calculation of cost effectiveness of the PUI

The average cost of an SED study was estimated by calculating the cardiologist's consultation fee (\notin 72) and the cost charged for a full echocardiographic study (\notin 60). The final cost was \notin 132 per patient.

	Table 3Agreement in detection of patients with abnormalities between the SonoHeart and a standard echocardiographic device, showing the number of patients				
			SonoHe	SonoHeart	
			Norma	l Abnormal	
Standard echocardiographic device					
		Normal	51	2	
		Abnormal	2	52	
	There were 107 patients. Agreement = 96%, $\kappa = 0.92$, sensitivity = 96% (95% confidence interval (CI) 0.89 to 0.99), specificity = 96% (95% CI 0.89 to 0.99), positive predictive value = 96% (95% CI 0.89 to 0.99), negative predictive value = 96% (95% CI 0.89 to 0.99).				

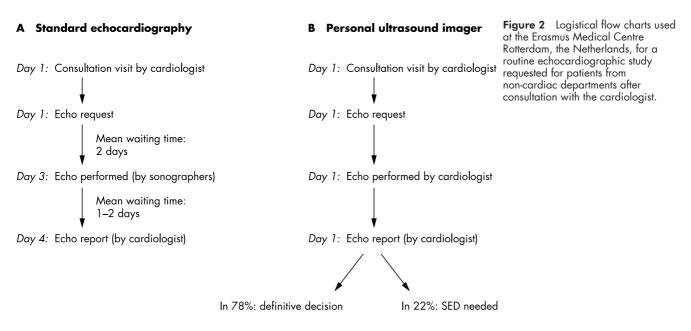

Echocardiographic examination by the PUI is considered to be part of the physical examination and is therefore not charged. However, we incorporated in the final cost the capital investment of such a device, which is about €15 000. The five year equipment depreciation of this amount is €3 000 per year, which results in €3 per patient on a basis of 1000 patients seen during consultation rounds per year. Thus, the cost of a consultation visit with the use of the PUI was calculated to be €75 per patient.

Applying these data to our study results, the total cost for the 107 echocardiographic examinations performed was \notin 14 124 for the standard procedure using the SED. However, with the PUI the total cost was \notin 9 405, since only 23 patients were considered to need further investigation with an SED. Thus, with the use of PUI a cost reduction of 33.4% was achieved.

In addition, the mean time interval between a request for an echocardiogram by the consultant cardiologist and the final echocardiography report was reduced substantially. At our institution the average time was four days when standard echocardiography was requested, whereas the PUI provided results instantly. Figure 2 shows the logistical flowcharts of an echocardiographic study request for inpatients after a consultation visit by the cardiologist.

DISCUSSION

This study describes the potential utility of a small hand held ultrasound device during consultation rounds in the evaluation of patients in non-cardiac departments with suspected cardiac disease. In 84 patients (78.5%) the PUI provided the physician with efficient instant information indicating that further examination with SED could have been avoided. In patients in whom a complete echocardiographic study was considered necessary, it was due mostly to the need for haemodynamic assessment by Doppler. With the addition of this feature in the next generation PUIs the need for SED for patients seen during consultation rounds may be reduced even further.

Prior studies using limited imaging protocols have provided evidence that a limited imaging study is feasible for both the diagnosis and evaluation of most of the important cardiac pathologies (hypertrophic cardiomyopathy,⁷ left ventricular hypertrophy,⁸⁻¹¹ mitral valve prolapse,¹² and abdominal aortic aneurysm).^{13 14} Such a limited echocardiographic strategy can be effectively implemented with a small hand held ultrasound device.

Today, small hand held ultrasound devices aim to couple the physical examination and echocardiography at the point of care. By being ultraportable and easy to use they are practical for carrying while undertaking consultation rounds. Our group showed in a recent previous study the efficacy and high accuracy of this small imaging device in assessing pathomorphology and the function of the heart, thus enhancing and extending the physical examination and allowing goal oriented examination.^{4 5} The current study further confirmed these results.

Cost effectiveness of PUI during consultation rounds

Like all technological breakthroughs, the PUI has to be evaluated in financial terms, as well as for its clinical effectiveness, to gain wide acceptance. The capital investment in such a device is economic (about one 12th of the cost of an SED) and the maintenance costs are low.

In our hospital 1125 inpatients from non-cardiac departments were referred for an echocardiographic examination during 2001. Thus, for the year 2001, the total cost for the 1125 consultation visits that required an echocardiographic examination with the SED was €148 500. According to our study the cost can be reduced to €98 901 (66.6% of the initial amount) with the use of the PUI.

Eighty five per cent of the patients in our study were preoperative patients. In fact, in our hospital the majority of inpatients referred for cardiac consultation are preoperative patients. The usual request from anaesthesiologists and surgeons is to evaluate the systolic left ventricular function or a murmur, which can reliably be answered by an echocardiographic examination. Thus, the standard approach for these patients is to request an echocardiographic study further to the physical examination. The instant answer to a request can prevent potential delay in a patient who is planned for surgery and can therefore lead to cost savings. But this is only a hypothesis that has to be investigated.

Recently, Kimura and colleagues¹⁵ reported that the consequence of the presence of an abnormal initial limited echocardiographic examination in the emergency department was that patients had a significant length of hospital stay (that is more than two days). Furthermore, their study showed that, in the setting of the emergency department, a limited echocardiographic examination has better diagnostic accuracy than a physical examination in identifying cardiac abnormalities.

The present study was performed by cardiologists with experience in echocardiography. Immediate decision making diagnosis based on the echocardiographic examination with a PUI during consultation rounds requires level II or III training in echocardiography.¹⁶ Kimura and colleagues¹⁵ proved that it

is feasible to train health care providers to obtain a parasternal long axis view and to interpret significant abnormalities. However, training and licensing non-cardiologists to use these devices will become an important issue in the future.

Study limitations

In the present study we did not specifically address the impact of the use of the PUI on hospitalisation stay. This may form the basis for future studies.

The PUI that was used for this study had no Doppler modalities to obtain haemodynamic data. Spectral Doppler and colour Doppler are now integrated in the new generation of PUIs.

Conclusion

During consultation rounds, a PUI can help to make an instant diagnosis at the bedside, leading to a shortened time to diagnosis with efficacy equal to that of an SED and with lower cost.

Authors' affiliations

E C Vourvouri, F J Ten Cate, D Poldermans, A F L Schinkel,

R T van Domburg, W B Vletter, J R T C Roelandt, Department of Cardiology, Thoraxcentre, Erasmus Medical Centre, Rotterdam, Netherlands

L Y Koroleva, Department of Internal Diseases, Medical Academy of Nizhny, Novgorod, Russia

REFERENCES

- Hu BS, Altiel F, Popp RL. Effectiveness of limited training in echocardiography for cardiovascular diagnosis. *Circulation* 1996;94(suppl):1253.
- 2 Mangione 5, Nieman LZ. Cardiac auscultatory skills of internal medicine and family practice trainees: a comparison of diagnostic proficiency. JAMA 1997;278:717–22.

- 3 **Popp RL**. The physical examination of the future: echocardiography as part of the assessment. ACC Curr J Rev 1998;**7**:79–81.
- 4 **Vourvouri EC**, Poldermans D, De Sutter J, *et al*. Experience with an ultrasound stethoscope. J Am Soc Echocardiogr 2002;**15**:80–5.
- 5 Roelandt JRTC. A personal ultrasound imager (ultrasound stethoscope). A revolution in the physical cardiac diagnosis! Eur Heart J 2002:23:523–7.
- 6 Fleiss JL. Statistical methods for rates and proportions, 2nd ed. New York: Wiley, 1981.
- 7 Weidenbener EJ, Krauss MD, Waller BF, et al. Incorporation of screening echocardiography in the preparticipation exam. Clin J Sport Med 1995;5:86–9.
- 8 Shep SG, Frohlich ED. Limited echocardiography for hypertensive left ventricular hypertrophy. *Hypertension* 1997;29:560–3.
 9 Black HR, Weltin G, Jaffe CC. Limited echocardiogram: a modification
- 9 Black HR, Weltin G, Jaffe CC. Limited echocardiogram: a modification of standard echocardiography for use in the routine evaluation of patients with systemic hypertension. Am J Cardiol 1991;67:1027–30.
- 10 Vourvouri EC, Poldermans D, Schinkel AFL, et al. Left ventricular hypertrophy screening using a hand-held ultrasound device. Eur Heart J 2002;23:1516–21.
- 11 Shub C, Tajik AJ, Sheps SG. Value of two-dimensional echocardiography and Doppler examination in the assessment of hypertensive patients: a pilot study. J Am Soc Echocardiogr 1995;8:280–4.
- 12 Kimura BJ, Scott R, Willis CL, et al. Accuracy and cost-effectiveness of single-view echocardiographic screening for suspected mitral valve prolapse. Am J Med 2000;108:331–3.
- 13 Bruce CJ, Spittell PC, Montgomery SC, et al. Personal ultrasound imager: abdominal aortic aneurysm screening. J Am Soc Echocardiogr 2000;13:674–9.
- 14 Vourvouri EC, Poldermans D, Schinkel AF, et al. Abdominal aortic aneurysm screening using a hand-held ultrasound device. A pilot study. Eur J Vasc Endovasc Surg 2001;22:352–4.
- 15 Kimura BJ, Bocchicchio M, Willis CL, et al. Screening cardiac ultrasonographic examination in patients with suspected cardiac disease in the emergency department. Am Heart J 2001;142:324–30.
- 16 Stewart WJ, Aurigemma GP, Bierman FZ, et al. Training in echocardiography-task force 4 of the American College of Cardiology: guidelines for training in adult cardiovascular medicine: core cardiology training symposium (COCATS). J Am Coll Cardiol 1995;25:16–23.

IMAGES IN CARDIOLOGY.....

Infective endocarditis with progressive periaortal abscess formation in a previously healthy girl

previously healthy 14 year old girl presented with a three week history of high grade fever and progressive dyspnoea. On admission to the hospital in Mozambique, she had signs of cardiac insufficiency with peripheral oedema, orthopnoea, and tachycardia. The chest *x* ray on admission demonstrated massive lung oedema and cardiomegaly, and the ECG revealed a right bundle branch block and a strain pattern. Because of limited resources no laboratory work up could be done, and no microorganism could be isolated. The transthoracic echocardiogram showed destruction of the aortic valve with massive aortic regurgitation and two periaortal abscess cavities (below left, parasternal long axis view, arrow indicates abscess cavities). The left ventricle was dilated with severely reduced systolic function. The patient was treated with ampicillin, gentamicin, oxacillin, digoxin, and diuretics. She initially responded well with symptom improvement, but after about 14 days her clinical status worsened. Echocardiography now showed an increase of the abscess formation that also appeared midseptal (below centre, parasternal long axis view, and below right, parasternal short axis view midseptal). Because of lack of treatment options (there is no cardiac surgery available in Mozambique) and the ongoing deterioration of the patient, the parents took the girl home where she presumably died.

> M Weidenbach A Pfeiffer K Steidel michael.weidenbach@medizin.uni-leipzig.de

