

# PostScript

## LETTERS

### Epithelial cells disseminate into the bone marrow of colorectal adenoma patients

Although the skeleton is not a preferred site of overt metastasis in colorectal cancer, demonstration of tumour cells in bone marrow has to be seen as evidence of the general disseminative capability of an individual tumour.<sup>1</sup> Other observations such as involuntary transmission of tumour by organ grafts directly supports the notion that very few quiescent cells lodging at improbable sites, such as the kidney or heart, suffice to generate de novo metastatic disease in the organ recipient.<sup>2</sup> The TNM classification recommends mention of the presence of disseminated tumour cells as a facultative factor for metastatisation (M0 (i+) or M0 (mol+)) according to the immunological or molecular detection technique.<sup>3</sup>

However, the results of the one and only meta-analysis available to date show that the prognostic impact of epithelial cells in the bone marrow of colorectal cancer patients has to be substantiated by further studies under standardised conditions.<sup>4</sup> To further investigate this question, bilateral crest aspiration is performed routinely in our institution for patients undergoing colorectal surgery for neoplastic diseases. From September 1997 until July 2000, we investigated 233 patients using this method: approximately 2 million mononuclear cells were analysed from each sample and divided into 10 cytopspins. One half was stained with the A45-B/B3 antibody (supplied by U Karstens, PhD, Berlin, Germany) and the other half with Ber-EP4 (Dako, Hamburg, Germany). Staining was performed using the alkaline phosphatase anti-alkaline phosphatase technique. Histopathological staging showed that 15 of these patients suffered from an early adenocarcinoma (T1 category), and in seven patients no malignancy could be documented, in spite of complete analysis of the specimen.

Patients without cancer were of particular interest to us, for addressing the question of the early dissemination of epithelial cells in colorectal neoplasms. To our surprise, we observed the presence of disseminated epithelial cells in the bone marrow of three of these patients (table 1, fig 1).



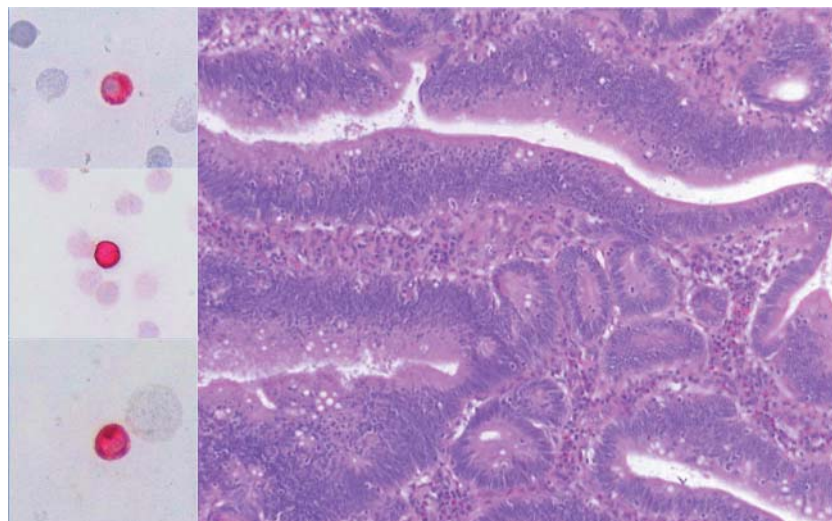

**Figure 1** Disseminated epithelial cells from intraepithelial colorectal neoplasia. Three disseminated epithelial cells in bone marrow are shown (A45-B/B3, APAAP staining, magnification 400×) and the corresponding large (60×45 mm) tubulovillous adenoma of the right colon, with low grade intraepithelial neoplasia (haematoxylin-eosin staining, magnification 40×).

In a previous study, we examined the clonality of disseminated tumour cells in the bone marrow of 51 colorectal cancer patients by determining the mutational pattern in codons 12 and 13 of the K-ras gene.<sup>5</sup> Our results demonstrated that, at least for K-ras mutations, disseminated epithelial cells are not always clonal with the primary tumour. The type of mutations suggested also that cell dissemination might be an early event in the development of colorectal neoplasms<sup>5</sup> as most bone marrow K-ras mutations were found in codon 13, a codon barely mutated in invasive colorectal cancer but frequently mutated in aberrant crypt foci.<sup>6,7</sup>

Obviously, epithelial cells can already disseminate in the polyp stage, in particular when so-called intraepithelial neoplasia is diagnosed. Indeed, dissemination of epithelial cells into the bone marrow in a stage defined as non-cancerous questions the carcinomatous nature of these cells, and in particular their micrometastatic nature. In contrast, should these cells be cancer cells—which we cannot exclude on the basis of our previous and present observations—then the benign nature of intraepithelial neoplasia should in turn be challenged.

We would be delighted to receive feedback from other researchers that would help us to interpret the present observation.

**R Steinert, M Vieth, M Hantschick, M A Reymond**

University of Magdeburg, Magdeburg, Germany

Correspondence to: Professor M A Reymond, University of Magdeburg, Leipziger Str 44, Magdeburg 39120, Germany; marc.reymond@medizin.uni-magdeburg.de

doi: 10.1136/gut.2004.062216

Conflict of interest: None declared.

### References

- 1 Lindemann F, Schlimok G, Dirschedl P, *et al*. Prognostic significance of micrometastatic tumour cells in bone marrow of colorectal cancer patients. *Lancet* 1992;**340**:685–9.
- 2 Riethmuller G, Klein CA. Early cancer cell dissemination and late metastatic relapse: clinical reflections and biological approaches to the dormancy problem in patients. *Semin Cancer Biol* 2001;**11**:307–11.

**Table 1** Patients, tumours, and results of bone marrow immunohistochemistry

Sex	Age (y)	Localisation	Histopathology	A45-B/B3	BerEP4
M	63	Rectum	Tubular adenoma with high grade intraepithelial neoplasia	Negative	Negative
F	41	Colon sigmoideum	Tubulovillous adenoma with high grade intraepithelial neoplasia	Negative	Negative
F	56	Colon ascendens	Tubular adenoma with low grade intraepithelial neoplasia	Positive	Positive
M	57	Colon sigmoideum	3 tubulovillous adenoma with high grade intraepithelial neoplasia	Negative	Negative
F	67	Rectum	Tubulovillous adenoma with high grade intraepithelial neoplasia	Negative	Negative
M	79	Rectum	Tubular adenoma with high grade intraepithelial neoplasia	Positive	Positive
M	74	Colon sigmoideum	Tubulovillous adenoma with high grade intraepithelial neoplasia	Negative	Positive
				2/7 positive	3/7 positive

- 3 **Sobin LH**, Wittekind Ch. *TNM classification of malignant tumors*, 6th edn., New Jersey: Wiley-Liss, Inc. 2002.
- 4 **Funke I**, Schraut W. Meta-analyses of studies on bone marrow micrometastases: an independent prognostic impact remains to be substantiated. *J Clin Oncol* 1998;**16**:557–66.
- 5 **Tortola S**, Steinert R, Hantschick M, et al. Discordance between K-ras mutations in bone marrow micrometastases and the primary tumor in colorectal cancer. *J Clin Oncol* 2001;**19**:2837–43.
- 6 **Finkelstein SD**, Sayegh R, Christensen S. Genotypic classification of colorectal adenocarcinoma: Biologic behavior correlates with K-ras-2 mutation type. *Cancer* 1993;**71**:3827–38.
- 7 **Yamashita N**, Minamoto T, Ochiai A. Frequent and characteristic K-ras activation in aberrant crypt foci of colon: Is there preference among K-ras mutants for malignant progression? *Cancer* 1995;**75**(suppl 6):1527–33.

## Genetic evidence that juvenile nasopharyngeal angiofibroma is an integral FAP tumour

Juvenile nasopharyngeal angiofibroma (JNA) is a rare locally invasive neoplasm composed of cavernous vascular channels set in an abundant myxoid stroma of fibroblasts and myofibroblasts.<sup>1,2</sup> The histological similarity to erectile tissue, the almost exclusive occurrence in pubescent males, and expression of multiple steroid receptors suggest that JNA growth is stimulated by male sex hormones.<sup>1,3</sup>

The frequency of JNA is significantly increased in male familial adenomatous polyposis (FAP) patients, suggesting that it may arise through alterations of the adenomatous polyposis coli (*APC*)/ $\beta$ -catenin gene pathway.<sup>4</sup> This was supported by the high frequency of recurrent  $\beta$ -catenin gene mutations detected in sporadic JNA, but no *APC* mutations have thus far been found.<sup>5–7</sup>

We analysed the sequence of the *APC* gene and the presence of recurrent  $\beta$ -catenin mutations in matched blood and tumour DNA from a 24 year old JNA affected FAP carrier who underwent restorative proctocolectomy and resection of an abdominal wall desmoid. The patient was the only JNA affected sibling of an FAP family. Matched DNA from blood and from frozen JNA tissue were analysed for *APC* mutations using the TNT Quick Coupled Transcription/Translation System (Promega, Madison, Wisconsin, USA) and heteroduplex analysis on agarose minigel,<sup>8</sup> followed by sequencing. Using these techniques we detected a frameshift *APC*

mutation, c.3927-3931delAAAGA, in both blood and JNA tissue. This mutation introduces a stop codon (pGlu1309fsX1312) in the *APC* gene region between the first and second 20 amino acid  $\beta$ -catenin binding repeats. Another frameshift *APC* mutation, consisting in a 5 bp deletion, c.3183-3187delACAAA, that introduces a stop codon (p.Lys1061fsX1062) in the region encoding the first 20 amino acid  $\beta$ -catenin binding repeat, was detected only in JNA DNA. Using restriction enzyme analysis,<sup>5</sup> we ruled out the presence of the JNA associated activating mutations at codons 32 and 34 in exon 3 of the  $\beta$ -catenin gene. These results were confirmed in duplicate experiments. Due to lack of tumour sections, we were unable to perform laser capture microdissection to separate the vascular and stromal components of the tumour. However, the somatic mutation is expected to have been present in fibroblasts because of the clear stromal predominance in the JNA tissue analysed.

In the study by Abraham *et al.*, activating  $\beta$ -catenin mutations were found in 12 of 16 sporadic JNAs analysed.<sup>5</sup> The *APC* sequence corresponding to the mutation cluster region (MCR) of sporadic colorectal cancer<sup>9</sup> was investigated in the four JNAs without  $\beta$ -catenin mutations but no mutations were detected.<sup>5</sup> Guertl *et al.* analysed 11 sporadic JNAs from nine patients for mutations in the MCR of the *APC* gene and for loss of heterozygosity (LOH) at the *APC* locus.<sup>6</sup> No *APC* mutations were detected and none of the informative cases were LOH positive.<sup>6</sup> Ferouz *et al.* found no germline *APC* mutations in a series of nine JNA patients.<sup>7</sup> Thus there was no direct evidence involving the *APC* gene in JNA, although this rare tumour is reported to occur 25 times more frequently in FAP affected adolescents than in an age matched population.<sup>4,7</sup>

This study documents for the first time the association between a somatic and a germline *APC* mutation in an FAP related JNA. Because of the stromal predominance in the tumour analysed (fig 1), the somatic mutation must have been present in the fibroblasts (that is, in the same cell type where nuclear accumulation of  $\beta$ -catenin, indicative of activation of the *Wnt* pathway, was previously demonstrated).<sup>5</sup> We cannot exclude the presence or absence of the mutation in the presence or absence of the mutation in the vascular component. Our findings agree with the well known evidence of double hit *APC* inactivation in FAP associated fibroblastic tumours.<sup>10</sup> Thus FAP associated JNA should

be considered a sex dependent extraintestinal FAP manifestation.

## Acknowledgements

Supported by grants from "Associazione Italiana per la Ricerca sul Cancro" (AIRC) and the Italian Ministry of University and Research.

### R Valanzano

Department of Clinical Physiopathology, University of Florence, Florence, Italy

### M C Curia, G Aceto, S Veschi, L De Lellis

Department of Oncology and Neurosciences, University "Gabriele D'Annunzio" Chieti-Pescara, Chieti, Italy, and Centre of Excellence on Aging, "G D'Annunzio" Foundation, Chieti, Italy

### T Catalano

Department of Oncology and Neurosciences, University "Gabriele D'Annunzio" Chieti-Pescara, Chieti, Italy, and Department of Experimental Pathology and Microbiology, University of Messina, Italy

### G La Rocca

Department of Oncology, University of Palermo, Palermo, Italy

### P Battista, A Cama

Department of Oncology and Neurosciences, University "Gabriele D'Annunzio" Chieti-Pescara, Chieti, Italy, and Centre of Excellence on Aging, "G D'Annunzio" Foundation, Chieti, Italy

### F Tonelli

Department of Clinical Physiopathology, University of Florence, Florence, Italy

### R Mariani-Costantini

Department of Oncology and Neurosciences, University "Gabriele D'Annunzio" Chieti-Pescara, Chieti, Italy, and Centre of Excellence on Aging, "G D'Annunzio" Foundation, Chieti, Italy

Correspondence to: Dr M C Curia, Department of Oncology and Neurosciences, Faculty of Medicine, University "G D'Annunzio" CHIETI-PESCARA, via dei Vestini 31, 66013 Chieti, Italy; mc.curia@unich.it

doi: 10.1136/gut.2005.065508

Conflict of interest: None declared.

## References

- 1 **Hicks JL**, Nelson JF. Juvenile nasopharyngeal angiofibroma. *Oral Surg Oral Med Oral Pathol* 1973;**35**:807–17.
- 2 **Beham A**, Kainz J, Stammberger H, et al. Immunohistochemical and electron microscopical characterization of stromal cells in nasopharyngeal angiofibromas. *Eur Arch Otorhinolaryngol* 1997;**254**:196–9.
- 3 **Hwang HC**, Mills SE, Patterson K, et al. Expression of androgen receptors in nasopharyngeal angiofibroma: an immunohistochemical study of 24 cases. *Modern Pathol* 1998;**11**:1122–6.
- 4 **Giardiello FM**, Hamilton SR, Krush AJ, et al. Nasopharyngeal angiofibroma in patients with familial adenomatous polyposis. *Gastroenterology* 1993;**105**:1550–2.
- 5 **Abraham SC**, Montgomery EA, Giardiello FM, et al. Frequent  $\beta$ -catenin mutations in juvenile nasopharyngeal angiofibromas. *Am J Pathol* 2001;**158**:1073–8.
- 6 **Guertl B**, Beham A, Zechner R, et al. Nasopharyngeal angiofibroma: an APC-gene associated tumor? *Hum Pathol* 2000;**31**:1411–13.
- 7 **Ferouz AS**, Morh RM, Paul P. Juvenile nasopharyngeal angiofibroma and familial adenomatous polyposis: an association? *Otolaryngol Head Neck Surg* 1995;**113**:435–9.
- 8 **Cama A**, Palmirotta R, Curia MC, et al. Multiplex PCR analysis and genotype-phenotype



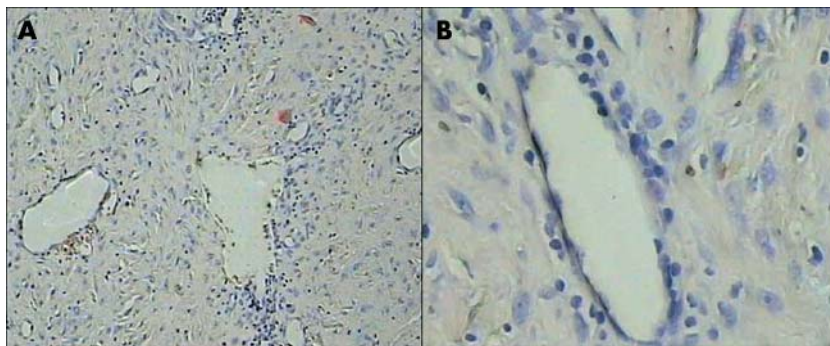

**Figure 1** Histopathological appearance of the nasopharyngeal angiofibroma described in this study. The tumour is composed of dilated vascular channels set in an abundant myxoid stroma containing fusiform fibroblasts and focal mononuclear cell infiltrates (A,  $\times 125$ ; B,  $\times 400$ ).

correlations of frequent APC mutations. *Hum Mutat* 1995;5:144–52.

- 9 Miyoshi Y, Nagase H, Ando H, et al. Somatic mutations of the APC gene in colorectal tumors: mutation cluster region in the APC gene. *Human Mol Genet* 1992;1:559–63.
- 10 Palmiotta R, Curia MC, Esposito DL, et al. Novel mutations and inactivation of both alleles of the APC gene in desmoid tumors. *Hum Mol Genet* 1995;4:1979–81.

### Evaluation of vascular signal in pancreatic ductal carcinoma using contrast enhanced ultrasonography: effect of systemic chemotherapy

Evaluation of the effect of chemotherapy for pancreatic ductal cancer (PC) is generally conducted based on changes in tumour diameter using imaging modalities; however, exact measurement is often difficult because of local inflammation, fibrotic change, and desmoplastic reaction to treatment, leading to an unreliable evaluation.<sup>1,2</sup> PC is considered a hypovascular tumour. However, newly developed highly sensitive ultrasonic equipment has enabled the detection of vascular signals in PC; vascular signals were detected in 20–67% of cases.<sup>3–7</sup> We focused on changes in tumour vascularity of PC associated with chemotherapy, and attempted to apply it to evaluation of the effect of treatment and usefulness in relation to prognosis. In this study, we assessed vascular images of the tumour based on the Doppler signal (v signal) using contrast enhanced ultrasonography (CEUS).

Thirty one histopathologically confirmed consecutive patients with PC who had distant metastases were included in the study. Informed consent was obtained from all patients and the study was approved by the ethics committee. The tumour was located in the head of the pancreas in 16 patients and in the body or tail in 15. All patients were treated with a combination of S-1, an oral fluorinated pyrimidine derivative, and gemcitabine. Chemotherapy was performed every three weeks as one cycle. CEUS was performed before and after one and two cycles of treatment using a SSA-770A (Toshiba Co. Ltd, Tokyo, Japan) and a 3.75 MHz convex probe. CEUS images were obtained by Advanced Dynamic Flow mode, which is wideband Doppler sonography with a high sensitivity and resolution. The contrast agent was Levovist (SHU 508 A; Schering AG, Berlin, Germany), which was administered at a concentration of 300 mg/ml by intravenous injection of 8 ml at 1 ml/s. After injection, v signals in the tumour of the pancreas were continuously observed for 120 seconds. CEUS images showing the highest intensity of the vascular signal were selected and classified into five categories according to intensity: no signal (grade 0), spotty signals (grade 1), linear signals between grades 1 and 3 (grade 2), mosaic pattern signals (grade 3), and diffuse pattern signals (grade 4). Dynamic computed tomography (CT) was performed with a helical CT scanner (Light Speed Ultra, GE Medical Systems) which was performed every two cycles. In this study, treatment effect after two cycles of chemotherapy was examined.

The response to treatment, as determined by dynamic CT after two cycles of treatment, was as follows: partial response (PR) in five patients (16%), stable disease (SD) in 17



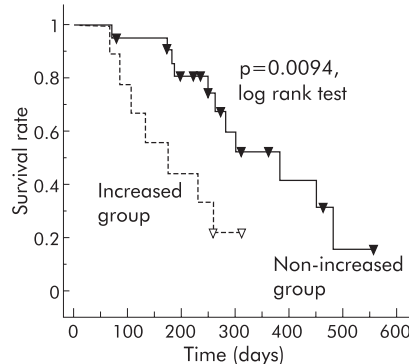

**Figure 1** Cumulative survival rate according to changes in the v signal score after two cycles of treatment. Median survival time (MST) of patients in the non-increased v signal group (n=22) was 382 days (range 71–484) and for those in the increased group (n=9), 176 days (range 68–257). MST in the increased group was significantly shorter compared with the non-increased group (log rank test; p=0.0094).

(55%), and progressive disease (PD) in nine (29%). A significant decrease in the v signal score was observed in PR compared with SD or PD after one cycle of treatment (p=0.0009 and p=0.0017, respectively). After two cycles of treatment, the decrease was conspicuous in PR (p=0.0022 and p=0.0021, respectively) whereas in PD a significant increase in the v signal score was observed compared with SD (P=0.0160). In univariate analysis, the increase in v signal (before the second cycle) was a significant prognostic factor (p=0.0150). Median survival time of patients in the non-increased v signal group (n=22) after two cycles of treatment was 382 days (71–484) and for those in the increased group (n=9), 176 days (68–257). Thus patients in the increased group had a significantly shorter survival than those in the non-increased group (p=0.0094) (fig 1).

In conclusion, analysis of tumour vascularity by CEUS evaluated the effect of treatment much earlier than dynamic CT, and predicted prognosis in patients with PC.

**A Kobayashi, T Yamaguchi, T Ishihara, H Tadenuma, K Nakamura, H Saisho**

Department of Medicine and Clinical Oncology, Graduate School of Medicine, Chiba University, Chiba, Japan

Correspondence to: Dr A Kobayashi, Department of Medicine and Clinical Oncology, Graduate School of Medicine, Chiba University, 1-8-1, Inohana, Chuo-ku, Chiba-shi, Chiba 260-8670, Japan; konino@par.odn.ne.jp

doi: 10.1136/gut.2005.065789

Conflict of interest: None declared.

### References

- 1 Halm U, Schumann T, Schiefke I, et al. Decrease of CA19-9 during chemotherapy with gemcitabine predicts survival time in patients with advanced pancreatic cancer. *Br J Cancer* 2000;82:1013–16.
- 2 Micke O, Bruns F, Kurowski R, et al. Predictive value of carbohydrate antigen 19-9 in pancreatic cancer treated with radiochemotherapy. *Int J Radiat Oncol Biol Phys* 2003;57:90–7.

- 3 Ozawa Y, Numata K, Tanaka K, et al. Contrast-enhanced sonography of small pancreatic mass lesions. *J Ultrasound Med* 2002;21:983–91.
- 4 Nagase M, Furuse J, Ishii H, et al. Evaluation of contrast enhanced patterns in pancreatic tumors by coded harmonic sonographic imaging with a microbubble contrast agent. *J Ultrasound Med* 2003;22:789–95.
- 5 Takeda K, Goto H, Hirooka Y, et al. Contrast-enhanced transabdominal ultrasonography in the diagnosis of pancreatic mass lesions. *Acta Radiol* 2003;44:103–6.
- 6 Ohshima T, Yamaguchi T, Ishihara T, et al. Evaluation of blood flow in pancreatic ductal carcinoma using contrast-enhanced, wide-band Doppler ultrasonography: correlation with tumor characteristics and vascular endothelial growth factor. *Pancreas* 2004;28:335–43.
- 7 Kitano M, Kudo M, Maekawa K, et al. Dynamic imaging of pancreatic disease by contrast enhanced coded phase inversion harmonic ultrasonography. *Gut* 2004;53:854–9.

### Smoking status in therapeutic trials in Crohn's disease

We were interested to hear the results of a number of trials of novel therapies for Crohn's disease (CD) that were presented at the 12th UEGW and reported in abstract form in *Gut*.<sup>1–6</sup> Many of the studies were randomised controlled trials in which the active and control groups were reported to have identical baseline characteristics. However, in all of the studies that were reported there was no mention of the smoking status of the participants, consistent with recent therapeutic trials in CD published in high profile journals.<sup>7,8</sup> Smoking is a well documented and universally recognised risk factor for increased CD severity as smokers are more likely to relapse and require corticosteroids, immunosuppressants, and surgery.<sup>9,10</sup> Furthermore, smokers are more likely to have a less favourable response to infliximab.<sup>11</sup> Smoking status is therefore a potential confounding factor in therapeutic trials in Crohn's disease. We urge investigators to include smoking status in the abstract, text, and analyses of all therapeutic trials of CD. Furthermore, we believe that stratification for smoking should be included at the planning stage for all randomised controlled trials in CD. Investigators may wish to re-analyse published data to ensure that results have not been confounded by smoking.

**D P B McGovern, S P L Travis**

Welcome Trust Centre for Human Genetics and Gastroenterology Unit, Oxford, UK

Correspondence to: Dr D B McGovern, Welcome Trust Centre for Human Genetics and Gastroenterology Unit, Oxford OX3 7BN, UK; dermat@well.ox.ac.uk

Conflict of interest: None declared.

### References

- 1 Sandborn WJ, Colombel JF, Enns R, et al. Efficacy assessment of natalizumab in patients with Crohn's disease: 12-month results from ENACT-2. *Gut* 2004;53(suppl VI):A69.
- 2 Rutgeerts P, Enns R, Colombel JF, et al. 6-months steroid sparing results of natalizumab in a controlled study of patients with Crohn's disease. *Gut* 2004;53(suppl VI):A48.
- 3 Mannon PJ, Fuss I, Hornung R, et al. Anti-interleukin-12 P40 antibody treats active Crohn's disease. *Gut* 2004;53(suppl IV):A48.
- 4 Van Assche G, Pearce T. Fozzilumab (HUZAFTM), a humanised anti-IFN-gamma antibody, has clinical activity and excellent tolerability in moderate to severe Crohn's disease (CD). *Gut* 2004;53(suppl VI):A48.

- 5 **Korzenik J**, Dieckgraefe B, Valentine J, et al. Sargramostim induces response and remission in patients with moderately-to-severely active Crohn's disease (CD): results from a randomized, double-blind, placebo-controlled trial. *Gut* 2004;**53**(suppl VI):A49.
- 6 **MacIntosh D**, Lukas M, Sandborn W, et al. A randomized, double blind, placebo-controlled trial of the clinical assessment of adalimumab safety and efficacy studied as an induction therapy in Crohn's disease (classic). *Gut* 2004;**53**(suppl VI):A47.
- 7 **Hanauer SB**, Feagan BG, Lichtenstein GR, et al. Maintenance infliximab for Crohn's disease: the ACCENT I randomised trial. *Lancet* 2002;**359**:1541-9.
- 8 **Sands B**, Anderson F, Bernstein C, et al. Infliximab maintenance therapy for fistulizing Crohn's disease. *N Engl J Med* 2004;**350**:934-6.
- 9 **Sutherland LR**, Ramcharan S, Bryant H, et al. Effect of cigarette smoking on recurrence of Crohn's disease. *Gastroenterology* 1990;**98**:1123-8.
- 10 **Breuer-Katschinski BD**, Hollander N, Goebell H. Effect of smoking on the course of Crohn's disease. *Eur J Gastroenterol Hepatol* 1996;**8**:225-8.
- 11 **Arnoff ID**, McNeill G, Satsangi J. An analysis of factors influencing short-term and sustained response to infliximab treatment for Crohn's disease. *Aliment Pharmacol Ther* 2003;**15**:1451-7.

### Ferroportin disease due to the A77D mutation in Australia

Ferroportin disease or type 4 haemochromatosis is an autosomal dominant iron overload disorder caused by mutations in the iron exporter ferroportin.<sup>1,2</sup> Numerous mutations in *ferroportin* (*SLC40A1*) have been identified (see review by Pietrangelo<sup>3</sup>). The A77D mutation of *ferroportin* has thus far only been reported in Italy.<sup>2</sup> We report the first A77D mutation of *ferroportin* which resulted in hepatic iron overload in an Australian family. The study was approved by and performed in accordance with the ethical standards of the Queensland Institute of Medical Research Human Research Ethics Committee and the Helsinki Declaration of 1975, as revised in 1983. Informed and written consent was obtained from the patient and family members.

The subject, a 45 year old Caucasian male, presented with complaints of lethargy and malaise. He had no risk factors for viral hepatitis, consumed minimal alcohol (20 g/week), and was married with two children. Physical examination was normal, including a normal body mass index.

Initial investigations revealed a haemoglobin level of 12.2 g/dl, white blood count of 3.8×10<sup>9</sup>, and platelet count of 135×10<sup>3</sup>. Serum ferritin concentration was 3500 µg/l with a transferrin saturation (TS) of 29%. Molecular analysis did not reveal the presence of the C282Y, H63D, or S65C mutations of *HFE*.

The subject was referred for further evaluation after complaining of ongoing lethargy and fatigue, myalgias, and arthralgia. On further clinical investigation he was found to have a mild lymphopenia, an alanine aminotransferase level of 63 IU/l, a serum ferritin concentration of 3340 µg/l, and a TS of 29%. He was non-reactive for hepatitis B surface antigen and negative for anti-hepatitis C virus IgG. Random blood sugar level and lipid profile were normal. *HFE* analysis was repeated and again the absence of common mutations was confirmed.

Liver biopsy was performed and revealed significant Kupffer cell iron loading with



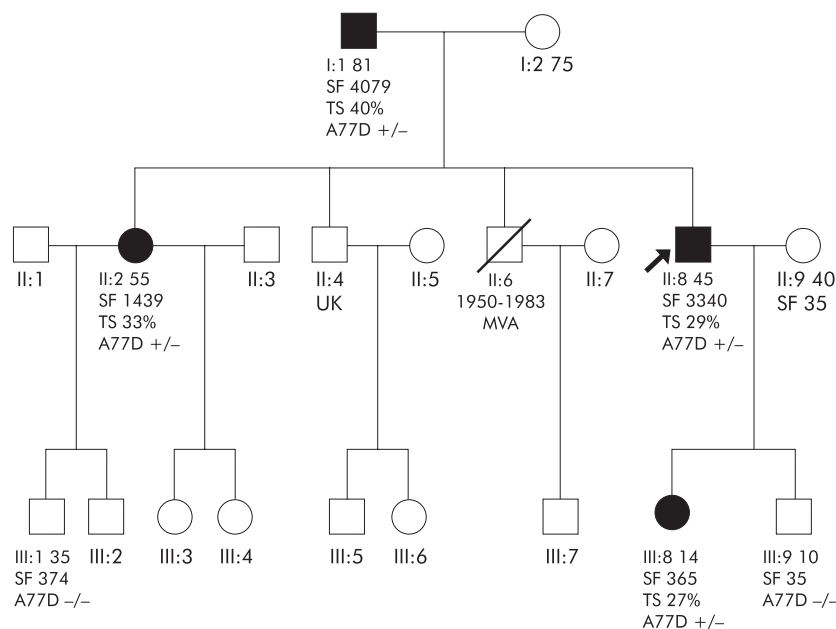

**Figure 1** Family pedigree. Family members and their age are shown. The proband is indicated by an arrow and affected family members by filled shapes. TS, transferrin saturation (%); SF, serum ferritin concentration (µg/l).

minimal staining in hepatocytes, as detected by Perls' Prussian blue staining. No fibrosis was detected. Hepatic iron concentration was 96 µmol/g dry weight (normal 5-35) with a hepatic iron index of 2.1 (normal <1.1). No other secondary cause for iron loading (for example, thalassemia, porphyria cutanea tarda, or chronic liver disease) was detected.

Liver histology and biochemistry were suggestive of ferroportin disease. The entire coding region and splice sites of the *ferroportin* gene from the proband were polymerase chain reaction amplified and sequenced, as previously described.<sup>4</sup> Other family members were subsequently evaluated.

The presence of a cytosine to adenine change at nucleotide 230 of *ferroportin*, which results in mutation of an alanine to aspartic acid at amino acid 77 (A77D), was identified in the proband. Subsequently, this change was also identified in the proband's father, sister, and daughter (fig 1). This is the same mutation which was identified in Italy by Montosi and colleagues.<sup>2</sup> There is no known ancestral link between the family reported here and that in Italy. Thus it is likely that the A77D mutation has occurred in the two populations separately, as appears to be the case with the V162del mutation<sup>4-8</sup> which has so far been reported in five geographic locations.

As knowledge about ferroportin disease is uncommon in the community, unlike *HFE* associated haemochromatosis, it is possible that some cases of this disorder are not recognised and thus remain undiagnosed. This particular case was not diagnosed until liver biopsy was performed. The raised serum ferritin level was initially attributed to viral illness. Because transferrin saturation and *HFE* genotype were normal, a diagnosis of iron overload was not initially considered.

In conclusion, we report the first identification of ferroportin disease caused by the A77D mutation in a region outside of Italy. This suggests that the A77D mutation may be more widespread than initially thought. This

report also suggests that some cases of ferroportin disease may go undiagnosed. Ferroportin disease should thus be considered when a patient presents with a high serum ferritin, even when transferrin saturation and *HFE* genotype are normal.

### Acknowledgements

The authors gratefully acknowledge the immense support and encouragement of the patient and his family. This work was supported by grants from the Haemochromatosis Society of Australia and the National Health and Medical Research Council of Australia (953219) to VNS.

#### V N Subramaniam, D F Wallace

Membrane Transport Laboratory, Queensland Institute of Medical Research, Queensland, Australia

#### J L Dixon

Iron Metabolism Laboratory, Queensland Institute of Medical Research, Queensland, Australia

#### L M Fletcher, D H Crawford

Department of Gastroenterology and Hepatology, Princess Alexandra Hospital, and the Department of Medicine, University of Queensland Department, Brisbane, Queensland, Australia

Correspondence to: Dr V N Subramaniam, Membrane Transport Laboratory, Queensland Institute of Medical Research, 300 Herston Rd, Herston, Brisbane, QLD 4006, Australia; nathanS@qimr.edu.au

doi: 10.1136/gut.2005.069021

Conflict of interest: None declared.

### References

- 1 **Njajou OT**, Vaessen N, Joosse M, et al. A mutation in SLC11A3 is associated with autosomal dominant hemochromatosis. *Nat Genet* 2001;**28**:213-14.
- 2 **Montosi G**, Donovan A, Totaro A, et al. Autosomal-dominant hemochromatosis is associated with a mutation in the ferroportin (SLC11A3) gene. *J Clin Invest* 2001;**108**:619-23.

- 3 **Pietrangelo A.** The ferroportin disease. *Blood Cells Mol Dis* 2004;**32**:131–8.
- 4 **Wallace DF, Pedersen P, Dixon JL, et al.** Novel mutation in ferroportin1 is associated with autosomal dominant hemochromatosis. *Blood* 2002;**100**:692–4.
- 5 **Devalia V, Carter K, Walker AP, et al.** Autosomal dominant reticuloendothelial iron overload associated with a 3-base pair deletion in the ferroportin 1 gene (SLC11A3). *Blood* 2002;**100**:695–7.
- 6 **Roetto A, Merryweather-Clarke AT, Daraio F, et al.** A valine deletion of ferroportin 1: a common mutation in hemochromatosis type 4. *Blood* 2002;**100**:733–4.
- 7 **Cazzola M, Cremonesi L, Papaioannou M, et al.** Genetic hyperferritinemia and reticuloendothelial iron overload associated with a three base pair deletion in the coding region of the ferroportin gene (SLC11A3). *Br J Haematol* 2002;**119**:539–46.
- 8 **Wallace DF, Browett P, Wong P, et al.** Identification of ferroportin disease in the Indian subcontinent. *Gut* 2005;**54**:567–8.



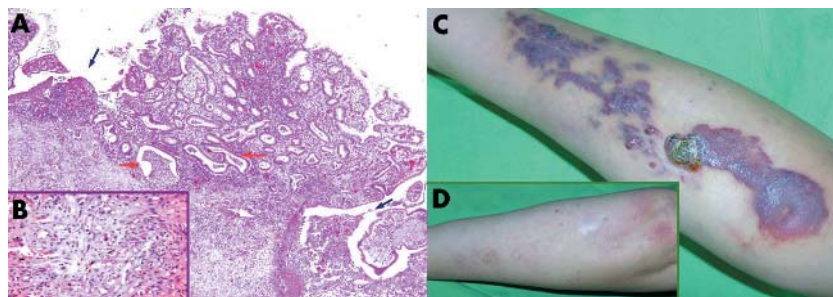

**Figure 1** (A) Histological signs of ulcerative colitis and Kaposi's sarcoma (KS) from the resected colon. Ulcers (blue arrows) at the base of a pseudopolyp and crypt abscesses (red arrows) can be seen (haematoxylin-eosin staining, 100× magnification). (B) Typical features of KS can be identified in the submuscular connective tissue layer of the colon (haematoxylin-eosin staining, 400× magnification). (C) Kaposi's sarcoma on the forearm of the patient, and the same region a year after operation (D).

### HHV-8 positive, HIV negative disseminated Kaposi's sarcoma complicating steroid dependent ulcerative colitis: a successfully treated case

We present the case of a 49 year old man who had suffered histologically confirmed ulcerative colitis (UC) since 1998. He had been asymptomatic for four years when in August 2002 an acute relapse developed. Colonoscopy and histology of a superficial bowel specimen showed clear signs of active UC with no signs of malignancy. Despite adequate therapy he failed to improve and was referred for restorative proctocolectomy because of steroid dependency and end stage colon. By the time of his referral, violaceous reddish-brown nodules had developed on his extremities. Skin biopsy showed spindle cells and vascular slits. Histological diagnosis was Kaposi's sarcoma (KS) of the skin. He underwent a restorative proctocolectomy with ileostomy in March 2003. The pathological examination of the colon showed features of UC and surprisingly, characteristic signs of KS also. Human immunodeficiency virus (HIV) tests were negative. Human herpesvirus-8 (HHV-8) DNA was detected in native samples from affected skin but not in peripheral blood or the large intestine. The patient recovered rapidly after operation. Steroid therapy was gradually withdrawn. Cutaneous lesions regressed completely with hyperpigmentation, and no new lesions were observed, despite receiving no treatment (fig 1).

There are four clinical variants of KS: classic, endemic, acquired immunodeficiency syndrome (AIDS) associated, and iatrogenic.<sup>1</sup> Excessive use of immunosuppressive drugs in the second part of the 20th century has been associated with a higher prevalence of iatrogenic KS.<sup>2</sup> Start of the disease, after administration of the triggering drug in previously reported studies, ranged from less than one month to more than 20 years. The dose of steroid ranged from 5 to 125 mg/day. There was no evident correlation between the development of KS and dose or duration of steroid therapy.<sup>3</sup> Our patient had been treated with 12–125 mg methylprednisolone daily for about four months when his skin lesions appeared. Reduction or discontinuation of immunosuppressive drugs often leads to considerable improvement in KS lesions.<sup>4,5</sup> In accordance with these data, after withdrawal of steroid therapy the skin symptoms of our patient regressed spontaneously. Visceral KS is quite frequent in AIDS patients and can affect virtually all viscera, but colonic KS is rare. These patients are often asymptomatic or have specific symptoms.<sup>6</sup> As KS affects the submucosa more often, superficial bowel biopsies frequently miss it, as happened in our case. A link between HHV-8, a gamma herpesvirus, and KS was first reported more than 10 years ago.<sup>7,8</sup> The virus was found in more than 90% of KS samples from HIV seropositive patients but it has low prevalence in healthy controls. HHV-8 DNA persists in endothelial cells and spindle cells of KS. According to the literature, the HHV-8 virus alone is not sufficient to form KS but it may be an important cofactor in the

development of the disease. In our case, we detected HHV-8 genome in native samples from skin lesions but failed to do so in paraffin embedded colonic samples. The occurrence of colonic KS and UC together is rare. We found eight similar cases in the English literature (table 1).

Our patient was the fourth who was HIV negative and developed KS in association with UC. To our knowledge he was the first proven HHV-8 positive case who developed disseminated KS during immunosuppressive treatment for UC. Our treatment policy was successful. The patient, in spite of his poor condition, tolerated the surgical therapy well. After cessation of his steroid therapy KS regressed spontaneously. He remains well 35 months after surgery.

### Acknowledgements

We would like to express our thank to Professor Péter Kupcsulik for revision of the manuscript.

#### A Bursics

Semmelweis University Budapest, 1st Department of Surgery, Budapest, Hungary

#### K Morvay

Semmelweis University Budapest, 1st Department of Surgery, Budapest, Hungary

#### K Ábrahám, M Marschalkó

Semmelweis University Budapest, Department of Dermatology and Venereology, Budapest, Hungary

#### M Kardos, B Járny

Semmelweis University Budapest, 2nd Department of Pathology, Budapest, Hungary

**Table 1** Main data from previously published articles on the coexistence of colonic Kaposi's sarcoma (KS) and ulcerative colitis (UC)

Reference	Year of publication	HIV status	Pathology of the colon	Skin lesion	Treatment
Gordon <sup>9</sup>	1966	No information	UC	No	Colectomy
Adlersberg <sup>10</sup>	1970	No information	Non-specific colitis	No	Colectomy
Roth <sup>11</sup>	1978	No information	Segmental non-specific colitis	Yes	Subtotal colectomy
Weber <sup>12</sup>	1985	Positive	Non-specific colitis of the rectosigmoid colon, separate lesion in the caecum	Yes	Alpha interferon+radiotherapy of rectal KS
Biggs <sup>13</sup>	1987	Positive	UC	Yes	Urgent colectomy for toxic megacolon and later abdominoperineal excision for rectal KS
Meltzer <sup>14</sup>	1987	Negative	UC distal to the descendent colon	Yes	Proctocolectomy with ileostomy
Thompson <sup>15</sup>	1989	Negative	UC	No	Restorative proctocolectomy
Tedesco <sup>16</sup>	1999	Negative	UC	No	Restorative proctocolectomy

**K Nagy**

Semmelweis University Budapest, Department of  
Medical Microbiology, Budapest, Hungary

Correspondence to: Dr A Bursics, Semmelweis  
University Budapest, 1st Department of Surgery, 1082  
Budapest, Üllői u 78, Hungary; bu@seb1.sote.hu

doi: 10.1136/gut.2005.069500

Conflict of interest: None declared.

**References**

- Martin RW III, Hood AF, Farmer ER. Kaposi sarcoma. *Medicine* 1993;**72**:245–61.
- Frances C. Kaposi's sarcoma after renal transplantation. *Nephrol Dial Transplant* 1998;**13**:2768–73.
- Trattner A, Hodak E, David M, et al. The appearance of Kaposi sarcoma during corticosteroid therapy. *Cancer* 1993;**72**:1779–83.
- Wijnveen AC, Persson H, Björck S, et al. Disseminated Kaposi's sarcoma—full regression after withdrawal of immunosuppressive therapy: report of a case. *Transplant Proc* 1987;**19**:3735–6.
- Duman S, Töz H, Aşçı G, et al. Successful treatment of post-transplant Kaposi's sarcoma by reduction of immunosuppression. *Nephrol Dial Transplant* 2002;**17**:892–6.
- Saltz RK, Kurtz RC, Lightdale CJ, et al. Gastrointestinal involvement in Kaposi's sarcoma. *Gastroenterology* 1982;**82**:1168.
- Chang Y, Cesarman E, Pessin MS, et al. Identification of herpesvirus-like DNA sequences in AIDS-associated Kaposi's sarcoma. *Science* 1994;**266**:1865–9.
- Kemény L, Gyulai R, Kiss M, et al. Kaposi's sarcoma-associated herpesvirus/human herpesvirus-8: a new virus in human pathology. *J Am Acad Dermatol* 1997;**37**:107–13.
- Gordon HW, Rywlin AM. Kaposi's sarcoma of the large intestine associated with ulcerative colitis: A hitherto unreported occurrence. *Gastroenterology* 1966;**50**:248–53.
- Adlersberg R. Kaposi's sarcoma complicating ulcerative colitis: report of a case. *Am J Clin Pathol* 1970;**54**:143–6.
- Roth JA, Schell S, Panzarino S, et al. Visceral Kaposi's sarcoma presenting as colitis. *Am J Surg Pathol* 1978;**2**:209–14.
- Weber JN, Carmichael DJ, Boylston A, et al. Kaposi's sarcoma of the bowel presenting as apparent ulcerative colitis. *Gut* 1985;**26**:295–300.
- Biggs BA, Crowe SM, Lucas CR, et al. AIDS related Kaposi's sarcoma presenting as ulcerative colitis and complicated by toxic megacolon. *Gut* 1987;**28**:1302–6.
- Meltzer SJ, Rotterdam HZ, Korelitz BI. Kaposi's sarcoma occurring in association with ulcerative colitis. *Am J Gastroenterol* 1987;**82**:378–81.
- Thompson GB, Pemberton JH, Morris S, et al. Kaposi's sarcoma of the colon in a young HIV-negative man with chronic ulcerative colitis. Report of a case. *Dis Colon Rectum* 1989;**32**:73–6.
- Tedesco M, Benevolo M, Frezza F, et al. Colorectal Kaposi's sarcoma in an HIV-negative male in association with ulcerative colitis: a case report. *Anticancer Res* 1999;**19**:3045–8.

**CORRECTION**

doi: 10.1136/gut.2004.045252

The list of authors for the Editor's quiz: GI snapshot on page 672 of the May issue was published in the incorrect order (CJM de Groot et al. Liver failure after delivery. 2005;**54**:672). The correct author list is as follows: CJM de Groot, GM van Goor, MF Stolk, G Kazemier, PE Zondervan, HJ Metselaar, IR Wanless, and HLA Janssen.

**EDITOR'S QUIZ: GI SNAPSHOT****Answer**

From question on page 927

A 100 mm segment of the proximal jejunum had an irregular outline, with areas of constriction due to scarring. Histology (fig 2) showed fibrosis of the subserosa, and interruption and replacement of the muscularis propria by fibrosis. The submucosa and epithelium were normal.

The diagnosis was seat belt injury.

Two proposed mechanisms explain the occurrence of small bowel obstruction after blunt abdominal injury: direct and indirect. The direct theory postulates that viscera get compressed between the abdominal wall and spinal column under the shearing force of the fastened seat belt. In the healing process, fibrosis causes constrictions that may result in partial or complete obstruction.

In the indirect mechanism, viscera suffer from ischaemia secondary to mesenteric injury, with involvement of the superior and inferior mesenteric arteries. As Miss M's mesenteric structures were normal on laparotomy, the scarring she sustained seems to have been the result of direct trauma to the gut. The duodenum and jejunum are particularly vulnerable in the seat belt syndrome because of their proximity to the vertebral column, as well as their relation to the fastened seat belt.



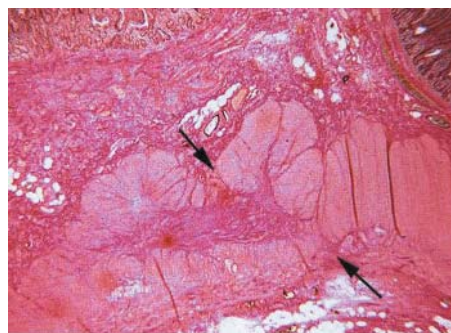

**Figure 2** Histology of the proximal jejunum. The mucosa and submucosa are normal, whereas there is interruption of the muscularis propria, with fibrous scarring (between the arrows). Van Gieson stain, original magnification  $\times 100$ .

The affected segment was excised and this patient was discharged, totally recovered, nine days after surgery.

doi: 10.1136/gut.2004.058032