Neurotrophin and Neurotrophin Receptor Proteins in Medulloblastomas and Other Primitive Neuroectodermal Tumors of the Pediatric Central Nervous System

Kazuo Washiyama,\* Yoshihiro Muragaki,\* Lucy B. Rorke,<sup>†</sup> Virginia M.-Y. Lee, Stuart C. Feinstein,<sup>‡§</sup> Monte J. Radeke,<sup>‡</sup> Deborah Blumberg,<sup>‡</sup> David R. Kaplan,<sup>∥</sup> and John Q. Trojanowski\*

From the Department of Pathology and Laboratory Medicine,<sup>\*</sup> University of Pennsylvania School of Medicine, and the Department of Pathology,<sup>†</sup> Children's Hospital of Philadelphia, Philadelphia, Pennsylvania; the Neuroscience Research Institute<sup>‡</sup> and the Department of Molecular, Cellular, and Developmental Biology,<sup>§</sup> University of California at Santa Barbara, Santa Barbara, California; and the ABL-Basic Research Program,<sup>¶</sup> National Cancer Institute, Frederick Cancer Research and Development Center, Frederick, Maryland

Primitive neuroectodermal tumors (PNETs) of the central nervous system (CNS) are poorly understood childbood neoplasms, and medulloblastomas are the most common pediatric PNETs. Neoplastic cells in medulloblastomas and other PNETs resemble progenitor cells of the developing central nervous system, but they also may exhibit the molecular phenotype of immature neurons or glia. As neurotrophins play a role in regulating differentiation, proliferation, and cell death in the normal developing central nervous system, and recent evidence suggests that neurotrophins may influence the behavior of medullablostomas, we studied 29 PNET biopsy samples (27 of which were posterior fossa medulloblastomas) by immunobistochemistry using antibodies specific for each of the major high affinity neurotrophin receptor proteins, ie, TrkA, TrkB, and TrkC. A subset of these tumors also was examined by Western blot. Immunoreactive TrkA, TrkB, and TrkC were observed in neoplastic cells in 8 (27%), 18 (62%), and 14 (48%) of these PNETs, respectively. Additional immunobistochemical studies of a subset of these PNETs using antibodies to neurotrophins that primarily activate TrkB and TrkC, ie, brainderived neurotrophic factor, neurotrophin-3, and neurotrophin-4/5, showed that immunoreactive brain-derived neurotrophic factor, neurotrophin-3, and neurotrophin-4/5 were detected in 22, 9, and 19% of these PNET biopsies, respectively. Finally, 19 pediatric brain tumors other than these PNETs also were studied here, and they expressed these neurotrophins and their receptors to a variable extent. The demonstration here that neurotrophins and their cognate receptor proteins are expressed in PNETs as well as in other pediatric brain tumors may imply that signal transduction pathways mediated by neurotrophins and/or their receptors influence the induction or progression of these common childbood neoplasms. (Am J Pathol 1996, 148:929-940)

Primitive neuroectodermal tumors (PNETs) of the pediatric central nervous system (CNS) are composed of morphologically undifferentiated tumor cells that resemble neuroectodermal progenitor cells of the developing CNS.<sup>1–4</sup> Posterior fossa medulloblastomas (MBs) are the most common PNETs, but pineoblastoma, retinoblastoma, cerebral neuroblastoma, and olfactory neuroblastoma also are included in this group of neoplasms.<sup>1–4</sup> Although morphologically undifferentiated in most cases,<sup>1–13</sup> PNETs contain populations of neoplastic cells that express markers

Supported by the National Cancer Institute (CA-36245–13), the National Science Foundation (IBN-9120836), and the Paralyzed Veterans of America Spinal Cord Research Foundation.

Accepted for publication November 24, 1995

Address reprint requests to Dr. J. Q. Trojanowski, Department of Pathology and Laboratory Medicine, University of Pennsylvania School of Medicine, HUP/Maloney Building, Room A009, Philadelphia, PA, 19104-4283.

of CNS progenitor cells or markers of neurons, glia, and/or neuroendocrine cells.5-9,11-18 Although the biological significance of neuronal or glial differentiation in MBs and related PNETs is not fully understood, the clinical behavior of PNETs has been shown to correlate with morphological evidence of neuronal versus glial differentiation<sup>19,20</sup> and with the expression of molecular markers of neurons and/or glia.<sup>21</sup> However, the expression of markers of neuronal or glial differentiation in PNETs may be surrogates for the activation of signal transduction pathways by one or more neurotrophic factors that influence the level of neural differentiation and the behavior of PNETs. Indeed, several neurotrophins and their cognate receptors have been detected in PNETs.22-25

Neurotrophins are a family of related trophic factors with pleiotrophic effects on CNS cells (for recent reviews and additional citations, see Refs. 26-31). The classic neurotrophin is nerve growth factor (NGF), but several other related neurotrophins have been cloned and sequenced. These include brainderived neurotrophic factor (BDNF), NT3, NT4/5, and NT6.26-31 Although neurotrophins bind to the low affinity NGF receptor (p75LNGFR), it is not clear what role p75LNGFR plays in neurotrophin-mediated signal transduction cascades.<sup>27</sup> However, NGF may promote the survival of normal and neoplastic neurons by binding to p75LNGFR and blocking apoptosis.<sup>27,32</sup> In contrast, the better understood functions of neurotrophins appear to be mediated by one or more members of a family of high affinity neurotrophin receptor tyrosine kinases homologous with a previously described oncogene called tropomyosin receptor kinase, or Trk.<sup>26-30</sup> Currently, three major classes of high affinity neurotrophin receptors are recognized, ie, Trk (also known as TrkA), TrkB, and TrkC. However, several alternatively spliced forms of these receptor proteins exist, and the functional role of these variants is under intense investigation. Each neurotrophin binds preferentially to a given Trk receptor to initiate signal transduction.<sup>26-30</sup> For example, NGF binds to TrkA (to promote the differentiation, survival, or proliferation of sensory dorsal root ganglion neurons, neuroepithelial stem cells, etc), whereas BDNF binds to TrkB (to promote the differentiation, survival, or proliferation of motor and sensory neurons, cerebellar granule cells, sensory ganglion precursor cells, etc), and NT3 binds preferentially to TrkC (to promote the differentiation, survival, or proliferation of sensory and motor neurons, cerebellar granule cells, peripheral nervous system precursors, etc). The biological effects of NT4/5 and NT6 are not as well delineated at this time, but NT4/5 binds to both TrkA and TrkB.  $^{\rm 31,33}$ 

The binding of neurotrophins to their cognate receptors has pleiotrophic effects on CNS cells that are just beginning to be clarified.<sup>26–30</sup> For example, normal developing granule cells sequentially respond to BDNF followed by NT3 to promote lineage commitment (BDNF) and the subsequent maturation (NT3) of these cerebellar neurons, respectively.<sup>34</sup> The expression of multiple neurotrophins and neurotrophin receptors by immature and adult neurons suggests that neurons may respond to one or more neurotrophins through paracrine or autocrine loops.<sup>28,35</sup> Furthermore, neurotrophins may induce differentiation or regulate cell death or apoptosis in neural and non-neural tumors.<sup>26,27,32</sup>

The precise contribution of neurotrophins to the induction and progression of MBs and related CNS PNETs is uncertain, but neurotrophins might play a role in these events as neurotrophins regulate the proliferation, differentiation, and programmed cell death (apoptosis) of neuroectodermal cells committed to the neuronal lineage, and the aberrant regulation of these important developmental processes may be a central event in the pathogenesis of these tumors.<sup>26-30,36</sup> Indeed, a recent paper demonstrated that both NT3 mRNA and TrkC mRNA were expressed in MBs and that the levels of TrkC mRNA were linked to a more favorable outcome.<sup>25</sup> Thus, to explore further the potential role of neurotrophins and their cognate receptors in the biology of PNETs at the protein level, we probed 29 pediatric PNETs (including 27 MBs) of the CNS using antibodies to TrkA, TrkB, TrkC, p75LNGFR, BDNF, NT3, and NT4/5.

## Materials and Methods

## Tissue Samples

Forty-eight children with CNS tumors were included in this study. Although the focus of this study was MBs and related PNETs, other pediatric brain tumors also were examined here for comparison with the PNETs (see Tables 1 and 2). The samples included 27 classic MBs and 2 other CNS PNETs (Table 1) in addition to 4 gangliogliomas, 11 glial tumors, and 4 other brain tumors (Table 2). All patients were treated at the Children's Hospital of Philadelphia between 1989 and 1994. Fresh biopsy samples obtained at the time of surgery were fixed with 70% ethanol containing 150 mmol/L NaCl for 24 to 36 hours and then embedded in paraffin as described.<sup>16,17</sup> In addition, adjacent tissue samples

Case	Age (years)	Sex	Differen- tiation	Material	TrkAex		TrkAin		TrkBex		TrkBin		TrkBTr	TrkCex	TrkCin	PanTrk					
					254–3	out	256-3	in	201–3	out	306-1	in	271-1	out	in	MCtrk	Etrk16	BDNF	NT3	NT4/5	LNGFR
1	1	F	N and G	Р	-	_	+++	-	+++	+/-	_	-	+++	_	-	+++	+++	-	_	_	-
2	7	М	N and G	Р	++	++	++	-	++	++	+/-	-	++	++	++	-	-	++	++	+	+
				F	+ +	+	++	ND	++	+	ND	ND	++	+	ND	-	ND	+	ND	+	ND
3	6	м	N and G	Р	-	-	+	-	-		-	-	-	-	-	-	-	-	-	_	
				F	+/-	ND	++	ND	++	ND	ND	ND	+/-	++	ND	++	ND	++	ND	++	ND
4	2	м	N and G	Р	-	-	+	_	-	-	-	-	-	+/-		-	-	-	-		~
				F	+/-	ND	-	ND	+/-	ND	ND	ND	+	ND	ND	+/	ND	ND	ND	ND	ND
5	7	м	N	Р	+	+	+	+	+++		-		-	-	-	_	-	-	-		ND
6	9	м	N and G	Р	++		++	-	++	-	ND	_	-	+	-	-	-	-	_	-	-
7	8	М	N	P	-	_	-	-	+	_	-	_		+	-	-	-			-	-
8	7	м	N and G	Р	-	_	-	_	+			-	-	+	-	-	-	-	-	-	-
9	12	м	N and G	Р	++	-	-	-	+++	_	-		-	-	-	-		-	-	-	+ + +
10	16	F	G	P	-	-	+/-		_		-	_	-	++		+/-	-	+/-	-	+	-
11	14	F	Ň	Р	_	_	+/-	-	+	-		+	-	-	-	_	-		_	-	-
12	6	F	N	P	_	_	-	_	+++	_	_	_	_	-	-	-	-	_	-	-	-
	-			F	_	ND	_	ND	+/-	ND	ND	ND	_	ND	ND		ND	ND	_	ND	ND
13	1	м	N and G	P	_	_	-		_	_	_	_	_	+++	_	-		+/-	_		-
14	6	м	N	P	-	-	_	_	_	_	-	_	_	++	_	_	ND	+/-	_	_	_
15	4	F	N and G	P	_	-	_	_	_	_	_	ND	-	_	_	_	_	++	-	_	-
16	9	M		P	+/-	+/-	+/	_	+	+	ND	_	+/-	+++		ND	ND	++	_	+++	ND
17	8	м	N and G	P	_	_	_	_	_	_	_	_	_	_	_	_	ND	_	_	_	+/-
18	10	F	N	P	_	+	+/-	+	+/-		-	_	_	++	-	_	ND	+/-	_	_	_
19	1	M	N and G	P	_	-	_	_	_	_	_	_	-	_	_		ND	_		_	+/-
20	3	F	N and G	Р	-	++	_	_	++	-	_		_	++	_	_	ND	_	+	_	_
21	5	F	N and G	F	_	ND	-	ND	++	ND	ND	ND	_	+	ND	-	ND	ND	ND	_	ND
22*	3	F	E	F		ND	_	ND	++	ND	ND	ND	++	ND	ND	+/-	ND	ND	ND	ND	ND
23	4	M	Ň	F	_	ND	_	ND	++	ND	ND	ND	_	_	ND		ND	_	ND	_	ND
24**	5	F	G	F	_	ND	_	ND	+/-	ND	ND	ND	+/-	_	ND	_	ND	+	ND	_	ND
25	9	M	N and G	F	_	ND	-	ND	_	ND	ND	ND	_		ND	_	ND	_	ND	ND	ND
26	10	M	N	F	_	ND	_	ND	+/-	ND	ND	ND	_	_	ND	_	ND	+	ND	-	ND
27	8	M	N and G	F	++	ND	++	ND	+/-	ND	ND	ND	++	++	ND	++	ND	_	ND	++	ND
28	12	F	N	F		_	+/	ND	+	++	ND	ND	+/-	ND	ND	_	ND	ND	ND	_	ND
29	8 month	F	N and G	F	+/-	+	· /	++	++	_	-	ND		++	_	ND	ND	-	ND	++	ND
_0	2			•		·															

Table 1. Immunohistochemical Staining of 29 PNETs Using Antibodies to Neurotrophins and Their Receptors

F, female; M, male; ND, not done.

Immunoperoxidase staining results from the 29 PNETs examined here using antibodies to neutrophins and their receptor proteins. This summary includes immunoperoxidase data on frozen and/or paraffin samples of these tumors. Also listed here are the age and sex of the patients. All the tumors were posterior fossa MBs, except for one temporal (22\*) and one frontal (24\*\*) lobe PNET. The scoring for each antibody reflects the approximate area (as a percentage) of each tumor sample that contained positively labeled tumor cells according to the following scoring system: + = <5%, ++ = 5-50%, +++ = 50-100%. Some tumors were negative (-) or showed equivocal (+/-) staining. The presence or absence of neuronal (N), glial (G), and/or ependymal (E) differentiation by morphological and/or immunohistochemical criteria in each of these PNETs is shown in column 4. The 6th column indicates which tumors were examined using frozen (F) and/or paraffin (P) samples.

The antibodies used here are listed above each column of results. The antibodies recognize extracellular (ex) or intracellular (in) domains of TrkA (TrkAex and TrkAin, respectively), TrkB (TrkBex and TrkBin, respectively) or TrkC (TrkCex and TrkCin, respectively) or truncated TrkB (TrkBTr). The code names of the antibodies are listed below each of these headings as follows: Antibodies 254-3 (also known as anti-TrkA<sub>in(SB)</sub>) and TrkA<sub>out</sub> (designated "out" in the Table) to the extracellular domain of TrkA; Antibodies 201-3 (also called anti-TrkB<sub>23-26</sub>) and TrkA<sub>in(SB)</sub>) and TrkA<sub>in</sub> (designated "in" in the table) to the intracellular domain of TrkB; Antibodies 201-3 (also called anti-TrkB<sub>23-26</sub>) and TrkB<sub>out</sub> (designated "in" in the table) to the extracellular domain of TrkB; Antibodies 201-3 (also called anti-TrkB<sub>23-26</sub>) and TrkB<sub>out</sub> (designated "in" in the table) to the extracellular domain of TrkB; Antibodies 206-1 (also called anti-TrkB<sub>606-619</sub>) and TrkB<sub>in</sub> (designated "in" in the table) to the extracellular domain of TrkB; Antibody 271-1 to TrkBTr (ie, TrkB with a truncated intracellular domain); Antibody TrkC<sub>out</sub> (designated "out" in the table) to the extracellular domain of TrkC; Antibody TrkC<sub>in</sub> (designated "in" in the table) to the extracellular domain of TrkC; Antibody TrkC<sub>in</sub> (designated "in" in the table) to the extracellular domain of TrkC; Antibody TrkC<sub>in</sub> (designated "in" in the table) to the extracellular domain of TrkC; Antibody TrkC<sub>in</sub> (designated "in" in the table) to the extracellular domain of TrkC; Antibody TrkC<sub>in</sub> (designated "in" in the table) to the extracellular domain of TrkB; Antibody TrkC<sub>in</sub> (designated "in" in the table) to the extracellular domain of TrkC; Antibody TrkC<sub>in</sub> (designated "in" in the table) to the extracellular domain of TrkC; Antibody TrkC<sub>in</sub> (designated "in" in the table) to the extracellular domain of TrkC, in the table) to the extracellular domain of TrkC, and TrkB, and TrkC (ie, PanTrk antibodies); Antibody BDNF to BDNF; Antibody NT3 to NT3; Antibod

The differences in the results summarized here and in Table 2 using frozen sections versus ethanol fixed paraffin sections probably reflect regional heterogeneity of the tumor cells in the adjacent tumor samples, whereas differences in the results obtained by two different antibodies to the same receptor protein may be ascribed to several different factors including differences in the affinity of the different antibodies and the topography of the epitopes recognized by these antibodies.

from several of the biopsies also were snap-frozen and stored at  $-70^{\circ}$ C until examined as frozen sections.<sup>8,9,16,17</sup> In addition, postmortem CNS tissue samples without any evidence of disease were obtained as positive controls and were processed in the same manner described above. The diagnosis for each brain tumor was determined primarily by morphological criteria<sup>2,4,19</sup> supplemented by data from immunohistochemical studies performed with antibodies to glial fibrillary acidic protein, neurofilament proteins (NFPs), and synaptophysin as described.<sup>7–9,16,17,21</sup>

## Immunohistochemistry and Western Blot Studies

Sections of each of the brain tumors were cut at a nominal thickness of 6  $\mu$ m for immunohistochemistry using both paraffin-embedded and frozen tissues. Frozen sections were also fixed in 70% ethanol for 15 minutes after sectioning. Immunohistochemical staining was performed by the peroxidase antiperoxidase and avidin-biotin complex methods with or without microwave pretreatment as described.<sup>7–9,16,17,21–23,37–39</sup> Although we have

		TrkAex		TrkAin		TrkBex		TrkBin		TrkBtr		TrkCex	TrkCin	PanTrk				
Case	Histology	254–3	out	256–3	in	201-3	out	306-1	in	271-1	272-1	out	in	MCtrk	BDNF	NT-3	NT4/5	LNGFR
30	Ganglioglioma	+	_	+	-	-	+	+/-	-	-		_	+/-	_	+	-	_	++
31	Ganglioglioma	-	-	-	-	+	-	+/-	-	-	-	++	-	-	++	-	-	-
32	Anaplastic Ganglioglioma	-	-	-	-	-	-	+/-	-	-	+/-	-	-	ND	-	-	-	+++
33	Ganglioglioblastoma	++	-	+	-	ND	++	++	-	+	-	++	+	ND	-	-	-	++
34	Astrocytoma	-		-		-	-	-	-	-	-	++	-	-	-	-	-	-
35	Astrocytoma	-	-		-	++	-	+/-	-	-	-	-	+/-	-	+/-	-	-	-
36	Astrocytoma	-	-	-	-	+/-	+	+/-	-	-	-	++	-	ND	++	-	-	-
37	Anaplastic astrocytoma		-	-		-	ND	-	-	-	-	++	+/-	ND	++	-	-	-
38	Glioblastoma	-	-	+		+++	++	+/-	-	-	-	+/-	+++	-	-	+	-	++
39	Glioblastoma	+	++	+/-	++	++	++		-	-	-	+ + +		+	-	-	-	
40	Glioblastoma	-	+	-	-	+/-	++	-	-	+/-	-	-	-	-	++	+?	+	+
41	Oligodendroglioma	-	++	++	-	++	+	++	++?	++	-	++	-	-	+	-	-	++
42	Ependymoma	-	-	ND		-	+++	-	-	++	-	+ + +	-	-	-	-	-	+ + +
43	Anaplastic ependymoma	-	-	-	-	-	-	-	-		-	++	-	-	-	-	-	-
44	Oligo-astrocytoma	-	-	+/	-	-	+	-	-	-	-	++	-	-	-	-	-	
45	Meningioma	-	-	-	-	+/-	ND	-	-	-	-	-	-	-	-	-	-	-
46	Choroid plexus papilloma	-	-	-	-	+	+	-	-	+	-	+++	-	-	+	-	-	-
47	Atypical teratoid/ rhabdoid tumor	ND	-	-	-	+++	++	+/-	-	-	-	-	-	ND	+/-	++	+	-
48	Atypical teratoid/ rhabdoid tumor	-	-	-	-	+++	++?	+/-	-	-	-	++	+/-	ND	-	-	-	++

 
 Table 2.
 Immunobistochemical Staining of 19 Brain Tumors other than PNETs Using Antibodies to Neurotrophins and Their Receptors

ND, not done.

Immunoperoxidase staining results of 19 pediatric brain tumors other than PNETs using antibodies to neurotrophins and their receptors. This table summarizes the immunoperoxidase studies conducted on paraffin samples of 19 different brain tumors other than PNETs. Positivity is scored as in Table 1, ie, - = negative; +/- = equivocal; + = <5%, ++ = 5-50%, ++ = 50-100%.

The antibody TrkC<sub>out</sub> (designated "in" in the table) to the extracellular domain of TrkB; Antibodies 201-3 (also called anti-TrkB<sub>in</sub>) and TrkB<sub>in</sub> (designated "in" in the table) to the extracellular domain of TrkB; Antibody 271-1 to TrkBTr (ie, TrkB with a truncated intracellular domain); Antibody TrkC<sub>out</sub> (designated "out" in the table) to the extracellular domain of TrkC; Antibody BDNF to BDNF; Antibody NT4/5 to NT4/5; and LNGFR to p75LNGFR.

noted minor differences in the results obtained by the peroxidase anti-peroxidase and avidin-biotin complex methods, we have found that the immunoreactivity of a wider variety of different polypeptides is better preserved in ethanol-fixed versus aldehydefixed paraffin-embedded tissue and that microwave pretreatment is not generally required for the detection of most proteins in ethanol-fixed tissues.<sup>39</sup> Furthermore, most antigens are detected equally well in frozen and ethanol-fixed paraffin sections. Western blot studies were performed on frozen tissue samples, cultured cells, and recombinant proteins as described.<sup>40-42</sup> To probe tumors by Western blot, the samples were homogenized in Laemmli sample buffer, boiled for 10 minutes, and centrifuged at 100,000  $\times$  g, and approximately 25  $\mu$ g of soluble tissue extract were loaded in separate lanes for analysis by 7.5% sodium dodecyl sulfate (SDS)-polyacrylamide gel electrophoresis. Nitrocellulose replicas of these gels were prepared for Western blot study, and antibody-labeled protein bands were visualized by chemiluminescence (DuPont, Wilmington, DE) as described.40

#### Antibodies

Several different previously characterized monoclonal antibodies (MAbs) and polyclonal antibodies to individual neurotrophin receptors (ie, TrkA, TrkB, and TrkC) as well as antibodies to each of three different neurotrophins (ie, BDNF, NT3, and NT4/5) were used in this study.40-50 The immunogens used to generate, screen, and characterize these antibodies included synthetic peptides as well as recombinant full-length, truncated or fusion proteins, and the essential features of these antibodies (including the ability of these antibodies to detect their cognate antigens by immunochemical and immunohistochemical methods) have been documented extensively in several recent publications.40-50 These antibodies are listed in Tables 1 and 2, and representative Western blot data on several of these antibodies are illustrated in Figures 1 to 3. Finally, absorption control experiments for the immunohistochemical studies were performed on selected antibodies using recombinant proteins or peptides as described.40-50

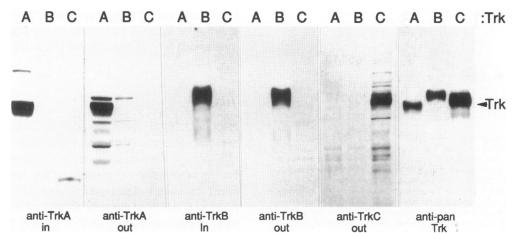

Figure 1. Specificity of antibodies for different Trk receptor proteins. Different anti-Trk receptor antibodies (identified below each panel) were used to generate the Western blots shown here. Approximately 40 ng of Trk proteins (lane A, human TrkA; lane B, mouse TrkB; and lane C, rat TrkC) expressed in Sf9 cells were electrophoresed in 7.5% SDS-polyacrylamide gels, transferred, and probed with each Trk antibody as described in the text. Note that none of the ant-Trk antibodies, except the anti-pan Trk antibody, cross-react with other Trk receptor proteins.

Several other well characterized antibodies also were used in the immunohistochemical analysis of the tumors studied here. These antibodies included 1) Me20.4, a mouse MAb to p75NGFR,<sup>51</sup> which was purchased from the American Type Culture Collection (Rockville, MD); 2) 2.2B10, a rat anti-glial-fibrillary-acidic-protein MAb<sup>52</sup>; 3) NF-L, a rabbit antibody to the low molecular weight (NF-L) NFP<sup>53</sup>; 4) HO14, a rat MAb to a phosphorylated form of the middle molecular weight (NF-M) NFP<sup>54</sup>; 5) RMdO9, a mouse MAb to a nonphosphorylated form of NF-M and the high molecular weight (NF-H) NFP<sup>53–55</sup>; 6) RMO24, a mouse MAb to a phosphorylated form of NF-H<sup>54</sup>; 7) SY38, a mouse MAb to synaptophysin (Boehringer-Mannheim, Indianapolis, IN)56; and 8) MIB-1, a mouse MAb to Ki-67, which is expressed throughout all phases of the cell cycle, but not in Go (Dako Corp., Carpinteria, CA).<sup>57</sup> All of these antibodies also have been used in previous immunochemical and immunohistochemical studies of normal and neoplastic human CNS tissue samples and/or cell lines.<sup>7–9,16,17,21–23,37–39</sup>

#### Results

#### TrkA

Positive staining for TrkA was observed in neoplastic cells in 8 of the 29 PNET cases (27%) studied here using several different antibodies to this neurotrophin receptor (Table 1). Labeled tumor cells were distributed over regions that represented approximately <5% to >50% of the total area of a given MB or other PNET. Positive staining was punctate or finely granular, and TrkA-positive tumor cells and tumor neuropil (ie, processes not contiguous with a

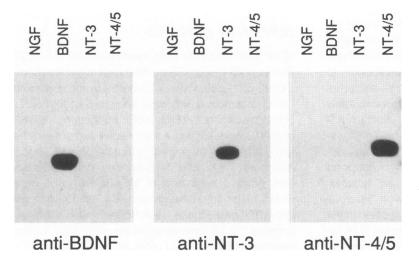

Figure 2. Specificity of antibodies to BDNF, NT3, and NT4/5. Antibodies to BDNF, NT3, and NT4/5 (identified below each panel) were used to generate the Western blots shown here. Approximately 100 µg of each neurotrophin (kindly donated by Genentech, South San Francisco, CA) shown in the figure were electrophoresed in 15% SDS-polyacrylamide gels, transferred, and probed with each antibody as described in the text. Note that each of the antibodies is specific for a given neurotrophin.

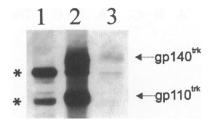

Figure 3. Immunoblots produced with the 254–3 antibody to TrkA. The samples loaded in each lane are as follows: lane 1, wild-type NIH3T3 cell line, which does not express TrkA protein to show nonspecific low molecular weight bands; lane 2, NIH3T3 cell line transfected with rat TrkA; lane 3, tumor biopsy sample from case 29. Note that the transfected NIH3T3TrkA cell shows both 140-kd and 110-kd Trk bands and that the tumor sample demonstrates the 140-kd Trk band. Finally, although 254–3 detects some nonspecific bands in the wild-type NIH3T3 cells, these nonspecific bands are not present in the tumor biopsy sample.

tumor cell in the plane of section examined) were seen (see Figures 4 and 5 for representative examples). Many of these regions also were positive for synaptophysin, but NFP-positive tumor cells did not often occur in these same regions (data not shown). The Ki-67 labeling index of these TrkA-positive areas was usually <1%, and TrkA was not observed commonly in areas with a high (>30%) Ki-67 labeling index (data not shown). In control studies performed with one of the antisera to the intracellular domain of TrkA (ie, the antiserum known as 256-3 or anti-TrkA<sub>in(SB)</sub>), positive TrkA staining was completely eliminated by absorption with purified full-length TrkA derived from Escherichia coli (data not shown). Finally, immunoreactive TrkA also was detected in neoplastic cells in 2 of 4 gangliogliomas and in 3 of 11 glial tumors (Table 2).

## TrkB

Tumor cells immunolabeled with the TrkB antibodies were observed in 18 of 29 PNETs (62%; Table 1). The TrkB staining also was finely granular and was observed in tumor cells located in approximately the same regions as the TrkA-positive PNET cells (see Figures 4 and 5 for representative examples). Positive staining for TrkB using one of the antibodies to the extracellular domain of TrkB (ie, the antiserum known as 201-3 or anti-TrkB<sub>23-36</sub>) was completely absorbed by the peptide immunogen used to produce this antibody (data not shown). The TrkB-positive areas were somewhat larger than the TrkA-positive areas, but both of these areas overlapped extensively with one another and with the synaptophysin-positive areas (data not shown), whereas NFP-positive tumor cells were not often located in the TrkB-positive areas. The Ki-67 labeling index of tumor cells in the TrkB-positive areas also was low (<1%) like the TrkA-positive areas. Finally, positive staining for TrkB also was seen in 4 of 4 gangliogliomas and in 8 of 11 glial tumors (Table 2).

## TrkC

Neoplastic PNET cells stained for TrkC were observed in 14 of the 29 PNETs (48%; Table 1), and this staining was densely granular (see Figures 4 and 5 for representative examples). The TrkC-positive PNET cells were distributed throughout the tumors (ie, over 5 to 50% of the area of a given PNET) as well as in clusters, and nearly all TrkC-positive tumor cells were seen in regions with a high Ki-67 labeling index. Furthermore, the TrkC-positive area did not overlap extensively with the synaptophysin-, TrkA-, and TrkBpositive area of these PNETs, but NFP-positive tumor cells were abundant in the TrkC-positive regions. Finally, several other different types of pediatric brain tumors also contained TrkC-positive tumor cells (Table 2).

# p75LNGFR

As described earlier,<sup>23</sup> the expression of p75LNGFR is not common in PNETs, and immunoreactive p75LNGFR was observed in only 2 of the 18 PNET samples (11%), but p75LNGFR immunoreactivity was seen in 42% of the other brain tumors examined here (Tables 1 and 2). Notably, the distribution of tumor cells in PNETs with p75LNGFR immunoreactivity did not co-localize with the staining pattern of any of the neurotrophins (see below) or with the cells that were positive for TrkA, TrkB, and TrkC (data not shown).

# BDNF, NT3, and NT4/5

BDNF-positive tumor cells were observed in 6 of 27 PNETs (22%), and NT3-positive cells were less common (2 of 21 cases, or 9%), whereas tumor cells with immunoreactive NT4/5 were seen in 5 of 27 PNETs (19%) studied here (Figure 5F). Furthermore, BDNF and NT3 were expressed by neoplastic cells in the same regions of these PNETs that harbored the most abundant TrkA- and TrkB-positive cells, whereas TrkC-positive cells and NT4/5-positive cells were widely distributed throughout these PNETs (data not shown). Finally, these neurotrophins also were expressed to a variable extent in the other brain tumors examined in this study (Table 2).

## Western Blot Studies

Western blot studies to verify the specificity of the antibodies to the neurotrophins and neurotrophin receptors studied here (see Figures 1 and 2 for representative data) were complemented by performing similar studies on adjacent portions of selected PNET samples from which residual unfixed frozen tissue was available. In Western blots performed using TrkA<sub>254-3</sub>, two TrkA-positive bands (p140 and p110) were observed in extracts of the NIH3T3 cells transfected to express full-length TrkA (Figure 3). Similar studies were performed on extracts of 4 frozen PNET samples, and one of the 4 cases showed gp140<sup>Trk A</sup> (Figure 3) identified by two of the anti-TrkA antisera (ie, the antibodies known as 254-3 or antiTrkAout(SB) and 256-3 or anti-TrkAin(SB). Notably, this PNET also contained TrkA-positive tumor cells by immunohistochemistry. The limited availability of unfixed frozen PNET biopsy samples precluded more extensive studies of the other three PNETs by Western blot.

## Discussion

The sequence of events leading to the induction and progression of MBs and related PNETs in the postnatal brain of children remains to be elucidated, but recent insights into the basic cell biology of these tumors are consistent with the notion that they may result in part from a disruption of normal developmental programs that regulate the proliferation, differentiation, and apoptotic death of residual neuroectodermal progenitor cells in the immature brain.36,38 Although the clonal expansion of increasingly malignant tumor cells in nascent MBs and PNETs undoubtedly results from the accumulation of genetic lesions, the failure of residual neuroectodermal cells to differentiate or undergo apoptosis in the postnatal brain could provide the cellular substrate for these genetic lesions. Given the central role that neurotrophins are thought to play in regulating cell proliferation, cell differentiation, and cell death in the developing CNS.<sup>26-30,32</sup> it is plausible to hypothesize that neurotrophins could play a contributory role in the pathogenesis of MBs and PNETs.

This hypothesis is supported by recent evidence that mRNAs encoding neurotrophins and their cognate receptors are found in biopsy samples of MBs.<sup>25</sup> Nonetheless, although the detection of mRNA encoding a given polypeptide is suggestive of the expression of the corresponding translation product, the importance of the present study is that it directly demonstrates the presence of several different neurotrophins and neurotrophin receptor proteins in MBs and related PNETs. Thus, it is possible that normal or aberrant neurotrophin-mediated signaling mechanisms may be activated in PNETs and that the activation of these neurotrophin receptors may influence the clinical behavior of these pediatric brain tumors. Indeed, although our data are preliminary, they suggest that the Trk expression may correlate with neuronal differentiation in PNETs as defined by immunohistochemistry using antibodies to neuron-specific proteins such as NFPs. Furthermore, neurotrophin receptors may be aberrantly expressed in MBs as TrkA was detected in a few MBs here, but TrkA mRNA and protein are not found in the normal developing or adult cerebellum where MBs arise.<sup>26,28,40</sup> Thus, we speculate that one or more neurotrophins may influence processes such as proliferation, differentiation, and/or cell death in PNETs through normal or aberrant signal transduction pathways that involve one or more neurotrophins and/or their cognate receptors. For example, our data suggest that the presence of a given neurotrophin and its cognate receptor in specific regions of tumors could be functionally significant and modulate the differentiation or proliferation rate of tumor cells in these regions in a meaningful way. However, additional double-labeling studies are needed to address this issue in more detail. Although we have conducted less extensive analyses of several different types of primary pediatric brain tumors other than PNETs in the present study, nonetheless, our preliminary data on this series of CNS neoplasms suggest that similar speculations also may apply to at least a subset (eg, astrocytomas and other gliomas) of this group of neoplasms.

Although MBs are prototypical PNETs that make up approximately 20% of all brain tumors in children, 1-3,21 advances in conventional therapy after tumor resection have resulted in modest improvements in the treatment of PNETs, which remain one of the most malignant brain tumors in childhood. 1-3,10,19-21,58,59 Despite evidence suggesting a correlation between the presence or absence of neuronal and/or glial differentiation in PNETs and survival.<sup>19-21</sup> the ability of neoplastic cells in PNETs to undergo differentiation may be a surrogate marker for the activation of neurotrophins or other trophic factors in these tumors, and it remains to be determined whether differentiation or the expression of one or more neurotrophins and their cognate receptors will predict a favorable prognosis in PNETs. However, antibody probes to study the expression of trophic factors and their receptor proteins have become available only recently, and very little information is available on this aspect of the

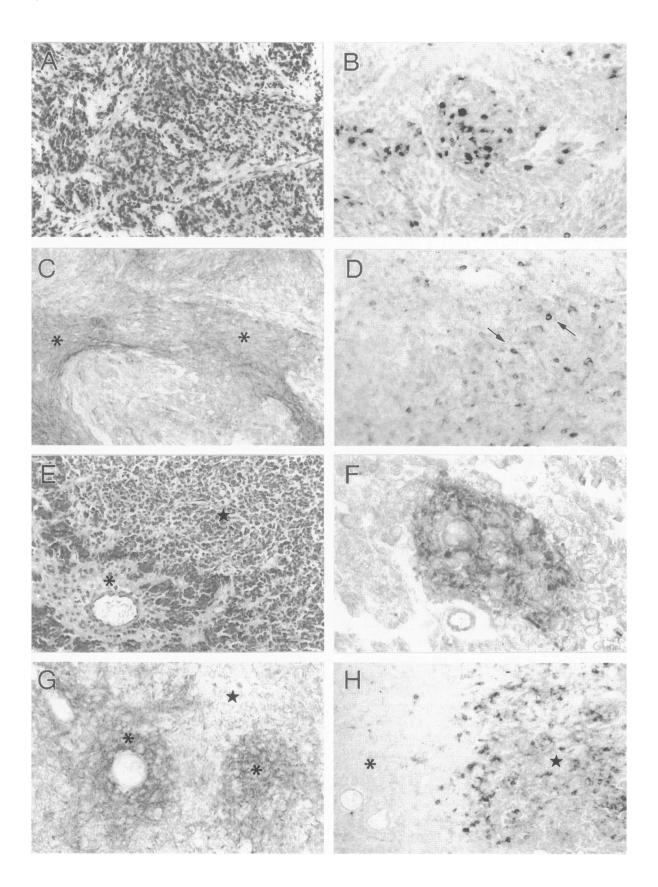

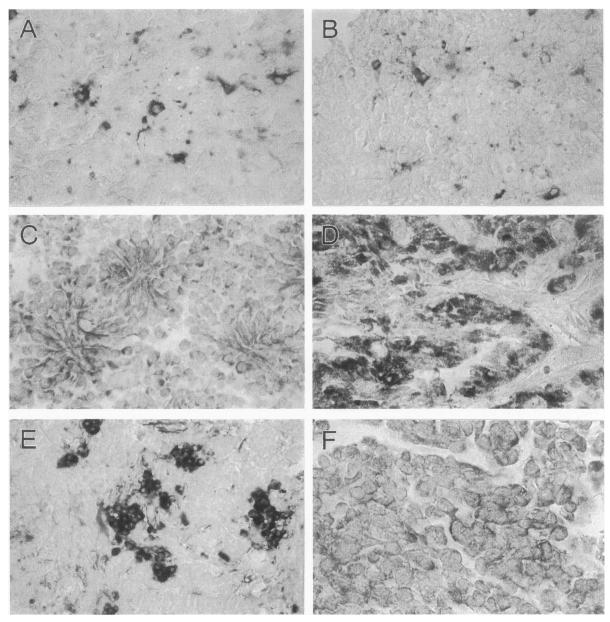

Figure 5. Immunostaining of four different MBs (cases 2, 12, 16, and 18 in Table 1) using different anti-Trk and anti-neurotrophin antibodies. A and B: Small numbers of tumor cells are stained with both the anti-TrkA-out (A) and the anti-TrkA+in (B) antibodies in the same MB biopsy (case 18). Magnification,  $\times 40$ . C: The 201–3 antibody stains tumor cells forming Homer Wright rosette structures (case 12).  $\times 60$ . D: Most of the tumor cells in this MB (case 1) are labeled with the 271–3 antibody to truncated TrkB.  $\times 40$ . E: The TrkC-out antibody stains a cluster of tumor cells in this MB (case 2).  $\times 60$ . F: The anti-NT4/5 antibody bomogeneously stains tumor cells in this MB (case 16).  $\times 60$ .

biology of MBs and PNETs at this time.<sup>22-25</sup> Furthermore, only a few preliminary studies of the mechanisms whereby neurotrophins might influence the biology of MBs and PNETs have appeared,<sup>23,24,60</sup> and it is not yet clear which neurotrophins might play a key role in regulating the proliferation, differentiation, and cell death of these tumors.<sup>35,61</sup> However, in view of the growing evidence that the levels of Trk A

Figure 4. Trk immunostaining in two different MBs (cases 7 and 20 in Table 1). A to D: Case 20. E to H: Case 7. A: Histology shows typical MB. H&E; magnification,  $\times 20$ . B: A small number of tumor cells (less than 5%) are stained with the Trk A-out antibody.  $\times 30$ . C: The 201–3 antibody against the extracellular domain of TrkB shows neuropil staining.  $\times 20$ . D: The TrkC-out antibody stains cell bodies (upper arrow on the right) as well as processes in the neuropil of this MB (lower arrow on the left).  $\times 30$ . E: H&E staining demonstrates two different patterns of tumor growth within this specimen, ie, a perivascular growth pattern (asterisk) and a sheet of undifferentiated tumor cells (star).  $\times 20$ . F: The 254–3 antibody primarily stains perivascular tumor cells.  $\times 60$ . G: The 201–3 antibody also primarily stains perivascular tumor cells (asterisk), whereas other tumor cells are negative or variably stained by this antibody (star).  $\times 20$ . H: In contrast to antibodies 254–3 and 201–3, the TrkC-out antibody primarily stains tumor cells (star) outside the region of the perivascular structure (asterisk).  $\times 20$ .

mRNA expressed in neuroblastomas closely correlate with a better prognosis,<sup>62,63</sup> it will be important to investigate further the potential role of neurotrophins and other CNS trophic factors in the induction and progression of CNS PNETs. The increasing availability of antibody probes to detect the expression of CNS trophic factors and their receptor proteins as well as the development of a number of different cell culture and animal model systems for experimental studies of MBs and PNETs<sup>18,36</sup> should accelerate the pace of understanding of these important childhood brain tumors.

## References

- 1. Hart MN, Earle KM: Primitive neuroectodermal tumors of the brain in children. Cancer 1973, 32:890-897
- Rorke LB: The cerebellar medulloblastoma and its relationship to primitive neuroectodermal tumors. J Neuropathol Exp Neurol 1983, 42:1–15
- Becker LE, Hinton D: Primitive neuroectodermal tumors of the central nervous system. Hum Pathol 1983, 14: 538–550
- Rorke LB, Gilles FH, Davis RL, Becker LE: Revision of the World Heath Organization classification of brain tumors for childhood brain tumors. 1985, 56:1869– 1886
- Mannoji H, Takeshita I, Fukui M Ohta M, Kitamura K: Glial fibrillary acidic protein in medulloblastoma. Acta Neuropathol 1981, 55:63–69
- Kumanishi T, Washiyama K, Watabe K, Sekiguchi K: Glial fibrillary acidic protein in medulloblastoma. Acta Neuropathol 1985, 67:1–5
- Tremblay GF, Lee VM-Y, Trojanowski JQ: Expression of vimentin, glial filament, and neurofilament in primitive childhood brain tumors: a comparative immunoblot and immunoperoxidase study. Acta Neuropathol 1985, 68:239–244
- Molenaar WM, Jansson DS, Gould VE, Rorke LB, Franke WW, Lee VM-Y, Packer RJ, Trojanowski JQ: Molecular markers of primitive neuroectodermal tumors and other pediatric central nervous system tumors: monoclonal antibodies to neuronal and glial antigens distinguish subsets of primitive neuroectodermal tumors. Lab Invest 1989, 61:635–643
- Gould VE, Jansson DS, Molenaar WM, Rorke LB, Trojanowski JQ, Lee VM-Y, Packer RJ, Franke WW: Primitive neuroectodermal tumors of the central nervous system: patterns of expression of neuroendocrine markers and all classes of intermediate filament proteins. Lab Invest 1990, 62:498–509
- Russell DS, Rubinstein LJ: Pathology of Tumors of the Nervous System. Baltimore, Williams and Wilkins, 1989, pp 68–73
- Katsetos CD, Liu HM, Zacks SI: Immunohistochemical and ultrastructural observations on Homer Wright (neu-

roblastic) rosettes and the "pale islands" of human cerebellar medulloblastomas. Hum Pathol 1988, 19: 1219–1227

- Katsetos CD, Herman MM, Frankfurter A, Gass P, Collins VP, Walker CC, Rosenberg S, Barnard RO, Rubinstein LJ: Cerebellar desmoplastic medulloblastomas. Arch Pathol Lab Med 1989, 113:1019–1029
- Burger PC, Graham FC, Bliesle A, Kleihues: Differentiation in the medulloblastoma. Acta Neuropathol 1987, 73:115–123
- Schwechheimer K, Wiedenmann B, Franke WW: Synaptophysin: a reliable marker for medulloblastoma. Virchows Arch A 1987, 411:53–59
- Miller DC, Koslow M, Budzilovich GN, Burstein DE: Synaptophysin: a sensitive and specific marker for ganglion cells in central nervous system neoplasms. Hum Pathol 1990, 21:271–276
- Tohyama T, Lee VM-Y, Rorke LB, Marvin M, McKay RDG, Trojanowski JQ: Nestin expression in embryonic human neuroepithelium and in human neuroepithelial tumor cells. Lab Invest 1992, 66:303–313
- Tohyama T, Lee VM-Y, Trojanowski JQ: Co-expression of low molecular weight neurofilament protein and glial fibrillary acidic protein in established human glioma cell lines. Am J Pathol 1993, 142:883–892
- Trojanowski JQ, Tohyama T, Lee VM-Y: Medulloblastomas and related primitive neuroectodermal brain tumors of childhood recapitulate molecular milestones in the maturation of neuroblasts. Mol Chem Neuropathol 1992, 17:121–135
- Packer RJ, Sutton LN, Rorke LB, Littman PA, Sposto R, Rosenstock JG, Bruce DA, Shut L: Prognostic importance of cellular differentiation in medulloblastoma of childhood. J Neurosurg 1984, 61:296–301
- Caputy A, McCullough DC, Manz HJ, Patterson K, Hammock MK: A review of factors influencing the prognosis of medulloblastoma: the importance of cell differentiation. J Neurosurg 1987, 66:80–87
- Janss A, Yachnis AT, Silber JH, Trojanowski JQ, Lee VM-Y, Sutton LN, Perilongo G, Rorke LB, Phillips PC: Glial differentiation predicts poor clinical outcome in primitive neuroectodermal brain tumors. Ann Neurol 1996, In press
- Baker DL, Reddy UR, Pleasure S, Hardy M, Williams M, Tartaglione M, Biegel J, Emanuel BS, Presti PL, Kreider B, Trojanowski JQ, Evans A, Roy AR, Venkatakrishnan G, Chen J, Ross A, Pleasure D: Human central nervous system primitive neuroectodermal tumor expressing nerve growth factor receptors: CHP707m. Ann Neurol 1990, 28:136–145
- 23. Baker DL, Molenaar WM, Trojanowski JQ, Evans A, Ross A, Rorke LB, Packer RJ, Lee VM-Y, Pleasure D: Nerve growth factor receptor expression in peripheral and central neuroectodermal tumors, other pediatric brain tumors, and during development of the adrenal gland. Am J Pathol 1991, 139:115–122
- 24. Keles GE, Berger MS, Schofield D, Bothwell M: Nerve growth factor receptor expression in medulloblastomas

and the potential role of nerve growth factor as a differentiating agent in medulloblastoma cell lines. Neurosurgery 1993, 32:274–280

- Segal RA, Goumnerova LC, Kwon YK, Stiles CD, Pomeroy SL: Expression of the neurotrophin receptor TrkC is linked to a favorable outcome in medulloblastoma. Proc Natl Acad Sci USA 1994, 91:12867–12871
- 26. Barbacid M: The Trk family of neurotrophin receptors. J Neurobiol 1994, 25:1386-1403
- 27. Chao MV, Hempstead BL: p75 and Trk: a two receptor system. Trends Neurosci 1995, 7:321–326
- Davies AM: The role of neurotrophins in the developing nervous system. J Neurobiol 1994, 25:1334–1348
- 29. Kaplan DR, Stephens RM: Neurotrophin signal transduction by the Trk receptor. J Neurobiol 1994, 25: 1404–1417
- Korsching S: The neurotrophic factor concept: a reexamination. J Neurosci 1993, 13:2739–2748
- Goetz R, Koester R, Winkler C, Raulf F, Lottspeich F, Schartl, Thoenen H: Neurotrophin-6 is a new member of the nerve growth factor family. Nature 1994, 372: 266–269
- Rabizadeh S, Oh J, Zhong L-T, Yang J, Bitler CM, Butcher LL, Bredesen DE: Induction of apoptosis by the low affinity NGF receptor. Science 1993, 261:345– 348
- Berkemeier LR, Winslow JW, Kaplan DR, Nikolics K, Goeddel DV, Rosenthal A: Neurotrophin-5: a novel neurotrophic factor that activates trk and trk B. Neuron 1991, 7:857–866
- Segal RA, Takahashi H, McKay RDG: Changes in neurotrophin responsiveness during the development of cerebellar granule neurons. Neuron 1992, 9:1041– 1052
- 35. Miranda RC, Sohrabji F, Toran-Allerand CD: Neuronal colocalization of mRNAs for neurotrophins and their receptors in the developing central nervous system suggests a potential for autocrine interactions. Proc Natl Acad Sci USA 1993, 90:6439–6443
- Fung K-M, Trojanowski JQ: Animal models of medulloblastomas and related primitive neuroectodermal tumors. J Neuropathol Exp Neurol 1995, 54:285–297
- Yachnis AT, Rorke LB, Lee VM-Y, Trojanowski JQ: Expression of neuronal and glial polypeptides during histogenesis of the human cerebellar cortex including observations on the dentate nucleus. J Comp Neurol 1993, 334:356–369
- Yachnis AT, Rorke LB, Trojanowski JQ: Cerebellar dysplasias in humans: development and possible relationship to glial and primitive neuroectodermal tumors of the cerebellar vermis. J Neuropathol Exp Neurol 1994, 53:61–71
- Yachnis AT, Trojanowski JQ: Studies of childhood brain tumors using immunohistochemistry and microwave technology: methodological considerations. J Neurosci Methods 1994, 55:191–200
- Muragaki Y, Timothy N, Leight S, Hempstead BL, Chao MV, Trojanowski JQ, Lee VM-Y: Expression of Trk re-

ceptors in the developing and adult human central and peripheral nervous system. J Comp Neurol 1995, 357: 618–632

- Allendorfer K, Cabelli RJ, Escandon E, Kaplan DR, Nikolics K, Shatz CJ: Regulation of neurotrophin receptors during the maturation of the mammalian visual system. J Neurosci 1994, 14:1795–1811
- Kaplan DR, Matsumoto K, Lucarelli E, Thiele CJ: Induction of trkB by retinoic acid mediates biologic responsiveness to BDNF and differentiation of human neuroblastoma cells. Neuron 1993, 11:321–331
- Belliveau DJ, Kohn J, Kaplan D, Miller FD: Functional interaction of TRKA and TRKC neurotrophin receptors during development of postnatal sympathetic neurons. Soc Neurosci (Abstr) 1995, 21:1299
- Donovan MJ, Hempstead B, Horvath C, Chao M, Schofield D: Immunohistochemical localization of Trk receptor protein in pediatric small round blue cell tumors. Am J Pathol 1993, 143:1560–1567
- Donovan MJ, Hempstead B, Huber LJ, Kaplan D, Tsoulfas P, Chao M, Parada, L, Schofield D: Identification of the neurotrophin receptors p75 and Trk in a series of Wilms tumors. Am J Pathol 1995, 145:792–801
- 46. Donovan MJ, Miranda RC, Kraemer R, McCaffrey TA, Tessarollo L, Mahadeo D, Setareh S, Kaplan D, B, Tsoulfas P, Parada, L, Toran-Allerand CD, Hajjar DP, Hempstead BL: Neurotrophins and neurotrophin receptors in vascular smooth muscle cells: regulation of expression in response to injury. Am J Pathol 1995, 147:309–324
- Ehlers M, Kaplan DR, Price DL, Koliatsos VE: NGFstimulated retrograde transport of trkA in the mammalian nervous system. J Cell Biol 1995, 130:149–156
- Hoehner JC, Olsen L, Sandstedt B, Kaplan DR, Pahlman S: Association of neurotrophin receptor expression and differentiation in human neuroblastoma. Am J Pathol 1995, 147:1–12
- 49. Molliver DC, Radeke MJ, Feinstein SC, Snider WD: Presence or absence of trkA protein distinguishes subsets of small sensory neurons with unique cytochemical characteristics and dorsal horn projections. J Comp Neurol 1996 (in press)
- Yan Q, Matheson C, Sun J, Radeke MJ, Feinstein SC, Miller JA: Distribution of intracerebral ventricularly administered neurotrophins in rat brain and its correlation with Trk receptor expression. Exp Neurol 1994, 127:23–36
- Ross AH, Grob P, Bothwell M, Elder DE, Ernst CS, Marano N, Ghrist BFD, Slemp CC, Herlyn M, Atkinson B, Koprowski H: Characterization of nerve growth factor receptor in neural crest tumors using monoclonal antibodies. Proc Natl Acad Sci USA 1984, 81:6681–6685
- Lee VM-Y, Page CD, Wu HL, Schlaepfer WW: Monoclonal antibodies to gel-excised glial filament and their reactivities with other intermediate filament proteins. J Neurochem 1984, 42:25–32
- 53. Trojanowski JQ, Kelsten ML, Lee VM-Y: Phosphatedependent and independent neurofilament protein epitopes are expressed throughout the cell cycle in

human medulloblastoma (D283 MED) cells. Am J Pathol 1989, 135:747-758

- 54. Lee VM-Y, Carden MJ, Schlaepfer WW, Trojanowski JQ: Monoclonal antibodies distinguish several differentially phosphorylated states of the two largest rat neurofilament subunits (NF-H and NF-M) and demonstrate their existence in the normal nervous system of adult rats. J Neurosci 1987, 7:3474–3488
- 55. Lee VM-Y, Carden MJ, Trojanowski JQ: Novel monoclonal antibodies provide evidence for the *in situ* existence of a non-phosphorylated form of the largest neurofilament subunit. J Neurosci 1986, 6:850–858
- 56. Wiedenmann B, Franke WW: Identification and localization of synaptophysin, an integral membrane glycoprotein of  $M_r$  38,000 characteristic of presynaptic vesicles. Cell 1985, 41:1017–1028
- Cattoretti G, Becker MHG, Key G, Duchrow M, Schluter C, Galle J, Gerdes J: Monoclonal antibodies against recombinant part of the Ki-67 antigen (MIB 1 and MIB 3) detect proliferating cells in microwave-processed formalin-fixed paraffin sections. J Pathol 1992, 168: 357–363
- Stiller CA, Bunch KJ: Trends in survival for childhood cancer in Britain diagnosed 1971–85. Br J Cancer 1990, 62:806–815
- 59. Packer RJ, Sutton LN, Goldwein JW, Perilongo G,

Bunin G, Ryan J, Cohen BH, D'Angio G, Kramer ED, Zimmerman RA, Rorke LB, Evans AE, Shut L: Improved survival with the use of adjutant chemotherapy in the treatment of medulloblastoma. J Neurosurg 1991, 74: 433–440

- Pleasure S, Reddy RU, Venkatakrishnan G, Roy AK, Chen J, Ross AH, Trojanowski JQ, Pleasure DE, Lee VM-Y: Introduction of nerve growth factor (NGF) receptors into a medulloblastoma cell line results in expression of high- and low-affinity NGF receptors but not NGF-mediated differentiation. Proc Natl Acad Sci USA 1991, 87:8496–8500
- Schiffer D, Cavalla P, Chio A, Giordana MT, Marino S, Mauro A, Migheli A: Tumor cell proliferation and apoptosis in medulloblastoma. Acta Neuropathol 1994, 87: 362–370
- 62. Kogner P, Barbany G, Dominici C, Castello MA, Raschella G, Persson H: Coexpression of messenger RNA for TRK protooncogene and low affinity nerve growth factor receptor in neuroblastoma with favorable prognosis. Cancer Res 1993, 53:2044–2055
- Nakagawara A, Arima-Nakagawara M, Scavarda N, Azar CG, Cantor AB, Brodeur GM: Association between high levels of expression of the Trk gene and favorable outcome in human neuroblastoma. N Engl J Med 1993, 328:847–845