CASE REPORTS

Hyperferritinaemia in the absence of iron overload

J D Arnold, A D Mumford, J O Lindsay, U Hegde, M Hagan, J R Hawkins

Abstract

Background—Serum ferritin is normally a marker of iron overload. Ferritin genes are sited at chromosomes 19 and 11. Regulation of ferritin synthesis involves an interaction between an iron regulatory protein (IRP) and part of the ferritin mRNA designated the iron regulatory element (IRE). A disorder of ferritin synthesis resulting in hyperferritinaemia in the absence of iron overload has been described recently.

Patients and methods—Hyperferritinaemia in the absence of iron overload was detected in a patient who was investigated for possible haemochromatosis. Serum iron, transferrin saturation, and ferritin concentration were studied in 11 members of this patient's family from three generations. Eight members had DNA samples analysed by direct cycle sequencing of the 5' untranslated region of the L ferritin gene.

Results—Six of the family members studied had serum ferritin concentrations greater than 900 μ g/l. However, serum iron and transferrin saturation were normal in these subjects who all had evidence of cataracts. Three affected family members who had genetic studies of the L ferritin gene on chromosome 19 had an A to G point mutation which was not found in unaffected members.

Conclusions—There was complete concordance between a mutated IRE, cataracts, and hyperferritinaemia in three generations of this family. This family study confirms the finding that hereditary hyperferritinaemia in the absence of iron overload is an autosomal dominant inherited disorder.

(Gut 1997; 41: 408-410)

Keywords: ferritin; hyperferritinaemia; hereditary haemochromatosis; cataract; iron overload

The iron storage protein ferritin is synthesised in the liver and different proportions of the component L (19 kDa, light) and H (21 kDa, heavy) subunits give rise to isoferritins with tissue specific distributions.¹ The L ferritin and H ferritin genes are sited at chromosomes 19 and 11, respectively.² Transferrin is the main iron transport protein. Cellular iron homoeostasis is maintained by regulation of ferritin synthesis in coordination with transferrin receptor expression. Ferritin synthesis can also be stimulated as part of an acute phase response by cytokines such as tumour necrosis factor α and interleukin 1α .³

Regulation of ferritin synthesis involves an interaction between an iron binding protein termed the iron regulatory protein (IRP) and the ferritin mRNA.⁴ IRP contains an iron–sulphur complex and in iron deficient cells it functions as an RNA binding protein; in iron replete cells it functions as an aconitase, an enzyme in the Krebs cycle.

A constant region of the mRNA molecule, termed the iron responsive element (IRE),⁵⁻⁷ binds with IRP. The resultant IRE–IRP complex inhibits ribosomal binding to mRNA and prevents translation of the ferritin coding sequence. A critical CAGUGU sequence within IRE is important for binding with IRP.

When there is iron overload, as in hereditary haemochromatosis, the IRE–IRP inhibitory system is suppressed and ferritin synthesis is increased. When this form of iron storage is saturated, iron is deposited as haemosiderin in tissue.⁸ Relatives of patients with hereditary haemochromatosis may have elevated serum ferritin values without clinical evidence of tissue iron deposition.⁹ In hereditary haemochromatosis about 83% of affected individuals have a mutated gene on chromosome 6 designated the HLA-H gene.¹⁰

We report on a family with high serum ferritin values associated with early onset cataracts. Affected family members showed no clinical evidence of hereditary haemochromatosis or iron overload.

TABLE 1	Relation between serum fer	ritin concentrations		
and cataracts				

Family member	Serum ferritin (µg/l)	Transferrin saturation	Cataraci
	938	18	Yes
I2	1449	17	Yes
II1	1420	22	Yes
II4	988	17	Yes
II5	1452	26	Yes
III1	902	37	Yes
II2	37	21	No
II3	49	NA	No
III2	15	16	No
III3	19	NA	No

Departments of Gastroenterology, Haematology, and Ophthalmology, Ealing Hospital, Southall, UK J D Arnold A D Mumford J O Lindsay U Hegde M Hagan

Department of Paediatrics, Addenbrooke's Hospital, Cambridge, UK I R Hawkins

Correspondence to: Dr J Arnold, Consultant Gastroenterologist, Ealing Hospital NHS Trust, Uxbridge Road, Southall, Middlesex UB1 3HW, UK.

Accepted for publication 20 February 1997

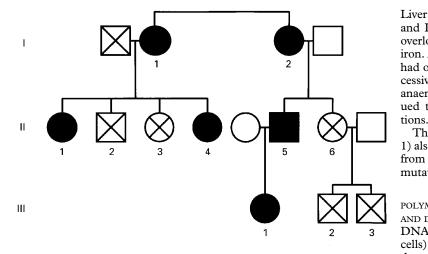

Figure 1: Family tree of the patients with hyperferritinaemia. Solid symbols indicate those with ferritin in excess of 900 $\mu g/ml$; symbols with crosses indicate ferritin concentrations within the normal range; clear symbols indicate spouses in whom the ferritin concentrations have not been measured.

Case report

A 25 year old woman was referred to the gastroenterology clinic for investigation of possible haemochromatosis following the detection of raised serum ferritin at 1420 µg/l. She was born with cerebral palsy and complained of tiredness and brittle nails. She normally attends a learning disability clinic and since her symptoms suggested anaemia, haemoglobin and ferritin were measured. The unexpected ferritin result had prompted referral to our gastroenterology clinic. She had a history of cataracts, as did several members of her family. She was found to have a raised serum ferritin on three separate occasions despite normal haemoglobin, liver and renal function, and acute phase reactants (serum ferritin was measured using a standard solid phase, two site chemiluminescent immunometric assay (Immulite)). Her karyotype was normal and HLA haplotype was A2B44. Initial screening investigations in other family members revealed that her mother (I1) and her maternal aunt (I2) had notably elevated serum ferritin with no other markers of iron overload (table 1 and fig 1).

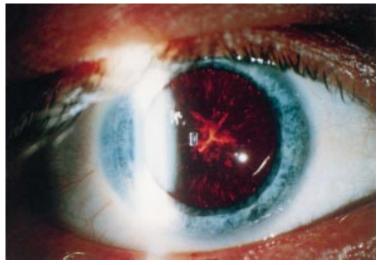

Figure 2: Cataract in patient I2.

Three other family members (fig 1 and table 1) also had raised ferritin values. Blood samples from family members were analysed for genetic mutation within the L ferritin IRE.

POLYMERASE CHAIN REACTION AMPLIFICATION AND DNA SEQUENCING

DNA (extracted from red and white blood cells) from patient I2 was amplified by using the polymerase chain reaction (PCR) as described previously.¹¹ Primer sequences were 5'-AGAAGCCGCCCTAGCCACGT-3' (forward) and 5'-GAGCTAACCACAAAAA CGGTGC-3' (reverse). The PCR product was electrophoresed on an agarose gel and the amplification fragment electroeluted. The fragment was reamplified under the same conditions, but using a nested reverse primer: 5'-GGTCCCAGAAGCAGGAGATG-3'. The resulting amplification product was electroeluted and ethanol precipitated. The fragment was dissolved in water and sequenced on both strands using the ABI PRISM AmpliTaq FS dye terminator cycle sequencing ready reaction kit (Perkin Elmer) under the manufacturer's recommended conditions.

ALLELE SPECIFIC OLIGONUCLEOTIDE HYBRIDISATION

DNA samples were amplified with the forward and reverse primers. Amplification products were immobilised onto "Gene-Screen +" membrane (DuPont) and probed as described previously.¹² The primer sequences were 5'-TGCTTCAACGGTGTTTGGA-3' (mutant specific) and 5'-TGCTTCAACAGTGTTT GGA-3' (wild type).

Direct cycle sequencing of the 5' untranslated region of the L ferritin gene revealed that subject I2 was heterozygous for an A to G point mutation at position +40. This corresponded to position 2 of the CAGUGU motif within the L ferritin IRE. Allele specific oligonucleotide hybridisation confirmed the presence of the mutation in two further affected family members studied (subjects II1 and II5); this was absent from all of the five unaffected family members (subjects II2, II3, II6, III2, III3) who were studied.

Each family member underwent an ophthalmic examination by a consultant ophthalmologist (MH). Results were normal in those with normal ferritin levels, whereas all affected family members had anterior and posterior sutural opacities (fig 2). The older members (I1 aged 62, and I2 aged 54) also had peripheral opacities of varying extent and density. The peripheral opacities had a radial orientation and were more prominent near the equator of the lens. The appearance was as clear fluid vacuoles between lens fibres in the cortical zone. They did not seem to interfere greatly with visual acuity.

Discussion

This is the first report of an English family with autosomal dominant inheritance of hyperferritinaemia associated with premature cataracts. Our patients had normal transferrin saturations and showed no histological evidence of increased iron deposition in the liver.

The abnormal phenotype in our family was associated with heterozygosity for an A to G point mutation in the L ferritin gene. This corresponded to position 2 of the conserved CAGUGU nucleotide motif in the mRNA IRE. This mutation was absent in unaffected family members. The base substitution in this region disrupts the site specific binding between IRE and IRP thereby reducing the suppresser influence on L ferritin mRNA translation. Increased ferritin synthesis occurs independent of cellular iron status.

Inherited hyperferritinaemia without iron overload has previously been reported in three continental families, all with similar inheritance pattern to our patients.^{13 14} In a family study reported from Italy, hyperferritinaemia was associated with a G to C substitution at position 3 of the CAGUGU IRE motif.¹⁵ In another report from France affected members were found to have an A to G substitution in position 2.16 This is an identical substitution to that in our patients.

The only clinical manifestation in these patients seems to be early onset cataracts. However, the structure of the sutural cataracts described here differs from the pulverulent type described in the French family.14 Hereditary cataracts are a heterogeneous group of disorders that may result from abnormal expression of genes encoding lens specific proteins.^{17 18} However, it is difficult to envisage how the point mutation in the L ferritin gene could result in abnormal expression of an unrelated lens protein gene. A more likely explanation is that the cataracts in our patients represent deposits of L ferritin subunits. Serum ferritin should be measured routinely in children with developmental cataracts.

"Sunflower" cataract due to deposition of copper is a rare but recognised finding in Wilson's disease.¹⁹ It is unclear as to why cataracts are common in hereditary hyperferritinaemia but a rare finding in hereditary haemochromatosis. It is possible that tissue specificity of isoferritins found in hereditary hyperferritinaemia may be different to that in hereditary haemochromatosis.

In contrast to patients with hereditary haemochromatosis, transferrin saturation is normal in hereditary hyperferritinaemia. A syndrome of non-hereditary liver iron overload in patients with modestly raised serum ferritin

but normal transferrin saturation was reported recently.²⁰ This disorder is distinct from both hereditary haemochromatosis and hereditary hyperferritinaemia and seems to be associated with hyperlipidaemia and impaired glucose tolerance.20

Transferrin saturation and serum ferritin measurements are used as screening tests for hereditary haemochromatosis,9 but caution should be exercised in the interpretation of raised ferritin values.

- 1 Worwood M. Ferritin in human tissues and serum. Clin Haematol 1982; 2: 275–307. Worwood M, Brook JD, Cragg SJ, Hellkuhl B, Jones BM,
- 2 Perera P, et al. Assignment of human ferritin genes to chro-mosomes 11 and 19q13.3–19qter. Hum Genet 1985; 69:
- 371–4.3 Tsuji Y, Miller LL, Miller SC, Torti SV, Torti FM. Tumour necrosis factor-alpha and interleukin 1 alpha regulate transferrin receptor in human diploid fibroblasts. Relationship to the induction of ferritin heavy chain. J Biol Chem 1991: 266: 7257-61.
- 4 Klausner RD, Rouault TA, Harford JB. Regulating the fate of mRNA: the control of cellular iron metabolism. *Cell* 1993; 72: 19-28.
- 5 Theil EC. Iron regulatory elements (IREs): a family of mRNA non-coding sequences. *Biochem J* 1994; **304**: 1–11. 6 Jaffrey SR, Haile DJ, Klausner RD, Harford JB. The
- interaction between the iron-responsive element binding protein and its cognate RNA is highly dependent upon both RNA sequence and structure. Nucleic Acids Res 1993; 21: 4627-31.
- 7 Haile DJ, Hentze MW, Roualt TA, Harford JB, Klausner RD. Regulation and interaction of the iron responsive ele-ment binding protein with iron responsive RNA elements. Mol Cell Biol 1989: 9: 5055-61
- Mid Cell Biol 1989; 9: 3005–61.
 8 Niederau C, Fischer R, Sonnenberg A, Stremmel W, Trampisch HJ, Strohmeyer G. Survival and causes of death in cirrhotic and in non cirrhotic patients with primary haemochromatosis. N Engl J Med 1985; 313: 1256–63.
 9 Edwards CQ, Kushner JP. Screening for haemochromatosis. N Engl J Med 1003; 236: 1464–200.
- N Engl J Med 1993; 328: 1616–20. Feder JN, Gnirke A, Thomas W, Tsuchihashi Z, Ruddy DA,
- Basava A, et al. A novel MHC class I-like gene is mutated in patients with hereditary haemochromatosis. Nat Genet 1996: 13: 399-407
- Hawkins JR, Taylor A, Berta P, Levilliers J, van der Auwera B, Goodfellow PN. Mutational analysis of SRY: nonsense and missense mutations in XY sex reversal. *Hum Genet* 11 1992: 88: 471-4.
- 12 Hawkins JR, Taylor A, Goodfellow PN, Migeon GJ, Smith KD, Berkovitz GD. Evidence for increased prevalence of SRY mutations in XY females with complete rather than partial gonadal dysgenesis. Am \mathcal{J} Hum Genet 1992; 51: 979-84.
- 13 Girelli D, Olivierio O, De Fransceschi L, Corrocher R, Bergamaschi G, Cazzola M. A linkage between hereditary hyperferritinaemia not related to iron overload and autosomal dominant congenital cataract. Br J Haematol 1995; 90: 931-4.
- Bonneau D, Winter-Fuseay I, Loiseau M-N, Amati P, 14 Berthier M, Oriot D, et al. Bilateral cataract and high serum ferritin: a dominant genetic disorder? J Med Genet 1995; 32: 778-9
- 15 Girli D, Corrocher R, Bisceglia L, Olivieri O, De Franceschi L, Zelante L, et al. Moleular basis for recently described hereditary hyperferritinaemia-cataract syndrome: a mutation in the iron responsive element of ferritin L-subunit gene (the "Verona mutation"). Blood 1995; 86: 4050 - 3.
- 16 Beaumont C, Leneuve P, Devaux I, Scoazec J-Y, Berthier M, Loiscau MN, *et al.* Mutation in the iron responsive ele-ment of the L ferritin mRNA in a family with dominant hyperferritinaemia and cataract. *Nat Genet* 1995; 11: 444 - 6
- 17 Church RL, Wang J. The human lens fiber-cell intrinsic membrane protein MP 19 gene: isolation and sequence analysis. *Curr Eye Res* 1993; 2: 1058–65.
- E-crystallin psuedogene in the human hereditary Coppock-like cataract. *Hum Mol Genet* 1994; **3:** 279–83. Cairns JE, Williams HP, Walshe JM. "Sunflower cataracts"
- Cantis JL, winnans IT, washe JM. Sumower catalets in Wilson's disease. *BMJ* 1969; 3: 95.
 Moirand R, Mortaji AM, Loreal O, Paillard F, Brissot P, Deugnier Y. A new syndrome of liver iron overload with normal transferrin saturation. *Lancet* 1997; 349: 95–7.