

Phase II study of concurrent chemoradiotherapy with capecitabine and cisplatin in patients with locally advanced squamous cell carcinoma of the head and neck

JG Kim¹, SK Sohn¹, DH Kim¹, JH Baek¹, SB Jeon¹, YS Chae¹, KB Lee¹, JS Park^{*,2}, JH Sohn², JC Kim³ and IK Park³

¹Department of Oncology/Hematology, Kyungpook National University, College of Medicine, Kyungpook National University Hospital, Daegu, Korea;

²Department of Otorhinolaryngology, Kyungpook National University, College of Medicine, Kyungpook National University Hospital, Daegu, Korea;

³Department of Radiation Oncology, Kyungpook National University, College of Medicine, Kyungpook National University Hospital, Daegu, Korea

We aimed to evaluate the efficacy and safety of concurrent chemoradiotherapy with capecitabine and cisplatin in patients with locally advanced squamous cell carcinoma of the head and neck (SCCHN). In total, 37 patients with stage III or IV SCCHN were enrolled on the study. The chemotherapy consisted of two cycles of intravenous cisplatin of 80 mg m⁻² on day 1 and oral capecitabine 825 mg m⁻² twice daily from day 1 to day 14 at 3-week intervals. The radiotherapy (1.8–2.0 Gy 1 fraction day⁻¹ to a total dose of 70–70.2 Gy) was delivered to the primary tumour site and neck. The primary tumour sites were as follows: oral cavity (*n* = 6), oropharynx (*n* = 11), hypopharynx (*n* = 8), larynx (*n* = 3), nasopharynx (*n* = 6), and paranasal sinus (*n* = 3). After the chemoradiotherapy, 29 complete responses (78.4%) and 6 partial responses (16.2%) were confirmed. Grade 3 or 4 neutropenia occurred only in two patients, plus grade 3 febrile neutropenia was observed only in one patient. At a median follow-up duration of 19.8 months, the estimated overall survival and progression-free survival rate at 2-year was 76.8 and 57.9%, respectively. Concurrent chemoradiotherapy with capecitabine and cisplatin was found to be well tolerated and effective in patients with locally advanced SCCHN.

British Journal of Cancer (2005) **93**, 1117–1121. doi:10.1038/sj.bjc.6602849 www.bjcancer.com

Published online 25 October 2005

© 2005 Cancer Research UK

Keywords: capecitabine; chemoradiotherapy; cisplatin; head and neck cancer

The majority of patients with squamous cell carcinoma of the head and neck (SCCHN) present a locoregionally advanced disease, which is associated with a poor prognosis despite treatment with surgical resection or radiation, or both (Vokes *et al*, 1993). Since the effects of treatment on functional abilities, such as speech and eating, are additional factors to consider in patients with SCCHN, recent attempts to improve the major end points of treatment (local control, organ preservation, and overall survival) have focused on the use of radiotherapy with concurrent chemotherapy (Brizel *et al*, 1998; Wendt *et al*, 1998; Calais *et al*, 1999; Pignon *et al*, 2000). Generally, cisplatin combined with 5-fluorouracil (5-FU) have been considered as one of standard regimen for concurrent chemoradiotherapy (Browman *et al*, 1994; Brizel *et al*, 1998; Wendt *et al*, 1998; Calais *et al*, 1999). However, the adverse effects of 5-FU, such as oral mucositis, which is an additive complication to radiation, or bone marrow suppression, can result in treatment-related hospitalisation or mortality, thereby compromising the quality of life and compliance to treatment (Wendt *et al*, 1998).

The oral fluoropyrimidine capecitabine (Xeloda[®]; Hoffmann-La Roche) was rationally designed to preferentially generate 5-FU in tumour tissue and mimic continuous-infusion 5-FU. This tumour selectivity is achieved through exploiting the significantly higher activity of thymidine phosphorylase (TP) in many tumour tissues compared with healthy tissue (Miwa *et al*, 1998; Schuller *et al*, 2000). The expression of this enzyme is enhanced in tumour areas with poor perfusion, hypoxia, and acidosis, a situation found in most advanced HNSCC. Moreover, there is evidence that radiation leads to the upregulation of TP expression (Sawada *et al*, 1999). In a preclinical study, capecitabine given orally resulted in consistently higher tissue-to-plasma 5-FU concentration ratios than 5-FU administered intravenously (Ishikawa *et al*, 1998). In addition, capecitabine has also exhibited antitumour activity when given as a monotherapy or in combination with cisplatin in patients with various solid tumours as well as in advanced HNSCC (Blum *et al*, 1999; Van Cutsem *et al*, 2001; Kim *et al*, 2002; Pivot *et al*, 2003; Park *et al*, 2004).

Furthermore, since the key side effects of capecitabine are hand-foot syndrome and diarrhoea, which overlap little with the side effects of cisplatin or radiation, capecitabine can be a good chemotherapeutic agent in concurrent chemoradiotherapy for SCCHN.

Accordingly, the current phase II study was conducted to evaluate the efficacy and safety of concurrent chemoradiotherapy with capecitabine and cisplatin for locally advanced SCCHN.

*Correspondence: Dr JS Park, Department of Otorhinolaryngology, Kyungpook National University Hospital, 50 Samduck 2-Ga, Jung-Gu, Daegu 700-712, Korea; E-mail: jkk21c@mail.knu.ac.kr

Received 8 August 2005; revised 28 September 2005; accepted 28 September 2005; published online 25 October 2005

PATIENTS AND METHODS

Eligibility

All the patients involved in the current study had measurable, histologically or cytologically confirmed, locoregionally advanced stage III or IV SCCHN arising from the oral cavity, pharynx, larynx, or paranasal sinuses. The patients were 20–75 years of age with a performance status of 0–2 on the Eastern Cooperative Oncology Group (ECOG) scale. Plus, adequate haematological (WBC count $\geq 4 \times 10^9 l^{-1}$, platelet count $\geq 100 \times 10^9 l^{-1}$, haemoglobin $\geq 9 g dl^{-1}$), renal (serum creatinine $\leq 1.5 mg dl^{-1}$ and creatinine clearance $\geq 50 ml min^{-1}$), and hepatic (total bilirubin $\leq 2.0 mg dl^{-1}$ and serum transaminase level ≤ 3 times the upper limit of the normal range) levels were also required. Patients were ineligible if they had previously received chemotherapy or radiation therapy, or had other severe medical illnesses, distant metastasis, another active malignancy in the last 5 years, except treated nonmelanoma skin cancer or cervical dysplasia, or a history of anaphylaxis to drugs. The institutional review board of the authors' institution approved the protocol, and written informed consent was obtained from all patients before enrollment.

Study treatment

The administration schedule is shown in Figure 1. Capecitabine $825 mg m^{-2}$ b.i.d with pyridoxine 100 mg t.i.d was given on days 1–14, followed by a 7-day rest period. The capecitabine was supplied as film-coated tablets at two dose strengths, 150 and 500 mg, while the cisplatin $80 mg m^{-2}$ was administered through a 1-h intravenous infusion on the first day of each cycle. Pre- and post intravenous hydration and appropriate antiemetics were also administered to prevent renal toxicity and emesis. Two cycles of chemotherapy were repeated every 3 weeks.

Radiotherapy (1.8–2.0 Gy 1 fraction day⁻¹ to a total dose of 70–70.2 Gy), administered 5 days per week, was delivered to the primary tumour site and neck, and was targeted to begin on the first day of chemotherapy. Patients underwent a complete dental evaluation and treatment as early as possible before the initiation of radiotherapy. Every effort was made to continue the radiation on schedule.

Dose modification

The protocol plan was to continue the study treatment despite mucositis or dermatitis. However, if grade 3 or 4 capecitabine-related haematological or nonhaematological toxicity, such as diarrhoea and hand-foot syndrome, occurred (not including

radiation-related toxicity), capecitabine was withheld until the toxicity had improved by at least two grade levels. Subsequent capecitabine doses then required a 20% dose reduction. The dose of cisplatin was reduced to 50% if the calculated creatinine clearance level was 30–50 ml min⁻¹. No cisplatin was administered if the creatinine clearance level was less than 30 ml min⁻¹. In the presence of myelosuppression (WBC count $< 4 \times 10^9 l^{-1}$ or platelet count $< 100 \times 10^9 l^{-1}$), a persisting fever that exceeded 38°C, or other clinically apparent infections, a cycle could be postponed for 1 week or interrupted if this was judged to be necessary in the opinion of the attending physicians.

Surgery

Salvage surgery of the primary tumour site was recommended for operable patients with a respectable disease, who failed to achieve a complete response (CR) after the end of the chemoradiotherapy. The extent of surgery varied, ranging from laser resection or a wide excisional biopsy to a complete resection of the oral cavity or tonsillar primary. A modified neck dissection could also be performed. The surgery was carried out routinely 6–8 weeks after the chemoradiotherapy.

Study assessments

Before being enrolled on the trial, all patients underwent a full medical history and physical examination, blood tests, computed tomography (CT) or magnetic resonance imaging of the head and neck, and chest X-ray (CT of the chest if the patient's low neck nodes were involved). Assessment of the tumour response by clinical examination and CT scanning took place 6 weeks after completing the chemoradiation therapy. A biopsy or fine needle aspiration cytology to determine the pathologic response was not routinely performed. The definitions of CR, partial response (PR), stable disease (SD), and progressive disease (PD) were based on the standard definitions established by the WHO (1979). The patients were monitored for toxicity (medical interview, physical examination, and complete blood count) throughout the treatment. Complete blood counts and chemistry were performed every week until the end of the chemoradiotherapy. Systemic toxicity resulting from treatment was graded according to the National Cancer Institute Common Toxicity Criteria (NCI-CTC) version 3.0. Acute radiation toxicities were graded according to the European Organization Therapy Oncology Group (EORTC-RTOG) toxicity criteria. Hand-foot syndrome was graded 1–3, as defined in previous capecitabine clinical studies (Blum et al, 1999).

Statistical analysis

As a phase II study, the primary end point was to evaluate the response rate, while toxicity, progression, and overall survival were the secondary end points. For sample size calculation, the current trial used a two-stage optimal design, as proposed by Simon (1989), with a 90% power to accept the hypothesis and 5% significance to reject the hypothesis. Plus, the current trial was designed to detect a response rate of 90% as compared to a minimal, clinically meaningful response rate of 70%. Allowing for a follow-up loss rate of 10%, the total sample size was 36 patients with a measurable disease. Time to progression was measured as the time from the initiation of therapy until death of disease or toxicity, appearance of new lesions, or a greater than 25% increase of the indicator lesions over the previous smallest size. Overall survival was measured from the initiation of therapy to the date of the last follow-up or any cause of death. Progression-free and overall survival analyses were all estimated using the Kaplan–Meier method. The statistical data were obtained using an SPSS software package (SPSS 11.0 Inc. Chicago, IL, USA).

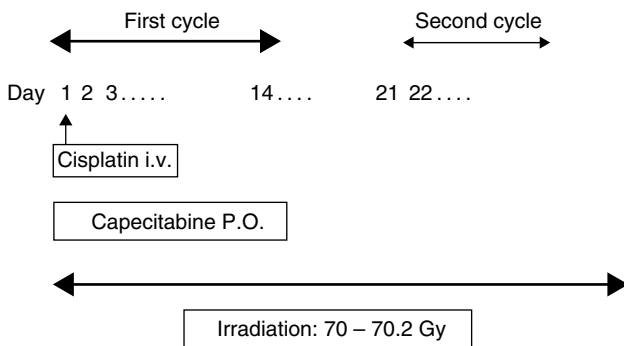

Figure 1 Administration schedule of concurrent chemoradiotherapy with capecitabine and cisplatin in patients with squamous cell carcinoma of the head and neck. i.v.: intravenous; PO: per oral.

RESULTS

Patient characteristics

A total of 37 patients were enrolled in the current study from April 2003 to May 2004 at Kyungpook National University Hospital, Daegu, Korea. The characteristics of the patients are summarised in Table 1. The median age of the patients was 61.0 years (range, 35–75 years), and 31 (83.8%) patients were male. Most of the patients (89.2%) had a good performance status (ECOG 1). The primary sites of the tumours were as follows: oral cavity ($n=6$), oropharynx ($n=11$), hypopharynx ($n=8$), larynx ($n=3$), nasopharynx ($n=6$), and paranasal sinus ($n=3$). A total of 22 patients (59.5%) had a stage III disease, while the remaining 15 patients were stage IV. In all, 16 patients (43.2%) had an N2 ($n=15$) or N3 ($n=1$) status before treatment.

Response and survival

Of the 37 patients, 34 (91.2%) completed the planned treatment, with the remaining three being lost to follow-up or patient refusal. All efficacy data are reported using the intent-to-treat patient population. After the chemoradiotherapy, 29 CRs (78.4%) and 6 PRs (16.2%) were confirmed, giving an overall clinical response rate of 94.6% (95% CI; 87.0–102.2%). The primary site CR was 80.0% (28 out of 35) and metastatic lymph node CR was 70.4% (19 out of 27) (Table 2). Four out of six patients with nasopharyngeal

tumour showed CR and remaining two patients PR. Among the eight patients who failed to achieve CR after the chemoradiotherapy, three patients underwent surgery and two patients received salvage chemotherapy. At the time of the present evaluation, 13 patients had developed disease progression or recurrence (five – primary tumour, three – regional lymph node, two – both primary tumour and regional lymph node, and three – distant metastases to the bone), and seven patients had died of disease progression. The median survival time had not yet been reached at a median follow-up duration of 19.8 months (range, 3.1–27.5 months), while the estimated overall survival and progression-free survival rate at 2-year was 76.8 ± 8.5 and $57.9 \pm 11.1\%$, respectively (Figure 2).

Table 2 Tumour response (intent-to-treat analysis, $N=37$)

Variable	Response (%)				Response rate
	CR	PR	SD	PD	
Primary site	28/35 (80.0)	5/35 (14.3)	2/35 (5.7)	0/35	33/35 (94.3)
Lymph nodes	19/27 (70.4)	5/27 (18.5)	2/27 (7.4)	1/27 (3.7)	24/27 (88.9)
Overall	29/37 (78.4)	6/37 (16.2)	1/37 (2.7)	1/37 (2.7)	35/37 (94.6)

CR = complete response; PR = partial response; SD = stable disease; PD = progressive disease.

Table 1 Patient characteristics

Characteristic	Number of patients, $N=37$ (%)
Age (years)	
Median (range)	61 (35–75)
Male/female	31 (83.8)/6 (16.2)
ECOG performance status	
1	33 (89.2)
2	4 (10.8)
Site of primary tumour	
Oral cavity	6 (16.2)
Oropharynx	11 (29.7)
Hypopharynx	8 (21.6)
Larynx	3 (8.1)
Paranasal sinus	3 (8.1)
Nasopharynx	6 (16.2)
Histologic classification	
Well differentiated	8 (21.6)
Moderately differentiated	10 (27.0)
Poorly or undifferentiated	11 (29.7)
Unspecified	8 (21.6)
Stage	
III	22 (59.5)
IV	15 (40.5)
T classification	
T1	3 (8.1)
T2	15 (40.5)
T3	13 (35.1)
T4	6 (16.2)
N classification	
N0	9 (24.3)
N1	12 (32.4)
N2	15 (40.5)
N3	1 (2.7)

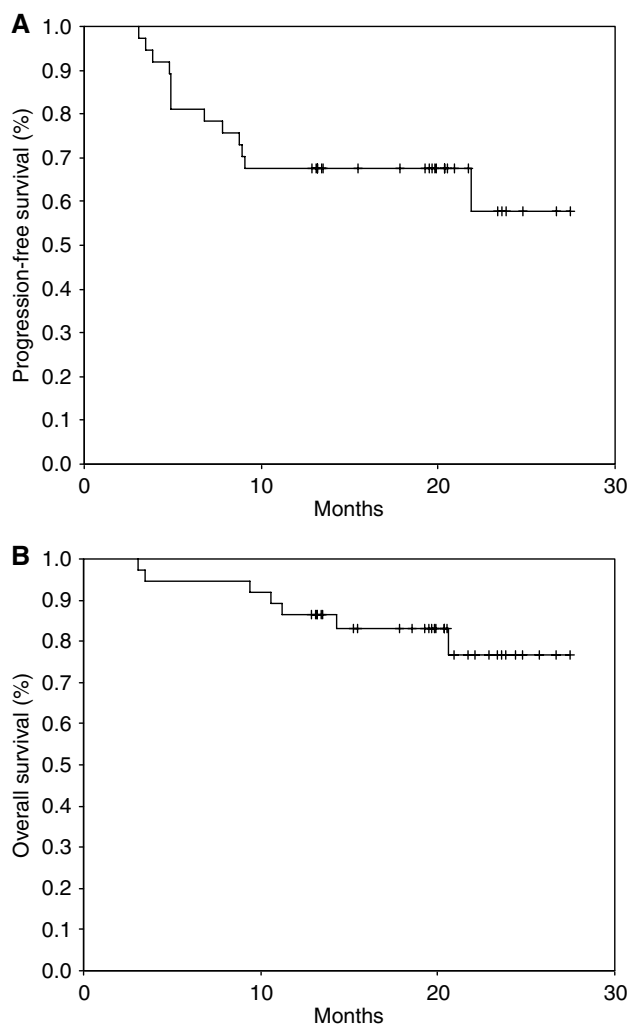

Figure 2 Progression-free survival (A) and overall survival (B) for all patients.

Table 3 Acute toxic effects (N = 37)

	Grade (% of patients)				Grade 3/4 (%)
	1	2	3	4	
<i>Haematologic</i>					
Anaemia	13 (35.1)	6 (16.2)	2 (5.4)	1 (2.7)	8.1
Leukopenia	6 (16.2)	8 (21.6)	2 (5.4)	1 (2.7)	8.1
Neutropenia	7 (18.9)	6 (16.2)	1 (2.7)	1 (2.7)	5.4
Thrombocytopenia	12 (32.4)	2 (5.4)	1 (2.7)		2.7
Febrile neutropenia			1 (2.7)		2.7
<i>Nonhaematologic</i>					
Nausea	11 (29.7)	12 (32.4)	5 (13.5)	1 (2.7)	16.2
Vomiting	9 (24.3)	10 (27.0)	3 (8.1)		8.1
Mucositis	2 (5.4)	10 (27.0)	17 (45.9)	8 (21.6)	67.6
Dermatitis (in-field)	3 (8.1)	12 (32.4)	7 (18.9)	2 (5.4)	24.3
Diarrhoea	4 (10.8)	3 (8.1)	1 (2.7)		
Hand-foot syndrome	12 (32.4)	4 (10.8)			

Locoregional control rate of the disease at 2-year was $72.6 \pm 7.4\%$. For the patient group except those with nasopharyngeal tumor, the estimated overall survival and progression-free survival rate at 2-year was 81.3 ± 9.8 and $74.2 \pm 7.9\%$, respectively.

Toxicity

All 37 patients were assessable for toxicity. The haematologic and nonhaematologic toxicities that occurred during the current study are summarised in Table 3. The most severe haematologic adverse event was neutropenia, which occurred with a grade 3/4 intensity in two patients (5.4%). Plus, grade 3 febrile neutropenia was observed in one patient (2.7%). Although this case was successfully treated with antibiotics and G-CSF, the patient withdrew their consent after this experience. No treatment-related death occurred during this study. Mucositis and dermatitis, as expected from a combination of radiation with an effective chemotherapeutic-sensitising agent, were the most common nonhaematological toxicities. Grade 3/4 mucositis and dermatitis was observed in 67.6 and 24.3%, respectively. Grade 2 hand-foot syndrome, a complication of capecitabine, occurred only in four patients (10.8%). The dose of capecitabine was reduced in two cycles due to neutropenia or diarrhoea, and cisplatin omitted from one cycle because of nephrotoxicity. The second cycle of chemotherapy was delayed in nine patients for the following reasons: haematological toxicity ($n = 7$), persistent fever ($n = 1$), and patient refusal ($n = 1$). The dose intensity of capecitabine and cisplatin was well maintained throughout the study cycles.

DISCUSSION

Many studies have demonstrated chemotherapy and radiotherapy to be highly effective in increasing the survival of patients with an unresectable disease. Moreover, concurrent chemoradiotherapy and induction chemotherapy have been established as an appropriate standard of care for patients with locally advanced SCCHN. However, no standard concurrent chemoradiotherapy regimen has been defined.

Therefore, the present phase II study was designed to evaluate the efficacy and toxicity of capecitabine instead of 5-FU, a commonly used agent, in combination with cisplatin for concurrent chemoradiotherapy in patients with locally advanced SCCHN. In the current study, the clinical CR rate (78.4%), locoregional control rate (72.6% at 2-year), and progression-free

survival rate (57.9% at 2 years) following treatment with the present regimen, which can be administered on an outpatient basis, were comparable with previous results reported for 5-FU and platinum-based concurrent chemoradiotherapy, although the follow-up period was relatively short to compare the survival rate directly (Calais *et al*, 1999; Adelstein *et al*, 2000, 2003). For example, concurrent chemotherapy with infusion of 5-FU and cisplatin arm achieved a CR rate of 49.4% and 3-year overall survival rate of 27% in a randomised study compared with concurrent chemoradiotherapy with radiation therapy alone (Adelstein *et al*, 2003).

Since the efficacy and favourable safety profile of capecitabine have been clearly demonstrated in recent large phase III studies comparing capecitabine with intravenous 5-FU plus leucovorin for metastatic colorectal cancer (Hoff *et al*, 2001; Van Cutsem *et al*, 2001), capecitabine has been widely used in the treatment of breast cancer, stomach cancer, and other solid tumours (Blum *et al*, 1999; Kim *et al*, 2002, 2003). Capecitabine also offers a number of potential advantages as a chemoradiosensitiser in concurrent chemoradiotherapy. Daily administration mimicking the continuous infusion of 5-FU can act as a radiosensitiser for every fraction of radiotherapy. Furthermore, its mode of activation by TP and radiotherapy concentrates it within tumour cells, raising the prospect of better tumour control. Given these advantages, several studies have demonstrated that concurrent chemoradiotherapy using capecitabine, with a dose ranging from 800 to 825 mg m^{-2} b.i.d, in combination with cisplatin or oxaliplatin is effective and has a low toxicity profile in the neoadjuvant setting of rectal cancer or locally advanced oesophageal cancer (Rodel *et al*, 2003; Hofheinz *et al*, 2005; Kim JC *et al*, 2005; Kim SB *et al*, 2005).

Oral mucositis and myelosuppression are the most serious complications of concurrent chemoradiotherapy for SCCHN, resulting in a reduced compliance to treatment or sometimes mortality. In the present study, mucositis was the most common adverse effect observed, with a grade 3 or 4 intensity in 67.6% of the patients. In a randomised study by Calais *et al* (1999), the incidence of grade 3 or 4 mucositis in concurrent chemoradiotherapy with 5-FU and cisplatin was 71%, which was higher than with radiotherapy only (39%). The incidence of mucositis was not so different between chemoradiotherapy with capecitabine/cisplatin and 5-FU/cisplatin. Meanwhile, grade 3 or 4 neutropenia occurred only in two patients (5.4%), plus grade 3 febrile neutropenia was observed in patient (2.7%) in the current study. These incidences of haematologic toxicities were significantly different from previous studies using 5-FU-containing regimens, where the incidence of grade 3 or 4 leukopenia was 29–81% (Vokes *et al*, 2000; Adelstein *et al*, 2003). Recently, taxanes, such as paclitaxel and docetaxel, which exhibit activity against SCCHN, are being increasingly used for concurrent chemoradiotherapy to improve the treatment outcome (Kies *et al*, 2001; Tishler *et al*, 2002; Katori *et al*, 2004). Kies *et al* (2001) reported that concomitant infusional paclitaxel and fluorouracil, oral hydroxyurea, and radiation therapy achieved a clinical CR rate of 69%, 3-year locoregional control rate of 86%, and 3-year overall survival rate of 60% in patients with locally advanced SCCHN. Thus, when considering the high percentage of patients with a T4 and N2/3 disease in this study, the locoregional control rate and overall survival seemed to be promising. However, 34% of the patients experienced grade 3 or 4 leukopenia, and two patients (3%) died of treatment-related toxicities. Therefore, taxane-based regimens should be tested in a randomised trial and compared with a less intensive concurrent regimen.

In conclusion, concurrent chemoradiotherapy with capecitabine and cisplatin was found to be well tolerated and effective in patients with locally advanced SCCHN. Accordingly, this regimen can be regarded as an important chemoradiotherapy option for advanced HNSCC, although long-term follow-up is needed to evaluate the late treatment failure and complications.

REFERENCES

- Adelstein DJ, Lavertu P, Saxton JP, Secic M, Wood BG, Wanamaker JR, Eliachar I, Strome M, Larto MA (2000) Mature results of a phase III randomized trial comparing concurrent chemoradiotherapy with radiation therapy alone in patients with stage III and IV squamous cell carcinoma of the head and neck. *Cancer* **88**: 876–883
- Adelstein DJ, Li Y, Adams GL, Wagner Jr H, Kish JA, Ensley JF, Schuller DE, Forastiere AA (2003) An intergroup phase III comparison of standard radiation therapy and two schedules of concurrent chemoradiotherapy in patients with unresectable squamous cell head and neck cancer. *J Clin Oncol* **21**: 92–98
- Blum JL, Jones SE, Buzdar AU, LoRusso PM, Kuter I, Vogel C, Osterwalder B, Burger HU, Brown CS, Griffin T (1999) Multicenter phase II study of capecitabine in paclitaxel-refractory metastatic breast cancer. *J Clin Oncol* **17**: 485–493
- Brizel D, Albers M, Fisher S, Scher RL, Richtsmeier WJ, Hars V, George SL, Huang AT, Prosnitz LR (1998) Hyperfractionated irradiation with or without concurrent chemotherapy for locally advanced head and neck cancer. *N Engl J Med* **338**: 1798–1804
- Browman G, Cripps C, Hodson D, Eapen L, Sathya J, Levine MN (1994) Placebo-controlled randomized trial of infusional fluorouracil during standard radiotherapy in locally advanced head and neck cancer. *J Clin Oncol* **12**: 2648–2653
- Calais G, Alfonsi M, Bardet E, Sire C, Germain T, Bergerot P, Rhein B, Tortochaux J, Oudinot P, Bertrand P (1999) Randomized trial of radiation therapy versus concomitant chemotherapy and radiation therapy for advanced stage of oropharynx carcinoma. *J Natl Cancer Inst* **91**: 2081–2086
- Hoff PM, Ansari R, Batist G, Cox J, Kocha W, Kuperminc M, Maroun J, Walde D, Weaver C, Harrison E, Burger HU, Osterwalder B, Wong AO, Wong R (2001) Comparison of oral capecitabine versus intravenous fluorouracil plus leucovorin as first-line treatment in 605 patients with metastatic colorectal cancer: results of a randomized phase III study. *J Clin Oncol* **19**: 2282–2292
- Hofheinz RD, von Gerstenberg-Helldorf B, Wenz F, Gnad U, Kraus-Tiefenbacher U, Muldner A, Hehlmann R, Post S, Hochhaus A, Willeke F (2005) Phase I trial of capecitabine and weekly irinotecan in combination with radiotherapy for neoadjuvant therapy of rectal cancer. *J Clin Oncol* **23**: 1350–1357
- Ishikawa T, Utoh M, Sawada N, Nishida M, Fukase Y, Sekiguchi F, Ishitsuka H (1998) Tumor selective delivery of 5-fluorouracil by capecitabine, a new oral fluoropyrimidine carbamate, in human cancer xenografts. *Biochem Pharmacol* **55**: 1091–1097
- Katori H, Tsukuda M, Mochimatu I, Ishitoya J, Kawai S, Mikami Y, Matsuda H, Tanigaki Y, Horiuchi C, Ikeda Y, Taguchi T, Ono M, Yoshida T, Hirose S, Sakuma Y, Yamamoto K (2004) Phase I trial of concurrent chemoradiotherapy with docetaxel, cisplatin and 5-fluorouracil (TPF) in patients with locally advanced squamous cell carcinoma of the head and neck (SCCHN). *Br J Cancer* **90**: 348–352
- Kies MS, Haraf DJ, Rosen F, Stenson K, List M, Brockstein B, Chung T, Mittal BB, Pelzer H, Portugal L, Rademaker A, Weichselbaum R, Vokes EE (2001) Concomitant infusional paclitaxel and fluorouracil, oral hydroxyurea, and hyperfractionated radiation for locally advanced squamous head and neck cancer. *J Clin Oncol* **19**: 1961–1969
- Kim JC, Kim TW, Kim JH, Yu CS, Kim HC, Chang HM, Ryu MH, Park JH, Ahn SD, Lee SW, Shin SS, Kim JS, Choi EK (2005) Preoperative concurrent radiotherapy with capecitabine before total mesorectal excision in locally advanced rectal cancer. *Int J Radiat Oncol Biol Phys* **63**: 346–353
- Kim SB, Park SI, Kim JH (2005) A phase II trial of preoperative one cycle of induction chemotherapy [capecitabine (CAP), CDDP] followed by concurrent chemoradiation (CRT) in patients with respectable esophageal cancer. *J Clin Oncol* **23**: 323s
- Kim TW, Chang HM, Kang HJ, Lee JR, Ryu MH, Ahn JH, Kim JH, Lee JS, Kang YK (2003) Phase II study of capecitabine plus cisplatin as first-line chemotherapy in advanced biliary cancer. *Ann Oncol* **14**: 1115–1120
- Kim TW, Kang YK, Ahn JH, Chang HM, Yook JH, Oh ST, Kim BS, Lee JS (2002) Phase II study of capecitabine plus cisplatin as first-line chemotherapy in advanced gastric cancer. *Ann Oncol* **3**: 1893–1898
- Miwa M, Ura M, Nishida M, Sawada N, Ishikawa T, Mori K, Shimma N, Umeda I, Ishitsuka H (1998) Design of a novel oral fluoropyrimidine carbamate, capecitabine, which generate 5-fluorouracil selectively in tumors by enzymes concentrated in human liver and cancer tissue. *Eur J Cancer* **34**: 1274–1281
- Park JH, Kim JH, Ahn SD, Lee SW, Shin SS, Kim JC, Yu CS, Kim HC, Kang YK, Kim TW, Chang HM, Ryu MH, Choi EK (2004) Prospective phase II study of preoperative chemoradiation with capecitabine in locally advanced rectal cancer. *Cancer Res Treat* **36**: 354–359
- Pignon JP, Bourhis J, Domenge C, Designe L (2000) Chemotherapy added to locoregional treatment for head and neck squamous-cell carcinoma: three meta-analyses of updated individual data. *Lancet* **355**: 949–955
- Pivot X, Chamorey E, Guardiola E, Magne N, Thyss A, Otto J, Giroux B, Mouri Z, Schneider M, Milano G (2003) Phase I and pharmacokinetic study of the association of capecitabine-cisplatin in head and neck cancer patients. *Ann Oncol* **14**: 1578–1586
- Rodel C, Grabenbauer GG, Papadopoulos T, Hohenberger W, Schmoll HJ, Sauer R (2003) Phase I/II trial of capecitabine, oxaliplatin, and radiation for rectal cancer. *J Clin Oncol* **21**: 3098–3104
- Sawada N, Ishikawa T, Sekiguchi F, Tanaka Y, Ishitsuka H (1999) X-Ray irradiation induces thymidine phosphorylase and enhances the efficacy of capecitabine (Xeloda) in human xenografts. *Clin Cancer Res* **5**: 2948–2953
- Schuller J, Cassidy J, Dumont E, Roos B, Durston S, Banken L, Utoh M, Mori K, Weidekamm E, Reigner B (2000) Preferential activation of capecitabine in tumor following oral administration in colorectal cancer patients. *Cancer Chemother Pharmacol* **34**: 293–296
- Simon R (1989) Optimal two-stage designs for phase II clinical trials. *Controlled Clin Trials* **10**: 1–10
- Tishler RB, Norris Jr CM, Colevas AD, Lamb CC, Karp D, Busse PM, Nixon A, Frankenthaler R, Lake-Willcutt B, Costello R, Case M, Posner MR (2002) A phase I/II trial of concurrent docetaxel and radiation after induction chemotherapy in patients with poor prognosis squamous cell carcinoma of the head and neck. *Cancer* **95**: 1472–1481
- Van Cutsem E, Twelves C, Cassidy J, Allman D, Bajetta E, Boyer M, Bugat R, Findlay M, Frings S, Jahn M, McKendrick J, Osterwalder B, Perez-Manga G, Rosso R, Rougier P, Schmiegel WH, Seitz JF, Thompson P, Vieitez JM, Weitzel C, Harper P (2001) Oral capecitabine compared with intravenous fluorouracil plus leucovorin in patients with metastatic colorectal cancer: results of a randomized phase III study. *J Clin Oncol* **19**: 4097–4106
- Vokes EE, Kies MS, Haraf DJ, Stenson K, List M, Humerickhouse R, Dolan ME, Pelzer H, Sulzen L, Witt ME, Hsieh YC, Mittal BB, Weichselbaum RR (2000) Concomitant chemoradiotherapy as primary therapy for locoregionally advanced head and neck cancer. *J Clin Oncol* **18**: 1652–1661
- Vokes EE, Weichselbaum RR, Lippman SM, Hong WK (1993) Head and neck cancer. *N Engl J Med* **328**: 184–194
- Wendt TG, Grabenbauer GG, Rodel CM, Thiel HJ, Aydin H, Rohloff R, Wustrow TP, Iro H, Popella C, Schalhorn A (1998) Simultaneous radiochemotherapy versus radiotherapy alone in advanced head and neck cancer: a randomized multicenter study. *J Clin Oncol* **16**: 1318–1324
- World Health Organization (1979) *WHO Handbook for Reporting Results of Cancer Treatment*. WHO Offset Publication No 48. Geneva, Switzerland: World Health Organization