

A human case of gastric infection by *Pseudoterranova decipiens* larva

Jae-Ran YU*¹⁾, Min SEO²⁾, Young-Wook KIM¹⁾,
 Mee-Hee OH³⁾ and Woon-Mok SOHN⁴⁾

Department of Parasitology¹⁾, College of Medicine, Konkuk University, Chungju 380-701,
 Department of Parasitology²⁾, College of Medicine, Dankook University, Chonan 330-714,
 OH Mee-Hee Internal Medicine Clinic³⁾, Chungju, 380-230 Department of Parasitology⁴⁾,
 College of Medicine, Gyeongsang National University, Chinju 660-280, Korea

Abstract: We report a case of gastric pseudoterranoviasis proven by gastrofiberscopy on Dec. 13, 1994. The 34-year-old male patient, residing in Chungju-shi, was admitted to Konkuk University Hospital complaining of prickling epigastric pain. The symptoms suddenly attacked him two days after eating raw marine fish at Chonan-shi. By the gastrofiberscopic examination, a long white-yellowish nematode was found from the fundus region of stomach. The worm was 34.50 X 0.84 mm in size, and was identified as a 3rd stage larva of *Pseudoterranova decipiens* judging from the position of the intestinal cecum. This is the 12th confirmed case of human pseudoterranoviasis in Korea.

Key words: pseudoterranoviasis, gastrofiberscopy, Korea

Pseudoterranova decipiens, the seal nematode, has been found in many seas around the world (Bristow and Berland, 1992), including the Antarctic Ocean (Chai et al., 1995). While numerous cases of anisakiasis have been presented by many workers after the first human case report (Kim et al., 1971), only 11 cases among them were identified as *Pseudoterranova* type A larva (Seo et al., 1984; Lee et al., 1985; Im et al., 1990, 1995; Im and Shin, 1991; Sohn and Seol, 1994a; Lee et al., 1998; Koh et al., 1999). Recently, we have seen a case of gastric disorder caused by a larval *P. decipiens*. This paper deals with the 12th human case of pseudoterranoviasis in Korea.

The patient, residing in Chungju-shi,

Chungchungbuk-do, was a 34-year-old man. He was admitted to the Department of Internal Medicine in Konkuk University Hospital on Dec 13, 1994. The chief complaint of the patient was prickling epigastric pain and nausea, which developed two days after eating raw marine fish at Chonan-shi, Chungchungnam-do. He was diagnosed as having gastroenteritis. On physical examination, rebound tenderness was positive at the epigastrium, and no specific abnormal findings were revealed from laboratory examinations. Gastrofiberscopic examination was performed under the impression of anisakiasis. A long white, yellowish nematode larva invading the gastric mucosa was found in the fundus region and removed (Fig. 1A).

The recovered worm was fixed in 10% formalin, cleared in alcohol glycerine and mounted in glycerin jelly. The mounted specimen was observed and measured under a light microscope. The nematode larva is

• Received 3 November 2000, accepted after revision 4 January 2001.

*Corresponding author (e-mail; jaeran.yu@mail.kku.ac.kr)

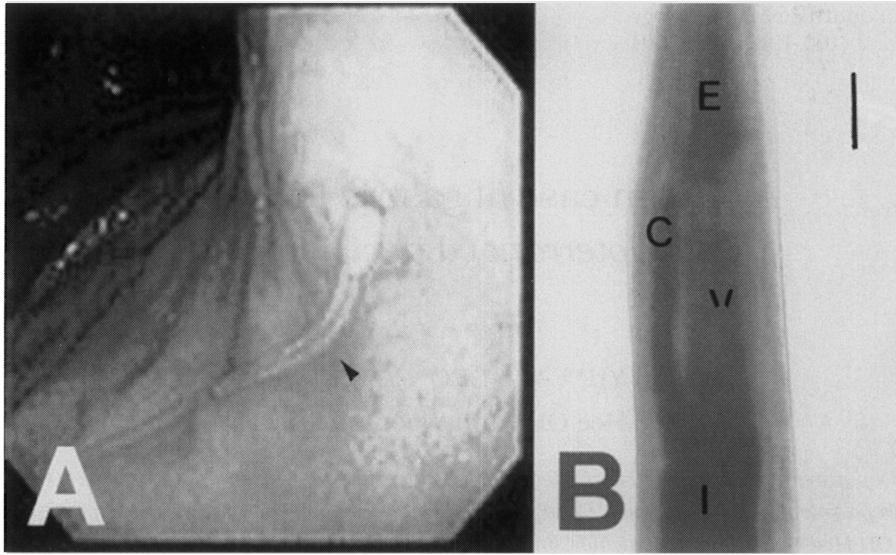

Fig. 1. The larva of *Pseudoterranova decipiens* found in the stomach of 34-year old patient. A, Gastrofundoscopic view of the present case showing a long white-yellowish larva penetrating the gastric mucosa in the fundus (arrowhead). B, Ventricular level of the worm showing the esophagus (E), ventriculus (V), intestine (I) and intestinal cecum (C). Bar = 300 μ m.

slender and the mouth is surrounded by three lips without a boring tooth. The intestinal cecum is stretched anteriorly to the level of one-third portion of the ventriculus (Fig. 1B). The tail is conical shaped, and reproductive organs are not developed.

The worm measured 34.50 mm long (L) and 0.84 mm wide (W). The total length of the esophagus (E) was 3.38 mm. The ventriculus (V), 1.25 mm long, is directly connected to the muscular esophagus (M), 2.13 mm long, without any appendage. The cecum (C) 1.13 mm, tail 0.12 mm. The morphological indices of the worm are as follows; $\alpha(L/W) = 27.60$; $\beta_1(L/E) = 10.21$; $\beta_2(L/M) = 15.81$; $\beta_3(L/V) = 27.60$; $\gamma(L/C) = 30.53$. From the morphological characteristics and indices, the worm is identified as the 3rd stage larva of *P. decipiens*.

The majority of human gastric anisakiasis reported in the literature is *Anisakis simplex* type A larvae (Sohn and Seol, 1994b). Therefore, most clinicians might be under the false impression that all anisakiasis are due to the infection with *Anisakis* type I larvae. In fact, many reports on anisakiasis overlooked the species identification. Sohn and Seol (1994b) mentioned that species identification had been done only in 38 out of 155 cases of

anisakiasis reported in Korea. Presumably, more cases of pseudoterranoviasis might have existed in Korea.

The present worm was diagnosed as *P. decipiens* based on the absence of ventricular appendage but the presence of an intestinal cecum. In addition, the worm has a cecum reaching beyond the one third anterior level of ventriculus and a mucron at posterior end, suggesting the 3rd stage.

The larva from this case, 34.50 mm long, was found two days after infection. The longest larva of *P. decipiens* reported in Korea was that of Lee et al. (1998), 42.6 mm long, and the duration of infection was three days. The next was that of Koh et al. (1999), 38.27 mm when it was found 16 days after ingesting raw marine fish. The length was 29.73 mm in the report of Sohn and Seol (1994a) where the duration of infection was two days, and 25.76 mm in the report of Seo et al. (1984), with a 6 hr duration. Except for the case of Lee et al. (1998), the length of *P. decipiens* larvae were roughly proportional to the duration of infection.

On the other hand, the length of *Anisakis* type I larvae did not exceed 25 mm in analyzing six cases of type I anisakiasis (Kim

et al., 1991; Sohn and Seol, 1994b; Jeong and Song, 1995). Seol et al. (1994) reported that the length of *Anisakis* type I larvae were within the range of 13.3-28.9 mm (mean: 19.5). Additionally, the length of *Anisakis* type I larvae extracted from the yellow corvina was ranged from 13.4 to 25.0 mm (mean: 20.7) (Chai et al., 1986). Considering these results, *P. decipiens* larvae seemed to be somewhat longer than those of *Anisakis* type I.

Third stage larvae of *P. decipiens* are frequently found in the muscle of cod (*Gadus morhua*) in areas where seal are present (Bratney et al., 1990). However, there is still no report on the fish intermediate host of *P. decipiens* in Korea. The previous cases suggested the possible infection source as *Sebastes inermis* (Sohn and Seol, 1994a), bleekeri or *Bothidae* sp. (Koh et al., 1999), squid and yellow corvina (Im and Shin, 1991). Chai et al. (1986) investigated the yellow corvina (*Pseudosciaena manchurica*) from a local market in Seoul for the presence of *P. decipiens* larvae, but only *Anisakis* type I (80.4%) and *Contracaecum* (19.6%) were extracted. From *Anago anago* (*Astroconger myriaster*) purchased in Noryangin Market, the larvae of *P. decipiens* were not found either (Chai et al., 1992).

In Japan, marine fish such as halibut, cod (Alaska pollack), sailfin sand fish, nurt smelt and arctic smelt were reported to be fish host of *P. decipiens* (Nagano, 1989). In addition, a coalfish had been reported as a source of *P. decipiens* infection in France (Pinel et al., 1996). It is apparent that more research is needed to determine the infection status of market fish with marine nematodes, with special reference to *P. decipiens* in Korea.

REFERENCES

- Bratney J, Bishop CA, Myers RA (1990) Geographic distribution and abundance of *Pseudoterranova decipiens* (Nematoda: Ascaridoidea) in the musculature of Atlantic cod (*Gadus morhua*) from Newfoundland and Labrador. *Can Bull Fisheries Aquatic Sci* **222**: 67-82.
- Bristow GA, Berland B (1992) On the ecology and distribution of *Pseudoterranova decipiens* (Nematoda: Anisakidae) in an intermediate host, *Hippoglossoides platessoides*, in Northern norwegian waters. *Intern J Parasitol* **22**: 203-208.
- Chai JY, Chu YM, Sohn WM, Lee SH (1986) Larval anisakids collected from the yellow corvina in Korea. *Korean J Parasitol* **24**: 1-11.
- Chai JY, Cho SR, Kook J, Lee SH (1992) Infection status of the sea eel (*Astroconger myriaster*) purchased from the Noryangjin fish market with anisakid larvae. *Korean J Parasitol* **30**: 157-162.
- Chai JY, Guk SM, Sung JJ, et al. (1995) Recovery of *Pseudoterranova decipiens* (Anisakidae) larvae from codfish of the Antarctic Ocean. *Korean J Parasitol* **33**: 231-4.
- Im KI, Shin HJ, Kim BH, Moon S (1995) Gastric anisakiasis cases in Cheju-do, Korea. *Korean J Parasitol* **33**: 179-186.
- Im KI, Shin HJ (1991) Morphological observation of *Terranova* sp. larva found in human stomach wall. *Yonsei Rep Trop Med* **22**: 35-41.
- Im IK, Yong TS, Shin HJ, et al. (1990) Gastric anisakiasis in Korea with review of 47 cases. *Yonsei Rep Trop Med* **21**: 1-7.
- Jeong H, Song SB (1995) Gastric anisakiasis. Report of four cases and Review of literature. *Proceed Doctor's Assoc Pusan* **31**: 1-5.
- Kim CH, Chung BS, Moon YI, Cun SH (1971) A case report on human infection with *Anisakis* sp. in Korea. *Korean J Parasitol* **9**: 39-43.
- Kim SE, Kim SL, Lee KS, et al. (1991) Nine cases of acute gastric anisakiasis. *Korean J Gastroenterol* **23**: 866-872.
- Koh MS, Huh S, Sohn WM (1999) A case of gastric pseudoterranoviasis in a 43-year old man in Korea. *Korean J Parasitol* **37**: 47-49.
- Lee AH, Kim SM, Choi KY (1985) A case of human infection with the larva of *Terranova* type A. *Korean J Pathol* **19**: 463-467.
- Lee IH, Jang S, Lee CY, et al. (1998) A case of human infection of the larvae from *Pseudoterranova decipiens*. *Korean J Gastrointest Endoscopy* **18**: 732-736.
- Nagano K (1989) In gastric anisakiasis in Japan-Epidemiology, diagnosis, treatment, Ishikura H, Namiki M (eds). pp 133-140. Springer-verlag, Tokyo, Japan.
- Pinel C, Beaudevin M, Chermette R, et al. (1996) Gastric anisakidosis due to *Pseudoterranova decipiens* larva. *Lancet* **347**: 1829.
- Seo BS, Chai JY, Lee SH, et al. (1984) A human case infected by the larva of *Terranova* type A

in Korea. *Korean J Parasitol* **22**: 248-252.
Seol SY, Ok SC, Pyo JS, et al. (1994) Twenty cases of gastric anisakiasis caused by *Anisakis* type I larva. *Korean J Gastroenterol* **26**: 17-24.
Sohn WM, Seol SY (1994a) A human case of

gastric anisakiasis by *Pseudoterranova decipiens* larva. *Korean J Parasitol* **32**: 53-56.
Sohn WM, Seol SY (1994b) A case of acute intestinal anisakiasis caused by *Anisakis* type I larva. *Inje Med J* **15**: 355-359.