

## Neuroimaging of the Wernicke–Korsakoff Syndrome

Edith V. Sullivan<sup>1,\*</sup> and Adolf Pfefferbaum<sup>1,2</sup>

<sup>1</sup>Department of Psychiatry & Behavioral Sciences, Stanford University School of Medicine, Stanford, CA, USA; <sup>2</sup>Neuroscience Program, SRI International, Menlo Park, CA, USA

\*Corresponding author: Department of Psychiatry & Behavioral Sciences, Stanford University School of Medicine, Stanford, CA 94305, USA.  
Tel: +1-650-498-7328; Fax: +1-650-859-2743; E-mail: edie@stanford.edu

**Abstract — Aim:** Presented is the neuroradiological signature of acute Wernicke’s encephalopathy (WE), derived from different types of magnetic resonance imaging (MRI) sequences. WE results from thiamine depletion, and its most typical antecedent is chronic alcohol dependence. Brain regions observed with *in vivo* MRI affected in acute WE include the mammillary bodies, periaqueductal and periventricular gray matter, collicular bodies and thalamus. These affected areas are usually edematous and are best visualized and quantified with MRI sequences that highlight such tissue. Following the acute WE phase and resolution of edema and inflammation of affected brain tissue, WE, if not adequately treated with thiamine repletion, can herald Korsakoff’s syndrome (KS), with its symptomatic hallmark of global amnesia, that is, the inability to commit newly encountered (episodic) information to memory for later recall or recognition. **Methods:** Neuropathology of KS detectable with MRI has a different neuroradiological signature from the acute stage and can be observed as tissue shrinkage or atrophy of selective brain structures, including the mammillary bodies and thalamus and ventricular expansion, probably indicative of atrophy of surrounding gray matter nuclei. Quantification of these and additional gray matter structures known to underlie global amnesia reveal substantial bilateral volume deficits in the hippocampus, in addition to the mammillary bodies and thalamus, and modest deficits in the medial septum/diagonal band of Broca. The infratentorium is also affected, exhibiting volume deficits in cerebellar hemispheres, anterior superior vermis and pons, contributing to ataxia of gait and stance. **Results:** Consideration of WKS structural brain changes in the context of the neuropathology of non-WKS alcoholism revealed a graded pattern of volume deficits, from mild in non-WKS alcoholics to moderate or severe in WKS, in the mammillary bodies, hippocampus, thalamus, cerebellum and pons. The development and resolution of brain structures affected in acute, chronic and treated WE was verified in longitudinal MRI study of rats that modeled the interaction of extensive alcohol consumption and thiamine depletion and repletion. **Conclusions:** Thus, neuroradiological examination with MRI is valuable in the diagnosis of acute WE and enables *in vivo* tracking of the progression of the brain pathology of WE from the acute pathological phase to resolution with thiamine treatment or to progression to KS without treatment. Further, *in vivo* MRI facilitates translational studies to model antecedent conditions contributing to the development, sequelae and treatment of WE.

### INTRODUCTION

This report focuses on *in vivo* characterization of the acute and chronic brain lesions associated with Wernicke’s encephalopathy (WE) detected with different forms of structural MRI, with particular emphasis on sequences with sensitivity to the edematous lesions marking WE. Although studies of MR spectroscopy (MRS) and functional MRI (fMRI) have been conducted in WE, these modalities are less often available than structural MRI in clinical settings and so have been less useful diagnostically. Further, task-based fMRI would be difficult to impossible to conduct in the acute, confusional phase of WE. Therefore, neither MRS nor fMRI studies are reviewed herein. Because of WE’s close relationship with Korsakoff’s syndrome (KS), examples of MR images and new quantitative MRI analysis of KS are featured. Also presented is a hypothesis about the etiology of the heterogeneity of neuro-radiological and behavioral features of the WE–KS complex.

### ACUTE WE: AETIOLOGIES AND CLINICAL SIGNS

Classically, acute thiamine deficiency-associated WE is marked neuropathologically by lesions of periventricular nuclei, hypothalamic nuclei, tectal plate and thalamus, which are caused by thiamine (vitamin B1) deficiency and result in WE’s cardinal signs of ophthalmoplegia, nystagmus, ataxia and confusional state (as noted in Victor *et al.*, 1971, 1989). The acute WE condition, when left untreated with thiamine or if treated incompletely or too late, can herald profound, debilitating global amnesia marking KS. Another form of WE, beriberi, is also

caused by a thiamine-deficient diet but usually has a more insidious progression; beriberi causes damage to central and peripheral nervous systems, musculature and cardiovascular system (Victor *et al.*, 1989).

Clinically relevant thiamine deficiency (Bender and Schilder, 1933; Jolliffe *et al.*, 1941) and evolving WE can result from conditions that restrict eating, such as orofacial cancers, or limit adequate vitamin absorption, such as gastric bypass surgery, gastric and colon cancer, hyperemesis gravidarum or starvation by choice or associated with sepsis, surgical complications and coma (for review of physiological mechanisms of thiamine deficiency, see Martin *et al.*, 2003; Thomson and Marshall, 2006; Sechi and Serra, 2007). Infarction of the mammillothalamic tracts is another antecedent of WE (Yoneoka *et al.*, 2004). By far the most common cause of thiamine deficiency throughout the world is alcoholism (Thomson, 2000), as described in landmark studies of alcoholic WE–KS (Victor *et al.*, 1971; Jarho, 1973; Harper *et al.*, 1986, 1995). Alcoholics are at special risk for thiamine deficiency because of the poor diet associated with their lifestyle and because chronic alcoholism compromises thiamine absorption from the gastrointestinal tract, impairs thiamine storage and may reduce thiamine phosphorylation, essential for cellular function (Thomson *et al.*, 1987; Todd and Butterworth, 1999; Thomson, 2000; Lieber, 2003; Martin *et al.*, 2003). Severe or insufficiently treated cases may show the enduring memory impairment and ataxia defining KS (Victor *et al.*, 1959; Talland, 1965; Butters and Cermak, 1980; Kopelman, 1995). Although WE does not necessarily evolve into KS if adequately treated (Victor *et al.*, 1971, 1989; Caine *et al.*, 1997; Thomson *et al.*, 2002), it remains controversial whether KS can develop without WE and whether

mild forms of neuropsychological sequelae arise from repeated bouts of thiamine deficiency or inadequate treatment of such episodes.

#### ACUTE WE: NEURORADIOLOGICAL SIGNS

Noninvasive neuroradiological examination of WE dates to the 1970s. Early studies used computed tomography (CT) scanning and revealed ventricular enlargement, especially of the third ventricle (Escobar *et al.*, 1983; McDowell and LeBlanc, 1984; Mensing *et al.*, 1984; Shimamura *et al.*, 1988) but were largely unable to detect edema or focal damage (Gotze *et al.*, 1978; Gallucci *et al.*, 1990). The introduction of MR imaging with its exquisite sensitivity to tissue water content and mobility enabled visualization of acute and chronic radiological signs of neuropathology not visible on CT (Antunez *et al.*, 1998). In some sequences, the MR signal of selective brain structures is hyperintense, indicative of high water content, present in WE because of the edematous nature of the lesions. A direct comparison of CT and MRI in the detection of WE-related neuropathology identified low-density signal abnormalities on CT in the paraventricular regions of thalamus in only 2 of 15 WE patients examined, whereas MRI identified abnormality in this thalamic region in 7 patients of this WE group. Additional affected areas included periaqueductal gray matter in 6 patients and mammillary body shrinkage in 6 WE and 4 of 15 non-WE alcoholic patients. Thus, *in vivo* neuroimaging has been instrumental in revealing WE-like neuropathology in alcoholics who do not present with the obvious signs of WE (Sullivan, 2003; Sullivan and Pfefferbaum, 2005). Overall, although the sensitivity of MRI in detecting WE was only 53%, the specificity was 93% (Antunez *et al.*, 1998). Fig. 1 presents an exemplary comparison of CT and different MRI sequences.

MR techniques used to enhance visualization of edematous lesions were initially based on T2-weighted late-echo sequences, which are acquired after the majority of the tissue signal has decayed but while the signal of unbound water remains robust (for review, see Bigler, 1996). The most obvious neuroradiological sign of acute WE, regardless of etiology, is bilateral hyperintensity on late-echo MRI, generally occurring in gray matter tissue of the mammillary bodies, anterior and medial nuclei of the thalamus, periventricular gray matter, inferior and superior colliculi (e.g. nonalcoholics: Doraiswamy *et al.*, 1994; Chu *et al.*, 2002; Unlu *et al.*, 2006; Zhong *et al.*, 2005) (alcoholics: Schroth *et al.*, 1991) and occasionally cerebellum (Shear *et al.*, 1996; Nicolas *et al.*, 2000; Sullivan *et al.*, 2000; Bae *et al.*, 2001). These observations are consistent with postmortem reports (e.g. Torvik *et al.*, 1982, 1986; Harper and Kril, 1988, 1990; Kril *et al.*, 1997; Baker *et al.*, 1999). The bilateral distribution of the neuropathology may contribute to the severity of the clinical signs and symptoms. Although the pons is not usually implicated in WE, an MR study examining T2 relaxation time, a measure of interstitial fluid reflecting axonal and myelin integrity, provided evidence of excessive fluid in the central pons of patients with alcoholic WKS (Sullivan and Pfefferbaum, 2001). Predictors of prolonged relaxation time in non-KS alcoholics in this study were hematological measures of nutritional status, e.g. macrocytic anemia and cognitive fluency.

The development of the MR fluid-attenuated inversion recovery (FLAIR) sequence provided significant improvement over the conventional T2 approach by incorporating additional T1 contrast mechanisms. An advantage of the FLAIR approach is that it essentially eliminates only signal with T1 characteristics of CSF, including in regions of non-tissue CSF, such as sulci and ventricles, and therefore enhances the conspicuity of the signal in boggy, edematous tissue. Several case studies have published *in vivo* FLAIR images of acute WE (Maeda *et al.*, 1995; Ashikaga *et al.*, 1997). An early study of a woman with hyperemesis gravidarum revealed high signal intensity of the mammillary bodies and hypothalamus; following thiamine treatment, although the high signal intensity resolved, the mammillary bodies shrank (Maeda *et al.*, 1995). A series of six cases of nonalcoholic WE studied with FLAIR revealed hyperintense signal in the tissue around the aqueduct, third ventricle, floor of the fourth ventricle, anterior ventricular caps and medial thalami; follow-up examination noted recovery in the four cases without cortical damage but not in the two cases with such damage (Zhong *et al.*, 2005).

MR diffusion-weighted imaging (DWI), in which signal from freely diffusing water is suppressed, is another MRI method that has proved sensitive to the detection of WE brain pathology. An example of WE lesions with DWI is presented in Fig. 1. Paradoxically, the edematous lesions of WE, which would be expected to have high levels of diffusivity and have their signal suppressed with DWI, are instead hyperintense. This is an example of the 'T2 shine-through effect', in which tissue with long T2 value is bright (Koch and Norris, 2005); thus, the bright signal, rather than representing low diffusivity, reflects the opposite. In addition to the periventricular and thalamic tissue abnormalities typically identified with WE (Halavaara *et al.*, 2003; Unlu *et al.*, 2006), one case study concluded that bright signal on DWI was caused by abnormally low diffusivity in the cerebellum. Even though the diffusivity abnormality in the cerebellum resolved with thiamine repletion, noted at a 3-month follow-up study, associated motor impairment persisted (Lapergue *et al.*, 2006). DWI-increased signal intensity, confirmed as decreased diffusivity with apparent diffusion coefficient (ADC) images, in affected brain regions has been reported in two studies of acute WE (Halavaara *et al.*, 2003; Lapergue *et al.*, 2006). Because interpretation of DWI can be confounded by the T2 shine-through effect, DWI is probably of greatest value when accompanied by ADC imaging for quantitative assessment of the water diffusion. Together, the two techniques provide a method for characterizing the evolution of WE lesions from early edematous high diffusivity through later atrophic low diffusivity.

Figures 1 and 2 present FLAIR images of an acute WE case, a 35-year-old man with schizophrenia, found lethargic and confused in his apartment. He had suffered weight loss from inadequate nutrition. Examination revealed failure of horizontal gaze and ataxia of gait; management included daily doses of intravenous thiamine 100 mg. This case is striking because all neuropathological indices are present, and the lesions are bilateral and visible as signal hyperintensities. The structures affected in this case of WE are the mammillary bodies, periventricular gray matter, thalamus, inferior colliculi and fornix.

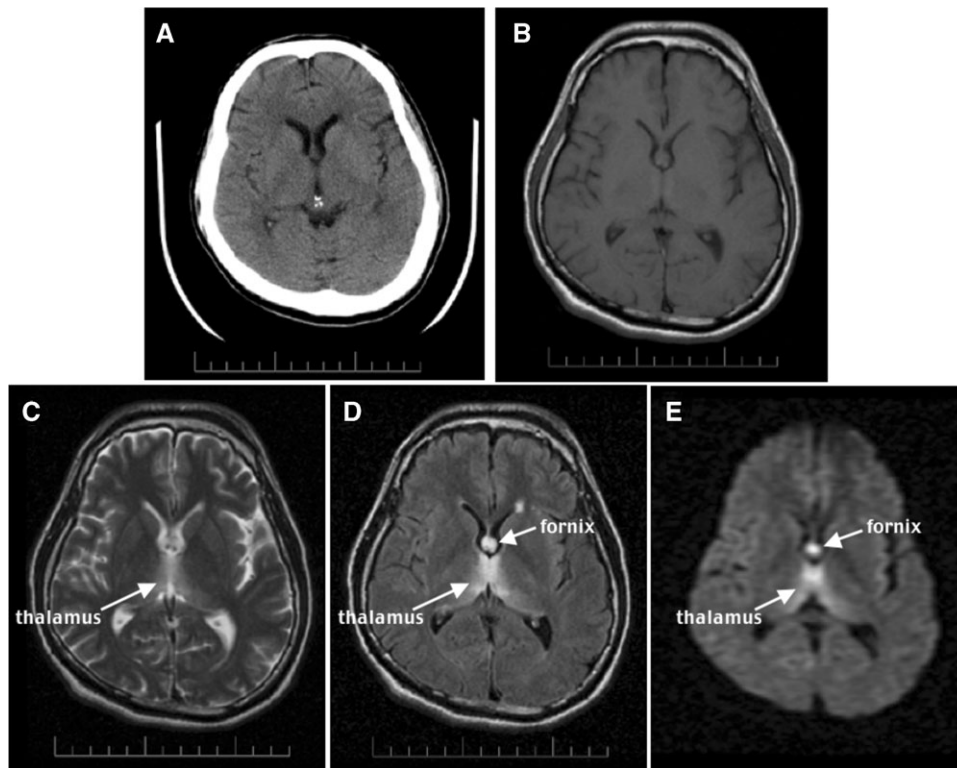

Fig. 1. CT and MR images of an acute 35-year-old man with schizophrenia and acute nutritional deficiency-induced WE. (A) Axial CT at the level of the lateral ventricles. (B–E) Axial MR images at a similar level to the CT. (B) A proton density-weighted image. (C) A T2-weighted late-echo fast spin echo (FSE) image. (D) A fluid-attenuated inversion recovery (FLAIR) image. (E) A diffusion-weighted image (DWI). Note the hyperintensity of the fornix and thalamus, especially in D and E, less so in C, and lack of lesion conspicuity in A and B.

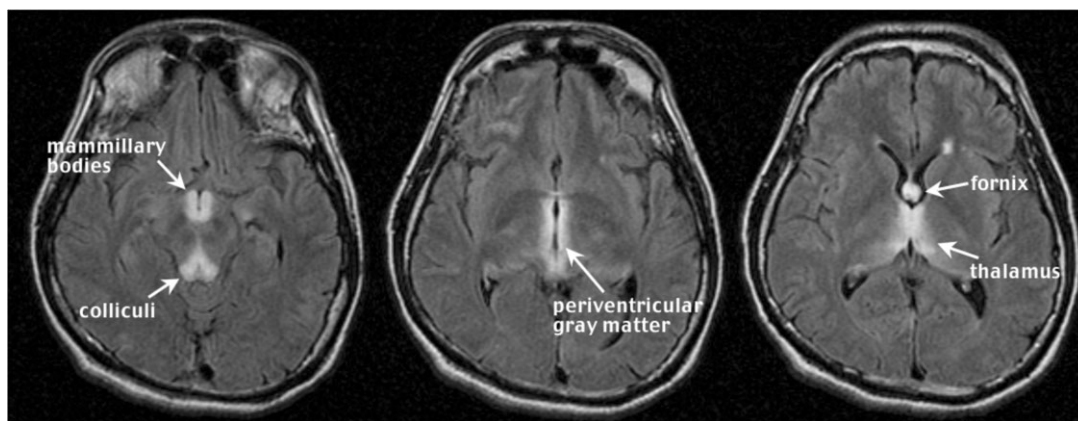

Fig. 2. Three contiguous FLAIR images (5 mm thick with a 2.5 mm skip) of the acute WE case in Fig. 1. Note the hyperintense signal in the mammillary bodies and colliculi (left), periventricular gray matter (middle), and fornix and thalamus (right).

#### SEQUELAE OF WE: NEURORADIOLOGICAL SIGNS OF ALCOHOLIC WERNICKE–KORSAKOFF SYNDROME

Despite the utility of neuroimaging in diagnosing WE and in identifying the loci and extent of damage, MRI examination often post-dates the acute phase marked by edema and inflammation of affected brain tissue. In this later phase, targeted

structures, notably the mammillary bodies, become atrophic (Charness and DeLaPaz, 1987; Sheedy *et al.*, 1999) and assume a different neuroradiological signature from the acute stage. This acute to chronic progression can be tracked with *in vivo* MRI. A gross morphological view of alcoholism-related WKS reveals cortical thinning, sulcal widening and ventriculomegaly (Fig. 3). More detailed examination reveals regional structural

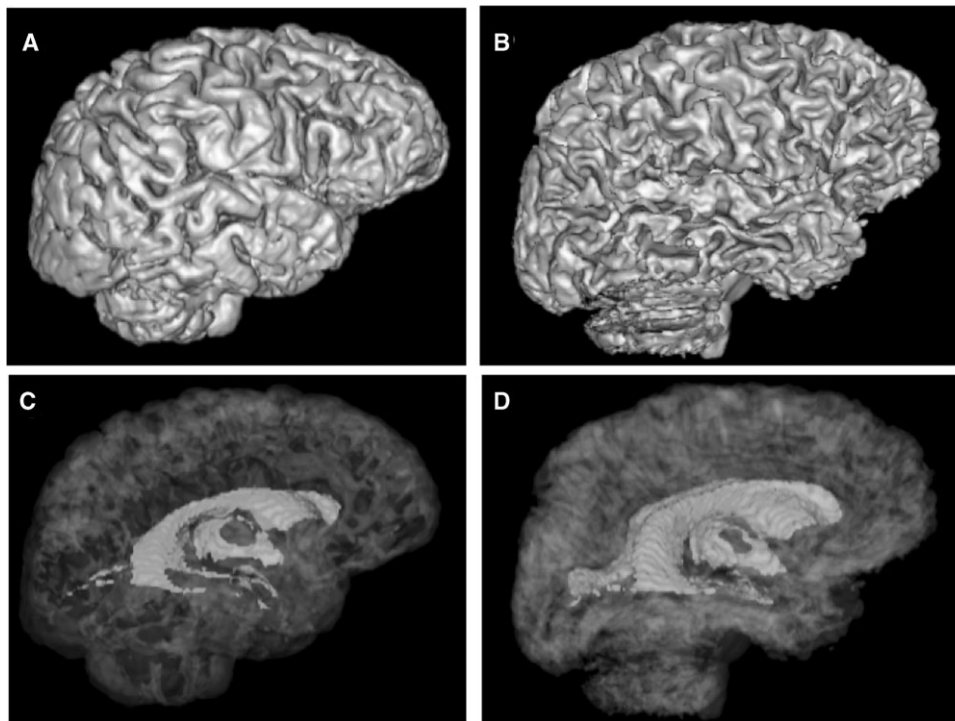

Fig. 3. Surface rendered brains (top) and rendered ventricular system (bottom, green) of a 59-year-old healthy man (A and C) and a 53-year-old man with WKS (B and D). Note the shrinking of the cortical gyri and widening of the sulci (B) and expansion of the ventricles (D) of the WKS compared with the control (A and C).

volume deficits, consistent with postmortem-identified atrophy and prominent in thalamus and mammillary bodies (Fig. 4).

*Uncomplicated alcoholism to WKS: a graded effect of brain structural volume deficits*

The WKS structural brain changes noted above must be considered in the context of the neuropathology of non-WKS alcoholism. In Fig. 5 we present an examination of the potential compounded effects of chronic alcoholism, WE and KS on brain structure and function in individuals with alcohol-related KS, 'uncomplicated' alcoholism and healthy controls. Selective brain structures were manually identified on MRI to permit volumetric quantification. Description of the MRI sequences used and MRI quantification procedures have been published: volumetric SPGR for mammillary bodies (Sullivan *et al.*, 1999), thalamus (Sullivan *et al.*, 2003, 2004), medial septum/diagonal band (MD/DB) (Sullivan *et al.*, 2005), cerebellum (Sullivan *et al.*, 2000) and pons (Sullivan *et al.*, 2003, 2004); and coronal, dual-echo spin-echo images for the hippocampus (Sullivan *et al.*, 1995). Regional brain volumes were adjusted for normal variation in intracranial volume and age and expressed as standardized Z-scores, where the expected mean of the controls was 0 (standard deviation = 1); thus, low scores reflect smaller volumes than would be expected for a particular intracranial volume and age, and the mean Z-scores also reflect the effect size. All KS patients had been alcohol dependent, were abstinent from alcohol at examination and met retrospective, chart review criteria for WE (Caine *et al.*, 1997). Neuropsychological tests assessed multiple functional domains, targeting executive functions, declarative and procedural memory, visuospatial abilities and postural stability,

and revealed severe to profound deficits in the KS group in memory for new material and gait and balance with sparing of general intelligence, short-term memory and visuoperceptual implicit learning (Fama *et al.*, 2004, 2006; Sullivan *et al.*, 2000). This pattern of functional sparing and impairment is consistent with KS (also see paper in this issue by Kopelman).

MRI indicated graded regional brain volume shrinkage (Fig. 5a and b), where deficits of uncomplicated alcoholics were significant (generally about 0.5 standard deviation deficit) but less severe than those of KS (generally ~1–2 standard deviation deficit) in the mammillary bodies (Shear *et al.*, 1996; Sullivan *et al.*, 1999), thalamus (this report), pons (this report), cerebellar hemispheres and anterior superior vermis (V1 of Fig. 5b) (Sullivan *et al.*, 2000). Contrary to traditional belief and evidence (Squire *et al.*, 1990; Visser *et al.*, 1999; Reed *et al.*, 2003), we observed bilateral deficits in the anterior hippocampus of alcoholics with WKS (Fig. 5a). As an additional neuropathological context, we compared the hippocampal volumes of KS with those of Alzheimer's disease (AD) patients, whose neuroradiological hallmark is severe hippocampal volume loss (Sullivan and Marsh, 2003). We found that the KS group exhibited a deficit in hippocampal volumes bilaterally equivalent to that observed in the patients with AD and more than twice that we previously observed in nonamnestic alcoholic patients (Sullivan *et al.*, 1995). Relations between the amnesia index and hippocampal volumes but not volumes of the mammillary bodies or the temporal cortex, despite tissue deficits in both structures, support the relevance of the hippocampal volume to the amnesia of KS (Sullivan and Marsh, 2003); further, performance on tests requiring historical event naming

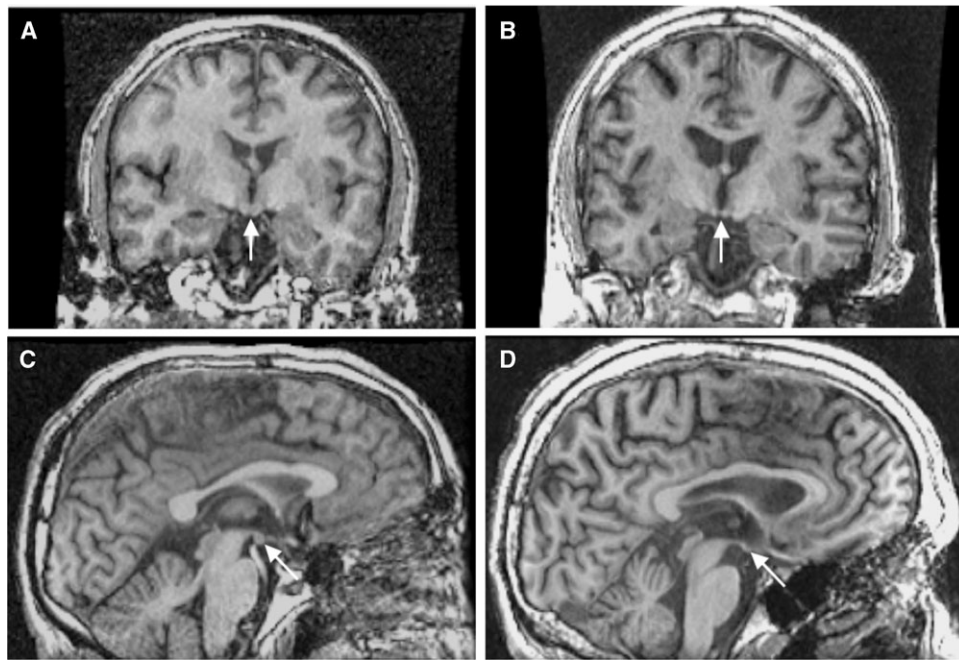

Fig. 4. T1-weighted SPGR images of the healthy (left panel) and WKS (right panel) men in Fig. 3. Note the shrunken mammillary bodies (arrows) in the WKS (B and D) compared with the control (A and C).

and sequencing (i.e. non-declarative memory) related to frontoparietal white matter volumes (Fama *et al.*, 2004). Volume of the medial septum/diagonal band of Broca was modestly reduced in KS (Fig. 5a), suggesting that volume loss and potential cholinergic compromise due to damage in this nuclear complex may also contribute to the KS amnesic syndrome (cf., Butters and Stuss, 1989; De Rosa and Sullivan, 2003; Sullivan *et al.*, 2005).

The graded deficits in regional brain volumes from uncomplicated alcoholics without KS are substantially less than in alcoholics with WE or KS (cf., Blansjaar *et al.*, 1992; Charness, 1993, 1999; Sullivan, 2000; Mulholland *et al.*, 2005) or even Alzheimer's disease (Charness and DeLaPaz, 1987). This pattern, however, implicates nutritional deficiency as a mechanism of alcoholic regional brain volume shrinkage and ventricular expansion, which can be examined in humans only with naturalistic observational methods.

#### *Factors contributing to brain abnormalities in alcoholic WKS*

That brain regions outside of those traditionally associated with thiamine depletion were affected in both uncomplicated and KS alcoholics suggests a role for alcoholism alone or nutritional deficiencies in interaction with continued drinking as mechanisms for the brain abnormalities. Indeed, multiple subclinical bouts of thiamine or other nutritional deficiencies in alcoholism may contribute to the graded effect of brain regional volume deficits and to heterogeneity of presenting signs and neuro-radiological profile (cf., Blansjaar and Van Dijk, 1992). Because sustained heavy drinking frequently occurs at the expense of eating (Santolaria *et al.*, 2000), alcoholics prone to intermittent binge drinking are at risk for nutritional depletion. A recent report on the association between alcohol drinking pattern and

diet quality in a representative sample of the US population found diet quality was poorest among the highest-quantity–lowest-frequency drinkers and best among the lowest-quantity–higher-frequency drinkers. When alcohol consumption was expressed as average drinks per day, no association with diet was seen (Breslow *et al.*, 2006). A study of recent nutritional intake in a small sample of heavy drinkers found that ~60% of energy intake came from alcohol and intake of vitamins fell below recommended norms (Manari *et al.*, 2003). Nutritionally based anemia (probably folate deficiency) in alcoholics has been associated with deficits in cortical white matter volume (Pfefferbaum *et al.*, 2004), whereas hematological indices improved with short-term sobriety and nutritional supplementation related to concurrent reduction of ventricular enlargement. Hematocrit and hemoglobin levels at discharge from a 28-day inpatient rehabilitation program discriminated patients who maintained sobriety from those who relapsed over the ensuing months. This finding may reflect the common sense observation that patients who are better fortified physically at the end of treatment will be better equipped for maintaining sobriety.

Because alcoholism is a chronic disorder, often spanning decades, the interaction of aging-related involuntional brain changes must be considered when interpreting the effects of alcoholism. Cortical gray and white matter may sustain long-term volume shrinkage and even loss (Jernigan *et al.*, 1991; Pfefferbaum *et al.*, 1992), especially in the prefrontal cortex (De Bellis *et al.*, 2005) of older alcoholics (Pfefferbaum *et al.*, 1997; Cardenas *et al.*, 2005). Although alcohol-related brain abnormalities are partially reversible with prolonged sobriety (Carlen *et al.*, 1978; Schroth *et al.*, 1988; Pfefferbaum *et al.*, 1995, 1998; Mann *et al.*, 1999; O'Neill *et al.*, 2001; Parks *et al.*, 2002; Gazdzinski *et al.*, 2005), the extent to which

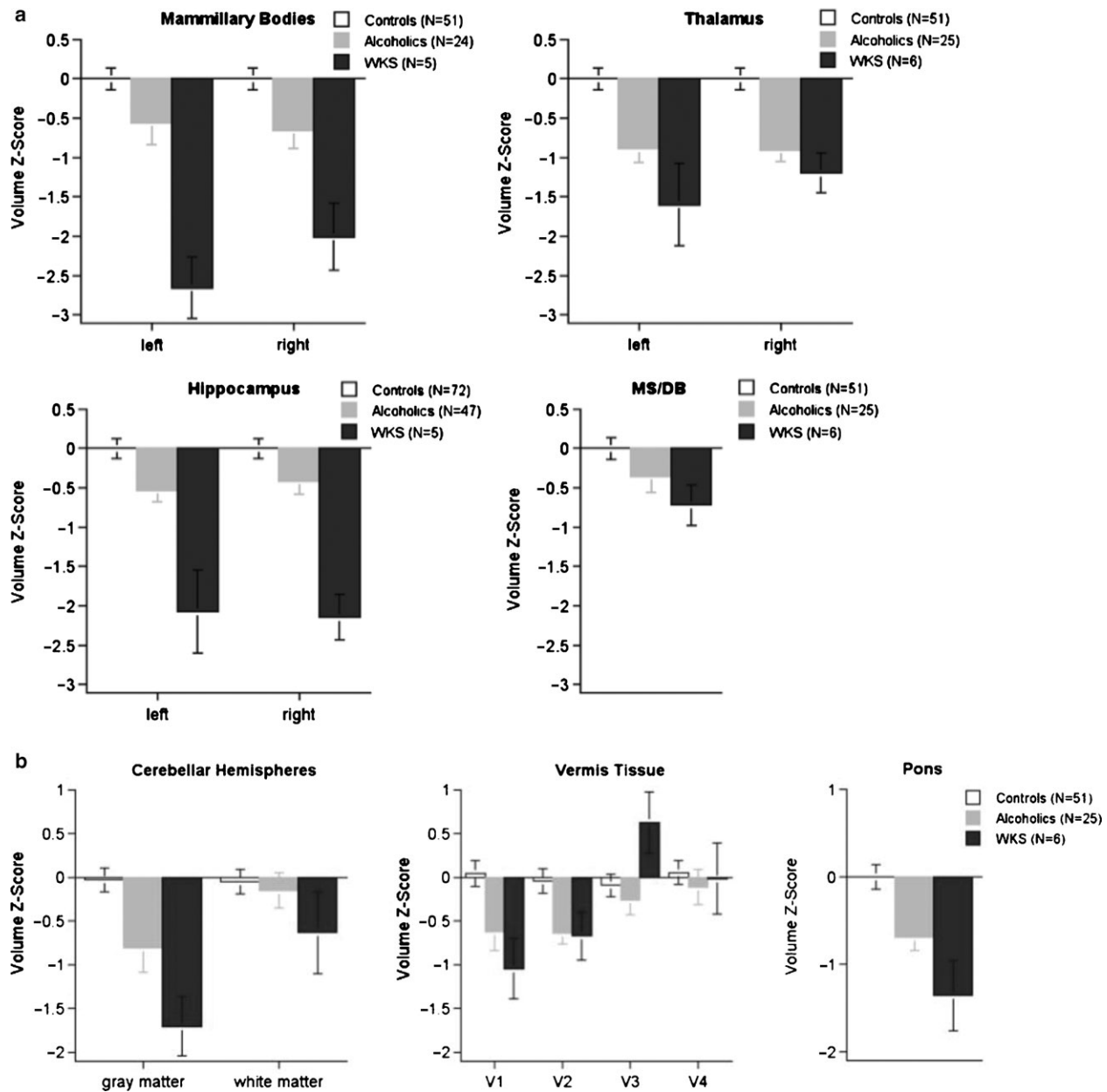

Fig. 5. (a) Mean  $\pm$  SE of volumes of brain structures considered to subservise memory for new information: healthy controls (white), uncomplicated alcoholics (gray) and alcoholic WKS (black). All volumes are expressed as standardized Z-scores, adjusted for normal variation in intracranial volume and age. The expected value of the controls is 0 (standard deviation = 1); low values of volume in the alcoholic and WKS groups reflect volume deficits. A graded effect of uncomplicated alcoholism to WKS is present for each of these brain structures but is statistically significant for the mammillary bodies and hippocampus. These four brain structures are considered to contribute to the support of declarative memory, that is, memory for new information; profound impairment in declarative memory is characteristic of WKS. (b) Mean  $\pm$  SE of volumes of brain stem structures. The pons, cerebellar hemispheres and vermis each demonstrate a trend toward a graded effect from uncomplicated alcoholism to WKS.

KS can recover is controversial. Incomplete recovery of affected neural structures and systems are candidate substrates for the enduring cognitive and motor impairments defining alcoholic WE and KS as well as 'uncomplicated' alcoholism. Whether thiamine deficiency is a necessary or sufficient cause of alcoholism-related brain volume and neuropsychological deficits remains a question in humans but is amenable to a systematic study in animals. Conversely, whether alcoholics who, while continuing to drink, achieve good physical condition with exercise and maintain adequate nutrition can escape

or at least reduce the neurological throes of alcoholism remains a consideration.

#### ANIMAL MODEL OF WE: NEURORADIOLOGICAL CONFIRMATION OF ACUTE AND CHRONIC PHASES

Animal models of the brain lesions marking the thiamine deficiency syndrome have typically revealed subsets of the lesions noted in humans [reviewed by Witt (1985),

Martin *et al.* (2003)), involving the thalamus, superior and inferior colliculi, and hypothalamic nuclei. Because dietary deficiency alone requires a month or longer to deplete thiamine stores, a standard approach to shorten experimental time is administration of the thiamine antagonist, pyriethamine (Langlais, 1995). Studies using pyriethamine-induced thiamine deficiency (Langlais and Savage, 1995; Langlais and Zhang, 1997; Savage *et al.*, 1999; Pitkin and Savage, 2001, 2004) have demonstrated characteristic neuropathology and behavioral deficits in animal models. For example, significant shrinkage of the corpus callosum was induced several months after only a single bout of pyriethamine-induced thiamine deficiency (Langlais and Savage, 1995). Ultrastructural studies show splitting of myelin sheaths and swelling of periaxonal spaces within the cerebral cortex of pyriethamine-treated rats (Takahashi *et al.*, 1988). Some have demonstrated an enhancement of thiamine deficiency pathology by alcohol (Zimitat *et al.*, 1990; He *et al.*, 2007), and others have shown that the thiamine deficiency does not need to be complete to have untoward effects (Pires *et al.*, 2001; Bruce *et al.*, 2003).

Neuroimaging with MR methods provides the means for repeated, longitudinal *in vivo* high-resolution surveys of the whole brain and its structures that can be analyzed with a variety of approaches, including longitudinal examinations before and after treatment. The earliest neuroimaging experiments using rodent models of thiamine deficiency to produce WE were conducted at 1.5T (Pentney *et al.*, 1993) and reported volume enlargement of lateral ventricles followed by normalization with a thiamine-enriched diet (Acara *et al.*, 1995). Glucose administration to thiamine-deficient rats produced the untoward effect of blood-brain barrier impairment, observed with contrast-enhanced T1-weighted MR images (Zelaya *et al.*, 1995). Using T2-weighted MR imaging to emphasize the tissue free-water concentration, hyperintensities in the hippocampus as well as in the thalamus, hypothalamus and collicular bodies were visible and exacerbated by glucose infusion; some lesions noted as hyperintensities endured for a month (Jordan *et al.*, 1998).

Neuropathological and MRI studies of pyriethamine-induced thiamine deficiency yield inconsistent results with regard to the timing of lesion development and resolution. Langlais and colleagues report white matter and cortical lesions without mammillothalamic involvement at the time of ataxia and righting reflex impairment, with mammillothalamic lesions emerging only after seizure development (Langlais and Zhang, 1997). Nixon and colleagues (Jordan *et al.*, 1998) describe MRI evidence of mammillothalamic and hippocampal involvement at the time of ataxia and righting reflex impairment. The contradiction may reside in differential sensitivity of the two methods. It may be that the histopathology was insensitive to the initial edematous mammillothalamic process, whereas the T2-weighted structural MRI was insensitive to the white matter pathology. Implementation of MR diffusion tensor imaging for the assessment of regional white matter microstructural integrity in combination with high resolution MRI for macrostructural measurement in longitudinal study may serve to resolve inconsistent *in vivo* and postmortem results.

We conducted a longitudinal MRI study of thiamine deficiency in alcohol-preferring rats (Pfefferbaum *et al.*, 2007). Half the sample had voluntarily consumed large amounts of alcohol prior to thiamine manipulation, and the other half had never been exposed to alcohol ('water' control), but both groups

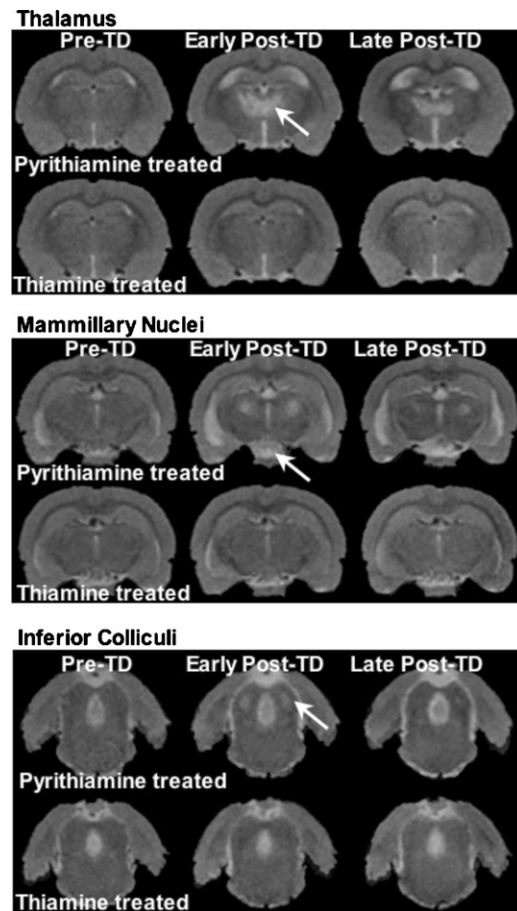

Fig. 6. Left: T2-weighted late-echo fast spin echo (FSE) images of a thiamine-deficient (TD) WE model in rats. Animals were treated with pyriethamine (top images of each panel) or thiamine supplementation (bottom images of each panel). Images on the left of each panel are pre-treatment (pre-TD); images in the middle are early post-treatment (post-TD); and images on the right are late post-treatment (late post-TD) after thiamine repletion. Early post-TD, hyperintense lesions are prominent in the thiamine-deficient (pyriethamine-treated) rats in the thalamus, mammillary nuclei and inferior colliculi. Late post-TD after thiamine repletion, the thalamus showed some recovery, the mammillary nuclei remained affected and the inferior colliculi showed complete recovery.

had had free access to rat chow, which was adequately enriched with thiamine and other required vitamins and minerals (Pfefferbaum *et al.*, 2006; Sullivan *et al.*, 2006). Following the alcohol exposure arm of the experiment, both samples of rats were given a thiamine-depleted diet for 14 days, and all received daily intraperitoneal injections of either thiamine or pyriethamine, resulting in a four-group design depending on historical exposure to alcohol and current exposure to pyriethamine: alcohol + pyriethamine, alcohol + thiamine, water + pyriethamine and water + thiamine. Serial MRI examinations identified significant ventricular enlargement and increase in signal intensities in thalamus, inferior colliculi and mammillary nuclei of pyriethamine-treated rats compared with thiamine-treated rats from baseline to 18 days after thiamine repletion (Fig. 6). Comparison of MR results from 18 to 35 days revealed significant normalization in thalamus and inferior colliculi, but neither in the mammillary nuclei nor in ventricles (Fig. 6). Postmortem

examination of white matter with electron microscopy of these rats revealed increased density of small diameter fibers in the corpus callosum and compromised myelin (He *et al.*, 2007). Whether the structural abnormalities noted in the corpus callosum and hippocampus require combined alcohol exposure and thiamine depletion remains incompletely answered.

Our longitudinal *in vivo* experiment coupled with post-mortem examination provides neuroradiological and histological confirmation of the cause, progression and resolve of thiamine deficiency through an animal model of WE. These experiments also support an alcohol–thiamine deficiency interaction, which suggests an added risk of WE in individuals with alcohol dependence. The enduring macrostructural abnormalities involving critical nodes of the Papez circuit carry liabilities for the development of amnesia (Talland, 1968; Zola-Morgan and Squire, 1993; Eichenbaum and Cohen, 2001) and incomplete recovery from other cognitive and motor functions subserved by the affected neural systems.

#### CONCLUSIONS: IMPLICATIONS FOR PROGNOSIS AND NEUROPATHOLOGICAL LIABILITY

The confusional state marking the presentation of WE can impede accurate diagnosis. Incoherence of thought and communication in cases of alcohol intoxication and protracted withdrawal can further mask the seriousness of acute WE. MRI has been shown to improve and expedite accurate diagnosis, and therefore adequate treatment of WE (Sechi and Serra, 2007). As further noted by Sechi and Serra (2007), ‘. . .MRI is currently considered the most valuable method to confirm a diagnosis of Wernicke’s encephalopathy. MRI has a sensitivity of only 53%, but its high specificity of 93% means that it can be used to rule out the disorder’.

Not all neurological or neuroradiological signs are necessarily present in all WE cases, and the severity of the signs is likely related to the degree of the underlying pathology. This speculation was supported in a retrospective study of 25 WE–KS patients, whose clinical outcome was more favorable with fewer radiological signs detected at onset (Varnet *et al.*, 2002). The bilateral distribution of pathology typically observed probably also contributes to the severity of the signs and symptoms at all stages of encephalopathy. Because only about a third of WE cases exhibit all three signs of the classical triad (Harper, 1983; Zuccoli *et al.*, 2007), diagnosis needs supplementation with more reliable information than signs and symptoms alone. Chart review can help determine whether a symptomatic patient has had bouts of WE (e.g. Caine *et al.*, 1997). MR imaging has also become an indispensable diagnostic tool for encephalopathy, especially in light of the reversibility of the otherwise devastating cognitive and motor features of untreated WE. MRI is sensitive to detection of WE-related or -induced lesions in brain regions classically identified with this encephalopathy—mammillary bodies, periaqueductal gray matter, thalamus and colliculi—but, as noted by Victor (Victor, 1990), can also be helpful in diagnosis and prognosis in cases with atypical symptomatic or neuroradiological presentation, which can include involvement of pons, cerebellum and hippocampus.

The most common antecedent of WE is chronic alcoholism. A possible consequence of clinical or subclinical thiamine deficiency in alcoholism may contribute to the considerable vari-

ability in the extent of alcoholism-related brain abnormalities reported, with some individuals having massive brain shrinkage and others little observed effect. Possible explanations for this variability include individual differences in susceptibility, alcohol use pattern (quantity, frequency, duration) and nutrition. Non-treatment-seeking alcoholics tend to have less brain pathology than those seeking treatment (Fein and Landman, 2005) and may represent individuals with lesser predisposing susceptibility or better nutrition when drinking. Subclinical bouts of thiamine deficiency in alcoholism may, therefore, account for the graded effect from uncomplicated alcoholism to KS we noted (also see Blansjaar *et al.*, 1992; Jauhar and Montaldi, 2000). Indeed, the incidence of undetected WE-associated lesions among alcoholics at autopsy suggests greater influence of nutritional deficiency (especially thiamine) than generally appreciated clinically (Victor *et al.*, 1989; Harper and Butterworth, 1997; Thomson, 2000; Harper, 2006), and the neuroradiological traces of WE may linger in the brains of ‘uncomplicated’ alcoholics yet remain a liability for interaction with other neurodegenerative conditions and the ineluctable regression of brain tissue integrity with aging.

*Acknowledgements* — We would like to thank Barton Lane, M.D., for identifying the acute Wernicke encephalopathy case reported herein and for clinical radiological readings of MRI studies, and Elfar Adalsteinsson, Ph.D., for oversight on MR descriptions. We also thank Anjali Deshmukh, M.D., Kathleen Serventi, M.D., and Eve De Rosa, Ph.D., for careful manual delineation of selective brain structures on MRI. This work was supported by grants from the U.S. National Institute on Alcohol Abuse and Alcoholism (AA005965, AA012388, AA010723, AA017168).

#### REFERENCES

- Acara M, Alletto JJ, Dlugos C *et al.* (1995) Small animal MRI. *Alcohol Health Res World* **19**:321–4.
- Antunez E, Estruch R, Cardenal C *et al.* (1998) Usefulness of CT and MR imaging in the diagnosis of acute Wernicke’s encephalopathy. *AJR Am J Roentgenol* **171**:1131–7.
- Ashikaga R, Araki Y, Ono Y *et al.* (1997) FLAIR appearance of Wernicke encephalopathy. *Radiat Med* **15**:251–3.
- Bae SJ, Lee HK, Lee JH *et al.* (2001) Wernicke’s encephalopathy: atypical manifestation at MR imaging. *AJNR Am J Neuroradiol* **22**:1480–2.
- Baker K, Harding A, Halliday G *et al.* (1999) Neuronal loss in functional zones of the cerebellum of chronic alcoholics with and without Wernicke’s encephalopathy. *Neuroscience* **91**:429–38.
- Bender L, Schilder P. (1933) Encephalopathia alcoholica: polioencephalitis haemorrhagica superior of Wernicke. *Arch Neurol Psychiatry* **29**:990–1053.
- Bigler ED. ed (1996) *Neuroimaging I: Basic Science*, vol. I. New York: Plenum.
- Blansjaar B, Van Dijk J. (1992) Korsakoff minus Wernicke syndrome. *Alcohol Alcohol* **27**:435–7.
- Blansjaar B, Vielvoye G, van Dijk J *et al.* (1992) Similar brain lesions in alcoholics and Korsakoff patients: MRI, psychometric and clinical findings. *Clin Neurol Neurosurg* **93**:197–203.
- Breslow RA, Guenther PM, Smothers BA. (2006) Alcohol drinking patterns and diet quality: the 1999–2000 National Health and Nutrition Examination Survey. *Am J Epidemiol* **163**:359–66.
- Bruce WR, Furrer R, Shangari N *et al.* (2003) Marginal dietary thiamin deficiency induces the formation of colonic aberrant crypt foci (ACF) in rats. *Cancer Lett* **202**:125–9.
- Butters N, Cermak LS. (1980) *Alcoholic Korsakoff’s Syndrome: An Information Processing Approach to Amnesia*. New York: Academic Press.



- Butters N, Stuss DT. (1989) Diencephalic amnesia. In Boller F, Grafman J (eds). *Handbook of Neuropsychology*, Vols. 3 and 4. Amsterdam: Elsevier, 107–48.
- Caine D, Halliday GM, Kril JJ *et al.* (1997) Operational criteria for the classification of chronic alcoholics: identification of Wernicke's encephalopathy. *J Neurol Neurosurg Psychiatry* **62**:51–60.
- Cardenas VA, Studholme C, Meyerhoff DJ *et al.* (2005) Chronic active heavy drinking and family history of problem drinking modulate regional brain tissue volumes. *Psychiatry Res* **138**:115–30.
- Carlen PL, Wortzman G, Holgate RC *et al.* (1978) Reversible cerebral atrophy in recently abstinent chronic alcoholics measured by computed tomography scans. *Science* **200**:1076–8.
- Charness ME. (1993) Brain lesions in alcoholics. *Alcohol Clin Exp Res* **17**:2–11.
- Charness ME. (1999) Intracranial voyeurism: revealing the mammillary bodies in alcoholism. *Alcohol Clin Exp Res* **23**:1941–4.
- Charness ME, DeLaPaz RL. (1987) Mammillary body atrophy in Wernicke's encephalopathy: antemortem identification using magnetic resonance imaging. *Ann Neurol* **22**:595–600.
- Chu K, Kang DW, Kim HJ *et al.* (2002) Diffusion-weighted imaging abnormalities in wernicke encephalopathy: reversible cytotoxic edema? *Arch Neurol* **59**:123–7.
- De Bellis MD, Narasimhan A, Thatcher DL *et al.* (2005) Prefrontal cortex, thalamus, and cerebellar volumes in adolescents and young adults with adolescent-onset alcohol use disorders and comorbid mental disorders. *Alcohol Clin Exp Res* **29**:1590–600.
- De Rosa E, Sullivan EV. (2003) Enhanced release from proactive interference in nonamnesic alcoholic individuals: implications for impaired associative binding. *Neuropsychology* **17**:469–81.
- Doraiswamy PM, Massey EW, Enright K *et al.* (1994) Wernicke-Korsakoff syndrome caused by psychogenic food refusal—MR findings. *Am J Neuroradiol* **15**:594–6.
- Eichenbaum H, Cohen NJ. (2001) *From Conditioning to Conscious Recollection*. Oxford: Oxford University Press.
- Escobar A, Aruffo C and Rodriguez-Carbajal J. (1983) Wernicke's encephalopathy. A case report with neurophysiologic and CT-scan studies. *Acta Vitaminol Enzymol* **5**:125–31.
- Fama R, Marsh L, Sullivan EV. (2004) Dissociation of remote and anterograde memory impairment and neural correlates in alcoholic Korsakoff syndrome. *J Int Neuropsychol Assoc* **10**:427–41.
- Fama R, Pfefferbaum A, Sullivan EV. (2006) Visuoperceptual priming in alcoholic Korsakoff syndrome. *Alcohol Clin Exp Res* **30**:680–7.
- Fein G, Landman B. (2005) Treated and treatment-naïve alcoholics come from different populations. *Alcohol* **35**:19–26.
- Gallucci M, Bozzao A, Splendiani A *et al.* (1990) Wernicke encephalopathy: MR findings in five patients. *AJR Am J Roentgenol* **155**:1309–14.
- Gazdzinski S, Durazzo TC, Meyerhoff DJ. (2005) Temporal dynamics and determinants of whole brain tissue volume changes during recovery from alcohol dependence. *Drug Alcohol Depend* **78**:263–73.
- Gotze P, Kuhne D, Hansen J *et al.* (1978) Brain atrophy in chronic alcoholism. Clinical and computer tomographic study. *Arch Psychiatr Nervenkr* **226**:137–56.
- Halavaara J, Brander A, Lyytinen J *et al.* (2003) Wernicke's encephalopathy: is diffusion-weighted MRI useful? *Neuroradiology* **45**:519–23.
- Harper C. (2006) Thiamine (vitamin B1) deficiency and associated brain damage is still common throughout the world and prevention is simple and safe! *Eur J Neurol* **13**:1078–82.
- Harper C, Butterworth R. (1997) Nutritional and metabolic disorders. In Graham DI, Lantos PL (eds). *Greenfield's Neuropathology*. London: Arnold, 601–42.
- Harper C, Fornes P, Duyckaerts C *et al.* (1995) An international perspective on the prevalence of the Wernicke–Korsakoff syndrome. *Metab Brain Dis* **10**:17–24.
- Harper CG. (1983) The incidence of Wernicke's encephalopathy in Australia: a neuropathological study of 131 cases. *J Neurol, Neurosurg, Psychiatry* **46**:593–8.
- Harper CG, Giles M, Finlay-Jones R. (1986) Clinical signs in the Wernicke–Korsakoff complex: a retrospective analysis of 131 cases diagnosed at necropsy. *J Neurol Neurosurg Psychiatry* **49**, 341–5.
- Harper CG, Kril JJ. (1988) Corpus callosal thickness in alcoholics. *Br J Addict* **83**:577–80.
- Harper CG, Kril JJ. (1990) Neuropathology of alcoholism. *Alcohol Alcohol* **25**:207–16.
- He X, Sullivan EV, Stankovic RK *et al.* (2007) Interaction of thiamine deficiency and voluntary alcohol consumption disrupts rat corpus callosum ultrastructure. *Neuropsychopharmacology* **32**:2207–16.
- Jarho L. (1973) Korsakoff-like amnesic syndrome in penetrating brain injury. A study of Finnish war veterans. *Acta Neurol Scand Suppl* **54**:3–156.
- Jauhar P, Montaldi D. (2000) Wernicke–Korsakoff syndrome and the use of brain imaging. *Alcohol Alcohol* **35**:21–3.
- Jernigan TL, Butters N, DiTraglia G *et al.* (1991) Reduced cerebral grey matter observed in alcoholics using magnetic resonance imaging. *Alcohol Clin Exp Res* **15**:418–27.
- Jolliffe N, Wortis H, Fein HD. (1941) The Wernicke syndrome. *Arch Neurol Psychiatry* **46**:569–97.
- Jordan LR, Zelaya FO, Rose SE *et al.* (1998) Changes in the hippocampus induced by glucose in thiamin deficient rats detected by MRI. *Brain Res* **791**:347–51.
- Koch MA, Norris DG. (2005) Artifacts and pitfalls in diffusion MR imaging: diffusion, perfusion and spectroscopy. In Gillard J, Waldman A, Barker P (eds). *Clinical MR Neuroimaging*. Cambridge: Cambridge University Press, 99–108.
- Kopelman MD. (1995) The Korsakoff syndrome. *Br J Psychiatry* **166**:154–73.
- Kril JJ, Halliday GM, Svoboda MD *et al.* (1997) The cerebral cortex is damaged in chronic alcoholics. *Neuroscience* **79**:983–98.
- Langlais PJ. (1995) Pathogenesis of diencephalic lesions in an experimental model of Wernicke's encephalopathy. *Metab Brain Dis* **10**:31–44.
- Langlais PJ, Savage LM. (1995) Thiamine deficiency in rats produces cognitive and memory deficits on spatial tasks that correlate with tissue loss in diencephalon, cortex and white matter. *Behav Brain Res* **68**:75–89.
- Langlais PJ, Zhang SX. (1997) Cortical and subcortical white matter damage without Wernicke's encephalopathy after recovery from thiamine deficiency in the rat. *Alcohol Clin Exp Res* **21**:434–43.
- Lapergue B, Klein I, Olivot JM *et al.* (2006) Diffusion weighted imaging of cerebellar lesions in Wernicke's encephalopathy. *J Neuroradiol* **33**:126–8.
- Lieber CS. (2003) Relationships between nutrition, alcohol use, and liver disease. *Alcohol Res Health* **27**:220–31.
- Maeda M, Tsuchida C, Handa Y *et al.* (1995) Fluid attenuated inversion recovery (FLAIR) imaging in acute Wernicke encephalopathy. *Radiat Med* **13**:311–3.
- Manari AP, Preedy VR, Peters TJ. (2003) Nutritional intake of hazardous drinkers and dependent alcoholics in the UK. *Addict Biol* **8**:201–10.
- Mann K, Gunther A, Stetter F *et al.* (1999) Rapid recovery from cognitive deficits in abstinent alcoholics: a controlled test-retest study. *Alcohol Alcohol* **34**:567–74.
- Martin PR, Singleton CK, Hiller-Sturmhofel S. (2003) The role of thiamine deficiency in alcoholic brain disease. *Alcohol Res Health* **27**:134–42.
- McDowell JR, LeBlanc HJ. (1984) Computed tomographic findings in Wernicke–Korsakoff syndrome. *Arch Neurol* **41**:453–4.
- Mensing JW, Hoogland PH, Slooff JL. (1984) Computed tomography in the diagnosis of Wernicke's encephalopathy: a radiological-neuropathological correlation. *Ann Neurol* **16**, 363–5.
- Mulholland PJ, Self RL, Stepanyan TD *et al.* (2005) Thiamine deficiency in the pathogenesis of chronic ethanol-associated cerebellar damage in vitro. *Neuroscience* **135**:1129–39.
- Nicolas J, Fernandez-Sola J, Robert J *et al.* (2000) High ethanol intake and malnutrition in alcoholic cerebellar shrinkage. *Q J Med* **93**:449–56.
- O'Neill J, Cardenas VA, Meyerhoff DJ. (2001) Effects of abstinence on the brain: quantitative magnetic resonance imaging and magnetic resonance spectroscopic imaging in chronic alcohol abuse. *Alcohol Clin Exp Res* **25**:1673–82.
- Parks MH, Dawant BM, Riddle WR *et al.* (2002) Longitudinal brain metabolic characterization of chronic alcoholics with proton magnetic resonance spectroscopy. *Alcohol Clin Exp Res* **26**:1368–80.
- Pentney RJ, Alletto JJ, Acara MA *et al.* (1993) Small animal magnetic resonance imaging: a means of studying the development of structural pathologies in the rat brain. *Alcohol Clin Exp Res* **17**:1301–08.

- Pfefferbaum A, Adalsteinsson E, Bell RL *et al.* (2007) Development and resolution of brain lesions caused by pyriethamine and dietary induced thiamine deficiency and alcohol exposure in the alcohol-preferring (P) rat: a longitudinal MR imaging and spectroscopy study. *Neuropsychopharmacology* **30**:1159–77.
- Pfefferbaum A, Adalsteinsson E, Sood R *et al.* (2006) Part II: longitudinal brain MRI study of the alcohol-preferring (P) rat: effects of voluntary chronic alcohol consumption. *Alcohol Clin Exp Res* **30**:1248–61.
- Pfefferbaum A, Lim KO, Zipursky RB *et al.* (1992) Brain gray and white matter volume loss accelerates with aging in chronic alcoholics: a quantitative MRI study. *Alcohol Clin Exp Res* **16**:1078–89.
- Pfefferbaum A, Rosenbloom MJ, Serventi KL *et al.* (2004) Brain volumes, RBC status, and hepatic function in alcoholics after 1 and 4 weeks of sobriety: predictors of outcome. *Am J Psychiatry* **161**:1190–96.
- Pfefferbaum A, Sullivan EV, Mathalon DH *et al.* (1995) Longitudinal changes in magnetic resonance imaging brain volumes in abstinent and relapsed alcoholics. *Alcohol Clin Exp Res* **19**:1177–91.
- Pfefferbaum A, Sullivan EV, Mathalon DH *et al.* (1997) Frontal lobe volume loss observed with magnetic resonance imaging in older chronic alcoholics. *Alcohol Clin Exp Res* **21**:521–9.
- Pfefferbaum A, Sullivan EV, Rosenbloom MJ *et al.* (1998) A controlled study of cortical gray matter and ventricular changes in alcoholic men over a five year interval. *Arch Gen Psychiatry* **55**:905–12.
- Pires RG, Pereira SR, Pittella JE *et al.* (2001) The contribution of mild thiamine deficiency and ethanol consumption to central cholinergic parameter dysfunction and rats' open-field performance impairment. *Pharmacol Biochem Behav* **70**:227–35.
- Pitkin SR, Savage LM. (2001) Aging potentiates the acute and chronic neurological symptoms of pyriethamine-induced thiamine deficiency in the rodent. *Behav Brain Res* **119**:167–77.
- Pitkin SR, Savage LM. (2004) Age-related vulnerability to diencephalic amnesia produced by thiamine deficiency: the role of time of insult. *Behav Brain Res* **148**:93–105.
- Reed LJ, Lasserson D, Marsden P *et al.* (2003) FDG-PET findings in the Wernicke–Korsakoff syndrome. *Cortex* **39**:1027–45.
- Santolaria F, Perez-Manzano JL, Milena A *et al.* (2000) Nutritional assessment in alcoholic patients. Its relationship with alcoholic intake, feeding habits, organic complications and social problems. *Drug Alcohol Depend* **59**:295–304.
- Savage LM, Pitkin SR, Knitowski KM. (1999) Rats exposed to acute pyriethamine-induced thiamine deficiency are more sensitive to the amnesic effects of scopolamine and MK-801: examination of working memory, response selection, and reinforcement contingencies. *Behav Brain Res* **104**:13–26.
- Schroth G, Naegel T, Klose U *et al.* (1988) Reversible brain shrinkage in abstinent alcoholics, measured by MRI. *Neuroradiology* **30**:385–9.
- Schroth G, Wichmann W, Valavanis A. (1991) Blood-brain-barrier disruption in acute Wernicke encephalopathy: MR findings. *J Comput Assist Tomogr* **15**:1059–61.
- Sechi G, Serra A. (2007) Wernicke's encephalopathy: new clinical settings and recent advances in diagnosis and management. *Lancet Neurol* **6**:442–55.
- Shear PK, Sullivan EV, Lane B *et al.* (1996) Mammillary body and cerebellar shrinkage in chronic alcoholics with and without amnesia. *Alcohol Clin Exp Res* **20**:1489–95.
- Sheedy D, Lara A, Garrick T *et al.* (1999) Size of mammillary bodies in health and disease: useful measurements in neuroradiological diagnosis of Wernicke's encephalopathy. *Alcohol Clin Exp Res* **23**:1624–8.
- Shimamura AP, Jernigan TL, Squire LR. (1988) Korsakoff's syndrome: radiological (CT) findings and neuropsychological correlates. *J Neurosci* **8**:4400–10.
- Squire LR, Amaral DG, Press GA. (1990) Magnetic resonance imaging of the hippocampal formation and mammillary nuclei distinguish medial temporal lobe and diencephalic amnesia. *J Neurosci* **10**:3106–17.
- Sullivan EV. (2000) Human brain vulnerability to alcoholism: evidence from neuroimaging studies. In Noronha A, Eckardt M, Warren K (eds). *Review of NIAAA's Neuroscience and Behavioral Research Portfolio, NIAAA Research Monograph No. 34*. Bethesda, MD: National Institutes of Health, 473–508.
- Sullivan EV. (2003) Compromised pontocerebellar and cerebellothalamocortical systems: speculations on their contributions to cognitive and motor impairment in nonamnestic alcoholism. *Alcohol Clin Exp Res* **27**:1409–19.
- Sullivan EV, Adalsteinsson E, Sood R *et al.* (2006) Part I: longitudinal brain MRI brain study of the alcohol-preferring (P) rat: adult brain growth. *Alcohol Clin Exp Res* **30**:1234–47.
- Sullivan EV, Deshmukh A, De Rosa E *et al.* (2005) Striatal and forebrain nuclei volumes: contribution to motor function and working memory deficits in alcoholism. *Biol Psychiatry* **57**:768–76.
- Sullivan EV, Deshmukh A, Desmond JE *et al.* (2000) Cerebellar volume decline in normal aging, alcoholism, and Korsakoff's syndrome: relation to ataxia. *Neuropsychology* **14**:341–52.
- Sullivan EV, Lane B, Rosenbloom MJ *et al.* (1999) In vivo mammillary body volume deficits in amnesic and nonamnestic alcoholics. *Alcohol Clin Exp Res* **23**:1629–36.
- Sullivan EV, Marsh L. (2003) Hippocampal volume deficits in alcoholic Korsakoff's syndrome. *Neurology* **61**:1716–19.
- Sullivan EV, Marsh L, Mathalon DH *et al.* (1995) Anterior hippocampal volume deficits in nonamnestic, aging chronic alcoholics. *Alcohol Clin Exp Res* **19**:110–22.
- Sullivan EV, Pfefferbaum A. (2001) Magnetic resonance relaxometry reveals central pontine abnormalities in clinically asymptomatic alcoholic men. *Alcohol Clin Exp Res* **25**:1206–12.
- Sullivan EV, Pfefferbaum A. (2005) Neurocircuitry in alcoholism: a substrate of disruption and repair. *Psychopharmacology (Berlin)* **180**:583–94.
- Sullivan EV, Rosenbloom MJ, Serventi KL *et al.* (2003) The effects of alcohol dependence comorbidity and anti-psychotic medication on volumes of the thalamus and pons in schizophrenia. *Am J Psychiatry* **160**:1110–6.
- Sullivan EV, Rosenbloom MJ, Serventi KL *et al.* (2004) Effects of age and sex on volumes of the thalamus, pons, and cortex. *Neurobiol Aging* **25**:185–92.
- Takahashi H, Nakazawa S, Yoshino Y *et al.* (1988) Metabolic studies of the edematous cerebral cortex of the pyriethamine-treated thiamine-deficient rat. *Brain Res* **441**:202–8.
- Talland GA. (1965) *Deranged Memory: A Psychonomic Study of the Amnesic Syndrome*. New York: Academic Press.
- Talland GA. (1968) *Disorders of Memory and Learning*. Harmondsworth: Penguin.
- Thomson AD. (2000) Mechanisms of vitamin deficiency in chronic alcohol misusers and the development of the Wernicke–Korsakoff syndrome. *Alcohol Alcohol Suppl* **35**:2–7.
- Thomson AD, Cook CC, Touquet R *et al.* (2002) The Royal College of Physicians report on alcohol: guidelines for managing Wernicke's encephalopathy in the accident and emergency department. *Alcohol Alcohol* **37**:513–21.
- Thomson AD, Jeyasingham MD, Pratt OE *et al.* (1987) Nutrition and alcoholic encephalopathies. *Acta Med Scand* **717**(Suppl):55–65.
- Thomson AD, Marshall EJ. (2006) The natural history and pathophysiology of Wernicke's encephalopathy and Korsakoff's psychosis. *Alcohol Alcohol* **41**:151–8.
- Todd K, Butterworth RF. (1999) Mechanisms of selective neuronal cell death due to thiamine deficiency. *Ann N Y Acad Sci* **893**:404–11.
- Torvik A, Lindboe CF, Rodge S. (1982) Brain lesions in alcoholics: a neuropathological study with clinical correlations. *J Neurol Sci* **56**:233–48.
- Torvik A, Torp S, Lindboe CF. (1986) Atrophy of the cerebellar vermis in aging: a morphometric and histologic study. *J Neurol Sci* **76**:283–94.
- Unlu E, Cakir B, Asil T. (2006) MRI findings of Wernicke encephalopathy revisited due to hunger strike. *Eur J Radiol* **57**:43–53.
- Varnet O, de Seze J, Soto-Ares G *et al.* (2002) Wernicke–Korsakoff syndrome: diagnostic contribution of magnetic resonance imaging. *Rev Neurol (Paris)* **158**:1181–5.
- Victor M. (1990) MR in the diagnosis of Wernicke–Korsakoff syndrome. *AJR Am J Roentgenol* **155**:1315–6.
- Victor M, Adams RD, Collins GH. (1971) *The Wernicke–Korsakoff Syndrome*. Philadelphia, PA: F.A. Davis.
- Victor M, Adams RD, Collins GH. (1989) *The Wernicke–Korsakoff Syndrome and Related Neurologic Disorders Due to Alcoholism and Malnutrition*, 2nd edn. Philadelphia, PA: F.A. Davis.

- Victor M, Herman K, White EE. (1959) A psychological study of the Wernicke–Korsakoff syndrome. Results of Wechsler–Bellevue Intelligence Scale and Wechsler Memory Scale testing at different stages in the disease. *Q J Stud Alcohol* **20**:467–79.
- Visser P, Krabbendam L, Verhey F *et al.* (1999) Brain correlates of memory dysfunction in alcoholic Korsakoff’s syndrome. *J Neurol Neurosurg Psychiatry* **67**:774–8.
- Witt E. (1985) Neuroanatomical consequences of thiamine deficiency: a comparative analysis. *Alcohol Alcohol* **20**:201–21.
- Yoneoka Y, Takeda N, Inoue A *et al.* (2004) Acute Korsakoff syndrome following mammillothalamic tract infarction. *Am J Neuroradiol* **25**:964–8.
- Zelaya FO, Rose SE, Nixon PF *et al.* (1995) MRI demonstration of impairment of the blood-CSF barrier by glucose administration to the thiamin-deficient rat brain. *Magn Reson Imaging* **13**:555–61.
- Zhong C, Jin L, Fei G. (2005) MR imaging of nonalcoholic Wernicke encephalopathy: a follow-up study. *AJNR Am J Neuroradiol* **26**:2301–5.
- Zimitat C, Kril J, Harper CG *et al.* (1990) Progression of neurological disease in thiamin-deficient rats is enhanced by ethanol. *Alcohol* **7**:493–501.
- Zola-Morgan S, Squire LR. (1993) Neuroanatomy of memory. *Annu Rev Neurosci* **16**:547–63.
- Zuccoli G, Gallucci M, Capellades J *et al.* (2007) Wernicke encephalopathy: MR findings at clinical presentation in twenty-six alcoholic and nonalcoholic patients. *AJNR Am J Neuroradiol* **28**:1328–31.