

Case Report

Spontaneous Intracranial Epidural Hematoma Originating from Dural Metastasis of Hepatocellular Carcinoma

Byoung-Gu Kim, M.D., Seok-Mann Yoon, M.D., Hack-Gun Bae, M.D., Il-Gyu Yun, M.D.

Department of Neurosurgery, Soonchunhyang University Cheonan Hospital, Cheonan, Korea

Spontaneous intracranial epidural hematoma (EDH) due to dural metastasis of hepatocellular carcinoma is very rare. A 53-year-old male patient with hepatocellular carcinoma, who was admitted to the department of oncology, was referred to department of neurosurgery because of sudden mental deterioration to semicomatose with papillary anisocoria and decerebrate rigidity after transarterial chemoembolization for hepatoma. Brain computed tomography (CT) revealed large amount of acute EDH with severe midline shifting. An emergent craniotomy and evacuation of EDH was performed. Active bleeding from middle cranial fossa floor was identified. There showed osteolytic change on the middle fossa floor with friable mass-like lesion spreading on the overlying dura suggesting metastasis. Pathological examination revealed anaplastic cells with sinusoidal arrangement which probably led to spontaneous hemorrhage and formation of EDH. As a rare cause of spontaneous EDH, dural metastasis from malignancy should be considered.

KEY WORDS : Spontaneous epidural hematoma · Hepatocellular carcinoma · Dural metastasis.

INTRODUCTION

Intracranial epidural hematoma (EDH) is usually a consequence of head injury. But, spontaneous intracranial EDHs can occur in patients with paracranial infections, bleeding or coagulation disorders, vascular malformation, and neoplastic condition^{7-9,11,18,19,21,27}. Spontaneous intracranial EDH originating from a metastatic hepatocellular carcinoma is very rare. To the authors' knowledge, only 6 cases have been reported in the literature^{5,10,12,15-17}. We describe a case of spontaneous intracranial acute EDH originating from a metastatic hepatocellular carcinoma of the skull and dura mater in the middle cranial fossa.

CASE REPORT

A 53-year-old male patient with hepatocellular carcinoma,

who was admitted to the department of oncology, was referred to department of neurosurgery because of sudden mental deterioration to semicomatose with papillary anisocoria and decerebrate rigidity after transarterial chemoembolization for hepatoma. Brain computed tomography (CT) revealed large amount of acute EDH with severe midline shifting (Fig. 1). He had no history of trauma and coagulopathy even though he had slightly prolonged prothrombin time (INR 1.36). An emergent craniotomy and evacuation of EDH was performed. There was no evidence of trauma on the scalp, subgaleal

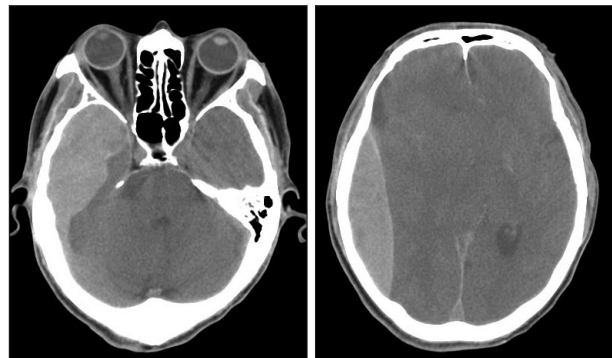

Fig. 1. Brain CT scans showing a huge epidural hematoma from the right temporal base to the cerebral convexity with severe mass effect.

• Received : January 22, 2010 • Revised : February 26, 2010
• Accepted : August 3, 2010
• Address for reprints : Seok-Mann Yoon, M.D.
Department of Neurosurgery, Soonchunhyang University Cheonan Hospital, 23-20 Bongmyeong-dong, Cheonan 330-721, Korea
Tel : +82-41-570-3649, Fax : +82-41-572-9297
E-mail : smyoon@sch.ac.kr

space and skull bone. Thick hematoma was seen on the epidural space, mostly on the temporal base displacing the brain. There showed an osteolytic change on the middle cranial fossa floor (Fig. 2). Active bleeding from the middle meningeal artery and osteolytic bone on the middle cranial fossa floor was controlled with bipolar cautery and application of bone wax. Curettage of friable mass-like lesions on the overlying dura and skull was performed, which suggested metastasis to the dura and skull. Pathological examination revealed anaplastic cells with sinusoidal arrangement which probably led to spontaneous hemorrhage and formation of EDH (Fig. 3). Despite of the rapid evacuation of EDH, he is in vegetative state after surgery.

DISCUSSION

EDH is usually a consequence of head injury. In-bending of skull at the time of traumatic impact on the head makes the skull fracture, which can cause epidural bleeding from lacerated meningeal vessels, fractured edges, torn venous sinuses or diploic veins. But, spontaneous or non-traumatic intracranial EDHs are very rare. Main possible causes of this unusual phenomenon are infection from frontal sinusitis, maxillary sinusitis, otitis media and craniofacial infections,

and coagulation disorders, vascular malformation of dura, and malignancy^{7-9,11,18,19,21,27}.

Intracranial hemorrhage from distant metastasis of primary cancer is rare and its incidence accounts for 0.9-11%²⁵. The location is usually intratumoral or intracerebral, and very rarely epidural. Spontaneous EDHs resulting from dural metastasis of primary malignancy have been reported only 16 cases⁹, which include lung cancer^{20,22,24}, hepatocellular carcinoma^{5,10,12,15-17}, ovarian cancer¹, eosinophilic granuloma^{4,14}, Ewing's sarcoma^{2,26}, malignant fibrous histiocytoma¹³, and Langerhans' cell histiocytosis³. Spontaneous EDH due to dural metastasis of hepatocellular carcinoma is very rare and to the authors' knowledge, it has been reported only 6 cases in the literature^{5,10,12,15-17}. It has been well known that hepatocellular carcinoma has a characteristic of high risk of bleeding tendency due to hepatic failure and formation of neoangiogenesis⁶. It usually spreads to regional lymph nodes around the porta hepatis via lymphatics, but it can also spread hematogenously via intrahepatic vein, portal vein, and hepatic artery. It commonly metastasizes to the lung, regional lymph nodes, peritoneum, and adrenal glands, but, rarely spread to the brain. Secondary intracranial hepatic carcinomas were 1.3-2.9% among intracranial metastatic tumors²³. In most cases of spontaneous EDH of hepatocellular carcinoma, bleeding



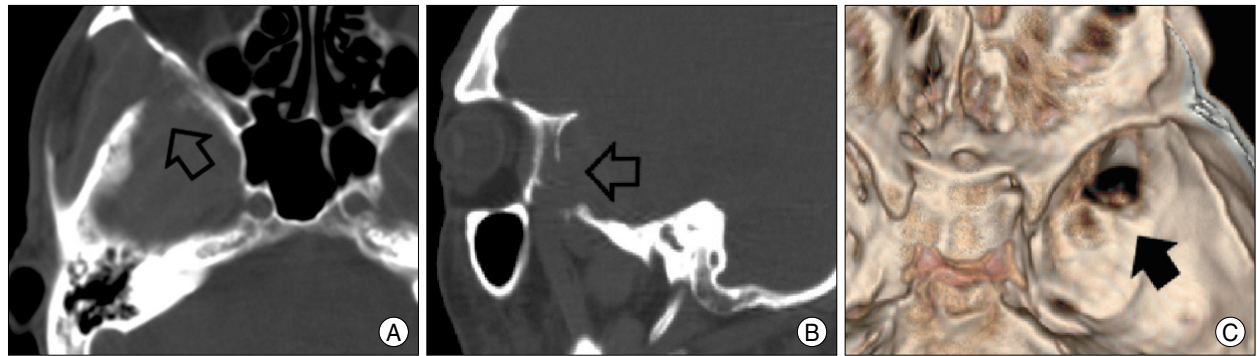

Fig. 2. Brain CT scans showing osteolytic bone lesion on the middle cranial fossa floor. Axial (A) and sagittal (B) views of bone window level show eroded right temporal base (open arrows). Bony defect (black arrow) is well visualized on CT window image (C).

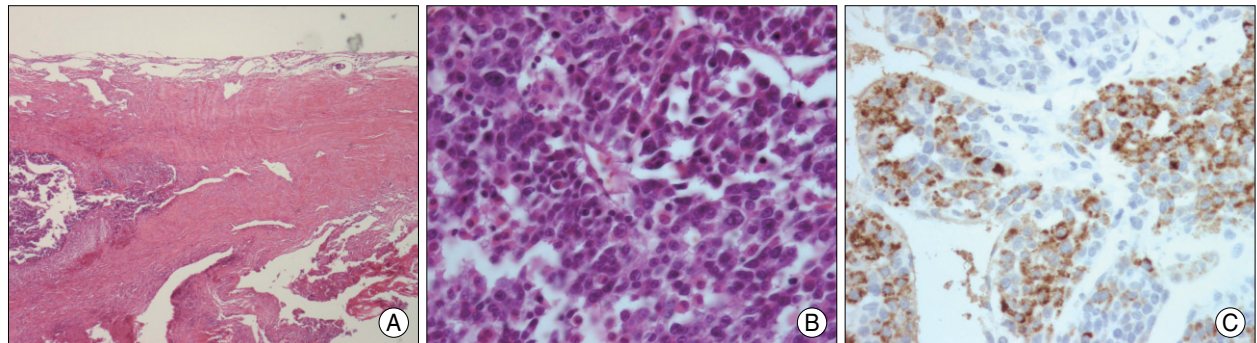

Fig. 3. Photomicrographs obtained from the thickened dura matter showing metastatic hepatocellular carcinoma. A : Sinusoidal pattern of anaplastic cells is demonstrated in dural layer (H & E, X100). B : Sinusoidal blood vessels (H & E, X400). C : Hepatocyte antibody immunostain showing metastatic poorly differentiated hepatocyte with mitosis.

Table 1. Summary of patients in the literature who were diagnosed as spontaneous epidural hematoma from hepatocellular carcinoma metastasis

Authors, Year	Age/Sex	Clinical features	Preop Dx of HCC	Surgical outcomes*
Nakao, 1992	58/M	Scalp and bone mass	Yes	Discharged without ND 2nd operation due to recurred bone mass 1 years later, died of liver failure
Nakagawa, 1992	52/M	Semicoma	No	1 month later, died of liver failure
Lee, 1996	65/F	Semicoma, ascites, liver mass	No	9 days later, died of liver failure, pancytopenia and ascites
Endo, 1999	44/F	Hemiparesis, coma one week later, combined SDH	Yes	Died of liver failure
Hayashi, 2000	70/M	Headache, hemiparesis	Yes	2 month later, died of liver failure and pneumonia
McIver, 2001	50/M	Headache, hemiparesis	No	No neurologic deficit. Underwent palliative CTx
This study	53/M	Semicoma	Yes	Persistent vegetative state

*All patients underwent surgery. CTx : chemotherapy, Dx : diagnosis, F : female, HCC : hepatocellular carcinoma, M : male, ND : neurologic deficit, Preop : preoperative, SDH : subdural hematoma

arise from middle meningeal artery, emissary vein, and venous sinus with regional bone invasion. Histological feature shows many sinusoid-like blood vessels. In our case, the bleeding had arisen from the eroded middle meningeal artery and osteolytic bone. Spontaneous EDHs of hepatocellular carcinoma may be spread via hematogenous route, but it is uncertain. Although dura acts as a barrier of tumor invasion, hepatocellular carcinoma has a high potency of dural invasion and destruction of neighboring bone.

To elucidate the cause of spontaneous EDH, it is necessary to examine the paranasal sinus and ear to rule out infection, chest X-ray for lung mass, abdominal sonography or CT scan for hepatocellular carcinoma, laboratory finding for coagulopathy and image studies for vascular abnormality⁹⁾. In particular, the patient with hepatocellular carcinoma and lung metastasis should be evaluated for brain metastasis because intracranial metastasis of hepatocellular carcinoma often combined lung metastasis¹²⁾. In addition, biopsy of dura mater and skull are needed during the operation.

Clinical outcomes of spontaneous EDH with hepatocellular carcinoma were usually poor (Table 1). All of these patients (reported 6 and ours 1) underwent surgery. Five were dead because of liver failure, ascites, coagulopathy and pneumonia, one became vegetative state, and one survived. These poor outcomes might be caused by its own poor prognosis of terminal stage hepatocellular carcinoma, combined coagulopathy and liver failure, and high mortality rate of EDH.

CONCLUSION

The authors report a rare case of spontaneous intracranial EDH originating from a metastatic hepatocellular carcinoma of the skull and dura mater on the middle cranial fossa. In patients who have spontaneous EDH, metastatic hepatocellular carcinoma should be included in the differential diagnosis as a rare cause of spontaneous EDH.

References

1. Aneagawa S, Hirohata S, Tokutomi T, Kuramoto S : Spontaneous epidural hematoma secondary to dural metastasis from an ovarian carcinoma—case report. *Neurol Med Chir (Tokyo)* 29 : 854-856, 1989
2. Aslam E, Imran M, Faridi NM : Bilateral parietal extradural metastatic Ewing's sarcoma simulating acute epidural hematoma. *J Coll Physicians Surg Pak* 16 : 543-544, 2006
3. Chen HC, Shen WC, Chou DY, Chiang IP : Langerhans cell histiocytosis of the skull complicated with an epidural hematoma. *AJNR Am J Neuroradiol* 23 : 493-495, 2002
4. Cho DY, Liao WR, Chiang IP : Eosinophilic granuloma with acute epidural hematoma : a case report. *Pediatr Neurosurg* 35 : 266-269, 2001
5. Endo M, Hamano M, Watanabe K, Wakai S : [Combined chronic subdural and acute epidural hematoma secondary to metastatic hepatocellular cancer : case report.] *No Shinkei Geka* 27 : 331-334, 1999
6. Friedman HD : Hepatocellular carcinoma with central nervous system metastasis : a case report and literature review. *Med Pediatr Oncol* 19 : 139-144, 1991
7. Gordon AG : Extradural hematoma and homolateral otitis media. *J Neurosurg* 49 : 942-943, 1978
8. Griffiths SJ, Jatavallabhula NS, Mitchell RD : Spontaneous extradural haematoma associated with craniofacial infections: case report and review of the literature. *Br J Neurosurg* 16 : 188-191, 2002
9. Hassan MF, Dhamija B, Palmer JD, Hilton D, Adams W : Spontaneous cranial extradural hematoma : case report and review of literature. *Neuropathology* 29 : 480-484, 2009
10. Hayashi K, Matsuo T, Kurihara M, Daikoku M, Kitange G, Shibata S : Skull metastasis of hepatocellular carcinoma associated with acute epidural hematoma : a case report. *Surg Neurol* 53 : 379-382, 2000
11. Kelly DL Jr, Smith JM : Epidural hematoma secondary to frontal sinusitis. Case report. *J Neurosurg* 28 : 67-69, 1968
12. Lee KW, Chung DS, Huh PW, Hong YK, Rha HK, Kang JK : Intracranial metastasis of hepatocellular carcinoma associated with epidural hematoma : a case report. *J Korean Neurosurg Soc* 25 : 1738-1742, 1996
13. Leung G, Yip P, Fan YW : Spontaneous epidural haematoma associated with radiation-induced malignant fibrous histiocytoma. *J R Coll Surg Edinb* 44 : 404-406, 1999
14. Martínez-Lage JF, Bermúdez M, Martínez-Barba E, Fuster JL, Poza M : Epidural hematoma from a cranial eosinophilic granuloma. *Childs Nerv Syst* 18 : 74-76, 2002
15. McIver JI, Scheithauer BW, Rydberg CH, Atkinson JL : Metastatic hepatocellular carcinoma presenting as epidural hematoma : case report. *Neurosurgery* 49 : 447-449, 2001
16. Nakagawa Y, Yoshino E, Suzuki K, Tatebe A, Andachi H : Spontaneous

- neous epidural hematoma from a hepatocellular carcinoma metastasis to the skull--case report. *Neurol Med Chir (Tokyo)* 32 : 300-302, 1992
17. Nakao N, Kubo K, Moriwaki H : Cranial metastasis of hepatocellular carcinoma associated with chronic epidural hematoma--case report. *Neurol Med Chir (Tokyo)* 32 : 100-103, 1992
 18. Ng WH, Yeo TT, Seow WT : Non-traumatic spontaneous acute epidural haematoma--report of two cases and review of the literature. *J Clin Neurosci* 11 : 791-793, 2004
 19. Sanchis JF, Orozco M, Cabanes J : Spontaneous extradural haematomas. *J Neurol Neurosurg Psychiatry* 38 : 577-580, 1975
 20. Sato N, Tsurushima H, Matsumura A, Meguro K, Doi M : [A case of epidural hematoma due to dural metastasis.] *No Shinkei Geka* 19 : 447-450, 1991
 21. Sekimoto T, Nakagawa Y, Ueda S, Hirakawa K, Fukuma S, Taketomo S : [Spontaneous epidural hematoma--report of two cases.] *No Shinkei Geka* 13 : 1253-1257, 1985
 22. Shamim MS, Bari ME, Enam SA : Dural metastases presenting as an extradural hematoma : a rare presentation. *J Pak Med Assoc* 55 : 509-510, 2005
 23. Shuangshoti S, Rungruxsirivorn S, Panyathanya R : Intracranial metastasis of hepatic carcinomas : a study of 9 cases within 28 years. *J Med Assoc Thai* 72 : 307-313, 1989
 24. Simmons NE, Elias WJ, Henson SL, Laws ER : Small cell lung carcinoma causing epidural hematoma : case report. *Surg Neurol* 51 : 56-59, 1999
 25. Wakai S, Yamakawa K, Manaka S, Takakura K : Spontaneous intracranial hemorrhage caused by brain tumor : its incidence and clinical significance. *Neurosurgery* 10 : 437-444, 1982
 26. Yamashita Y, Kumabe T, Kobayashi T, Abiko H, Seki H, Yoshimoto T : [Ewing's sarcoma at the occipital bone presenting as acute epidural hematoma: a case report.] *No Shinkei Geka* 25 : 567-571, 1997
 27. Zheng FX, Chao Y : Spontaneous intracranial extradural hematoma : case report and literature review. *Neurol India* 57 : 324-326, 2009