

Review

Open Access

Cardiac tumours in children

Orhan Uzun*¹, Dirk G Wilson¹, Gordon M Vujanic², Jonathan M Parsons³
and Joseph V De Giovanni⁴

Address: ¹Consultant Paediatric Cardiologist, Department of Paediatric Cardiology, University Hospital Of Wales, Heath Park Cardiff, CF14 4XW, Wales, UK, ²Consultant Senior Lecturer in Paediatric Pathology, School of Medicine, Cardiff University, Heath Park, Cardiff CF14 4XW, Wales, UK, ³Consultant Paediatric Cardiologist, Yorkshire Heart Centre, Department Of Paediatric Cardiology, Leeds, UK and ⁴Consultant Paediatric Cardiologist. Birmingham Children's Hospital, Birmingham, UK

Email: Orhan Uzun* - orhan.uzun@cardiffandvale.wales.nhs.uk; Dirk G Wilson - dirk.wilson@cardiffandvale.wales.nhs.uk; Gordon M Vujanic - vujanic@cf.ac.uk; Jonathan M Parsons - Jonathan.Parsons@leedsth.nhs.uk; Joseph V De Giovanni - degiovanni@blueyonder.co.uk

* Corresponding author

Published: 1 March 2007

Received: 22 December 2006

Orphanet Journal of Rare Diseases 2007, 2:11 doi:10.1186/1750-1172-2-11

Accepted: 1 March 2007

This article is available from: <http://www.OJRD.com/content/2/1/11>

© 2007 Uzun et al; licensee BioMed Central Ltd.

This is an Open Access article distributed under the terms of the Creative Commons Attribution License (<http://creativecommons.org/licenses/by/2.0>), which permits unrestricted use, distribution, and reproduction in any medium, provided the original work is properly cited.

Abstract

Cardiac tumours are benign or malignant neoplasms arising primarily in the inner lining, muscle layer, or the surrounding pericardium of the heart. They can be primary or metastatic. Primary cardiac tumours are rare in paediatric practice with a prevalence of 0.0017 to 0.28 in autopsy series. In contrast, the incidence of cardiac tumours during foetal life has been reported to be approximately 0.14%. The vast majority of primary cardiac tumours in children are benign, whilst approximately 10% are malignant. Secondary malignant tumours are 10–20 times more prevalent than primary malignant tumours. Rhabdomyoma is the most common cardiac tumour during foetal life and childhood. It accounts for more than 60% of all primary cardiac tumours. The frequency and type of cardiac tumours in adults differ from those in children with 75% being benign and 25% being malignant. Myxomas are the most common primary tumours in adults constituting 40% of benign tumours. Sarcomas make up 75% of malignant cardiac masses. Echocardiography, Computing Tomography (CT) and Magnetic Resonance Imaging (MRI) of the heart are the main non-invasive diagnostic tools. Cardiac catheterisation is seldom necessary. Tumour biopsy with histological assessment remains the gold standard for confirmation of the diagnosis. Surgical resection of primary cardiac tumours should be considered to relieve symptoms and mechanical obstruction to blood flow. The outcome of surgical resection in symptomatic, non-myxomatous benign cardiac tumours is favourable. Patients with primary cardiac malignancies may benefit from palliative surgery but this approach should not be recommended for patients with metastatic cardiac tumours. Surgery, chemotherapy and radiotherapy may prolong survival. The prognosis for malignant primary cardiac tumours is generally extremely poor.

Definition, epidemiology and diagnosis

Cardiac tumours are benign or malignant neoplasms arising primarily in the inner lining, muscle layer, or the surrounding pericardium of the heart. Cardiac tumours can

be primary or metastatic. Primary cardiac tumours are rare in paediatric practice with a prevalence of 0.0017 to 0.28 in autopsy series. In contrast, the incidence of cardiac

tumours during fetal life has been reported to be approximately 0.14% [1-3].

The vast majority of primary cardiac tumours in children are benign, whilst approximately 10% are malignant. Secondary malignant tumours are 10–20 times more prevalent than primary malignant tumours [4]. The frequency and type of cardiac tumours in adults differ from children with 75% being benign and 25% being malignant. Myxomas are the most common primary tumours in adults constituting 40% of benign tumours. Sarcomas make up 75% of malignant cardiac masses [5,6].

Rhabdomyoma is the most common cardiac tumour during fetal life and childhood (Table 1). This is usually followed by teratoma, fibroma and haemangioma [3]. Myxoma is exceedingly rare in foetuses and neonates [4,7]. Likewise, fibroma and intracardiac teratoma are exceptionally rare in adults but more commonly seen in the first year of life during childhood. Rhabdomyoma and pericardial teratoma make up more than 70% of the primary tumours of the heart in foetuses, neonates, and infants [8,9].

Cardiac tumours may present in foetal or post-natal life. The presenting features depend on the size and location of the mass. In the foetus a tumour can be noted on a routine antenatal anomaly scan as an intracardiac mass. The manifestations of a cardiac tumour in foetal life include arrhythmia, congestive heart failure, hydrops, and not infrequently stillbirth. In postnatal life cardiac tumours may affect the integrity and function of the adjacent cardiac structures leading to severely compromised blood flow due to inflow (Figure 1) or outflow tract obstruction (Figure 2), cyanosis, murmur, respiratory distress, myocardial dysfunction, valvular insufficiency, arrhythmias, and sudden death [2,8].

The diagnosis of cardiac tumours can be established in symptomatic patients, but in rare cases sudden death is the presenting feature. Echocardiography or Magnetic Resonance Imaging (MRI) is usually adequate to facilitate the diagnosis of cardiac tumours. Cardiac catheterisation is rarely necessary. Tumour biopsy, with histological assessment, remains as the gold standard for confirmation of the diagnosis.

Due to the progressive nature of pregnancy, fetal cardiac tumours are expected to grow antenatally and it is not unusual for cardiac lesions to be missed at an early obstetric scan. Some tumours can be detected from 20 weeks onwards but the majority will develop later in the course of the pregnancy (Figure 3). Most fetal cardiac tumours will be readily detectable in the late second or third trimester [3,8].

Benign cardiac tumours

Rhabdomyoma

The most common primary cardiac tumour in infants and children is rhabdomyoma. It accounts for more than 60% of all primary cardiac tumours [6,7]. Rhabdomyomas are usually located within the ventricles but not infrequently they may also originate in the atriums. Their location in the atrioventricular junction may have a rather peculiar effect where tumour may act like an accessory pathway with resultant pre-excitation on twelve lead electrocardiogram (ECG).

Fetal diagnosis of cardiac rhabdomyoma is most commonly made on a 20-week anomaly scan after incidental detection of multiple intracardiac masses. Occasionally, cardiac rhabdomyoma may be noted coincidentally during evaluation for fetal cardiac arrhythmia.

Although the association of multiple cardiac rhabdomyomas with tuberous sclerosis has long been recognised, the association with a single rhabdomyoma is not clear. However, in case of a solitary tumour a careful examination of cardiac chambers should be made in order not to miss smaller lesions elsewhere. Multiple cardiac rhabdomyomas in fetal life may herald the diagnosis of tuberous sclerosis well before the other features of the disease, such as skin signs or seizures, emerge in infancy [10,11]. The incidence of tuberous sclerosis in patients with cardiac rhabdomyoma has been reported to be between 60–80% [12,13].

Equally in patients with the diagnosis of tuberous sclerosis, cardiac rhabdomyoma can be detected between 43–72% of cases and their presence may assist in making a definitive diagnosis of the condition [10,11]. However, the diagnosis of tuberous sclerosis must only be made on the basis of strict criteria, and the presence of multiple cardiac rhabdomyomas, whilst raising strong suspicions, is not by itself sufficient evidence to establish the diagnosis. Nevertheless, detection of multiple cardiac tumours should raise a strong suspicion of rhabdomyoma, hence tuberous sclerosis. In such patients a detailed family history should be obtained and genetic counselling should be offered [14].

After birth, symptoms are commonly related to obstruction of inflow or outflow tracts (Figures 4 and 5).

Clinical examination may reveal a murmur, reduced peripheral pulses or cyanosis. Arrhythmias are not a rare event and have been reported to occur in 16 to 47% of cases with cardiac rhabdomyoma. Atrial or ventricular arrhythmias frequently occur but a higher incidence of Wolff-Parkinson-White syndrome has been noted in patients with tuberous sclerosis (1.5%) compared to the

Table 1: Frequency Distribution of Cardiac Tumours in Children

Primary Benign	Frequency (%)
Rhabdomyoma	40-60
Teratoma	15-19
Fibroma	12-16
Myxoma	2-4
Haemangioma	5
Lymphangioma	}
Haemangiopericytoma	} Very rare
Oncocytic tumours	}
Primary Malignant	
Rhabdomyosarcomas	2
Fibrosarcoma	2
Secondary Metastatic tumours	
Neuroblastoma	}
Leukaemia	} very
Lymphoma	} rare
Melanoma	}

general population (0.15%). This may be explained by the fact that the tumour cells may create continuity at the atrioventricular junction between the atrial and ventricular myocardium. Since the tumour cells are structurally similar to Purkinje cells they can function like accessory pathways [15]. As the tumour regresses, the associated arrhythmias also undergo spontaneous resolution and loss of the delta wave is frequently encountered [16] (Figures 6 and 7).

Macroscopically rhabdomyomas appear uniform, round and solid, and are brighter than the neighbouring healthy

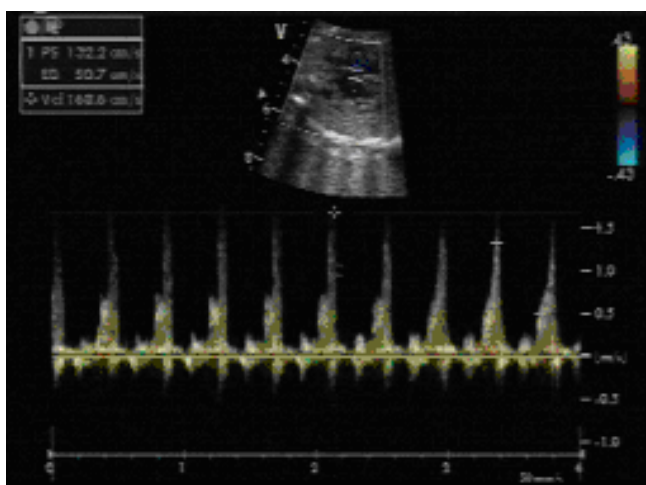

Figure 1
A foetal tumour in the left ventricular (LV) cavity causing LV outflow tract obstruction.

myocardium. Their predominant location is the ventricular myocardium, but they can also be seen in the atrial wall. Rhabdomyomas are most commonly multiple and intracavitary extensions are found in up to 50% of patients. Echocardiography is diagnostic and shows multiple bright intramural masses with luminal extensions (Figure 8).

Microscopically each tumour shows pathognomonic spider cells with centrally placed cytoplasm containing the nucleus and myofibrils radiating to the cell wall. Rhabdomyomas are not considered to be true tumours and many authors would describe them as hamartomas of striated muscular fibres occurring solely in the heart [17]. Rhabdomyomas exhibit immunoreactivity with the muscle markers desmin, actin, myoglobin, vimentin, and also with hamartin and tuberin. Immunohistochemical studies showed that the spider cells exhibit immunoreactivity with ubiquitin. The ubiquitin pathway is associated with the degradation of myofibrils, progression of cytoplasmic vacuolisation with the formation of spider cells, enlargement of glycogen vacuoles, apoptosis, myxoid degeneration and regression of the rhabdomyomas. These above events may provide plausible explanation for the spontaneous regression of rhabdomyomas [18]. The outcome of antenatally detected cardiac rhabdomyomas is favourable. Once foetal somatic growth is completed, hamartomas lose their mitotic potential and undergo apoptosis [19]. The majority of tumours will regress towards the end of the third trimester although rarely some may continue to grow larger. Despite the expected shrinkage of these tumours, unexpected foetal loss may occur due to arrhythmias or obstruction of blood flow.

After birth, rhabdomyoma cells lose their ability to divide and regression of the tumour in infancy is an expected outcome, regardless of size of the tumour [20-22]. Hence, following birth, tumour regression is a rule rather than an exception. Complete resolution of more than 80% of the tumours may occur during early childhood [23].

Thus, due to high rate of spontaneous regression, after birth these tumours can be managed conservatively with echocardiography and ECG monitoring. Surgical intervention should be preserved only for sick patients with symptoms of severe obstruction with haemodynamic compromise or haemodynamically significant and intractable arrhythmias that are unresponsive to antiarrhythmic drugs [24,25].

Fibroma

Fibromas are solitary tumours that are mainly located in the ventricular septum. Fibromas are derived from connective tissue fibroblasts. They are primarily seen in childhood and the size may vary from 1 to 10 cm. Fibroma may

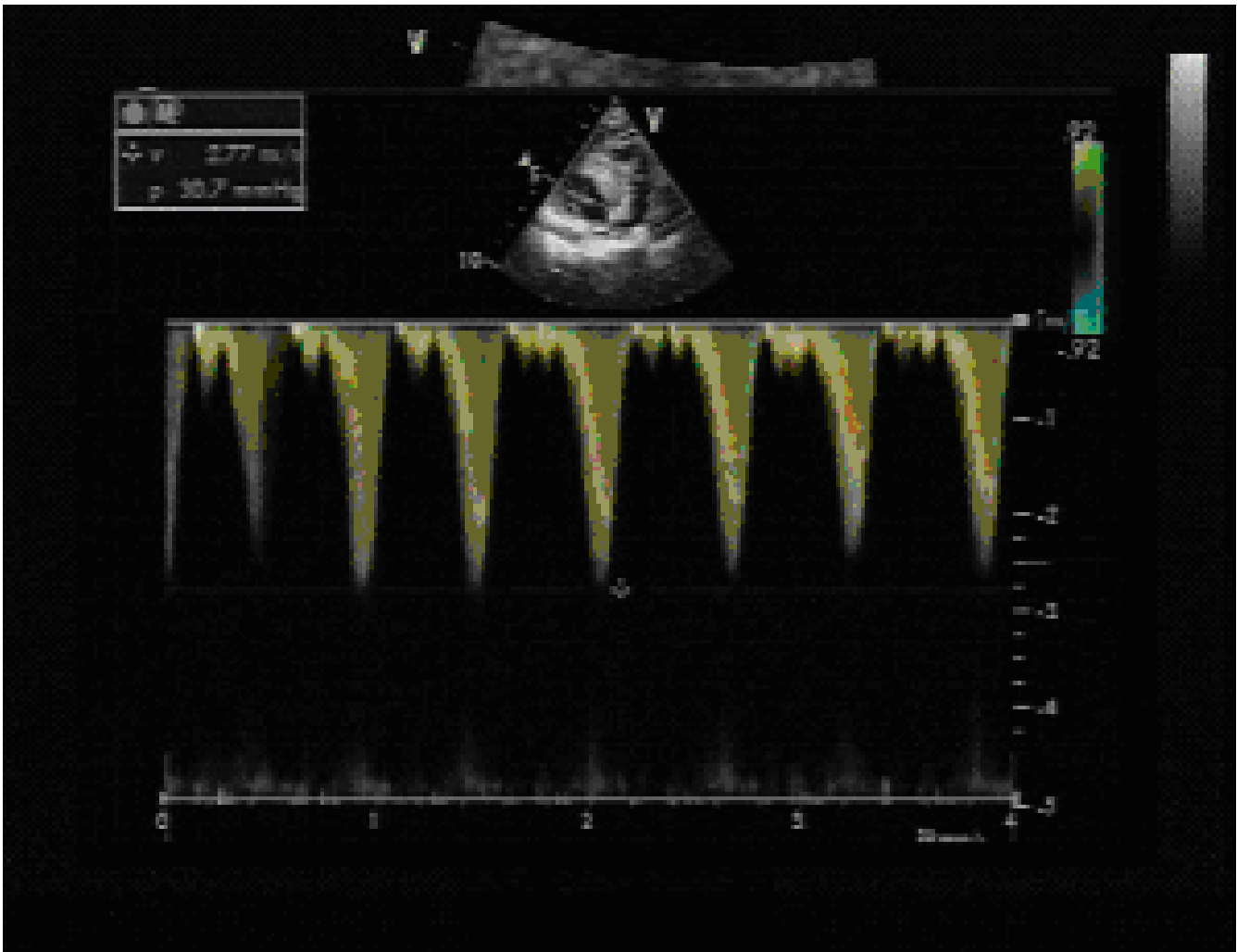

Figure 2

Right ventricular (RV) tumour in a 2-year-old child resulting in RV outflow tract obstruction. The Doppler velocity is 2.77 m/sec.

invade the ventricular muscle, replace the working myocardium and may result in intractable congestive heart failure or cyanosis. Not infrequently, a fibroma may extend into the ventricular conduction system and can cause ventricular arrhythmias [26-28].

Macroscopically, a fibroma is clearly demarcated from the myocardium, but interdigitations with the surrounding myocardium can be seen on microscopy (Figures 9 and 10). Calcification of the central portion of the tumour is pathognomonic for fibroma reflecting poor blood supply to the mass [29].

Cardiac fibromas usually remain dormant and spontaneous regression rarely occurs, therefore total surgical resection is normally recommended. Large tumours can be resected subtotally. If progressive loss of working myocar-

dial fibres continues and cardiac failure does not resolve following tumour resection, heart transplantation may be considered [30,31].

Teratoma

Cardiac teratoma is a rare tumour of the heart and pericardium [32]. Teratomas are the second most common tumour in the fetus and neonate after rhabdomyoma [33-36]. Most commonly, these tumours are detected in the pericardial cavity attached to the pulmonary artery and aorta [37] (Figure 11). The tumour size within the heart varies from 2 to 9 cm in diameter, and intrapericardial tumours as large as 15 cm have been reported [37,38]. Intracardiac tumours arise from the atrial or ventricular wall as nodular masses protruding into the cardiac chambers. Cardiac and pericardial teratomas are easily detected in



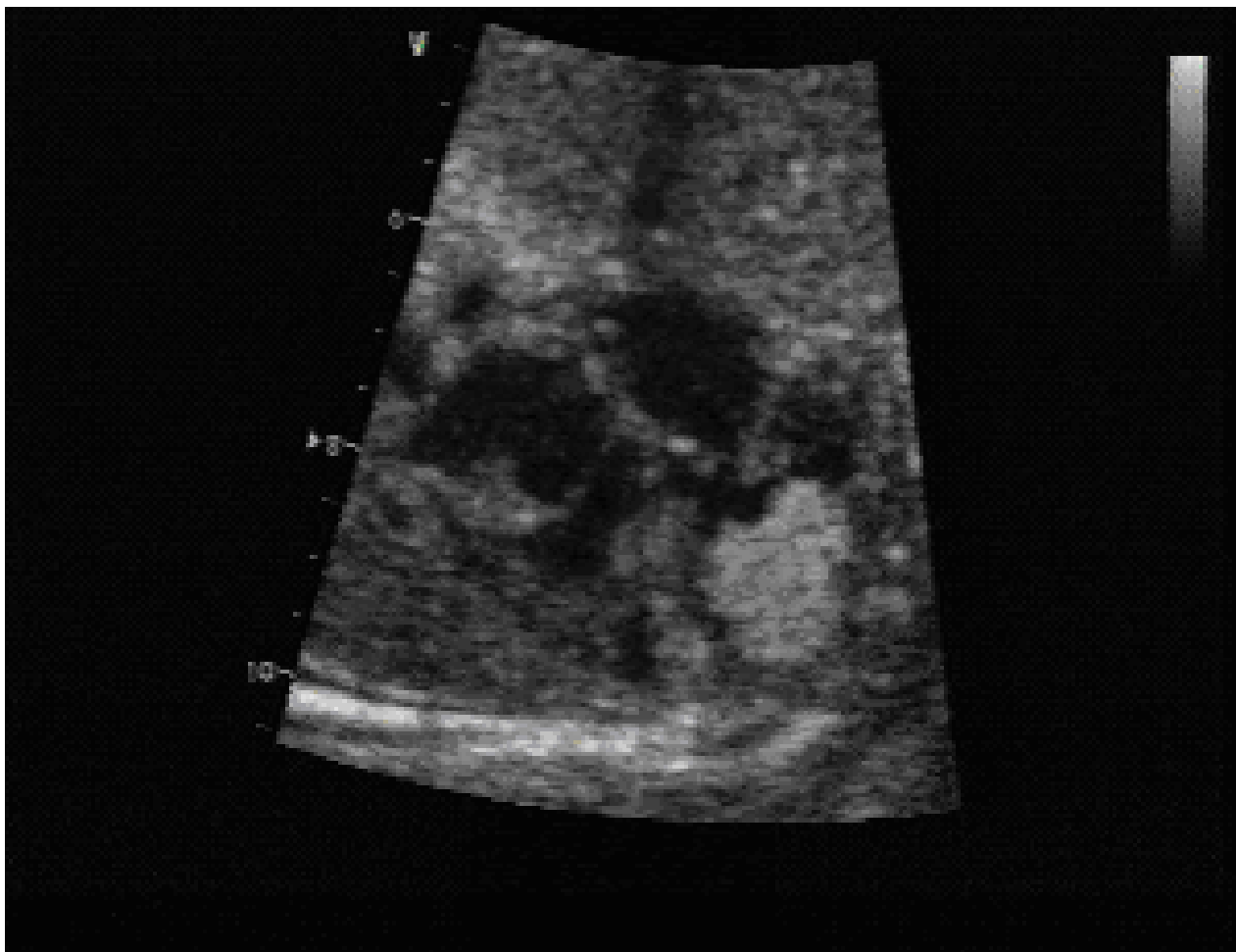

Figure 3
Multiple rhabdomyomas are found on a foetal ultrasound at 20 weeks of gestation. Rhabdomyomas appears brighter than the surrounding myocardium.



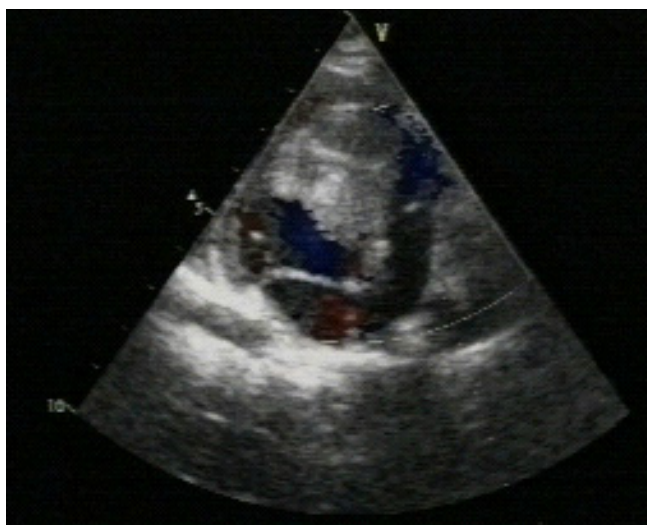

Figure 4
A tumour in the RV cavity results in RV midcavity obstruction.

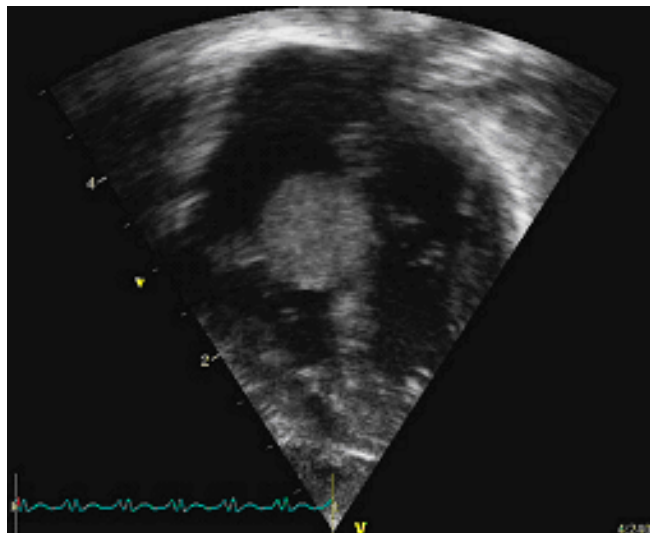

Figure 5
Rhabdomyoma on the tricuspid valve with some inflow obstruction in a different patient.

the fetus and neonate by two-dimensional echocardiography as heterogeneous and encapsulated cystic masses.

The main clinical findings in the foetus or neonate relate to the mass effect of the tumour and to the accumulation of fluid in the pericardial space (Figure 12). Fetal hydrops and stillbirth may occur. Respiratory distress, cyanosis, and congestive heart failure are predominant signs in the neonate. Pericardial effusion may lead to cardiac compression and tamponade. The pericardial effusion is usually serous and contains small numbers of mesothelial cells [39].

Macroscopically teratomas have a typical cystic and multilobulated appearance (Figure 13).

Teratomas histologically contain multiple immature elements including epithelium, neuroglial tissue, thyroid, pancreas, smooth and skeletal muscle, cartilage and bone (Figure 14).

Although teratomas have been considered to be benign, tumour recurrence after resection or malignant differentiation has been reported. Most intrapericardial teratomas can be easily dissected off from the great vessels; on the contrary, surgical removal of intracardiac ones is technically more difficult [40].

Myxoma

Myxoma is the most common primary cardiac tumour in adults (65%) with particular predilection to females [41]. The left atrium is the most common location (90%) but they can be seen on the right atrium as well [5]. In 90% of cases the myxoma is solitary. Myxomas usually do not cause cardiac murmurs, but more often they present with breathlessness, syncope, embolus, congestive heart failure, arrhythmias and constitutional symptoms. As the presenting symptoms may not suggest a cardiac cause, myxomas may present late in the disease and at this stage cardiac signs may then also ensue. On occasions, left-sided myxomas may cause diastolic murmurs or added sounds ("diastolic plop") due to inflow obstruction. Right-sided myxomas are rare and they may lead to tricuspid or pulmonary artery obstruction or pulmonary embolism.

Familial occurrence of myxomas has been reported, usually seen in younger patients [42]. These myxomas are associated with multiple endocrine syndromes including LAMB (lentiginos, atrial myxoma, mucocutaneous myxoma, and blue naevi) and NAME (naevi, atrial myxoma, myxoid neurofibromatosis, and ephelides). Familial tumours are predominantly multiple but the sporadic cases are mostly solitary. Screening of first-degree relatives

cases of multiple myxomas should therefore be considered.

Macroscopically, myxomas are pedunculated with a short, broad-based attachment to the atrial wall. They are gelatinous in consistency. The echocardiographic appearance of a myxoma is highly suggestive of the diagnosis: it has a pedicle, with irregular, non-homogenous small lucencies or calcifications on it and the location is characteristically to the atrial septum, around foramen ovale [43-45]. In contrast, an intracardiac thrombus is usually homogeneous in appearance.

The treatment of choice is complete surgical excision of the myxoma with removal of substantial portion of healthy adjacent endocardial tissue. If the surrounding tissue along with the myxoma is not resected completely, the tumour is likely to recur. Prognosis following surgery is quite good, albeit with a recurrence rate of up to a 5% if there has been inadequate resection, intraoperative implantation, tumour embolisation, or unrecognised multiple lesions [46,47]. Survival after surgery has been reported to be excellent with no late deaths attributable to surgery or to myxoma recurrence during 16 years of follow up [48].

Haemangioma

Haemangioma is an exceedingly rare tumour and can be located anywhere within the cardiac layers with slight predilection to the ventricular septum and right atrium [49,50]. Macroscopically, haemangiomas are subendocardial nodules measuring 2–4 cm in diameter. Microscopically, they may have capillary, cavernous, intramuscular or haemangioendotheliomatous features. The presence of multiple haemangiomas in the skin should raise suspicion of a cardiac haemangioma in the neonate [51].

Haemangiomas are benign tumours and undergo spontaneous regression with a good prognosis. However, their clinical course may be unfavourable in infants due to high-output cardiac failure, haemorrhage from ruptured vessels, and thrombocytopenia. Ventricular tachycardia and cardiac tamponade are not uncommon [51]. Complete surgical excision may be difficult because of the vascular nature of the tumour [52].

Histiocytoid nodule – oncocytic cardiomyopathy – Purkinje cell tumour

These hamartomatous masses differ distinctly from rhabdomyomas. They are mostly found in infants and young children presenting with refractory arrhythmias or sudden unexpected death. They have a predilection to the female sex. These masses have been described with a variety of names such as infantile histiocytic cardiomyopathy, oncocytic cardiomyopathy, histiocytoid cardiomyopathy,

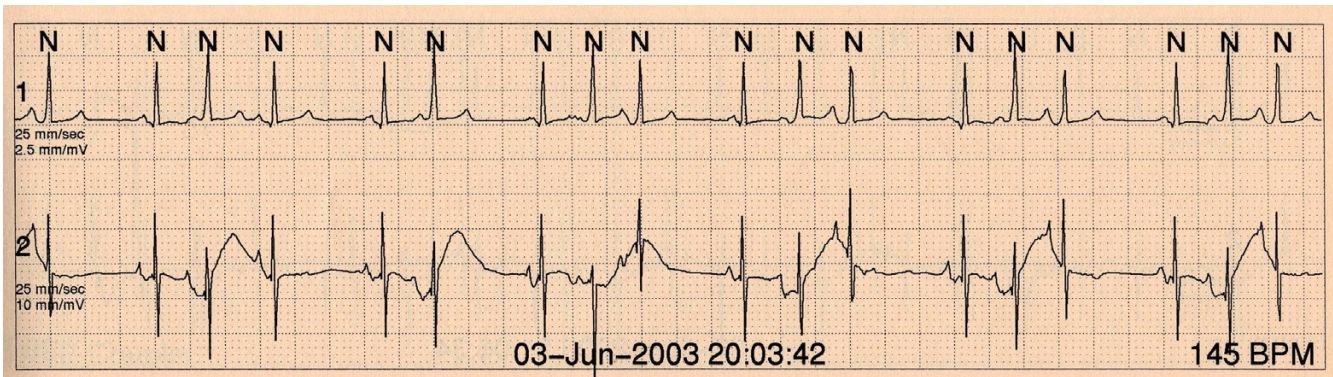

Figure 6
A 24-hour Holter on a child a month after birth shows pre-excitation and premature atrial beats.

Purkinje cell tumour, focal lipid cardiomyopathy, and idiopathic infantile cardiomyopathy [53,54].

The most common clinical presentation is refractory arrhythmias such as ventricular fibrillation, ventricular tachycardia, and junctional tachycardia [55-58]. Prema-

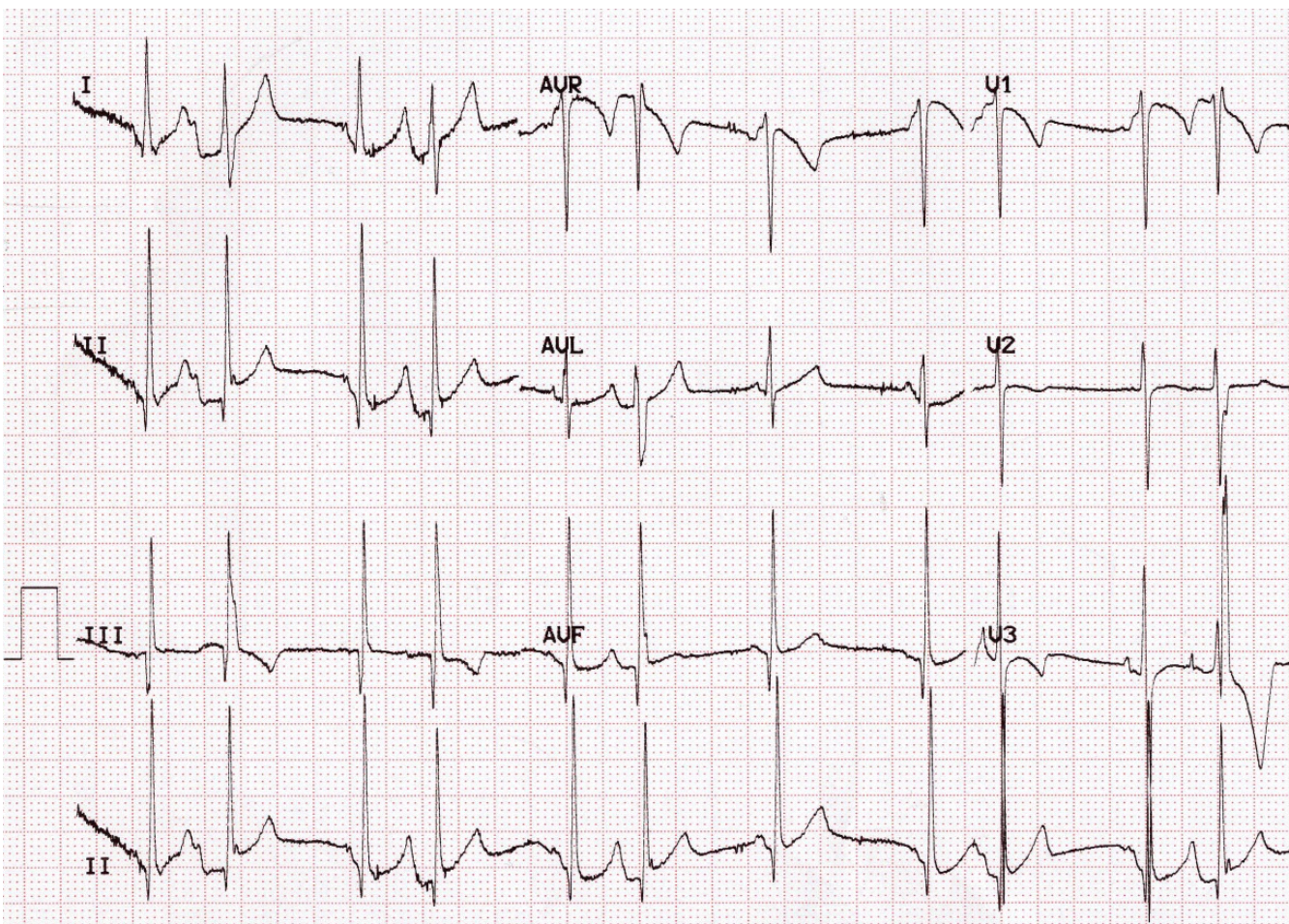

Figure 7
In the same child aged 3 years the 12-lead ECG reveals loss of pre-excitation but ongoing premature atrial complexes.

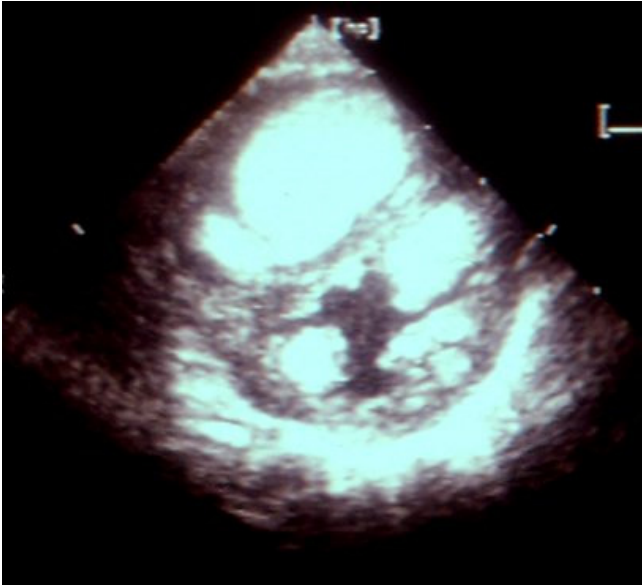

Figure 8
Echocardiography on a newborn child shows multiple rhabdomyomas in both ventricles. In this child the diagnosis of tuberous sclerosis was confirmed.

ture ventricular contractions, supraventricular tachycardia, and partial or complete atrioventricular block can

also be seen. Oncocytic cardiomyopathy is an important cause of sudden unexpected death in infancy [59].

Macroscopically, these masses present as focal yellowish nodules or yellow areas of discoloration composed of vacuolated histiocyte-like cells within the myocardium. In up to one-third of patients the tumours may be associated with cardiac or extracardiac anomalies such as atrial and ventricular septal defects, hypoplastic left heart syndrome, cleft palate, and anomalies of the eyes, skin and central nervous system [59,60]. Their size varies from 1 to 2 mm in diameter. The most common locations are conduction system and the left ventricle [58].

Microscopically, these masses contain large oval cardiac myocytes with a coarse granular pale cytoplasm (Figure 15). The cytoplasm is filled with bizarre looking mitochondria. The term oncocytic cardiomyopathy describes the process of the granules (mitochondria) replacing the working myofibrils (Figure 16). Infants with oncocytic cardiomyopathy may show similar oncocytic cells in other organs including the trachea, adrenal, thyroid, anterior pituitary, and salivary glands [60,61].

Echocardiography may reveal nodular deposits on the ventricular endocardium or valves [62]. If left untreated, oncocytic cardiomyopathy may have a fatal course in infants with multiple unresectable lesions. Some patients

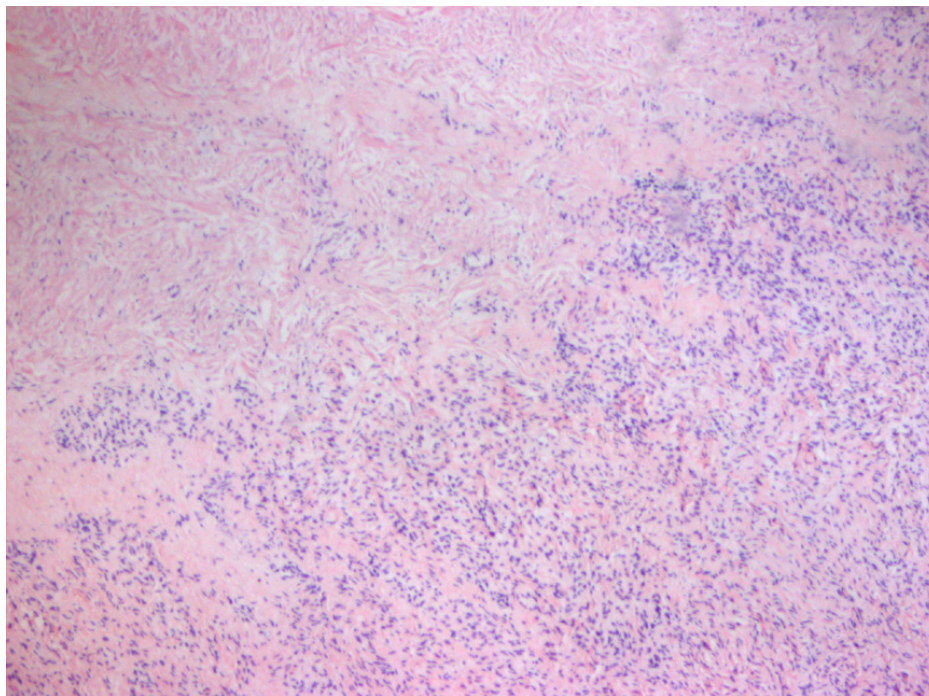

Figure 9
Fibroma of the heart of a foetus. There is macerated myocardium.

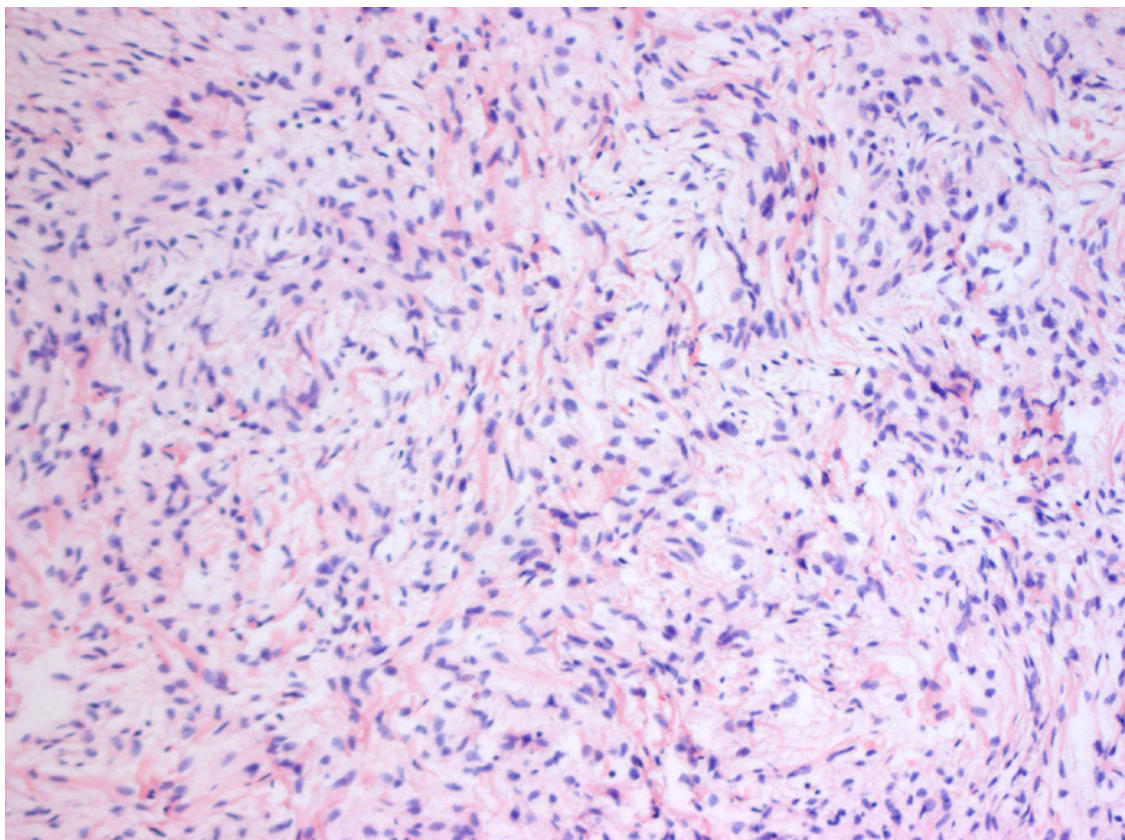

Figure 10
The second image shows that the tumour composed of fibroblasts arranged in fascicles.



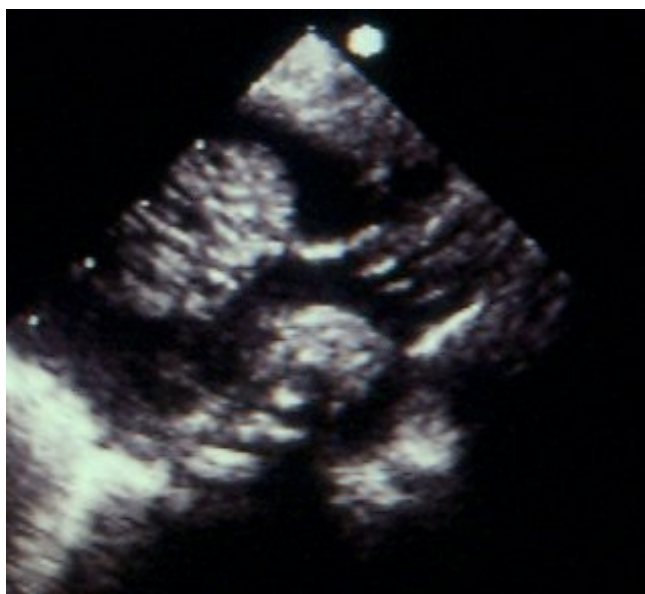

Figure 11
Cystic teratoma (*) attached to the aortic root (Ao).

may benefit from electrophysiological studies with mapping and surgical excision [57,63].

Lipoma

Cardiac lipomas are rare lesions and occur exclusively in adults. They are encapsulated subepicardial masses. They are commonly silent but rarely may cause symptoms including arrhythmias and atrioventricular block [64,65].

Malignant cardiac tumours

Primary malignant cardiac tumours

Up to a quarter of all cardiac tumours may exhibit some features of malignancy. Ninety five percent of these primary malignancies are sarcomas [66], the other 5% are lymphomas. Sarcomas are more common in adults and most commonly located in the right atrium. These mesenchymal tumours show various morphologies. The clinical course is usually aggressive with extensive local infiltration, intracavity obstruction and death.

Angiosarcoma

Angiosarcomas are the most common primary cardiac malignancy and more common in male sex. Eighty per-

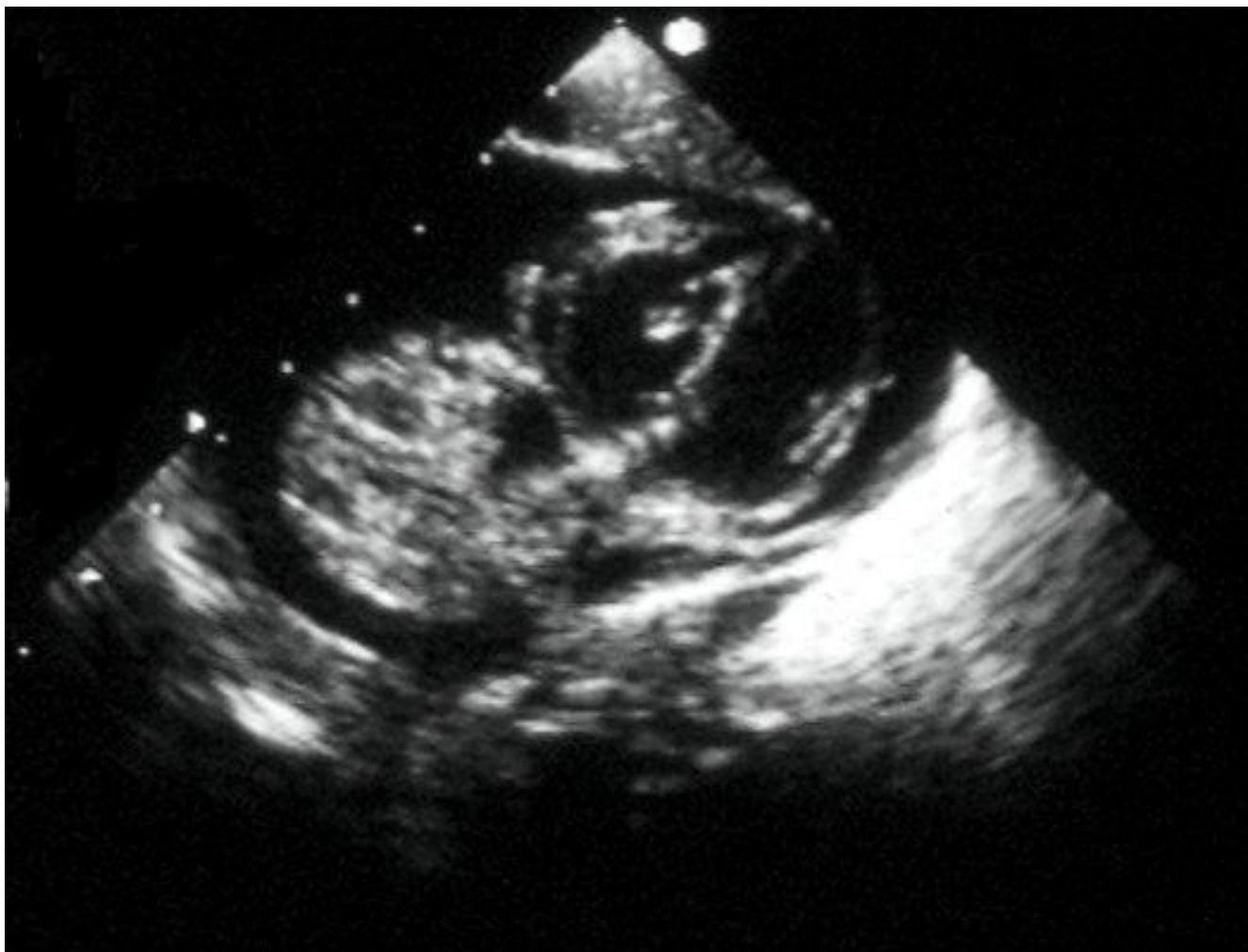

Figure 12
Pericardial effusion (*) and cystic teratoma (♥) in a child.

cent of these tumours originate in the right atrium or pericardium [66,67]. Echocardiography shows a broad based atrial mass close to the inferior vena cava with frequent epicardial, endocardial or intracavity extensions. Local pulmonary, pleural and mediastinal metastases are frequent. Clinical findings include right-sided heart failure, pericardial disease, pleuritic chest pain, dyspnoea, and pericardial effusion. Some patients (10%) may present with nonspecific symptoms such as fever, weight loss, and malaise. The outlook is poor, and most patients die shortly after the onset of symptoms.

Rhabdomyosarcoma

Rhabdomyosarcomas are the second most common primary malignancy of the heart. Their origin is of striated muscle. These malignancies are most common in adult males and can occur in any heart chamber. The most common presenting symptoms are nonspecific including

fever, anorexia, malaise, and weight loss. The symptoms associated with pericardial disease, pleural effusion, and embolic phenomena are also common. As compared to angiosarcoma, diffuse pericardial involvement is not common and the tumour rarely invades beyond the parietal pericardium. The prognosis is poor [66,69].

Fibrosarcoma

Fibrosarcomas are mesenchymal tumours with fibroblastic origin. These tumours can be seen within the left or right heart chambers [66,69]. At postmortem they are usually found in multiple intracardiac sites as firm, greyish-white small nodules. The clinical findings include heart murmurs, nonspecific ECG changes, chest pain, fever, and malaise. They may spread to surrounding structures [25]. The outlook is poor with death ensuing within a year of diagnosis.



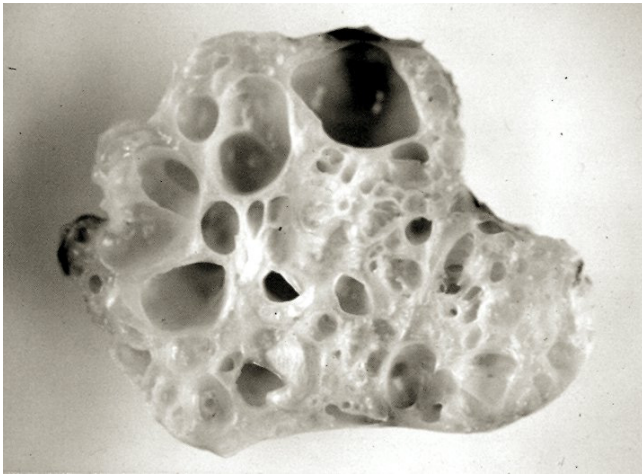

Figure 13
Typical cystic and multi-lobular appearance of a teratoma excised from heart.

Lymphoma

Primary lymphoma of the heart is rare and involves only the heart or the pericardium [70]. These tumours can be seen in various cardiac sites without any specific predilection. They may present with congestive heart failure, cardiomegaly, or pericardial effusion and may be seen as part of the acquired immunodeficiency syndrome [71]. Surgical resection and radiotherapy offer limited success.

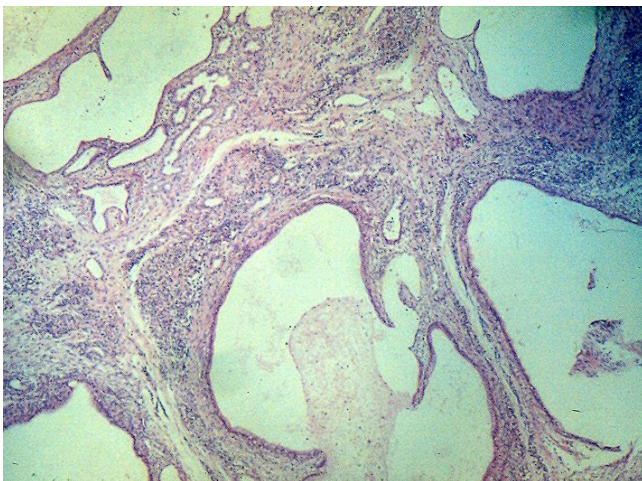

Figure 14
Histology of a teratoma showing multiple immature elements in it.

Intrapericardial pheochromocytoma

These tumours are soft, vascular and originate from autonomic paraganglia. They may be found within the atrium, in the atrial septum, in coronary, pulmonary, or aortic locations. If the tumour can be resected, the prognosis is favourable [72,73].

Secondary malignant (metastatic) cardiac tumours

The incidence of cardiac metastases with malignant tumours is estimated to be approximately 1% and 20 times higher than primary malignancies of the heart [4,74]. The most common cardiac metastases originate from lung tumours in men and breast tumours in women. Metastatic tumours are mostly located in the epicardial surface of the heart.

Macroscopically carcinomatous metastatic tumours are multiple small, discrete, and firm nodules. Carcinomas are more frequent than sarcomatous infiltrations.

Melanoma shows a special affinity to spread to heart with equal distribution to all four chambers [75]. Leukemias and lymphomas may cause intramyocardial infiltration, haemorrhagic pericardial effusion, but occasionally they can remain asymptomatic [66,70,71,76].

The majority of metastatic tumours remain silent but some may present with arrhythmias, cardiac failure, or pericardial effusion.

Diagnostic methods

Echocardiography, Computing Tomography (CT) and MRI of the heart are the main non-invasive diagnostic tools. Open surgical or endomyocardial biopsy is only utilised to reveal the histology of the lesion before surgical resection. A thorough metastatic check should be carried out with CT or MRI imaging before removal of malignant cardiac tumours. A bone marrow biopsy or bone scan may be necessary.

Treatment

Resection

Myxomas should be excised completely along with a small rim of surrounding healthy myocardium. In view of their potential for embolisation or valvular obstruction, early resection of myxomas is recommended.

Surgical resection of primary cardiac tumours should only be considered to relieve symptoms and mechanical obstruction to blood flow. The outcome of surgical resection in symptomatic, non-myxomatous benign cardiac tumours is favourable [77,78].

Primary cardiac malignancies may benefit from palliative surgery but this approach cannot be recommended for

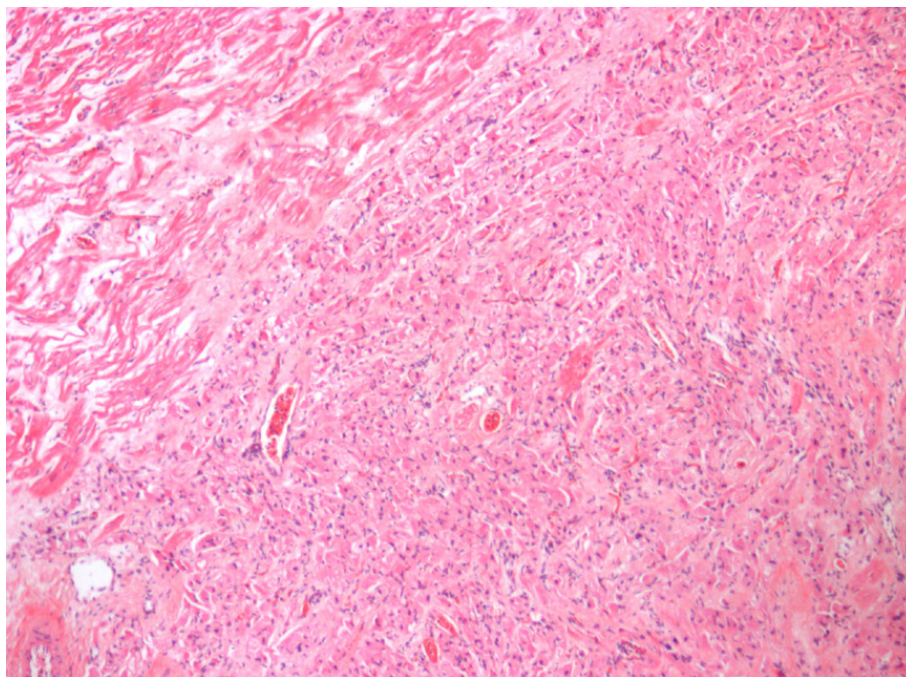

Figure 15
Microscopically histiocytoid nodules contain large oval cardiac myocytes with coarse granular pale cytoplasm.

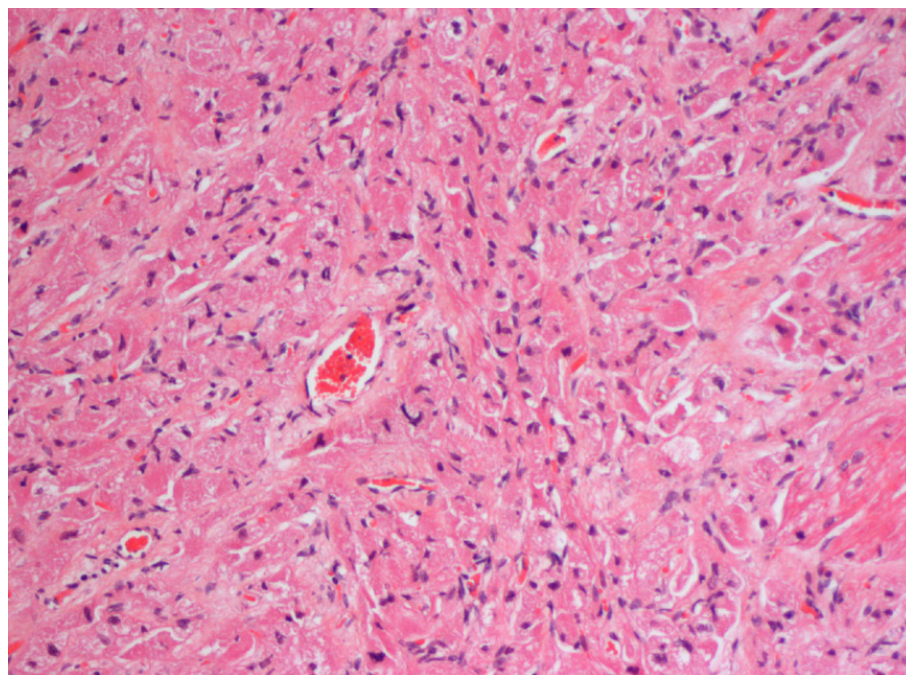

Figure 16
High power microscopy showing enlarged, granular-appearing myocytes.

patients with metastatic cardiac tumours. Surgery, chemotherapy and radiotherapy may prolong survival. The prognosis for malignant primary cardiac tumours is generally extremely poor.

Transplantation

If the resection of the tumour is not achievable in severely symptomatic patients, orthotopic cardiac transplantation may be considered. This treatment modality is only an option for patients with unresectable cardiac tumours with no evidence of metastatic involvement of the heart.

Competing interests

The author(s) declare that they have no competing interests.

Authors' contributions

OU is the principal author and editor of this article. He was commissioned to write the review. He has designed, written, reviewed the article and has given final approval of the version to be published. OU also provided the figures from his own collection. DGW revised the final manuscript and helped with the organisation of references. DGW, GMV, JMP and JVDG have been involved in revising the article critically for important intellectual content. GMV has also provided figures 6 and 11 from his collection. All authors read and approved the manuscript.

References

- McAllister HA Jr: **Primary tumours of the heart and pericardium.** *Pathol Annu* 1979, **14**:325-355.
- Nadas AS, Ellison RC: **Cardiac tumors in infancy.** *Am J Cardiol* 1968, **21**:363-366.
- Holley DG, Martin GR, Brenner JI: **Diagnosis and management of fetal cardiac tumors: a multicenter experience and review of published reports.** *J Am Coll Cardiol* 1995, **26**:516-520.
- Lam KY, Dickens P, Chan AC: **Tumors of the heart. A 20-year experience with a review of 12,485 consecutive autopsies.** *Arch Pathol Lab Med* 1993, **117**:1027-1031.
- Bulkley BH, Hutchins GM: **Atrial myxomas: a fifty year review.** *Am Heart J* 1979, **97**:639-643.
- Chan HS, Sonley MJ, Moes CA, Daneman A, Smith CR, Martin DJ: **Primary and secondary tumours of childhood involving the heart, pericardium, and great vessels. A report of 75 cases and review of the literature.** *Cancer* 1985, **56**:825-836.
- Beghetti M, Gow RM, Haney I, Mawson J, Williams WG, Freedom RM: **Pediatric primary benign cardiac tumours: a 15-year review.** *Am Heart J* 1997, **134**:1107-1114.
- Groves AM, Fagg NL, Cook AC, Allan LD: **Cardiac tumours in intrauterine life.** *Arch Dis Child* 1992, **67**:1189-1192.
- Simcha A, Wells BG, Tynan MJ, Waterston DJ: **Primary cardiac tumours in childhood.** *Arch Dis Child* 1971, **46**:508-514.
- Nir A, Tajik AJ, Freeman WK, Seward JB, Offord KP, Edwards WD, Mair DD, Gomez MR: **Tuberous sclerosis and cardiac rhabdomyoma.** *Am J Cardiol* 1995, **76**:419-421.
- Webb DW, Thomas RD, Osborne JP: **Cardiac rhabdomyomas and their association with tuberous sclerosis.** *Arch Dis Child* 1993, **68**:367-370.
- Harding CO, Pagon RA: **Incidence of tuberous sclerosis in patients with cardiac rhabdomyoma.** *Am J Med Genet* 1990, **37**(4):443-446.
- Watson GH: **Cardiac rhabdomyoma in tuberous sclerosis.** *Ann NY Acad Sci* 1991, **61**:50-57.
- Roach ES, Gomez MR, Northrup H: **Tuberous sclerosis complex consensus conference: revised clinical diagnostic criteria.** *J Child Neurol* 1998, **13**(12):624-628.
- Mas C, Penny DJ, Menahem S: **Pre-excitation syndrome secondary to cardiac rhabdomyomas in tuberous sclerosis.** *J Paediatr Child Health* 2000, **36**(1):84-86.
- O'Callaghan FJ, Clarke AC, Joffe H, Keeton B, Martin R, Salmon A, Thomas RD, Osborne JP: **Tuberous sclerosis complex and Wolff-Parkinson-White syndrome.** *Arch Dis Child* 1998, **78**:159-162.
- Fenoglio JJ, McAllister HA, Ferrans VJ: **Cardiac rhabdomyoma: a clinicopathologic and electron microscopic study.** *Am J Cardiol* 1976, **38**(2):241-251.
- Krymskaya VP: **Tumour suppressors hamartin and tuberlin: intracellular signalling.** *Cell Signal* 2003, **15**(8):729-739.
- Satge D, De Geeter B: **Rhabdomyomes cardiaques et apoptose: les régressions sont-elles contrôlées par l'organisme?** *Arch Mal Coeur Vaiss* 1992, **85**:603-608.
- Smythe JF, Dyck JD, Smallhorn JF, Freedom RM: **Natural history of cardiac rhabdomyoma in infancy and childhood.** *Am J Cardiol* 1990, **66**:1247-1249.
- Uzun O, McGawley G, Wharton GA: **Multiple cardiac rhabdomyomas: tuberous sclerosis or not?** *Heart* 1997, **77**:388.
- Paladini D, Palmieri S, Russo MG, Pacileo G: **Cardiac multiple rhabdomyomatosis: prenatal diagnosis and natural history.** *Ultrasound Obstet Gynecol* 1996, **7**:84-85.
- Bosi G, Linthermans JP, Pellegrino PA, Svaluto-Moreolo G, Vliers A: **The natural history of cardiac rhabdomyoma with and without tuberous sclerosis.** *Acta Paediatr* 1996, **85**:928-931.
- Corno A, de Simone G, Catena G, Marcelletti C: **Cardiac rhabdomyoma: surgical treatment in the neonate.** *J Thorac Cardiovasc Surg* 1984, **87**:725-731.
- Black MD, Kadletz M, Smallhorn JF, Freedom RM: **Cardiac rhabdomyomas and obstructive left heart disease: histologically but not functionally benign.** *Ann Thorac Surg* 1998, **65**:1388-1390.
- Isaacs H Jr: **Fetal and Neonatal Cardiac Tumors.** *Pediatr Cardiol* 2004, **25**:252-273.
- Becker AE: **Primary heart tumors in the pediatric age group: a review of salient pathologic features relevant for clinicians.** *Pediatr Cardiol* 2000, **21**:317-332.
- Marin-Garcia J, Fitch CW, Shenefelt RE: **Primary right ventricular tumor (fibroma) simulating cyanotic heart disease in a newborn.** *J Am Coll Cardiol* 1984, **3**:868-871.
- Soler-Soler J, Romero-Gonzalez R: **Calcified intramural fibroma of the left ventricle.** *Eur J Cardiol* 1975, **3**:71-73.
- Burke AP, Rosado-de-Christensen M, Templeton PA, Virmani R: **Cardiac fibroma: clinicopathologic correlates and surgical treatment.** *J Thorac Cardiovasc Surg* 1994, **108**:862-867.
- Geha AS, Weidman WH, Soule EH, McGoon DC: **Intramural ventricular cardiac fibroma. Successful removal in two cases and review of the literature.** *Circulation* 1967, **36**:427-440.
- Ali SZ, Susin M, Kahn E, Hajdu SI: **Intracardiac teratoma in a child simulating an atrioventricular nodal tumour.** *Pediatr Pathol* 1994, **14**:913-917.
- Fyler DC: **Report of the New England Regional Infant Cardiac Program.** *Pediatrics* 1980, **65**(suppl):376.
- Isaacs H Jr: **Tumors.** In *Potter's Pathology of the Fetus and Infant Volume 2*. Edited by: Gilbert-Barness E. St Louis: Mosby; 1997:1319-1323.
- Isaacs H Jr: **Tumors of the Fetus and Newborn.** In *Major Problems in Pathology Volume 35*. Saunders, Philadelphia: Saunders; 1997:330-343.
- Becker AE: **Primary heart tumors in the pediatric age group: a review of salient pathologic features relevant for clinicians.** *Pediatr Cardiol* 2000, **21**:317-332.
- Uzun O, Dickinson DF, Watterson KG: **Acute tamponade due to massive cystic teratoma in a newborn infant.** *Heart* 1996, **76**(2):188.
- Carter D, Bibro MC, Touloukian RJ: **Benign clinical behavior of immature mediastinal teratoma in infancy and childhood: report of two cases and review of the literature.** *Cancer* 1982, **49**:398-402.
- Benatar A, Vaughan J, Nicolini U, Trotter S, Corrin B, Lincoln C: **Prenatal pericardiocentesis: its role in the management of intrapericardial teratoma.** *Obstet Gynecol* 1992, **79**:856-859.
- Takach TJ, Reul GJ, Ott DA, Cooley DA: **Primary cardiac tumours in infants and children: immediate and long-term operative results.** *Ann Thorac Surg* 1996, **62**:559-564.

41. Reynen K: **Cardiac myxomas.** *N Engl J Med* 1995, **33**:1610-1617.
42. Carney JA, Hruska LS, Beauchamp GD, Gordon H: **Dominant inheritance of the complex of myxomas, spotty pigmentation, and endocrine overactivity.** *Mayo Clin Proc* 1986, **61**:165-172.
43. Obeid AI, Marvasti M, Parker F, Rosenberg J: **Comparison of transthoracic and transesophageal echocardiography in diagnosis of left atrial myxomas.** *Am J Cardiol* 1989, **63**:1006-1008.
44. Cohen MV: **Left atrial myxoma: echocardiographic identification.** *J Med Soc NJ* 1979, **76**:213-215.
45. Berning J, Egeblad H, Lauridsen P, Wennevold A: **The diagnostic challenge of left atrial myxoma.** *Acta Med Scand* 1979, **206**:115-121.
46. Sellke FV, Lemmer JH Jr, Vandenberg BF, Ehrenhaft JL: **Surgical treatment of cardiac myxomas: long-term results.** *Ann Thorac Surg* 1990, **50**:557-561.
47. Kabbani SS, Jokhadar M, Meada R, Jamil H, Abdun F, Sandouk A, Nabhani F: **Atrial myxoma: report of 24 operations using the biaxial approach.** *Ann Thorac Surg* 1994, **58**:483-488.
48. Lijoi A, Scoti P, Faveto C, Canale C, Parodi E, Passerone GC, Dottori V, Venere G: **Surgical management of intracardiac myxomas a 16-year experience.** *Tex Heart Inst J* 1993, **20**:231-234.
49. Burke A, Johns JP, Virmani R: **Hemangiomas of the heart. A clinicopathologic study of ten cases.** *Am J Cardiovasc Pathol* 1990, **3**:283-290.
50. Tseng JJ, Chou MM, Lee YH, Ho ES: **In utero diagnosis of cardiac hemangioma.** *Ultrasound Obstet Gynecol* 1999, **13**:363-365.
51. Cartagena AM, Levin TL, Issenberg H, Goldman HS: **Pericardial effusion and cardiac hemangioma in the neonate.** *Pediatr Radiol* 1993, **23**:384-385.
52. Ilbawi M, DeLeon S, Riggs T, Hernandez R: **Primary vascular tumours of the heart in infancy. Report of a case with successful surgical management.** *Chest* 1982, **81**:511-512.
53. Baillie T, Chan YF, Koelmeyer TD, Clueroe AD: **Test and teach. III-defined subendocardial nodules in an infant. Histiocytoid cardiomyopathy.** *Pathology* 2001, **33**:230-234.
54. Bird LM, Krous HF, Eichenfield LF, Swallow CI, Jones MC: **Female infant with oncocyctic cardiomyopathy and microphthalmia with linear skin defects (MLS): a clue to the pathogenesis of oncocyctic cardiomyopathy?** *Am J Med Genet* 1994, **53**:141-148.
55. Bove KE, Schwartz DC: **Focal lipid cardiomyopathy in an infant with paroxysmal atrial tachycardia.** *Arch Pathol* 1973, **95**:26-36.
56. Gelb AB, Van Meter SH, Billingham ME, Berry GJ, Rouse RV: **Infantile histiocytoid cardiomyopathy-myocardial or conduction system hamartoma: what is the cell type involved?** *Hum Pathol* 1993, **24**:1226-1231.
57. Kearney DL, Titus JL, Hawkins EP, Ott DA, Garson A Jr: **Pathologic features of myocardial hamartomas causing childhood tachyarrhythmias.** *Circulation* 1987, **75**:705-710.
58. Keller BB, Mehta AV, Shamszadeh M, Marino TA, Sanchez GR, Huff DS, Dunn JM: **Oncocyctic cardiomyopathy of infancy with Wolff-Parkinson-White syndrome and ectopic foci causing tachydysrhythmias in children.** *Am Heart J* 1987, **114**:782-792.
59. Malhotra V, Ferrans VJ, Virmani R: **Infantile histiocytoid cardiomyopathy: three cases and literature review.** *Am Heart J* 1994, **128**:1009-1021.
60. Franciosi RA, Singh A: **Oncocyctic cardiomyopathy syndrome.** *Hum Pathol* 1988, **19**:1361-1362.
61. Silver MM, Burns JE, Sethi RK, Rowe RD: **Oncocyctic cardiomyopathy in an infant with oncocytosis in exocrine and endocrine glands.** *Hum Pathol* 1980, **11**:598-605.
62. Marx GR, Bierman FZ, Matthews E, Williams R: **Two-dimensional echocardiographic diagnosis of intracardiac masses in infancy.** *J Am Coll Cardiol* 1984, **3**:827-832.
63. Murphy MC, Sweeney MS, Putnam JB Jr, Walker WE, Frazier OH, Ott DA, Cooley DA: **Surgical treatment of cardiac tumours: a 25-year experience.** *Ann Thorac Surg* 1990, **49**:612-617.
64. Val-Bernal JF, Villoria F, Fernández FA: **Polypoid (pedunculated) subepicardial lipoma: a cardiac lesion resembling the epiploic appendage.** *Cardiovasc Pathol* 2000, **9**:55-57.
65. Ashar K, van Hoesven KH: **Fatal lipoma of the heart.** *Am J Cardiovasc Pathol* 1992, **4**:85-90.
66. Roberts WC: **Primary and secondary neoplasms of the heart.** *Am J Cardiol* 1997, **80**:671-682.
67. Herrmann MA, Shankerman RA, Edwards WD, Shub C, Schaff HV: **Primary cardiac angiosarcoma: a clinicopathologic study of six cases.** *J Thorac Cardiovasc Surg* 1992, **103**:655-664.
68. Lazarus KH, D'Orsogna DE, Bloom KR, Rouse RG: **Primary pericardial sarcoma in a neonate.** *Am J Pediatr Hematol Oncol* 1989, **11**:343-347.
69. Shapiro LM: **Cardiac tumours: diagnosis and management.** *Heart* 2001, **85**:218-222.
70. Roberts WC, Glancy DL, De Vita VT: **Heart in malignant lymphoma (Hodgkin's disease, lymphosarcoma, reticulum cell sarcoma and mycosis fungoides). A study of 196 autopsy cases.** *Am J Cardiol* 1968, **22**:85-107.
71. Holladay AO, Siegel RJ, Schwartz DA: **Cardiac malignant lymphoma in acquired immune deficiency syndrome.** *Cancer* 1992, **70**(8):2203-2207.
72. Aravot DJ, Banner NR, Cantor AM, Theodoropoulos S, Yacoub MH: **Location, localisation and surgical treatment of cardiac phaeochromocytoma.** *Am J Cardiol* 1992, **69**(3):283-285.
73. Jeevanandam V, Oz MC, Shapiro B, Barr ML, Marboe C, Rose EA: **Surgical management of cardiac phaeochromocytoma. Resection versus transplantation.** *Ann Surg* 1995, **221**:415-419.
74. Abraham KP, Reddy V, Gattuso P: **Neoplasms metastatic to the heart: review of 3314 consecutive autopsies.** *Am J Cardiovasc Pathol* 1990, **3**:195-198.
75. Gibbs P, Cebon JS, Calafiore P, Robinson WA: **Cardiac metastases from malignant melanoma.** *Cancer* 1999, **85**:78-84.
76. Thurber DL, Edwards JE, Achor RWR: **Secondary malignant tumors of the pericardium.** *Circulation* 1962, **26**:228.
77. Dein JR, Frist WH, Stinson EB, Miller DC, Baldwin JC, Oyer PE, Jamieson S, Mitchell RS, Shumway NE: **Primary cardiac neoplasms: early and late results of surgical treatment in 42 patients.** *J Thorac Cardiovasc Surg* 1987, **93**:502-511.
78. Larrieu AJ, Jamieson WR, Tyers GF, Burr LH, Munro AI, Miyagishima RT, Gerein AN, Allen P: **Primary cardiac tumours: experience with 25 cases.** *J Thorac Cardiovasc Surg* 1982, **83**:339-348.

Publish with **BioMed Central** and every scientist can read your work free of charge

"BioMed Central will be the most significant development for disseminating the results of biomedical research in our lifetime."

Sir Paul Nurse, Cancer Research UK

Your research papers will be:

- available free of charge to the entire biomedical community
- peer reviewed and published immediately upon acceptance
- cited in PubMed and archived on PubMed Central
- yours — you keep the copyright

Submit your manuscript here:

http://www.biomedcentral.com/info/publishing_adv.asp

