

# Immunohistochemical analysis of integrins $\alpha\text{v}\beta\text{3}$ , $\alpha\text{v}\beta\text{5}$ and $\alpha\text{5}\beta\text{1}$ , and their ligands, fibrinogen, fibronectin, osteopontin and vitronectin, in frozen sections of human oral head and neck squamous cell carcinomas

EVA-MARIA FABRICIUS<sup>1</sup>, GUSTAV-PAUL WILDNER<sup>2</sup>, UTE KRUSE-BOITSCHENKO<sup>1</sup>,  
BODO HOFFMEISTER<sup>1</sup>, SIMON L. GOODMAN<sup>3</sup> and JAN-DIRK RAGUSE<sup>1</sup>

<sup>1</sup>Clinic for Oral and Maxillofacial Surgery, Campus Virchow Hospital Charité-Universitätsmedizin; <sup>2</sup>Department of Pathology, Robert Rössle Clinic, Campus Berlin-Buch, Charité-Universitätsmedizin, Berlin; <sup>3</sup>Therapeutic Area Oncology, Department of Biochemistry and Cellular Pharmacology, MERCK KGaA, Darmstadt, Germany

Received September 21, 2010; Accepted November 10, 2010

DOI: 10.3892/etm.2010.171

**Abstract.** Integrins mediate the interaction of cells with the extracellular matrix and are believed to be involved in tumor cell survival and metastasis, and in tumor angiogenesis. We used immunohistochemistry of fresh-frozen human tumor tissues to analyze the presence of integrins  $\alpha\text{v}\beta\text{3}$ ,  $\alpha\text{v}\beta\text{5}$  and  $\alpha\text{5}\beta\text{1}$ , which are believed to be involved in tumor growth and migration, together with integrin ligands, vitronectin, osteopontin, fibronectin and fibrinogen, in human oral squamous cell carcinomas. Samples of squamous cell carcinomas and control tissues from patients without cancer undergoing oral or maxillofacial surgery were frozen in liquid nitrogen within 30 min of removal. Frozen sections were prepared, and the presence of integrins or ligands was visualized using standard immunohistochemistry (APAAP) with a blinded evaluation. Comparison of samples from the 40 oral cancer patients and the 20 controls revealed increased staining in tumors compared with the controls, and staining was demonstrated

for  $\alpha\text{v}\beta\text{3}$  in endothelia.  $\alpha\text{v}\beta\text{5}$  staining was increased in the tumor samples, but this was associated with increased expression in stroma rather than in endothelia. Modestly increased expression of  $\alpha\text{5}\beta\text{1}$  was observed in the tumor samples, and this was associated with tumor cells, endothelia and stroma. Expression of ligands for the integrins varied between tissue types, with increased fibrinogen and fibronectin expression in tumor endothelia. Confirmation of the presence of these integrins and their association with tumor cells, endothelia or stroma suggests their potential for these integrins in human oral tumors. Overall, the increased expression of integrins within tumors, particularly expression associated with endothelial cells, supports the principle of selective integrin blockade as a novel anticancer strategy.

## Introduction

Worldwide, the 5-year survival rate for patients with squamous cell carcinoma of the head and neck (HNSCC) has not significantly increased for many years (1-5). HNSCC is diagnosed predominantly at the age range of 50-70 years, but is also observed in younger patients (6-8). Despite aggressive initial management of the primary tumor, locoregional recurrence occurs in some 60% of cases, and distant metastasis is observed in some 25%. Therefore, innovative therapeutic concepts are urgently required.

Angiogenesis is essential for tumor progression and metastasis. Tumor angiogenesis is complex and involves crosstalk between tumor-derived growth factors, the modified extracellular matrix that develops around tumors, and endothelial receptors for extracellular matrix and growth factors (9,10). Inhibition of angiogenesis often suppresses the tumor growth of model tumors, and the suppression and eradication of malignant tumors by targeting angiogenic endothelial cells is a rapidly evolving approach to cancer therapy (10,11). Such therapies might influence highly vascularized head and neck cancers (12-17). Integrin antagonists are good candidates for such antiangiogenic

---

*Correspondence to:* Dr Eva-Maria Fabricius, Clinic for Oral and Maxillofacial Surgery, Campus Virchow Hospital, Charité-Universitätsmedizin, Augustenburger Platz 1, D-13353 Berlin, Germany  
E-mail: eva-maria.fabricius@charite.de

**Abbreviations:** APAAP, alkaline phosphatase-anti-alkaline phosphatase; FBG, fibrinogen; FN, fibronectin; HNSCC, squamous cell carcinoma of the head and neck; Ig, immunoglobulin; IHS, immunohistochemical score; OP, osteopontin; PP, staining frequency, percentage of positive staining; SD, standard deviation; SI, staining intensity; St, stroma; TBS, tris buffered saline; TNM of malignant tumors: T, tumor; N, node; M, metastasis; V, vessel; VN, vitronectin

**Key words:** integrins, cancer, squamous cell carcinoma of the head and neck,  $\alpha\text{v}\beta\text{3}$ ,  $\alpha\text{v}\beta\text{5}$ ,  $\alpha\text{5}\beta\text{1}$ , immunohistochemistry, alkaline phosphatase-anti-alkaline phosphatase, frozen sections

strategies (9,18-23). In particular, the integrins,  $\alpha\text{v}\beta\text{3}$ ,  $\alpha\text{v}\beta\text{5}$  and  $\alpha\text{5}\beta\text{1}$ , have been implicated in tumor angiogenesis. Inhibitors of these integrins are being investigated in clinical trials (9,19-21,24-26), and we previously reported a signal in an HNSCC patient when using an  $\alpha\text{v}\beta\text{3}/\alpha\text{v}\beta\text{5}$  inhibitor (27).

Integrin action depends on the presence of complementary ligands. While  $\alpha\text{v}\beta\text{5}$  and  $\alpha\text{5}\beta\text{1}$  are conservative in their ligand binding, being essentially monospecific for vitronectin and fibronectin, respectively,  $\alpha\text{v}\beta\text{3}$  binds promiscuously to numerous matrix components. The ligands fibrinogen and osteopontin rather monospecifically target  $\alpha\text{v}\beta\text{3}$  (28). Vitronectin is a common serum component activated by conformational change (29); the activated molecule is detected immunologically (30). In the present study, we evaluated the expression of integrins,  $\alpha\text{v}\beta\text{3}$ ,  $\alpha\text{v}\beta\text{5}$  and  $\alpha\text{5}\beta\text{1}$ , and their ligands, fibrinogen ( $\alpha\text{v}\beta\text{3}$ ,  $\alpha\text{5}\beta\text{1}$ ), fibronectin ( $\alpha\text{v}\beta\text{3}$ ,  $\alpha\text{5}\beta\text{1}$ ), osteopontin ( $\alpha\text{v}\beta\text{3}$ ) and activated vitronectin ( $\alpha\text{v}\beta\text{3}$ ,  $\alpha\text{v}\beta\text{5}$ ), in head and neck cancer and control tissues.

## Materials and methods

**Patients.** Samples of squamous cell carcinomas from 40 patients (32 male, 8 female) were obtained during oral or maxillofacial surgery. Control non-cancerous tissues containing squamous epithelium were obtained from 20 patients undergoing outpatient surgical procedures (Tables I and II). Patients provided informed consent for the collection of samples, and all tissues examined were taken from the head and neck area with previous consent of the patients in our clinic in the context of diagnostics and therapy.

**Tumor samples and sample preparation.** The tissue samples were stored in isotonic saline for 15-30 min immediately following removal from patients. All tissues were cut into pieces with an edge length of ~4 mm, embedded in freezing medium (Leica Instrument, Nussloch) in a plastic tube, shock-frozen for 2 min in liquid nitrogen, and cryopreserved at  $-80^{\circ}\text{C}$  until sectioning. A cryomicrotome (CM3000; Leica Instrument) was used to prepare 4- to 6- $\mu\text{m}$  sections, which were placed on coated slides (SuperFrost Plus, Menzel, Braunschweig or Dako, Denmark), air-dried for ~12 h at  $20^{\circ}\text{C}$ , and stored frozen in a dry atmosphere usually at  $-80^{\circ}\text{C}$  (occasionally  $-20^{\circ}\text{C}$ ).

Frozen sections were thawed, air-dried, and fixed for 15 min in fresh dry acetone at  $-20^{\circ}\text{C}$ . Experience revealed that this method provides clearer and stronger staining compared to fixing with methyl alcohol-acetone (9 min methanol and 1 min acetone at  $-20^{\circ}\text{C}$ ). All fixed sections were incubated with blocking buffer X0909 (ready-to-use; Dako) for 20 min to reduce non-specific staining. Samples were incubated with primary antibodies for 60 min. Table III lists the antibodies and dilution used. Optimal dilutions of antibodies were identified in preliminary experiments and were then used throughout the study.

An alkaline phosphatase-anti-alkaline phosphatase (APAAP) system was used to visualize the bound antibody (31). Slides were rinsed three times with Tris-wash buffer, pH 7.6, (Dako S3001) and incubated for 40 min with a bridging antibody diluted 1:40. Sections incubated with monoclonal antibodies (Table III) were incubated with polyclonal

rabbit anti-mouse bridging antibody (Dako Z02259), and sections incubated with polyclonal antibodies were incubated with monoclonal mouse anti-rabbit bridging antibody (Dako M0737), diluted with the antibody diluent (Dako S2022) plus 5% AB serum (Biotest AG, cat. no. 805135) in each case. Sections were washed again three times in TBS buffer and then incubated for 40 min with the monoclonal APAAP complex (Dako D0651) diluted 1:100 in antibody diluent plus 5% inactivated fetal calf serum (Biochrom S0115). After thorough rinsing, the subsequent substrate development was carried out for over 20 min with the substrate (Dako 070524) containing two drops of levamisole (Dako K5000). After further rinsing, counterstaining was carried out using hemalaun (Dako S2020) for 5 min followed by bluing for 5 min in tap water.

For optimum recognition of squamous cell carcinoma in the small frozen sections, we used a monoclonal antibody against proliferation marker Ki-67 (Dako, M7240, clone MIB-1) and a monoclonal antibody against the adhesion molecule CD44v6 (Bender BMS116, clone VFF-7), performing the same immunohistochemical APAAP method as previously (32-34). Although this was effective, we did not use the synopsis of score values for the expression of Ki-67 and CD44v6. Vessel densities were routinely assessed using CD31 staining including score values.

**Evaluation of expression with immunoreactivity scores and number of vessels.** The evaluation of immunoreactivity scores (IHS) was carried out using x200 magnification as described (32-35). Sections were evaluated three times including an evaluation by a tumor pathologist in a blinded manner. Staining intensity (SI) was assessed according to a categorical scale: 0, no staining; 1, faint staining; 2, slight staining; 3, moderate staining; and 4, strong staining. The percentage of positively stained cells (PP) was assessed as: 0, no positive cells; 1, 0-25% positive cells; 2, 26-50% positive cells; 3, 51-75% positive cells; and 4, 76-100% positive cells. An overall IHS was derived by multiplying the staining intensity (SI) by the percentage of positive staining or the staining frequency (PP) scores (range of possible scores 0-16). Staining of glands, muscle, histiocytes and inflammatory cells was ignored. In no instances were single cells counted in the tumors or in the squamous epithelium samples.

An additional parameter was used in the third microscopic evaluation with assessment of the number of vessels. This involved quantitative estimation of the number of marked vessels using a lower magnification (x100). Using antibodies (Table III), we distinguished the estimated numbers of marked vessels in the tumors (or squamous epithelium in controls) and stroma: scale 0, no vessels; scale 1, isolated vessels; scale 2, few vessels; scale 3, numerous vessels; and scale 4, large quantities of vessels. First, the highest possible vessel density was visualized using the antibody directed at the 'typical' endothelial marker, CD31, followed by visualization of other antigens of interest using the antibodies described in Table III.

**Statistics.** PASW Statistics for Windows (version 18.0.0) was used for statistical evaluation, with a cut-off for significance of  $p < 0.05$ . The t-test was used when the values were distributed normally, and most often with the Mann-Whitney U-test for non-normally distributed data (36).

Table I. Characteristics of the 40 patients with head and neck squamous cell carcinoma (HNSCC), localization and TNM<sup>a</sup> classification of the tumors.

No.	Gender/Age <sup>a</sup>	Localization	TNM <sup>b</sup>	Stage	Grade
1	M/39	Floor of mouth	pT3 pN1	3	3
2	M/38	Floor of mouth	pT4 pN2	4	2
3	M/52	Floor of mouth	pT4 pN0	4a	3
4	M/59	Floor of mouth	pT1 pN2	4	2
5	M/50	Floor of mouth	pT2 pN2b	4a	2
6	M/50	Floor of mouth	pT4 pN1	4	2
7	M/61	Floor of mouth	pT2 pN2	4a	3
8	M/62	Floor of mouth	pT4 pN2	4a	2
9	M/50	Floor of mouth	pT4 pN1	4a	3
10	M/48	Floor of mouth	pT4 pN2	4a	2
11	M/52	Floor of mouth	pT4 pN2	4a	1
12	M/63	Floor of mouth	pT2 pN0	2	2
13	M/52	Floor of mouth	pT1 pN0	1	2
14	M/60	Floor of mouth	pT3 pN2	4a	3
15	M/46	Floor of mouth	pT4 pN0	4a	3
16	M/53	Floor of mouth	pT2 pN0	2	2
17	M/57	Floor of mouth	pT4 pN3	4b	2
18	F/50	Floor of mouth	pT4 pN2	4a	2
19	M/58	Floor of mouth/Tongue	pT3 pN2	4a	3
20	M/57	Floor of mouth/Tongue	pT4 pN0	4a	2
21	F/48	Floor of mouth/Tongue	pT4 pN2	4a	2
22	F/65	Floor of mouth/Tongue	pT2 pN0	2	2
23	M/52	Oropharynx	pT2 pN2	4	3
24	M/59	Oropharynx	pT3 pN1	3	2
25	M/57	Oropharynx	pT2 pN1	3	2
26	F/62	Planum buccale	pT4 pN3	4	3
27	F/76	Planum buccale	pT3 pN1	3	2
28	F/71	Planum buccale	pT3 pN0	3	1
29	M/53	Processus alveolaris	pT4 pN2	4	2
30	M/58	Processus alveolaris	pT4 pN3	4b	2
31	M/59	Processus alveolaris	pT4 pN2c	4a	2
32	F/61	Processus alveolaris	pT4 pN0	4a	2
33	F/64	Processus alveolaris	pT4 pN0	4a	1
34	M/56	Tongue	pT1 pN0	1	3
35	M/58	Tongue	pT2 pN1	3	2
36	M /49	Tongue	pT2 pN0	2	2
37	M/53	Tongue/Floor of mouth	pT4 pN0	4a	3
38	M/55	Tongue/Floor of mouth	pT4 pN0	4a	3
39	M/55	Tongue/Floor of mouth	pT4 pN0	4a	3
40	M/56	Tongue/Floor of mouth	pT1 pN1	3	3

<sup>a</sup> Age at tissue harvesting in years. <sup>b</sup> Wittekind *et al* (68), TNM classification. M, male; F, female.

## Results

**Samples analyzed.** Tumor samples (n=40) (Table I) were from the floor of the mouth (n=18), the tongue or tongue plus the floor of the mouth (n=11), the oropharynx (n=3) and the alveolar process, gingiva, or planum buccale (n=8). According to pathologic TNM tumor staging, approximately

half of the tumors were T4 (n=21) with the remainder distributed among T3 (n=6), T2 (n=9) and T1 (n=4); in each case tumors were fairly evenly distributed among N0-N3, and M status was not available. Overall stage grouping identified 27 samples as S4, 7 as S3, 4 as S2 and 2 as S1; 14 tumors were grade 3, 23 were grade 2 and 3 were grade 1. Control samples (n=20) (Table II) were from the tongue (n=3), the

Table II. Characteristics of the 20 patients without tumors and localization of the control tissues.

No.	Gender/Age <sup>a</sup>	Localization
1	M/20	Gingiva
2	M/58	Gingiva
3	M/23	Gingiva
4	M/64	Gingiva
5	M/33	Gingiva
6	F/56	Gingiva
7	M/16	Oral mucosa
8	M/36	Oral mucosa
9	F/36	Oral mucosa
10	F/30	Oral mucosa
11	F/61	Oral mucosa
12	F/30	Oral mucosa
13	F/22	Oral mucosa
14	M/58	Oropharynx
15	F/64	Oropharynx
16	F/1	Oropharynx
17	F/48	Planum buccale
18	M/61	Tongue
19	M/60	Tongue
20	F/60	Tongue

<sup>a</sup>Age at tissue harvesting in years. M, male; F, female.

oropharynx (n=3) and the gingiva, oral mucosa or planum buccale (n=14).

*Expression in tumor and control tissues, in endothelial cells and in stroma.* Fig. 1 compares the IHS (maximum score 16.0) for carcinoma tissue, endothelial cells and stroma in the samples from patients with oral cancer or from the control

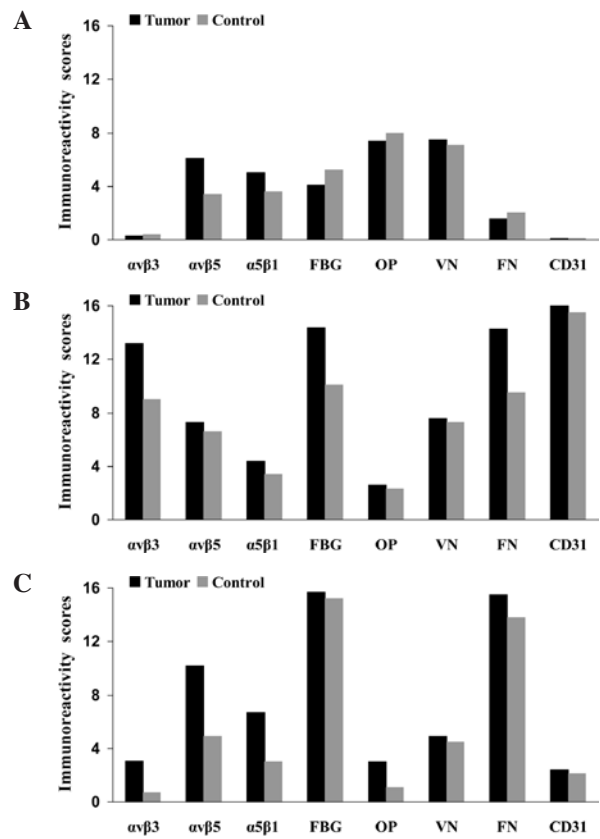

Figure 1. Immunoreactivity scores for integrins and their ligands in (A) tumor tissues, (B) endothelial cells and (C) stroma (see mean values, SD and significant values in Tables IV and V). Control, squamous epithelium from control samples. FBG, fibrinogen; OP, osteopontin; VN, vitronectin; FN, fibronectin.

subjects. Table IV reveals the contributions of frequency (PP) and expression scores (SI) to the overall IHS. Representative examples of immunostaining for the integrins and ligands using various sections from a single patient (no. 30, Table I) are shown in Fig. 2a-h.

Table III. Antibodies.

Antibody	Antibody type	Target antigen	Dilution	Author	Refs.
Clone LM609 <sup>a,f</sup>	Monoclonal (IgG1)	$\alpha v \beta 3$ integrin	1:300	Cheresh and Spiro	69
Clone P1F6 <sup>a,f</sup>	Monoclonal (IgG3)	$\alpha v \beta 5$ integrin	1:300	Weinacker <i>et al</i>	70
Clone P1D6 <sup>a,f</sup>	Monoclonal (IgG3)	$\alpha 5 \beta 1$ integrin	1:30	Wayner <i>et al</i>	71
A0080 <sup>c,e,g</sup>	Polyclonal (IgG)	Fibrinogen	1:10.000		
RB-9097-P1 <sup>d,e,g</sup>	Polyclonal (IgG)	Osteopontin	1:30		
153 <sup>b,f</sup>	Monoclonal	Vitronectin	1:200	Seiffert <i>et al</i>	72
A0245 <sup>c,e,g</sup>	Polyclonal (Ig)	Fibronectin	1:30		
M0823 clone JC70A <sup>c,f</sup>	Monoclonal (IgG1 $\kappa$ )	CD31	1:30		
N1698 <sup>c</sup>	Negative control (Ig)	Negative control mouse	1:1		
N1699 <sup>c</sup>	Negative control (Ig)	Negative control rabbit	1:1		

Suppliers of the antibodies were <sup>a</sup>Chemicon/Millipore (USA), <sup>b</sup>Merck (Darmstadt, Germany); <sup>c</sup>Dako (Denmark); <sup>d</sup>NeoMarkers (UK). <sup>e</sup>Polyclonal antibodies (others were monoclonal antibodies); <sup>f</sup>murine antibody; <sup>g</sup>rabbit antibody.

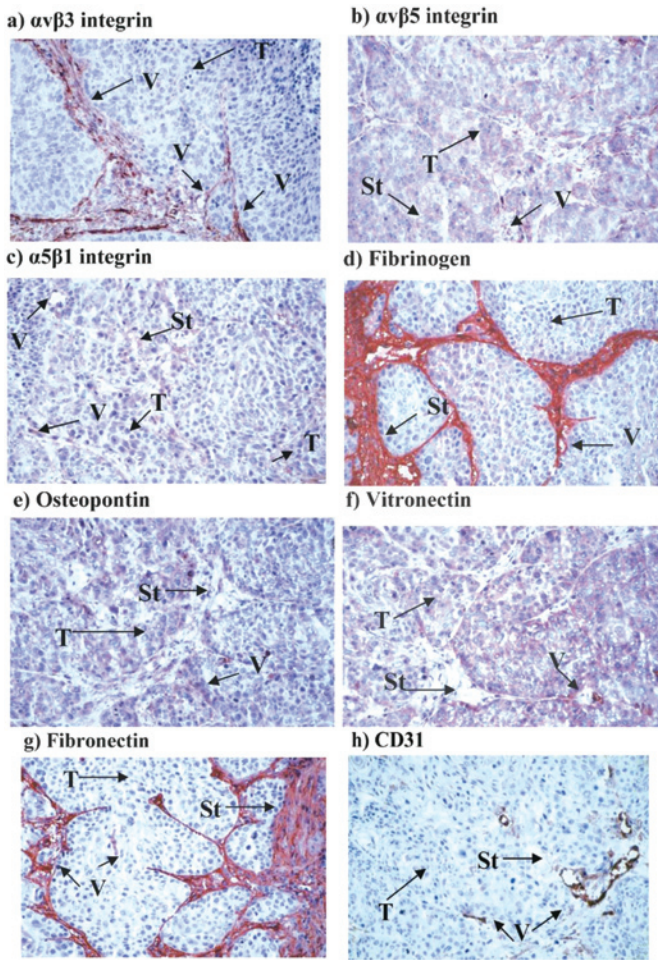

Figure 2. Representative samples of immunostaining for the integrins and ligands investigated using different sections from a single patient (no. 30; Table I) with a tumor of the alveolar process, x200 magnification. T, tumor; V, vessel; St, stroma.

The mean IHS for  $\alpha v \beta 5$  and  $\alpha 5 \beta 1$  integrins in tumor cells were significantly higher than those from the control samples of squamous epithelium (Fig. 1a; Tables IV and V); this resulted from higher SI and PP scores for  $\alpha v \beta 5$  and from a higher SI score for  $\alpha 5 \beta 1$  (Table IV). Expression of the other antigens was comparable between the tumor cells and the control samples, although there was a tendency in the control samples towards higher expression of fibrinogen (IHS 5.2 in control vs. 4.1 in tumor cells) and fibronectin (IHS 2.9 in control vs. 1.6 in tumor cells), but not significantly higher (U-test; fibrinogen,  $p=0.145$  and fibronectin,  $p=0.416$ ) (Table VI).  $\alpha v \beta 3$  expression (IHS 0.29) and CD31 (IHS 0.02) exhibited weak or no staining in the tumor cells.

Integrin  $\alpha v \beta 3$  (IHS 13.2), fibrinogen (IHS 14.4) and fibronectin (IHS 14.3) were strongly expressed in the endothelia in the tumors [along with the endothelial marker CD31 (IHS 16.0), while IHS for CD31 was significantly higher: CD31 vs.  $\alpha v \beta 3$ ,  $p<0.001$ ; CD31 vs. fibrinogen,  $p=0.002$ ; CD31 vs. fibronectin,  $p=0.003$ ; U-test]. In tumors, the average IHS of integrin  $\alpha v \beta 3$ , fibrinogen and fibronectin were significantly higher than those in the control tissues ( $p=0.004$ ,  $p<0.001$  and  $p<0.001$ , respectively) (Table IV; Fig. 1b). Higher average SI and PP scores contributed to these differences in intensity of expression (Table IV). Lower mean IHS were observed for

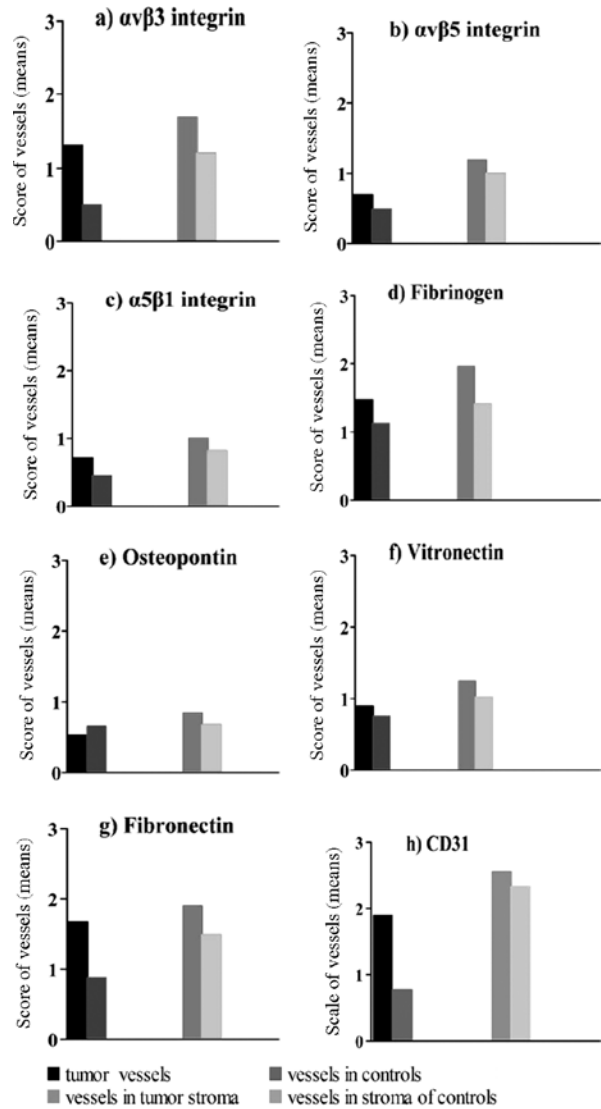

Figure 3. Comparison of the quantitative estimate of the number of vessels in tumors and stroma using antibodies against the integrins and ligands (mean values with standard deviations and significance values in Tables VI and VII).

integrins  $\alpha v \beta 5$  and  $\alpha 5 \beta 1$ , and osteopontin and vitronectin (Table IV and Fig. 1) with no clear differences between tumor samples and control tissues ( $\alpha v \beta 5$ ,  $p=0.590$ ;  $\alpha 5 \beta 1$ ,  $p=0.223$ ; osteopontin,  $p=0.544$ ; vitronectin,  $p=0.634$ ; U-test) (Table V).

All three integrins were more strongly and statistically significantly expressed in tumor stroma compared to stroma of control squamous epithelia (U-test;  $p<0.001$ ) (Fig. 1c; Table IV and V), mainly as a result of higher SI scores for  $\alpha v \beta 5$  and  $\alpha 5 \beta 1$ , and by higher SI and PP scores for  $\alpha v \beta 3$ . However,  $\alpha v \beta 3$  was less strongly expressed than  $\alpha v \beta 5$  and  $\alpha 5 \beta 1$ , as judged by the overall IHS. Osteopontin was not strongly expressed, although the IHS was higher in tumor stroma vs. the control (IHS 3.0 vs. 1.1;  $p<0.001$ ). Activated vitronectin was expressed weakly at similar levels in the normal and tumor stroma. Fibrinogen (IHS 15.7 vs. 15.2;  $p=0.082$ ) and fibronectin (IHS 15.5 vs. 13.8;  $p=0.029$ ) were strongly expressed in the tumor and control samples, while the expression of CD31 was low and similar between the tumors and controls (IHS 2.4 vs. 2.1;  $p=0.325$ ).

Table IV. Contribution of the intensity scores and frequency scores to the overall immunoreactivity scores for expression of the integrins and ligands in the tumors and squamous epithelium of the controls both in the endothelium and stroma, respectively.<sup>a</sup>

		Squamous cell carcinoma	Squamous epithelium controls	Endothelium		Stroma	
				Squamous epithelium controls		Squamous epithelium controls	
				Tumors	Controls	Tumors	Controls
Integrin $\alpha v \beta 3$	Intensity	0.21±0.57	0.30±0.60	3.60±0.77	3.30±0.80	0.80±0.67	0.20±0.30
	Frequency	0.72±1.41	0.60±1.10	3.59±0.84	2.70±1.40	3.18±1.48	1.90±2.00
	Immunoreactivity score	0.29±0.62	0.40±0.60	13.18±4.37	9.00±5.60	3.06±2.60	0.70±0.80
Integrin $\alpha v \beta 5$	Intensity	2.00±0.90	1.50±0.90	2.70±1.10	2.40±1.00	2.60±1.40	1.30±1.00
	Frequency	3.20±0.90	2.60±1.10	2.60±1.10	2.60±1.30	3.80±0.70	3.50±1.40
	Immunoreactivity score	6.10±3.40	3.40±2.10	7.30±4.90	6.60±5.00	10.2±5.40	4.90±4.00
Integrin $\alpha 5 \beta 1$	Intensity	1.70±0.90	1.30±0.70	2.10±0.90	1.60±0.90	1.80±0.80	0.80±0.40
	Frequency	3.00±1.00	2.90±0.90	2.10±1.20	2.20±1.30	3.80±0.50	3.60±1.10
	Immunoreactivity score	5.00±2.70	3.60±1.90	4.40±3.00	3.40±2.80	6.70±2.90	3.00±1.70
Fibrinogen	Intensity	1.30±0.90	2.30±1.40	4.00±0.20	3.60±0.60	4.00±0.00	3.80±0.60
	Frequency	3.20±1.10	2.40±0.90	3.60±0.80	2.90±1.20	3.90±0.60	4.00±0.00
	Immunoreactivity score	4.10±3.10	5.20±3.20	14.40±3.30	10.1±4.70	15.7±2.20	15.2±2.20
Osteopontin	Intensity	2.30±0.80	2.90±1.30	1.80±1.20	1.60±1.50	0.80±0.70	0.30±0.40
	Frequency	3.20±0.90	3.00±0.80	1.40±0.80	1.50±1.10	3.90±0.50	2.60±2.00
	Immunoreactivity score	7.40±3.60	8.00±4.20	2.60±2.10	2.30±2.00	3.00±2.80	1.10±1.50
Vitronectin	Intensity	2.30±1.10	2.30±1.30	2.80±1.40	2.80±1.30	1.30±0.90	1.10±0.90
	Frequency	3.40±0.80	3.00±1.10	2.60±1.20	2.50±1.30	3.80±0.60	3.90±0.60
	Immunoreactivity score	7.50±3.60	7.10±4.80	7.60±5.40	7.30±6.00	4.90±2.20	4.50±3.80
Fibronectin	Intensity	0.60±0.60	1.20±1.30	3.80±0.60	3.30±0.80	3.90±0.30	3.40±0.90
	Frequency	1.90±1.60	1.60±1.50	3.70±0.70	2.90±1.10	4.00±0.30	4.00±0.00
	Immunoreactivity score	1.60±2.20	2.90±4.00	14.30±3.70	9.50±4.80	15.5±1.60	13.8±3.80
CD31	Intensity	0.01±0.00	0.01±0.05	4.00±0.00	3.90±0.50	0.70±0.70	0.90±1.40
	Frequency	0.10±0.40	0.20±0.90	4.00±0.00	4.00±0.20	3.10±1.50	2.10±1.90
	Immunoreactivity score	0.02±0.09	0.04±0.20	16.0±0.00	15.5±2.20	2.40±2.10	2.10±2.20

<sup>a</sup>Also see to Fig. 1. Values are represented as the means ± SD. Data are from 40 tumor samples (Table I) and 20 control samples (Table II). Control tissues for tumors were samples of non-cancerous squamous epithelium.

Table V. Statistical comparison between the immunoreactivity scores (IHS) in the tumors, endothelia, stroma or controls (squamous epithelia, endothelia and stroma), respectively.<sup>a</sup>

IHS in the carcinoma cells vs. squamous epithelia in the controls	IHS in the carcinoma cells are not statistically significantly higher	IHS in carcinoma cells are statistically significantly higher.
Integrin $\alpha v \beta 3$	0.568	
Fibrinogen	0.145	
Osteopontin	0.487	
Vitronectin	0.693	
Fibronectin	0.416	
CD31	0.983	
Integrin $\alpha v \beta 5$		0.002
Integrin $\alpha 5 \beta 1$		0.034
IHS in endothelia of carcinoma tissues vs. the controls	IHS in endothelia of carcinoma tissues are not statistically significantly higher	IHS in endothelia of carcinoma tissues are statistically significantly higher.
Integrin $\alpha v \beta 5$	0.490	
Integrin $\alpha 5 \beta 1$	0.223	
Osteopontin	0.544	
Vitronectin	0.634	
CD31	0.168	
Integrin $\alpha v \beta 3$		0.004
Fibrinogen		<0.001
Fibronectin		<0.001
IHS in stroma of carcinoma tissues vs. the controls	IHS in carcinoma tissues are not statistically significantly higher	IHS in stroma of carcinoma tissues are statistically significantly higher
Fibrinogen	0.082	
Vitronectin	0.456	
Integrin $\alpha v \beta 3$		<0.001
Integrin $\alpha v \beta 5$		<0.001
Integrin $\alpha 5 \beta 1$		<0.001
Osteopontin		<0.001
Fibronectin		0.001
CD31	0.325	

<sup>a</sup>Also see Table IV and Fig. 1. p-values determined using the U-test.

*Quantification of blood vessels in the tumors and control epithelia or stroma in both tissues.* Integrin expression in the blood vessels of the tumor tissues and in stroma were evaluated separately with a maximal score of 4.0 (Fig. 3). Using a typical marker of endothelial cells, CD31, immunostaining revealed a higher density of endothelial cells in the tumors vs. the control tissues (1.9 vs. 0.8;  $p=0.099$ ; U-test), with a higher or similar density of staining in tumor stroma and control samples (tumor stroma 2.6 vs. stroma in control tissues 2.3;  $p=0.173$ ; U-test) (Fig. 3; Tables VI and VII).

Integrins were more strongly expressed on endothelia within the tumor tissue than in the control squamous epithelium, although a clear difference between tumor and control samples was observed only for integrin  $\alpha v \beta 3$  (Table VI; Fig. 3). Endothelial cells in the stroma expressed integrins more strongly than in the tumor tissue. The number of vessels, when compared between the tumor and control samples in

the stroma, was greater in the tumor tissues for  $\alpha v \beta 3$  and statistically significant ( $p=0.012$ , Table VII) compared to the other integrins ( $\alpha v \beta 3$ , 1.7 vs. 1.2;  $\alpha v \beta 5$ , 1.2 vs. 1.0;  $\alpha 5 \beta 1$ , 1.0 vs. 0.8) (Table VI). Fibrinogen and fibronectin were expressed strongly in the tumor tissue and tumor stroma and their respective control tissues, with mean IHS generally comparable with those for CD31 (tumor tissues vs. controls: fibrinogen, 1.5 vs. 1.1; fibronectin, 1.7 vs. 0.9; CD31, 1.9 vs. 0.8; and in tumor stroma vs. controls: fibrinogen, 2.0 vs. 1.4; fibronectin, 1.9 vs. 1.5; CD31, 2.6 vs. 2.3) (Table VI). Osteopontin was expressed less strongly with little difference in expression between the tumors and control samples for tumor tissue or stroma (tumor tissues vs. controls: 0.5 vs. 0.7 and tumor stroma vs. controls: 0.9 vs. 0.7). Tumor endothelia expressed fibronectin and fibrinogen more strongly than control endothelia, while staining for vitronectin and osteopontin expression was unchanged over the control.

Table VI. Contribution of the quantitative estimate of the number of vessels in the tumor tissues or in squamous epithelium of the controls and in stroma, respectively.<sup>a</sup>

	Vessels in		Vessels in stroma of	
	Tumor tissues	Control tissues	Tumor tissues	Control tissues
Integrin $\alpha\nu\beta 3$	1.3±0.9	0.5±0.4	1.7±0.7	1.2±0.8
Integrin $\alpha\nu\beta 5$	0.7±0.6	0.5±0.5	1.2±0.6	1.0±0.5
Integrin $\alpha 5\beta 1$	0.7±0.5	0.4±0.4	1.0±0.5	0.8±0.4
Fibrinogen	1.5±0.9	1.1±0.7	2.0±0.7	1.4±0.7
Osteopontin	0.5±0.4	0.7±0.6	0.9±0.4	0.7±0.6
Vitronectin	0.9±0.7	0.8±0.6	1.2±0.7	1.0±0.5
Fibronectin	1.7±0.9	0.9±0.6	1.9±0.8	1.5±0.5
CD31	1.9±0.9	0.8±0.5	2.6±0.8	2.3±0.9

<sup>a</sup>Also refer to Fig. 3. Means ± SD; Data from 40 tumor samples (Table I) and 20 control samples (Table II). Control tissues for tumors were samples of non-cancerous squamous epithelium.

Table VII. Statistical comparison between the quantitative estimate of vascularization for squamous cell carcinomas vs. squamous epithelia of control sections and for stroma.<sup>a</sup>

Quantitative estimate of vessels in carcinoma tissues vs. controls	Values assessed in carcinoma tissues are statistically not significantly higher	Values assessed in carcinoma tissues are statistically significantly higher
Integrin $\alpha\nu\beta 5$	0.086	
Fibrinogen	0.145	
Osteopontin	0.792	
Vitronectin	0.312	
CD31	0.099	
Integrin $\alpha 5\beta 1$		0.034
Fibronectin		0.002
Integrin $\alpha\nu\beta 3$		<0.001
Quantitative estimate of vessels in stroma of tumor tissues vs. stroma in controls	Values assessed in stroma of tumor tissues are statistically not significantly higher	Values assessed in stroma of tumor tissues are statistically significantly higher.
Integrin $\alpha\nu\beta 5$	0.230	
Integrin $\alpha 5\beta 1$	0.191	
Osteopontin	0.117	
Vitronectin	0.292	
CD31	0.173	
Integrin $\alpha\nu\beta 3$		0.012
Fibrinogen		0.009
Fibronectin		0.025

<sup>a</sup>Also see Table VI and Fig. 3. p-values determined using the U-test or t-test.

## Discussion

Integrins interacting with their complementary extracellular matrix targets regulate normal cellular behavior. Changes in these interactions are implicated in cancer progression

(23,37-41). In this study, we used immunohistochemistry to investigate the expression of integrin-ligand combinations implicated in tumor angiogenesis within tumor material from 40 HNSC patients compared to 20 normal controls. We investigated  $\alpha\nu\beta 3$ ,  $\alpha\nu\beta 5$ ,  $\alpha 5\beta 1$  and their ligands, osteopontin,



vitronectin, fibronectin and fibrinogen, and found that these proteins are dysregulated within the tumor environment.  $\alpha\beta 5$  and  $\alpha 5\beta 1$  were overexpressed in tumor cells,  $\alpha\beta 3$  in endothelia, and each integrin in the tumor stroma. Expression of the ligands, fibrinogen and fibronectin, was elevated in the tumor vasculature environment, fibronectin and osteopontin in the stroma, but none in the tumor cells, while activated vitronectin remained unchanged in each environment. These results support a role for  $\alpha\beta 3$ -osteopontin and fibronectin,  $\alpha 5\beta 1$ -fibronectin interactions in influencing HNSCC angiogenesis and  $\alpha 5\beta 1$ -fibronectin and  $\alpha\beta 5$ -vitronectin influencing tumor cell behavior. The elevated fibrinogen and fibronectin in the vasculature may be related to defective vascular patency and increased serum leakage within tumors.

Vitolo *et al* (39) detected an increasing frequency of  $\alpha 5\beta 1$  expression in oral tissues; expression in 0/7 normal epithelium, in carcinoma *in situ* 8/9 and in invasive carcinoma 8/13, in contrast to lack of expression of  $\alpha\beta 3$  in the same tissues. According to Thomas and Speight (40), the integrin  $\alpha 5\beta 1$  was weakly expressed in oral keratinocytes, while  $\alpha\beta 6$  was implicated in HNSCC progression (42). In the *in vitro* study of Reinartz *et al* (43),  $\alpha\beta 5$  was expressed in human keratinocytic cells (HaCaT). In epithelia of the controls we found that each of the three integrins,  $\alpha\beta 3$ ,  $\alpha\beta 5$  and  $\alpha 5\beta 1$ , was expressed;  $\alpha\beta 3$  exhibited the weakest expression (Table IV). Expression of  $\alpha\beta 3$  remained weak in normal epithelia, but was significantly higher than in the tumor tissues (Table V). However, in our study the epithelia of the controls exhibited weak expression of  $\alpha 5\beta 1$  and significantly lower  $\alpha 5\beta 1$  expression than in the tumor tissues.

Increased or inappropriate expression of integrins is believed, in coordination with their ligands, to support tumor growth and metastasis, and to promote tumor angiogenesis in head and neck carcinomas (37-41,44,45). These phenomena are of considerable scientific and clinical interest, as experimental studies indicate that disruption of integrin function may inhibit the growth, neovascularization and metastasis of some types of cancers (9,19-23). Indeed, drugs that block the interaction of integrins with the extracellular matrix are under development for the management of several clinically important tumor types. One such drug, cilengitide, is a selective blocker of ligand interaction with  $\alpha\beta 3$  and  $\alpha\beta 5$  integrins (9,18,24,25,27); the integrins assessed in this study.

We demonstrated marked expression of integrins and their ligands in oral tumor tissues (Table IV), and strong staining for CD31 in tumor tissues was consistent with angiogenesis and neovascularization (Table IV and Fig. 2h), thus confirming observations in oral cancer by Kurtz *et al* (15) and Villaret *et al* (46). In our study we found weak staining for  $\alpha\beta 3$  in tumor or stromal cells (Table IV and Fig. 2a). This is in contrast to observations noted in malignant gliomas by Schnell *et al* (47) and in melanoma by Albelda *et al* (48), who found that tumors expressed higher levels of  $\alpha\beta 3$  than normal tissues. A statistically significant increased staining vs. controls was demonstrated for  $\alpha\beta 3$  in endothelia, but not in stroma (Tables IV and V). In the present study,  $\alpha\beta 5$  staining was statistically significantly increased in tumor samples compared to the controls (Table V), which corroborates the findings of Jones *et al* (37). However,  $\alpha\beta 5$  was markedly expressed in stroma rather than in endothelia. There was some

increase in the expression of  $\alpha 5\beta 1$  in tumor samples associated with tumor cells, endothelia and stroma. Expression of ligands for integrins varied between the tissue types, with no clear differentiation and no statistically significant expression between tumor and control samples, with the notable exception of the  $\alpha\beta 3$  ligand osteopontin and the  $\alpha\beta 3/\alpha 5\beta 1$  ligand fibronectin, which were significantly up-regulated in the tumor stroma. This complements the up-regulation of  $\alpha\beta 3$  and  $\alpha 5\beta 1$  noted on the tumor vasculature. Notably, since activated vitronectin was conspicuously uniformly distributed between the normal and tumor tissues, it appears to be less involved in tumor-specific integrin-driven behaviors in HNSCC.

Previous histochemical studies identified the expression of  $\alpha\beta 3$  in various tumors, with a particularly strong and functional association with tumor invasive blood vessels consistent with the more detailed analyses of the present study (49-52). Other studies have found increased  $\alpha\beta 3$  expression to be correlated with greater invasive or metastatic potential (53-55). Radiotracers specific to  $\alpha\beta 3$  have revealed this integrin in human tumor tissue *in situ* (47,56).  $\alpha\beta 5$  integrin has also been implicated in tumor cell invasion and migration (57-59), and  $\alpha\beta 3$  and  $\alpha\beta 5$  regulate cellular responses to hypoxia in glioblastomas (60).  $\alpha 5\beta 1$  has also been implicated in tumor migration and angiogenesis (61-65) and may control cell migration in concert with  $\alpha\beta 3$  (66).

Confirmation of the presence of integrins,  $\alpha\beta 3$  and  $\alpha\beta 5$ , and their activating ligands in association with HNSCC tumors, supports a potential role for these integrins in human oral tumors. Overall, increased expression of integrins within tumors, particularly expression associated with endothelial cells, supports the emergent therapeutic concept of selective integrin blockade as a anticancer strategy (9,23,27,67).

## Acknowledgements

This study was supported by a grant from Merck KGaA. The authors would like to thank Dr Andreas Eilers (Merck KGaA, Darmstadt) and Dr Mike Gwilt (supported by Merck KGaA) for editorial assistance. We thank Professor David Loskutoff (Scippts Research Institute, USA) for the kind gift of monoclonal antibody 153 and Mr. Franz Hafner (Clinic for Oral and Maxillofacial Surgery, Campus Virchow Hospital Charité-Universitätsmedizin, Berlin, Germany) for the micro-photo scanning.

## References

1. Rapis AD, Keramidas T, Panangiotopoulos H, Andressakis D and Angelopoulos AP: Tumours of the head and neck in the elderly: analysis of 190 patients. *J Craniomaxillofac Surg* 26: 153-158, 1998.
2. Forastiere A, Koch W, Trotti A and Sidransky D: Head and neck cancer. *N Engl J Med* 345: 1890-1900, 2001.
3. Döbrossy L: Epidemiology of head and neck cancer: magnitude of the problem. *Cancer Metastasis Rev* 24: 9-17, 2005.
4. Pai SI and Westra WH: Molecular pathology of head and neck cancer: implications for diagnosis, prognosis, and treatment. *Annu Rev Pathol* 4: 49-70, 2009.
5. Tejani MA, Cohen RB and Mehra R: The contribution of cetuximab in the treatment of recurrent and/or metastatic head and neck cancer. *Biologics* 4: 173-185, 2010.
6. Llewellyn CD, Johnson NW and Warnakulasuriya KA: Risk factors for squamous cell carcinoma of the oral cavity in young people — a comprehensive literature review. *Oral Oncol* 37: 401-418, 2001.

7. Llewellyn CD, Linklater K, Bell J, Johnson NW and Warnakulasuriya KA: Squamous cell carcinoma of the oral cavity in patients aged 45 years and under: a descriptive analysis of 116 cases diagnosed in the South East of England from 1990 to 1997. *Oral Oncol* 39: 106-114, 2003.
8. Rutt AL, Hawkshaw MJ and Sataloff RT: Laryngeal cancer in patients younger than 30 years: a review of 99 cases. *Ear Nose Throat J* 89: 189-192, 2010.
9. Desgrosellier JS and Cheresh DA: Integrins in cancer: biological implications and therapeutic opportunities. *Nat Rev Cancer* 10: 9-22, 2010.
10. Stupp R and Ruegg C: Integrin inhibitors reaching the clinic. *J Clin Oncol* 25: 1637-1638, 2007. Comment on: Nabors LB, Mikkelsen T, Rosenfeld SS, Hochberg F, Akella NS, Fisher JD, Cloud GA, Zhang Y, Carson K, Wittmer SM, Colevas AD and Grossman SA: Phase I and correlative biology study of cilengitide in patients with recurrent malignant glioma. *J Clin Oncol* 25: 1651-1657, 2007.
11. Ferrara N and Kerbel RS: Angiogenesis as a therapeutic target. *Nature* 438: 967-974, 2005.
12. Hasina R and Linggen MW: Angiogenesis in oral cancer. *J Dent Educ* 65: 1282-1290, 2001.
13. Rüegg C, Dormond O and Foletti A: Suppression of tumor angiogenesis through the inhibition of integrin function and signaling in endothelial cells: which side to target? *Endothelium* 9: 151-160, 2002.
14. Erovic BM, Neuchrist C, Berger U, El-Rabadi K and Burian M: Quantitation of microvessel density in squamous cell carcinoma of the head and neck by computer-aided image analysis. *Wien Klin Wochenschr* 117: 53-57, 2005.
15. Kurtz KA, Hoffman HT, Zimmerman MB and Robinson RA: Perineural and vascular invasion in oral cavity squamous carcinoma: increased incidence on re-review of slides and by using immunohistochemical enhancement. *Arch Pathol Lab Med* 29: 354-359, 2005.
16. Walsh JE, Lathers DM, Chi AC, Gillespie MB, Day TA and Young MR: Mechanisms of tumor growth and metastasis in head and neck squamous cell carcinoma. *Curr Treat Options Oncol* 8: 227-238, 2007.
17. Seiwert TY and Cohen EE: Targeting angiogenesis in head and neck cancer. *Semin Oncol* 35: 274-285, 2008.
18. Tucker RW, Sanford KK, Handleman SL and Jones GM: Alpha v integrin inhibitors and cancer therapy. *Curr Opin Investig Drugs* 4: 722-731, 2003.
19. Cai W and Chen X: Anti-angiogenic cancer therapy based on integrin alphavbeta3 antagonism. *Anticancer Agents Med Chem* 6: 407-428, 2006.
20. Hsu AR, Veeravagu A, Cai W, Hou LC, Tse V and Chen X: Integrin alpha v beta 3 antagonists for anti-angiogenic cancer treatment. *Recent Pat Anticancer Drug Discov* 2: 143-158, 2007.
21. Paolillo M, Russo MA, Serra M, Colombo L and Schinelli S: Small molecule integrin antagonists in cancer therapy. *Mini Rev Med Chem* 9: 1439-1446, 2009.
22. Sheldrake HM and Patterson LH: Function and antagonism of beta3 integrins in the development of cancer therapy. *Curr Cancer Drug Targets* 9: 519-540, 2009.
23. Rathinam R and Alahari SK: Important role of integrins in the cancer biology. *Cancer Metastasis Rev* 29: 223-237, 2010.
24. Dechantsreiter MA, Planker E, Mathä B, Lohof E, Hölzemann G, Jonczyk A, Goodman SL and Kessler H: N-Methylated cyclic RGD peptides as highly active and selective alpha (V) beta (3) integrin antagonists. *J Med Chem* 42: 3033-3040, 1999.
25. Reardon DA, Fink KL, Mikkelsen T, Cloughesy TF, O'Neill A, Plotkin S, Glantz M, Ravin P, Raizer JJ, Rich KM, Schiff D, Shapiro WR, Burdette-Radoux S, Dropcho EJ, Wittmer SM, Nippgen J, Picard M and Nabors LB: Randomized phase II study of cilengitide, an integrin-targeting arginine-glycine-aspartic acid peptide, in recurrent glioblastoma multiforme. *J Clin Oncol* 26: 5610-5617, 2008, with comment: Chamberlain MC: Cilengitide: does it really represent a new targeted therapy for recurrent glioblastoma? *J Clin Oncol* 27: 1921-1922, 2009.
26. Reardon DA, Nabors LB, Stupp R and Mikkelsen T: Cilengitide: an integrin-targeting arginine-glycine-aspartic acid peptide with promising activity for glioblastoma multiforme. *Expert Opin Investig Drugs* 17: 1225-1235, 2008.
27. Raguse JD, Gath HJ, Bier J, Riess H and Oettle H: Cilengitide (EMD 121974) arrests the growth of a heavily pretreated highly vascularised head and neck tumour. *Oral Oncol* 40: 228-230, 2004.
28. Hynes RO: Integrins: bidirectional, allosteric signaling machines. *Cell* 110: 673-687, 2002.
29. Preissner KT: Structure and biological role of vitronectin. *Annu Rev Cell Biol* 7: 275-310, 1991.
30. Seiffert D and Smith JW: The cell adhesion domain in plasma vitronectin is cryptic. *J Biol Chem* 272: 13705-13710, 1997.
31. Cordell JL, Falini B, Erber WN, Ghosh AK, Abdulaziz Z, MacDonald S, Pulford KAF, Stein H and Mason DY: Immunoenzymatic labeling of monoclonal antibodies using immune complexes of complexes of alkaline phosphatase and monoclonal anti-alkaline phosphatase (APAAP Complexes). *J Histochem Cytochem* 32: 219-229, 1984.
32. Fabricius E-M, Langford A, Bier J, Hell B, Wildner G-P and Blümcke S: Immunohistochemical characterization of E48 and CD44-v6 expression in head and neck carcinomas. *Cancer J* 10: 325-330, 1997.
33. Fabricius E-M, Guschmann M, Wildner G-P, Langford A, Hell B and Bier J: Divergent immunohistochemical E48 and CD44-v6 antigen expression patterns between lymph node metastases and primary squamous cell carcinomas in the head and neck region. *Cancer J* 11: 153-159, 1998.
34. Fabricius E-M, Guschmann M, Langford A, Hell B and Bier J: Immunohistochemical assessment of the tumour-associated epitopes CD44v6 and E48 in tumour-free lymph nodes from patients with squamous cell carcinoma in the head-neck region. *Anal Cell Pathol* 20: 115-129, 2000.
35. Remmele W and Stegner HE: Vorschlag zur einheitlichen Definition eines immunreaktiven Scores (IRS) für den immunhistochemischen Östrogenrezeptor-Nachweis (ER-ICA) im Mammagewebe. *Pathologe* 8: 138-140, 1987.
36. Sachs L: *Angewandte Statistik - Anwendung statistischer Methoden*. 11. Auflage Springer Verlag, Berlin, pp889, 2004.
37. Jones J, Watt FM and Speight PM: Changes in the expression of alpha v integrins in oral squamous cell carcinomas. *J Oral Pathol Med* 26: 63-68, 1997.
38. Thomas GJ, Jones J and Speight PM: Integrins and oral cancer. *Oral Oncol* 33: 381-388, 1997.
39. Vitolo D, Ciocci L, Ferrauti P, Cicerone E, Gallo A, De Vincentiis M and Baroni CD: Alpha5 integrin distribution and TGFbeta1 gene expression in supraglottic carcinoma: their role in neoplastic local invasion and metastasis. *Head Neck* 22: 48-56, 2000.
40. Thomas GJ and Speight PM: Cell adhesion molecules and oral cancer. *Crit Rev Oral Biol Med* 12: 479-498, 2001.
41. Kramer RH, Shen X and Zhou H: Tumor cell invasion and survival in head and neck cancer. *Cancer Metastasis Rev* 24: 35-45, 2005.
42. Thomas GJ, Nystrom ML and Marshall JF: Alphavbeta6 integrin in wound healing and cancer of the oral cavity. *J Oral Pathol Med* 35: 1-10, 2006.
43. Reinartz J, Schäfer B, Batrla R, Klein CE and Kramer MD: Plasmin abrogates alpha v beta 5-mediated adhesion of a human keratinocyte cell line (HaCaT) to vitronectin. *Exp Cell Res* 220: 274-282, 1995.
44. Ziober BL, Silverman SS Jr and Kramer RH: Adhesive mechanisms regulating invasion and metastasis in oral cancer. *Crit Rev Oral Biol Med* 12: 499-510, 2001.
45. Lyons AJ and Jones J: Cell adhesion molecules, the extracellular matrix and oral squamous carcinoma. *Int J Oral Maxillofac Surg* 36: 671-679, 2007.
46. Villaret AB, Schreiber A, Facchetti F, Fisogni S, Lonardi S, Lombardi D, Cocco D, Redaelli de Zinis LO and Nicolai P: Immunostaining patterns of CD31 and podoplanin in previously untreated advanced oral/oropharyngeal cancer: prognostic implications. *Head Neck* 32: 786-792, 2010.
47. Schnell O, Krebs B, Carlsen J, Miederer I, Goetz C, Goldbrunner RH, Wester HJ, Haubner R, Pöpperl G, Holtmannspötter M, Kretzschmar HA, Kessler H, Tonn JC, Schwaiger M and Beer AJ: Imaging of integrin {alpha}v{beta}3 expression in patients with malignant glioma by [18F] galacto-RGD positron emission tomography. *Neuro Oncol* 11: 861-870, 2009.
48. Albelda SM, Mette SA, Elder DE, Stewart R, Damjanovich L, Herlyn M and Buck CA: Integrin distribution in malignant melanoma: association of the beta 3 subunit with tumor progression. *Cancer Res* 50: 6757-6764, 1990.
49. Max R, Gerritsen RR, Nooijen PT, Goodman SL, Sutter A, Keilholz U, Ruiters DJ and DeWaal RM: Immunohistochemical analysis of integrin alpha v beta 3 expression on tumor-associated vessels of human carcinomas. *Int J Cancer* 71: 320-324, 1997. Erratum in: *Int J Cancer* 72: 706-707, 1997.
50. Sato T, Konishi K, Kimura H, Maeda K, Yabushita K, Tsuji M and Miwa A: Vascular integrin beta 3 and its relation to pulmonary metastasis of colorectal carcinoma. *Anticancer Res* 21: 643-647, 2001.

51. Tang Y, Borgstrom P, Maynard J, Koziol J, Hu Z, Garen A and Deisseroth A: Mapping of angiogenic markers for targeting of vectors to tumor vascular endothelial cells. *Cancer Gene Ther* 14: 346-353, 2007.
52. Beer AJ, Niemeyer M, Carlsen J, Sarbia M, Nährig J, Watzlowik P, Wester HJ, Harbeck N and Schwaiger M: Patterns of alphavbeta3 expression in primary and metastatic human breast cancer as shown by 18F-Galacto-RGD PET. *J Nucl Med* 49: 255-259, 2008.
53. Gasparini G, Brooks PC, Biganzoli E, Vermeulen PB, Bonoldi E, Dirix LY, Ranieri G, Miceli R and Cheresch DA: Vascular integrin alpha(v)beta3: a new prognostic indicator in breast cancer. *Clin Cancer Res* 4: 2625-2634, 1998.
54. Vonlaufen A, Wiedle G, Borisch B, Birrer S, Luder P and Imhof BA: Integrin alpha(v)beta(3) expression in colon carcinoma correlates with survival. *Mod Pathol* 14: 1126-1132, 2001.
55. Schnell O, Krebs B, Wagner E, Romagna A, Beer AJ, Grau SJ, Thon N, Goetz C, Kretzschmar HA, Tonn JC and Goldbrunner RH: Expression of integrin alphavbeta3 in gliomas correlates with tumor grade and is not restricted to tumor vasculature. *Brain Pathol* 18: 378-386, 2008.
56. Zannetti A, Del Vecchio S, Iommelli F, Del Gatto A, De Luca S, Zaccaro L, Papaccioli A, Sommella J, Panico M, Speranza A, Grieco P, Novellino E, Saviano M, Pedone C and Salvatore M: Imaging of alphavbeta3 expression by a bifunctional chimeric RGD peptide not cross-reacting with alphavbeta5. *Clin Cancer Res* 15: 5224-5233, 2009.
57. Monnier Y, Farmer P, Bieler G, Imaizumi N, Sengstag T, Alghisi GC, Stehle JC, Ciarlioni L, Andrejevic-Blant S, Moeckli R, Mirimanoff RO, Goodman SL, Delorenzi M and Rüegg C: CYR61 and alphaVbeta5 integrin cooperate to promote invasion and metastasis of tumors growing in preirradiated stroma. *Cancer Res* 68: 7323-7331, 2008.
58. Ricono JM, Huang M, Barnes LA, Lau SK, Weis SM, Schlaepfer DD, Hanks SK and Cheresch DA: Specific cross-talk between epidermal growth factor receptor and integrin alphavbeta5 promotes carcinoma cell invasion and metastasis. *Cancer Res* 69: 1383-1391, 2009.
59. Vocca I, Franco P, Alfano D, Votta G, Carriero MV, Estrada Y, Caputi M, Netti PA, Ossowski L and Stoppelli MP: Inhibition of migration and invasion of carcinoma cells by urokinase-derived antagonists of alphavbeta5 integrin activation. *Int J Cancer* 124: 316-325, 2009.
60. Skuli N, Monferran S, Delmas C, Favre G, Bonnet J, Toulas C and Cohen-Jonathan Moyal E: Alphavbeta3/alphavbeta5 integrins-FAK-RhoB: a novel pathway for hypoxia regulation in glioblastoma. *Cancer Res* 69: 3308-3316, 2009.
61. Färber K, Synowitz M, Zahn G, Vossmeier D, Stragies R, van Rooijen N and Kettenmann H: An alpha5beta1 integrin inhibitor attenuates glioma growth. *Mol Cell Neurosci* 39: 579-585, 2008.
62. Morozevich GE, Kozlova NI, Cheglakov IB, Ushakova NA, Preobrazhenskaya ME and Berman AE: Implication of alpha5beta1 integrin in invasion of drug-resistant MCF-7/ADR breast carcinoma cells: a role for MMP-2 collagenase. *Biochemistry* 73: 791-796, 2008.
63. Morozevich G, Kozlova N, Cheglakov I, Ushakova N and Berman A: Integrin alpha5beta1 controls invasion of human breast carcinoma cells by direct and indirect modulation of MMP-2 collagenase activity. *Cell Cycle* 8: 2219-2225, 2009.
64. Zahn MY, Huang JP, Chen YY, Aplin JD, Wu YH, Chen CY, Chen PC and Chen CP: Angiogenesis in differentiated placental multipotent mesenchymal stromal cells is dependent on integrin alpha5beta1. *PLoS One* 4: E6913, 2009.
65. Zahn G, Vossmeier D, Stragies R, Wills M, Wong CG, Löffler KU, Adamis AP and Knolle J: Preclinical evaluation of the novel small-molecule integrin alpha5beta1 inhibitor JSM6427 in monkey and rabbit models of choroidal neovascularization. *Arch Ophthalmol* 127: 1329-1335, 2009.
66. Morgan MR, Byron A, Humphries MJ and Bass MD: Giving off mixed signals-distinct functions of alpha5beta1 and alphavbeta3 integrins in regulating cell behaviour. *IUBMB Life* 61: 731-738, 2009.
67. Carter A: Integrins as target: first phase III trial launches, but questions remain. *J Natl Cancer Inst* 102: 675-677, 2010.
68. Wittekind Ch, Meyer HJ and Bootz F (eds): TNM Klassifikation Maligner Tumoren. UICC International Union Against Cancer. 6. Aufl. Korr. Nachdruck. Kopf- und Halstumoren, pp19-52, 2005.
69. Cheresch DA and Spiro RC: Biosynthetic and functional properties of an Arg-Gly-Asp-directed receptor involved in human melanoma cell attachment to vitronectin, fibrinogen, and von Willebrand factor. *J Biol Chem* 262: 17703-17711, 1987.
70. Weinacker A, Chen A, Agrez M, Cone RI, Nishimura S, Wayner E, Pytela R and Sheppard D: Role of the integrin alpha v beta 6 in cell attachment to fibronectin – heterologous expression of intact and secreted forms of the receptor. *J Biol Chem* 269: 6940-6948, 1994.
71. Wayner EA, Carter WG, Piotrowicz RS and Kunicki TJ: The function of multiple extracellular matrix receptors in mediating cell adhesion to extracellular matrix: preparation of monoclonal antibodies to the fibronectin receptor that specifically inhibit cell adhesion to fibronectin and react with platelet glycoprotein Ic-IIa. *J Cell Biol* 107: 1881-1891, 1988.
72. Seiffert D, Ciambone G, Wagner NV, Binder BR and Loskutoff DJ: The somatomedin B domain of vitronectin. Structural requirements for the binding and stabilization of active type 1 plasminogen activator inhibitor. *J Biol Chem* 269: 2659-2666, 1994.