Hypomelanoses in Children

Hypomelanosis of the skin is a frequently encountered problem in childhood, being totally innocent or representing the first sign of a multisystem disorder. Medical history, clinical examination, Wood's light investigation, histological analysis of the skin and a multidisciplinary consultation can contribute to a correct and early diagnosis of the different types of hypopigmentations. In the present paper, we present a systematic clinical approach to the differential diagnosis of those skin disorders.

KEYWORDS: Depigmentation, hypomelanosis, hypopigmentation, review, vitiligo, Wood's light

INTRODUCTION

Cutaneous hypopigmentions enclose a wide range of disorders, which can be mainly differentiated based on the age of onset (congenital or acquired) [Table 1], the extent of involvement (diffuse or localized) and the underlying aetiology. Diffuse or generalized hypopigmentation in early childhood often have a genetic origin, in contrast to the acquired localized form at a later age. An adequate medical history and a thorough clinical evaluation are very useful tools to make a presumptive diagnosis, which can be followed by further diagnostic investigations. In routine clinical practice, the clinician can ask several key questions concerning age of onset (congenital or acquired), evolution of the lesions (stable or progressive), family history and associated disorders (e.g., autoimmune disorders, loss of sight or hearing, developmental disorders, neurological disorders, skeletal anomalies). In addition, other clinical features have been proven to be crucial in the differentiation of hypomelanoses: Subtype of pigment disorder (hypopigmentation, depigmentation or hyperpigmentation), distribution pattern and shape of the lesions (body location, unilateral or bilateral, solitary or multiple lesions, linear pattern, Blaschkoid

Access this article online		
Quick Response Code:		
	Website: www.jcasonline.com	
	DOI: 10.4103/0974-2077.112665	

distribution or leaf-like pattern) or other distinct clinical findings (anomalies of hair, eyes, teeth, nervous system or skeleton).^[1] In this paper, we describe the differential diagnosis of hypomelanoses in children (ranging from birth to end of puberty).

WOOD'S LIGHT EXAMINATION

In diagnosing pigmentary disorders, Wood's light examination plays an important role, distinguishing hypo- and depigmentation. While a decreased

Table 1: Most common congenital and acquired hypomelanoses

Congenital hypomelanoses	Acquired hypomelanoses
Angelman syndrome	Acquired nutritional deficiencies (e.g., kwashiorkor)
Chédiak-Higashi syndrome	Generalized and segmental vitiligo
Cross syndrome	Halo nevi
Elejalde syndrome	Linear lichen sclerosus
Goltz syndrome	Secondary hypopigmentations/Post-
Griscelli syndrome	inflammatory,-infectious,-traumatic:
Hermansky-Pudlak	Atopic dermatitis, chickenpox,
Incontinentia pigmenti stage IV	injuries, impetigo, mycosis fungoides,
Inborn errors of metabolism	insect bites, pityriasis lichenoides,
(phenylketonuria,	pityriasis versicolor, pityriasis alba,
homocystinuria,	lichen striatus, linear morphea,
histidinaemia)	progressive macular hypomelanosis,
Prader-Willi	tuberculoid leprosy
Menkes syndrome	
Nevus depigmentosus	
Oculocutaneous albinism	
Piebaldism	
Pigmentary mosaicism	
Tuberous sclerosis	
Waardenburg syndrome	
Woolf syndrome	

Nanja van Geel, Marijn Speeckaert¹, Ines Chevolet, Sofie De Schepper, Hilde Lapeere, Barbara Boone, Reinhart Speeckaert

Departments of Dermatology, and ¹Internal Medicine, Ghent University Hospital, Ghent, Belgium

Address for correspondence:

Dr. Nanja van Geel, Department of Dermatology, Ghent University Hospital, De Pintelaan 185, 9000 Ghent, Belgium. E-mail: nanja.vangeel@UGent.be

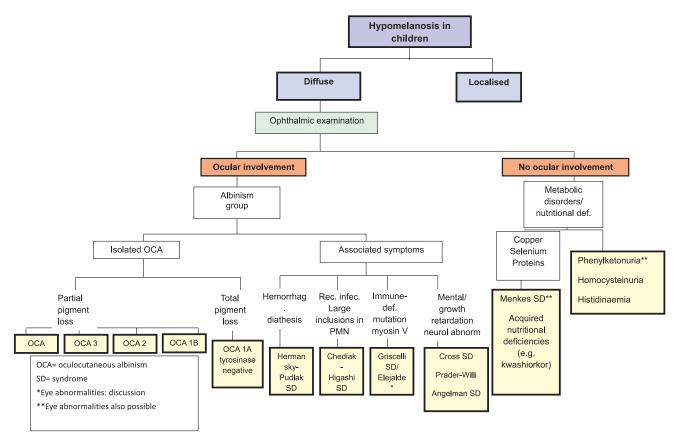

Figure 1: diffuse hypomelanoses in children. OCA= oculocutaneous albinism, SD= syndrome, *Eye abnormalities: discussion, **Eye abnormalities also possible

pigment production is reported as hypopigmentation, depigmentation has been defined as loss of pigment. In a similar way, partial lack of melanin is known as hypomelanosis while amelanosis is the total absence of melanin. In case of doubt, supplemental histological and electron microscopic investigations can be helpful.^[2] Wood's lamp inspection is particularly useful in lighter skin phototypes (I-II), and neonates due to a decreased pigment contrast under visible light.

DIFFUSE HYPOMELANOSES

Diffuse hypomelanoses of the total body surface in children often have an underlying genetic cause [Figure 1]. Although the number of melanocytes can be normal in this group of conditions, there is a reduced melanin production or a reduced transport and/or transfer of melanosomes to the keratinocytes. During Wood's light examination, a hypopigmentation rather than a complete depigmentation is observed. Multiple possible mechanisms have been proposed to explain the reduced melanogenesis: Absence of tyrosinase activity (oculocutaneous albinism [OCA] 1A), reduced tyrosinase activity (OCA 1B), or impaired tyrosinase function caused by underlying metabolic disorders or nutritional deficiencies (copper, selenium or phenylalanine hydroxylase).^[1]

Albinism

Two different types of albinism have been identified: Ocular (OA) and OCA albinism.^[3] In OCA, the ocular manifestations (including nystagmus, photophobia and iris translucency) are often the first clue leading to the diagnosis. This clinical entity is divided into four subtypes with a wide variation in color of hair and skin, ranging from a pigmentless condition (OCA 1A) to subtle pigmentary dilution (OCA 1B-4). Genetic counseling to specify the subtype of OCA is recommended to determine the prognosis and evolution as well as the consequences in case of possible pregnancy. Besides a stringent ophthalmologic follow up, dermatological care should focus on the development of (pre) malignant lesions, sun protection and cosmetic advice (camouflage). In the differential diagnosis of OCA other more rare syndromes of albinism, requiring an internal and pediatric work-up, should be kept in mind.^[4] These syndromes are characterized by defects in packaging of melanin and other cellular proteins, rather than by defects in melanin production seen in OCA. The Hermansky-Pudlak syndrome can be suspected if there are signs of an associated platelet dysfunction: repeated episodes of epistaxis, abnormal development of bruise. The lysosomal ceroid storage defect, which is another finding in the Hermansky-Pudlak syndrome, can cause pulmonary fibrosis, inflammatory bowel disease and kidney disease.^[5] On the other hand, patients with the Chédiak-Higashi syndrome typically exhibit a silvery hair color, prolonged bleeding times, recurrent infections and large intracytoplasmic granules in the circulating polymorphonuclear cells [Table 2]. This syndrome should be differentiated from the Griscelli syndrome, which is a rare and often life-threatening autosomal recessive disorder characterized by hypopigmentation, immunological and neurological deficiencies.^[6] Children with the Elejalde syndrome have a similar clinical presentation, with silvery hair and neurological impairment, but lack immunological problems.^[7] Other genetic disorders with associated pigmentary dilution of the skin are Cross syndrome, Woolf syndrome, Prader-Willi and Angelman syndrome. Cross syndrome is a very rare oculocerebral syndrome defined by generalised hypopigmentation, psychomotor impairment, growth retardation and progressive neurological manifestations.^[8] Woolf syndrome, also called Ziprkowski-Margolis or albinism-deafness syndrome, is an X-linked disorder (gene locus Xq26.3-q27.1). Affected boys have congenital neural deafness and a severe piebaldism-like phenotype.^[9] Children with Prader-Willi syndrome present with infantile hypotonia, characteristic obesity, mental retardation, short stature and typical facial abnormalities; half of these patients have mild to moderate hypopigmentation. Hypopigmentation in Prader-Willi patients correlates with a deletion of the P gene on chromosome 15 which is also affected in OCA2. Reduced pigmentation of the skin is also a common feature in Angelman syndrome.^[10]

Inborn errors of metabolism and nutritional deficiencies

Certain inborn errors of metabolism can disturb melanin synthesis. Phenylketonuria is transmitted in an

Table 2: Cutaneous hypomelanoses with localized or diffuse light hair

White hair Light pigmented hair	OCA1a Chédiak-Higashi Elejalde syndrome 🔪 「`Silvery" hair	
	Griscelli syndrome f syndromes	
	Angelman/Prader Willi syndrome	
	Cross syndrome	
	Hermansky-Pudlak	
	Menkes syndrome	
	Nutritional deficiencies (selenium deficiency,	
	kwashiorkor)	
	OCA1b, OCA2	
	Phenylketonuria, homocysteinuria,	
	histidinaemia	
Red hair	OCA3 Generalized and segmental vitiligo	
Patches of		
depigmented hair	Halo nevi	
	Piebaldism	
	Tuberous sclerosis	
	Waardenburg syndrome	
	Woolf syndrome	

autosomal recessive manner and is caused by a deficiency of the enzyme phenylalanine hydroxylase, resulting in an accumulation of phenylalanine. The deficient melanin synthesis in infants with phenylketonuria results in very fair skin and hair. If the treatment (a lifelong low phenylalanine diet) is neglected, mental retardation, epilepsy and extra-pyramidal signs can arise.^[11]

Selenium deficiency is associated with a diffuse loss of pigmentation of hair and skin, both returning to normal after adequate supplementation.^[12] As tyrosinase is a copper-dependent enzyme in the melanin production process, hypopigmentation is a feature of copper deficiency, as observed in patients with the Menkes syndrome.^[13]

Acquired nutritional deficiencies, with a lack of copper and selenium in particular, can cause a hypopigmentation of the skin, as well. In non-developing countries, these conditions can be seen in children receiving long-term parental nutrition or in case of insufficient nutrition intake (kwashiorkor). The low protein intake in kwashiorkor leads to specific clinical signs such as edema, and changes in hair and skin pigmentation. The skin lesions are initially erythematous to red-brown in color with marked desquamation. This can be followed by irregular or patchy skin discoloration (both hypomelanosis and hypermelanosis). The hypomelanosis usually begins on the face. Hypomelanotic kwashiorkor responds to dietary protein, although the skin is said to repigment slowly.

LOCALIZED HYPOMELANOSES

The differential diagnosis of localized hypomelanoses in children [Figure 2] can be based on the distinction between depigmentation and hypopigmentation, using Wood's light examination. Furthermore, a careful medical history of the approximate time of onset can be helpful in differentiating congenital (e.g., piebaldism, Waardenburg syndrome) from acquired depigmentations (e.g., vitiligo). If a hypopigmentation is diagnosed with Wood's light examination, clinical data about the number of lesions and their distribution will be most important to establish the final diagnosis.

Depigmentation

Vitiligo

Vitiligo is undoubtedly one of the most familiar forms of localized hypomelanoses (amelanoses) [Figure 3a]. It is an acquired condition resulting from the progressive loss of melanocytes. The usual age of onset is often between the age of 20 years and 30 years. The estimated prevalence is 0.5-1%, without ethnic or gender preference. Depending on the pattern of skin lesions, which are typical milky white sharply demarcated

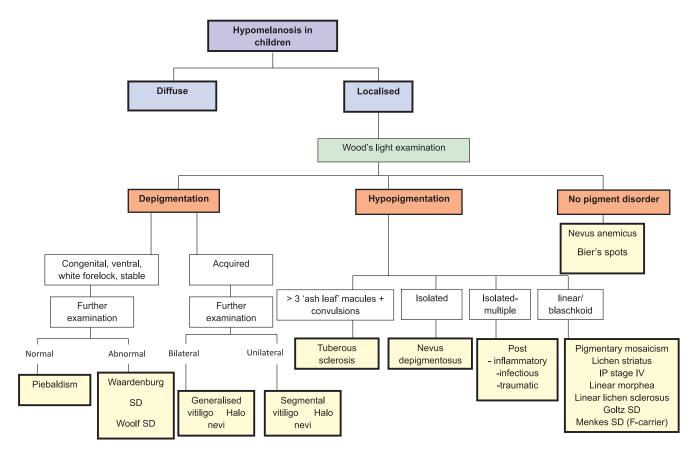

Figure 2: localised hypomelanoses in children. SD= syndrome

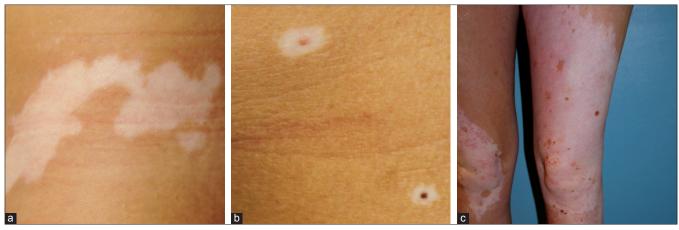

Figure 3: Depigmentation; (a) Vitiligo; (b) Halo nevi; (c) Piebaldism

maculae, vitiligo is divided into two different subtypes: generalized (non-segmental) vitiligo (bilateral maculae, often distributed in an acrofacial pattern or scattered symmetrically over the entire body) and segmental vitiligo (unilateral maculae in a segmental/band shape distribution). The segmental type of vitiligo is more often seen in children, as it starts generally earlier in life than the non-segmental one.^[14] The diagnosis of vitiligo is essentially based on clinical examination because the lesions have a typical appearance. However, if the lesions are not distributed according to the classic vitiligo localizations, confusion with other hypomelanoses can arise. The presence of a family history for vitiligo, presence of Koebner phenomenon, of leukotrichia and associated autoimmune disorders such as thyroid disease are typical data by medical history that can support the diagnosis. On histological examination, a complete absence of melanocytes is reported, except in early lesions where some persistent melanocytes can be found. Current common conventional treatment options include topical steroids, topical calcineurin inhibitors or UV therapy, all of them often with variable results.

The association between vitiligo and halo nevi is well established, although they can also be present separately. A halo nevus is a melanocytic nevus which acquires a surrounding depigmented rim, resulting ultimately in a complete regression of the nevus [Figure 3b]. Several reports have been published regarding the development of vitiligo simultaneously or shortly after the occurrence of a halo nevus. In our previous study, halo nevi were present in 31.1% of all vitiligo patients.^[15]

Piebaldism

Piebaldism [Figure 3c] is a rare autosomal dominant disorder with an underlying defect of the tyrosine kinase transmembrane receptor on melanocytes, leading to an impaired embryonic migration and survival of melanocytes in the skin. It results from a mutation in the *c-kit* proto-oncogene, mapped to the proximal long arm of chromosome 4 (4q12) or from deletions in the SLUG gene, which is a zincfinger neural crest transcription factor. Recently reported cases of piebaldism, which are milder or more severe than genetically expected, indicate that other factors (e.g., a modifier gene of MC1R) influence skin and hair color.^[16] Piebaldism is clinically characterized by congenital, extensive, symmetrically distributed depigmentations mainly on forehead, front of the thorax and extremities [Figure 3c]. The extent of the lesions is variable, ranging from only a midfrontal poliosis or white forelock (present in 80-90% of the patients) and minimal areas of depigmentation to a depigmentation of almost the entire body and hair. Piebaldism should be differentiated from the Waardenburg syndrome, which is also an autosomal dominant disorder with a similar clinical presentation. It is associated with heterochromia iridis, dystopia canthorum, congenital deafness and occasionally a congenital megacolon (Hirschsprung's disease). The Waardenburg syndrome is an expression of a neurocristopathy, not only involving the melanocytes in the skin, but also those at the level of the eyes, hair, cochlea and meninges. Four subtypes have been identified. Another differential diagnosis is vitiligo as comparable depigmented maculae are observed. However, the predominantly ventral distribution of the lesions, congenital character, the stable course, the white forelock and the presence of hyperpigmented maculae within the areas of depigmentation are suggestive for piebaldism.^[16] Nowadays surgical grafting techniques offer a good therapeutic option for stable depigmentations as in piebaldism or segmental vitiligo. Surprisingly good results (with a success rate > 90%) have been reported with autologous non-cultured epidermal cell transplantation [Figure 4a-b]. With this technique, only a small patch of the patient's normally pigmented skin is required to treat large surfaces of depigmentation.^[17,18]

Hypopigmentation

Nevoid hypomelanoses and nevus depigmentosus

A common localized hypomelanosis seen in children is the nevus depigmentosus, which becomes visible from birth or in the 1st year of life and does not change in shape [Figure 5a]. Especially in the 1st year of life, some confusion is possible with segmental or focal vitiligo. Skin inspection with Wood's light examination is an essential part in the diagnosis. In contrast to what its name suggests, the nevus depigmentosus presents itself as a hypopigmentation rather than a depigmentation. Other factors discriminating the nevus depigmentosus from vitiligo are the absence of a marked sensitivity to sun exposure and the potential of slightly tanning. According to some authors, there are three subtypes within the group of the nevi depigmentosi: an isolated form (solitary and well defined lesions), a segmental form (unilateral, band-shaped lesions, sometimes Blaschkoid distribution) and a systematized from (extensive whorls and streaks of hypopigmentation, following the lines of Blaschko [hypomelanosis of Ito or pigmentary mosaicism]).^[19] The theory of Happle postulates that all linear hypo- and depigmented maculae following the lines of Blaschko are a consequence of mosaicism, even though a chromosomal mosaicism could not always be demonstrated.^[20] Whenever this blaschkoid pattern is seen, neurological and musculo-skeletal abnormalities should be suspected. More recently it has been suggested that pigmentary mosaicism (of the 'hypomelanosis of Ito' type) can be regarded as a continuum of different subtypes, amongst which the pigmentary disorder can be present with and without associated neurological anomalies. This approach is contrary to the ancient view, in which the associated conditions were used as

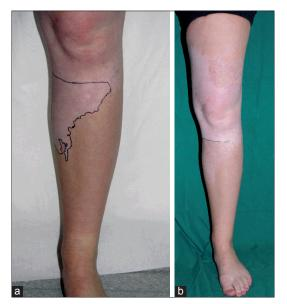

Figure 4: Piebaldism; (a) Before and (b) After treatment with non-cultured epidermal cell transplantation

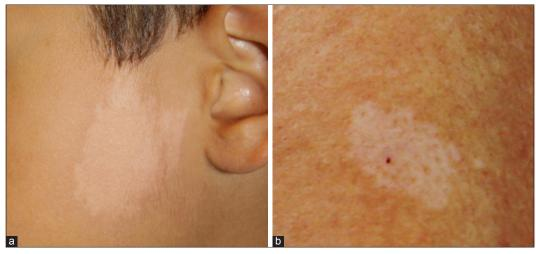

Figure 5: Hypopigmentation; (a) Naevus depigmentosus; (b) 'Ash leaf' macula in tuberous sclerosis

a condition sine qua non to diagnose 'hypomelanosis of Ito'. If present, the neurological anomalies usually manifest themselves within the 1st years of life. A recent study demonstrated that in 92.3% of patients with a linear hypo-or hyperpigmentation following the lines of Blaschko, the associated neurological disorder was detected before the age of two.^[21] Developmental disorders and epilepsy were the most reported problems. According to this study, neurological defects were more frequently observed in linear hyperpigmentations compared to linear hypopigmentations. There is no consensus in literature about the prevalence of neurological symptoms associated with 'hypomelanosis of Ito' as different definitions are being used. This percentage however, does appear to be higher in more disseminated forms, probably due to an earlier mutation in the embryogenesis compared to the localized nevus depigmentosus. A subsequent neurological, pediatric and genetic work-up seems to be most appropriate in children under the age of two, presenting with a linear and/or Blaschkoid pattern of hypopigmentation. In asymptomatic children older than two, watchful waiting seems to be an acceptable strategy. More recently phylloid hypomelanoses has been described by Happle et al. as another pattern hypopigmentation.^[22] It is a rare neurocutaneous syndrome characterized by hypopigmented leaf-like or oblong macules reminiscent of floral ornaments. Associated extracutaneous anomalies include cerebral, Ocular, and skeletal defects. It has been suggested that this phenotype originates from mosaic partial or complete trisomy 13. Other entities to be considered in the differential diagnosis of linear hypomelanoses in children are lichen striatus, linear scleroderma, linear lichen sclerosis, post-inflammatory or traumatic changes, incontinentia pigmenti stage IV and the Goltz-syndrome. In a solitary rather round/oval lesion, distinction must be made with a nevus anaemicus, which is characterized by a normal presence of melanocytes and melanin and is based on vascular disturbances.

Tuberous sclerosis complex

Tuberous sclerosis is an autosomal dominant condition (mutation in tuberous sclerosis protein 1 gene [TSC1] and TSC2) resulting in a hyperplasia of ectodermal and mesodermal cells.^[23] This rare multisystem genetic disease is characterized by the triad of seizures, mental retardation and hypopigmented oval ('ash leaf spots') or dot-like ('confetti') maculae [Figure 5b]. Studies have shown that the likelihood of tuberous sclerosis is significantly higher if the patient has more than three of these hypopigmented maculae. The associated hamartomas found in several organs (brain, eyes, heart, kidneys, lungs and skin) are also typical. In the skin, angiofibromas in the face, periungual fibromas, and presence of a 'shagreen' patch can be found. The conditions associated with tuberous sclerosis generally become apparent between the age of five and late puberty. The decision of screening depends largely on the number of hypopigmented maculae as well as of the presence of other traits of the tuberous sclerosis complex. Additional investigations consist of neurological and ophthalmologic examinations, cranial computerized tomography and/or nuclear magnetic resonance (to look at the presence of calcifications). A renal and cardial echography should be performed to detect renal angiomyolipomas and cardial rhabdomyomas, which are diagnosed in 90% of tuberous sclerosis patients under the age of two. Finally, molecular analysis of the two tuberous sclerosis genes plays an important role in the diagnosis. Other entities to be considered in the differential diagnosis of oval round macular hypomelanoses are pityriasis alba, vitiligo, post-inflammatory hypopigmentation (atopic dermatitis, pityriasis rosea, pityriasis lichenoides chronica), naevus anaemicus and lichen sclerosus.^[24,25]

Secundairy hypopigmentations and hypopigmentations without pigment disorders

An acquired diminution or loss of melanin in the

skin is detected in patients with post-inflammatory hypomelanosis, which is influenced by inter-individual differences in sensitivity. The hypopigmentation can be a consequence of an impaired transfer of melanin to the keratinocytes secondary to the inflammatory process or the result of application of potent topical steroids.

Pityriasis versicolor, caused by yeasts of the Malassezia genus, is one of the most common yeast infection associated with pigmentary changes. Well-demarcated finely scaling patches, hyper- or hypopigmentations are found on clinical examination. If the lesions are hypopigmented, the name 'pityriasis versicolor alba' has been used. As most Malassezia species are lipid-dependent, pytiriasis versicolor is commonly seen in adolescence, associated with a high sebaceous activity in the skin. The clinical picture is often suggestive enough to establish the diagnosis, though confirmation by microscopy can be performed. A yellow-green fluorescence may be observed on examination of affected areas with Wood's light.^[26] Pityriasis alba is another common dermatosis characterized by hypopigmentation, presenting with pale white, well to moderate defined, very slightly scaling plaques. A relationship with sun exposure, xerosis cutis and atopy has been suggested. This disease is usually reported in children between 6 years and 16 years old, with lesions typically occurring in the face and upper arms.^[27] Lichen striatus is an asymptomatic linear dermatosis that occurs mostly in children and has been reported to follow the lines of Blaschko. The primary lesions (small, flat, skin-colored to pink papules) can disappear spontaneously after several months or years, often leaving a linear macular hypopigmentation (post-inflammatory).[11] Other skin infections/inflammations like impetigo and chickenpox, tuberculoid leprosy, insect bites, atopic dermatitis, physical agents such as burns or minor injuries or pytiriasis lichenoides chronica, hypopigmented mycosis fungoides and progressive macular hypomelanosis can also cause secondary or post-inflammatory hypopigmentation.^[28] The latter four disorders usually manifest at later age, but can be present during puberty or adolescence.

Hypopigmentation without pigment disorder

Naevus anaemicus is a solitary hypopigmented lesion, characterized by well-defined, irregularly shaped, confluent maculae. On histological examination, a normal presence of melanocytes and melanin is seen. This lesion is present from birth and most often located on the trunk. The underlying mechanism is an aberrant, hypersensitive response to catecholamines, resulting in pallor of the skin. Hence, it has been called a pharmacological naevus. When the skin in these lesions is rubbed, no red coloring is observed as there is no vasodilatation possible.^[29] A similar pale skin can be observed in Bier's spots, which is also linked to vascular changes. They are usually found on the arms and legs of young adults as small, hypopigmented macules. The

intervening skin may seem erythematous but blanches with pressure so that the pale macules disappear. This is in general a physiological vascular anomaly.

CONCLUSION

As hypomelanoses of the child can fit a wide range of pigment disorders, this review focused on the practical approach and differential diagnosis. Information about age of onset, distribution of lesions and degree of pigment loss should lead the clinician in routine clinical practice. Additional neurological, pediatric and genetic research can be important to detect associated conditions.

REFERENCES

- 1. Tey HL. A practical classification of childhood hypopigmentation disorders. Acta Derm Venereol 2010;90:6-11.
- Gupta LK, Singhi MK. Wood's lamp. Indian J Dermatol Venereol Leprol 2004;70:131-5.
- 3. Grønskov K, Ek J, Brondum-Nielsen K. Oculocutaneous albinism. Orphanet J Rare Dis 2007;2:43.
- Scheinfeld NS. Syndromic albinism: A review of genetics and phenotypes. Dermatol Online J 2003;9:5.
- Thielen N, Huizing M, Krabbe JG, White JG, Jansen TJ, Merle PA, *et al.* Hermansky-Pudlak syndrome: The importance of molecular subtyping. J Thromb Haemost 2010;8:1643-5.
- Reddy RR, Babu BM, Venkateshwaramma B, Hymavathi Ch. Silvery hair syndrome in two cousins: Chediak-Higashi syndrome vs Griscelli syndrome, with rare associations. Int J Trichology 2011;3:107-11.
- Lambert J, Vancoillie G, Naeyaert JM. Elejalde syndrome revisited. Arch Dermatol 2000;136:120-1.
- Tezcan I, Demir E, Aşan E, Kale G, Müftüoğlu SF, Kotiloğlu E. A new case of oculocerebral hypopigmentation syndrome (Cross syndrome) with additional findings. Clin Genet 1997;51:118-21.
- Shiloh Y, Litvak G, Ziv Y, Lehner T, Sandkuyl L, Hildesheimer M, et al. Genetic mapping of X-linked albinism-deafness syndrome (ADFN) to Xq26.3-q27.1. Am J Hum Genet 1990;47:20-7.
- Spritz RA, Bailin T, Nicholls RD, Lee ST, Park SK, Mascari MJ, *et al.* Hypopigmentation in the Prader-Willi syndrome correlates with *P* gene deletion but not with haplotype of the hemizygous *P* allele. Am J Med Genet 1997;71:57-62.
- 11. Ruiz-Maldonado R. Hypomelanotic conditions of the newborn and infant. Dermatol Clin 2007;25:373-82, ix.
- Vinton NE, Dahlstrom KA, Strobel CT, Ament ME. Macrocytosis and pseudoalbinism: Manifestations of selenium deficiency. J Pediatr 1987;111:711-7.
- Ishizaki H, Spitzer M, Wildenhain J, Anastasaki C, Zeng Z, Dolma S, et al. Combined zebrafish-yeast chemical-genetic screens reveal gene-copper-nutrition interactions that modulate melanocyte pigmentation. Dis Model Mech 2010;3:639-51.
- van Geel N, Mollet I, Brochez L, Dutré M, De Schepper S, Verhaeghe E, et al. New insights in segmental vitiligo: Case report and review of theories. Br J Dermatol 2012;166:240-6.
- van Geel N, Vandenhaute S, Speeckaert R, Brochez L, Mollet I, De Cooman L, *et al.* Prognostic value and clinical significance of halo naevi regarding vitiligo. Br J Dermatol 2011;164:743-9.
- Oiso N, Fukai K, Kawada A, Suzuki T. Piebaldism. J Dermatol 2012. In press
- van Geel N, Ongenae K, De Mil M, Haeghen YV, Vervaet C, Naeyaert JM. Double-blind placebo-controlled study of autologous transplanted epidermal cell suspensions for repigmenting vitiligo. Arch Dermatol 2004;140:1203-8.

- van Geel N, Wallaeys E, Goh BK, De Mil M, Lambert J. Long-term results of noncultured epidermal cellular grafting in vitiligo, halo naevi, piebaldism and naevus depigmentosus. Br J Dermatol 2010;163:1186-93.
- 19. Di Lernia V. Segmental nevus depigmentosus: Analysis of 20 patients. Pediatr Dermatol 1999;16:349-53.
- 20. Happle R. Mosaicism in human skin. Understanding the patterns and mechanisms. Arch Dermatol 1993;129:1460-70.
- 21. Pinheiro A, Mathew MC, Thomas M, Jacob M, Srivastava VM, Cherian R, *et al.* The clinical profile of children in India with pigmentary anomalies along the lines of Blaschko and central nervous system manifestations. Pediatr Dermatol 2007;24:11-7.
- 22. Happle R. Phylloid hypomelanosis is closely related to mosaic trisomy 13. Eur J Dermatol 2000;10:511-2.
- Tomasoni R, Mondino A. The tuberous sclerosis complex: Balancing proliferation and survival. Biochem Soc Trans 2011;39:466-71.
- 24. Thoma W, Krämer HJ, Mayser P. Pityriasis versicolor alba. J Eur Acad Dermatol Venereol 2005;19:147-52.

- 25. Kohrman MH. Emerging treatments in the management of tuberous sclerosis complex. Pediatr Neurol 2012;46:267-75.
- Hu SW, Bigby M. Pityriasis versicolor: A systematic review of interventions. Arch Dermatol 2010;146:1132-40.
- Blessmann Weber M, Sponchiado de Avila LG, Albaneze R, Magalhães de Oliveira OL, Sudhaus BD, Cestari TF. Pityriasis alba: A study of pathogenic factors. J Eur Acad Dermatol Venereol 2002;16:463-8.
- Ruiz-Maldonado R, Orozco-Covarrubias ML. Postinflammatory hypopigmentation and hyperpigmentation. Semin Cutan Med Surg 1997;16:36-43.
- 29. Ahkami RN, Schwartz RA. Nevus anemicus. Dermatology 1999;198:327-9.

How to cite this article: van Geel N, Speeckaert M, Chevolet I, De Schepper S, Lapeere H, Boone B, Speeckaert R. Hypomelanoses in children. J Cutan Aesthet Surg 2013;6:65-72.

Source of Support: Nil. Conflict of Interest: None declared.