The clinical maze of mitochondrial neurology

Salvatore DiMauro, **Eric A. Schon**, **Valerio Carelli**, and **Michio Hirano**
College of Physicians and Surgeons, 630 West 168th Street, New York, NY 10032, USA (S. DiMauro, E. A. Schon, M. Hirano). IRCCS Istituto delle Scienze Neurologiche di Bologna, Bellaria Hospital, Via Altura 3, 40139 Bologna, Italy (V. Carelli)

Abstract

Mitochondrial diseases involve the respiratory chain, which is under the dual control of nuclear and mitochondrial DNA (mtDNA). The complexity of mitochondrial genetics provides one explanation for the clinical heterogeneity of mitochondrial diseases, but our understanding of disease pathogenesis remains limited. Classification of Mendelian mitochondrial encephalomyopathies has been laborious, but whole-exome sequencing studies have revealed unexpected molecular aetiologies for both typical and atypical mitochondrial disease phenotypes. Mendelian mitochondrial defects can affect five components of mitochondrial biology: subunits of respiratory chain complexes (direct hits); mitochondrial assembly proteins; mtDNA translation; phospholipid composition of the inner mitochondrial membrane; or mitochondrial dynamics. A sixth category—defects of mtDNA maintenance—combines features of Mendelian and mitochondrial genetics. Genetic defects in mitochondrial dynamics are especially important in neurology as they cause optic atrophy, hereditary spastic paraplegia, and Charcot–Marie–Tooth disease. Therapy is inadequate and mostly palliative, but promising new avenues are being identified. Here, we review current knowledge on the genetics and pathogenesis of the six categories of mitochondrial disorders outlined above, focusing on their salient clinical manifestations and highlighting novel clinical entities. An outline of diagnostic clues for the various forms of mitochondrial disease, as well as potential therapeutic strategies, is also discussed.

Introduction

Over the past 50 years, since the first description of a patient with bona fide mitochondrial disease,[1] extraordinary progress has been made—and continues—in the field of mitochondrial neurology. Although initially studied mainly by neuromuscular disease specialists, mitochondrial diseases were soon recognized to be more than just myopathies and, given the frequent involvement of the brain in these disorders, they are often termed mitochondrial encephalomyopathies.[2] Strictly speaking, mitochondrial diseases encompass defects in any of the multiple metabolic pathways that are contained within the mitochondrion (Figure 1). In this Review, however, we focus on defects that involve the mitochondrial respiratory chain—the 'business end' of energy metabolism and site of oxidative phosphorylation (OXPHOS), where most cellular ATP is generated. The convention of considering mitochondrial encephalomyopathies as defects of the

Correspondence to: S. DiMauro sd12@columbia.edu.

Competing interests
The authors declare no competing interests.

mitochondrial respiratory chain is justified given the biochemical complexity of the terminal mitochondrial bioenergetic pathway, its unique dual genetic control (with mitochondrial DNA [mtDNA] and nuclear DNA [nDNA] working in concert; Box 1), and the extraordinary clinical and genetic heterogeneity of the diseases related to respiratory chain dysfunction. We focus on the salient clinical manifestations of the various defects of mtDNA and nDNA, highlighting novel clinical entities of practical importance (that is, described in more than a single patient) and conceptually notable observations. The diagnostic 'threads' that can lead neurologists towards a correct diagnosis are outlined, together with a discussion of the potential therapeutic options for the various mitochondrial diseases. With further research and the use of novel technologies, currently unsuspected pathogenic underpinnings of mitochondrial disorders should be revealed, hopefully leading to improved therapeutic options for patients with these devastating disorders.

Box 1

Mitochondrial DNA

The concept of endosymbiosis was proposed at the beginning of the 20th century,[2] but was popularized in 1967 by Lynn Sagan Margulis.[154] Endosymbiosis occurred about two billion years ago, when early eukaryotic cells were invaded by bacteria that had adapted to an increasingly oxygen-rich atmosphere and were on the path to becoming the permanent endosymbionts that we call mitochondria. A corollary of endosymbiosis is that all eukaryotic cells still contain, in addition to their original nuclear DNA (nDNA), a genetic 'relic' of the prokaryotic invaders, namely mitochondrial DNA (mtDNA). In the course of evolution, mtDNA has lost much of its autonomy—most of its genes have actually been transferred to the nuclear genome—and has essentially become the 'slave' of nDNA. Human mtDNA is a 16,569-bp circular, double-stranded molecule that contains 37 genes encoding two ribosomal RNAs, 22 transfer RNAs, and 13 polypeptides (all subunits of the respiratory chain complexes). Human mtDNA contains no introns and the genes are closely apposed, with some showing partial overlap. Some mRNAs have no termination codons as they are created post-transcriptionally by polyadenylation—a nucleus-encoded function. Of the approximately 85 subunits of the respiratory chain, only 13 are encoded by mtDNA: seven subunits of complex I (ND1–ND6); one subunit of complex III (cytochrome *b*); three subunits of complex IV (COX I, COX II and COX III); and two subunits of complex V (ATPase 6 and ATPase 8). Complex II is entirely encoded by nDNA and is, therefore, a good marker of mitochondrial abundance.

Disease classification

At the molecular level, mitochondrial encephalomyopathies are broadly classified as either those due to mutations in mtDNA, which cause maternally inherited or sporadic disorders, or disorders due to mutations in nDNA, which show a Mendelian inheritance pattern. A less obvious but more practical way of categorizing these heterogeneous disorders is to divide them into three groups: mtDNA defects; nDNA defects that directly or indirectly affect the respiratory chain; and defects of mtDNA maintenance (impairment of intergenomic communication). Separate classification of defects of mtDNA maintenance is useful, as these disorders directly involve the mitochondrial genome, often manifesting as multiple mtDNA deletions or mtDNA depletion. Furthermore, although unequivocally Mendelian with regard to inheritance, disorders that involve defects of mtDNA maintenance share much of the clinical heterogeneity of primary mtDNA-related diseases because the polyploid mtDNA is involved in both groups. Below, in order to organize a heterogeneous group of mitochondrial disorders, we outline what is known about disorders associated with mtDNA defects, describe defects of mtDNA maintenance separately, and divide nDNA-associated

disorders into five major groups on the basis of functionally distinct molecular defects: mutations in genes encoding subunits of the respiratory chain (direct hits); mutations in genes encoding ancillary—usually assembly—proteins (indirect hits); mutations in genes affecting mtDNA translation; mutations in genes controlling the phospholipid composition of the mitochondrial inner membrane (MIM); and mutations in genes involved in mitochondrial dynamics.

Disorders of mtDNA defects

The molecular era of mitochondrial encephalomyopathies began in 1988 with the identification of the first mtDNA mutations.[3,4] Since then, over 260 pathogenic mutations and 120 large-scale rearrangements (single mtDNA deletions) have been identified in the mtDNA molecule (Figure 2), together with many more putatively nonpathogenic, 'neutral' polymorphisms.[5] The abundance of mtDNA point mutations is often attributed to the proximity of the 'naked' (that is, histone-free) mtDNA to the respiratory chain and its byproducts, namely reactive oxygen species (ROS), as well as to the low repair capacity of mtDNA. This view is rather simplistic, however, as mtDNA is not naked but is packaged within DNA–protein assemblies (nucleoids),[6] and has robust DNA base-excision repair mechanisms.[7] Most primary mtDNA single deletions occur in regions flanked by short repeated sequences,[8] and can develop during repair of damaged mtDNA.[9] The high rate of mtDNA repair and mutation leads to a correspondingly high prevalence of mtDNA-related diseases. In the north east of England, for example, one in 10,000 people are clinically affected by mtDNA-related disorders, and one in 6,000 individuals are considered at risk.[10] Screening of umbilical cord blood from newborns for the 10 most common pathogenic mtDNA point mutations reveals that around one in 200 infants harbours a mutation in these genes.[11] A supersensitive next-generation sequencing approach has revealed low-level variations (0.2–2.0% heteroplasmy [the coexistence of mutated and wild-type mtDNA variant within a cell]) in blood and skeletal muscle of clinically unaffected individuals (a phenomenon termed 'universal heteroplasmy').[12] The possibility exists, therefore, that silent hereditary mtDNA mutations could expand over time and manifest as seemingly *de novo* mitochondrial disease.

Lumping or splitting?

From the beginning of the molecular era,[13] controversy prevailed between 'lumpers', who considered mtDNA-related diseases as a clinical 'swamp' of heterogeneous multisystemic disorders, and 'splitters', who identified and assigned acronyms to several well-defined syndromes, including Kearns–Sayre syndrome (KSS); chronic progressive external ophthalmoplegia (CPEO); Pearson syndrome (PS); mitochondrial encephalomyopathy, lactic acidosis, and stroke-like episodes (MELAS); myoclonus epilepsy with ragged-red fibres (MERRF); Leber hereditary optic neuropathy (LHON); neuropathy, ataxia and retinitis pigmentosa (NARP); and maternally inherited Leigh syndrome (MILS). 25 years later, the debate of 'lumping' versus 'splitting' remains unresolved: although many multisystem disorders do not fit any known syndromic definition and many overlapping syndromes have been described, the validity of the above defined syndromes has been largely confirmed, and each one has been associated with one or a few predominant mtDNA mutations.[5,14]

The signs and symptoms that characterize six exemplary mtDNA-related diseases have been identified (Table 1). Two of these diseases, KSS and PS, are due to large-scale deletions. Another two, MELAS and MERRF, are caused by transfer RNA (tRNA) mutations that globally affect mitochondrial protein synthesis, whereas the remaining two diseases, NARP and MILS, are attributable to mutations in a protein-coding gene. The complexity of mitochondrial genetics provides some explanation for the clinical heterogeneity of diseases

due to mutations in these genes. For example, the degree of heteroplasmy of the same mutation in the gene encoding ATPase 6 (m.8993T>G) is clearly related to the severity and age at onset of NARP, a disorder of young adults that shows ~70% mutation load, and MILS, a devastating neurodegenerative disease with onset in infancy or early childhood in which the mutation load is >90%.[15]

Pathogenesis: *terra incognita*

One conundrum that lies at the heart of mitochondrial genetics is how mutations in tRNA can cause syndromes as diverse as MELAS and MERRF (Table 1). Unless different tRNAs —such as tRNA[Leu(UUR)] in MELAS and tRNA[Lys] in MERRF—have subtly different functions,[16] one would expect pathogenic mutations in any tRNA to impair protein synthesis and ATP production to a similar extent. Even more puzzling for neurologists is the tendency for different mtDNA mutations to manifest in certain brain areas or structures, such as the subpial arterioles in MELAS, the choroid plexus in KSS, and the olivocerebellar pathway in MERRF.[17,18]

Immunohistochemical studies of these structures to compare the abundance of mtDNA-encoded versus nDNA-encoded respiratory chain subunits support the concept that affected brain areas harbour high loads of the relevant mutation.[19] Such selective tissue vulnerability is well illustrated in studies of the optic nerve.[20] The axons of the retinal ganglion cells of the inner retina converge to become the optic nerve, a structure that is unmyelinated before crossing the lamina cribrosa, and heavily myelinated thereafter. Prelaminar axons are highly dependent on OXPHOS energy, probably for signal transmission and to sustain electrical potential, whereas the myelinated post-laminar axons exhibit much less energetically 'costly' saltatory conduction, except at the nodes of Ranvier, which are rich in mitochondria. This asymmetric distribution of mitochondria and energy demand probably explains the particular vulnerability of the retinal ganglion cells and their unmyelinated neurons to LHON-associated mutations in complex I genes.[20]

One major obstacle to functional studies of primary mtDNA mutations is the lack of animal models, in part owing to the difficulty of introducing mutant mtDNA into mitochondria of mammalian cells in a heritable fashion. An alternative approach has been to use cybrid cells —established human cell lines that are 'emptied' of their own mtDNA then repopulated with exogenous mitochondria harbouring various proportions of mutant genomes.[5,21] This technique has been used to largely confirm the hypothesis that single deletions and pathogenic point mutations in mtDNA impair respiration and protein synthesis, and decrease ATP production.[22] For all major mutations, the threshold required to cause disease, as assessed *in vitro*, seem to be both high and steep: for the m.3243A>G mutation that is associated with MELAS, the threshold is around 90%.[23] These data cannot be extrapolated to the *in vivo* situation, however, as demonstrated in oligosymptomatic carriers of the m. 3243A>G mutation, who had mutation loads below this threshold but nevertheless had abnormal ^{31}P-magnetic resonance spectroscopy (MRS) findings[24] and bicycle ergometry (a method to test muscle performance),[25] as well as abnormal lactate peaks in both cerebrospinal fluid (CSF) and brain parenchyma, as measured by ^{1}H-MRS.[26]

The problem of homoplasmy

Pathogenic mtDNA mutations are usually heteroplasmic, whereas neutral polymorphisms are homoplasmic. Many exceptions to this rule exist, however, and awareness of the importance of pathogenic homoplasmic mutations is increasing. In fact, the first point mutation associated with a human disease (namely, an m.11778G>A mutation in the *ND4L* gene in LHON) was homoplasmic,[4] as are the other two common LHON-associated mutations (m.3460G>A in *ND1* and m.14484T>C in *ND6*). The latest puzzling clinical

phenotype associated with—but not yet explained by—a homoplasmic mutation is a severe but reversible infantile mitochondrial myopathy characterized biochemically and histochemically by profound, though not exclusive, deficiency of cytochrome *c* oxidase (COX) in muscle.[27] This homoplasmic mutation (m.14674T>C in tRNA^{Glu}) was initially considered a neutral polymorphism, but was subsequently found in 17 patients from 12 families of various ethnic origins,[28] and the same mutation (or a T>G mutation at the same site) was confirmed in eight Japanese patients.[29] The pathogenicity of the mutation was established using high-resolution northern blot analysis of muscle biopsies during the symptomatic phase and through biochemical studies of cybrid cell lines, but the mutation by itself does not explain the tissue specificity or reversibility of the biochemical and clinical phenotypes. A role for a developmentally regulated nuclear modifier factor in this disorder has been postulated[28] but not yet identified.

At least three factors can influence the phenotypic expression of homoplasmic mtDNA mutations: mtDNA haplotype, nDNA background and epigenetic factors. All three factors are illustrated in LHON—one of the most prevalent mtDNA-related diseases, with an estimated frequency of 15 in 100,000. In support of the importance of the mtDNA haplotype, strong evidence indicates that the penetrance of LHON is increased by an association with the European mtDNA haplogroup J.[30] The fact that this disease predominantly affects men has been attributed to X-linked modifier loci, although no such gene has been clearly identified.[30] A more likely explanation for this sex-related difference seems to be epigenetic factors, namely a protective effect of oestrogens in women. Indeed, the beneficial effect of oestrogens in disease prevention has been clearly documented in LHON cybrid cells.[31]

Disorders of nDNA defects

Since the first report of nDNA defects in 1995,[32] identification of mutations in nuclear genes that affect the mitochondrial respiratory chain has occurred at an escalating pace (Box 2). These advances have been made possible by rapidly evolving technologies, from linkage analysis and homozygosity mapping, through to monochromosomal transfer, gene complementation, sequencing of candidate genes and, finally, to genome-wide (whole-exome) sequencing or screening of the portion of the genome that encodes the approximately 1,700 mitochondrial proteins in a process termed mito-exome sequencing.[33] The advantages of these approaches are both practical (enabling diagnosis of puzzling cases and providing information to inform genetic counselling) and heuristic (leading to discovery of novel mutant genes and novel disease mechanisms).[34]

Box 2

Disorders due to mutations in nDNA

Mutations in respiratory chain subunits ('direct hits')

- Leigh syndrome

Mutations in respiratory chain ancillary proteins ('indirect hits')

- Leigh syndrome with cytochrome *c* oxidase deficiency (*SURF1*)

- Leigh syndrome and cardiopathy (*SCO2*, *COX10*, *COX14*, *COX15*, *COA5*, *FAM36A*, *TACO1*)

- Leigh syndrome and hepatopathy (*SCO1*)

- GRACILE syndrome

- Defects of mitochondrial protein importation: Mohr–Tranebjaerg deafness–dystonia syndrome (*TIMM8A);* spastic paraplegia-13 (*HSP60)*

Defects of mtRNA translation

- Fatal neonatal lactic acidosis (*MRPS16*, *MRPS22, RMND1*)

- Spastic paraplegia (*SPG7*); dominant hereditary ataxia (*AFG3L2*)

- Infantile hepatocerebral syndrome (*GFM1*); infantile encephalomyopathy (*TUFM*)

- Myopathy, lactic acidosis, sideroblastic anaemia (*PUS1*); reversible hepatopathy (*TRMU*)

- Leukoencephalopathy, brainstem and spinal cord involvement, lactic acidosis (*DARS2*)

- Late-onset Leigh syndrome with COX deficiency (*TACO1*)

Defects of the MIM lipid milieu

- Barth syndrome (*TAZ*)

- Sengers syndrome (*AGK*)

- Megaconial encephalomyopathy (*CHKB*)

- MEGDEL (*SERAC1*)

- Childhood myoglobinuria (*LPIN1*)

Defects of mitochondrial dynamics

- DOA; DOA-plus (*OPA1*)

- Charcot–Marie–Tooth type 2A (*MFN2*)

- Charcot–Marie–Tooth type 4A (*GDAP1*)

- Fatal infantile encephalomyopathy (*DRP1, MFF*)

Representative implicated genes are indicated in parentheses. Abbreviations: DOA, dominant optic atrophy; GRACILE, growth retardation, aminoaciduria, cholestasis, iron overload, and early death; MEGDEL, 3-methylglutaconic aciduria with sensorineural deafness, encephalopathy, and Leigh-like syndrome.

Direct hits

'Direct hits' refers to pathogenic mutations that directly affect nDNA-encoded respiratory chain subunits. Such mutations have been identified in all five complexes of the respiratory chain, but are most abundant in the gigantic complex I, affecting at least 16 of the 45 structural subunits. Conversely, mutations of nDNA-encoded complex IV respiratory chain subunits are surprisingly rare: only two of the 11 nDNA subunits (namely, COX subunit 6B1 and COX subunit 7B) harbour deleterious mutations.[35,36]

In keeping with the all-or-nothing effect of Mendelian mutations (most of which are recessive), as opposed to the variegated effect of heteroplasmic mtDNA mutations, disorders due to direct hits to the mitochondrial respiratory chain generally manifest at or soon after birth and are severe, often being lethal in infancy.

The clinical picture of disorders caused by nDNA mutations are remarkably homogeneous and to a large extent correspond with Leigh syndrome, a disorder that reflects the detrimental effects of energy shortage on the developing nervous system. Leigh syndrome is defined neuropathologically (or neuroradiologically) by bilateral symmetrical lesions throughout the nervous system, particularly in the basal ganglia, thalamus, brainstem and cerebellar roof nuclei. Neuronal loss, proportionate loss of myelin, reactive astrocytosis, and proliferation of cerebral microvessels are evident at the microscopic level. Clinically, children with Leigh syndrome have psychomotor retardation or regression, respiratory abnormalities, hypotonia, failure to thrive, seizures, dystonia and blindness.

Indirect hits

Even when all nDNA-encoded subunits of the various complexes are expressed correctly, they must be translated, imported into mitochondria, and directed to the MIM. At this site they assemble with their mtDNA and nDNA-encoded counterparts, acquire prosthetic groups, multimerize (if necessary), and further assemble into supercomplexes. Mutations in genes involved in these pathways are referred to as 'indirect hits', as they indirectly affect the mitochondrial respiratory chain.

In 1998, the search for the molecular basis of COX-deficient Leigh syndrome led to simultaneous discovery by two groups of the first mutant mitochondrial assembly gene, *SURF1*.[37,38] More recently, mutant assembly factors have been found through whole-genome sequencing of DNA from patients with specific respiratory chain complex deficiencies, such as in individuals with deficiencies of complex I.[39] The clinical manifestations of indirect hits that affect complex I[40,41] tend to be more heterogeneous than those associated with direct hits to this complex, although considerable overlap exists between the two groups. All described patients with indirect hit mutations had encephalopathy that clinically resembles Leigh syndrome, but often with leukodystrophy rather than grey matter involvement.[42] Cardiomyopathy was more common with indirect hit mutations than with direct hit mutations and, at times, was the dominating feature of the former. Although onset is in infancy or early childhood, and early death is common, the course can be prolonged and, in some cases, shows signs of fluctuation.[42]

The first assembly defect in complex III was identified in 2002 in Finnish infants with an extremely severe syndrome named GRACILE—an acronym summarizing the main symptoms and signs: growth retardation, aminoaciduria, cholestasis, iron overload, and early death (before 5 months of age).[43] The protein that is mutated in this disorder—mitochondrial chaperone BCS1—is needed for insertion of the Rieske iron–sulphur (FeS) subunit into complex III. FeS clusters are prosthetic groups of complex I, complex II, complex III and the Krebs cycle enzyme aconitase. BCS1 is one of a series of FeS assembly proteins (including frataxin, the protein altered in Friedreich ataxia) that is associated with diverse generalized or tissue-specific disorders with multiple respiratory chain defects (Box 2).

Mutations in the assembly protein *SURF1* are among the most common causes of Leigh syndrome, and *SURF1* should be sequenced in all children with COX-deficient Leigh syndrome. Mutations in at least seven more COX assembly factors (SCO1, SCO2, COX10, COX14,[44] COX15, COA5,[45] FAM36A[46] and TACO1[47]) have been associated with human diseases. Mutations in any of these genes can cause encephalopathy, but each shows preferential involvement of one tissue other than the brain. For example, mutations in *SCO2*, *COX10*, *COX15* and *COA5* cause severe cardiomyopathy, whereas mutations in *SCO1* cause hepatopathy.[48]

A relatively new group of disorders that are attributable to deficiency of coenzyme Q_{10} (CoQ_{10}, also known as ubiquinone) can also be included in the 'indirect hits' group. Notably, however, the situation in this disorder is the converse of that described above for complex I, III, and IV deficiencies: instead of one mutant protein disrupting the assembly of a multimeric complex, mutations in a cascade of biosynthetic enzymes result in deficiency of one relatively simple component of the respiratory chain (Figure 1). CoQ_{10} is an integral part of the respirasome, where it shuttles electrons from complex I and complex II to complex III, acts as an antioxidant, and regulates apoptosis.[49] The effects of CoQ_{10} deficiency were first described in 1989 in two sisters with the clinical triad of mitochondrial and lipid storage myopathy, recurrent muscle breakdown with myoglobinuria, and encephalopathy (seizures, ataxia and mental retardation).[50] Molecular defects in CoQ_{10} biosynthetic genes (*PDSS2* and *COQ2*), however, were not reported until 2006.[51,52] Mutations in the same and other biosynthetic genes (*PDSS1*, *COQ6*, *ADCK3* and *COQ9*) followed,[53–57] and five clinical syndromes are now attributed to primary CoQ_{10} deficiency. In clinical practice, it is important to consider primary CoQ_{10} deficiency in the differential diagnosis of juvenile ataxias and infantile encephalomyopathies, as most patients with these disorders benefit from CoQ_{10} supplementation.[58]

A so far unique, 'toxic' indirect hit was documented in children with ethylmalonic encephalopathy—an early-onset disorder with microangiopathy, chronic diarrhoea, greatly elevated levels of ethylmalonic acid and short-chain acylcarnitines in body fluids, and apparently isolated COX deficiency in skeletal muscle.[59] Studies of patients with this disorder and *Ethe1*-null mice (an animal model of the disease) revealed that the affected gene product, ETHE1, is a matrix sulphur dioxygenase. Dysfunction of ETHE1 results in excessive accumulation of hydrogen sulphide, which is a 'gasotransmitter' (gaseous signalling molecule) and—at high concentrations—a powerful COX inhibitor.[60]

A prerequisite for the assembly of any respiratory chain complex is the import of nDNA-encoded subunits from the cytoplasm into mitochondria, so it seems reasonable to add one more category to the indirect hits group—namely, defects of mitochondrial protein importation. Surprisingly, considering the complexity of the mitochondrial importation machinery,[61] only a handful of diseases belong to this category (Box 2).

Defects of mtRNA translation

The mitochondrial genome is transcribed into nine monocistronic and two dicistronic mRNAs. Translation of these mRNAs into the 13 mtDNA-encoded respiratory chain subunits is effected by mitoribosomes, which consist of one large subunit (48 proteins) and one small subunit (29 proteins). The translation process comprises four phases, each requiring multiple ancillary factors.[62] During the initiation phase, the start site of the mRNA is selected and the initiator tRNA (fMet-tRNA) is base-paired to the mRNA. During the elongation phase, the mRNA codons are read sequentially and the amino acids are incorporated by aminoacyl-tRNA synthetases into the growing peptide chain. In the termination phase, the complete polypeptide is released, and the ribosome complex is again made available in the recycling phase. The translation machinery requires translation initiation factors (IF2 and IF3), elongation factors (EF-Tu, EF-Ts and EF-G1) and release factors (eRF1 and ICT1), plus several translational activators (TACO1 and LRP130) and specific tRNA base modifiers (TRMU and PUS1).

Mutations in genes encoding mRNA polyadenylation factors, ribosomal proteins, ribosomal protein assembly factors, aminoacyl-tRNA synthetases, elongation factors, release factors, translational activators, and tRNA modifiers have been associated with a rapidly expanding group of human diseases (Box 2). The discovery of mtRNA translation defects was prompted by frequent clinical observations of patients, usually infants, with severe

neurological involvement (often manifesting as Leigh syndrome, leukodystrophy or recessive ataxia), hepatocerebral syndrome or cardiomyopathy, and lactic acidosis. The biochemical hallmark of these disorders—and the clue to their mitochondrial aetiology—was the combined deficiency of multiple respiratory chain enzymes without evidence of altered mtDNA maintenance (no mtDNA depletion or multiple deletions).[63,64] Homozygosity or candidate gene mapping, integrative genomics, and whole-exome sequencing uncovered the molecular genetic basis of these disorders.[62,65,66]

Notably, at least one condition involving impaired mtRNA translation—namely, acute liver failure of infancy due to mutations in the tRNA-modifying gene *TRMU*—is potentially reversible.[67] This situation is reminiscent of the aforementioned reversible COX-deficient myopathy associated with a homoplasmic mutation in tRNA[Glu]. Interestingly, TRMU protein modifies three tRNAs, one of which is tRNA[Glu], and one patient with reversible COX-deficient myopathy harboured a mutation in *TRMU* rather than in tRNA[Glu].[68]

Our understanding of disorders of mtRNA translation is clearly a work in progress, as shown by the recent discovery in two laboratories of mutations in a gene (*RMND1*) that has previously been associated not with mtDNA translation, but with a possible role in assembly of ribosomal proteins.[69,70]

Defects of the MIM lipid milieu

The phospholipid component of the MIM, in which the respiratory chain resides, provides much more than a passive cell scaffold. Alterations of the lipid milieu are increasingly being associated with mitochondrial encephalomyopathies.

Cardiolipin—a dimeric molecule composed of two phosphatidylglycerol moieties connected by a glycerol group[71]—is the signature mitochondrial phospholipid and a major component of the MIM, where it is synthesized. Cardiolipin contains four acyl chains, the composition of which depends on the deacylation–reacylation activity of tafazzin, a phospholipid–lysophospholipid transacylase that confers cell-type and tissue specificity.[72,73] Cardiolipin deficiency was first documented in the early 2000s in cultured fibroblasts from patients with Barth syndrome—an X-linked mitochondrial myopathy and cardiopathy, with neutropenia and stunted growth.[74,75] Since then, four new disease entities characterized by deficiencies in different phospholipids have been identified in rapid succession (Box 2). Similarly to Barth syndrome, Sengers syndrome primarily affects heart and muscle, with the distinctive additional clinical feature of congenital cataracts. Despite convincing evidence that ADP–ATP translocase 1 (ANT1) was missing from muscle of patients with this condition, no mutation was found in the corresponding gene, and whole-exome sequencing subsequently revealed mutations in the acylglycerol kinase gene.[76] Acylglycerol kinase catalyses the phosphorylation of diacylglycerol and monoacylglycerol to form phosphatidic acid or lysophosphatidic acid. Loss of either of these two phospholipids presumably prevents assembly of ANT1 in the MIM, but the mechanism is currently unknown.[76] Notably, as phosphatidic acid is a precursor of cardiolipin, it thereby provides a point of convergence in Sengers syndrome and Barth syndrome, which could explain some of the clinical similarities between the two disorders.

The mitochondria-associated endoplasmic reticulum (ER) membrane (MAM) is a close physical and functional association between the ER and mitochondria. These membranes consist of specialized detergent-insoluble lipid raft domains that are rich in cholesterol and sphingolipids, and function as platforms for membrane proteins (Figure 3).[77] MAMs are involved in multiple functions, including lipid transport, cholesterol metabolism, calcium signalling, energy metabolism, apoptosis and mitochondrial dynamics. Although the MAM is a recently described subcellular structure—the structure, although not with the acronym

MAM, was first described in 1990[78]—diseases related to MAM dysfunction are already being recognized.[79–82]

In 1998, a new condition characterized by congenital myopathy and mental retardation was reported.[83] The unusual muscle morphology, which included giant mitochondria that were displaced to the periphery of the fibres, was later observed in spontaneously mutant dystrophic mice that harboured changes in the gene encoding choline kinase-β (*Chkb*).[84] Sequencing of *CHKB* in 15 patients with the disorder revealed 11 pathogenic mutations.[85] CHKB catalyses the first step in the biosynthesis of phosphatidylcholine—a phospholipid that is formed through a biosynthetic pathway within the MAM. The relationship between phospholipid abnormality and mitochondrial dysfunction could, therefore, be mediated through the MAM. Several proteins involved in mitochondrial dynamics are also integral parts of the MAM,[86] raising the possibility that MAM dysfunction might explain both the increased size and the intracellular displacement of mitochondria in patients with *CHKB* mutations.[81]

The role of the MAM in the aetiology of mitochondrial diseases that are caused by altered MIM phospholipid composition was confirmed in another disorder, termed MEGDEL, which is characterized by 3-methylglutaconic aciduria type IV,[87] deafness, and Leigh syndrome-like encephalopathy. In this case, whole-exome sequencing revealed mutations in *SERAC1*. The SERAC1 protein is located in the MAM and controls exchange of phospholipids between the ER and mitochondria.[88] Analysis of fibroblasts from patients with MEGDEL revealed alteration in the distribution of phosphatidylglycerol species and in the composition of cardiolipin subspecies. Quantitative or qualitative alterations in cardiolipin could, therefore, be a common denominator in the pathogenesis of disorders other than Barth syndrome.

Defects of mitochondrial dynamics

In keeping with their bacterial origin, mitochondria constantly move, fuse and divide, often forming tubular networks that favour a balanced distribution of energy throughout the cell.[89] Interference with mitochondrial motility, fusion or fission results in disease (Box 2), and the nervous system is particularly susceptible as it is highly dependent on oxidative energy, and mitochondria must travel long distances along central axons and peripheral nerves.

Mitochondrial fusion requires coordinated action of pro-fusion GTPases in the mitochondrial outer membrane (MOM), namely mitofusins MFN1 and MFN2, and in the MIM (such as OPA1), together with MIM scaffolding proteins (prohibitin 2 and stomatin-like protein 2). Mitochondrial fission requires cytosolic dynamin-related protein 1 (DRP1; also a GTPase), which is recruited to the MOM together with two partners: mitochondrial fission 1 (FIS1) and mitochondrial fission factor (MFF).[90] Once recruited to the MOM, DRP1 forms a spiral that wraps around the mitochondrion like a noose and severs the mitochondrial membranes using GTP hydrolysis.

Mutations in fusion proteins, such as MFN2 or GDAP1, result in Charcot–Marie–Tooth neuropathies (types 2A and 4A).[91–93] However, mutations in the *MFN2* gene have also been associated with a multisystem disorder that includes mitochondrial myopathy with multiple mtDNA deletions and depletion—that is, a defect of mtDNA maintenance (discussed below).[94,95] Disorders of mitochondrial fission are less common than disorders of mitochondrial fusion, but mutations in *DRP1* have been reported in an infant with mitochondrial and peroxisomal abnormalities, lactic acidosis, and a rapidly fatal encephalopathy with microcephaly, abnormal brain development and optic atrophy.[96] A second patient with defective mitochondrial fission was identified through homozygosity mapping and mito-exome sequencing in the child of a consanguineous family with

developmental delay, microcephaly and optic atrophy.[97] This infant harboured a homozygous mutation in *MFF*, and both his clinical presentation and the morphological features of his cultured fibroblasts (excessive tubular pattern of mitochondria and peroxisomes) were similar to those observed in the aforementioned patient with a *DRP1* mutation. The role of altered mitochondrial dynamics in neurological diseases is beyond the scope of this Review, but is addressed elsewhere.[98–100]

Defects of mtDNA maintenance

Mitochondria in eukaryotic cells have lost much of their original independent function, with the nucleus performing the role of mtDNA maintenance, including replication and integrity. When the dialogue between the two genomes becomes impaired, the resulting diseases are characterized by mtDNA depletion, multiple mtDNA deletions, and site-specific mtDNA point mutations.[101]

Initially, a simplistic concept was proposed whereby mtDNA depletion and mtDNA multiple deletions were distinct conditions with characteristic and distinguishable phenotypes. Following the advent of whole-genome sequencing, however, it is now recognized that the two conditions often coexist, and that mutations in the same genes can predominantly cause either mtDNA depletion or multiple mtDNA deletions (Table 2). Impairment of mtDNA maintenance can be attributable to defects in the replication machinery or in the intramitochondrial pool of deoxynucleoside triphosphates (dNTPs), the DNA building blocks.

Defects in replication machinery

The replicative machinery (replisome) includes the catalytic subunit of polymerase (encoded by the *POLG* gene), the accessory subunit (encoded by *POLG2*), and the replicative helicases Twinkle (encoded by *PEO1*)[102] and DNA2.[103] Study of the *POLG* gene provides the ultimate example of how a single mutant gene can cause either mtDNA depletion or multiple mtDNA deletions and result in diverse syndromes. Depending largely on which of the three *POLG* domains (polymerase, exo-nuclease or linker region) harbours the mutation(s), the clinical phenotype ranges from a severe hepatocerebral disorder of infancy or childhood (known as Alpers syndrome), through to adult-onset autosomal dominant or autosomal recessive progressive external ophthalmoplegia (AD-PEO or AR-PEO, respectively), to parkinsonism and other clinical phenotypes, including sensory ataxic neuropathy, dysarthria and ophthalmoparesis (SANDO), or mitochondrial recessive ataxia syndrome.[102,104] Mutations in *PEO1* usually cause adult-onset AD-PEO with multiple mtDNA deletions, but can also cause Alpers-like autosomal recessive hepatocerebral syndrome with mtDNA liver depletion, or infantile-onset spinocerebellar ataxia (IOSCA)— a disease that is prevalent in the Finnish population and is characterized by mtDNA depletion in the brain.[105]

Defects involving the dNTP pool

An adequate and balanced pool of the four dNTPs (dATP, dGTP, dCTP and dTTP) is necessary to provide the precursors of mtDNA replication. Defects in six enzymes that control the delicate balance of the dNTP pool have been associated primarily with mtDNA depletion,[106] and result in four major syndromes (Table 2): myopathy (caused by mutations in *TK2*); hepatoencephalopathy (associated with mutations in *DGUOK*); encephalomyopathy (linked to mutations in *SUCLA2*, *SUCLG1* or *RRM2B*); and mitochondrial neurogastrointestinal encephalomyopathy (MNGIE; caused by mutations in *TYMP*). The function of a seventh protein, MPV17, which is localized to the MIM, has not yet been clarified, but mutations in *MPV17* cause severe mtDNA depletion associated with

either encephalohepatopathy or Navajo neurohepatopathy, a disease that is endemic in the Navajo population of southwestern USA.[107]

Transgenic mice have been generated for all of the disorders of mtDNA maintenance, and are providing valuable information on pathogenesis and therapeutic approaches. In *Tk2*-knockout mice, for example, the CNS is as severely affected as skeletal muscle, thus reproducing the frequent spinal muscular atrophy phenocopy that is manifest in patients with TK2 deficiency.[108]

Other defects

An additional gene, *OPA1*, has been shown to be associated with myopathy and PEO.[109–113] This finding was unexpected because mutations in *OPA1* were initially associated with purely ophthalmological conditions, namely dominant optic atrophy (DOA) or Kjer disease,[114,115] and the gene product, OPA1, is a MIM protein associated with mitochondrial fusion rather than with mitochondrial maintenance. However, a syndromic disorder termed DOA-plus has emerged, and is characterized by the generally sequential appearance of optic atrophy with visual failure, sensorineural deafness, ataxia, myopathy, axonal sensory–motor polyneuropathy, and PEO.[109–113] Muscle biopsy in these patients shows scattered ragged-blue, COX-negative fibres, and long-range PCR reveals multiple mtDNA deletions. Interestingly, the proportion of COX-negative fibres is much higher in patients with DOA-plus than in those with nonsyndromic DOA. OPA1 is now known to be involved in both mitochondrial membrane dynamics and mtDNA maintenance; in fact, a specific OPA1 isoform facilitates tethering of nucleoids to the MIM—a function that is of crucial importance for mtDNA replication and distribution.[116] In addition, *OPA1* mutations lead to impairment of the OXPHOS system, as documented in studies of primary skin fibroblasts,[117] muscle histo-chemistry, and ^{31}P-MRS studies of muscle, which showed reduction of phosphorylation potential and impairment of ATP production.[118]

The heuristic value of deep-sequencing of DNA in puzzling cases is illustrated by the discovery of the first identified mitochondrial exonuclease, mitochondrial genome maintenance exonuclease 1 (encoded by *C20orf72,* renamed *MGME1*), which is involved in mtDNA replication. *MGME1* mutations are responsible for a childhood-onset or adult-onset syndrome characterized by PEO, emaciation and respiratory failure, and associated with both mtDNA depletion and multiple mtDNA deletions in muscle.[119]

Diagnosis: Ariadne's threads

Patients with suspected mitochondrial disease represent a considerable diagnostic challenge. Greek mythology tells us how Theseus, after killing the Minotaur in the Labyrinth of Crete, was helped out of that maze by Ariadne, who gave him a skein of wool that he unwound on his way in and rewound on his way out. Are there 'Ariadne's threads' that can direct the modern-day neurologist, if not to the correct diagnosis, at least to the likely disease category?

Family history

Maternal inheritance of a disorder is indicative of an mtDNA-related disease, but can be obscured owing to heteroplasmy. A family history must, therefore, be taken meticulously, acknowledging 'soft signs' in the maternal lineage, such as short stature, migraines, hearing loss, diabetes, exercise intolerance, and psychiatric disorders (especially depression). We should not forget, however, that disorders due to single mtDNA deletions (such as KSS, PS and CPEO) are almost always sporadic,[120] including diseases due to *de novo* mutations, such as most changes affecting the mitochondrial DNA cyto-chrome *b* gene (*MTCYB*).[121]

Parental consanguinity suggests autosomal recessive inheritance, and homo-zygosity mapping has helped to identify several mutated nuclear genes.

Multisystem disorders

Multisystem disorders are indicative of both mtDNA-related and nDNA-related disease. However, some syndromes are so typically associated with mtDNA mutations (KSS, PS, MELAS, MERRF, NARP, MILS and LHON) or with mutations in specific nuclear genes (MNGIE, SANDO, Alpers syndrome and DOA) that they provide useful shortcuts to the molecular diagnosis, as sequencing can be targeted to these common disease-associated genes. By contrast, a diagnosis of Leigh syndrome indicates a mitochondrial disease, but provides little information about which genome is involved or in which subgroup of mitochondrial disorders the patient should be categorized. Application of whole-exome sequencing in patients with Leigh syndrome of unknown cause has already revealed novel mutated genes in this disorder.

Three organs—namely, the heart, liver and kidney—are often involved in mitochondrial diseases, usually together with the brain, but occasionally in the absence of encephalopathy. Hypertrophic cardiomyopathy, often rapidly fatal but sometimes chronic as in Barth syndrome, can be the presenting and predominant feature. Liver involvement is typically associated with mtDNA depletion or defects of mtDNA translation ('hepatocerebral syndromes'), but can occasionally be seen as part of direct or indirect hits to respiratory chain complexes. Nephropathy typically presents as proximal tubulopathy with Fanconi syndrome (a disorder that is characterized by failed reabsorption and excessive urinary excretion of glucose, amino acids, uric acid, phosphate and bicarbonate), but presentation as glomerulonephrosis with albuminuria should raise suspicion of CoQ_{10} deficiency.

PEO

If diagnoses of myasthenia gravis and oculopharyngeal muscular dystrophy are excluded, PEO is a strong clue to mitochondrial dysfunction. The extreme vulnerability of extraocular muscles to mitochondrial dysfunction correlates with their dependence on oxidative metabolism. PEO is commonly associated with primary mtDNA large-scale rearrangements (such as in KSS and CPEO) and with nDNA-related defects of mtDNA maintenance, which also result in mtDNA deletions or depletion. Sporadic cases of PEO suggest primary mtDNA mutations, whereas autosomal dominant or recessive inheritance suggests disorders of mtDNA maintenance. Maternal inheritance is rare, but reports exist of PEO due to mutations in mtDNA tRNA genes, including the common MELAS mutation m. 3243A>G.[122]

Onset

Onset varies widely between mtDNA-related diseases, even within members of the same family, probably owing to varying degrees of heteroplasmy.[15] In most Mendelian disorders, with the exception of some defects of mtDNA maintenance (especially those with multiple mtDNA deletions), onset is in infancy or early childhood and often follows several months of normal development. Prenatal manifestations of mitochondrial disorders are uncommon, as shown by the rare occurrence of arthrogryposis and dysmorphisms. In a few instances, foetal cardiopathy is revealed on foetal bradycardia analysis or on echocardiography. Adult onset is frequent in disorders of intergenomic communications (most notably multiple mtDNA deletions with PEO), probably owing to the gradual accumulation of mtDNA defects.

Laboratory tests

Lactic acidosis is a hallmark of all mitochondrial diseases, but is neither invariably present nor necessarily severe. Increased lactate in the CSF, detectable by ^{1}H-MRS, is a frequent finding in patients with these conditions.

Serum creatine kinase is only mildly elevated in most mitochondrial disorders. In mtDNA depletion myopathy due to TK2 deficiency, however, increased serum levels of creatine kinase serves as a diagnostic red flag.

In 2011, fibroblast growth factor 21 (FGF-21) was introduced as a valuable new serum or plasma biomarker for detection of mitochondrial disorders, especially those involving skeletal muscle.[123] Although the diagnostic accuracy of FGF-21 is better than that of all conventional biomarkers, including lactate, the test has not yet been widely used, possibly because it requires ELISA, which is not routinely available, or simply owing to reluctance from the clinical community to adopt this new assay.

Muscle biopsy

Despite its invasive nature, muscle biopsy remains the gold standard for diagnosis of mitochondrial diseases, especially those due to primary mtDNA mutations.[14] Systematic analysis of frozen, cross-sectioned muscle with histochemical reactions for COX, succinate dehydrogenase (SDH) or both provides valuable diagnostic clues.

The SDH stain reflects the activity of complex II of the respiratory chain—the only complex that is entirely encoded by nDNA. Consequently, this stain is unaffected by deleterious mutations of mtDNA and provides an excellent marker of mitochondrial abundance. By contrast, the three catalytic subunits of COX are encoded by mtDNA, and the COX stain is an excellent index of mtDNA function. As well as mutations in COX I, COX II or COX III, any mtDNA mutation that impairs mitochondrial protein synthesis (that is, large-scale deletions or point mutations in tRNA or ribosomal RNA genes) results in a decrease in or lack of COX staining.

Importantly, heteroplasmic mtDNA mutations are unevenly distributed along syncytial muscle fibres, such that adjacent segmental sections can have widely varying amounts of mutant mtDNAs. Cross sections of the muscle biopsy from patients harbouring pathogenic mtDNA mutations, therefore, reveal a mosaic pattern of COX-negative and COX-positive fibres (Figure 4).

Mitochondria proliferate in response to energy failure, so COX deficiency is often accompanied by excess mitochondria, showing as hyperintense SDH stain (these fibres are termed 'ragged-blue' by analogy with the 'ragged-red' fibres revealed with the modified Gomori trichrome stain; Figure 4). A mosaic pattern of normally stained fibres mixed with ragged-blue COX-negative fibres in a muscle biopsy is a robust clue to the diagnosis of an mtDNA-related disease affecting mitochondrial protein synthesis (or, more rarely, affecting one of the three mtDNA-encoded COX subunits). A mosaic pattern of ragged-blue but COX-positive fibres suggests a mutation in an mtDNA gene that encodes a respiratory chain subunit other than COX I, II, or III (for example, a gene encoding a complex I subunit or cytochrome *b*).[124]

Heteroplasmy explains not only the mosaic distribution of COX-negative fibres, but also the varying degrees of 'COX negativity', as some fibres have a deficiency rather than a lack of staining. To help reveal the COX-deficient fibres, the combined COX–SDH stain is extremely effective: when the two stains are superimposed in normal fibres, the brown COX stain prevails and overshadows the blue SDH stain. However, even a small decrease in COX

activity allows the SDH stain to shine through, making the COX-deficient fibres appear blue. This technique has also been used to reveal COX-deficient motor neurons in patients with amyotrophic lateral sclerosis,[125] MELAS,[17] and other mtDNA-related diseases.[126]

In Mendelian disorders such as COX-deficient Leigh syndrome, muscle histochemistry shows diffuse COX deficiency,[127] which is an important diagnostic clue (Figure 4). Conversely, owing to the overlapping features of Mendelian and mitochondrial genetics, muscle biopsies from patients with defects of mtDNA maintenance—and especially from cases of PEO with multiple mtDNA deletions—show a mosaic pattern of COX-negative ragged-blue fibres. This morphological pattern, together with a family history suggestive of Mendelian inheritance, should prompt a search for mutations in mtDNA maintenance genes, even in clinically atypical cases.[119,128]

Ultrastructural studies of muscle are usually only confirmatory in that they show mitochondrial proliferation. However, the presence of paracrystalline inclusions, consisting of crystals of creatine kinase, reinforces the diagnosis of mitochondrial diseases; the presence of giant displaced mitochondria suggests impaired mitochondrial dynamics;[81] and abnormal cristae are typical of Barth syndrome.[129]

Biochemistry

Biochemical analysis is usually conducted in frozen muscle tissue or cultured fibroblasts. A detailed, step-by-step procedure for the measurement of the activities of complexes I–IV is available,[130] and should facilitate comparison of data among laboratories.

Individual respiratory complex deficiencies are expected to occur in patients with mutations in mtDNA protein-coding genes and in individuals with mutations in genes encoding single respiratory chain subunits (direct hits) or assembly genes for specific complexes (indirect hits). As the respiratory chain is organized in supercomplexes, however, a severe defect in one complex is likely to be accompanied by less-severe defects in one or more additional complexes. For example, mutations in the *MTCYB* gene cause defects not only of complex III but also of complex I.[121]

Impaired biochemical activities of all complexes that contain subunits encoded by mtDNA suggest either mutations in mtDNA genes controlling protein synthesis globally (tRNA or ribosomal RNA genes, single deletions) or mutations in nDNA genes controlling mtDNA maintenance (multiple deletions, depletion, defects of mtDNA translation, defects of the MIM lipid milieu).

Particular biochemical patterns exist that are suggestive of specific problems. For example, combined defects of complexes II and III are often associated with primary CoQ_{10} deficiency, whereas combined defects of complexes I, II and III may be attributable to defective assembly of the FeS cluster proteins, particularly if they are accompanied by aconitase deficiency.[131]

Therapeutic approaches

Mitochondrial diseases are defined here as defects of the respiratory chain, but no panacea for respiratory chain dysfunction and no universal therapy for mitochondrial disorders currently exist. Nevertheless, pharmacological treatments (for example, antiepileptic drugs) and surgical remedies (such as blepharoplasty) are useful in prolonging and improving the lives of patients with mitochondrial disease. Several strategies aimed at curing (or even preventing) mitochondrial diseases have shown promise *in vitro* or in animals, or have produced encouraging preliminary results in humans, and are briefly reviewed below.

Enhancement of respiratory chain function

The most obvious therapeutic approach to mitochondrial disorders is to enhance respiratory chain function, thereby mitigating both energy crisis (ATP deficit) and oxidative stress (toxic build-up of ROS). The compound used widely in patients with mitochondrial disease is CoQ_{10}, owing to the pivotal role of this molecule in electron transport, its antioxidant properties, and its safety even at high doses. With the exception of some patients with primary CoQ_{10} deficiency who show a dramatic improvement following CoQ_{10} supplementation,[132] however, the effects of CoQ_{10} are largely modest and subjective.[133] Two synthetic analogues of CoQ_{10}— idebenone and parabenzoquinone—seem more promising. Idebenone, a short-chain benzoquinone, has shown positive results in two studies of patients with LHON.[134,135] The second compound, a parabenzoquinone named EPI-743, has so far been tested only in open-label studies: this compound reversed vision loss in four of five patients with LHON,[136] produced clinical improvement in 12 children with various mitochondrial disorders,[137] and arrested or reversed disease progression in 13 children with genetically proven Leigh syndrome.[138]

Elimination of noxious compounds

The second logical therapeutic approach to mitochondrial disease is to eliminate the noxious compounds that accumulate in these disorders. To decrease brain lactate in patients with MELAS, we used dichloroacetate, which keeps pyruvate dehydrogenase in the active form and favours lactate oxidation. However, this agent had unacceptable neurotoxicity, leading to treatment discontinuation.[139] A more promising 'detoxifying therapy' seems to be allogeneic haematopoetic stem-cell transplantation (AHSCT) aimed at restoring sufficient thymidine phosphorylase activity in patients with MNGIE to normalize circulating, toxic levels of thymidine and deoxyuridine.[132] As of 2010, five of 11 patients with MNGIE who had undergone AHSCT were alive, and had normal blood thymidine phosphorylase activity and virtually undetectable levels of thymidine and deoxyuridine. A safety study of AHSCT in patients with MNGIE is under way.

Shifting of heteroplasmy

For mtDNA-related disorders, an obvious but challenging goal is to shift heteroplasmy to lower the mutation load to subthreshold levels. Several strategies have been attempted in cybrid cell lines, often with good results. When deprived of glucose and exposed to ketogenic media, cybrids harbouring single mtDNA deletions shifted their heteroplasmy level and recovered mitochondrial function, probably through selective mitochondrial autophagy (mitophagy).[140] A genetic approach to heteroplasmic shifting involves use of restriction endonucleases to eliminate specific pathogenic mutations.[141] Dormant stem cells in skeletal muscle (satellite cells) have fewer mtDNA mutations than do adult muscle fibres, and muscle regeneration after induced myonecrosis was used to shift heteroplasmy in a patient with strabismus.[142]

Alteration of mitochondrial dynamics

Mitochondrial dynamics could be exploited therapeutically in two opposing ways. Mitochondrial fission could be enhanced to favour mitophagy, a natural 'quality control' function that sequesters and eliminates dysfunctional mitochondria, perhaps sensing their abnormally low membrane potential.[140,143] Alternatively, enhancement of mitochondrial fusion and 'networking' would allow complementation of 'bad' and 'good' mitochondria and normalization of overall mitochondrial function.[144]

If mitochondrial proliferation is a futile compensatory attempt, a potential therapeutic approach could be to try to improve on nature's strategy by enhancing mitochondrial

biogenesis through activation of the transcriptional co-activator PGC-1a. The advantage over disease-induced mitochondrial proliferation, which favours mutated mtDNAs, is that pharmacological upregulation of mitochondrial biosynthesis increases numbers of all mtDNA molecules, allowing wild-type genomes to compensate for mutated ones. Encouraging results have been obtained in four mouse models of COX deficiency.[145,146]

Gene therapy

For nDNA-related mitochondrial disorders, 'classic' gene therapy is an option, but well-known issues are associated with this approach, including choice of appropriate viral or nonviral vectors, delivery to the affected tissues, and potential immunological reactions. Nonetheless, adeno-associated virus-mediated gene transfer has proven successful in two animal models: the *Ant1* mutant mouse,[147] and a mouse model of ethylmalonic encephalomyopathy.[148]

Cytoplasmic transfer

For mtDNA-related diseases, many of which are devastating and undiagnosable before birth, the ultimate goal is to prevent their occurrence altogether via cytoplasmic transfer. In this approach, the nucleus of an *in vitro*-fertilized oocyte from a carrier is transferred to an enucleated oocyte from a normal donor: the embryo will have the nDNA of the biological parents but the mtDNA of a normal mitochondrial donor. In nonhuman primate experiments using spindle–chromosomal complex transfer, the infants were healthy and devoid of maternal mtDNA.[149] The same technique was applied to fertilized[150] and unfertilized but parthenogenically activated[151] human oocytes, and the cells were found to develop into normal blastocysts and contain exclusively donor mtDNA. Moreover, only donor mtDNA was detected after stem-cell lines from blastocysts were differentiated into neurons, cardiomyocytes and β-cells.[151] Similar results were obtained in the UK after pronuclear transfer in abnormally fertilized human oocytes developed to the blastocyst stage.[152] Despite some minor concerns,[153] the stage seems set for approval of this technique for therapeutic application in the UK and the USA.

Conclusions

Mitochondrial disorders in neurology are either underdiagnosed ("what is this bizarre syndrome?") or overdiagnosed ("this syndrome is so bizarre that it must be mitochondrial"). Here, we have outlined the complex genetic control of the mitochondrial respiratory chain, and described the typical clinical features that are associated with various genetic subgroups of mitochondrial disorders. These diagnostic clues can orient clinicians towards the correct molecular defect, which makes genetic counselling and prenatal diagnosis possible. Therapy for mitochondrial diseases is woefully inadequate and mostly palliative, but innovative therapeutic strategies developed in *in vitro* or animal models bode well for human application in the near future.

Acknowledgments

References

1. Luft R, Ikkos D, Palmieri G, Ernster L, Afzelius B. A case of severe hypermetabolism of nonthyroid origin with a defect in the maintenance of mitochondrial respiratory control: a correlated clinical, biochemical, and morphological study. J Clin Invest. 1962; 41:1776–1804. [PubMed: 14467237]

2. Shapira Y, Harel S, Russell A. Mitochondrial encephalomyopathies: a group of neuromuscular disorders with defects in oxidative metabolism. Isr J Med Sci. 1977; 13:161–164. [PubMed: 863679]

3. Holt IJ, Harding AE, Morgan-Hughes JA. Deletions of muscle mitochondrial DNA in patients with mitochondrial myopathies. Nature. 1988; 331:717–719. [PubMed: 2830540]

4. Wallace DC, et al. Mitochondrial DNA mutation associated with Leber's hereditary optic neuropathy. Science. 1988; 242:1427–1430. [PubMed: 3201231]

5. Schon EA, DiMauro S, Hirano M. Human mitochondrial DNA: roles of inherited and somatic mutations. Nat Rev Genet. 2012; 13:878–890. [PubMed: 23154810]

6. Gilkerson RW, Schon EA, Hernandez E, Davidson MM. Mitochondrial nucleoids maintain genetic autonomy but allow for functional complementation. J Cell Biol. 2008; 181:1117–1128. [PubMed: 18573913]

7. Sykora P, Wilson DM 3rd, Bohr W. A Repair of persistent strand breaks in the mitochondrial genome. Mech Ageing Dev. 2012; 133:169–175. [PubMed: 22138376]

8. Schon EA, et al. A direct repeat is a hotspot for large-scale deletions of human mitochondrial DNA. Science. 1989; 244:346–349. [PubMed: 2711184]

9. Krishnan KJ, et al. What causes mitochondrial DNA deletions in human cells? Nat Genet. 2008; 40:275–279. [PubMed: 18305478]

10. Schaefer AM, et al. Prevalence of mitochondrial DNA disease in adults. Ann Neurol. 2008; 63:35–39. [PubMed: 17886296]

11. Elliott HR, Samuels DC, Eden JA, Relton CL, Chinnery PF. Pathogenic mitochondrial DNA mutations are common in the general population. Am J Hum Genet. 2008; 83:254–260. [PubMed: 18674747]

12. Payne BA, et al. Universal heteroplasmy of human mitochondrial DNA. Hum Mol Genet. 2013; 22:384–390. [PubMed: 23077218]

13. Rowland, LP. Mitochondrial Disorders in Neurology. Schapira, AH.; DiMauro, S., editors. Butterworth-Heinemann; 1994. p. 116-129.

14. Greaves LC, Reeve AK, Taylor RW, Turnbull DM. Mitochondrial DNA and disease. J Pathol. 2012; 226:274–286. [PubMed: 21989606]

15. Tatuch Y, et al. Heteroplasmic mtDNA mutation (T>G) at 8993 can cause Leigh disease when the percentage of abnormal mtDNA is high. Am J Hum Genet. 1992; 50:852–858. [PubMed: 1550128]

16. Schon EA, Bonilla E, DiMauro S. Mitochondrial DNA mutations and pathogenesis. J Bioenerg Biomembr. 1997; 29:131–149. [PubMed: 9239539]

17. Betts J, et al. Molecular neuropathology of MELAS: level of heteroplasmy in individual neurones and evidence of extensive vascular involvement. Neuropath Appl Neurobiol. 2006; 32:359–373.

18. Tanji K, Bonilla E. Optical imaging techniques (histochemical, immunohistochemical, and *in situ* hybridization staining methods) to visualize mitochondria. Methods Cell Biol. 2001; 65:311–332. [PubMed: 11381601]

19. DiMauro S, Schon EA. Mitochondrial disorders in the nervous system. Annu Rev Neurosci. 2008; 31:91–123. [PubMed: 18333761]

20. Carelli V, Ross-Cisneros FN, Sadun AA. Mitochondrial dysfunction as a cause of optic neuropathies. Prog Retin Eye Res. 2004; 23:53–89. [PubMed: 14766317]

21. King MP, Attardi G. Human cells lacking mtDNA: repopulation with exogenous mitochondria by complementation. Science. 1989; 246:500–503. [PubMed: 2814477]

22. Pallotti F, et al. Biochemical analysis of respiratory function in cybrid cell lines harbouring mitochondrial DNA mutations. Biochem J. 2004; 384:287–293. [PubMed: 15324306]

23. Chomyn A, et al. MELAS mutation in mtDNA binding site for transcription termination factor causes defects in protein synthesis and in respiration but no change in levels of upstream and downstream mature transcripts. Proc Natl Acad Sci USA. 1992; 89:4221–4225. [PubMed: 1584755]

24. Chinnery PF, et al. Very low levels of the mtDNA A3243G mutation associated with mitochondrial dysfunction *in vivo*. Ann Neurol. 2000; 47:3381–384.

25. Jeppesen TD, et al. Muscle phenotype and mutation load in 51 persons with the 3243A>G mtDNA mutation. Arch Neurol. 2006; 63:1701–1706. [PubMed: 17172609]

26. Kaufmann P, et al. Cerebral lactic acidosis correlates with neurological impairment in MELAS. Neurology. 2004; 62:1297–1302. [PubMed: 15111665]

27. DiMauro S, et al. Benign infantile mitochondrial myopathy due to reversible cytochrome *c* oxidase deficiency. Ann Neurol. 1983; 14:226–234. [PubMed: 6312869]

28. Horvath R, et al. Molecular basis of infantile reversible cytochrome *c* oxidase deficiency. Brain. 2009; 132:3165–3174. [PubMed: 19720722]

29. Mimaki M, et al. Reversible infantile respiratory chain deficiency: a clinical and molecular study. Ann Neurol. 2010; 68:845–854. [PubMed: 21194154]

30. Maresca A, La Morgia C, Caporali L, Valentino ML, Carelli V. The optic nerve: a "mito-window" on mitochondrial neurodegeneration. Mol Cell Neurosci. 2012; 55:62–67. [PubMed: 22960139]

31. Giordano C, et al. Oestrogens ameliorate mitochondrial dysfunction in Leber's hereditary optic neuropathy. Brain. 2011; 134:220–234. [PubMed: 20943885]

32. Bourgeron T, et al. Mutation of a nuclear succinate dehydrogenase gene results in mitochondrial respiratory chain deficiency. Nat Genet. 1995; 11:144–149. [PubMed: 7550341]

33. Calvo S, et al. Molecular diagnosis of infantile mitochondrial disease with targeted next-generation sequencing. Sci Transl Med. 2012; 4:118ra110.

34. Coppola G, Geschwind DH. Genomic medicine enters the neurology clinic. Neurology. 2012; 79:112–114. [PubMed: 22675078]

35. Massa V, et al. Severe infantile encephalomyopathy caused by a mutation in COX6B1, a nucleus-encoded subunit of cytochrome *c* oxidase. Am J Hum Genet. 2008; 82:1281–1289. [PubMed: 18499082]

36. Indrieri A, et al. Mutations in *COX7B* cause microphthalmia with linear skin lesions, an unconventional mitochondrial disease. Am J Hum Genet. 2012; 91:942–949. [PubMed: 23122588]

37. Zhu Z, et al. *SURF1*, encoding a factor involved in the biogenesis of cytochrome *c* oxidase, is mutated in Leigh syndrome. Nat Genet. 1998; 20:337–343. [PubMed: 9843204]

38. Tiranti V, et al. Mutations of SURF-1 in Leigh disease associated with cytochrome *c* oxidase deficiency. Am J Hum Genet. 1998; 63:1609–1621. [PubMed: 9837813]

39. Calvo T, et al. High-throughput, pooled sequencing identifies mutations in *NUBPL* and *FOXRED1* in human complex I deficiency. Nat Genet. 2010; 42:851–858. [PubMed: 20818383]

40. Fernández-Vizarra E, Tiranti V, Zeviani M. Assembly of the oxidative phosphorylation system: what we have learned by studying its defects. Biochim Biophys Acta. 2009; 1793:200–211. [PubMed: 18620006]

41. Tucker EJ, et al. Next-generation sequencing in molecular diagnosis: *NUBPL* mutations highlight the challenges of variant detection and interpretation. Hum Mut. 2012; 33:411–418. [PubMed: 22072591]

42. DiMauro, S.; Emmanuele, V. Mitochondrial Disorders Caused by Nuclear Genes. Wong, L-J., editor. Springer Science and Business Media; New York: 2013. p. 3-25.

43. Visapää I, et al. GRACILE syndrome, a lethal metabolic disorder with iron overload, is caused by a point mutation in *BCS1L*. Am J Hum Genet. 2002; 71:863–876. [PubMed: 12215968]

44. Weraarpachai W, et al. Mutations in *C12orf62*, a factor that couples COX I synthesis with cytochrome *c* oxidase assembly, cause fatal neonatal lactic acidosis. Am J Hum Genet. 2012; 90:142–151. [PubMed: 22243966]

45. Huigsloot M, et al. A mutation in *C2orf64* causes impaired cytochrome *c* oxidase assembly and mitochondrial cardiomyopathy. Am J Hum Genet. 2011; 88:488–493. [PubMed: 21457908]

46. Szklarczyk R, et al. A mutation in the *FAM36A* gene, the human ortholog of COX20, impairs cytochrome *c* oxidase assembly and is associated with ataxia and muscle hypotonia. Hum Mol Genet. 2012; 22:656–667. [PubMed: 23125284]

47. Weraarpachai W, et al. Mutation in *TACO1*, encoding a translational activator of COX I, results in cytochrome *c* oxidase deficiency and late-onset Leigh syndrome. Nat Genet. 2009; 41:833–837. [PubMed: 19503089]

48. DiMauro S, Tanji K, Schon EA. The many faces of cytochrome *c* oxidase deficiency. Adv Exp Med Biol. 2012; 748:341–357. [PubMed: 22729865]

49. Trevisson E, DiMauro S, Navas P, Salviati L. Coenzyme Q deficiency in muscle. Curr Opin Neurol. 2011; 24:440–456.

50. Ogasahara S, Engel AG, Frens D, Mack D. Muscle coenzyme Q deficiency in familial mitochondrial encephalomyopathy. Proc Natl Acad Sci USA. 1989; 86:2379–2382. [PubMed: 2928337]

51. Quinzii C, et al. A mutation in para-hydoxybenzoate-polyprenyl transferase (*COQ2*) causes primary coenzyme Q_{10} deficiency. Am J Hum Genet. 2006; 78:345–349. [PubMed: 16400613]

52. Lopez LC, et al. Leigh syndrome with nephropathy and CoQ_{10} deficiency due to decaproneyl diphosphate synthase subunit 2 (*PDSS2*) mutations. Am J Hum Genet. 2006; 79:1125–1129. [PubMed: 17186472]

53. Mollet J, et al. Prenyldiphosphate synthase, subunit 1 (*PDSS1*) and OH-benzoate polyprenyltransferase (*COQ2*) mutations in ubiquinone deficiency and oxidative phosphorylation disorders. J Clin Invest. 2007; 117:765–772. [PubMed: 17332895]

54. Heeringa SF, et al. *COQ6* mutations in human patients produce nephrotic syndrome with sensorineural deafness. J Clin Invest. 2011; 121:2013–2024. [PubMed: 21540551]

55. Mollet J, et al. *CABC1* gene mutations cause ubiquinone deficiency with cerebellar ataxia and seizures. Am J Hum Genet. 2008; 82:623–630. [PubMed: 18319072]

56. Lagier-Tourenne C, et al. ADCK3, an ancestral kinase, is mutated in a form of recessive ataxia associated with coenzyme Q_{10} deficiency. Am J Hum Genet. 2008; 82:661–672. [PubMed: 18319074]

57. Duncan AJ, et al. A nonsense mutation on *COQ9* causes autosomal-recessive neonatal-onset primary coenzyme Q_{10} deficiency: a potentially treatable form of mitochondrial disease. Am J Hum Genet. 2009; 84:558–566. [PubMed: 19375058]

58. Emmanuele V, et al. Heterogeneity of coenzyme Q_{10} deficiency: patient study and literature review. Arch Neurol. 2012; 69:978–983. [PubMed: 22490322]

59. Tiranti V, et al. Ethylmalonic encephalopathy is caused by mutations in *ETHE1*, a gene encoding a mitochondrial matrix protein. Am J Hum Genet. 2004; 74:239–252. [PubMed: 14732903]

60. Tiranti V, et al. Loss of ETHE1, a mitochondrial dioxygenase, causes fatal sulfide toxicity in ethylmalonic encephalopathy. Nat Med. 2009; 15:200–205. [PubMed: 19136963]

61. Bolender N, Sickmann A, Wagner R, Meisinger C, Pfanner N. Multiple pathways for sorting mitochondrial precursor proteins. EMBO Rep. 2008; 9:42–49. [PubMed: 18174896]

62. Christian BE, Spremulli LL. Mechanism of protein biosynthesis in mammalian mitochondria. Biochim Biophys Acta. 2012; 1819:1035–1054. [PubMed: 22172991]

63. Kemp JP, et al. Nuclear factors involved in mitochondrial translation cause a subgroup of combined respiratory chain deficiency. Brain. 2011; 134:183–195. [PubMed: 21169334]

64. Smits P, et al. Mutation in subdomain G1 is associated with combined OXPHOS deficiency in fibroblasts but not in muscle. Eur J Hum Genet. 2011; 19:275–279. [PubMed: 21119709]

65. Smits P, Smeitink J, van den Heuvel B. Mitochondrial translation and beyond: processes implicated in combined oxidative phosphorylation deficiencies. J Biomed Biotechnol. 2010; 2010:737385. [PubMed: 20396601]

66. Chrzanowska-Lightowlers ZM, Horvath R, Lightowlers RN. 175th ENMC International Workshop: mitochondrial protein synthesis in health and disease, 25–27th June, 2010, Naarden, The Netherlands. Neuromusc Disord. 2011; 21:142–147. [PubMed: 21111623]

67. Schara U, et al. Acute liver failure with subsequent cirrhosis as the primary manifestation of *TRMU* mutations. J Inherit Metab Dis. 2011; 34:197–201. [PubMed: 21153446]

68. Uusimaa J, et al. Reversible infantile respiratory chain deficiency is a unique, genetically heterogeneous mitochondrial disease. J Med Genet. 2011; 48:660–668. [PubMed: 21931168]

69. Janer A, et al. An *RMND1* mutation causes encephalopathy associated with multiple oxidative phosphorylation complex deficiencies and a mitochondrial translation defect. Am J Hum Genet. 2012; 91:737–743. [PubMed: 23022098]

70. Garcia-Diaz B, et al. Infantile encephaloneuromyopathy and defective mitochondrial translation are due to a homozygous *RMND1* mutation. Am J Hum Genet. 2012; 91:729–736. [PubMed: 23022099]

71. Schlame M, Ren M, Xu Y, Greenberg ML, Haller I. Molecular symmetry in mitochondrial cardiolipins. Chem Phys Lipids. 2005; 138:38–49. [PubMed: 16226238]

72. Schlame M, et al. The physical state of lipid substrates provides transacylation specificity for tafazzin. Nat Chem Biol. 2012; 8:862–869. [PubMed: 22941046]

73. Claypool SM, Koehler CM. The complexity of cardiolipin in health and disease. Trends Biochem Sci. 2012; 37:32–41. [PubMed: 22014644]

74. Vreken P, et al. Defective remodeling of cardiolipin and phosphatidylglycerol in Barth syndrome. Biochem Biophys Res Commun. 2000; 279:378–382. [PubMed: 11118295]

75. Schlame M, et al. Deficiency of tetralinoleoyl-cardiolipin in Barth syndrome. Ann Neurol. 2002; 51:634–637. [PubMed: 12112112]

76. Mayr JA, et al. Lack of mitochondrial protein acylglycerol kinase causes Sengers syndrome. Am J Hum Genet. 2012; 90:314–320. [PubMed: 22284826]

77. Hayashi T, Rizzuto R, Hajnoczky G, Su TP. MAM: more than just a housekeeper? Trends Cell Biol. 2009; 19:81–88. [PubMed: 19144519]

78. Vance JE. Phospholipid synthesis in a membrane fraction associated with mitochondria. J Biol Chem. 1990; 265:7248–7256. [PubMed: 2332429]

79. Al-Saif A, Bohlega S, Al-Mohanna F. Loss of *ERLIN2* function leads to juvenile primary lateral sclerosis. Ann Neurol. 2012; 72:510–516. [PubMed: 23109145]

80. Bellzil VV, Rouleau GA. Endoplasmic reticulum lipid rafts and upper motor neuron degeneration. Ann Neurol. 2012; 72:479–480. [PubMed: 23109142]

81. Gutierrez-Rios P, et al. Congenital megaconial myopathy due to a novel defect in the choline kinase beta (*CHKB*) gene. Arch Neurol. 2012; 69:657–661. [PubMed: 22782513]

82. Area-Gomez E, et al. Upregulated function of mitochondria-associated ER membranes in Alzheimer disease. EMBO J. 2012; 31:4106–4123. [PubMed: 22892566]

83. Nishino I, et al. A new congenital muscular dystrophy with mitochondrial structural abnormalities. Muscle Nerve. 1998; 21:40–47. [PubMed: 9427222]

84. Sher RB, et al. A rostrocaudal muscular dystrophy caused by a defect in choline kinase beta, the first enzyme in phosphatidylcholine biosynthesis. J Biol Chem. 2006; 281:4938–4948. [PubMed: 16371353]

85. Mitsuhashi S, et al. A congenital muscular dystrophy with mitochondrial structural abnormalities caused by defective *de novo* phosphatidyl choline biosynthesis. Am J Hum Genet. 2011; 88:845–851. [PubMed: 21665002]

86. Schon EA, Area-Gomez E. Mitochondria-associated ER membranes in Alzheimer disease. Mol Cell Neurosci. 2012; 55:26–36. [PubMed: 22922446]

87. Wortmann RL, et al. Biochemical and genetic analysis of 3-methylglutaconic aciduria type IV: a diagnostic strategy. Brain. 2009; 132:136–146. [PubMed: 19015156]

88. Wortmann RL, et al. Mutations in the phospholipid remodeling gene *SERAC1* impair mitochondrial function and intracellular cholesterol trafficking and cause dystonia and deafness. Am J Hum Genet. 2012; 44:797–802.

89. Westermann B. Mitochondrial fusion and fission in cell life and death. Nat Rev Mol Cell Biol. 2010; 11:872–884. [PubMed: 21102612]

90. Otera H, et al. Mff is an essential factor for mitochondrial recruitment of Drp1 during mitochondrial fission in mammalian cells. J Cell Biol. 2010; 191:1141–1158. [PubMed: 21149567]

91. Züchner S, et al. Mutations in the mitochondrial GTPase mitofusin 2 cause Charcot–Marie–Tooth neuropathy type 2A. Nat Genet. 2004; 36:449–451. [PubMed: 15064763]

92. Baxter RV, et al. Ganglioside-induced differentiation-associated protein 1 is mutant in Charcot–Marie–Tooth disease type 4A/8q21. Nat Genet. 2002; 30:21–22. [PubMed: 11743579]

93. Cuesta A, et al. The gene encoding ganglioside-induced differentiation-associated protein 1 is mutated in axonal Charcot–Marie–Tooth type 4A disease. Nat Genet. 2002; 30:22–25. [PubMed: 11743580]

94. Rouzier C, et al. The *MFN2* gene is responsible for mitochondrial DNA instability and optic atrophy 'plus' phenotype. Brain. 2012; 136:23–34. [PubMed: 22189565]

95. Vielhaber S, et al. Mitofusin 2 mutations affect mitochondrial function by mitochondrial DNA depletion. Acta Neuropathol. 2013; 125:245–256. [PubMed: 22926664]

96. Waterham HR, et al. A lethal defect of mitochondrial and peroxisomal fission. New Engl J Med. 2007; 356:1736–1741. [PubMed: 17460227]

97. Shemseldin HE, et al. Genomic analysis of mitochondrial diseases in a consanguineous population reveals novel candidate disease genes. J Med Genet. 2012; 49:234–241. [PubMed: 22499341]

98. Milone M, Benarroch EE. Mitochondrial dynamics: general concepts and clinical implications. Neurology. 2012; 78:1612–1619. [PubMed: 22585436]

99. Schon EA, Przedborski S. Mitochondria in the next (neurode)generation. Neuron. 2011; 70:1033–1053. [PubMed: 21689593]

100. Chen H, Chan DC. Mitochondrial dynamics—fusion, fission, movement, and mitophagy—in neurodegenerative diseases. Hum Mol Genet. 2009; 18:R169–R176. [PubMed: 19808793]

101. Hirano M, Lagier-Tourenne C, Valentino ML, Martí R, Nishigaki Y. Thymidine phosphorylase mutations cause instability of mitochondrial DNA. Gene. 2005; 354:152–156. [PubMed: 15975738]

102. Copeland WC. Inherited mitochondrial diseases of DNA replication. Annu Rev Med. 2008; 59:131–146. [PubMed: 17892433]

103. Ronchi D, et al. Mutations in *DNA2* link progressive myopathy to mitochondrial DNA instability. Am J Hum Genet. 2013; 92:293–300. [PubMed: 23352259]

104. Ylikallo E, Suomalainen A. Mechanisms of mitochondrial diseases. Ann Med. 2011; 44:41–59. [PubMed: 21806499]

105. Hakonen AH. Infantile-onset spinocerebellaer ataxia and mitochondrial recessive ataxia syndrome are associated with neuronal complex I defect and mtDNA depletion. Hum Mol Genet. 2008; 17:3822–3835. [PubMed: 18775955]

106. Suomalainen A, Isohanni P. Mitochondrial DNA depletion syndromes—many genes, common mechanisms. Neuromusc Disord. 2010; 20:429–437. [PubMed: 20444604]

107. Karadimas CL, et al. Navajo neurohepatopathy is caused by a mutation in the *MPV17* gene. Am J Hum Genet. 2006; 79:544–548. [PubMed: 16909392]

108. Akman HO, et al. Thymidine kinase 2 (H126N) knockin mice show the essential role of balanced deoxynucleotide pools for mitochondrial DNA maintenance. Hum Mol Genet. 2008; 17:2433–2440. [PubMed: 18467430]

109. Yu-Wai-Man P, Chinnery PF. Dysfunctional mitochondrial maintenance: what breaks the circle of life? Brain. 2012; 135:9–11. [PubMed: 22271662]

110. Ranieri M, et al. Optic atrophy plus phenotype due to mutations in the *OPA1* gene: two more Italian families. J Neurol Sci. 2012; 315:146–149. [PubMed: 22197506]

111. Amati-Bonneau P, et al. *OPA1* mutations induce mitochondrial DNA instability and optic atrophy 'plus' phenotypes. Brain. 2008; 131:338–351. [PubMed: 18158317]

112. Hudson G, et al. Mutation of *OPA1* causes dominant optic atrophy with external ophthalmoplegia, ataxia, deafness and multiple mitochondrial DNA deletions: a novel disorder of mtDNA maintenance. Brain. 2008; 131:329–337. [PubMed: 18065439]

113. Ferraris S, et al. Progressive external ophthalmoplegia and vision and hearing loss in a patient with mutations in *POLG2* and *OPA1*. Arch Neurol. 2008; 65:125–131. [PubMed: 18195150]

114. Alexander C, et al. *OPA1*, encoding a dynamin-related GTPase, is mutated in autosomal dominant optic atrophy linked to chromosome 3q28. Nat Genet. 2000; 26:211–215. [PubMed: 11017080]

115. Delettre C, et al. Nuclear gene *OPA1*, encoding a mitochondrial dynamin-related protein, is mutated in dominant optic atrophy. Nat Genet. 2000; 26:207–210. [PubMed: 11017079]

116. Elachouri G, et al. OPA1 links human mitochondrial genome maintenance to mtDNA replication and distribution. Genome Res. 2011; 12:12–20. [PubMed: 20974897]

117. Agier V, et al. Defective mitochondrial fusion, altered respiratory function, and distorted cristae structure in skin fibroblasts with heterozygous OPA1 mutations. Biochim Biophys Acta. 2012; 1822:1570–1580. [PubMed: 22800932]

118. Lodi R, et al. Defective mitochondrial adenosine triphosphate production in skeletal muscle from patients with dominant optic atrophy due to *OPA1* mutations. Arch Neurol. 2011; 68:67–73. [PubMed: 20837821]

119. Kornblum C, et al. Loss-of-function mutations in *MGME1* impair mtDNA replication and cause multisystemic mitochondrial disease. Nat Genet. 2013; 45:214–219. [PubMed: 23313956]

120. Chinnery PF, et al. Risk of developing a mitochondrial DNA deletion disorder. Lancet. 2004; 364:592–595. [PubMed: 15313359]

121. Emmanuele V, et al. A novel mutation in the mitochondrial DNA cytochrome *b* gene (*MTCYB*) in a patient with MELAS syndrome. J Child Neurol. 2013; 28:236–242. [PubMed: 22638077]

122. Moraes CT, et al. Atypical clinical presentations associated with the MELAS mutation at position 3243 of human mitochondrial DNA. Neuromuscul Disord. 1993; 3:43–50. [PubMed: 8392410]

123. Suomalainen A, et al. FGF-21 as a biomarker for muscle-manifesting mitochondrial respiratory chain deficiencies: a diagnostic study. Lancet Neurol. 2011; 10:806–818. [PubMed: 21820356]

124. Andreu AL, et al. Exercise intolerance due to mutations in the cytochrome *b* gene of mitochondrial DNA. New Engl J Med. 1999; 341:1037–1044. [PubMed: 10502593]

125. Borthwick GM, Johnson MA, Ince PG, Shaw PJ, Turnbull DM. Mitochondrial enzyme activity in amyotrophic lateral sclerosis: implications for the role of mitochondria in neuronal cell death. Ann Neurol. 1999; 46:787–790. [PubMed: 10553999]

126. Borthwick GM, et al. Motor neuron disease in a patient with a mitochondrial tRNA^{Ile} mutation. Ann Neurol. 2006; 59:570–574. [PubMed: 16358336]

127. Sue CM, et al. Differential features of patients with mutations in two COX assembly genes, *SURF-1* and *SCO2*. Ann Neurol. 2000; 47:589–595. [PubMed: 10805329]

128. Ronchi D, et al. Next-generation sequencing discloses *DGUOK* mutations in adult patients with mtDNA multiple deletions. Brain. 2012; 135:3404–3415. [PubMed: 23043144]

129. Claypool SM, Boontheung P, McCafferty JM, Loo JA, Koehler CM. The cardiolipin transacylase, tafazzin, associates with two distinct respiratory components providing insight into Barth syndrome. Mol Biol Cell. 2008; 19:5143–5155. [PubMed: 18799610]

130. Spinazzi M, Casarin A, Pertegato V, Salviati L, Angelini C. Assessment of mitochondrial respiratory chain enzymatic activities on tissues and cultured cells. Nat Protoc. 2012; 7:1235–1246. [PubMed: 22653162]

131. Haller RG, et al. Deficiency of skeletal muscle succinate dehydrogenase and aconitase. J Clin Invest. 1991; 88:1197–1206. [PubMed: 1918374]

132. Hirano KI, Garone C, Quinzii C. CoQ$_{10}$ deficiency and MNGIE: two treatable mitochondrial disorders. Biochim Biophys Acta. 2012; 1820:625–631. [PubMed: 22274133]

133. Glover EI, et al. A randomized trial of coenzyme Q$_{10}$ in mitochondrial disorders. Muscle Nerve. 2010; 42:739–748. [PubMed: 20886510]

134. Carelli V, et al. Idebenone treatment in Leber's hereditary optic neuropathy. Brain. 2011; 134:e188. [PubMed: 21810891]

135. Klopstock T, et al. A randomized placebo-controlled trial of idebenone in Leber's hereditary optic neuropathy. Brain. 2011; 134:2677–2686. [PubMed: 21788663]

136. Sadun AA, et al. Effect of EPI-743 on the clinical course of the mitochondrial disease Leber hereditary optic neuropathy. Arch Neurol. 2012; 69:331–338. [PubMed: 22410442]

137. Enns GM, et al. Initial experience in the treatment of inherited mitochondrial diseases with EPI-743. Mol Genet Metab. 2012; 105:91–102. [PubMed: 22115768]

138. Martinelli D, et al. EPI-743 reverses the progression of the pediatric mitochondrial disease— genetically defined Leigh symdrome. Mol Genet Metab. 2012; 107:383–388. [PubMed: 23010433]

139. Kaufmann P, et al. Dichloroacetate causes toxic neuropathy in MELAS: a randomized, controlled clinical trial. Neurology. 2006; 66:324–330. [PubMed: 16476929]

140. Gilkerson RW, et al. Mitochondrial autophagy in cells with mtDNA mutations results from the synergistic loss of transmembrane potential and mRORC1 inhibition. Hum Mol Genet. 2012; 21:978–990. [PubMed: 22080835]

141. Tanaka M, et al. Gene therapy for mitochondrial disease by delivering restriction endonuclease SmaI into mitochondria. J Biomed Sci. 2002; 9:534–541. [PubMed: 12372991]

142. Scott AB, Alexander DE, Miller JM. Bupivacaine injection of eye muscles to treat strabismus. Br J Ophthalmol. 2007; 91:146–148. [PubMed: 17135337]

143. Twig G, Hyde B, Shirihai OS. Mitochondrial fusion, fission and autophagy as a quality control axis: the bioenergetic view. Biochim Biophys Acta. 2008; 1777:1092–1097. [PubMed: 18519024]

144. Chen B, et al. Mitochondrial fusion is required for mtDNA stability in skeletal muscle and tolerance of mtDNA mutations. Cell. 2010; 141:280–289. [PubMed: 20403324]

145. Wenz T, Diaz F, Spiegelman BM, Moraes CT. Activation of the PPAR/PGC-1α pathway prevents a bioenergetic deficit and effectively improves a mitochondrial myopathy phenotype. Cell Metab. 2008; 8:249–255. [PubMed: 18762025]

146. Viscomi C, et al. *In vivo* correction of COX deficiency by activation of the AMPK/PGC-1α axis. Cell Metab. 2011; 14:80–90. [PubMed: 21723506]

147. Flierl A, Chen YT, Coskun PE, Samulski RJ, Wallace DC. Adeno-associated virus-mediated gene transfer of the heart/muscle adenine nucleotide translocator (ANT) in mouse. Gene Ther. 2005; 12:570–578. [PubMed: 15647764]

148. Di Meo I, et al. Effective AAV-mediated gene therapy in a mouse model of ethylmalonic encephalomyopathy. EMBO Mol Med. 2012; 4:1008–1014. [PubMed: 22903887]

149. Tachibana M, et al. Mitochondrial gene replacement in primate offspring and embryonic stem cells. Nature. 2009; 461:367–372. [PubMed: 19710649]

150. Tachibana M, et al. Towards germline gene therapy of inherited mitochondrial diseases. Nature. 2013; 493:627–631. [PubMed: 23103867]

151. Paull D, et al. Nuclear genome transfer in human oocytes eliminates mitochondrial DNA variants. Nature. 2013; 493:632–637. [PubMed: 23254936]

152. Craven L, et al. Pronuclear transfer in human embryos to prevent transmission of mitochondrial DNA disease. Nature. 2010; 465:82–85. [PubMed: 20393463]

153. Craven L, et al. Mitochondrial DNA disease: new options for prevention. Hum Mol Genet. 2011; 20:R168–R174. [PubMed: 21852248]

154. Sagan Margulis L. On the origin of mitosing cells. J Theroet Biol. 1967; 14:255–274.

155. DiMauro, S.; Schon, EA. Mitochondrial Neurology. Waxman, S., editor. Elsevier; 2007. p. 535-551.

Key points

- Few neurological disorders are as phenotypically heterogeneous and diagnostically challenging as mitochondrial encephalomyopathies

- The clinical heterogeneity of mitochondrial disorders can be explained by both the unique rules of mitochondrial genetics and the dependence of most mitochondrial functions on a wide variety of nuclear genes

- Despite advances in understanding the molecular aetiology of mitochondrial diseases, their pathogenesis is still largely unknown

- Through whole-exome or mito-exome sequencing, novel mutant genes and novel disease mechanisms of mitochondrial disease are being revealed

- Promising areas of investigation for neurological mitochondria-associated disorders include defects in lipid composition of the mitochondrial membrane and defects of the mitochondria-associated membrane

Review criteria

Most articles were selected from the extensive personal bibliographies of the authors. For recent references, up to April 2013, MEDLINE and PubMed were searched using keywords including "mitochondrial disease," "mitochondrial dynamics," "mtDNA" and "whole-exome sequencing". Only articles in English were included.
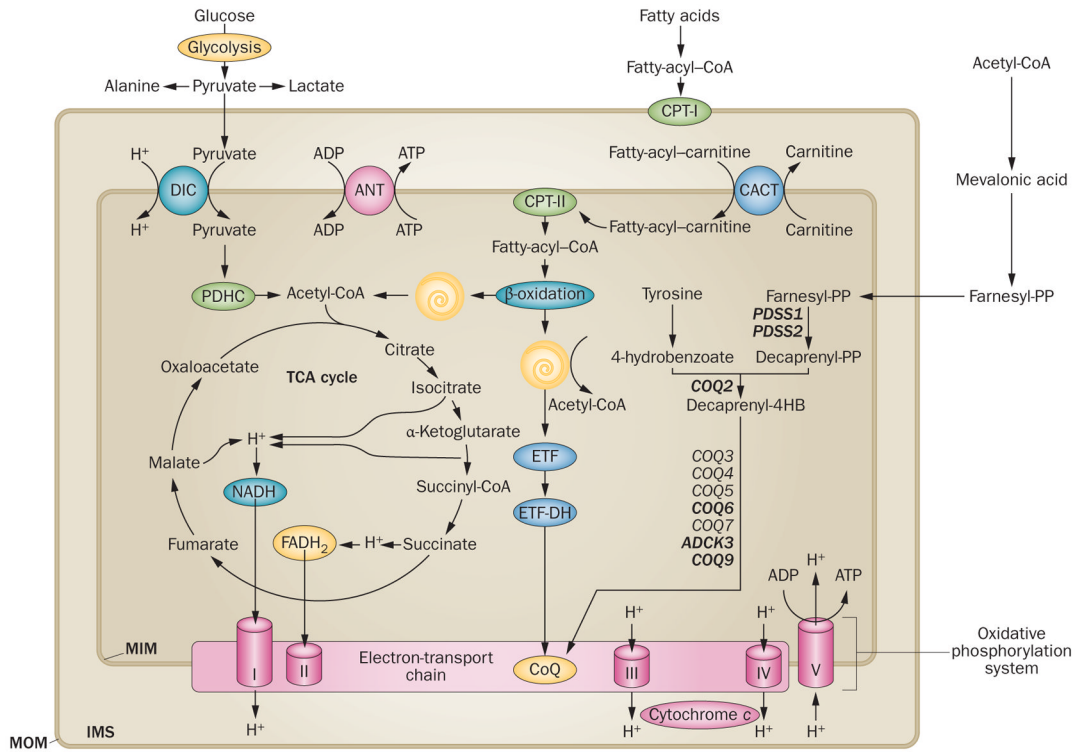
Figure 1.

The mitochondrial respiratory chain. Electrons derived from cellular dehydrogenases in the Krebs cycle and in β-oxidation spirals are passed 'horizontally' along four protein complexes and two small carriers (the electron transport chain) that are embedded in the MIM. The electrons travel from complex I (an NADH dehydrogenase) and complex II (a succinate dehydrogenase) to CoQ_{10} (a small mobile electron carrier also known as ubiquinone), then to complex III (ubiquinone oxidoreductase), cytochrome *c* (another small mobile electron carrier) and complex IV (cytochrome *c* oxidase), ultimately producing water. Concomitant with this horizontal flow of electrons, 'vertical' vectorial transport of dehydrogenase-derived protons from the matrix across the MIM into the intermembrane space takes place. This process creates an electrochemical proton gradient across the MIM that is used to drive complex V (F_0F_1-ATP synthase), a rotary motor that converts ADP to ATP. Conventionally, the five complexes comprise the oxidative phosphorylation system. The biosynthetic pathway of CoQ_{10}, beginning with acetyl-CoA, is shown on the right; mutated biosynthetic genes that cause deficiency are show in bold text. Abbreviations: ANT, adenine nucleotide translocator; CACT, carnitine–primary CoQ_{10} acylcarnitine translocator; CoA, coenzyme A; CoQ_{10}, coenzyme Q_{10}; CPT, carnitine palmitoyltransferase; DIC, dicarboxylate carrier; ETF, electron-transfer flavoprotein; ETF-DH, ETF-dehydrogenase; FAD, flavin adenine dinucleotide; IMS, intermembrane space; MIM, mitochondrial inner membrane; MOM, mitochondrial outer membrane; PDHC, pyruvate dehydrogenase complex; TCA, tricarboxylic acid. Image first printed in *Molecular Neurology*.[155]
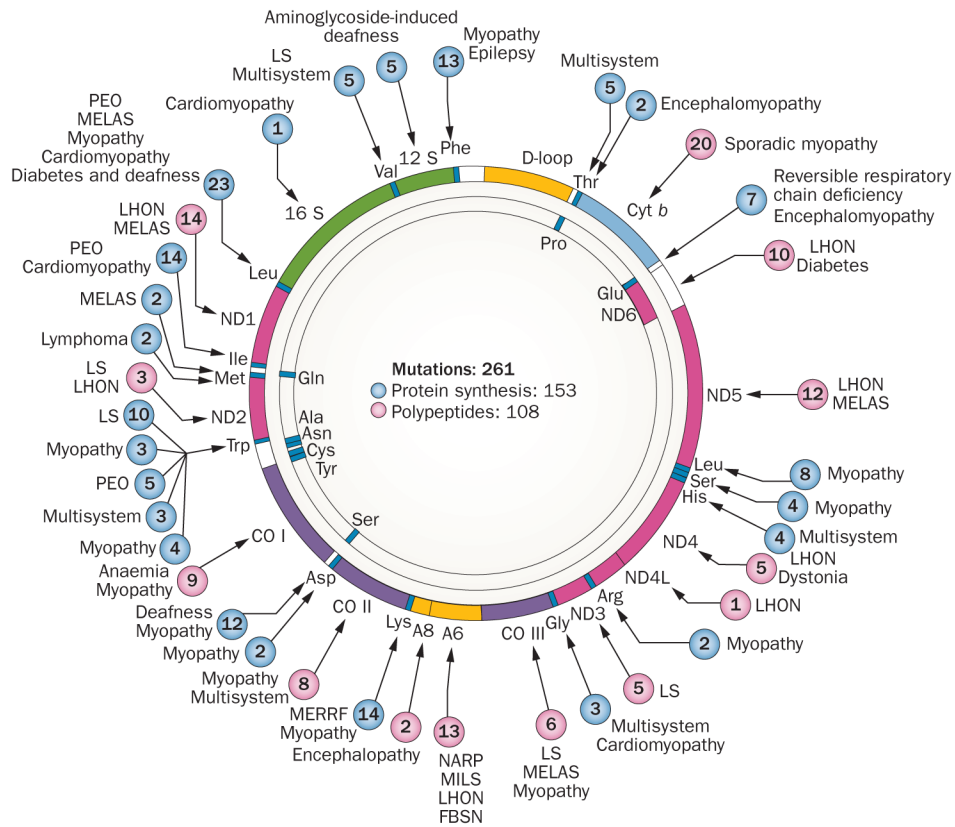
Figure 2.
The mitochondrial morbidity map. Schematic map of the 16,569-bp mtDNA, in which coloured sections represent protein-coding genes: seven subunits of complex I (ND; pink sections); one subunit of complex III (cyt *b*; light blue section); three subunits of cytochrome *c* oxidase (CO; purple sections); two subunits of ATP synthase (A6 and A8; yellow sections): 12 S and 16 S ribosomal RNA (green sections); and 22 transfer RNAs identified by three-letter codes for the corresponding amino acids (blue sections). Diseases due to mutations in genes that impair protein synthesis are indicated as blue circles. Mutated genes that encode respiratory chain proteins are indicated as pink circles. Numbers in circles represent number of mutations reported at the given site. Abbreviations: Cyt *b*, cytochrome *b*; FBSN, familial bilateral striatal necrosis; LHON, Leber hereditary optic neuropathy; LS, Leigh syndrome; MELAS, mitochondrial encephalomyopathy, lactic acidosis, and stroke-like episodes; MERRF, myoclonus epilepsy with ragged-red fibres; MILS, maternally inherited Leigh syndrome; NARP, neuropathy, ataxia and retinitis pigmentosa; ND, NADH-dehydrogenase (complex I); PEO, progressive external ophthalmoplegia.
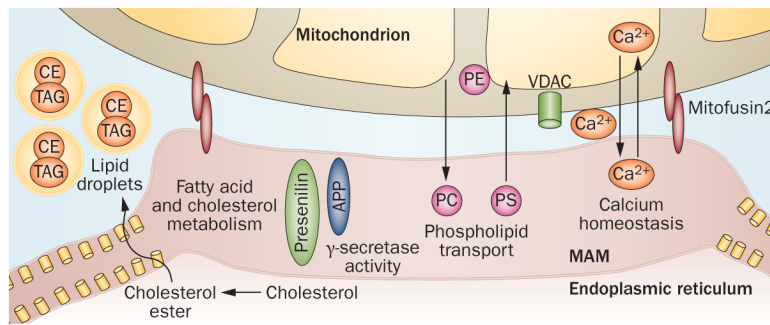
Figure 3.
Structure and function of the MAM. The ER communicates with mitochondria via the MAM, a specialized subregion of the ER with the characteristics of a lipid raft. The MAM is the regulatory site in the cell for phospholipid metabolism, cholesterol ester and fatty acid metabolism, lipid droplet formation, calcium homeostasis, and mitochondrial dynamics. Abbreviations: APP, amyloid precursor protein; CE, cholesteryl ester; ER, endoplasmic reticulum; MAM, mitochondria-associated ER membrane; PC, phosphatidylcholine; PE, phosphatidylethanolamine; PS, phosphatidylserine; TAG, triacylglycerol, VDAC, voltage-dependent anion-selective channel. Original image courtesy of E. Area-Gomez, Columbia University, NY, USA.
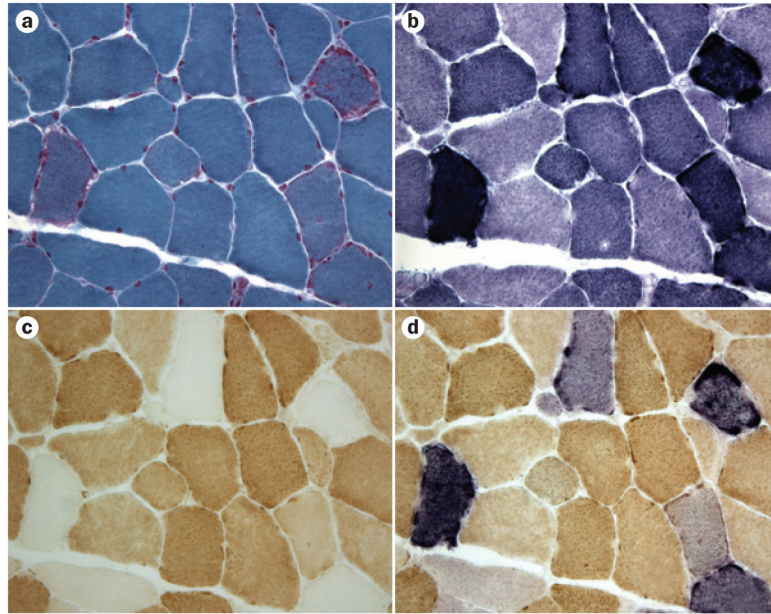
Figure 4.
Muscle biopsy in patients with mitochondrial disease. **a** | In a patient with MERRF (harbouring a mitochondrial DNA point mutation that impairs mitochondrial protein synthesis), two ragged-red fibres are evident with the modified Gomori trichrome stain. **b–d** | Using the SDH stain, the same fibres appear 'ragged blue' (part b) but are COX-negative (part c), and stain blue with the combined COX and SDH stain (COX-deficient fibres stain a lighter blue; part d). Abbreviations: MERRF, myoclonus epilepsy with ragged-red fibres; SDH, succinate dehydrogenase. Image first printed in *Molecular Neurology*.[155]

Table 1

Signs and symptoms of six key mitochondrial diseases

Tissue or factor	Sign or symptom	Δ-mtDNA-associated disease		tRNA-associated disease		ATPase 6-associated disease	
		KSS	**Pearson**	**MERRF**	**MELAS**	**NARP**	**MILS**
CNS	Seizures	–	–	+	+	–	+
	Ataxia	+	–	+	+	+	+/–
	Myoclonus	–	–	+	+/–	–	–
	Psychomotor retardation	–	–	–	–	–	+
	Psychomotor regression	+	–	+/–	–	–	+
	Hemiparesis/hemianopia	–	–	–	+	–	–
	Cortical blindness	–	–	–	+	–	–
	Migraine-like headaches	–	–	–	+	–	–
	Dystonia	–	–	–	+	–	+
PNS	Peripheral neuropathy	+/–	–	+/–	+/–	+	–
Muscle	Weakness	+	–	+	+	+	+
	Ophthalmoplegia	+	+/–	–	+/–	–	–
	Ptosis	+	–	–	+/–	–	–
Eye	Pigmentory retinopathy	+	–	–	–	+	+/–
	Optic atrophy	–	–	–	–	+/–	+/–
	Cataracts	–	–	–	–	–	–
Blood	Sideroblastic anaemia	+/–	+	–	–	–	–
Endocrine	Diabetes mellitus	+/–	–	–	+/–	–	–
	Short stature	+	–	+	+	–	–
	Hypoparathyroidism	+/–	–	–	–	–	–
Heart	Conduction block	+	–	–	+/–	–	–
	Cardiomyopathy	+/–	–	–	+/–	–	+/–
Gastrointestinal	Exocrine pancreatic dysfunction	+/–	+	–	–	–	–
	Intestinal pseudo-obstruction	–	–	–	–	–	–

Tissue or factor	Sign or symptom	Δ-mtDNA-associated disease		tRNA-associated disease		ATPase 6-associated disease	
		KSS	**Pearson**	**MERRF**	**MELAS**	**NARP**	**MILS**
ENT	Sensorineural hearing loss	–	–	+	+	+/–	–
Kidney	Fanconi syndrome	+/–	+/–	–	+/–	–	–
Laboratory testing	Lactic acidosis	+	+	+	+	–	+/–
	Muscle biopsy (ragged-red bres)	+	+/–	+	+	–	–
Inheritance	Maternal	–	+/–	+	+/–	+	+
	Sporadic	+	–	–	–	–	–

Abbreviations: ENT, ear, nose and throat; KSS, Kearns–Sayre syndrome; MELAS, mitochondrial encephalomyopathy, lactic acidosis, and stroke-like episodes; MERRF, myoclonus epilepsy with ragged-red fibres; MILS, maternally inherited Leigh syndrome; NARP, neuropathy, ataxia and retinitis pigmentosa.

—

Table 2

Defects of mtDNA maintenance

Mutated gene	mtDNA depletion	Multiple mtDNA deletions
TK2	Infantile or adult myopathy SMA phenocopy	Adult autosomal recessive PEO
DGUOK	Infantile hepato-cerebral syndrome	Adult myopathy±PEO
PEO1	Hepato-cerebral syndrome Infantile-onset spinocerebellar ataxia	Adult autosomal dominant PEO-plus
SUCLA2	Infantile encephalomyopathy	—
SUCLG1	Infantile encephalomyopathy Methylmalonic aciduria	—
RRM2B	Infantile encephalomyopathy	Adult autosomal dominant or autosomal recessive PEO-plus
MPV17	Infantile hepatocerebral syndrome Navajo neurohepatopathy	Adult autosomal recessive PEO-plus
TYMP	Mitochondrial neurogastrointestinal encephalomyopathy	Mitochondrial neurogastrointestinal encephalomyopathy
POLG	Hepato-cerebral syndrome (Alpers syndrome)	Adult autosomal dominant or autosomal recessive PEO-plus; SANDO; MIRAS
POLG2	—	Adult autosomal dominant PEO
ANT1	—	Adult autosomal dominant PEO-plus
OPA1	—	DOA; PEO-plus
MFN2	—	DOA-plus
GFER	—	Congenital cataract, encephalomyopathy

Abbreviations: DOA, dominant optic atrophy; MIRAS, mitochondrial recessive ataxia syndrome; mtDNA, mitochondrial DNA; PEO, progressive external ophthalmoplegia; SANDO, sensory ataxic neuropathy, dysarthria and ophthalmoparesis; SMA, spinal muscular atrophy.