

Spermatogonial SOHLHI nucleocytoplasmic shuttling associates with initiation of spermatogenesis in the rhesus monkey (*Macaca mulatta*)

Suresh Ramaswamy^{1,2,3}, Bibi S. Razack⁴, Rachel M. Roslund¹, Hitomi Suzuki¹, Gary R. Marshall⁴, Aleksandar Rajkovic^{1,3,5,6}, and Tony M. Plant^{1,2,3,*}

¹Department of Obstetrics, Gynecology and Reproductive Sciences, University of Pittsburgh School of Medicine, Pittsburgh, PA 15261, USA ²Department of Cell Biology and Physiology, University of Pittsburgh School of Medicine, Pittsburgh, PA 15261, USA ³Magee-Womens Research Institute, Pittsburgh, PA 15213, USA ⁴Department of Natural Sciences, Chatham University, Pittsburgh, PA 15232, USA ⁵Department of Pathology, University of Pittsburgh School of Medicine, Pittsburgh, PA 15261, USA ⁶Department of Human Genetics, University of Pittsburgh School of Medicine, Pittsburgh, PA 15261, USA

*Correspondence address. E-mail: planttm@mwri.magee.edu

Submitted on November 25, 2013; resubmitted on November 25, 2013; accepted on December 3, 2013

ABSTRACT: As the spermatogenesis- and oogenesis-specific basic helix-loop-helix 1 (SOHLHI) transcription factor has been shown to be essential for spermatogonial differentiation in mice, we examined the immunoposition of this protein in the testis of the rhesus monkey (*Macaca mulatta*) during puberty, the stage of development when spermatogonial differentiation is initiated in higher primates. Immunopositive SOHLHI cells were observed only on the basement membrane of the seminiferous cords and tubules. Prior to puberty, essentially 100% of SOHLHI-positive spermatogonia co-expressed the glial cell line-derived neurotrophic factor family receptor alpha 1 (GFR α 1), a marker for undifferentiated spermatogonia, and >80% of the immunopositive SOHLHI cells exhibited only cytoplasmic staining of this transcription factor. Nuclear-only SOHLHI was found in <10% of spermatogonia in testes from pre-pubertal animals. Puberty was associated with a dramatic and progressive increase in the percentage of immunopositive SOHLHI cells with nuclear-only staining, and this was associated with (i) a marked reduction in the fraction (~100–20%) of SOHLHI-positive germ cells co-expressing GFR α 1 and (ii) a significant increase in the proportion of SOHLHI-positive spermatogonia that co-expressed the tyrosine kinase receptor (cKIT). Spermatogonia exhibiting nuclear SOHLHI staining were found to be cKIT positive, but not all cKIT-positive spermatogonia exhibited nuclear SOHLHI staining. Taken together, these results suggest that, in the monkey, nuclear location of SOHLHI is closely associated with spermatogonial differentiation.

Key words: spermatogenesis / SOHLHI / spermatogonial differentiation / rhesus monkey

Introduction

In the rodent, the spermatogenesis- and oogenesis-specific basic helix-loop-helix 1 and 2 (SOHLHI and SOHLH2) transcription factors, which are expressed only in the gonads (Ballow *et al.*, 2006), have been shown to be essential for spermatogenesis (Ballow *et al.*, 2006; Hao *et al.*, 2008; Toyoda *et al.*, 2009; Barrios *et al.*, 2012; Suzuki *et al.*, 2012). Mice deficient in either SOHLHI or SOHLH2 are infertile due to a block to spermatogonial differentiation (Ballow *et al.*, 2006; Hao *et al.*, 2008; Toyoda *et al.*, 2009; Suzuki *et al.*, 2012), and mutation of *SOHLHI* in humans is associated with azoospermia (Choi *et al.*, 2010).

In light of the role for these transcription factors in spermatogenesis, we examined the association between immunoposition of SOHLHI and spermatogonial differentiation at the onset of puberty in the rhesus monkey (*Macaca mulatta*), a representative higher primate. The seminiferous cords of the pre-pubertal monkey testis contain only Sertoli cells and undifferentiated Type A spermatogonia (Marshall and Plant, 1996; Ramaswamy *et al.*, 2000; Simorangkir *et al.*, 2005, 2012), and therefore the juvenile stage of primate development provides a stable baseline state for examining the cell biology of spermatogonial differentiation, which in the monkey is initiated by the increase in gonadotrophin secretion that is observed in association with the onset of puberty at ~3.5 years of age (Plant *et al.*, 2005).

In order to relate the pattern of immunoeexpression of SOHLH1 in the peripubertal monkey testis to spermatogonial differentiation, established markers of proliferating undifferentiated spermatogonia and differentiating spermatogonia were simultaneously examined using dual immunofluorescence. For this purpose, the expression of glial cell line-derived neurotrophic factor family receptor alpha I (GFR α 1) and the tyrosine kinase receptor (cKIT) was used as a marker for undifferentiated and differentiating spermatogonia, respectively (Mauduit *et al.*, 1999, Aponte *et al.*, 2005, Hermann *et al.*, 2009, 2010, Gassei *et al.*, 2010). In primates, two types of undifferentiated spermatogonia are generally recognized, namely, type A dark (Ad) and A pale (Ap) (Clermont, 1972; Luetjens *et al.*, 2005; Simorangkir *et al.*, 2005; Amann, 2008; Muciaccia *et al.*, 2013). Ad spermatogonia are characterized by homogenous and dense chromatin as revealed by the nuclear stain, hematoxylin (Simorangkir *et al.*, 2005) and express GFR α 1 (Hermann *et al.*, 2009), while Ap spermatogonia exhibit a granular pattern of chromatin (Simorangkir *et al.*, 2005) and may express GFR α 1 and/or cKIT (Hermann *et al.*, 2009).

Interestingly, we observed that the initiation of spermatogonial differentiation at the time of puberty in the monkey was associated with a translocation of SOHLH1 into the nucleus in association with the upregulation of cKIT. These findings providing the first description of the cellular localization of SOHLH1 in the primate testis are presented and their translational significance is discussed.

Materials and Methods

Animals and testicular tissue

Testicular tissue from 15 male rhesus monkeys (*M. mulatta*) was used. The majority of these animals had been castrated at various ages for earlier studies (Simorangkir *et al.*, 2005, 2012). The monkeys had been maintained under a controlled photoperiod (lights on 07:00–19:00 hours) and an ambient temperature of 21°C. The original experiments were conducted in accordance with NIH Guidelines for the Care and Use of Experimental Animals, and were approved by the University of Pittsburgh Institutional Animal Committee on Use and Care.

Experimental design

At the time of castration, the 15 animals were classified into 5 developmental groups ($n = 3/\text{group}$): mid-juvenile (MJ, 17–19 months of age), late juvenile (LJ, 33–36 months of age), early pubertal (EP, 38–47 months of age), mid-pubertal (MP, 45–51 months of age) and adult (AD, 71–144 months of age). For animals in the LJ, EP and MP groups, testicular development had been tracked by monitoring testicular volume and location (inguinal versus scrotal) and morning (~08:30 hours) and nighttime (~19:00 hours) circulating testosterone (T) concentrations on a weekly basis as reported previously (Simorangkir *et al.*, 2012). The initiation of the onset of puberty in the male rhesus monkey may be recognized by an increase in nighttime circulating T concentrations, which, in our laboratory, typically occurs at ~36 months of age (Plant, 1985). Animals classified as LJ had testicular volume of <5 ml and showed no evidence of increased circulating T concentrations. Animals were considered EP when combined testicular volume reached 5 ml and nighttime T concentration was maintained in excess of 1 ng/ml for several weeks. MP animals were classified by a combined testicular volume of at least 15 ml and maintenance of nighttime T concentrations in excess of 1 ng/ml for >10 weeks. Of the three adults, testicular tissue was obtained

from two animals that had been used in an earlier study by our laboratory (Ramaswamy *et al.*, 2007) or provided from one monkey by Dr Kyle Orwig, Magee-Womens Research Institute.

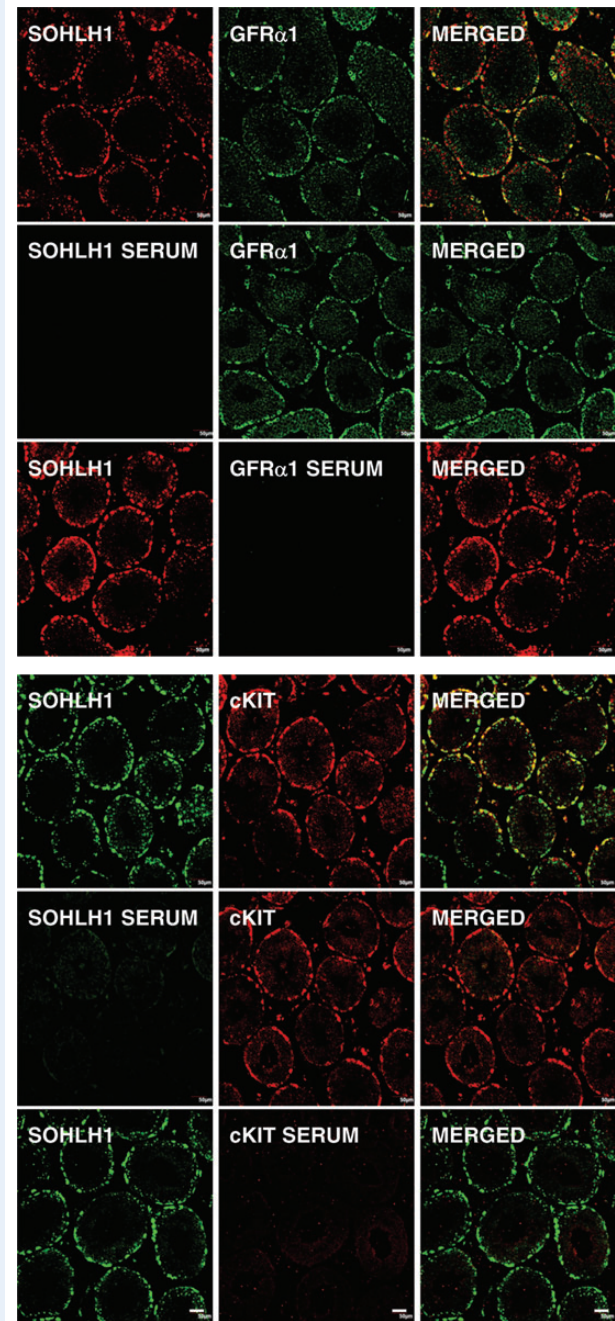

Figure 1 Control patterns of immunostaining observed during dual immunofluorescence for SOHLH1 and GFR α 1 (top 9 panels) and SOHLH1 and cKIT (bottom 9 panels) revealed in confocal projections (20 \times ; 1 μ m optical sections). The top triplet of projections in each set of panels show the single label for each of the ligands and the merged image on the right-hand side. In the middle triplets of projections, the SOHLH1 primary antibody has been substituted with pre-immune sera and in the lower triplets, the primary antibody for GFR α 1 or cKIT was replaced with normal mouse IgG-1 fraction or normal rabbit serum, respectively. Scale bar, 50 μ m.

Processing of testicular tissue for immunohistochemistry

In all cases, a fragment of testis that had been fixed in 10% neutral buffered formalin or 4% paraformaldehyde and paraffin-embedded was cut at 5 μm thickness and used for dual fluorescence immunohistochemical staining for SOHLHI-GFR α 1 or SOHLHI-cKIT.



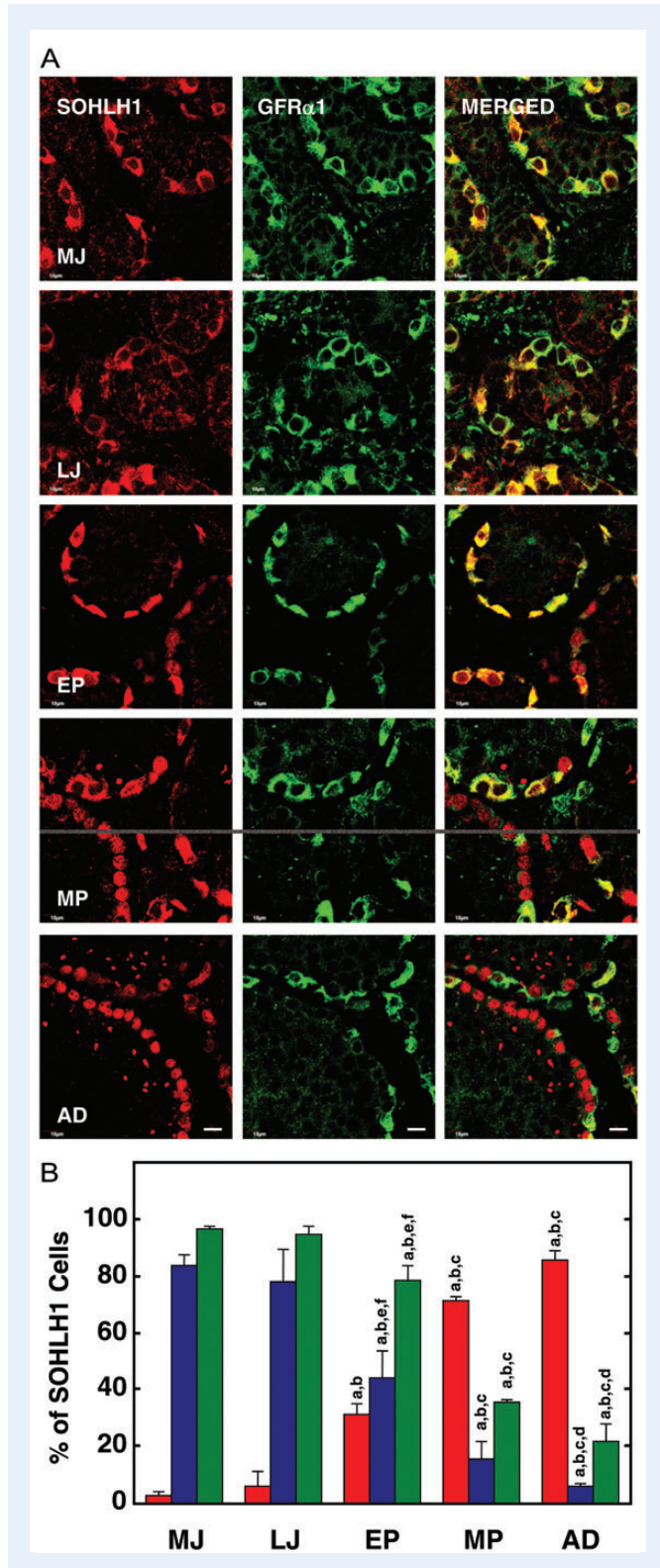

Immunohistochemistry

Testis sections (5 μm thick) were de-paraffinized in xylenes and rehydrated through a series of decreasing concentrations of ethyl alcohol and washed in PBS (0.1 M, pH 7.2). The sections were then subjected to antigen retrieval for 1 h at 97.5°C in ethylenediaminetetraacetic acid buffer (1 mM EDTA solution, pH 8.0, with 0.05% Tween-20), allowed to cool at room temperature for 30 min and washed in PBST buffer (PBS with 0.1% Tween-20, pH 7.2). This was followed by incubations in blocking buffer (PBS with 5–10% normal donkey serum, 3% BSA and 1% Triton X-100) for 30 min at room temperature in a humidified box and then in a cocktail of primary antibodies as follows: For SOHLHI-GFR α 1 combination, the primary antibody cocktail consisted of anti-SOHLHI guinea pig polyclonal antibody (1:250) generated against macaque SOHLHI amino acids 126–300, using the pET-23 system (Novagen, Merck KGaA, Darmstadt, Germany) and immunoaffinity purified over Affi-Gel 10 (Bio-Rad Laboratories, Inc., Hercules CA, USA) and a mouse monoclonal against recombinant human GFR α 1 (1:200; R&D Systems, Inc., Minneapolis, MN, USA). For the SOHLHI-cKIT combination, the cocktail of primary antibodies consisted of the SOHLHI antibody noted above and a rabbit polyclonal against human cKIT (1:400; DAKO North America, Inc., Carpinteria, CA, USA). The sections were incubated in the respective primary antibody combinations overnight at 4°C in a humidified box. Sections were then rinsed in PBST, incubated in a mixture of secondary fluorescent antibodies (1:200) as follows: for the detection of SOHLHI-GFR α 1 signals, a combination of Cy3-conjugated AffiniPure donkey anti-guinea pig IgG (Jackson ImmunoResearch Laboratories, Inc., West Grove, PA, USA) and Alexa Fluor 488 donkey anti-mouse IgG (Invitrogen Corporation, Carlsbad, CA, USA), respectively, was used. For the detection of SOHLHI-cKIT signals, a combination of Alexa Fluor 488-conjugated AffiniPure donkey anti-guinea pig IgG (Jackson ImmunoResearch Laboratories, Inc.) and Cy3-conjugated AffiniPure donkey anti-rabbit IgG (Jackson ImmunoResearch Laboratories, Inc.) was used. Sections were incubated in these secondary antibody combinations for 45 min at room temperature in the dark in a humidified box. Finally, sections were washed in PBST, briefly cleared in xylenes and cover slipped with Fluoromount-G mounting medium (Southern Biotech, Birmingham, AL, USA).

For controls, testis sections from an adult monkey were processed for the double immunofluorescence procedures described above, but with selective substitution of the primary antibodies for pre-immune serum (SOHLHI), normal rabbit serum (cKIT) or a normal mouse IgG-I fraction (GFR α 1) (Fig. 1).

Figure 2 (A) Confocal projections (100 \times ; 1 μm optical sections) illustrating the distribution of SOHLHI (left-hand panels) and GFR α 1 (middle panels) immunostaining in 5 μm sections of testis from a MJ, LJ, EP, MP and AD rhesus monkey. The merged image of the two signals is shown in the right-hand panel. Note the predominantly cytoplasmic staining for SOHLHI in the juvenile testis and that it is co-localized with that for GFR α 1. With the initiation of puberty, SOHLHI begins to exhibit a nuclear location which is exemplified in the adult. Scale bar, 10 μm . (B) The percentage (mean \pm SEM) of immunopositive SOHLHI spermatogonia exhibiting nuclear-only staining (red bars), cytoplasmic-only staining (blue bars) and co-expressing GFR α 1 (green bars) in testes from MJ, LJ, EP, MP and AD rhesus monkeys. Note the progressive and dramatic increase in nuclear location of SOHLHI that is initiated with the onset of puberty and is associated with a reduction in GFR α 1 staining. $n = 3$ for each developmental group. Letters on top of the bars denote significant differences from MJ (a), LJ (b), EP (c), MP (d and e) and AD (f).

Confocal imaging of dual fluorescence was performed as described previously (Ramaswamy *et al.*, 2008), using an Olympus FV1000 confocal microscope equipped with a four-laser system with transmitted light, differential interference contrast and complete integrated image analysis software system (Olympus America, Inc., Melville, NY). Optical images along the z-axis were collected at 1- μm intervals. Composite digital images were then converted to TIFF format and imported into Adobe Photoshop (Adobe Photoshop CS5 Extended, Version 12.1x64; Adobe Systems, Inc., San Jose, CA, USA) for presentation.

Enumeration of SOHLHI-GFR α I and SOHLHI-cKIT cells

SOHLHI-positive spermatogonia, residing on the basement membrane of the seminiferous cord/tubule, were counted for each animal. They were classified, based on the intracellular location of SOHLHI staining, as cytoplasmic-only and nuclear-only types. During this counting, dual SOHLHI-GFR α I and SOHLHI-cKIT stained spermatogonia were also enumerated. The total number of SOHLHI-positive spermatogonia counted in each group ranged from 494 to 500 (MJ), 457 to 505 (LJ), 499 to 550 (EP), 490 to 600 (MP) and 498 to 510 (AD) for the SOHLHI-GFR α I combination. For the SOHLHI-cKIT combination, these numbers were 253–257 (MJ), 252–261 (LJ), 250–255 (EP), 258–262 (MP) and 246–261 (AD). In both cases, the respective total number of SOHLHI cells was considered 100% and the percent of each type, i.e. cytoplasmic-only and nuclear-only and SOHLHI-GFR α I or SOHLHI-cKIT dual positive, was then calculated. Finally, the mean and SEM of each type were calculated for each group and data presented as histogram.

Statistical analysis

All numerical data are presented as mean \pm SEM. Categories of SOHLHI-positive cells were expressed as percentages of the total population of SOHLHI cells for a given stage of development, and the significance of differences between categories across development was determined using one-way ANOVA, followed by the Neuman–Keuls multiple comparison test (Prism 5, GraphPad Software, Inc., La Jolla, CA, USA). Significance was assigned at $P \leq 0.05$.

Results

SOHLHI and GFR α I expression in spermatogonia during peripubertal development

In the testes of MJ and LJ groups, all germ cells appeared to be immunopositive for SOHLHI, and the transcription factor was predominantly located in the cytoplasm of spermatogonia (Fig. 2A). With the onset of puberty (EP group), a significant population of spermatogonia displayed SOHLHI immunostaining in the nucleus, while those with cytoplasmic staining decreased significantly (Fig. 2A). A further increase in nuclear SOHLHI in association with a decrease in cytoplasmic staining for this transcription factor was apparent in spermatogonia in the MP and AD groups (Fig. 2A). In contrast, GFR α I staining was exclusively localized in the cytoplasm of spermatogonia at all stages of development, and coincident with the reduction in cytoplasmic SOHLHI staining with the progression of puberty, dual SOHLHI-GFR α I staining of spermatogonia also declined (Fig. 2A). In the AD, <25% of nuclear-only SOHLHI-positive spermatogonia co-stained with GFR α I.

The percentages of SOHLHI-positive germ cells exhibiting (i) nuclear SOHLHI staining only, (ii) cytoplasmic SOHLHI staining only and (iii) co-staining with GFR α I are shown in Fig. 2B.

Representative high-power confocal profiles of the intracellular patterns of SOHLHI and GFR α I immunostaining in spermatogonia are shown in Fig. 3.

SOHLHI and cKIT expression in spermatogonia during peripubertal development

The same developmental shift in the intracellular location of SOHLHI immunostaining of spermatogonia described above was also evident in this dual immunofluorescence analysis (Fig. 4A). cKIT immunostaining of germ cells, on the other hand, was absent in testes of the MJ group, and only very weak staining for this marker of differentiation was observed in an occasional spermatogonia in the LJ group (Fig. 4A). A dramatic increase in cKIT-labeled spermatogonia, however, was evident with the onset of puberty (EP group), and further increases were

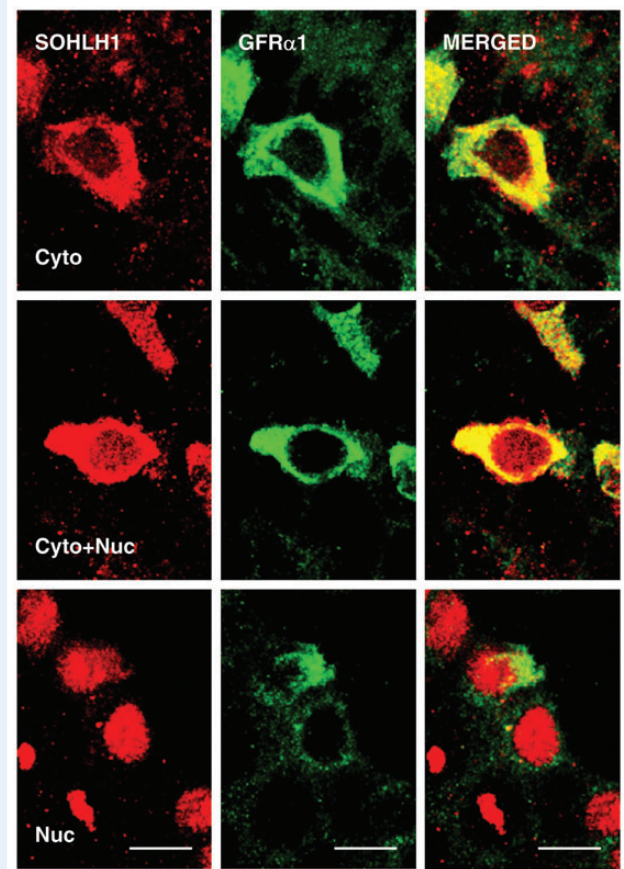

Figure 3 High-power confocal projections of dual immunofluorescence labeling of SOHLHI (left hand panels) and GFR α I (middle panels) in 5 μm sections of monkey testis. The right-hand panels show the merged signal. Three patterns of SOHLHI staining of spermatogonia staining were observed: cytoplasmic-only (top panels), cytoplasmic and nuclear (middle panels) and nuclear-only (lower panels). Scale bar, 10 μm .

noted in the MP and AD groups (Fig. 4A). In all cases, cKIT staining was exclusively cytoplasmic (Fig. 4A). Moreover, co-localization of SOHLHI and cKIT immunostaining in spermatogonia began to appear during EP, continued to increase during MP and remained elevated in the AD stage (Fig. 4A). The enumeration of the foregoing observations is

presented in Fig. 4B, and confocal profiles of intracellular patterns of SOHLHI and cKIT immunostaining in spermatogonia are shown in Fig. 5.

Interestingly, nuclear SOHLHI staining of spermatogonia was not always associated with cKIT expression in the cytoplasm, and in the developmental comparison this was particularly noticeable in the MP group (Fig. 4A, arrow). Further examination of seminiferous tubules in AD testes dual labeled for SOHLHI and cKIT confirmed both cKIT protein-containing spermatogonia with or without nuclear SOHLHI (Fig. 6, Tubules b and Tubule d, respectively). In the latter case, 'chains' of spermatogonia with cKIT-only staining were observed (Fig. 6, Tubule d). Two additional patterns of SOHLHI and cKIT immunostaining were found in AD seminiferous tubules. In the first of these, several nuclear/cytoplasmic SOHLHI-positive spermatogonia were observed with an occasional cKIT-positive cell (Fig. 6, Tubules a) and in the second, spermatogonia with cytoplasm labeled with one, but not both, of the proteins were observed (Fig. 6, Tubules c).

Discussion

Studies on SOHLHI are very limited, and to date none have examined the primate testis (neither monkey nor human). Here, we report on the cellular location of this transcription factor at the time spermatogonial differentiation is spontaneously initiated in the rhesus monkey, i.e. at the time of puberty. As in boys, puberty in the male monkey is delayed for several years after birth and unfolds over a protracted period of time (Plant and Witchel, 2006). This developmental time frame is vastly different from the rodent where spermatogonial differentiation is initiated a few days after birth (de Rooij and Russell, 2000), questioning whether rats and mice provide the best models to fully recapitulate the developmental biology of the human testis during the critical developmental phase of puberty. Moreover, the tissue set we have generated from normal monkeys throughout puberty extends over a period of 24 months or more from the LJ stage until the MP stage. In our view, it is unlikely that such a repository of normal tissue from animals in which the endocrine status was documented (Simorangkir et al., 2012) will ever be generated again, and the possibility of systematically collecting such normal tissue from boys is simply out of the question.

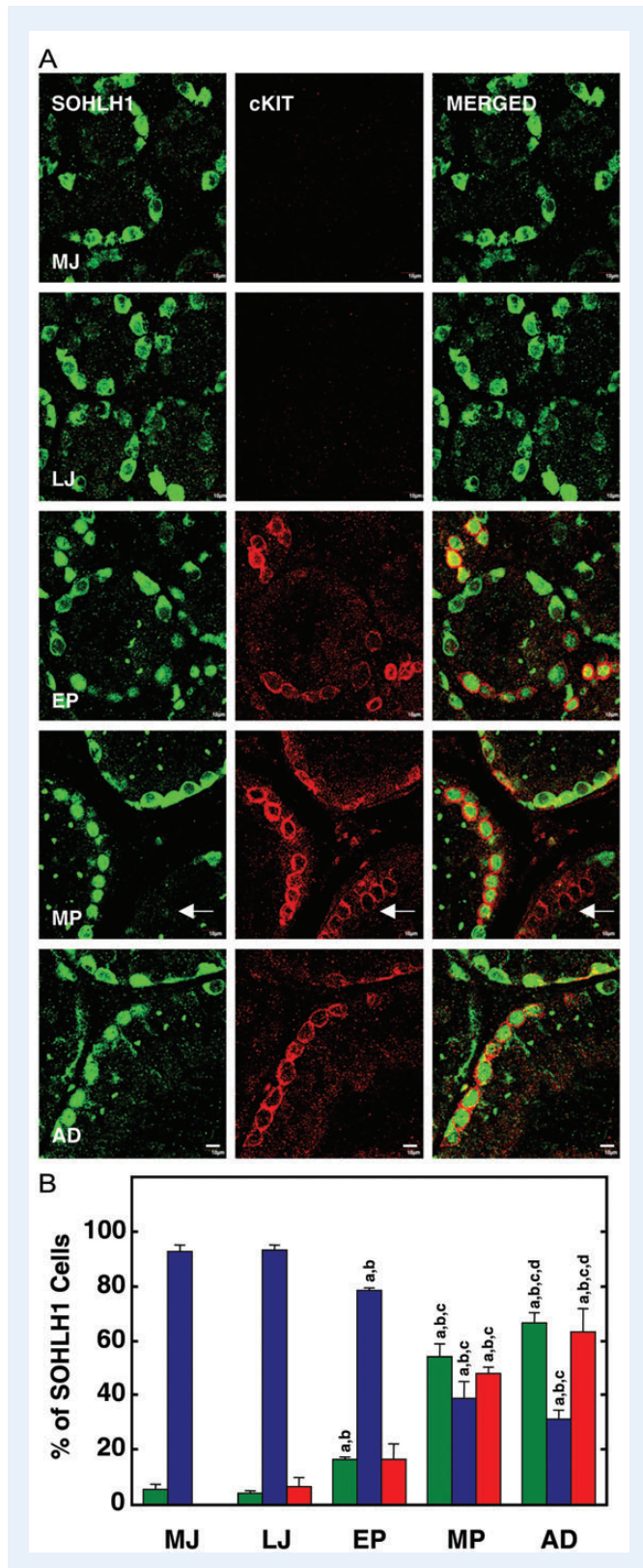

Figure 4 (A) Confocal projections (100×; 1 μm optical sections) illustrating the distribution of SOHLHI (left hand panels) and cKIT (middle panels) immunostaining in 5 μm sections of testes from MJ, LJ, EP, MP and AD rhesus monkey. The merged image of the two signals is shown in the right-hand panel. Note again the predominantly cytoplasmic staining for SOHLHI in the juvenile testis and the absence of cKIT staining in these groups. With the initiation of puberty, SOHLHI begins to exhibit a nuclear location in association with the appearance of cKIT immunostaining. Arrows in the MP group indicate a chain of cKIT-only spermatogonia. Scale bar, 10 μm. (B) The percentage of immunopositive SOHLHI spermatogonia exhibiting nuclear-only staining (green bars), cytoplasmic-only staining (blue bars) and co-expressing cKIT (red bars) in testes from MJ, LJ, EP, MP and AD rhesus monkeys. Note again the progressive and dramatic increase in nuclear location of SOHLHI that is initiated with the onset of puberty and is associated with an increase in cKIT staining. $n = 3$ for each developmental group. Letters on top of the bars denote significant differences from MJ (a), LJ (b), EP (c) and MP (d).

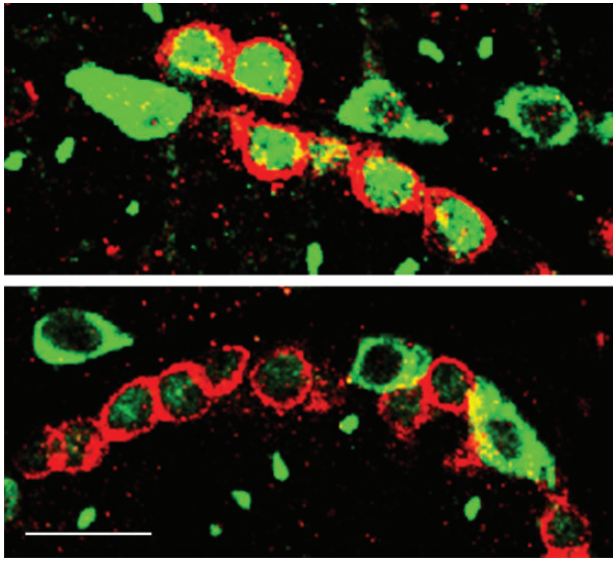

Figure 5 Confocal profiles of intracellular patterns of SOHLH1 (green) and cKIT (red) immunostaining in spermatogonia from an AD (top panel) and a MP (bottom panel) monkey. Note that cKIT-positive spermatogonia may or may not co-express nuclear SOHLH1 immunostaining. Scale bar, 20 μm .

This study of the rhesus monkey is the first to examine the expression of SOHLH1 in germ cells in the primate testis. At all stages of post-natal development from the MJ (monkeys between 17 and 19 months of age) through the peripubertal phase (animals between 33 and 51 months of age) and in adults, immunopositive SOHLH1 cells were observed on the basement membrane of the seminiferous cords and tubules. Prior to puberty, which in the rhesus monkey is typically initiated at around 3 years of age (Plant, 1985), spermatogonia are the only germ cells present in the testis, and these are almost exclusively undifferentiated (Marshall and Plant, 1996; Ramaswamy *et al.*, 2000; Simorangkir *et al.*, 2005, 2012). The latter view is consistent with the finding in the present study that nearly 100% of SOHLH1-immunopositive spermatogonia at these stages of juvenile development co-expressed GFR α 1, a marker for undifferentiated spermatogonia in primates (Hermann *et al.*, 2009; Gassei *et al.*, 2010; Simorangkir *et al.*, 2012), as in rodents (Hermann *et al.*, 2010). Two major types of undifferentiated spermatogonia have been described in primates (type Ad and Ap) (see Luetjens *et al.*, 2005) and, in the rhesus monkey, these are present in approximately equal numbers in the testis at all stages of post-natal development (Marshall and Plant, 1996, Simorangkir *et al.*, 2005). Since all germ cells in the testis of MJ and LJ animals appeared to be SOHLH1 positive, it may be concluded that both Ad and Ap spermatogonia express this transcription factor.

In two independent analyses, >80% of the immunopositive SOHLH1 cells in the two juvenile groups (MJ and LJ) exhibited only cytoplasmic staining, which produced an unambiguous signal resulting in a characteristic

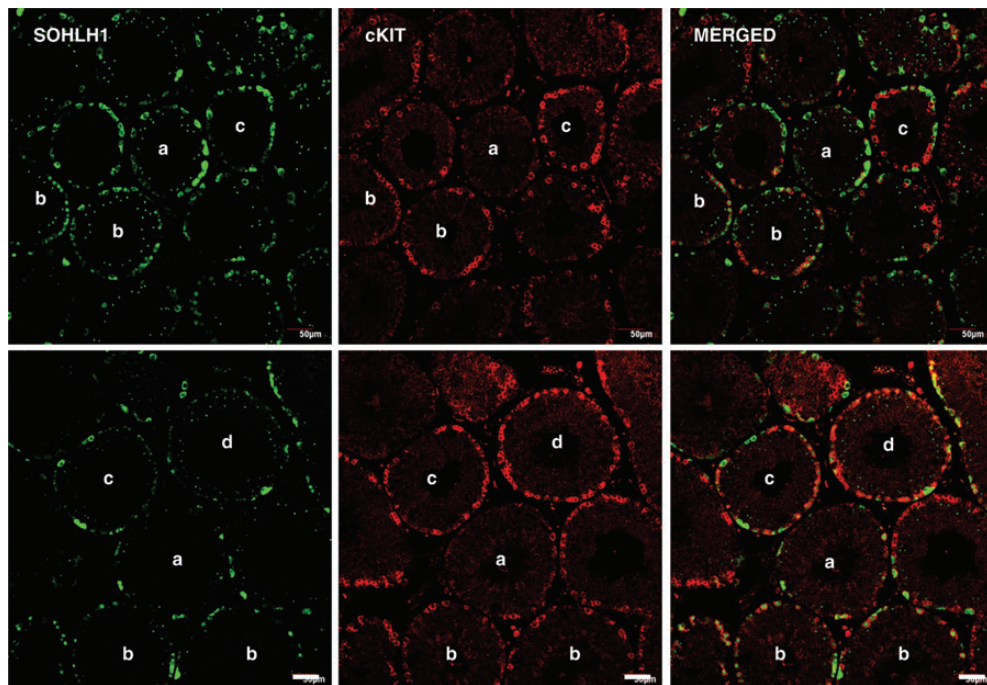

Figure 6 Confocal projections (20 \times ; 1 μm optical sections) illustrating the variations in the association of SOHLH1 (left-hand panels) and cKIT (middle panels) staining in 5 μm sections of testis from two AD rhesus monkeys. The merged image of the two signals is shown in the right-hand panel. Note cytoplasmic SOHLH1-positive but cKIT-negative staining (Tubules a), dual nuclear SOHLH1 cytoplasmic cKIT staining (Tubules b), cytoplasmic SOHLH1 or cKIT staining (Tubules c) and cKIT-only staining (Tubule d) patterns. Scale bar, 50 μm .

doughnut-like appearance of spermatogonia at these pre-pubertal stages of development. Nuclear-only SOHLH1 staining was found in <10% of spermatogonia in testes from juvenile animals. The initiation of puberty in the monkey, which as in other primates is triggered by an increase of gonadotrophin secretion after a protracted period of hypogonadotropism since infancy (Plant and Witchel, 2006), was associated with a dramatic and progressive increase in the percentage of immunopositive SOHLH1 cells with nuclear-only staining for the protein, and in the adult ~75% of SOHLH1-positive spermatogonia exhibited only nuclear staining (Figs 2B and 4B). The increase in nuclear SOHLH1 with the progression of puberty was associated with a dramatic reduction in the fraction (~100–20%) of SOHLH1-positive germ cells which co-expressed GFR α 1, suggesting that nuclear location of the transcription factor was associated with spermatogonial differentiation in the monkey, as in the mouse (Suzuki et al., 2012). This view is consistent with the finding that the pubertal increase in nuclear SOHLH1 staining was directly correlated with a significant increase in the proportion of SOHLH1-positive spermatogonia that co-expressed cKIT. The progressive and inverse changes in immunostaining for GFR α 1 and cKIT during puberty have been previously reported for the animals used in this study (Simorangkir et al., 2012).

SOHLH1 is primarily cytoplasmic in the embryonic mouse gonad and post-natal Day 4 testis, prior to initiation of spermatogonial differentiation (Ballow et al., 2006). In the adult mouse, SOHLH1 localization was nuclear, and SOHLH1-positive spermatogonia were invariably GFR α 1 negative (Suzuki et al., 2012), and this observation would seem to be consistent with the present finding that, in the adult monkey, nuclear-only staining for SOHLH1 was seldom found in association with GFR α 1 expression.

In the 7-day-old mouse, SOHLH1 was found to be expressed in both undifferentiated (cKIT⁻) and differentiating (cKIT⁺) fractions of germ cells separated by magnetic-activated cell sorting (Barrios et al., 2012), and this was shown to also be the case in the adult mouse, as demonstrated by Suzuki et al. (2012) using immunohistochemistry. In the latter study, SOHLH1 was expressed in less primitive generations of undifferentiated spermatogonia (presumably Aal) and preceded the expression of cKIT, which was first observed at stages VI–VII of the seminiferous epithelial cycle (stages that precede the transformation of undifferentiated spermatogonia (Aal) to the first generation of differentiating spermatogonia (A1) (Ahmed and de Rooij, 2009; Plant, 2010). SOHLH1 expression was maintained in cKIT-positive spermatogonia (differentiating) until stages IV–VI, which coincides with the appearance of the most mature premeiotic cells (intermediate and B spermatogonia) (Suzuki et al., 2012).

In the adult monkey, four generations of differentiating spermatogonia are recognized (B1, B2, B3 and B4) (Clermont, 1972; Ehmcke et al., 2005; Marshall et al., 2005; Simorangkir et al., 2009), and in the adult, 'chains' of spermatogonia exhibiting intense nuclear SOHLH1 staining were found to be either cKIT positive or cKIT negative. Similarly, cKIT-positive spermatogonia did not always exhibit nuclear SOHLH1 staining. Based on the mouse studies, it is likely that SOHLH1⁺/cKIT⁻ cells represent a less differentiated subset of spermatogonia, while SOHLH1⁻/cKIT⁺ cells represent a more differentiated subset. These results underline the need for a systematic study of the expression of SOHLH1 and cKIT with respect to the 12 stages of the seminiferous epithelial cycle of the monkey (Clermont, 1972) in order to gain a more precise insight into the role that SOHLH1 plays in the lineage of differentiating spermatogonia.

Interestingly, nucleocytoplasmic shuttling of another basic helix-loop-helix transcription factor (transcription factor E3) has been recently

implicated in the regulation of differentiation in embryonic stem cells (see Tsuneyoshi and Dunn, 2013). Although the genes that are targeted following import of SOHLH1 into the nucleus of spermatogonia in the monkey testis remain to be studied, it is anticipated that they will likely be the same as those established from studies of transgenic mice (Ballow et al., 2006; Barrios et al., 2012; Suzuki et al., 2012), where SOHLH1 directly repressed the expression of GFR α 1 while up-regulating that of cKIT.

In summary, we have shown that SOHLH1 is expressed exclusively in pre-meiotic germ cells of the primate testis, and that at the time of puberty when spermatogonial differentiation is initiated, there is a major redistribution of the intracellular localization of this transcription factor. Before puberty when type A undifferentiated spermatogonia are the only germ cells present in the monkey testis, SOHLH1 is located predominantly in the cytoplasm. With the initiation of spermatogonial differentiation at the onset of puberty and the appearance of differentiating B spermatogonia, nuclear location of SOHLH1 becomes apparent and this increases as puberty progresses. In the adult testis, ~75% of SOHLH1-positive spermatogonia exhibit only nuclear staining for the transcription factor. This finding suggests that, in the monkey, as in the mouse, SOHLH1 (and presumable SOHLH2—not studied) plays a role in regulating spermatogonial differentiation.

Acknowledgements

We thank Dr. Robert B. Gibbs, Department of Pharmaceutical Sciences, University of Pittsburgh School of Pharmacy for the use of the Institution's Confocal Microscopy Facility and Dr. Kyle E. Orwig, Department of Obstetrics, Gynecology and Reproductive Sciences for the donation of tissue. Seyed Nourashrafeddin and Carolyn Phalin assisted with the immunofluorescence analyses.

Authors' roles

S.R.; contributed to the design of the study, supervised the immunofluorescence procedures, analysed data, prepared figures and wrote the manuscript with T.M.P.: B.S.R. and R.M.R.; performed the dual immunofluorescence: H.S.; generated the antibody to SOHLH1 and contributed conceptually; G.R.M., mentored B.S.R. and together contributed conceptually; A.R.; contributed to the design of the study, evaluation of data and to writing of the manuscript, T.M.P., led the design of the study and the writing of the manuscript, supervised analysis of data and preparation of figures.

Funding

This work was supported by National Institutes of Health (U54HD08610, R01HD013254 and R01HD072189 to T.M.P. and HD044858 to A.R.).

Conflict of interest

None declared.

References

Ahmed EA, de Rooij DG. Staging of mouse seminiferous tubule cross-sections. *Methods Mol Biol* 2009;**558**:263–277.

- Amann RP. The cycle of the seminiferous epithelium in humans: a need to revisit? *J Androl* 2008;**29**:469–487.
- Aponte PM, van Bragt MPA, de Rooij DG, van Pelt AMM. Spermatogonial stem cells: characteristics and experimental possibilities. *APMIS* 2005; **113**:727–742.
- Ballow D, Meistrich ML, Matzuk MM, Rajkovic A. Sohlh1 is essential for spermatogonial differentiation. *Dev Biol* 2006;**294**:161–167.
- Barrios F, Filippini D, Campolo F, Gori M, Bramucci F, Pellegrini M, Ottolenghi S, Rossi P, Jannini EA, Dolci S. SOHLHI and SOHLH2 control Kit expression during postnatal male germ cell development. *J Cell Sci* 2012; **125**:1455–1464.
- Choi Y, Jeon S, Choi M, Lee MH, Park M, Lee DR, Jun KY, Kwon Y, Lee OH, Song SH et al. Mutations in SOHLHI gene associate with nonobstructive azoospermia. *Hum Mutat* 2010;**31**:788–793.
- Clermont Y. Kinetics of spermatogenesis in mammals: seminiferous epithelium cycle and spermatogonial renewal. *Physiol Rev* 1972;**52**:198–236.
- De Rooij DG, Russell LD. All you wanted to know about spermatogonia but were afraid to ask. *J Androl* 2000;**21**:776–798.
- Ehmcke J, Luetjens CM, Schlatt S. Clonal organization of proliferating spermatogonial cells in adult males of two species of non-human primates, *Macaca mulatta* and *Callithrix jacchus*. *Biol Reprod* 2005;**72**:293–300.
- Gassei K, Ehmcke J, Dhir R, Schlatt S. Magnetic activated cell sorting allows isolation of spermatogonia from adult primate testes and reveals distinct GFRa1-positive subpopulation in men. *J Med Primatol* 2010;**39**:83–91.
- Hao J, Yamamoto M, Richardson TE, Chapman KM, Denard BS, Hammer RE, Zhao GQ, Hamra FK. Sohlh2 knockout mice are male-sterile because of degeneration of differentiating type A spermatogonia. *Stem Cells* 2008; **26**:1587–1597.
- Hermann BP, Sukhwani M, Simorangkir DR, Chu T, Plant TM, Orwig KE. Molecular dissection of the male germ cell lineage identifies putative spermatogonial stem cells in rhesus macaques. *Hum Reprod* 2009; **24**:1704–1716.
- Hermann BP, Sukhwani M, Hansel MC, Orwig KE. Spermatogonial stem cells in higher primates: are there differences from those in rodents? *Reproduction* 2010;**139**:479–493.
- Luetjens CM, Weinbauer GF, Wistuba J. Primate spermatogenesis: new insights into comparative testicular organization, spermatogenic efficiency and endocrine control. *Biol Rev* 2005;**80**:475–488.
- Marshall GR, Plant TM. Puberty occurring either spontaneously or induced precociously in rhesus monkey (*Macaca mulatta*) is associated with a marked proliferation of Sertoli cells. *Biol Reprod* 1996;**54**:1192–1199.
- Marshall GR, Ramaswamy S, Plant TM. Gonadotropin-independent proliferation of the pale type A spermatogonia in the adult rhesus monkey (*Macaca mulatta*). *Biol Reprod* 2005;**73**:222–229.
- Mauduit C, Hamamah S, Benahmed M. Stem cell factor/c-kit system in spermatogenesis. *Hum Reprod Update* 1999;**5**:535–545.
- Muciaccia B, Boitani C, Berloco P, Nudo F, Spadetta G, Stefanini M, de Rooij DG, Vicini E. Novel stage classification of human spermatogenesis based on acrosome development. *Biol Repro* 2013. doi:10.1095/biolreprod.113.111682.
- Plant TM. A study of the role of the postnatal testes in determining the ontogeny of gonadotropin secretion in the male rhesus monkey (*Macaca mulatta*). *Endocrinology* 1985;**116**:1341–1350.
- Plant TM. Undifferentiated primate spermatogonia and their endocrine control. *Trends Endocrinol and Metab* 2010;**21**:488–495.
- Plant TM, Witchel SF. Puberty in non-human primates and humans. In: Challis JRG, de Kretser DM, Neill JD, Pfaff DW, Plant TM, Richards JS, Wasserman PM (eds). *Knobil and Neill's Physiology of Reproduction*. San Diego, CA, USA: Elsevier, 2006, 2177–2230.
- Plant TM, Ramaswamy S, Simorangkir DR, Marshall GR. Postnatal and pubertal development of the rhesus monkey (*Macaca mulatta*) testis. *Ann NY Acad Sci* 2005;**1061**:149–162.
- Ramaswamy S, Plant TM, Marshall GR. Pulsatile stimulation with recombinant single chain human luteinizing hormone elicits precocious Sertoli cell proliferation in the juvenile male rhesus monkey (*Macaca mulatta*). *Biol Reprod* 2000;**63**:82–88.
- Ramaswamy S, Seminara SB, Pohl CR, DiPietro MJ, Crowley WF Jr., Plant TM. Effect of continuous intravenous administration of human metastatin 45-54 on the neuroendocrine activity of the hypothalamic-pituitary-testicular axis in the adult male rhesus monkey (*Macaca mulatta*). *Endocrinology* 2007;**148**:3364–3370.
- Ramaswamy S, Guerriero KA, Gibbs RB, Plant TM. Structural interactions between kisspeptin and GnRH neurons in the mediobasal hypothalamus of the male rhesus monkey (*Macaca mulatta*) as revealed by double immunofluorescence and confocal microscopy. *Endocrinology* 2008;**149**:4387–4395.
- Simorangkir DR, Marshall GR, Ehmcke J, Schlatt S, Plant TM. Prepubertal expansion of dark and pale type A spermatogonia in the rhesus monkey (*Macaca mulatta*) results from proliferation during infantile and juvenile development in a relatively gonadotropin independent manner. *Biol Reprod* 2005;**73**:1109–1115.
- Simorangkir DR, Marshall GR, Plant TM. A re-examination of proliferation and differentiation of type A spermatogonia in the adult rhesus monkey (*Macaca mulatta*). *Human Reprod* 2009;**24**:1596–1604.
- Simorangkir DR, Ramaswamy S, Marshall GR, Roslund R, Plant TM. Sertoli cell differentiation in rhesus monkey (*Macaca mulatta*) is an early event in puberty and precedes attainment of the adult complement of undifferentiated spermatogonia. *Reproduction* 2012;**143**:513–522.
- Suzuki H, Ahn HW, Chu T, Bowden W, Gassei K, Orwig K, Rajkovic A. SOHLHI and SOHLH2 coordinate spermatogonial differentiation. *Dev Biol* 2012;**361**:301–312.
- Toyoda S, Miyazaki T, Miyazaki S, Yoshimura T, Yamamoto M, Tashiro F, Yamato E, Miyazaki J. Sohlh2 affects differentiation of KIT positive oocytes and spermatogonia. *Dev Biol* 2009;**325**:238–248.
- Tsuneyoshi N, Dunn NR. Guards at the gate to embryonic stem cell differentiation. *Cell* 2013;**153**:281–283.