

CASE REPORT

Open Access

# Complete clinical regression of a BRAF V600E-mutant pediatric glioblastoma multiforme after BRAF inhibitor therapy

Giles W Robinson<sup>1\*</sup>, Brent A Orr<sup>2</sup> and Amar Gajjar<sup>1</sup>

## Abstract

**Background:** Standard therapies for high grade glioma have failed to substantially improve survival and are associated with significant morbidity. At relapse, high grade gliomas, such as glioblastoma multiforme, are refractory to therapy and universally fatal. *BRAF V600E*-mutations have been described in a modest 6% to 7% of primary central nervous system (CNS) tumors, but with increased prevalence in the pediatric population and in certain brain tumor subtypes. The use of *BRAF* inhibitors have transformed melanoma therapy however their use in brain tumors remains unproven.

**Case presentation:** We describe the pediatric case of a now 12 year old Caucasian male who originally presented at age 9 with a right fronto-parietal glioblastoma multiforme that recurred 2 ½ years from diagnosis. Molecular analysis of the primary tumor revealed a *BRAF V600E* mutation and the patient was placed on the *BRAF* inhibitor vemurafenib. A complete response was observed after 4 months of therapy and remains sustained at 6 months.

**Conclusion:** This is the first report of a complete response of relapsed glioblastoma multiforme to targeted *BRAF* inhibitor therapy. While not a predominant mutation in glioblastoma multiforme, the increased prevalence of *BRAF V600* mutations in pediatric CNS tumors and certain subtypes marks a population to whom this therapy could be applied. Response to this therapy suggests that *BRAF* inhibitors can affect primary CNS lesions when a documented and targetable mutation is present.

**Keywords:** High-grade glioma, Glioblastoma multiforme, *BRAF* mutations, *V600E*, Pediatric brain tumor, *BRAF* inhibitors

## Background

The highest incidence of CNS tumors that harbor *BRAF V600E*-mutations occurs in pediatric patients [1]. In particular, a relatively high frequency of these mutations has been identified in pediatric pilocytic astrocytomas, pleomorphic xanthoastrocytomas, malignant astrocytomas, gangliogliomas, and the epithelioid subtype of glioblastoma multiforme [1-4]. Although *BRAF* inhibitors extend survival and improve the quality of life in patients with *BRAF V600E*-mutated melanoma [5,6], variable responses to *BRAF* inhibitors have been described in different tumor types [7]. Additionally, although melanoma that has metastasized to the CNS responds to *BRAF* inhibitors [6], these metastases do not have an intact blood-brain barrier

[8], which frequently blocks an agent's ability to reach CNS tumors at exposures and concentrations necessary to achieve the desired pharmacologic effect. Therefore, it is unclear whether *BRAF* inhibition can clinically affect a primary CNS lesion as it does a secondary one. Here we describe the first known case of complete response in a *BRAF V600E*-mutated high-grade glioma to vemurafenib (*BRAF* inhibitor) therapy.

## Case presentation

A 9-year-old patient presented with a one-week onset of progressive left-sided weakness. His symptoms were first noted by his father when the boy had difficulty extending the fingers on his left hand to catch an American football. Within a few days, a left leg limp and the beginnings of a left-sided facial droop had developed. Magnetic resonance imaging (MRI) revealed a large (7 cm × 5 cm × 5 cm), spherical heterogeneously enhancing, mixed cystic and

\* Correspondence: giles.robinson@stjude.org

<sup>1</sup>Division of Neuro-Oncology, Department of Oncology, St Jude Children's Research Hospital, 262 Danny Thomas Place, Memphis, TN 38105, USA  
Full list of author information is available at the end of the article

solid mass in the right fronto-parietal region, with extension into the internal capsule, thalamus, and basal ganglia (Figure 1A). The solid tumor elements demonstrated restricted diffusion suggestive of high-grade tumor activity. A stereotactic right fronto-parietal craniotomy was performed, and the vast majority of the tumor was successfully removed (Figure 1B); however, the most medial structures of the right internal capsule and thalamus were spared an aggressive resection to

preserve the patient's neurologic function. Upon histopathologic review, the tumor consisted of a diffusely infiltrating glial neoplasm. The hypercellular tumor demonstrated mitotic activity, vascular proliferation, and palisading necrosis (Figure 2A and B), fulfilling criteria for glioblastoma (WHO grade IV). While not the dominant morphology, focally the tumor demonstrated features of the epithelioid variant of glioblastoma (Figure 2C).



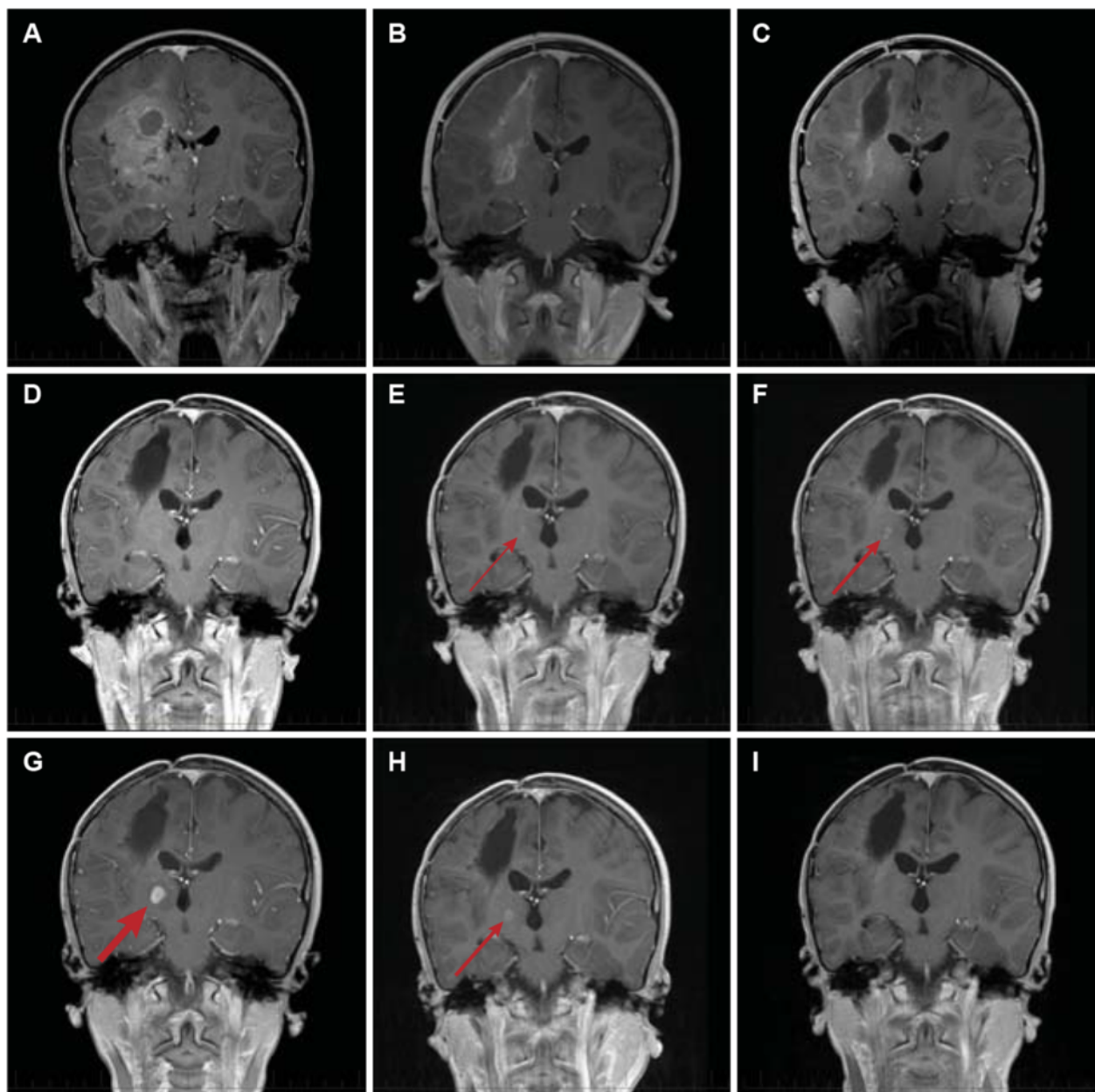

**Figure 1** Chronological changes on magnetic resonance imaging (MRI) document the tumor recurrence and response. Coronal MRI T1-weighted images with gadolinium-based contrast were taken at the following times: (A) diagnosis, (B) post-operatively, (C) after completion of radiation therapy, (D) while receiving adjuvant chemotherapy, (E) at completion of therapy, (F) 4 months after completion of therapy, (G) upon start of vemurafenib therapy at relapse, (H) after 2 months of vemurafenib therapy, and (I) after 4 months of vemurafenib therapy.



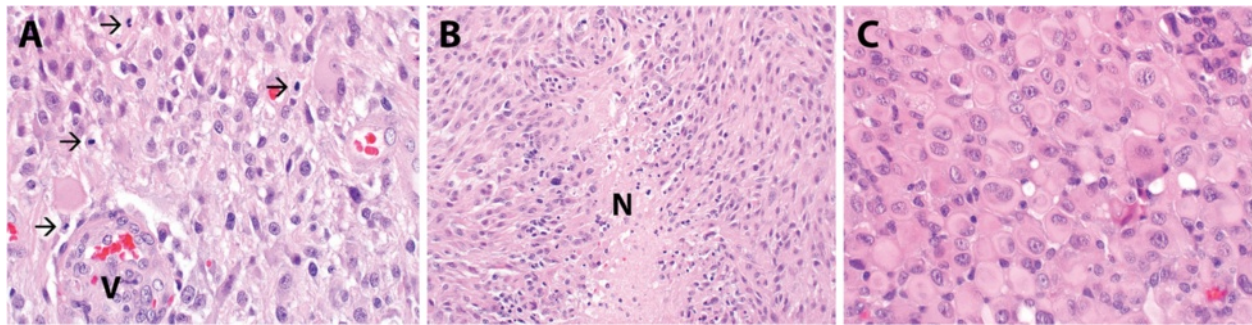

**Figure 2** The diagnosis of glioblastoma (WHO grade IV) was rendered on histopathologic review. Histopathologic evaluation revealed a hypercellular astrocytic neoplasm which infiltrated the surrounding brain parenchyma. Mitotic activity (arrows) was abundant and microvascular proliferation (designated V) was present (A). Necrosis was encountered in the specimen, including pseudo-palisading necrosis (designated N) (B). While not a dominant appearance, focally the tumor had features of epithelioid glioblastoma (C).

Post-operative MRI scans showed residual tumor in the right thalamus, consistent with the operative description of remnants of tumor in this location. After recovering from surgery, the patient was treated with a best clinical management plan. Focal radiation of 59.4 Gy to the tumor bed was administered in combination with vorinostat (230 mg/m<sup>2</sup>/dose 5 days/week) therapy as a radiosensitizer over a 6-week period. After a 4 week break, he received combination chemotherapy with bevacizumab (10 mg/kg/dose every 2 weeks), topotecan (0.8 mg/m<sup>2</sup>/dose days 1–10), and vorinostat (180 mg/m<sup>2</sup>/dose days 1–14) administered over 28-day cycles. Regular MRI scans of the patient showed no evidence of disease progression while he was on therapy (Figure 1C-E), and what had previously been reported on radiology reports as residual disease in the thalamus was reported as probable enhancing gliosis with suspected regional mineralization. After a total of 24 months of therapy, he was taken off therapy and monitored with serial brain MRI on a tri-monthly basis.

Four months after stopping therapy, an area of new enhancement became apparent (Figure 1F). This focus was deep in the patient's right thalamus and more medial to where the original residual disease was suspected to be. This focus was of concern because it arose within a region that was always closely monitored due to the presence of T2 prolongation. But the focus was initially small and thought to represent a nonspecific change within a heavily treated region. Subsequent scans, however, showed this focus to be enlarging (Figure 1F-G) with increased perfusion, consistent with a recurrent and progressive tumor. By 8 months from the end of therapy, this mass had a 1-cm diameter (Figure 1G), and the patient and family were informed that this was almost certainly a recurrent tumor.

Given the absence of symptoms in the patient, the infiltrative nature of the disease, and the location of the tumor focus deep in the thalamus, an attempt at surgical resection was judged to be a poor option with a high chance of

morbidity and almost no chance of safely removing all microscopic disease. Similarly, the risk of biopsy did not outweigh the benefits of a histologic confirmation of an already highly malignant tumor. Re-initiation of the prior chemotherapy regimen was considered but not felt to be indicated because, in retrospect, the enhancing lesion was found to be present in a punctate form on the patient's imaging just prior to stopping therapy (Figure 1E). Therefore, the pathology of the original tumor was again reviewed with this recurrence and additional molecular characterization of the tumor was performed. Based on the focal features of epithelioid glioblastoma multiforme, a variant previously reported to have a high proportion of *BRAF* abnormalities [2], *BRAF V600E* testing was performed on material extracted from the paraffin embedded tissue. By PCR amplification and subsequent sequencing, a *BRAF V600E* mutation was detected in the patient sample (Figure 3).

Vemurafenib, a *BRAF* inhibitor recently approved by the United States Food and Drug Administration for therapy of melanoma with a V600E mutation, was initiated as an off-label use. The child's therapy was started at 720 mg by mouth twice daily for 28 days (about 600 mg/m<sup>2</sup> per dose), which approximates the recommended adult dose of 920 mg by mouth twice daily. Two months from initiation of therapy, a follow-up MRI showed a partial response (Figure 1H). Four months from initiation of therapy, the recurrent tumor was no longer detectable by MRI (Figure 1I) and this effect continued through a six month MRI evaluation.

Therapy was initially halted after the first 5 consecutive days because a severe diffuse erythematous palpable follicular rash developed. When this rash almost completely resolved after 8 days off the medication, the drug was resumed at the same dose. The rash returned in a milder form and remained stable except for occasional flares in sun- and wind-exposed areas. Additional adverse events



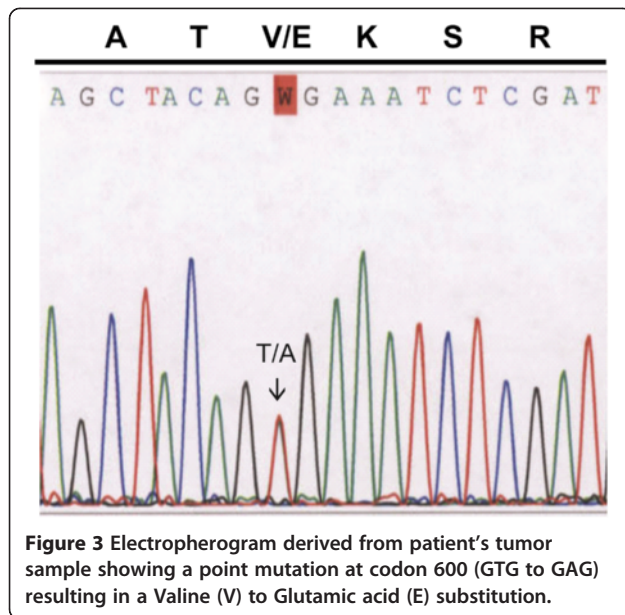

included partial alopecia, madarosis, and change in hair texture. Serial dermatologic exams revealed no evidence of dysplastic or neoplastic skin lesions, and family members were encouraged to adhere to strict precautions in the sun. Serial EKGs showed no prolongation of the corrected QT interval, and serial eye exams showed no ocular effects of the medication. The patient is on his seventh cycle of therapy under stringent observation.

### Conclusions

A complete response of a CNS tumor to *BRAF* inhibitor therapy underscores the need to fully investigate these targeted drugs in patients with CNS tumors which harbor *BRAF* mutations. While interest in utilizing these drugs in the CNS population has been rising, there has been little data to suggest that these drugs will be effective in these circumstances. This case suggests that a drug of this class can penetrate a primary brain tumor and affect a primary CNS lesion harboring a *BRAF* mutation. A dramatic response of this nature, however, must be received with cautious optimism.

The experience of *BRAF* inhibition in other tumor types suggests that response is unlikely to be uniform across all CNS tumors, even in the presence of similar *V600* mutations. Already, a sampling of four adult patients with *BRAF V600E*-mutated pleomorphic xanthoastrocytomas treated with vemurafenib shows that the best documented response is a modest, partial response [9]. Two pediatric patients with *BRAF V600E* mutated gangliogliomas have now been reported to have a sustained partial response while another two patients, one ganglioglioma and the other a malignant astrocytoma, had a transient (< 2 month) and no response, respectively [10,11]. While our case

demonstrates that aggressive high grade gliomas can respond, pathways of resistance may already exist within these tumors. Reports in colorectal cancer suggest *BRAF*-mutant tumors may escape inhibition by amplifying receptor tyrosine kinases, such as epidermal growth factor receptor (EGFR), and EGFR amplification and fusion are common alterations found in adult glioblastoma multiforme lesions [7,12]. Moreover, the response of CNS tumors with alternative *BRAF* abnormalities, such as alternate *V600* mutations or fusions, will also need to be investigated. Preclinical data suggest that *BRAF* fusions, which are widespread in pilocytic astrocytoma, may not be as responsive to *BRAF* inhibitors as *V600*-mutated tumors are [13].

Unanticipated side effects are bound to surface, and the susceptible and vulnerable pediatric population will predictably remain at high risk. For example, blocking *RAF* kinase has been shown to paradoxically upregulate its activator *RAS*, leading to the formation of skin neoplasias and to the progression of *RAS*-mutated malignancies [14-17]. Therefore, what a blockade of *RAF* signaling in the *MAPK* pathway may do to a young developing child over a lifetime will need to be carefully documented in clinical trials.

The melanoma experience suggests that resistance will surely emerge in CNS tumors responsive to this therapy [14,18]. Therefore, coadministration with other *MAPK* pathway inhibitors, such as *MEK* inhibitors, will need to be investigated to prevent resistance from *MAPK* pathway reactivation [19,20]. Also, coadministration with alternative survival pathway inhibitors, such as *PI3K* inhibitors and *VEGF* inhibitors, may need to be evaluated [20].

In conclusion, this case provides evidence that *BRAF* inhibition has important therapeutic potential in CNS tumors, including the most aggressive high grade gliomas. These and other targeted agents provide hope for the treatment of advanced and incurable tumors and may radically improve current therapy. Substantial work remains to be done before we understand when and how to best use this new class of drugs, however the identification of the potential responders through careful histologic and mutational analysis is critical. Even if the effect of this targeted therapy remains temporary, therapeutic goals could include extending survival and improving quality of life in patients with relapsed disease, improving the extent of surgical resection of a tumor, and increasing time to radiation in order to preserve a child's neurocognitive development.

### Consent

Written informed consent was obtained from the patient's parents for publication of this Case report and accompanying images. A copy of the written consent is available for review by the Editor-in-Chief of this journal.

### Competing interests

There are no competing interests in the report.

### Authors' contributions

GWR drafted the manuscript. BAO carried out the pathology studies. AG and BAO provided critical important intellectual revisions to the manuscript. All authors read and approved the final manuscript.

### Acknowledgments

Special thanks to Cherise Guess Ph.D., for scientific editing and Julie Groff, from the Department of Biomedical Communication, for technical assistance with figures. This work was supported by the American Lebanese Syrian Associated Charities (ALSAC) of St. Jude Children's Research Hospital.

### Author details

<sup>1</sup>Division of Neuro-Oncology, Department of Oncology, St Jude Children's Research Hospital, 262 Danny Thomas Place, Memphis, TN 38105, USA.

<sup>2</sup>Department of Pathology, St Jude Children's Research Hospital, Memphis, TN, USA.

Received: 23 January 2014 Accepted: 8 April 2014

Published: 12 April 2014

### References

- Schindler G, Capper D, Meyer J, Janzarik W, Omran H, Herold-Mende C, Schmieler K, Wesseling P, Mawrin C, Hasselblatt M, Louis DN, Korshunov A, Pfister S, Hartmann C, Paulus W, Reifenberger G, von Deimling A: **Analysis of BRAF V600E mutation in 1,320 nervous system tumors reveals high mutation frequencies in pleomorphic xanthoastrocytoma, ganglioglioma and extra-cerebellar pilocytic astrocytoma.** *Acta Neuropathol* 2011, **121**:397–405.
- Kleinschmidt-DeMasters BK, Aisner DL, Birks DK, Foreman NK: **Epithelioid GBMs show a high percentage of BRAF V600E mutation.** *Am J Surg Pathol* 2013, **37**:685–698.
- Myung JK, Cho H, Park CK, Kim SK, Lee SH, Park SH: **Analysis of the BRAF (V600E) mutation in central nervous system tumors.** *Transl Oncol* 2012, **5**:430–436.
- Schiffman JD, Hodgson JG, Vandenberg SR, Flaherty P, Polley MY, Yu M, Fisher PG, Rowitch DH, Ford JM, Berger MS, Ji H, Gutmann DH, James CD: **Oncogenic BRAF mutation with CDKN2A inactivation is characteristic of a subset of pediatric malignant astrocytomas.** *Cancer Res* 2010, **70**:512–519.
- Flaherty KT, Robert C, Hersey P, Nathan P, Garbe C, Milhem M, Demidov LV, Hassel JC, Rutkowski P, Mohr P, Dummer R, Trefzer U, Larkin JM, Utikal J, Dreno B, Nyakas M, Middleton MR, Becker JC, Casey M, Sherman LJ, Wu FS, Ouellet D, Martin AM, Patel K, Schadendorf F: **Improved survival with MEK inhibition in BRAF-mutated melanoma.** *N Engl J Med* 2012, **367**:107–114.
- Falchook GS, Long GV, Kurzrock R, Kim KB, Arkenau TH, Brown MP, Hamid O, Infante JR, Millward M, Pavlick AC, O'Day SJ, Blackman SC, Curtis CM, Lebowitz P, Ma B, Ouellet D, Kefford RF: **Dabrafenib in patients with melanoma, untreated brain metastases, and other solid tumours: a phase 1 dose-escalation trial.** *Lancet* 2012, **379**:1893–1901.
- Prahallad A, Sun C, Huang S, Di Nicolantonio F, Salazar R, Zecchin D, Beijersbergen RL, Bardelli A, Bernards R: **Unresponsiveness of colon cancer to BRAF(V600E) inhibition through feedback activation of EGFR.** *Nature* 2012, **483**:100–103.
- Gerstner ER, Fine RL: **Increased permeability of the blood-brain barrier to chemotherapy in metastatic brain tumors: establishing a treatment paradigm.** *J Clinical Oncol Off J Am Soc Clinical Oncol* 2007, **25**:2306–2312.
- Chamberlain MC: **Salvage therapy with BRAF inhibitors for recurrent pleomorphic xanthoastrocytoma: a retrospective case series.** *J Neuro-Oncol* 2013, **114**:237–240.
- Rush S, Foreman N, Liu A: **Brainstem ganglioglioma successfully treated with vemurafenib.** *J Clinical Oncol Off J Am Soc Clinical Oncol* 2013, **31**:e159–e160.
- Bautista F, Paci A, Minard-Colin V, Dufour C, Grill J, Lacroix L, Varlet P, Valteau-Couanet D, Georger B: **Vemurafenib in pediatric patients with BRAFV600E mutated high-grade gliomas.** *Pediatr Blood Cancer* 2013. doi:10.1002/pbc.24891.
- Frattini V, Trifonov V, Chan JM, Castano A, Lia M, Abate F, Keir ST, Ji AX, Zoppoli P, Niola F, Danussi C, Dolgalev I, Porrati P, Pellegatta S, Heguy S, Gupta G, Pisapia DJ, Canoll P, Bruce JN, Mclendon RE, Yan H, Aldape K,

- Finocchiaro G, Mikkelsen T, Prive GG, Bigner DD, Lasorella A, Rabadan R, Iavarone A: **The integrated landscape of driver genomic alterations in glioblastoma.** *Nat Genet* 2013, **45**:1141–1149.
- Sievert AJ, Lang SS, Boucher KL, Madsen PJ, Slaunwhite E, Choudhari N, Kellet M, Storm PB, Resnick AC: **Paradoxical activation and RAF inhibitor resistance of BRAF protein kinase fusions characterizing pediatric astrocytomas.** *Proc Natl Acad Sci U S A* 2013, **110**:5957–5962.
  - Sosman JA, Kim KB, Schuchter L, Gonzalez R, Pavlick AC, Weber JS, McArthur GA, Hutson TE, Moschos SJ, Flaherty KT, Hersey P, Kefford R, Lawrence D, Puzanov I, Lewis KD, Amaravadi RK, Chmielowski B, Lawrence HJ, Shyr Y, Ye F, Li J, Nolop KB, Lee RJ, Joe AK, Ribas A: **Survival in BRAF V600-mutant advanced melanoma treated with vemurafenib.** *N Engl J Med* 2012, **366**:707–714.
  - Callahan MK, Rampal R, Harding JJ, Klimek VM, Chung YR, Merghoub T, Wolchok JD, Solit DB, Rosen N, Abdel-Wahab O, Levine RL, Chapman PB: **Progression of RAS-mutant leukemia during RAF inhibitor treatment.** *N Engl J Med* 2012, **367**:2316–2321.
  - Su F, Viros A, Milagre C, Trunzer K, Bollag G, Spleiss O, Reis-Filho JS, Kong X, Koya RC, Flaherty KT, Chapman PB, Kim MJ, Hayward R, Martin M, Yang H, Wang Q, Hilton H, Hang JS, Noe J, Lambros M, Geyer F, Dhomen N, Niculescu-Duvaz I, Zambon A, Niculescu-Duvaz D, Preece N, Robert L, Otte NJ, Mok S, Kee D: **RAS mutations in cutaneous squamous-cell carcinomas in patients treated with BRAF inhibitors.** *N Engl J Med* 2012, **366**:207–215.
  - Andrews MC, Behren A, Chionh F, Mariadason J, Vella LJ, Do H, Dobrovic A, Tebbutt N, Cebon J: **BRAF inhibitor-driven tumor proliferation in a KRAS-mutated colon carcinoma is not overcome by MEK1/2 inhibition.** *J Clinical Oncol Off J Am Soc Clinical Oncol* 2013, **31**:51–e448.
  - Nazarian R, Shi H, Wang Q, Kong X, Koya RC, Lee H, Chen Z, Lee MK, Attar N, Sazegar H, Chodon T, Nelson SF, McArthur G, Sosman JA, Ribas A, Lo R: **Melanomas acquire resistance to B-RAF(V600E) inhibition by RTK or N-RAS upregulation.** *Nature* 2010, **468**:973–977.
  - Flaherty KT, Infante JR, Daud A, Gonzalez R, Kefford RF, Sosman J, Hamid O, Schuchter L, Cebon J, Ibrahim N, Kudchadkar R, Burris HA, Falchook G, Algazi A, Lewis K, Long GV, Puzanov I, Lebowitz P, Singh A, Little S, Sun P, Allred A, Ouellet D, Kim KB, Petel K, Weber J: **Combined BRAF and MEK inhibition in melanoma with BRAF V600 mutations.** *N Engl J Med* 2012, **367**:1694–1703.
  - Jang S, Atkins MB: **Which drug, and when, for patients with BRAF-mutant melanoma?** *Lancet Oncol* 2013, **14**:e60–e69.

doi:10.1186/1471-2407-14-258

**Cite this article as:** Robinson et al.: Complete clinical regression of a BRAF V600E-mutant pediatric glioblastoma multiforme after BRAF inhibitor therapy. *BMC Cancer* 2014 **14**:258.

**Submit your next manuscript to BioMed Central and take full advantage of:**

- Convenient online submission
- Thorough peer review
- No space constraints or color figure charges
- Immediate publication on acceptance
- Inclusion in PubMed, CAS, Scopus and Google Scholar
- Research which is freely available for redistribution

Submit your manuscript at  
www.biomedcentral.com/submit

