

Spontaneous tumor lysis syndrome in a patient with cholangiocarcinoma

Alaa M. Ali¹, Aram Barbaryan¹, Teresita Zdunek², Maliha Khan¹, Prakruthi Voore¹, Aibek E. Mirrakhimov¹

¹Department of Internal Medicine, ²Department of Pathology, Saint Joseph Hospital, Chicago, Illinois 60657, USA

Correspondence to: Aibek E. Mirrakhimov, MD. Department of Internal Medicine, Saint Joseph Hospital, 2900 N. Lake Shore, Chicago, Illinois 60657, USA. Email: amirrakhimov1@gmail.com.

Abstract: Tumor lysis syndrome (TLS) is a potentially deadly complication of tumors or their treatment. This syndrome consists of a constellation of laboratory parameters such as hyperuricemia, hyperkalemia, hyperphosphatemia, and hypocalcemia and clinical complications such as seizures, acute renal insult, cardiac dysrhythmias and death. TLS is especially common in patients with hematological malignancies with rapid cellular turnover rates such as acute lymphocytic leukemia and Burkitt lymphoma, but is very rare in patients with solid tumors. However, it is essential to keep in mind that solid tumors can also lead to TLS. We present a case of a 66-year-old African American male with metastatic cholangiocarcinoma complicated by the development of spontaneous TLS. TLS has never been reported in a patient with cholangiocarcinoma.

Keywords: Cholangiocarcinoma; tumor lysis syndrome (TLS); acute renal failure

Submitted Mar 07, 2014. Accepted for publication Mar 12, 2014.

doi: 10.3978/j.issn.2078-6891.2014.012

View this article at: <http://www.thejgo.org/article/view/2259/2913>

Background

Tumor lysis syndrome (TLS) is one of the major oncological emergencies commonly seen with rapidly proliferating hematological malignancies. TLS comprises a clinicolaboratory derangement of cellular metabolism which can lead to acute renal impairment, cardiac arrhythmias, seizures and patient demise (1). Cellular damage mediated by cancer targeted therapy or spontaneous cellular death in rapidly dividing tumors (which is known as spontaneous TLS) leads to efflux of material rich in potassium, phosphorus, and uric acid. On the other hand, serum calcium is typically decreased in patients with TLS because of its binding to phosphorus. These biochemical derangements lead to renal dysfunction, cardiac arrhythmogenicity, central nervous system toxicity, and eventually death. The most widely used diagnostic criteria were proposed by Cairo and Bishop in 2004 (1). According to their classification, TLS can be defined as laboratory TLS, when TLS is clinically silent, as well as clinical TLS, when laboratory evidence of TLS is complicated by clinical manifestations such as arrhythmias, renal insult, seizures and ultimately death. The diagnostic

criteria proposed by Cairo and Bishop are presented in *Tables 1* and *2*. It is important to mention that laboratory TLS is defined as the presence of at least two or more biochemical variables within three days before chemotherapy or seven days after chemotherapy in the face of adequate hydration and use of uric acid lowering agent. Clinical TLS is defined as the presence of at least one clinical criterion that is not believed to be attributable to chemotherapy agent (1). However, this definition is not perfect since other treatments (such as radiation therapy) can also cause to TLS as well as TLS be a spontaneous event without obvious precipitant.

Comprehensive discussion of TLS pathophysiology, clinical presentation and management is outside the scope of this manuscript. The interested reader is referred to well written review articles on this topic (1-5).

As noted above hematological malignancies comprise the vast majority of TLS which is believed to be secondary to sensitivity to treatment and rapid proliferative rates. Nevertheless, TLS can occur in patients with solid cancers as a result of therapy or even spontaneously as will be discussed later in the text. Below we will present a case of spontaneous TLS in a patient with metastatic

Table 1 Cairo-Bishop definition of laboratory TLS for adults [adapted from reference (2)]

Variable	Value	Change from baseline value
Uric acid	≥8 mg/dL (476 micromol/L)	25% increase
Potassium	≥6.0 mEq/L (or 6 mmol/l)	25% increase
Phosphorus	≥4.5 mg/dL (1.45 mmol/L) for adults and ≥2.1 mmol/L (6.5 mg/dL) for children	25% increase
Calcium	≤7 mg/dL (1.75 mmol/L)	25% decrease

TLS, tumor lysis syndrome.

Table 2 Cairo-Bishop grading of clinical TLS for adults [adapted from reference (2)]

Variable	Grade 0	Grade I	Grade II	Grade III	Grade IV	Grade V
Creatinine	None	1.5 times upper limits of normal (ULN)	>1.5-3.0 times ULN	>3.0-6.0 times ULN	>6.0 times ULN	Death
Cardiac arrhythmia	None	Intervention not indicated	Nonurgent medical intervention indicated	Symptomatic and incompletely controlled medically or controlled with device (e.g., defibrillator)	Life-threatening (e.g., arrhythmia associated with HF, hypotension, syncope, shock)	Death
Seizures	None	–	One brief, generalized seizure; seizure(s) well controlled by anticonvulsants or infrequent focal motor seizures not interfering with ADL	Seizure in which consciousness is altered; poorly controlled seizure disorder; with breakthrough generalized seizures despite medical intervention	Seizure of any kind which are prolonged, repetitive or difficult to control (e.g., status epilepticus, intractable epilepsy)	Death

cholangiocarcinoma.

Case presentation

A 66-year-old African American male with past history of hypertension, smoking (20 pack years), and diabetes mellitus was admitted to the hospital because of worsening right upper quadrant abdominal pain which started 3 weeks ago (negative colonoscopy and esophagogastroduodenoscopy 1.5 years prior). Abdominal ultrasound showed evidence of cholelithiasis and gallbladder wall thickening. The patient was jaundiced and computed tomography (CT) scan of the abdomen and pelvis with contrast was done to rule out malignancy. Indeed, his CT scan showed scattered multiple liver metastases, evidence of ascites and normal appearing pancreas (please see *Figure 1*). Vital signs and physical examination was unremarkable, except for jaundice, hepatomegaly and ascites. Laboratory values on admission

showed elevated liver function tests (AST 227 IU/L, ALT 163 IU/L, alkaline phosphatase 336 IU/L, total bilirubin 6.7 mg/dL), elevated LDH (899 IU/L), elevated INR (3.4) and elevated uric acid (9.9 mg/dL) normal creatinine (0.91 mg/dL), normal potassium (4.8 mg/dL), normal phosphorus (3.8 mg/dL) and normal calcium (8.7 mg/dL). Creatine kinase was within normal limits. Tumor markers were checked: elevated CEA (690.3 ng/mL), elevated CA 19-9 (666.5 U/mL) and normal AFP (0.9 ng/mL). Viral hepatitis panel was negative.

The patient was started on intravenous hydration with normal saline and allopurinol was started (300 mg three times a day). CT chest was negative for any malignancy. However, on the next day the patient started developing increase in creatinine (1.76 mg/dL), potassium (5.8 mg/dL) and phosphorus (8.1 mg/dL) as well as decrease in calcium (7.1 mg/dL). No chemotherapy, radiation therapy or even biopsy was undertaken. CT guided liver biopsy was

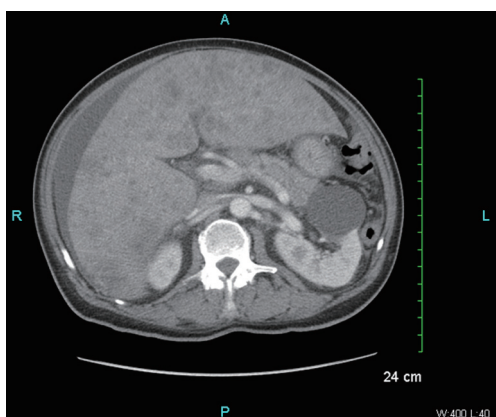

Figure 1 Multiple tiny ill-defined lesions scattered throughout the liver and ascites.

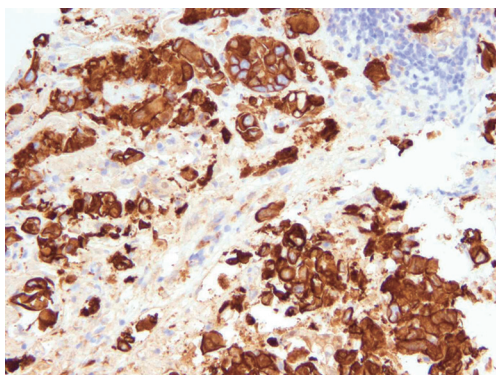

Figure 2 Strongly positive immunostain for cytokeratin 19 (IHC 20 \times).

performed the next day after development of spontaneous TLS. Liver specimen was reviewed by the pathologist with a preliminary diagnosis of poorly differentiated adenocarcinoma. Immunohistochemistry stains were positive for cytokeratin 7, cytokeratin 20, CDX2 and negative for HEP PAR 1, TTF 1, chromogranin, synaptophysin and PSAP. Based on these results, hepatocellular cancer (based on negativity for HEP PAR 1), colorectal carcinoma (based on positivity for cytokeratin 7), and lung cancers (based on negative chromogranin and synaptophysin) were considered to be unlikely. Further staining for cytokeratin 19 (please see *Figure 2*) and CA 19-9 was done. Tumor was strongly positive for cytokeratin 19 and minimally positive for CA 19-9. Based on the clinical picture, imaging studies and immunohistochemistry, cholangiocarcinoma was deemed to be the primary tumor (6,7). Unfortunately, the patient clinical course was complicated by the development of liver failure and ultimately death two days after liver biopsy.

Family refused autopsy.

Discussion

TLS is a true oncological emergency comprised of laboratory derangement of cellular metabolism, which can lead to acute renal impairment, cardiac rhythm disturbances, seizures and death (1). Laboratory manifestations of TLS include hyperkalemia (>6.0 mEq/L), hyperphosphatemia (>4.5 mg/dL), hyperuricemia (>8.0 mg/dL) and hypocalcemia (<7.0 mg/dL). TLS can be either spontaneous (without cancer targeted treatment) or therapy related (chemotherapy or radiation therapy). TLS is common in patients with rapidly proliferating hematological malignancies such as acute lymphocytic leukemia, Burkitt lymphoma and diffuse large B cell lymphoma (2,3). The predilection of TLS to hematological malignancies can be explained by their sensitivity to therapy and proliferative rates (3).

The treatment consists of aggressive hydration, correction of electrolyte disturbances and uric acid lowering therapy (2,4). TLS is a rare occurrence in patients with solid tumors, which can be explained by differences in proliferation rates and sensitivity to chemotherapy and/or radiation therapy (8).

Furthermore, spontaneous TLS is even rarer event in patients with solid malignancies (8). Nevertheless, clinicians should keep in mind that patients with solid tumors may develop this potentially deadly syndrome. Based on the literature review it seems that patients with advanced and metastatic tumors may be at risk for TLS (8). Other potential risk factors might be the presence of elevated baseline creatinine and decreased renal function, elevated LDH, elevated phosphorus, elevated potassium and elevated uric acid. It is unclear whether liver metastasis represents an individual risk factor for the development of TLS or is a simply marker of advanced disease. To our best knowledge this is the first case of TLS in a patient with cholangiocarcinoma.

Conclusions

This is the first reported case of TLS in a patient with cholangiocarcinoma. TLS in patients with solid malignancies may be more common than expected.

Acknowledgements

Disclosure: The authors declare no conflict of interest.

References

1. Cairo MS, Bishop M. Tumour lysis syndrome: new therapeutic strategies and classification. *Br J Haematol* 2004;127:3-11.
2. Wilson FP, Berns JS. Onco-nephrology: tumor lysis syndrome. *Clin J Am Soc Nephrol* 2012;7:1730-9.
3. Will A, Tholouli E. The clinical management of tumour lysis syndrome in haematological malignancies. *Br J Haematol* 2011;154:3-13.
4. Mika D, Ahmad S, Guruvayoorappan C. Tumour lysis syndrome: implications for cancer therapy. *Asian Pac J Cancer Prev* 2012;13:3555-60.
5. McBride A, Westervelt P. Recognizing and managing the expanded risk of tumor lysis syndrome in hematologic and solid malignancies. *J Hematol Oncol* 2012;5:75.
6. Oien KA, Dennis JL. Diagnostic work-up of carcinoma of unknown primary: from immunohistochemistry to molecular profiling. *Ann Oncol* 2012;23 Suppl 10:x271-7.
7. Wong HH, Chu P. Immunohistochemical features of the gastrointestinal tract tumors. *J Gastrointest Oncol* 2012;3:262-84.
8. Gemici C. Tumour lysis syndrome in solid tumours. *Clin Oncol (R Coll Radiol)* 2006;18:773-80.

Cite this article as: Ali AM, Barbaryan A, Zdunek T, Khan M, Voore P, Mirrakhimov AE. Spontaneous tumor lysis syndrome in a patient with cholangiocarcinoma. *J Gastrointest Oncol* 2014;5(2):E46-E49. doi: 10.3978/j.issn.2078-6891.2014.012