

LETTER TO THE EDITOR

Open Access

Desmosterolosis: an illustration of diagnostic ambiguity of cholesterol synthesis disorders

Cristina Dias^{1,2,6†}, Rosemarie Rupps^{1,2†}, Benjamin Millar¹, Kunho Choi², Marco Marra^{1,3}, Michelle Demos⁴, Lisa E Kratz⁵ and Cornelius F Boerkoel^{1,2*}

Abstract

Desmosterolosis is an autosomal recessive disorder of cholesterol biosynthesis caused by biallelic mutations of *DHCR24* (homozygous or compound heterozygous), which encodes 3- β -hydroxysterol Δ -24-reductase. We report two sisters homozygous for the 571G>A (E191K) *DHCR24* mutation. Comparison of the proband to other reported individuals shows that psychomotor developmental delay, failure to thrive, dysgenesis of the corpus callosum, cerebral white matter atrophy and spasticity likely constitute the minimal desmosterolosis phenotype. The nonspecific features of desmosterolosis make it difficult to suspect clinically and therefore screening for it should be entertained early in the diagnostic evaluation.

Keywords: *DHCR24*, Desmosterol, Intellectual disability, Cholesterol biosynthesis, Exome sequencing

Findings

Background

Desmosterolosis is an infrequently reported disorder of cholesterol biosynthesis causing syndromic intellectual disability (ID) arising from biallelic mutations (homozygous or compound heterozygous) in *DHCR24*. *DHCR24* encodes 3- β -hydroxysterol Δ -24-reductase (*DHCR24*) [1,2], which catalyzes the C-24 NADPH-dependent reduction of the 24–25 double bond of cholesterol precursors [3,4].

Case report

We present two sisters with syndromic ID and desmosterolosis. Following uncomplicated pregnancies, they were born at term with normal growth parameters. Each had transient neonatal seizures. Their family history was noncontributory.

Beginning in infancy, they manifested growth restriction and delayed milestones for speech, fine and gross motor, and adaptive development. Patient 1 was able to

walk with support and communicate with short phrases by 6 years; Patient 2 developed these skills by 8 years. Patient 1 had an IQ of 42 at 10.5 years. Patient 2 had an IQ of 46 at 5.5 years. Neither lost skills although Patient 1 had progressive sensorineural hearing loss.

On examination at 13.8 and 9.1 years, respectively, each had similar dysmorphic features. Patient 1 had short stature (<1st centile) with proportionate limbs, a weight of 41 kg (13th centile), and a head circumference of 55.2 cm (86th centile). Patient 2 had a height of 117.8 cm (1st centile), a weight of 21.3 kg (3rd centile), and a head circumference of 49.5 cm (4th centile). They had mild generalized hirsutism, facial dysmorphism, high arched hard palates, optic atrophy, nystagmus, spasticity, deep tendon hyperreflexia, camptodactyly of the fingers and toes, and muscle wasting, particularly of the thenar and hypothenar muscles (Figure 1A, B, C, E, G and H). Patient 1 also had a midline cleft of the soft palate as well as a short neck and large ears (>97th centile). Patient 2 also had myopia.

Investigations

Each had extensive non-diagnostic laboratory testing. This included normal profiles for urine organic acids, urine purines and pyrimidines, plasma amino acids, and plasma very long chain fatty acids as well as urine

* Correspondence: nboerkoel@cfri.ca

†Equal contributors

¹Department of Medical Genetics, University of British Columbia, 4500 Oak St., Vancouver, British Columbia, V6H 3N1, Canada

²Child and Family Research Institute, Children's and Women's Health Centre of British Columbia, 950 West 28th Ave., Vancouver, British Columbia, V5Z 4H4, Canada

Full list of author information is available at the end of the article

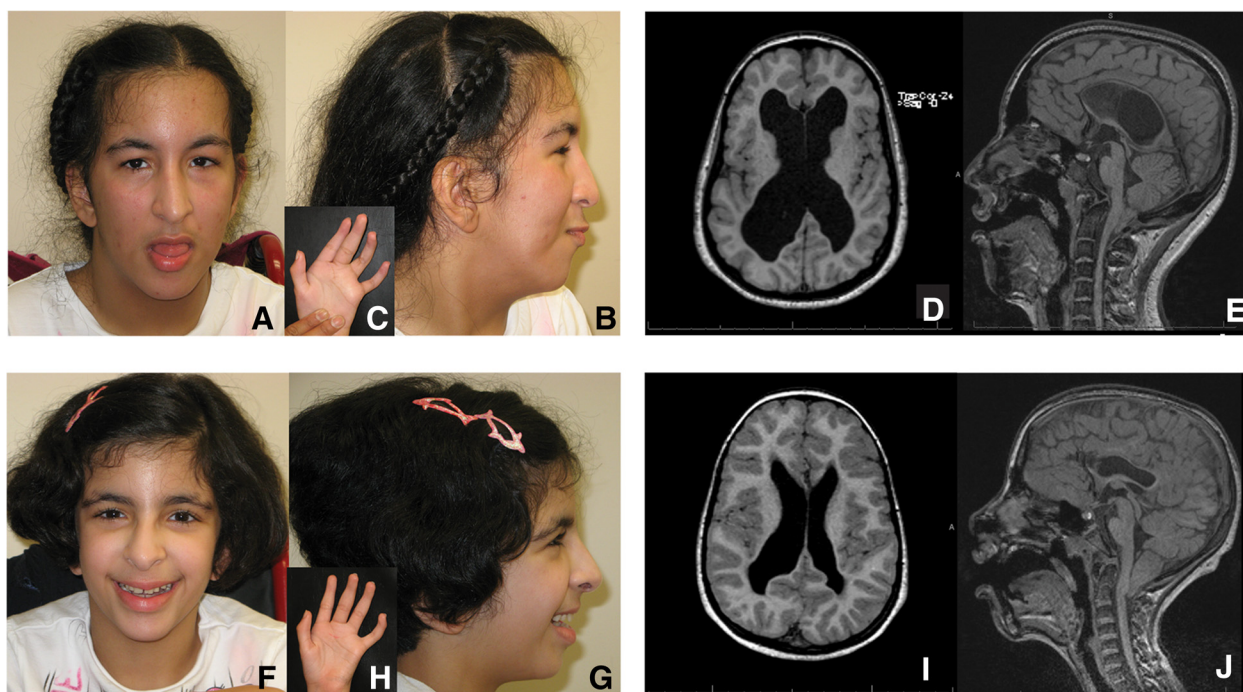

Figure 1 Clinical and MRI features of siblings with Desmosterolosis. **A** to **C**: Patient 1 craniofacial and hand features at age 14.8 years. Her dysmorphic features show scaphocephaly, tall forehead with bitemporal narrowing, short palpebral fissures, long nose, hypoplastic nasal alae, prominent columella, and low-set posteriorly rotated ears. **D**, **E** (Axial T1, Sagittal FLAIR): Patient 1 brain MRI showing white matter volume loss, dilated ventricles, thin corpus callosum, and peg-like cerebellar tonsils displaced into the upper cervical canal through the foramen magnum (Chiari I malformation). **F** to **H**: Patient 2 craniofacial and hand features at age 10.1 years, similar to Patient 1. **I**, **J** (Axial T1 and Sagittal FLAIR): Patient 2 brain MRI showing prominent and irregular ventricles, thin corpus callosum, and Chiari I malformation.

mucopolysaccharide and oligosaccharide screens, liver function studies, transferrin isoelectric focusing and levels for lactate, ammonia, uric acid, albumin, creatinine phosphokinase, and thyroid stimulating hormone. Each had a normal karyotype and no evidence of a genomic deletion or duplication detectable by array comparative genomic hybridization. Patient 1 also had normal nucleotide excision repair assays, electromyography and nerve conduction studies. Patient 2 had normal complete blood counts and levels for copper, ceruloplasmin and blood acylcarnitines; her EEG identified no focal seizure activity. The patients were unavailable for additional testing, specifically plasma sterols, which were not performed on initial assessment.

Radiological assessment showed that both had dislocated radial heads and bilateral equinovarus. In addition, Patient 1 had a small and deformed pelvis, lumbar scoliosis, and moderate osteopenia. Patient 2 had parietal foramina.

Magnetic resonance imaging (MRI) identified mild brain atrophy, asymmetric ventriculomegaly, a thin corpus callosum, and a Chiari I malformation (Figure 1D, E, I and J). In addition, Patient 1 had a sacral cyst suggestive of a meningocele or dural/perineural cyst.

Exome sequencing and biochemical confirmation of desmosterolosis

Exome sequencing (for methods see Additional file 1) [5] identified a homozygous *DHCR24* mutation (NM_014762.3:c.571G>A; p.E191K), a recognized cause of desmosterolosis (Additional file 1, Supplementary methods and Additional file 2: Figure S1A) [2]. Sanger sequencing confirmed this and the carrier state of the parents (Additional file 2: Figure S1B). As predicted, gas chromatography-mass spectroscopy analysis of lysates from cultured lymphoblastoid cells [6] from the proband detected an increased ratio of desmosterol to total sterols (Figure 2). All other sterols measured (Supplementary methods) including cholesterol and 7-dehydrocholesterol were within normal range compared to healthy controls.

Conclusions

We present two sisters with the biallelic mutation NM_014762.3:c.571G>A in *DHCR24*. The recurrence of this mutation [2] in a different ethnic group implies that this mutation arose independently and suggests that mutations altering only certain amino acids give rise to a viable human with desmosterolosis (Table 1).

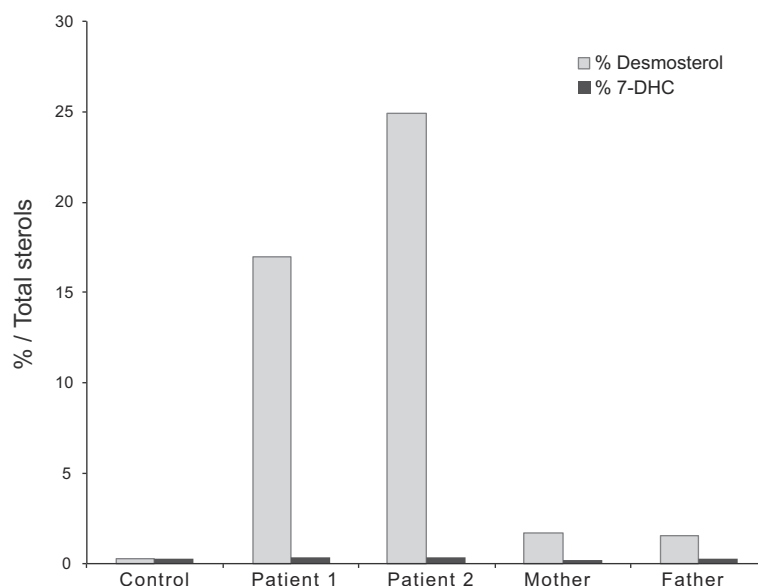

Figure 2 Biochemical confirmation of desmosterolosis. Comparative sterol profiles for the patients (second and third bar sets), heterozygous parents (fourth and fifth bar sets), and unaffected control (first bar set). Sterols were measured in lysates from lymphoblasts cultured in delipidated medium for 3 days and showed a 17–25 fold increased ratio of desmosterol to total sterols in comparison to controls, whereas as heterozygous parents present a 1.7 and 1.5 increase, respectively. Each bar represents the average of 3 technical replicates. 7-DHC is represented as an internal control.

Assessing genotype-phenotype correlation, the propositae were discordant for microretrognathia, cleft palate, large joint contractures, deafness, and skull foramina (Table 1). In contrast, the previously reported four cousins of a consanguineous family were discordant for oculomotor abnormalities and seizures (Patients 4–7, Table 1). This might suggest either that the genetic backgrounds of the propositae are significantly different or that because of their consanguinity, the four family members reported by Zolotushko et al. [7] share other genomic or epigenetic variants modifying the expressivity of desmosterolosis.

Comparison of the propositae to Patient 3 (Table 1), who has the same *DHCR24* mutation, provides an assessment of interfamilial genotype-phenotype concordance [2]. They were discordant for dysmorphic facial features, oculomotor abnormalities, seizures, brain ventriculomegaly, cutis aplasia, limb anomalies, and congenital heart defects. They were concordant for ID, failure to thrive, short stature, spasticity, distal arthrogryposis, dysgenesis of the corpus callosum, and cerebral white matter atrophy. Comparison of the propositae to all reported in individuals with desmosterolosis (Table 1) [1,2,7-9] identifies ID, failure to thrive, spasticity, dysgenesis of the corpus callosum, and cerebral white matter atrophy as the minimal clinical phenotype for desmosterolosis. Distal arthrogryposis occurred in 8 of 9 individuals (Table 1). This minimal phenotype, which is not distinctive and the absence of sterol testing, explains the decade-long diagnostic odyssey of the propositae.

Review of all reported patients suggests a minimal genotype-phenotype correlation for desmosterolosis. Only individuals with mutations affecting the 3- β -hydroxysterol Δ -24-reductase cytoplasmic domain had rhizomelia (Patients 8 and 9, Table 1). Sharing this feature with the knockout mice [10], might suggest that mutations in the cytoplasmic domain disrupt enzyme function more severely than mutations in the FAD-binding domain (protein features of UniProt Q15392 [11]).

The neurological features of desmosterolosis might arise from either deficiency of cholesterol biosynthesis or the toxic effects of sterols accumulating upstream of 3- β -hydroxysterol Δ -24-reductase. Both mechanisms contribute to other disorders of cholesterol biosynthesis and thus likely apply here [12]. The non-progressive neuropathology in desmosterolosis is in keeping with the primary impact occurring during brain development.

In summary, the pleiotropy and nonspecificity of desmosterolosis explain the long diagnostic odyssey of the propositae. Also, findings of developmental delay, CNS malformation, spasticity (with or without distal arthrogryposis), short stature with and without limb anomalies are sufficient indication to screen for disorders of cholesterol biosynthesis.

Patient consent and ethics approval

Individuals enrolled in the study gave informed consent for protocol H07-02142 (Vancouver, BC, Canada), approved by the University of British Columbia Research

Table 1 Clinical features of reported patients with Desmosterolosis

Feature	Present family		Previously reported cases of desmosterolosis				Frequency (n = 9)
	Patient 1	Patient 2	Patient 3 ¹	Patients 4-7 ²	Patient 8 ³	Patient 9 ⁴	
Mutation	c.[571G>A] + [571G>A] p.[E191K] + [E191K]		c.[571G>A] + [571G>A] p.[E191K] + [E191K]	c.[307C>T] + [307C>T] p.[R103C] + [R103C]	c.[281G>A] + [1438G>A] p.[R94H] + [E480K]	c.[1412A>C] + [881A > C;918G>C] p.[Y471S] + [N294T; K306N]	
Protein domain	FAD-binding domain		FAD-binding domain	FAD-binding domain	FAD-binding domain + C terminal cytoplasmic domain	C terminal cytoplasmic domain	
Ancestry	Middle Eastern		European	Israeli Bedouin		European	
Failure to thrive	1	1	1	4/4	1	n.a.	8/8
Short stature	1	1	1	n.a.	n.a.	0	3/4
Microcephaly	0	0	1	4/4	0	0	5/9
Macrocephaly	0	0	0	0/4	1	1	2/9
Microretrognathia	1	0	1	4/4	1	1	8/9
Cleft palate	1	0	1	0	0	1	3/9
Facial features	Dolicocephaly; bitemporal narrowing; low set ears; short downslanting PF; prominent columella; cleft palate	Dolicocephaly; bitemporal narrowing; low set ears; short downslanting PF; prominent columella;	Downslanting PF; bilateral epicanthal folds		Prominent forehead; Short nose; anteverted nares; telecanthus;	Frontal bossing; hypoplastic nose; low set ears; cleft palate	
ID/DD	1	1	1	4/4	1	n.a.	8/8
Spasticity	1	1	1	4/4	n.a.	n.a.	7/7
Distal arthrogryposis	1	1	1	4/4	1	0	8/9
Large joint contractures	0	1 (talipes)	1 (talipes)	n.a.	1	1	4/5
Shortening of the limbs	0	0	0	n.a.	1	1	2/5
ACC (partial/full)	1	1	1	4/4	1	1	9/9
Ventriculomegaly	1	1	0	4/4	1	1	8/9
Cerebral WM atrophy	1	1	1	4/4	1	n.a.	8/8
Cerebellar WM atrophy	1	1	n.a.	2/2	n.a.	n.a.	4/4
Nystagmus /strabismus	1	1	0	3/4	0	n.a.	5/8
Seizures	1	1	0	3/4	n.a.	n.a.	5/7

Table 1 Clinical features of reported patients with Desmosterolosis (Continued)

Other features	SNHL; Hirsutism	Parietal foramina. Hirsutism	Cutis aplasia; Limb anomalies; PDA;	Hydrocephalus	Osteosclerosis; ambiguous genitalia; anomalous pulmonary venous drainage; renal hypoplasia; death at 1 h
Functional assays				Expressed both mutations in <i>c.cerevisiae</i> (separately) with significant ↓enzyme activity	Expressed mutations in <i>c.cerevisiae</i> with significant ↓enzyme activity (including compound het)

References: 1: Waterham et al. [2], Andersson et al. [8]; 2: Zolotushko et al. [7]; 3: Schaaf et al. [9]; 4: FitzPatrick et al. [1], Waterham et al. [2].

Abbreviations: ACC agenesis of the corpus callosum, DD developmental delay, ID intellectual disability, n.a. not available, PF palpebral fissures, PDA patent ductus arteriosus, SNHL sensorineural hearing loss, WM white matter, h hour, het heterozygote.

Ethics Board. Written informed consent was provided for the collection of samples, subsequent analysis and use of photographs by the parents of the children.

Additional files

Additional file 1: Supplementary methods. Exome sequencing and Gas chromatography-mass spectroscopy analysis.

Additional file 2: Figure S1. Molecular confirmation of Desmosterolosis through exome sequencing and Sanger sequencing. NextGene (Softgenetics, Pennsylvania) view of the exome sequencing reads for one affected child (A) and dideoxy nucleotide sequencing validation (B) for the mother, father, and both affected children. The mother and father were heterozygous for NM_014762.3:c.571G > A (p.E191K) mutation. The propositae have the mutation in homozygosity.

Abbreviations

bp: base pair; CNS: Central nervous system; IQ: Intelligence quotient; DHCR24: 3- β -hydroxysterol Δ -24-reductase; EBP: Emopamil binding protein; FISH: Fluorescence in situ hybridization; ID: Intellectual disability; MRI: Magnetic resonance imaging; 7-DHC: 7-dehydrocholesterol; PE: Paired-end.

Competing interests

The authors declare that they have no competing interests.

Authors' contributions

CD, RR and CFB interpreted the data and drafted and revised the manuscript. CD, BM, KC and LEK performed experimental work and interpreted the data. CFB, MD and RR provided clinical data. CD and MM performed and interpreted the bioinformatic analysis. All authors read and approved the final manuscript.

Acknowledgement

We thank the family for their generous participation and Dr. Rui F. Santos for interpretation of the radiological data. This work was supported in part by the Rare Disease Foundation. CD was supported by the Canadian Child Health Clinician Scientist Program and the Child and Family Research Institute.

Author details

¹Department of Medical Genetics, University of British Columbia, 4500 Oak St., Vancouver, British Columbia, V6H 3N1, Canada. ²Child and Family Research Institute, Children's and Women's Health Centre of British Columbia, 950 West 28th Ave., Vancouver, British Columbia, V5Z 4H4, Canada. ³Canada's Michael Smith Genome Sciences Centre, 570 W 7th Ave, #100, Vancouver, British Columbia, V5Z 4S6, Canada. ⁴Division of Pediatric Neurology, Department of Pediatrics, University of British Columbia, Vancouver, 4480 Oak Street, Vancouver, British Columbia, V6H 3V4, Canada. ⁵Department of Neurogenetics, Kennedy Krieger Institute, 707 N. Broadway, Baltimore, Maryland MD 21205, USA. ⁶Wellcome Trust Sanger Institute, Hinxton, Cambridge, UK.

Received: 4 May 2014 Accepted: 19 June 2014
Published: 25 June 2014

References

1. FitzPatrick DR, Keeling JW, Evans MJ, Kan AE, Bell JE, Porteous MEM, Mills K, Winter RM, Clayton PT: **Clinical phenotype of desmosterolosis.** *Am J Hum Genet* 1998, **75**(2):145–152.
2. Waterham HR, Koster J, Romeijn GJ, Hennekam RCM, Vreken P, Andersson HC, FitzPatrick DR, Kelley RI, Wanders RJA: **Mutations in the 3 β -Hydroxysterol Delta24-Reductase Gene Cause Desmosterolosis, an Autosomal Recessive Disorder of Cholesterol Biosynthesis.** *Am J Hum Genet* 2001, **69**(4):685–694.
3. Bae SH, Paik YK: **Cholesterol biosynthesis from lanosterol: development of a novel assay method and characterization of rat liver microsomal lanosterol delta 24-reductase.** *Biochem J* 1997, **326**(2):609–616.

4. Zerenturk EJ, Sharpe LJ, Ikonen E, Brown AJ: **Desmosterol and DHCR24: Unexpected new directions for a terminal step in cholesterol synthesis.** *Prog Lipid Res* 2013, **52**(4):666–680.
5. Dias C, Sincan M, Cherukuri PF, Rupps R, Huang Y, Briemberg H, Selby K, Mullikin JC, Markello TC, Adams DR, Gahl WA, Boerkoel CF: **An analysis of exome sequencing for diagnostic testing of the genes associated with muscle disease and spastic paraplegia.** *Hum Mutat* 2012, **33**(4):614–626.
6. Kelley RI: **Diagnosis of Smith-Lemli-Opitz syndrome by gas chromatography/mass spectrometry of 7-dehydrocholesterol in plasma, amniotic fluid and cultured skin fibroblasts.** *Clin Chim Acta* 1995, **236**(1):45–58.
7. Zolotushko J, Flusser H, Markus B, Shelef I, Langer Y, Heverin M, Bjorkhem I, Sivan S, Birk OS: **The desmosterolosis phenotype: spasticity, microcephaly and micrognathia with agenesis of corpus callosum and loss of white matter.** *Eur J Hum Genet* 2011, **19**(9):942–946.
8. Andersson HC, Kratz L, Kelley R: **Desmosterolosis presenting with multiple congenital anomalies and profound developmental delay.** *Am J Med Genet* 2002, **113**(4):315–319.
9. Schaaf CP, Koster J, Katsonis P, Kratz L, Shchelochkov OA, Scaglia F, Kelley RI, Lichtarge O, Waterham HR, Shinawi M: **Desmosterolosis—phenotypic and molecular characterization of a third case and review of the literature.** *Am J Med Genet* 2011, **155**(7):1597–1604.
10. Mirza R, Hayasaka S, Takagishi Y, Kambe F, Ohmori S, Maki K, Yamamoto M, Murakami K, Kaji T, Zadworny D, Murata Y, Seo H: **DHCR24 Gene Knockout Mice Demonstrate Lethal Dermopathy with Differentiation and Maturation Defects in the Epidermis.** *J Invest Dermatol* 2006, **126**(3):638–647.
11. Consortium TU: **Activities at the Universal Protein Resource (UniProt).** *Nucleic Acids Res* 2014, **42**(D1):D191–D198.
12. McLaren KW, Severson TM, du Souich C, Stockton DW, Kratz LE, Cunningham D, Henderson G, Morin RD, Wu D, Paul JE, An J, Nelson TN, Chou A, DeBarber AE, Merckens LS, Michaud JL, Waters PJ, Yin J, McGillivray B, Demos M, Rouleau GA, Grzeschik KH, Smith R, Tarpey PS, Shears D, Schwartz CE, Geicz J, Stratton MR, Arbour L, Hurlburt J, et al: **Hypomorphic Temperature-Sensitive Alleles of NSDHL Cause CK Syndrome.** *Am J Hum Genet* 2010, **87**(6):905–914.

doi:10.1186/1750-1172-9-94

Cite this article as: Dias et al.: Desmosterolosis: an illustration of diagnostic ambiguity of cholesterol synthesis disorders. *Orphanet Journal of Rare Diseases* 2014 **9**:94.

Submit your next manuscript to BioMed Central and take full advantage of:

- Convenient online submission
- Thorough peer review
- No space constraints or color figure charges
- Immediate publication on acceptance
- Inclusion in PubMed, CAS, Scopus and Google Scholar
- Research which is freely available for redistribution

Submit your manuscript at
www.biomedcentral.com/submit

