

Intra-Arterial Treatment in a Child with Embolic Stroke Due to Atrial Myxoma

IDO VAN DEN WIJNGAARD^{1,2}, MARIEKE WERMER²,
MARIANNE VAN WALDERVEEN³, NATALIE WIENDELS²,
CACHA PEETERS-SCHOLTE⁴, GEERT LYCKLAMA À NIJEHOLT¹

¹ Department of Radiology, Medical Center Haaglanden; The Hague, The Netherlands

² Department of Neurology, ³ Department of Radiology, ⁴ Department of Paediatric Neurology, Leiden University Medical Center; Leiden, The Netherlands

Key words: paediatric stroke, myxoma, thrombolysis, CT angiography, thrombectomy

Summary

Arterial ischaemic stroke is an important cause of morbidity in children. Timely diagnosis is necessary for acute stroke treatment but can be challenging in clinical practice. Due to a paucity of data there are no specific recommendations regarding the use of mechanical thrombectomy devices in current paediatric stroke guidelines. A 14-year-old boy presented with a severe acute left hemisphere stroke due to a proximal middle cerebral artery occlusion caused by emboli from an atrial myxoma. No clinical improvement was seen after administration of intravenous thrombolysis. Subsequent mechanical thrombectomy with a second-generation stent-based thrombectomy device resulted in successful recanalization and clinical improvement. To our knowledge, this is the first report of mechanical thrombectomy in a child with acute embolic stroke caused by atrial myxoma.

Introduction

The estimated incidence rate of arterial ischaemic stroke in children ranges from 1.2 to 7.9/100000 per year^{1,2}. Paediatric stroke is an increasingly recognized cause of long-term morbidity in the developing child and has an estimated case death rate of 6%.

No randomized controlled trials of treatment in acute childhood stroke have been performed. Current consensus guidelines do not recommend the use of thrombolytics outside of clinical

trials in children age 14 and younger, although clinical practice in large centres differs⁴. There is also no consensus in the AHA/ASA guidelines regarding the use of thrombolysis for older adolescents (age 15 and older)⁵.

Paediatric stroke can be caused by several conditions, such as cardio-embolism, vasculopathy and prothrombotic conditions. A rare cause of embolism is atrial myxoma, which can spread emboli to the central nervous system. In adults with myxoma-related embolic ischaemic stroke, there is a concern of a higher risk of haemorrhage after intravenous thrombolysis (IVT) due to concomitant intracranial micro-aneurysms and occult tumour emboli^{6,7}. It has been argued that known myxoma is a relative contraindication to intravenous thrombolytic therapy, but often ischaemic stroke is the first presenting symptom of a myxoma⁷. Symptomatic intracranial haemorrhage after IVT has been reported in one of seven previously reported cases, although no micro-aneurysms could be demonstrated on cerebral angiography⁷⁻¹³. Successful and safe IVT has been described in younger adults with myxoma-related stroke⁹⁻¹³. Uncomplicated intra-arterial thrombolysis (IAT) in an adolescent, as well as endovascular thrombectomy after IVT in four adults with myxoma-related ischaemic stroke have been reported, although with varying radiological and clinical outcomes¹⁴⁻¹⁷. We describe a case of safe and successful recanalization with subsequent clinical improvement using mechanical thrombectomy after intravenous thrombolysis in a 14-year-old patient with a cardio-embolic

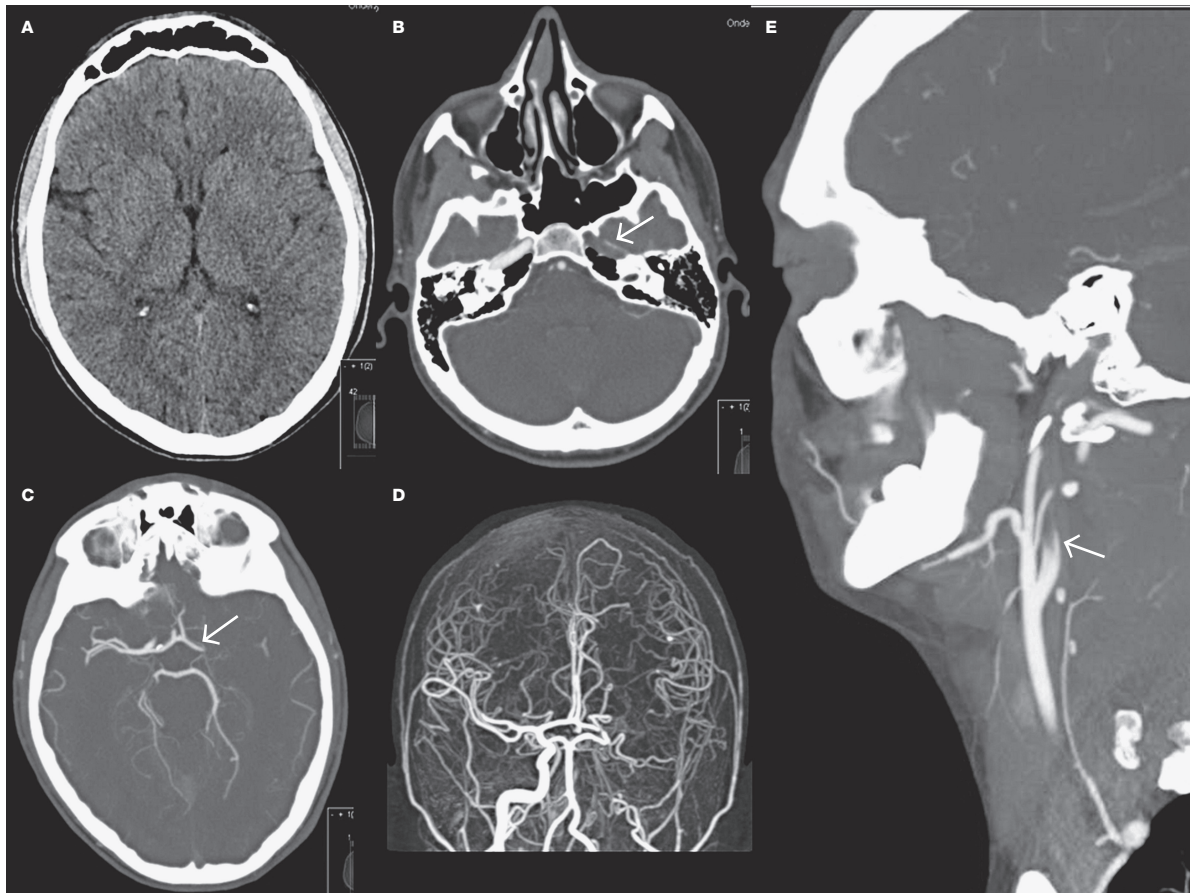

Figure 1 A) Axial non-contrast CT scan without early ischaemic changes except some effacement in the striatum on the left side. B) Axial CT angiography at the level of the cavernous segment shows absence of contrast at the left internal carotid artery (arrow). C,D) CT angiography with maximum intensity projection images of the intracranial arteries shows an occlusion of the left middle cerebral artery. E) Sagittal CT angiography image shows non-opacification of the left internal carotid artery above the carotid bulb.

stroke due to atrial myxoma. This case indicates that mechanical thrombectomy may be considered in the treatment of acute large vessel paediatric ischaemic stroke due to atrial myxoma.

Case Report

A 14-year-old, right-handed boy presented to our hospital after sudden onset severe aphasia, left gaze deviation and right-sided hemiplegia, resulting in a Paediatric National Institute of Health Stroke Scale (PedNIHSS) score of 21 suggesting a severe middle cerebral artery (MCA) stroke. His family history of stroke was negative and he did not use recreational drugs. Prior to his admission he had noticed typical skin lesions. His symptoms started a

year before when he noticed purpuric macules on the palms of his hands, the soles of his feet, and calves. The macules seemed to appear after exercise and exposure to cold. Non-contrast computed tomography (Figure 1A) showed no early ischaemic changes except some hypo-attenuation and effacement in the striatum on the left side. CT angiography (CTA, Figure 1B-E) showed an occlusion of the left MCA as well as non-opacification of the left internal carotid artery (ICA) above the carotid bulb, which was interpreted as probable pseudo-occlusion¹⁸. Good collateral supply of the occluded MCA territory was demonstrated by pial retrograde backfilling almost to the level of the occlusion. CT perfusion (CTP, Figure 2) showed an extensive area of the left MCA territory with increased mean transit time and time-to-peak (Figure

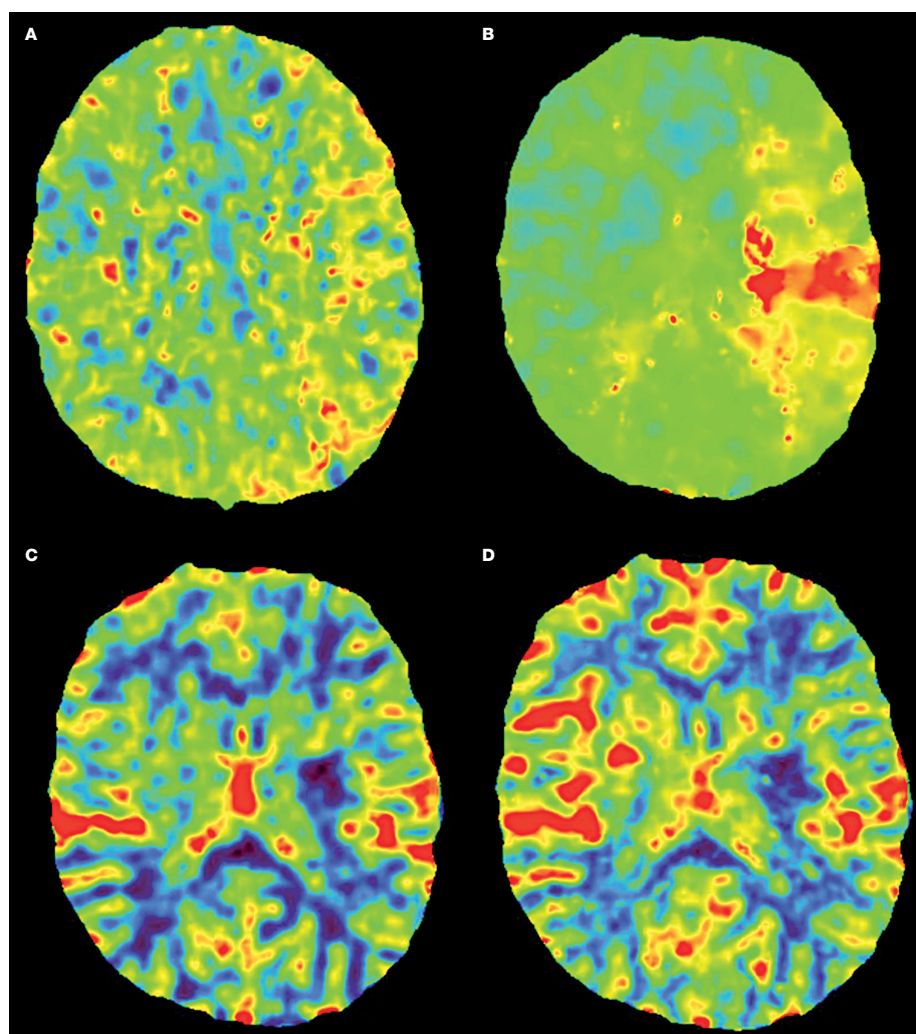

Figure 2 Axial CT perfusion shows an extensive area of the left middle cerebral artery territory with increased mean transit time (A) and time-to-peak (B), while only a limited area shows a decreased cerebral blood volume (C) and flow (D), indicating a favourable penumbral pattern.

2A,B), while only a limited area showed a decreased cerebral blood volume (CBV) and flow (Figure 2C,D), indicating a favourable penumbral pattern¹⁹.

After the patient and his family were informed in detail about the risks, it was decided to treat the patient with IVT four hours after onset of symptoms (0.9 mg/kg recombinant tissue plasminogen activator). Because this treatment did not result in a rapid improvement of symptoms and based on careful analysis of imaging features showing only a small area of decreased CBV with good collateral supply, our patient underwent subsequent endovascular treatment five hours after stroke onset. After puncture of the right common femoral artery, catheterization of the left common carotid artery was performed using a 5F Guide Softip Guide Catheter (Boston Scientific, Natick, MA,

USA). Digital subtraction angiography (DSA) confirmed the left MCA occlusion and also showed three small fusiform M3 aneurysms (Figure 3A). The left ICA was catheterized without any signs of occlusion or dissection, which confirmed our diagnosis of an ICA pseudo-occlusion¹⁸. Mechanical thrombectomy was performed with the Solitaire Flow Restoration device (Covidien/EV3, Dublin, Ireland) which required only one pass and resulted in successful recanalization, TICI (Thrombolysis in Cerebral Infarction) grade 2b (Figure 3B). The puncture site was treated with ten minutes of manual compression. The next day a central retinal artery occlusion was noted on the left side. Echocardiography showed a mass in the right as well as left atrium, suspected for atrial myxoma (Figure 4). Follow-up brain imaging showed a limited area of ischaemia in the re-



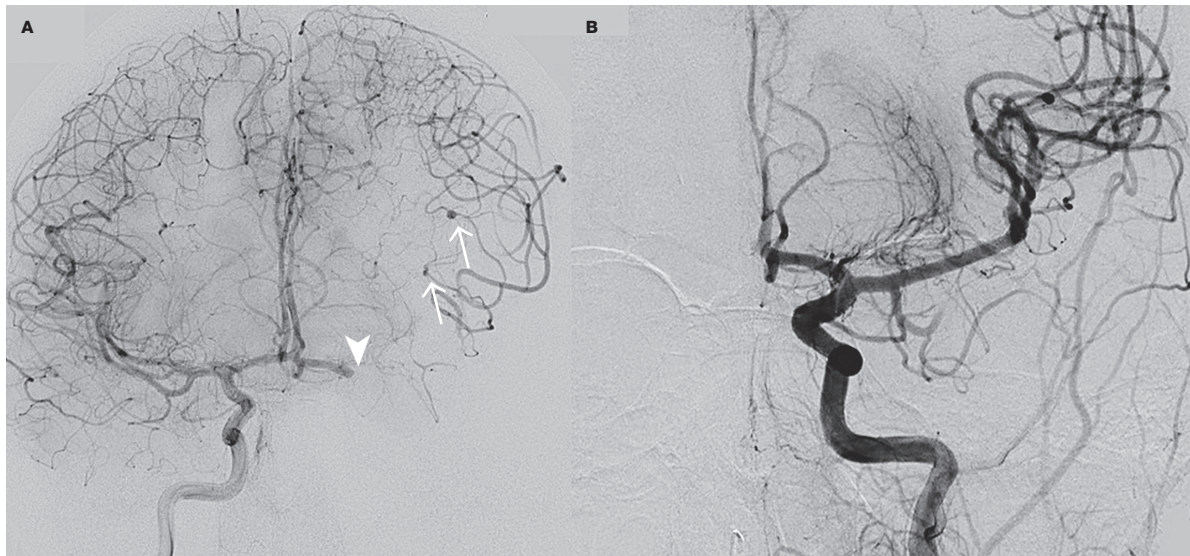

Figure 3 A) Digital subtraction angiography of the right internal carotid artery shows a left middle cerebral artery occlusion (arrowhead) as well as distal middle cerebral artery micro-aneurysms (arrows). B) Digital subtraction angiography after mechanical thrombectomy, TICI grade 2b.

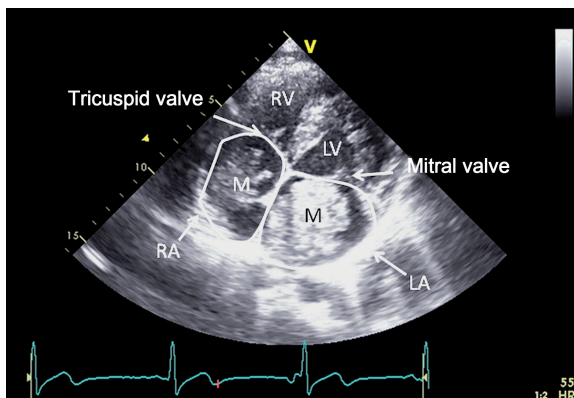

Figure 4 Cardiac ultrasound, apical 4 chamber view, shows a mass in the right as well as the left atrium (M), which turned out to be a myxoma (RV=right ventricle LV=left ventricle).

gion of the basal ganglia, parietal cortex and mesencephalon on the left side, without evidence of haemorrhage (Figure 5). Twenty-four hours after presentation our patient underwent open-heart surgery and the mass was successfully removed without further complications. Pathological examination confirmed the diagnosis of myxoma. Since the patient had patchy blue pigmented lesions on his foot, Carney syndrome was suspected. Genetic analysis showed a (*de novo*) causative mutation of protein kinase A regulatory subunit-1-alpha gene (PRKAR1A) on chromosome 17, which resulted in the final diagnosis of Carney complex type 1, characterized by occurrence of atrial myxomas, skin abnormalities and endocrine tumours.

Neurological improvement was noted after

mechanical thrombectomy, in which the aphasia disappeared and there was only a mild remaining weakness of the right arm and leg. Visual loss of the left eye, however, persisted. The patient was referred to an ambulant rehabilitation program and later returned to school. At three-month follow-up the Paediatric NIHSS score was 5 and the modified Rankin scale was 2, corresponding to slight disability.

Discussion

The current treatment for children with acute ischaemic stroke is difficult because of age-related differences in the coagulation and fibrinolytic systems, different stroke pathophysiology compared to adults and lack of rand-

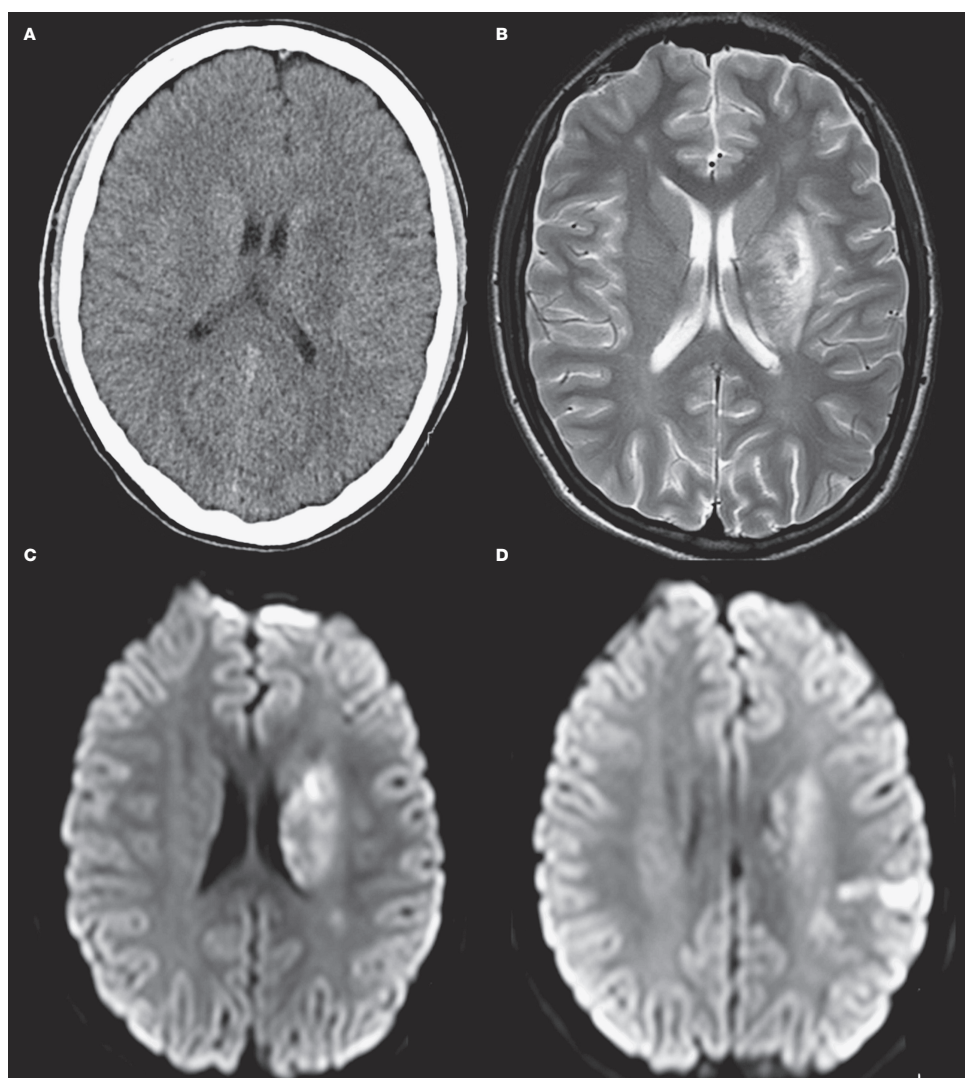

Figure 5 A) Axial CT scan at day 1 shows a limited area of infarction in the left basal ganglia. T2 weighted (B) and diffusion-weighted (C,D) MRI at day 7: images show a limited area of infarction in the left basal ganglia and parietal cortex. A limited area of infarction was also noticed in the mesencephalon, not shown in this figure.

omized controlled trials in the young population^{4,20}. Based on a review of the scarce literature covering endovascular acute ischaemic stroke therapy in children, mechanical approaches seem safer than treatment with intra-arterial tissue plasminogen activator because of a lower haemorrhage rate²¹. Recently published cases of paediatric acute ischaemic stroke treated with mechanical endovascular therapies suggested that the use of endovascular treatment can be beneficial^{22,23}. Successful and safe bridging therapy with IV tPA followed by mechanical thrombectomy in paediatric stroke has also been reported previously²⁴. Until data from randomised trials are available to support the use of endovascular thrombolytic therapies in children with ischaemic stroke, the management of these challenging cases must

be individualized²¹, taking into consideration the stroke aetiology, the natural history of the disease, the clinical status, imaging features and the experience of the neurointerventional team.

Cardiac disease, which constitutes a potentially modifiable risk factor, is identified in almost a third of children with acute ischaemic stroke²⁵. Often the diagnosis of cardiac embolism is not made before acute stroke treatment is started. Patients with cardiac myxoma usually present with one or more of the triad of embolism, both cerebral and peripheral, intracardiac obstruction, and constitutional symptoms like fever and weight loss. Recurrent multiple purpuric patches on the palms or soles can be an important clue to the diagnosis of a cardiac myxoma²⁶, which allows for early diagnosis if recognized. Neurologic manifestations of atrial

myxomas are frequent and have been reported in 25-45% of cases, of which embolic stroke is the most common manifestation^{27,28}. Emboli from atrial myxoma are composed of thrombus, neoplasm, or a composite of both. Thrombotic emboli are rich in fibrin, similar to other cardiac sources and are likely to be amenable to thrombolysis. The response of a myxomatous embolism to thrombolysis is unpredictable¹⁴ and tumour emboli from myxoma are unlikely to lyse with thrombolytic therapy⁷. In general, prompt resection of a myxoma is required because of the risk of embolization or cardiovascular complications, including sudden death. The results of surgical resection are generally good, with low peri-operative mortality rates^{29,30}.

Our patient was almost 15 years old, had severe neurological deficits with an acute large vessel occlusion of undetermined cause at presentation, good collateral status and a suggestion of a large area of salvageable brain. Since there is no consensus in the guidelines⁵ regarding the use of thrombolysis for older adolescents, we employed IVT in accordance with the eligibility criteria as used in adults. Because of failure of intravenous thrombolysis and the presence of a favourable imaging pattern, endovascular treatment with a second-generation stent-based thrombectomy device was initiated.

In the present case, the central retinal artery occlusion was likely not related to the endovascular treatment because of a more than four-hour time difference between procedure and

event. Moreover follow-up MR angiography excluded carotid artery dissection. The visual loss could have been a result of subsequent cardiac embolization^{12,31} suggesting a high recurrent stroke risk and in the absence of cerebral haemorrhage an indication for urgent cardiac surgery.

Finally, our report confirms the previously documented association between atrial myxoma in younger patients and the formation of multiple cerebral micro-aneurysms⁶. The distal location, fusiform shape and multiplicity are typical for myxomatous aneurysms³². To our knowledge, this is the first report in which safe IVT has been described in the presence of multiple micro-aneurysms associated with cardiac myxoma. The presence of myxoma-related micro-aneurysms and the composition of myxomatous emboli could argue against treatment with thrombolytics, while mechanical thrombectomy may carry less risk and have potentially more benefit in such cases. To further investigate the efficacy and safety of thrombolysis and thrombectomy in acute paediatric stroke, collaboration across institutes is needed.

Acknowledgment

The authors thank Arno AW Roest, MD PhD, Paediatric Cardiologist, Department of Paediatric Cardiology, Leiden University Medical Centre, for his assistance in the preparation of this manuscript.

References

- 1 Broderick J, Talbot GT, Prenger E, et al. Stroke in children within a major metropolitan area: the surprising importance of intracerebral hemorrhage. *J Child Neurol*. 1993;8(3):250-255. doi:10.1177/088307389300800308.
- 2 Giroud M, Lemesle M, Gouyon JB, et al. Cerebrovascular disease in children under 16 years of age in the city of Dijon, France: a study of incidence and clinical features from 1985 to 1993. *J Clin Epidemiol*. 1995; 48(11): 1343-1348. doi: 10.1016/0895-4356(95)00039-9.
- 3 Steinlin M, Pfister I, Pavlovic J, et al. The first three years of the Swiss Neuropaediatric Stroke Registry (SNPSR): a population-based study of incidence, symptoms and risk factors. *Neuropediatrics*. 2005; 36(2): 90-97. doi: 10.1055/s-2005-837658.
- 4 Simma B, Holiner I, Luetschg J. Therapy in pediatric stroke. *Eur J Pediatr*. 2013; 172(7): 867-875. doi: 10.1007/s00431-012-1863-9.
- 5 Roach ES, Golomb MR, Adams R, et al. Management of stroke in infants and children: a scientific statement from a Special Writing Group of the American Heart Association Stroke Council and the Council on Cardiovascular Disease in the Young. *Stroke*. 2008; 39(9): 2644-2691. doi: 10.1161/STROKEAHA.108.189696.
- 6 Sabolek M, Bachus-Banaschak K, Bachus R, et al. Multiple cerebral aneurysms as delayed complication of left cardiac myxoma: a case report and review. *Acta Neurol Scand*. 2005; 111(6): 345-350. doi: 10.1111/j.1600-0404.2005.00413.x.
- 7 Chong JY, Vraniak P, Etienne M, et al. Intravenous thrombolytic treatment of acute ischemic stroke associated with left atrial myxoma: a case report. *J Stroke Cerebrovasc Dis*. 2005; 14(1): 39-41. doi: 10.1016/j.jstrokecerebrovasdis.2004.09.002.
- 8 Acampa M, Tassi R, Guideri F, et al. Safety of intravenous thrombolysis in ischemic stroke caused by left atrial myxoma. *Curr Drug Saf*. 2011; 6(5): 343-345. doi: 10.2174/157488611798918665.
- 9 da Silva IR, de Freitas GR. Is it safe to proceed with thrombolytic therapy for acute ischemic stroke in a patient with cardiac myxoma? Case report and review of the literature. *Eur Neurol*. 2012; 68(3): 185-186. doi: 10.1159/000340019.

- 10 Ibrahim M, Iliescu C, Safi HJ, et al. Biatrial myxoma and cerebral ischemia successfully treated with intravenous thrombolytic therapy and surgical resection. *Tex Heart Inst J*. 2008; 35 (2): 193-195.
- 11 Nagy CD, Levy M, Mulhearn TJ, et al. Safe and effective intravenous thrombolysis for acute ischemic stroke caused by left atrial myxoma. *J Stroke Cerebrovasc Dis*. 2009; 18 (5): 398-402. doi: 10.1016/j.jstrokecerebrovasdis.2008.11.012.
- 12 Ong CT, Chang RY. Intravenous thrombolysis of occlusion in the middle cerebral and retinal arteries from presumed ventricular myxoma. *Stroke Res Treat*. 2010; 2011: 735057. doi: 10.4061/2011/735057.
- 13 Sun MC, Tai HC, Lee CH. Intravenous thrombolysis for embolic stroke due to cardiac myxoma. *Case Rep Neurol*. 2011; 3: 21-26. doi: 10.1159/000324095.
- 14 Bekavac I, Hanna JP, Wallace RC, et al. Intra-arterial thrombolysis of embolic proximal middle cerebral artery occlusion from presumed atrial myxoma. *Neurology*. 1997; 49 (2): 618-620. doi: 10.1212/WNL.49.2.618.
- 15 Garcia-Ptacek S, Matias-Guiu JA, Valencia-Sánchez C, et al. Mechanical endovascular treatment of acute stroke due to cardiac myxoma. *J Neurointerv Surg*. 2014; 6 (1): e1. doi: 10.1136/neurintsurg-2012-010343.
- 16 Gassanov N, Nia AM, Dahlem KM, et al. Local thrombolysis for successful treatment of acute stroke in an adolescent with cardiac myxoma. *Scientific World Journal*. 2011; 11: 891-893. doi: 10.1100/tsw.2011.90.
- 17 Yamanome T, Yoshida K, Miura K, et al. [Superselective fibrinolysis for a middle cerebral artery embolism caused by a left atrial myxoma: case report]. *No Shinkei Geka*. 2000; 28 (7): 653-658.
- 18 Marquering HA, Nederkoorn PJ, Beenen LF, et al. Carotid pseudo-occlusion on CTA in patients with acute ischemic stroke: A concerning observation. *Clin Neurol Neurosurg*. 2013; 115 (9): 1591-1594. doi: 10.1016/j.clineuro.2013.02.008.
- 19 Kidwell CS, Wintermark M, De Silva DA, et al. Multiparametric MRI and CT models of infarct core and favorable penumbral imaging patterns in acute ischemic stroke. *Stroke*. 2013; 44 (1): 73-79. doi: 10.1161/STROKEAHA.112.670034.
- 20 Amlie-Lefond C, deVeber G, Chan AK, et al. Use of alteplase in childhood arterial ischaemic stroke: a multicentre, observational, cohort study. *Lancet Neurol*. 2009; 8 (6): 530-536. doi: 10.1016/S1474-4422(09)70106-1.
- 21 Ellis MJ, Amlie-Lefond C, Orbach DB. Endovascular therapy in children with acute ischemic stroke: review and recommendations. *Neurology*. 2012; 79 (13 Suppl 1): S158-S164. doi: 10.1212/WNL.0b013e31826958bf.
- 22 Tatum J, Farid H, Cooke D, et al. Mechanical embolectomy for treatment of large vessel acute ischemic stroke in children. *J Neurointerv Surg*. 2013; 5 (2): 128-134. doi: 10.1136/neurintsurg-2011-010100.
- 23 Sainz de la Maza S, Felipe AD, Matute MC, et al. Acute ischemic stroke in a 12-year-old successfully treated with mechanical thrombectomy. *J Child Neurol*. 2014; 29 (2): 269-273. doi: 10.1177/0883073813509889.
- 24 Fink J, Sonnenborg L, Larsen LL, et al. Basilar artery thrombosis in a child treated with intravenous tissue plasminogen activator and endovascular mechanical thrombectomy. *J Child Neurol*. 2013; 28 (11): 1521-1526. doi: 10.1177/0883073812460334.
- 25 Mackay MT, Wiznitzer M, Benedict SL, et al. Arterial ischemic stroke risk factors: the International Pediatric Stroke Study. *Ann Neurol*. 2011; 69 (1): 130-140. doi: 10.1002/ana.22224.
- 26 Lee HJ, Park JY, Kim YS, et al. Cardiac myxoma diagnosed by signs of purpuric macules on both palms and soles. *Ann Dermatol*. 2012; 24 (3): 337-340. doi: 10.5021/ad.2012.24.3.337.
- 27 Ekinci EI, Donnan GA. Neurological manifestations of cardiac myxoma: a review of the literature and report of cases. *Intern Med J*. 2004; 34 (5): 243-249. doi: 10.1111/j.1444-0903.2004.00563.x.
- 28 Pinede L, Duhaut P, Loire R. Clinical presentation of left atrial cardiac myxoma. A series of 112 consecutive cases. *Medicine (Baltimore)*. 2001; 80 (3): 159-172. doi: 10.1097/00005792-200105000-00002.
- 29 Keeling IM, Oberwalder P, Anelli-Monti M, et al. Cardiac myxomas: 24 years of experience in 49 patients. *Eur J Cardiothorac Surg*. 2002; 22 (6): 971-977. doi: 10.1016/S1010-7940(02)00592-4.
- 30 Selkane C, Amahzoune B, Chavanis N, et al. Changing management of cardiac myxoma based on a series of 40 cases with long-term follow-up. *Ann Thorac Surg*. 2003; 76 (6): 1935-1938. doi: 10.1016/S0003-4975(03)01245-1.
- 31 Rafuse PE, Nicolle DA, Hutnik CM, et al. Left atrial myxoma causing ophthalmic artery occlusion. *Eye (Lond)*. 1997; 11 (Pt 1): 25-29. doi: 10.1038/eye.1997.5.
- 32 Tamuleviciute E, Taeshineetanakul P, Terbrugge K, et al. Myxomatous aneurysms: a case report and literature review. *Interv Neuroradiol*. 2011; 17 (2): 188-194.

Ido van den Wijngaard, MD
 Department of Neurology
 Leiden University Medical Center
 PO box 9600
 2300 RC Leiden, the Netherlands
 Tel.: +31-71-5262197
 Fax: +31-71-5248253
 E-mail: wijngaardido@gmail.com