

ORIGINAL ARTICLE

An adult zebrafish model for *Laribacter hongkongensis* infection: Koch's postulates fulfilled

Jun Xie¹, Jia-Bei He¹, Jia-Wei Shi², Qiang Xiao³, Ling Li³ and Patrick CY Woo⁴

Laribacter hongkongensis is a gram-negative emerging bacterium associated with invasive bacteremic infections in patients with liver disease and fish-borne community-acquired gastroenteritis and traveler's diarrhea. Although the complete genome of *L. hongkongensis* has been sequenced, no animal model is available for further study of its pathogenicity mechanisms. In this study, we showed that adult zebrafish infected with *L. hongkongensis* by immersion following dermal abrasion or intraperitoneal injection suffered mortality in a dose-dependent manner, with lethal dose 50 (LD50) of 2.1×10^4 and 1.9×10^4 colony-forming units (CFU)/mL, respectively. All mortalities occurred in the first four days post-infection. Zebrafish that died showed characteristic clinicopathological features: swimming near water surface, marked lethargy and sidestroke; abdominal hemorrhage, ulcers and marked swelling with ascites; and hydropic degeneration and necrosis of hepatocytes around central vein and inflammatory cells infiltration. *L. hongkongensis* was recovered from the ascitic fluid and tissues of zebrafish that died. Of the 30 zebrafish infected with 2.1×10^4 CFU/mL (LD50) *L. hongkongensis* isolated from dead zebrafish using the immersion following dermal abrasion method, 18 (60%) died. All zebrafish that died also showed the characteristic clinical and pathological features. Histopathological studies also showed dilation of hepatic central vein and hydropic degeneration. *L. hongkongensis* was isolated from the zebrafish that died. The Koch's postulates for *L. hongkongensis* as an infectious agent have been fulfilled. This highly reproducible and effective zebrafish model is of crucial importance for future studies on virulence factors for *L. hongkongensis* infection.

Emerging Microbes and Infections (2014) 3, e73; doi:10.1038/emi.2014.73; published online 22 October 2014

Keywords: animal model; infection; *Laribacter hongkongensis*

INTRODUCTION

Laribacter hongkongensis is a facultative anaerobic gram-negative bacterium of the *Neisseriaceae* family.¹ The bacterium was initially discovered from the blood and thoracic empyema pus cultures in a patient with alcoholic liver cirrhosis.² Subsequently, it was also isolated from the blood culture of another patient with Wilson's disease and liver cirrhosis.³ Recently, the first fatal case associated with *L. hongkongensis* infection in a patient with colonic carcinoma with liver metastasis has been described.⁴ In addition to invasive blood stream infections, *L. hongkongensis* is also isolated from fecal samples of patients with community-acquired gastroenteritis and traveler's diarrhea and is found to be associated with these clinical conditions.^{5–10} Travel histories from patients suggested that *L. hongkongensis* is globally distributed.^{2,3,5–7,11} *L. hongkongensis* is most abundantly isolated from the intestinal samples of commonly consumed freshwater fish of the carp family, such as grass carps and big head carps.^{6,12–16} Moreover, it has also been found in drinking water reservoirs, Chinese tiger frogs and little egrets.^{14,15,17–19} Molecular typing experiments by pulsed-field gel electrophoresis and multilocus sequence analysis revealed that the *L. hongkongensis* strains isolated from patients and fish formed different clusters, which suggested that some clones may be more virulent or better adapted to the intestinal environment of human.^{12,20} Although the complete genome of *L. hongkongensis* has been sequenced²¹ and its

acid resistance mechanisms revealed recently,²² currently there is no animal model available for further study of its pathogenicity and virulence mechanisms.

Zebrafish has been established as an animal model for the study of a variety of pathogenic bacteria, such as *Mycobacterium tuberculosis*, *Mycobacterium marinum*, *Staphylococcus aureus*, *Streptococcus agalactiae* and *Salmonella* Typhimurium.^{23–27} Since *L. hongkongensis* is abundantly found in freshwater fish of the carp family and zebrafish is also a carp, we hypothesized that zebrafish could be used as an animal model for *L. hongkongensis* infection. In this article, we report the results on the use of different routes of infection and the associated clinical features and histopathological changes in using an adult zebrafish model for *L. hongkongensis* infection.

MATERIALS AND METHODS

Ethical statement

All experimental protocols and animals used in this research were approved by the Ethical Committee of Southern Medical University (2013-062).

Bacterial strain and culture conditions

Wild-type *L. hongkongensis* HLHK9, a clinical strain isolated from a patient with severe gastroenteritis in Hong Kong, for which the complete genome has been sequenced,²¹ was used in all experiments. *L. hongkongensis* was grown in tryptic soy broth overnight at 37 °C

¹The Second Clinical Medical College, Southern Medical University, Guangzhou 510515, Guangdong Province, China; ²The First Clinical Medical College, Southern Medical University, Guangzhou 510515, Guangdong Province, China; ³Biosafety Level-3 Laboratory, School of Public Health and Tropical Medicine, Southern Medical University, Guangzhou 510515, Guangdong Province, China and ⁴State Key Laboratory of Emerging Infectious Diseases, Department of Microbiology, The University of Hong Kong, Hong Kong, China

Correspondence: L Li; PCY Woo

E-mail: liling@smu.edu.cn; pcywoo@hkucc.hku.hk

Received 17 June 2014; revised 20 August 2014; accepted 21 August 2014

with shaking. Overnight culture was diluted 1 : 10 in tryptic soy broth and was further incubated at 37 °C with shaking (200 rpm) until logarithmic phase ($OD_{600\text{ nm}}$ of 1.0). Bacterial cells were washed with phosphate-buffered saline (PBS) three times before infection. *Escherichia coli* ATCC11775 was used as control and was cultured and prepared in the same way as *L. hongkongensis*.

Zebrafish care and maintenance

Healthy wild-type adult zebrafish were kindly provided by Professor Wen-Qing Zhang, Southern Medical University, Guangzhou, China. Their body lengths were 2.7 ± 0.3 cm and weights were 0.3–0.4 g. The zebrafish were reared in water circulation and aeration system with the water temperature maintained at 28 ± 1 °C with a flow rate of 150 L/min, as described in the Westerfield method.²⁸ All experiments were commenced only when the mortality rate of zebrafish was <2% for at least one week. Feeding was stopped 24 h before all experiments.

Zebrafish infection by *L. hongkongensis*

Zebrafish were infected by *L. hongkongensis* using three different methods with *E. coli* and PBS as controls. All experiments were performed in triplicate. Lethal dose 50 (LD50) was calculated by the improved Karber's method in IBM SPSS Statistics version 19.

Exposure by immersion

Five groups of zebrafish (20 per group) were immersed in *L. hongkongensis* at 2.4×10^4 colony-forming units (CFU)/mL, 2.4×10^5 CFU/mL and 2.4×10^6 CFU/mL, *E. coli* at 2.4×10^6 CFU/mL, or PBS respectively for 5 h. The five groups were then kept in five separate 3-L aquaria and observed for 21 days.

Exposure by immersion following dermal abrasion

Nine groups of zebrafish (20 per group) were anesthetized in 160 µg/mL tricaine (MS-222). Each anesthetized zebrafish was lightly scraped along the lateral surface behind the pectoral fins with a sterile scalpel to remove several scales and scratch the underlying dermis with a technique described by Neely et al.^{29,30} After recovery from anesthesia, the nine groups of zebrafish were immersed in *L. hongkongensis* at 2.4×10^2 CFU/mL, 2.4×10^3 CFU/mL, 2.4×10^4 CFU/mL, 2.4×10^5 CFU/mL, 2.4×10^6 CFU/mL and 2.4×10^7 CFU/mL, *E. coli* at 2.4×10^6 CFU/mL and 2.4×10^4 CFU/mL, or PBS respectively for 10 min. The nine groups were then kept in nine separate 3-L aquaria and observed for 21 days.

Exposure by intraperitoneal injection

Nine groups of zebrafish (20 per group) were anesthetized in 160 µg/mL tricaine (MS-222). After anesthetization, the zebrafish of the nine groups were injected intraperitoneally with *L. hongkongensis* at 2.4×10^2 CFU/mL, 2.4×10^3 CFU/mL, 2.4×10^4 CFU/mL, 2.4×10^5 CFU/mL, 2.4×10^6 CFU/mL and 2.4×10^7 CFU/mL, *E. coli* at 2.4×10^6 CFU/mL and 2.4×10^4 CFU/mL, or PBS respectively. The nine groups were then kept in nine separate 3-L aquaria and observed for 21 days.

Histological studies

Two zebrafish from each group were sampled for histological studies at their deaths. The zebrafish were dissected into four parts: head, chest/abdomen, hip and tail and each part was fixed in 10 mL of neutral buffered 10% formalin. After 24 h, the fixative was replaced with 10 mL of fresh buffered 10% (v/v) formalin and the fixed samples were stored at 4 °C and embedded in paraffin. Paraffin-embedded sections were stained with hematoxylin–eosin and were examined using a Nikon Eclipse TE2000-U inverted microscope.

Recovery and identification of *L. hongkongensis*

Two zebrafish from each group were sampled for recovery of *L. hongkongensis* at their deaths. Ascitic fluid was aspirated and the wounds, livers and pancreas were separately homogenized in 10 mL of tryptic soy broth using a stomacher (Lab Blender 400; Tekmar, Cincinnati, OH, USA). The ascitic fluid and homogenized tissues were plated on cefoperazone MacConkey agar and incubated at 37 °C for 24 h.³¹ For zebrafish that survived, the livers and pancreas of two zebrafish from each group were also sampled for recovery of *L. hongkongensis* at day 21 using the method as described above.

Suspected bacterial isolates were identified phenotypically by standard conventional biochemical methods.^{2,6} Isolates suspected to be *L. hongkongensis* were subject to partial 16S rRNA gene amplification using *L. hongkongensis*-specific primers designed using the Primer 3 program.³² For bacterial DNA extraction, 80 µL of NaOH (0.05 M) was added to 20 µL of bacterial cells suspended in distilled water and the mixture was incubated at 60 °C for 45 min, followed by addition of 6 µL of Tris-HCl (pH 7.0), achieving a final pH of 8.0. The resultant mixture was diluted $\times 100$ and 5 µL of the diluted extract was used for polymerase chain reaction (PCR).

For PCR amplification, DNase I-treated distilled water and PCR master mix (which contains deoxynucleoside triphosphates, PCR buffer, and *Taq* polymerase) were used in all PCR reactions by adding 1 U of DNase I (Invitrogen, Grand Island, New York, USA) to 40 µL of distilled water or PCR master mix, incubating the mixture at 25 °C for 15 min and subsequently at 95 °C for 10 min to inactivate the DNase I. The bacterial DNA extract and control were amplified with 0.5 µM primers (5'-TTG AGG GTG CCC GAA AGG GA-3' and 5'-CTA CCC ACT TCT GGC GGA TT-3') (Gibco BRL, Rockville, MD, USA). The PCR mixture (50 µL) contained bacterial DNA, PCR buffer (10 mM Tris-HCl, pH 8.3, 50 mM KCl, 2 mM MgCl₂ and 0.01% gelatin), 200 µM of each deoxynucleoside triphosphates and 1.0 U *Taq* polymerase (Boehringer, Mannheim, Germany). The mixtures were amplified in 30 cycles of 94 °C for 30 s, 55 °C for 30 s and 72 °C for 1 min, and a final extension at 72 °C for 5 min in an automated thermal cycler (Perkin-Elmer Cetus, Gouda, The Netherlands). DNase I-treated distilled water was used as the negative control. 10 µL of each amplified product was electrophoresed in 1.0% (w/v) agarose gel, with a molecular size marker (DL1000 DNA Marker; TaKaRa Biotechnology, Dalian, China) in parallel. Electrophoresis in Tris-borate-EDTA buffer was performed at 100 V for 1.5 h. The gel was stained with ethidium bromide (0.5 µg/mL) for 15 min, rinsed and photographed under ultraviolet light illumination.

Infection of zebrafish using *L. hongkongensis* isolated from dead zebrafish

An isolate of *L. hongkongensis* recovered from the liver of a zebrafish infected by immersion following dermal abrasion was cultured using the method as described above. Two groups of zebrafish (30 per group) were infected with an LD50 of this *L. hongkongensis* isolate or PBS using the immersion following dermal abrasion method as described above. Histological studies and recovery and identification of *L. hongkongensis* were performed as described above.

RESULTS

Zebrafish infection by *L. hongkongensis*

Exposure by immersion. No mortality was observed in all three groups of zebrafish infected with the three different doses of *L. hongkongensis* and the control groups.

Exposure by immersion following dermal abrasion. Zebrafish infected with *L. hongkongensis* by immersion following dermal abrasion suffered

mortality in a dose-dependent manner (Figure 1A). No mortality was observed for zebrafish infected with 2.4×10^2 CFU/mL *L. hongkongensis* whereas the mortality was 100% for zebrafish infected with 2.4×10^7 CFU/mL *L. hongkongensis*. All mortalities occurred in the first four days post-infection. Zebrafish infected with high concentrations of *L. hongkongensis* died more quickly than those infected with intermediate or low concentrations of *L. hongkongensis*. The LD50 was 2.1×10^4 (95% confidence interval: 1.9×10^4 – 2.4×10^4) CFU/mL (Figure 1B). No mortality was observed in the control groups.

Exposure by intraperitoneal injection. Zebrafish infected with *L. hongkongensis* by intraperitoneal injection suffered mortality in a dose-dependent manner (Figure 1C). No mortality was observed for zebrafish infected with 2.4×10^2 CFU/mL *L. hongkongensis*, whereas the mortality was 100% for zebrafish infected with 2.4×10^7 CFU/mL *L. hongkongensis*. All mortalities occurred in the first four days post-infection. Zebrafish infected with high concentrations of *L. hongkongensis* died more quickly than those infected with intermediate or low concentrations of *L. hongkongensis*. The LD50 was 1.9×10^4 (95% confidence interval: 1.7×10^4 – 2.2×10^4) CFU/mL (Figure 1D). No mortality was observed in the control groups.

Clinical and pathological features associated with *L. hongkongensis* infection

Irrespective of the route of infection, all zebrafish that died swam near the surface of the water and showed marked lethargy and sidestroke before their deaths. In addition, they all developed characteristic abdominal hemorrhage, ulcers and marked swelling with ascites (Figure 2).

Histological studies

Histological sections of the livers of the dead zebrafish infected with 2.4×10^4 – 2.4×10^7 CFU/mL *L. hongkongensis* by immersion following dermal abrasion or intraperitoneal injection showed mild congestion and dilation of the hepatic central vein (Figure 3A), moderate hydropic degeneration and vague demarcation of hepatocytes. In addition, for the dead zebrafish infected with 2.4×10^6 and 2.4×10^7 CFU/mL *L. hongkongensis* by either method, structural disorder of hepatic lobules, atrophy and necrosis of hepatocytes, mild congestion and dilation in hepatic sinusoid with abundant inflammatory cells were also observed (Figure 3B and Supplementary Figure S1). For the dead zebrafish infected with 2.4×10^3 CFU/mL *L. hongkongensis* by either methods, mild

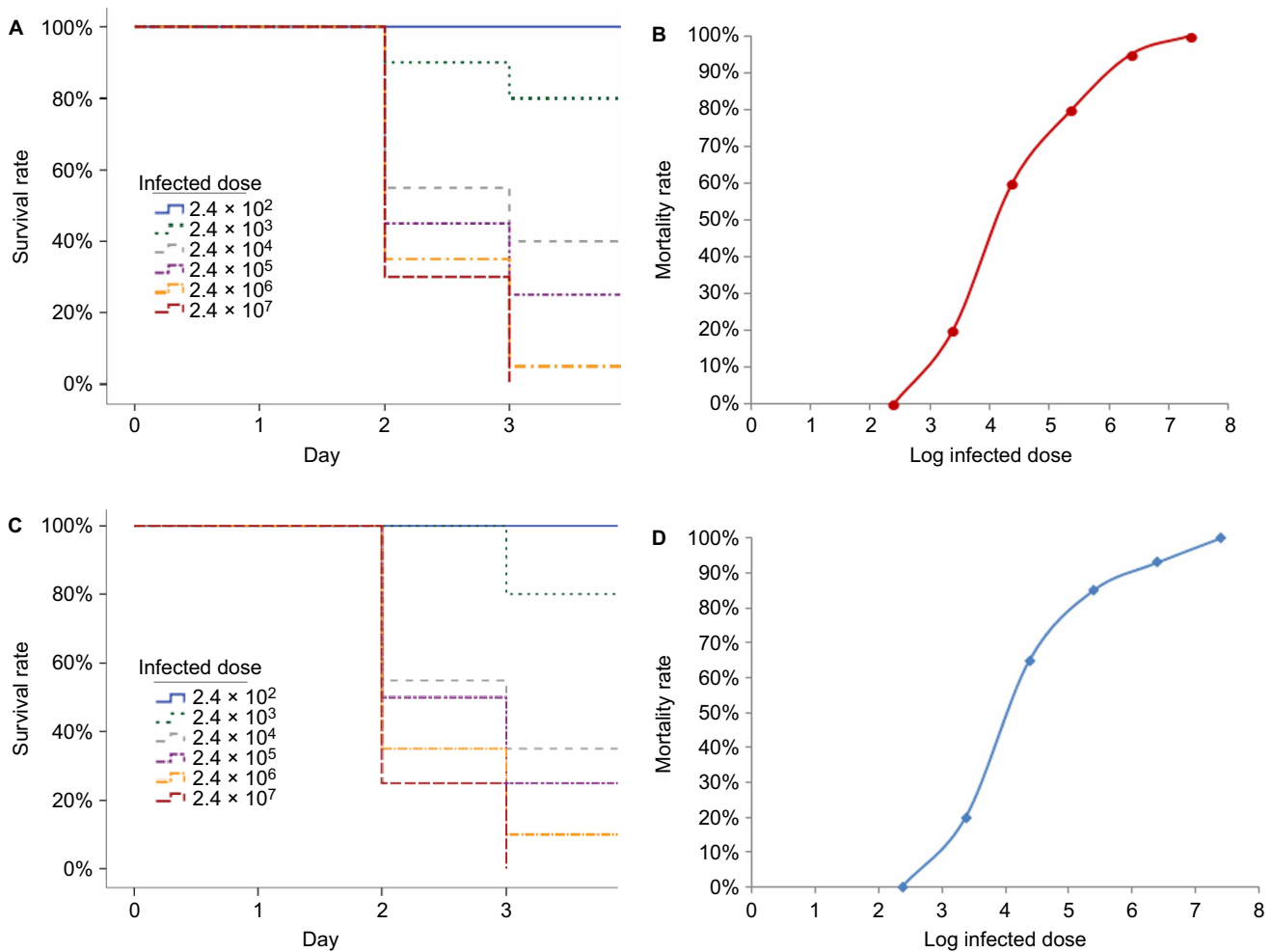

Figure 1 Survival of zebrafish infected with graded doses of *L. hongkongensis* by immersion following dermal abrasion and intraperitoneal injection. (A) Survival curve of zebrafish after *L. hongkongensis* infection by immersion following dermal abrasion. (B) Plot of zebrafish mortality after *L. hongkongensis* infection by immersion following dermal abrasion against logarithm of infected doses of *L. hongkongensis*. (C) Survival curve of zebrafish after *L. hongkongensis* infection by intraperitoneal injection. (D) Plot of zebrafish mortality after *L. hongkongensis* infection by intraperitoneal injection against logarithm of infected doses of *L. hongkongensis*. All results are expressed as mean of three experiments.

Figure 2 Zebrafish after *L. hongkongensis* infection. (A and C) Lateral and ventral views of zebrafish two days after *L. hongkongensis* infection by immersion following dermal abrasion, showing abdominal hemorrhage and marked swelling with ascites. (B and D) Lateral and ventral views of zebrafish two days after *E. coli* infection by immersion following dermal abrasion.

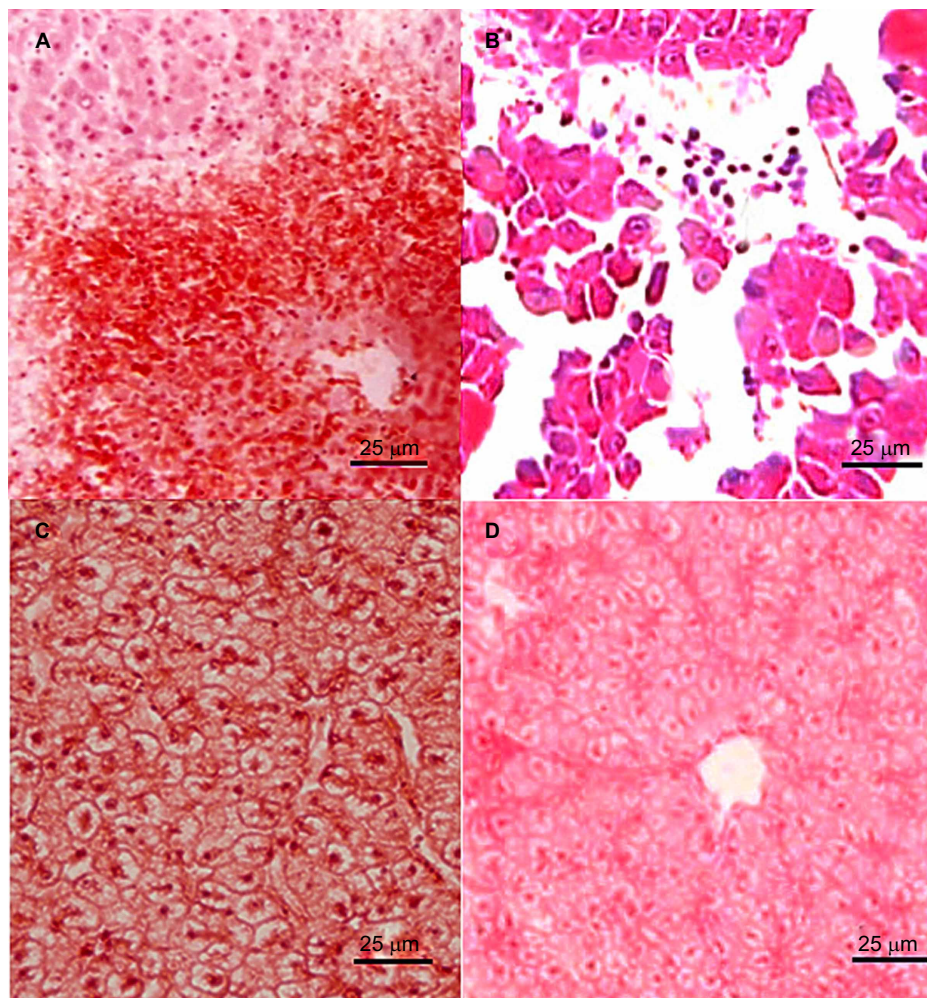

Figure 3 Histopathological changes in liver sections of zebrafish two days after *L. hongkongensis* infection by immersion following dermal abrasion. (A) Necrosis of hepatocytes and infiltration of inflammatory cells around the central vein. (B) Structural disorder of hepatic lobules with detachment of several groups of hepatocytes; necrosis and apoptosis of hepatocytes and dilatation of hepatic sinusoid with abundant inflammatory cells. (C) Hydropic degeneration with swollen and edematous hepatocytes. (D) No obvious changes were observed in liver sections of zebrafish two days after *E. coli* infection by immersion following dermal abrasion.

hydropic degeneration of hepatocytes was observed (Figure 3C). No obvious changes were observed in the other organs. No obvious changes were observed in the liver sections of zebrafish infected with *E. coli* (Figure 3D).

Recovery and identification of *L. hongkongensis*

For the zebrafish that died, abundant bacterial colonies in pure culture were recovered from the ascitic fluid and homogenized tissues on cefoperazone MacConkey agar. These bacteria were gram-negative, S-shaped, motile and catalase, cytochrome oxidase, urease and arginine dihydrolase positive. Partial 16S rRNA gene amplification using *L. hongkongensis*-specific primers resulted in specific bands at 424 bp for all colonies tested (Figure 4 and Supplementary Figure S2). No *L. hongkongensis* was recovered from the homogenized tissues of zebrafish that survived because the bacteria have been cleared by the host's immune system over time.

Infection of zebrafish using *L. hongkongensis* isolated from dead zebrafish

Eighteen (60%) out of 30 zebrafish died over a period of 21 days after they were infected with 2.1×10^4 CFU/mL (LD50) *L. hongkongensis* using the immersion following dermal abrasion method. All zebrafish that died showed characteristic features of swimming near the surface of the water, marked lethargy and sidestroke before their deaths as well as abdominal hemorrhage, ulcers and marked swelling with ascites. Histopathological studies showed dilation of hepatic central vein and hydropic degeneration. *L. hongkongensis* was isolated from the zebrafish that died.

DISCUSSION

We have developed an animal model for *L. hongkongensis* infection using adult zebrafish, which have fulfilled Koch's postulates. In the last decade, zebrafish has been used as an animal model to study mammalian infections caused by a variety of gram-positive and gram-negative bacterial pathogens. In this study, we showed that *L. hongkongensis* was recovered in abundance and in pure culture from all sampled zebrafish that died, but the bacterium was not recovered in zebrafish that did not die. When an isolate of *L. hongkongensis* recovered from the zebrafish was used to infect another group of healthy zebrafish, it caused disease with the same characteristic clinical, pathological and histopathological features. *L. hongkongensis* was re-isolated from the zebrafish that died. It is of note that two different methods, immersion following dermal abrasion or intraperitoneal injection of *L. hongkongensis*, could be successfully used to infect the zebrafish. For the method of intraperitoneal injection, the dose of *L. hongkongensis* can be precisely controlled, whereas the immersion following dermal abrasion method can provide a more

natural way of *L. hongkongensis* infection but the exact amount of *L. hongkongensis* that enters the zebrafish is difficult to ascertain.

Underlying liver pathologies are risk factors for invasive *L. hongkongensis* infections in human, whereas the liver is the main target organ for *L. hongkongensis* infection in zebrafish. As for human invasive infections, *L. hongkongensis* was first discovered from the blood culture of a patient with alcoholic liver cirrhosis and ascites.² Recently, *L. hongkongensis* was isolated from the blood culture of another patient with liver cirrhosis due to Wilson's disease.³ Since *L. hongkongensis* was acquired through the oral route as it is associated with community-acquired gastroenteritis and traveler's diarrhea, intestinal mucosal edema and local immunosuppression secondary to portal venous congestion vasculopathy due to liver cirrhosis in these patients predisposed the patients to *L. hongkongensis* invasion through the gastrointestinal mucosa. Interestingly, in the present animal model, *L. hongkongensis* also predominantly caused pathological changes in the livers of the zebrafish. In zebrafish infected either by immersion following dermal abrasion or intraperitoneal injection, the animals developed hydropic degeneration, necrosis and apoptosis of hepatocytes, hepatic central vein dilation and hepatic sinusoid dilation with infiltration of abundant inflammatory cells. These were associated with abdominal hemorrhage, ulcers and marked swelling with ascites as well as swimming near surface of water, marked lethargy and sidestroke. In zebrafish, abdominal hemorrhage, ulcers and ascites have been reported to be associated with severe infections due to other gram-negative bacteria, such as *Aeromonas hydrophila* and *Pseudomonas aeruginosa*,^{33,34} whereas swimming near the surface of water, marked lethargy and sidestroke are common symptoms that developed in moribund zebrafish.^{35,36} Of note is that only zebrafish infected with *L. hongkongensis* by immersion following dermal abrasion and intraperitoneal injection, but not immersion, developed disease and died. This indicates that an intact integument is a very important defense mechanism for *L. hongkongensis* infection in adult zebrafish,²⁹ and *L. hongkongensis* cannot infect adult zebrafish through the gills or intact skin.

This zebrafish model is of crucial importance for future studies on virulence factors for *L. hongkongensis* infection. The complete genome of *L. hongkongensis* was sequenced and published in 2009.²¹ In the *L. hongkongensis* genome, genes and novel mechanisms for adaption to different temperatures and habitats were observed.^{21,37} Moreover, in addition to genes encoding putative proteins responsible for acid and bile resistance and mucosal adhesion, a number of genes encoding potential virulence factors were observed.^{21,38} These include genes encoding putative superoxide dismutase and catalases for evasion of host defense by

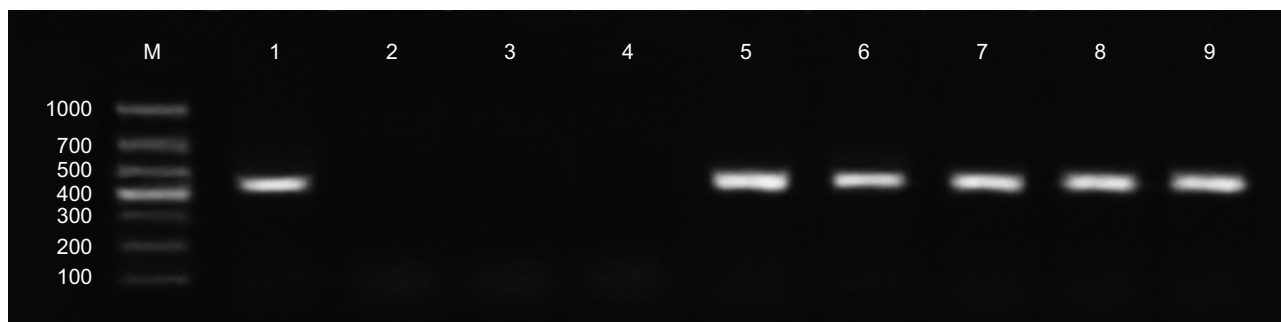

Figure 4 Identification of bacterial colonies from ascitic fluid and homogenized tissues of zebrafish infected with *L. hongkongensis* by immersion following dermal abrasion using *L. hongkongensis*-specific primers. Lane M, DL1000 DNA marker; lane 1, DNA extracted from *L. hongkongensis* HCHK9; lanes 2 and 3, ascitic fluid of two zebrafish infected with *E. coli* by immersion following dermal abrasion; lane 4, liver of zebrafish infected with *E. coli* by immersion following dermal abrasion; lanes 5–7, ascitic fluid of three zebrafish infected with *L. hongkongensis* by immersion following dermal abrasion; lanes 8 and 9, liver of zebrafish infected with *L. hongkongensis* by immersion following dermal abrasion.

decomposing superoxide and hydrogen peroxide respectively, enzymes for lipopolysaccharide biosynthesis and hence, eliciting the endotoxin response pathway, cell surface acting (RTX toxin and hemolysins) and intracellular cytotoxins (patatin-like proteins) and enzymes for tissue invasion (outer membrane phospholipase A). Although studies on the biochemical roles of these proteins are possible,³⁹ the examination of their biological role as virulence factors in a live animal has been greatly hampered by the lack of an animal model. In the present study, adult zebrafish infected by either immersion following dermal abrasion or intraperitoneal injection was shown to be a highly reproducible animal model for *L. hongkongensis* infection, with easily observable clinical, pathological and histopathological features as well as mortality in a dose-dependent manner. Since all clinicopathological features and mortalities developed in the first four days post-infection, this is a very convenient and effective animal model for studying *L. hongkongensis* pathogenesis. Potential virulence factors can therefore be easily studied by deleting the genes encoding for the potential virulence factors in wild-type *L. hongkongensis* and observing for a decrease in mortality when the isogenic mutant is used for infecting the zebrafish by either immersion following dermal abrasion or intraperitoneal injection.

ACKNOWLEDGEMENTS

We thank Professor Wen-Qing Zhang (Southern Medical University, Guangzhou, China) for provision of healthy adult zebrafish. This work is partly supported by the Guangdong Province College Students' Innovative Experiment Project (212111030).

- 1 Woo PC, Lau SK, Teng JL, Yuen KY. Current status and future directions for *Laribacter hongkongensis*, a novel bacterium associated with gastroenteritis and traveller's diarrhoea. *Curr Opin Infect Dis* 2005; **18**: 413–419.
- 2 Yuen KY, Woo PC, Teng JL, Leung KW, Wong MK, Lau SK. *Laribacter hongkongensis* gen. nov., sp. nov., a novel gram-negative bacterium isolated from a cirrhotic patient with bacteremia and empyema. *J Clin Microbiol* 2001; **39**: 4227–4232.
- 3 Kim DS, Wi YM, Choi JY, Peck KR, Song JH, Ko KS. Bacteremia caused by *Laribacter hongkongensis* misidentified as *Acinetobacter Iwoffii*: report of the first case in Korea. *J Korean Med Sci* 2011; **26**: 679–681.
- 4 Tse CW, Curreem SO, Cheung I et al. Novel MLST sequence type clustered with other sequence types of human isolates discovered in first fatal case of *Laribacter hongkongensis* bacteremia. *Emerg Microbes Infect* 2014; **3**: e41.
- 5 Woo PC, Kuhnert P, Burnens AP et al. *Laribacter hongkongensis*: a potential cause of infectious diarrhoea. *Diagn Microbiol Infect Dis* 2003; **47**: 551–556.
- 6 Woo PC, Lau SK, Teng JL et al. *L. hongkongensis* Study Group. Association of *Laribacter hongkongensis* in community-acquired gastroenteritis with travel and eating fish: a multicentre case-control study. *Lancet* 2004; **363**: 1941–1947.
- 7 Ni XP, Ren SH, Sun JR et al. *Laribacter hongkongensis* isolated from a patient with community-acquired gastroenteritis in Hangzhou City. *J Clin Microbiol* 2007; **45**: 255–256.
- 8 Marcos LA, DuPont HL. Advances in defining etiology and new therapeutic approaches in acute diarrhoea. *J Infect* 2007; **55**: 385–393.
- 9 Schlenker C, Surawicz CM. Emerging infections of the gastrointestinal tract. *Best Pract Res Clin Gastroenterol* 2009; **23**: 89–99.
- 10 Raja MK, Lulu SS, Ghosh AR. A novel pathogen for gastroenteritis: *Laribacter hongkongensis*. *Indian J Med Microbiol* 2013; **31**: 204.
- 11 Verboeket SO, van den Berk GE, Arends JE, van Dam AP, Peringa J, Jansen RR. Hookworm with hyper eosinophilia: atypical presentation of a typical disease. *J Travel Med* 2013; **20**: 265–267.
- 12 Teng JL, Woo PC, Ma SS et al. Ecoepidemiology of *Laribacter hongkongensis*, a novel bacterium associated with gastroenteritis. *J Clin Microbiol* 2005; **43**: 919–922.
- 13 Lau SK, Woo PC, Fan RY, Lee RC, Teng JL, Yuen KY. Seasonal and tissue distribution of *Laribacter hongkongensis*, a novel bacterium associated with gastroenteritis, in retail freshwater fish in Hong Kong. *Int J Food Microbiol* 2007; **113**: 62–66.
- 14 Feng JL, Hu J, Lin JY et al. The prevalence, antimicrobial resistance and PFGE profiles of *Laribacter hongkongensis* in retail freshwater fish and edible frogs of southern China. *Food Microbiol* 2012; **32**: 118–123.
- 15 Chen DQ, Yang L, Luo YT, Mao MJ, Lin YP, Wu AW. Prevalence and characterization of quinolone resistance in *Laribacter hongkongensis* from grass carp and Chinese tiger frog. *J Med Microbiol* 2013; **62**: 1559–1564.
- 16 Feng JL, Yan H, Chowdhury N et al. Identification and characterization of integron-associated antibiotic resistant *Laribacter hongkongensis* isolated from aquatic products in China. *Int J Food Microbiol* 2011; **144**: 337–341.
- 17 Lau SK, Woo PC, Fan RY et al. Isolation of *Laribacter hongkongensis*, a novel bacterium associated with gastroenteritis, from drinking water reservoirs in Hong Kong. *J Appl Microbiol* 2007; **103**: 507–515.
- 18 Lau SK, Lee LC, Fan RY et al. Isolation of *Laribacter hongkongensis*, a novel bacterium associated with gastroenteritis, from Chinese tiger frog. *Int J Food Microbiol* 2009; **129**: 78–82.
- 19 Ni X, Sun J, Kong Q et al. Isolation of *Laribacter hongkongensis* from Little Egrets (*Egretta garzetta*) in Hangzhou, China. *Lett Appl Microbiol* 2011; **52**: 465–467.
- 20 Woo PC, Teng JL, Tsang AK et al. Development of a multi-locus sequence typing scheme for *Laribacter hongkongensis*, a novel bacterium associated with freshwater fish-borne gastroenteritis and traveler's diarrhea. *BMC Microbiol* 2009; **9**: 21.
- 21 Woo PC, Lau SK, Tse H et al. The complete genome and proteome of *Laribacter hongkongensis* reveal potential mechanisms for adaptations to different temperatures and habitats. *PLoS Genet* 2009; **5**: e1000416.
- 22 Xiong L, Teng JL, Watt RM, Kan B, Lau SK, Woo PC. Arginine deiminase pathway is far more important than urease for acid resistance and intracellular survival in *Laribacter hongkongensis*: a possible result of arc gene cassette duplication. *BMC Microbiol* 2014; **14**: 42.
- 23 Berg RD, Ramakrishnan L. Insights into tuberculosis from the zebrafish model. *Trends Mol Med* 2012; **18**: 689–690.
- 24 Parikka M, Hammarén MM, Harjula SK et al. *Mycobacterium marinum* causes a latent infection that can be reactivated by gamma irradiation in adult zebrafish. *PLoS Pathog* 2012; **8**: e1002944.
- 25 Prajsnar TK, Cunliffe VT, Foster SJ, Renshaw SA. A novel vertebrate model of *Staphylococcus aureus* infection reveals phagocyte-dependent resistance of zebrafish to non-host specialized pathogens. *Cell Microbiol* 2008; **10**: 2312–2325.
- 26 Patterson H, Saralahti A, Parikka M et al. Adult zebrafish model of bacterial meningitis in *Streptococcus agalactiae* infection. *Dev Comp Immunol* 2012; **38**: 447–455.
- 27 van der Sar AM, Musters RJ, van Eeden FJ, Appelmeek BJ, Vandenbroucke-Grauls CM, Bitter W. Zebrafish embryos as a model host for the real time analysis of *Salmonella typhimurium* infections. *Cell Microbiol* 2003; **5**: 601–611.
- 28 Westerfield M. *The zebrafish book: a guide for the laboratory use of zebrafish (Danio rerio)*. 3rd ed. Eugene, OR: University of Oregon Press, 1995.
- 29 Neely MN, Pfeifer JD, Caparon M. *Streptococcus*-zebrafish model of bacterial pathogenesis. *Infect Immun* 2002; **70**: 3904–3914.
- 30 Pressley ME, Phelan PE 3rd, Witten PE, Mellon MT, Kim CH. Pathogenesis and inflammatory response to *Edwardsiella tarda* infection in the zebrafish. *Dev Comp Immunol* 2005; **29**: 501–513.
- 31 Lau SK, Woo PC, Hui WT et al. Use of cefoperazone MacConkey agar for selective isolation of *Laribacter hongkongensis*. *J Clin Microbiol* 2003; **41**: 4839–4841.
- 32 Rosen S, Skaletsky HJ. Primer3 on the WWW for general users and for biologist programmers. In: Krawetz S, Misener S (ed.) *Bioinformatics methods and protocols: methods in molecular biology*. Totowa, NJ: Humana Press, 2000: 365–386.
- 33 Rodriguez I, Novoa B, Figueras A. Immune response of zebrafish (*Danio rerio*) against a newly isolated bacterial pathogen *Aeromonas hydrophila*. *Fish Shellfish Immunol* 2008; **25**: 239–249.
- 34 Clatworthy AE, Lee JS, Leibman M, Kostun Z, Davidson AJ, Hung DT. *Pseudomonas aeruginosa* infection of zebrafish involves both host and pathogen determinants. *Infect Immun* 2009; **77**: 1293–1303.
- 35 Spitsbergen JM, Kent ML. The state of the art of the zebrafish model for toxicology and toxicologic pathology research—advantages and current limitations. *Toxicol Pathol* 2003; **31**: 62–87.
- 36 Berghmans S, Jette C, Langenau D et al. Making waves in cancer research: new models in the zebrafish. *Biotechniques* 2005; **39**: 227–237.
- 37 Lau SK, Fan RY, Ho TC et al. Environmental adaptability and stress tolerance of *Laribacter hongkongensis*: a genome-wide analysis. *Cell Biosci* 2011; **1**: 22.
- 38 Lau SK, Wong GK, Tsang AK et al. Virulence determinants, drug resistance and mobile genetic elements of *Laribacter hongkongensis*: a genome-wide analysis. *Cell Biosci* 2011; **1**: 17.
- 39 Yang W, Chen WY, Wang H et al. Structural and functional insight into the mechanism of an alkaline exonuclease from *Laribacter hongkongensis*. *Nucleic Acids Res* 2011; **39**: 9803–9819.



This work is licensed under a Creative Commons Attribution-NonCommercial-NoDerivs 3.0 Unported License. The images or other third party material in this article are included in the article's Creative Commons license, unless indicated otherwise in the credit line; if the material is not included under the Creative Commons license, users will need to obtain permission from the license holder to reproduce the material. To view a copy of this license, visit <http://creativecommons.org/licenses/by-nc-nd/3.0/>

Supplementary Information for this article can be found on *Emerging Microbes & Infections* website (<http://www.nature.com/emi>)