

Observational Study

ARID1A expression in gastric adenocarcinoma: Clinicopathological significance and correlation with DNA mismatch repair status

Ryo Inada, Shigeki Sekine, Hirokazu Taniguchi, Hitoshi Tsuda, Hitoshi Katai, Toshiyoshi Fujiwara, Ryoji Kushima

Ryo Inada, Hirokazu Taniguchi, Hitoshi Tsuda, Ryoji Kushima, Pathology and Clinical Laboratory Division, National Cancer Center Hospital, Tokyo 104-0045, Japan

Shigeki Sekine, Molecular Pathology Division, National Cancer Center Research Institute, Tokyo 104-0045, Japan

Ryo Inada, Toshiyoshi Fujiwara, Department of Gastroenterological Surgery, Okayama University Graduate School of Medicine, Dentistry and Pharmaceutical Sciences, Okayama 700-8558, Japan

Hitoshi Katai, Gastric Surgery Division, National Cancer Center Hospital, Tokyo 104-0045, Japan

Author contributions: Inada R performed experiments and data analysis and wrote the manuscript; Sekine S designed the study, guided the experiments and wrote the manuscript; Taniguchi H, Tsuda H and Kushima R performed experiments and edited the manuscript; Katai H collected clinical samples and edited the manuscript; Fujiwara T edited the manuscript.

Open-Access: This article is an open-access article which was selected by an in-house editor and fully peer-reviewed by external reviewers. It is distributed in accordance with the Creative Commons Attribution Non Commercial (CC BY-NC 4.0) license, which permits others to distribute, remix, adapt, build upon this work non-commercially, and license their derivative works on different terms, provided the original work is properly cited and the use is non-commercial. See: <http://creativecommons.org/licenses/by-nc/4.0/>

Correspondence to: Shigeki Sekine, MD, PhD, Molecular Pathology Division, National Cancer Center Research Institute, 5-1-1 Tsukiji, Chuo-ku, Tokyo 104-0045, Japan. ssekine@ncc.go.jp

Telephone: +81-3-35422511

Fax: +81-3-32482463

Received: June 28, 2014

Peer-review started: July 2, 2014

First decision: July 21, 2014

Revised: August 30, 2014

Accepted: September 29, 2014

Article in press: September 30, 2014

Published online: February 21, 2015

Abstract

AIM: To analyze the mismatch repair (MMR) status and the ARID1A expression as well as their clinicopathological significance in gastric adenocarcinomas.

METHODS: We examined the expressions of MMR proteins and ARID1A by immunohistochemistry in consecutive 489 primary gastric adenocarcinomas. The results were further correlated with clinicopathological variables.

RESULTS: The loss of any MMR protein expression, indicative of MMR deficiency, was observed in 38 cases (7.8%) and was significantly associated with an older age (68.6 ± 9.2 vs 60.4 ± 11.7 , $P < 0.001$), a female sex (55.3% vs 31.3%, $P = 0.004$), an antral location (44.7% vs 25.7%, $P = 0.021$), and a differentiated histology (57.9% vs 39.7%, $P = 0.023$). Abnormal ARID1A expression, including reduced or loss of ARID1A expression, was observed in 109 cases (22.3%) and was significantly correlated with lymphatic invasion (80.7% vs 69.5%, $P = 0.022$) and lymph node metastasis (83.5% vs 73.7%, $P = 0.042$). The tumors with abnormal ARID1A expression more frequently indicated MMR deficiency (47.4% vs 20.2%, $P < 0.001$). A multivariate analysis identified abnormal ARID1A expression as an independent poor prognostic factor (HR = 1.36, 95%CI: 1.01-1.84; $P = 0.040$).

CONCLUSION: Our observations suggest that the ARID1A inactivation is associated with lymphatic invasion, lymph node metastasis, poor prognosis, and MMR deficiency in gastric adenocarcinomas.

Key words: Adenocarcinoma; ARID1A; Mismatch Repair; Stomach; Immunohistochemistry

© The Author(s) 2015. Published by Baishideng Publishing Group Inc. All rights reserved.

Core tip: Inactivation of ARID1A, a key component of the chromatin remodeling complex, has been recently reported in several tumors, including gastric cancer. Previous studies showed a significant relationship between ARID1A mutations and MMR deficiency in gastric cancers. On the other hand, there have been inconsistent reports on the clinicopathological significance of altered ARID1A expression. In the present study, we examined expressions of ARID1A and MMR proteins in a large series of primary gastric adenocarcinomas, and showed their clinicopathological significance.

Inada R, Sekine S, Taniguchi H, Tsuda H, Katai H, Fujiwara T, Kushima R. ARID1A expression in gastric adenocarcinoma: Clinicopathological significance and correlation with DNA mismatch repair status. *World J Gastroenterol* 2015; 21(7): 2159-2168 Available from: URL: <http://www.wjgnet.com/1007-9327/full/v21/i7/2159.htm> DOI: <http://dx.doi.org/10.3748/wjg.v21.i7.2159>

INTRODUCTION

The incidence of gastric cancer has been declining, but it remains one of the leading causes of death from cancer worldwide^[1]. Multiple genetic and epigenetic alterations in oncogenes and tumor suppressor genes are involved in the process of gastric carcinogenesis^[2,3]. Defects in the DNA mismatch repair (MMR) system are involved in the development of some tumors including gastric cancers^[4,5]. During DNA replication, DNA polymerase makes base pairing errors at a certain rate^[4,5]. The MMR system is critical for correcting these errors, and defects in the system lead to an accelerated accumulation of mutations and a predisposition to certain types of cancers^[4,5]. For instance, the loss of MLH1 because of promoter hypermethylation is known to be a major cause of MMR defects in sporadic gastrointestinal cancers^[6]. Patients with MMR-deficient gastric cancers reportedly exhibit some clinicopathological features, including an older age, a female sex, an antral location and a differentiated histology^[2,7-14].

ARID1A, also known as BAF250a, is a key component of the multi-protein SWI/SNF chromatin remodeling complex, and is involved in the regulation of diverse cellular processes, from development and differentiation to proliferation^[15-17]. The SWI/SNF complex interacts directly or indirectly with p53 and regulates the transcription of target genes downstream of p53, thereby suggesting that ARID1A plays important roles in tumor suppression^[15-18]. Somatic mutations in *ARID1A* are reportedly present

in a nearly half of all ovarian clear cell carcinomas and about 30% of endometrioid carcinomas^[19,20]. The prevalence of *ARID1A* mutations has been reported to vary among tumor types, and recent studies have reported the frequent presence of mutations in tumors of several organs, including gastric cancer^[7,21-27]. Some studies have examined clinicopathological significance of ARID1A inactivations^[7,23,26,27]; interestingly, a significant relationship between *ARID1A* mutations and MMR deficiency have been suggested in gastric cancers^[7,23,26,27].

The purpose of the present study was to examine the clinicopathological significance and correlation between MMR deficiency and ARID1A abnormality in a large consecutive series of advanced gastric cancers using immunohistochemistry.

MATERIALS AND METHODS

Study population

This study was approved by the ethical committee of the National Cancer Center, Tokyo, Japan. The present study involved a consecutive series of 489 primary gastric cancers with invasion to the muscularis propria or deeper that were treated by gastrectomy at the National Cancer Center Hospital, Tokyo, Japan, between 1999 and 2001. All the cases had been histologically confirmed as adenocarcinoma. Of the 489 cases, 327 were men and 162 were women. The mean age was 61 years. Six patients received adjuvant chemotherapy. Tumors were classified into differentiated type (papillary and tubular adenocarcinoma) and undifferentiated type (poorly differentiated adenocarcinoma and signet ring cell carcinoma). Mucinous adenocarcinomas were subclassified into differentiated type and undifferentiated type, depending on their histology. The pathological stage was determined according to the UICC TNM classification (the 7th edition)^[28].

Immunohistochemical staining

Representative formalin-fixed and paraffin-embedded specimens from each case were cut into 4 μm-thick sections. Antibodies against MLH1 (clone G168-15; diluted 1:100; BD Pharmingen, San Diego, CA, United States), PMS2 (clone A16-9; diluted 1:100; BD Pharmingen, San Diego, CA, United States), MSH2 (clone FE11; diluted 1:200; Calbiochem, La Jolla, CA, United States), MSH6 (clone 44; diluted 1:500; BD Pharmingen, San Diego, CA, United States), and ARID1A (polyclonal, HPA005456; diluted 1:200; Sigma-Aldrich, St Louis, MO, United States) were used as primary antibodies. The sections were deparaffinized and autoclaved at 121 °C for 15 min in Target retrieval solution with a high pH of 9 (Dako, Glostrup, Denmark) and then allowed to cool at room temperature. Endogenous peroxidase was blocked using 0.3% hydrogen peroxide. The slides were incubated for three hours with the primary antibodies and then

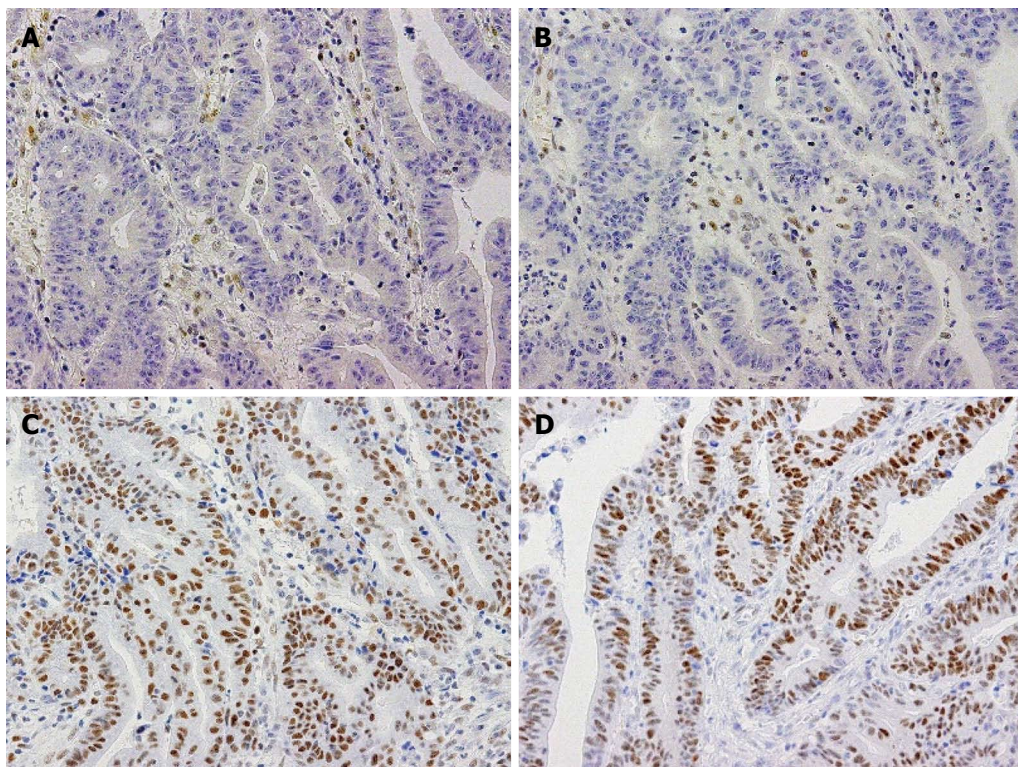

Figure 1 Immunohistochemistry for mismatch repair proteins in a case of gastric cancer with a mismatch repair-deficient phenotype. Immunohistochemistry for MLH1 (A), PMS2 (B), MSH2 (C), and MSH6 (D). MLH1 and PMS2 expression are absent in tumor cells, whereas stromal cells show nuclear expression (A, B). On the other hand, the tumor cells retain MSH2 and MSH6 expression (C, D). These staining patterns were consistent with those caused by MLH1 deficiency.

were reacted for one hour with HRP conjugated secondary antibodies (Dako, Glostrup, Denmark) at room temperature. The signals were visualized using substrate chromogen (Dako liquid DAB chromogen; Dako, Glostrup, Denmark), and counterstaining was performed using Mayer's hematoxylin.

Non-neoplastic cells, including endothelial cells, fibroblasts, and lymphocytes, typically showed nuclear expression for all five of the antibodies that were used and served as positive controls.

Evaluation of immunohistochemical staining

The tumors were classified into two categories according to the MMR protein expression status as follows: MMR deficient, negative staining for one or more MMR proteins; or MMR intact, positive nuclear staining for all four MMR proteins.

The expression of ARID1A was evaluated based on the intensity and pattern of staining. The staining intensity was classified as loss, weak, and retained. Weak staining was defined by comparison with the staining intensities of the internal controls. The staining patterns were classified into either homogenous or heterogeneous. Heterogeneous expression was defined as a reduced or loss of staining in 10%-90% of the tumor cells. Two observers independently evaluated the staining results. Discrepant cases were reviewed using a multiheaded microscope to achieve consensus.

Statistical analysis

Categorical variables were compared using the Fisher's exact test. Continuous variables were presented as mean \pm SD and compared using the Mann-Whitney *U* test. Disease specific survival curves were calculated using the Kaplan-Meier method, and the differences in survival times among subgroups were compared using the log-rank test. Univariate and multivariate analyses were performed using the Cox proportional hazard regression model to determine the associations between clinicopathological variables and cancer-related mortality. The factors with *P* values of < 0.1 in the univariate analyses were included in a multivariate analysis to determine independent prognostic factors. *P* values of < 0.05 were considered significant.

RESULTS

MMR protein expression and its clinicopathological significance

Of the 489 cases that were analyzed, 33 cases showed the concurrent loss of MLH1 and PMS2, three cases showed the isolated loss of PMS2, one case showed the concurrent loss of MSH2 and MSH6, and one case showed the loss of all four proteins (Figure 1 and Table 1). The remaining 451 cases retained the expressions of all four proteins. Overall, 38 cases (7.8%) were regarded as MMR-deficient. All but one

Table 1 Immunohistochemical expression of mismatch repair proteins

Immunohistochemical expression	<i>n</i> = 489
Loss of MLH1 and PMS2	33
Loss of PMS2	3
Loss of MSH2 and MSH6	1
Loss of all four proteins	1
Retention of all four proteins	451

MMR-deficient case showed the homogeneous loss of MMR protein expression in invasive components. Eighteen MMR-deficient lesions were associated with intramucosal components. Among them, 12 cases showed homogeneous loss, whereas three showed heterogeneous loss and three other cases retained the expressions of the MMR proteins in the intramucosal components.

The clinicopathological features according to the MMR status are shown in Table 2. MMR deficiency was significantly associated with an older age ($P < 0.001$), a female sex ($P = 0.004$), an antral location ($P = 0.021$), and a differentiated histology ($P = 0.023$).

ARID1A expression and its clinicopathological significance

Abnormal ARID1A expression was observed in 109 cases (22.3%). These cases included homogeneous loss (43 cases, 8.8%), heterogeneous loss (29 cases, 5.9%), homogeneously weak expression (21 cases, 4.3%), and heterogeneously weak expression (16 cases, 3.3%; Figure 2). Among the 45 cases that showed heterogeneous ARID1A expression, 34 cases showed heterogeneity within the invasive component. In remaining 11 cases, ARID1A expression was homogeneously lost or weakened in the invasive component; and in the intramucosal component, the expression was heterogeneous in 8 cases and retained in 3 cases. ARID1A expression was retained in the remaining 380 cases (77.7%). Among the clinicopathological factors that were examined, lymphatic invasion ($P = 0.022$) and lymph node metastasis ($P = 0.042$) were significantly correlated with abnormal ARID1A expression (Table 3).

Survival analysis

The median follow-up period of the patients was 44 months. The disease specific survival curves according to the MMR and ARID1A expression statuses did not show any significant differences (Figure 3). A multivariate analysis revealed several factors to be associated with a poorer prognosis, including a female sex, a higher serum CEA level, a larger tumor size, an undifferentiated-type histology, a higher pathological stage, a positive residual disease status and abnormal ARID1A expression (Table 4).

Table 2 Clinicopathologic features of the 489 patients with gastric cancers according to mismatch repair status *n* (%)

	Total (<i>n</i> = 489)	MMR		<i>P</i> value
		Deficient (<i>n</i> = 38)	Intact (<i>n</i> = 451)	
Age (yr)				< 0.001 ¹
mean ± SD	61.0 ± 11.8	68.6 ± 9.2	60.4 ± 11.7	
Gender				0.004 ²
Male	327 (66.9)	17 (44.7)	310 (68.7)	
Female	162 (33.1)	21 (55.3)	141 (31.3)	
Serum CEA (ng/mL)				0.910 ¹
mean ± SD	36.3 ± 315.7	4.4 ± 6.0	39.0 ± 328.7	
Tumor size (mm)				0.831 ¹
mean ± SD	80.3 ± 45.1	79.0 ± 38.9	80.4 ± 45.6	
Tumor location				0.021 ²
Fundus and Corpus	356 (72.8)	21 (55.3)	335 (74.3)	
Antrum	133 (27.2)	17 (44.7)	116 (25.7)	
Histology				0.023 ²
Differentiated type	193 (39.5)	22 (57.9)	171 (37.9)	
Undifferentiated type	296 (60.5)	16 (42.1)	280 (62.1)	
Lymphatic invasion				1.000 ²
Absent	137 (28.0)	10 (26.3)	127 (28.2)	
Present	352 (72.0)	28 (73.7)	324 (71.8)	
Venous invasion				0.609 ²
Absent	281 (57.5)	20 (52.6)	261 (57.9)	
Present	208 (42.5)	18 (47.4)	190 (42.1)	
Primary tumor				0.612 ²
T2, 3	241 (49.3)	22 (57.9)	219 (48.6)	
T4	248 (50.7)	16 (42.1)	232 (51.4)	
Lymph node involvement				0.438 ²
N0	118 (24.1)	11 (28.9)	107 (23.7)	
N1, 2, 3	371 (75.9)	27 (71.1)	344 (76.3)	
Distant metastasis				0.202 ²
M0	336 (68.7)	30 (78.9)	306 (67.8)	
M1	153 (31.3)	8 (21.1)	145 (32.2)	
Stage				0.860 ²
Stage I, II	172 (35.2)	14 (36.8)	158 (35.0)	
Stage III, IV	317 (64.8)	24 (63.2)	293 (65.0)	
Residual disease				0.161 ²
Negative	375 (76.7)	33 (86.8)	342 (75.8)	
Positive	114 (23.3)	5 (13.2)	109 (24.2)	

¹Mann-Whitney *U* test; ²Fisher's exact test. MMR: Mismatch repair; CEA: Carcinoembryonic antigen.

Relationship between the MMR status and ARID1A expression

Among the 38 MMR-deficient cases, 18 cases (47.4%) showed abnormal ARID1A expression. On the other hand, among the 451 cases with intact MMR protein expression, only 91 cases (20.2%) indicated abnormal ARID1A expression (Table 5). A statistical analysis showed a significant correlation between the ARID1A expression and the MMR statuses ($P < 0.001$).

DISCUSSION

In the present study, we used immunohistochemistry for four MMR proteins to analyze the MMR status. While microsatellite instability (MSI) testing has

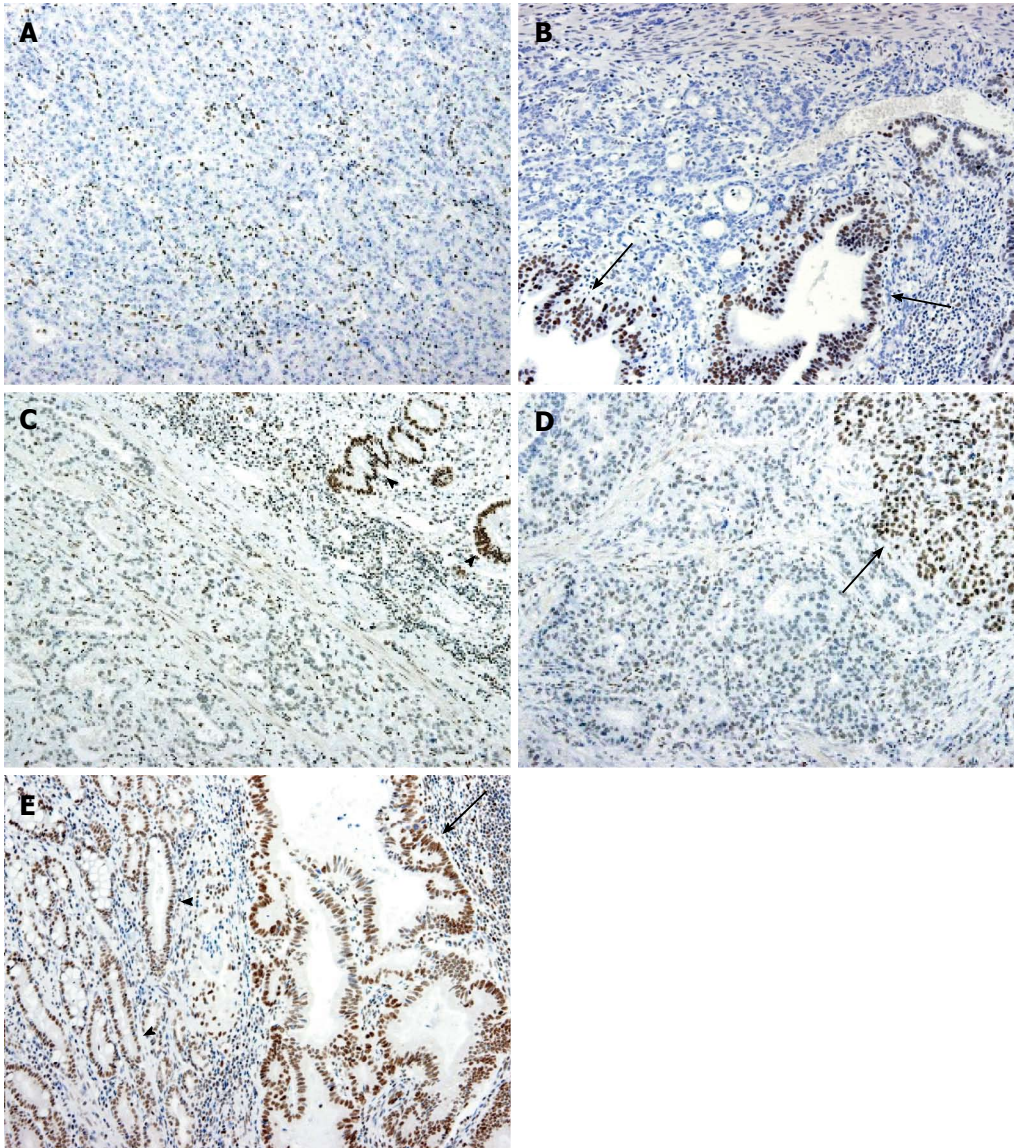

Figure 2 Immunohistochemistry for ARID1A. A: Homogeneous loss of expression. All the tumor cells show no expression, whereas the stromal cells retain the nuclear expression of ARID1A; B: Heterogeneous loss of expression. Most of the tumor cells show no expression, whereas some of the gland-forming tumor cells retain nuclear expression (arrows); C: Homogeneously weak expression. The tumor cells show the reduced expression of ARID1A. Non-neoplastic gastric glandular cells retain the expression (arrowheads); D: Heterogeneously weak expression. Most of the tumor cells exhibit reduced expression, but a subset of tumor cells retain nuclear expression (arrow); E: Retained expression: Tumor cells (arrow) show strong nuclear ARID1A expression, similar to non-neoplastic glandular cells (arrowheads).

been widely used to examine the MMR status^[29,30], the immunohistochemical detection of MMR proteins has been proved to be as sensitive and specific as MSI testing and is being increasingly used to screen for colorectal cancer with MMR deficiency^[31-33]. An excellent correlation between the results of MSI testing and immunohistochemistry has also been reported for gastric cancer^[6,8,34]. The majority of MMR deficiencies in gastric cancer is thought to arise from the hypermethylation of the *MLH1* promoter^[6]. In our study, 33 cases showed the concurrent loss of *MLH1* and *PMS2* expression, consistent with the consequences of defects in *MLH1*^[31,32,35]. The previously reported prevalence of MMR deficiency in gastric cancers has been variable, ranging from 7.7%-25.2%^[2,7-14,34]. Geographical differences in the

prevalence of MMR-deficient gastric cancers seem to exist. In general, studies from Western countries have reported higher frequencies of MMR deficiency in gastric cancer, whereas those from Asian countries usually report a prevalence of less than 10%, similar to the present result. This difference may be caused by epidemiological differences, such as the prevalence of *Helicobacter pylori* infection^[36].

In tumors defined as MMR-deficient, the loss of MMR protein was mostly homogeneous within the respective tumors, including the majority of intramucosal components. This suggests that MMR deficiency occurs at an early stage of gastric carcinogenesis. Some previous studies have similarly reported that defects in MMR are an early event during gastric carcinogenesis^[3,37,38].

Table 3 Clinicopathological features of 489 patients with gastric cancer according to ARID1A expression *n* (%)

	ARID1A expression		<i>P</i> value
	Loss/weak (<i>n</i> = 109)	Retained (<i>n</i> = 380)	
Age (yr)			0.212 ¹
mean ± SD	62.1 ± 10.9	60.7 ± 12.0	
Gender			0.419 ²
Male	69 (63.3)	258 (67.9)	
Female	40 (36.7)	122 (32.1)	
Serum CEA (ng/mL)			0.937 ¹
mean ± SD	39.7 ± 363.4	35.3 ± 301.3	
Tumor size (mm)			0.336 ¹
mean ± SD	83.9 ± 46.1	79.2 ± 44.8	
Tumor location			0.067 ²
Fundus and Corpus	87 (79.8)	269 (70.8)	
Antrum	22 (20.2)	111 (29.2)	
Histology			0.739 ²
Differentiated type	41 (37.6)	152 (40.0)	
Undifferentiated type	68 (62.4)	228 (60.0)	
Lymphatic invasion			0.022 ²
Absent	21 (19.3)	116 (30.5)	
Present	88 (80.7)	264 (69.5)	
Venous invasion			0.443 ²
Absent	59 (54.1)	222 (58.4)	
Present	50 (45.9)	158 (41.6)	
Primary tumor			0.065 ²
T2, 3	45 (41.3)	184 (48.4)	
T4	64 (58.7)	196 (51.6)	
Lymph node involvement			0.042 ²
N0	18 (16.5)	100 (26.3)	
N1, 2, 3	91 (83.5)	280 (73.7)	
Distant metastasis			0.725 ²
M0	73 (67.0)	263 (69.2)	
M1	36 (33.0)	117 (30.8)	
Stage			0.111 ²
Stage I, II	31 (28.4)	141 (37.1)	
Stage III, IV	78 (71.6)	239 (62.9)	
Residual disease			0.798 ²
Negative	85 (78.0)	290 (76.3)	
Positive	24 (22.0)	90 (23.7)	

¹Mann-Whitney *U* test; ²Fisher's exact test. CEA: Carcinoembryonic antigen.

MMR deficiency was significantly associated with several clinicopathological features, including an older age, a female sex, an antral location, and a differentiated histology; however, no prognostic significance was observed. These observations are mostly in agreement with some previous large-scale studies^[2,7-14]. The clinicopathological features of MMR-deficient colorectal cancers are well recognized: an older age, a female sex, a proximal location, an undifferentiated histology, a lower clinical stage, and a better prognosis^[39,40]. Among these, an older age and a female sex are common to the clinicopathological characteristics of gastric cancer with MMR deficiency, whereas the histology associated with the MMR status differed between gastric and colorectal cancers.

We examined ARID1A expression using immunohistochemistry. Of note, previous studies demonstrated a good correlation between genetic defects in *ARID1A* and immunohistochemically detected ARID1A expression^[19,41].

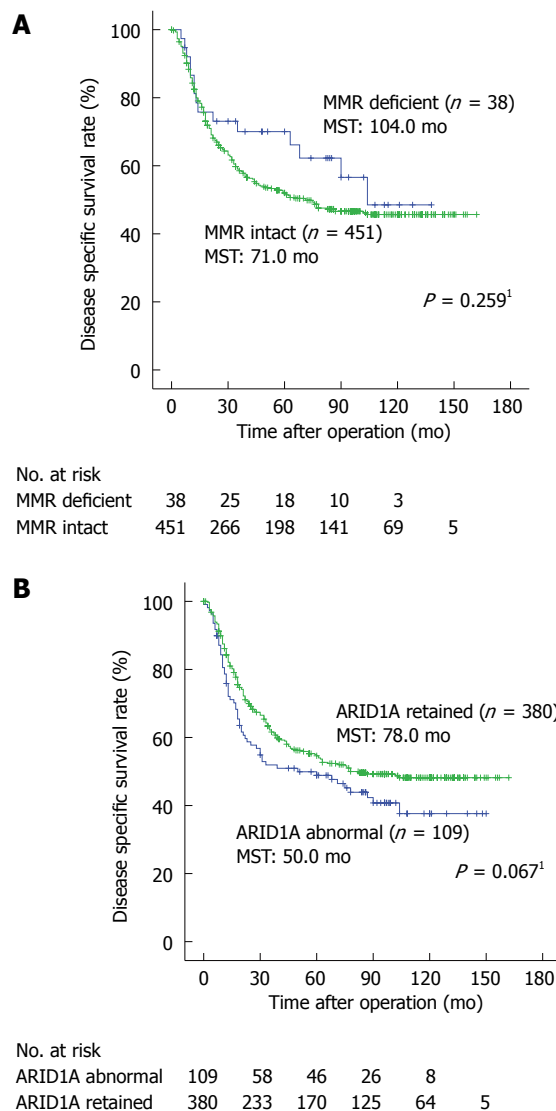

Figure 3 Kaplan-Meier estimates of disease specific survival for patients with gastric cancer according to the mismatch repair (A) and ARID1A expression (B) statuses. The disease specific survival curves according to the MMR and ARID1A expression statuses did not show significant differences. ¹The log-rank test. MST: Median survival time; MMR: Mismatch repair.

A previous study showed that either the loss of or the weak expression of ARID1A was indicative of the presence of *ARID1A* mutations in gastric cancers^[23]. In the present study, a loss of ARID1A expression was observed in 14.7% and weak ARID1A expression was observed in 7.6% of the cases that were examined. Among the previous immunohistochemical studies of ARID1A expression, five studies defined only the loss of expression as an abnormal pattern and reported prevalence of 11%^[7], 11%^[22], 14%^[21], 21.7%^[26] and 51%^[27], respectively. Another study reported the loss of and the weak expression of ARID1A as 20.2% and 7.3%, respectively^[23]. While some variability exists, the prevalence of abnormal ARID1A expression seems to agree roughly among the studies excluding one study^[27].

In ovarian clear cell carcinomas, *ARID1A* mutations

Table 4 Cox's proportional hazard model analysis of prognostic factors in 489 patients with gastric cancers

Variables	Univariate analysis			Multivariate analysis		
	HR	95%CI	P value	HR	95%CI	P value
Age (yr)						
≥ 60/≤ 59	1.22	0.94-1.59	0.123			
Sex						
Male/female	0.72	0.56-0.94	0.015	0.72	0.55-0.95	0.020
Serum CEA (ng/mL)						
≥ 5.0/< 5.0	1.75	1.33-2.33	< 0.001	1.54	1.15-2.06	0.004
Tumor size (mm)						
≥ 50/< 50	3.70	2.50-5.26	< 0.001	1.88	1.25-2.83	0.002
Histology						
Undifferentiated/differentiated type	1.54	1.12-2.01	0.002	1.64	1.24-2.16	0.001
Lymphatic invasion						
Present/absent	3.23	2.22-4.55	< 0.001	1.48	0.98-2.22	0.062
Venous invasion						
Present/absent	1.89	1.45-2.44	< 0.001	1.21	0.92-1.60	0.171
Stage						
Stage III, IV/ I, II	9.09	5.56-14.29	< 0.001	3.77	2.30-6.17	0.023
Residual disease						
Positive/negative	6.25	5.00-8.33	< 0.001	3.79	2.85-5.03	< 0.001
MMR status						
Deficient/intact	0.74	0.44-1.25	0.264			
ARID1A status						
Abnormal/retained	1.30	0.98-1.75	0.070	1.36	1.01-1.84	0.040

HR: Hazards ratio; CEA: Carcinoembryonic antigen; MMR: Mismatch repair.

Table 5 Relationship between mismatch repair protein and ARID1A expression *n* (%)

	ARID1A expression				Retained (<i>n</i> = 380)	P value
	Loss		Weak			
	Homo (<i>n</i> = 43)	Hetero (<i>n</i> = 29)	Homo (<i>n</i> = 21)	Hetero (<i>n</i> = 16)		
MMR status						< 0.001 ¹
Deficient (<i>n</i> = 38)	10 (26.3)	4 (10.5)	2 (5.3)	2 (5.3)	20 (52.6)	
Intact (<i>n</i> = 451)	33 (7.3)	25 (5.6)	19 (4.2)	14 (3.1)	360 (79.8)	

¹Extended Fisher's exact test. MMR: Mismatch repair; Homo: Homogeneous; Hetero: Heterogeneous.

are thought to occur during the early stage of tumorigenesis, since the loss of ARID1A expression is consistently homogeneous and is also observed in their precursor lesion, atypical endometriosis^[19,42]. In contrast, the loss of or the weak expression of ARID1A was more commonly heterogeneous within the respective tumors in our study. Even though several immunohistochemical studies examining ARID1A expression in gastric cancer have previously been reported, most of the studies have never described heterogeneous expression^[7,21-23]. This circumstance is probably because the previous studies used tissue microarrays in their analyses. The frequent heterogeneous expression of ARID1A suggests that defects in ARID1A occur often during the later stage of tumorigenesis in gastric adenocarcinomas, unlike in ovarian cancers.

Our study showed that abnormal ARID1A expression was significantly associated with lymphatic invasion and lymph node metastasis. Furthermore,

abnormal ARID1A expression was significantly associated with a poor prognosis in a multivariate analysis. Three previous studies have shown several clinicopathological features of abnormal ARID1A expression in gastric cancers^[7,26,27], including fundus and corpus locations^[7], an undifferentiated histology^[27], lymphatic invasion^[7], venous invasion^[7], lymph node involvement^[26], and tumor infiltration^[7,26,27]. Regarding prognosis, three studies have reported that ARID1A abnormalities were associated with a poorer prognosis in multivariate analyses^[7,26,27]; however, ARID1A abnormalities were associated with a better prognosis in a stage-independent manner in one study^[23]. In our study, cases with abnormal ARID1A expression had a significantly worse prognosis in a multivariate analysis. This discrepancy might be due to the different parameters analyzed in the multivariate analyses. The previous study reporting ARID1A abnormalities as a better prognostic factor analyzed only clinical stage, MMR status, and histology in their multivariate

analysis^[23]. Moreover, this study involved a relatively limited number of cases compared with the other studies including ours^[23].

The current studies confirmed the previously reported correlation between MMR deficiency and the loss of ARID1A expression^[7,23-26]. *ARID1A* contains many short repeats of 4-7 mononucleotides in its coding region, which is prone to insertion/deletion mutations in MMR-deficient tumors. Indeed, previous studies have shown that the majority of *ARID1A* mutations occur in its repeating sequence, leading to frameshift mutations and the complete loss of ARID1A proteins, in gastric cancers with MMR-deficiency^[23,24].

In conclusion, the present study showed the clinicopathological significance of MMR deficiency and ARID1A abnormalities and the correlation of these two conditions in gastric cancers. Furthermore abnormal ARID1A expression was independently associated with an unfavorable prognosis. We also confirmed the previously reported association between MMR deficiency and abnormal ARID1A expression.

ACKNOWLEDGMENTS

We are grateful to Ms. Sachiko Miura and Ms. Chizu Kina for technical assistance.

COMMENTS

Background

ARID1A plays a role in the regulation of diverse cellular processes, from development and differentiation to proliferation. Recently, *ARID1A* mutations have also been reported in some tumors, including gastric cancer.

Research frontiers

Some studies have examined clinicopathological significance of ARID1A inactivations; interestingly, a significant relationship between *ARID1A* mutations and mismatch repair deficiency have been suggested in gastric cancers.

Innovations and breakthroughs

The authors showed that abnormal ARID1A expression was independently associated with an unfavorable prognosis in a large consecutive series of advanced gastric cancers using immunohistochemistry, and the authors also confirmed the association between MMR deficiency and abnormal ARID1A expression.

Applications

The present study suggests that ARID1A inactivation could be a potentially negative prognostic factor in gastric cancers.

Terminology

ARID1A is a key component of the multi-protein SWI/SNF chromatin remodeling complex, and is involved in the regulation of diverse cellular processes, from development and differentiation to proliferation.

Peer-review

The manuscript written by Inada *et al* analyzed ARID1A expression and its correlation with DNA mismatch repair status in a large series of primary gastric adenocarcinoma. They found that ARID1A inactivation is associated with lymphatic invasion, lymph node metastasis and MMR deficiency. The data are important and provide novel information in the management of patients with gastric adenocarcinoma. However, there are some concerns that need to be addressed.

REFERENCES

1 Jemal A, Center MM, DeSantis C, Ward EM. Global patterns of

cancer incidence and mortality rates and trends. *Cancer Epidemiol Biomarkers Prev* 2010; **19**: 1893-1907 [PMID: 20647400 DOI: 10.1158/1055-9965]

2 Oki E, Kakeji Y, Zhao Y, Yoshida R, Ando K, Masuda T, Ohgaki K, Morita M, Maehara Y. Chemosensitivity and survival in gastric cancer patients with microsatellite instability. *Ann Surg Oncol* 2009; **16**: 2510-2515 [PMID: 19565284 DOI: 10.1245/s10434-009-0580-8]

3 Lee JH, Abraham SC, Kim HS, Nam JH, Choi C, Lee MC, Park CS, Juhng SW, Rashid A, Hamilton SR, Wu TT. Inverse relationship between APC gene mutation in gastric adenomas and development of adenocarcinoma. *Am J Pathol* 2002; **161**: 611-618 [PMID: 12163385 DOI: 10.1016/S0002-9440(10)64216-2]

4 Jascur T, Boland CR. Structure and function of the components of the human DNA mismatch repair system. *Int J Cancer* 2006; **119**: 2030-2035 [PMID: 16804905 DOI: 10.1002/ijc.22023]

5 Maehara Y, Egashira A, Oki E, Kakeji Y, Tsuzuki T. DNA repair dysfunction in gastrointestinal tract cancers. *Cancer Sci* 2008; **99**: 451-458 [PMID: 18271874 DOI: 10.1111/j.1349-7006.2007.00671.x]

6 Leung SY, Yuen ST, Chung LP, Chu KM, Chan AS, Ho JC. hMLH1 promoter methylation and lack of hMLH1 expression in sporadic gastric carcinomas with high-frequency microsatellite instability. *Cancer Res* 1999; **59**: 159-164 [PMID: 9892201]

7 Abe H, Maeda D, Hino R, Otake Y, Isogai M, Ushiku AS, Matsusaka K, Kunita A, Ushiku T, Uozaki H, Tateishi Y, Hishima T, Iwasaki Y, Ishikawa S, Fukayama M. ARID1A expression loss in gastric cancer: pathway-dependent roles with and without Epstein-Barr virus infection and microsatellite instability. *Virchows Arch* 2012; **461**: 367-377 [PMID: 22915242 DOI: 10.1007/s00428-012-1303-2]

8 Beghelli S, de Manzoni G, Barbi S, Tomezzoli A, Roviello F, Di Gregorio C, Vindigni C, Bortesi L, Parisi A, Saragoni L, Scarpa A, Moore PS. Microsatellite instability in gastric cancer is associated with better prognosis in only stage II cancers. *Surgery* 2006; **139**: 347-356 [PMID: 16546499 DOI: 10.1016/j.surg.2005.08.021]

9 Kim SH, Ahn BK, Nam YS, Pyo JY, Oh YH, Lee KH. Microsatellite instability is associated with the clinicopathologic features of gastric cancer in sporadic gastric cancer patients. *J Gastric Cancer* 2010; **10**: 149-154 [PMID: 22076179 DOI: 10.5230/jgc.2010.10.4.149]

10 An JY, Kim H, Cheong JH, Hyung WJ, Kim H, Noh SH. Microsatellite instability in sporadic gastric cancer: its prognostic role and guidance for 5-FU based chemotherapy after R0 resection. *Int J Cancer* 2012; **131**: 505-511 [PMID: 21898388 DOI: 10.1002/ijc.26399]

11 Seo HM, Chang YS, Joo SH, Kim YW, Park YK, Hong SW, Lee SH. Clinicopathologic characteristics and outcomes of gastric cancers with the MSI-H phenotype. *J Surg Oncol* 2009; **99**: 143-147 [PMID: 19117018 DOI: 10.1002/jso.21220]

12 Lee HS, Choi SI, Lee HK, Kim HS, Yang HK, Kang GH, Kim YI, Lee BL, Kim WH. Distinct clinical features and outcomes of gastric cancers with microsatellite instability. *Mod Pathol* 2002; **15**: 632-640 [PMID: 12065777 DOI: 10.1038/modpathol.3880578]

13 Falchetti M, Saieva C, Lupi R, Masala G, Rizzolo P, Zanna I, Ceccarelli K, Sera F, Mariani-Costantini R, Nesi G, Palli D, Ottini L. Gastric cancer with high-level microsatellite instability: target gene mutations, clinicopathologic features, and long-term survival. *Hum Pathol* 2008; **39**: 925-932 [PMID: 18440592 DOI: 10.1016/j.humpath.2007.10.024]

14 Arai T, Sakurai U, Sawabe M, Honma N, Aida J, Ushio Y, Kanazawa N, Kuroiwa K, Takubo K. Frequent microsatellite instability in papillary and solid-type, poorly differentiated adenocarcinomas of the stomach. *Gastric Cancer* 2013; **16**: 505-512 [PMID: 23274922 DOI: 10.1007/s10120-012-0226-6]

15 Wilson BG, Roberts CW. SWI/SNF nucleosome remodellers and cancer. *Nat Rev Cancer* 2011; **11**: 481-492 [PMID: 21654818 DOI: 10.1038/nrc3068]

16 Ho L, Crabtree GR. Chromatin remodelling during development. *Nature* 2010; **463**: 474-484 [PMID: 20110991 DOI: 10.1038/nature08911]

- 17 **Weissman B**, Knudsen KE. Hijacking the chromatin remodeling machinery: impact of SWI/SNF perturbations in cancer. *Cancer Res* 2009; **69**: 8223-8230 [PMID: 19843852 DOI: 10.1158/0008-5472.CAN-09-2166]
- 18 **Guan B**, Wang TL, Shih IeM. ARID1A, a factor that promotes formation of SWI/SNF-mediated chromatin remodeling, is a tumor suppressor in gynecologic cancers. *Cancer Res* 2011; **71**: 6718-6727 [PMID: 21900401 DOI: 10.1158/0008-5472.CAN-11-1562]
- 19 **Wiegand KC**, Shah SP, Al-Agha OM, Zhao Y, Tse K, Zeng T, Senz J, McConechy MK, Anglesio MS, Kalloger SE, Yang W, Heravi-Moussavi A, Giuliany R, Chow C, Fee J, Zayed A, Prentice L, Melnyk N, Turashvili G, Delaney AD, Madore J, Yip S, McPherson AW, Ha G, Bell L, Fereday S, Tam A, Galletta L, Tonin PN, Provencher D, Miller D, Jones SJ, Moore RA, Morin GB, Oloumi A, Boyd N, Aparicio SA, Shih IeM, Mes-Masson AM, Bowtell DD, Hirst M, Gilks B, Marra MA, Huntsman DG. ARID1A mutations in endometriosis-associated ovarian carcinomas. *N Engl J Med* 2010; **363**: 1532-1543 [PMID: 20942669 DOI: 10.1056/NEJMoa1008433]
- 20 **Jones S**, Wang TL, Shih IeM, Mao TL, Nakayama K, Roden R, Glas R, Slamon D, Diaz LA, Vogelstein B, Kinzler KW, Velculescu VE, Papadopoulos N. Frequent mutations of chromatin remodeling gene ARID1A in ovarian clear cell carcinoma. *Science* 2010; **330**: 228-231 [PMID: 20826764 DOI: 10.1126/science.1196333]
- 21 **Wiegand KC**, Lee AF, Al-Agha OM, Chow C, Kalloger SE, Scott DW, Steidl C, Wiseman SM, Gascoyne RD, Gilks B, Huntsman DG. Loss of BAF250a (ARID1A) is frequent in high-grade endometrial carcinomas. *J Pathol* 2011; **224**: 328-333 [PMID: 21590771 DOI: 10.1002/path.2911]
- 22 **Guan B**, Mao TL, Panuganti PK, Kuhn E, Kurman RJ, Maeda D, Chen E, Jeng YM, Wang TL, Shih IeM. Mutation and loss of expression of ARID1A in uterine low-grade endometrioid carcinoma. *Am J Surg Pathol* 2011; **35**: 625-632 [PMID: 21412130 DOI: 10.1097/PAS.0b013e318212782a]
- 23 **Wang K**, Kan J, Yuen ST, Shi ST, Chu KM, Law S, Chan TL, Kan Z, Chan AS, Tsui WY, Lee SP, Ho SL, Chan AK, Cheng GH, Roberts PC, Rejto PA, Gibson NW, Pocalyko DJ, Mao M, Xu J, Leung SY. Exome sequencing identifies frequent mutation of ARID1A in molecular subtypes of gastric cancer. *Nat Genet* 2011; **43**: 1219-1223 [PMID: 22037554 DOI: 10.1038/ng.982]
- 24 **Jones S**, Li M, Parsons DW, Zhang X, Wesselung J, Kristel P, Schmidt MK, Markowitz S, Yan H, Bigner D, Hruban RH, Eshleman JR, Iacobuzio-Donahue CA, Goggins M, Maitra A, Malek SN, Powell S, Vogelstein B, Kinzler KW, Velculescu VE, Papadopoulos N. Somatic mutations in the chromatin remodeling gene ARID1A occur in several tumor types. *Hum Mutat* 2012; **33**: 100-103 [PMID: 22009941 DOI: 10.1002/humu.21633]
- 25 **Zang ZJ**, Cutcutache I, Poon SL, Zhang SL, McPherson JR, Tao J, Rajasegaran V, Heng HL, Deng N, Gan A, Lim KH, Ong CK, Huang D, Chin SY, Tan IB, Ng CC, Yu W, Wu Y, Lee M, Wu J, Poh D, Wan WK, Rha SY, So J, Salto-Tellez M, Yeoh KG, Wong WK, Zhu YJ, Futreal PA, Pang B, Ruan Y, Hillmer AM, Bertrand D, Nagarajan N, Rozen S, Teh BT, Tan P. Exome sequencing of gastric adenocarcinoma identifies recurrent somatic mutations in cell adhesion and chromatin remodeling genes. *Nat Genet* 2012; **44**: 570-574 [PMID: 22484628 DOI: 10.1038/ng.2246]
- 26 **Wiegand KC**, Sy K, Kalloger SE, Li-Chang H, Woods R, Kumar A, Streutker CJ, Hafezi-Bakhtiari S, Zhou C, Lim HJ, Huntsman DG, Clarke B, Schaeffer DF. ARID1A/BAF250a as a prognostic marker for gastric carcinoma: a study of 2 cohorts. *Hum Pathol* 2014; **45**: 1258-1268 [PMID: 24767857 DOI: 10.1016/j.humpath.2014.02.006]
- 27 **Wang DD**, Chen YB, Pan K, Wang W, Chen SP, Chen JG, Zhao JJ, Lv L, Pan QZ, Li YQ, Wang QJ, Huang LX, Ke ML, He J, Xia JC. Decreased expression of the ARID1A gene is associated with poor prognosis in primary gastric cancer. *PLoS One* 2012; **7**: e40364 [PMID: 22808142 DOI: 10.1371/journal.pone.0040364]
- 28 **Washington K**. 7th edition of the AJCC cancer staging manual: stomach. *Ann Surg Oncol* 2010; **17**: 3077-3079 [PMID: 20882416 DOI: 10.1245/s10434-010-1362-z]
- 29 **Vasen HF**, Watson P, Mecklin JP, Lynch HT. New clinical criteria for hereditary nonpolyposis colorectal cancer (HNPCC, Lynch syndrome) proposed by the International Collaborative group on HNPCC. *Gastroenterology* 1999; **116**: 1453-1456 [PMID: 10348829]
- 30 **Zhang L**. Immunohistochemistry versus microsatellite instability testing for screening colorectal cancer patients at risk for hereditary nonpolyposis colorectal cancer syndrome. Part II. The utility of microsatellite instability testing. *J Mol Diagn* 2008; **10**: 301-307 [PMID: 18556776 DOI: 10.2353/jmoldx.2008.080062]
- 31 **Shia J**, Tang LH, Vakiani E, Guillem JG, Stadler ZK, Soslow RA, Katabi N, Weiser MR, Paty PB, Temple LK, Nash GM, Wong WD, Offit K, Klimstra DS. Immunohistochemistry as first-line screening for detecting colorectal cancer patients at risk for hereditary nonpolyposis colorectal cancer syndrome: a 2-antibody panel may be as predictive as a 4-antibody panel. *Am J Surg Pathol* 2009; **33**: 1639-1645 [PMID: 19701074 DOI: 10.1097/PAS.0b013e3181b15aa2]
- 32 **Shia J**, Ellis NA, Klimstra DS. The utility of immunohistochemical detection of DNA mismatch repair gene proteins. *Virchows Arch* 2004; **445**: 431-441 [PMID: 15455227]
- 33 **Poynter JN**, Siegmund KD, Weisenberger DJ, Long TI, Thibodeau SN, Lindor N, Young J, Jenkins MA, Hopper JL, Baron JA, Buchanan D, Casey G, Levine AJ, Le Marchand L, Gallinger S, Bapat B, Potter JD, Newcomb PA, Haile RW, Laird PW. Molecular characterization of MSI-H colorectal cancer by MLH1 promoter methylation, immunohistochemistry, and mismatch repair germline mutation screening. *Cancer Epidemiol Biomarkers Prev* 2008; **17**: 3208-3215 [PMID: 18990764]
- 34 **Leite M**, Corso G, Sousa S, Milanezi F, Afonso LP, Henrique R, Soares JM, Castedo S, Carneiro F, Roviello F, Oliveira C, Seruca R. MSI phenotype and MMR alterations in familial and sporadic gastric cancer. *Int J Cancer* 2011; **128**: 1606-1613 [PMID: 20533283 DOI: 10.1002/ijc.25495]
- 35 **Ward RL**, Turner J, Williams R, Pekarsky B, Packham D, Velickovic M, Meagher A, O'Connor T, Hawkins NJ. Routine testing for mismatch repair deficiency in sporadic colorectal cancer is justified. *J Pathol* 2005; **207**: 377-384 [PMID: 16175654]
- 36 **Prinz C**, Schwendy S, Voland P. H pylori and gastric cancer: shifting the global burden. *World J Gastroenterol* 2006; **12**: 5458-5464 [PMID: 17006981 DOI: 10.3748/wjg.v12.i34.5458]
- 37 **Lee JH**, Park SJ, Abraham SC, Seo JS, Nam JH, Choi C, Juhng SW, Rashid A, Hamilton SR, Wu TT. Frequent CpG island methylation in precursor lesions and early gastric adenocarcinomas. *Oncogene* 2004; **23**: 4646-4654 [PMID: 15064707 DOI: 10.1038/sj.onc.1207588]
- 38 **Isogaki J**, Shimura K, Yin W, Arai T, Koda K, Kimura T, Kino I, Sugimura H. Microsatellite instability and K-ras mutations in gastric adenomas, with reference to associated gastric cancers. *Cancer Detect Prev* 1999; **23**: 204-214 [PMID: 10336999 DOI: 10.1046/j.1525-1500.1999.99020.x]
- 39 **Gryfe R**, Kim H, Hsieh ET, Aronson MD, Holowaty EJ, Bull SB, Redston M, Gallinger S. Tumor microsatellite instability and clinical outcome in young patients with colorectal cancer. *N Engl J Med* 2000; **342**: 69-77 [PMID: 10631274 DOI: 10.1056/NEJM200001133420201]
- 40 **Boland CR**, Thibodeau SN, Hamilton SR, Sidransky D, Eshleman JR, Burt RW, Meltzer SJ, Rodriguez-Bigas MA, Fodde R, Ranzani GN, Srivastava S. A National Cancer Institute Workshop on Microsatellite Instability for cancer detection and familial predisposition: development of international criteria for the determination of microsatellite instability in colorectal cancer. *Cancer Res* 1998; **58**: 5248-5257 [PMID: 9823339]
- 41 **Maeda D**, Mao TL, Fukayama M, Nakagawa S, Yano T, Taketani Y, Shih IeM. Clinicopathological significance of loss of ARID1A immunoreactivity in ovarian clear cell carcinoma. *Int J Mol Sci* 2010; **11**: 5120-5128 [PMID: 21614196 DOI: 10.3390/ijms11125120]
- 42 **Yamamoto S**, Tsuda H, Takano M, Tamai S, Matsubara O. Loss

Inada R *et al.* MMR and ARID1A in gastric cancer

of ARID1A protein expression occurs as an early event in ovarian clear-cell carcinoma development and frequently coexists with

PIK3CA mutations. *Mod Pathol* 2012; **25**: 615-624 [PMID: 22157930 DOI: 10.1038/modpathol.2011.189]

P- Reviewer: Grizzi F, KayambaV, Kwon OD, Shimizu Y, Torres MI
S- Editor: Qi Y **L- Editor:** A **E- Editor:** Zhang DN





Published by **Baishideng Publishing Group Inc**
8226 Regency Drive, Pleasanton, CA 94588, USA
Telephone: +1-925-223-8242
Fax: +1-925-223-8243
E-mail: bpgoffice@wjgnet.com
Help Desk: <http://www.wjgnet.com/esps/helpdesk.aspx>
<http://www.wjgnet.com>



ISSN 1007-9327

