

Submit a Manuscript: http://www.wjgnet.com/esps/ Help Desk: http://www.wjgnet.com/esps/helpdesk.aspx DOI: 10.3748/wjg.v21.i13.3944 World J Gastroenterol 2015 April 7; 21(13): 3944-3952 ISSN 1007-9327 (print) ISSN 2219-2840 (online) © 2015 Baishideng Publishing Group Inc. All rights reserved.

ORIGINAL ARTICLE

Retrospective Study

Is endoscopic submucosal dissection safe for papillary adenocarcinoma of the stomach?

Hyun Jeong Lee, Gwang Ha Kim, Do Youn Park, Bong Eun Lee, Hye Kyung Jeon, Joon Hyung Jhi, Geun Am Song

Hyun Jeong Lee, Gwang Ha Kim, Bong Eun Lee, Hye Kyung Jeon, Joon Hyung Jhi, Geun Am Song, Department of Internal Medicine, Pusan National University School of Medicine and Biomedical Research Institute, Pusan National University Hospital, Busan 602-739, South Korea

Do Youn Park, Department of Pathology, Pusan National University School of Medicine, Busan 602-739, South Korea

Author contributions: Kim GH and Park DY designed the research/study; Jeon HK and Jhi JH analyzed the data; Kim GH and Lee BE performed the study; Lee HJ and Kim GH collected the data; Song GA reviewed the study population data; and Lee HJ and Kim GH wrote the paper.

Supported by Grant of the Korea Healthcare Technology R and D Project, Ministry of Health and Welfare, South Korea, No. HI12C1845.

Open-Access: This article is an open-access article which was selected by an in-house editor and fully peer-reviewed by external reviewers. It is distributed in accordance with the Creative Commons Attribution Non Commercial (CC BY-NC 4.0) license, which permits others to distribute, remix, adapt, build upon this work non-commercially, and license their derivative works on different terms, provided the original work is properly cited and the use is non-commercial. See: http://creativecommons.org/ licenses/by-nc/4.0/

Correspondence to: Gwang Ha Kim, MD, PhD, Department of Internal Medicine, Pusan National University School of Medicine and Biomedical Research Institute, Pusan National University Hospital, 179, Gudeok-ro, Seo-gu, Busan 602-739, South Korea. doc0224@pusan.ac.kr

Telephone: +82-51-2407869 Fax: +82-51-2448180 Received: September 3, 2014 Peer-review started: September 4, 2014 First decision: October 14, 2014 Revised: October 22, 2014 Accepted: December 5, 2014 Article in press: December 8, 2014 Published online: April 7, 2015

Abstract

AIM: To identify the clinicopathological predictors of lymph node (LN) metastasis and evaluate the outcomes

of endoscopic submucosal dissection (ESD) in papillary adenocarcinoma-type early gastric cancers (EGCs).

METHODS: From January 2005 to May 2013, 49 patients who underwent surgical operation and 24 patients who underwent ESD for papillary adenocarcinomatype EGC were enrolled to identify clinicopathological characteristics and predictive factors of LN metastasis and to evaluate the outcomes of ESD for papillary adenocarcinomatype EGC.

RESULTS: Most papillary adenocarcinoma-type EGCs were located in the lower third of the stomach and had an elevated macroscopic shape. The overall prevalence of LN metastasis was 18.3% (9/49). The presence of lymphovascular invasion was found to be a predictor of LN metastasis (P = 0.016). According to current indication criteria of ESD, 6 and 11 of the 49 patients had absolute and expanded indications for ESD, respectively. Two patients (11.8%) with expanded indication for ESD had LN metastasis. Of the 24 patients who underwent ESD, 13 (54%) achieved out-of-ESD indication, with 9 of those 13 patients undergoing surgical operation due to non-curative resection.

CONCLUSION: The use of ESD should be carefully considered for papillary adenocarcinoma-type EGC with suspected ESD indication after pre-treatment work-up because of the higher frequency of LN metastasis and additional surgeries.

Key words: Gastric cancer; Papillary adenocarcinoma; Endoscopic submucosal dissection; Metastasis; Lymph node

© **The Author(s) 2015.** Published by Baishideng Publishing Group Inc. All rights reserved.

Core tip: Papillary adenocarcinoma-type early gastric cancers (EGCs) are classified as differentiated-



type adenocarcinoma and, therefore, treated with endoscopic submucosal dissection (ESD) according to the same indication criteria as other differentiated-type adenocarcinoma, such as tubular adenocarcinoma. However, the rate of lymph node metastasis under the current ESD indication criteria was somewhat high, and more than half of the patients who underwent ESD as a primary treatment for papillary carcinoma-type EGC ultimately achieved out-of-ESD indication. Therefore, the use of ESD should be more carefully considered for papillary adenocarcinoma-type EGCs with suspected ESD indication after pre-treatment work-up.

Lee HJ, Kim GH, Park DY, Lee BE, Jeon HK, Jhi JH, Song GA. Is endoscopic submucosal dissection safe for papillary adenocarcinoma of the stomach? *World J Gastroenterol* 2015; 21(13): 3944-3952 Available from: URL: http://www.wjgnet. com/1007-9327/full/v21/i13/3944.htm DOI: http://dx.doi. org/10.3748/wjg.v21.i13.3944

INTRODUCTION

Recent developments in endoscopic submucosal dissection (ESD) have enabled *en bloc* resection of early gastric cancer (EGC) with a negligible risk of lymph node (LN) metastasis irrespective of tumor size or the presence of submucosal fibrosis. ESD has many advantages compared with surgical treatments, such as more accurate histological diagnosis, minimally invasive procedure, high curative resection rate, and low local recurrence rate. Therefore, ESD is widely accepted as a standard treatment strategy for EGC^[1-4]. The indications of ESD for EGC have been gradually expanded^[1,4]. ESD of absolute and expanded indications is recognized as a safe treatment modality for EGC based on recent studies of the long-term outcomes of ESD^[2,4,5].

The World Health Organization classification of gastric carcinomas recognized four main histological patterns based on the predominant histological pattern of the carcinoma, which often co-exists with less dominant elements of other histological patterns: tubular, papillary, mucinous, and poorly cohesive (including signet ring cell type)^[6]. Among these entities, papillary adenocarcinoma is a rare histologic variant of gastric adenocarcinoma that is characterized histologically by epithelial projections scaffolded by a central fibrovascular core^[7]. Its biological behavior and prognostic significance is still unclear because of its rarity. Currently, papillary adenocarcinoma is classified into differentiated-type adenocarcinoma (based on the Japanese classification of gastric carcinoma)^[8] and intestinal type (based on the Lauren classification)^[6]. However, papillary adenocarcinoma has been reported to have a higher rate of liver metastasis and LN

involvement, as well as a lower overall 5-year survival rate compared with non-papillary gastric carcinomas such as tubular adenocarcinoma^[7,9].

Given the more aggressive features of papillary adenocarcinoma, an inevitable question is whether papillary and tubular adenocarcinomas should be treated according to the same ESD indication criteria. It is doubtful that the same ESD indication criteria can be rationally applied to gastric carcinomas with or without considerable papillary adenocarcinoma components^[10-12]. To date, many studies have reported on the safety and outcomes of ESD for differentiatedtype adenocarcinoma of the stomach^[1-4]. However, the number of papillary adenocarcinomas included in these studies was small. To our knowledge, studies investigating the safety and outcomes of ESD for papillary adenocarcinoma-type EGC alone have not been conducted. Therefore, this study aimed to investigate the clinicopathological predictors of LN metastasis and evaluate the outcomes of ESD in papillary adenocarcinoma-type EGCs.

MATERIALS AND METHODS

Study population

From January 2005 to May 2013, a total of 1,510 patients underwent surgical operation or endoscopic resection for EGC at the Pusan National University Hospital. Of these 1510 patients, 64 were histologically diagnosed with papillary adenocarcinoma-type EGC (Figure 1). All patients underwent abdominal computed tomography (CT) to determine the presence of LN or distant metastases before ESD. Endoscopic ultrasonography was also performed as needed in order to rule out submucosal invasion. We divided the 64 patients into 2 groups: group 1 consisted of 49 patients who underwent surgical operation for papillary adenocarcinoma-type EGC and group 2 consisted of 24 patients who underwent ESD as a primary treatment for papillary adenocarcinoma-type EGC. Group 1 patients were enrolled to identify clinicopathological characteristics and predictive factors of LN metastasis in papillary adenocarcinoma-type EGC. Group 2 patients were enrolled to evaluate the outcomes of ESD for papillary adenocarcinoma-type EGC. All patients provided written informed consent before ESD or surgical operation. The study protocol was reviewed and approved by the Institutional Review Board of the Pusan National University Hospital.

Surgical procedures

Laparoscopy-assisted or open gastrectomy was performed with lymphadenectomy, resection, and reconstruction. In laparoscopy-assisted gastrectomy, a laparoscope and trocars were inserted through small incisions in the abdominal wall under general anesthesia. The decision of range for surgical operation

shideng® WJG

Lee HJ et al. ESD in papillary adenocarcinoma

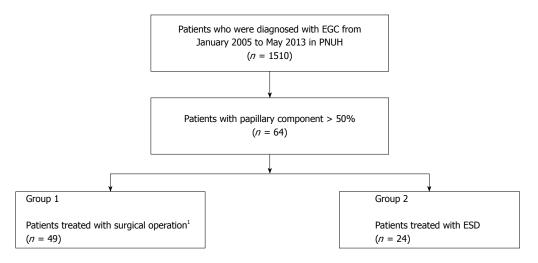

Figure 1 Flowcharts showing the patients enrolled in this study. ¹Nine patients: Additional gastrectomy after endoscopic submucosal dissection. EGC: Early gastric cancer; ESD: Endoscopic submucosal dissection.

was based on the degree of cancer progression, histopathological diagnosis of the biopsy specimen, tumor location, and risk of LN metastasis, morbidity, and mortality. In cases with proximal tumor location, near-total or total gastrectomy was done with Billroth-I or Billroth-II and Roux-en-Y reconstruction methods. Subtotal gastrectomy was done for tumors located in the middle third or lower third of the stomach. D1 or D2 lymphadenectomies were performed on a case-bycase basis.

ESD procedures

ESD procedures were performed by two experienced endoscopists (GH Kim and GA Song) using a singlechannel endoscope (GIF-H260 or GIF-Q260; Olympus Co., Ltd., Tokyo, Japan). ESD was performed under conscious sedation with cardiorespiratory monitoring. For sedation, 5-10 mg of midazolam and 25 mg of meperidine were administered intravenously; propofol was administered as needed during the procedure. First, argon plasma coagulation was used to mark the borders of the lesion, which had been identified by conventional endoscopy or chromoendoscopy with the application of an indigo carmine solution. After marking, a saline solution (0.9% saline with a small amount of epinephrine and indigo carmine) was injected submucosally around the lesion to lift it off the muscular layer. Next, a circumferential mucosal incision was made around the marking dots with an IT knife (Olympus) and/or Flex knife (Olympus). The lesion was completely removed by submucosal dissection with these knives. If necessary, the submucosal injection was repeated and endoscopic hemostasis was achieved. A high-frequency electrosurgical current generator (Erbotom VIO 300D; ERBE, Tübingen, Germany) was used during marking, mucosal incision, submucosal dissection, and hemostasis.

Histopathological evaluation

The macroscopic shapes of lesions were categorized as either protruding (I), non-protruding and nonexcavated (II), or excavated (III). Type II lesions were subclassified as slightly elevated (IIa), flat (IIb), or slightly depressed (IIc). Lesions were classified into 3 groups: elevated (I and IIa), flat (IIb), and depressed (IIc and III) types. Resected specimens were fixed in a 10% formalin solution and serially sectioned at 2-mm intervals to assess tumor involvement in the lateral and vertical margins. Tumor size, depth of invasion, presence of ulceration, lymphovascular invasion (LVI), and LN metastasis were evaluated microscopically.

The tumors were classified histopathologically according to the Japanese classification of gastric carcinoma^[8]. Papillary adenocarcinoma was defined as a tumor in which more than 50% of the tumor area contained papillary structures composed of epithelial projections scaffolded by a central fibrovascular core. Histological types were classified as pure papillary (PP) and mixed papillary (MP) types. The MP type was subclassified as MP type with differentiated component (well and moderately differentiated tubular adenocarcinoma) and MP type with undifferentiated component (poorly differentiated adenocarcinoma and signet-ring cell carcinoma). The depth of mucosal invasion was classified as m1 (confined to the epithelial layer), m2 (invasion of the lamina propria), and m3 (invasion of the muscularis mucosa). The depth of submucosal invasion was classified as sm1 (submucosal invasion of \leq 500 μ m from the muscularis mucosa) and sm2 (submucosal invasion of > 500 μ m from the muscularis mucosa).

In ESD cases, *en bloc* resection was defined as resection in a single piece as opposed to piecemeal resection (in multiple segments). Resection was regarded to be curative when *en bloc* resection

WJG | www.wjgnet.com

Table 1 Clinicopathological characteristics of patients who underwent surgical operation for papillary adenocarcinomatype early gastric cancers n (%)

Characteristic	
No. of patients	49
Median age, yr (range)	66 (48-80)
Gender	
Male	35 (71)
Female	14 (29)
Location	
Upper third	5 (10)
Middle third	2 (4)
Lower third	42 (86)
Macroscopic shape	
Elevated	36 (73)
Flat	0 (0)
Depressed	13 (27)
Ulceration	12 (24)
Histologic type	
PP type	28 (57)
MP with diff.	14 (29)
MP with undiff.	7 (14)
Median size, mm (range)	30 (9-105)
≤ 30	24 (49)
> 30	25 (51)
Depth of invasion	
Mucosa (m1:m2:m3)	14 (0:0:14) (29)
Submucosa (sm1:sm2)	35 (8:27) (71)
Lymphovascular invasion	15 (31)
Lymph node metastasis	9 (18)

PP type: Pure papillary type; MP with diff.: Mixed papillary type with differentiated component; MP with undiff.: Mixed papillary type with undifferentiated component.

was achieved with tumor-free lateral and vertical margins, with histopathological examinations revealing differentiated-type adenocarcinoma, submucosal invasion of \leqslant 500 μm from the muscularis mucosa, and the absence of LVI. Resection was regarded to be non-curative if the above criteria were not met despite complete endoscopic removal of the lesion. For surgical operation, curative resection was defined as the compete removal of macroscopic tumor tissue and tumor-free resection margin on histological examination.

Follow-up

All patients who were treated with ESD underwent post-procedural chest and abdominal radiography and second-look endoscopy on the following day to detect any perforation or bleeding. Proton pump inhibitors and sucralfate were administered to relieve pain, prevent procedure-related bleeding, and promote ulcer healing. Patients without serious symptoms or adverse events were permitted to start food intake the day after the procedure and were discharged within 3-4 d.

In cases of curative resection, follow-up endoscopy was conducted 6 mo after ESD and annually thereafter. Abdominal CT, chest radiography, and laboratory measurements of tumor markers were performed 6 mo after ESD and annually thereafter. In cases of noncurative resection such as those with LVI, a positive vertical margin, or deep submucosal invasion, surgical operation was first recommended to all patients for curative resection. However, for patients who refused surgical operation, follow-up endoscopy with biopsies and abdominal CT were conducted 1-2 mo and 4-6 mo after ESD.

Statistical analysis

Variables were expressed as median (range) values and simple proportions. Fisher's exact test or χ^2 test was used to identify predictive factors of LN metastasis in papillary adenocarcinoma-type EGCs. Statistical calculations were performed using SPSS version 18.0 for Windows software (SPSS Inc., Chicago, IL, United States). A *P* value of < 0.05 was considered statistically significant.

RESULTS

Clinicopathological characteristics of patients with papillary adenocarcinoma-type EGC

Clinicopathological characteristics of the 49 patients who underwent surgical operation for papillary adenocarcinoma-type EGC are summarized in Table 1. Of the 49 patients, 35 were male and 14 were female, with a median age of 66 years (range: 48-80 years). Forty patients underwent primary surgical operation, with the remaining 9 undergoing an additional surgical operation for non-curative resection after ESD. Laparoscopy-assisted gastrectomy with D1 lymphadenectomy was performed in 9 patients, laparoscopy-assisted gastrectomy with D2 lymphadenectomy in 17 patients, and open gastrectomy with D2 lymphadenectomy in 23 patients. Most papillary adenocarcinomas (86%) were located in the lower third of the stomach. Macroscopically, elevated shape was more frequent than depressed shape (73% vs 27%). Regarding histological type, 28 patients (57%) had PP type and 21 patients (43%) had MP type. Median tumor size was 30 mm (range: 9-105 mm). Fourteen patients (29%) had mucosal cancer, and the other 35 patients (71%) had submucosal cancer. The frequencies of LVI and LN metastasis were 31% (15/49) and 18% (9/49), respectively.

Predictive factors of LN metastasis in papillary adenocarcinoma-type EGCs

Clinicopathological characteristics of patients with LN metastasis are described in Table 2. Location, macroscopic shape, ulceration, histological type, and tumor size were not associated with LN metastasis (Table 3). The incidence of LN metastases was higher in submucosal cancers than in mucosal cancers; however, this difference did not reach statistical significance [22.9% (8/35) vs 7.1% (1/14), P = 0.195]. LVI was the only clinicopathological factor significantly



Lee HJ et al. ESD in papillary adenocarcinoma

TIL A CR.				and the second
Table 2 Clinico	pathological	characteristics of	patients with ly	mph node metastasis

Patient No.	Gender/ age	Tumor location	Macroscopic type	Ulceration	Histologic type	Tumor size (mm)	Depth of invasion	Lymphovascular invasion	Pre-treatment ESD indication	Primary treatment
1	F/63	Lower third	∏a	-	PP	35	sm2	+	Out	Op
2	M/58	Lower third	Пa	-	MP + diff.	48	m3	-	In (expanded)	Op
3	F/75	Lower third	I+Ⅱa	-	MP + undiff.	105	sm2	+	Out	Op
4	F/71	Lower third	Пc	+	PP	25	sm2	-	Out	Op
5	M/67	Lower third	Ι	-	MP + undiff.	23	sm2	-	Out	Op
6	M/64	Lower third	Пc	+	PP	35	sm2	+	Out	Op
7	M/58	Lower third	∏c+Ⅲ	+	MP + undiff.	55	sm2	+	Out	Op
8	M/68	Lower third	∏a+∏b	-	PP	27	sm2	+	Out	Op
9	F/63	Lower third	II a	-	MP + diff.	30	sm1	+	In (expanded)	ESD

PP type: Pure papillary type; MP + diff.: Mixed papillary type with differentiated component; MP + undiff.: Mixed papillary type with undifferentiated component; ESD: Endoscopic submucosal dissection; Out: Out-of-ESD indication; In: In ESD indication; Op: Operation.

Table 3 Predictive factors of lymph node metastasis inpapillary adenocarcinoma-type early gastric cancers n (%)

Factors	Lymph nod	P value	
	Present	Absent	
	(n = 9)	(n = 40)	
Location			0.712
Upper third	0 (0)	5 (100)	
Middle third	0 (0)	2 (100)	
Lower third	9 (21.4)	33 (78.6)	
Macroscopic type			0.683
Elevated	6 (16.7)	30 (83.3)	
Depressed	3 (23.1)	10 (76.9)	
Ulceration			0.498
Absent	6 (16.2)	31 (83.8)	
Present	3 (25.0)	9 (75.0)	
Histologic type			0.470
PP type	4 (14.3)	24 (85.7)	
MP with diff.	2 (16.7)	10 (83.3)	
MP with undiff.	3 (33.3)	6 (66.7)	
Tumor size			0.253
≤ 30 mm	3 (12.5)	21 (87.5)	
> 30 mm	6 (24.0)	19 (76.0)	
Depth of invasion			0.195
Mucosa	1 (7.1)	13 (92.9)	
Submucosa	8 (22.9)	27 (77.1)	
Lymphovascular invasion			0.016
Absent	3 (8.6)	32 (91.4)	
Present	6 (42.9)	8 (57.1)	

PP type: Pure papillary type; MP + diff.: Mixed papillary type with differentiated component; MP + undiff.: Mixed papillary type with undifferentiated component.

associated with LN metastasis (P = 0.016).

Application of current criteria of ESD

Table 4 shows the prevalence of LN metastasis in 49 patients with papillary adenocarcinoma-type EGC according to the current indication criteria of ESD. Among the 49 patients, 6 had absolute indication for ESD (intramucosal cancer ≤ 20 mm in size without ulceration) and 11 had expanded indication for ESD (4 patients, intramucosal cancer > 20 mm in size without ulceration; 2 patients, intramucosal cancer ≤ 30 mm with ulceration; and 5 patients, sm1 cancer ≤ 30 mm). The other 32 patients were in out-of-ESD

indication because of tumor size, ulceration, or deep submucosal invasion.

Among the 17 patients with EGC indicated for ESD, 2 patients (11.8%) had LN metastasis. One patient had intramucosal cancer (m3) of histological MP type (with differentiated component) 48 mm in size without ulceration, and the other patient had a submucosal cancer (sm1) of histological MP type (with differentiated component) 30 mm in size with LVI.

Outcomes of patients who underwent ESD for papillary adenocarcinoma-type EGC

During the study period, 24 patients with papillary adenocarcinoma-type EGC underwent ESD as a primary treatment (Figure 2). The clinicopathological characteristics of these 24 patients are summarized in Table 5. In the pre-treatment work-up, 10 patients had absolute indication for ESD and 14 patients had expanded indication for ESD. In all cases, en bloc resection was obtained without treatment-related adverse events. In the final histopathology, 13 patients (54%) had out-of-ESD indication; 9 patients had LVI or deep submucosal invasion, 3 patients had intramucosal cancer > 30 mm in size with ulceration, and 1 patient had sm1 cancer > 30 mm in size (Table 6). Of these patients, 9 underwent additional surgical operation because of non-curative resection, and the other 4 patients were followed-up without operation. Recurrence was not observed during the median follow-up period of 19 mo (range: 6-51 mo) in the 15 patients who only underwent ESD.

DISCUSSION

In the present study, the overall incidence of LN metastasis in the 49 patients who underwent surgery for papillary adenocarcinoma-type EGC was 18.3%. Of the 17 patients who met the current indication criteria of ESD (6 patients, absolute indication; 11 patients, expanded indication), 2 patients with expanded indication of ESD had LN metastasis. Therefore, the rate of LN metastasis in patients with EGC indicated



Table 4 Lymph node metastasis in papillary adenocarcinoma-type early gastric cancers according to the current endoscopic submucosal dissection indication criteria n (%)

		Mucosal can	cer ($n = 14$)	Submucosal cancer $(n = 35)$			
	Ulcer (-)	(n = 10)	Ulcer (+	(n = 4)	sm1 (/	sm2 (n = 27)	
	$\leq 20 \text{ mm} > 20 \text{ mm}$ (n = 6) (n = 4)				≤ 30 mm	> 30 mm	Any size
					(n = 5)	(n = 3)	(n = 27)
Lymph node metastasis	0 (0)	1 (25)	0 (0)	0 (0)	1 (20)	0 (0)	7 (26)

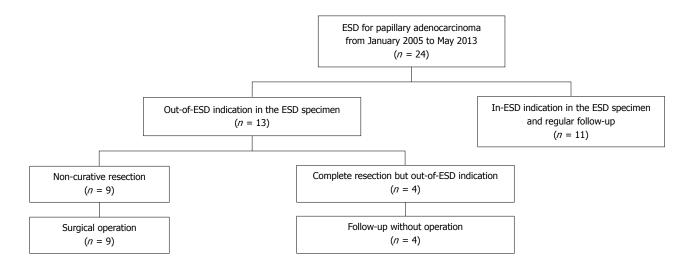

Figure 2 Outcomes of patients who underwent endoscopic submucosal dissection for papillary adenocarcinoma-type early gastric cancer. ESD: Endoscopic submucosal dissection.

Table 5Clinicopathological characteristics of patients who
underwent endoscopic submucosal dissection for papillary
adenocarcinoma-type early gastric cancer n (%)

Characteristic	
No. of patients	24
Median age, yr (range)	68 (56-80)
Gender	
Male	19 (79)
Female	5 (21)
Location	
Upper third	4 (17)
Middle third	0 (0)
Lower third	20 (83)
Macroscopic shape	
Elevated	23 (96)
Flat	1 (4)
Depressed	0 (0)
Ulceration	5 (21)
Histologic type	
PP type	13 (54)
MP with diff.	9 (38)
MP with undiff.	2 (8)
Median size, mm (range)	22 (6-59)
≤ 30	18 (75)
> 30	6 (25)
Depth of invasion	
Mucosa (m1:m2:m3)	14 (0:4:10) (58)
Submucosa (sm1:sm2)	10 (4:6) (42)
Lymphovascular invasion	5 (21)
Lymph node metastasis	1 (4)

PP type: Pure papillary type; MP with diff.: Mixed papillary type with differentiated component; MP with undiff.: Mixed papillary type with undifferentiated component.

for ESD was somewhat high (11.8%). Furthermore, of the 24 patients who underwent ESD as a primary treatment for papillary carcinoma-type EGC, more than half (13 patients) achieved an out-of-ESD indication. Among the 13 patients in out-of-ESD indication, 9 underwent surgical operation because of LVI or deep submucosal invasion.

Papillary adenocarcinoma accounts for approximately 6%-11% of gastric carcinomas and 1% of EGCs^[7,9,13,14]. There have been few reports on the clinicopathological characteristics of papillary adenocarcinoma because of its rarity^[7,9]. Papillary adenocarcinomas tend to occur in older patients and have a proximal tumor location, elevated shape in the early stage, frequent liver metastasis, higher rate of LN involvement, and lower overall 5-year survival rate compared with non-papillary gastric carcinomas. In the present study, the frequency of papillary adenocarcinoma-type EGC was 4.2% (64/1510). Most papillary adenocarcinoma-type EGCs had an elevated shape (73%) and were located in the lower third of the stomach (86%).

Despite the more aggressive features of papillary adenocarcinoma, it is currently classified as a differentiated-type adenocarcinoma and, therefore, papillary adenocarcinoma-type and tubular adenocarcinomatype EGCs have been treated according to the same ESD indication criteria. Many recent studies have reported a high curative resection rate (84%-95%) and excellent long-term outcomes (a 5-year survival rate of

Patient No.	Gender/age	Ulceration	Histologic type	Tumor size (mm)	Pre-treatment ESD indication	Depth of invasion	LVI	Additional surgery	Follow-up period (mo)	Recurrence
1	M/74	-	PP	18	Absolute	m3	+	Yes	3	No
2	M/80	-	MP + undiff.	18	Absolute	sm2	+	Yes	7	No
3	M/68	-	PP	18	Absolute	sm2	-	Yes	18	No
4	M/66	-	PP	13	Absolute	sm2	-	Yes	20	No
5	M/56	+	PP	32	Expanded	m2	-	No	34	No
6	M/78	+	MP + diff.	34	Expanded	m3	-	No	3	No
7	M/74	+	PP	59	Expanded	m3	-	No	26	No
8	M/56	-	PP	24	Expanded	sm1	+	Yes	3	No
9	F/63	-	MP + diff.	30	Expanded	sm1	+	Yes	51	No
10	F/71	+	MP + diff.	32	Expanded	sm1	-	No	41	No
11	M/65	-	PP	22	Expanded	sm2	-	Yes	8	No
12	M/66	-	MP + diff.	24	Expanded	sm2	+	Yes	26	No
13	F/73	-	MP + undiff.	31	Expanded	sm2	-	Yes	24	No

Table 6 Clinicopathologic characteristics of patients in out-of-endoscopic submucosal dissection indication

ESD: Endoscopic submucosal dissection; LVI: Lymphovascular invasion; PP type: Pure papillary type; MP + diff.: Mixed papillary type with differentiated component; MP + undiff.: Mixed papillary type with undifferentiated component.

92%-100%) for ESD in EGC based on the absolute and expanded indications^[1-4,11]. However, the number of patients with papillary adenocarcinoma included in these studies was small. Therefore, it is possible that the safety risks of ESD for papillary adenocarcinomatype EGC have been overlooked.

Known predictive factors of LN metastasis in EGC include tumor size, histological type, depth of invasion, and LVI^[15]. The overall incidence of LN metastasis in EGC is known to exceed 10% (2%-5% for mucosal cancer vs > 20% for submucosal cancer; 0.4% for differentiated-type intramucosal cancer; 0.4% for undifferentiated-type intramucosal cancer)^[5,15,16]. In the present study, LVI was a predictive factor of LN metastasis in papillary adenocarcinoma-type EGC. The incidence of LN metastasis was 7.1% in mucosal cancer and 22.9% in submucosal cancer. Therefore, the rate of LN metastasis in papillary adenocarcinoma type-EGCs was higher in the present study than in previous reports.

The criteria of surgical operation after non-curative endoscopic resection of EGC have yet to be clearly defined. To date, the criteria of surgical operation after ESD for EGC include positive lateral or vertical margins, deep submucosal invasion (> 500 μ m), LVI, or undifferentiated-type histology^[10,11,17,18]. The frequency of surgical operation after ESD is 2.1%-14.6%, according to previous reports^[19,20]. The rate of surgical operation for papillary adenocarcinoma-type EGC because of LVI or deep submucosal invasion was higher (37.5%) in our study than in previous reports. It is impossible to directly compare our results with those of previous studies because of the relatively small number of patients and the exclusion of other carcinoma types in our study. However, papillary adenocarcinomatype EGCs tended to have a higher frequency of LN metastasis and additional surgical operation after ESD in the present study compared with other differentiatedtype EGCs in the previous reports, even for tumors that met the current indication criteria of ESD^[5,15,16,19,20].

Our study demonstrated that ESD for papillary adenocarcinoma-type EGC should be approached more carefully because of the higher frequency of LN metastasis, LVI, and deep invasion. To our knowledge, this is the first study to demonstrate the outcomes of ESD for papillary adenocarcinoma-type EGC alone. However, our study has some limitations. Firstly, potential selection biases may have been present because of the retrospective nature of the study. Treatment options were selected on a case-by-case basis according to clinical judgment and patient factors. Secondly, our study had a relatively small number of patients and a short follow-up period. Further large-scale prospective studies with longer follow-up periods are needed to clarify the clinicopathological characteristics and outcomes of ESD in papillary adenocarcinoma-type EGC. Lastly, because a tumor's histopathological type is typically defined as the predominant type in cases with mixed histopathological components, we defined papillary adenocarcinoma as a tumor in which more than 50% of the tumor area contained papillary structure. However, it is possible that other histopathological components of papillary adenocarcinomas could confer different clinicopathological characteristics and ESD outcomes. Further investigation is required to determine the contribution of papillary and non-papillary components of EGC to clinicopathological characteristics and ESD outcomes.

In conclusion, papillary adenocarcinoma-type EGCs are classified as differentiated-type carcinoma and, therefore, treated with ESD according to the same indication criteria as other differentiated-type carcinomas such as tubular adenocarcinoma. However, our study demonstrated that the rate of LN metastasis under the current ESD indication criteria was somewhat high (11.8%). In addition, more than half of the

patients who underwent ESD as a primary treatment for papillary carcinoma-type EGC ultimately achieved out-of-ESD indication. Therefore, the use of ESD should be more carefully considered for papillary adenocarcinoma-type EGCs with suspected ESD indication after pre-treatment work-up compared with other differentiated-type adenocarcinomas because of their higher frequency of LN metastasis and additional surgical operation.

COMMENTS

Background

Papillary adenocarcinoma of the stomach is associated with a higher frequency of lymph node (LN) and liver metastasis, as well as poor surgical outcome, compared with tubular adenocarcinoma. Given the more aggressive features of papillary adenocarcinoma, an inevitable question is whether papillary and tubular adenocarcinomas should be treated according to the same endoscopic submucosal dissection (ESD) indication criteria.

Research frontiers

Studies investigating the safety and outcomes of ESD for papillary adenocarcinoma-type EGC alone are currently few. In this study, the authors investigated the clinicopathological predictors of LN metastasis and evaluated the outcomes of ESD in papillary adenocarcinoma-type early gastric cancers (EGCs).

Innovations and breakthroughs

The overall prevalence of LN metastasis in papillary adenocarcinoma-type EGCs was 18.3%. Of patients with papillary adenocarcinoma-type EGCs who met the current indication criteria of ESD, the rate of LN metastasis somewhat high (11.8%). Furthermore, of patients who underwent ESD as a primary treatment for papillary carcinoma-type EGC, more than half achieved an out-of-ESD indication.

Applications

The use of ESD should be more carefully considered for papillary adenocarcinoma-type EGCs with suspected ESD indication after pre-treatment workup compared with other differentiated-type adenocarcinomas because of their higher frequency of LN metastasis and additional surgical operation.

Terminology

Papillary adenocarcinoma is a rare histologic variant of gastric adenocarcinoma that is characterized histologically by epithelial projections scaffolded by a central fibrovascular core. Currently, papillary adenocarcinoma is classified as a differentiated-type adenocarcinoma.

Peer-review

The authors present a large retrospective study with 49 patients with papillary adenocarcinoma of the stomach treated with either surgical operation or endoscopic submucosal dissection. The study is the largest study to date to compare the outcome of surgical interventions and ESD for this rare histopathologic entity.

REFERENCES

- Abe N, Gotoda T, Hirasawa T, Hoteya S, Ishido K, Ida Y, Imaeda H, Ishii E, Kokawa A, Kusano C, Maehata T, Ono S, Takeuchi H, Sugiyama M, Takahashi S. Multicenter study of the long-term outcomes of endoscopic submucosal dissection for early gastric cancer in patients 80 years of age or older. *Gastric Cancer* 2012; 15: 70-75 [PMID: 21667133 DOI: 10.1007/s10120-011-0067-8]
- 2 Choi MK, Kim GH, Park do Y, Song GA, Kim DU, Ryu DY, Lee BE, Cheong JH, Cho M. Long-term outcomes of endoscopic submucosal dissection for early gastric cancer: a single-center experience. *Surg Endosc* 2013; 27: 4250-4258 [PMID: 23765426 DOI: 10.1007/s00464-013-3030-4]
- 3 Abe S, Oda I, Suzuki H, Nonaka S, Yoshinaga S, Odagaki T, Taniguchi H, Kushima R, Saito Y. Short- and long-term outcomes of endoscopic submucosal dissection for undifferentiated early

gastric cancer. *Endoscopy* 2013; **45**: 703-707 [PMID: 23990481 DOI: 10.1055/s-0033-1344396]

- 4 Chung IK, Lee JH, Lee SH, Kim SJ, Cho JY, Cho WY, Hwangbo Y, Keum BR, Park JJ, Chun HJ, Kim HJ, Kim JJ, Ji SR, Seol SY. Therapeutic outcomes in 1000 cases of endoscopic submucosal dissection for early gastric neoplasms: Korean ESD Study Group multicenter study. *Gastrointest Endosc* 2009; **69**: 1228-1235 [PMID: 19249769 DOI: 10.1016/j.gie.2008.09.027]
- 5 Gotoda T, Yanagisawa A, Sasako M, Ono H, Nakanishi Y, Shimoda T, Kato Y. Incidence of lymph node metastasis from early gastric cancer: estimation with a large number of cases at two large centers. *Gastric Cancer* 2000; **3**: 219-225 [PMID: 11984739]
- 6 Lauren P. The two histological main types of gastric carcinoma: diffuse and so-called intestinal-type carcinoma. An attempt at a histo-clinical classification. *Acta Pathol Microbiol Scand* 1965; 64: 31-49 [PMID: 14320675]
- 7 Hu B, El Hajj N, Sittler S, Lammert N, Barnes R, Meloni-Ehrig A. Gastric cancer: Classification, histology and application of molecular pathology. *J Gastrointest Oncol* 2012; 3: 251-261 [PMID: 22943016 DOI: 10.3978/j.issn.2078-6891.2012.021]
- 8 Japanese Gastric Cancer Association. Japanese classification of gastric carcinoma: 3rd English edition. *Gastric Cancer* 2011; 14: 101-112 [PMID: 21573743 DOI: 10.1007/s10120-011-0041-5]
- 9 Yasuda K, Adachi Y, Shiraishi N, Maeo S, Kitano S. Papillary adenocarcinoma of the stomach. *Gastric Cancer* 2000; 3: 33-38 [PMID: 11984707]
- 10 Takizawa K, Ono H, Kakushima N, Tanaka M, Hasuike N, Matsubayashi H, Yamagichi Y, Bando E, Terashima M, Kusafuka K, Nakajima T. Risk of lymph node metastases from intramucosal gastric cancer in relation to histological types: how to manage the mixed histological type for endoscopic submucosal dissection. *Gastric Cancer* 2013; 16: 531-536 [PMID: 23192620 DOI: 10.1007/s10120-012-0220-z]
- 11 Hanaoka N, Tanabe S, Mikami T, Okayasu I, Saigenji K. Mixedhistologic-type submucosal invasive gastric cancer as a risk factor for lymph node metastasis: feasibility of endoscopic submucosal dissection. *Endoscopy* 2009; **41**: 427-432 [PMID: 19418397 DOI: 10.1055/s-0029-1214495]
- 12 Okada K, Fujisaki J, Yoshida T, Ishikawa H, Suganuma T, Kasuga A, Omae M, Kubota M, Ishiyama A, Hirasawa T, Chino A, Inamori M, Yamamoto Y, Yamamoto N, Tsuchida T, Tamegai Y, Nakajima A, Hoshino E, Igarashi M. Long-term outcomes of endoscopic submucosal dissection for undifferentiated-type early gastric cancer. *Endoscopy* 2012; 44: 122-127 [PMID: 22271022 DOI: 10.1055/s-0031-1291486]
- 13 Xuan ZX, Ueyama T, Yao T, Tsuneyoshi M. Time trends of early gastric carcinoma. A clinicopathologic analysis of 2846 cases. *Cancer* 1993; 72: 2889-2894 [PMID: 8221554]
- 14 Uefuji K, Ichikura T, Tamakuma S. Clinical and prognostic characteristics of papillary clear carcinoma of stomach. *Surg Today* 1996; 26: 158-163 [PMID: 8845606]
- 15 Kim KJ, Park SJ, Moon W, Park MI. Analysis of factors related to lymph node metastasis in undifferentiated early gastric cancer. *Turk J Gastroenterol* 2011; 22: 139-144 [PMID: 21796549]
- 16 Akagi T, Shiraishi N, Kitano S. Lymph node metastasis of gastric cancer. *Cancers* (Basel) 2011; 3: 2141-2159 [PMID: 24212800 DOI: 10.3390/cancers3022141]
- 17 Fujii M, Egashira Y, Akutagawa H, Nishida T, Nitta T, Edagawa G, Kurisu Y, Shibayama Y. Pathological factors related to lymph node metastasis of submucosally invasive gastric cancer: criteria for additional gastrectomy after endoscopic resection. *Gastric Cancer* 2013; 16: 521-530 [PMID: 23179370 DOI: 10.1007/s10120-012-0215-9]
- 18 Oda I, Gotoda T, Sasako M, Sano T, Katai H, Fukagawa T, Shimoda T, Emura F, Saito D. Treatment strategy after non-curative endoscopic resection of early gastric cancer. *Br J Surg* 2008; 95: 1495-1500 [PMID: 18942058 DOI: 10.1002/bjs.6305]
- 19 Jung H, Bae JM, Choi MG, Noh JH, Sohn TS, Kim S. Surgical outcome after incomplete endoscopic submucosal dissection of

gastric cancer. Br J Surg 2011; 98: 73-78 [PMID: 21136563 DOI: 10.1002/bjs.7274]

20 Noh H, Park JJ, Yun JW, Kwon M, Yoon DW, Chang WJ, Oh HY, Joo MK, Lee BJ, Kim JH, Yeon JE, Kim JS, Byun KS, Bak YT. Clinicopathologic characteristics of patients who underwent curative additional gastrectomy after endoscopic submucosal dissection for early gastric cancer or adenoma. *Korean J Gastroenterol* 2012; **59**: 289-295 [PMID: 22544026]

P- Reviewer: Moeschler O, Teoh AYB S- Editor: Ma YJ L- Editor: Rutherford A E- Editor: Liu XM







Published by Baishideng Publishing Group Inc

8226 Regency Drive, Pleasanton, CA 94588, USA Telephone: +1-925-223-8242 Fax: +1-925-223-8243 E-mail: bpgoffice@wjgnet.com Help Desk: http://www.wjgnet.com/esps/helpdesk.aspx http://www.wjgnet.com





© 2015 Baishideng Publishing Group Inc. All rights reserved.