

Beyond the World Health Organization grading of infiltrating gliomas: advances in the molecular genetics of glioma classification

Krishanthan Vigneswaran¹, Stewart Neill², Costas G. Hadjipanayis¹

¹Department of Neurosurgery; ²Department of Pathology, Brain Tumor Nanotechnology Laboratory, Winship Cancer Institute of Emory University, Emory University School of Medicine Atlanta, GA 30322, USA

Correspondence to: Costas G. Hadjipanayis, MD, PhD. Department of Neurosurgery, Brain Tumor Nanotechnology Laboratory, Winship Cancer Institute of Emory University, Emory University School of Medicine Atlanta, 1365B Clifton Rd, Suite 6200, Atlanta, GA 30322, USA. Email: chadjip@emory.edu.

Background: Traditional classification of diffuse infiltrating gliomas (DIGs) as World Health Organization (WHO) grades II-IV is based on histological features of a heterogeneous population of tumors with varying prognoses and treatments. Over the last decade, research efforts have resulted in a better understanding of the molecular basis of glioma formation as well as the genetic alterations commonly identified in diffuse gliomas.

Methods: A systematic review of the current literature related to advances in molecular phenotypes, mutations, and genomic analysis of gliomas was carried out using a PubMed search for these key terms. Data was studied and synthesized to generate a comprehensive review of glioma subclassification.

Results: This new data helps supplement the existing WHO grading scale by subtyping gliomas into specific molecular groups. The emerging molecular profile of diffuse gliomas includes the studies of gene expression and DNA methylation in different glioma subtypes. The discovery of novel mutations in isocitrate dehydrogenase 1 and 2 (*IDH1* and *IDH2*) provides new biomarkers as points of stratification of gliomas based on prognosis and treatment response. Gliomas that harbor CpG island hypermethylator phenotypes constitute a subtype of glioma with improved survival. The difficulty of classifying oligodendroglial lineage of tumors can be aided with identification of 1p/19q codeletion. Glioblastomas (GBMs) previously described as primary or secondary can now be divided based on gene expression into proneural, mesenchymal, and classical subtypes and the identification of mutations in the promoter region of the telomerase reverse transcriptase (*TERTp*) have been correlated with poor prognosis in GBMs.

Conclusions: Incorporation of new molecular and genomic changes into the existing WHO grading of DIGs may provide better patient prognostication as well as advance the development of patient-specific treatments and clinical trials.

Keywords: Biological markers; genomics; glioma; mutations; prognosis

Submitted Sep 26, 2014. Accepted for publication Feb 12, 2015.

doi: 10.3978/j.issn.2305-5839.2015.03.57

View this article at: <http://dx.doi.org/10.3978/j.issn.2305-5839.2015.03.57>

Introduction

Diffuse infiltrating gliomas (DIGs) are the second most common primary central nervous system (CNS) neoplasm and account for 80% of primary malignant gliomas. The total incidence of primary CNS tumors is approximately 18.7 per 100,000 persons in the United States and 7 per 100,000 worldwide. While primary CNS tumors account for only 2% of primary tumors, they cause 7% of the years

of life lost from cancer before age 70. More than half of these gliomas are glioblastomas (GBMs) for which the overall 5-year survival rate remains less than 5% (1-6).

Current glioma classifications are based on the 2007 World Health Organization (WHO) grading scale, which separates gliomas based on cytologic features and degrees of malignancy after hematoxylin and eosin (H&E) staining (*Table 1*). This system was first employed in the 1920s when Bailey and Cushing first classified glial tumors

Table 1 WHO 2007 classification for diffuse gliomas

Type	Grade	Description	Median survival (years)
Astrocytoma	II	Found diffusely infiltrating into surrounding neural tissue; increased hypercellularity, no mitosis	6-8
Oligodendroglioma	II	Occur in the white matter and cortex of the cerebral hemispheres, low mitotic activity, no necrosis	12
Oligoastrocytoma	II	Diffuse mixed tumor with mixed glial background	3 to >10
Anaplastic-astrocytoma/ oligodendroglioma	III	Highly infiltrating tumors with increased mitotic activity; no necrosis or vascular proliferation	3
Glioblastoma	IV	Infiltrating glial neoplasm with necrosis and micro-vascular proliferation; high rate of mitosis	1 to 2

WHO, World Health Organization.

Table 2 Review of glioma markers that aid in diagnosis and prognosis of diffuse gliomas—utility of glioma markers and methods of assessment

Marker	Diagnosis	WHO Grade	Prognosis	IHC	FISH	PCR/SNP
IDH1/2	Glioma; 2 ^o GBM	WHO > II	Progression free survival >5 years	Yes	No	Yes
1p19q	Oligodendroglioma	WHO > II	Progression free survival >5 years	No	Yes	Yes
MGMT	No diagnostic role	WHO III-IV	Improved response to TMZ	No	No	Yes
+7/+10	1 ^o GBM; progression	WHO III-IV	Poor	No	No	Yes

WHO, World Health Organization; IHC, immunohistochemistry; PCR, polymerase chain reaction; MGMT, O⁶-methyl-guanine-DNA methyltransferase; TMZ, temozolamide.

by their similarity to known glial cell types: astrocytes, oligodendrocytes, etc. Thus the cytologic features place diffuse gliomas into large categories of astrocytomas, oligodendrogliomas, and mixed oligoastrocytomas (7,8). Infiltrating gliomas are graded as WHO II-IV (Grade I are typically solid and non-infiltrative tumors such as pilocytic astrocytomas and subependymal giant cell astrocytomas); histologic grading is based on findings of nuclear atypia, proliferative (mitotic) activity, microvascular proliferation, and necrosis (9). Currently, the WHO classification scheme remains a practical and effective means to classify gliomas and is the only widely accepted system. However, this system is based solely on histologic visual criteria and prone to subjective inter-observer variation. Many cases fail to adhere to one class and are not reliably associated with tumor aggressiveness, treatment response, and ultimately progression-free survival (8). Interpreting cellularity, anaplasia, or even cell type is not always possible due to the histological heterogeneity of tumors (7). Tumors of the same WHO grade can have a different clinical course. One solution to this conundrum is to use molecular and cytogenetic information to assist in diffuse glioma

classification. In concert with histologic assessment, genetic sub-grouping of gliomas may produce more accurate and reproducible diagnostic criteria than the current system. Hence, treatment protocols could be established based on genetic background and copy number abnormalities (CNAs). Improving glioma classification may impact patient treatment and survival.

In this review, we aim to use the existing WHO classification of diffuse gliomas (grade II-IV) and incorporate the most recent advances in genetic and molecular subclassification schemes within each group. Beginning with a brief description of four criteria used to help with subtyping gliomas, we will then apply these groupings to the WHO classifications (*Table 2*). The aim of translational medicine remains to take this new wealth of information and implant it within the framework of our existing clinical schema to enhance clinical decision making, and ultimately improve patient treatments and prognoses.

Isocitrate dehydrogenase mutations

The classification of infiltrating gliomas in adults has been

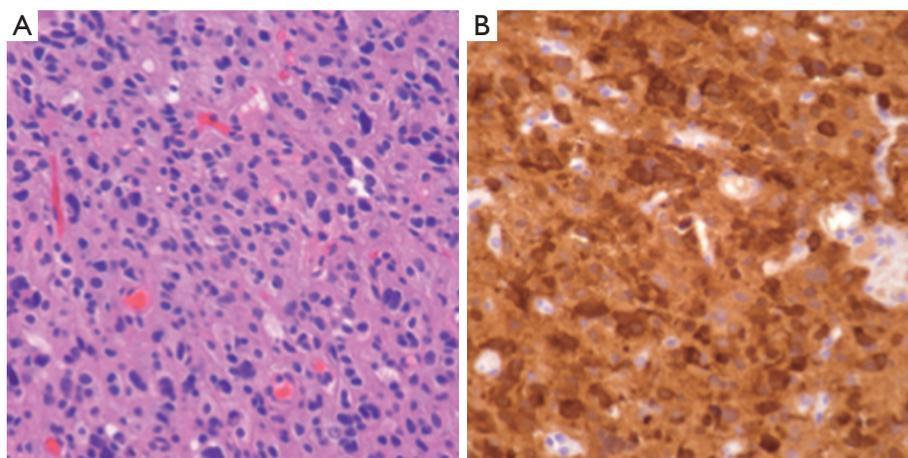

Figure 1 IDH1 IHC staining of an AA at 40x. (A) H&E stain of AA; (B) IDH1 R132H IHC of AA shows high levels of intracellular mutant IDH protein in neoplastic cells. IDH1, isocitrate dehydrogenase 1; IHC, immunohistochemical; AA, anaplastic astrocytoma; H&E, hematoxylin and eosin.

altered by the discovery and characterization of the *IDH1* and *IDH2* mutations in a subset of these neoplasms. Molecular profiling based on IDH mutational status has been described over the last 6 years as a significant prognostic marker; further investigation has clarified that IDH mutant tumors constitute a genetically and clinically distinct group of neoplasms as compared to their IDH wild-type counterparts (10).

IDH1 mutations were first described in GBM (WHO grade IV) tumors. Continued research has focused on the role of IDH mutations in lower grade gliomas (11). IDH mutations are found in a minority (12%) of GBMs but in approximately 70% of grade II-III infiltrating gliomas (9,12). IDH mutations are subdivided into *IDH1* vs. *IDH2* mutations. Approximately 90% of IDH mutations occur with *IDH1*. The most common *IDH1* mutation is a R132H point mutation. Several other mutations are described in the literature at codon 132 and codon 172 for *IDH2* (9).

Research into CNS tumorigenesis has found that IDH mutations take part in the initial transformation of a glial cell into a tumor cell; proposed models of gliomagenesis suggest that the early event of an IDH mutation is followed by further changes along stereotypic molecular and cytogenetic pathways corresponding to “oligodendroglial” or “astrocytic” differentiation (13). Broadly, molecular profiling studies have noted that most neoplasms with an “oligodendroglial” profile as well as a subset of neoplasms with an “astrocytic” profile carry *IDH1/2* mutations (14).

Overall, *IDH1/2* mutations serve as important biomarkers for diffuse gliomas. *IDH* mutant gliomas behave less aggressively and have a better prognosis as compared to

IDH wild-type gliomas. The finding of an *IDH* mutation confers a better prognosis regardless of tumor grade and other variables, serving as an independent prognostic factor (11,15). Though IDH mutations can be the precursor to CNS glioma formation, the presence of IDH mutations is associated with a positive predictive value for better progression free survival and overall survival (16).

Whether mutations in IDH result in a loss of tumor suppressor function, or act as an oncogene, remains a source of debate. It has been hypothesized that the effects of the IDH mutant enzyme’s product, 2-hydroxyglutarate (2-HG), changes a cell’s methylation profile, alters cell telomere length, and gene expression. The effects of IDH mutations also produce decreased cytoplasmic levels of alpha-ketoglutarate and NADPH that may in turn stabilize hypoxia inducible factor 1- α facilitating cellular proliferation (17,18).

IDH1/2 mutations can be assessed through several methods. As these are point mutations, several polymerase chain reaction (PCR) assays are available. Alternatively, immunohistochemistry (IHC) for *IDH1* mutant protein can be employed to study tissue samples (Figure 1) by testing for the R132H mutation. Assays for *IDH1* mutations can not only serve as methods to provide prognostic information regarding known neoplasms, but also can aid in the original diagnosis of neoplasia (19).

1p/19q co-deletion

There is great inter-observer variability in classifying

gliomas as pure astrocytomas, oligodendrogliomas, or mixed oligoastrocytomas leading to diagnostic uncertainty and varying treatment practices. Unbalanced translocation of chromosomes 1 and 19 with deletion of the 1p arm and the 19q arm is found in close to 70% of histologically defined oligodendrogliomas. It is reported this number may be as high as 90% using strict histological criteria (14,20,21).

A 1p/19q codeletion is considered to be the objective molecular definition of oligodendroglial lineage, and tumors that lack the codeletion are often observed to have *ATRX* and *TP53* mutations, which are putative markers for astrocytic lineage. Further, 1p/19q codeletions and *ATRX/TP53* mutations are relatively exclusive of one another, supporting the argument of two separate lineages that can be identified on a molecular basis to supplement histological diagnosis. The 1p/19q loss may be itself a mechanism of inactivation of *CIC* and *FUBP1*. Profiling studies show that *FUBP1* and *CIC* mutations occur simultaneously with *IDH* mutations, creating a unique molecular profile for oligodendrogliomas (22).

Oligodendrogliomas with a 1p/19q co-deletion behave in an indolent fashion and tend to respond well to chemotherapy (20). Testing for the presence of a 1p/19q co-deletion is essential for gliomas that appear oligodendroglial in origin. FISH analysis, multiplex PCR, and SNP array are common techniques used to test for the co-deletion. A 1p/19q codeletion is associated with improved prognosis in low-grade gliomas (LGGs) and predictive of improved outcomes with chemotherapy and radiation (14,21,23).

O⁶-methyl-guanine-DNA methyltransferase (MGMT) status

The DNA repair enzyme MGMT repairs O⁶ alkyl guanine adducts. The repair enzyme mechanism interferes with the overlapping effect of temozolamide (TMZ), which alkylates at the O⁶ position of guanine. The *MGMT* gene has a 5'-promoter region that contains a CpG island, and methylation of the CpG island results in epigenetic silencing of gene transcription (23,24). *MGMT* promoter methylation was identified in 36% of the overall population of glioma series studied which demonstrated the presence of the mutation improves the effect of TMZ and ultimately increases overall survival regardless of treatment arm (25). Numerous trials have shown that *MGMT* promoter methylation is a prognostic marker associated with improved survival (25-28). *MGMT* promoter methylation can be associated with 1p/19q codeletions as well as *IDH* mutations suggesting it may be an epiphenomenon related to these or other factors that result in improved survival (29).

Genetic classifications

The recent trend towards genomic profiling of gliomas has led to the exploration of classifying lesions into molecular groups based on multi-gene predictors. This classification may allow for the identification of new targets with the additional benefits of predictive markers for target therapies. The Cancer Genome Atlas (TCGA) database first sequenced GBM in 2008. Researchers have examined DNA, mRNA, microRNA and epigenetic profiling to identify multiple glioma subtypes with different clinical outcomes. Genetic abnormalities involving gain and loss of heterozygosity (LOH) of chromosome 7 and 10 respectively with associated *EGFR* amplification and *PTEN* loss drive tumorigenesis in high-grade gliomas (30,31). Similarly, the presence of mutations involved in the receptor tyrosine kinase (RTK), p53, or *RB* pathways have similar associations with high-grade gliomas. Ultimately, patient specific data from high throughput screening will be utilized for diagnosis, prognostication, and patient-specific therapy based on the unique genetic signature of their neoplasm (Figures 2,3).

Gliomas

Low grade gliomas (LGGs): WHO grade II

Epidemiology

Low-grade infiltrating gliomas (LGG; WHO grade II) account for 28% of primary CNS tumors in the United States and often progress to high-grade gliomas (WHO grade III and IV). Oligodendrogliomas make up 5% and astrocytomas make up 17.4% with the remaining being classified as oligoastrocytomas. Patients with grade II lesions have a 5-year survival rate of approximately 50% without taking into account any molecular subclassifications (32). The median age at time of diagnosis ranges between 43 and 48, depending on histologic subtype (33).

Pathology/IHC

Basic histological classification of a LGG is based on cytologic evaluation of astrocytic or oligodendroglial differentiation. Based on the 2007 WHO classification, astrocytic and oligodendroglial gliomas are divided into three histological types: diffuse astrocytoma, oligoastrocytomas, and oligodendrogliomas (9). In all types there is diffuse invasion without a clear tumor border in addition to nuclear atypia as compared to non-neoplastic cellular counterparts. Individual tumor cells

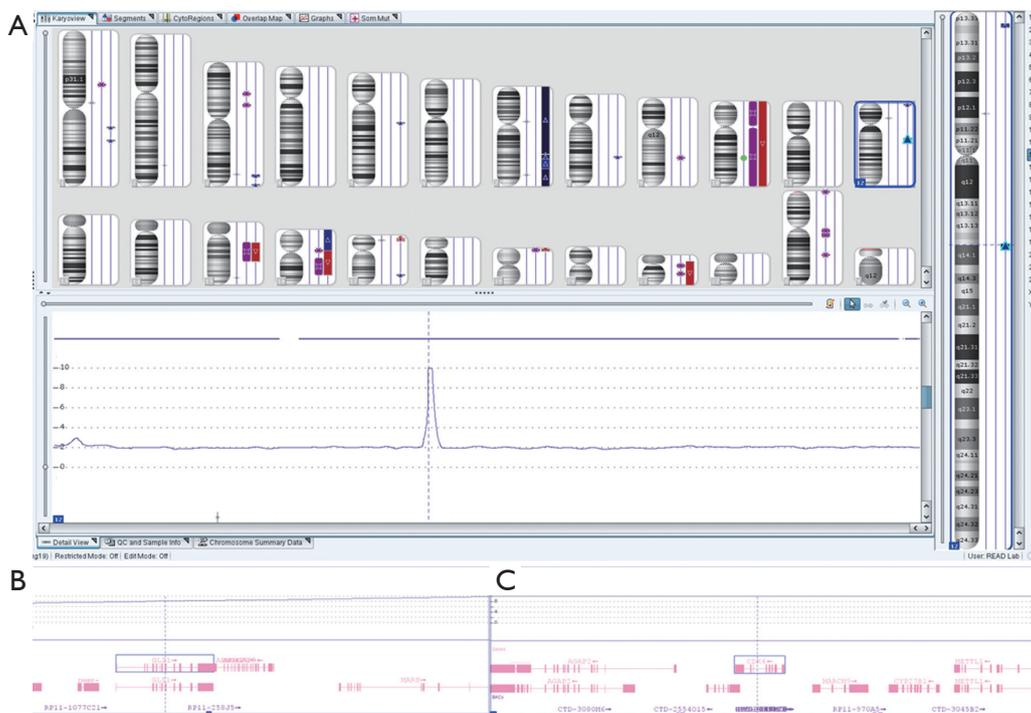

Figure 2 Virtual karyotype generated from a SNP array by chromosome analysis suite freeware. (A) Chromosome analysis suite virtual karyotype of a patient with GBM who had tissue sent for SNP array analysis. Classical findings of Chr 10 loss and 7 gain are identified with novel focal amplifications of Chr 12 (B) of *GLI1* and (C) *CDK4*. This unique genomic profile is the signature of a classical GBM with new therapeutic targets in *GLI/CDK4/6*. Similar analysis can be carried out on high grade gliomas to help with diagnosis when histology is equivocal and aid in determining prognosis. GBM, glioblastomas.



Figure 3 NCBI BLAST readout for a portion of the genome associated with unique amplifications identified in chromosome analysis. Data identified in chromosome analysis can be further interpreted with aid of online resources to aid in the discovery of new mutations and subclass of gliomas. In the above NCBI query of the amplified portion of Chr 12 identified in prior patient, we are able to view all genes that may be affected as a result of the mutation and determine which genes are of known clinical significance and which remain to be studied.

may show nuclear irregularity (in the case of astrocytomas) or round nuclei with perinuclear clearing (in the case of oligodendrogliomas). Some tumors show a mix of cellular morphologies, leading to the designation of oligoastrocytoma (9).

Clinically, most diffuse astrocytomas are well-differentiated and slow growing, with a tendency to recur after surgical resection, often with progression to higher grade gliomas (8). Oligodendrogliomas are typically even more indolent; however, these lesions also eventually progress to higher grade lesions (34).

Immunohistochemical staining for glial fibrillary acidic protein (GFAP) often permits confirmation of glial origin. Immunohistochemical staining for mitotic activity using the antibody *MIB-1* can also be employed to verify a low proliferative index (35). Additional staining for p53 can assist in the designation of a lesion as a neoplastic glial process and is more commonly positive in astrocytic tumors (36). Currently, these criteria are employed to make the final pathological diagnosis of a WHO II glioma. Further stratification based on molecular and genetic changes must be considered to enhance a clinician's ability to determine prognosis and treatment course.

Genetics and molecular markers

A review of literature over the last five years indicates that there is a growing consensus that patients diagnosed with LGG should be stratified into two groups based on 1p/19q codeletion and IDH mutational status (17,20,37). Genetically, LGGs contain *IDH1* mutations in 70-80% of cases. Additionally *TP53* mutations are seen in ~60% of astrocytomas whereas over 70% of histologically defined oligodendrogliomas show codeletion of 1p/19q. The mixed oligoastrocytomas carry either *TP53* mutations or 1p/19q co-deletions as these alterations are for the most part mutually exclusive (38,39). IDH mutations and 1p/19q co-deletion have been studied extensively in retrospective and prospective trials and are shown to be associated with improved prognosis.

The workup of infiltrating LGGs in an adult requires determination of its nature as an astrocytic or oligodendroglial neoplasm. Aside from histological findings as discussed above, testing for molecular and cytogenetic features can aid in classification and provides additional information for patients and treating clinicians. Most important is the definition of a tumor's IDH mutation status, which can be assessed through IHC (for the protein product of the most common mutation) or molecular

methods (19). Second, delineation of a 1p/19q co-deletion within an infiltrating glioma provides cytogenetic evidence of an oligodendroglial tumor and places the tumor in a distinct category with prognostic and predictive relevance (40). Third, identification of an *ATRX* or *TP53* mutation supports the interpretation that the neoplasm is an infiltrating astrocytoma, since these abnormalities are rarely seen in oligodendrogliomas (*Figures 4,5*) (38,39). Molecular profiling has shown that infiltrating astrocytomas in adults with *ATRX* and *TP53* mutations often co-segregate with *IDH* mutations and behave in a more indolent fashion than *IDH* wild-type astrocytomas (14,21,39). Use of PCR assays or next-generation sequencing in addition to IHC can help identify these mutations (*Figures 2,3*) (35,38).

Ultimately, one can use this data to stratify three groups of patients with histological LGGs: 1p/19q co-deletion with IDH mutations and 1p/19q intact patients with or without IDH mutations (1p/19q co-deletion is almost always associated with IDH mutations) (*Table 3*). Those patients with 1p/19q co-deletions are diagnosed with oligodendrogliomas and it is believed that this codeletion will eventually become a requirement for the diagnosis of oligodendrogliomas. In combination with 1p/19q assessment, use of *TP53* and *ATRX* evaluation may allow for definitive molecular classification of tumors thought to be mixed by histologic parameters (oligoastrocytomas) (39). Research continues into identifying other molecular markers that may help with prognostication in LGGs.

In clinical practice, oligodendroglioma patients, without chromosomal 1p19q codeletions, may need to be followed more closely with serial imaging at shorter time intervals. Patients with WHO grade II astrocytomas, without IDH mutations, are prone to transform to higher grade tumors faster than those patients with IDH mutations present in their tumor. These patients tend to have a poorer prognosis (6).

Anaplastic astrocytomas/oligodendrogliomas (AA/AOs): WHO grade III

Epidemiology

Anaplastic malignant gliomas (WHO grade III) exhibit nuclear pleomorphism and most importantly increased mitotic activity (9). They are a heterogeneous group classified as AAs, anaplastic oligoastrocytomas (AOA), and AOs. These tumors account for 6.7% of gliomas and patients have a 5-year survival of approximately 30% with the majority of patients progressing to grade IV GBM (32).

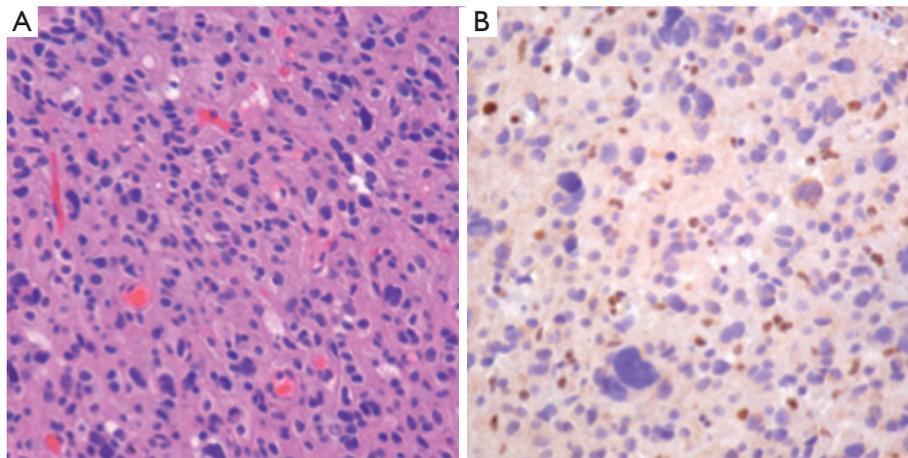

Figure 4 ATRX IHC staining of an AA at 40x. (A) H&E stain of gliomas; (B) ATRX staining of AA shows absence of normal ATRX in neoplastic cells, while normal staining (brown) can be seen in glial and endothelial cells. IHC, immunohistochemical; AA, anaplastic astrocytoma; H&E, hematoxylin and eosin.

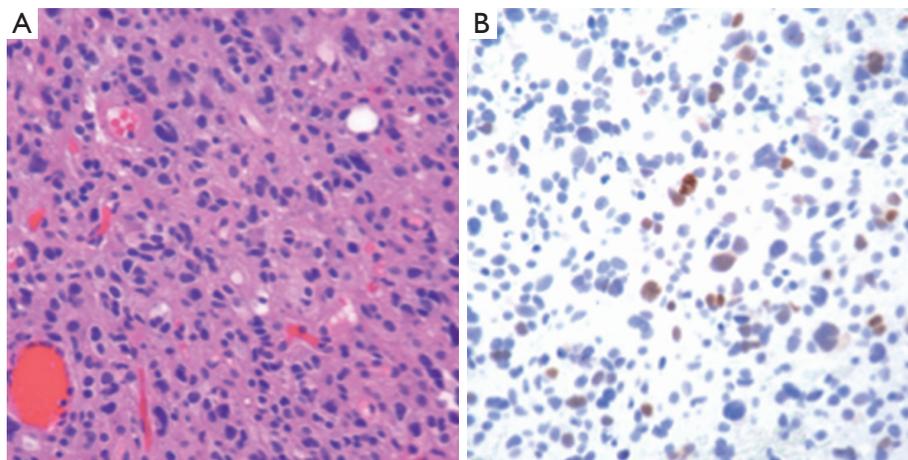

Figure 5 p53 IHC staining of an AA at 40x. (A) H&E stain of high grade gliomas; (B) p53 stain for aggregation of mutant p53 protein. IHC, immunohistochemical; AA, anaplastic astrocytoma; H&E, hematoxylin and eosin.

Table 3 Stratification scheme for LGGs based on current data on IDH mutational status and ATRX/p53 mutations *vs.* 1p19q co-deletions—WHO II low grade glioma stratification with prognosis

Types	ATRX/p53 mutation	1p19q co-deletion
IDH1/2 mutation	Astrocytoma: survival >7 years	Oligodendroglioma: survival >12 years
IDH wild type	Astrocytoma: survival <5 years	Rare

LGGs, low-grade gliomas; WHO, World Health Organization.

Table 4 Stratification scheme for high grade lesions based on current data regarding IDH mutational status and the presence or absence of copy number abnormalities associated with chromosomes 7 and 10—WHO III anaplastic glioma stratification with prognosis

Types	+7	+7/-10q
IDH1/2 mutation	Anaplastic astrocytoma: survival >5 years	Anaplastic oligodendroglioma: survival >10 years
IDH wild type	Anaplastic astrocytoma: progression to 2 ^o GBM <2 years	2 ^o GBM: survival <2 years

WHO, World Health Organization.

The accurate histological diagnosis of anaplastic gliomas is of great importance for determining a patient's prognosis and guiding therapy.

Pathology/IHC

The WHO classification of CNS tumors as AAs, oligodendrogliomas, or oligoastrocytomas is based on similar architectural and cytologic features as each tumor's grade II counterpart. However, anaplastic infiltrating gliomas are distinguished from lower grade lesions primarily by the presence of mitotic activity. Anaplastic gliomas additionally often show greater degrees of cellularity and nuclear atypia than their grade II counterparts, but mitotic activity serves as the primary discriminant between grade II and grade III lesions. AO may also feature tumor necrosis and vascular proliferation in addition to elevated proliferation indices; under current criteria pure oligodendroglial tumors are not classified as grade IV neoplasms (GBM) without a definable astrocytic component (9).

Pathologic evaluation of these lesions is similar to lower grade gliomas, with the added caveat of close inspection for focal necrosis or vascular proliferation that may indicate a higher grade process. As is true for lower grade lesions, a typical immunohistochemical staining panel may include *IDH1* mutant protein, *p53*, *ATRX* and *MIB-1* for proliferation index (22,39,41). AOA, like their grade II counterparts, may be best addressed for definitive classification as either astrocytoma or oligodendroglioma by molecular means (38,39).

Genetics and molecular markers

AAs carry a worse prognosis than AOs. AAs progress from WHO II astrocytomas and typically harbor the same genetic precursor mutations of *IDH1/2*, *TP53* and *ATRX*. Early concomitant mutations in these genes lead to the formation of LGGs that progress to higher grade anaplastic lesions. Stratification by IDH status is key. IDH wild-type gliomas tend to be higher grade than IDH mutant gliomas and also tend to be more aggressive

when matched grade-for-grade with their IDH mutant counterparts. Particularly when higher grade (WHO grade III to IV), IDH wild-type gliomas often acquire certain cytogenetic abnormalities, namely amplifications of *EGFR* and deletions of *PTEN* (42,43).

Malignant progression has been associated both with particular genetic abnormalities and with an increase in the number of aberrations; in fact, IDH wild-type anaplastic astrocytomas often show cytogenetic abnormalities similar to those of glioblastoma (11). The most common copy number aberrations identified in GBM exist on chromosomes 7 and 10, where *EGFR* and *PTEN* are located. Amplifications of *EGFR* are strongly associated with poor prognosis and progression to WHO IV lesions. *EGFR* amplifications are seen in 30-40% of GBMs and appear to be by and large mutually exclusive with IDH mutations in high-grade gliomas. *PTEN* deletions are seen in a much higher proportion (approximately 80%) of GBMs. The finding of one or both of these abnormalities reinforces the diagnosis, tumor grade, and classification as an IDH wild-type tumor. Stratification of astrocytomas based on copy number aberrations and the accumulation of mutations on chromosomes 7, 9, and 10 will ultimately serve as predictors of outcome (1) (Table 4).

As discussed with WHO grade II oligodendrogliomas, AOs with 1p/19q co-deletion have been associated with increased chemosensitivity and longer progression free survival (22). Studies of comparative genomic hybridization (CGH) data on AOs show many features in common with well-differentiated oligodendrogliomas with additional deviations of gains on chromosome 7 and losses on 4, 9p, and 10. Additionally, recurrent oligodendrogliomas, which have progressed to WHO grade III, have similar gains on 7 and losses on 10. These gains of 7 and losses of 10 are associated with *EGFR* amplification and *PTEN* loss seen similarly in GBM and associated with equally poor prognosis (14,20,44). Those tumors with 1p/19q loss or 7q gain also show close correlation with IDH mutations, which are consistent with their overall improved

prognosis. Even though oligodendrogliomas are known to have improved prognosis, *IDH1* mutants have improved progression free survival compared to *IDH1* wild type cases (5,45).

In clinical practice, patients with anaplastic (WHO grade III) gliomas will be followed with short interval imaging and clinic visits. Those patients with tumors containing MGMT methylation and IDH mutations will have a better prognosis than those patients who are MGMT unmethylated with wild-type IDH status (12,20,24,37,41). High-grade gliomas that harbor 1p19q co-deletions also have improved prognosis (22). The accumulation of cytogenetic abnormalities and particularly gain of chromosome 7 and loss of chromosome 10 are indicators of likely transformation to WHO grade IV tumors, also known as GBM.

Glioblastoma (GBM): WHO IV

Epidemiology

The most common adult glioma is a GBM (WHO grade IV astrocytoma) accounting for 15% of primary brain and CNS tumors and 55% of all gliomas. The incidence of GBM is 3.19/100,000 with a 5-year survival rate for patients <5%. GBM is the most aggressive diffuse glioma of the astrocytic lineage with patient median survival of ranging from 12-15 months despite all therapies.

Pathology/IHC

Under current classification, GBMs are infiltrating astrocytomas that share the enhanced mitotic activity of anaplastic lesions and carry additional histologic features of vascular proliferation and tumor necrosis. Usually, GBMs are highly cellular tumors with marked nuclear atypia and “pseudo-palisading” necrosis characterized by the heaping up of tumor cells surrounding zones of necrosis. Oftentimes thrombi are noted within vessels inside and adjacent to the tumor; these thrombi may also be associated with necrotic foci (9). Complete microscopic resection can never be achieved and recurrence is common following therapy (9). There are a variety of histological variants of GBM that include small cell, giant cell, and gliosarcoma. Some histologic subtypes of GBM may introduce diagnostic challenges that require immunohistochemical confirmation of the tumor’s glial nature; GFAP immunostaining is usually helpful in these scenarios. Further immunohistochemical workup of GBMs may involve staining for *IDH1* mutant protein, *ATRX*, and p53, similar to lower grade

astrocytomas (19,38).

Genetics/molecular markers

All GBMs can be divided into two subtypes based on the presence of absence of a precursor lesion of a lower grade. Primary GBM is the most common type (>90%) and diagnosed as a *de novo* lesion without progression from a lower grade tumor in older patients (>60 years). Secondary GBMs result from progression of LGGs (WHO grade II/III) and are commonly found as a recurrence in younger patients. The time to GBM progression from a grade II in contrast to a grade III lesion is also longer (5 to 2 years respectively) (13,46,47). Progression to a GBM can occur at any time though. The identification of GBMs as primary *vs.* secondary was further sub-classified after the analysis of the TCGA data derived from GBM patients. Over the last 5 years, numerous research groups have analyzed the data to generate defined subclasses of GBM based on genetic and molecular profiles that correlate to prognosis and treatment response.

Analysis of GBM genomics reveals multiple tumor suppressor and oncogenes that are inactive and active, respectively, during tumor progression and *de novo* formation. The three main pathways implicated in GBM formation are: *RTK-RAS-MAPK-PI3KA*, the *p53* pathway, and the *RB* pathway (4,6,23,48,49). As discussed in the prior sections, the gain of copies of chromosome 7 along with losses of chromosome 10 contributes to the *EGFR* and *PTEN* mutations commonly identified in primary GBMs. *IDH* mutations, *TP53* mutations, and *ATRX* mutations are characteristic of secondary GBMs (21,39). These mutations cluster specifically into gene expression profiles that are characteristic of recently described GBM subgroups.

TCGA is a global genomic profiling project that utilized high-throughput microarray technologies to identify molecular subtype classifications of cancers, multigene clinical predictors, new targets for drug therapy, and predictive markers for these therapies. In the case of GBM, two major studies of the TCGA data identified three major subtypes (50,51). Two of the subgroups consistently replicate similar profiles in various studies and are in stark contrast to each other: proneural and mesenchymal. Proneural GBM is a secondary GBM that is present in young adults and has neuronal differentiation that is associated with better outcomes. Proneural GBMs have *IDH* and *TP53* mutations, glioma-CpG island methylator phenotype, and normal expression of *EGFR/PTEN*. This group represents close to 10% of all GBMs, consistent

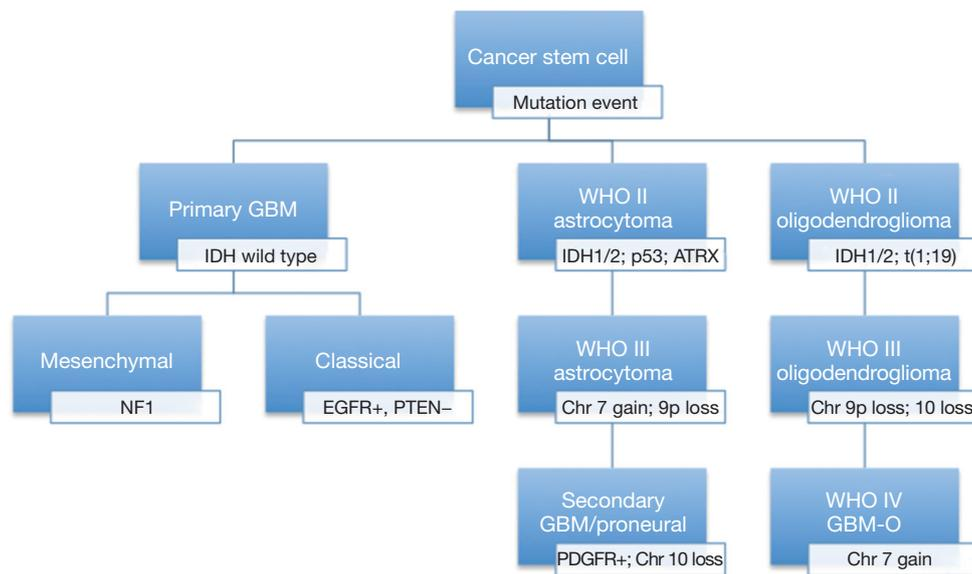

Figure 6 Hypothesized pathways of gliomagenesis based on recent TCGA data. Hypothesized pathways of gliomagenesis based on TCGA data leading to the formation of subtypes of GBM: mesenchymal, classical, proneural and GBM-O. GBM, glioblastomas; IDH, isocitrate dehydrogenase; TCGA, The Cancer Genome Atlas.

with the known prevalence of secondary GBMs (6,50-52). The mesenchymal GBM is common in older adults and is associated with a worse prognosis and characterized by *NF1* loss or mutations, abnormalities in Akt signaling, increased expression of angiogenic peptides, and overexpression of genes related to motility, the extracellular matrix, and cell adhesion. The final TCGA subtypes are the neural and classical tumors that are associated with *PTEN* loss and *EGFR* amplification and constitute the majority of GBMs (Figure 6).

Sequence-based analyses of the TCGA data missed unique fusion mutations with oncogenic potential. Singh *et al.* first described chromosomal translocations that fuse in-frame the tyrosine kinase coding domains of fibroblast growth factor receptor (FGFR) genes (FGFR1 or FGFR3) to the transforming acidic coiled-coil (TACC) coding domains of TACC1 or TACC3, respectively. The FGFR-TACC fusion protein displays oncogenic activity when introduced into astrocytes causing mitotic defects leading to aneuploidy and ultimately gliomagenesis (53). The first studies found close to 5-7% of examined GBMs harbored this unique fusion protein. Tumorigenesis in this subset of GBMs is thought to be initiated by this fusion protein with its growth promoting function and loss of mitotic control leading to aneuploidy and ultimately tumor progression (53). As a tumor initiator, the fusion protein is a favorable target for therapy. This fusion protein's

oncogenic activity is achieved by constitutively activated FGFR that has become the target of kinase inhibitors in drug trials (54).

Recently, two studies have associated mutations in the promoter region of the telomerase reverse transcriptase (*TERTp*) with worse prognosis in GBM. This finding was predicated on prior studies showing increased telomerase activity has been associated with poor-prognosis in high grade gliomas. In a study of over 395 GBM biopsy samples, two *TERTp* mutations were present in over 75% of the samples and associated with poor survival (55). A second group studied 192 samples and found a similar link between *TERTp* mutation status and survival establishing a link between the mutation and an aggressive clinical course if not treated with surgical resection and chemotherapy (56). Ultimately, the *TERTp* mutations can be added to the list of prognostic biomarkers, including the aforementioned EGFR and *IDH1* mutational status that will further aid in stratification of patient prognosis and ultimately therapy (57). The importance in identifying these subtypes lies in the enrichment of specific mutations for each subtype that could be potential therapeutic targets for personalized clinical trials.

Discussion

The use of the WHO grading scale will remain a

cornerstone in the diagnosis, treatment, and prognostication of diffuse gliomas. However, the advance in molecular profiling and identification of unique gene expression profiles, key mutations, fusion proteins, and cytogenetic events can separate diffuse gliomas into subtypes that lend themselves to personalized therapies and prognostic groups. Using these tools will better account for clinical, pathologic, and molecular heterogeneity observed in WHO tumor grades. Doing so will allow clinicians to ultimately design better clinical trials specific to glioma tumor types and identify unique therapeutic targets based on the individual patient profile.

Acknowledgements

Disclosure: The authors declare no conflict of interest.

References

- Hirose Y, Sasaki H, Abe M, et al. Subgrouping of gliomas on the basis of genetic profiles. *Brain Tumor Pathol* 2013;30:203-8.
- Kim YW, Koul D, Kim SH, et al. Identification of prognostic gene signatures of glioblastoma: a study based on TCGA data analysis. *Neuro Oncol* 2013;15:829-39.
- Olar A, Aldape KD. Biomarkers classification and therapeutic decision-making for malignant gliomas. *Curr Treat Options Oncol* 2012;13:417-36.
- Olar A, Aldape KD. Using the molecular classification of glioblastoma to inform personalized treatment. *J Pathol* 2014;232:165-77.
- Sulman EP, Guerrero M, Aldape K. Beyond grade: molecular pathology of malignant gliomas. *Semin Radiat Oncol* 2009;19:142-9.
- Theeler BJ, Yung WK, Fuller GN, et al. Moving toward molecular classification of diffuse gliomas in adults. *Neurology* 2012;79:1917-26.
- Erridge SC, Hart MG, Kerr GR, et al. Trends in classification, referral and treatment and the effect on outcome of patients with glioma: a 20 year cohort. *J Neurooncol* 2011;104:789-800.
- Pollo B. Neuropathological diagnosis of brain tumours. *Neurol Sci* 2011;32 Suppl 2:S209-11.
- Louis DN, Ohgaki H, Wiestler OD, et al. The 2007 WHO classification of tumours of the central nervous system. *Acta Neuropathol* 2007;114:97-109.
- Appin CL, Brat DJ. Molecular genetics of gliomas. *Cancer J* 2014;20:66-72.
- Yan H, Parsons DW, Jin G, et al. IDH1 and IDH2 mutations in gliomas. *N Engl J Med* 2009;360:765-73.
- Kurian KM, Haynes HR, Crosby C, et al. IDH mutation analysis in gliomas as a diagnostic and prognostic biomarker. *Br J Neurosurg* 2013;27:442-5.
- Huse JT, Wallace M, Aldape KD, et al. Where are we now? And where are we going? A report from the Accelerate Brain Cancer Cure (ABC2) low-grade glioma research workshop. *Neuro Oncol* 2014;16:173-8.
- Suzuki A, Nobusawa S, Natsume A, et al. Olig2 labeling index is correlated with histological and molecular classifications in low-grade diffuse gliomas. *J Neurooncol* 2014;120:283-91.
- Lin N, Yan W, Gao K, et al. Prevalence and clinicopathologic characteristics of the molecular subtypes in malignant glioma: a multi-institutional analysis of 941 cases. *PLoS One* 2014;9:e94871.
- Zou P, Xu H, Chen P, et al. IDH1/IDH2 mutations define the prognosis and molecular profiles of patients with gliomas: a meta-analysis. *PLoS One* 2013;8:e68782.
- Kloosterhof NK, Bralten LB, Dubbink HJ, et al. Isocitrate dehydrogenase-1 mutations: a fundamentally new understanding of diffuse glioma? *Lancet Oncol* 2011;12:83-91.
- Thompson CB. Metabolic enzymes as oncogenes or tumor suppressors. *N Engl J Med* 2009;360:813-5.
- Agarwal S, Sharma MC, Jha P, et al. Comparative study of IDH1 mutations in gliomas by immunohistochemistry and DNA sequencing. *Neuro Oncol* 2013;15:718-26.
- Boots-Sprenger SH, Sijben A, Rijntjes J, et al. Significance of complete 1p/19q co-deletion, IDH1 mutation and MGMT promoter methylation in gliomas: use with caution. *Mod Pathol* 2013;26:922-9.
- Weller M, Pfister SM, Wick W, et al. Molecular neuro-oncology in clinical practice: a new horizon. *Lancet Oncol* 2013;14:e370-9.
- Jiang H, Ren X, Cui X, et al. 1p/19q codeletion and IDH1/2 mutation identified a subtype of anaplastic oligoastrocytomas with prognosis as favorable as anaplastic oligodendrogliomas. *Neuro Oncol* 2013;15:775-82.
- Masui K, Cloughesy TF, Mischel PS. Review: molecular pathology in adult high-grade gliomas: from molecular diagnostics to target therapies. *Neuropathol Appl Neurobiol* 2012;38:271-91.
- Leu S, von Felten S, Frank S, et al. IDH/MGMT-driven molecular classification of low-grade glioma is a strong predictor for long-term survival. *Neuro Oncol* 2013;15:469-79.

25. Hegi ME, Diserens AC, Gorlia T, et al. MGMT gene silencing and benefit from temozolomide in glioblastoma. *N Engl J Med* 2005;352:997-1003.
26. Bady P, Sciuscio D, Diserens AC, et al. MGMT methylation analysis of glioblastoma on the Infinium methylation BeadChip identifies two distinct CpG regions associated with gene silencing and outcome, yielding a prediction model for comparisons across datasets, tumor grades, and CIMP-status. *Acta Neuropathol* 2012;124:547-60.
27. Weller M, Stupp R, Reifenberger G, et al. MGMT promoter methylation in malignant gliomas: ready for personalized medicine? *Nat Rev Neurol* 2010;6:39-51.
28. Wick W, Weller M, van den Bent M, et al. MGMT testing--the challenges for biomarker-based glioma treatment. *Nat Rev Neurol* 2014;10:372-85.
29. Sahebjam S, McNamara MG, Mason WP. Emerging biomarkers in anaplastic oligodendroglioma: implications for clinical investigation and patient management. *CNS Oncol* 2013;2:351-8.
30. Kalinina J, Peng J, Ritchie JC, et al. Proteomics of gliomas: initial biomarker discovery and evolution of technology. *Neuro Oncol* 2011;13:926-42.
31. Van Meir EG, Hadjipanayis CG, Norden AD, et al. Exciting new advances in neuro-oncology: the avenue to a cure for malignant glioma. *CA Cancer J Clin* 2010;60:166-93.
32. Ostrom QT, Gittleman H, Farah P, et al. CBTRUS statistical report: Primary brain and central nervous system tumors diagnosed in the United States in 2006-2010. *Neuro Oncol.* 2013;15 Suppl 2:ii1-56.
33. Ostrom QT, Gittleman H, Liao P. CBTRUS Statistical Report: Primary Brain and Central Nervous System Tumors Diagnosed in the United States in 2007-2011. *Neuro Oncol* 2014;16 suppl 4:iv1-63.
34. El-Hateer H, Souhami L, Roberge D, et al. Low-grade oligodendroglioma: an indolent but incurable disease? Clinical article. *J Neurosurg* 2009;111:265-71.
35. Paulus W. GFAP, Ki67 and IDH1: perhaps the golden triad of glioma immunohistochemistry. *Acta Neuropathol* 2009;118:603-4.
36. Yaziji H, Massarani-Wafai R, Gujrati M, et al. Role of p53 immunohistochemistry in differentiating reactive gliosis from malignant astrocytic lesions. *Am J Surg Pathol* 1996;20:1086-90.
37. Myung JK, Cho HJ, Park CK, et al. IDH1 mutation of gliomas with long-term survival analysis. *Oncol Rep* 2012;28:1639-44.
38. Jiao Y, Killela PJ, Reitman ZJ, et al. Frequent ATRX, CIC, FUBP1 and IDH1 mutations refine the classification of malignant gliomas. *Oncotarget* 2012;3:709-22.
39. Sahm F, Reuss D, Koelsche C, et al. Farewell to oligoastrocytoma: in situ molecular genetics favor classification as either oligodendroglioma or astrocytoma. *Acta Neuropathol* 2014;128:551-9.
40. Cairncross G, Jenkins R. Gliomas with 1p/19q codeletion: a.k.a. oligodendroglioma. *Cancer J* 2008;14:352-7.
41. Jiang HH, Ren XH, Zhang Z, et al. A molecular classification system for anaplastic glioma. *Zhonghua Wai Ke Za Zhi* 2013;51:1104-9.
42. Guan X, Vengoechea J, Zheng S, et al. Molecular subtypes of glioblastoma are relevant to lower grade glioma. *PLoS One* 2014;9:e91216.
43. Neill SG, Fisher KE. Section III: Molecular diagnostics in neuro-oncology. *Curr Probl Cancer* 2014;38:175-9.
44. Gupta K, Salunke P. Molecular markers of glioma: an update on recent progress and perspectives. *J Cancer Res Clin Oncol* 2012;138:1971-81.
45. Zhang C, Bao Z, Zhang W, et al. Progress on molecular biomarkers and classification of malignant gliomas. *Front Med* 2013;7:150-6.
46. Le Mercier M, Hastir D, Moles Lopez X, et al. A simplified approach for the molecular classification of glioblastomas. *PLoS One* 2012;7:e45475.
47. Nicolaidis S. Personalized medicine in neurosurgery. *Metabolism* 2013;62 Suppl 1:S45-8.
48. Aldave G, Tejada S, Pay E, et al. Prognostic value of residual fluorescent tissue in glioblastoma patients after gross total resection in 5-aminolevulinic Acid-guided surgery. *Neurosurgery* 2013;72:915-20; discussion 920-1.
49. Hofer S, Rushing E, Preusser M, et al. Molecular biology of high-grade gliomas: what should the clinician know? *Chin J Cancer* 2014;33:4-7.
50. Phillips HS, Kharbanda S, Chen R, et al. Molecular subclasses of high-grade glioma predict prognosis, delineate a pattern of disease progression, and resemble stages in neurogenesis. *Cancer Cell* 2006;9:157-73.
51. Verhaak RG, Hoadley KA, Purdom E, et al. Integrated genomic analysis identifies clinically relevant subtypes of glioblastoma characterized by abnormalities in PDGFRA, IDH1, EGFR, and NF1. *Cancer Cell* 2010;17:98-110.
52. Noushmehr H, Weisenberger DJ, Diefes K, et al. Identification of a CpG island methylator phenotype that defines a distinct subgroup of glioma. *Cancer Cell* 2010;17:510-22.
53. Singh D, Chan JM, Zoppoli P, et al. Transforming fusions

- of FGFR and TACC genes in human glioblastoma. *Science* 2012;337:1231-5.
54. Ajaz M, Jefferies S, Brazil L, et al. Current and investigational drug strategies for glioblastoma. *Clin Oncol (R Coll Radiol)* 2014;26:419-30.
55. Simon M, Hosen I, Gousias K, et al. TERT promoter mutations: a novel independent prognostic factor in primary glioblastomas. *Neuro Oncol* 2015;17:45-52.
56. Labussière M, Boisselier B, Mokhtari K, et al. Combined analysis of TERT, EGFR, and IDH status defines distinct prognostic glioblastoma classes. *Neurology* 2014;83:1200-6.
57. Malkki H. Neuro-oncology: TERT promoter mutations could indicate poor prognosis in glioblastoma. *Nat Rev Neurol* 2014;10:546.

Cite this article as: Vigneswaran K, Neill S, Hadjipanayis CG. Beyond the World Health Organization grading of infiltrating gliomas: advances in the molecular genetics of glioma classification. *Ann Transl Med* 2015;3(7):95. doi: 10.3978/j.issn.2305-5839.2015.03.57