

Submit a Manuscript: http://www.wjgnet.com/esps/ Help Desk: http://www.wjgnet.com/esps/helpdesk.aspx DOI: 10.5312/wjo.v6.i9.672

World J Orthop 2015 October 18; 6(9): 672-679 ISSN 2218-5836 (online) © 2015 Baishideng Publishing Group Inc. All rights reserved.

EDITORIAL

Osteitis pubis in elite athletes: Diagnostic and therapeutic approach

Antonios G Angoules

Antonios G Angoules, Department of Medical Laboratories, Technological Educational Institute of Athens, 12243 Athens,

Author contributions: Angoules AG conceived the issues which formed the content of the manuscript and wrote the manuscript.

Conflict-of-interest statement: The author has no conflict of interests

Open-Access: This article is an open-access article which was selected by an in-house editor and fully peer-reviewed by external reviewers. It is distributed in accordance with the Creative Commons Attribution Non Commercial (CC BY-NC 4.0) license, which permits others to distribute, remix, adapt, build upon this work non-commercially, and license their derivative works on different terms, provided the original work is properly cited and the use is non-commercial. See: http://creativecommons.org/ licenses/by-nc/4.0/

Correspondence to: Antonios G Angoules, MD, PhD, Department of Medical Laboratories, Technological Educational Institute of Athens, 28 Agiou Spiridonos St, 12243 Athens,

Greece. antoniosangoules@yahoo.com Telephone: +30-6-977011617

Received: May 26, 2015

Peer-review started: May 28, 2015 First decision: June 18, 2015 Revised: July 13, 2015

Accepted: August 4, 2015 Article in press: August 7, 2015 Published online: October 18, 2015

Abstract

Osteitis pubis (OP) is a debilitating overuse syndrome characterizing by pelvic pain and local tenderness over the pubic symphysis commonly encountered in athletes often involved in kicking, twisting and cutting activities in sports such as soccer and rugby and to a lesser degree distance running. It is a common source of groin pain in elite athletes attributable to

pubis sympysis instability as the result of microtrauma caused by repetitive muscle strains on pubic bones. Diagnosis is based mainly on detailed sports history and a meticulous clinical examination, although occasionally is difficult to distinguish this nosological entity from other pathologies affecting the involved area which may occur concomitantly in the same patient. Radiologic examinations such as plain radiographs, magnetic resonance imaging and 3 phase bone isotope scanning may be helpful to differentiate from other clinical entities with similar clinical presentation. Most cases respond well to conservative treatment which includes several physical modalities and especially a progressive rehabilitation programmed individualized to each one of patients diagnosed with OP. Local injection therapies have been also been proposed as a non-operative therapeutic option for the efficient management of these patients. In refractory cases, surgical therapeutic strategies are warranted. These include several open or minimally invasive surgical interventions such as arthroscopic or open symphysis curettage, wedge or total resection of pubic sympysis, polypropylene mesh placement and pubic fusion. In this review a critical analysis of OP in elite athletes is performed with special focus on current concepts of diagnosis and management of this source of athletic groin pain.

Key words: Osteitis pubis; Groin pain; Sports overuse injuries; Conservative management; Surgery

© The Author(s) 2015. Published by Baishideng Publishing Group Inc. All rights reserved.

Core tip: A high degree of suspicion for the presence of osteitis pubis (OP) should be raised at the clinician involved in the investigation and management of groin pain in the elite athletes with repetitive strenuous activities on pubic bones and the surrounding soft tissues. Early recognition of this ailment is imperative to avoid mismanage and to secure early and uneventful return to full sports activities. OP is usually a selflimited pathologic condition and most of the cases



recover spontaneously or respond well to conservative treatment. However, in chronic recalcitrant cases, the surgical approach is instituted. No one of the proposed surgical therapeutic strategies until today, is proven to be superior over the other.

Angoules AG. Osteitis pubis in elite athletes: Diagnostic and therapeutic approach. *World J Orthop* 2015; 6(9): 672-679 Available from: URL: http://www.wjgnet.com/2218-5836/full/v6/i9/672.htm DOI: http://dx.doi.org/10.5312/wjo.v6.i9.672

INTRODUCTION

Osteitis pubis (OP) is a common source of groin pain in athletes, which was first mentioned by Beer, a urologist in 1924, as a complication of suprapubic operations, and later in 1932 this ailment was in greater detail described in an athlete by Spinelli^[1]. The term refers to a noninfectious, inflammatory overuse syndrome affecting the symphysis pubis and surrounding soft tissues such as musculature and fascia, mainly in subjects participating in strenuous athletic activities. More specifically kicking, turning, twisting, cutting, pivoting and sprinting activities associated with sports such as soccer, rugby, ice hockey, Australian rules football and distance running have been attributed to this disease^[2-4].

Groin pain is a challenging symptom commonly confronting when treating athletes. It is estimated that sports-related injury rates in the groin range from 8% in up to 25% of all injuries^[4-6] with a higher incidence in the specific athletic population of male soccer players in which accounts for 10% to 18% per year^[7]. In an epidemiological study, including soccer athletes in three seasons 3% to 5% of the total injuries were associated with $OP^{[8]}$. A higher prevalence of OP in the male gender has also been documented^[9,10].

The actual aetiology of this common in specific sports ailment has not been totally clarified. A likely mechanism is the repetitive stress forces applied on the pubic sympysis from the abdominal and adductor muscles which attach to the pubic bones and act antagonistically. The result of this cumulative microtrauma and the alter biomechanics of the affected anatomic area is the symphyseal instability and the establishment of OP lesions^(3,11).

Reduced hip internal rotation, which places a supplementary stress upon the pelvic ring when the athlete undertakes turning and twisting and fixation of the sacroiliac joint have been proposed as predisposing risk factor for OP^[12,13].

Numerous other cases of OP following pregnancy and parturition have additionally been referred. Rheumatologic disorders including ankylosing spondylitis, rheumatoid arthritis, and osteoarthritis^[14,15], and infections following urologic or gynecological procedures have also been associated with this ailment^[1,10,16].

Rodriguez et al^[11] classified athletes with OP into 4

stages based on clinical findings and diagnostic features (Table 1).

In this review current aspects of OP diagnosis and treatment in elite athletes are presented with additional analysis of their effectiveness.

CLINICAL DIAGNOSIS

Clinical manifestations include anterior and medial groin pain^[17], which is exacerbated by walking, pelvic motion, adductor stretching, abdominal muscle strengthening exercises, or movement from a seated to a standing position^[15,18] and may radiate into the lower abdominal muscles, perineum, inguinal region, scrotum or medial thigh^[16,17,19]. This sharp or aching pain is followed by local pubis symphysis and pubic ramus tenderness and painful adductor muscle spasms^[15]. Other symptoms such as waddling antalgic gait and crepitus on examination or daily activities may also be present^[10].

Clinical examination includes various tests such as lateral compression and cross leg test as well as pubic symphysis gap test with isometric adductor contraction^[10,11].

Verrall *et al*^[20] proposed 3 provocation tests, namely the Single Adductor, Squeeze and Bilateral Adductor tests for the assessment of chronic groin pain following athletic activity. The authors of this study conducted in Australian Rules football players postulated that the aforementioned tests if positive are strongly associated with magnetic resonance imaging (MRI) detected parasymphyseal pubic bone marrow oedema^[20].

In addition, local injections in the pubic sympysis with a corticoid and/or anesthetic may be a helpful diagnostic tool for OP^[3].

DIFFERENTIAL DIAGNOSIS

A variety of overlapping medical conditions which cause groin pain should be excluded from the initial diagnosis in order to avoid not only misdiagnose but also mismanage (Table 2). OP may be difficult to be distinguished from adductor muscle strain, and the two conditions may occur concurrently in the same patient. Other etiologies of groin pain commonly encountered not only in athletes but also in general populations, should be taken into consideration. Sports hernia, inguinal wall deficiency, iliopsoas strain, stress and avulsion fractures, intra-articular hip joint injury or other relevant pathology such as snapping hip syndrome, referred low back pain and nerve compression, genitourinary and pubic septic infection should be ruled out [1,11,16,21,22].

It has been thought until the 1970s that a principal cause leading to OP was pelvic infection, which yet has been proven to have a minor contribution to the development of OP^[23]. Those two clinical entities, though have a similar presentation. The differential diagnosis may be challenging and the diagnosis of osteomyelitis may take even months to establish^[24]. Osteomyelitis usually results from bacterial infection secondary to



Table 1 Stages of osteitis pubis[11]

Stage	Clinical fundings
I	Unilateral symptoms, inguinal pain in the adductor muscles,
	pain alleviation after warm-up, pain exacerbation after the
	training session
П	Bilateral symptoms, inguinal pain in the adductor muscles, pain
	exacerbation after the training session
Ш	Bilateral symptoms, inguinal pain involving the adductor and
	abdominal muscles, pain with kicking, sprinting, directional
	changes, etc., inability to continue sport participation
IV	Inguinal pain involving the adductor and abdominal muscles,
	pain referred to the pelvic girdle and lumbar spine with
	defecation, sneezing, and walking on uneven terrain, inability to
	perform activities of daily living

Table 2 Differential diagnosis of groin pain[1,11,16,21,22]

Pubic osteitis
Pubic osteomyelitis
Adductor tendinopathy
Sports hernia
Gilmore's groin
Hockey player's syndrome
Stress fracture
Avulsion fracture
Iliopsoas bursitis
Sacroiliac dysfunction
Hip pathology (Labral tears, snapping hip, femoroacetabular impingement, loose bodies, osteoarthritis, chondral damage, etc.)
Referred low back pain
Nerve compression
Genitourinary system disorders

abdominal surgery or urological, gynecological operations, or may be even of a spontaneous appearance in athletes^[25,26]. The possibility of the spread of a nearby infection cannot be also excluded^[24].

Abnormal levels of C-reactive protein, sedimentation rate and white blood cell count suggest osteomyelitis but not OP^[21]. Bone isotope scanning may not be helpful to differentiate between the two pathologies. Yet joint aspiration may typically reveal pathogenic organisms such as *Staphylococcus aureus*, *Pseudomonas aeruginosa*, or anaerobic bacteria with sympysis pubis infection^[21,24,27].

Groin pain is commonly attributed to adductor strain in athletes^[12]. Adductor strain may coexist with OP and is difficult diagnosed as a separate entity. The diagnosis of this pathology is based mainly on clinical examination. Clinical findings include pain on palpation with focal swelling along the adductors, decreased adduction strength and pain on adduction against resistance^[12,16]. To clarify diagnosis an MRI can take place to reveal muscle/tendon strain or tears. The use of ultrasound is significant in revealing tears or ruptures of muscles or tendons, swelling and calcifications but its effectiveness in outlining muscle strains is limited^[28,29].

Sports hernia is another possible musculoskeletal source of chronic groin pain increasingly recognized in high-performance male athletes. This clinical entity

represents a non-palpable inguinal hernia provoked by rectus abdominal wall weakening or tearing of the posterior inguinal wall^[22,30,31]. Clinical examinations reveal tenderness of the posterior wall of the inguinal canal and the superficial inguinal ring which also presents with dilatation. Unilateral or bilateral less often diffuse, deep groin pain is characterized by an insidious onset, halts with rest and exacerbates with sudden movements, coughing, sternutation or sports activities which involve cutting, pivoting, kicking and sudden changes in direction^[12,16,22].

IMAGING

Radiographic analysis

Plain radiographic examination, although not diagnostic, especially in the early stages^[18], is of great importance as assists to rule out other sources of groin pain, namely fractures or hip pathologies such as osteoarthritis, femoroacetabular impingement, avascular necrosis of the femoral head or slipped capital femoral epiphysis in the younger heavier athletes^[1]. It consists of appropriately oriented weight bearing anteroposterior (AP) pelvis, a Dunn lateral, and a false profile view[3]. It may depict subchondral sclerosis, symphyseal lytic changes and widening or narrowing of the joint space, especially in the chronic phase of the disease^[18,32,33]. Another proposed radiographic view, with major contribution to the pubic instability evaluation is the flamingo view in double- and singleleg stance positions^[11,34]. This examination consists of an AP view of the pelvis with the patient standing on one leg. A greater than 2 mm vertical pubic subluxation or greater than 7 mm of widening of the symphysis is considered to be pathognomic^[1,35]. It has been assumed that up to 5 mm of physiologic motion can take place at the pubic symphysis in asymptomatic individuals^[34].

It is worth mentioning that radiographic elements of OP do not represent symptomatic conditions in all the cases found and do not represent independent predictive factors of groin or hip pain^[3,36]. Increased alpha angle was found in a study to be the only independent predictor of athletic-related hip and groin pain^[37].

MRI

Bilateral or less often asymmetric subchondral plate marrow edema extending from anterior to posterior is the keystone manifestation on MRI images when OP is present^[1,32,33,38] (Figure 1). The importance of this finding is apparent since it is associated with an increased likelihood of clinically detectable focal pubic tenderness, positive provocative clinical tests, and preseason training restriction^[39]. In the chronic phase of OP bone edema may not be present. On the contrary findings originated from chronic sympysis instability, such as periosteal reaction, bone resorption, irregular contour of articular surfaces, osteophytes, and subchondral cyst formation predominate^[38].

A secondary cleft sign which is an extension of the



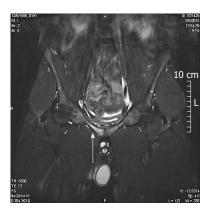

Figure 1 Magnetic resonance imaging - stage I osteitis pubis in a 20-year old soccer athlete.

symphyseal cleft to the adductor tendon origin is another commonly encountered MRI finding in $OP^{[17,33,40]}$.

Bone scintigraphy

Bone scintigraphy may reveal markedly increased uptake of 99m technetium-methylene diphosphonate (99m Tc-MDP) in the area of affected pubic symphysis. This finding may be absent for a period of months from the onset of the OP and is not constantly positive in all symptomatic patients^[12,15]. A bone scan is also an assistant tool for the investigation of some other musculoskeletal pathologies such as stress fracture or osteomyelitis^[1]. Nevertheless poor correlation between isotope bone scan findings and the location and duration of symptoms has been reported^[23].

TREATMENT

Conservative treatment

Conservative treatment is the first line therapeutic approach. The pathology is self-limited, but may last a year. Symptoms resolve spontaneously and conservative treatment has beneficial effects^[10,12].

Conservative treatment initially includes rest, limited activity, ice and use of anti-inflammatory medication^[17,18]. Other proposed treatments include oral and injected steroids and local anesthetic^[21] or dextrose prolotherapy^[41], anticoagulation therapy^[42], and compression shorts^[43]. Physical therapy appears to be a significant factor for rehabilitation and return to activity^[2]. With conservative means symptomatic relief of OP varies significantly from 41% to 100%^[3].

Physical therapy

Physical therapy constitutes the main conservative treatment approach in athletes with OP for rapid return to athletic activity. The aim of physical therapy is to correct imbalances of the muscles acting upon the pubic symphysis, the alleged cause of OP. Treatment consists of a progressive therapeutic exercise program, involving stretching, pelvic musculature strengthening, physical agents and a progressive running programme^[2,11].

Choi et al^[21] in 2008 presented a systematic review, including five case report series of 42 athletes clinically and radiologically diagnosed with OP or pubic osteomyelitis, who followed a conservative rehabilitation treatment and/or anti-inflammatory medication. Out of 42 athletes, 41 followed a progressive exercise protocol. In 1 of the 5 case series, 35 male soccer athletes presenting with OP, 71.4%, were evaluated as stage I. In addition progressive rehabilitation program and medication, physical agents such as electric stimulation, laser, ultrasound, cryomassage were implemented. Return to play time ranged from 3.8 to 13 wk in 41 out of 42 athletes, average, was 9.55. In the aforementioned 35 athletes and athletes with less severe OP, mean return to play time averaged 3 wk for stage I, 6.8 wk for stage II, and 10 wk for stage $III^{[11,21]}$.

The effects of an active exercise program were also investigated in a prospective randomized trial including 68 athletes with a median 40 wk of symptoms^[7]. They had groin pain associated with adductors, which was either attributed to OP or injury at the insertion of the adductors. The trial included active training program (AT) and passive physiotherapy treatment (PT). Treatment lasted 8 wk. PT treatment included laser, transverse friction massage, stretching of adductor, hamstring muscles and hip flexors using contract relax technique, transcutaneous electrical nerve stimulation according to the contemporary sport injury. The AT targeted muscle coordination and progressive strengthening of stabilizers of pelvis and hip joints, mainly hips adductor and abdominal muscles. Core stability and endurance exercises were also included. Adductor stretching of the lumbar spine and pelvic muscles also took place^[7].

An exercise protocol targeting strength and coordination of pelvic muscles in athletes with prolonged groin pain related to adductor muscles, produced significantly better results than conventional physiotherapy. In 79% of the protocol athletes symptoms resolved and they returned to full activity or higher intensity of training. Only 14% experienced the same results in the conventional treatment group^[7]. Research findings appear to underline the significance of multimodal physiotherapeutic management in athletes with OP.

Jarosz *et al*^[44] suggests that the implementation of an individualized multi-modal management approach consisting of a variety of physical therapy techniques such as spinal manual therapy, proprioceptive neuro-muscular facilitation and mechanically assisted adjusting techniques as well as an individually designed progressive rehabilitation program directed specifically toward an athlete's physical health deficit and special needs, may contribute to a more rapid recovery from estates pubis^[44].

Land and water based active core muscle strengthening exercises, proprioceptive neuromuscular facilitation techniques and manual therapy are some of the essential components incorporated into multimodal intervention approach with emphasis to water based



strength and endurance training exercises^[45].

Specific muscle groups appear to require targeted strengthening. In a recent study involving isokinetic evaluation of hip flexor strength in soccer players with OP, flexor muscle strength was found to be increased, a fact that had negative results in hip flexor/extensor torque ratio of OP^[46]. Therefore the authors of this study propose a strengthening of hip extensors as part of further strengthening of hip flexors.

In another research study comparing 25 OP soccer athletes to healthy athletes, the OP group presented with reduced concentric muscle strength of back muscle and eccentric reduction of the strength of abdominal muscles, thus altering the ratio of abdominal to back muscles^[47]. This underlines the need for specific goal setting exercise in prevention and treatment.

Although physical therapy appears to be effective in conservative OP treatment, especially in the early stages, the results are not based on randomized clinical trials and level IV studies. Further randomized trials are necessary to compare physical therapy to other treatment options, or compare elements of physiotherapy treatment. In that way, evidence regarding the significance of physical therapy in OP treatment will assist in the selection of appropriate treatment options.

Prolotherapy

In a case series by Topol *et al*⁽⁴¹⁾ 24 male elite kicking-sport athletes with chronic groin pain from OP and/or adductor tendinopathy undertook monthly injections of 12.5% dextrose and 0.5% lidocaine into pubis symphysis, the adductor complex and suprapubic abdominal insertions. Before the application of prolotherapy symptoms lasted for a mean of 15.5 mo. Pain severity was assessed by the use of the visual analog scale (VAS) for pain with sports and the nirschl pain phase scale. Based on the aforementioned scales, athletes presented with statistically significant pain reduction. A percentage of 91.7% elite rugby and soccer athletes returned to full activity after a mean period of 9 wk following the first set of injections⁽⁴¹⁾.

Corticosteroid injections

Corticosteroid injection therapy is another adjunctive to core stabilization progressive rehabilitation program for acute and chronic $\mathsf{OP}^{[19,21,48,49]}$. Typically, the procedure encompasses 1-3 injections (mean = 1.24) into the pubic sympysis of a 1-3 cc volume mixture consisting of a combination of a corticosteroid such as dexamethasone, betamethasone or methylprednisolone with a local anesthetic such as bupivacaine and lidocaine.

In a study presented by O'Connell *et al*^[49] 14 male and 2 female elite athletes aged 21-40 years old with radiographically confirmed chronic OP, underwent pubic cleft injections with 20 mg of methyprednisolone acetate and 1 mL of 0.5% bupivacaine local anesthetic. Symphysography with fluoroscopic guidance was used both for diagnostic and therapeutic purposes. Two

months after the procedure, 31.2% of the study population had been completely symptoms alleviation symptoms and all of them remained without symptoms at 6 mo.

Choi *et al*^[21] reviewed 3 case series including totally 30 patients, 26 male and 4 female athletes with OP, who were treated with corticosteroids injections with or without local analgetic. The majority of treated with technique athletes videlicet percentages as high as 58.6% were able to return to sport. However, a significant non-responder rate (20.7%) was present^[21].

The existing data related to this curative modality is based on studies evaluating the efficacy of a variety of medications with non-standardized volume applied to heterogeneous study population samples. Furthermore, the reported return to full athletic activity is inconsistent and an assortment of results has been reported ranging from quick recovery to prolonged convalescence.

SURGICAL TREATMENT

Surgical intervention is warranted for the 5%-10% of individuals recalcitrant to conservative approaches cases lasting more than a few months $^{[15]}$. A wide range of surgical treatment options for OP has been instituted $^{[21]}$ counting interventions such as wedge resection $^{[10,15]}$, total resection $^{[50]}$, extraperitoneal retropubic polypropylene mesh placement $^{[51,52]}$, open and endoscopic curettage of the pubic symphysis $^{[17,53-57]}$, and arthrodesis and plating fixation with or without grafting $^{[15,35,58]}$.

Wedge resection of the symphysis pubis appears to be an effective treatment which significantly alleviates symptoms originating from OP and secures return to full activity at an average of fourteen months postoperatively^[10]. However, posterior instability and pain following this procedure may urge the need of further surgical involvement and bilateral sacroiliac arthrodesis.

Paajanen *et al*^[51] placed a polypropylene mesh into the preperitoneal retropubic space in five elite male athletes suffering from OP associated groin pain. One to two months after surgery all 5 patients were able to come back their athletic activities uneventfully. No postoperative complications associated with the procedure were recorded.

Two case series including eight male athletes who underwent pubic fusion with compression plates to address long lasting symptoms attributed to chronic OP were reviewed by Choi *et al*^[21], Williams *et al*^[35] and Vitanzo *et al*^[58]. Seven participants in this study returned to sport with approximately 6.6 mo following surgery. All seven athletes were able to return to sport all were pain free at an average of 52 mo after surgery^[35]. Nevertheless, a noteworthy percentage of postoperative complications as high as 25% were noted. More specifically haemospermia has been referred in one athlete whilst another one presented intermittent scrotal swelling during exercise^[21].

Radic et al^[54] retrospectively evaluated the results



of pubic symphysis curettage in 23 athletes with recalcitrant OP with a mean result of discomfort of 13.22 mo. Sixteen participants in this study were able to return to full sport activity by a mean of 5.6 mo after this surgical intervention. However, with longer follow up less satisfied results were calculated and moreover, one required late surgical fusion of the pubic symphysis.

A minimally invasive curettage of pubic sympysis which allows bleeding cancellous bone to remain while simultaneously protects the stabilizing pubic ligaments, was proposed by Hechtman $et\ al^{[55]}$. The authors of this study performed an arthroscopically assisted on four competitive football athletes diagnosed with OP after a failure of conservative treatment at least for 6 mo. All 4 patients returned to competitive athletics on average at 3 mo.

A novel operative treatment for the management of chronic groin pain in five competitive soccer players with OP with concurrent adductor longus tendinopathy introduced by Hopp $et\ a^{[17]}$. After failure of a minimum of 12 mo of conservative treatment patients underwent a two-portal arthroscopic curettage of the degenerative fibrocartilaginous disc tissue and subsequent reattachment of the soft tissues with suture anchors. All patients recovered to full activity sports after an average period of 14.4 wk without any developed pubic instability. An intraoperative bleeding complication which necessitated ligation was reported.

Finally, in a recent research, including 7 young adult patients suffering from OP with concomitant femoroacetabular impingement the results of arthroscopic surgery and endoscopic pubic symphysectomy were evaluated in a mean follow-up period of 2.9 years. The VAS score, and the non-arthritic hip score measurement revealed postoperative improved values in comparison to the preoperative ones. Postoperatively scrotal swelling that resolved spontaneously was the only complication in two male patients. Another patient underwent pubic symphyseal arthrodesis because of continued pain^[57].

Given the lack of randomized controlled trials comparing the efficacy between the different surgical treatments, are not reasonable safe conclusions about the clinical effectiveness of each one of these various invasive therapeutic strategies as well as cost-effectiveness of each of them^[1,21].

CONCLUSION

OP is a noninfectious inflammatory disease affecting the pubis sympysis which may provokes groin pain in professional athletes who participate in sports involving strenuous repetitive motions like sudden accelerations and decelerations resulting in joint hypermobility.

Most of cases respond sufficiently to usual conservative treatment for overuse injuries videlicet rest, ice, anti-inflammatory medication and physical therapy agents. However, in cases resisting to the non-operative management, surgery is considered as a therapeutic option. This includes a number of approaches such as

wedge or total symphysis resection, open or arthroscopic curettage and pubic symphysis arthrodesis. Further, significantly strong research is needed to clarify the superiority of each one of the aforementioned invasive methods over the other and the optimal therapeutic strategy for every competitive athlete.

REFERENCES

- Beatty T. Osteitis pubis in athletes. Curr Sports Med Rep 2012; 11:
 96-98 [PMID: 22410702 DOI: 10.1249/JSR.0b013e318249c32b]
- Henning PT. The running athlete: stress fractures, osteitis pubis, and snapping hips. Sports Health 2014; 6: 122-127 [PMID: 24587861 DOI: 10.1177/1941738114523381]
- 3 Murar J, Birmingham P. Osteitis Pubis Hip Arthroscopy and Hip Joint Preservation Surgery. New York: Springer, 2014: 737-749
- Jardí J, Rodas G, Pedret C, Til L, Cusí M, Malliaropoulos N, Del Buono A, Maffulli N. Osteitis pubis: can early return to elite competition be contemplated? *Transl Med UniSa* 2014; 10: 52-58 [PMID: 25147768]
- Ekstrand J, Hilding J. The incidence and differential diagnosis of acute groin injuries in male soccer players. *Scand J Med Sci Sports* 1999; 9: 98-103 [PMID: 10220844 DOI: 10.1111/j.1600-0838.1999. tb00216 x1
- 6 Lovell G, Galloway H, Hopkins W, Harvey A. Osteitis pubis and assessment of bone marrow edema at the pubic symphysis with MRI in an elite junior male soccer squad. *Clin J Sport Med* 2006; 16: 117-122 [PMID: 16603880 DOI: 10.1097/00042752-20060300 0-000061
- Hölmich P, Uhrskou P, Ulnits L, Kanstrup IL, Nielsen MB, Bjerg AM, Krogsgaard K. Effectiveness of active physical training as treatment for long-standing adductor-related groin pain in athletes: randomised trial. *Lancet* 1999; 353: 439-443 [PMID: 9989713 DOI: 10.1016/S0140-6736(98)03340-6]
- 8 Rodriguez C, Echegoyen S, Miguel A, Lima H. Soccer injuries: study in three seasons. J Athl Train 1998; 33: 216-221
- Johnson R. Osteitis pubis. Curr Sports Med Rep 2003; 2: 98-102
 [PMID: 12831666 DOI: 10.1249/00149619-200304000-00009]
- 10 Grace JN, Sim FH, Shives TC, Coventry MB. Wedge resection of the symphysis pubis for the treatment of osteitis pubis. *J Bone Joint Surg Am* 1989; 71: 358-364 [PMID: 2925708]
- 11 Rodriguez C, Miguel A, Lima H, Heinrichs K. Osteitis Pubis Syndrome in the Professional Soccer Athlete: A Case Report. J Athl Train 2001; 36: 437-440 [PMID: 12937486]
- Morelli V, Smith V. Groin injuries in athletes. *Am Fam Physician* 2001; 64: 1405-1414 [PMID: 11681783]
- Verrall GM, Slavotinek JP, Barnes PG, Esterman A, Oakeshott RD, Spriggins AJ. Hip joint range of motion restriction precedes athletic chronic groin injury. *J Sci Med Sport* 2007; 10: 463-466 [PMID: 17336153 DOI: 10.1016/j.jsams.2006.11.006]
- Scott DL, Eastmond CJ, Wright V. A comparative radiological study of the pubic symphysis in rheumatic disorders. *Ann Rheum Dis* 1979; 38: 529-534 [PMID: 539844]
- Mehin R, Meek R, O'Brien P, Blachut P. Surgery for osteitis pubis. Can J Surg 2006; 49: 170-176 [PMID: 16749977]
- Tibor LM, Sekiya JK. Differential diagnosis of pain around the hip joint. *Arthroscopy* 2008; 24: 1407-1421 [PMID: 19038713 DOI: 10.1016/j.arthro.2008.06.019]
- Hopp SJ, Culemann U, Kelm J, Pohlemann T, Pizanis A. Osteitis pubis and adductor tendinopathy in athletes: a novel arthroscopic pubic symphysis curettage and adductor reattachment. *Arch Orthop Trauma Surg* 2013; 133: 1003-1009 [PMID: 23689650 DOI: 10.1007/s00402-013-1777-7]
- 18 Vincent C. Osteitis pubis. J Am Board Fam Pract 1993; 6: 492-496 [PMID: 8305019]
- Holt MA, Keene JS, Graf BK, Helwig DC. Treatment of osteitis pubis in athletes. Results of corticosteroid injections. Am J Sports Med 1995; 23: 601-606 [PMID: 8526278 DOI: 10.1177/03635465



- 9502300515]
- 20 Verrall GM, Slavotinek JP, Barnes PG, Fon GT. Description of pain provocation tests used for the diagnosis of sports-related chronic groin pain: relationship of tests to defined clinical (pain and tenderness) and MRI (pubic bone marrow oedema) criteria. Scand J Med Sci Sports 2005; 15: 36-42 [PMID: 15679570 DOI: 10.1111/j.1600-0838.2004.00380.x]
- 21 Choi H, McCartney M, Best TM. Treatment of osteitis pubis and osteomyelitis of the pubic symphysis in athletes: a systematic review. *Br J Sports Med* 2011; 45: 57-64 [PMID: 18812419 DOI: 10.1136/bjsm.2008.050989]
- 22 Farber AJ, Wilckens JH. Sports hernia: diagnosis and therapeutic approach. J Am Acad Orthop Surg 2007; 15: 507-514 [PMID: 17664370]
- 23 Fricker PA, Taunton JE, Ammann W. Osteitis pubis in athletes. Infection, inflammation or injury? *Sports Med* 1991; 12: 266-279 [PMID: 1784877 DOI: 10.2165/00007256-199112040-00005]
- 24 Knoeller SM, Uhl M, Herget GW. Osteitis or osteomyelitis of the pubis? A diagnostic and therapeutic challenge: report of 9 cases and review of the literature. Acta Orthop Belg 2006; 72: 541-548 [PMID: 17152416]
- 25 Hedström SA, Lidgren L. Acute hematogenous pelvic osteomyelitis in athletes. *Am J Sports Med* 1982; 10: 44-46 [PMID: 7053637 DOI: 10.1177/036354658201000111]
- 26 Combs JA. Bacterial osteitis pubis in a weight lifter without invasive trauma. *Med Sci Sports Exerc* 1998; 30: 1561-1563 [PMID: 9813866 DOI: 10.1097/00005768-199811000-00001]
- Pauli S, Willemsen P, Declerck K, Chappel R, Vanderveken M. Osteomyelitis pubis versus osteitis pubis: a case presentation and review of the literature. *Br J Sports Med* 2002; 36: 71-73 [PMID: 11867499 DOI: 10.1136/bjsm.36.1.71]
- 28 Balconi G. US in pubalgia. J Ultrasound 2011; 14: 157-166 [PMID: 23396870 DOI: 10.1016/j.jus.2011.06.005]
- Hölmich P, Bachmann Nielsen M. Ultrasound findings in adductor related groin pain. *Ultraschall Med* 2006; 27: 509-511 [PMID: 17177120]
- 30 Diesen DL, Pappas TN. Sports hernias. Adv Surg 2007; 41: 177-187 [PMID: 17972564 DOI: 10.1016/j.yasu.2007.05.011]
- 31 Caudill P, Nyland J, Smith C, Yerasimides J, Lach J. Sports hernias: a systematic literature review. *Br J Sports Med* 2008; 42: 954-964 [PMID: 18603584 DOI: 10.1136/bjsm.2008.047373]
- 32 Friedman T, Miller TT. MR imaging and ultrasound correlation of hip pathologic conditions. *Magn Reson Imaging Clin N Am* 2013; 21: 183-194 [PMID: 23168191 DOI: 10.1016/j.mric.2012.09.002]
- 33 Omar IM, Zoga AC, Kavanagh EC, Koulouris G, Bergin D, Gopez AG, Morrison WB, Meyers WC. Athletic pubalgia and "sports hernia": optimal MR imaging technique and findings. *Radiographics* 2008; 28: 1415-1438 [PMID: 18794316 DOI: 10.1148/rg.285075217]
- 34 Garras DN, Carothers JT, Olson SA. Single-leg-stance (flamingo) radiographs to assess pelvic instability: how much motion is normal? *J Bone Joint Surg Am* 2008; 90: 2114-2118 [PMID: 18829908 DOI: 10.2106/JBJS.G.00277]
- Williams PR, Thomas DP, Downes EM. Osteitis pubis and instability of the pubic symphysis. When nonoperative measures fail. Am J Sports Med 2000; 28: 350-355 [PMID: 10843126]
- 36 Gilmore J. Groin pain in the soccer athlete: fact, fiction, and treatment. *Clin Sports Med* 1998; 17: 787-793, vii [PMID: 9922902 DOI: 10.1016/S0278-5919(05)70119-8]
- 37 Larson CM, Sikka RS, Sardelli MC, Byrd JW, Kelly BT, Jain RK, Giveans MR. Increasing alpha angle is predictive of athletic-related "hip" and "groin" pain in collegiate National Football League prospects. *Arthroscopy* 2013; 29: 405-410 [PMID: 23357573 DOI: 10.1016/j.arthro.2012.10.024]
- 38 Khan W, Zoga AC, Meyers WC. Magnetic resonance imaging of athletic pubalgia and the sports hernia: current understanding and practice. Magn Reson Imaging Clin N Am 2013; 21: 97-110 [PMID: 23168185 DOI: 10.1016/j.mric.2012.09.008]
- 39 Koulouris G. Imaging review of groin pain in elite athletes: an

- anatomic approach to imaging findings. *AJR Am J Roentgenol* 2008; **191**: 962-972 [PMID: 18806129 DOI: 10.2214/AJR.07.3410]
- 40 Brennan D, O'Connell MJ, Ryan M, Cunningham P, Taylor D, Cronin C, O'Neill P, Eustace S. Secondary cleft sign as a marker of injury in athletes with groin pain: MR image appearance and interpretation. *Radiology* 2005; 235: 162-167 [PMID: 15731372 DOI: 10.1148/radiol.2351040045]
- 41 Topol GA, Reeves KD, Hassanein KM. Efficacy of dextrose prolotherapy in elite male kicking-sport athletes with chronic groin pain. *Arch Phys Med Rehabil* 2005; 86: 697-702 [PMID: 15827920 DOI: 10.1016/j.apmr.2004.10.007]
- Watkin NA, Gallegos CR, Moisey CU, Charlton CA. Osteitis pubis. A case of successful treatment with anticoagulants. *Acta Orthop Scand* 1995; 66: 569-570 [PMID: 8553830 DOI: 10.3109/1 7453679509002317]
- 43 McKim K, Taunton J. The effectiveness of compression shorts in the treatment of athletes with osteitis pubis. NZ J Sports Med 2001; 29: 70-73
- 44 Jarosz BS. Individualized multi-modal management of osteitis pubis in an Australian Rules footballer. *J Chiropr Med* 2011; 10: 105-110 [PMID: 22014865 DOI: 10.1016/j.jcm.2010.09.003]
- 45 Vijayakumar P, Nagarajan M, Ramli A. Multimodal physiotherapeutic management for stage-IV osteitis pubis in a 15-year old soccer athlete: a case report. *J Back Musculoskelet Rehabil* 2012; 25: 225-230 [PMID: 23220803 DOI: 10.3233/BMR-2012-0337]
- 46 Mohammad WS, Abdelraouf OR, Elhafez SM, Abdel-Aziem AA, Nassif NS. Isokinetic imbalance of hip muscles in soccer players with osteitis pubis. *J Sports Sci* 2014; 32: 934-939 [PMID: 24499182 DOI: 10.1080/02640414.2013.868918]
- 47 Sayed Mohammad W, Ragaa Abdelraouf O, Abdel-aziem AA. Concentric and eccentric strength of trunk muscles in osteitis pubis soccer players. *J Back Musculoskelet Rehabil* 2014; 27: 147-152 [PMID: 23963270 DOI: 10.3233/BMR-130429]
- 48 Batt ME, McShane JM, Dillingham MF. Osteitis pubis in collegiate football players. *Med Sci Sports Exerc* 1995; 27: 629-633 [PMID: 7674865 DOI: 10.1249/00005768-199505000-00003]
- O'Connell MJ, Powell T, McCaffrey NM, O'Connell D, Eustace SJ. Symphyseal cleft injection in the diagnosis and treatment of osteitis pubis in athletes. *AJR Am J Roentgenol* 2002; 179: 955-959 [PMID: 12239045 DOI: 10.2214/ajr.179.4.1790955]
- Moore RS, Stover MD, Matta JM. Late posterior instability of the pelvis after resection of the symphysis pubis for the treatment of osteitis pubis. A report of two cases. *J Bone Joint Surg Am* 1998; 80: 1043-1048 [PMID: 9698009]
- 51 Paajanen H, Heikkinen J, Hermunen H, Airo I. Successful treatment of osteitis pubis by using totally extraperitoneal endoscopic technique. *Int J Sports Med* 2005; 26: 303-306 [PMID: 15795815]
- Paajanen H, Hermunen H, Karonen J. Pubic magnetic resonance imaging findings in surgically and conservatively treated athletes with osteitis pubis compared to asymptomatic athletes during heavy training. Am J Sports Med 2008; 36: 117-121 [PMID: 17702996 DOI: 10.1177/0363546507305454]
- Mulhall KJ, McKenna J, Walsh A, McCormack D. Osteitis pubis in professional soccer players: a report of outcome with symphyseal curettage in cases refractory to conservative management. Clin J Sport Med 2002; 12: 179-181 [PMID: 12011726 DOI: 10.1097/00 042752-200205000-00006]
- 54 Radic R, Annear P. Use of pubic symphysis curettage for treatment-resistant osteitis pubis in athletes. *Am J Sports Med* 2008; 36: 122-128 [PMID: 17702994 DOI: 10.1177/0363546507306160]
- 55 Hechtman KS, Zvijac JE, Popkin CA, Zych GA, Botto-van Bemden A. A minimally disruptive surgical technique for the treatment of osteitis pubis in athletes. Sports Health 2010; 2: 211-215 [PMID: 23015940 DOI: 10.1177/1941738110366203]
- 56 Matsuda DK. Endoscopic pubic symphysectomy for reclacitrant osteitis pubis associated with bilateral femoroacetabular impingement. *Orthopedics* 2010; 33: [PMID: 20349875 DOI: 10.3928/0 1477447-20100129-31]
- 7 Matsuda DK, Ribas M, Matsuda NA, Domb BG. Multicenter



Outcomes of Endoscopic Pubic Symphysectomy for Osteitis Pubis Associated With Femoroacetabular Impingement. *Arthroscopy* 2015; **31**: 1255-1260 [PMID: 25828168 DOI: 10.1016/j.arthro.2015.02.00] Vitanzo PC, McShane JM. Osteitis pubis: solving a perplexing problem. *Phys Sportsmed* 2001; **29**: 33-48 [PMID: 20086580 DOI: 10.3810/psm.2001.07.869]





679



Published by Baishideng Publishing Group Inc

8226 Regency Drive, Pleasanton, CA 94588, USA

Telephone: +1-925-223-8242

Fax: +1-925-223-8243

E-mail: bpgoffice@wjgnet.com
Help Desk: http://www.wjgnet.com/esps/helpdesk.aspx
http://www.wjgnet.com

