Endoscopic vacuum therapy for esophageal perforations and leakages

Authors   **Oliver Möschler[1], Christoph Nies[2], Michael K. Mueller[1]**

Institutions   [1] Department of Internal Medicine/Gastroenterology, Marienhospital Osnabrück, Osnabrück, Germany
                       [2] Department of Surgery, Marienhospital Osnabrück, Osnabrück, Germany

Corresponding author
Dr. Oliver Möschler
Marienhospital
Bischofstrasse 1
49074 Osnabrück
Germany
Fax: +49-541-326-4653
oliver.moeschler@mho.de

Background and study aims: Injuries to the esophageal wall, such as perforations and anastomotic leaks, are serious complications of surgical and endoscopic interventions. Since 2006, a new treatment has been introduced, in the form of endoscopically placed vacuum sponge therapy.
Patients and methods: Between April 2012 and October 2014, 10 patients (5 men and 5 women) aged 57 to 94 years were treated at our institution using endoscopic vacuum therapy (EVT) in the upper gastrointestinal tract.
Results: The defect in the esophageal wall was successfully closed in seven of the 10 patients (70%). No severe complications occurred.
Conclusions: EVT is a valuable tool for management of defects in the esophageal wall and should be considered as a treatment option for patients with this condition.

Introduction

▼

Injuries to the esophageal wall, such as perforations and anastomotic leaks, are serious complications of surgical and endoscopic interventions and are associated with high rates of morbidity and mortality. _Mortality_ occurs in up to 20% _of conservatively managed_ and 64% of _surgically managed anastomotic leakages_ in affected patients [1, 2]. Avoiding the invasiveness of repeated surgery, implantation of self-expanding metal stents (SEMS) or plastic stents is a well-known option for closing defects and is successful in 77% to 84% of cases [3]. However, stent migration, prolonged treatment lasting several weeks with impaired food intake, and difficulty in removing the stent are common side effects of this form of treatment [4]. Additional techniques for closing esophageal defects include standard clips [5] and clipping devices such as the over-the-scope clip (OTSC) [6, 7], and there have been a few reported cases describing the use of suturing devices [8].
In patients with mediastinal abscesses, all of the techniques mentioned above should be accompanied by transcutaneous mediastinal drainage, with computed tomography (CT) guidance, in order to avoid enlargement of the abscess and sepsis.
Since 2006, a new treatment have been available, in the form of endoscopically placed vacuum sponge therapy. The technique was initially used in the lower gastrointestinal tract in patients with pararectal abscesses due to anastomotic insufficiencies after rectal surgery. It involves placing an open-core sponge in the abscess cavity, connected to a drainage tube with a negative-pressure pump [9, 10]. In recent years, this approach has also been adapted for use in the upper gastrointestinal tract and it is used as an alternative in the treatment of patients with upper gastrointestinal perforations or leakages.
Only very few institutions have published reports on their experience with this new technique to date.

Patients and methods

▼

Between April 2012 and October 2014, 10 patients (5 men and 5 women) aged 57–94 years were treated at our institution using endoscopic vacuum therapy (EVT) in the upper gastrointestinal tract (▶ **Table 1**).

Patients

The leak was located in the esophagus in eight patients and in the very proximal esophagus and piriform recessus in two patients. All of the patients had severe signs of perforation, such as mediastinitis and/or cutaneous emphysema. In six patients, the abscess cavity was large enough for the sponge to be placed into the cavity, while in the other four patients, the sponge was placed intraluminally. In one patient (no. 10), access to a

Table 1 Data on patients.

	Sex	Age	Location of perforation or esophageal insufficiency	Cause	Location of sponge	Duration of treatment	No. of sponge exchanges	Sedation vs. anesthesia	Time from detection to start of treatment	Success
1	Male	64	Esophagus 32 cm	Anastomotic insufficiency after thoracoabdominal resection of the esophagus	Extraluminal	5 months	39	Anesthesia	>24 h (12 weeks)	No
2	Female	83	Esophagus 16 cm	Iatrogenic endoscopic perforation	Intraluminal	5 days	0	Anesthesia	<24 h	Yes
3	Male	87	Esophagus 17 cm	Anastomotic insufficiency after thoracoabdominal resection of the esophagus	Extraluminal	4 days	1	Anesthesia	>24 h	No
4	Male	72	Piriform recess/ proximal esophagus	Iatrogenic perforation after removal of a foreign body (dental prothesis)	Intraluminal	5 days	0	Anesthesia	20 h	Yes
5	Male	65	Esophagus 28 cm	Anastomotic insufficiency after thoracoabdominal resection of the esophagus	Intraluminal	12 days	2	Sedation	>24 h	Yes
6	Female	57	Esophagus 22 cm	Perforation by a foreign body (peach pit)	Extraluminal	26 days	6	Anesthesia	>24 h	Yes
7	Female	77	Piriform recess/ proximal esophagus	Iatrogenic perforation during intubation	Intraluminal	5 days	0	Anesthesia	>24 h	Yes
8	Female	76	Esophagus 33 cm	Anastomotic insufficiency after thoracoabdominal resection of the esophagus	Extraluminal	4 days	0	Sedation	<24 h	Yes
9	Male	64	Esophagus 28 cm	Anastomotic insufficiency after thoracoabdominal resection of the esophagus	Extraluminal	1 day	0	Sedation	<24 h	No; surgical closure of the leak
10	Female	94	Esophagus 20 cm	Iatrogenic endoscopic perforation	Extraluminal	24 days	4	Anesthesia	>24 h (16 days)	Yes

large mediastinal cavity had to be achieved using balloon dilation of the small opening before sponge placement.

Technique of sponge placement

The commercially available EndoSponge® system (B. Braun Melsungen Ltd., Melsungen, Germany) was used in all patients. The system consists of an overtube, which is placed into the cavity or in the esophageal lumen after intubation with the endoscope. After the endoscope has been removed, the small sponge is positioned in the cavity using a pusher device over the overtube. Correct placement is checked endoscopically after removal of the overtube, and suction is applied with a negative-pressure pump (InfoV.A. C.®, Kinetic Concepts Inc., San Antonio, Texas, USA) after the tube has been redirected through the nose. The settings used for the pump were a negative pressure of 100 to 125 mmHg, high intensity, and continuous suction. Sponge changes were performed every 3 to 5 days.

Placement of the sponge and sponge changes were performed under general anesthesia in seven patients due to the proximity of the perforation, with a risk of airway impairment. In two patients with perforations of the piriform recess, continuous sedation was necessary throughout the whole treatment period to prevent pain in the deep hypopharynx and impairment of the airway.

Enteral nutrition was ensured with a percutaneous endoscopic gastrostomy (PEG) catheter in three patients and with transnasal enteral feeding tubes in seven patients. All of the conscious patients were able to drink, and patients with extraluminal sponge placement were able to eat soft food.

Results
▼

The defect in the esophageal wall was successfully closed in seven of the 10 patients (70 %). One patient died due to fulminant sepsis during the treatment. The time between perforation or detection of an anastomotic insufficiency and the start of vacuum therapy was less than 24 hours in four patients. The time between detection and intervention was more than 14 days in two patients. The median treatment time was 5 days in patients with endoluminal sponge placement and 14 days in patients with extraluminal sponge placement. The median hospitalization time was 38 days. The median follow-up period was 4 months. Two patients died of vascular disease (one heart attack with cardiogenic shock, one stroke with respiratory insufficiency) not related to the sponge treatment, 3 and 6 weeks, respectively, after successful closure of the esophageal defects.

Patients with failed closure

In the first patient with failed closure of a large anastomotic insufficiency after thoracoabdominal resection of the esophagus, vacuum therapy was started after two failed courses of treatment

with fully covered metal stents. The wall of the abscess cavity was therefore consolidated, and it was not possible to stimulate granulation tissue through the sponge treatment. The patient also developed increasing numbers of fistulas between the abscess cavity and the peripheral bronchial airways. After a large number of sponge exchanges (n = 39), the patient died due to complications after a surgical rescue intervention.

The second patient died of fulminant sepsis, which had commenced already before the first sponge placement.

The third patient with failed sponge treatment underwent surgery early after the sponge placement, because of the development of a large pleural empyema causing sepsis. The esophagus was removed, and a cervical esophagostomy was created. The patient is awaiting a colon *interposition.*

Side effects and complications

All of the interventions were performed without severe side effects besides the three failed treatments mentioned above. The sponge ruptured during removal procedures in two patients. The residual parts of the sponges were easily extracted using a rat-tooth forceps, with no damage to the surrounding structures. In one patient, an esophageal stenosis *in the area of the prior* sponge therapy had to be dilated using bougies. One patient with a very proximal perforation (no. 4) developed respirator-associated pneumonia during the course of treatment, due to artificial ventilation required for 5 days.

Discussion
▼

The main causes of defects developing in the esophageal wall are anastomotic insufficiencies and iatrogenic perforations after endoscopic interventions such as endoscopic submucosal dissection or dilation. Other conditions, such as a perforation by a foreign body or spontaneous rupture of the esophagus (Boerhaave syndrome), only account for a small number of cases. Minimally invasive treatment options include clipping with standard or over-the-scope clips, and placement of metal or plastic stents. However, clips are limited to perforations up to 25 mm long [5], and stent placement is associated with the risks of stent migration, pain and discomfort, hemorrhage, tissue ingrowth, and food obstruction [11, 12].

Surgical repair with suturing of defects, with or without *interposition* of muscle flaps or esophagectomy, was the treatment of choice for many years in patients with defects of the esophageal wall. It is accompanied by a mortality rate of 10% to 12% [13, 14]. Due to the bacterial contamination of the mediastinum and the development of septic conditions, the mortality rate in patients in whom the start of treatment is delayed by > 24 hours reaches 20%, in comparison with 7% in patients in whom treatment starts earlier [14]. In our group of patients we discovered a mortality of 20% during treatment (patients No. 1 and 3). In both patients the treatment started after more than 24 hours, in patient No. 1, after 5 months. No death occurred in the group of patients who started treatment within 24 hours.

Cleansing of the contaminated mediastinum is one of the key points in treating esophageal perforations, and mediastinal abscesses and stent therapy should therefore be combined with mediastinal drainage in all cases in which there are detectable mediastinal abscesses. In the present group of patients, the start of therapy was > 24 hours in six patients, and two of the three patients with treatment failure belonged to this group.

A major advantage of vacuum therapy is the ability to cleanse the perforation cavity using a minimally invasive approach; this is required in order to avoid sepsis and death. In the present study, it was possible to cleanse even consolidated wound cavities, with walls covered with fibrinous tissue, to produce fresh granulation tissue during the first 3 to 5 days of vacuum-assisted treatment (○ **Fig. 1 – 5**). This effect has been well known since the first endoscopic lesions were treated with vacuum therapy in the rectum [15]. The effectiveness of sponge cleansing has also led to its use in infected pancreatic pseudocysts in two cases, with good resolution of the cavities [16, 17].

A few other types of lesions outside of the esophagus and rectum have also been treated successfully with this method, such as anastomotic insufficiencies in the stomach [18], after pancreaticoduodenectomy [19], in patients with Boerhaave syndrome [20], after duodenal perforation [21] *and after bariatric surgery with gastric Roux-Y-bypass* [22] (○ **Table 2**). A special feature of the present study is that a high proportion of the patients (70%) were suffering from leakages in the proximal part of the esophagus; in two patients, the perforation tear had even reached the piriform recess.

The complexity of perforations in the proximal esophagus is greater than in the distal esophagus, because surgery is much more invasive and stent placement involves the risk of impairing the airway. In the present group of patients, management of the airway in patients with very proximally located perforations (patients 4 and 7, ○ **Table 1**) was only achieved using general anesthesia during the whole course of treatment, for 5 days. This strategy is accompanied by a risk of the development of respirator-associated pneumonia, as was observed in patient no. 4. In other patients, it was possible to carry out sponge changes only under general anesthesia, due to the proximity of the lesions to the airway.

This and the fact that placement of the sponge requires a high degree of endoscopic skill indicates that endoscopic vacuum therapy should only be performed in high-volume centers with expertise in interventional endoscopy and intensive-care medicine. Treatment decisions should be made by an interdisciplinary team including visceral surgeons, radiologists, and endoscopists in order to discuss the different treatment options.

The major disadvantage in evaluating this promising new technique is the absence of comparative studies, due to the complexity of the subject and the large number of different treatment options possible – such as various types of surgical interventions and different types of stent and clip devices. *Therefore it is not possible to recommend this new method as first-line treatment in management of all leaks and perforations of the esophagus.*

Brangewitz et al. reported on a retrospective comparative study including 32 patients who received EVT and 39 patients who underwent stent treatment, with mortality rates of 15% and 25%, respectively [23]. The other comparative study available (Schniewind et al.) compared the outcomes of patients with postsurgical esophageal defects and systemic inflammation and reported statistically significant differences in the mortality rates among patients with surgical repair, stent placement, or endoscopic vacuum therapy: 50%, 83%, and 12%, respectively [24]. A limitation of this study is its retrospective data collection without randomization of the patients.

Limitations of the present study include the small sample size of 10 patients, differences in the underlying causes of the esophageal wall defects, and a lack of comparison with other treatment modalities. A large-scale multicenter study would be mandatory
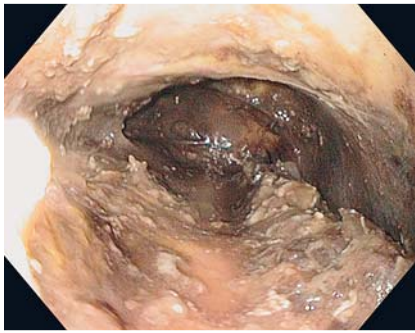
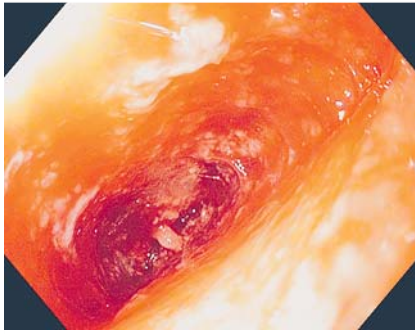**Fig. 1** Initial endoscopic view into the mediastinum.

Fig. 2 Granulation tissue, after 10 days of treatment.
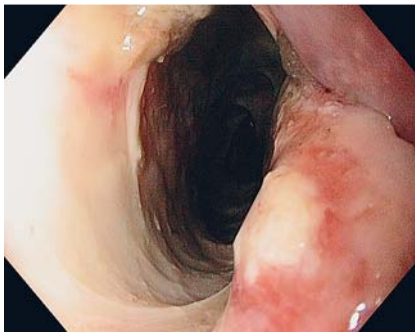

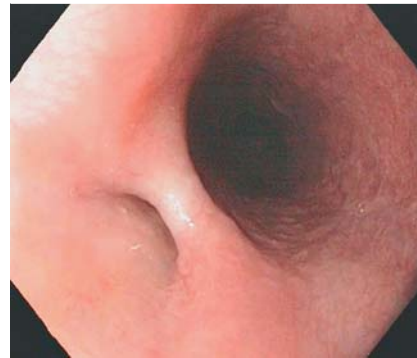**Fig. 3** The entrance to the mediastinal cavity on Day 1.

Fig. 4 A small residual recess can be seen in the proximal esophagus on Day 29.
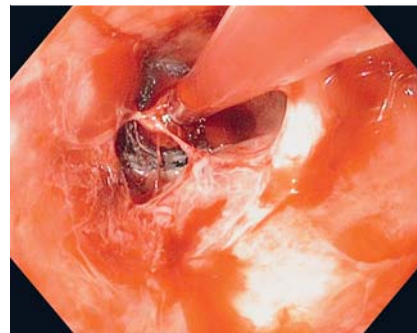

Fig. 5 EndoSponge in the mediastinal cavity.

in order to overcome these limitations, because the occurrence of esophageal perforations and leaks is fortunately a rare event.

EVT for defects in the esophageal wall is a valuable tool in the management of this high-mortality condition and should be taken into consideration by surgeons and gastroenterologists when discussing treatment options in these patients. Prospective and comparative studies are required in order to further evaluate the significance of this new minimally invasive approach.

Table 2 Current literature.

Author	Journal	Title	No. of patients
Wedemeyer J, Schneider A, Manns MP et al.	Gastrointestinal endoscopy 2008; 67: 708 – 711	Endoscopic vacuum-assisted closure of upper intestinal anastomotic leaks	2
Loske G; Müller C.	Zentralblatt für Chirurgie 2009; 134: 267 – 270	Vakuumtherapie einer Anastomoseninsuffizienz am Osophagus– ein Fallbericht	1
Ahrens M, Schulte T, Egberts J et al.	Endoscopy 2101; 42: 693 – 698	Drainage of esophageal leakage using endoscopic vacuum therapy: a prospective pilot study	5
Loske G, Schorsch T, Mueller CT	Endoscopy 2010; 42 Suppl 2: E109	Endoscopic intraluminal vacuum therapy of duodenal perforation	1
Loske G, Schorsch T, Müller C	Endoscopy 2010; 42 Suppl 2: E144 – 145	Endoscopic intracavitary vacuum therapy of Boerhaave's syndrome: a case report	1
Loske G, Schorsch T, Müller C	Surgical endoscopy 2010; 24: 2531 – 2535	Endoscopic vacuum sponge therapy for esophageal defects	10
Wallstabe I, Plato R, Weimann A	Endoscopy 2010; 42 Suppl 2: E165 – 166	Endoluminal vacuum therapy for anastomotic insufficiency after gastrectomy	1
Wedemeyer J, Brangewitz M, Kubicka S et al.	Gastrointestinal endoscopy 2010; 71: 382 – 386	Management of major postsurgical gastroesophageal intrathoracic leaks with an endoscopic vacuum-assisted closure system	8
Loske G, Schorsch T, Müller C	Endoscopy 2011; 43: 540 – 544	Intraluminal and intracavitary vacuum therapy for esophageal leakage: a new endoscopic minimally invasive approach	14
Schniewind B, Schafmayer C, Both M et al.	Endoscopy 2011; 43 Suppl 2 UCTN: E64 – 65	Ingrowth and device disintegration in an intralobar abscess cavity during endosponge therapy for esophageal anastomotic leakage	1
Wallstabe I, Tiedemann A, Schiefke I	Endoscopy 2011; 43 Suppl 2 UCTN: E312 – 314	Endoscopic vacuum-assisted therapy of an infected pancreatic pseudocyst	1
Loske G, Strauss T, Riefel B et al.	Endoscopy 2012; 44 Suppl 2 UCTN: E94 – 95	Endoscopic vacuum therapy in the management of anastomotic insufficiency after pancreaticoduodenectomy	1
Wallstabe I, Tiedemann A, Schiefke I	Endoscopy 2012; 44 Suppl 2 UCTN: E49 – 50	Endoscopic vacuum-assisted therapy of infected pancreatic pseudocyst using a coated sponge	1

Table 2   (Continuation)

Author	Journal	Title	No. of patients
Brangewitz M, Voigtländer T, Helfrit, FA et al.	Endoscopy 2013;45:433 – 438	Endoscopic closure of esophageal intrathoracic leaks: stent versus endoscopic vacuum-assisted closure, a retrospective analysis	32
Gubler C, Schneider PM, Bauerfeind P	Diseases of the esophagus 2013; 26: 598 – 602	Complex anastomotic leaks following esophageal resections: the new stent over sponge (SOS) approach	2
Schniewind B, Schafmayer C, Voehrs G et al.	Surgical endoscopy 2013; 27: 3883 – 3890	Endoscopic endoluminal vacuum therapy is superior to other regimens in managing anastomotic leakage after esophagectomy: a comparative retrospective study	17
Schorsch T, Müller C, Loske G	Endoscopy 2013; 45 Suppl 2 UCTN :E141 – 142	Pancreatico-gastric anastomotic insufficiency successfully treated with endoscopic vacuum therapy	1
Schorsch T, Müller C, Loske G	Surgical endoscopy 2013; 27: 2040 – 2045	Endoscopic vacuum therapy of anastomotic leakage and iatrogenic perforation in the esophagus	24
Bludau M, Hölscher AH, Herbold T et al.	Surgical endoscopy 2014; 28: 896 – 901	Management of upper intestinal leaks using an endoscopic va-cuum-assisted closure system (E-VAC)	14
Fähndrich M, Sandmann M	Endoscopy 2014; 46 Suppl 1 UCTN: E459	A new method for endoscopic drainage of pancreatic necrosis through a gastrostomy site using an endosponge	1
Heits N, Stapel L, Reichert B et al.	The Annals of thoracic surgery 2014; 97: 1029 – 1035	Endoscopic endoluminal vacuum therapy in esophageal perfora-tion	10
Kronsbein H, Etzold M, Fein M et al.	Endoscopy 2014; 46 Suppl 1 UCTN: E485 – 486	Endoscopic vacuum therapy for acute esophageal perforation following pneumatic dilation	1
Loske G, Schorsch T, Schmidt-Seithe T et al.	Endoscopy 2014; 46 Suppl 1 UCTN: E575 – 57 6	Intraluminal endoscopic vacuum therapy in a case of ischemia of the blind end of the jejunal loop after Roux-en-Y gastrectomy	1
Möschler O, Müller MK	Zeitschrift für Gastroentero-logie 2014; 52: 281 – 284	Endoluminal vacuum therapy for iatrogenic perforation of the proximal oesophagus	2

References
1 *Lang H, Piso P, Stukenborg C* et al. Management and results of proximal anastomotic leaks in a series of 1114 total gastrectomies for gastric carcinoma. Eur J Surg Oncol 2000; 26: 168 – 171
2 *Orive-Calzada A, Calderón-García Á, Bernal-Martínez A* et al. Closure of benign leaks, perforations, and fistulas with temporary placement of fully covered metal stents: a retrospective analysis. Surg Laparosc Endosc Percutan Tech. 201424: 528 – 36
3 *Swinnen J, Eisendrath P, Rigaux J* et al. Self-expandable metal stents for the treatment of benign upper GI leaks and perforations. Gastrointest Endosc 2011; 73: 890 – 899
4 *Dasari BV, Neely D, Kennedy A* et al. The role of esophageal stents in the management of esophageal anastomotic leaks and benign esophageal perforations. Ann Surg 2014; 259: 852 – 860
5 *Qadeer MA, Dumot JA, Vargo JJ* et al. Endoscopic clips for closing esoph-ageal perforations: case report and pooled analysis. Gastrointest Endosc 2007; 66: 605 – 611
6 *Changela K, Virk MA, Patel N* et al. Role of over the scope clips in the management of iatrogenic gastrointestinal perforations. World J Gas-troenterol 2014; 20: 11460 – 11462
7 *Pohl J, Borgulya M, Lorenz D* et al. Endoscopic closure of postoperative esophageal leaks with a novel over-the-scope clip system. Endoscopy 2010; 42: 757 – 759
8 *Henderson JB, Sorser SA, Atia AN* et al. Repair of esophageal perforations using a novel endoscopic suturing system. Gastrointest Endosc 2014; 80: 535 – 537
9 *von Bernstorff W, Glitsch A, Schreiber A* et al. ETVARD (endoscopic transanal vacuum-assisted rectal drainage) leads to complete but de-layed closure of extraperitoneal rectal anastomotic leakage cavities following neoadjuvant radiochemotherapy. Int J Colorectal Dis 2009; 24: 819 – 825
10 *Nagell CF, Holte K.* Treatment of anastomotic leakage after rectal resec-tion with transrectal vacuum-assisted drainage (VAC). A method for rapid control of pelvic sepsis and healing. Int J Colorectal Dis 2006; 21: 657 – 660
11 *Freeman RK, Ascioti AJ, Giannini T* et al. Analysis of unsuccessful esoph-ageal stent placements for esophageal perforation, fistula, or anasto-motic leak. Ann Thorac Surg 2012; 94: 959 – 964; discussion 964-965
12 *van Boeckel PG, Dua KS, Weusten BL* et al. Fully covered self-expandable metal stents (SEMS), partially covered SEMS and self-expandable plas-tic stents for the treatment of benign esophageal ruptures and anasto-motic leaks. BMC Gastroenterol 2012; 12: 19
13 *Eroglu A, Turkyilmaz A, Aydin Y* et al. Current management of esopha-geal perforation: 20 years experience. Dis Esophagus 2009; 22: 374 – 380
14 *Biancari F, D'Andrea V, Paone R* et al. Current treatment and outcome of esophageal perforations in adults: systematic review and meta-analy-sis of 75 studies. World J Surg 2013; 37: 1051 – 1059
15 *Bemelman WA.* Vacuum assisted closure in coloproctology. Tech Colo-proctol 2009; 13: 261 – 263
16 *Wallstabe I, Tiedemann A, Schiefke I.* Endoscopic vacuum-assisted ther-apy of infected pancreatic pseudocyst using a coated sponge. Endos-copy 2012; 44: E49 – 50
17 *Wallstabe I, Tiedemann A, Schiefke I.* Endoscopic vacuum-assisted ther-apy of an infected pancreatic pseudocyst. Endoscopy 2011; 43: E312 – 313
18 *Wallstabe I, Plato R, Weimann A.* Endoluminal vacuum therapy for ana-stomotic insufficiency after gastrectomy. Endoscopy 2010; 42: E165 – 166
19 *Loske G, Strauss T, Riefel B* et al. Endoscopic vacuum therapy in the management of anastomotic insufficiency after pancreaticoduode-nectomy. Endoscopy 2012; 44: E94 – 95
20 *Loske G, Schorsch T, Müller C.* Endoscopic intracavitary vacuum therapy of Boerhaave's syndrome: a case report. Endoscopy 2010; 42: E144 – 145
21 *Loske G, Schorsch T, Mueller CT.* Endoscopic intraluminal vacuum ther-apy of duodenal perforation. Endoscopy 2010; 42: E109
22 *Seyfried F, Reimer S, Miras A* et al. Successful treatment of a gastric leak after bariatric surgery using endoluminal vacuum therapy. Endoscopy 2013; 45: E267 – 8
23 *Brangewitz M, Voigtländer T, Helfritz FA* et al. Endoscopic closure of esophageal intrathoracic leaks: stent versus endoscopic vacuum-assis-ted closure, a retrospective analysis. Endoscopy 2013; 45: 433 – 438
24 *Schniewind B, Schafmayer C, Voehrs G* et al. Endoscopic endoluminal vacuum therapy is superior to other regimens in managing anastomo-tic leakage after esophagectomy: a comparative retrospective study. Surg Endosc 2013; 27: 3883 – 3890