



Open Access

INVITED REVIEW

Male Fertility

An overview of the management of post-vasectomy pain syndrome

Wei Phin Tan, Laurence A Levine

Post-vasectomy pain syndrome remains one of the more challenging urological problems to manage. This can be a frustrating process for both the patient and clinician as there is no well-recognized diagnostic regimen or reliable effective treatment. Many of these patients will end up seeing physicians across many disciplines, further frustrating them. The etiology of post-vasectomy pain syndrome is not clearly delineated. Postulations include damage to the scrotal and spermatic cord nerve structures via inflammatory effects of the immune system, back pressure effects in the obstructed vas and epididymis, vascular stasis, nerve impingement, or perineural fibrosis. Post-vasectomy pain syndrome is defined as at least 3 months of chronic or intermittent scrotal content pain. This article reviews the current understanding of post-vasectomy pain syndrome, theories behind its pathophysiology, evaluation pathways, and treatment options.

Asian Journal of Andrology (2016) 18, 332–337; doi: 10.4103/1008-682X.175090; published online: 4 March 2016

Keywords: epididymectomy; microdenervation; orchalgia; post-vasectomy pain management; post-vasectomy pain syndrome; testicular pain; vasectomy reversal; vaso-vasostomy

INTRODUCTION

Vasectomies are one of the most common urological procedures performed by urologists worldwide. It is the most effective male contraceptive method. It is estimated that 500,000 vasectomies are performed in the United States per annum.¹ This procedure involves dividing the vas deferens and is often performed under local anesthesia in an outpatient setting. Traditionally, the procedure involves making small bilateral scrotal incisions to expose and visualize the vas deferens, excising at least 1 cm of the vas deferens, followed by electrocautery fulguration of the ends of the vas deferens, placing sutures or clips on each end and interposing tissue between the two cut ends to further prevent recanalization. The success rate of the procedure is estimated to be between 98% and 99%.^{2,3} The most common complications include bleeding, development of a hematoma and infection of the scrotal incision sites.

Although rare, patients may experience chronic scrotal content pain following a vasectomy. The 2012 American Urological Association (AUA) guideline for vasectomy which was updated in 2015 states that 1–2% of men who undergo a vasectomy will develop chronic scrotal pain that is severe enough to interfere with their quality of life and require medical attention.⁴ This syndrome has been coined by many terms including testialgia, chronic orchialgia, chronic scrotal content pain, post-vasectomy orchialgia, congestive epididymitis, and chronic testicular pain. At present, the syndrome is widely accepted as post-vasectomy pain syndrome (PVPS).⁵ In this article, we aim to review the therapeutic intervention for this perplexing problem.

METHODOLOGY

Search strategy

We conducted a computerized bibliographic search of the PubMed, Medline, Embase, and Cochrane databases for all reports pertaining

to PVPS using the Mesh Words “Post-vasectomy Pain Syndrome,” “Post Vasectomy Pain Syndrome,” “Microdenervation of Spermatic Cord,” “Epididymectomy,” “Vasectomy Reversal,” and “Orchiectomy” through October 31, 2015.

Eligibility criteria and patients

We specifically reviewed all articles pertaining to PVPS and microdenervation of the spermatic cord, epididymectomy, vasectomy reversal or orchiectomy. We only included articles in the English literature.

BACKGROUND

PVPS is different from acute post procedure pain. Acute post procedure pain typically resolves 2–4 weeks postoperatively whereas PVPS continues to persist or may occur months to years after the vasectomy. PVPS can be an extremely frustrating problem to treat for both the patient and the clinician, as there remains no widely accepted protocol for evaluation and treatment of the problem. PVPS is defined as constant or intermittent testicular pain for 3 months or longer with a severity that interferes with daily activities prompting the patient to seek medical treatment.⁶ The exact incidence of PVPS is unknown but was estimated to be very low (<1%) in the past.^{4–7} However surveys in recent years have found that almost 15% of men suffer from PVPS, with 2% of men experiencing pain intense enough to impact their quality of life.^{8,9} One review reported that 1 in 1000 men who undergo a vasectomy will sustain long-term pain requiring surgical intervention.¹⁰

ETIOLOGY

The pathophysiology of PVPS remains unclear, but speculations regarding the mechanism leading to pain include damage to the scrotal and spermatic cord nerve structures via inflammatory effects

Initial pharmacological therapy should include non-steroidal anti-inflammatory drugs (NSAIDs) over a period of 2–4 weeks. In our experience, NSAIDs typically work best in patients who experience PVPS <1 year from their vasectomy. Failing NSAIDs therapy, we recommend using a tricyclic antidepressant (TCA). There has been no clinical trial showing any efficacy in using a TCA for PVPS. Sinclair *et al.* found that 66.6% of patients with idiopathic testicular pain had improvement of pain in a trial of six patients after 3 months with nortriptyline therapy.²¹ However, a subgroup analysis of patients with PVPS did not show the same improvement.²¹ Limiting factors of this study include a small sample size and its retrospective nature. However, TCA has been shown to treat nerve pain in patients with diabetic neuropathy as well as postherpetic neuralgia.^{22,23} TCA works by inhibiting the reuptake of norepinephrine and serotonin in the brain. It also inhibits sodium channel blockers and L-type calcium channels that are thought to be responsible for its analgesic effect by modulating first order neuron synapses with second order neuron synapses in the dorsal horn of the spinal cord. Tertiary amines (amitriptyline and clomipramine) are reported to be more effective for neuropathic pain compared to secondary amines (desipramine and nortriptyline).^{24,25} However, tertiary amines are also associated with more sedation and postural hypotension.²⁶ TCA may take 2–3 weeks from initiation of therapy to be effective.

Anticonvulsants have also been shown to work for neuropathic pain. The two mainstays of anticonvulsants used for neuropathic pain are gabapentin and pregabalin due to the paucity of side effects in the older generation anticonvulsants. There has been no clinical trial showing any efficacy in using anticonvulsants for PVPS. Sinclair *et al.* found that 61.5% of patients with idiopathic testicular pain had improvement of pain in a trial of 13 patients after 3 months with gabapentin therapy.²¹ However, a subgroup analysis of patients with PVPS also did not show any improvement of pain.²¹ Limiting factors of this study have been discussed above and include a small sample size with only 13 patients on gabapentin having complete data and an even smaller PVPS group of four patients. However, gabapentin has also been shown in large, randomized, placebo-controlled trials to relieve pain in patients with diabetic polyneuropathy, postherpetic neuralgia, and other types of neuralgia.^{27–29} The proposed mechanism of gabapentin as an analgesic is that it modulates the α -2-d subunit of N-type calcium channels which affects the afferent pain fibers.

Long-term treatment with narcotic agents is not recommended as this does not address the underlying pathological condition and carries the risk of addiction. We occasionally offer a short duration of narcotics for temporary relief of PVPS.

Nonsurgical treatment

Originating around 100 BC in China, acupuncture is regarded as the earliest form of neuromodulation. It is considered a form of alternative medicine and continues to remain a key component of traditional Chinese medicine. This modality may be recommended for patients with chronic genitourinary pain. There are no published trials on acupuncture for PVPS.

Pelvic floor therapy may also benefit patients with pelvic floor dysfunction. This is particularly beneficial in patients who have muscle dysfunction or myofascial trigger points. In our practice, we routinely recommend specialized pelvic floor physical therapy to patients with PVPS if a positive 360° digital rectal exam is identified.

A series of spermatic cord blocks with local anesthetic agents with or without steroids to disrupt the afferent pain pathway may also relieve testicular pain. Studies have demonstrated that this technique rarely

provides long-term relief and usually only lasts the duration of the local anesthetic.¹⁹ The block is performed by isolating the spermatic cord at the inguinal-scrotal junction. A 25–27-gauge needle is then introduced into the spermatic cord at the level of the pubic tubercle. We typically use 20 cc of 0.25% Bupivacaine Hydrochloride for our initial cord block. The patient is instructed to call the office in 24 hours to report the duration and level of relief if any from the block. Should he experience >90% temporary pain relief, we offer a series of cord blocks every 2 weeks for 4–5 blocks using 9 cc of 0.75% Bupivacaine Hydrochloride combined with 1 cc (10 mg) of triamcinolone acetonide. If there is no alleviation of pain with a well-placed injection, we do not recommend repeating this treatment. In our experience, this technique is rarely successful with long-term pain relief, especially when the duration of chronic pain exceeds 6 months.

Other nonsurgical techniques include pulsed radiofrequency of the spermatic cord and genital branch of the genitofemoral nerve for PVPS if the patient receives temporary relief from a spermatic cord block.^{30,31} This technique has only been reported in small non-randomized trials.

Surgical treatment

Patients who fail medical therapy should be considered for surgical intervention. Surgical intervention includes excision of sperm granuloma, microdenervation of the spermatic cord (MDSC), epididymectomy, vasectomy reversal or orchiectomy. The success rates of these procedures remain unclear due to the availability of only small case series of men undergoing surgical treatment for PVPS. **Table 1** depicts the published success rates of surgical treatments for men with chronic orchialgia. No clear predictors of success for any procedure have been reported except as listed below.

Table 1: Surgical treatment of orchialgia in the literature³³

References	Number of units	Follow-up (months)	Number of success (%)		
			Complete	Partial	No relief
Microsurgical denervation					
Devine and Schellhammer ⁵¹	2	N/A	2 (100)	0	0
Choa and Swami ⁵²	4	18.5	4 (100)	0	0
Levine <i>et al.</i> ⁵³	8	16.6	7 (88)	1 (12)	0
Ahmed <i>et al.</i> ³⁴	17	N/A	13 (76)	4 (24)	0
Levine and Matkov ⁵⁴	33	20	25 (76)	3 (9)	5 (15)
Heidenreich <i>et al.</i> ³⁵	35	31.5	34 (96)	1 (4)	0
Strom and Levine ³³	95	20.3	67 (71)	17 (17)	11 (12)
Oliveira <i>et al.</i> ⁵⁵	10	24	7 (70)	2 (20)	1 (10)
Laparoscopic denervation					
Cadeddu <i>et al.</i> ⁵⁶	9	25.1	N/A	7 (78)	2 (22)
Vasectomy reversal					
Shapiro and Silber ⁴⁷	6	N/A	6 (100)	0	0
Myers <i>et al.</i> ⁴⁶	32	29	N/A	24 (75)	8 (25)
Nangia <i>et al.</i> ¹⁸	13	18	9 (69)	4 (31)	0
Horovitz <i>et al.</i> ⁵⁰	14		7 (50)	6 (43)	1 (7)
Epididymectomy					
Davis <i>et al.</i> ²⁰	10	N/A	1 (10)	9 (90)	N/A
West <i>et al.</i> ⁴³	16	66	N/A	14 (88)	N/A
Resection of genitofemoral nerve					
Ducic and Dellon ⁵⁷	4	6	4 (100)	0	0
Orchiectomy					
Davis <i>et al.</i> ²⁰					
Inguinal orchiectomy	15	N/A	11 (73)	4 (27)	0
Scrotal orchiectomy	9	N/A	5 (55)	3 (33)	1 (22)
Yamamoto <i>et al.</i> (inguinal) ⁵⁸	4	N/A	3 (75)	1 (25)	0

N/A: not available

Microdenervation of the spermatic cord (MDSC)

MDSC is a relatively new surgical option which became more popular over the last two decades. The goal of the procedure involves transecting all the nerves in the spermatic cord while preserving all the arteries (testicular, cremasteric, and deferential) along with several lymphatic channels to reduce the likelihood of developing a hydrocele (Figure 2).³² Informed consent is imperative as the pain may persist, and in some situations worsen following surgery.³³ This may be due to accessory fibers from the pudendal nerve, incomplete cord denervation, central nervous system sensitization or malingering. Other risks include the development of a hydrocele and testicular atrophy. Patients with bilateral pain are advised to undergo surgery for the more painful side first as the contralateral site may occasionally resolve following MDSC.

There has only been one study to date that has specifically evaluated the success rate of MDSC for PVPS. Ahmed *et al.* conducted a retrospective survey of 560 post-vasectomy patients to which 396 patients replied. A total of 17 patients underwent MDSC for PVPS with 13 (76.5%) reporting complete relief of pain at their first follow-up visit. The other four patients had significant improvement in terms of pain and were satisfied with the results.³⁴ Multiple studies have shown good success with MDSC for chronic testicular pain due to a variety of etiologies including idiopathic pain (Table 1). A total of 152 out of 191 men (81.2%) based on all cases of MDSC in the English literature had complete resolution of scrotal content pain (Table 1). Heidenreich *et al.* reported a series of 35 patients with 96% of patients experiencing complete resolution of pain following MDSC.³⁵ Strom and Levine reported that durable relief was noted in 71% of men following MDSC. A total of 17% of patients reported partial relief, whereas 12% reported no change in pain but no patient reported worsening pain.³³ Men with PVPS were included in these studies but were not specifically addressed.

Larsen *et al.* also reported our institution's results on MDSC, showing that patients who had not undergone a prior attempt at surgical correction for scrotal content pain had a mean post-MDSC

visual analog pain scale (VAPS) score of 2 (range 0–10) with an average pain decrease of 79%.³⁶ Whereas, patients who failed prior surgical procedure including epididymectomy, varicocelectomy, and vas reversal who then underwent MDSC reported a mean postoperative VAPS score of 3 (range 0–10) with an average decrease in pain of 67%.³⁶ There was a complete response in 64% of patients in the surgery naïve group compared to 50% in patients whom prior surgical correction for pain had failed. In a separate study, we also found that a positive response to a spermatic cord block defined as at least a 50% temporary reduction of pain was an independent predictor of a successful MDSC.³⁷

Please refer to the **Supplementary Appendix** section on our technique for performing MDSC.

Epididymectomy

Epididymectomy continues to remain a more popular approach compared to MDSC especially in Europe. A survey among Swiss urologists in 2005 concluded that 74% of urologists would perform an epididymectomy, 7% would perform an inguinal orchiectomy and 6% would perform a MDSC for PVPS.³⁸ The reported success rates with epididymectomy range from 50% to 92% and have been reported to produce a better result in relieving pain if a structural abnormality (cyst, granuloma or mass) was noted in the epididymis on examination or with ultrasonography.^{39–42} When diffuse pain in the cord and/or testicle is noted during physical examination, this should lead to a MDSC being performed rather than epididymectomy.

There are multiple small series in the literature on epididymectomy for PVPS. West *et al.* reviewed 16 patients that underwent epididymectomy for pain after vasectomy (3 bilateral, 13 unilateral). A total of 14 patients had excellent initial symptomatic benefit following epididymectomy. Ten patients were followed up for at least 3 years and 90% of patients had sustained improvement in their scrotal pain.⁴³ Lee *et al.* reviewed 22 patients who underwent epididymectomy and 16 who underwent vasectomy reversal (VR) for PVPS. The difference in the mean preoperative and postoperative VAPS scores was 6.00 ± 1.34 (range 3–8) in the epididymectomy group and 5.50 ± 1.03 (range 4–8) in the VR group. There was no significant difference in pain reduction or patient satisfaction between epididymectomy and vasectomy reversals; hence selection of the procedure should be determined based on physician and patient preference.⁴⁴

Chung *et al.* published a multicenter, randomized controlled, single-blind study in 2013 where 21 patients underwent epididymectomy alone and 22 patients underwent epididymectomy with concurrent administration of hyaluronic acid and carboxymethyl cellulose to inhibit adhesion and fibrosis for PVPS.⁴⁵ At postoperative week 24, 15.8% of patients from the epididymectomy only group were pain free and 57.1% of patients from the epididymectomy with concurrent administration of hyaluronic acid and carboxymethyl cellulose group were pain free. A total of 31.6% from the epididymectomy only group exhibited limited pain relief and 9.5% of patients from the epididymectomy with concurrent administration of hyaluronic acid and carboxymethyl cellulose group, exhibited limited pain relief.

Please refer to the **Supplementary Appendix** section on our technique for performing epididymectomy.

Vasectomy reversal

Vaso-vasostomy appears to be an intuitive solution to PVPS. The goal of the procedure is to relieve the pressure from the obstruction, hence decreasing pain levels. Only data from small single-center studies are available. However, these studies show that up to 100% of patients experience some improvement in pain scores, and complete resolution

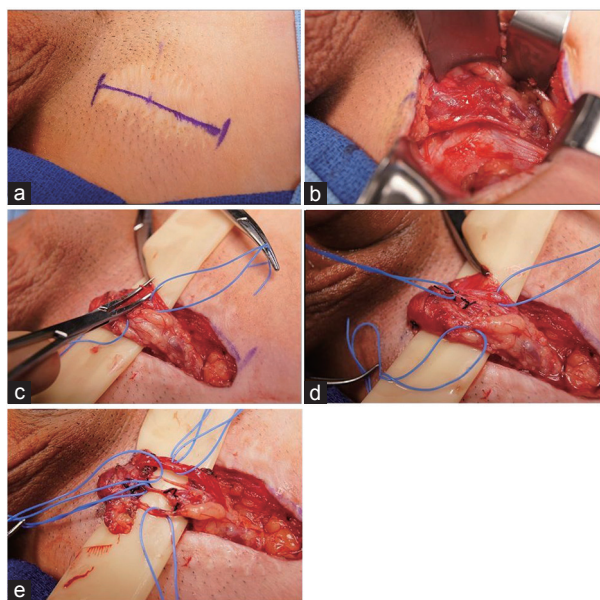

Figure 2: Microdenervation of the spermatic cord. (a) Marking of inguinal site. (b) Dissection to expose spermatic cord. (c) Spermatic cord supported by 5/8 inch Penrose drain with cord fascia opened. (d) Arteries secured by blue Vessel loop. (e) After completion of dissection, only the cremasteric artery, testicular artery, deferential artery, lymphatics remain (top to bottom).^{22,43}

of pain have been reported to be as high as 50%–69%.^{18,46,47} The benefits of this approach are the potential resolution of pain and preservation of all intrascrotal structures. However, this contradicts the purpose of the vasectomy, may be costly and may not be covered by health insurance. Reasons that this approach may not succeed include any nonobstructive etiologies such as nerve entrapment.

Polackwich *et al.* identified 26 patients who underwent a vaso-vasostomy and seven patients who underwent an epididymo-vasostomy for PVPS. A total of 34% of patients had complete resolution of pain and 59% of patients reported improvements in pain scores.⁴⁸ Lee *et al.* identified 32 patients who underwent a vasectomy reversal for PVPS and noted that the improvement in the mean preoperative and postoperative VAPS was 6.00 ± 1.25 (4–8) in the patency group (sperm in the ejaculate) and 4.43 ± 0.98 (3–6) in the no patency group ($P = 0.011$).⁴⁹ The authors concluded that there was a significant difference in pain reduction in patients who had patency following vasectomy reversal compared to patients who remain obstructed. However, patients who remain obstructed had a decrease in VAPS suggesting that the mechanism of action to which PVPS may not be due to the obstructed vas deferens alone.

Horovitz *et al.* also published a series of 14 patients who underwent vasectomy reversal for PVPS.⁵⁰ Fifty percent of patients were rendered pain-free whereas 93% of patients had improvement in pain. Myers *et al.* reviewed the records of 32 patients undergoing vasectomy reversal for PVPS and found that 24 patients had relief of symptoms after the initial procedure. Of the eight men with recurrent pain, six underwent the second reversal where 50% of these men subsequently had relief of symptoms.⁴⁶

Please refer to the **Supplementary Appendix** section on our technique for performing vasectomy reversal.

Orchiectomy

Orchiectomy is considered the last resort in patients who do not respond to other means of therapy. Davis *et al.* reviewed 24 patients with chronic unilateral or bilateral orchialgia not necessarily for PVPS who underwent inguinal orchiectomy.²⁰ A total of 15 patients underwent inguinal orchiectomy where 11 (73%) reported complete relief of pain while 4 had partial relief. Of the nine patients who underwent scrotal orchiectomy, 5 (55%) reported complete relief of pain, 3 (33%) had partial relief and 1 (11%) denied improvement.²⁰ On the basis of these results, the authors recommended inguinal orchiectomy as the procedure of choice for the management of chronic testicular pain when other management is unsuccessful.

Please refer to the **Supplementary Appendix** section on our technique for performing orchiectomy.

OUR PROTOCOL

Once a diagnosis of PVPS has been established, our protocol involves a trial of oral ibuprofen 600–800 mg every 4–6 hours or oral celecoxib 200 mg daily for 10–14 days. Failing NSAIDs therapy, we recommend 10–20 mg of amitriptyline nightly. After 1 month of TCA therapy without success, we recommend adding pregabalin 75 mg 3 times a day. A patient is considered to have failed pharmacology therapy should pain persist after initiating pregabalin for 4 weeks.

Our next step is to perform a spermatic cord block with local long-acting anesthetic agents (bupivacaine or ropivacaine) with or without steroids which aims to disrupt the pain cycle in men with PVPS. This is both therapeutic and diagnostic as patients who respond to a cord block are more likely to respond to MDSC. Should the patient experience >90% relief, we offer a series of cord blocks every 2 weeks for 4–5 blocks using 9 cc of 0.75% Bupivacaine Hydrochloride

injection combined with 1 cc (10 mg) of triamcinolone acetonide. If there is no reduction of pain with a well-placed injection, we do not repeat the cord block.

Failing pharmacotherapy, the next step is to consider excision of granuloma, MDSC, epididymectomy or a vasectomy reversal. We recommend surgical excision of a granuloma if a tender mass is palpable at the site of the transected vas deferens. We typically perform MDSC in patients with diffuse pain involving the cord, epididymis, and/or testicle. An epididymectomy is beneficial in patients with pain isolated solely to the epididymis especially in those with structural abnormalities noted on examination or ultrasound. Epididymectomy is rarely performed in our practice as most patients present with more diffuse pain rather than just the epididymis. Should MDSC fail to relieve the pain and the testicle is still sensate on examination, we recommend orchiectomy via an inguinal approach particularly if a cord block results in temporary relief of pain. Vasectomy reversal is rarely offered except in circumstances when the pain is localized to the vasectomy site, and/or epididymis and the patient understands the risk of failure and restoration of fertility (**Figure 1**).

CONCLUSIONS

PVPS remains a challenge to clinicians due to its poorly understood pathophysiology. Large multicenter, well-constructed trials are essential in hopes of establishing level one evidence to facilitate a standardized algorithm to approach this disease. Our evaluation and treatment algorithm for patient with PVPS is listed in **Figure 1**. A multidisciplinary approach including pain clinic services, psychologist/psychiatrist and pelvic floor physical therapist along with the urologist is warranted before considering surgery. When nonsurgical treatments fail, MDSC remains a valuable approach with high success rates and should be considered for PVPS that are refractory to medical therapy. MDSC appears to have the most success for patients who experience a temporary relief from a cord block, and can significantly improve the patient's quality of life and ability to return to daily activities.

AUTHOR CONTRIBUTIONS

WPT drafted the manuscript and LAL reviewed and edited the manuscript. All authors read and approved the final manuscript.

COMPETING INTERESTS

The authors declare that they have no competing interests.

Supplementary information is linked to the online version of the paper on the *Asian Journal of Andrology* website.

REFERENCES

- 1 Barone MA, Hutchinson PL, Johnson CH, Hsia J, Wheeler J. Vasectomy in the United States, 2002. *J Urol* 2006; 176: 232–6.
- 2 Schwingl PJ, Guess HA. Safety and effectiveness of vasectomy. *Fertil Steril* 2000; 73: 923–36.
- 3 Jamieson DJ, Costello C, Trussell J, Hillis SD, Marchbanks PA, *et al.* US collaborative review of sterilization working group. The risk of pregnancy after vasectomy. *Obstet Gynecol* 2004; 103: 848–50.
- 4 Sharlip ID, Belker AM, Honig S, Labrecque M, Marmor JL, *et al.* American urological association. Vasectomy: AUA guideline. *J Urol* 2012; 188: 2482–91.
- 5 Christiansen CG, Sandlow JI. Testicular pain following vasectomy: a review of postvasectomy pain syndrome. *J Androl* 2003; 24: 293–8.
- 6 Valencic M, Re: Granitsiotis P, Kirk D. Chronic testicular pain: an overview. *Eur Urol* 2004;45:430-6. *Eur Urol* 2005; 47: 720.
- 7 McMahon A, Buckley J, Taylor A, Lloyd S, Deane R, *et al.* Chronic testicular pain following vasectomy. *Br J Urol* 1992; 69: 188–91.
- 8 Manikandan R, Srirangam SJ, Pearson E, Collins GN. Early and late morbidity after vasectomy: a comparison of chronic scrotal pain at 1 and 10 years. *BJU Int* 2004; 93: 571–4.

- 9 Leslie TA, Illing RO, Cranston DW, Guillebaud J. The incidence of chronic scrotal pain after vasectomy: a prospective audit. *BJU Int* 2007; 100: 1330–3.
- 10 Sandlow JI, Winfield HN, Goldstein M. Surgery of the scrotum and seminal vesicles. In: Wein AJ, Kavoussi LR, Novick AC, Partin AW, editors. *Campbell-Walsh Urology*. 9th ed. Philadelphia: WB Saunders; 2006. p. 1103–9.
- 11 Scherger JE, Ellis AR. Post-Vasectomy Pain Syndrome: Common But Hidden; 2012. p. 1–8. Available from: <http://www.vasectomy-information.com/moreinfo/ppvs.htm>. [Last accessed on 2015 Oct 25].
- 12 Tandon S, Sabanegh E. Chronic pain after vasectomy: a diagnostic and treatment dilemma. *BJU Int* 2008; 102: 166–9.
- 13 Sabanegh ES Jr., Thomas A Jr. Microsurgery in male infertility. In: Lipshultz L, Howards S, Niederberger C, editors. *Infertility in the Male*. 4th ed. Cambridge: Cambridge University Press; 2008.
- 14 Chen TF, Ball RY. Epididymectomy for post-vasectomy pain: histological review. *Br J Urol* 1991; 68: 407–13.
- 15 Linnet L, Hjort T. Sperm agglutinins in seminal plasma and serum after vasectomy: correlation between immunological and clinical findings. *Clin Exp Immunol* 1977; 30: 413–20.
- 16 Linnet L, Hjort T, Fogh-Anderson P. Association between failure to impregnate after vasovasostomy and sperm agglutinins in semen. *Lancet* 1981; 1: 117–9.
- 17 Alexander NJ. Vasectomy: long-term effects in the rhesus monkey. *J Reprod Fertil* 1972; 31: 399–406.
- 18 Nangia AK, Myles JL, Thomas AJ Jr. Vasectomy reversal for the post-vasectomy pain syndrome: a clinical and histological evaluation. *J Urol* 2000; 164:1939–42.
- 19 Levine L. Chronic orchialgia: evaluation and discussion of treatment options. *Ther Adv Urol* 2010; 2: 209–14.
- 20 Davis BE, Noble MJ, Weigel JW, Foret JD, Mebust WK. Analysis and management of chronic testicular pain. *J Urol* 1990; 143: 936–9.
- 21 Sinclair AM, Miller B, Lee LK. Chronic orchialgia: consider gabapentin or nortriptyline before considering surgery. *Int J Urol* 2007; 14: 622–5.
- 22 Dworkin RH, O'Connor AB, Audette J, Baron R, Gourlay GK, et al. Recommendations for the pharmacological management of neuropathic pain: an overview and literature update. *Mayo Clin Proc* 2010; 85: S3–14.
- 23 Max MB, Lynch SA, Muir J, Shoaf SE, Smoller B, et al. Effects of desipramine, amitriptyline, and fluoxetine on pain in diabetic neuropathy. *N Engl J Med* 1992; 326: 1250–6.
- 24 Jackson KC, St. Onge EL. Antidepressant pharmacotherapy: considerations for the pain clinician. *Pain Pract* 2003; 3: 135–43.
- 25 Gallagher RM. Management of neuropathic pain: translating mechanistic advances and evidence-based research into clinical practice. *Clin J Pain* 2006; 22: S2–8.
- 26 Sansone RA, Sansone LA. Pain, pain, go away: antidepressants and pain management. *Psychiatry (Edgmont)* 2008; 5: 16–9.
- 27 Backonja M, Beydoun A, Edwards KR, Schwartz SL, Fonseca V, et al. Gabapentin for the symptomatic treatment of painful neuropathy in patients with diabetes mellitus: a randomized controlled trial. *JAMA* 1998; 280: 1831–6.
- 28 Rowbotham M, Harden N, Stacey B, Bernstein P, Magnus-Miller L. Gabapentin for the treatment of postherpetic neuralgia: a randomized controlled trial. *JAMA* 1998; 280: 1837–42.
- 29 Rice AS, Maton S; Postherpetic Neuralgia Study Group. Gabapentin in postherpetic neuralgia: a randomised, double blind, placebo controlled study. *Pain* 2001; 94: 215–24.
- 30 Misra S, Ward S, Coker C. Pulsed radiofrequency for chronic testicular pain – A preliminary report. *Pain Med* 2009; 10: 673–8.
- 31 Terkawi AS, Romdhane K. Ultrasound-guided pulsed radiofrequency ablation of the genital branch of the genitofemoral nerve for treatment of intractable orchialgia. *Saudi J Anaesth* 2014; 8: 294–8.
- 32 Levine LA. Microsurgical denervation of the spermatic cord. *J Sex Med* 2008; 5: 526–9.
- 33 Strom KH, Levine LA. Microsurgical denervation of the spermatic cord for chronic orchialgia: long-term results from a single center. *J Urol* 2008; 180: 949–53.
- 34 Ahmed I, Rasheed S, White C, Shaikh NA. The incidence of post-vasectomy testicular pain and the role of nerve stripping (denervation) of the spermatic cord in its management. *Br J Urol* 1997; 79: 269–70.
- 35 Heidenreich A, Olbert P, Engelmann UH. Management of chronic testalgia by microsurgical testicular denervation. *Eur Urol* 2002; 41: 392–7.
- 36 Larsen SM, Benson JS, Levine LA. Microdenervation of the spermatic cord for chronic scrotal content pain: single institution review analyzing success rate after prior attempts at surgical correction. *J Urol* 2013; 189: 554–8.
- 37 Benson JS, Abern MR, Larsen S, Levine LA. Does a positive response to spermatic cord block predict response to microdenervation of the spermatic cord for chronic scrotal content pain? *J Sex Med* 2013; 10: 876–82.
- 38 Strebel RT, Leippold T, Luginbuehl T, Muentener M, Praz V, et al. Chronic scrotal pain syndrome: management among urologists in Switzerland. *Eur Urol* 2005; 47: 812–6.
- 39 Kavoussi PK, Costabile RA. Orchialgia and the chronic pelvic pain syndrome. *World J Urol* 2013; 31: 773–8.
- 40 Granitsiotis P, Kirk D. Chronic testicular pain: an overview. *Eur Urol* 2004; 45: 430–6.
- 41 Sweeney CA, Oades GM, Fraser M, Palmer M. Does surgery have a role in management of chronic intrascrotal pain? *Urology* 2008; 71: 1099–102.
- 42 Callearly JG, Masood J, Hill JT. Chronic epididymitis: is epididymectomy a valid surgical treatment? *Int J Androl* 2009; 32: 468–72.
- 43 West AF, Leung HY, Powell PH. Epididymectomy is an effective treatment for scrotal pain after vasectomy. *BJU Int* 2000; 85: 1097–9.
- 44 Lee JY, Cho KS, Lee SH, Cho HJ, Cho JM, et al. A comparison of epididymectomy with vasectomy reversal for the surgical treatment of postvasectomy pain syndrome. *Int Urol Nephrol* 2014; 46: 531–7.
- 45 Chung JH, Moon HS, Choi HY, Jeong TY, Ha US, et al. Inhibition of adhesion and fibrosis improves the outcome of epididymectomy as a treatment for chronic epididymitis: a multicenter, randomized controlled, single-blind study. *J Urol* 2013; 189: 1730–4.
- 46 Myers SA, Mershon CE, Fuchs EF. Vasectomy reversal for treatment of the post-vasectomy pain syndrome. *J Urol* 1997; 157: 518–20.
- 47 Shapiro EI, Silber SJ. Open-ended vasectomy, sperm granuloma, and postvasectomy orchialgia. *Fertil Steril* 1979; 32: 546–50.
- 48 Polackwich AS, Tadros NN, Ostrowski KA, Kent J, Conlin MJ, et al. Vasectomy reversal for postvasectomy pain syndrome: a study and literature review. *Urology* 2015; 86: 269–72.
- 49 Lee JY, Chang JS, Lee SH, Ham WS, Cho HJ, et al. Efficacy of vasectomy reversal according to patency for the surgical treatment of postvasectomy pain syndrome. *Int J Impot Res* 2012; 24: 202–5.
- 50 Horovitz D, Tjong V, Domes T, Lo K, Grober ED, et al. Vasectomy reversal provides long-term pain relief for men with the post-vasectomy pain syndrome. *J Urol* 2012; 187: 613–7.
- 51 Devine CJ, Schellhammer PF. The use of microsurgical denervation of the spermatic cord for orchialgia. *Trans Am Assoc Genitourin Surg* 1978; 70: 149–51.
- 52 Choa RG, Swami KS. Testicular denervation. A new surgical procedure for intractable testicular pain. *Br J Urol* 1992; 70: 417–9.
- 53 Levine LA, Matkov TG, Lubenow TR. Microsurgical denervation of the spermatic cord: a surgical alternative in the treatment of chronic orchialgia. *J Urol* 1996; 155: 1005–7.
- 54 Levine LA, Matkov TG. Microsurgical denervation of the spermatic cord as primary surgical treatment of chronic orchialgia. *J Urol* 2001; 165: 1927–9.
- 55 Oliveira RG, Camara C, Alves Jde M, Coelho RF, Lucon AM, et al. Microsurgical testicular denervation for the treatment of chronic testicular pain: initial results. *Clinics (Sao Paulo)* 2009; 64: 393–6.
- 56 Cadeddu JA, Bishoff JT, Chan DY, Moore RG, Kavoussi LR, et al. Laparoscopic testicular denervation for chronic denervation. *J Urol* 1999; 162: 733–6.
- 57 Ducic I, Dellon AL. Testicular pain after inguinal hernia repair: an approach to resection of the genital branch of the genitofemoral nerve. *J Am Coll Surg* 2004; 198: 181–4.
- 58 Yamamoto M, Katsuno S, Miyake K. Management of chronic orchialgia of unknown etiology. *Int J Urol* 1995; 2: 47–9.
- 59 Levine LA, Hoeh MP. Evaluation and management of chronic scrotal content pain. *Curr Urol Rep* 2015; 16: 1–8.

SUPPLEMENTARY APPENDIX

1. MICRODENERVATION OF THE SPERMATIC CORD (MDSC) TECHNIQUE

We typically perform the procedure in an outpatient setting under general anesthesia with the aid of an operating microscope at 4–8 × power. The patient is placed in a supine position and following skin preparation, an oblique 3–4 cm inguinal incision is centered over the external inguinal ring. The spermatic cord is then isolated circumferentially and the ilioinguinal nerve is identified. The ilioinguinal nerve typically runs along the lateral surface of the cord. A 2–3 cm segment of the nerve is excised and the cut ends are ligated. Subsequently, the nerve is buried under the external inguinal ring to decrease the risk of neuroma formation. Fibers of the genital branch of the genitofemoral nerve are reported to run along the floor of the inguinal canal. Cautery is used to divide those rarely visible fibers. The spermatic cord is then elevated and a Penrose drain (5/8 inch) is placed underneath the cord.

The operating microscope is brought to the field and the anterior spermatic cord fascia is incised to expose the cord contents. A 20 MHz Microvascular Doppler System ultrasound (Vascular Technology, Inc., [VTI] Nashua, NH, USA) is used to identify the testicular, cremasteric and deferential arteries. The arteries are secured with micro-vessel loops. All identifiable lymphatics are spared to decrease the risk of hydrocele formation. The internal spermatic veins are subsequently divided then ligated. The cremasteric musculature and spermatic cord fascia are divided using electrocautery (**Figure 2**).

Prior to closure, the micro-Doppler is used to check for pulsatile flow within the preserved arteries. Topical papaverine is applied to the vessel surface to encourage vasodilation if poor flow is noted. The cord is then returned to its original position and 10 cc of 0.25 bupivacaine without epinephrine is injected around the wound. The incision is closed in layers.

2. EPIDIDYMECTOMY TECHNIQUE

The surgical procedure is typically performed in an outpatient setting under local or general anesthesia. We utilize an anterior ipsilateral or median raphe scrotal incision to deliver the testicle. The tunica vaginalis is incised to allow access to the vas deferens and epididymis. The testicular end of the vasectomy and the convoluted vas is identified. The entire vas deferens from the severed vasectomy site back through the convoluted vas and epididymis is excised using blunt and sharp dissection to dissect the vas from the spermatic cord and testis. The epididymal arteries and testicular arteries are typically located at the middle and distal third of the epididymis. Care should be taken to preserve the vessels to the testis. A spermatic cord block is performed using 10 cc of 0.25% bupivacaine followed by electrocautery to achieve

hemostasis prior to closing the tunica vaginalis defect and the skin with absorbable sutures. We typically do not leave a drain unless there is persistent oozing of blood.

3. VASECTOMY REVERSAL TECHNIQUE

The surgical procedure is typically performed in an outpatient setting under general anesthesia. The incision may be through the median raphe, traverse scrotal or vertical incision on the anterior scrotal wall. We typically prefer a lateral vertical incision for unilateral reversal. The vas deferens is identified, both proximally and distally to the vasectomy site. Care is taken to preserve the periadventitial sheath of the vas deferens to ensure its blood supply remains intact. A 90° transection of healthy vas is performed at both ends, using slotted nerve-holding clamp (Accurate Surgical and Scientific Instruments Corp., Westbury, NY, USA). The obstructed segments along with any sperm granuloma and or sutures/clips are excised. Fluid from the testicular side of the vas is then examined microscopically for spermatozoa. The distal side of the vas is then cannulated with a 24-gauge angiocatheter and 10 cc of saline is injected through to confirm distal patency.

We utilize a microspike approximator (Accurate Surgical and Scientific Instruments Corp., Westbury, NY, USA) to stabilize both ends of the vas during reanastomosis. We start by placing full thickness 9-0 nylon double-armed sutures (Ethicon Sharpoint Nylon Black, Somerville, NJ, USA) at the 12, 3, 6 and 9 o' clock positions beginning within the lumen, through the muscularis and exiting the adventitia. The mucosal lumen may be dilated with a micro-vessel dilator to ease suture placement. Interrupted 9-0 nylon sero-muscular sutures are then placed between the full thickness sutures for a modified two-layer technique. The incision is closed in layers and 10 cc of 0.25% bupivacaine without epinephrine is injected around the wound.

4. ORCHIECTOMY TECHNIQUE

We prefer the inguinal approach when performing an orchiectomy. A 4–5 cm sub-inguinal incision is made, the spermatic cord is isolated and secured with a Penrose drain. The ilioinguinal nerve is sharply dissected off the spermatic cord and divided. The cord is dissected down to the level of the pubic tubercle. The testicle is delivered through the wound and the gubernaculum is divided with cautery while ensuring that button-holing of the scrotal skin does not occur. Suture ligation of the gubernacular attachments may be necessary.

The spermatic cord is isolated up to the internal inguinal ring by opening the external oblique fascia. The cord is separated into 2–3 packets which are ligated with 2-0 silk ties and divided. We typically isolate and tie the vas deferens separately from the cord. Meticulous hemostasis is achieved using electrocautery and the external oblique fascia is reapproximated using 3-0 dissolvable sutures followed by 4-0 monocril for the skin.