

HHS Public Access

Author manuscript *Histopathology*. Author manuscript; available in PMC 2016 November 01.

Published in final edited form as:

Histopathology. 2015 November ; 67(5): 719–729. doi:10.1111/his.12712.

MED12 somatic mutations in fibroadenomas and phyllodes tumors of the breast

Salvatore Piscuoglio¹, Melissa Murray¹, Nicola Fusco^{1,2}, Caterina Marchiò^{1,3}, Florence L Loo¹, Luciano G Martelotto¹, Anne M Schultheis¹, Muzaffar Akram¹, Britta Weigelt¹, Edi Brogi¹, and Jorge S Reis-Filho¹

¹Department of Pathology, Memorial Sloan Kettering Cancer Center, New York, NY, USA

²School of Pathology, University of Milan, Milan, Italy

³Department of Medical Sciences, University of Turin, Turin, Italy

Abstract

Aims—Somatic mutations in exon 2 of the *MED12* gene have been identified in 60% of breast fibroadenomas (FAs). The aim of this study was to define whether phyllodes tumors (PTs) would harbor *MED12* somatic mutations in a way akin to FAs.

Methods and results—A collection of 73 fibroepithelial tumors (including 26 FAs, 25 benign PTs, 9 borderline PTs and 13 malignant PTs) from 64 patients was retrieved from the authors' institution. Sections from FFPE blocks were microdissected to ensure an enrichment in neoplastic stromal elements of >70%. DNA samples extracted from tumor and matched normal tissues were subjected to Sanger sequencing of exon 2 of the *MED12* gene. *MED12* exon 2 somatic mutations, including 28 somatic single nucleotide variants and 19 insertions and deletions, were found in 65%, 88%, 78% and 8% of FAs, benign PTs, borderline PTs and malignant PTs, respectively. Malignant PTs significantly less frequently harbored *MED12* exon 2 somatic mutations than FAs, benign and borderline PTs.

Conclusions—Although *MED12* exon 2 somatic mutations likely constitute the driver genetic event of most FAs, benign and borderline PTs, our results suggest that the majority of malignant PTs may be driven by other genetic/epigenetic alterations.

Keywords

fibroepithelial tumors; breast; MED12; sequencing; somatic mutations

Introduction

Fibroadenomas (FAs) and phyllodes tumors (PTs) are fibroepithelial tumors of the breast composed of biphasic proliferations of both epithelial and stromal elements.¹ FAs are benign

Conflict of interest: The authors have no conflicts of interest to declare

Correspondence to: Jorge S. Reis-Filho, MD PhD FRCPath, Department of Pathology, Memorial Sloan Kettering Cancer Center, 1275 York Avenue, New York, 10065 NY, USA. Phone: +1 212-639-8054; Fax: +1-212-639-2502; reisfilj@mskcc.org; Edi Brogi, MD PhD, Department of Pathology, Memorial Sloan Kettering Cancer Center, 1275 York Avenue, New York, 10065 NY, USA. Phone: +1 646-888-5486; Fax: +1 212 717-3203; brogie@mskcc.org.

and constitute the most frequent type of fibroepithelial tumors,^{2,3} being characterized by an admixture of epithelial and stromal components that can be arranged in two growth patterns: pericanalicular, characterized by a circumferential stromal proliferation around ductal structures, and intracanalicular, where the proliferating stromal cells compress the ductal structures into clefts.¹ PTs are rarer than FAs, accounting for approximately 2.5% of all fibroepithelial tumors of the breast. Although in the majority of cases PTs develop *de novo* from intralobular or periductal stroma of the breast, there are reports of progression from FAs to PTs and of examples of FAs found in the proximity of PTs.^{1,4} Histologically, PTs have a cellular stroma and display an intracanalicular growth pattern, which is often more exuberant than that found in FAs and results in leaf-like projections protruding into the dilated luminal spaces of ductal structures.¹ PTs are classified as benign, borderline or malignant based on specific histologic criteria,¹ however these form a continuum, and grading these lesions is often challenging.⁵

The Mediator Complex Subunit 12 (*MED12*) gene (Xq13.1) encodes a member of the Multiprotein mediator complex. MED12 plays role in the regulation of transcription of all RNA polymerase II-dependent genes.⁶ The kinase/CDK8 module formed by MED12 together with CDK8/CDK19, Cyclin C, and MED13 is often associated with transcriptional repression and functions as a stimulus-specific positive coregulator within the p53 transcriptional program.⁷ Recent studies have demonstrated that up to 60% of FAs, 80% of benign and borderline PTs, and 40% of malignant PTs harbor somatic mutations in the exon 2 of the *MED12* gene.^{8,9} Transcriptomic analysis of FAs provided additional evidence to support the contention that *MED12 exon* 2 somatic mutations likely constitute driver genetic alterations in FAs.⁸ In addition, *MED12* somatic mutations have been reported in several tumor types, including hormone-associated lesions, such as uterine leiomyomas, uterine leiomyosarcomas, pelvic/retroperitoneal smooth muscle tumors, prostate cancer and adrenocortical cancer.¹⁰⁻¹⁴

Given the histologic similarities between FAs and PTs, and the evidence to suggest that at least a subset of PTs may originate from FAs,^{1,4} we sought to define whether PTs would harbor mutations affecting exon 2 of the *MED12* gene in a way akin to FAs. Furthermore, as a hypothesis generating aim, we characterized the repertoire of *MED12* exon 2 mutations in distinct fibroepithelial tumors from patients with multiple lesions to define their potential clonal relatedness.

Materials and Methods

Cases

The files of the Department of Pathology of Memorial Sloan Kettering Cancer Center (MSKCC) were searched for FAs and PTs diagnosed and surgically removed at our Institution between January 1996 and October 2014. The diagnostic slides and tissue blocks of 26 FAs, 25 benign PTs, 9 borderline PTs and 13 malignant PTs from 64 female patients were retrieved. Samples were anonymized prior to analysis, and the study was approved by the MSKCC Institutional Review Board. All cases were independently reviewed by three pathologists (MM, FLL and EB), and classified and graded according to the latest World

Health Organization classification (WHO) criteria, $^{\rm 1}$ which are detailed in the Supplementary Methods.

Microdissection and DNA extraction

Representative 8µm-thick sections from formalin-fixed paraffin-embedded histologic blocks of FAs and PTs were subjected to microdissection of tumor and matched normal tissue with a sterile needle under a stereomicroscope as previously described.^{15,16} Tumor areas were microdissected to enrich for neoplastic cells from the stromal elements (>70%) of the FAs and PTs analyzed. DNA was extracted using the DNeasy Blood and Tissue Kit (Qiagen) according to manufacturer's guidelines.

PCR amplification and Sanger sequencing

The entire *MED12* exon 2 was amplified from 10ng of genomic DNA using the AmpliTaq 360 master mix (Life Technologies) as previously described.¹⁶ For this, a primer pair that amplifies a 373bp fragment encompassing exon 2 of the *MED12* gene was employed (5'-TGTTCTACACGGAACCCTCCTC-3' (forward) and 5'-

CTGGGCAAATGCCAATGAGAT-3' (reverse)) as described by Lim *et al.*⁸ (Supplementary Figure 1). Sequencing reactions were performed on an ABI3730 capillary sequencer using the ABI BigDye Terminator chemistry (v3.1, Life Technologies) according to manufacturer's instructions. To confirm that the *MED12* mutations identified in FAs and PTs were somatic events, matched normal DNA was sequenced for all cases included in this study. Sequences of the forward and reverse strands were analyzed using MacVector software (MacVector Inc).¹⁶ All analyses were performed in duplicate. Insertions and deletion were manually annotated. Mutation function prediction was performed as previously described¹⁷ (Supplementary Methods).

Statistical analysis

The Chi-square test (χ^2 test) and the Fisher's exact test were employed for the comparison of non-parametric variables. All statistical analyses were carried out using IBM SPSS Statistics v.20 (IBM). Two-tailed *P* values <0.05 were considered significant.

Results

Seventy-three tumors from 64 female patients were subjected to Sanger sequencing analysis for the presence of *MED12* exon 2 somatic mutations. According to the WHO criteria,¹ 26 tumors were classified as FAs (36%), 25 benign PTs (34%), 9 borderline PTs (12%) and 13 malignant PTs (18%; Figure 1, Table 1 and Supplementary Tables 1 and 2).

High frequency of *MED12* somatic mutations in FAs, benign and borderline PTs but not in malignant PTs

MED12 exon 2 somatic mutations were found in 65% of FAs (17/26), 88% of benign PTs (22/25), 78% (7/9) of borderline PTs and 8% (1/13) of malignant PTs. Six distinct somatic single nucleotide variants and nineteen distinct insertions and deletions affecting *MED12* were identified in 28 and 19 cases, respectively (Figures 2 and 3, Table 1, Supplementary Table 1). All single nucleotide variants and insertions and deletions were predicted to be

pathogenic by multiple mutation effect predictors (Supplementary Table 1). No nonsense single nucleotide variants were found. No associations between the presence of *MED12* mutations and age of the patient or tumor size were observed (Student's *t*-test, *P*>0.1, Table 2).

The prevalence of *MED12* exon 2 somatic mutations in FAs (Table 1, Figure 3, Supplementary Table 1) was similar to that recently described by Lim *et al.*⁸ In FAs, *MED12* exon 2 mutations were found to be similarly frequent in intracanalicular-type (8/8, 100%) and mixed-type FAs (3/3, 100%), but were significantly less prevalent in pericanalicular-type FAs (6/15, 40%) than in intracanalicular-type FAs or the group of intracanalicular-type or mixed-type FAs (Table 3). Of the 17 *MED12*-mutant FAs, 9 (53%) harbored hotspot point mutations in codon 44 (3 p.G44D, 2 p.G44V, 2 p.G44S, 1 p.G44R and 1 p.G44C). Eight (47%) *MED12*-mutant FAs displayed insertions or deletions, of which 2 were frameshift and 6 were in-frame (Figure 3, Table 1, Supplementary Table 1).

Twenty-two (88%) benign PTs and 7 (78%) borderline PTs harbored *MED12* exon 2 somatic mutations. Of the 22 *MED12*-mutant benign PTs, 13 (59%) displayed hotspot point mutations in codon 44 (7 p.G44S, 3 p.G44D, 2 p.G44V and 1 p.G44C), 9 (41%) had inframe insertions or deletions (Table 1, Figure 3, Supplementary Table 1). In the 7 *MED12*-mutant borderline PTs, point mutations in codon 44 (1 p.G44D, 1 p.G44S, 2 p.G44V and 1 p.G44A) were found in 5 cases (71%) and in-frame insertions or deletions were found in 2 cases (29%) (Table 1, Figure 3, Supplementary Table 1). By contrast, only 1 of the 13 malignant PTs analyzed (8%) was found to harbor a single nucleotide variant affecting codon 44 (p.G44D), which was considered as likely pathogenic by mutation function predictors.

Although a similarly high prevalence of $MED12 \exp 2$ mutations was found in FAs, benign and borderline PTs (P>0.1, Fisher's exact test), malignant PTs were found to display MED12exon 2 somatic mutations significantly less frequently than FAs, benign or borderline PTs (P<0.001, Fisher's exact test, Figure 4). These results suggest that whilst the majority of FAs, benign PTs and borderline PTs harbored $MED12 \exp 2$ mutations, only a minority of malignant PTs display these mutations.

MED12 mutational status in different tumors affecting the same patients

Four of the 64 women part of the study had multiple mammary fibroepithelial lesions (Table 1, Supplementary Table 1). We therefore compared the *MED12* mutational status in multiple FAs and/or PTs from the same patient to define whether the lesions would be clonally related. In patient 04, the FAs displayed distinct *MED12* exon 2 somatic mutations (p.G44V, p.G44D and p.G44C), the benign PT displayed a p.G44V mutation and the malignant PT harbored a p.G44D mutation. Interestingly, the malignant PT and one of the intracanalicular FAs harbored the p.G44D *MED12* mutation, whereas the benign PT and another intracanalicular FA displayed the p.G44V *MED12* mutation. In patient 09, two p.G44S and two p.G44D were found in the 4 benign PTs in the right breast, demonstrating that some of the PTs were likely not clonally related. Patients 53 and 56 presented with bilateral FAs; in patient 53, a p.G44S mutation was found in the FA of the right breast, whereas the left breast FA harbored a p.N47_E55del in-frame deletion. In patient 56, the left breast FA harbored a

p.N40_V51del in-frame deletion, whereas the right breast FA was *MED12* wild-type (Table 1, Supplementary Table 1). Taken together, these results demonstrate that fibroepithelial lesions arising in patients with multiple FAs and/or PTs do not necessarily harbor identical *MED12* somatic mutations, even when the lesions are ipsilateral, suggesting that some of these lesions likely originated independently. Furthermore, the presence of a p.G44D in a FA and in a malignant PT affecting the same breast of patient 4 may be interpreted as supportive of a clonal relationship between these two lesions and raises the possibility that in this case the FA may have constituted the substrate for the development of the malignant PT.

Discussion

Somatic mutations in *MED12* exon 2 have been recently reported in benign indolent types of stromal tumors, including the majority of leiomyomas,¹⁸⁻²³ FAs⁸ and benign and borderline PTs⁹, and in a subset of malignant PTs.⁹ In FAs, which are biphasic tumors with epithelial components, these mutations have been found to be restricted to the stromal elements.⁸ Here we provide an independent validation of the results reported by Lim *et al.*⁸ and Cani *et al.*⁹ as we have also identified *MED12* exon 2 mutations in 65%, 88% and 78% of FAs, benign and borderline PTs, respectively. In contrast to the high prevalence of *MED12* somatic mutations found in FAs, benign and borderline PTs, *MED12* exon 2 somatic mutations were found to be significantly less frequent in malignant PTs, being found in only in 8% (1/13) of cases. These observations are consistent with those reported by Cani *et al.*,⁹ who observed *MED12* somatic mutations in 40% (2/5) of malignant PTs, but in 80% of benign (4/5) and borderline (4/5) PTs.

There is burgeoning evidence to demonstrate that *MED12* exon 2 mutations likely constitute genomic drivers of FAs.⁸ The first 100 amino acids of *MED12*, which include its entire exon 2, have been shown to be essential for the interaction of MED12 with Cyclin C, and somatic mutations in *MED12* exon 2 have been reported to be tumorigenic, decreasing the interaction between MED12 and Cyclin C-CDK8/CDK19 and resulting in loss of Mediator-associated CDK activity²⁴ and in RAD51B overexpression.²⁵ These mutations have also been shown to impact on estrogen signaling. Not only does the Mediator complex interact with estrogen receptors a and β ,²⁶ but also *MED12* exon 2-mutated FAs have been shown to display dysregulated estrogen signaling.⁸ Given that breast and uterine stromal cells and uterine smooth muscle cells are estrogen responsive, it is plausible that the high frequency of *MED12* exon 2 somatic mutations in these tumors and their relative rarity in stromal tumors originating in other non-estrogen responsive anatomical sites stems from the impact of *MED12* mutations on estrogen signaling.⁸

MED12 somatic mutations appear to be less frequent in malignant than in benign tumors.^{13,20,27-29} We have observed that *MED12* exon 2 somatic mutations were significantly more frequently found in FAs, benign and borderline PTs than in malignant PTs. Consistent with these observations, leiomyosarcomas have also been shown to harbor *MED12* mutations at significantly lower frequencies than leiomyomas.^{29,30} These observations may be reflective of the fact that although some leiomyosarcomas and malignant PTs may originate from leiomyomas and FAs/benign PTs, respectively, which are estrogen dependent lesions, others may originate *de novo* through an estrogen independent

pathway. Consistent with this notion, the expression both ER β (in the stromal component) and ER α (in the epithelial component) of fibroepithelial lesions of the breast has been reported to be inversely correlated with their degree of aggressiveness.^{31,32} On the other hand, 60% of the malignant PTs analyzed by Cani *et al.* lacked *MED12* somatic mutations,⁹ and these cases harbored *TERT* gene amplification. Further studies are required to define fully the mechanistic interactions between *MED12* exon 2 mutations and estrogen signaling in *MED12* mutant lesions and the alternative driver genetic alterations in *MED12* wild-type malignant PTs.

The genotyping of multiple fibroepithelial lesions occurring in 4 patients constitutes a unique and intriguing aspect of our study. The identification of ipsilateral fibroepithelial lesions harboring distinct *MED12* mutations is consistent with the notion that multiple coexisting ipsilateral fibroepithelial tumors can arise independently. The analysis of multiple ipsilateral FAs, benign and malignant PTs also revealed that in one case, identical *MED12* mutations were found in a FA and in a malignant PT in the same breast, an observation that is consistent with a clonal relationship between the two lesions and highlights the possibility that, in this case, the FA may have constituted the substrate for the development of the malignant PT.

This study has several limitations. First, the sample size is small, in particular, the cohort of borderline PTs comprises only 9 tumors; despite the small sample size, we have documented a significantly lower prevalence of *MED12* exon 2 mutations in malignant PTs than in FAs and benign and borderline PTs. This observation, however, should be considered as hypothesis-generating and warrants the analysis of independent cohorts of malignant PTs. Second, we have deliberately focused on somatic mutations affecting exon 2 of the *MED12* gene. Although previous findings demonstrate that the vast majority of *MED12* somatic mutations in FAs affect exon 2, we cannot rule out the possibility of somatic mutations affecting other coding sequences of the *MED12* gene may be present in breast fibroepithelial lesions. Finally, we employed Sanger sequencing for the detection of *MED12* somatic mutations; given that all lesions included in this study were microdissected and considering the sensitivity of Sanger sequencing, subclonal *MED12* mutations present in <20% of the clones would not be accurately detected. It should be noted, however, that given the evidence that *MED12* somatic mutations are early driver events in fibroepithelial lesions, these mutations would likely be present in the modal populations of *MED12* mutant FAs and PTs.

In conclusion, our study demonstrates that somatic mutations in *MED12* exon 2 likely constitute driver genetic events of not only FAs but also of benign and borderline PTs. *MED12* exon 2 somatic mutations were found to be significantly less frequent in malignant PTs, indicating that genetic and/or epigenetic alterations other than *MED12* exon 2 mutations may constitute the driving genetic events in the pathogenesis of malignant PTs.

Supplementary Material

Refer to Web version on PubMed Central for supplementary material.

Acknowledgments

SP is funded by a Susan G Komen Postdoctoral Fellowship Grant (PDF14298348); CM is funded by the Italian Association of Cancer Research (AIRC, MFAG13310). AMS is funded by a stipend from the German Cancer Aid (Dr. Mildred Scheel Stiftung).

BW, EB and JSR-F conceived the study. MM and EB provided the samples. MM, FLL and EB performed the pathologic review. SP, NF, AMS, CM, LGM and MA carried out experiments and analyzed data. SP, BW and JSR-F wrote the first draft of the manuscript. All authors interpreted the data, and reviewed and approved the final version of the manuscript.

References

- 1. Lakhani, SR.; Ellis, IO.; Schnitt, SJ.; Tan, PH.; van de Vijver, MJ. Who classification of tumours of the breast. 4th. Lyon: IARC press; 2012.
- Demetrakopoulos NJ. Three-dimensional reconstruction of a human mammary fibroadenoma. Q Bull Northwest Univ Med Sch. 1958; 32:221–228. [PubMed: 13579145]
- Foster ME, Garrahan N, Williams S. Fibroadenoma of the breast: A clinical and pathological study. J R Coll Surg Edinb. 1988; 33:16–19. [PubMed: 3418570]
- Noguchi S, Yokouchi H, Aihara T, et al. Progression of fibroadenoma to phyllodes tumor demonstrated by clonal analysis. Cancer. 1995; 76:1779–1785. [PubMed: 8625047]
- 5. Cheng SP, Chang YC, Liu TP, Lee JJ, Tzen CY, Liu CL. Phyllodes tumor of the breast: The challenge persists. World J Surg. 2006; 30:1414–1421. [PubMed: 16865317]
- 6. Borggrefe T, Yue X. Interactions between subunits of the mediator complex with gene-specific transcription factors. Semin Cell Dev Biol. 2011; 22:759–768. [PubMed: 21839847]
- Donner AJ, Szostek S, Hoover JM, Espinosa JM. Cdk8 is a stimulus-specific positive coregulator of p53 target genes. Mol Cell. 2007; 27:121–133. [PubMed: 17612495]
- Lim WK, Ong CK, Tan J, et al. Exome sequencing identifies highly recurrent med12 somatic mutations in breast fibroadenoma. Nat Genet. 2014; 46:877–880. [PubMed: 25038752]
- Cani AK, Hovelson DH, McDaniel AS, et al. Next-gen sequencing exposes frequent med12 mutations and actionable therapeutic targets in phyllodes tumors. Mol Cancer Res. 2015 Epub ahead of print.
- Makinen N, Heinonen HR, Sjoberg J, Taipale J, Vahteristo P, Aaltonen LA. Mutation analysis of components of the mediator kinase module in med12 mutation-negative uterine leiomyomas. Br J Cancer. 2014; 110:2246–2249. [PubMed: 24642626]
- Bertsch E, Qiang W, Zhang Q, et al. Med12 and hmga2 mutations: Two independent genetic events in uterine leiomyoma and leiomyosarcoma. Mod Pathol. 2014; 27:1144–1153. [PubMed: 24390224]
- 12. Schwetye KE, Pfeifer JD, Duncavage EJ. Med12 exon 2 mutations in uterine and extrauterine smooth muscle tumors. Hum Pathol. 2014; 45:65–70. [PubMed: 24196187]
- 13. Barbieri CE, Baca SC, Lawrence MS, et al. Exome sequencing identifies recurrent spop, foxal and med12 mutations in prostate cancer. Nat Genet. 2012; 44:685–689. [PubMed: 22610119]
- Assie G, Letouze E, Fassnacht M, et al. Integrated genomic characterization of adrenocortical carcinoma. Nat Genet. 2014; 46:607–612. [PubMed: 24747642]
- Natrajan R, Wilkerson PM, Marchio C, et al. Characterization of the genomic features and expressed fusion genes in micropapillary carcinomas of the breast. J Pathol. 2014; 232:553–565. [PubMed: 24395524]
- Weinreb I, Piscuoglio S, Martelotto LG, et al. Hotspot activating prkd1 somatic mutations in polymorphous low-grade adenocarcinomas of the salivary glands. Nat Genet. 2014; 46:1166– 1169. [PubMed: 25240283]
- Martelotto LG, Ng C, De Filippo MR, et al. Benchmarking mutation effect prediction algorithms using functionally validated cancer-related missense mutations. Genome Biol. 2014; 15:484. [PubMed: 25348012]

- Makinen N, Mehine M, Tolvanen J, et al. Med12, the mediator complex subunit 12 gene, is mutated at high frequency in uterine leiomyomas. Science. 2011; 334:252–255. [PubMed: 21868628]
- Makinen N, Heinonen HR, Moore S, Tomlinson IP, van der Spuy ZM, Aaltonen LA. Med12 exon 2 mutations are common in uterine leiomyomas from south african patients. Oncotarget. 2011; 2:966–969. [PubMed: 22182697]
- Je EM, Kim MR, Min KO, Yoo NJ, Lee SH. Mutational analysis of med12 exon 2 in uterine leiomyoma and other common tumors. Int J Cancer. 2012; 131:E1044–1047. [PubMed: 22532225]
- Markowski DN, Huhle S, Nimzyk R, Stenman G, Loning T, Bullerdiek J. Med12 mutations occurring in benign and malignant mammalian smooth muscle tumors. Genes Chromosomes Cancer. 2013; 52:297–304. [PubMed: 23225304]
- 22. Matsubara A, Sekine S, Yoshida M, et al. Prevalence of med12 mutations in uterine and extrauterine smooth muscle tumours. Histopathology. 2013; 62:657–661. [PubMed: 23347103]
- McGuire MM, Yatsenko A, Hoffner L, Jones M, Surti U, Rajkovic A. Whole exome sequencing in a random sample of north american women with leiomyomas identifies med12 mutations in majority of uterine leiomyomas. PLoS One. 2012; 7:e33251. [PubMed: 22428002]
- Turunen M, Spaeth JM, Keskitalo S, et al. Uterine leiomyoma-linked med12 mutations disrupt mediator-associated cdk activity. Cell Rep. 2014; 7:654–660. [PubMed: 24746821]
- Kampjarvi K, Park MJ, Mehine M, et al. Mutations in exon 1 highlight the role of med12 in uterine leiomyomas. Hum Mutat. 2014; 35:1136–1141. [PubMed: 24980722]
- 26. Kang YK, Guermah M, Yuan CX, Roeder RG. The trap/mediator coactivator complex interacts directly with estrogen receptors alpha and beta through the trap220 subunit and directly enhances estrogen receptor function in vitro. Proc Natl Acad Sci U S A. 2002; 99:2642–2647. [PubMed: 11867769]
- 27. Assie G, Letouze E, Fassnacht M, et al. Integrated genomic characterization of adrenocortical carcinoma. Nat Genet. 2014; 46:607–612. [PubMed: 24747642]
- Cancer Genome Atlas Research N. Integrated genomic analyses of ovarian carcinoma. Nature. 2011; 474:609–615. [PubMed: 21720365]
- Kampjarvi K, Makinen N, Kilpivaara O, et al. Somatic med12 mutations in uterine leiomyosarcoma and colorectal cancer. Br J Cancer. 2012; 107:1761–1765. [PubMed: 23132392]
- 30. Ravegnini G, Marino-Enriquez A, Slater J, et al. Med12 mutations in leiomyosarcoma and extrauterine leiomyoma. Mod Pathol. 2013; 26:743–749. [PubMed: 23222489]
- Sapino A, Bosco M, Cassoni P, et al. Estrogen receptor-beta is expressed in stromal cells of fibroadenoma and phyllodes tumors of the breast. Mod Pathol. 2006; 19:599–606. [PubMed: 16554735]
- 32. Tse GM, Lee CS, Kung FY, et al. Hormonal receptors expression in epithelial cells of mammary phyllodes tumors correlates with pathologic grade of the tumor: A multicenter study of 143 cases. Am J Clin Pathol. 2002; 118:522–526. [PubMed: 12375638]

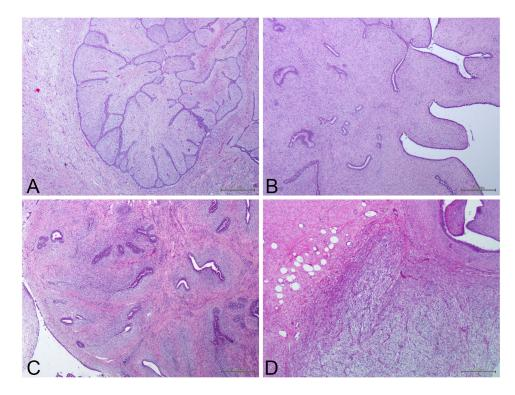

Figure 1. Representative micrographs of a fibroadenoma and phyllodes tumors of the breast included in this study

(A) Fibroadenoma. (B) Benign phyllodes tumors of the breast. (C) Borderline phyllodes tumors of the breast. (D) Malignant phyllodes tumors of the breast. Scale bar, 500μ M.

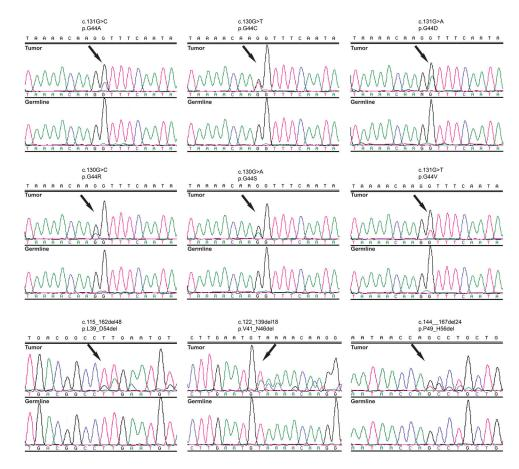

Figure 2. *MED12* exon 2 mutations identified by Sanger sequencing analysis in fibroepithelial tumors

Representative sequence electropherograms (tumor and matched germline) of the 6 single nucleotide variants, and of 3 of the 19 distinct insertions and deletions in exon 2 of *MED12* identified by Sanger sequencing in our cohort of 73 fibroepithelial tumors.





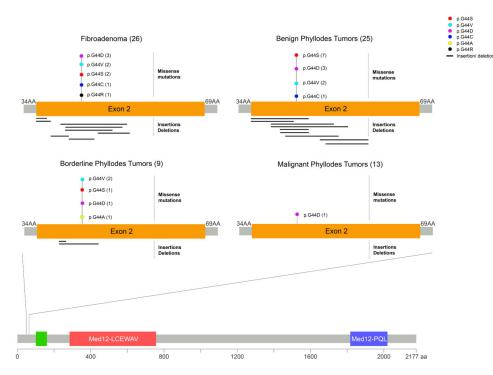

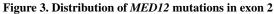

Domain structure of the MED12 protein, and a close-up view of the amino acid residues in *MED12* exon 2 affected by alterations in the fibroadenomas and phyllodes tumors analyzed in this study. The frequency of each alteration is denoted in parentheses. AA, amino acid.

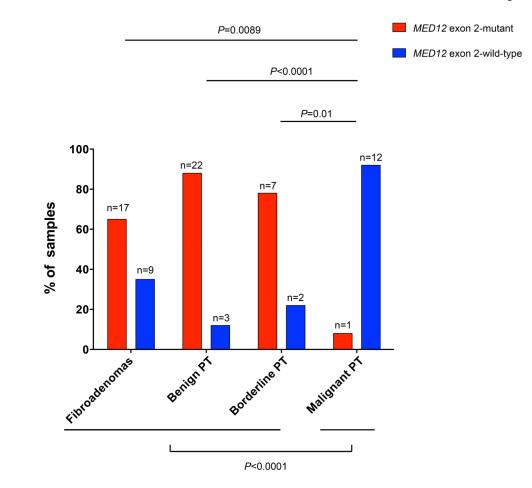

Figure 4. Frequencies of *MED12* exon 2 mutations in different fibroepithelial tumors of the breast

The percentages of cases with and without *MED12* exon 2 somatic mutations are depicted. The *MED12* exon 2 mutational frequencies in fibroadenomas, benign, borderline and malignant phyllodes tumors of the breast were compared using Fisher's exact tests. PT, phyllodes tumor.

Table 1

patients
emale
64 f
from (
breast
of the
tumors o
lial
heli
ibroepit
n 73 fib
E.
ed
lentifi
ons id
2 mutati
exon 2
MED12

Protein change	wild-type	wild-type	wild-type	p.G44D	p.G44V	p.G44C	p.G44V	p.G44D	wild-type	p.G44D	wild-type	wild-type	p.G44S	p.G44S	p.G44D	p.G44D	wild-type	p.L39_N40fs	p.L39_N47del	p.G44A	p.V41_N46del	p.G44V	p.G44S	p.G44V	p.K42_V51del	p.G44S	p.G44S
cDNA change	wild-type	wild-type	wild-type	c.131G>A	c.131G>T	c.130G>T	c.131G>T	c.131G>A	wild-type	c.131G>A	wild-type	wild-type	c.130G>A	c.130G>A	c.131G>A	c.131G>A	wild-type	c.112_113insAC	c.115_141del27	c.131G>C	c.122_139del18	c.131G>T	c.130G>A	c.131G>T	c.123_152del30	c.130G>A	c.130G>A
Type of mutation	wild-type	wild-type	wild-type	SNV	SNV	SNV	SNV	SNV	wild-type	SNV	wild-type	wild-type	SNV	SNV	SNV	SNV	wild-type	Insertion (frameshift)	Deletion (in-frame)	SNV	Deletion (in-frame)	SNV	SNV	SNV	Deletion (in-frame)	SNV	SNV
Laterality	Left	Right	Right	Right	Right	Right	Right	Right	Left	Left	Right	Left	Left	Left	Left	Left	Right	Left	Right	Left	Left	Left	Right	Left	Left	Left	Left
Diagnosis	Malignant PT	Malignant PT	Borderline PT	Malignant PT	Benign PT	Fibroadenoma	Fibroadenoma	Fibroadenoma	Malignant PT	Borderline PT	Malignant PT	Malignant PT	Benign PT	Benign PT	Benign PT	Benign PT	Borderline PT	Borderline PT	Borderline PT	Borderline PT	Benign PT	Borderline PT	Borderline PT	Borderline PT	Benign PT	Benign PT	Benign PT
Ethnicity	Black	White	Unknown	White	White	White	White	White	White	Asian	White	Asian	White	White	White	White	Asian	Black	White	Black	White	Asian	Asian	White	White	Unknown	White
Sample ID	MD-01	MD-02	MD-03	MD-04	MD-60a	MD-60b	MD-60c	MD-60d	MD-05 a	MD-06	MD-07	MD-08	MD-09 a	4 60-UM	MD-09 c	p 60-OM	MD-10	MD-11	MD-12	MD-13	MD-14	MD-15a	MD-16	MD-17	MD-18	MD-19	MD-20
Patient ID	Patient 01	Patient 02	Patient 03			Patient 04			Patient 05	Patient 06	Patient 07	Patient 08		Dationt 00	rauent 09		Patient 10	Patient 11	Patient 12	Patient 13	Patient 14	Patient 15	Patient 16	Patient 17	Patient 18	Patient 19	Patient 20

Author	
Manuscript	

Author Manuscript

Author Manuscript

Patient ID	Sample ID	Ethnicity	Diagnosis	Laterality	Type of mutation	cDNA change	Protein change
Patient 21	MD-21	White	Benign PT	Right	NNS	c.130G>A	p.G44S
Patient 22	MD-22	White	Benign PT	Right	NNS	c.131G>T	p.G44V
Patient 23	MD-23	Black	Benign PT	Left	Deletion (in-frame)	c.141_167del27	p.Q48_H56del
Patient 24	MD-24	White	Benign PT	Left	wild-type	wild-type	wild-type
Patient 25	MD-25	White	Benign PT	Left	Deletion (in-frame)	c.144167del24	p.P49_H56del
Patient 26	MD-26	White	Benign PT	Left	NNS	c.131G>A	p.G44D
Patient 27	MD-27	White	Benign PT	Right	NNS	c.130G>T	p.G44C
Patient 28	MD-28	White	Benign PT	Right	Deletion (in-frame)	c.100_129del30	p.D34_Q43del
Patient 29	MD-29	White	Benign PT	Left	wild-type	wild-type	wild-type
Patient 30	MD-30	White	Benign PT	Right	NNS	c.130G>A	p.G44S
Patient 31	MD-31	White	Benign PT	Right	NNS	c.130G>A	p.G44S
Patient 32	MD-32	Asian	Benign PT	Left	Deletion (in-frame)	c.114_149del36	p.L39_A50del
Patient 33	MD-33	White	Benign PT	Right	Deletion (in-frame)	c.121_138del18	p.V41_N46del
Patient 34	MD-34	White	Benign PT	Right	Deletion (in-frame)	c.100_138del39	p.D34_N46del
Patient 35	MD-35	Unknown	Benign PT	Right	Deletion (in-frame)	c.116_157del42	p.L39_S52del
Patient 36	MD-36	White	Benign PT	Right	wild-type	wild-type	wild-type
Patient 37	MD-37	White	Fibroadenoma	Left	Deletion (in-frame)	c.121_135del15	p. V41_F45del
Patient 38	MD-38	Unknown	Fibroadenoma	Right	Deletion (in-frame)	c.118_159del42	p.N40_G53del
Patient 39	MD-39	White	Fibroadenoma	Right	Deletion (frameshift)	c.100_112del13	p.D34_T37fs
Patient 40	MD-40	Unknown	Fibroadenoma	Left	wild-type	wild-type	wild-type
Patient 41	MD-41	White	Fibroadenoma	Right	SNV	c.130G>A	p.G44S
Patient 42	MD-42	White	Fibroadenoma	Right	Deletion (in-frame)	c.108_122del15	p.T37_V41del
Patient 43	MD-43	White	Fibroadenoma	Right	wild-type	wild-type	wild-type
Patient 44	MD-44	Black	Fibroadenoma	Left	Deletion (frameshift)	c.100_107del8	p.D34_L36fs
Patient 45	MD-45	White	Fibroadenoma	Right	wild-type	wild-type	wild-type
Patient 46	MD-46	Asian	Fibroadenoma	Right	SNV	c.131G>T	p.G44V
Patient 47	MD-47	Black	Fibroadenoma	Right	wild-type	wild-type	wild-type
Patient 48	MD-48	White	Fibroadenoma	Right	wild-type	wild-type	wild-type
Patient 49	MD-49	Unknown	Fibroadenoma	Right	wild-type	wild-type	wild-type

Author Manuscript

Author Manuscript

Author Manuscript

Patient 50MD-50UnknownFibroadenomaRightwild-typew	Patient ID	Sample ID	Ethnicity	Diagnosis	Laterality	Type of mutation	cDNA change	Protein change
MD-51WhiteFibroadenomaRightwild-typewild-typewild-typeMD-52WhiteFibroadenomaLeftDeletion (in-frame) $c.115162de148$ MD-53WhiteFibroadenomaLeftDeletion (in-frame) $c.133161de124$ MD-54WhiteFibroadenomaRightDeletion (in-frame) $c.133161de124$ MD-54WhiteFibroadenomaRightDeletion (in-frame) $c.13054$ MD-54WhiteFibroadenomaRightDeletion (in-frame) $c.13054$ MD-58WhiteFibroadenomaRightSNV $c.13054$ MD-50WhiteFibroadenomaRightDeletion (in-frame) $c.13054$ MD-57WhiteFibroadenomaRightDeletion (in-frame) $c.13054$ MD-50WhiteFibroadenomaRightDeletion (in-frame) $c.13152de136$ MD-51WhiteFibroadenomaRightDeletion (in-frame) $c.13152de136$ MD-51WhiteFibroadenomaRightDeletion (in-frame) $c.13152de136$ MD-51WhiteFibroadenomaRightDeletion (in-frame) $c.13152de136$ MD-51WhiteFibroadenomaRightDeletion (in-frame) $c.13152de136$ MD-61WhiteFibroadenomaRightDeletion (in-frame) $c.13152de136$ MD-62UhnownMalignant PTLeftDeletion (in-frame) $c.13152de136$ MD-63WhiteMalignant PTRightNid-t	Patient 50	MD-50	Unknown	Fibroadenoma	Right	wild-type	wild-type	wild-type
MD-52WhiteFibroadenomaLeftDeletion (in-frame) $c.115_{-}162del48$ MD-53WhiteFibroadenomaLeftDeletion (in-frame) $c.138_{-}161del24$ MD-54WhiteFibroadenomaRightDeletion (in-frame) $c.136_{-}5A_{-}$ MD-55WhiteFibroadenomaRightNSNV $c.130G_{-}A_{-}$ MD-56WhiteFibroadenomaRightNSNV $c.130G_{-}A_{-}$ MD-56WhiteFibroadenomaRightNSNV $c.130G_{-}A_{-}$ MD-56WhiteFibroadenomaRightNid-type $c.130G_{-}A_{-}$ MD-57WhiteFibroadenomaRightNid-type $c.131G_{-}A_{-}$ MD-50WhiteFibroadenomaRightNid-type $c.131G_{-}A_{-}$ MD-51WhiteFibroadenomaRightNid-type $c.131G_{-}A_{-}$ MD-51WhiteFibroadenomaRightNid-type $c.131G_{-}A_{-}$ MD-51WhiteMalignant PTRightNid-type $c.131G_{-}A_{-}$ MD-61WhiteMalignant PTRightNid-type $vid-type$ MD-63WhiteMalignant PTRightNid-type $vid-type$ MD-64WhiteMalignant PTRightNid-type $vid-type$ MD-64WhiteMalignant PTRightNid-type $vid-type$ MD-64WhiteMalignant PTRightNid-type $vid-type$ MD-64WhiteMalignant PTRightNid-type $vid-t$	Patient 51	MD-51	White	Fibroadenoma	Right	wild-type	wild-type	wild-type
MD-53WhiteFibroadenomaLeftDeletion (in-frame) $c.13S_161de124$ MD-54WhiteFibroadenomaRight SNV $c.130G>A$ MD-55WhiteFibroadenomaRight SNV $c.130G>A$ MD-56WhiteFibroadenomaRight SNV $c.130G>C$ MD-56WhiteFibroadenomaLeft SNV $c.130G>C$ MD-56WhiteFibroadenomaRight $wild-type$ $c.130G>C$ MD-57WhiteFibroadenomaRight $wild-type$ $c.130G>C$ MD-57WhiteFibroadenomaRight $wild-type$ $wild-type$ MD-57WhiteFibroadenomaRight $wild-type$ $wild-type$ MD-57WhiteMalignant PTLeft $wild-type$ $wild-type$ MD-61WhiteMalignant PTRight $wild-type$ $wild-type$ MD-64WhiteMalignant PTRight $wild-type$ $wild-type$ MD-64WhiteMalignant PTRight $wild-type$ $wild-type$ MD-65WhiteMalignant PTRight $wild-type$ $wild-type$ MD-66WhiteMalignant PTRight $wild-type$ $wild-type$ MD-67WhiteMalignant PTRight $wild-type$ $wild-type$ MD-67WhiteMalignant PTRight $wild-type$ $wild-type$ M	Patient 52	MD-52	White	Fibroadenoma	Left	Deletion (in-frame)	c.115_162del48	p.L39_D54del
MD-54WhiteFibroadenomaRightSNVc.130G>AMD-55WhiteFibroadenomaRightSNVc.131G>AMD-58WhiteFibroadenomaRightSNVc.131G>AMD-58WhiteFibroadenomaLeftSNVc.130G>CMD-56WhiteFibroadenomaRightwild-typewild-typeMD-57WhiteFibroadenomaRightDeletion (in-frame)c.117_152de136MD-59UnknownFibroadenomaRightDeletion (in-frame)c.131G>AMD-61WhiteFibroadenomaRightNold-typewild-typeMD-61WhiteMalignant PTRightwild-typewild-typeMD-62UnknownMalignant PTLeftwild-typewild-typeMD-63WhiteMalignant PTRightwild-typewild-typeMD-64WhiteMalignant PTRightwild-typewild-typeMD-65WhiteMalignant PTRightwild-typewild-typeMD-66WhiteMalignant PTRightwild-typewild-typeMD-66WhiteMalignant PTRightwild-typewild-typeMD-66WhiteMalignant PTRightwild-typewild-typeMD-66WhiteMalignant PTRightwild-typewild-typeMD-66WhiteMalignant PTRightwild-typewild-typeMD-66WhiteMalignant PTRightwild-typewild-t	C2 1111	MD-53	White	Fibroadenoma	Left	Deletion (in-frame)	c.138_161del24	p.N47_E55del
MD-55WhiteFibroadenomaRightSNVc.131G>AMD-58WhiteFibroadenomaLeftSNVc.130G>CMD-56WhiteFibroadenomaRightwild-typewild-typeMD-57WhiteFibroadenomaRightDeletion (in-frame)c.117_152de136MD-59UnknownFibroadenomaRightDeletion (in-frame)c.117_152de136MD-50WhiteFibroadenomaRightDeletion (in-frame)c.117_152de136MD-61WhiteMalignant PTRightDeletion (in-frame)c.131G>AMD-61WhiteMalignant PTRightwild-typewild-typeMD-63WhiteMalignant PTRightwild-typewild-typeMD-64WhiteMalignant PTRightwild-typewild-typeMD-65WhiteMalignant PTLeftwild-typewild-typeMD-66WhiteMalignant PTRightwild-typewild-typeMD-67AsianMalignant PTRightwild-typewild-typeMD-67AsianMalignant PTRightwild-typewild-typeMD-67AsianMalignant PTRightwild-typewild-typeMD-67AsianMalignant PTRightwild-typewild-type	cc mener	MD-54	White	Fibroadenoma	Right	ANS	c.130G>A	p.G44S
MD-58WhiteFibroadenomaLeftSNVc.130G>CMD-56WhiteFibroadenomaRightwild-typewild-typeMD-57WhiteFibroadenomaLeftDeletion (in-frame)c.117_152de136MD-59UnknownFibroadenomaRightDeletion (in-frame)c.131G>AMD-61WhiteMalignant PTRightNNVc.131G>AMD-61WhiteMalignant PTRightwild-typewild-typeMD-62UnknownMalignant PTLeftwild-typewild-typeMD-63WhiteMalignant PTRightwild-typewild-typeMD-64WhiteMalignant PTRightwild-typewild-typeMD-65WhiteMalignant PTRightwild-typewild-typeMD-66WhiteMalignant PTRightwild-typewild-typeMD-66WhiteMalignant PTRightwild-typewild-typeMD-67AsianMalignant PTRightwild-typewild-typeMD-67AsianMalignant PTRightwild-typewild-typeMD-67AsianMalignant PTRightwild-typewild-typeMD-67AsianMalignant PTRightwild-typewild-type	Patient 54	MD-55	White	Fibroadenoma	Right	NNS	c.131G>A	p.G44D
MD-56WhiteFibroadenomaRightwild-typewild-typeMD-57WhiteFibroadenomaLeftDeletion (in-frame) $c.117_152de136$ MD-59UnknownFibroadenomaRightDeletion (in-frame) $c.117_152de136$ MD-61WhiteMalignant PTRightDeletion (in-frame) $c.131G>A$ MD-61WhiteMalignant PTRightwild-typewild-typeMD-62UnknownMalignant PTLeftwild-typewild-typeMD-63WhiteMalignant PTRightwild-typewild-typeMD-64WhiteMalignant PTRightwild-typewild-typeMD-65WhiteMalignant PTLeftwild-typewild-typeMD-66WhiteMalignant PTLeftwild-typewild-typeMD-67AsianMalignant PTRightwild-typewild-typeMD-67AsianMalignant PTRightwild-typewild-type	Patient 55	MD-58	White	Fibroadenoma	Left	SNV	c.130G>C	p.G44R
MD-57WhiteFibroadenomaLeftDeletion (in-frame) $c.117_{-1}52de136$ MD-59UnknownFibroadenomaRightNNV $c.131G>A$ MD-61WhiteMalignant PTRightwild-typewild-typeMD-62UnknownMalignant PTLeftwild-typewild-typeMD-63WhiteMalignant PTRightwild-typewild-typeMD-64WhiteMalignant PTRightwild-typewild-typeMD-64WhiteMalignant PTRightwild-typewild-typeMD-65WhiteMalignant PTRightwild-typewild-typeMD-66WhiteMalignant PTRightwild-typewild-typeMD-66WhiteMalignant PTRightwild-typewild-typeMD-67AsianMalignant PTRightwild-typewild-typeMD-67AsianMalignant PTRightwild-typewild-type	Dotiont 56	MD-56	White	Fibroadenoma	Right	wild-type	wild-type	wild-type
MD-59UnknownFibroadenomaRightSNVc.131G>AMD-61WhiteMalignant PTRightwild-typewild-typeMD-62UnknownMalignant PTLeftwild-typewild-typeMD-63WhiteMalignant PTRightwild-typewild-typeMD-64WhiteMalignant PTRightwild-typewild-typeMD-64WhiteMalignant PTRightwild-typewild-typeMD-64WhiteMalignant PTLeftwild-typewild-typeMD-65WhiteMalignant PTLeftwild-typewild-typeMD-66WhiteMalignant PTRightwild-typewild-typeMD-67AsianMalignant PTRightwild-typewild-type	rauein Ju	MD-57	White	Fibroadenoma	Left	Deletion (in-frame)	c.117_152del36	p.N40_V51del
MD-61WhiteMalignant PTRightwild-typewild-typeMD-62UnknownMalignant PTLeftwild-typewild-typeMD-63WhiteMalignant PTRightwild-typewild-typeMD-64WhiteMalignant PTRightwild-typewild-typeMD-64WhiteMalignant PTRightwild-typewild-typeMD-64WhiteMalignant PTLeftwild-typewild-typeMD-65WhiteMalignant PTLeftwild-typewild-typeMD-66WhiteMalignant PTRightwild-typewild-typeMD-67AsianMalignant PTRightwild-typewild-type	Patient 57	MD-59	Unknown	Fibroadenoma	Right	SNV	c.131G>A	p.G44D
MD-62UnknownMalignant PTLeftwild-typewild-typeMD-63WhiteMalignant PTRightwild-typewild-typeMD-64WhiteMalignant PTRightwild-typewild-typeMD-65WhiteMalignant PTLeftwild-typewild-typeMD-66WhiteMalignant PTRightwild-typewild-typeMD-66WhiteMalignant PTRightwild-typewild-typeMD-67AsianMalignant PTRightwild-typewild-type	Patient 58	MD-61	White	Malignant PT	Right	wild-type	wild-type	wild-type
MD-63WhiteMalignant PTRightwild-typewild-typeMD-64WhiteMalignant PTRightwild-typewild-typeMD-65WhiteMalignant PTLeftwild-typewild-typeMD-66WhiteMalignant PTRightwild-typewild-typeMD-67AsianMalignant PTRightwild-typewild-type	Patient 59	MD-62	Unknown	Malignant PT	Left	wild-type	wild-type	wild-type
MD-64WhiteMalignant PTRightwild-typewild-typeMD-65WhiteMalignant PTLeftwild-typewild-typeMD-66WhiteMalignant PTRightwild-typewild-typeMD-67AsianMalignant PTRightwild-typewild-type	Patient 60	MD-63	White	Malignant PT	Right	wild-type	wild-type	wild-type
MD-65WhiteMalignant PTLeftwild-typewild-typeMD-66WhiteMalignant PTRightwild-typewild-typeMD-67AsianMalignant PTRightwild-typewild-type	Patient 61	MD-64	White	Malignant PT	Right	wild-type	wild-type	wild-type
MD-66 White Malignant PT Right wild-type wild-type MD-67 Asian Malignant PT Right wild-type wild-type	Patient 62	MD-65	White	Malignant PT	Left	wild-type	wild-type	wild-type
MD-67 Asian Malignant PT Right wild-type wild-type	Patient 63	MD-66	White	Malignant PT	Right	wild-type	wild-type	wild-type
-	Patient 64	MD-67	Asian	Malignant PT	Right	wild-type	wild-type	wild-type

PT, phyllodes tumor; SNV, single nucleotide variant.

Author Manuscript

Table 2

70
JOL
tun
al 1
eli
Ē
į
ğ
fib
þ
wit
Ś
B
Ē
þ
in
ze
S
101
I
11
Ĭ
ē
ag
nt
tie
pa
Ы
an
us al
tatus ai
n status ai
ion status a
tation status a
nutation status a
mutation status
on 2 mutation status a
mutation status
exon 2 mutation status
012 exon 2 mutation status
ED12 exon 2 mutation status
<i>MED12</i> exon 2 mutation status
en MED12 exon 2 mutation status
en MED12 exon 2 mutation status
etween MED12 exon 2 mutation status
between MED12 exon 2 mutation status
tion between MED12 exon 2 mutation status
lation between MED12 exon 2 mutation status
relation between MED12 exon 2 mutation status
elation between MED12 exon 2 mutation status

	Age (Mean \pm SD) <i>MED12</i> mutant	u	Age (Mean \pm SD) <i>MED12</i> wild-type	u	P value
Fibroadenoma	31.8 ± 1.9	17	37.1 ± 3.7	6	0.158
Benign PT	42 ± 2.2	22	36.3 ± 8.1	3	0.404
Borderline PT	49.3 ± 4.5	L	44.5 ± 2.5	2	0.604
	Tumor size (cm) (Mean \pm SD) MED12 mutant n	u	Tunnor size (cm) (Mean \pm SD) <i>MED12</i> wild-type n	u	P value
Fibroadenoma	1.7 ± 0.2	17	2.2 ± 0.3	6	0.168
Benign PT	2.3 ± 0.2	22	2.4 ± 1.3	3	0.899
Borderline PT	5.8 ± 1.2	L	5.8 ± 3.1	2	0.986

Student's t-tests, two-tailed. PT, phyllodes tumor; SD, standard deviation. Malignant PTs were excluded from this comparison due to small sample size and the low frequency of MED12 mutations.

Table 3
MED12 exon 2 mutation status according to growth patterns in fibroadenomas

Growth pattern	n	MED12 wild-type n (%)	MED12 mutant n (%)	P value	
Pericanalicular	15	9 (60%)	6 (40%)	0.007	
Intracanalicular	8	0 (0%)	8 (100%)	0.007	
Intracanalicular	8	0 (0%)	8 (100%)	1 000	
Mixed	3	0 (0%)	3 (100%)	1.000	
Pericanalicular	15	9 (60%)	6 (40%)	0.205	
Mixed	3	0 (0%)	3(100%)	0.205	
Pericanalicular	15	9 (60%)	6 (40%)	0.002	
Intracanalicular or mixed	11	0 (0%)	11 (100%)	0.002	