

ARTICLE

Genotype and brain pathology phenotype in children with tuberous sclerosis complex

Iris E Overwater^{1,2}, Rob Swenker³, Emma L van der Ende¹, Kimberley BM Hanemaayer¹, Marianne Hoogeveen-Westerveld³, Agnies M van Eeghen^{2,4}, Maarten H Lequin⁵, Ans MW van den Ouweland³, Henriëtte A Moll^{2,4}, Mark Nellist³ and Marie-Claire Y de Wit^{*,1,2}

Structural brain malformations associated with Tuberous Sclerosis Complex (TSC) are related to the severity of the clinical symptoms and can be visualized by magnetic resonance imaging (MRI). Tuberous Sclerosis Complex is caused by inactivating *TSC1* or *TSC2* mutations. We investigated associations between TSC brain pathology and different inactivating *TSC1* and *TSC2* variants, and examined the potential prognostic value of subdivision of *TSC2* variants based on their predicted effects on *TSC2* expression. We performed genotype-phenotype associations of TSC-related brain pathology on a cohort of 64 children aged 1.4–17.9 years. Brain abnormalities were assessed using MRI. Individuals were grouped into those with an inactivating *TSC1* variant and those with an inactivating *TSC2* variant. The *TSC2* group was subdivided into changes predicted to result in *TSC2* protein expression (*TSC2p*) and changes predicted to prevent expression (*TSC2x*). The *TSC2* group was associated with more and larger tubers, more radial migration lines, and more subependymal nodules than the *TSC1* group. Subependymal nodules were also more likely to be calcified. Subdivision of the *TSC2* group did not reveal additional, substantial differences, except for a larger number of tubers in the temporal lobe and a larger fraction of cystic tubers in the *TSC2x* subgroup. The severity of TSC-related brain pathology was related to the presence of an inactivating *TSC2* variant. Although larger studies might find specific *TSC2* variants that have prognostic value, in our cohort, subdivision of the *TSC2* group did not lead to better prediction.

European Journal of Human Genetics (2016) 24, 1688–1695; doi:10.1038/ejhg.2016.85; published online 13 July 2016

INTRODUCTION

Tuberous Sclerosis Complex (TSC) is an autosomal dominant disorder caused by inactivating *TSC1* or *TSC2* variants.^{1,2} Most TSC-associated lesions are thought to arise due to somatic second-hit mutations that inactivate the remaining wild-type *TSC1* or *TSC2* allele. The protein products of *TSC1* and *TSC2* form the TSC complex, that inhibits the mammalian Target of Rapamycin Complex 1 (mTORC1).³ Loss or inactivation of the TSC complex results in constitutive activation of mTORC1, and mTORC1 inhibitors have been shown to be useful for treating hamartoma-related complications of TSC.^{4,5}

Our aim was to investigate genotype-phenotype associations in a well-characterized cohort of TSC individuals, focusing on the relationships between specific *TSC1* and *TSC2* variants and macrostructural brain lesions detected by magnetic resonance imaging (MRI), including cortical tubers, radial migration lines (RMLs), subependymal nodules (SENs) and subependymal giant cell astrocytomas (SEGAs). In most studies, inactivating *TSC2* variants are associated with increased numbers of cortical tubers and a higher prevalence of SEGAs.^{6–14} We investigated whether there was additional clinical value for subdivision of *TSC2* variants, as has been described recently for cognitive function in TSC.¹⁵ We compared TSC-related brain pathology as assessed by MRI, in individuals with an inactivating *TSC1* variant to brain pathology in individuals with an inactivating *TSC2*

variant. In addition, we compared the *TSC1* group to individuals with a *TSC2* variant predicted to prevent *TSC2* mRNA expression (*TSC2x*) and to individuals with a *TSC2* variant predicted to either alter the *TSC2* amino acid sequence or result in reduced *TSC2* expression (*TSC2p*).

METHODS

Patients

Children treated at the ENCORE-TSC Expertise Center of the Erasmus MC-Sophia Children's Hospital, Rotterdam, the Netherlands with a genetically confirmed TSC diagnosis and at least one brain MRI were eligible for inclusion. Inactivating *TSC1* or *TSC2* variants were identified in 108 individuals, of whom 101 had at least one MRI available. In 64 cases the quality of the MRI was suitable for analysis, based on the criteria described below.

Genetic analysis and functional assessment

Molecular testing was performed at the Department of Clinical Genetics of the Erasmus MC. All identified variants were assessed with ALAMUT mutation prediction software (version 2.6.1 (January 2015); Interactive Biosoftware, Rouen, France). Exons were numbered according to genomic reference sequences NG_012386.1 (*TSC1*) and NG_005895.1 (*TSC2*); cDNA notation was according to transcript reference sequences NM_000368.4 (*TSC1*) and NM_000548.3 (*TSC2*).

Functional assessment was performed as described.¹⁶ For the analysis of *TSC2* variants, HEK 293T cells in which exons 2–38 of *TSC2* had been

¹Department of Neurology, Erasmus Medical Center, Rotterdam, The Netherlands; ²ENCORE-TSC Expertise Center, Erasmus Medical Center, Rotterdam, The Netherlands;

³Department of Clinical Genetics, Erasmus Medical Center, Rotterdam, The Netherlands; ⁴Department of Pediatrics, Erasmus Medical Center, Rotterdam, The Netherlands;

⁵Department of Radiology, University Medical Centre Utrecht, Utrecht, The Netherlands

*Correspondence: Dr M-CY de Wit, Department of Neurology, ENCORE-TSC Expertise Center, Erasmus Medical Centre-Sophia Children's Hospital, Room Sk-2212, PO Box 2060, 3000 CB, Rotterdam, The Netherlands. Tel: +31 0 10 703 6341; Fax: +31 0 10 703 6345; E-mail: m.c.y.dewit@erasmusmc.nl

Received 13 January 2016; revised 4 June 2016; accepted 14 June 2016; published online 13 July 2016

deleted by CRISPR/Cas9 genome editing¹⁷ were used. Briefly, guide oligos 5'-caccgacggatttatcatcaccg-3' and 5'-aaaccggtgatgataaactcgcg-3' (exon 2), and 5'-caccggttatcgccacgcaccact-3' and 5'-aaacagtggtgcgtggcgataacc-3'(intron 38) were cloned into the pX458 and pX459 vectors,¹⁸ and transfected into HEK 293T cells. Following puromycin selection, GFP-positive cells were single-cell sorted and grown in 96-well plates. The resultant colonies were trypsinised, expanded and validated by PCR, sequencing and immunoblotting. A single subclone, 3H9, was used for subsequent functional assessments.

For the detection of mosaic individuals, targeted Next Generation Sequencing of the *TSC1* and *TSC2* loci was performed, as described previously.¹⁹ Clinical, genetic and functional data from this study have been submitted to the *TSC1* and *TSC2* Leiden Open Variant Databases (LOVD) (<http://www.lovd.nl/TSC2>; <http://www.lovd.nl/TSC1>).

Magnetic resonance imaging

Brain MRIs were made at the Erasmus MC-Sophia Children's Hospital on a 1.5 Tesla General Electric scanner using a standard protocol of axial and coronal T1, T2 and fluid-attenuated inversion recovery sequences. To achieve an as uniform as possible sample, the MRI made closest to 8 years of age was selected. MRIs from individuals less than 12 months of age were not used because, at that age, myelination has not progressed enough to be able to measure tuber size and detect RML reliably. MRIs were excluded if there were movement artifacts, if axial images were absent, or when secondary structural abnormalities not directly related to TSC were present.

All MRIs were assessed by two trained medical students, and re-assessed by a pediatric neuroradiologist and a pediatric neurologist, who were blinded to the genotype and clinical characteristics of the patient. Picture Archiving and Communication System software was used for all assessments.

The numbers and locations of all TSC-related brain abnormalities were assessed and verified in all available MRI sequences. For each tuber, the largest axes parallel and perpendicular to the gyrus were measured on axial slices, and multiplied to obtain an estimate of the maximum cross-sectional area. All lesions were inspected for cystic changes or calcifications on T2, fluid-attenuated inversion recovery and, if available, susceptibility weighted angiography sequences.

Statistical analysis

Univariate regression analysis was used to compare continuous outcomes. A Student's *t*-test was used for comparing two groups of continuous data, and a chi-square test was used for categorical data. For comparisons between multiple groups, an analysis of variance test with a Bonferroni *post-hoc* correction was used for continuous data, and a chi-square test was used for categorical data. To correct for multiple testing, a false discovery rate test was used. All the outcomes of the statistical testing are included in Supplementary Table 3; *q* values are given in the text where the corresponding *P* value was no longer significant after correction for multiple testing.

RESULTS

Patient population and genetic variant subdivision

In total, 64 patients aged 1.4–17.9 years were included (Table 1); 21 (33%) had an inactivating *TSC1* variant and 43 (67%) had an inactivating *TSC2* variant (Figure 1, Table 1 and Supplementary Tables 1 and 2). We defined inactivating variants as those that were predicted to either prevent mRNA expression, truncate the open reading frame prematurely, or affect TSC complex function. We divided the variants into three groups: *TSC1*, *TSC2x* and *TSC2p*. The *TSC1* group consisted of 21 individuals with 20 different *TSC1* variants, including eight predicted frameshift variants, eight predicted nonsense variants, two large deletions, one predicted missense variant and one substitution predicted to affect splicing. The *TSC2x* group consisted of 26 variants that were predicted to either prevent *TSC2* mRNA expression, or render the *TSC2* mRNA subject to nonsense mediated decay (NMD). This group included seven frameshift and eight nonsense variants, four large deletions and seven variants

predicted to affect splicing. The *TSC2p* group consisted of variants that were predicted to alter the *TSC2* amino acid sequence or to result in reduced levels of functional *TSC2* mRNA. We defined functional mRNA as not subject to NMD and encoding the *TSC2* GAP domain (amino acids 1616–1654).¹ Nonsense and frameshift variants in the last exon and the last 18 codons of the penultimate exon were presumed to escape NMD.²⁰ The *TSC2p* group consisted of 13 different variants in 16 individuals, and included 7 missense variants (1 variant in 2 individuals), an in-frame deletion, a nonsense and a frameshift variant both predicted to escape NMD, and 2 variants (1 variant in 3 individuals) that were predicted to affect splicing, but might still result in expression of functional *TSC2* mRNA.

To investigate the effects of *TSC1* and *TSC2* variants on the TSC complex-dependent inhibition of mTORC1, we expressed the variant proteins together with an S6K reporter construct and determined the T389 phosphorylation status of the S6K reporter (Figures 2 and 3). First, we compared the effect of the *TSC1* c.562T>G p.(F188V) substitution to the inactivating *TSC1* c.350T>C p.(L117P) variant¹⁶ (Figure 2). Compared to wild-type *TSC1*, expression of the p.F188V and p.L117P variants resulted in reduced *TSC1* signals and increased S6K-T389 phosphorylation. Next, we assessed the effects of 10 *TSC2* variants on TSC complex function (Figure 3). In nine cases, expression of the variant failed to inhibit S6K-T389 phosphorylation. We did not observe significant differences in S6K-T389 phosphorylation between cells completely lacking *TSC2*, and those expressing the *TSC2* variants, indicating that in our *in vitro* assay, the variants resulted in complete inactivation of the TSC complex. The *TSC2* p.L160V variant had the same effect on S6K-T389 phosphorylation as wild-type *TSC2*. We did not obtain evidence that the p.L160V substitution affected TSC complex function. However, splice site prediction analysis indicated that the *TSC2* c.478C>G, p.(L160V) substitution created a new 5' splice donor site 4 nucleotides upstream of the normal splice site (*TSC2* c.478C>G, p.(A161Tfs*20)). The splicing defect was confirmed by RT-PCR and sequence analysis of RNA from cultured skin fibroblasts (Supplementary Figure 2). There was no evidence that the original splice site was utilized in mRNA expressed from the variant (G) allele, indicating that the predicted *TSC2* p.L160V protein was unlikely to be expressed. Therefore, we classified the *TSC2* c.478C>G (p.A161Tfs*20) variant as *TSC2x*.

Cortical tubers

Cortical tubers were detected in 62 patients (97%); 19/21 (90%) from the *TSC1* group, and all individuals from the *TSC2* group (Table 1 and Supplementary Figure 3). Tubers were most often found in the frontal lobe, consistent with this lobe having the largest volume (Table 1). Cystic tubers were present in 23 patients (36%; range 1–18 cystic tubers per patient; median: 6). Calcified tubers were present in 11 patients (17%; range: 1–17; median: 3). Representative MRIs of cystic and calcified tubers are shown in Figures 4a and b.

More tubers in total ($P<0.001$) and per lobe ($P<0.001$ for all lobes) were found in the *TSC2* group compared to the *TSC1* group. The *TSC2* group also had a larger total tuber surface area ($P<0.001$) but no difference was found when the percentage of tubers in each lobe was compared between these two groups. Individuals in the *TSC2* group were more likely to have cystic tubers ($P=0.012$), and the fraction of cystic tubers was higher in the *TSC2* group ($P=0.017$). Analysis of the *TSC1*, *TSC2p* and *TSC2x* groups showed similar results. The total number of tubers, number of tubers per lobe and

Table 1 Characteristics and TSC-specific brain abnormalities of 64 patients with an inactivating *TSC1* or *TSC2* variant

	<i>TSC1</i> (n = 21)	<i>TSC2</i> (n = 43)	<i>TSC2p</i> (n = 19)	<i>TSC2x</i> (n = 24)
Age at MRI (years)	7.3 (2.15–15.5)	7 (1.4–17)	6.9 (1.8–9.9)	7.3 (1.4–17)
Gender male, n (%)	12 (57)	20 (47)	6 (38)	14 (52)
<i>Inheritance</i> , n (%)				
Familial	4 (19)	8 (19)	7 (37)	1 (4)
<i>De novo</i>	12 (57)	28 (65)	7 (37)	21 (88)
<i>Cortical tubers</i>				
Total number	8 (0–36)	41 (2–98)	21 (5–95)	45 (2–98)
Total surface area (mm ²)	304 (0–1138)	2105 (85–5552)	1089 (155–5552)	2677 (85–4435)
Numbers of tubers in:				
Right hemisphere	4 (0–22)	20 (1–53)	14 (2–52)	23 (1–53)
Left hemisphere	4 (0–17)	18 (0–45)	11 (0–43)	22 (1–45)
Frontal lobe	5 (0–19)	21 (2–54)	13 (3–54)	23 (2–53)
Parietal lobe	2 (0–7)	7 (0–28)	5 (0–28)	8 (0–19)
Temporal lobe	1 (0–8)	5 (0–17)	3 (0–10)	6 (0–17)
Occipital lobe	0 (0–3)	2 (0–16)	2 (0–10)	3 (0–16)
Fraction of tubers in:				
Right hemisphere	0.5 (0.0–1)	0.51 (0.17–1)	0.53 (0.28–1.0)	0.51 (0.17–0.70)
Left hemisphere	0.5 (0.0–1)	0.49 (0.0–0.83)	0.47 (0.0–0.72)	0.49 (0.30–0.83)
Frontal lobe	0.54 (0.0–1)	0.57 (0.39–1)	0.60 (0.42–1.0)	0.56 (0.39–1.0)
Parietal lobe	0.25 (0.0–1)	0.19 (0.0–0.5)	0.24 (0.0–0.50)	0.17 (0.0–0.40)
Temporal lobe	0.07 (0.0–0.4)	0.13 (0.0–0.43)	0.08 (0.0–0.23)	0.16 (0.0–0.43)
Occipital lobe	0.0 (0.0–1)	0.08 (0.0–0.26)	0.08 (0.0–0.17)	0.09 (0.0–0.26)
Cystic tubers present, n (%)	3 (14)	20 (47)	4 (25)	16 (59)
Calcified tubers present, n (%)	4 (19)	7 (16)	4 (25)	3 (11)
<i>Radial migration lines</i>				
Total number	11 (2–36)	16 (0–36)	11 (0–36)	24 (0–36)
Fraction associated with tuber	0.71 (0.0–1.0)	0.46 (0.0–0.8)	0.45 (0.0–0.80)	0.47 (0.0–0.71)
Cystic RMLs present, n (%)	1 (5)	8 (19)	4 (25)	4 (15)
Calcified RMLs present, n (%)	4 (19)	8 (19)	4 (25)	4 (15)
<i>Subependymal giant cell astrocytoma</i>				
Present, n (%)	0 (0)	7 (16)	2 (13)	5 (19)
<i>Subependymal nodules</i>				
Total number	6 (0–11)	8 (0–25)	6 (0–15)	9 (0–25)
Ventricle frontal horn	0 (0–4)	2 (0–11)	1 (0–4)	3 (0–11)
Ventricle caudothalamic groove	1 (0–5)	3 (0–7)	2 (0–7)	3 (0–7)
Ventricle posterior horn	2 (0–5)	3 (0–11)	3 (0–4)	4 (0–11)
Fraction of SENs in:				
Ventricle frontal horn	0.06 (0.0–0.57)	0.29 (0.0–0.67)	0.25 (0.0–0.40)	0.33 (0.0–0.67)
Ventricle caudothalamic groove	0.28 (0.0–1.0)	0.27 (0.0–0.67)	0.22 (0.0–0.64)	0.29 (0.0–0.67)
Ventricle posterior horn	0.46 (0.0–1.0)	0.4 (0.0–1.0)	0.43 (0.25–1.0)	0.40 (0.0–0.75)
Cystic SENs present, n (%)	0 (0)	0 (0)	0 (0)	0 (0)
Calcified SENs present, n (%)	4 (19)	18 (42)	6 (38)	12 (44)

Abbreviations: MRI, magnetic resonance imaging; RML, radial migration line; SEN, subependymal nodule; TSC, Tuberous Sclerosis Complex. Numbers are median (range) unless otherwise specified. Fractions are determined in patients in whom that type of pathology is present (for example fraction of tubers in the left hemisphere is only calculated for the patients who have tubers). *TSC2p*: *TSC2* protein predicted. *TSC2x*: *TSC2* protein predicted to be absent.

tuber surface area were higher in the *TSC2p* and *TSC2x* groups compared to the *TSC1* group ($p \leq 0.001$). The *TSC2x* group had more temporal lobe tubers than either the *TSC2p* or *TSC1* group ($P < 0.001$). Cystic tubers were found most often in the *TSC2x* group ($P = 0.003$), and the fraction of cystic tubers was higher in the *TSC2x* group compared to the *TSC1* group ($P = 0.006$).

Radial migration lines

RMLs were present in 62 patients (97%). An example of an RML on MRI is shown in Figure 4c. All individuals in the *TSC1* group, 13/16 (81%) from the *TSC2p* group, and 23/27 (85%) from the *TSC2x* group had RMLs. Roughly half of all RMLs could be traced to a tuber (Table 1 and Supplementary Figure 3). Cystic RMLs were found in

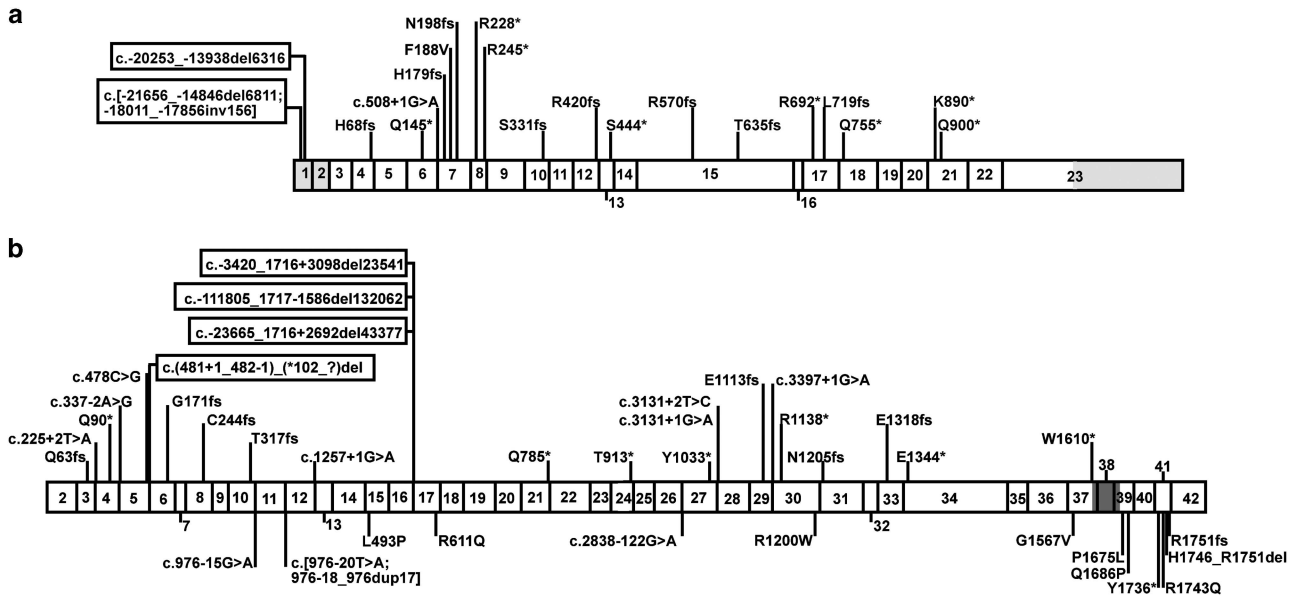

Figure 1 Schematic overview of *TSC1* and *TSC2* variants. Exon numbering is according to genomic reference sequences NG_012386.1 (*TSC1*) and NG_005895.1 (*TSC2*) (build GRCh37 (hg19) of the human reference sequence); cDNA numbering is according to reference transcripts NM_000368.4 (*TSC1*) and NM_000548.3 (*TSC2*). (a) *TSC1*. Approximate positions of the *TSC1* variants identified in our TSC cohort are indicated relative to exons 1–23. Large deletions are boxed with the approximate position of the distal extent of the deletion, relative to the exons, indicated. Non-coding 5' and 3' untranslated regions (UTR) are shaded in gray; the 3' UTR in exon 23 is not drawn to scale. (b) *TSC2*. Approximate positions of the *TSC2* variants identified in our TSC patient cohort are indicated relative to exons 2–42. Large deletions are boxed and the approximate positions of the distal extent of the deletions are indicated. The region encoding the TSC2 GAP domain (amino acids 1616–1654) is shaded gray. All variants predicted to result in the absence of *TSC2* (*TSC2x*) are shown above the exons; variants for which expression of a mutant form of *TSC2* (*TSC2p*) was considered possible are shown below the exons (see Supplementary Tables and text for details). TSC, Tuberous Sclerosis Complex.

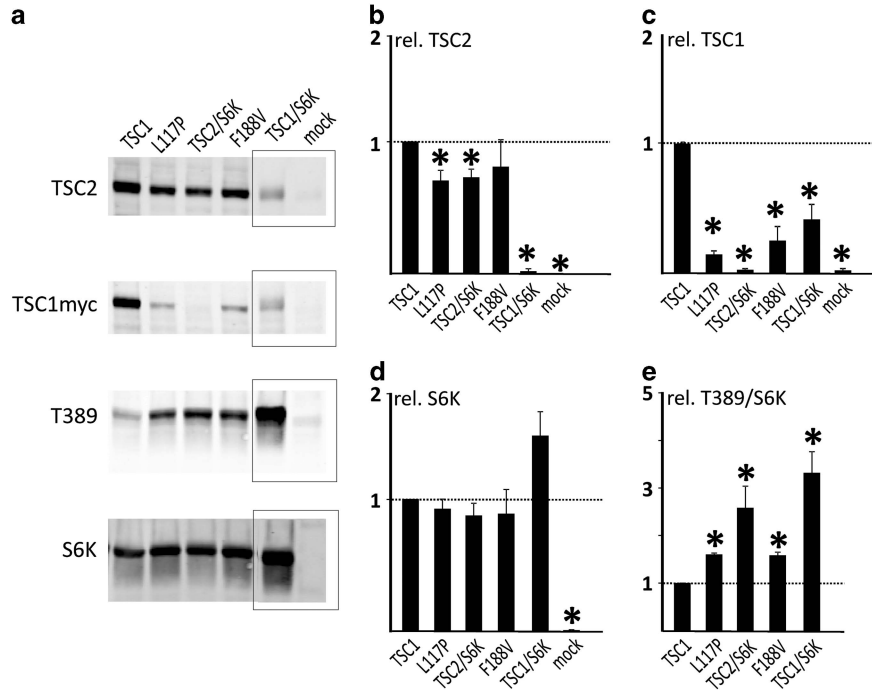

Figure 2 Functional assessment of the *TSC1* c.562T>G p.(F188V) variant. We compared the effects of expression of the *TSC1* p.F188V variant with wild-type *TSC1* and the *TSC1* p.L117P variant using a transfection-based immunoblot assay. Immunoblots are shown in (a); please note that for simplicity some lanes have been removed from the blot. The original, complete blots are shown in Supplementary Figure 1. Signals for TSC2, TSC1, total S6K (S6K) and T389-phosphorylated S6K (T389) were determined per variant, relative to the wild-type control (*TSC1*) in four transfection experiments. The mean TSC2 (b), TSC1 (c) and S6K (e) signals and mean T389/S6K ratio (d) are shown for each variant. The dotted lines indicate the signal obtained upon expressing wild-type *TSC1* (=1.0). Error bars represent the standard error of the mean; variants that were significantly different from the wild-type are indicated with an asterisk ($P < 0.05$; Student's *t*-test). In TSC2/S6K no *TSC1* protein is present. Amino acid changes are given according to the *TSC1* reference transcript NM_000368.4. TSC, Tuberous Sclerosis Complex. Variants that were significantly different from the wild-type are indicated with an asterisk.

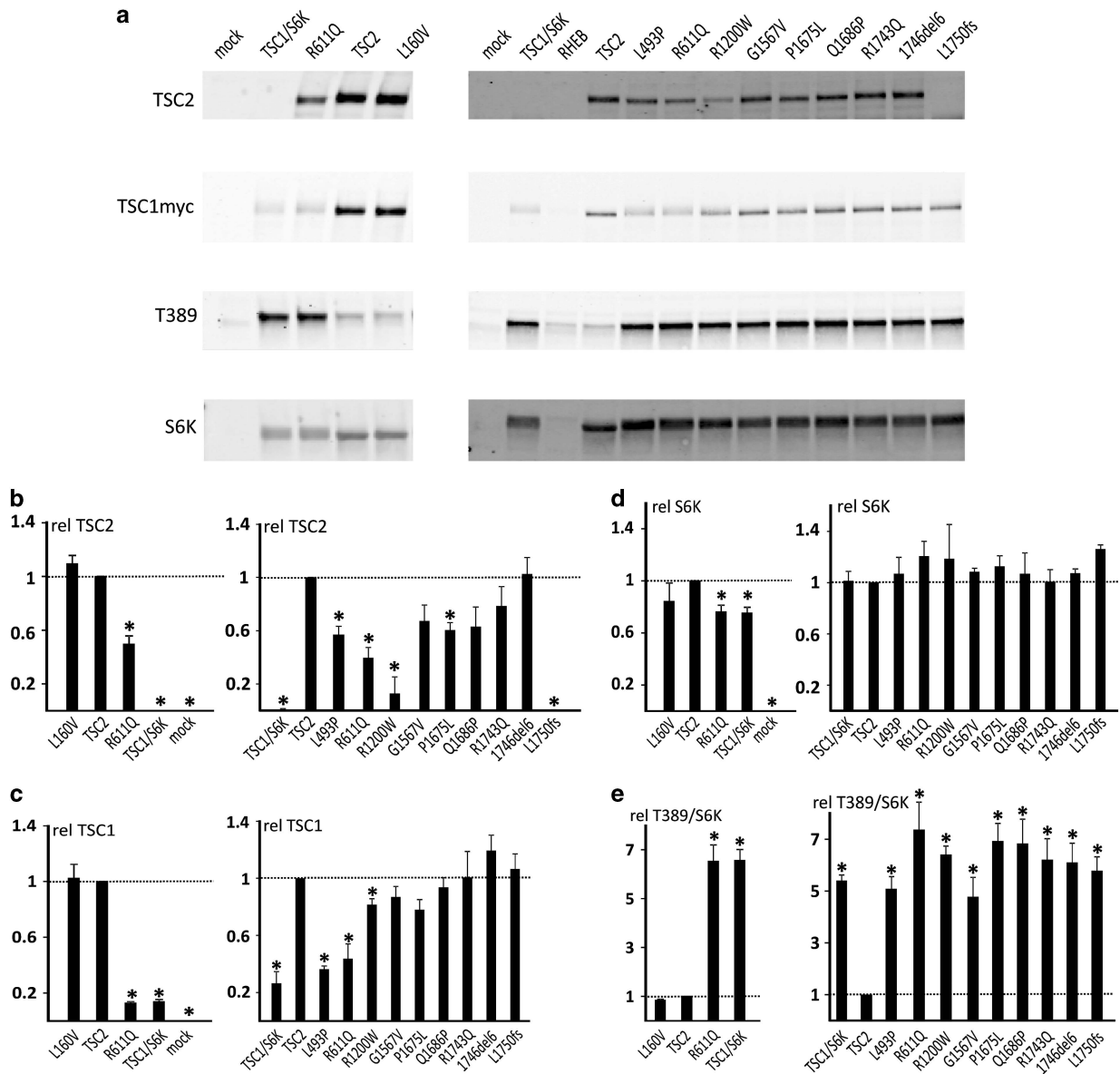

Figure 3 Functional assessment of *TSC2* variants. We compared the effects of expression of wild-type *TSC2* with 10 different *TSC2* variants in HEK 293T (*TSC2*^{-/-}; 3H9) cells using a transfection-based immunoblot assay. All the variants were identified in our patient cohort with the exception of the p.L1750fs variant. This variant is similar to the *TSC2* c.5252_5259+19del27, p.(R1751Hfs*41) variant identified in our cohort. In both cases, the variant mRNA transcript is predicted to escape NMD, and the C-terminal epitope used for *TSC2* protein detection is absent. Immunoblots are shown in (a). The signals for *TSC2*, *TSC1*, total S6K (S6K) and T389-phosphorylated S6K (T389) were determined per variant, relative to the wild-type control (*TSC2*) in four transfection experiments. The mean *TSC2* (b), *TSC1* (c) and S6K (d), signals and mean T389/S6K ratio (e) are shown for each variant. The dotted lines indicate the signal/ratio for *TSC2* (= 1.0). Error bars represent the standard error of the mean; variants that were significantly different from *TSC2* are indicated with an asterisk ($P < 0.05$; Student's *t*-test). Cells were cotransfected with *TSC1* and *S6K* expression constructs, except for the mock transfected cells (pcDNA3 only). *TSC1*/S6K refers to cells transfected with the *TSC1* and *S6K* expression constructs only; RHEB refers to cells transfected with an *RHEB* expression construct. Amino acid changes are given according to the *TSC2* reference transcript NM_000548.3. Variants that were significantly different from the wild-type are indicated with an asterisk.

nine patients (14%; range: 1–9; median: 1). Calcified RMLs were present in 12 patients (19%; range: 1–8; median: 2). In two cases RMLs, but no tubers, were found. Both these individuals were from the *TSC1* group.

The total number of RMLs was significantly higher in the *TSC2* group than in the *TSC1* group, although this was no longer significant after correcting for multiple testing ($P = 0.028$, $q = 0.071$).

No additional significant differences between the number of RMLs, or their cystic or calcified aspect were identified in the analysis of the *TSC1*, *TSC2p* and *TSC2x* groups.

Subependymal nodules

SENs were identified in 54 patients (84%). In the *TSC1* group, 18 individuals (86%) had SENs. In the *TSC2p* and *TSC2x* group, 13

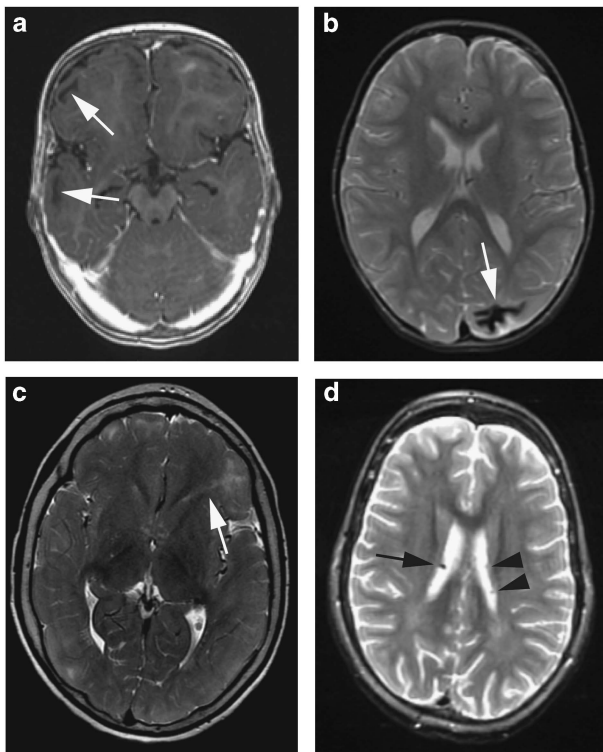

Figure 4 Examples of TSC-specific brain abnormalities assessed in this study. (a) T1 sequence showing cystic cortical tubers (arrows). (b) T2 sequence showing a calcified cortical tuber (arrow). (c) T2 sequence showing an RML in the left frontal lobe (arrow). (d) T2 dual echo sequence showing a calcified SEN (arrow). Note the SENs without calcification in the other ventricle (arrowheads). SEN, subependymal nodule; TSC, Tuberous Sclerosis Complex.

(81%) and 23 (85%) individuals respectively had SENs (Table 1 and Supplementary Figure 3). Calcified SENs were present in 22 patients (34%; range: 1–15; median: 3). An MRI of a calcified SEN is shown in Figure 4d. Details on the location of the SENs can be found in Table 1.

The *TSC2* group had a higher number of SENs ($P=0.009$), and these were more often calcified ($P=0.015$) compared to the *TSC1* group. No differences were found in the number and calcification of SENs in the analysis of the *TSC1*, *TSC2p* and *TSC2x* groups.

Subependymal giant cell astrocytoma

An SEGA was identified in seven individuals from the *TSC2* group (11%) (Table 1); in 2 (13%) from the *TSC2p* group and 5 (19%) from the *TSC2x* group. No significant differences were identified.

Patients with genetic mosaicism

Two individuals from the *TSC2* group were mosaic.¹⁴ The *TSC2* c.2838-122G>A, p.? and *TSC2* c.3099C>G, p.(Y1033*) variants were found at a frequency of 11 and 10% respectively in peripheral blood DNA. Both individuals had bilateral tubers, RMLs and SENs, none of which were cystic or calcified.

DISCUSSION

Brain pathology as assessed by MRI was compared between TSC patients with (i) a *TSC1* variant that affected function, (ii) a *TSC2* variant that affected function but was predicted to encode protein

(*TSC2p*) and (iii) a *TSC2* variant that was predicted to prevent *TSC2* protein expression (*TSC2x*). The added value of the results from these analyses was determined compared to analyses between the *TSC1* group and the whole *TSC2* group. Our results are consistent with previous studies^{6–14,21}: the *TSC2* group was associated with more and larger tubers, more RMLs, more SEGAs and more SENs. Subdivision of the *TSC2* group into *TSC2p* and *TSC2x* subgroups did not reveal major differences in TSC-pathology, as detected by MRI, although a higher number and fraction of tubers in the temporal lobe and a higher fraction of cystic tubers in the *TSC2x* group were observed.

Although the larger numbers of cystic tubers and tubers in the temporal lobe in the *TSC2x* group might simply be due to chance, it might be clinically relevant. Patients with more temporal tubers have a higher risk of developing autistic features²¹ and cystic tubers have been associated with a higher incidence of epilepsy²² and autism spectrum disorder.²³ The larger number of calcified SENs in the *TSC2* group could also be clinically relevant, as calcified SENs are more likely to develop into a SEGA.²⁴

Two patients in our cohort were mosaic. Both had bilateral TSC-related abnormalities. It would be interesting to study genotype-phenotype associations in a larger cohort of mosaic TSC patients, to determine whether these individuals are more likely to have specific types of pathology, as has been suggested previously.^{25–28}

Our cohort consisted of 40 individuals with a *de novo* mutation (12 *TSC1*, 28 *TSC2*), 12 individuals from 8 different families and 12 individuals (5 *TSC1*, 7 *TSC2*) for whom we did not have access to parental DNA. Familial TSC cases are reported to have a milder phenotype than sporadic TSC cases, although ascertainment bias cannot be excluded.¹³ The presence of the familial and mosaic cases in our cohort might have skewed our results to a less severe phenotype. Population-based cohort studies, such as the Tuberous Sclerosis 2000 study, will hopefully show whether familial cases are indeed milder.⁷

Overall, more brain abnormalities were found in the *TSC2* group. *TSC2* encodes the catalytic GAP domain of the TSC complex and is therefore essential for canonical TSC complex function. Individuals with a *TSC1* variant that affects function, or a *TSC2* variant that affects function but where the GAP domain is expressed, might therefore be expected to have a less severe phenotype due to residual *TSC2* GAP activity. Indeed, in our functional assessment, we observed an effect of *TSC2* expression on S6K-T389 phosphorylation in the absence of co-expressed *TSC1* (Figure 2), but did not observe an effect of *TSC1* expression on S6K-T389 phosphorylation in the absence of *TSC2* (Figure 3). However, we did not find strong evidence for differences between the *TSC2x* and *TSC2p* groups. Our functional study indicated that all the changes predicted to result in expression of altered *TSC2* protein led to essentially complete inactivation of the TSC complex-dependent inhibition of mTORC1. Therefore, although the function of the TSC complex when over-expressed in cultured cells might be different from its role *in vivo*, the similarity between the *TSC2x* and *TSC2p* groups is consistent with our *in vitro* functional assessment. S6K-T389 phosphorylation in the presence of nine *TSC2* variants was essentially the same as in the absence of *TSC2* (Figure 3). As our cohort consisted of only 64 individuals, we were unable to make more than two subgroups of *TSC2* variants. In larger cohorts it may be possible to detect smaller genotype/phenotype correlations; however, small effects are less likely to have prognostic value in the clinic.

The chromosomal location, larger size and more complex structure of *TSC2*, compared to *TSC1*, might make the *TSC2* locus more

susceptible to the second hit mutations that are required for TSC pathology. Indeed, there is considerable phenotypic variation between different individuals with the same *TSC1* or *TSC2* variant, even within a single family.²⁹ This suggests that it is highly likely that random second hit mutations are the most important cause of variation in brain pathology. This is difficult to show in patients, but may be inferred by excluding other causes for phenotypic variability. Another way to investigate the frequency of these stochastic events is to perform histologic analyses on post mortem brains of TSC patients, to determine the presence of cells that have undergone somatic mutations, as has been done previously.³⁰

A recent study showed that the length of the predicted C-terminal tails of mutant *TSC1* and *TSC2* proteins might be associated with intelligence.¹⁵ We correlated the length of the predicted C-terminal tails with the number of tubers per hemisphere and per lobe, and the number of RMLs and SENs. There were no significant differences. This is in agreement with the study of Wong *et al*,¹⁵ suggesting that IQ is not directly related to brain abnormalities, and implies that the pathogenetic mechanisms underlying brain pathology and cognitive development in TSC are distinct. This was also reported by Goorden *et al*,³¹ who showed that *Tsc1* mutant mice have cognitive deficits in the absence of overt brain pathology. The functional consequences of a longer or shorter C-terminal tail are unknown. It is not yet clear whether truncated *TSC1* or *TSC2* are expressed *in vivo*, or whether NMD prevents their synthesis.

The MRI scans used in our study were acquired during routine diagnostics of patients attending a specialist pediatric clinic at an academic hospital, which may introduce a bias towards more severe brain abnormalities. Not all MRIs were made following a standard protocol, and some abnormalities might have been missed. Nonetheless, the numbers of abnormalities identified in our cohort were mostly similar or higher than those reported in previous studies.^{9,10,24} The number of RMLs in our cohort was lower than that reported in another cohort, possibly because we did not use diffusion tensor imaging or three-directional scans.³²

In summary, we compared TSC brain pathology to genotype. *TSC2* variants were associated with more tubers, RMLs and SENs than *TSC1* variants, and although larger studies might identify clinically relevant subdivisions of *TSC1* and *TSC2* variants, we found little additional value for the subdivision of *TSC2* variants. Our study is consistent with the hypothesis that the frequency of second hit events is the most important driver of the variability in TSC-associated brain lesions, as detected by MRI.

CONFLICT OF INTEREST

R Swenker reports financial assistance from Novartis. MCY de Wit reports grants from Dutch Epilepsy Foundation, and grants and non-financial support from Novartis outside the submitted work; and the Erasmus MC received honoraria from Novartis for educational lectures presented by the author. The remaining authors declare no conflict of interest.

AUTHOR CONTRIBUTIONS

IE Overwater contributed to study design, data collection, data analysis, data interpretation and writing of the report. R Swenker contributed to study design, experimental work, data collection, data analysis, data interpretation and writing of the report. EL van der Ende contributed to data collection, data analysis and writing of the report. KBM Hanemaayer contributed to data collection, data analysis and writing of the report. M Hoogeveen-Westerveld contributed to experimental work, data collection, data analysis and data interpretation, and writing of the report. AM van Eeghen

contributed to study design, and writing of the report. MH Lequin contributed to study design, data collection and writing of the report. AMW van den Ouweland contributed to data collection, and writing of the report. HA Moll contributed to study design, data interpretation and writing of the report. M Nellist contributed to study design, experimental work, data collection, data analysis, data interpretation and writing of the report. MCY de Wit contributed to study design, data collection, data analysis, data interpretation and writing of the report.

- 1 Nellist M, Janssen B, Brookcarter PT *et al*: Identification and characterization of the tuberous sclerosis gene on chromosome-16. *Cell* 1993; **75**: 1305–1315.
- 2 van Slegtenhorst M, deHoogt R, Hermans C *et al*: Identification of the tuberous sclerosis gene *TSC1* on chromosome 9q34. *Science* 1997; **277**: 805–808.
- 3 Gao XS, Zhang Y, Arrazola P *et al*: Tsc tumour suppressor proteins antagonize amino-acid-TOR signalling. *Nat Cell Biol* 2002; **4**: 699–704.
- 4 Bissler JJ, Kingswood JC, Radzikowska E *et al*: Everolimus for angiomyolipoma associated with tuberous sclerosis complex or sporadic lymphangiomyomatosis (EXIST-2): a multicentre, randomised, double-blind, placebo-controlled trial. *Lancet* 2013; **381**: 817–824.
- 5 Franz DN, Belousova E, Sparagana S *et al*: Efficacy and safety of everolimus for subependymal giant cell astrocytomas associated with tuberous sclerosis complex (EXIST-1): a multicentre, randomised, placebo-controlled phase 3 trial. *Lancet* 2013; **381**: 125–132.
- 6 Au KS, Williams AT, Roach ES *et al*: Genotype/phenotype correlation in 325 individuals referred for a diagnosis of tuberous sclerosis complex in the United States. *Genet Med* 2007; **9**: 88–100.
- 7 Bolton PF, Clifford M, Tye C *et al*: Intellectual abilities in tuberous sclerosis complex: risk factors and correlates from the Tuberous Sclerosis 2000 Study. *Psychol Med* 2015; **45**: 2321–2331.
- 8 Curatolo PM, Moavero R, Roberto D, Graziola F: Genotype/phenotype correlations in tuberous sclerosis complex. *Semin Pediatr Neurol* 2015; **4**: 259–273.
- 9 Dabora SL, Jozwiak S, Franz DN *et al*: Mutational analysis in a cohort of 224 tuberous sclerosis patients indicates increased severity of *TSC2*, compared with *TSC1*, disease in multiple organs. *Am J Hum Genet* 2001; **68**: 64–80.
- 10 Doherty C, Goh S, Poussaint TY, Erdag N, Thiele EA: Prognostic significance of tuber count and location in tuberous sclerosis complex. *J Child Neurol* 2005; **20**: 837–841.
- 11 Jansen FE, Braams O, Vincken KL *et al*: Overlapping neurologic and cognitive phenotypes in patients with *TSC1* or *TSC2* mutations. *Neurology* 2008; **70**: 908–915.
- 12 Kothare SV, Singh K, Chalifoux JR *et al*: Severity of manifestations in tuberous sclerosis complex in relation to genotype. *Epilepsia* 2014; **55**: 1025–1029.
- 13 Sancak O, Nellist M, Goedbloed M *et al*: Mutational analysis of the *TSC1* and *TSC2* genes in a diagnostic setting: genotype-phenotype correlations and comparison of diagnostic DNA techniques in Tuberous Sclerosis Complex. *Eur J Hum Genet* 2005; **13**: 731–741.
- 14 van Eeghen AM, Black ME, Pulsifer MB, Kwiatkowski DJ, Thiele EA: Genotype and cognitive phenotype of patients with tuberous sclerosis complex. *Eur J Hum Genet* 2012; **20**: 510–515.
- 15 Wong HT, McCartney DL, Lewis JC, Sampson JR, Howe CJ, de Vries PJ: Intellectual ability in tuberous sclerosis complex correlates with predicted effects of mutations on *TSC1* and *TSC2* proteins. *J Med Genet* 2015; **52**: 815–822.
- 16 Hoogeveen-Westerveld M, Wentink M, van den Heuvel D *et al*: Functional assessment of variants in the *TSC1* and *TSC2* genes identified in individuals with Tuberous Sclerosis Complex. *Hum Mutat* 2011; **32**: 424–435.
- 17 Chantranupong L, Wolfson RL, Orozco JM *et al*: The sestrins interact with GATOR2 to negatively regulate the amino-acid-sensing pathway upstream of mTORC1. *Cell Rep* 2014; **9**: 1–8.
- 18 Ran FA, Hsu PD, Wright J, Agarwala V, Scott DA, Zhang F: Genome engineering using the CRISPR-Cas9 system. *Nat Protoc* 2013; **8**: 2281–2308.
- 19 Nellist M, Brouwer RWW, Kockx CEM *et al*: Targeted Next Generation Sequencing reveals previously unidentified *TSC1* and *TSC2* mutations. *BMC Med Genet* 2015; **16**: e10.
- 20 Nagy E, Maquat LE: A rule for termination-codon position within intron-containing genes: when nonsense affects RNA abundance. *Trends Biochem Sci* 1998; **23**: 198–199.
- 21 Bolton PF, Griffiths PD: Association of tuberous sclerosis of temporal lobes with autism and atypical autism. *Lancet* 1997; **349**: 392–395.
- 22 Chu-Shore CJ, Major P, Montenegro M, Thiele E: Cyst-like tubers are associated with *TSC2* and epilepsy in tuberous sclerosis complex. *Neurology* 2009; **72**: 1165–1169.
- 23 Numis AL, Major P, Montenegro MA, Muzykewicz DA, Pulsifer MB, Thiele EA: Identification of risk factors for autism spectrum disorders in tuberous sclerosis complex. *Neurology* 2011; **76**: 981–987.
- 24 Michelozzi C, Di Leo G, Galli F *et al*: Subependymal nodules and giant cell tumours in tuberous sclerosis complex patients: prevalence on MRI in relation to gene mutation. *Child Nerv Syst* 2013; **29**: 249–254.

- 25 Boronat S, Caruso P, Thiele EA: Absence of subependymal nodules in patients with tubers suggests possible neuroectodermal mosaicism in tuberous sclerosis complex. *Dev Med Child Neurol* 2014; **56**: 1207–1211.
- 26 Kozlowski P, Roberts P, Dabora S *et al*: Identification of 54 large deletions/duplications in *TSC1* and *TSC2* using MLPA, and genotype-phenotype correlations. *Hum Genet* 2007; **121**: 389–400.
- 27 Tyburczy ME, Dies KA, Glass J *et al*: Mosaic and intronic mutations in *TSC1/TSC2* explain the majority of TSC patients with no mutation identified by conventional testing. *PLoS Genet* 2015; **11**: e1005637.
- 28 Verhoef S, Bakker L, Tempelaars AM *et al*: High rate of mosaicism in tuberous sclerosis complex. *Am J Hum Genet* 1999; **64**: 1632–1637.
- 29 Lyczkowski DA, Conant KD, Pulsifer MB *et al*: Intrafamilial phenotypic variability in tuberous sclerosis complex. *J Child Neurol* 2007; **22**: 1348–1355.
- 30 Crino PB, Aronica E, Baltuch G, Nathanson KL: Biallelic TSC gene inactivation in tuberous sclerosis complex. *Neurology* 2010; **74**: 1716–1723.
- 31 Goorden SMI, van Woerden GM, van der Weerd L, Cheadle JP, Elgersma Y: Cognitive deficits in *Tsc1*(+/-) mice in the absence of cerebral lesions and seizures. *Ann Neurol* 2007; **62**: 648–655.
- 32 van Eeghen AM, Teran LO, Johnson J, Pulsifer MB, Thiele EA, Caruso P: The neuroanatomical phenotype of tuberous sclerosis complex: focus on radial migration lines. *Neuroradiology* 2013; **55**: 1007–1014.

Supplementary Information accompanies this paper on European Journal of Human Genetics website (<http://www.nature.com/ejhg>)