

Case report

Korean J Pediatr 2016;59(Suppl 1):S10-13
<https://doi.org/10.3345/kjp.2016.59.11.S10>
pISSN 1738-1061 • eISSN 2092-7258



Chromosome 11q13 deletion syndrome

Yu-Seon Kim, MD, Gun-Ha Kim, MD, Jung Hye Byeon, MD, So-Hee Eun, MD, Baik-Lin Eun, MD, PhD

Department of Pediatrics, Korea University College of Medicine, Seoul, Korea

Chromosome 11q13 deletion syndrome has been previously reported as either otodental syndrome or oculo-oto-dental syndrome. The otodental syndrome is characterized by dental abnormalities and high-frequency sensorineural hearing loss, and by ocular coloboma in some cases. The underlying genetic defect causing otodental syndrome is a hemizygous microdeletion involving the *FGF3* gene on chromosome 11q13.3. Recently, a new form of severe deafness, microtia (small ear) and small teeth, without the appearance of eye abnormalities, was also reported. In this report, we describe a 1-year-old girl presenting with ptosis of the left upper eyelid, right auricular deformity, high-arched palate, delayed dentition, simian line on the right hand, microcephaly, and developmental delay. In this patient, we identified a deletion in the chromosome 11q13.2-q13.3 (2.75 Mb) region by using an array-comparative genomic hybridization analysis. The deletion in chromosome 11q13 results in a syndrome characterized by variable clinical manifestations. Some of these manifestations involve craniofacial dysmorphism and require a functional workup for hearing, ophthalmic examinations, and long-term dental care.

Key words: Chromosome 11q13, Otodental syndrome, Tooth abnormalities, Hearing loss, Coloboma

Corresponding author: Baik-Lin Eun, MD, PhD
Department of Pediatrics, Korea University Guro Hospital, 148 Gurodong-ro, Guro-gu, Seoul 08308, Korea
Tel: +82-2-2626-1229
Fax: +82-2-2626-1249
E-mail: bleun@korea.ac.kr

Received: 28 August, 2014
Revised: 26 September, 2014
Accepted: 20 October, 2014

Introduction

The chromosome 11q13 deletion syndrome, the otodental syndrome or oculo-oto-dental syndrome, is a rare but severe autosomal dominant craniofacial anomaly¹. So far, only 9 families have been reported to have this syndrome². The otodental syndrome was first described in 1972 by Levin and Jorgenson. They described that the syndrome is characterized by multiple dental abnormalities that included large, globe-shaped molars, absent or small premolars, delayed eruption of teeth, and high-frequency hearing loss³⁻⁹. This syndrome presented a variable expressivity and penetrance with an autosomal dominant inheritance pattern in familial cases, although some sporadic cases have been also reported²⁻⁵. Common clinical manifestations include grossly enlarged canines and fused molars (globodontia), high-frequency sensorineural hearing loss, and ocular coloboma in some cases^{2,3}.

We report a 1-year-old girl who presented with delayed dentition and other craniofacial dysmorphic features. The array-comparative genomic hybridization (CGH) analysis revealed a deletion in chromosome 11q13.2-q13.3. This report on the otodental syndrome is the first patient in Korea.

Case report

A 1-year-old girl was referred to our neurodevelopmental clinic because of her developmental delay. She was born at 38 weeks of gestational age by vaginal delivery and her

Copyright © 2016 by The Korean Pediatric Society

This is an open-access article distributed under the terms of the Creative Commons Attribution Non-Commercial License (<http://creativecommons.org/licenses/by-nc/4.0/>) which permits unrestricted non-commercial use, distribution, and reproduction in any medium, provided the original work is properly cited.

weight was 2,090 g (<3rd percentile). The mother was 27 years old at the time of delivery, and the father was 28 years old. The first several months of her life were unremarkable. She could hold her head up at 4 months and roll over at 7 months after birth.

At the age of 12 months, her body weight was 6.6 kg (<5th percentile), her height was 71.5 cm (10th–25th percentile), and her head circumference was 42 cm (<5th percentile). She had dysmorphic features including ptosis of the left eye, right auricular deformity, microcephaly, high-arched palate, and simian line on the right hand. She presented right microtia (small ear) with shortened upper parts of the auricles. However, the results of the otoscopic examination and auditory brainstem response measurement were normal. During the ophthalmic examination, no visual or structural abnormalities were observed, except the congenital ptosis of the left upper eyelid. Dentition was delayed, but normal teeth were observed upon mandible X-ray examination. She could barely sit with support and could only babble. The Korean Bayley Scales of Infant Development test II had been used to assess her development. According to the test, she had a moderate developmental delay; a Mental Development Index score of 50 (8 months) and a Psychomotor Development Index score of 50 (6 months) at 12 months of age. The results of the metabolic study and thyroid function test were normal. Brain magnetic resonance imaging showed no definite abnormality. The results of the routine chromosomal study were normal (46,XX). However, the array-CGH (NimbleGen 135K CGX-3 Array, Roche NimbleGen, Inc., Madison, WI, USA) analysis revealed a deletion of a 2.75-Mb segment in the region spanning from 67,524,823 to 70,272,728 in chromosome 11q13.2–q13.3 (Fig. 1).

She was reexamined at 17 months of age, when her body weight was 8 kg (<3rd percentile). By this time, she could sit without support, and she could still only babble. The deciduous teeth had not erupted yet. Her left upper eyelid drooped more

than it did before, and she underwent ophthalmic surgical treatment.

Discussion

The typical tooth morphology in patients with the otodental syndrome was first described in 1969 by Denes and Csiba from Hungary in a mother and her son^{2,4,10}. The dental abnormalities were classified as those in eruption, number, size, shape, and structure². Globodontia (large, globe-shaped molars) occurs in both the primary (deciduous) and the permanent dentition. The incisors are not affected, and premolars are often absent. Delayed eruption of the deciduous and permanent teeth is usually observed. Other, less frequent, dental findings include hypoplastic yellow areas in the enamel of the canines and molars, microdontic premolars, numerous supernumerary conoid teeth, deformed maxillary arch with a deep-narrow palate, and odontoma^{2,4-7}.

In general, sensorineural hearing loss (hearing threshold greater than 25 dB in one or both ears) is more pronounced at frequencies of about 1,000 Hz. The age of onset of hearing loss varies from early childhood to middle age; however, the first symptoms usually occur before the patients are in their 20s. Regardless of the age of onset, hearing loss is bilateral and progressive, but it may plateau by 40 years of age^{2,4-6}.

The otodental syndrome is associated with a congenital coloboma of the eye in some cases, and such a syndrome was termed as an oculo-oto-dental syndrome^{1,2,5,11}. Some authors have reported dysmorphic facial features including a long face, full cheek, anteverted nostrils, a long philtrum, and a cleft lip in some patients with this syndrome^{2,3}.

The syndrome was found to show variable expressivity. Dental abnormalities and hearing loss usually coexisted in the pa-

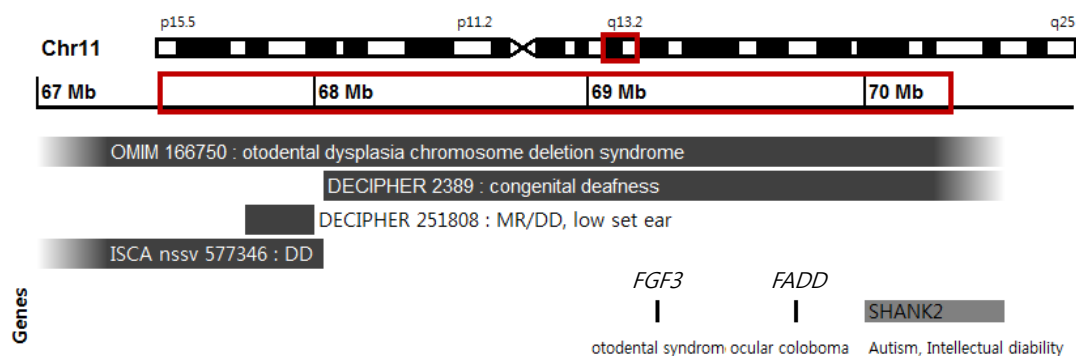

Fig. 1. Schematic representation of the chromosome (Chr) 11q12-11q13 region. It includes protein-coding genes that were found to be affected by the chromosomal deletion in our patient and in previously reported cases. Deletions are depicted in red, with the OMIM and Database of Chromosomal Imbalances and Phenotypes using Ensemble Resources (DECIPHER) deletions listed together. Four cases (OMIM 166750, DECIPHER 2389, 251808, and ISCA nsv 577346; in gray) show overlapping symptoms with our patient and were reported in association with otodental syndrome, ocular coloboma, global developmental delay (DD), and mental retardation (MR).

tients. However, it was found that some patients developed only sensorineural hearing loss, while others showed dental abnormalities without the hearing loss³⁻⁵. In our case, we observed a delayed eruption of the teeth; however, sensorineural hearing loss was not detected. Because the onset of hearing loss may vary from early childhood to middle age, we predict that hearing loss may develop later in life.

Our patient had a deletion in chromosome 11q13.2-q13.3 on the array-CGH analysis. The deletion included a 2.75-Mb region spanning from 67.524 to 70.964 Mb (Fig. 1). In 2007, Gregory-Evans et al.¹ found that the underlying genetic defect causing the otodental syndrome was the hemizygous microdeletion at chromosome 11q13.3. The smallest deletion, of ~43 kb, was that of the *FGF3* gene. This finding suggested that the haploinsufficiency of *FGF3* is likely to be the cause of the dental and hearing defects. In addition, the hemizygosity of the *FADD* gene appears to be responsible for the ocular coloboma formation. The otodental syndrome (OMIM 166750) was named as the chromosome 11q13 deletion syndrome. Recently, recessive mutations in the *FGF3* gene have been reported in a new form of severe syndromic deafness, characterized by microtia and microdontia (small teeth) without eye abnormalities (OMIM 610706: LAMM). Some of the affected individuals were reported to have delayed gross motor development^{12,13}. It is possible that the microdeletions may have unmasked a recessive allele of the *FGF3* gene on the normal chromosome in individuals with the otodental syndrome¹.

Four of the previously described cases (OMIM 166750, DECIPHER 2389, 251808 and ISCA nsv 577346) had overlapping symptoms with our patient. These cases were reported in association with otodental syndrome, ocular coloboma, global developmental delay, and mental retardation (Fig. 1). The Database of Chromosomal Imbalances and Phenotypes using Ensemble Resources (DECIPHER) reported 2 patients, both showing overlapping 11q deletions. Patient 2389 carried a smaller, completely overlapping deletion spanning from 68.072 to 70.307 Mb and had congenital deafness. Patient 251808 had a much smaller deletion between 67.644 and 68.044 Mb and presented clinical features including low-set ears, down-slanting palpebral fissures, speech delay, and mental retardation¹⁴.

Wischmeijer et al.¹⁴ reported the identification of a cryptic interstitial deletion (3.4 Mb) in chromosome 11q13.2-q13.4 that spans from 67.525 to 70.964 Mb in a child. The child was diagnosed with developmental delay, severe speech delay, moderate/severe mental retardation, and some dysmorphic features. The patient presented a preauricular tag, small low-set ears, ptosis of the upper eyelid, broad nasal bridge, and a short philtrum.

The deleted region in the patient's chromosome in this study included a region of the *SHANK2* gene. *SHANK2* is a member of a family of genes (comprising of *SHANK1*, *SHANK2*, and

SHANK3) encoding scaffold proteins. These genes are localized in the postsynaptic density of the excitatory synapses in the brain^{14,15}. Berkel et al.¹⁵ identified *SHANK2* loss-of function mutations in patients with autism spectrum disorder and mental retardation and suggested a potential role of this gene in the described pathogenesis.

In conclusion, the chromosome 11q13 deletion syndrome (OMIM 166750: Otodental syndrome) shows variable clinical manifestations that involve craniofacial dysmorphism. We recommend performing an array-CGH analysis whenever clinical features of patients may lead to uncertain diagnosis of the otodental syndrome and requiring a functional workup for hearing, ophthalmic examination, and long-term dental care.

Conflict of interest

No potential conflict of interest relevant to this article was reported.

References

1. Gregory-Evans CY, Moosajee M, Hodges MD, Mackay DS, Game L, Vargesson N, et al. SNP genome scanning localizes oto-dental syndrome to chromosome 11q13 and microdeletions at this locus implicate FGF3 in dental and inner-ear disease and FADD in ocular coloboma. *Hum Mol Genet* 2007;16:2482-93.
2. Bloch-Zupan A, Goodman JR. Otodental syndrome. *Orphanet J Rare Dis* 2006;1:5.
3. Torun D, Guran S, Karahatay S, Torun ZO, Gerek M, Bahce M. A case with neurosensorial hearing loss and anodonty findings: Is this a variant of otodental syndrome? *Turkiye Klinikleri J Med Sci* 2010;30:387-91.
4. Sedano HO, Moreira LC, de Souza RA, Moleri AB. Otodental syndrome: a case report and genetic considerations. *Oral Surg Oral Med Oral Pathol Oral Radiol Endod* 2001;92:312-7.
5. Chen RJ, Chen HS, Lin LM, Lin CC, Jorgenson RJ. "Otodental" dysplasia. *Oral Surg Oral Med Oral Pathol* 1988;66:353-8.
6. Van Doorne L, Wackens G, De Maeseneer M, Deron P. Otodental syndrome. A case report. *Int J Oral Maxillofac Surg* 1998;27:121-4.
7. Santos-Pinto L, Oviedo MP, Santos-Pinto A, Iost HI, Seale NS, Reddy AK. Otodental syndrome: three familial case reports. *Pediatr Dent* 1998;20:208-11.
8. Levin LS, Jorgenson RJ. Otodental dysplasia: a previously undescribed syndrome. *Birth Defects* 1974;10:310-2.
9. Levin LS, Jorgenson RJ, Cook RA. Otodental dysplasia: a "new" ectodermal dysplasia. *Clin Genet* 1975;8:136-44.
10. Denes J, Csiba A. An unusual case of hereditary developmental anomalies of the cuspids and molars. *Fogorv Sz* 1969;62:208-12.
11. Winter GB. The association of ocular defects with the otodental syndrome. *J Int Assoc Dent Child* 1983;14:83-7.
12. Tekin M, Ozturkmen Akay H, Fitoz S, Birnbaum S, Cengiz FB, Sennaroglu L, et al. Homozygous *FGF3* mutations result in congenital deafness with inner ear agenesis, microtia, and microdon-

- tia. Clin Genet 2008;73:554-65.
13. Ramsebner R, Ludwig M, Parzefall T, Lucas T, Baumgartner WD, Bodamer O, et al. A FGF3 mutation associated with differential inner ear malformation, microtia, and microdontia. Laryngoscope 2010;120:359-64.
 14. Wischmeijer A, Magini P, Giorda R, Gnoli M, Ciccone R, Cecconi L, et al. Olfactory receptor-related duplicons mediate a microdeletion at 11q13.2q13.4 associated with a syndromic phenotype. Mol Syndromol 2011;1:176-184.
 15. Berkel S, Marshall CR, Weiss B, Howe J, Roeth R, Moog U, et al. Mutations in the SHANK2 synaptic scaffolding gene in autism spectrum disorder and mental retardation. Nat Genet 2010;42:489-91.