

Radiological prediction of tumor invasiveness of lung adenocarcinoma on thin-section CT

Masahiro Yanagawa, MD, PhD^{a,*}, Takeshi Johkoh, MD, PhD^b, Masayuki Noguchi, MD, PhD^c, Eiichi Morii, MD, PhD^d, Yasushi Shintani, MD, PhD^e, Meinoshin Okumura, MD, PhD^e, Akinori Hata, MD^a, Maki Fujiwara, MD^a, Osamu Honda, MD, PhD^a, Noriyuki Tomiyama, MD, PhD^a

Abstract

To evaluate thin-section computed tomography (CT) (TSCT) features that differentiate adenocarcinoma in situ (AIS), minimally invasive adenocarcinoma (MIA), and invasive adenocarcinoma (IVA), and to determine the size of solid portion on CT that correlates to pathological invasive components. Forty-eight patients were included. Nodules were classified into ground-glass nodule (GGN), part-solid, solid, and heterogeneous. Visual density of GGNs was subjectively evaluated using reference standard images: faint GGN (Ga), < -700 Hounsfield unit (HU); intermediate GGN (Gb), from -700 to -400 HU; dense GGN (Gc), > -400 HU; and mixed (Ga + Gb, Ga + Gc, and Gb + Gc). The evaluated TSCT findings included margin of nodule, distribution of solid portion, distribution of air bronchiogram, and pleural indentation. The longest diameters of the solid portion and the entire tumor were measured. Invasive diameters were measured in pathological specimens. Twenty-two AISs (16 GGNs [7 Ga, 5 Gb, 2 Gc, 1 Ga + Gc, 1 Gb + Gc], 4 part-solids, and 2 heterogeneous), 6 MIAs (1 GGN [Gb + Gc], 3 part-solids, and 2 solids), and 20 IVAs (1 GGN [Gb], 3 part-solids, and 16 solid) were found. The longest diameter (mean \pm standard deviation) of the solid portion and total tumor were 9.7 ± 9.7 and 18.9 ± 5.6 mm, respectively. Significant differences in TSCT findings between AIS and IVA were margin of nodule (Pearson chi-squared test, $P = 0.004$), distribution of air bronchiogram ($P = 0.0148$), and pleural indentation ($P = 0.0067$). A solid portion > 5.3 mm on TSCT indicated MIA or IVA, and > 7.3 mm indicated IVA (receiver operating characteristic analysis, $P < 0.0001$). Irregular margin, air bronchiogram with disruption and/or irregular dilatation, and pleural indentation may distinguish IVA from AIS. A 5.3 to 7.3 mm solid portion on TSCT indicates MIA/IVA, and a solid portion > 7.3 mm on TSCT indicates IVA.

Abbreviations: AIS = adenocarcinoma in situ, Ga = faint GGN, Gb = intermediate GGN, Gc = dense GGN, GGN = ground-glass nodule, IVA = invasive adenocarcinoma, MIA = minimally invasive adenocarcinoma, TSCT = thin-section CT.

Keywords: lung adenocarcinoma, pathological invasiveness, radiological prediction, thin-section CT

1. Introduction

Several years have passed since the multidisciplinary classification of lung adenocarcinoma was proposed.^[1] The concepts of noninvasiveness and invasiveness of lung adenocarcinoma have been newly added in this classification, which included 4 major categories based on the presence or absence of pathological invasiveness: preinvasive lesions, minimally invasive adenocarci-

noma (MIA), invasive adenocarcinoma (IVA), and variants.^[1] Considering treatments for lung cancer, early detection of the invasiveness using CT may alter the course of treatment of adenocarcinomas and subsequently improve the prognosis because the size of the invasive components was an independent predictor of survival.^[2] For example, limited resection can be selected for preinvasive lesions including atypical adenomatous hyperplasia and adenocarcinoma in situ (AIS).

Although some papers about CT findings of lung adenocarcinoma based on the multidisciplinary classification have been reported,^[3-10] it is very difficult to differentiate between non-invasiveness and invasiveness on CT. Moreover, although cutoff value of 5-mm pathological invasiveness was decided on the basis of previous reports,^[2,11,12] the optimized size of solid portion on CT that correlates to pathological invasive components have not yet been fully elucidated as far as we know. There is no generally accepted CT criterion for predicting the pathological invasive component > 5 mm. The purposes of our study were to evaluate thin-section CT (TSCT) features differentiating AIS, MIA, and IVA and to determine the size of a solid portion on CT that correlates to pathological invasive components.

2. Materials and methods

2.1. Patients

We obtained approval from our internal Ethics Review Board for this study. Informed consent was waived for retrospective review

Editor: Weisheng Zhang.

The authors have no funding and conflicts of interest to disclose.

^a Department of Radiology, Osaka University Graduate School of Medicine, Suita, Osaka, ^b Department of Radiology, Kinki Central Hospital of Mutual Aid Association of Public School Teachers, Itami, Hyogo, ^c Department of Diagnostic Pathology, University of Tsukuba, Tsukuba, Ibaraki, ^d Department of Pathology, ^e Department of Respiratory Surgery, Osaka University Graduate School of Medicine, Suita, Osaka, Japan.

* Correspondence: Masahiro Yanagawa, Department of Radiology, Osaka University Graduate School of Medicine, 2-2 Yamadaoka, Suita 565-0871, Osaka, Japan (e-mail: m-yanagawa@radiol.med.osaka-u.ac.jp)

Copyright © 2017 the Author(s). Published by Wolters Kluwer Health, Inc. This is an open access article distributed under the terms of the Creative Commons Attribution-Non Commercial License 4.0 (CCBY-NC), where it is permissible to download, share, remix, transform, and build up the work provided it is properly cited. The work cannot be used commercially without permission from the journal.

Medicine (2017) 96:11(e6331)

Received: 8 December 2016 / Received in final form: 1 February 2017 /

Accepted: 15 February 2017

<http://dx.doi.org/10.1097/MD.0000000000006331>

of patient records and images. The study population consisted of 48 consecutive patients (29 men and 19 women; mean age, 67 years [range, 40–83 years]) who had undergone surgery at our institution. All patients underwent preoperative thin-section chest CT examination. Forty-eight nodules were included in this study. Patients who had previous treatments in the lungs or other organs and who did not subsequently undergo surgery after CT were excluded from the study. Moreover, patients with histologic subtypes, except for adenocarcinoma, were also excluded.

2.2. CT protocols

Chest CT scans were performed on a 64-channel Discovery CT750 HD (GE Healthcare, Milwaukee, WI). CT protocol was as follows: detector collimation, 0.625 mm; detector pitch, 0.984; gantry rotation period, 0.4 seconds; matrix size, 512 × 512 pixel; X-ray voltage, 120 kVp; tube current, auto exposure control (mA); field of view, 35 cm for full lung and 20 cm for targeted lung; high-resolution mode with 2496 views per rotation. All TSCT image data were reconstructed with a high spatial frequency algorithm at 0.625 mm thicknesses using adaptive statistical iterative reconstruction 30%.

2.3. Evaluated pathological factors

Pathological diagnoses were performed by 2 independent pathologists (EM and MN, with 24 and 34 years of experience, respectively) according to the multidisciplinary adenocarcinoma criteria.^[1] MIA was defined as nodules ≤30 mm with predominantly lepidic growth and invasive component ≤5 mm. IVA was defined as nodules with invasive component >5 mm or the following conditions: histological subtypes other than a lepidic pattern (i.e., acinar, papillary, micropapillary, and/or solid) or myofibroblastic stroma associated with invasive tumor cells, or lymphatic invasion and/or blood vessel invasion and/or pleural invasion, and/or necrosis. Histological diagnoses of AIS, MIA, and IVA were confirmed in consensus. The diameter of invasive component was measured on each pathological specimen. If multiple microinvasive areas are found in 1 tumor, the largest invasive area was selected and its size of was recorded (Fig. 1).

2.4. Image analysis

Two independent chest radiologists (NT and TJ, with 28 and 29 years of experience, respectively) without prior knowledge of the pathological diagnoses visually classified tumors into 4 subgroups: ground-glass nodule (GGN), part-solid, solid, and heterogeneous with complicated distribution of solid-like portions (Fig. 2). GGN was defined as an area exhibiting a slight, homogeneous increase in density, which did not obscure underlying vascular markings. Moreover, GGNs were classified into the following patterns according to the reference standard images (Fig. 3): faint GGN (Ga), <−700 Hounsfield unit (HU); intermediate GGN (Gb), −700 to −400 HU; and dense GGN (Gc), >−400 HU. If a nodule included 2 densities out of Ga, Gb, and Gc, it was regarded as follows: Ga + Gb, Ga + Gc, and Gb + Gc. Nodules with 3 types of density (Ga + Gb + Gc) was regarded as the heterogeneous. Before starting this study, nodule density was assessed in another 32 homogeneous nodules with various CT density (−812 to −313 HU) by 2 chest radiologists. They could discriminate among GGNs by above 3 ranges of HU. Thus, we decided each threshold in Ga, Gb, and Gc. Solid was defined as an area of increased opacity that completely obscured

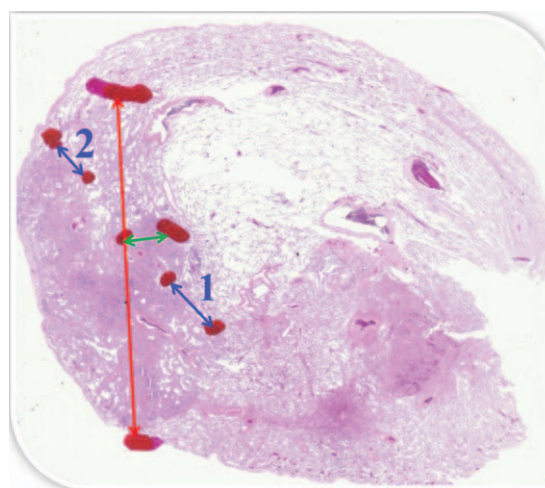

Figure 1. Tumor diameter (red arrow) was 15 mm, and collapse diameter (green arrow) was 1.5 mm. As seen in this case, if multiple microinvasive areas (blue arrow-1, 3 mm; and blue arrow-2, 1.5 mm) are found in 1 tumor, the largest invasive diameter (blue arrow-1) was selected and the size was recorded. The diameter of invasive component in this case was 3 mm.

underlying vascular markings. Part-solid was defined as nodules containing both GGN and solid.

The 2 independent radiologists measured the longest diameter of each tumor and the maximum diameter of the solid portion of each tumor using electronic calipers and evaluated the following TSCT findings according to the reference standard images: margin of nodule (faint, external convex, internal convex, and polygonal), distribution of solid portion in part-solid nodules (peripheral and nonperipheral), distribution of air bronchogram (with or without disruption and/or irregular dilatation), and pleural indentation (absence or presence). Measured size average of the 2 radiologists was used for analysis. Final evaluations of TSCT findings were decided by consensus.

2.5. Statistical analysis

All statistical analyses were performed using commercially available software (MedCalc Version 13.1.2.0—64 bit; Frank Schoonjans, Mariakerke, Belgium). Agreement between 2 radiologists in each evaluated category of TSCT findings was evaluated using the κ statistic: poor ($\kappa=0.00$ – 0.20), fair ($\kappa=0.21$ – 0.40), moderate ($\kappa=0.41$ – 0.60), good ($\kappa=0.61$ – 0.80), or excellent ($\kappa=0.81$ – 1.00).^[13] Data of the subjective TSCT image analysis were statistically analyzed using the Pearson chi-squared test, which was conducted with Bonferroni correction applied for multiple comparisons. Receiver operating characteristic (ROC) analysis was used to determine a cutoff value of the maximum diameter of the solid portion on TSCT for predicting the pathological invasive component. A P value of less than 0.05 was considered significant. On the Bonferroni correction, P^* value of less than 0.017 ($=0.05/3$) was considered significant.

3. Results

3.1. Interobserver agreement

Interobserver agreement for each evaluated category of TSCT findings was good or excellent: margin of nodule ($\kappa=1.00$),

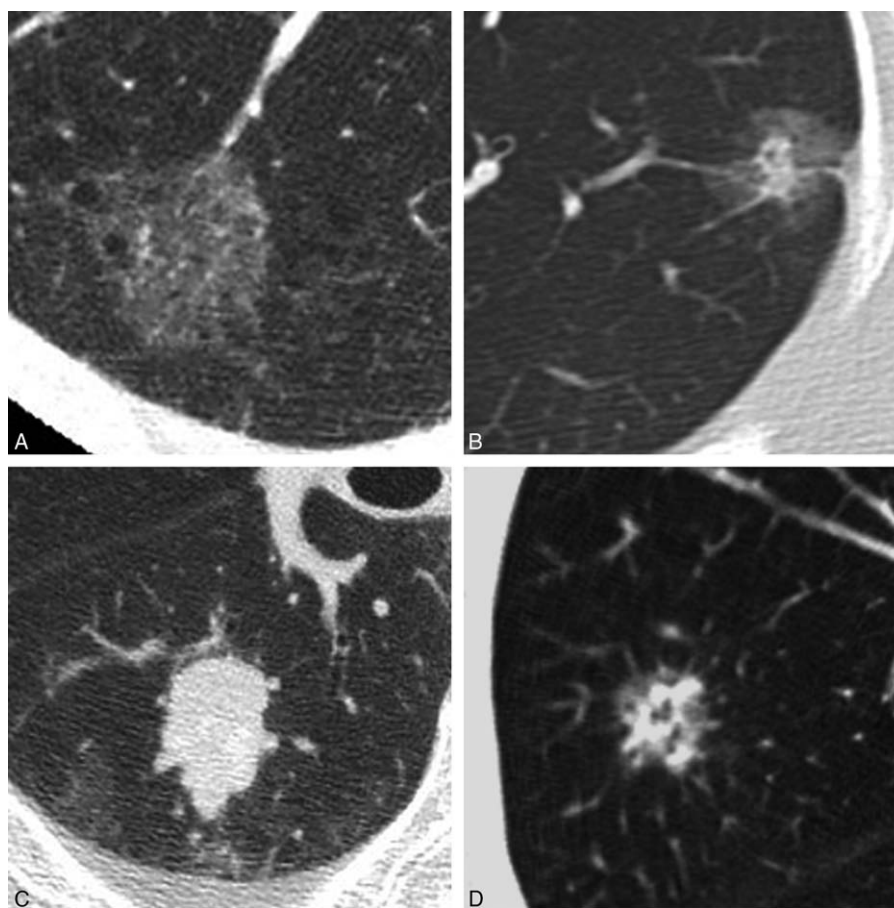

Figure 2. Visual classification of nodules. (A) Ground-glass nodule (GGN), (B) part-solid nodule, (C) solid nodule, (D) heterogeneous nodule: this type of nodule indicates GGN with complicated distribution of solid-like portions.

distribution of solid portion ($\kappa=0.70$), distribution of air bronchogram ($\kappa=0.96$), and pleural indentation ($\kappa=0.94$).

3.2. Classification of nodules according to histology

Pathological diagnoses based on the multidisciplinary adenocarcinoma criteria were as follows: 22 cases of AIS, 6 cases of MIA, and 20 cases of IVA. Nodules classification of each histology was summarized in Table 1. With distribution of nodules with GGN patterns, 16 GGNs in AIS included 7 Ga, 5 Gb, 2 Gc, 1 Ga + Gc, and 1 Gb + Gc, 1 GGN in MIA was Gb + Gc, and 1 GGN in IVA was Gb. There were no significant differences of GGN patterns among AIS, MIA, and IVA ($P=0.23$).

3.3. Evaluation for thin-section CT findings

TSCT findings of each histology are summarized in Table 2. Comparing TSCT findings among AIS, MIA, and IVA, only the following differences were found to be significant between AIS and IVA: margin of nodule ($P=0.004$), distribution of air bronchiogram ($P=0.0148$), and pleural indentation ($P=0.0067$) (Fig. 4). With regard to margin of nodule, IVA significantly has nonfaint 1 ($P=0.0028$). Sixteen of 20 cases with IVA had external or internal convex (i.e., irregular margin). The distribution of solid portion in part-solid nodules was not a significant finding in order to differentiate between AIS and IVA ($P=0.386$). There was no significant TSCT finding that

differentiates AIS and MIA, nor was there any that differentiates MIA and IVA.

3.4. Correlation of solid portion on thin-section CT with pathological invasiveness

The longest diameters (mean \pm SD) of the solid portion and total tumor were 9.7 ± 9.7 (range, 0–30.0) and 18.9 ± 5.6 mm (range, 7.2–30.0), respectively. The diameter of pathological invasive component was 4.3 ± 5.7 mm (range, 0–22.0). Based upon ROC analysis, 48 cases were classified into 2 groups: nodules with pathological invasiveness ≤ 5 mm ($n=33$) and >5 mm ($n=15$). The solid portion of more than 7.3 mm on CT was the significant indicator of pathological invasiveness >5 mm (i.e., IVA) ($P < 0.0001$; 95% confidence interval [CI], 0.681–0.915) (Fig. 5). Based upon ROC analysis, 48 cases were classified into 2 more groups: nodules with AIS ($n=22$) and nodules with MIA or IVA ($n=26$). The solid portion of more than 5.3 mm on CT was the significant indicator of pathological invasiveness (i.e., MIA or IVA) ($P < 0.0001$; 95% CI, 0.818–0.984) (Fig. 6).

4. Discussion

The current study demonstrated that significant TSCT findings of IVA to differentiate from AIS were irregular margin, air bronchiogram with disruption and/or irregular dilatation, and pleural indentation. Moreover, when the solid portion of nodule

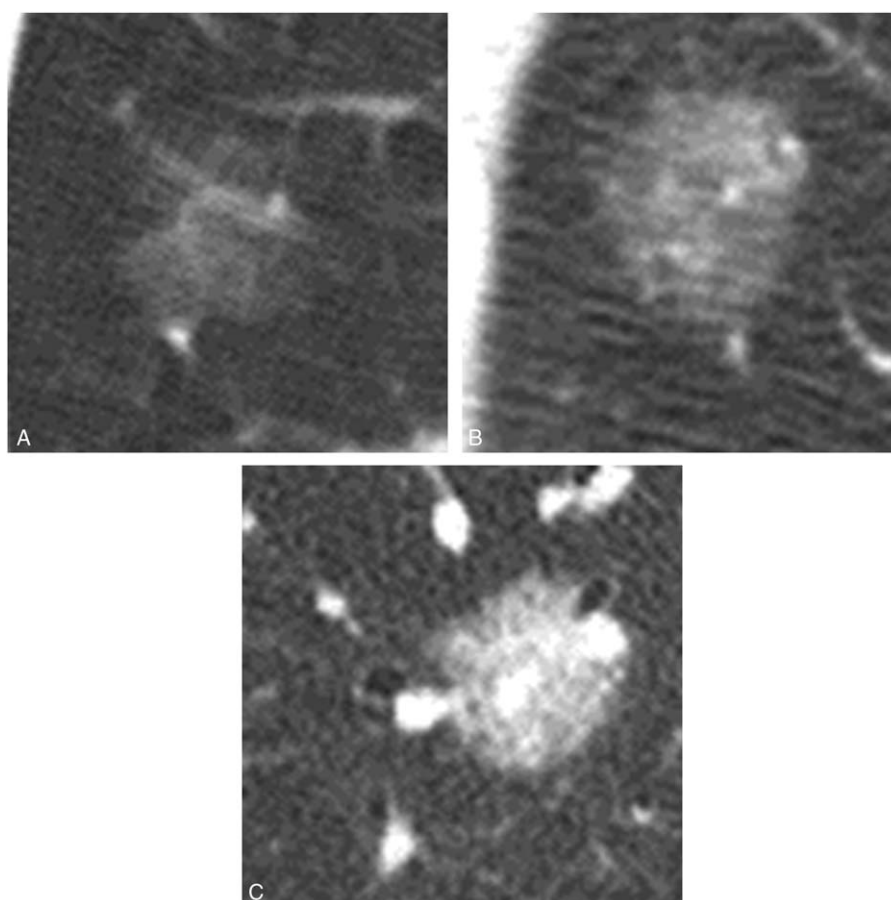

Figure 3. Classification of ground-glass nodule (GGN) by 3 ranges of Hounsfield unit (HU). Faint GGN (Ga): CT value is < -700HU. Intermediate GGN (Gb): CT value is from -700HU to -400HU. Dense GGN (Gc): CT value is >400HU.

was evaluated on TSCT, the longest solid portion from 5.3 to 7.3 mm might be the indicator to predict MIA or IVA. The longest solid portion >7.3 mm might be the indicator to predict IVA.

In this study, significant TSCT morphologic differentiators of AIS from IVA were proved. First, nonfaint margin was an important predictive finding of the pathological invasiveness. Most cases of IVA in the present study had external or internal convex (i.e., irregular margin). Generally, nodule margins in lung cancer could become lobulated because of the desmoplastic reaction.^[14] Lee et al^[6] demonstrated that nonlobulated border was significantly more frequent in preinvasive lesions. However, scrupulous attention is required to evaluate margins of nodules with mucinous components. Miyata et al^[15] demonstrated that it was difficult to differentiate some mucinous AIS and MIA from inflammatory nodules because of their lobulated margins or

poorly margined ground glass shadows. In the present study, both mucinous AIS and IVA showed polygonal margin like an inflammatory nodule because of a mucin pooling in the surrounding normal alveolar spaces. Second, air bronchogram is an important radiologic sign, which shows high suspicion of malignancy in a small peripheral lung nodule^[16]; an air bronchogram and/or bronchiologram was seen in 78% of patients with adenocarcinomas. In our study, air bronchiologram with disruption and/or irregular dilatation was significantly more prominent in IVA than AIS. Conversely, characteristics of air bronchogram in AIS may be without any disruptions and irregular dilatations. Kuhlman et al^[17] showed that bubble-like areas of low attenuation due to small air-containing bronchi within mass was characteristic enough to suggest the diagnosis of adenocarcinoma with lepidic growth. The evaluation of air

Table 1

Nodules classification according to their visual characteristics on TSCT imaging.

	GGN						Part-solid	Solid	Heterogeneous
	Ga	Gb	Gc	Ga + Gb	Ga + Gc	Gb + Gc			
AIS (n=22)	7	5	2	0	1	1	4	0	2
MIA (n=6)	0	0	0	0	0	1	3	2	0
IVA (n=20)	0	1	0	0	0	0	3	16	0

AIS = adenocarcinoma in situ, Ga = faint GGN, Gb = intermediate GGN, Gc = dense GGN, GGN = ground-glass nodule, IVA = invasive adenocarcinoma, MIA = minimally invasive adenocarcinoma.

Table 2

TSCT findings of each histology.

	AIS N=22	% Rates	MIA N=6	% Rates	IVA N=20	% Rates
Margin of nodule						
Faint	13*	59*	2	33	2*	10*
Polygonal	2*		0		2*	
Irregular margin: external convex	7*	41*	3	67	12*	90*
Irregular margin: internal convex	0*		1		4*	
Distribution of solid portion (in part-solid nodules)						
Peripheral	4	100	2	67	0	0
Nonperipheral	0	0	1	33	3	100
Distribution of air bronchiogram						
None	15†	68†	2	33	8†	40†
With D and/or ID	4†	18†	0	0	1†	5†
Without D and/or ID	3†	14†	4	67	11†	55†
Pleural indentation						
Absence	21‡	95‡	5	83	11‡	55‡
Presence	1‡	5	1	17	9‡	45‡

AIS = adenocarcinoma in situ, GGN = ground-glass nodule, IVA = invasive adenocarcinoma, MIA = minimally invasive adenocarcinoma, with D and/or ID = with disruption and/or irregular dilatation, without D and/or ID = without disruption and/or irregular dilatation.

There were significant differences between AIS and IVA: *faint and nonfaint margin ($P=0.0028$), †distribution of air bronchiogram ($P=0.0148$), and ‡pleural indentation ($P=0.0067$).

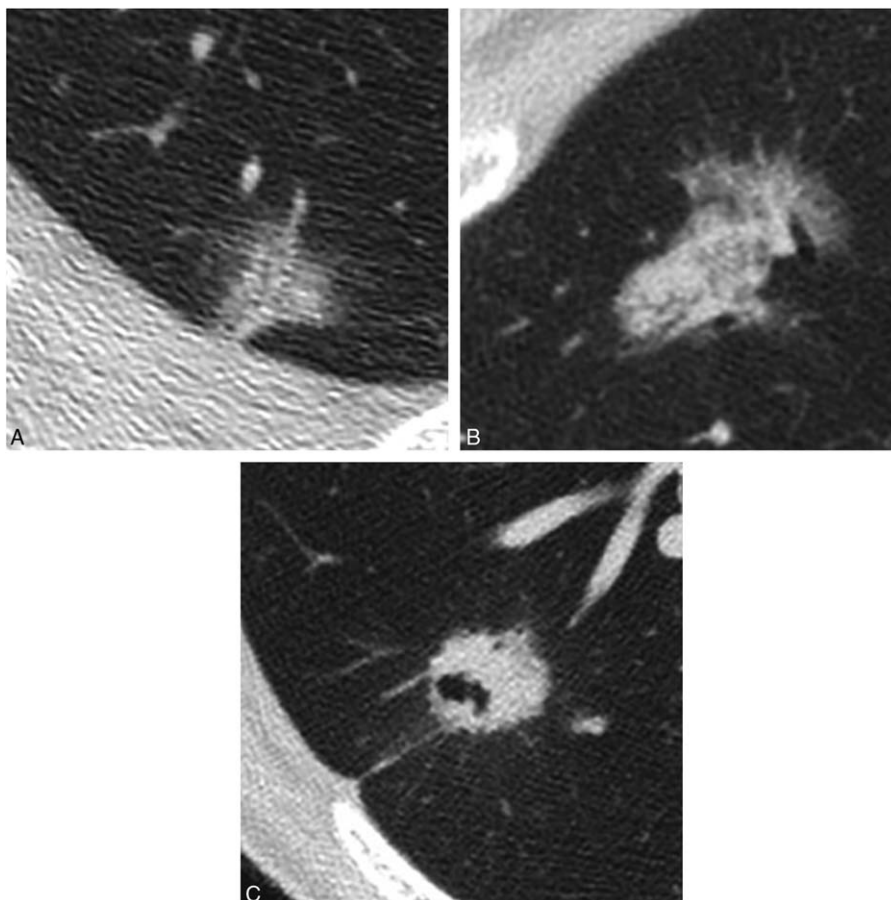

Figure 4. Each thin-section CT finding in 2 cases of adenocarcinoma in situ (AIS) and in 1 case of invasive adenocarcinoma (IVA). This nodule was histopathologically confirmed as AIS. CT image showed ground-glass nodule, which consisted of 2 kinds of ground-glass densities (Ga+Gc). (B) This nodule was histopathologically confirmed as AIS. CT image showed part-solid nodule, in which solid portion included air bronchiogram without any disruptions and irregular dilatations. Solid portion correlated to the pathological collapse area. (C) This nodule was histopathologically confirmed as IVA with acinar, papillary, and micropapillary cells. CT image showed irregular solid nodule including air bronchiogram with disruptions and irregular dilatations. Pleural indentation can be seen.

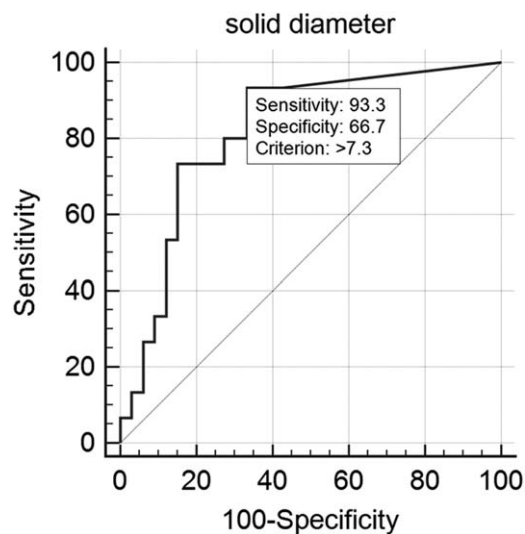

Figure 5. Receiver operating characteristic analysis for 2 groups: nodules with pathological invasiveness ≤ 5 mm ($n=33$) and >5 mm ($n=15$). Cutoff value of solid portion on thin-section CT was more than 7.3 mm to predict the pathological invasiveness >5 mm ($P<0.0001$): sensitivity, 93.3%; specificity, 66.7%.

bronchiogram in nodules might be useful for predicting pathological invasiveness. Third, pleural indentation was the important factor to differentiate IVA from preinvasive cancerous lesions, which was in accordance with previous studies.^[6,16]

Malignant behavior and prognosis of lung cancer can be predicted by the invasive component size.^[2,11,12,18,19] The determination of the optimized size of solid portion on CT which correlates to pathological invasive components will be desired. In this study, the cutoff of the solid portion on TSCT correlated to the pathological invasiveness >5 mm itself was

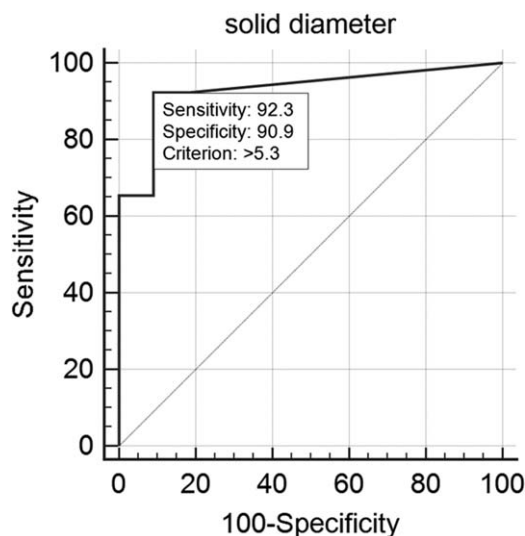

Figure 6. Receiver operating characteristic analysis for 2 groups: nodules with adenocarcinoma in situ ($n=22$) and nodules with minimally invasive adenocarcinoma (MIA) or invasive adenocarcinoma (IVA) ($n=26$). Cutoff value of solid portion on thin-section CT was more than 5.3 mm to predict the histological diagnosis (MIA or IVA) based on the pathological invasiveness ($P<0.0001$): sensitivity, 92.3%; specificity, 90.9%.

more than 7.3 mm. Moreover, the cutoff of the solid portion on TSCT correlated to the histological diagnosis based on the pathological invasiveness (i.e., MIA or IVA) was more than 5.3 mm. These cutoff sizes on TSCT might have the possibility of being larger than the size of the actual invasive component because solid components on CT include not only cancer cells but also myofibroblastic stroma, alveolar collapse, fibrosis, inflammatory cells, and mucus pathologically.^[20,21] Further analyses need to be performed in a different patient cohort. Prediction of pathological invasiveness using CT might be useful for selecting patients for limited surgery and adjuvant chemotherapy. Tsutani et al^[18] reported that candidates for adjuvant chemotherapy in Stage I lung adenocarcinoma have to be selected on the basis of the pathological invasive component size. Adjuvant chemotherapy would not be beneficial for patients with AIS or MIA and those with an invasive component size of 5 to 20 mm.

Our study had several limitations. First, our study was of retrospective nature; therefore, selection bias might have existed in this study. Second, only a small number of patients were included. Especially, only 6 cases of MIA were included in this study. This sample size might have been too small to get a reliable result. A study involving a larger number of patients is needed to validate our results. Third, we evaluated data using a multi-detector CT manufactured by only 1 company. It is then possible that results may vary using similar multidetectors developed by other companies. Fourth, some cases with mucinous component were included in our study. As genetic factors of lung cancers with and without mucinous components differ, only cases without any mucinous components would have been evaluated. Finally, the comparison of each of the maximum tumor dimensions in CT images and resectable lung cancers was not always accurate because lung specimens tended to collapse after resection. This is particularly noted in cases of GGN on CT. However, preventing alveolar collapse after resection would have been difficult.

In conclusion, IVA may be distinguished from AIS by irregular margin, air bronchiogram with disruption and/or irregular dilatation, and pleural indentation. A solid portion of the size of 5.3 to 7.3 mm on TSCT indicates MIA or IVA, and a solid portion >7.3 mm on TSCT indicates IVA. TSCT features may predict the pathological invasiveness. Validation of our findings with a larger number of patients is required.

References

- [1] Travis WD, Brambilla E, Noguchi M, et al. International Association for the Study of Lung Cancer/American Thoracic Society/European Respiratory Society international multidisciplinary classification of lung adenocarcinoma. *J Thorac Oncol* 2011;6:244–85.
- [2] Borczuk AC, Qian F, Kazeros A, et al. Invasive size is an independent predictor of survival in pulmonary adenocarcinoma. *Am J Surg Pathol* 2009;33:462–9.
- [3] Lee HJ, Lee CH, Jeong YJ, et al. IASLC/ATS/ERS International Multidisciplinary Classification of Lung Adenocarcinoma: novel concepts and radiologic implications. *J Thorac Imaging* 2012;27:340–53.
- [4] Travis WD, Brambilla E, Noguchi M, et al. Diagnosis of lung adenocarcinoma in resected specimens: implications of the 2011 International Association for the Study of Lung Cancer/American Thoracic Society/European Respiratory Society classification. *Arch Pathol Lab Med* 2013;137:685–705.
- [5] Naidich DP, Bankier AA, MacMahon H, et al. Recommendations for the management of subsolid pulmonary nodules detected at CT: a statement from the Fleischner Society. *Radiology* 2013;266:304–17.
- [6] Lee SM, Park CM, Goo JM, et al. Invasive pulmonary adenocarcinomas versus preinvasive lesions appearing as ground-glass nodules: differentiation by using CT features. *Radiology* 2013;268:265–73.

- [7] Zhang Y, Qiang JW, Ye JD, et al. High resolution CT in differentiating minimally invasive component in early lung adenocarcinoma. *Lung Cancer* 2014;84:236–41.
- [8] Wilshire CL, Louie BE, Manning KA, et al. Radiologic evaluation of small lepidic adenocarcinomas to guide decision making in surgical resection. *Ann Thorac Surg* 2015;100:979–88.
- [9] Austin JHM, Grag K, Aberle D, et al. Radiologic implications of the 2011 classification of adenocarcinoma of the lung. *Radiology* 2013;266:62–71.
- [10] Lee SM, Goo JM, Lee KH, et al. CT findings of minimally invasive adenocarcinoma (MIA) of the lung and comparison of solid portion measurement methods at CT in 52 patients. *Eur Radiol* 2015;25:2318–25.
- [11] Yim J, Zhu LC, Chiriboga L, et al. Histologic features are important prognostic indicators in early stages lung adenocarcinomas. *Mod Pathol* 2007;20:233–41.
- [12] Maeshima AM, Tochigi N, Yoshida A, et al. Histological scoring for small lung adenocarcinomas 2cm or less in diameter: a reliable prognostic indicator. *J Thorac Oncol* 2010;5:333–9.
- [13] Maclure M, Willett WC. Misinterpretation and misuse of the kappa statistic. *Am J Epidemiol* 1987;126:161–9.
- [14] Colby TV, Noguchi M, Henschke H, Travis WD, Brambilla HK, Muller-Hermelink K, et al. Adenocarcinoma. World Health Organization Classification of Tumours. Tumors of the Lung, Pleura, Thymus and Heart 1st ed. IARC Press, Lyon:2004;35–44.
- [15] Miyata N, Endo M, Nakajima T, et al. High-resolution computed tomography findings of early mucinous adenocarcinomas and their pathologic characteristics in 22 surgically resected cases. *Eur J Radiol* 2015;84:993–7.
- [16] Kuriyama K, Tateishi R, Doi O, et al. Prevalence of air bronchograms in small peripheral carcinomas of the lung on thin-section CT: comparison with benign tumors. *AJR Am J Roentgenol* 1991;156:921–4.
- [17] Kuhlman JE, Fishman EK, Kuhajda FP, et al. Solitary bronchioloalveolar carcinoma: CT criteria. *Radiology* 1988;167:379–82.
- [18] Tsutani Y, Miyata Y, Mimae T, et al. The prognostic role of pathologic The prognostic role of pathologic invasive component size, excluding lepidic growth, in stage I lung adenocarcinoma. *J Thorac Cardiovasc Surg* 2013;146:580–5.
- [19] Lee KH, Goo JM, Park SJ, et al. Correlation between the size of the solid component on thin-section CT and the invasive component on pathology in small lung adenocarcinomas manifesting as ground-glass nodules. *J Thorac Oncol* 2014;9:74–82.
- [20] Noguchi M. Stepwise progression of pulmonary adenocarcinoma—clinical and molecular implications. *Cancer Metastasis Rev* 2010;29:15–21.
- [21] Noguchi M, Morikawa A, Kawasaki M, et al. Small adenocarcinoma of the lung. Histologic characteristics and prognosis. *Cancer* 1995;75:2844–52.