Submit a Manuscript: http://www.f6publishing.com

World J Hepatol 2017 October 18; 9(29): 1141-1157

DOI: 10.4254/wjh.v9.i29.1141 ISSN 1948-5182 (online)

ORIGINAL ARTICLE

Prospective Study

Herbal Traditional Chinese Medicine and suspected liver injury: A prospective study

Dieter Melchart, Stefan Hager, Sabine Albrecht, Jingzhang Dai, Wolfgang Weidenhammer, Rolf Teschke

Dieter Melchart, Institute for Complementary and Integrative Medicine, University Hospital Zurich and University of Zurich, CH-8091 Zurich, Switzerland

Dieter Melchart, Wolfgang Weidenhammer, Competence Centre for Complementary Medicine and Naturopathy (CoCoNat), University Hospital Munich rechts der Isar, Technical University of Munich, D-80801 Munich, Germany

Stefan Hager, Sabine Albrecht, Jingzhang Dai, Hospital for Traditional Chinese Medicine, D-93444 Bad Kötzting, Germany

Jingzhang Dai, Beijing University of Chinese Medicine, Beijing 100029, China

Rolf Teschke, Department of Internal Medicine II, Division of Gastroenterology and Hepatology, Klinikum Hanau, Teaching Hospital of the Medical Faculty of the Goethe University, D-63450 Hanau, Frankfurt/Main, Germany

Author contributions: Melchart D had full access to all of the study data and takes full responsibility for the integrity of the data; Melchart D, Hager S, Albrecht S, Dai J and Weidenhammer W contributed to study conception and design; Melchart D, Hager S, Albrecht S, Dai J and Weidenhammer W contributed to acquisition of data; Melchart D, Hager S, Albrecht S, Dai J, Weidenhammer W and Teschke R contributed to analysis and interpretation of data; Melchart D, Weidenhammer W and Teschke R contributed to drafting of the manuscript; Melchart D, Hager S, Albrecht S, Dai J, Weidenhammer W and Teschke R contributed to critical revision of the manuscript; Melchart D, Weidenhammer W and Teschke R contributed to statistical analysis.

Institutional review board statement: All scientific activities are authorized and reviewed by an Academic Exchange Agreement between the Beijing University of Chinese Medicine and Technische Universität München.

Informed consent statement: All patients gave their written consent prior to the study inclusion on admission to the hospital.

Conflict-of-interest statement: Albrecht, Hager and Dai belong to the medical personnel of the TCM hospital in Bad Kötzting. Melchart is head of the scientific board of the TCM hospital in

Bad Kötzting taking part in voluntary service. None financial disclosure of all authors is declared.

Data sharing statement: No additional data are available.

Open-Access: This article is an open-access article which was selected by an in-house editor and fully peer-reviewed by external reviewers. It is distributed in accordance with the Creative Commons Attribution Non Commercial (CC BY-NC 4.0) license, which permits others to distribute, remix, adapt, build upon this work non-commercially, and license their derivative works on different terms, provided the original work is properly cited and the use is non-commercial. See: http://creativecommons.org/licenses/by-nc/4.0/

Manuscript source: Unsolicited manuscript

Correspondence to: Dieter Melchart, MD, Professor, Competence Centre for Complementary Medicine and Naturopathy (CoCoNat), University Hospital Munich rechts der Isar, Technical University of Munich, Kaiserstrasse 9, D-80801 Munich,

Germany. dieter.melchart@tum.de Telephone: +49-89-7266970 Fax: +49-89-72669721

Received: May 15, 2017

Peer-review started: May 27, 2017 First decision: July 11, 2017 Revised: July 26, 2017 Accepted: August 16, 2017 Article in press: August 17, 2017 Published online: October 18, 2017

Abstract

AIM

1141

To analyze liver tests before and following treatment with herbal Traditional Chinese Medicine (TCM) in order to evaluate the frequency of newly detected liver injury.

METHODS

Patients with normal values of alanine aminotransferase



(ALT) as a diagnostic marker for ruling out pre-existing liver disease were enrolled in a prospective study of a safety program carried out at the First German Hospital of TCM from 1994 to 2015. All patients received herbal products, and their ALT values were reassessed 1-3 d prior to discharge. To verify or exclude causality for suspected TCM herbs, the Roussel Uclaf Causality Assessment Method (RUCAM) was used.

RESULTS

This report presents for the first time liver injury data derived from a prospective, hospital-based and large-scale study of 21470 patients who had no liver disease prior to treatment with herbal TCM. Among these, ALT ranged from 1 × to < 5 × upper limit normal (ULN) in 844 patients (3.93%) and suggested mild or moderate liver adaptive abnormalities. However, 26 patients (0.12%) experienced higher ALT values of \geq 5 × ULN (300.0 \pm 172.9 U/L, mean \pm SD). Causality for TCM herbs was RUCAM-based probable in 8/26 patients, possible in 16/26, and excluded in 2/26 cases. Bupleuri radix and Scutellariae radix were the two TCM herbs most commonly implicated.

CONCLUSION

In 26 (0.12%) of 21470 patients treated with herbal TCM, liver injury with ALT values of \geq 5 × ULN was found, which normalized shortly following treatment cessation, also substantiating causality.

Key words: Traditional Chinese Medicine; Herbal medicine; Liver injury; Roussel Uclaf Causality Assessment Method; Herb induced liver injury

© **The Author(s) 2017.** Published by Baishideng Publishing Group Inc. All rights reserved.

Core tip: Worldwide research on herbal medicine safety is still limited. Adverse effects are range from clinically not relevant to more severe ones including suspected liver injury. We conducted a prospective hospital-based study to report the number of new liver injury in patients with no liver disease prior to treatment with herbal Traditional Chinese Medicine. Liver injury was detected in 26/21470 patients (0.12%) with alanine aminotransferase values of $\geq 5 \times$ upper limit normal. The Roussel Uclaf Causality Assessment Method assessed the causality of suspected cases and showed a causality level of "possible" for the majority of the liver injury cases.

Melchart D, Hager S, Albrecht S, Dai J, Weidenhammer W, Teschke R. Herbal Traditional Chinese Medicine and suspected liver injury: A prospective study. *World J Hepatol* 2017; 9(29): 1141-1157 Available from: URL: http://www.wjgnet.com/1948-5182/full/v9/i29/1141.htm DOI: http://dx.doi.org/10.4254/wjh.v9.i29.1141

INTRODUCTION

Traditional Chinese Medicine (TCM) with the focus on

its herbal constituents is an individual treatment option with growing worldwide popularity[1,2], despite still insufficiently documented efficacy[3] and known adverse reactions^[4,5]. In particular, the risk of liver injury in patients under therapy using TCM herbs has appeared as a major problem for many decades^[6]. This issue has been known at least since 1983^[7] and is in line with many subsequent case reports and case series[8-15]. However, there have been attempts to downgrade the hepatotoxic risk of herbal TCM but such proposals were vague and rejected since no proof for this claim was provided^[16]. Other problems were recognized as variables, which confounded establishing valid causality[17-19]. Among these variables were co-medication with other herbal products or synthetic, potentially hepatotoxic Western drugs, low case data quality, incomplete consideration of alternative causes, and questionable quality of herbal TCM products. Indeed, some herbal TCM products are confronted with problems of misidentified herbs, impurities, pesticides, heavy metals, or adulteration by Western drugs to enhance or provide efficacy^[20-24].

Other challenges included the fact that not all publications used a sophisticated, robust causality assessment method. Nevertheless, Roussel Uclaf Causality Assessment Method (RUCAM)^[25] was successfully applied in many cases of suspected liver injury by TCM herbs^[25,26], including as examples some more recent $\mathsf{reports}^{[9,27\text{-}31]}.$ Further, there was also uncertainty as to whether the observed liver disease could have been present prior to the initiation of the TCM use rather than caused by the herbal TCM therapy itself. Meeting the objections regarding pre-existing liver disease would have required an analytical approach whereby a study protocol is prospectively applied to patients without any liver disease, in whom therapy with herbal TCM is intended and liver tests can be analyzed under such treatment conditions. In patients with new abnormal liver tests under the therapy, causality for the suspected herbal TCM product can easily be assessed using RUCAM. So far, such a systematic prospective, large-scale investigation has not been published on liver-healthy individuals, at least not in the scientific literature available in the English language.

In this report, we present for the first time liver injury data derived from a prospective, hospital-based and large-scale study of 21470 patients, who had no liver disease prior to treatment by herbal TCM. This study focused on the effect of herbal TCM use on the liver integrity of patients with normal liver test results of alanine aminotransferase (ALT), used as a diagnostic biomarker to exclude liver disease. Since this study followed a strict protocol and was conducted under clinical conditions, the risk of confounding variables appeared low and should provide valid data.

MATERIALS AND METHODS

Study design

TCM study cohort: To assess to what extent herbal



TCM treatment leads to liver injury, we designed a protocol for a prospective study in consecutive patients, who were admitted to the Hospital for TCM in Bad Kötzting, Germany. Hospital admission was commonly arranged by patients' general practitioners or medical specialists with the intention of a TCM-based therapy. No restrictions on admission exist for patients residing in Germany, as hospital costs are covered by most German statutory sickness funds. Treatment modalities including indications, choice of specific herbal TCM products, daily dosage, and duration of therapy are based on the recommendations of the Beijing University of Chinese Medicine (BUCM), China^[32,33].

Included in the TCM study cohort were all inpatients with normal ALT values on admission or the following day, who had received treatment with TCM herbs during their hospital stay, and were discharged between January 1, 1994, and December 31, 2015. Initial ALT results were obtained along with a routine blood sampling analysis. The inclusion criteria of normal serum ALT activities on admission ensured a lack of a preexisting liver disease that could later confound the potential diagnosis of liver injury along with herbal TCM treatment. For reasons of transparency, these patients represent the TCM study cohort. ALT was chosen as a specific diagnostic biomarker to clearly exclude or establish a liver disease^[25,34]. Patients with increased ALT values on admission were excluded from the study.

To ensure the good medical care of the patients, six German hospital physicians and eight Chinese physicians who trained at the University of Chinese Medicine in Beijing were in charge of the patients at the 80-bed TCM hospital^[35]. Also included in the team was a pharmacist. On admission, hospital physicians provided a complete physical examination for all patients and recorded their past medical history. They also assessed all normal and elevated laboratory values and documented these together with any adverse or medical event during hospitalization in a standardized adverse event record as part of a hospital-based safety and quality assurance program. During the last three days before discharge, the occurrence of liver injury was tested using serum ALT as the appropriate diagnostic tool.

Treatment with TCM was carried out with TCM herbs, given as decoctions from raw materials^[36,37]. Overall TCM treatment may also include acupuncture, Chinese manual therapy, and relaxation therapy, as outlined previously^[19,35]. Western therapies were continued or prescribed if necessary. Details of prescriptions, each single Western drug, all specific TCM treatment modalities, and the duration of treatment were documented systematically in the hospital files.

Herbal TCM products were obtained from China^[38,39]. Prior to use in patients, all herbal TCM products delivered to the hospital underwent a comprehensive preclinical drug control program under the guidance of the Center for Drug Research of the Ludwig-Maximilian University Munich and other drug control centers in

China. For herbal TCM product quality and safety assessment, established methods were used that included HPLC, colored TLC photographs, and botanical authenticity proof^[40]. This approach aimed to reduce the risk of possible falsification of the herbal products and to ensure concentrations of heavy metals, aflatoxins, and microbial contamination were within the allowed limits. Some of the herbal products were thus rejected for human use before being prescribed to any patient, mostly due to a lack of pharmaceutical quality criteria or detection of contaminants outside the regulatory requirements. All herbal TCM products were also analyzed for microbial contamination^[41].

Liver injury study cohort: The liver injury cohort consists of and is limited to those patients of the TCM study cohort who experienced liver injury in connection with treatment with TCM herbs. Liver injury is defined by an elevated serum ALT activity of at least 5 × upper limit normal (ULN) in patients with normal ALT values on admission^[25]. Case data of this liver injury cohort were recruited by further scrutinizing the files and adverse event reports supplied by the hospital physicians. Case identification covers age, sex, diagnosis, past medical history, treatment with herbal TCM drugs and conventional drugs, a course of laboratory data, and any adverse or medical event during hospitalization. The case details were recorded and summarized in individual narratives as part of the patients' hospital documents.

For patients identified with newly emerging liver injury, the suspected herbal TCM products were analyzed and closely reviewed. The aim was to highlight TCM medications that might be associated with an increased risk of liver injury. As this safety analysis of herbal TCM drugs was an outcome study within a routine quality assurance program, approval by an ethical review board was not requested. All patients on admission provided informed written consent prior to study enrollment.

Causality assessment using RUCAM

In line with a previous report^[19] and the recommendations of the Chinese Society of Hepatology (GSH)[42], a causality assessment of herb induced liver injury (HILI) for individual cases and herbal TCM products was achieved using RUCAM^[25]. This is the most commonly used liver-specific, and validated tool for liver injury cases, and a standard form was used to extract core elements of RUCAM^[25]. This assessment requires the initial evaluation of liver injury criteria and its pattern in each suspected case. The core elements of RUCAM include: The time period from the beginning until the cessation of herb intake in relation to disease onset or from the cessation of herb use to the onset of the liver injury; de-challenge characteristics with a course of ALT values after cessation or continuation of the herb use; risk factors such as alcohol abuse, age and pregnancy; co-medication with synthetic drugs or other



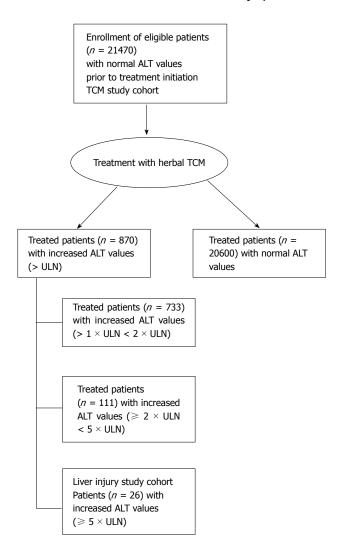

Figure 1 Flow chart of increased alanine aminotransferase values of patients treated at the Traditional Chinese Medicine Hospital Bad Kötzting between 1994 and 2015. TCM: Traditional Chinese Medicine; ALT: Alanine aminotransferase; ULN: Upper limit normal.

herbs; search for alternative causes with special care for all hepatitis types; available information on previous herbal hepatotoxicity; and response to unintentional reexposure. RUCAM was performed for the hepatocellular type of injury, and scoring was independently conducted by three hospital physicians (Stefan Hager, Sabine Albrecht, Dieter Melchart). Final RUCAM scores commonly range from -5 to + 14 points and the resulting causality levels are defined as follows: \leqslant 0 points, excluded causality; 1-2, unlikely; 3-5, possible; 6-8, probable; and \geqslant 9, highly probable $^{[25]}$.

RESULTS

Flowchart

The inclusion criteria of the TCM study cohort were strict, especially the criterion of normal ALT values on admission and before the initiation of the treatment with herbal TCM. During the study period from 1994 to 2015, overall, 21896 patients were admitted to the hospital, but 426 patients of these had increased ALT

Table 1 Traditional Chinese Medicine study cohort with elevated values of alanine aminotransferase as multiples of upper limit normal

ALT as multiples of the ULN	Patients (n) with ALT elevation
Total > 1 × ULN < 2 × ULN	733
$\geq 2 \times ULN < 3 \times ULN$	71
\geqslant 3 × ULN < 4 × ULN	32
$\geq 4 \times ULN < 5 \times ULN$	8
$Total \ge 2 \times ULN < 5 \times ULN$	111
\geq 5 × ULN < 6 × ULN	6
$\geq 6 \times ULN < 7 \times ULN$	2
$\geq 7 \times ULN < 8 \times ULN$	4
$\geq 8 \times ULN < 9 \times ULN$	3
\geqslant 9 × ULN < 10 × ULN	2
≥ 10 × ULN	9
Total ≥ 5 × ULN	26
Total number of elevated values of	870
ALT	

ALT: Alanine aminotransferase; ULN: Upper limit normal.

values and were not eligible for inclusion in the study, which corresponds to 1.91%. Consequently, 21470 patients fulfilled the inclusion criteria of the TCM study cohort and were treated with herbal TCM (Figure 1). Among these patients of the TCM study cohort, ALT values remained in the normal range in 20600 patients (95.94%) under the TCM treatment. However, treatment led in 733 patients (3.41%) to abnormal ALT values (> 1 × ULN < 2 × ULN), in 111 patients (0.51%) to ALT values of \geq 2 × ULN < 5 × ULN, and 26 patients (0.12%) showed ALT \geq 5 × ULN, representing the liver injury study group (Figure 1).

TCM study cohort

ALT abnormalities with values in a range from 2 \times up to 5 \times ULN observed in 111 patients in the TCM study cohort are clearly caused by the herbal TCM treatment (Figure 1 and Table 1), with a preference of the ALT range between 2 \times and 3 \times ULN (Table 1). These small increases are commonly without clinical relevance and likely due to metabolic adaptation caused by events associated with the metabolism of TCM plant chemicals.

Analysis of the TCM study cohort showed that the age was 52.7 ± 14.0 years (mean \pm SD), and females accounted for 71.9% (Table 2). All patients in this cohort suffered for about 7.8 years (median) from chronic disorders that led to hospital admission (Table 2).

Chronic diseases or health conditions prevailed in the patients of the TCM study cohort (Table 2), whereby the majority experienced psychosomatic diseases as well as chronic pain syndromes. Additional diagnoses were, for example, hypertension and sleep disturbance. Herbal TCM decoctions were provided with four to five prescriptions of about 11 TCM herbs (ranging from a minimum of 6 to a maximum of 19 different herbs) per prescription during the hospital stay. The dosage of each herb was 6-15 g/d. The total

Table 2 Comparison of Traditional Chinese Medicine study cohort with liver injury study cohort

Parameter	TCM study cohort	Liver injury study cohort	P (difference between both cohorts)
Patients (n)	21470	26	
ALT (U/L, mean \pm SD)	NA	300.0 ± 172.9	
Females (%)	71.9	84.6	NS
Age (yr, mean \pm SD)	52.7 ± 14.0	57.6 ± 10.5	NS
Chronic diseases (%)	58.9	66.6	NS
Duration of complaints (yr, median)	7.8	8.5	NS
Duration of herbal TCM treatment (d, median, range)	20 (8-77)	19.5 (7-28)	NS
Total dosage of herbal TCM (g, mean, range)	$88 \pm 18 \ (18-208)$	95 ± 30 (43-155)	< 0.05
Hospital stay (d, mean ± SD)	26.2 ± 5.2	26.1 ± 4.0	NS

NA: Not available; NS: Not significant; ALT: Alanine aminotransferase; TCM: Traditional Chinese Medicine.

daily dosage per prescription was mean 88 ± 18 g (range 18-208), provided by two dosages a day.

Liver injury study cohort

The liver injury study cohort consisting of 26 patients with serum ALT $\geqslant 5 \times$ ULN (Table 1) merits further consideration (Table 2). Compared with the large TCM study cohort, patients in the liver injury study cohort were older (52.7 \pm 14.0 years vs 57.6 \pm 10.5 years) and contained a higher percentage of women (71.9% vs 84.6%), whereas the duration of the hospital stay was similar in both cohorts (Table 2). There is a long list of indications for herbal TCM treatment in the patients in the liver injury study group, along with individual TCM herbs that were used as medication (Table 3). For these patients with confirmed liver injury, details are given for maximum ALT values, which range from 140 U/L to 1052 U/L (Table 3).

TCM herbs were rarely applied as a mono-preparation, but mostly as mixtures consisting of several herbs adding up to 35 different drugs during the patients' four-week stay. The daily dosage was 95 \pm 30 g and thus slightly higher than in the TCM study cohort (Table 2). Among the many herbal TCM used by the 26 patients in the liver injury cohort, Bupleuri radix and Scuterllariae radix were the two TCM herbs most frequently implicated in liver injury, with variable RUCAM-based causality gradings. Most of the patients received one to six TCM drugs that were associated with potential liver injury as evidenced from the scientific literature, *e.g.*, one patient (case 8) received six potentially hepatotoxic herbal TCM drugs during their hospital stay (Table 4).

Narratives

Narratives are essential for case details including treatment conditions and are presented for reasons of transparency and possible re-evaluation by peers or regulatory agencies. The narratives were documented in the hospital case records and are provided for all 26 patients in the liver injury study cohort (Table 5). In only one patient (case 8), none of the potential hepatotoxic TCM herbs was prescribed. Half of the patients were also under co-medication with synthetic drugs, initiated

prior to admission, and only a few of these drugs are known for their hepatotoxic potential. The RUCAM analysis excluded all co-medicated drugs as the cause of liver injury in the cases under consideration (Table 5).

Among the liver injury study cohort, 12/26 (46%) of the patients experienced one or more gastro-intestinal symptoms such as abdominal pain, diarrhea (6/12), nausea (4/12), vomiting (3/12), and intestinal colicky cramps (3/12) (Table 2). These symptoms are most likely the result of incipient liver injury due to herbal TCM and may be interpreted as a clinical warning signal. Following the discontinuation of herbal TCM treatment, the symptoms rapidly vanished and ALT values normalized in virtually all patients in the liver injury study cohort.

RUCAM-based causality assessment and grading

For all 26 cases in the liver injury study cohort, causality for the used herbal TCM and co-medicated synthetic drugs used was assessed using RUCAM. RUCAM-based causality for TCM herbs was probable in 8/26 patients, possible in 16/26, and excluded in 2/26 cases. All details are presented to facilitate thorough information and reassessment by other groups or regulators (Table 6).

Assessing causality in the 26 cases is indeed challenging, but RUCAM can handle this condition fairly well. All patients used a mixture of several TCM herbs (Table 5). The exposure conditions of the suspected herbs are identical, especially regarding start of use and discontinuation. Therefore, basic causality gradings should be identical, unless some herbs have a record of known previous liver injury, which gives two extra RUCAM points, as compared to other herbs without such records, which do not allow two extra points. Therefore, differences in causality grading for TCM herbs can be achieved considering the criteria of known hepatotoxicity. In the absence of such criteria, causality must be attributed to all the herbs together that were used, without the possibility of differentiating between the various herbs. Some patients in the liver injury study cohort also used conventional drugs, which were prescribed either before they were included in the study or during hospitalization. RUCAM was also applied to

Table 3 Indication for treatment, maximum value of alanine aminotransferase, suspected Traditional Chinese Medicine herbs and Roussel Uclaf Causality Assessment Method-based causality grading in liver injury cases 1-26

Cases	Indication for TCM treatment	Maxi-mum ALT (U/L)	Suspected TCM herbs	RUCAM-based causality
Patient 1	Asthma	341	Bupleuri radix	Possible (score +4)
	Depression		Glycyrrhizae radix Scutellariae radix	
	Lower back pain syndrome			
Patient 2	Posttraumatic paralysis of both	140	Bupleuri radix	Possible (score +3)
	legs		Glycyrrhizae radix	
			Scutellariae radix	
Patient 3	Chronic bronchitis	234	Bupleuri radix	Probable (score +7)
	Emphysema		Ephedrae herba	
	Sleeping disorder		Glycyrrhizae radix	
Dationt 1	Chuania miamaina	160	Scutellariae radix	Duahahla (agana 16)
Patient 4	Chronic migraine	168	Bupleuri radix Glycyrrhizae radix	Probable (score +6)
Patient 5	Post herpes zoster state	330	Bupleuri radix	Excluded (score -1)
i diletti o	Hypertension	300	Dictamni radicis cortex	Excluded (Score 1)
	Diabetes mellitus		Scutellariae radix	
Patient 6	Chronic migraine	530	Bombyx batryticatus (t)	Possible (score +3)
	Cervico-brachial pain syndrome		Psoraleae fructus (semen)	,
	Low back pain syndrome		Scutellariae radix	
	Diarrhoea			
Patient 7	Lumbosacral plexus syndrome	132	Bupleuri radix	Possible (score +5)
	Cervicobrachial pain syndrome		Dictamni radices cortex	
			Ephedrae herba	
			Scutellariae radix	
Patient 8	Polyneuropathy	193	Decoction; none identified suspected herb	Possible (score +3)
Patient 9	Polymyalgia rheumatica	162	Bupleuri radix	Possible (score +4)
D (') 10	Fibromyalgia	105	Scutellariae radix	D 11 / 10)
Patient 10	Chronic migraine Tension headache	195	Bombyx batryticatus (t) Bupleuri radix Meliae toosendan fructus	Possible (score +3)
	rension neadache		Scutellariae radix	
Patient 11	Difficulty of walking	325	Glycyrrhizae radix	Excluded (score -1)
i aticiti 11	Polyneuropathy	323	Glycyllinzac radix	Excluded (Score -1)
	Low back pain syndrome			
Patient 12	Chronic fatigue	751	Meliae toosendan fructus	Probable (score +7)
	Depressive episodes			,
	Gastrointestinal symptoms			
Patient 13	Low back pain syndrome	389	Cassiae semen	Possible (score +5)
	Sleeping disorder			
Patient 14	Chronic osteomyelitis	1052	Meliae toosendan fructus Scutellariae radix	Probable (score +7)
Patient 15	Chronic fatigue	290	Bupleuri radix	Possible (score +4)
	Chronic cephalgia		Meliae toosendan fructus Scutellariae radix	
Patient 16	Lichen sclerosus	715	Bombyx batryticatus (t)	Possible (score +5)
	Cervical spondylosis		Bupleuri radix	
n	a		Scutellariae radix	D 1 11 (
Patient 17	Chronic migraine	252	Bombyx batryticatus (t)	Probable (score +6)
	Depression		Bupleuri radix	
			Cassiae semen	
D-1:10	Constitution of the constitution	222	Scutellariae radix	Du-1-1-1- (+ ()
Patient 18	Spondylosis cervicalis	233	Bombyx batryticatus (t)	Probable (score +6)
	Depression		Bupleuri radix Scutellariae radix	
Patient 19	Migraine Carcinophobia	249	Bombyx batryticatus (t)	Probable (score +6, 2011)
(2011)	Tinnitus	41/	Bupleuri radix	110000010 (30010 10, 2011)
(2011)	Allergic sensitivity syndrome	295	Ephedrae herba	Probable (score +7, 2014)
, ,	8 9		Puerariae radix	(3 3 3 7 7 7 7 7 7 7 7 7 7 7 7 7 7 7 7
			Polygoni multiflora caulis	
			Scutellariae radix	
Patient 20	Migraine	207	Bupleuri radix	Possible (score +4)
	Lower back pain syndrome		Ephedrae herba	, ,
	Depressive episodes		Glycyrrhizae radix	
			Polygoni cuspidate rhizoma	
			Scutellariae radix	
Patient 21	Neurasthenia	221	Bupleuri radix	Possible (score+5)
	Fibromyalgia		Glycyrrhizae radix	
			Rhei radix et rhizoma	
			Scutellariae radix	

Patient 22	Tension headache Somatoform pain disorder Polyarthritis	361	Glycyrrhizae radix Scutellariae radix	Possible (score +3)
Patient 23	Alopecia cranialis totalis Hashimoto-Thyroiditis	268	Bupleuri radix Polygoni multiflori radix Psoraleae fructus (semen)	Possible (score +4)
Patient 24	Chronic migraine Depression	210	Bombyx batryticatus (t) Bupleuri radix Polygoni multiflori caulis Scutellariae radix	Probable (score +6)
Patient 25	Chronic pain syndrome	359	Bupleuri radix Scutellariae radix	Possible (score +5)
Patient 26	Somatization Gastrointestinal symptoms	182	Bupleuri radix Glycyrrhizae radix Meliae toosendan fructus Scutellariae radix	Possible (score +3)

For ALT until 2002, the normal range was $\leqslant 24$ U/L for males and females, thereafter $\leqslant 35$ U/L for females and $\leqslant 50$ U/L males. Causality levels are as follows: $\leqslant 0$ points, excluded causality; 1-2, unlikely; 3-5, possible; 6-8, probable; and $\geqslant 9$, highly probable. TCM: Traditional Chinese Medicine; RUCAM: Roussel Uclaf Causality Assessment Method.

Table 4 Frequency of herbal Traditional Chinese Medicine use in patients with liver injury with Traditional Chinese Medicine herbssuspected to cause and case number correlation to Roussel Uclaf Causality Assessment Method based causality grading

Potentially hepatotoxic TCM herbs	Total herbs (n)	RUCAM-based causality grading: Probable Cases	RUCAM-based causality grading: Possible Cases	RUCAM-based causality grading: Excluded Cases					
Bombyx batryticatus(t)	7	17, 18, 19, 24	6, 10, 16						
Bupleuri radix	19	3, 4, 17, 18, 19, 24	1, 2, 7, 9, 15, 16, 17, 20 21, 23, 25, 26	5					
Cassiae semen	2	17	13						
Dictamni radicis cortex	2		7	5					
Ephedrae herba	4	3, 19	7, 20						
Glycyrrhizae radix	9	3, 4	1, 2, 20, 21, 22, 26	11					
Meliae toosendan	5	12, 14	10, 15, 26						
Polygoni cuspidate rhizoma	1		23						
Polygoni multiflori caulis	2	19, 24							
Polygoni multiflori radix	1		23						
Psoraleae fructus (semen)	1		23						
Puerariae radix	1	19							
Rhei radix et rhizoma	1		21						
Scutellariae	20	3, 14, 17, 18, 19, 24	1, 2, 6, 7, 9, 10, 15, 16,	5					
radix			20, 21, 22, 25, 26						

 $TCM: Traditional\ Chinese\ Medicine;\ RUCAM:\ Roussel\ Uclaf\ Causality\ Assessment\ Method.$

these co-medicated drugs, which may differ regarding their previous hepatotoxicity and their duration of use. However, it is unlikely that drugs may have caused the increases of ALT during the hospitalization since at the time of inclusion in the study, the ALT values were normal.

DISCUSSION

This report provides liver injury data derived from a prospective, hospital-based and large-scale study of 21470 patients, who had no liver disease prior to treatment with TCM herbs for the first time. Clinically relevant liver injury with ALT \geqslant 5 × ULN developed in 26 patients (0.12%) (Figure 1 and Tables 1-5). These data suggest that TCM herbs carry a risk of liver injury in line with other reports^[9,27,28,43] and concomitantly dismiss contrarian claims that TCM herbs lack hepa-

totoxic potency^[16]. However, the surprisingly low frequency of liver injury caused by herbal TCM in this study (Figure 1) is at a variance with several reports implying that liver injury cases due to these herbs occur at a high frequency [2,9,11,17,19,27,28,43]. The rarity of liver injury cases found in the present investigation may be explained by the strict study protocol: (1) prospective rather than retrospective study approach; (2) valid exclusion of pre-existing liver disease prior to the start of the therapy with TCM herbs; (3) hospital-based treatment with specifically trained TCM physicians from Germany and China; (4) use of good quality TCM herbal products specifically ascertained by appropriate analyses; (5) therapy with a median of 19.5 d, avoiding prolonged treatment; (6) selective inclusion in the study only of those patients meeting the liver injury criteria ALT \geq 5 × ULN; and (7) causality assessment using RUCAM and ascertaining ALT dechallenge following



Table 5 Narratives of the cases 1-26 of the liver injury study cohort

Patients	Narratives
Case 1	Patient with asthma (ICD-9 493.9), chronic low back pain (ICD-9 724.2), and reactive depression (ICD-9 300.4) treated with TCM
male	decoctions with 8 drugs for 23 d: Angelicae sinensis radix, Asari herba, Astragali radix, Atractylodis macrocephalae rhizoma,
51 yr	Bupleuri radix, Glycyrrhizae radix, Paeoniae rubrae radix, Poria (parts), Scutellariae radix. Total daily dose: 80 g. Co-medication
(1994)	theophylline, fluocortolon. No alcohol abuse. Adverse events: nausea after drinking the decoction. ALT 293 U/L. First control after 5 d:
	ALT 341 U/L. Second control 14 d after discharge: ALT 17 U/L. No hepatitis serology
	RUCAM-based causality for Bupleuri radix, Glycyrrhizae radix and Scutellariae radix: Possible (score +4)
Case 2	Patient suffered from unclear paralytic symptoms in both legs after trauma (ICD-9 344). Herbal TCM treatment with 9 drugs:
male	Angelicae sinensis radix, Asari herba, Astragali radix, Atractylodis macrocephalae rhizoma, Bupleuri radix, Glycyrrhizae radix,
73 yr	Paeoniae rubrae radix, Poria (Stücke), Scutellariae radix for 22 d. Total daily dose: 60 g. Co-medication: digoxine, carbochol,
(1994)	nitrofurantoin, and sulfadiazine. No alcohol abuse. No adverse event symptoms. At discharge: ALT 140 U/L. First control 3 d later:
	ALT 100 U/L. Second control 3 wk later: ALT 22 U/L. No hepatitis serology PUCAM based causality for Buplayri radiy. Chayrebigae radiy and Scutallariae radiy. Possible (core ±2)
Case 3	RUCAM-based causality for Bupleuri radix, Glycyrrhizae radix, and Scutellariae radix: Possible (score +3) Patient with chronic bronchitis (ICD-9 491), emphysema (ICD-9 492), and sleeping disorder (ICD-9 780.50) was treated with herbal
female	TCM decoctions (10 drugs) for 26 d: Angelicae sinensis radix, Asari herba, Astragali radix, Atractylodis macrocephalae rhizoma,
68 yr	Bupleuri radix, Ephedrae herba, Glycyrrhizae radix, Paeoniae rubrae radix, Poria (Stücke), Scutellariae radix. Total daily dose: 80 g.
1995	No co-medication. No alcohol abuse. No adverse event symptoms. ALT at discharge: 234 U/L. First control at 4 wk after discharge:
	ALT 7 U/L. No hepatitis serology
	RUCAM-based causality for Bupleuri radix, Ephedrae herba, Glycyrrhizae radix, and Scutellariae radix: Probable (score +7)
Case 4	Patient with migraine (ICD-9 346.0) was treated for 28 d with the following herbal TCM decoctions (15 drugs): Angelicae dahuricae
female	radix, Angelicae sinensis radix, Armeniacae amarum semen, Asari herba, Bupleuri radix, Codonopsis pilosulae radix, Evodiae
47 yr	fructus, Forsythiae fructus, Glycyrrhizae radix, Isatidis radix, Ligustici chuanxiong rhizoma, Ligustici rhizoma, Lonicerae flos,
(1996)	Platycodi radix, Prunellae spica. Total daily dose: 130 g. No comedication. No alcohol abuse. No adverse event symptoms. ALT at
	discharge 168 U/L. At control 4 wk later: 18 U/L; Hepatitis serology post increased ALT detection: anti-HAV (IgM/IgG) negative;
	HBs-Ag negative; anti-HBs negative; anti-HBc (IgM/IgG) negative
	RUCAM-based causality for Bupleuri radix and Glycyrrhizae radix: Probable (score +6)
Case 5	Patient with post herpes zoster state (ICD-9 053.13), hypertension (ICD-9 401), diabetes mellitus (ICD-9 250) was treated for 12 d with
male	11 herbal TCM decoctions: Bupleuri radix, Chebulae fructus, Dictamni radicis cortex, Gentianae macrophyllae rhizoma, Margaritifera
77 yr	usta concha (t), Moutan radicis cortex, Myristicae semen, Paeoniae rubrae radix, Rehmanniae radix, Scutellariae radix, Sophorae
(1998)	flavescentis radix. Total daily dose: 110 g. Co-medication with potentially hepatotoxic drugs: zolpidem, anti-factor 10 Xa-activity. No
	alcohol abuse. Adverse event symptoms: Fever 38.6 °C, erythema, and transient scleral jaundice. At discharge ALT of 330 U/L, at control 12 wk after discharge < 24 U/L. No hepatitis serology
	RUCAM-based causality for Bupleuri radix, Dictamni radicis cortex, and Scutellariae radix: Excluded (score -1)
Case 6	Patient Suffered From Chronic Migraine (ICD-9 346), Cervico-Brachial Pain Syndrome Left Side (ICD-9 723.3), Lower Back Pain
female	Syndrome (ICD-9 724.2), And Diarrhea (ICD-9 787.91) Without Clear Gastrointestinal Diagnosis Since 4 yr. Herbal TCM Medication
60 yr	(22 Drugs) As Decoction For 22 D: Angelicae Dahuricae Radix, Astragali Radix, Atractylodis Rhizoma, Bombyx Batryticatus (T),
(1999)	Chrysanthemi Flos, Cicadae Periostracum (T), Cinnamomi Ramulus, Citri Reticulatae Pericarpium, Codonopsis Pilosulae Radix,
	Coicis Semen, Euryales Semen, Evodiae Fructus, Ligustici Rhizome, Lycopi Herba, Moutan Radicis Cortex, Myristicae Semen,
	Pinelliae Praeparatae Rhizome, Poria (Parts), Psoraleae Fructus (Semen), Punicae Granati Pericarpium, Rehmanniae Praeparatae
	Rhizome, Scutellariae Radix, Uncariae Cum Uncis Ramulus, Viticis Fructus. Total Daily Dose: 150 G. Co-Medication With
	Potentially Hepatotoxic Drugs: Ibuprofen 800 And Piroxicam 10. Alcohol Consumption 1 Drink Beer Daily. After Treatment For 5 D,
	Improvement Of Diarrhea, And After 22 D Migraine Attack Treated With Ibuprofen. Directly After Intake Of Ibuprofen, She Noticed
	Symptoms With Stomach Pain, Nausea, Vomiting. ALT At Discharge 530 U/L, At Control 47 D Later: 14 U/L. Hepatitis Serology
	Post Increased ALT: Anti-HAV-Igg Positive; Anti-HAV-Igm Negative; Anti-Hbs Negative; Anti-Hbc Negative
C 7	RUCAM-Based Causality For Bombyx Batryticatus (T), Psoraleae Fructus (Semen), And Scutellariae Radix: Possible (Score +3)
Case 7 female	Patient with lumbosacral plexus syndrome (ICD-9 953.5) and cervico-brachial syndrome (ICD-9 723.3) was treated with 24 drugs for 26 d with decoctions: Angelicae sinensis radix, Asteris radix, Bupleuri radix, Cinnamomi ramulus, Coptidis rhizoma, Dictamni radicis
58 yr	cortex, Ephedrae herba, Farfarae flos, Forsythiae fructus, Ginkgo semen, Glehniae radix, Isatidis folium, Lonicerae flos, Lumbricus
(1999)	(t), Ophiopogonis radix, Paeoniae alba radix, Paeoniae rubra radix, Perillae fructus, Pinelliae praeparatae rhizoma, Platycodi radix,
(2222)	Rehmanniae praeparatae rhizome, Rehmanniae radix, Scutellariae radix. Total daily dose 110 g. Co-medication: theophylline, vitamin
	E. No alcohol abuse. Adverse event symptoms: Diarrhea, headache, nausea, and vomiting. ALT at discharge: 35 U/L; at first control 5
	d later ALT 132 U/L, at second control 4 wk later 8 U/L. No hepatitis serology
	RUCAM-based causality for Bupleuri radix, Dictamni radices cortex, Ephedrae herba, and Scutellariae radix: Possible (score +5)
Case 8	Patient with polyneuropathy (ICD-9 357.2), who was treated with 14 drugs for 22 d with Angelicae pubescentis radix, Astragali radix,
male	Chaenomelis fructus, Cinnamomi ramulus, Coptidis rhizoma, Corydalis rhizoma, Lonicerae caulis, Lumbricus (t), Mori ramulus,
65 yr	Moutan radicis cortex, Paeoniae rubrae radix, Rehmanniae praeparatae rhizoma, Spatholobi caulis, and Trachelospermi caulis. Total
(2000)	daily dose 130 g. Co-medication with potential liver toxicity: allopurinol 300 mg, atorvastatin 10 mg. Alcohol consumption 3-4 drinks
	beer per day. No adverse events. Safety check after 10 d of treatment: ALT < 24 U/L; at discharge: 193 U/L; first control 16 d later:
6 ^	ALT 24 U/L RUCAM-based causality for all used TCM herbs: Possible (score +3)
Case 9	Patient with polymyalgia rheumatica (ICD-9 725) and fibromyalgia (ICD-9 74.1), treated with 17 drugs for 23 d with: Astragali radix,
female	Bupleuri radix, Carthami flos, Cinnamomi ramulus, Coptidis rhizoma, Curcumae longae rhizoma, Cyperi rhizoma, Glehniae radix,
78 yr 2000	Ligustri lucidi fructus, Luffae fructus retinervus, Lycopi herba, Mori ramulus, Paeoniae rubrae radix, Rehmanniae praeparatae
2000	rhizoma, Scutellariae radix, Sparganii tuber (rhizoma), Trachelospermi caulis. Total daily dose: 84 g. Co-medication with potential liver toxicity: Triamterene, diclofenac. No alcohol abuse. No adverse event symptoms. ALT at discharge 162 U/L; first control 21 d
	later: 12 U/L. Hepatitis serology post increased ALT: anti-HAV IgG positive: Anti-HAV IgM negative; HBs-antigen negative; anti-
	HBs 250 U/L, anti-HBc positive
	RUCAM-based causality for Bupleuri radix and Scutellariae radix: Possible (score +4)



Case 10 Patient suffered from migraine (ICD-9 346.0) and tension headache (ICD-9 307) since 20 yr. Treatment with 20 drugs: Albiziae cortex, female Amomi cardamomi semen, Angelicae dahuricae radix, Angelicae sinensis radix, Artemisiae argyi folium, Bombyx batryticatus (t), 35 yr Bupleuri radix, Codonopsis pilosulae radix, Dolichoris album semen, Evodiae fructus, Ligustici rhizoma, Margaritifera usta concha (2002)(t), Meliae toosendan fructus, Mori ramulus, Notopterygii rhizoma seu radix, Paeoniae albae radix, Prunellae spica, Puerariae $radix, Scutellariae\ radix, Tribuli\ fructus\ as\ decoctions.\ Total\ daily\ dose: 95\ g.\ Herbal\ TCM\ treatment\ for\ 28\ \ d.\ Co-medication\ with$ potentially hepatotoxic drug; estradiol. Occasional alcohol use. Adverse event symptoms; abdominal pain and diarrhea. ALT at discharge 195 U/L; at first control 10 d later ALT 56 U/L. No hepatitis serology RUCAM-based causality for Bombyx batryticatus (t), Bupleuri radix, Meliae toosendan fructus, and Scutellariae radix: Possible (score Case 11 Patient with difficulty of walking (ICD-9 719.7), polyneuropathy (ICD-9 357.2), and low back pain (ICD-9 724.2). Herbal TCM female treatment with decoctions (25 drugs): Achyranthis bidentatae radix, Albiziae cortex, Amomi cardamomi semen, Angelicae 74 yr pubescentis radix, Angelicae sinensis radix, Astragali radix, Atractylodis macrocephalae rhizoma, Chaenomelis fructus, Coicis semen, Coptidis rhizoma, Corydalis rhizoma, Glycyrrhizae radix, Margaritifera usta concha (t), Mori ramulus, Moutan radicis (2003)cortex, Paeoniae albae radix, Paeoniae rubrae radix, Phellodendri cortex, Rehmanniae praeparatae rhizoma, Salviae miltiorrhizae radix, Sappan lignum, Spatholobi caulis, Trachelospermi caulis, Tribuli fructus, Ziziphi spinosae semen. Total daily dose: 150 g. Comedication with potentially hepatotoxic drug: candesartan 16 mg/die (regular), enalapril (rare). No alcohol abuse. No adverse event symptoms. Safety check after 14 d: ALT 165 U/L. At discharge: ALT 325 U/L. First control: ALT 61 U/L, Hepatitis serology post increased ALT: hepatitis B and C excluded; anti-HAV (IgG) positive RUCAM-based causality for Glycyrrhizae radix: Excluded (score -1) Patient with chronic fatigue (ICD-10 L53), depressive episodes (ICD-10 F32.9), and gastrointestinal symptoms (ICD-10 K59.9) Case 12 female including abdominal pains and flatulence. Treatment with herbal TCM decoctions (18 drugs) for 26 d: Albiziae cortex, Amomi 62 vr cardamomi semen, Angelicae sinensis radix, Astragali radix, Aurantii fructus, Citri sarcodactylis fructus, Codonopsis pilosulae radix, (2004)Coicis semen, Corydalis rhizoma, Curcumae radix, Eriocauli flos, Meliae toosendan fructus, Moutan radicis cortex, Notoginseng radix, Phragmitis rhizoma, Platycodi radix, Poria (parts), Schisandrae fructus. Total daily dose 96 g. Co-medication with clorazepate. No alcohol abuse. ALT at discharge 751 U/L. Seventeen days after cessation of herbal TCM products: ALT 148 U/L. No more subsequent ALT results available. Adverse event symptoms: Directly after discharge from the TCM-hospital, the patient was admitted at another hospital with a department of internal medicine due to deterioration of gastrointestinal symptoms. Serology: EBV-IgG 590 U/L, EBV-IgM negative RUCAM-based causality for Meliae toosendan fructus: probable (score +7) Case 13 Patient with arthralgia (ICD-10 M25.5), lower back pain syndrome (ICD-10 M54.4), and sleeping disorder (ICD-10 G 47.9) was treated female with herbal TCM decoctions (14 drugs) for 25 d: Achyranthis bidentatae radix, Albiziae cortex, Angelicae sinensis radix, Astragali 57 yr radix, Cassiae semen, Cinnamomi ramulus, Curcumae longae rhizoma, Gentianae macrophyllae rhizoma, Loranthi ramulus, Notoginseng radix, Notopterygii rhizoma seu radix, Periploca radicis cortex, Psoraleae fructus (semen), Spatholobi caulis. Total (2004)daily dose: 110 g. Co-medication: L-thyroxine, aminophylline. No alcohol abuse. Adverse event symptoms: abdominal pain, loss of appetite, and single vomiting. ALT at discharge 389 U/L; at first control 4 d later: ALT 191 U/L, and at second control 15 d later: ALT 22 U/L. Hepatitis serology post increased ALT: anti-HAV (IgG+IgM) positive; anti-HAV IgM negative; HBs-Antigen negative; anti-HBs positive; anti-HBc negative; HCV ab: negative RUCAM-based causality for Cassiae semen: possible (score +5) Case 14 Patient with chronic osteomyelitis (ICD-10 M86.99) left leg and a six-year history after open fracture. PMH of hepatitis A 1968. Treatment with herbal TCM decoctions (12 drugs) for 24 d: Achyrantis bidentatae radix, Amomi cardamom semen, Chaenomelis Female fructus, Citri grandis exocarpium, Coicis semen, Corydalis rhizoma, Mangolie officinalis cortex, Meliae toosendan fructus, Paeoniae 52 yr rubra radix, Poria (parts), Scutellariae radix, Zingiberis rhizoma. Total daily dose: 155 g. Co-medication with potential hepatotoxicity: (2006)use of not overdosed paracetamol (once) and ibuprofen (when needed, but presently no intake). No alcohol abuse. At day 20 after admission, patient showed adverse event symptoms like abdominal pain of the colic type with intestinal cramps, nausea, and mushier diarrhea. No ascites, no splenomegaly, no hyperbilirubinemia. ALT at discharge 1052 U/L. Three days later: 692 U/L and 35 d later: 33 U/L. Normal hepatitis serology with exclusion of hepatitis A, B, and C RUCAM-based causality for Meliae toosendan fructus and Scutellariae radix: Probable (score +7) Case 15 Patient suffered from unclear post-infectious chronic fatigue (ICD-10 G93; 10 F.43) and chronic cephalgia (ICD-10 R51). Known female history of EBV infection. Treatment with herbal TCM decoctions containing the following 23 components for 19 d: Albiziae cortex, Anemarrhenae rhizoma, Astragali radix, Bambusae caulis in taeniam, Bupleuri radix, Chaenomelis fructus, Cinnamomi ramulus, Citri 43 yr reticulatae pericarpium, Curcumae longae rhizoma, Epimedii herba, Leonuri herba, Ligustri lucidi fructus, Lycii fructus, Magnoliae (2007)officinalis cortex, Meliae toosendan fructus, Paeoniae rubra radix, Polygalae radix, Poria (parts), Pseudostellariae radix, Pyrrosiae folium, Salviae miltiorrhizae radix, Scutellariae radix, Tribuli fructus. Total daily dose: 69 g. Co-medication: L-thyroxine. No alcohol abuse. Adverse event symptom: abdominal pain. ALT at discharge 290 U/L; 12 d later at first control: ALT 181 U/L. Second control 24 d later: ALT 81 U/L; third control 28 d later: normal ALT values. No hepatitis serology RUCAM-based causality for Bupleuri radix, Meliae toosendan fructus, and Scutellariae radix: Possible (score +4) Case 16 Patient with lichen sclerosus (ICD-10 L90.0) and cervical spondylosis (ICD-10 M47.0) was treated with herbal TCM decoctions (11 female drugs) for 25 d; Amomi cardamomi semen, Atractylodis rhizoma, Bambusae caulis in taeniam, Bombyx batryticatus (t), Bupleuri $radix, Coicis \ semen, Kochiae \ fructus, Phellodendri \ cortex, Rehmanniae \ radix, Salviae \ miltiorrhizae \ radix, Scutellariae \ radix. \ Total$ 58 vr (2007)daily dose 43 g. No co-medication. No alcohol abuse. No adverse event symptoms. ALT values at discharge normal. Continued use of herbal TCM at home, but at reduced daily dose of 26 g (corresponding to about 60% of the individual hospital dosage). Twenty-one days after hospital stay, safety check: ALT 715 U/L. Cessation of the herb use. Fifteen days after the first control: ALT 113 U/L. Again 14 d thereafter, at a second control: ALT 44 U/L; and at a third control, ALT 23 U/L. Hepatitis serology post first increased ALT values: Hepatitis B and C excluded. Anti-HAV-IgG positive; Anti-HAV-IgM negative RUCAM-based causality for Bombyx batryticatus (t), Bupleuri radix, and Scutellariae radix: Possible (score +5) Case 17 Patient with migraine (ICD-10 G 43.0) and depression (ICD-10 F 32.0) was treated with 11 herbal TCM components as decoctions female for 20 d: Angelicae dahuricae radix, Bambusae caulis in taeniam, Bombyx batryticatus (t), Bupleuri radix, Cassiae semen, Curcumae longae rhizoma, Dipsaci radix, Gentianae macrophyllae rhizoma, Scutellariae radix, Siegesbeckiae herba, Trichosanthis fructus. Total $48 \mathrm{\,vr}$ (2010)daily dose: 60 g. No co-medication. No alcohol, Adverse event symptom: abdominal pain. Safety control: ALT 279 U/L. Cessation of the herb use. Five days after cessation and at discharge: ALT 252 U/L. First control 14 d after hospital discharge: ALT 12 U/L. $He patitis\ serology\ post\ increased\ ALT:\ He patitis\ A,\ B,\ C\ excluded.\ Anti-EBV-VCA-IgG > 100;\ EBV-VCA-IgM < 0.9;\ HBsAb\ 474\ Units;$



WJH | www.wjgnet.com

HBc ab negative; HCV ab not reactive; EBV-EBNA1-Ab (IgG) > 100 Units; Anti-HAV (IgM) negative; Anti-HBc (IgM) negative

Melchart D $\it{et\ al}$. Herbal TCM and liver injury

	RUCAM-based causality for Bombyx baytryticuatus (t), Bupleuri radix, Cassiae semen and Scutellariae radix: Probable (score +6)
Case 18	Patient with depression (ICD-10 F32.1), migraine (ICD-10 G43.0), spondylosis cervical (ICD-10 M47.8), and cephalgia (ICD-10 R51)
female	treated with 16 drugs: Achyranthis bidentatae radix, Angelicae dahuricae radix, Bambusae caulis in taeniam, Bombyx batryticatus
52 yr	(t), Bupleuri radix, Citri reticulatae pericarpium, Coicis semen, Curcumae longae rhizoma, Magnoliae officinalis cortex, Paeoniae
(2010)	rubra radix, Polygalae radix, Poria (Stücke), Scutellariae radix, Tribuli fructus, Viticis fructus, Zingiberis rhizoma. Total daily dose:
	96g. Duration of treatment for only 7 d because of adverse event symptoms of diarrhea ad deterioration of headache. Co-medication:
	L-thyroxine. Safety check 14 d after admission: ALT 76 U/L; At first control 20 d after admission: ALT 233 U/L. At discharge: ALT
	198 U/L. Control 30 d after discharge: ALT 35 U/L. Serology post increased ALT: Anti-HAV (IgG, IgM) negative; anti-HAV (IgM)
	negative; HBs-antigen negative, Anti-HBs $<$ 10 IU/L; Anti-HBc (IgG + IgM) negative; Anti-HCV negative
	RUCAM-based causality for Bombyx batryticatus (t), Bupleuri radix, and Scutellariae radix: Probable (score +6)
Case 19	In 2011, patient with carcinophobia (ICD-10 F45.2), allergic sensitivity (ICD-10 T78.4) and tinnitus (ICD-10 H93.1) was treated with 28
female	drugs for 19 d with: Achyranthis bidentatae radix, Angelicae sinensis radix, Armeniacae amarum semen, Astragali radix, Atractylodis
60 yr	macrocephalae rhizoma, Aurantii immaturus fructus, Bambusae caulis in taeniam, Bombyx batryticatus (t), Bupleuri radix,
(2011)	Chrysanthemi flos, Cinnamomi ramulus, Curcumae longae rhizoma, Curcumae radix, Ephedrae herba, Edebouriellae radix, Ligustri
	lucidi fructus, Liquidambaris fructus, Luffae fructus retinervus, Lycii fructus, Menthae herba, Mori ramulus, Paeoniae albae radix,
	Paeoniae rubrae radix, Persicae semen, Peucedani radix, Polygoni multiflori caulis, Schisandrae fructus, Scutellariae radix. Daily drug
	dose 119 g. No co-medication. No alcohol. No adverse event symptoms. ALT at discharge 249 U/L; at first control after 3 d 123 U/L;
	at second control after 69 d 30 U/L. No hepatitis serology RUCAM-based causality in 2011 for Bombyx batryticatus (t), Bupleuri radix, Ephedrae herba, Polygoni multiflori caulis, and
	Scutellariae radix: Probable (score +6)
63 yr	In 2014, the patient was treated again with some of the previous herbal components as in 2011, now with 13 drugs: Atractylodis
(2014)	rhizoma; Bupleuri radix; Carthami flos; Clematidis radix; Curcumae longae rhizoma; Curcumae radix; Lycopodii herba; Mori
(-)	ramulus; Pinelliae praeparatae rhizoma; Poria (parts); Puerariae radix; Sappan lig; Scutellariae radix. Total daily dose: 104 g. No co-
	medication. No alcohol abuse known. No adverse event symptoms. Because of the previous experience, liver enzyme control already
	after 7 d: ALT 295 U/L; cessation of all herbal TCM products. Six days later ALT 182 U/L, and 3 d thereafter: ALT 86 U/L. Eleven
	days later: ALT 34 U/L. No hepatitis serology
	RUCAM-based causality in 2014 for Bupleuri radix, Puerariae radix, and Scutellariae radix: Probable (score +7)
Case 20	Patient with depressive episode (ICD-10 F33.1), migraine (ICD-10 G43.1), and low back-pain (ICD-10 M54.1) was treated for 22
female	d the with following 12 components: Achyranthis bidentatae radix, Angelicae dahuricae radix, Bupleuri radix, Cuscutae semen,
53 yr	Ligustici chuanxiong rhizome, Liquidambaris fructus, Lycii fructus, Rehmanniae radix, Scutellariae radix, Trachelospermi caulis,
(2012)	Tribuli fructus, Uncariae cum uncis ramulus. Total daily dose: 88 g. Additional wind-heat-mixture: Polygoni cuspidate rhizoma,
	Glycyrrhizae radix for 3 d. Wind-cold-mixture: Ephedra herba and Polygoni cuspidate rhizoma. Total daily dose: No comedication.
	No alcohol. No adverse effect symptoms. ALT at discharge 207 U/L, 22 d later at first control 30 U/L. No hepatitis serology
	RUCAM-based causality for Bupleuri radix, Ephedra herba, Glycyrrhizae radix, Polygoni cuspidate rhizoma, and Scutellariae radix: Possible (score +4)
Case 21	Patient with neurasthenia (ICD-10 F48.0) and fibromyalgia (ICD-10 M79.7) received herbal TCM decoction for 18 d with the
female	following 24 herbs: Achyranthis bidentatae radix, Astragali radix; Atractylodis rhizoma; Aurantii immaturus fructus, Bambusae
	following 24 neros. Activiantins bidentatae radix, Astragan radix, Atractylodis mizoma, Adramii inimaturus muctus, bambusae
53 yr	caulis in taeniam, Bupleuri radix, Carthami flos, Citri reticulatae pericarpium, Citri sarcodactylis fructus, Curcumae longae rhizoma,
53 yr (2013)	
-	caulis in taeniam, Bupleuri radix, Carthami flos, Citri reticulatae pericarpium, Citri sarcodactylis fructus, Curcumae longae rhizoma,
-	caulis in taeniam, Bupleuri radix, Carthami flos, Citri reticulatae pericarpium, Citri sarcodactylis fructus, Curcumae longae rhizoma, Dipsaci radix, Glycyrrhizae radix, Inulae flos, Loranthi ramulus, Ophiopogonis radix, Paeoniae albae radix, Paeoniae rubrae radix, Persicae semen, Pinelliae praeparatae rhizoma, Pseudostellariae radix, Rehmanniae radix, Rhei radix et rhizoma, Scutellariae radix, Siegesbeckiae herba. Total daily dose: 78 g. No potentially hepatotoxic co-medication (only L-thyroxine). No alcohol. No adverse
-	caulis in taeniam, Bupleuri radix, Carthami flos, Citri reticulatae pericarpium, Citri sarcodactylis fructus, Curcumae longae rhizoma, Dipsaci radix, Glycyrrhizae radix, Inulae flos, Loranthi ramulus, Ophiopogonis radix, Paeoniae albae radix, Paeoniae rubrae radix, Persicae semen, Pinelliae praeparatae rhizoma, Pseudostellariae radix, Rehmanniae radix, Rhei radix et rhizoma, Scutellariae radix, Siegesbeckiae herba. Total daily dose: 78 g. No potentially hepatotoxic co-medication (only L-thyroxine). No alcohol. No adverse event symptoms. ALT at discharge 221 U/L and 41 U/L at control 14 d later. No hepatitis serology
(2013)	caulis in taeniam, Bupleuri radix, Carthami flos, Citri reticulatae pericarpium, Citri sarcodactylis fructus, Curcumae longae rhizoma, Dipsaci radix, Glycyrrhizae radix, Inulae flos, Loranthi ramulus, Ophiopogonis radix, Paeoniae albae radix, Paeoniae rubrae radix, Persicae semen, Pinelliae praeparatae rhizoma, Pseudostellariae radix, Rehmanniae radix, Rhei radix et rhizoma, Scutellariae radix, Siegesbeckiae herba. Total daily dose: 78 g. No potentially hepatotoxic co-medication (only L-thyroxine). No alcohol. No adverse event symptoms. ALT at discharge 221 U/L and 41 U/L at control 14 d later. No hepatitis serology RUCAM-based causality for Bupleuri radix, Glycyrrhizae radix, Rhei radix et rhizoma, and Scutellariae radix: Possible (score +5)
(2013) Case 22	caulis in taeniam, Bupleuri radix, Carthami flos, Citri reticulatae pericarpium, Citri sarcodactylis fructus, Curcumae longae rhizoma, Dipsaci radix, Glycyrrhizae radix, Inulae flos, Loranthi ramulus, Ophiopogonis radix, Paeoniae albae radix, Paeoniae rubrae radix, Persicae semen, Pinelliae praeparatae rhizoma, Pseudostellariae radix, Rehmanniae radix, Rhei radix et rhizoma, Scutellariae radix, Siegesbeckiae herba. Total daily dose: 78 g. No potentially hepatotoxic co-medication (only L-thyroxine). No alcohol. No adverse event symptoms. ALT at discharge 221 U/L and 41 U/L at control 14 d later. No hepatitis serology RUCAM-based causality for Bupleuri radix, Glycyrrhizae radix, Rhei radix et rhizoma, and Scutellariae radix: Possible (score +5) Patient with somatoform pain disorder (ICD-10F45.0), drug induced tension headache (ICD-10 G45.2), and polyarthritis (ICD-10
(2013) Case 22 female	caulis in taeniam, Bupleuri radix, Carthami flos, Citri reticulatae pericarpium, Citri sarcodactylis fructus, Curcumae longae rhizoma, Dipsaci radix, Glycyrrhizae radix, Inulae flos, Loranthi ramulus, Ophiopogonis radix, Paeoniae albae radix, Paeoniae rubrae radix, Persicae semen, Pinelliae praeparatae rhizoma, Pseudostellariae radix, Rehmanniae radix, Rhei radix et rhizoma, Scutellariae radix, Siegesbeckiae herba. Total daily dose: 78 g. No potentially hepatotoxic co-medication (only L-thyroxine). No alcohol. No adverse event symptoms. ALT at discharge 221 U/L and 41 U/L at control 14 d later. No hepatitis serology RUCAM-based causality for Bupleuri radix, Glycyrrhizae radix, Rhei radix et rhizoma, and Scutellariae radix: Possible (score +5) Patient with somatoform pain disorder (ICD-10F45.0), drug induced tension headache (ICD-10 G45.2), and polyarthritis (ICD-10 M05.9), who was treated with herbal TCM decoctions for 22 d. The following 35 herbs were applied: Achyranthis bidentatae
(2013) Case 22 female 52 yr	caulis in taeniam, Bupleuri radix, Carthami flos, Citri reticulatae pericarpium, Citri sarcodactylis fructus, Curcumae longae rhizoma, Dipsaci radix, Glycyrrhizae radix, Inulae flos, Loranthi ramulus, Ophiopogonis radix, Paeoniae albae radix, Paeoniae rubrae radix, Persicae semen, Pinelliae praeparatae rhizoma, Pseudostellariae radix, Rehmanniae radix, Rhei radix et rhizoma, Scutellariae radix, Siegesbeckiae herba. Total daily dose: 78 g. No potentially hepatotoxic co-medication (only L-thyroxine). No alcohol. No adverse event symptoms. ALT at discharge 221 U/L and 41 U/L at control 14 d later. No hepatitis serology RUCAM-based causality for Bupleuri radix, Glycyrrhizae radix, Rhei radix et rhizoma, and Scutellariae radix: Possible (score +5) Patient with somatoform pain disorder (ICD-10F45.0), drug induced tension headache (ICD-10 G45.2), and polyarthritis (ICD-10 M05.9), who was treated with herbal TCM decoctions for 22 d. The following 35 herbs were applied: Achyranthis bidentatae radix, Anemarrhenae rhizoma, Angelicae pubescentis radix, Astragali radix, Atractylodis rhizoma, Bambusae caulis in taeniam,
(2013) Case 22 female	caulis in taeniam, Bupleuri radix, Carthami flos, Citri reticulatae pericarpium, Citri sarcodactylis fructus, Curcumae longae rhizoma, Dipsaci radix, Glycyrrhizae radix, Inulae flos, Loranthi ramulus, Ophiopogonis radix, Paeoniae albae radix, Paeoniae rubrae radix, Persicae semen, Pinelliae praeparatae rhizoma, Pseudostellariae radix, Rehmanniae radix, Rhei radix et rhizoma, Scutellariae radix, Siegesbeckiae herba. Total daily dose: 78 g. No potentially hepatotoxic co-medication (only L-thyroxine). No alcohol. No adverse event symptoms. ALT at discharge 221 U/L and 41 U/L at control 14 d later. No hepatitis serology RUCAM-based causality for Bupleuri radix, Glycyrrhizae radix, Rhei radix et rhizoma, and Scutellariae radix: Possible (score +5) Patient with somatoform pain disorder (ICD-10F45.0), drug induced tension headache (ICD-10 G45.2), and polyarthritis (ICD-10 M05.9), who was treated with herbal TCM decoctions for 22 d. The following 35 herbs were applied: Achyranthis bidentatae radix, Anemarrhenae rhizoma, Angelicae pubescentis radix, Astragali radix, Atractylodis rhizoma, Bambusae caulis in taeniam, Chaenomelis fructus, Cinnamomi ramulus, Clematidis radix, Coicis semen, Coptidis rhizoma, Curcumae longae rhizoma, Cyperi
(2013) Case 22 female 52 yr	caulis in taeniam, Bupleuri radix, Carthami flos, Citri reticulatae pericarpium, Citri sarcodactylis fructus, Curcumae longae rhizoma, Dipsaci radix, Glycyrrhizae radix, Inulae flos, Loranthi ramulus, Ophiopogonis radix, Paeoniae albae radix, Paeoniae rubrae radix, Persicae semen, Pinelliae praeparatae rhizoma, Pseudostellariae radix, Rehmanniae radix, Rhei radix et rhizoma, Scutellariae radix, Siegesbeckiae herba. Total daily dose: 78 g. No potentially hepatotoxic co-medication (only L-thyroxine). No alcohol. No adverse event symptoms. ALT at discharge 221 U/L and 41 U/L at control 14 d later. No hepatitis serology RUCAM-based causality for Bupleuri radix, Glycyrrhizae radix, Rhei radix et rhizoma, and Scutellariae radix: Possible (score +5) Patient with somatoform pain disorder (ICD-10F45.0), drug induced tension headache (ICD-10 G45.2), and polyarthritis (ICD-10 M05.9), who was treated with herbal TCM decoctions for 22 d. The following 35 herbs were applied: Achyranthis bidentatae radix, Anemarrhenae rhizoma, Angelicae pubescentis radix, Astragali radix, Atractylodis rhizoma, Bambusae caulis in taeniam, Chaenomelis fructus, Cinnamomi ramulus, Clematidis radix, Coicis semen, Coptidis rhizoma, Curcumae longae rhizoma, Cyperi rhizoma, Dipsaci radix, Glycyrrhizae radix, Homalomenae rhizoma, Ligustri lucidi fructus, Liquidambaris fructus, Lonicerae caulis,
(2013) Case 22 female 52 yr	caulis in taeniam, Bupleuri radix, Carthami flos, Citri reticulatae pericarpium, Citri sarcodactylis fructus, Curcumae longae rhizoma, Dipsaci radix, Glycyrrhizae radix, Inulae flos, Loranthi ramulus, Ophiopogonis radix, Paeoniae albae radix, Paeoniae rubrae radix, Persicae semen, Pinelliae praeparatae rhizoma, Pseudostellariae radix, Rehmanniae radix, Rhei radix et rhizoma, Scutellariae radix, Siegesbeckiae herba. Total daily dose: 78 g. No potentially hepatotoxic co-medication (only L-thyroxine). No alcohol. No adverse event symptoms. ALT at discharge 221 U/L and 41 U/L at control 14 d later. No hepatitis serology RUCAM-based causality for Bupleuri radix, Glycyrrhizae radix, Rhei radix et rhizoma, and Scutellariae radix: Possible (score +5) Patient with somatoform pain disorder (ICD-10F45.0), drug induced tension headache (ICD-10 G45.2), and polyarthritis (ICD-10 M05.9), who was treated with herbal TCM decoctions for 22 d. The following 35 herbs were applied: Achyranthis bidentatae radix, Anemarrhenae rhizoma, Angelicae pubescentis radix, Astragali radix, Atractylodis rhizoma, Bambusae caulis in taeniam, Chaenomelis fructus, Cinnamomi ramulus, Clematidis radix, Coicis semen, Coptidis rhizoma, Curcumae longae rhizoma, Cyperi rhizoma, Dipsaci radix, Glycyrrhizae radix, Homalomenae rhizoma, Ligustri lucidi fructus, Liquidambaris fructus, Lonicerae caulis, Loranthi ramulus, Luffae fructus retinervus, Magnoliae officinalis cortex, Mori ramulus, Notopterygii rhizoma seu radix, Paeoniae
(2013) Case 22 female 52 yr	caulis in taeniam, Bupleuri radix, Carthami flos, Citri reticulatae pericarpium, Citri sarcodactylis fructus, Curcumae longae rhizoma, Dipsaci radix, Glycyrrhizae radix, Inulae flos, Loranthi ramulus, Ophiopogonis radix, Paeoniae albae radix, Paeoniae rubrae radix, Persicae semen, Pinelliae praeparatae rhizoma, Pseudostellariae radix, Rehmanniae radix, Rhei radix et rhizoma, Scutellariae radix, Siegesbeckiae herba. Total daily dose: 78 g. No potentially hepatotoxic co-medication (only L-thyroxine). No alcohol. No adverse event symptoms. ALT at discharge 221 U/L and 41 U/L at control 14 d later. No hepatitis serology RUCAM-based causality for Bupleuri radix, Glycyrrhizae radix, Rhei radix et rhizoma, and Scutellariae radix: Possible (score +5) Patient with somatoform pain disorder (ICD-10F45.0), drug induced tension headache (ICD-10 G45.2), and polyarthritis (ICD-10 M05.9), who was treated with herbal TCM decoctions for 22 d. The following 35 herbs were applied: Achyranthis bidentatae radix, Anemarrhenae rhizoma, Angelicae pubescentis radix, Astragali radix, Atractylodis rhizoma, Bambusae caulis in taeniam, Chaenomelis fructus, Cinnamomi ramulus, Clematidis radix, Coicis semen, Coptidis rhizoma, Curcumae longae rhizoma, Cyperi rhizoma, Dipsaci radix, Glycyrrhizae radix, Homalomenae rhizoma, Ligustri lucidi fructus, Liquidambaris fructus, Lonicerae caulis,
(2013) Case 22 female 52 yr	caulis in taeniam, Bupleuri radix, Carthami flos, Citri reticulatae pericarpium, Citri sarcodactylis fructus, Curcumae longae rhizoma, Dipsaci radix, Glycyrrhizae radix, Inulae flos, Loranthi ramulus, Ophiopogonis radix, Paeoniae albae radix, Paeoniae rubrae radix, Persicae semen, Pinelliae praeparatae rhizoma, Pseudostellariae radix, Rehmanniae radix, Rhei radix et rhizoma, Scutellariae radix, Siegesbeckiae herba. Total daily dose: 78 g. No potentially hepatotoxic co-medication (only L-thyroxine). No alcohol. No adverse event symptoms. ALT at discharge 221 U/L and 41 U/L at control 14 d later. No hepatitis serology RUCAM-based causality for Bupleuri radix, Glycyrrhizae radix, Rhei radix et rhizoma, and Scutellariae radix: Possible (score +5) Patient with somatoform pain disorder (ICD-10F45.0), drug induced tension headache (ICD-10 G45.2), and polyarthritis (ICD-10 M05.9), who was treated with herbal TCM decoctions for 22 d. The following 35 herbs were applied: Achyranthis bidentatae radix, Anemarrhenae rhizoma, Angelicae pubescentis radix, Astragali radix, Atractylodis rhizoma, Bambusae caulis in taeniam, Chaenomelis fructus, Cinnamomi ramulus, Clematidis radix, Coicis semen, Coptidis rhizoma, Curcumae longae rhizoma, Cyperi rhizoma, Dipsaci radix, Glycyrrhizae radix, Homalomenae rhizoma, Ligustri lucidi fructus, Liquidambaris fructus, Lonicerae caulis, Loranthi ramulus, Luffae fructus retinervus, Magnoliae officinalis cortex, Mori ramulus, Notopterygii rhizoma seu radix, Paeoniae rubrae radix, Pinelliae praeparatae rhizoma, Polygalae radix, Scutellariae radix, Siegesbeckiae herba, Sinomenii caulis, Sparganii
(2013) Case 22 female 52 yr	caulis in taeniam, Bupleuri radix, Carthami flos, Citri reticulatae pericarpium, Citri sarcodactylis fructus, Curcumae longae rhizoma, Dipsaci radix, Glycyrrhizae radix, Inulae flos, Loranthi ramulus, Ophiopogonis radix, Paeoniae albae radix, Paeoniae rubrae radix, Persicae semen, Pinelliae praeparatae rhizoma, Pseudostellariae radix, Rehmanniae radix, Rhei radix et rhizoma, Scutellariae radix, Siegesbeckiae herba. Total daily dose: 78 g. No potentially hepatotoxic co-medication (only L-thyroxine). No alcohol. No adverse event symptoms. ALT at discharge 221 U/L and 41 U/L at control 14 d later. No hepatitis serology RUCAM-based causality for Bupleuri radix, Glycyrrhizae radix, Rhei radix et rhizoma, and Scutellariae radix: Possible (score +5) Patient with somatoform pain disorder (ICD-10F45.0), drug induced tension headache (ICD-10 G45.2), and polyarthritis (ICD-10 M05.9), who was treated with herbal TCM decoctions for 22 d. The following 35 herbs were applied: Achyranthis bidentatae radix, Anemarrhenae rhizoma, Angelicae pubescentis radix, Astragali radix, Atractylodis rhizoma, Bambusae caulis in taeniam, Chaenomelis fructus, Cinnamomi ramulus, Clematidis radix, Coicis semen, Coptidis rhizoma, Curcumae longae rhizoma, Cyperi rhizoma, Dipsaci radix, Glycyrrhizae radix, Homalomenae rhizoma, Ligustri lucidi fructus, Liquidambaris fructus, Lonicerae caulis, Loranthi ramulus, Luffae fructus retinervus, Magnoliae officinalis cortex, Mori ramulus, Notopterygii rhizoma seu radix, Paeoniae rubrae radix, Pinelliae praeparatae rhizoma, Polygalae radix, Scutellariae radix, Siegesbeckiae herba, Sinomenii caulis, Sparganii tuber (rhizoma), Trachelo-spermi caulis, Tribuli fructus, Trichosanthis fructus, Uncariae cum uncis ramulus. Total daily dose was 78 g.
(2013) Case 22 female 52 yr	caulis in taeniam, Bupleuri radix, Carthami flos, Citri reticulatae pericarpium, Citri sarcodactylis fructus, Curcumae longae rhizoma, Dipsaci radix, Glycyrrhizae radix, Inulae flos, Loranthi ramulus, Ophiopogonis radix, Paeoniae albae radix, Paeoniae rubrae radix, Persicae semen, Pinelliae praeparatae rhizoma, Pseudostellariae radix, Rehmanniae radix, Rhei radix et rhizoma, Scutellariae radix, Siegesbeckiae herba. Total daily dose: 78 g. No potentially hepatotoxic co-medication (only L-thyroxine). No alcohol. No adverse event symptoms. ALT at discharge 221 U/L and 41 U/L at control 14 d later. No hepatitis serology RUCAM-based causality for Bupleuri radix, Glycyrrhizae radix, Rhei radix et rhizoma, and Scutellariae radix: Possible (score +5) Patient with somatoform pain disorder (ICD-10F45.0), drug induced tension headache (ICD-10 G45.2), and polyarthritis (ICD-10 M05.9), who was treated with herbal TCM decoctions for 22 d. The following 35 herbs were applied: Achyranthis bidentatae radix, Anemarrhenae rhizoma, Angelicae pubescentis radix, Astragali radix, Atractylodis rhizoma, Bambusae caulis in taeniam, Chaenomelis fructus, Cinnamomi ramulus, Clematidis radix, Coicis semen, Coptidis rhizoma, Curcumae longae rhizoma, Cyperi rhizoma, Dipsaci radix, Glycyrrhizae radix, Homalomenae rhizoma, Ligustri lucidi fructus, Liquidambaris fructus, Lonicerae caulis, Loranthi ramulus, Luffae fructus retinervus, Magnoliae officinalis cortex, Mori ramulus, Notopterygii rhizoma seu radix, Paeoniae rubrae radix, Pinelliae praeparatae rhizoma, Polygalae radix, Scutellariae radix, Siegesbeckiae herba, Sinomenii caulis, Sparganii tuber (rhizoma), Trachelo-spermi caulis, Tribuli fructus, Trichosanthis fructus, Uncariae cum uncis ramulus. Total daily dose was 78 g. Co-medication with the potentially hepatotoxic drug: omega-3-acidethylester. No alcohol-abuse, Adverse event symptoms: diarrhea,
(2013) Case 22 female 52 yr	caulis in taeniam, Bupleuri radix, Carthami flos, Citri reticulatae pericarpium, Citri sarcodactylis fructus, Curcumae longae rhizoma, Dipsaci radix, Glycyrrhizae radix, Inulae flos, Loranthi ramulus, Ophiopogonis radix, Paeoniae albae radix, Paeoniae rubrae radix, Persicae semen, Pinelliae praeparatae rhizoma, Pseudostellariae radix, Rehmanniae radix, Rhei radix et rhizoma, Scutellariae radix, Siegesbeckiae herba. Total daily dose: 78 g. No potentially hepatotoxic co-medication (only L-thyroxine). No alcohol. No adverse event symptoms. ALT at discharge 221 U/L and 41 U/L at control 14 d later. No hepatitis serology RUCAM-based causality for Bupleuri radix, Glycyrrhizae radix, Rhei radix et rhizoma, and Scutellariae radix: Possible (score +5) Patient with somatoform pain disorder (ICD-10F45.0), drug induced tension headache (ICD-10 G45.2), and polyarthritis (ICD-10 M05.9), who was treated with herbal TCM decoctions for 22 d. The following 35 herbs were applied: Achyranthis bidentatae radix, Anemarrhenae rhizoma, Angelicae pubescentis radix, Astragali radix, Atractylodis rhizoma, Bambusae caulis in taeniam, Chaenomelis fructus, Cinnamomi ramulus, Clematidis radix, Coicis semen, Coptidis rhizoma, Curcumae longae rhizoma, Cyperi rhizoma, Dipsaci radix, Glycyrrhizae radix, Homalomenae rhizoma, Ligustri lucidi fructus, Liquidambaris fructus, Lonicerae caulis, Loranthi ramulus, Luffae fructus retinervus, Magnoliae officinalis cortex, Mori ramulus, Notopterygii rhizoma seu radix, Paeoniae rubrae radix, Pinelliae praeparatae rhizoma, Polygalae radix, Scutellariae radix, Siegesbeckiae herba, Sinomenii caulis, Sparganii tuber (rhizoma), Trachelo-spermi caulis, Tribuli fructus, Trichosanthis fructus, Uncariae cum uncis ramulus. Total daily dose was 78 g. Co-medication with the potentially hepatotoxic drug: omega-3-acidethylester. No alcohol-abuse, Adverse event symptoms: diarrhea, abdominal pain, and flatulence. Hepatitis B serology negative; HBs-Ag negative, Anti-HCV negative. At discharge: ALT 361 U/L and 15 U/L at co
(2013) Case 22 female 52 yr	caulis in taeniam, Bupleuri radix, Carthami flos, Citri reticulatae pericarpium, Citri sarcodactylis fructus, Curcumae longae rhizoma, Dipsaci radix, Glycyrrhizae radix, Inulae flos, Loranthi ramulus, Ophiopogonis radix, Paeoniae albae radix, Paeoniae rubrae radix, Persicae semen, Pinelliae praeparatae rhizoma, Pseudostellariae radix, Rehmanniae radix, Rhei radix et rhizoma, Scutellariae radix, Siegesbeckiae herba. Total daily dose: 78 g. No potentially hepatotoxic co-medication (only L-thyroxine). No alcohol. No adverse event symptoms. ALT at discharge 221 U/L and 41 U/L at control 14 d later. No hepatitis serology RUCAM-based causality for Bupleuri radix, Glycyrrhizae radix, Rhei radix et rhizoma, and Scutellariae radix: Possible (score +5) Patient with somatoform pain disorder (ICD-10F45.0), drug induced tension headache (ICD-10 G45.2), and polyarthritis (ICD-10 M05.9), who was treated with herbal TCM decoctions for 22 d. The following 35 herbs were applied: Achyranthis bidentatae radix, Anemarrhenae rhizoma, Angelicae pubescentis radix, Astragali radix, Atractylodis rhizoma, Bambusae caulis in taeniam, Chaenomelis fructus, Cinnamomi ramulus, Clematidis radix, Coicis semen, Coptidis rhizoma, Curcumae longae rhizoma, Cyperi rhizoma, Dipsaci radix, Glycyrrhizae radix, Homalomenae rhizoma, Ligustri lucidi fructus, Liquidambaris fructus, Lonicerae caulis, Loranthi ramulus, Luffae fructus retinervus, Magnoliae officinalis cortex, Mori ramulus, Notopterygii rhizoma seu radix, Paeoniae rubrae radix, Pinelliae praeparatae rhizoma, Polygalae radix, Scutellariae radix, Siegesbeckiae herba, Sinomenii caulis, Sparganii tuber (rhizoma), Trachelo-spermi caulis, Tribuli fructus, Trichosanthis fructus, Uncariae cum uncis ramulus. Total daily dose was 78 g. Co-medication with the potentially hepatotoxic drug: omega-3-acidethylester. No alcohol-abuse, Adverse event symptoms: diarrhea, abdominal pain, and flatulence. Hepatitis B serology negative; HBs-Ag negative, Anti-HCV negative. At discharge: ALT 361 U/L and 15 U/L at co
Case 22 female 52 yr (2013) Case 23 female	caulis in taeniam, Bupleuri radix, Carthami flos, Citri reticulatae pericarpium, Citri sarcodactylis fructus, Curcumae longae rhizoma, Dipsaci radix, Glycyrrhizae radix, Inulae flos, Loranthi ramulus, Ophiopogonis radix, Paeoniae albae radix, Paeoniae rubrae radix, Persicae semen, Pinelliae praeparatae rhizoma, Pseudostellariae radix, Rehmanniae radix, Rhei radix et rhizoma, Scutellariae radix, Siegesbeckiae herba. Total daily dose: 78 g. No potentially hepatotoxic co-medication (only L-thyroxine). No alcohol. No adverse event symptoms. ALT at discharge 221 U/L and 41 U/L at control 14 d later. No hepatitis serology RUCAM-based causality for Bupleuri radix, Glycyrrhizae radix, Rhei radix et rhizoma, and Scutellariae radix: Possible (score +5) Patient with somatoform pain disorder (ICD-10F45.0), drug induced tension headache (ICD-10 G45.2), and polyarthritis (ICD-10 M05.9), who was treated with herbal TCM decoctions for 22 d. The following 35 herbs were applied: Achyranthis bidentatae radix, Anemarrhenae rhizoma, Angelicae pubescentis radix, Astragali radix, Atractylodis rhizoma, Bambusae caulis in taeniam, Chaenomelis fructus, Cinnamomi ramulus, Clematidis radix, Coicis semen, Coptidis rhizoma, Curcumae longae rhizoma, Cyperi rhizoma, Dipsaci radix, Glycyrrhizae radix, Homalomenae rhizoma, Ligustri lucidi fructus, Liquidambaris fructus, Lonicerae caulis, Loranthi ramulus, Luffae fructus retinervus, Magnoliae officinalis cortex, Mori ramulus, Notopterygii rhizoma seu radix, Paeoniae rubrae radix, Pinelliae praeparatae rhizoma, Polygalae radix, Scutellariae radix, Siegesbeckiae herba, Sinomenii caulis, Sparganii tuber (rhizoma), Trachelo-spermi caulis, Tribuli fructus, Trichosanthis fructus, Uncariae cum uncis ramulus. Total daily dose was 78 g. Co-medication with the potentially hepatotoxic drug: omega-3-acidethylester. No alcohol-abuse, Adverse event symptoms: diarrhea, abdominal pain, and flatulence. Hepatitis B serology negative; HBs-Ag negative, Anti-HCV negative. At discharge: ALT 361 U/L and 15 U/L at cont
Case 22 female 52 yr (2013) Case 23 female 46 yr	caulis in taeniam, Bupleuri radix, Carthami flos, Citri reticulatae pericarpium, Citri sarcodactylis fructus, Curcumae longae rhizoma, Dipsaci radix, Glycyrrhizae radix, Inulae flos, Loranthi ramulus, Ophiopogonis radix, Paeoniae albae radix, Paeoniae rubrae radix, Persicae semen, Pinelliae praeparatae rhizoma, Pseudostellariae radix, Rehmanniae radix, Rhei radix et rhizoma, Scutellariae radix, Siegesbeckiae herba. Total daily dose: 78 g. No potentially hepatotoxic co-medication (only L-thyroxine). No alcohol. No adverse event symptoms. ALT at discharge 221 U/L and 41 U/L at control 14 d later. No hepatitis serology RUCAM-based causality for Bupleuri radix, Glycyrrhizae radix, Rhei radix et rhizoma, and Scutellariae radix: Possible (score +5) Patient with somatoform pain disorder (ICD-10F45.0), drug induced tension headache (ICD-10 G45.2), and polyarthritis (ICD-10 M05.9), who was treated with herbal TCM decoctions for 22 d. The following 35 herbs were applied: Achyranthis bidentatae radix, Anemarrhenae rhizoma, Angelicae pubescentis radix, Astragali radix, Atractylodis rhizoma, Bambusae caulis in taeniam, Chaenomelis fructus, Cinnamomi ramulus, Clematidis radix, Coicis semen, Coptidis rhizoma, Curcumae longae rhizoma, Cyperi rhizoma, Dipsaci radix, Glycyrrhizae radix, Homalomenae rhizoma, Ligustri lucidi fructus, Liquidambaris fructus, Lonicerae caulis, Loranthi ramulus, Luffae fructus retinervus, Magnoliae officinalis cortex, Mori ramulus, Notopterygii rhizoma seu radix, Paeoniae rubrae radix, Pinelliae praeparatae rhizoma, Polygalae radix, Scutellariae radix, Siegesbeckiae herba, Sinomenii caulis, Sparganii tuber (rhizoma), Trachelo-spermi caulis, Tribuli fructus, Trichosanthis fructus, Uncariae cum uncis ramulus. Total daily dose was 78 g. Co-medication with the potentially hepatotoxic drug: omega-3-acidethylester. No alcohol-abuse, Adverse event symptoms: diarrhea, abdominal pain, and flatulence. Hepatitis B serology negative; HBs-Ag negative, Anti-HCV negative. At discharge: ALT 361 U/L and 15 U/L at cont
Case 22 female 52 yr (2013) Case 23 female	caulis in taeniam, Bupleuri radix, Carthami flos, Citri reticulatae pericarpium, Citri sarcodactylis fructus, Curcumae longae rhizoma, Dipsaci radix, Glycyrrhizae radix, Inulae flos, Loranthi ramulus, Ophiopogonis radix, Paeoniae albae radix, Paeoniae rubrae radix, Persicae semen, Pinelliae praeparatae rhizoma, Pseudostellariae radix, Rehmanniae radix, Rhei radix et rhizoma, Scutellariae radix, Siegesbeckiae herba. Total daily dose: 78 g. No potentially hepatotoxic co-medication (only L-thyroxine). No alcohol. No adverse event symptoms. ALT at discharge 221 U/L and 41 U/L at control 14 d later. No hepatitis serology RUCAM-based causality for Bupleuri radix, Glycyrrhizae radix, Rhei radix et rhizoma, and Scutellariae radix: Possible (score +5) Patient with somatoform pain disorder (ICD-10F45.0), drug induced tension headache (ICD-10 G45.2), and polyarthritis (ICD-10 M05.9), who was treated with herbal TCM decoctions for 22 d. The following 35 herbs were applied: Achyranthis bidentatae radix, Anemarrhenae rhizoma, Angelicae pubescentis radix, Astragali radix, Atractylodis rhizoma, Bambusae caulis in taeniam, Chaenomelis fructus, Cinnamomi ramulus, Clematidis radix, Coicis semen, Coptidis rhizoma, Curcumae longae rhizoma, Cyperi rhizoma, Dipsaci radix, Glycyrrhizae radix, Homalomenae rhizoma, Ligustri lucidi fructus, Liquidambaris fructus, Lonicerae caulis, Loranthi ramulus, Luffae fructus retinervus, Magnoliae officinalis cortex, Mori ramulus, Notopterygii rhizoma seu radix, Paeoniae rubrae radix, Pinelliae praeparatae rhizoma, Polygalae radix, Scutellariae radix, Siegesbeckiae herba, Sinomenii caulis, Sparganii tuber (rhizoma), Trachelo-spermi caulis, Tribuli fructus, Trichosanthis fructus, Uncariae cum uncis ramulus. Total daily dose was 78 g. Co-medication with the potentially hepatotoxic drug: omega-3-acidethylester. No alcohol-abuse, Adverse event symptoms: diarrhea, abdominal pain, and flatulence. Hepatitis B serology negative; HBs-Ag negative, Anti-HCV negative. At discharge: ALT 361 U/L and 15 U/L at cont
Case 22 female 52 yr (2013) Case 23 female 46 yr	caulis in taeniam, Bupleuri radix, Carthami flos, Citri reticulatae pericarpium, Citri sarcodactylis fructus, Curcumae longae rhizoma, Dipsaci radix, Glycyrrhizae radix, Inulae flos, Loranthi ramulus, Ophiopogonis radix, Paeoniae albae radix, Paeoniae rubrae radix, Persicae semen, Pinelliae praeparatae rhizoma, Pseudostellariae radix, Rehmanniae radix, Rhei radix et rhizoma, Scutellariae radix, Siegesbeckiae herba. Total daily dose: 78 g. No potentially hepatotoxic co-medication (only L-thyroxine). No alcohol. No adverse event symptoms. ALT at discharge 221 U/L and 41 U/L at control 14 d later. No hepatitis serology RUCAM-based causality for Bupleuri radix, Glycyrrhizae radix, Rhei radix et rhizoma, and Scutellariae radix: Possible (score +5) Patient with somatoform pain disorder (ICD-10F45.0), drug induced tension headache (ICD-10 G45.2), and polyarthritis (ICD-10 M05.9), who was treated with herbal TCM decoctions for 22 d. The following 35 herbs were applied: Achyranthis bidentatae radix, Anemarrhenae rhizoma, Angelicae pubescentis radix, Astragali radix, Atractylodis rhizoma, Bambusae caulis in taeniam, Chaenomelis fructus, Cinnamomi ramulus, Clematidis radix, Coicis semen, Coptidis rhizoma, Curcumae longae rhizoma, Cyperi rhizoma, Dipsaci radix, Glycyrrhizae radix, Homalomenae rhizoma, Ligustri lucidi fructus, Liquidambaris fructus, Lonicerae caulis, Loranthi ramulus, Luffae fructus retinervus, Magnoliae officinalis cortex, Mori ramulus, Notopterygii rhizoma seu radix, Paeoniae rubrae radix, Pinelliae praeparatae rhizoma, Polygalae radix, Scutellariae radix, Siegesbeckiae herba, Sinomenii caulis, Sparganii tubre (rhizoma), Trachelo-spermi caulis, Tribuli fructus, Trichosanthis fructus, Uncariae cum uncis ramulus. Total daily dose was 78 g. Co-medication with the potentially hepatotoxic drug: omega-3-acidethylester. No alcohol-abuse, Adverse event symptoms: diarrhea, abdominal pain, and flatulence. Hepatitis B serology negative; HBs-Ag negative, Anti-HCV negative. At discharge: ALT 361 U/L and 15 U/L at cont
Case 22 female 52 yr (2013) Case 23 female 46 yr	caulis in taeniam, Bupleuri radix, Carthami flos, Citri reticulatae pericarpium, Citri sarcodactylis fructus, Curcumae longae rhizoma, Dipsaci radix, Glycyrrhizae radix, Inulae flos, Loranthi ramulus, Ophiopogonis radix, Paeoniae albae radix, Paeoniae rubrae radix, Persicae semen, Pinelliae praeparatae rhizoma, Pseudostellariae radix, Rehmanniae radix, Rhei radix et rhizoma, Scutellariae radix, Siegesbeckiae herba. Total daily dose: 78 g. No potentially hepatotoxic co-medication (only L-thyroxine). No alcohol. No adverse event symptoms. ALT at discharge 221 U/L and 41 U/L at control 14 d later. No hepatitis serology RUCAM-based causality for Bupleuri radix, Glycyrrhizae radix, Rhei radix et rhizoma, and Scutellariae radix: Possible (score +5) Patient with somatoform pain disorder (ICD-10F45.0), drug induced tension headache (ICD-10 G45.2), and polyarthritis (ICD-10 M05.9), who was treated with herbal TCM decoctions for 22 d. The following 35 herbs were applied: Achyranthis bidentatae radix, Anemarrhenae rhizoma, Angelicae pubescentis radix, Astragali radix, Atractylodis rhizoma, Bambusae caulis in taeniam, Chaenomelis fructus, Cinnamomi ramulus, Clematidis radix, Astragali radix, Atractylodis rhizoma, Bambusae caulis in taeniam, Chaenomelis fructus, Glycyrrhizae radix, Homalomenae rhizoma, Ligustri lucidi fructus, Liquidambaris fructus, Lonicerae caulis, Loranthi ramulus, Luffae fructus retinervus, Magnoliae officinalis cortex, Mori ramulus, Notopterygii rhizoma seu radix, Paeoniae rubrae radix, Pinelliae praeparatae rhizoma, Polygalae radix, Scutellariae radix, Siegesbeckiae herba, Sinomenii caulis, Sparganii tuber (rhizoma), Trachelo-spermi caulis, Tribuli fructus, Trichosanthis fructus, Uncariae cum uncis ramulus. Total daily dose was 78 g. Co-medication with the potentially hepatotoxic drug: omega-3-acidethylester. No alcohol-abuse, Adverse event symptoms: diarrhea, abdominal pain, and flatulence. Hepatitis B serology negative; HBs-Ag negative, Anti-HCV negative. At discharge: ALT 361 U/L and 15 U/L at cont
Case 22 female 52 yr (2013) Case 23 female 46 yr (2014)	caulis in taeniam, Bupleuri radix, Carthami flos, Citri reticulatae pericarpium, Citri sarcodactylis fructus, Curcumae longae rhizoma, Dipsaci radix, Glycyrrhizae radix, Inulae flos, Loranthi ramulus, Ophiopogonis radix, Paeoniae albae radix, Paeoniae rubrae radix, Persicae semen, Pinelliae praeparatae rhizoma, Pseudostellariae radix, Rehmanniae radix, Rhei radix et rhizoma, Scutellariae radix, Siegesbeckiae herba. Total daily dose: 78 g. No potentially hepatotoxic co-medication (only L-thyroxine). No alcohol. No adverse event symptoms. ALT at discharge 221 U/L and 41 U/L at control 14 d later. No hepatitis serology RUCAM-based causality for Bupleuri radix, Glycyrrhizae radix, Rhei radix et rhizoma, and Scutellariae radix: Possible (score +5) Patient with somatoform pain disorder (ICD-10F45.0), drug induced tension headache (ICD-10 G45.2), and polyarthritis (ICD-10 M05.9), who was treated with herbal TCM decoctions for 22 d. The following 35 herbs were applied: Achyranthis bidentatae radix, Anemarrhenae rhizoma, Angelicae pubescentis radix, Astragali radix, Atractylodis rhizoma, Bambusae caulis in taeniam, Chaenomelis fructus, Cinnamomi ramulus, Clematidis radix, Coicis semen, Coptidis rhizoma, Curcumae longae rhizoma, Cyperi rhizoma, Dipsaci radix, Glycyrrhizae radix, Homalomenae rhizoma, Ligustri lucidi fructus, Liquidambaris fructus, Lonicerae caulis, Loranthi ramulus, Luffae fructus retinervus, Magnoliae officinalis cortex, Mori ramulus, Notopterygii rhizoma seu radix, Paeoniae rubrae radix, Pinelliae praeparatae rhizoma, Polygalae radix, Scutellariae radix, Siegesbeckiae herba, Sinomenii caulis, Sparganii tuber (rhizoma), Trachelo-spermi caulis, Tribuli fructus, Trichosanthis fructus, Uncariae cum uncis ramulus. Total daily dose was 78 g. Co-medication with the potentially hepatotoxic drug: omega-3-acidethylester. No alcohol-abuse, Adverse event symptoms: diarrhea, abdominal pain, and flatulence. Hepatitis B serology negative; HBs-Ag negative, Anti-HCV negative. At discharge: ALT 361 U/L and 15 U/L at co
Case 22 female 52 yr (2013) Case 23 female 46 yr (2014)	caulis in taeniam, Bupleuri radix, Carthami flos, Citri reticulatae pericarpium, Citri sarcodactylis fructus, Curcumae longae rhizoma, Dipsaci radix, Glycyrrhizae radix, Inulae flos, Loranthi ramulus, Ophiopogonis radix, Paeoniae albae radix, Paeoniae rubrae radix, Persicae semen, Pinelliae praeparatae rhizoma, Pseudostellariae radix, Rehmanniae radix, Rhei radix et rhizoma, Scutellariae radix, Siegesbeckiae herba. Total daily dose: 78 g. No potentially hepatotoxic co-medication (only L-thyroxine). No alcohol. No adverse event symptoms. ALT at discharge 221 U/L and 41 U/L at control 14 d later. No hepatitis serology RUCAM-based causality for Bupleuri radix, Glycyrrhizae radix, Rhei radix et rhizoma, and Scutellariae radix: Possible (score +5) Patient with somatoform pain disorder (ICD-10F45.0), drug induced tension headache (ICD-10 G45.2), and polyarthritis (ICD-10 M05.9), who was treated with herbal TCM decoctions for 22 d. The following 35 herbs were applied: Achyranthis bidentatae radix, Anemarrhenae rhizoma, Angelicae pubescentis radix, Astragali radix, Atractylodis rhizoma, Bambusae caulis in taeniam, Chaenomelis fructus, Cinnamomi ramulus, Clematidis radix, Coicis semen, Coptidis rhizoma, Curcumae longae rhizoma, Cyperi rhizoma, Dipsaci radix, Glycyrrhizae radix, Homalomenae rhizoma, Ligustri lucidi fructus, Liquidambaris fructus, Lonicerae caulis, Loranthi ramulus, Luffae fructus retinervus, Magnoliae officinalis cortex, Mori ramulus, Notopterygii rhizoma seu radix, Paeoniae rubrae radix, Pinelliae praeparatae rhizoma, Polygalae radix, Scutellariae radix, Siegesbeckiae herba, Sinomenii caulis, Sparganii tuber (rhizoma), Trachelo-spermi caulis, Tribuli fructus, Trichosanthis fructus, Uncariae cum uncis ramulus. Total daily dose was 78 g. Co-medication with the potentially hepatotoxic drug: omega-3-acidethylester. No alcohol-abuse, Adverse event symptoms: diarrhea, abdominal pain, and flatulence. Hepatitis B serology negative; HBs-Ag negative, Anti-HCV negative. At discharge: ALT 361 U/L and 15 U/L at co
Case 22 female 52 yr (2013) Case 23 female 46 yr (2014) Case 24 female	caulis in taeniam, Bupleuri radix, Carthami flos, Citri reticulatae pericarpium, Citri sarcodactylis fructus, Curcumae longae rhizoma, Dipsaci radix, Glycyrrhizae radix, Inulae flos, Loranthi ramulus, Ophiopogonis radix, Paeoniae albae radix, Paeoniae rubrae radix, Persicae semen, Pinelliae praeparatae rhizoma, Pseudostellariae radix, Rehmanniae radix, Reir radix et rhizoma, Scutellariae radix, Siegesbeckiae herba. Total daily dose: 78 g. No potentially hepatotoxic co-medication (only L-thyroxine). No alcohol. No adverse event symptoms. ALT at discharge 221 U/L and 41 U/L at control 14 d later. No hepatitis serology RUCAM-based causality for Bupleuri radix, Glycyrrhizae radix, Rhei radix et rhizoma, and Scutellariae radix: Possible (score +5) Patient with somatoform pain disorder (ICD-10F45.0), drug induced tension headache (ICD-10 G45.2), and polyarthritis (ICD-10 M05.9), who was treated with herbal TCM decoctions for 22 d. The following 35 herbs were applied: Achyranthis bidentatae radix, Anemarrhenae rhizoma, Angelicae pubescentis radix, Astragali radix, Atractylodis rhizoma, Bambusae caulis in taeniam, Chaenomelis fructus, Cinnamomi ramulus, Clematidis radix, Coicis semen, Coptidis rhizoma, Curcumae longae rhizoma, Cyperi rhizoma, Dipsaci radix, Glycyrrhizae radix, Homalomenae rhizoma, Ligustri lucidi fructus, Liquidambaris fructus, Lonicerae caulis, Loranthi ramulus, Luffae fructus retinervus, Magnoliae officinalis cortex, Mori ramulus, Notopterygii rhizoma seu radix, Paeoniae rubrae radix, Pinelliae praeparatae rhizoma, Polygalae radix, Scutellariae radix, Siegesbeckiae herba, Sinomenii caulis, Sparganii tuber (rhizoma), Trachelo-spermi caulis, Tribuli fructus, Trichosanthis fructus, Uncariae cum uncis ramulus. Total daily dose was 78 g. Co-medication with the potentially hepatotoxic drug; omega-3-acidethylester. No alcohol-abuse, Adverse event symptoms: diarrhea, abdominal pain, and flatulence. Hepatitis B serology negative; HBs-Ag negative, Anti-HCV negative. At discharge: ALT 361 U/L and 15 U/L at con
Case 22 female 52 yr (2013) Case 23 female 46 yr (2014)	caulis in taeniam, Bupleuri radix, Carthami flos, Citri reticulatae pericarpium, Citri sarcodactylis fructus, Curcumae longae rhizoma, Dipsaci radix, Glycyrrhizae radix, Inulae flos, Loranthi ramulus, Ophiopogonis radix, Paeoniae albae radix, Paeoniae rubrae radix, Persicae semen, Pinelliae praeparatae rhizoma, Pseudostellariae radix, Rehmanniae radix, Rhei radix et rhizoma, Scutellariae radix, Siegesbeckiae herba. Total daily dose: 78 g. No potentially hepatotoxic co-medication (only L-thyroxine). No alcohol. No adverse event symptoms. ALT at discharge 221 U/L and 41 U/L at control 14 d later. No hepatitis serology RUCAM-based causality for Bupleuri radix, Glycyrrhizae radix, Rhei radix et rhizoma, and Scutellariae radix: Possible (score +5) Patient with somatoform pain disorder (ICD-10F45.0), drug induced tension headache (ICD-10 G45.2), and polyarthritis (ICD-10 M05.9), who was treated with herbal TCM decoctions for 22 d. The following 35 herbs were applied: Achyranthis bidentatae radix, Anemarrhenae rhizoma, Angelicae pubescentis radix, Astragali radix, Atractylodis rhizoma, Bambusae caulis in taeniam, Chaenomelis fructus, Cinnamomi ramulus, Clematidis radix, Coicis semen, Coptidis rhizoma, Curcumae longae rhizoma, Cyperi rhizoma, Dipsaci radix, Glycyrrhizae radix, Homalomenae rhizoma, Ligustri lucidi fructus, Liquidambaris fructus, Lonicerae caulis, Loranthi ramulus, Luffae fructus retinervus, Magnoliae officinalis cortex, Mori ramulus, Notopterygii rhizoma seu radix, Paeoniae rubrae radix, Pinelliae praeparatae rhizoma, Polygalae radix, Scutellariae radix, Siegesbeckiae herba, Sinomenii caulis, Sparganii tuber (rhizoma), Trachelo-spermi caulis, Tribuli fructus, Trichosanthis fructus, Uncariae cum uncis ramulus. Total daily dose was 78 g. Co-medication with the potentially hepatotoxic drug: omega-3-acidethylester. No alcohol-abuse, Adverse event symptoms: diarrhea, abdominal pain, and flatulence. Hepatitis B serology negative; HBs-Ag negative, Anti-HCV negative. At discharge: ALT 361 U/L and 15 U/L at co
Case 22 female 52 yr (2013) Case 23 female 46 yr (2014) Case 24 female 51 yr	caulis in taeniam, Bupleuri radix, Carthami flos, Citri reticulatae pericarpium, Citri sarcodactylis fructus, Curcumae longae rhizoma, Dipsaci radix, Glycyrrhizae radix, Inulae flos, Loranthi ramulus, Ophiopogonis radix, Paeoniae albae radix, Paeoniae rubrae radix, Seigesbeckiae herba. Total daily dose: 78 g. No potentially hepatotoxic co-medication (only L-thyroxine). No alcohol. No adverse event symptoms. ALT at discharge 221 U/L and 41 U/L at control 14 d later. No hepatitis serology RUCAM-based causality for Bupleuri radix, Glycyrrhizae radix, Rhei radix et rhizoma, and Scutellariae radix: Possible (score +5) Patient with somatoform pain disorder (ICD-10F45.0), drug induced tension headache (ICD-10 G45.2), and polyarthritis (ICD-10 M05.9), who was treated with herbal TCM decoctions for 22 d. The following 35 herbs were applied: Achyranthis bidentatae radix, Anemarrhenae rhizoma, Angelicae pubescentis radix, Astragali radix, Atractylodis rhizoma, Bambusae caulis in taeniam, Chaenomelis fructus, Cinnamomi ramulus, Clematidis radix, Coicis semen, Coptidis rhizoma, Curcumae longae rhizoma, Cyperi rhizoma, Dipsaci radix, Glycyrrhizae radix, Homalomenae rhizoma, Ligustri lucidi fructus, Liquidambarris fructus, Lonicerae caulis, Loranthi ramulus, Luffae fructus retinervus, Magnoliae officinalis cortex, Mori ramulus, Notopterygii rhizoma seu radix, Paeoniae rubrae radix, Pinelliae praeparatae rhizoma, Polygalae radix, Scutellariae radix, Siegesbeckiae herba, Sinomenii caulis, Sparganii tuber (rhizoma), Trachelo-spermi caulis, Tribuli fructus, Trichosanthis fructus, Uncariae cum uncis ramulus. Total daily dose was 78 g. Co-medication with the potentially hepatotoxic drug: omega-3-acidethylester. No alcohol-abuse, Adverse event symptoms: diarrhea, abdominal pain, and flatulence. Hepatitis B serology negative; HBs-Ag negative, Anti-HCV negative. At discharge: ALT 361 U/L and 15 U/L at control 90 d later RUCAM-based causality for Glycyrrhizae radix and Scutellariae radix: Possible (score +3) Patient with alopecia crani
Case 22 female 52 yr (2013) Case 23 female 46 yr (2014) Case 24 female 51 yr	caulis in Taeniam, Bupleuri radix, Carthami flos, Citri reticulatae pericarpium, Citri sarcodactylis fructus, Curcumae longae rhizoma, Dipsaci radix, Glycyrrhizae radix, Inulae flos, Loranthi ramulus, Ophiopogonis radix, Paeoniae albae radix, Paeoniae rubrae radix, Persicae semen, Pinelliae praeparatae rhizoma, Pseudostellariae radix, Rehmanniae radix, Rele radix et rhizoma, Scutellariae radix, Siegesbeckiae herba. Total daily dose: 78 g. No potentially hepatotoxic co-medication (only L-thyroxine). No alcohol. No adverse event symptoms. ALT at discharge 221 U/L and 41 U/L at control 14 d later. No hepatitis serology RUCAM-based causality for Bupleuri radix, Glycyrrhizae radix, Rehmandache (ICD-10 G45.2), and polyarthritis (ICD-10 M05.9), who was treated with herbal TCM decoctions for 22 d. The following 35 herbs were applied: Achyranthis bidentatae radix, Anemarrhenae rhizoma, Angelicae pubescentis radix, Astragali radix, Atractylodis rhizoma, Bambusae caulis in taeniam, Chaenomelis fructus, Cinnamomi ramulus, Clematidis radix, Coicis semen, Coptidis rhizoma, Curcumae longae rhizoma, Cyperi rhizoma, Dipsaci radix, Glycyrrhizae radix, Homalomenae rhizoma, Ligustri lucidi fructus, Liquidambaris fructus, Lonicerae caulis, Loranthi ramulus, Luffae fructus retinervus, Magnoliae officinalis cortex, Mori ramulus, Notopterygii rhizoma seu radix, Paeoniae rubrae radix, Pinelliae praeparatae rhizoma, Polygalae radix, Scutellariae radix, Siegesbeckiae herba, Sinomenii caulis, Sparganii tuber (rhizoma), Trachelo-spermi caulis, Tribuli fructus, Trichosanthis fructus, Uncariae cum uncis ramulus. Total daily dose was 78 g. Co-medication with the potentially hepatotoxic drug: omega-3-acidethylester. No alcohol-abuse, Adverse event symptoms: diarrhea, abdominal pain, and flatulence. Hepatitis B serology negative; HBs-Ag negative, Anti-HCV negative. At discharge: ALT 361 U/L and 15 U/L at control 90 d later RUCAM-based causality for Glycyrrhizae radix and Scutellariae radix: Possible (score +3) Patient with alopecia cranialis to
Case 22 female 52 yr (2013) Case 23 female 46 yr (2014) Case 24 female 51 yr	caulis in Taeniam, Bupleuri radix, Carthami flos, Citri reticulatae pericarpium, Citri sarcodactylis fructus, Curcumae longae rhizoma, Dipsaci radix, Glycyrrhizae radix, Inulae flos, Loranthi ramulus, Ophiopogonis radix, Paeoniae albae radix, Paeoniae rubrae radix, Persicae semen, Pinelliae praeparatae rhizoma, Pseudostellariae radix, Rehmanniae radix, Rei radix et rhizoma, Scutellariae radix, Siegesbeckiae herba. Total daily dose: 78 g. No potentially hepatotoxic co-medication (only L-thyroxine). No alcohol. No adverse event symptoms. ALT at discharge 221 U/L and 41 U/L at control 14 d later. No hepatitis serology RUCAM-based causality for Bupleuri radix, Glycyrrhizae radix, Rhei radix et rhizoma, and Scutellariae radix: Possible (score +5) Patient with somatoform pain disorder (ICD-10F45.0), drug induced tension headache (ICD-10 G45.2), and polyarthritis (ICD-10 M05.9), who was treated with herbal TCM decoctions for 22 d. The following 35 herbs were applied: Achyranthis bidentatae radix, Anemarrhenae rhizoma, Angelicae pubescentis radix, Astragali radix, Atractylodis rhizoma, Bambusae caulis in taeniam, Chaenomelis fructus, Cinnamomi ramulus, Clematidis radix, Coicis semen, Coptidis rhizoma, Bambusae caulis in taeniam, Chaenomelis fructus, Cinnamomi ramulus, Clematidis radix, Coicis semen, Coptidis rhizoma, Duramae longae rhizoma, Cyperi rhizoma, Dipsaci radix, Glycyrrhizae radix, Homalomenae rhizoma, Ligustri lucidi fructus, Liquidambaris fructus, Lonicerae caulis, Loranthi ramulus, Luffae fructus retinervus, Magnoliae officinalis cortex, Mori ramulus, Notopterygii rhizoma seu radix, Paeoniae rubrae radix, Pinelliae praeparatae rhizoma, Polygalae radix, Scutellariae radix, Siegesbeckiae herba, Sinomenii caulis, Sparganii tuber (rhizoma), Trachelo-spermi caulis, Tribuli fructus, Irrichosanthis fructus, Uncariae cum uncis ramulus. Total daily dose was 78 g. Co-medication with the potentially hepatotoxic drug: omega-3-acidethylester. No alcohol-abuse, Adverse event symptoms: diarrhea, abdominal pain, and flatul



Case 25 female 53 yr (2015) Patient with chronic pain syndrome (ICD-10 F 45.41; G43.9) received for 3 wk (twice daily) herbal TCM decoctions containing 20 different herbs: Angelicae sinensis radix, Aurantii fructus, Bambusae caulis in taeniam, Bupleuri radix, Carthami flos, Citri sarcodactylis fructus, Curcumae longae rhizoma, Curcumae radix, Ligustici chuanxiong rhizoma, Loranthi ramulus, Lycopodii herba, Mori ramulus, Persicae semen, Poria (parts), Puerariae radix, Scutellariae radix, Sparganii tuber (rhizoma), Spatholobi caulis, Tribuli fructus, Viticis fructus. Total daily dose: 87 g. Co-medication: intermittent use of sumatriptane and the potentially hepatotoxic drug paracetamol. No alcohol. No adverse effect symptoms. ALT at discharge 359 U/L, at control 18 d later ALT 69 U/L. Hepatitis A and B were excluded serologically

RUCAM-based causality for Bupleuri radix and Scutellariae radix: Possible (score +5)

Case 26 female 61 yr -2015 Patient with unspecified somatization (ICD-10 F45.1), who suffered from abdominal symptoms of nausea, diarrhea, and loss of appetite, received herbal TCM decoction therapy for 23 d with 26 herbs: Amomi cardamomi semen, Amomi fructus, Armeniacae amarum semen, Atractylodis macrocephalae rhizoma, Bambusae caulis in taeniam, Bupleuri radix, Cinnamomi ramulus, Citri sarcodactylis fructus, Codonopsis pilosulae radix, Coicis semen, Corydalis rhizoma, Cyperi rhizoma, Forsythiae fructus, Glehniae radix, Glycyrrhizae radix, Ledebouriellae radix, Meliae toosendan fructus, Mori radicis cortex, Ophiopogonis radix, Paeoniae albae radix, Paeoniae albae radix, Pinelliae praeparatae rhizoma, Poria (parts), Scutellariae radix, Zingiberis rhizoma. Total daily dose: 87 g. Intermittent co-medication with the potentially hepatotoxic pantoprazole. Alcohol use with 2 drinks a day. During hospital stay, she experienced deterioration of her gastrointestinal symptoms. At discharge, ALT 182 U/L. Two weeks later, normalization of ALT (30 U/L). No hepatitis serology

RUCAM-based causality for Bupleuri radix, Glycyrrhizae radix, Meliae toosendan fructus, and Scutellariae radix: Possible (score +3)

All patients showed normal ALT values at admission and experienced liver injury under therapy with herbal TCM. Indication for TCM treatment was based on diagnoses according to ICD classification. Liver injury is defined as ALT > 5 × ULN. TCM herbs with known hepatotoxicity from literature represented in bold^[8-10]. Causality for all bold TCM herbs was assessed using the updated RUCAM^[25]. Causality levels are as follows: ≤ 0 points, excluded causality; 1-2, unlikely; 3-5, possible; 6-8, probable; and ≥ 9 , highly probable^[3]. ALT normal ≤ 24 U/L until 2001 for males and females, thereafter ≤ 35 U/L for females and ≤ 50 U/L for males. ab: Antibodies; ag: Antigen; ALT: Alanine aminotransferase; CMV: Cytomegalovirus; EBV: Epstein Barr virus; HAV: Hepatitis A virus; HBc: Hepatitis B core; HBs: Hepatitis B surface; HBV: Hepatitis B virus; HCV: Hepatitis C virus; HEV: Hepatitis E virus; ICD: International Statistical Classification of Diseases and Related Health Problems; PMH: Past medical history; RUCAM: Roussel Uclaf Causality Assessment Method; TCM: Traditional Chinese Medicine.

discontinuation of the herbal TCM therapy. Such excellent investigational conditions rarely exist under normal field conditions, where patients are evaluated in retrospective studies, and often provide cases of limited data quality^[2,6,17], mostly with the lack of a robust causality assessment such as RUCAM^[25]. Despite these encouraging data under hospital conditions, herbal TCM treatment outside a hospital setting may be associated with higher liver injury risks, requiring a cautionary statement. Consequently and to err on the side of caution, patients who opt for special therapy with herbal TCM should be informed about the low risk of liver injury and its clinical symptoms.

Supportive evidence of causality for TCM herbs in the injury cases was provided by the rapid decline of ALT to nearly normal values shortly following cessation of herbal use in 24/26 patients (Table 5), while two patients escaped final ALT analysis (Table 5). Causality is further supported by the lack of pre-existing liver diseases in the patients in the liver injury study cohort, ruling out that alternative liver diseases could compete with the newly emerging liver injury caused by TCM herbs. Finally, the causality of liver injury for various TCM herbs was established using the updated RUCAM (Table 6), as published in 2016^[25]. Causality was excluded in two patients, whereas most cases achieved a possible or even a probable causality level. Using both, RUCAM-based causality assessment and positive tests of unintentional re-exposures, valid causality was provided for numerous TCM herbs by other published analyses of liver injury [9,27,28,43].

It appears that patients with acute liver injury due to TCM herbs commonly have a good prognosis and no transition to chronic liver injury, at least under the treatment conditions of a hospital, and is possibly attributed to the exclusion of prolonged treatment as described in the present study (Table 2). This favorable outcome is in line with a previous RUCAM-based study, which does not report on severe courses^[27], but is in contrast to a retrospective study^[9] and another analysis^[28]: Both publications reported severe clinical courses with the risk of acute liver failure, requirement of liver transplant, and of death^[9,28]. In more detail, acute liver failure was reported in 7.8%, a requirement for liver transplant in 0.6%, and a fatality rate in 3.2%, but associated RUCAM-based causality gradings were not published in the study^[9]. This was done in another report of 54 patients with an RUCAM-based causality grading of probable for herbal TCM: One patient had used a herbal TCM product for 60 d and required a liver transplantation, while another one died after using TCM herb for 30 d^[28]. The difference in outcome between the present study and previous publications^[9,28] cannot validly be explained and is certainly open for discussion, especially regarding the duration of herbal TCM exposure, which was 19.5 d in this study (Table 2).

Of note, in addition to the 21470 patients, who were included in the TCM study cohort due to their normal ALT values, 472 patients corresponding to 2.3% had been admitted to the hospital for TCM treatment with increased ALT values on admission and were therefore not included in the TCM study cohort. If included, these patients may have alternative diagnoses as confounders, as initially increased ALT values may reflect already existing liver disease. Similar to the hospital conditions, alternative causes as confounding variables have been described in suspected cases of

Table 6 Causality assessment for cases 1-26 of the liver injury study cohort, using the updated Roussel Uclaf Causality Assessment Method^[25]

RUCAM items with attribution of scores (SC)														CAS	ES 1	-26											
of scores (SC)	sc	1	2	3	4	5	6	7	8	9	10	11	12	13	14	15	16	17	18	19	20	21	22	23	24	25	26
1 Time to onset from the																											
beginning of the herb																											
5-90 d		+2	+2	+2	+2	+2	+2	+2	+2	+2	+2	+2	+2	+2	+2	+2	+2	+2	+2	+1	+2	+2	+2	+2	+2	+2	+2
<5 or > 90 d	+1																										
Alternative: Time to onset																											
from cessation of the herb																											
≤ 15 d	+1																										
2 Course of ALT after cessation																											
of the herb											. 0									. 1							
Decrease ≥ 50% within 8 d	+3										+3				+3			+3		+1			+3				
Decrease ≥ 50% within 30 d		+2	+2	+2	+2	0		+2	+2	+2		0	+2	+2		+2	+2		+2		+2	+2		+2	+2	+2	+2
No information of continued	0					0						0															
drug use	0						0																				
Decrease ≥ 50% after the 30 th	U						U																				
day	_																										
Decrease < 50% after the 30 th	-2																										
day or recurrent increase																											
3 Risk factors																											
Alcohol use (current drinks/d:	+1																										
> 2 for woman, > 3 for men)	0	0	0	0	0	0	0	0	0	0	0	0	0	0	0	0		0	0	0.70	0	0	0	^	^	^	•
Alcohol use (current drinks/d:	0	U	0	0	0	0	0	0	0	0	0	0	0	0	0	0	0	0	0	0/0	0	0	0	0	0	0	0
≤ 2 for woman, ≤ 3 for men)																											
Age ≥ 55 yr	+1	0	+1	+1		+1	+1	+1	+1	+1	0	+1	+1	+1	0	0	+1	0	0	+1		+1		^	^	^	+1
Age < 55 yr	0	0			0						0				0	0		0	0		0		0	0	0	0	
4 Concomitant drug(s)/herb(s)														0	0	0	0	0	0	0.10							
None or no information	0			0				0						0	0	0	0	0	0	0/0	0	0					
Concomitant drug/herb with	0			0	0																	0		0			
incompatible time to onset																											
Concomitant drug/herb with	-1									-1															-1	-1	
compatible or suggestive time																											
to onset	_		_			_	_		_		_	•											_				•
Concomitant drug/herb	-2		-2			-2	-2		-2		-2	-2											-2				-2
known as hepatotoxin and																											
with compatible or suggestive																											
time to onset	_																										
Concomitant drug with	-3																										
evidence for its role in this																											
case (positive rechallenge or																											
validated test)																											
5 Search for alternative causes																											
Group I (7 causes)		a	a	NT	NT	α	Νī	a	a	α	α		ΝT		NT	α	Ø	NT	Νī	α / α	a	α	a	a	a	NT	Ø
HAV: Anti-HAV-IgM HBV: Anti-HBC-IgM, HBV-				N			N			Ø	Ø	N	N N	NI	N	Ø			N	Ø/Ø	Ø	Ø	N	Ø	Ø	N	Ø
DNA		Ø	Ø	1 N	IN	Ø	11	Ø	Ø	Ø	Ø	IN	11	N	11	Ø	Ø	11	IN	W/W	Ø	Ø	11	Ø	Ø	IN	Ø
HCV: Anti-HCV, HCV-RNA		α	α	NI	α	α	NI	NI	α	α	α	N	NI	NI	NT	Ø	Ø	NT	NT	Ø/Ø	Ø	α	NI	a	Ø	Ø	Ø
			Ø Ø	N	Ø Ø	Ø					Ø	Ø	N	N Ø	N Ø	Ø		N		Ø/Ø			N		Ø		
HEV I-C. HEV BNA		Ø	Ø	Ø	Ø	Ø	Ø	Ø	Ø	Ø	Ø	Ø	Ø	Ø	Ø	Ø	Ø	Ø	Ø	שוש	Ø	Ø	Ø	Ø	Ø	Ø	Ø
HEV-IgG, HEV-RNA		a	a	α	a	α	a	a	a	α	α	α	α	a	NT	α	Ø	a	α	Ø/Ø	a	α	a	a	a	Ø	Ø
Hepatobiliary sonography/		Ø	Ø	Ø	Ø	Ø	Ø	Ø	Ø	Ø	Ø	Ø	Ø	Ø	N	Ø	Ø	Ø	Ø	שוש	Ø	Ø	Ø	Ø	Ø	Ø	Ø
colour Doppler sonography of liver vessels/endo-																											
•																											
sonography/CT/MRC Alcoholism		NT	NT	NT	NT	N.T	Νī	NT	NT	NT	NT	NT	ΝT	NT	NT	ΝT	NT	NT	Νī	NI /NI	NT	NT	NT	NT	NT	NT	N.T
						IN							N N		N N	N N		N N		N/N N/N						N	
Acute recent hypotension		IN	IN	N	IN		IN	IN	IN	IN	IN	IN	IN	IN	N	IN	N	IN	IN	IN/IN	IN						
history (particularly if																											
underlying heart disease)																											
Group II (5 causes)																											
Complications of underlying																											
disease(s) such as sepsis,																											
metastatic malignancy,																											
autoimmune hepatitis, chronic																											
hepatitis B or C, primary																											
biliary cholangitis or sclerosing																											
cholangitis, genetic liver diseases																											



Infection suggested by PCR and titre change for CMV (anti-CMV-IgM, anti-		N	N	N	N	N	N	N	N	N	N	N	N	N	N	N	N	N	N	N/N	N	N	N	N	N	N	N
CMV-IgG)																											
EBV (anti-EBV-IgM, anti-EBV-		Ø	Ø	Ø	Ø	Ø	Ø	Ø	Ø	Ø	Ø	Ø	Ø	Ø	Ø	Ø	Ø	Ø	Ø	Ø/Ø	Ø	Ø	Ø		Ø	Ø	Ø
IgG) HSV (anti-HSV-IgM, anti-		Ø	Ø	Ø	Ø	Ø	Ø	Ø	Ø	Ø	Ø	Ø		Ø	Ø	Ø	Ø	+	Ø	Ø/Ø	Ø	Ø	α	Ø	Ø	Ø	Ø
HSV-IgG)		Ø	Ø	Ø	Ø	Ø	Ø	v	V	Ø	Ø	Ø		Ø	Ø	Ø	Ø		Ø	\mathcal{D}/\mathcal{D}	Ø	v.	Ø	Ø	Ø	Ø	v
VZV (anti-VZV-IgM, anti-		Ø	Ø	Ø	Ø	Ø	Ø	Ø	Ø	Ø	Ø	Ø	Ø	Ø	Ø	Ø	Ø	Ø	Ø	Ø/Ø	Ø	Ø	Ø	Ø	Ø	Ø	Ø
VZV- IgG)																				,							
Evaluation of group I and II		Ø	Ø	Ø	Ø	Ø	Ø	Ø	Ø	Ø	Ø	Ø	Ø	Ø	Ø	Ø	Ø	Ø	Ø	Ø/Ø	Ø	Ø	Ø		Ø	Ø	Ø
All causes - groups I and II -	+2																										
reasonably ruled out																											
The 7 causes of group I ruled	+1																										
out																											
6 or 5 causes of group I ruled	0			0	0		0						0		0			0	0							0	
out														_													
Less than 5 causes of group I	-2	-2	-2			-2		-2	-2	-2	-2	-2		-2		-2	-2			1	-2	-2	-2	-2	-2		-2
ruled out	-3																										
Alternative cause highly probable	-3																										
6 Previous information on																											
hepatotoxicity of the herb																											
Reaction labelled in the	+2	+2	+2	+2	+2		+2	+2		+2	+2		+2	+2	+2	+2	+2	+2	+2	+2/+2	+2	+2	+2	+2	+2	+2	+2
product characteristics	_	_	_	_	_		_	_		_	_		_	_	_	_	_	_	_	-, -	_	_	_	_	_	_	_
Reaction published but	+1								+1																		
unlabelled																											
Reaction unknown	0					0						0															
7 Response to unintentional																											
reexposure																											
Doubling of ALT with the herb	+3																										
alone, provided ALT below 5																											
ULN before reexposure																											
Doubling of ALT with the herb	+1																			+1							
already given at the time of																											
first reaction Increase of ALT but less than	2																										
ULN in the same conditions as	-2																										
for the first administration																											
101 the first autimistration																											
Other situations	0	0	0	0	0	0	0	0	0	0	0	0	0	0	0	0	0	0	0		0	0	0	0	0	0	0

Total score for causality: \leq 0/excluded; 1-2/unlikely; 3-5/possible; 6-8/probable; \geq 9/highly probable. Considered were the items for the hepatocellular type of liver injury and the data of 26 patients with normal ALT values at hospital admission, who experienced elevated ALT levels > 5 × ULN after use of herbal TCM. In the above section 4 (part 1 of the tabula) of concomitant drug(s), the following TCM herbs and drugs were considered. In the section 5 (search for alternative causes in part 2 of the tabula), the symbol of (n) denotes that the obtained result was negative, whereas (\varnothing) indicates that assessment was not performed. ALT: Alanine aminotransferase; AST: Aspartate aminotransferase; CT: Computed tomography; HAV: Hepatitis A virus; HBc: Hepatitis B core; HBV: Hepatitis B virus; HCV: Hepatitis C virus; CMV: Cytomegalovirus; EBV: Epstein Barr virus; HEV: Hepatitis E virus; HSV: Herpes simplex virus; MRC: Magnetic resonance cholangiography; PCR: Polymerase chain reaction; RUCAM: Roussel Uclaf Causality Assessment Method; ULN: Upper limit normal; VZV: Varicella zoster virus.

DILI^[44,45] and HILI^[46] including those caused by TCM herbs^[9,46], and dietary supplements^[46-50].

It is likely that in the real world, some patients seeking therapy with TCM herbs have a pre-existing, initially not recognized liver disease $^{[9]}$. Uncertainty exists as to whether pre-existing liver disease is a risk factor for liver injury by TCM herbs, in analogy to some chronic liver diseases such as non-alcoholic fatty liver disease or alcoholic liver disease, which are risk factors of druginduced liver injury (DILI) by some special drugs $^{[51,52]}$. Our study clearly differentiated liver injury with ALT values of \geq 5 \times ULN from ALT abnormalities with ALT values of < 5 \times ULN (Table 1). Those are considered as an adaptive phenomenon due to the metabolism of the chemicals provided from the herbs to the liver.

These adaptive abnormalities are clinically not relevant. The present data do not allow the general clinical recommendations to analyze ALT before therapy with TCM herbs is considered, as liver injury is unpredictable. ALT assessment may be helpful in legal situations to prevent later patient claims.

The rarity of hepatotoxic reactions together with normal dosages of herbal TCM used in this study imply idiosyncrasy as a cause rather than an intrinsic mechanism, which is dose-dependent and can be elucidated by experimental studies. However, pathogenetic steps leading to the dose-independent idiosyncratic liver injury are largely unknown due to lack of appropriate animal models^[17]. In analogy with other herbs, TCM herbs including those incriminated as

causes of liver injury in the present study (Tables 3 and 5) contain dozens of known chemicals as ingredients but their specific hepatotoxic potency is difficult to assess and remains largely unknown^[28]. Another problem of most TCM therapy regimens is the multiplicity of herbs included as ingredients in herbal mixtures^[19,28], such as up to 35 in the present study (Table 5). Multiple plant chemicals of many herbs may lead to an increased risk of liver injury, which were described at least for DILI if several drugs were co-administered^[53], and for herb-herb interactions or herb-drug interactions, if concomitantly used with Western drugs^[54]. Used as co-medication to Western antipsychotic drugs such as quetiapine, clozapine, and olanzapine, in the case of Bupleuri radix it is known that this is associated with nearly 60% of the risk of adverse outcomes^[4,12,55]. Other potential risk factors for liver injury by TCM herbs may include higher dosages and lipophilicity of chemicals and known conditions from DILI cases^[56]. Publications on the quality problems of some herbal TCM products^[20-24] called for providing excellent quality for our patients as high priority, which is a strength of this study and avoids discussions around product quality as causative for the observed liver injury.

In the present study, Bupleuri radix and Scutellariae radix are the two TCM herbs most implicated in liver injury (Tables 3-5). However, both herbs turned out to be the most frequently prescribed drugs in the TCM hospital in Bad Kötzting in general^[57]. Even though liver injury from Polygonum multiflorum has increasingly been reported in recent years^[9-11], but convincing evidence for causality is limited in the present analysis (Tables 3-5). Previous regulatory discussions focused on herbal products containing unsaturated pyrrolizidine alkaloids (PAs), and in 2012, EMA stated that herbal medicinal products containing herbal preparations with toxic, unsaturated PAs (even in very low amounts) should not be used orally^[58]. Used in high amounts for a prolonged period, PAs can cause HSOS (hepatic sinusoidal obstruction syndrome)[19]. TCM herbs also include Jue Ming Zi (Cassia), but only its leaves and fruits contain PAs and may cause HSOS[19,58]. Cassiae semen lacks PAs that has been used by two patients, who as expected had no signs of HSOS (Table 5).

The use of herbal TCM is widely considered less risky as compared with synthetic drugs, although data on direct comparisons are not available in support of this view. Populations using herbal TCM, drugs, either alone, or combined experience more DILI than HILI, possibly due to a higher use of drugs^[27]. Valid data of incidence and prevalence of HILI caused by TCM herbs are lacking^[19], and respective data cannot be derived from the present study with a low frequency of liver injury of 0.12% among all 21470 patients treated with herbal TCM. Valid data were published for drugs, showing that idiosyncratic DILI is a rare event, in a population-based French study with an annual estimated incidence of 13.9 ± 2.4 cases per 100000 inhabitants^[53]. A good overview of suspicious TCM

herbs is provided in several reports^[2,13-15,34], which were also used for comparison in our own survey (Table 5). Nevertheless, the list of suspected TCM herbs remains tentative (Tables 3-5).

Limitations of our study: The focus of our investigation was on ALT levels > 5 × ULN, considering thereby real HILI cases. Cases with ALT elevations between 2 and 5 × ULN are per definition not real but milder HILI due to treatment with TCM herbs, not requiring additional causality proof using RUCAM. As all patients with real HILI had a good outcome with ALT normalization during the relatively short followup periods, this favorable outcome can be expected also for patients with milder HILI. A single normal pre-treatment ALT value likely excludes pre-existing liver disease, though little uncertainty remains, which would decrease rather than increase the overall frequency of HILI by TCM. By study protocol, patients with increased ALT values were explicitly not included, although it would have been of interest how TCM treatment influences increased pre-treatment ALT values.

In this report, we present liver injury data for the first time derived from a prospective, hospital-based and large-scale study of 21470 patients, who received treatment with TCM herbs and had no liver disease before. ALT was used as a diagnostic biomarker to exclude liver disease prior to therapy initiation and to assess liver integrity during and after the therapy. This study of 21470 patients revealed that herbal TCM products cause rare liver injury in 26 patients corresponding to 0.12%. Liver injury rapidly improved in most patients following cessation of the therapy, also substantiating causality for the suspected TCM herbs. Under the present study conditions, a transition of acute liver injury to a chronic course was not observed. As these encouraging results are based on strict protocol in a hospital setting, it remains to be established whether these data can be transferred to normal field conditions. Indeed, in the real world confounding variables prevail, such as pre-existing chronic liver diseases, complex therapy conditions of co-medication with Western drugs, and possible problems of herbal TCM product quality regarding misidentification of herbs, impurities of heavy metals, pesticides and other toxins, and adulteration by Western drugs to enhance efficacy. To be on the side of caution and for risk minimizing physicians are well advised to inform patients about the low risk and symptoms of liver injury associated with the use of TCM herbs, if patients decide on this special therapy option.

COMMENTS

Background

Herbal Traditional Chinese Medicines (TCMs) are worldwide in common use, which is well documented in the literature. They are highly appreciated, as



they are of natural origin, and mainly based the belief of their efficiency and lack of adverse events, and their preference as valuable alternatives over a conventional treatment with synthetic drugs. However, some criticism emerged regarding the issue of efficiency, and adverse reactions ranging from clinically not relevant events to more severe ones including suspected liver injury.

Research frontiers

In a prospective, hospital-based study, patients with normal values of alanine aminotransferase (ALT) as a diagnostic marker for ruling out pre-existing liver disease were enrolled and reassessed on discharge by routine laboratory within a safety program carried out at the First German Hospital of TCM from 1994 to 2015. Liver injury was detected in 26/21470, patients (0.12%) with normal liver tests prior to treatment initiation. In most of the liver injury cases, the Roussel Uclaf Causality Assessment Method (RUCAM)-based causality for herbal TCM was graded as "possible".

Innovations and breakthroughs

In this report, the authors present for the first time liver injury data derived from a prospective, hospital based and large-scale study of 21470 patients, who received treatment with TCM herbs and had no liver disease before.

Applications

The findings in this study may help to bring more objectification into discussion about TCM herbs and their risks of liver injury. As long as the therapeutic efficacy of TCM herbs is poorly documented in the scientific literature, even low risk of liver injury by TCM herbs has to be communicated to all potential consumers and to the academic public.

Terminology

Liver injury was defined ALT \geqslant 5 × ULN = upper limit of normal as clinically relevant.

Peer-review

This is an interesting and well-written study.

ACKNOWLEDGMENTS

We thank the staff members at the TCM hospital in Bad Kötzting and all colleagues from the Beijing University of Chinese Medicine for their support and critical comments.

REFERENCES

- 1 Ge S, He TT, Hu H. Popularity and customer preferences for overthe-counter Chinese medicines perceived by community pharmacists in Shanghai and Guangzhou: a questionnaire survey study. *Chin Med* 2014; 9: 22 [PMID: 25243017 DOI: 10.1186/1749-8546-9-22]
- National Institutes of Health (NIH) and LiverTox. Chinese and other Asian herbal medicines. 2016. Accessed on 23 April 2017. Available from: URL: http://livertox.nih.gov/ChineseAndOther AsianHerbalMedicines.htm
- Teschke R, Wolff A, Frenzel C, Eickhoff A, Schulze J. Herbal traditional Chinese medicine and its evidence base in gastrointestinal disorders. *World J Gastroenterol* 2015; 21: 4466-4490 [PMID: 25914456 DOI: 10.3748/wjg.v21.i15.4466]
- 4 Teo DC, Ng PS, Tan SH, Lim AT, Toh DS, Chan SY, Cheong HH. Drug-induced liver injury associated with Complementary and Alternative Medicine: a review of adverse event reports in an Asian community from 2009 to 2014. BMC Complement Altern Med 2016; 16: 192 [PMID: 27389194 DOI: 10.1186/s12906-016-1168-z]
- 5 Ekor M. The growing use of herbal medicines: issues relating to adverse reactions and challenges in monitoring safety. Front Pharmacol 2014; 4: 177 [PMID: 24454289 DOI: 10.3389/ fphar.2013.00177]
- 6 Teschke R. Traditional Chinese Medicine Induced Liver Injury. J Clin

- Transl Hepatol 2014; 2: 80-94 [PMID: 26357619 DOI: 10.14218/ JCTH.2014.00003]
- 7 Kumana CR, Ng M, Lin HJ, Ko W, Wu PC, Todd D. Hepatic venoocclusive disease due to toxic alkaloid herbal tea. *Lancet* 1983; 2: 1360-1361 [PMID: 6139688 DOI: 10.1016/S0140-6736(83)91112-1]
- 8 **Teschke R**, Wolff A, Frenzel C, Schulze J. Review article: Herbal hepatotoxicity--an update on traditional Chinese medicine preparations. *Aliment Pharmacol Ther* 2014; **40**: 32-50 [PMID: 24844799 DOI: 10.1111/apt.12798]
- Zhu Y, Niu M, Chen J, Zou ZS, Ma ZJ, Liu SH, Wang RL, He TT, Song HB, Wang ZX, Pu SB, Ma X, Wang LF, Bai ZF, Zhao YL, Li YG, Wang JB, Xiao XH; Specialized Committee for Drug-Induced Liver Diseases, Division of Drug-Induced Diseases, Chinese Pharmacological Society. Hepatobiliary and pancreatic: Comparison between Chinese herbal medicine and Western medicine-induced liver injury of 1985 patients. *J Gastroenterol Hepatol* 2016; 31: 1476-1482 [PMID: 26896664 DOI: 10.1111/jgh.13323]
- Yu J, Xie J, Mao XJ, Wang MJ, Li N, Wang J, Zhaori GT, Zhao RH. Hepatoxicity of major constituents and extractions of Radix Polygoni Multiflori and Radix Polygoni Multiflori Praeparata. *J Ethnopharmacol* 2011; 137: 1291-1299 [PMID: 21840387 DOI: 10.1016/j.jep.2011.07.055]
- 11 China Food and Drug Administration. Consideration of the risks of liver injury caused by Polygonum multiflorum. Accessed on May 05, 2017. Available from: URL: http://www.sda.gov.cn/WS01/ CL0051/102902.html
- 12 Lee CH, Wang JD, Chen PC. Risk of liver injury associated with Chinese herbal products containing radix bupleuri in 639,779 patients with hepatitis B virus infection. *PLoS One* 2011; 6: e16064 [PMID: 21264326 DOI: 10.1371/journal.pone.0016064]
- Woo HJ, Kim HY, Choi ES, Cho YH, Kim Y, Lee JH, Jang E. Drug-induced liver injury: A 2-year retrospective study of 1169 hospitalized patients in a single medical center. *Phytomedicine* 2015; 22: 1201-1205 [PMID: 26598920 DOI: 10.1016/j.phymed.2015.10.002]
- Dağ MS, Aydınlı M, Oztürk ZA, Türkbeyler IH, Koruk I, Savaş MC, Koruk M, Kadayıfçı A. Drug- and herb-induced liver injury: a case series from a single center. *Turk J Gastroenterol* 2014; 25: 41-45 [PMID: 24918129 DOI: 10.5152/tjg.2014.4486]
- Ou P, Chen Y, Li B, Zhang M, Liu X, Li F, Li Y, Chen C, Mao Y, Chen J. Causes, clinical features and outcomes of drug-induced liver injury in hospitalized patients in a Chinese tertiary care hospital. Springerplus 2015; 4: 802 [PMID: 26702391 DOI: 10.1186/s40064-015-1600-8]
- Teschke R, Wolff A, Frenzel C, Schulze J. Letter: Herbal hepaotoxicity-an update on traditional Chinese medicine preparations; authors' reply. *Aliment Pharmacol Ther* 2014; 40: 738-740 [PMID: 25123394 DOI: 10.1111/apt.12887]
- 17 Teschke R, Eickhoff A. Herbal hepatotoxicity in traditional and modern medicine: actual key issues and new encouraging steps. Front Pharmacol 2015; 6: 72 [PMID: 25954198 DOI: 10.3389/fphar.2015.00072]
- Frenzel C, Teschke R. Herbal Hepatotoxicity: Clinical Characteristics and Listing Compilation. *Int J Mol Sci* 2016; 17: pii: E588 [PMID: 27128912 DOI: 10.3390/ijms17050588]
- 19 Teschke R, Larrey D, Melchart D, Danan G. Traditional Chinese Medicine (TCM) and herbal hepatotoxicity: RUCAM and the role of novel diagnostic biomarkers such as microRNAs. *Medicines* 2016; 3: 18 [DOI: 10.3390/medicines3030018]
- 20 Ernst E. Adulteration of Chinese herbal medicines with synthetic drugs: a systematic review. *J Intern Med* 2002; 252: 107-113 [PMID: 12190885 DOI: 10.1046/j.1365-2796.2002.00999.x]
- 21 Shaw D. Toxicological risks of Chinese herbs. *Planta Med* 2010; 76: 2012-2018 [PMID: 21077025 DOI: 10.1055/s-0030-1250533]
- 22 Efferth T, Kaina B. Toxicities by herbal medicines with emphasis to traditional Chinese medicine. *Curr Drug Metab* 2011; 12: 989-996 [PMID: 21892916 DOI: 10.2174/138920011798062328]
- 23 Zhang L, Yan J, Liu X, Ye Z, Yang X, Meyboom R, Chan K, Shaw D, Duez P. Pharmacovigilance practice and risk control of Traditional Chinese Medicine drugs in China: current status and future perspective. *J Ethnopharmacol* 2012; 140: 519-525 [PMID: 22374080





- DOI: 10.1016/j.jep.2012.01.058]
- 24 Posadzki P, Watson L, Ernst E. Contamination and adulteration of herbal medicinal products (HMPs): an overview of systematic reviews. Eur J Clin Pharmacol 2013; 69: 295-307 [PMID: 22843016 DOI: 10.1007/s00228-012-1353-z]
- 25 Danan G, Teschke R. RUCAM in Drug and Herb Induced Liver Injury: The Update. *Int J Mol Sci* 2015; 17: 14 [PMID: 26712744 DOI: 10.3390/ijms17010014]
- 26 Teschke R, Danan G. Causality assessment methods in drug-induced liver injury. In: Drug-induced Liver Toxicity. Editors: Minjun Chen and Yvonne Will. Series: Methods in Pharmacology and Toxicology/Y. James Kang David C. Casey. Berlin Germany: Springer Protocols, Springer, 2017
- 27 Nin Chau T, Cheung WI, Ngan T, Lin J, Lee KW, Tat Poon W, Leung VK, Mak T, Tse ML; Hong Kong Herb-Induced Liver Injury Network (HK-HILIN). Causality assessment of herb-induced liver injury using multidisciplinary approach and Roussel Uclaf Causality Assessment Method (RUCAM). Clin Toxicol (Phila) 2011; 49: 34-39 [PMID: 21114414 DOI: 10.3109/15563650.2010.537662]
- Zhang P, Ye Y, Yang X, Jiao Y. Systematic Review on Chinese Herbal Medicine Induced Liver Injury. Evid Based Complement Alternat Med 2016; 2016: 3560812 [PMID: 27651817 DOI: 10.1155/2016/3560812]
- Wang J, Ma Z, Niu M, Zhu Y, Liang Q, Zhao Y, Song J, Bai Z, Zhang Y, Zhang P, Li N, Meng Y, Li Q, Qin L, Teng G, Cao J, Li B, Chen S, Li Y, Zou Z, Zhou H, Xiao X. Evidence chain-based causality identification in herb-induced liver injury: exemplification of a well-known liver-restorative herb Polygonum multiflorum. Front Med 2015; 9: 457-467 [PMID: 26459430 DOI: 10.1007/s11684-015-0417-8]
- 30 Zhu Y, Liu SH, Wang JB, Song HB, Li YG, He TT, Ma X, Wang ZX, Wang-Li-ping, Zhou K, Bai YF, Zou ZS, Xiao XH. [Clinical Analysis of Drug-induced Liver Injury Caused by Polygonum multiflorum and its Preparations]. Zhongguo Zhongxiyi Jiehe Zazhi 2015; 35: 1442-1447 [PMID: 26882605]
- 31 Papafragkakis C, Ona MA, Reddy M, Anand S. Acute Hepatitis after Ingestion of a Preparation of Chinese Skullcap and Black Catechu for Joint Pain. Case Reports Hepatol 2016; 2016: 4356749 [PMID: 27144042 DOI: 10.1155/2016/4356749]
- 32 Hager S, Dai J, Fischer V, Lüthke F, Staudinger A. East Meets West: Synergy through Diversity. Forsch Komplementmed 2016; 23 Suppl 2: 3-7 [PMID: 27272152 DOI: 10.1159/000444766]
- 33 Chinese Pharmacopoeia Commission (ed): Pharmacopoeia of the People's Republic of China 2010, English Edition vol. I, Appendix IID A-25. Beijing: China Medical Science Press, 2010
- 34 Teschke R, Schulze J, Eickhoff A, Danan G. Drug Induced Liver Injury: Can Biomarkers Assist RUCAM in Causality Assessment? Int J Mol Sci 2017; 18: E803 [PMID: 28398242 DOI: 10.3390/ ijms18040803]
- Weidenhammer W, Melchart D. Quality Profiling at the TCM Hospital Bad Kötzting - Examples from an Ongoing Systematic Patient Documentation. Forsch Komplementmed 2016; 23 Suppl 2: 8-15 [PMID: 27272539 DOI: 10.1159/000445009]
- Wagner H, Bauer R, Melchart D. New Analytical Monographs on TCM Herbal Drugs for Quality Proof. Forsch Komplementmed 2016; 23 Suppl 2: 16-20 [PMID: 27271998 DOI: 10.1159/000444730]
- Feng DD, Tang T, Lin XP, Yang ZY, Yang S, Xia ZA, Wang Y, Zheng P, Wang Y, Zhang CH. Nine traditional Chinese herbal formulas for the treatment of depression: an ethnopharmacology, phytochemistry, and pharmacology review. *Neuropsychiatr Dis Treat* 2016; 12: 2387-2402 [PMID: 27703356 DOI: 10.2147/NDT.S114560]
- 38 Melchart D, Linde K, Liao X, Hager S. Herbal treatment in a hospital for traditional Chinese medicine in Germany. *Phytomedicine* 1996; 3 (suppl 1): SL-128
- 39 Melchart D, Linde K, Weidenhammer W, Hager S, Liao J, Bauer R, Wagner H. Use of traditional drugs in a hospital of Chinese medicine in Germany. *Pharmacoepidemiol Drug Saf* 1999; 8: 115-120 [PMID: 15073936 DOI: 10.1002/(SICI)1099-1557(199903/04)8:23.0.CO;2-I]
- Wagner H, Bauer R, Melchart D, Xiao PG, Staudinger A. Chromatographic fingerprint analysis of herbal medicines, vol. 1-4. Wien: Springer, 2011

- 41 Bauer R, Tittel G. Quality assessment of herbal preparations as a precondition of pharmacological and clinical studies. *Phytomedicine* 1996; 2: 193-198 [PMID: 23194615]
- 42 Yu YC, Mao YM, Chen CW, Chen JJ, Chen J, Cong WM, Ding Y, Duan ZP, Fu QC, Guo XY, Hu P, Hu XQ, Jia JD, Lai RT, Li DL, Liu YX, Lu LG, Ma SW, Ma X, Nan YM, Ren H, Shen T, Wang H, Wang JY, Wang TL, Wang XJ, Wei L, Xie Q, Xie W, Yang CQ, Yang DL, Yu YY, Zeng MD, Zhang L, Zhao XY, Zhuang H; Drug-induced Liver Injury (DILI) Study Group; Chinese Society of Hepatology (CSH); Chinese Medical Association (CMA). CSH guidelines for the diagnosis and treatment of drug-induced liver injury. Hepatol Int 2017; 11: 221-241 [PMID: 28405790 DOI: 10.1007/s12072-017-9793-2]
- 43 Teschke R, Zhang L, Long H, Schwarzenboeck A, Schmidt-Taenzer W, Genthner A, Wolff A, Frenzel C, Schulze J, Eickhoff A. Traditional Chinese Medicine and herbal hepatotoxicity: a tabular compilation of reported cases. *Ann Hepatol* 2015; 14: 7-19 [PMID: 25536637]
- 44 Teschke R, Frenzel C, Wolff A, Eickhoff A, Schulze J. Drug induced liver injury: accuracy of diagnosis in published reports. *Ann Hepatol* 2014; 13: 248-255 [PMID: 24552867]
- 45 Shahbaz O, Mahajan S, Lewis JH. Highlights of Drug and Herbinduced liver injury in the Literature from 2016: How Best to Translate New Information into Clinical Practice? Expert Opin Drug Metab Toxicol 2017; 13: 935-951 [PMID: 28772086 DOI: 10.1080/1742525 5.2017.1362391]
- 46 Teschke R, Schulze J, Schwarzenboeck A, Eickhoff A, Frenzel C. Herbal hepatotoxicity: suspected cases assessed for alternative causes. Eur J Gastroenterol Hepatol 2013; 25: 1093-1098 [PMID: 23510966 DOI: 10.1097/MEG.0b013e3283603e89]
- 47 Teschke R, Schulze J, Eickhoff A, Wolff A, Frenzel C. Mysterious Hawaii liver disease case - Naproxen overdose as cause rather than OxyELITE Pro? *J Liver Clin Res* 2015; 2: 1013
- 48 Teschke R, Schwarzenboeck A, Frenzel C, Schulze J, Eickhoff A, Wolff A. The mystery of the Hawaii liver disease cluster in summer 2013: A pragmatic and clinical approach to solve the problem. *Ann Hepatol* 2016; 15: 91-109 [PMID: 26626645]
- 49 Teschke R, Eickhoff A. The Honolulu Liver Disease Cluster at the Medical Center: Its Mysteries and Challenges. *Int J Mol Sci* 2016; 17: 476 [PMID: 27043544 DOI: 10.3390/ijms17040476]
- Teschke R, Eickhoff A. Suspected Liver Injury and the Dilemma of Causality. *Dig Dis Sci* 2017; 62: 1095-1098 [PMID: 28210906 DOI: 10.1007/s10620-016-4442-5]
- 51 Teschke R, Danan G. Diagnosis and Management of Drug-Induced Liver Injury (DILI) in Patients with Pre-Existing Liver Disease. *Drug* Saf 2016; 39: 729-744 [PMID: 27091053 DOI: 10.1007/s40264-016-0423-z]
- Teschke R, Danan G. Drug-induced liver injury: Is chronic liver disease a risk factor and a clinical issue? Expert Opin Drug Metab Toxicol 2017; 13: 425-438 [PMID: 27822971 DOI: 10.1080/1742525 5.2017.1252749]
- 53 Sgro C, Clinard F, Ouazir K, Chanay H, Allard C, Guilleminet C, Lenoir C, Lemoine A, Hillon P. Incidence of drug-induced hepatic injuries: a French population-based study. *Hepatology* 2002; 36: 451-455 [PMID: 12143055 DOI: 10.1053/jhep.2002.34857]
- 54 Posadzki P, Watson L, Ernst E. Herb-drug interactions: an overview of systematic reviews. *Br J Clin Pharmacol* 2013; 75: 603-618 [PMID: 22670731 DOI: 10.1111/j.1365-2125.2012.04350.x]
- 55 Zhang ZJ, Tan QR, Tong Y, Wang XY, Wang HH, Ho LM, Wong HK, Feng YB, Wang D, Ng R, McAlonan GM, Wang CY, Wong VT. An epidemiological study of concomitant use of Chinese medicine and antipsychotics in schizophrenic patients: implication for herbdrug interaction. *PLoS One* 2011; 6: e17239 [PMID: 21359185 DOI: 10.1371/journal.pone.0017239]
- 56 Chen M, Borlak J, Tong W. High lipophilicity and high daily dose of oral medications are associated with significant risk for drug-induced liver injury. *Hepatology* 2013; 58: 388-396 [PMID: 23258593 DOI: 10.1002/hep.26208]
- 57 Melchart D, Hager S, Dai J, Weidenhammer W. Quality Control and Complication Screening Programme of Chinese Medicinal Drugs at the First German Hospital of Traditional Chinese Medicine - A Retrospective Analysis. Forsch Komplementmed 2016; 23 Suppl 2:



21-28 [PMID: 27272353 DOI: 10.1159/000444983]

58 Yuen MF, Tam S, Fung J, Wong DK, Wong BC, Lai CL. Traditional Chinese medicine causing hepatotoxicity in patients with chronic

hepatitis B infection: a 1-year prospective study. Aliment Pharmacol Ther 2006; 24: 1179-1186 [PMID: 17014576 DOI: 10.1111/ j.1365-2036.2006.03111.x]

> P- Reviewer: Borzio M, Carvalho-Filho RJ, Tziomalos K







Published by Baishideng Publishing Group Inc

7901 Stoneridge Drive, Suite 501, Pleasanton, CA 94588, USA

Telephone: +1-925-223-8242

Fax: +1-925-223-8243

E-mail: bpgoffice@wjgnet.com

Help Desk: http://www.f6publishing.com/helpdesk

http://www.wjgnet.com

