

PET imaging in patients with meningioma—report of the RANO/PET Group

Norbert Galldiks, Nathalie L. Albert, Michael Sommerauer, Anca L. Grosu, Ute Ganswindt, Ian Law, Matthias Preusser, Emilie Le Rhun, Michael A. Vogelbaum, Gelareh Zadeh, Frédéric Dhermain, Michael Weller, Karl-Josef Langen, and Jörg C. Tonn

Department of Neurology, University Hospital Cologne, Cologne, Germany (N.G.); Institute of Neuroscience and Medicine, Research Center Juelich, Juelich, Germany (N.G., K-J.L.); Center of Integrated Oncology, Universities of Cologne and Bonn, Cologne, Germany (N.G.); Departments of Nuclear Medicine (N.L.A.), Radiation Oncology (U.G.), and Neurosurgery, Ludwig Maximilians-University of Munich, Munich, Germany (J.C.T.); Department of Neurology, University Hospital Zurich, Zurich, Switzerland (M.S.); Department of Nuclear Medicine and PET Centre, Aarhus University Hospital, Aarhus, Denmark (M.S.); Department of Radiation Oncology, University Hospital Freiburg, Freiburg, Germany (A.L.G.); Department of Clinical Physiology, Nuclear Medicine and PET, Rigshospitalet, University of Copenhagen, Copenhagen, Denmark (I.L.); Department of Medicine I and Comprehensive Cancer Centre CNS Tumours Unit, Medical University of Vienna, Vienna, Austria (M.P.); Department of Neurosurgery, University Hospital Lille, Lille, France (E.L.R.); Department of Neurological Surgery, Brain Tumor and Neuro-Oncology Center, Cleveland Clinic, Cleveland, Ohio, USA (M.A.V.); Department of Neurosurgery, Toronto Western Hospital, University Health Network, Toronto, Ontario, Canada (G.Z.); Department of Radiation Oncology, Gustave Roussy University Hospital, Villejuif, France (F.D.); Department of Nuclear Medicine, University Hospital Aachen, Aachen, Germany (K-J.L.); German Cancer Consortium, Partner Sites, Freiburg (A.L.G.) and Munich, Germany (J.C.T.)

Corresponding Author: Norbert Galldiks, MD, Institute of Neuroscience and Medicine (INM-3), Research Center Juelich, Leo-Brandt-Str. 5, 52425 Juelich, Germany (n.galldiks@fz-juelich.de).

Abstract

Meningiomas are the most frequent nonglial primary brain tumors and represent about 30% of brain tumors. Usually, diagnosis and treatment planning are based on neuroimaging using mainly MRI or, rarely, CT. Most common treatment options are neurosurgical resection and radiotherapy (eg, radiosurgery, external fractionated radiotherapy). For follow-up after treatment, a structural imaging technique such as MRI or CT is used. However, these structural imaging modalities have limitations, particularly in terms of tumor delineation as well as diagnosis of posttherapeutic reactive changes. Molecular imaging techniques such as PET can characterize specific metabolic and cellular features which may provide clinically relevant information beyond that obtained from structural MR or CT imaging alone. Currently, the use of PET in meningioma patients is steadily increasing. In the present article, we provide recommendations for the use of PET imaging in the clinical management of meningiomas based on evidence generated from studies being validated by histology or clinical course.

Key words

MRI | positron emission tomography | ligand | somatostatin | meningiomas

Meningiomas are the most common primary brain tumors and represent approximately 30% of intracranial tumors. According to the classification of the World Health Organization (WHO), the majority of meningiomas are benign (WHO grade I), exhibit slow growth, and have a low recurrence rate (5-y overall recurrence rate of ~5%

following complete resection).¹ In contrast, WHO grade II (atypical) and WHO grade III (malignant) meningiomas may show a more aggressive clinical behavior.² Atypical and malignant meningiomas have 5-y overall recurrence rates of 40% and 80%, respectively.³ Molecular factors with strong prognostic information^{4,5} and potential value

Importance of the study

This paper seeks to summarize all data published thus far on PET imaging in meningiomas, which account for levels 1–3 evidence according to the

Oxford Centre for Evidence-Based Medicine in order to provide recommendations for its use as a guideline for clinicians.

as predictive markers for targeted therapies have recently emerged.^{6–10} Most common treatment options are neurosurgical resection and various radiotherapy options such as radiosurgery and external fractionated radiotherapy.⁶

Contrast-enhanced structural imaging techniques such as MRI and CT (to delineate bony structures) are routinely used for defining the extent of the meningioma, treatment planning, and monitoring, as well as for follow-up after treatment, especially diagnosis of tumor recurrence. However, these structural imaging techniques have limitations in delineating meningiomas, especially at the skull base and in the case of bony involvement as well as in tumors with complex geometry.⁶ Furthermore, in the case of suspected residual or recurrent tumor, it can be challenging to distinguish viable tumor from scar tissue or posttherapeutic changes by CT or MRI alone, particularly after radiotherapy.

Molecular imaging modalities, which are not routinely used yet, may provide further diagnostic information. PET has meanwhile gained considerable importance for diagnostic purposes in general oncology. In neuro-oncology, particularly cerebral gliomas have been extensively studied using initially ¹⁸F-2-fluoro-2-deoxy-D-glucose (¹⁸F-FDG) and more recently amino acid PET tracers.^{11,12} In meningiomas, several tracers have been used, including specific somatostatin receptor (SSTR) ligands such as gallium-68 (⁶⁸Ga)-DOTA-Tyr3-octreotide (⁶⁸Ga-DOTATOC), ⁶⁸Ga-DOTA-D-Phe1-Tyr3-octreotate (⁶⁸Ga-DOTATATE), and ⁶⁸Ga-DOTA-1-Nal3-octreotide (⁶⁸Ga-DOTANOC). Currently, the number of PET examinations in meningioma patients is steadily increasing. The Response Assessment in Neuro-Oncology (RANO) Working Group and the European Association for Neuro-Oncology recently published guidelines for the use of PET in gliomas¹¹; here we have prepared evidence-based recommendations for the use of PET imaging in the diagnosis and follow-up of patients with meningiomas to guide clinicians from all disciplines involved in the management of patients with these tumors.

Search Strategy, Selection Criteria, and Levels of Validation

A PubMed search was performed of the published literature with the combination of the search terms “meningioma,” “PET,” “FDG,” “amino acid,” “somatostatin,” “DOTATOC,” “DOTATATE,” “DOTANOC,” “grading,” “delineation,” “radiotherapy,” and “extent” until September 2016. Additionally, articles identified through searches of the authors’ own files were included in the search. Results of the search were evaluated by the working group with respect to the level of evidence and the grade of validation of the PET studies examined. As described previously,¹¹ any study that correlated the PET

findings with histopathology was considered to represent the highest degree of validation. Next, correlation with MRI and with the patient’s clinical course was used for the second level of validation. Only papers constituting levels 1–3 evidence according to the Oxford Centre for Evidence-Based Medicine (“The Oxford 2011 Levels of Evidence”) were included.

Tracers for PET Imaging in Meningioma Patients

Several tracers addressing different molecular structures or pathophysiological pathways in meningioma cells are available for PET imaging and will be summarized in the following paragraphs.

Glucose PET

¹⁸F-FDG represents the most widely used tracer in oncological PET imaging.¹³ With a half-life of the ¹⁸F isotope of 110 minutes, the tracer does not need in-house production, which facilitates supply. Therefore, ¹⁸F-FDG is available at all PET centers independently of the presence of a cyclotron. Due to an increased glycolysis in neoplastic tissue, uptake of ¹⁸F-FDG is generally higher than in nonneoplastic tissue.^{14,15} However, there are several limitations for the use of ¹⁸F-FDG in meningioma. Meningiomas are mostly slow-growing tumors and their glucose metabolism might be only moderately elevated^{15–17} (Fig. 1). Furthermore, high physiological glucose uptake of the normal cerebral cortex leads to a low tumor-to-background ratio and therefore limits the sensitivity for the detection of meningioma tissue and its delineation from adjacent brain parenchyma.¹⁸ Moreover, ¹⁸F-FDG uptake is not tumor specific but may be increased in inflammatory tissue.¹⁸

PET Ligands for Somatostatin Receptors

Because of the overexpression of SSTRs in meningiomas,^{19–21} radiolabeled SSTR ligands can be used for the visualization of meningioma tissue. Somatostatin receptor subtype 2 has been found to be the most abundant isoform, with almost 100% expression in meningiomas.¹⁹ The most commonly applied SSTR ligands for PET imaging are ⁶⁸Ga-DOTATOC, ⁶⁸Ga-DOTATATE, and ⁶⁸Ga-DOTANOC. These tracers are also frequently used for imaging of neuroendocrine tumors, which likewise express high levels of SSTR.²² ⁶⁸Ga has a physical half-life of 68 minutes and can be produced with a ⁶⁸Ge/⁶⁸Ga generator system, which enables in-house production without need of an on-site cyclotron. PET ligands to SSTR

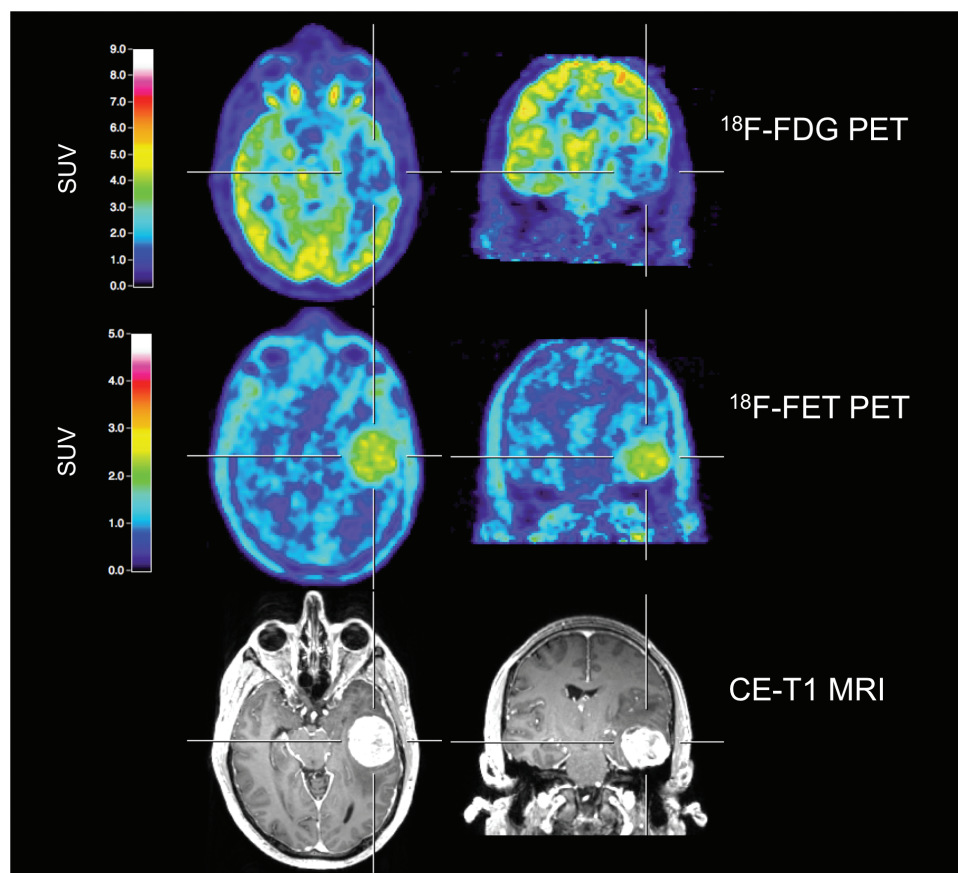

Fig. 1 A 43-year-old male patient with a newly diagnosed left temporal meningioma (WHO grade I), preoperatively examined by multimodal imaging. Both contrast-enhanced MRI and ^{18}F -FET PET allow a precise tumor delineation. Conversely, ^{18}F -FDG PET shows decreased metabolic activity, indicating its limitation for the evaluation of meningioma extent.

provide high sensitivity with excellent target-to-background contrast due to low uptake in bone and healthy brain tissue.^{23,24} However, the pituitary gland shows high physiological uptake which serves as a positive control but limits the exact delineation of meningioma extent in its close proximity.²⁵ Up to now, a comparative study of ^{68}Ga -DOTATOC, ^{68}Ga -DOTATATE, and ^{68}Ga -DOTANOC in meningioma patients is not available. An animal study with nude mice bearing xenografts of a human meningioma cell line (CH-157MN) revealed similar uptake kinetics of the 3 tracers, but tumor uptake ratios were higher with ^{68}Ga -DOTATATE, suggesting a higher diagnostic value of ^{68}Ga -DOTATATE for detecting meningiomas.²⁶ However, the uptake of all these tracers is relatively high compared with normal brain; thus, these differences are of less importance. Procedure guidelines for PET imaging with ^{68}Ga -DOTA-conjugated peptides have been published previously.²⁷

Amino Acid PET Tracers

Uptake of radiolabeled amino acids or their analogues, such as [^{11}C -methyl]-methionine (^{11}C -MET) and

O-(2-[^{18}F]-fluoroethyl)-L-tyrosine (^{18}F -FET), is mediated by the L-amino acid transporter system, and increased uptake is already seen in slow-growing tumors such as low-grade gliomas^{28–30} and meningiomas.^{31,32}

Amino acid PET tracers are widely used for glioma imaging as well as for the assessment of brain metastases after radiotherapy and have been integrated in many centers in clinical routine.^{11,12} Even though amino acid PET exhibits a better tumor-to-background contrast than ^{18}F -FDG PET,³³ the availability of specific SSTR ligands with even higher tumor-to-background contrast led to a limited use of amino acid PET in meningioma imaging.^{34,35} For the use of ^{11}C -MET, an on-site cyclotron is needed due to the short half-life (20 min) of ^{11}C . In contrast, ^{18}F -FET is (like ^{18}F -FDG) labeled with ^{18}F (half-life, 110 min) and can therefore be purchased and delivered independently of a local radiopharmaceutical setting. Interestingly, ^{18}F -FET does not accumulate in the pituitary gland in comparison with ^{11}C -MET and SSTR ligands; it may be superior in detecting intrasellar invasion of meningioma.³⁶ For therapeutic procedures such as boron neutron capture therapy, boronated amino acid PET probes have been used in meningiomas.^{37,38}

Other PET Tracers

^{11}C -choline can be used as a marker of increased phospholipid synthesis in tumor cells.³⁹ Over the last years, it has been mostly used in prostate cancer and is currently being replaced by prostate-specific membrane antigen (PSMA) ligands.^{39,40} As choline exhibits low uptake in the healthy brain tissue, the target-to-background contrast is good as well, but the experience in meningioma patients is limited to case reports so far, and only one small study on 7 patients compared the value of ^{11}C -choline with ^{18}F -FDG PET in meningiomas, indicating a higher target-to-background contrast for ^{11}C -choline than for ^{18}F -FDG.⁴¹

^{11}C -acetate is another possible PET tracer used in extracranial tumors which are difficult to detect by ^{18}F -FDG PET, such as renal carcinoma, prostate cancer, and hepatocellular carcinoma.^{42–44} Uptake of ^{11}C -acetate in tumor cells depends on the activation of anabolic pathways of fatty acids and sterol synthesis.^{18,45} The experience with this tracer for meningioma imaging is also very limited. So far, only one study on 22 patients has been published, stating that the tracer is superior to ^{18}F -FDG for the detection of meningioma and delineation of tumor extent for radiosurgery planning and the evaluation of treatment response.¹⁸

^{18}F -fluoride, which is used in imaging of bone metastasis of neoplastic tissue, might facilitate detection of bone invasion of meningiomas. There are 2 studies reporting superior detection of bone involvement with ^{18}F -fluoride compared with CT and MRI, which might assist in planning of surgery.^{46,47}

Aside from PET imaging with the specific purpose of meningioma imaging, meningiomas might be detected incidentally on PET scans using ^{11}C -PIB (Pittsburgh compound B) in patients with Alzheimer's disease,⁴⁸ ^{68}Ga -labeled PSMA ligand PET,⁴⁹ or dopamine transporter imaging in patients with Parkinson syndromes.⁵⁰

Clinical Applications for PET Imaging

Diagnosis/Differential Diagnosis

Mostly, meningiomas are well-defined, extra-axial masses, which may displace the adjacent brain. Furthermore, the cerebrospinal fluid (CSF) cleft sign can be present, representing a thin rim of CSF between tumor and brain parenchyma. Sometimes, however, meningiomas may become very large before causing clinical symptoms, and furthermore the distinction between an intra-axial and extra-axial origin may be difficult.⁵¹ Several other disease processes have a propensity for primary involvement of the dura mater or subdural space, giving a meningioma-like appearance, including lymphomas, brain metastases, other benign tumors (eg, schwannomas), inflammatory lesions (eg, neurosarcoidosis, Wegener's granulomatosis), and infections of the central nervous system (eg, tuberculosis).⁵²

Although PET plays no major role in the primary diagnosis of meningiomas, SSTR imaging may be helpful in terms of definition of gross target volume (GTV) and clinical target volume (CTV). A study comparing contrast-enhanced MRI and ^{68}Ga -DOTATOC PET/CT prior to radiotherapy reported that all meningiomas ($n = 190$) were detected by PET/CT. In

contrast, only 171 meningiomas were detected by contrast-enhanced MRI (90%), indicating an improved sensitivity for ^{68}Ga -DOTATOC PET in meningioma detection compared with contrast-enhanced MRI.²⁴ Particularly difficult to detect by standard MRI alone were tumors adjacent to the falx cerebri, tumors located at the skull base, tumors infiltrating bony structures, and tumors obscured by imaging artefacts or calcification (Fig. 2). The authors concluded that ^{68}Ga -DOTATOC PET/CT may provide additional information in patients with uncertain or equivocal results on MRI or could help to confirm a diagnosis of meningioma based on MRI. Moreover, ^{68}Ga -DOTATATE PET/CT helps to discriminate optic nerve sheath meningiomas in the differential diagnosis of other lesions being associated with the optic nerve⁵³ (Fig. 3). In a comparative study between MRI and ^{68}Ga -DOTATATE PET/CT, additional meningiomas were detected by PET, some of them even in retrospect not being visible yet in MRI.²³

However, expression of SSTRs may also be observed in esthesioneuroblastomas, leukocytes accumulating in chronic inflammatory tissue, pituitary tumors, gliomas, fibrous dysplasia of the bone, Paget's disease, and brain metastases originating from various extracranial tumors (eg, breast cancer).^{24,27} Such lesions, however, usually present with a lower uptake and with a distinct morphology and location that differ from meningiomas.

- PET ligands for SSTRs may add valuable diagnostic information to standard MRI in newly diagnosed brain lesions suspicious for meningiomas, especially concerning differential diagnosis and sensitivity to detect lesions (evidence level 2).

Tumor Grading

The uptake of ^{18}F -FDG correlates significantly with the WHO grade in meningiomas,^{14,15} but as a major limitation its uptake is not tumor specific and may be increased in inflammatory tissue.¹⁸ ^{11}C -choline may overcome this limitation and may be helpful for meningioma grading as well,⁴¹ but the present results are preliminary. Regarding PET ligands to SSTR, ^{68}Ga -DOTATATE binding correlates with tumor growth rate in WHO grades I and II meningiomas but is abolished in anaplastic (WHO grade III) meningiomas.³⁵ Data on the amino acid tracer ^{11}C -MET suggest a correlation with proliferative activity in meningiomas⁵⁴ but are controversial for noninvasive meningioma grading.^{34,55} Furthermore, its use is strictly limited to centers with an on-site cyclotron unit. Preliminary findings revealed that static and dynamic ^{18}F -FET parameters may provide additional information for noninvasive grading of meningiomas.³² The tracer ^{11}C -acetate seems not to be helpful for meningioma grading.¹⁸

- Up to now, only preliminary evidence for a potential benefit of PET for noninvasive meningioma grading is present (evidence level 3).

Delineation of Tumor Extent

A prerequisite for an improved delineation of tumor extent is a high tumor-to-background ratio derived from

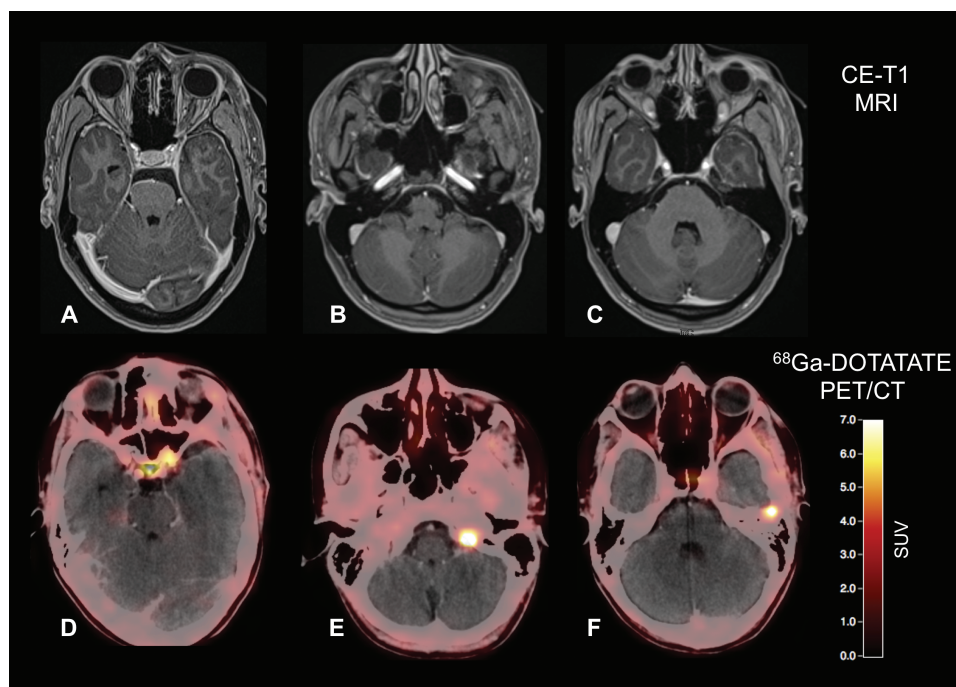

Fig. 2 Postoperative contrast-enhanced MRI and ^{68}Ga -DOTATATE PET/CT of a 32-year-old patient after resection of a WHO grade I meningioma show residual tumor located at the left internal carotid artery and at tumor at the tip of the left orbit (A, D). Surprisingly, 2 additional meningiomas were also visible on the ^{68}Ga -DOTATATE PET/CT (E, F), without corresponding contrast enhancement on MRI (B, C).

the administered PET tracer, preferably higher than the contrast that can be achieved by contrast-enhanced MRI (Fig. 4). Furthermore, regarding meningioma delineation, several different tissues are to be respected as background (eg, brain, bone, blood, fibrotic tissue, inflammatory lesions). Due to usually high levels of glucose in healthy brain parenchyma causing a poor tumor-to-background contrast, the tracer ^{18}F -FDG is not suitable for precise tumor delineation.¹⁷ On the other hand, PET ligands to SSTR and radiolabeled amino acids generally elicit high tumor-to-background ratios. In a comparative study using neuronavigated tissue sampling with histological confirmation, in various tumor locations ^{68}Ga -DOTATATE revealed a more precise delineation of tumor extent than contrast-enhanced MRI.²³ Furthermore, in meningiomas with osseous infiltration as well as in regions such as the skull base, orbita, and cavernous sinus, PET using ^{68}Ga -DOTATATE and ^{68}Ga -DOTATOC was also reported to provide a better tumor delineation than MRI.^{25,56,57} In the latter studies, however, histological confirmation of imaging findings was not performed. Similarly, studies using ^{11}C -MET or 2- ^{18}F -fluoro-L-tyrosine reported an improved tumor delineation compared with MRI, but again without histological confirmation.^{31,58,59} In one retrospective study with histological evaluation, ^{18}F -fluoride improved preoperative detection of bone infiltration.⁴⁶

- Different PET tracers might facilitate tumor delineation in meningiomas, especially in regions with low MR and CT

contrast such as the skull base, orbita, parafalcine area with involvement of the sagittal sinus, cavernous sinus, and any transosseous growth; best evidence exists currently for ^{68}Ga -DOTATATE (evidence level 2).

Value for Treatment Planning

Resection

Whenever treatment is considered in newly diagnosed meningiomas, surgical resection is the mainstay of therapy in the majority of locations. The surgical goal should be total excision of the lesion, including the involved dura.^{6,60} In order to achieve this goal, the exact delineation of the tumor has to be fully visualized prior to surgery, since bony involvement and extended dural infiltration might not be recognizable, even with the use of an operating microscope. This is especially the case for regions with low MR and CT contrast, such as the skull base, orbita, parafalcine area with involvement of the sagittal sinus, cavernous sinus, and any transosseous growth. Histology-controlled and imaging-guided resection studies using both ^{68}Ga -DOTATATE PET and MRI showed that ^{68}Ga -DOTATATE PET better delineates the extent of meningiomas than does contrast-enhanced MRI alone.^{23,61} Equally important, ^{68}Ga -DOTATATE PET helps to discriminate between recurrent tumor and scar tissue after previous surgery or radiotherapy with higher sensitivity and equal specificity compared with MRI.²³ This is of additional value to tailor

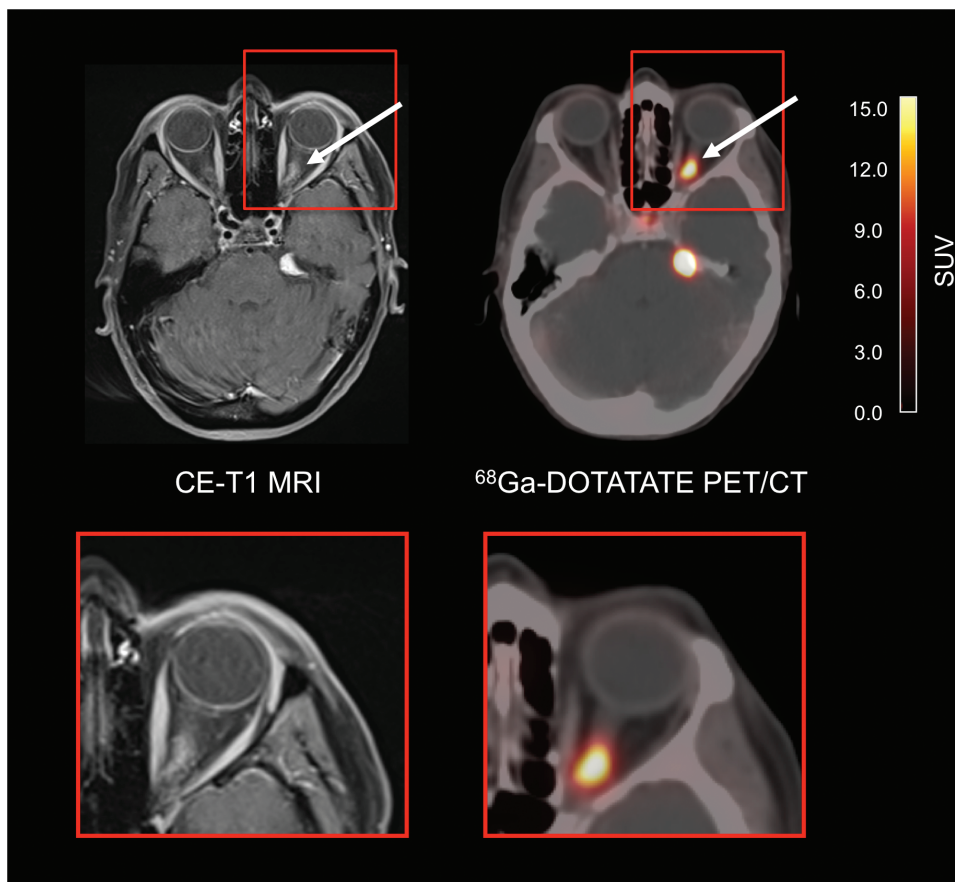

Fig. 3 A 43-year-old female patient with a history of a meningioma of the left optical sheath treated with surgery and radiotherapy 8 years ago. At follow-up, ⁶⁸Ga-DOTATATE PET/CT reveals multiple meningioma lesions, including meningioma recurrence at the optical sheath (arrows).

the resection, especially in recurrent, pretreated tumors. Thus, ⁶⁸Ga-DOTATATE PET provides additional valuable information regarding extent and localization of meningioma tissue, especially when this information is being integrated into neuronavigation systems.⁶²

- ⁶⁸Ga-DOTATATE PET improves the delineation of tumor extent in meningiomas with potential benefits for tumor resection (evidence level 2).

Radiation treatment planning

Target volume delineation plays a crucial role in the planning of high precision radiation therapy such as radiosurgery and stereotactic fractionated radiotherapy. In meningiomas, the GTV and CTV are delineated based on image fusion of contrast-enhanced CT and MRI. Usually, contrast-enhanced MRI visualizes the GTV very well. However, in a considerable number of cases, especially in tumors located at the skull base (meningiomas of the suprasellar region and the sphenoid wings are ~30% of cases), it is difficult to differentiate between normal dura tissue and tumor tissue, because both normal dura as well as bone show a high contrast enhancement. Moreover,

in tumors infiltrating the bone it is difficult to define the infiltration depth with high precision, despite using the bone window on CT images. In these cases, PET imaging may add helpful information. Furthermore, in postoperative MRI with inconclusive findings (eg, reactive changes), PET may aid in the identification of active tumor remnants in the planning of adjuvant radiotherapy after subtotal or partial tumor resection. For radiotherapy planning, it is necessary to fuse PET with MRI/CT due to the lower spatial resolution of PET alone.

¹¹C-MET PET can be integrated into radiation treatment planning⁶³ and significantly influence GTV delineation in meningiomas. Astner and colleagues demonstrated that in 32 patients with benign skull base meningiomas treated with stereotactic fractionated radiotherapy, the addition of ¹¹C-MET PET changed the GTV in all but 3 patients.³¹ In that study, ¹¹C-MET PET detected tumor areas with a mean volume of 1.6 mL which were not visualized on CT or MRI, leading to an enlargement of GTV of approximately 9%. At the same time, areas without tumor infiltration could be excluded from the GTV, and critical structures like optic nerves, the chiasm, and the pituitary gland could be spared more effectively.³¹ Furthermore, regarding the GTV definition, the addition of ¹¹C-MET PET to CT and MRI helps to significantly lower

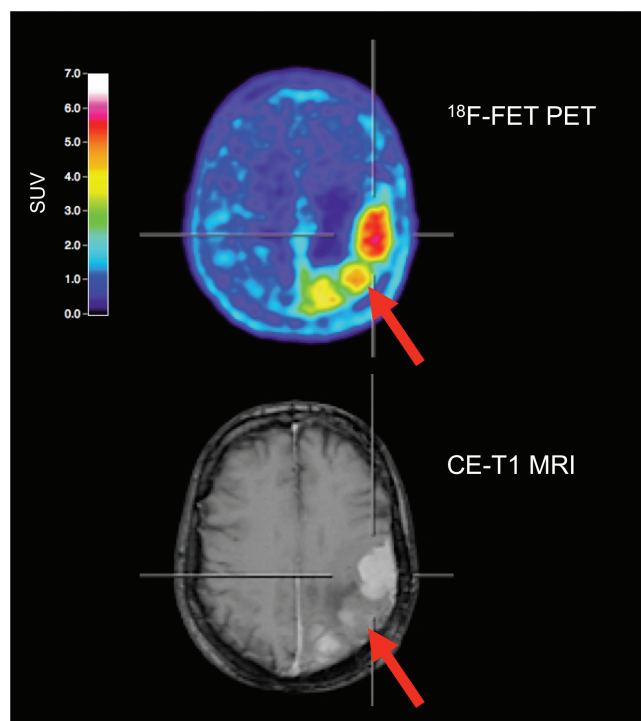

Fig. 4 Amino acid PET with ^{18}F -FET and contrast-enhanced MR images of a 68-year-old female meningioma patient (WHO grade I) with suspected recurrence 9 years after tumor resection at initial diagnosis. ^{18}F -FET PET identifies 3 hypermetabolic lesions, consistent with meningioma recurrence. In contrast, MRI shows prominent contrast enhancement in only 2 of 3 lesions. In that lesion (arrow, bottom), contrast enhancement is subtle and not well defined. ^{18}F -FET PET allows an improved delineation of this lesion (arrow, top).

the interobserver variability in comparison to MRI and CT alone.⁵⁹ Subsequently, other groups have confirmed these findings using other radiolabeled amino acids.⁵⁸

Milker-Zabel et al demonstrated an optimized target volume delineation for stereotactic fractionated radiation therapy in grades I–III meningiomas using ^{68}Ga -DOTATOC PET coregistered to CT and MRI.⁵⁶ In all patients, ^{68}Ga -DOTATOC PET delivered additional information concerning meningioma extent for fractionated stereotactic radiotherapy target definition. These results are supported by data reported subsequently by other groups^{57,64,65} (Figs. 5, 6).

- Amino acid PET and ^{68}Ga -DOTATOC PET add valuable diagnostic information for meningioma delineation, particularly helpful for radiotherapy planning by improving both GTV definition and dose sparing of organs at risk (evidence level 2).

Follow-up: Treatment Response, Progression

In a prospective study with 19 meningioma patients, serial ^{11}C -MET PET scans were used to evaluate the effect of stereotactic high-energy proton beam treatment (24 Gy in 4 consecutive daily 6-Gy fractions).⁶⁶ The authors observed no significant reduction of tumor size but an average tumor/brain ratio reduction of 19% in the total patient group, suggesting that ^{11}C -MET PET may enable an earlier evaluation of treatment effects than CT or

MRI. The long-term evaluation over 10 years of the same patient cohort revealed that in the majority of patients, MET uptake ratios showed a further decrease, whereas tumor size was predominantly unchanged throughout the follow-up.⁶⁷ As ^{68}Ga -DOTATOC PET is superior in both discriminating meningioma tissue from scars related to pretreatment and detecting meningiomas not (yet) seen in MRI, it is useful in cases of unclear differential diagnosis between tumor progression and posttherapeutic reactive changes.^{23,24,52} For the discrimination of scar tissue from vital tumor, Rachinger and colleagues demonstrated that standard MRI has a lower diagnostic performance than ^{68}Ga -DOTATATE PET: sensitivity, 79% versus 90%; specificity, 65% versus 74%; and positive predictive value, 84% versus 89%.²³ In line with this, a more recent ^{68}Ga -DOTATATE PET study with focus on transosseous growing meningiomas showed an even better diagnostic performance for pretreated lesions than standard MRI (sensitivity, 97% versus 54%; specificity, 100% versus 83%; positive predictive value, 100% versus 95%; and negative predictive value, 86% versus 23%).⁶¹

- Up to now, only preliminary evidence for a potential benefit of amino acid PET for treatment monitoring of radiotherapy is present (evidence level 3).
- ^{68}Ga -DOTATOC PET can be useful in cases of unclear differential diagnosis between tumor progression and posttherapeutic reactive changes (evidence level 2).

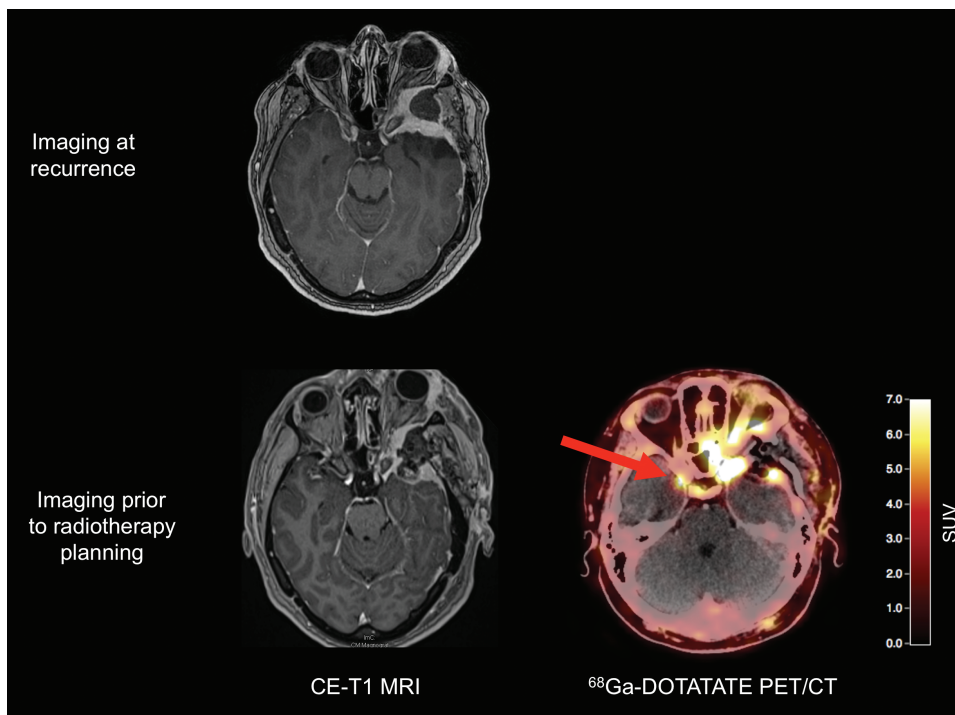

Fig. 5 A 42-year-old patient with exophthalmos and a history of a left sphenoid wing meningioma. Preoperative MRI shows tumor recurrence (top). Postoperative MRI (bottom left) shows an incomplete resection of the tumor, necessitating adjuvant radiotherapy. For radiotherapy planning, ^{68}Ga -DOTATATE PET/CT reveals an additional tumor located at the tip of the right sphenoid wing (arrow, bottom right).

^{68}Ga -DOTATOC PET

^{18}F -FET PET

CE-T1 MRI

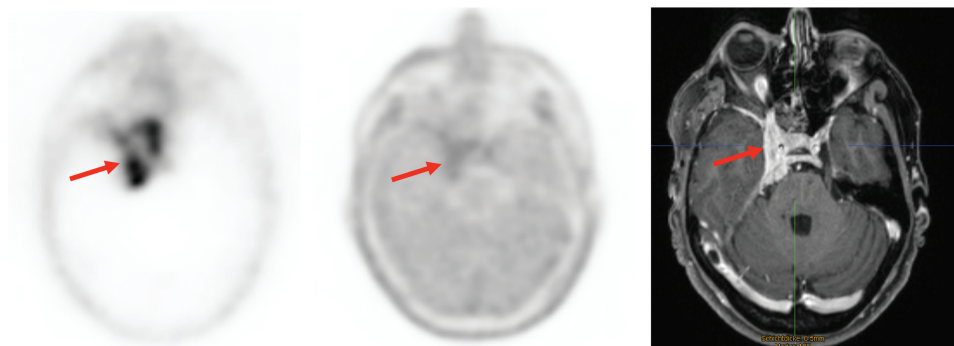

Fig. 6 Patient with a WHO grade I meningioma (arrows). In contrast to structural MRI, particularly ^{68}Ga -DOTATOC PET delineates meningioma extent more precisely. For radiotherapy planning, the contralateral unaffected side can be spared.

Current Limitations

PET data in relation to the clinical management of meningioma patients have predominantly been reported for small, retrospectively assembled patient series, and data were usually obtained in monocentric studies. Recent

encouraging findings in this field should therefore be validated in larger clinical prospective multicenter cohorts and trials. Moreover, further studies evaluating the correlation between PET imaging findings and histology are necessary and essential to define more accurately the impact of PET in this group of patients. Importantly, it has still to be demonstrated that a better tumor delineation

Table 1 Overview of the most relevant indications for PET imaging in meningioma patients

Clinical Indication	PET Ligands for Somatostatin Receptors	Amino Acid PET Tracers	Other PET Tracers
Detection of meningioma tissue/differential diagnosis	⁶⁸ Ga-DOTATOC and ⁶⁸ Ga-DOTATATE PET may add valuable diagnostic information ^{24,53}	na	na
Meningioma grading	⁶⁸ Ga-DOTATATE binding correlates with tumor growth rate in WHO grades I and II meningiomas ³⁵	¹¹ C-MET correlates with proliferative activity, ⁵⁴ but data on grading are controversial. ^{34,55} Static and dynamic ¹⁸ F-FET PET may provide additional information for meningioma grading ³²	¹¹ C-choline seems to be helpful for meningioma grading. ⁴¹ ¹¹ C-acetate seems not to be helpful ¹⁸
Delineation of tumor extent for resection planning	⁶⁸ Ga-DOTATATE PET delineates the meningioma extent better than standard MRI ^{23,61}	na	na
Delineation of tumor extent for radiation treatment planning	⁶⁸ Ga-DOTATOC PET delivers additional information on tumor extent for radiotherapy target definition ^{56,57,64,65}	¹¹ C-MET PET significantly influences GTV delineation in meningiomas ^{31,59}	na
Treatment monitoring	na	¹¹ C-MET PET allows an earlier evaluation of treatment effects than standard imaging. ^{66,67} Boronated amino acid PET probes may help to evaluate treatment effects ³⁸	na
Diagnosis of tumor progression/differentiation of tumor progression from posttreatment changes	⁶⁸ Ga-DOTATOC/ ⁶⁸ Ga-DOTATATE PET is useful for differentiation between progression and posttreatment changes ^{23,24,52}	na	na

na = not available.

allows better long-term tumor control. Another methodical concern of using PET for planning radiotherapy of meningioma is the definition of threshold values defining the radiation volumes (eg, GTV). Because meningiomas may have microscopic tumor growth and PET has a limited spatial resolution, empirical margins have to be added.

Outlook Perspective

Radiopeptide Therapy

By exchanging the radionuclide, the same tracer can be used either for diagnostics or for therapy (“theranostics”). The principle of peptide receptor radionuclide therapy (PRRT) is well established in the management of neuroendocrine tumors⁶⁸ and, more recently, has been introduced into meningioma treatment. An exchange of the short-lived positron emitter gallium-68 used for PET with a longer-lived β -emitter like lutetium-177 or yttrium-90 allows for receptor-targeted therapy. Due to the wide application in neuroendocrine tumors, the safety profile of SSTR-based PRRT is known and therapy is generally well tolerated.

Eight studies and one single-case study on PRRT treatment in meningioma have been published, reporting on ⁹⁰Y-DOTATOC, ¹⁷⁷Lu-DOTATATE, and ¹¹¹In-pentetreotide therapy in 124 patients.^{69–77} However, due to retrospective and prospective study designs, mixed patient populations, differences in administered doses, and varying response assessments as well as follow-up interval, pooling of

the present data is complex. Nevertheless, the high rate of reported disease stabilization and the possibility of a patient- or lesion-tailored therapy make PRRT a promising tool; however, future studies should include an adequate sample size with clear inclusion criteria, preferably a comparator to PRRT, and rigorous response assessment to determine the role of PRRT in meningioma management. In the future perspective, PRRT may be further optimized by a change to α -emitters and local application of the substance to increase the locally administered dose.^{78,79}

Conclusion

Compared with standard MRI, particularly PET ligands to SSTR (receptor subtype 2) add valuable additional diagnostic information. Based on the current levels of evidence, the most relevant indications for this group of tracers are differential diagnosis of newly diagnosed brain lesions suspicious for meningiomas, the delineation of meningioma extent in regions with low MR and CT contrast (eg, osseous infiltration) and complex anatomy (eg, skull base) for resection or radiotherapy planning, and the differentiation of tumor progression from a posttherapeutic reactive change such as scar tissue or radiation necrosis (Table 1). The evidence in this field justifies therefore a further validation in larger prospective multicenter clinical cohorts and trials for which standardized technical guidelines for imaging and readout procedures will now be developed.

Funding

None.

Conflict of interest statement. Related to the present work, all authors report no conflicts of interest.

References

- Louis DN, Perry A, Reifenberger G, et al. The 2016 World Health Organization Classification of Tumors of the Central Nervous System: a summary. *Acta Neuropathol.* 2016;131(6):803–820.
- Riemenschneider MJ, Perry A, Reifenberger G. Histological classification and molecular genetics of meningiomas. *Lancet Neurol.* 2006;5(12):1045–1054.
- Rogers L, Gilbert M, Vogelbaum MA. Intracranial meningiomas of atypical (WHO grade II) histology. *J Neurooncol.* 2010;99(3):393–405.
- Sahm F, Schrimpf D, Olar A, et al. TERT Promoter mutations and risk of recurrence in meningioma. *J Natl Cancer Inst.* 2016; 108(5):djv377.
- Sahm F, Schrimpf D, Stichel D, et al. DNA methylation-based classification and grading system for meningioma: a multicentre, retrospective analysis. *Lancet Oncol.* 2017;18(5):682–694.
- Goldbrunner R, Minniti G, Preusser M, et al. EANO guidelines for the diagnosis and treatment of meningiomas. *Lancet Oncol.* 2016;17(9):e383–e391.
- Abedalthagafi M, Bi WL, Aizer AA, et al. Oncogenic PI3K mutations are as common as AKT1 and SMO mutations in meningioma. *Neuro Oncol.* 2016;18(5):649–655.
- Brastianos PK, Horowitz PM, Santagata S, et al. Genomic sequencing of meningiomas identifies oncogenic SMO and AKT1 mutations. *Nat Genet.* 2013;45(3):285–289.
- Clark VE, Erson-Omay EZ, Serin A, et al. Genomic analysis of non-NF2 meningiomas reveals mutations in TRAF7, KLF4, AKT1, and SMO. *Science.* 2013;339(6123):1077–1080.
- Reuss DE, Piro RM, Jones DT, et al. Secretory meningiomas are defined by combined KLF4 K409Q and TRAF7 mutations. *Acta Neuropathol.* 2013;125(3):351–358.
- Albert NL, Weller M, Suchorska B, et al. Response Assessment in Neuro-Oncology Working Group and European Association for Neuro-Oncology recommendations for the clinical use of PET imaging in gliomas. *Neuro Oncol.* 2016;18(9):1199–1208.
- Galldiks N, Langen KJ, Pope WB. From the clinician's point of view—what is the status quo of positron emission tomography in patients with brain tumors? *Neuro Oncol.* 2015;17(11):1434–1444.
- Patel CN, Goldstone AR, Chowdhury FU, Scarsbrook AF. FDG PET/CT in oncology: “raising the bar”. *Clin Radiol.* 2010;65(7):522–535.
- Lee JW, Kang KW, Park SH, et al. 18F-FDG PET in the assessment of tumor grade and prediction of tumor recurrence in intracranial meningioma. *Eur J Nucl Med Mol Imaging.* 2009;36(10):1574–1582.
- Di Chiro G, Hatazawa J, Katz DA, Rizzoli HV, De Michele DJ. Glucose utilization by intracranial meningiomas as an index of tumor aggressivity and probability of recurrence: a PET study. *Radiology.* 1987;164(2):521–526.
- Cremerius U, Bares R, Weis J, et al. Fasting improves discrimination of grade 1 and atypical or malignant meningioma in FDG-PET. *J Nucl Med.* 1997;38(1):26–30.
- Delbeke D, Meyerowitz C, Lapidus RL, et al. Optimal cutoff levels of F-18 fluorodeoxyglucose uptake in the differentiation of low-grade from high-grade brain tumors with PET. *Radiology.* 1995;195(1):47–52.
- Liu RS, Chang CP, Guo WY, et al. 1-11C-acetate versus 18F-FDG PET in detection of meningioma and monitoring the effect of gamma-knife radiosurgery. *J Nucl Med.* 2010;51(6):883–891.
- Dutour A, Kumar U, Panetta R, et al. Expression of somatostatin receptor subtypes in human brain tumors. *Int J Cancer.* 1998;76(5):620–627.
- Reubi JC, Maurer R, Klijn JG, et al. High incidence of somatostatin receptors in human meningiomas: biochemical characterization. *J Clin Endocrinol Metab.* 1986;63(2):433–438.
- Menke JR, Raleigh DR, Gown AM, Thomas S, Perry A, Tihan T. Somatostatin receptor 2a is a more sensitive diagnostic marker of meningioma than epithelial membrane antigen. *Acta Neuropathol.* 2015;130(3):441–443.
- Johnbeck CB, Knigge U, Kjær A. PET tracers for somatostatin receptor imaging of neuroendocrine tumors: current status and review of the literature. *Future Oncol.* 2014;10(14):2259–2277.
- Rachinger W, Stoecklein VM, Terpililli NA, et al. Increased 68Ga-DOTATATE uptake in PET imaging discriminates meningioma and tumor-free tissue. *J Nucl Med.* 2015;56(3):347–353.
- Afshar-Oromieh A, Giesel FL, Linhart HG, et al. Detection of cranial meningiomas: comparison of 68Ga-DOTATOC PET/CT and contrast-enhanced MRI. *Eur J Nucl Med Mol Imaging.* 2012;39(9):1409–1415.
- Henze M, Schuhmacher J, Hipp P, et al. PET imaging of somatostatin receptors using [68Ga]DOTA-D-Phe1-Tyr3-octreotide: first results in patients with meningiomas. *J Nucl Med.* 2001;42(7):1053–1056.
- Soto-Montenegro ML, Peña-Zalvidea S, Mateos-Pérez JM, et al. Meningiomas: a comparative study of 68Ga-DOTATOC, 68Ga-DOTANOC and 68Ga-DOTATATE for molecular imaging in mice. *PLoS One.* 2014;9(11):e111624.
- Virgolini I, Ambrosini V, Bomanji JB, et al. Procedure guidelines for PET/CT tumour imaging with 68Ga-DOTA-conjugated peptides: 68Ga-DOTA-TOC, 68Ga-DOTA-NOC, 68Ga-DOTA-TATE. *Eur J Nucl Med Mol Imaging.* 2010;37(10):2004–2010.
- Jansen NL, Graute V, Armbruster L, et al. MRI-suspected low-grade glioma: is there a need to perform dynamic FET PET? *Eur J Nucl Med Mol Imaging.* 2012;39(6):1021–1029.
- Smits A, Baumert BG. The clinical value of PET with amino acid tracers for gliomas WHO grade II. *Int J Mol Imaging.* 2011;2011:372509.
- Galldiks N, Stoffels G, Ruge MI, et al. Role of O-(2-18F-fluoroethyl)-L-tyrosine PET as a diagnostic tool for detection of malignant progression in patients with low-grade glioma. *J Nucl Med.* 2013;54(12):2046–2054.
- Astner ST, Dobrei-Ciuchendea M, Essler M, et al. Effect of 11C-methionine-positron emission tomography on gross tumor volume delineation in stereotactic radiotherapy of skull base meningiomas. *Int J Radiat Oncol Biol Phys.* 2008;72(4):1161–1167.
- Cornelius JF, Stoffels G, Filß C, et al. Uptake and tracer kinetics of O-(2-(18F)-fluoroethyl)-L-tyrosine in meningiomas: preliminary results. *Eur J Nucl Med Mol Imaging.* 2015;42(3):459–467.
- Chung JK, Kim YK, Kim SK, et al. Usefulness of 11C-methionine PET in the evaluation of brain lesions that are hypo- or isometabolic on 18F-FDG PET. *Eur J Nucl Med Mol Imaging.* 2002;29(2):176–182.
- Arita H, Kinoshita M, Okita Y, et al. Clinical characteristics of meningiomas assessed by 11C-methionine and 18F-fluorodeoxyglucose positron-emission tomography. *J Neurooncol.* 2012;107(2):379–386.
- Sommerauer M, Burkhardt JK, Frontzek K, et al. 68Gallium-DOTATATE PET in meningioma: a reliable predictor of tumor growth rate? *Neuro Oncol.* 2016;18(7):1021–1027.
- Cornelius JF, Langen KJ, Stoffels G, Hänggi D, Sabel M, Jakob Steiger H. Positron emission tomography imaging of meningioma in clinical practice: review of literature and future directions. *Neurosurgery.* 2012;70(4):1033–1041; discussion 1042.

37. Kawabata S, Hiramatsu R, Kuroiwa T, Ono K, Miyatake S. Boron neutron capture therapy for recurrent high-grade meningiomas. *J Neurosurg.* 2013;119(4):837–844.
38. Miyatake S, Kawabata S, Nonoguchi N, et al. Pseudoprogression in boron neutron capture therapy for malignant gliomas and meningiomas. *Neuro Oncol.* 2009;11(4):430–436.
39. Krause BJ, Souvatzoglou M, Treiber U. Imaging of prostate cancer with PET/CT and radioactively labeled choline derivatives. *Urol Oncol.* 2013;31(4):427–435.
40. Maurer T, Eiber M, Schwaiger M, Gschwend JE. Current use of PSMA-PET in prostate cancer management. *Nat Rev Urol.* 2016;13(4):226–235.
41. Giovacchini G, Fallanca F, Landoni C, et al. C-11 choline versus F-18 fluorodeoxyglucose for imaging meningiomas: an initial experience. *Clin Nucl Med.* 2009;34(1):7–10.
42. Oyama N, Ito H, Takahara N, et al. Diagnosis of complex renal cystic masses and solid renal lesions using PET imaging: comparison of 11C-acetate and 18F-FDG PET imaging. *Clin Nucl Med.* 2014;39(3):e208–e214.
43. Huo L, Guo J, Dang Y, et al. Kinetic analysis of dynamic (11)C-acetate PET/CT imaging as a potential method for differentiation of hepatocellular carcinoma and benign liver lesions. *Theranostics.* 2015;5(4):371–377.
44. Mohsen B, Giorgio T, Rasoul ZS, et al. Application of C-11-acetate positron-emission tomography (PET) imaging in prostate cancer: systematic review and meta-analysis of the literature. *BJU Int.* 2013;112(8):1062–1072.
45. Oyama N, Akino H, Kanamaru H, et al. 11C-acetate PET imaging of prostate cancer. *J Nucl Med.* 2002;43(2):181–186.
46. Tateishi U, Tateishi K, Hino-Shishikura A, Torii I, Inoue T, Kawahara N. Multimodal approach to detect osseous involvement in meningioma: additional value of (18)F-fluoride PET/CT for conventional imaging. *Radiology.* 2014;273(2):521–528.
47. Tateishi U, Tateishi K, Shizukuishi K, et al. 18F-fluoride PET/CT allows detection of hyperostosis and osseous involvement in meningioma: initial experience. *Clin Nucl Med.* 2013;38(3):e125–e131.
48. Chaves H, Bergamo Y, Paz S, Sanchez F, Vazquez S. Sphenoid wing meningioma behavior on 11C-PiB and 18F-FDG PET. *Clin Nucl Med.* 2015;40(1):e81–e82.
49. Bilgin R, Ergül N, Çermik TF. Incidental meningioma mimicking metastasis of prostate adenocarcinoma in 68Ga-labeled PSMA ligand PET/CT. *Clin Nucl Med.* 2016;41(12):956–958.
50. Song IU, Lee SH, Chung YA. The incidental suggestive meningioma presenting as high 18F FP-CIT uptake on PET/CT study. *Clin Nucl Med.* 2014;39(1):e97–e98.
51. Whittle IR, Smith C, Navoo P, Collie D. Meningiomas. *Lancet.* 2004;363(9420):1535–1543.
52. Johnson MD, Powell SZ, Boyer PJ, Weil RJ, Moots PL. Dural lesions mimicking meningiomas. *Hum Pathol.* 2002;33(12):1211–1226.
53. Klingenstein A, Haug AR, Miller C, Hintschich C. Ga-68-DOTA-TATE PET/CT for discrimination of tumors of the optic pathway. *Orbit.* 2015;34(1):16–22.
54. Iuchi T, Iwadate Y, Namba H, et al. Glucose and methionine uptake and proliferative activity in meningiomas. *Neurol Res.* 1999;21(7):640–644.
55. Ikeda H, Tsuyuguchi N, Kunihiro N, Ishibashi K, Goto T, Ohata K. Analysis of progression and recurrence of meningioma using (11)C-methionine PET. *Ann Nucl Med.* 2013;27(8):772–780.
56. Milker-Zabel S, Zabel-du Bois A, Henze M, et al. Improved target volume definition for fractionated stereotactic radiotherapy in patients with intracranial meningiomas by correlation of CT, MRI, and [68Ga]-DOTATOC-PET. *Int J Radiat Oncol Biol Phys.* 2006;65(1):222–227.
57. Nyuyki F, Plotkin M, Graf R, et al. Potential impact of (68)Ga-DOTATOC PET/CT on stereotactic radiotherapy planning of meningiomas. *Eur J Nucl Med Mol Imaging.* 2010;37(2):310–318.
58. Rutten I, Cabay JE, Withofs N, et al. PET/CT of skull base meningiomas using 2-18F-fluoro-L-tyrosine: initial report. *J Nucl Med.* 2007;48(5):720–725.
59. Grosu AL, Weber WA, Astner ST, et al. 11C-methionine PET improves the target volume delineation of meningiomas treated with stereotactic fractionated radiotherapy. *Int J Radiat Oncol Biol Phys.* 2006;66(2):339–344.
60. Rogers L, Barani I, Chamberlain M, et al. Meningiomas: knowledge base, treatment outcomes, and uncertainties. A RANO review. *J Neurosurg.* 2015;122(1):4–23.
61. Kunz WG, Jungblut LM, Kazmierczak PM, et al. Improved detection of transosseous meningiomas using 68Ga-DOTATATE PET-CT compared to contrast-enhanced MRI. *J Nucl Med.* 2017; Apr 27 [Epub ahead of print].
62. Terpolilli NA, Rächinger W, Kunz M, et al. Orbit-associated tumors: navigation and control of resection using intraoperative computed tomography. *J Neurosurg.* 2016;124(5):1319–1327.
63. Grosu AL, Lachner R, Wiedenmann N, et al. Validation of a method for automatic image fusion (BrainLAB System) of CT data and 11C-methionine-PET data for stereotactic radiotherapy using a LINAC: first clinical experience. *Int J Radiat Oncol Biol Phys.* 2003;56(5):1450–1463.
64. Gehler B, Paulsen F, Oksüz MO, et al. [68Ga]-DOTATOC-PET/CT for meningioma IMRT treatment planning. *Radiat Oncol.* 2009;4:56.
65. Graf R, Nyuyki F, Steffen IG, et al. Contribution of 68Ga-DOTATOC PET/CT to target volume delineation of skull base meningiomas treated with stereotactic radiation therapy. *Int J Radiat Oncol Biol Phys.* 2013;85(1):68–73.
66. Gudjonsson O, Blomquist E, Lilja A, Ericson H, Bergström M, Nyberg G. Evaluation of the effect of high-energy proton irradiation treatment on meningiomas by means of 11C-L-methionine PET. *Eur J Nucl Med.* 2000;27(12):1793–1799.
67. Rytteförs M, Danfors T, Latini F, Montelius A, Blomquist E, Gudjonsson O. Long-term evaluation of the effect of hypofractionated high-energy proton treatment of benign meningiomas by means of (11)C-L-methionine positron emission tomography. *Eur J Nucl Med Mol Imaging.* 2016;43(8):1432–1443.
68. Chatalic KL, Kwekkeboom DJ, de Jong M. Radiopeptides for imaging and therapy: a radiant future. *J Nucl Med.* 2015;56(12):1809–1812.
69. Otte A, Herrmann R, Heppeler A, et al. Yttrium-90 DOTATOC: first clinical results. *Eur J Nucl Med.* 1999;26(11):1439–1447.
70. Bartolomei M, Bodei L, De Cicco C, et al. Peptide receptor radionuclide therapy with (90)Y-DOTATOC in recurrent meningioma. *Eur J Nucl Med Mol Imaging.* 2009;36(9):1407–1416.
71. Minutoli F, Amato E, Sindoni A, et al. Peptide receptor radionuclide therapy in patients with inoperable meningiomas: our experience and review of the literature. *Cancer Biother Radiopharm.* 2014;29(5):193–199.
72. Marincek N, Radojewski P, Dumont RA, et al. Somatostatin receptor-targeted radiopeptide therapy with 90Y-DOTATOC and 177Lu-DOTATOC in progressive meningioma: long-term results of a phase II clinical trial. *J Nucl Med.* 2015;56(2):171–176.
73. Gerster-Gilliéron K, Forrer F, Maecke H, Mueller-Brand J, Merlo A, Cordier D. 90Y-DOTATOC as a therapeutic option for complex recurrent or progressive meningiomas. *J Nucl Med.* 2015;56(11):1748–1751.
74. Kreissl MC, Hänscheid H, Löhr M, et al. Combination of peptide receptor radionuclide therapy with fractionated external beam radiotherapy for treatment of advanced symptomatic meningioma. *Radiat Oncol.* 2012;7:99.
75. Sabet A, Ahmadzadehfard H, Herrlinger U, Wilinek W, Biersack HJ, Ezziddin S. Successful radiopeptide targeting of metastatic anaplastic meningioma: case report. *Radiat Oncol.* 2011;6:94.
76. van Essen M, Krenning EP, Kooij PP, et al. Effects of therapy with [177Lu-DOTA0, Tyr3]octreotate in patients with paraganglioma, meningioma, small cell lung carcinoma, and melanoma. *J Nucl Med.* 2006;47(10):1599–1606.

77. Seystahl K, Stoecklein V, Schüller U, et al. Somatostatin receptor-targeted radionuclide therapy for progressive meningioma: benefit linked to ^{68}Ga -DOTATATE/-TOC uptake. *Neuro Oncol.* 2016;18(11):1538–1547.
78. Kratochwil C, Giesel FL, Bruchertseifer F, et al. ^{213}Bi -DOTATOC receptor-targeted alpha-radionuclide therapy induces remission in neuroendocrine tumours refractory to beta radiation: a first-in-human experience. *Eur J Nucl Med Mol Imaging.* 2014;41(11):2106–2119.
79. Schumacher T, Hofer S, Eichhorn K, et al. Local injection of the $^{90\text{Y}}$ -labelled peptidic vector DOTATOC to control gliomas of WHO grades II and III: an extended pilot study. *Eur J Nucl Med Mol Imaging.* 2002;29(4):486–493.