

## Clinically diagnosed late-onset fulminant Wilson's disease without cirrhosis: A case report

Takahiro Amano, Tokuhiro Matsubara, Tsutomu Nishida, Hiromi Shimakoshi, Akiyoshi Shimoda, Aya Sugimoto, Kei Takahashi, Kaori Mukai, Masashi Yamamoto, Shiro Hayashi, Sachiko Nakajima, Koji Fukui, Masami Inada

Takahiro Amano, Tokuhiro Matsubara, Tsutomu Nishida, Hiromi Shimakoshi, Akiyoshi Shimoda, Aya Sugimoto, Kei Takahashi, Kaori Mukai, Masashi Yamamoto, Shiro Hayashi, Sachiko Nakajima, Koji Fukui, Masami Inada, Department of Gastroenterology and Hepatology, Toyonaka Municipal Hospital, Toyonaka, Osaka 560-8565, Japan

ORCID number: Takahiro Amano (0000-0002-0489-7519); Tokuhiro Matsubara (0000-0002-3222-7758); Tsutomu Nishida (0000-0003-4037-9003); Hiromi Shimakoshi (0000-0002-4638-2273); Akiyoshi Shimoda (0000-0003-4397-6583); Aya Sugimoto (0000-0001-5852-2475); Kei Takahashi (0000-0002-6804-8313); Kaori Mukai (0000-0002-6928-7666); Masashi Yamamoto (0000-0002-1107-6858); Shiro Hayashi (0000-0003-4533-2976); Sachiko Nakajima (0000-0002-9088-6882); Koji Fukui (0000-0002-0562-466X); Masami Inada (0000-0003-1822-9017).

**Author contributions:** Matsubara T, Amano T and Nishida T conceived and designed the study, acquired and analyzed the data, drafted the article; Shimakoshi H, Shimoda A, Sugimoto A and Takahashi K interpreted the data; All authors gave final approval of the manuscript.

**Conflict-of-interest statement:** The authors have no conflicts of interest to declare.

**Open-Access:** This article is an open-access article which was selected by an in-house editor and fully peer-reviewed by external reviewers. It is distributed in accordance with the Creative Commons Attribution Non Commercial (CC BY-NC 4.0) license, which permits others to distribute, remix, adapt, build upon this work non-commercially, and license their derivative works on different terms, provided the original work is properly cited and the use is non-commercial. See: <http://creativecommons.org/licenses/by-nc/4.0/>

**Manuscript source:** Unsolicited manuscript

Correspondence to: Tokuhiro Matsubara, MD, PhD, Department of Gastroenterology and Hepatology, Toyonaka Municipal Hospital, 4-14-1 Shibahara, Toyonaka, Osaka 560-8565, Japan. [tmatsubara@chp.toyonaka.osaka.jp](mailto:tmatsubara@chp.toyonaka.osaka.jp)  
Telephone: +81-6-68430101  
Fax: +81-6-68583531

Received: October 16, 2017  
Peer-review started: October 16, 2017  
First decision: November 8, 2017  
Revised: November 23, 2017  
Accepted: November 28, 2017  
Article in press: November 28, 2017  
Published online: January 14, 2018

### Abstract

A 64-year-old woman was referred to our hospital with jaundice of the bulbar conjunctiva and general fatigue. After admission, she developed hepatic encephalopathy and was diagnosed with fulminant hepatitis based on the American Association for the Study of Liver Disease (AASLD) position paper. Afterwards, additional laboratory findings revealed that serum ceruloplasmin levels were reduced, urinary copper levels were greatly elevated and Wilson's disease (WD)-specific routine tests were positive, but the Kayser-Fleischer ring was not clear. Based on the AASLD practice guidelines for the diagnosis and treatment of WD, the patient was ultimately diagnosed with fulminant WD. Then, administration of penicillamine and zinc acetate was initiated; however, the patient unfortunately died from acute pneumonia on the 28<sup>th</sup> day of hospitalization. At autopsy, the liver did not show a bridging pattern of fibrosis suggestive of chronic liver injury. Here, we present the case of a patient with clinically diagnosed late-onset fulminant WD without cirrhosis, who had positive disease-specific routine tests.

**Key words:** Wilson's disease; Fulminant hepatitis; Late-onset; Liver cirrhosis; Copper

© **The Author(s) 2018.** Published by Baishideng Publishing Group Inc. All rights reserved.

**Core tip:** A 64-year-old woman was referred to our

hospital with hepatopathy. After admission, she developed hepatic encephalopathy. Laboratory findings revealed that serum ceruloplasmin levels were reduced, serum and urinary copper levels were greatly elevated and Wilson's disease (WD)-specific routine tests were positive. She was diagnosed with fulminant WD based on the American Association for the Study of Liver Disease practice guidelines. At autopsy, the liver did not show a bridging pattern of fibrosis suggestive of chronic liver injury. Here, we present the first case of a patient with clinically diagnosed late-onset fulminant WD without cirrhosis.

Amano T, Matsubara T, Nishida T, Shimakoshi H, Shimoda A, Sugimoto A, Takahashi K, Mukai K, Yamamoto M, Hayashi S, Nakajima S, Fukui K, Inada M. Clinically diagnosed late-onset fulminant Wilson's disease without cirrhosis: A case report. *World J Gastroenterol* 2018; 24(2): 290-296 Available from: URL: <http://www.wjgnet.com/1007-9327/full/v24/i2/290.htm> DOI: <http://dx.doi.org/10.3748/wjg.v24.i2.290>

## INTRODUCTION

Wilson's disease (WD) was initially described by Kinnier Wilson in 1912 as a congenital copper metabolism disorder disease with autosomal recessive inheritance and obstructed copper metabolic pathways from hepatocytes to bile<sup>[1]</sup>. The gene responsible for WD is ATP7B on chromosome 13q14<sup>[2]</sup>. Additionally, it has been reported that WD is an infrequent cause of chronic liver disease, with an estimated incidence of 1 per 30000, and its heterozygote rates are approximately 1 in 90 people worldwide<sup>[3]</sup>. There are two types of WD-induced hepatic failure: acute onset type, in which patients often develop fulminant hepatitis; and chronic type, which gradually progresses to cirrhosis. Furthermore, WD is identified in less than 5% of acute hepatic failure patients worldwide and is particularly dominant in young females<sup>[4,5]</sup>.

Kidneys of patients with fulminant WD may be protected from copper-mediated tubular damage until transplantation by performing plasmapheresis, hemofiltration and exchange transfusion, hemofiltration or dialysis. Nevertheless, this disease is fatal without urgent liver transplantation. However, early diagnosis is difficult because of a lack of disease-specific symptoms, such as a Kayser-Fleischer ring or neuro-symptoms<sup>[4,6]</sup>; however, there is typically histological evidence involving copper deposition and bridging fibrosis or cirrhosis<sup>[7]</sup>.

A few reports of patients with late-onset fulminant WD in the elderly population exist; this population usually develops fulminant hepatitis from chronic liver disease or cirrhosis. Here, we report a patient with clinically diagnosed late-onset fulminant WD without cirrhosis, who had positive disease-specific routine tests.

## CASE REPORT

A 64-year-old woman became conscious of bulbar conjunctiva 2 d prior to admission. Afterwards, she was referred to our hospital with a low-grade fever and hepatopathy, complaining of jaundice of the bulbar conjunctiva and general fatigue, and she received emergency hospitalization. She had no medical history of drinking, consanguineous marriage, or oral use of dietary supplements, and her body mass index was 24. Regarding her family, her elder sister died from hepatic failure of unknown causes in her thirties. A physical examination showed normal abdominal findings and consciousness level, but her laboratory studies revealed abnormal liver function, including an elevated serum total bilirubin (T-Bil) level of 33.9 mg/dL [upper limit of normal (ULN): 1.2 mg/dL], direct bilirubin level of 25.5 mg/dL (ULN: 0.3 mg/dL) with an elevated ammonia (NH<sub>3</sub>) level of 143 µg/dL (ULN: 66 µg/dL), reduced serum prothrombin time of 19% (lower limit of normal: 70%) and anemia (hemoglobin, 6.1 g/dL) (Table 1). Contrast computerized tomography (CT) showed hepato-splenomegaly without mass lesion and dilatation of the hepatic duct in the liver (Figure 1). Based on these findings, she was diagnosed with acute hepatic failure on admission.

After hospitalization, she was treated with transfusion of 6 fresh frozen plasma units. Her plasma was exchanged with 32 fresh frozen plasma units for 3 d under continuous hemofiltration because of anuria after 2 d in the hospital; however, her liver function did not recover. Furthermore, both hemoglobin and platelet levels gradually decreased with higher reticulocyte [175‰ (ULN: 20%)] and low levels of haptoglobin (below the scale, < 10 mg/dL), but both direct and indirect Coombs tests were negative. Based on these laboratory findings, we first diagnosed Coombs-negative hemolytic anemia with hepatic failure of unknown cause. Additional specific laboratory findings associated with acute hepatic failure did not suggest related causes, such as viral hepatitis, autoimmune hepatitis or primary biliary cirrhosis (Table 1). Then, we attempted to perform a liver biopsy but were unsuccessful because of the progression of liver failure.

On day 4 of hospitalization, the patient progressed to a precoma stage with flapping tremor and confusion. On neurological examination, she fell into hepatic encephalopathy with greatly elevated NH<sub>3</sub> levels (168 µg/dL). According to the 2014 American Association for the Study of Liver Disease (AASLD) and European Association for study of the liver (EASL) guidelines<sup>[8]</sup>, her hepatic encephalopathy was characterized as type A, overt, grade II, episodic, and precipitated. On day 5 of hospitalization, we performed bone marrow examination, which showed hemophagocytosis in the bone marrow and diagnosed the cause of pancytopenia. The Histiocyte Society HLH-2004 diagnostic criteria (available at <http://www.histiocytesociety.org/>) were fulfilled (Figure 2). Based

**Table 1** Laboratory data on admission

<b>Biochemical data</b>		Fe, $\mu\text{g}/\text{dL}$	130
WBC, $/\mu\text{L}$	26200	ferritin, $\text{ng}/\text{mL}$	7817
RBC, $\times 10^3/\mu\text{L}$	163	IgG, $\text{mg}/\text{dL}$	1678
Hb, $\text{g}/\text{dL}$	6.1	IgM, $\text{mg}/\text{dL}$	86
Platelets, $\times 10^4/\mu\text{L}$	20.2	IgA, $\text{mg}/\text{dL}$	505
MCV, $\text{fL}$	122.7	ANA	< 40
MCH, $\text{pg}$	37.4	AMA-M2, index	2
MCHC, $\text{g}/\text{dL}$	30.5	sIL2-R, $\text{U}/\text{mL}$	1130
PT, %	19	Direct Coombs	-
PT-INR	2.43	Indirect Coombs	-
D-dimer, $\mu\text{g}/\text{mL}$	1.8	Vitamin B12, $\text{pg}/\text{mL}$	> 1500
AST, $\text{U}/\text{L}$	164	Folic acid, $\text{ng}/\text{mL}$	4
ALT, $\text{U}/\text{L}$	15	Erythropoietin, $\text{IU}/\text{mL}$	367
LDH, $\text{U}/\text{L}$	609	Reticulocytes, %	175
ALP, $\text{U}/\text{L}$	26	<b>Viral markers</b>	
$\gamma\text{GTP}$ , $\text{U}/\text{L}$	371	HBsAg, $\text{IU}/\text{mL}$	0.02
Alb, $\text{g}/\text{dL}$	2.3	HBeAg, S/CO	< 0.5
T-Bil, $\text{mg}/\text{dL}$	33.99	HBeAb, %	< 35
D-Bil, $\text{mg}/\text{dL}$	25.51	HbCAb, S/CO	0.23
BUN, $\text{mg}/\text{dL}$	36	HBSAb, $\text{mIU}/\text{mL}$	0
Cr, $\text{mg}/\text{dL}$	0.75	HCVAb, S/CO	0.1
UA, $\text{mg}/\text{dL}$	2.2	CMV-IgM	0.58
Na, $\text{mEq}/\text{L}$	133	CMV-IgG	> 128
K, $\text{mEq}/\text{L}$	4.6	EBV-IgM	< 10
T-CHO, $\text{mg}/\text{dL}$	83	EBV-IgA	< 10
CRP, $\text{mg}/\text{dL}$	2.62	EBV-IgG	80
NH <sub>3</sub> , $\mu\text{g}/\text{dL}$	138	HAVAb-IgM, S/CO	< 0.5
<b>Immunological and other data</b>		HAVAb	< 0.4
Fe, $\mu\text{g}/\text{dL}$	130	HSV-CF	< 4
Ferritin, $\text{ng}/\text{mL}$	7817		

ULN of AST: 10-31 U/L; ULN of ALT: 4-31 U/L; ULN of ALP: 98-328 U/L; ULN of  $\gamma\text{GTP}$ : 8-45 U/L. Alb: Albumin; ALP: Alkaline phosphatase; ALT: Alanine aminotransferase; ANA: Antinuclear antibody; AST: Aspartate aminotransferase; BUN: Blood urea nitrogen; CMV: Cytomegalovirus; Cr: Creatinine; CRP: C-reactive protein; D-Bil: Direct bilirubin; EBV: Epstein-Barr virus; Fe: Iron;  $\gamma\text{GTP}$ : Gamma-glutamyl transpeptidase; HAVAb: Hepatitis A virus antibody; Hb: Hemoglobin; HbCAb: Hepatitis B core antibody; HBeAg/Ab: Hepatitis B envelope antigen/antibody; HBsAg/Ab: Hepatitis B surface antigen/antibody; HCVAb: Hepatitis C virus antibody; HSV-CF: Herpes simplex virus-complement fixation; IgG/IgA/IgM: Immunoglobulin G/A/M; K: Potassium; LDH: Lactate dehydrogenase; Na: sodium; NH<sub>3</sub>: Ammonia; PT: Prothrombin time; RBC: Red blood cell; sIL2-R: Soluble interleukin 2-receptor; T-Bil: Total bilirubin; T-CHO: Total cholesterol; UA: Uric acid; ULN: Upper limit of normal; WBC: White blood cell.

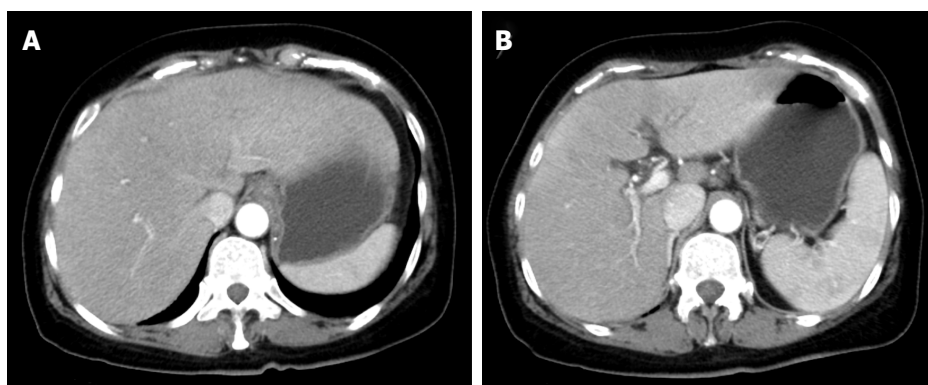

**Figure 1** Contrast computerized tomography before the treatment. A: CT revealed hepatomegaly with no mass or dilatation of the intrahepatic duct in the liver; B: CT revealed splenomegaly. CT: Computerized tomography.

on the AASLD position paper<sup>[9]</sup>, we diagnosed acute hepatic failure as fulminant hepatitis with unidentified hemophagocytic syndrome.

Figure 3 shows the time course of T-Bil, alanine aminotransferase (ALT), aspartate aminotransferase (AST), prothrombin time, hemoglobin, NH<sub>3</sub> and platelets. Then, we performed steroid pulse therapy

(methylprednisolone of 1 g/d, intravenously) for 3 d, followed by oral methylprednisolone (0.6 mg/kg). Then, steroids were tapered to 5 mg weekly. After steroid therapy, it was found that serum ceruloplasmin levels declined to 16.7 mg/dL and urinary copper levels were greatly elevated, up to 17900  $\mu\text{g}/\text{dL}$  (895  $\mu\text{g}/\text{d}$ ); however, serum copper levels did not increase (105  $\mu\text{g}/\text{dL}$ )



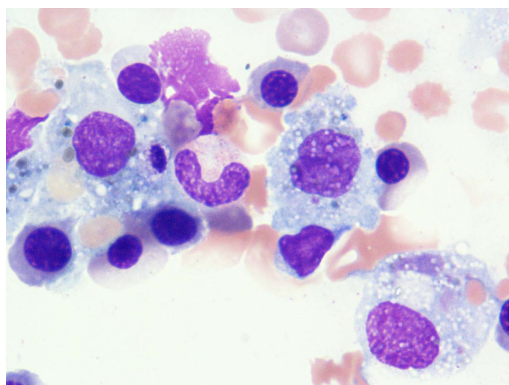

**Figure 2** Bone marrow examination revealed macrophages phagocytizing blood cells.

and the Kayser-Fleischer ring was not clear. Based on the AASLD<sup>[7]</sup> and EASL clinical practice guidelines<sup>[3]</sup> for the diagnosis and treatment of WD, the patient met the diagnostic criteria for WD. From these findings, she was finally diagnosed fulminant WD.

Then, administration of penicillamine (900 mg/d) and zinc acetate (150 mg/d) was started from a gastric tube on day 9 of hospitalization. Additionally, we considered liver transplantation; however, the patient died from hepatic failure with acute pneumonia on day 28 of hospitalization. We obtained approval from her family and then performed pathological anatomy. The liver (weight of 1580 g) was bile stained and soft (Figure 4A). The capsule was wrinkled. Microscopically, the liver showed massive necrosis and collapse of the intervening parenchyma (Figure 4B, C). Rhodanine staining unclearly depicted copper deposition in the scattered residual hepatocytes because of massive necrosis and collapse of the intervening parenchyma (not shown), and a bridging pattern of fibrosis suggestive of chronic liver injury was not found (Figure 4D, E). Histopathological examinations confirmed the diagnosis of fulminant hepatitis. Additionally, we obtained approval from her son and examined ATP7B on chromosome 13, but no genetic defect associated with WD was found. In summary, we here report a patient with sporadic, late-onset fulminant WD without cirrhosis.

## DISCUSSION

WD is an autosomal recessive inherited disease with copper metabolism disorder in the liver that results in excessive copper deposition in many organs and tissues. Generally, WD is recognized as a slow, progressive chronic disease with young-onset in children or young adults, but age at onset of WD is widely variable. The presenting feature of WD is hepatic dysfunction, which is shown in more than half of patients. It develops as acute hepatitis involving three major patterns: (1) chronic active hepatitis; (2) cirrhosis, which is the most common initial presentation; and (3) fulminant hepatitis.

Most cases of WD develop in persons less than 40-years-old, and late-onset fulminant WD is quite rare. Some cases of patients who developed WD at over 40 years of age have been reported; however, the diagnosis of WD varied<sup>[10,11]</sup>. Ferenci *et al.*<sup>[10]</sup> suggested that more attention is paid to the identification of older patients with WD. Almost all patients with fulminant WD died rapidly, without urgent liver transplantation over time; therefore, early diagnosis is necessary. However, the diagnosis of WD is quite difficult because clinical features of WD-like hepatic failure or neuropsychiatric disturbances vary widely and the clinical condition varies from asymptomatic states to fulminant hepatic failure<sup>[2]</sup>. If all available tests without genetic tests are applied, 20% of the cases in patients over 40 years old were missed<sup>[10,11]</sup>. There were several reasons why elderly WD subjects were overlooked due to diagnostic criteria limitations based on clinical symptoms and laboratory findings. Ferenci *et al.*<sup>[10]</sup> also demonstrated that WD should be considered in patients presenting unidentified hepatic or neurologic disease. Increased awareness of WD and the use of a recently proposed diagnostic algorithm could lead to greater detection in elderly patients.

Recently, predictive markers for the diagnosis of WD-induced acute hepatic failure have been reported: reduced hemoglobin (< 10 g/dL), elevated serum copper levels (> 200 µg/dL), decreased ratios of alkaline phosphatase (ALP) to T-Bil (< 4) and elevated ratios of AST to ALT (> 2.2). The sensitivity/specificity of reduced hemoglobin and elevated serum copper levels was 94%/74% and 75%/96%, respectively. Additionally, the sensitivity/specificity of ALP to T-Bil ratio and AST to ALT ratio was 94%/96% and 94%/86%, respectively. Consequently, the combination of ALP to T-Bil ratio and AST to ALT ratio provided a diagnostic sensitivity and specificity of 100%<sup>[4]</sup>. In the present case, serum copper and hemoglobin on admission were 105 µg/dL and 6.1 g/dL, respectively. Unfortunately, we had a difficult time with early diagnosis, but disease-specific routine tests were positive in this case; the ratio of ALP to T-Bil was 1.3 and that of AST to ALT was 10.9. Screening for a diagnosis of WD in the setting of acute hepatic failure with ceruloplasmin measurements is generally unreliable. Disease-specific routine tests were useful to accurately distinguish WD patients with acute liver failure and were an acceptable and rapidly available alternative.

According to the AASLD practice guidelines on the diagnosis and treatment of WD, classical diagnosis of WD includes recognition of corneal Kayser-Fleischer rings, identification of reduced concentrations of serum ceruloplasmin (< 20 mg/dL), and increased 24-h urine copper (> 40 µg/d), in addition to quantitative copper levels in percutaneous liver biopsy specimens (> 250 µg/g dry weight). In the present case, concentrations of serum ceruloplasmin and 24-h urine copper were 16.7 mg/dL and 895 µg/d, respectively. Although low serum levels of ceruloplasmin and high levels



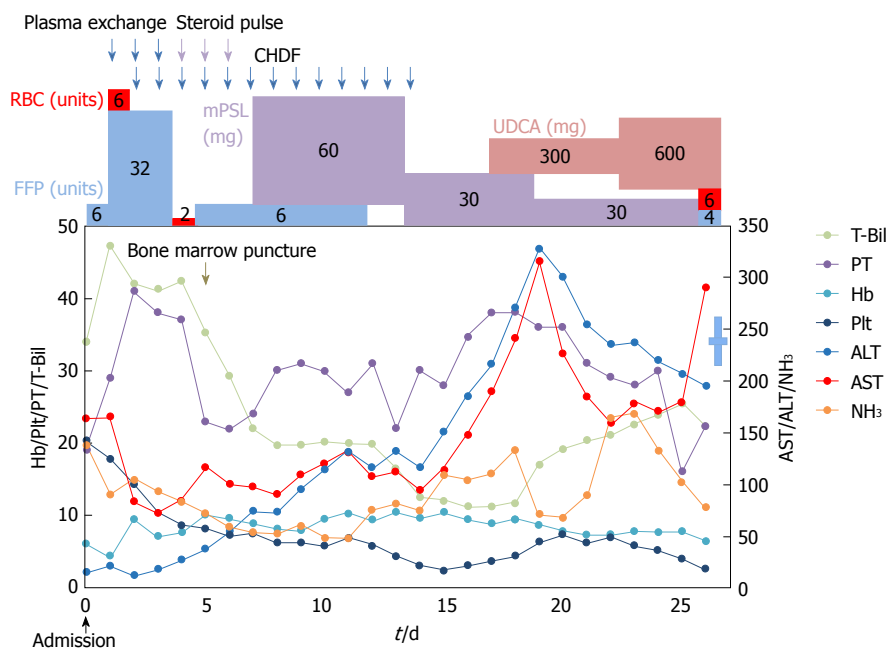

**Figure 3** Time courses of laboratory data and treatment. ALT (U/L): Alanine aminotransferase; AST (U/L): Aspartate aminotransferase; CHDF: Continuous hemodiafiltration; FFP: Fresh frozen plasma; Hb (g/dL): Hemoglobin; mPSL: Methylprednisolone; NH<sub>3</sub> (μg/dL): Ammonia; PT (%): Prothrombin time; Plt (×10<sup>4</sup>/μL): Platelet; RBC: Red blood cell; T-Bil (mg/dL): Total bilirubin; UDCA: Ursodeoxycholic acid.



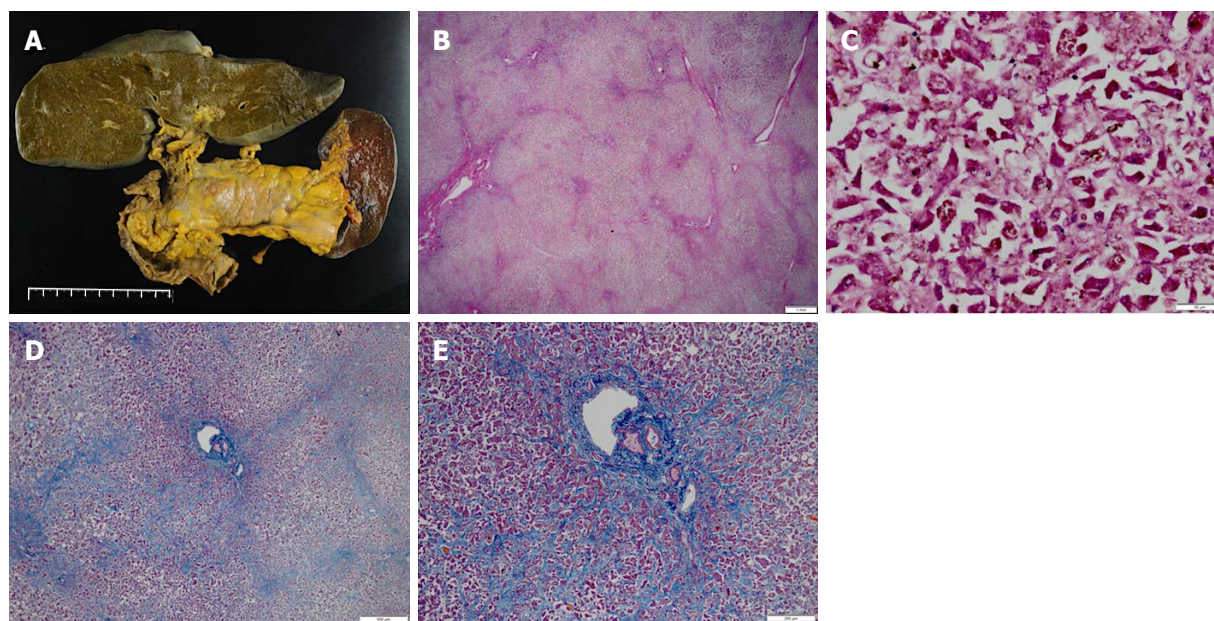

**Figure 4** Pathological findings in the liver. A: The liver (1580 g) was bile stained and soft; B: Low power field: The capsule was wrinkled in HE staining; C: High power field: Microscopically, the liver showed massive necrosis and collapse of the intervening parenchyma in HE staining; D: Low power field in AZAN staining; E: High power field in AZAN staining: Bridging pattern of fibrosis suggestive of chronic liver injury was not found. HE: Hematoxylin-eosin.

of cupriuria may be observed in acute liver failure due to other causes, we ruled out other acute liver injuries, such as viral infection, autoimmune and drug-induced hepatic damage, despite the possibility of other unknown hepatitis. In addition, all of the above predictive markers (reduced hemoglobin, elevated serum copper levels, decreased ratios of ALP to T-Bil and elevated ratios of AST to ALT) met the criteria for diagnosis of WD-induced acute hepatic failure. Hence,

we reached a diagnosis of acute liver failure due to WD. We believe that WD-induced acute hepatic failure first developed, and then hemophagocytosis followed, which allowed hepatic failure to rapidly deteriorate without developing cirrhosis.

There are, however, limitations to our report of WD diagnosis. First, it was difficult to retrospectively weigh the precise copper levels in the liver because all liver tissues were fixed in formalin. Then, we evaluated

copper deposition in the liver using rhodanine staining. We, however, believe that copper deposition was difficult to examine with rhodanine staining in the scattered residual hepatocytes because of massive necrosis and collapse of the intervening parenchyma. Some reports have suggested that immunohistochemistry staining is inadequate for examining copper deposition<sup>[12,13]</sup>.

Liver biopsy is a useful method to confirm WD diagnosis and almost all patients with WD-induced acute hepatic failure have advanced fibrosis. However, no presence of bridging fibrosis and cirrhosis in the liver was found during autopsy in the present case. According to the AASLD and EASL clinical practice guidelines on the diagnosis and treatment of WD, the patient ultimately met the diagnostic criteria, which are accurate in approximately 85% of cases with clinical symptoms and laboratory findings. In addition, genetic testing is necessary to diagnose WD. Unfortunately, gene testing was not performed on the patient due to her rapid clinical course, but her son was negative for the ATP7B gene by DNA analysis. However, it was reported that 13% of patients with WD did not have a mutation and 28.8% showed only one mutation<sup>[9]</sup>. Based on these reports and her clinical course, we diagnosed the patient with late-onset fulminant WD. To the best of our knowledge, the present case is the first report of a patient diagnosed with late-onset fulminant WD without cirrhosis, who had positive disease-specific routine tests.

## ARTICLE HIGHLIGHTS

### Case characteristics

A 64-year-old woman was referred to our hospital with jaundice of the bulbar conjunctiva and general fatigue.

### Clinical diagnosis

A physical examination showed normal abdominal findings but Kayser-Fleischer ring was not clear. The authors first diagnosed hepatic failure of unknown cause.

### Differential diagnosis

Malignant tumors (hepatocellular carcinoma, cholangiocarcinoma and metastatic tumors) and hepatic failure-related causes, such as viral hepatitis, autoimmune hepatitis or primary biliary cirrhosis, drug-induced hepatic damage.

### Laboratory diagnosis

Laboratory studies revealed the diagnostic criteria for Wilson's disease based on the American Association for the Study of Liver Disease (AASLD) and European Association for study of the liver (EASL) clinical practice guidelines; declined serum ceruloplasmin levels (16.7 mg/dL) and elevated urinary copper levels [17900 µg/dL (895 µg/d)], and Wilson's disease-specific routine tests; reduced hemoglobin (6.1 g/dL), decreased ratios of alkaline phosphatase (ALP) to total bilirubin (T-Bil) (1.3) and elevated ratios of aspartate aminotransferase (AST) to alanine aminotransferase (ALT) (10.9).

### Imaging diagnosis

Contrast computerized tomography (CT) showed hepato-splenomegaly without mass lesion and dilatation of the hepatic duct in the liver.

### Pathological diagnosis

At autopsy, the liver did not show a bridging pattern of fibrosis suggestive of chronic liver injury.

## Treatment

Administration penicillamine and zinc acetate were started.

## Related reports

Regarding predictive markers for the diagnosis of Wilson's disease-induced acute hepatic failure, the sensitivity/specificity of reduced hemoglobin, elevated serum copper levels, ALP to T-Bil ratio, AST to ALT ratio and the combination of ALP to T-Bil ratio were 94%/74%, 75%/96%, 94%/96%, 94%/86% and 100%, respectively.

## Term explanation

To the best of our knowledge, the present case is the first report of a patient diagnosed with late-onset fulminant WD without cirrhosis who had positive disease-specific routine tests.

## Experiences and lessons

Generally, WD is recognized as a slow, progressive chronic disease with young-onset in children or young adults, but this case reports a patient with sporadic, late-onset fulminant WD without cirrhosis. In addition, predictive markers (reduced hemoglobin, elevated serum copper levels, decreased ratios of ALP to T-Bil and elevated ratios of AST to ALT) were useful in the diagnosis of WD.

## REFERENCES

- 1 **Compston A.** Progressive lenticular degeneration: a familial nervous disease associated with cirrhosis of the liver, by S. A. Kinnier Wilson, (From the National Hospital, and the Laboratory of the National Hospital, Queen Square, London) *Brain* 1912; 34: 295-509. *Brain* 2009; **132**: 1997-2001 [PMID: 19634211 DOI: 10.1093/brain/awp193]
- 2 **Rodriguez-Castro KI,** Hevia-Urrutia FJ, Sturmiolo GC. Wilson's disease: A review of what we have learned. *World J Hepatol* 2015; **7**: 2859-2870 [PMID: 26692151 DOI: 10.4254/wjh.v7.i29.2859]
- 3 **European Association for Study of Liver.** EASL Clinical Practice Guidelines: Wilson's disease. *J Hepatol* 2012; **56**: 671-685 [PMID: 22340672 DOI: 10.1016/j.jhep.2011.11.007]
- 4 **Korman JD,** Vollenberg I, Balko J, Webster J, Schiodt FV, Squires RH Jr, Fontana RJ, Lee WM, Schilsky ML; Pediatric and Adult Acute Liver Failure Study Groups. Screening for Wilson disease in acute liver failure: a comparison of currently available diagnostic tests. *Hepatology* 2008; **48**: 1167-1174 [PMID: 18798336 DOI: 10.1002/hep.22446]
- 5 **Ostapowicz G,** Fontana RJ, Schiodt FV, Larson A, Davern TJ, Han SH, McCashland TM, Shakil AO, Hay JE, Hynan L, Crippin JS, Blei AT, Samuel G, Reisch J, Lee WM; U.S. Acute Liver Failure Study Group. Results of a prospective study of acute liver failure at 17 tertiary care centers in the United States. *Ann Intern Med* 2002; **137**: 947-954 [PMID: 12484709 DOI: 10.7326/0003-4819-137-12-200212170-00007]
- 6 **Roberts EA,** Schilsky ML; Division of Gastroenterology and Nutrition, Hospital for Sick Children, Toronto, Ontario, Canada. A practice guideline on Wilson disease. *Hepatology* 2003; **37**: 1475-1492 [PMID: 12774027 DOI: 10.1053/jhep.2003.50252]
- 7 **Roberts EA,** Schilsky ML; American Association for Study of Liver Diseases (AASLD). Diagnosis and treatment of Wilson disease: an update. *Hepatology* 2008; **47**: 2089-2111 [PMID: 18506894 DOI: 10.1002/hep.22261]
- 8 **Vilstrup H,** Amodio P, Bajaj J, Cordoba J, Ferenci P, Mullen KD, Weissenborn K, Wong P. Hepatic encephalopathy in chronic liver disease: 2014 Practice Guideline by the American Association for the Study of Liver Diseases and the European Association for the Study of the Liver. *Hepatology* 2014; **60**: 715-735 [PMID: 25042402 DOI: 10.1002/hep.27210]
- 9 **Polson J,** Lee WM; American Association for the Study of Liver Disease. AASLD position paper: the management of acute liver failure. *Hepatology* 2005; **41**: 1179-1197 [PMID: 15841455 DOI: 10.1002/hep.20703]

- 10 **Ferenci P**, Członkowska A, Merle U, Ferenc S, Gromadzka G, Yurdaydin C, Vogel W, Bruha R, Schmidt HT, Stremmel W. Late-onset Wilson's disease. *Gastroenterology* 2007; **132**: 1294-1298 [PMID: 17433323 DOI: 10.1053/j.gastro.2007.02.057]
- 11 **Weitzman E**, Pappo O, Weiss P, Frydman M, Haviv-Yadid Y, Ben Ari Z. Late onset fulminant Wilson's disease: a case report and review of the literature. *World J Gastroenterol* 2014; **20**: 17656-17660 [PMID: 25516681 DOI: 10.3748/wjg.v20.i46.17656]
- 12 **Lindquist RR**. Studies on the pathogenesis of hepatolenticular degeneration. II. Cytochemical methods for the localization of copper. *Arch Pathol* 1969; **87**: 370-379 [PMID: 5766764]
- 13 **Pilloni L**, Lecca S, Van Eyken P, Flore C, Demelia L, Pilleri G, Nurchi AM, Farci AM, Ambu R, Callea F, Faa G. Value of histochemical stains for copper in the diagnosis of Wilson's disease. *Histopathology* 1998; **33**: 28-33 [PMID: 9726045 DOI: 10.1046/j.1365-2559.1998.00455.x]

**P- Reviewer:** Aizawa Y, Iorio R, Manesis EKK, Xie Q, Yalniz M  
**S- Editor:** Ma YJ **L- Editor:** Filipodia **E- Editor:** Li RF





Published by **Baishideng Publishing Group Inc**  
7901 Stoneridge Drive, Suite 501, Pleasanton, CA 94588, USA  
Telephone: +1-925-223-8242  
Fax: +1-925-223-8243  
E-mail: [bpgoffice@wjgnet.com](mailto:bpgoffice@wjgnet.com)  
Help Desk: <http://www.f6publishing.com/helpdesk>  
<http://www.wjgnet.com>



ISSN 1007-9327

