



Published in final edited form as:

Stroke. 2018 March ; 49(3): 803–810. doi:10.1161/STROKEAHA.117.016995.

Rodent Models of Cerebral Microinfarct and Microhemorrhage

Andy Y. Shih, Ph.D.^{1,2}, Hyacinth I. Hyacinth, M.D., Ph.D., M.P.H.³, David A. Hartmann, B.A.¹, and Susanne J. van Veluw, Ph.D.⁴

¹Department of Neuroscience, Medical University of South Carolina, Charleston, SC, USA

²Center for Biomedical Imaging, Medical University of South Carolina, Charleston, SC, USA

³Aflac Cancer and Blood Disorder Center, Children's Healthcare of Atlanta and Emory University Department of Pediatrics, Atlanta, USA

⁴Department of Neurology, Massachusetts General Hospital and Harvard Medical School, Boston, MA, USA

Keywords

Microvascular; microbleed; arteriole; vascular dementia; microemboli; hypoperfusion

Introduction

Microinfarcts are prevalent but tiny ischemic lesions that may contribute to vascular cognitive impairment and dementia (VCID)(Fig. 1A and B).¹ They are defined as areas of tissue infarction, often with gliosis and/or cavitation, visible only by examination of the autopsied brain at a microscopic level.^{2, 3} Numerous autopsy studies have now shown that a greater microinfarct burden is correlated with increased likelihood of cognitive impairment.^{2, 3} Cerebral microinfarcts are observed *post-mortem* in the brains of approximately 43% of patients with Alzheimer's disease, 62% of patients with vascular dementia, and 24% of non-demented elderly subjects.⁴ However, reported microinfarct numbers are a significant underestimation of total burden, as only a small portion of the brain is examined at routine autopsy.¹ Indeed, they can number in the hundreds to thousands within a single brain. Microinfarcts can arise from a variety of etiologies, including cerebral small vessel disease, large vessel disease, cerebral hypoperfusion, and cardiac disease, but their role in the pathogenesis of VCID remains poorly understood.^{3, 5–7}

Microhemorrhages are microscopic bleeds caused by rupture of cerebral microvessels, generating lesions on a similar scale as microinfarcts (Fig. 1C and D).⁵ Pathologically, old microhemorrhages are defined as focal depositions of iron-positive hemosiderin-containing macrophages. Unlike microinfarcts, microhemorrhages easily escape detection upon

Correspondence: Andy Y. Shih, Department of Neuroscience, Medical University of South Carolina, 173 Ashley Ave. CRI 406, Charleston, SC 29425, Office: 843-876-1868, Fax: 843-792-4423, shiha@musc.edu.

Note added in proof. During proofing stages, an article was published describing occlusion of single cortical penetrating arterioles using focal application of FeCl₃ from a micropipette (Donmez-Demir et al. Brain Research, 1679:84-90, 2018).

Disclosure/Conflict of Interest. The authors declare no conflicts of interest.

neuropathological examination, suggesting that they are not as widespread as microinfarcts. However, they can be detected with high sensitivity using *in vivo* MRI.^{5, 6} The two most common etiologies of age-related microhemorrhages are hypertensive arteriopathy and cerebral amyloid angiopathy (CAA). Microhemorrhages are associated with higher likelihood of dementia, and like microinfarcts, their role in VCID remains incompletely understood.⁷

Clinical studies have emphasized the need to better understand microinfarcts and microhemorrhages (microlesions) because their widespread nature and remote effects may cause broad disruption of brain function. However, it is challenging to measure their functional impact in the human brain because their onset times and locations are unpredictable. Further, microlesions often co-exist with other disease processes, making it difficult to isolate their specific contribution to brain dysfunction. Animal models that allow microlesions to be re-created in a more controlled environment are therefore valuable for understanding their impact on brain function. The purpose of this review is to collate existing rodent models of both microinfarcts and microhemorrhages.

Lesion size criterion

Microinfarcts and microhemorrhages are thought to arise from the occlusion or rupture of small parenchymal arterioles, such as penetrating arterioles and their smaller branches. We define microinfarcts in rodent models as lesions with sizes that could *only* arise from the occlusion of single penetrating arterioles or their downstream branches. Microinfarcts are typically no larger than 1 mm in diameter in the mouse and rat cortex. We also apply this size criteria to microinfarcts in deeper brain structures, though the relationship between vascular architecture and microinfarcts beyond cortex remains understudied. Microhemorrhages induced in cortex, and occurring spontaneously in rodent models, appear to be ~ 200–300 μm or smaller at histopathology. We have adhered to this size range in our review of the literature. We further note that the term ‘microhemorrhage’ is used for histologically-verified bleeds, and ‘microbleeds’ for the MRI-visible correlate of microhemorrhages. Supplemental information for defining microinfarcts and microhemorrhages in rodent tissues is provided online (Supplemental materials).

1) Models of induced microinfarcts

a. Intra-carotid injection of microemboli—One method of generating cerebral microinfarcts involves the injection of microemboli into the blood circulation, such as occlusive microbeads^{8, 9} or cholesterol crystals^{10, 11} (Fig. 2, left side). Injections are typically made through the internal carotid artery. This produces broadly distributed microinfarcts, with cortex, hippocampus, and thalamus being major sites of accrual.^{8, 10} A spectrum of microinfarct types are seen, including wedge or column-shaped lesions in the cerebral cortex that are continuous with the pial surface (Fig. 3A), as well as smaller circumscribed microinfarcts contained within deeper cortical layers. The choice of microembolus size, type, and/or number injected is important to achieve consistency of microinfarct formation.

b. Laser-induced occlusion of penetrating arterioles—A second method allows reproducible targeting of microinfarct location and size in rodent cortex (Fig. 2, right side).¹² Typically coupled with *in vivo* two-photon imaging, single penetrating arterioles (or small pial arterioles that support flow to penetrating arterioles) are selectively occluded by inducing clots with precise laser irradiation. This is achieved most commonly by activating circulating photosensitizing agents with focused green lasers, *i.e.*, focal photothrombosis.^{12, 15, 16} Occlusions can also be made without photosensitizer by using amplified femtosecond laser ablation¹⁷, or targeted irradiation with higher laser powers from conventional two-photon imaging lasers¹⁸. Targeted penetrating arteriole occlusions primarily generate wedge or column-shaped cortical microinfarcts because clots are made in vessels at or near the pial surface (Fig. 3B).

2) Models with spontaneously occurring microinfarcts

a. Bilateral carotid artery stenosis—Bilateral carotid artery stenosis (BCAS) is a common manipulation to induce chronic cerebral hypoperfusion in rodents. Normal C57Bl/6 mice develop subcortical microinfarcts following long periods of BCAS (6 months)¹⁹, but not following shorter periods (2-3 months).²⁰ Two groups recently examined the effects of BCAS in the Tg-SwDI mouse model, which develops early and pronounced CAA.^{21, 22} Interestingly, only 2-3 months of BCAS was necessary to induce microinfarcts in these mice.²³ Microinfarcts were observed in the cerebral cortex and hippocampus, and were related to CAA severity, whereas no microinfarcts were seen in age-matched sham operated Tg-SwDI mice. Further, a recent study showed that atherosclerotic Apoe knockout mice develop microinfarcts within 1.5 months after BCAS.²⁴ Thus, prolonged cerebral hypoperfusion itself can cause microinfarcts, but this effect is exacerbated in transgenic mice with existing cerebrovascular disease.

b. Obesity and diabetes—Spontaneous microinfarcts were observed in a mouse model that crossed the A β overexpressing mouse line, APP/PS1, with the *db/db* mouse model for diabetes.²⁵ The *db/db* line harbors a mutation of the diabetes (*db*) gene that leads to a leptin signaling defect, causing severe obesity, hypertension, and type 2 diabetes with hyperglycemia.²⁶ The progeny of the APP/PS1-*db/db* cross retained features of parental lines, but the combined risk factors led to cortical microinfarcts that were not observed in either parental strain. Microinfarcts appeared as small cystic cavities in various layers of cortex. The authors suspected that aberrant angiogenesis, unique to the crossed mice, led to immature and leaky microvessels that were prone to occlusion.

c. Endothelial NOS deficient mice—Endothelial nitric oxide synthase (eNOS) is critical for regulation of vascular tone and blood pressure. A recent study showed that mice with partial deletion of endothelial nitric oxide synthase (eNOS^{+/-}) develop microinfarcts in cortex, and to a lesser extent, in the hippocampus and thalamus (Fig. 3C).¹³ Cortical microinfarcts accrued in watershed regions between the perfusion territories of major cerebral arteries.²⁷ They were noticeable by 6 months of age, but were most prevalent at 12 to 18 months. This was accompanied by microvascular pathology, including intravascular clots, diffuse CAA, neuroinflammation and blood-brain barrier disruption. Microinfarcts in

eNOS^{+/-} mice was postulated to result from small vessel thrombosis due to endothelial and platelet dysfunction.¹³

d. Notch3 mutant mice—Microinfarcts (and microhemorrhages) have been reported in a mouse model of cerebral autosomal dominant arteriopathy with subcortical infarcts and leukoencephalopathy (CADASIL).²⁸ CADASIL is a hereditary form of vascular dementia caused by mutations on the gene for Notch3, a transmembrane receptor critical for mural cell-endothelial communication and vascular development. Mice with an Arg170Cys (R170C) mutation knocked into the endogenous Notch3 gene (a prevalent substitution mutation seen in human CADASIL) developed cerebrovascular pathology akin to that seen in human CADASIL. The authors reported microinfarcts in the motor cortex of 20 months old mice, which appeared as small cystic cavities in deeper cortical layers. In contrast, another CADASIL mouse line (PAC-Notch3R169C) carrying rat Notch3 with an Arg169Cys mutation exhibited cerebral hypoperfusion and isolated white matter lesions, but no microinfarcts.²⁹ For reasons still unclear, other mouse lines with various Notch3 mutations develop arteriopathy, but do not exhibit ischemic or hemorrhagic lesions.^{28, 30}

e. Sickle cell mice—Cerebrovascular disease is a well established complication of sickle cell disease (SCD). About 40% of children with SCD develop small “silent” cerebral infarcts, with some falling in the size range of microinfarcts.³¹ Recently, spontaneous cortical microinfarcts were reported in the Townes model of SCD (Fig. 3D)¹⁴, a model that involves replacement of murine β -globin gene with the human sickle β -globin and human γ -globin genes.³² Aged sickle cell mice (13 months old) exhibited faster capillary flow velocities and altered microvascular topology, akin to that described in humans with SCD who were at high risk for stroke.¹⁴ Spontaneous cortical microinfarcts in SCD mice were larger and more frequent, and were associated with blood-brain barrier leakage and local tissue hypoxia, suggesting vascular pathology as an origin.

3) Models of induced microhemorrhage

a. Laser-induced rupture of parenchymal vessels—Microhemorrhages can be induced with high spatiotemporal precision in rodent cortex by directly rupturing cortical microvessels using focused lasers (Fig. 4A).^{33, 34} Much like optically-induced microinfarcts, this model requires implantation of a cranial window and a two-photon microscope to visualize and ablate the desired microvessel. An amplified femtosecond laser is used to damage the wall of target vessels, such as penetrating arterioles³⁴ or capillaries.³³ *In vivo* two-photon imaging of laser-induced microhemorrhages shows rapid extravasation of blood cells forming a lesion core roughly ~100 μ m in diameter and broad dissipation of blood plasma over a region ~5-times larger than the core.³⁴

4) Models with spontaneous microhemorrhages

a. CAA models—A variety of APP overexpressing mouse lines develop CAA. These models include the PDAPP³⁷, Tg2576³⁸, double transgenic APP/PS1^{39, 40}, triple transgenic Tg-SwDI⁴¹, and APP23⁴² mouse lines. In these mice, A β plaque load as well as CAA increases gradually in an age-dependent fashion, with some model-specific variation.

However, reports of spontaneous microhemorrhages (or microinfarcts) have been sparse, and only described in lines that develop severe CAA during old age or after a ‘second hit’.

The most commonly described observations of spontaneous microhemorrhages occur in APP23 mice.⁴³ Cerebral microbleeds could be observed with *in vivo* T2*-weighted MRI in APP23 mice starting around 16 months of age^{35, 44–46} Microbleed number and volume increased with animal age. *Post-mortem* analyses revealed that these MRI-observed microbleeds were true microhemorrhages on corresponding histopathological Prussian blue stained sections (Fig. 4B). Parenchymal microvessels in these mice show severe vascular pathology, including smooth muscle cell degeneration and aneurysm-like vasodilation.⁴³

The APPDutch mouse model bears the mutation (E22Q-mutated A β) that causes hereditary cerebral hemorrhage with amyloidosis-Dutch type (HCHWA-D)⁴⁷, a rare autosomal dominant disorder in humans characterized by early-onset severe CAA and multiple recurrent lobar hemorrhages.⁴⁸ Interestingly, when APP23 mice are crossed with APPDutch mice, twice as many microhemorrhages arise compared to the APP23 genotype alone.⁴⁹ Further exacerbation of CAA was observed in crossed mice, which may explain the increased incidence of microhemorrhage.

b. Hypertension models—A widely-used model of severe hypertension is the inbred strain stroke-prone spontaneously hypertensive rat (SHRSP).⁵⁰ Early characterization studies showed that these rats developed spontaneous ischemic lesions and hemorrhages around 9–12 months of age. Microhemorrhages (and some microinfarcts) co-existed with larger ischemic or hemorrhagic strokes.^{51, 52} Fibrinoid necrosis and thickening of the vascular walls was regularly observed with cerebral penetrating arterioles, which likely contributes to vascular occlusions and ruptures in these animals.^{53, 54} Abnormal vascular remodeling may also generate weakened microvessels leading to microhemorrhage.⁵¹

Hypertension-induced microhemorrhages in mice require combining transgenic lines with treatments to chronically increase vascular tone. One study used a transgenic mouse line expressing both the human renin and angiotensinogen genes (R⁺/A⁺), which develop chronic hypertension but are otherwise normal.⁵⁵ Challenging these hypertensive mice with a high salt diet and L-NAME (an inhibitor of neuronal and endothelial NOS) led to formation of microhemorrhages in multiple brain regions, including brain stem, cerebellum and basal ganglia. Another study administered chronic Angiotensin II and L-NAME to aged Tg2576 mice, and reported the development of more microhemorrhages compared to mice receiving vehicle.⁵⁶

c. Hyperhomocysteinemia model—Hyperhomocysteinemia (HHcy) is a risk factor for stroke and Alzheimer’s disease. In diet-induced HHcy, mice are placed on a diet deficient in folate, vitamin B6, and B12 and supplemented with excess methionine.³⁶ Treated mice developed microhemorrhages, visualized by *in vivo* MRI and Prussian blue-staining of brain sections *post-mortem* (Fig. 4C).³⁶ When HHcy was induced in APP/PS1 mice, significantly more microhemorrhages were observed in transgenics compared to their wild-type littermates.⁵⁷ This increase was believed to be mediated by a heightened CAA and activation of matrix metalloproteinase-9 at the cerebrovascular wall.

Model selection: Advantages and disadvantages

We have collated the models discussed in this review in Table 1. Inducible models allow one to ask how a microlesion affects local brain activity or structure, independent of other disease factors. Laser-induced microlesions are limited to cortex, but provide exquisite control over the location and timing of their onset. In a complementary fashion, intra-carotid injection of microemboli provide less control over lesion location, but produced distributed microinfarcts that cause measurable deficits in common tests of cognitive function.

Models developing spontaneous microinfarct or microhemorrhage provide an opportunity to understand the vascular deficiencies that lead to lesion formation, and to identify potential targets for prevention. A wide variety of model types develop spontaneous microinfarcts and microhemorrhages, and this supports the idea that diverse disease processes can be contributing factors, including CAA, mural cell or endothelial cell dysfunction, cerebral hypoperfusion, and vascular inflammation.

Physiologic impact of induced microinfarcts and microhemorrhages

In vivo optical imaging studies have revealed that microinfarcts induce lasting neural and hemodynamic deficits in surrounding tissues.^{59, 60} When microinfarcts were photothrombotically induced in the cortices of APP/PS1 or Tg2576 mice, increase in A β plaque formation was seen in surrounding tissues.^{61, 62} This effect was attributed to impaired drainage of interstitial fluid. Indeed, two recent studies reported that distributed microinfarcts produced bi-hemispheric disruption of the brain's glymphatic system.^{63, 64} Further, consistent with having a large effect on brain function, distributed microinfarcts also lead to deficits in cognitive tasks, despite total microinfarct volume being small compared to overall brain volume.^{10, 11}

Surrounding the microinfarct core, neurons are viable but there is atrophy of neuronal dendrites, reduced dendritic spine density,⁵⁹ axonal damage, and myelin loss.^{8, 10, 64} This is consistent with recent histopathological findings from human microinfarcts.⁶⁵ Extensive peri-lesional astrogliosis, mislocalization of aquaporin 4 and blood-brain barrier disruption is also observed, indicating neuroinflammation and altered neuronal-glia signaling.^{10, 12, 59} Collectively, these findings support the idea that microinfarcts impair the function of tissues well beyond their restricted lesion cores.

The existing data on experimentally-induced microhemorrhages suggest that these lesions also produce neural deficits in surrounding tissues, but very transiently. *In vivo* calcium imaging revealed impaired neuronal responses up to 150 μ m from the lesion core, but tissue function recovered within 1 day.⁶⁶ However, microhemorrhages induced persistent peri-lesional microgliosis and astrogliosis.³⁴ Penetrating arterioles often remained flowing even after rupture³⁴, which suggests that local ischemia (as seen with microinfarcts) is necessary to induce neural deficits distant to the lesion core.

Summary and future directions

Clinical efforts are now focused on understanding the causes, risk factors, and functional effects of microinfarcts and microhemorrhages in VCID.^{3, 5} However, these microlesions can be difficult to study in humans due to their small size, unpredictable onset, and co-existence with other disease factors. Preclinical studies can complement these clinical efforts by providing insight into the impact and etiology of microlesions. This review has shown that microlesions similar those seen in humans can be reliably induced through microvascular occlusion and manipulation. Further, microlesions develop spontaneously in a variety of genetic and dietary-induced models of cerebrovascular disease. Future studies could use high-field MR imaging and white matter tractography to understand how microlesion accrual affects white matter integrity and brain connectivity. This addresses the possibility that individually small, but broadly distributed microinfarcts can impair brain function on a global scale. Mechanistic studies can also be performed to understand the cellular/molecular changes occurring beyond the lesion core. Technologies such as *in vivo* multiphoton imaging allow direct visualization of local neuronal, glial, vascular and glymphatic changes in tissues affected by ischemic injury. Further, longitudinal imaging of models that develop spontaneous microlesions can shed light on disease etiology, by identifying changes to the neurovascular unit that could account for narrowing or weakening brain microvessels. Finally, animal models serve as test beds for therapeutics. A small number of past studies have shown that microinfarct volume can be extensively reduced by neuroprotectants^{12, 18}, suggesting a relatively large penumbra and window for therapeutic intervention¹⁰. Thus, neuroprotective strategies previously considered for large ischemic stroke, may be worth re-evaluating as preventative therapies for smaller ischemic events.

Supplementary Material

Refer to Web version on PubMed Central for supplementary material.

Acknowledgments

We would like to thank Brian Bacskaï for critical reading of the manuscript and helpful discussions.

Funding: A.Y.S. is supported by NIH-NINDS (NS085402, NS096997, NS097775), NIH-NIGMS (P20GM109040), National Science Foundation (1539034), the Dana Foundation, the American Heart Association (14GRNT20480366), Alzheimer's Association, and the Charleston Conference on Alzheimer's Disease. H.I.H. is supported by NIH-NHLBI (U01HL117721, R01HL138423) and an Emory University Pilot/HeRO Award. D.A.H. is supported by awards from NIH (T32 GM08716), NIH-NCATS (UL1 TR001450, TL1 TR001451), and NIH-NINDS (F30NS096868). S.J.v.V. is supported by a Rubicon grant from the Netherlands Organization for Scientific Research (019.153LW.014).

References

1. Westover MB, Bianchi MT, Yang C, Schneider JA, Greenberg SM. Estimating cerebral microinfarct burden from autopsy samples. *Neurology*. 2013; 80:1365–1369. [PubMed: 23486880]
2. Smith EE, Schneider JA, Wardlaw JM, Greenberg SM. Cerebral microinfarcts: The invisible lesions. *Lancet Neurology*. 2012; 11:272–282. [PubMed: 22341035]
3. van Veluw SJ, Shih AY, Smith EE, Chen C, Schneider JA, Wardlaw JM, et al. Detection, risk factors, and functional consequences of cerebral microinfarcts. *Lancet Neurology*. 2017; 16:730–740. [PubMed: 28716371]

4. Brundel M, de Bresser J, van Dillen JJ, Kappelle LJ, Biessels GJ. Cerebral microinfarcts: A systematic review of neuropathological studies. *Journal of Cerebral Blood Flow & Metabolism*. 2012; 32:425–436. [PubMed: 22234334]
5. Greenberg SM, Vernooij MW, Cordonnier C, Viswanathan A, Al-Shahi Salman R, Warach S, et al. Cerebral microbleeds: A guide to detection and interpretation. *Lancet Neurology*. 2009; 8:165–174. [PubMed: 19161908]
6. van Veluw SJ, Charidimou A, van der Kouwe AJ, Lauer A, Reijmer YD, Costantino I, et al. Microbleed and microinfarct detection in amyloid angiopathy: A high-resolution mri-histopathology study. *Brain*. 2016; 139:3151–3162. [PubMed: 27645801]
7. Cordonnier C, van der Flier WM, Sluimer JD, Leys D, Barkhof F, Scheltens P. Prevalence and severity of microbleeds in a memory clinic setting. *Neurology*. 2006; 66:1356–1360. [PubMed: 16682667]
8. Silasi G, She J, Boyd JD, Xue S, Murphy TH. A mouse model of small-vessel disease that produces brain-wide-identified microocclusions and regionally selective neuronal injury. *Journal of Cerebral Blood Flow and Metabolism*. 2015; 35:734–738. [PubMed: 25690472]
9. Lam CK, Yoo T, Hiner B, Liu Z, Grutzendler J. Embolus extravasation is an alternative mechanism for cerebral microvascular recanalization. *Nature*. 2010; 465:478–482. [PubMed: 20505729]
10. Wang M, Iliff JJ, Liao Y, Chen MJ, Shinseki MS, Venkataraman A, et al. Cognitive deficits and delayed neuronal loss in a mouse model of multiple microinfarcts. *Journal of Neuroscience*. 2012; 32:17948–17960. [PubMed: 23238711]
11. Rapp JH, Pan XM, Neumann M, Hong M, Hollenbeck K, Liu J. Microemboli composed of cholesterol crystals disrupt the blood-brain barrier and reduce cognition. *Stroke*. 2008; 39:2354–2361. [PubMed: 18566307]
12. Shih AY, Blinder P, Tsai PS, Friedman B, Stanley G, Lyden PD, et al. The smallest stroke: Occlusion of one penetrating vessel leads to infarction and a cognitive deficit. *Nature Neuroscience*. 2013; 16:55–63. [PubMed: 23242312]
13. Tan XL, Xue YQ, Ma T, Wang X, Li JJ, Lan L, et al. Partial enos deficiency causes spontaneous thrombotic cerebral infarction, amyloid angiopathy and cognitive impairment. *Molecular Neurodegeneration*. 2015; 10:24. [PubMed: 26104027]
14. Hyacinth HI, Sugihara CL, Spencer TL, Archer DR, Shih AY. Higher prevalence of spontaneous cerebral vasculopathy and cerebral infarcts in a mouse model of sickle cell disease. *Journal of Cerebral Blood Flow & Metabolism*. 2017 in press.
15. Blinder P, Shih AY, Rafie CA, Kleinfeld D. Topological basis for the robust distribution of blood to rodent neocortex. *Proceedings of the National Academy of Sciences USA*. 2010; 107:12670–12675.
16. Sigler A, Goroshkov A, Murphy TH. Hardware and methodology for targeting single brain arterioles for photothrombotic stroke on an upright microscope. *Journal of Neuroscience Methods*. 2008; 170:35–44. [PubMed: 18289696]
17. Nishimura N, Rosidi NL, Iadecola C, Schaffer CB. Limitations of collateral flow after occlusion of a single cortical penetrating arteriole. *Journal of Cerebral Blood Flow & Metabolism*. 2010; 30:1914–1927. [PubMed: 20842163]
18. Zhang Q, Lan Y, He XF, Luo CM, Wang QM, Liang FY, et al. Allopurinol protects against ischemic insults in a mouse model of cortical microinfarction. *Brain research*. 2015; 1622:361–367. [PubMed: 26187758]
19. Holland PR, Searcy JL, Salvadores N, Scullion G, Chen G, Lawson G, et al. Gliovascular disruption and cognitive deficits in a mouse model with features of small vessel disease. *Journal of Cerebral Blood Flow & Metabolism*. 2015; 35:1005–1014. [PubMed: 25669904]
20. Shibata M, Yamasaki N, Miyakawa T, Kalaria RN, Fujita Y, Ohtani R, et al. Selective impairment of working memory in a mouse model of chronic cerebral hypoperfusion. *Stroke*. 2007; 38:2826–2832. [PubMed: 17761909]
21. Davis J, Xu F, Deane R, Romanov G, Previti ML, Zeigler K, et al. Early-onset and robust cerebral microvascular accumulation of amyloid beta-protein in transgenic mice expressing low levels of a vasculotropic dutch/iowa mutant form of amyloid beta-protein precursor. *Journal of Biological Chemistry*. 2004; 279:20296–20306. [PubMed: 14985348]

22. Salvadores N, Searcy JL, Holland PR, Horsburgh K. Chronic cerebral hypoperfusion alters amyloid- β peptide pools leading to cerebral amyloid angiopathy, microinfarcts and haemorrhages in tg-swdi mice. *Clinical science*. 2017; 131:2109–2123. [PubMed: 28667120]
23. Okamoto Y, Yamamoto T, Kalaria RN, Senzaki H, Maki T, Hase Y, et al. Cerebral hypoperfusion accelerates cerebral amyloid angiopathy and promotes cortical microinfarcts. *Acta Neuropathologica*. 2012; 123:381–394. [PubMed: 22170742]
24. Lee, ES., Yoon, JH., Choi, J., Andika, FR., Lee, T., Jeong, Y. A mouse model of subcortical vascular dementia reflecting degeneration of cerebral white matter and microcirculation. *Journal of Cerebral Blood Flow & Metabolism*. 2017. [published online ahead of print October 20, 2017]. <http://journals.sagepub.com/doi/pdf/10.1177/0271678X17736963> Accessed December 17, 2017
25. Niedowicz DM, Reeves VL, Platt TL, Kohler K, Beckett TL, Powell DK, et al. Obesity and diabetes cause cognitive dysfunction in the absence of accelerated β -amyloid deposition in a novel murine model of mixed or vascular dementia. *Acta Neuropathologica Communications*. 2014; 2:64. [PubMed: 24916066]
26. Coleman DL. Obese and diabetes: Two mutant genes causing diabetes-obesity syndromes in mice. *Diabetologia*. 1978; 14:141–148. [PubMed: 350680]
27. Suter OC, Sunthorn T, Kraftsik R, Straubel J, Darekar P, Khalili K, et al. Cerebral hypoperfusion generates cortical watershed microinfarcts in alzheimer disease. *Stroke*. 2002; 33:1986–1992. [PubMed: 12154250]
28. Wallays G, Nuyens D, Silasi-Mansat R, Souffreau J, Callaerts-Vegh Z, Van Nuffelen A, et al. Notch3 arg170cys knock-in mice display pathologic and clinical features of the neurovascular disorder cerebral autosomal dominant arteriopathy with subcortical infarcts and leukoencephalopathy. *Arteriosclerosis, thrombosis, and vascular biology*. 2011; 31:2881–2888.
29. Joutel A, Monet-Leprêtre M, Gosele C, Baron-Menguy C, Hammes A, Schmidt S, et al. Cerebrovascular dysfunction and microcirculation rarefaction precede white matter lesions in a mouse genetic model of cerebral ischemic small vessel disease. *Journal of Clinical Investigation*. 2010; 120:433–445. [PubMed: 20071773]
30. Joutel A. Pathogenesis of cadasil: Transgenic and knock-out mice to probe function and dysfunction of the mutated gene, notch3, in the cerebrovasculature. *Bioessays*. 2011; 33:73–80. [PubMed: 20967782]
31. DeBaun MR, Armstrong FD, McKinstry RC, Ware RE, Vichinsky E, Kirkham FJ. Silent cerebral infarcts: A review on a prevalent and progressive cause of neurologic injury in sickle cell anemia. *Blood*. 2012; 119:4587–4596. [PubMed: 22354000]
32. Wu LC, Sun CW, Ryan TM, Pawlik KM, Ren J, Townes TM. Correction of sickle cell disease by homologous recombination in embryonic stem cells. *Blood*. 2006; 108:1183–1188. [PubMed: 16638928]
33. Nishimura N, Schaffer CB, Friedman B, Tsai PS, Lyden PD, Kleinfeld D. Targeted insult to individual subsurface cortical blood vessels using ultrashort laser pulses: Three models of stroke. *Nature Methods*. 2006; 3:99–108. [PubMed: 16432519]
34. Rosidi NL, Zhou J, Pattanaik S, Wang P, Jin W, Brophy M, et al. Cortical microhemorrhages cause local inflammation but do not trigger widespread dendrite degeneration. *Public Library of Science ONE*. 2011; 6:e26612. [PubMed: 22028924]
35. Reuter B, Venus A, Heiler P, Schad L, Ebert A, Hennerici MG, et al. Development of cerebral microbleeds in the app23-transgenic mouse model of cerebral amyloid angiopathy—a 9.4 tesla mri study. *Frontiers in Aging Neuroscience*. 2016; 8:170. [PubMed: 27458375]
36. Sudduth TL, Powell DK, Smith CD, Greenstein A, Wilcock DM. Induction of hyperhomocysteinemia models vascular dementia by induction of cerebral microhemorrhages and neuroinflammation. *Journal of Cerebral Blood Flow & Metabolism*. 2013; 33:708–715. [PubMed: 23361394]
37. Games D, Adams D, Alessandrini R, Barbour R, Berthelette P, Blackwell C, et al. Alzheimer-type neuropathology in transgenic mice overexpressing v717f beta-amyloid precursor protein. *Nature*. 1995; 373:523–527. [PubMed: 7845465]

38. Hsiao K, Chapman P, Nilsen S, Eckman C, Harigaya Y, Younkin S, et al. Correlative memory deficits, abeta elevation, and amyloid plaques in transgenic mice. *Science*. 1996; 274:99–102. [PubMed: 8810256]
39. Savonenko A, Xu GM, Melnikova T, Morton JL, Gonzales V, Wong MP, et al. Episodic-like memory deficits in the *app^{swE}/ps1^{de9}* mouse model of alzheimer's disease: Relationships to beta-amyloid deposition and neurotransmitter abnormalities. *Neurobiology of Disease*. 2005; 18:602–617. [PubMed: 15755686]
40. Radde R, Bolmont T, Kaeser SA, Coomaraswamy J, Lindau D, Stoltze L, et al. Abeta42-driven cerebral amyloidosis in transgenic mice reveals early and robust pathology. *EMBO Reports*. 2006; 7:940–946. [PubMed: 16906128]
41. Davis J, Xu F, Deane R, Romanov G, Previti ML, Zeigler K, et al. Early-onset and robust cerebral microvascular accumulation of amyloid beta-protein in transgenic mice expressing low levels of a vasculotropic dutch/iowa mutant form of amyloid beta-protein precursor. *Journal of Biological Chemistry*. 2004; 279:20296–20306. [PubMed: 14985348]
42. Sturchler-Pierrat C, Abramowski D, Duke M, Wiederhold KH, Mistl C, Rothacher S, et al. Two amyloid precursor protein transgenic mouse models with alzheimer disease-like pathology. *Proceedings of the National Academy of Sciences*. 1997; 94:13287–13292.
43. Winkler DT, Bondolfi L, Herzig MC, Jann L, Calhoun ME, Wiederhold KH, et al. Spontaneous hemorrhagic stroke in a mouse model of cerebral amyloid angiopathy. *Journal of Neuroscience*. 2001; 21:1619–1627. [PubMed: 11222652]
44. Beckmann N, Doelemeyer A, Zurbrugg S, Bigot K, Theil D, Friauff W, et al. Longitudinal noninvasive magnetic resonance imaging of brain microhemorrhages in bace inhibitor-treated *app* transgenic mice. *Neurobiology of Aging*. 2016; 45:50–60. [PubMed: 27459925]
45. Marinescu M, Sun L, Fatar M, Neubauer A, Schad L, van Ryn J, et al. Cerebral microbleeds in murine amyloid angiopathy: Natural course and anticoagulant effects. *Stroke*. 2017; 48:2248–2254. [PubMed: 28706123]
46. Dudeffant C, Vandesquille M, Herbert K, Garin CM, Alves S, Blanchard V, et al. Contrast-enhanced mr microscopy of amyloid plaques in five mouse models of amyloidosis and in human alzheimer's disease brains. *Scientific Reports*. 2017; 7:4955. [PubMed: 28694463]
47. Herzig MC, Winkler DT, Burgermeister P, Pfeifer M, Kohler E, Schmidt SD, et al. Abeta is targeted to the vasculature in a mouse model of hereditary cerebral hemorrhage with amyloidosis. *Nature Neuroscience*. 2004; 7:954–960. [PubMed: 15311281]
48. Bornebroek M, Haan J, Maat-Schieman ML, Van Duinen SG, Roos RA. Hereditary cerebral hemorrhage with amyloidosis-dutch type (hchwa-d): I—a review of clinical, radiologic and genetic aspects. *Brain Pathology*. 1996; 6:111–114. [PubMed: 8737926]
49. Herzig MC, Eisele YS, Staufenbiel M, Jucker M. E22q-mutant abeta peptide (abetadutch) increases vascular but reduces parenchymal abeta deposition. *American Journal of Pathology*. 2009; 174:722–726. [PubMed: 19218342]
50. Okamoto K, Yamori Y, Nagaoka A. Establishment of the stroke prone spontaneously hypertensive rat. *Circulation Research*. 1974; 34:143–153. [PubMed: 4272692]
51. Henning EC, Warach S, Spatz M. Hypertension-induced vascular remodeling contributes to reduced cerebral perfusion and the development of spontaneous stroke in aged shrsp rats. *Journal of Cerebral Blood Flow & Metabolism*. 2010; 30:827–836. [PubMed: 19953101]
52. Schreiber S, Bueche CZ, Garz C, Kropf S, Angenstein F, Goldschmidt J, et al. The pathologic cascade of cerebrovascular lesions in shrsp: Is erythrocyte accumulation an early phase? *Journal of Cerebral Blood Flow & Metabolism*. 2012; 32:278–290. [PubMed: 21878945]
53. Cova L, Gelosa P, Mura E, Mauro A, Stramba-Badiale M, Michailidis G, et al. Vascular and parenchymal lesions along with enhanced neurogenesis characterize the brain of asymptomatic stroke-prone spontaneously hypertensive rats. *Journal of Hypertension*. 2013; 31:1618–1628. [PubMed: 23666422]
54. Fredriksson K, Nordborg C, Kalimo H, Olsson Y, Johansson BB. Cerebral microangiopathy in stroke-prone spontaneously hypertensive rats. An immunohistochemical and ultrastructural study. *Acta Neuropathologica*. 1988:241–252. [PubMed: 3348082]

55. Iida S, Baumbach GL, Lavoie JL, Faraci FM, Sigmund CD, Heistad DD. Spontaneous stroke in a genetic model of hypertension in mice. *Stroke*. 2005; 36:1253–1258. [PubMed: 15914769]
56. Passos GF, Kilday K, Gillen DL, Cribbs DH, Vasilevko V. Experimental hypertension increases spontaneous intracerebral hemorrhages in a mouse model of cerebral amyloidosis. *Journal of Cerebral Blood Flow & Metabolism*. 2016; 36:399–404. [PubMed: 26661173]
57. Sudduth TL, Weekman EM, Brothers HM, Braun K, Wilcock DM. B-amyloid deposition is shifted to the vasculature and memory impairment is exacerbated when hyperhomocysteinemia is induced in app/ps1 transgenic mice. *Alzheimers Research and Therapy*. 2014; 6:32.
58. Taylor ZJ, Hui ES, Watson AN, Nie X, Deardorff RL, Jensen JH, et al. Microvascular basis for growth of small infarcts following occlusion of single penetrating arterioles in mouse cortex. *Journal of Cerebral Blood Flow & Metabolism*. 2016; 36:1357–1373. [PubMed: 26661182]
59. Summers PM, Hartmann DA, Hui ES, Nie X, Deardorff RL, McKinnon ET, et al. Functional deficits induced by cortical microinfarcts. *Journal of Cerebral Blood Flow & Metabolism*. 2017; 37:3599–3614. [PubMed: 28090802]
60. Harrison TC, Silasi G, Boyd JD, Murphy TH. Displacement of sensory maps and disorganization of motor cortex after targeted stroke in mice. *Stroke*. 2013; 44:2300–2306. [PubMed: 23743973]
61. Garcia-Alloza M, Gregory J, Kuchibhotla KV, Fine S, Wei Y, Ayata C, et al. Cerebrovascular lesions induce transient β -amyloid deposition. *Brain*. 2011; 134:3697–3707. [PubMed: 22120142]
62. Arbel-Ornath M, Hudry E, Eikermann-Haerter K, Hou S, Gregory JL, Zhao L, et al. Interstitial fluid drainage is impaired in ischemic stroke and alzheimer's disease mouse models. *Acta Neuropathologica*. 2013; 126:353–364. [PubMed: 23818064]
63. Wang M, Ding F, Deng S, Guo X, Wang W, Iliff JJ, et al. Focal solute trapping and global glymphatic pathway impairment in a murine model of multiple microinfarcts. *Journal of Neuroscience*. 2017; 37:2870–2877. [PubMed: 28188218]
64. Venkat P, Chopp M, Zacharek A, Cui C, Zhang L, Li Q, et al. White matter damage and glymphatic dysfunction in a model of vascular dementia in rats with no prior vascular pathologies. *Neurobiology of Aging*. 2017; 50:96–106. [PubMed: 27940353]
65. Coban H, Tung S, Yoo B, Vinters HV, Hinman JD. Molecular disorganization of axons adjacent to human cortical microinfarcts. *Frontiers in Neurology*. 2017; 8:405. [PubMed: 28861035]
66. Cianchetti FA, Kim DH, Dimiduk S, Nishimura N, Schaffer CB. Stimulus-evoked calcium transients in somatosensory cortex are temporarily inhibited by a nearby microhemorrhage. *PLoS One*. 2013; 8:e65663. [PubMed: 23724147]

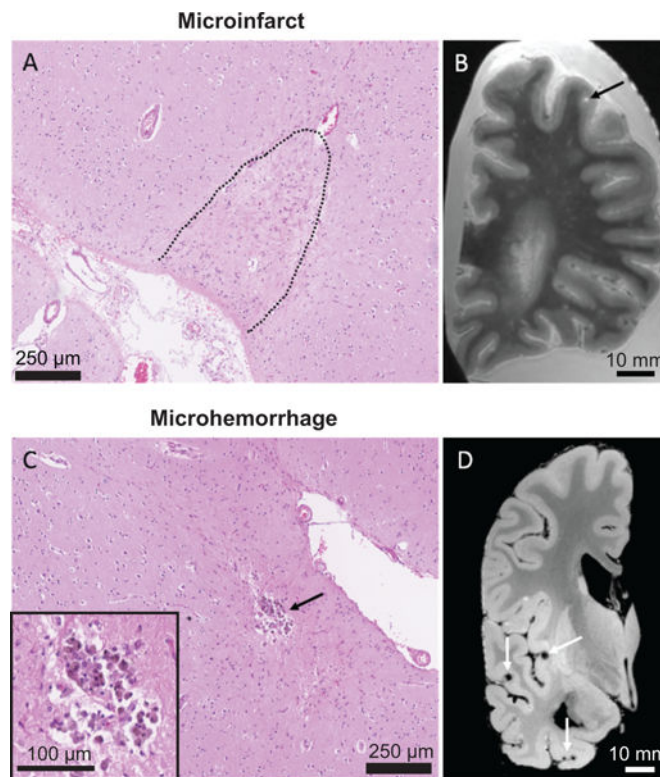

Figure 1. Human microinfarcts and microhemorrhages in CAA cases

(A) A cortical microinfarct on a Hematoxylin & Eosin-stained section. (B) Microinfarct (black arrow) on a T2-weighted *ex vivo* MRI scan. (C) A cortical microhemorrhage on a Hematoxylin & Eosin-stained section. (D) Multiple lobar microbleeds (white arrows) on a GRE *ex vivo* MRI scan.

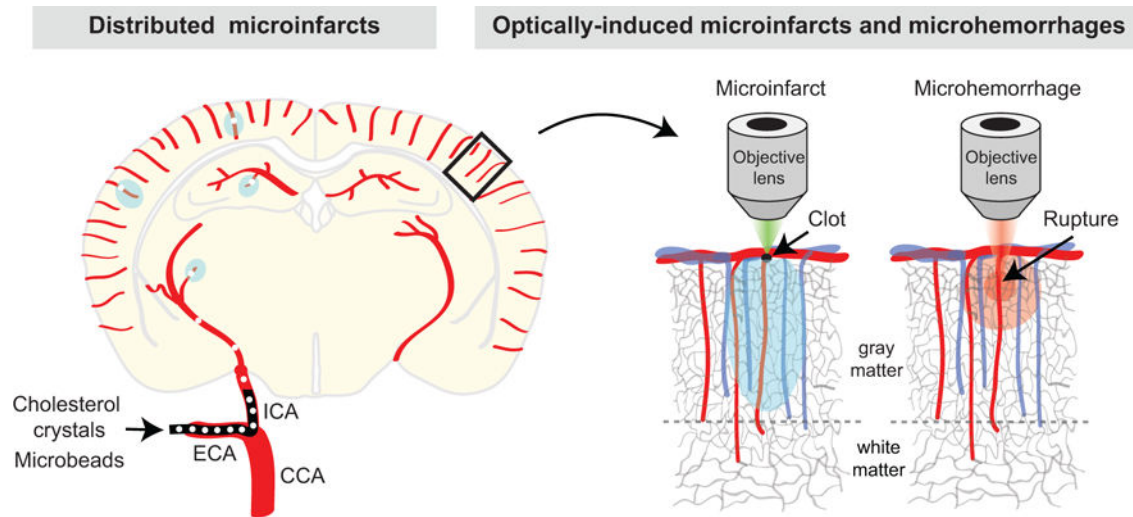

Figure 2. Models of induced microinfarct and microhemorrhage

The left hemisphere depicts the production of distributed microinfarcts by injecting microemboli through the internal carotid artery (ICA). CCA = common carotid artery, and ECA = external carotid artery. The right hemisphere shows the selective occlusion of a penetrating arteriole with focal photothrombosis or rupture of a penetrating arteriole with an amplified laser during *in vivo* optical imaging.

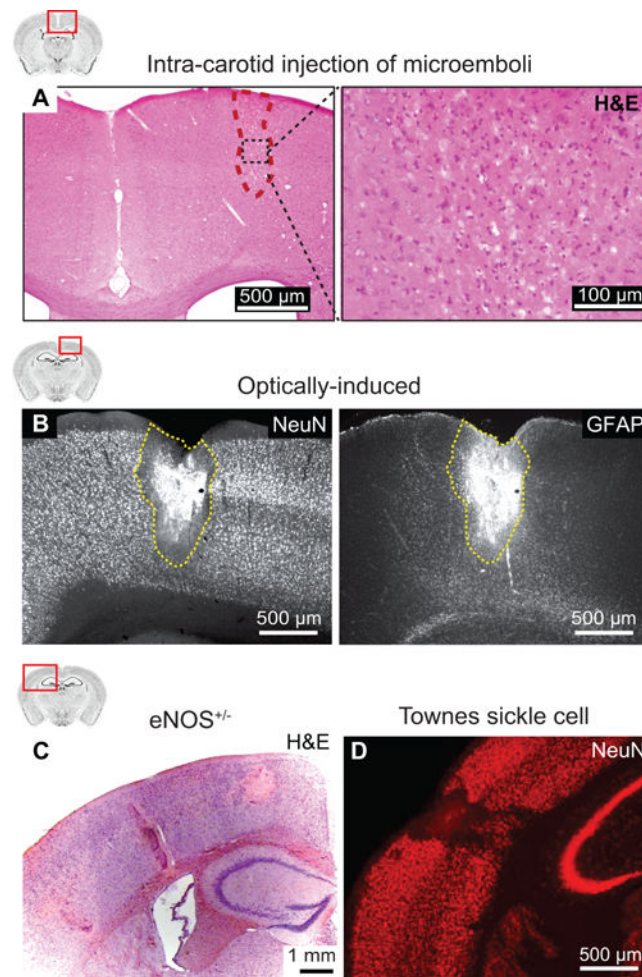

Figure 3. Microinfarcts in rodent models

(A) A cortical microinfarct observed in Hematoxylin & Eosin stained mouse brain sections after injection of cholesterol crystals into the internal carotid artery. From Wang *et al.*¹⁰ (B) A cortical microinfarct observed in NeuN and GFAP immunostained rat brain sections after occlusion of a single cortical penetrating arteriole by focal photothrombosis. From Shih *et al.*¹² (C) Spontaneous microinfarcts observed in Hematoxylin & Eosin stained brain sections from an 18 months old eNOS-deficient mouse. From Tan *et al.*¹³ (D) Spontaneous microinfarcts observed in NeuN immunostained brain sections from a 13 months old Townes sickle cell mouse. From Hyacinth *et al.*¹⁴

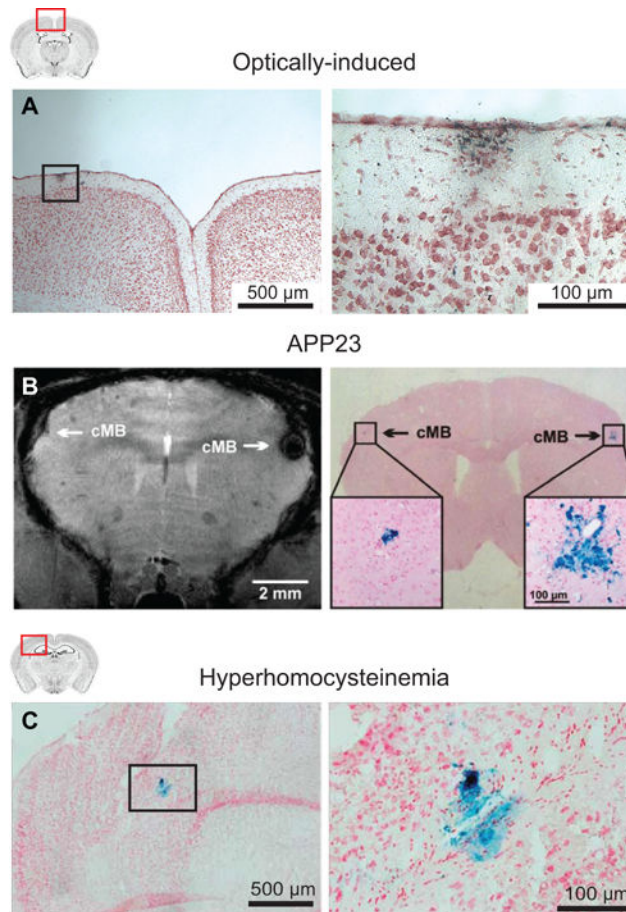

Figure 4. Microhemorrhages in mouse models

(A) A cortical microhemorrhage observed in Prussian blue stained mouse brain sections after optically-induced rupture of a single cortical penetrating arteriole. From Rosidi *et al.*³⁴ (B) Microbleeds detected by T2*-weighted MRI (left) and corresponding microhemorrhages detected by Prussian blue (right) in an APP23 mouse. From Reuter *et al.*³⁵ (C) Microhemorrhages detected by Prussian blue staining in a mouse that received a specialized diet to induce hyperhomocysteinemia. From Sudduth *et al.*³⁶

Table 1

Summary of animal models.

Microinfarcts						
Model	Model Type	Brain location	Lesion size reported/depicted	Lesion number reported; Consistency	Animal age	Ref.
Injected microemboli	Induced	Cortex, hippocampus, striatum, thalamus, corpus callosum	~100-500 μm diameter (~0.3 mm^2 area)	Numerous microinfarcts per injection; Very consistent	Any age	8, 10
Laser-induced	Induced	Cortex	~500 μm diameter (~0.2 mm^3 volume)	One microinfarct per microvessel occlusion; Very consistent	Any age	12, 58
BCAS (C57Bl/6)	Spontaneous	Cortex and thalamus	Wide range of sizes (~0.5 mm^3 volume)	<10 microinfarcts per brain; ~50% of mice examined	3 months start plus 6 months of BCAS	19
BCAS (TgSwDI)	Spontaneous	Cortex and hippocampus	~100-300 μm diameter (0.01 to 0.03 mm^2 area)	1-10 microinfarcts per brain; ~25-40% of mice examined	4-8 months start plus 2-3 months of BCAS	22, 23
BCAS (Apoe ^{-/-})	Spontaneous	Hippocampus	~200 μm diameter	Multiple microinfarcts per brain; ~75% of mice examined	3 months start plus 1.5 months of BCAS	24
APP/PS1 \times db	Spontaneous	Cortex	~500 μm diameter	Multiple microinfarcts per brain; ~75% of mice examined	7 months	25
eNOS ^{+/-}	Spontaneous	Cortex, hippocampus, thalamus	~100-500 μm diameter	Multiple microinfarcts per brain; Consistency unspecified	12, 18 months	13
Notch3 mutant (R170C)	Spontaneous	Cortex (motor)	~50-100 μm in diameter	Number per brain not specified; 12% of mice examined	20-22 months	28
Townes sickle cell mouse	Spontaneous	Cortex	~100-500 μm diameter (~0.05 mm^2 area)	~5 microinfarcts over 20 sections per brain; 100% of mice examined	13 months	14
Microhemorrhages						
Laser-induced	Induced	Cortex	~100 μm diameter (hemorrhage core)	1 microhemorrhage per rupture; Very consistent	Any age	33, 34
APP23	Spontaneous	Cortex, thalamus	~50-300 μm diameter	15-30 microbleeds per brain; Very consistent	20-28 months	35, 43-46
BCAS (TgSwDI)	Spontaneous	Thalamus	Not depicted	Very few microhemorrhages per brain; 30% of mice examined	4-8 months	22, 23
BCAS (C57Bl/6)	Spontaneous	Thalamus	~150 μm diameter, but wide range reported	Multiple microhemorrhages per brain; ~75% of mice examined	6 months	19
eNOS ^{+/-}	Spontaneous	Cortex	~25 μm diameter	~8 microhemorrhages over 9-10 sections per brain; Consistency unspecified	18 months	13
Notch3 mutant (R170C)	Spontaneous	Cortex	~25 μm diameter	Number per brain not specified; 12% of mice examined	20-22 months	28

Microinfarcts						
Model	Model Type	Brain location	Lesion size reported/depicted	Lesion number reported; Consistency	Animal age	Ref.
SPSHR	Spontaneous	Cortex, hippocampus, basal ganglia, corpus callosum	~50-150 µm diameter	Multiple microhemorrhages per brain; ~60% of rats examined	8-12 months	52
R ^{+/A+} (high salt and L-NAME)	Spontaneous	Brain stem, cerebellum, basal ganglia	~50-150 µm diameter	Multiple microhemorrhages per brain; Very consistent	~11 months start plus 6 month treatment	55
Tg2576 (AngII and L-NAME)	Spontaneous	Cortex and hippocampus	<100 µm in diameter	Multiple microhemorrhages per brain; Very consistent	~15 months start plus 1 week treatment	56
HHcy (C57Bl/6)	Spontaneous	Cortex and hippocampus	~100 µm diameter	~2-3 microhemorrhages per section; Consistency unspecified	7 months start plus 4 months diet	36
HHcy (APP/PS1)	Spontaneous	Cortex and hippocampus	~100 µm diameter	~4 microhemorrhages per section; Consistency unspecified	12 months start plus 6 months diet	57